

Acta

OTO-LARYNGOLOGICA

VOL. 88 JULY-AUGUST 1979 No 1-2

EDITOR C.-A. HAMBERGER STOCKHOLM

EDITORIAL BOARD

DENMARK: O. ELERUND O. JENSEN

H. E. KRISTENSEN M. RIEGER H. SCHENSEN P. STOKSTED

FINLAND: J. KÄRIÄ O. H. MEURMAN A. PALVA T. PALVA

NORWAY: J. HALL E. STEEN P. WINTHER

SWEDEN: G. ARCHAN B. BARR H. DIAMANT B. DRETTNER C. M. EDEROTH

O. HALLÉN S. IMOLSTEDT J. STABLE J. WIKSÄLL

DISTRIBUTED BY
THE ALMQVIST & WIKSÄLL PERIODICAL COMPANY
STOCKHOLM, SWEDEN

COLLABORATORS

- Austria.* L. Hörbst, F. Krejci, E. H. Majer O. Novotny E. Schlander S. Unterberger
Canada. D. P. Bryce, J. Fredrickson, W. J. McNally J. A. Sullivan
Denmark. J. Falbe-Hansen, Th. Vilstrup
Finland. H. Björk, B. Grabne, U. Siirala, E. Vaheri
France. M. Aubry L. G. Chevance, G. Greiner P. L. Mounier Kuhn, M. Portmann
Germany. A. Herrmann, H. G. Loebell, A. Michlke, R. Mittermaier H. H. Nammann,
 K. H. Vosteen, H. Wullstein, F. Zöllner
Great Britain. G. H. Bateman, I. S. Hall, D. F. N. Harrison, R. D. Owen
Greece. J. Chrysaikos, L. Papangelou, G. E. Yannoulis
India. J. V. De Sa, A. B. N. Rao C. Satyanarayana, P. N. Sinha
Israel. J. Sadé
Italy. M. Arulan, E. Bocca, F. Brunetti
Japan. T. Dalto, T. Fukuda, M. Goto I. Kirikae, M. Morimoto, J. Ono, S. Sato
Netherlands. L. B. W. Jongkees, W. H. Struben
Norway. H. F. Fabritius, T. Leegaard, O. Opheim, S. Qvist Hansen, O. Strömme
Sweden. G. Dohlman, H. Engström, G. Herberts, L. Holmgren, H. Koch, G. Lidén,
 N. Lundgren, A. Sjöberg
Switzerland. F. Escher E. Lüscher A. Montandon, C. R. Pfaltz, L. Riedi, J. P.
 Tallens, A. Weder
USA. L. F. Bolea, J. E. Bordley T. Cody D. A. Hilding, H. P. House, G. Kelemen,
 F. L. Lederer J. R. Lindsay M. M. Paparella, H. F. Schuknecht, B. H. Senturia,
 G. E. Shambaugh, Jr., F. A. Sooy W. P. Work
USSR. M. Kchodlakov S. Khechinaahvili, N. A. Preobrazhensky

Conferences and Meetings

1979 July 22-27 The Fifth British Academic Conference in Otolaryngology to be held at the University of Birmingham, UK. Addr. V. Hammond FRCS 55 Harley Street, London W 1 England.

1979 Sept. 6-8 International Symposium on Sensorineural Hearing Loss, Vertigo and Tinnitus to be held at the University of Minnesota, Minneapolis, USA. Addr. Ms Ruth McIntyre, Continuing Medical Education, Box 293 Mayo Memorial Building, University of Minnesota, 420 Delaware Street S.E., Minneapolis, MN 55455 USA.

1979 Sept. 26-28 IVth International Symposium on Acoustic Impedance Measurements to be held in Lisbon, Portugal. Addr. Dr Paulo Noronha Pizarro Clinica Fono-Audiologica, Rua Conde Redondo 119-3 Lisbon, Portugal.

1979 Oct. 5-6 XVI Course on Temporal Bone Dissection and Ear Surgery will be held in Red Cross Hospital, Barcelona, Spain. Addr. Secretary of the Courses, Muntaner 366-3° Barcelona-22, Spain.

1979 Oct. 18-20 The Italian Congress of Maxillofacial Surgery will be held in Saint Vincent (Aosta Valley) Addr. F. Mela, Department of Maxillo-Facial Surgery Clinica Odontostomatologica dell'Università, Corso Polonia, 2, 10126 Torino Italy

1979 Nov 18-20 Semi-Annual VII Nerve Surgical Dissection Course to be held in Elmsford, New York. Addr. Ms P. Tankin, c/o Dr P. Gulbor 630 Park Ave., New York, NY 10021 USA.

Acta
OTO-LARYNGOLOGICA

VOL. 88 JULY-DECEMBER 1979 No 1-6

EDITOR. C A HAMBERGER STOCKHOLM

EDITORIAL BOARD

DENMARK O ELMUND M JENSEN

H K KRISTENSEN M RISSLER H SORENSEN P STORCKED

FINLAND J ILMA O M MEURU ALV T PAL A

HONG K I HALL E STERN F WYTHIER

SWEDEN O ARCHA B BARR H DE WA T B PRETTNER C M NEROTH

CONTENTS

1	<i>P. A. and Dorell III, A. J. (Minneapolis, SA): Morphological Alteration of the Sria Vasser after Administration of the Diuretic Bumexide</i>	33
13	<i>ster S. A. and Borg E. (Stockholm, Sweden): Myological Activation of the Stapedius Muscle</i>	97
20	<i>y E., Cramer S. A. and Rydgren, B. (Stockholm, Sweden): Contraction Properties and Functional Morphology of the Avian Stapedius Muscle</i>	105
27	<i>ryones, Y. Kameki, K., Tanaka, K. and Kawasato, K. (Sendai, Japan): Ultrastructural Changes of the Nerve Elements following Disruption of the Juxta of Cord</i>	110
37	<i>Michelson M. Machuk Kabanets, C., Greer D. and Rubenstein, M. (Tel Hashomer, Israel): Long-Term Electrode Implantation for Recording Cochlear Electrical Activity in Guinea Pigs</i>	117
41	<i>Michik, T. (Research Triangle Park, USA): Effects of Local Application of Ototoxic Antibiotics on Cochlear Potentials in Guinea Pigs.</i>	122
47	<i>man, D. Arslan, A. and Lipacow, D. M. (Gotheneburg, Sweden): Some Vascular Effects of Noise Exposure in the Chinchilla Cochlea</i>	137
56	<i>Michelson, I. Preter, R. E., Johnson, L. G. and Schick, J. (Ann Arbor, USA): Incorporation of Radioactive Calcium into Otolithic Membranes of the Guinea Pig after Aminoglycoside Treatment</i>	142
61	<i>Michik, L., Larsson, B., Göller H. Engelman, S. M. Sankilä, J. Mitochondria Capacity of Accumulate Drugs in the Internal Ear</i>	148
74	<i>Michik, T. Purokainen, M. Hakola, E. and Jankkila, T. (Helsinki, Finland): Vestibular Neurectomy and Sacral Decompression Surgery in Meniere's Disease</i>	
	<i>Michik, G. R. and Farber L. N. (London, England): Cervical and Vestibular Afferent Control of Oculomotor Response in Man</i>	
	<i>Gallie, A. (Rouen, France): Comparative Study of the Influence of Aminoglycoside Antibiotics on the Activity of the Horizontal Semicircular Canal in the Frog</i>	
	<i>Kato, L., Sato, Y. Asayagi, M. Mizutani, K., Mizumura, Y. Kato, Y. and Hayano N. (Niigata, Japan): Caloric Pattern Test with Special Reference to Failure of Floation-Suppression.</i>	
	<i>Zangewieser IV H and Bock, O. (The Influence of Pneumatization of Mastoid Bone on Caloric Nystagmus Response</i>	
	<i>Holm-Jensen, S. and Petersen, E. (Copenhagen, Denmark): The Significance of the Target Frequency and the Target Speed in Optokinetic Nystagmus (OKN)</i>	
	<i>Kato T. Matsumoto, T. and Igarashi, M. (Houston, USA): Vestibular Unitary Responses to Visual Stimulation in the Rabbit</i>	
	<i>Pahkka, H. Virolainen, E., Aantaa, E., Tackinane, P. Eskola, J. and Rantakari, O. (Turku, Finland): Myringotomy in the Treatment of Acute Otitis Media in Children</i>	
	<i>Leisak, Th. and Piracy W. (Hamburg, Germany): Non-Traumatic Cerebrospinal Rhinorrhea and Chondroretroptysis</i>	
	<i>De, P. R. (Birmingham, England): Embryonal Rhabdomyosarcoma of the Middle Ear</i>	
	<i>Hongo I., Okazaki, N. and Nawa, T. (Osaka, Japan): Role of the Tensor Vell Palatini Muscle in Movement of the Soft Palate</i>	
	<i>Östberg Y., Boqvist, L. and Dänstam, H. (Umeå, Sweden): Laryngeal Chondrosarcoma in Sweden</i>	
	<i>Cole, P. Nishimura, Y. Adair, S. and Salzman, F. (Toronto, Canada) Work of Nasal Breathing: Measurement of Each Nostril Independently Using a Split Mask</i>	

Original articles not published before are accepted in English, French or German. *Manuscripts* should be typewritten, double spaced, on one side only of the paper followed by a short summary in English and German and also if desired, in French and furnished with the author's address. Contributions from Denmark, Finland and Norway should be forwarded to one of the members of the *Editorial Board* of the respective countries, others direct to the Editor Prof C. A. Hamberger Karolinska Sjukhuset, Pack, S-104 01 Stockholm 60, Sweden.

Abstract and Summaries should consist of a single paragraph of about 100 (max. 150) words.

References in the text should be given by author and year e.g. "as stated by Brown (1953)" or "as earlier reported (Brown, 1953 Brown & Smith, 1956)" and not by figures. In the list of references, the following alphabetical system should be followed, with italics indicated by underlining (title listing *Index Medicus*):

Brown, A. 1953 Obliterative frontal sinusitis. *Ann Otol* 62, 377

— 1954 *Arthritis and Rheumatoid Conditions*. John Wiley New York.

Brown, A. & Smith, B. 1956. On the chemistry of the endolymph. *Acta Otolaryngol* (Stockh) 46 408.

Page proofs are sent to the author from the printing office and must be returned as soon as possible to Prof C. A. Hamberger Karolinska Sjukhuset, Pack, S-104 01 Stockholm 60, Sweden. Corrections must be made clearly and no extra matter added.

Acta Oto-Laryngologica covers the costs of eight normal printed pages including tables and illustrations. Additional pages and illustrations as well as tables, or coloured illustrations, must be paid for by the author and ought to be avoided as far as possible. No more than one paper by the same author can be accepted for each number.

Supplements. Manuscripts exceeding 15 printed pages are published as supplements, the full cost being paid by the author. Supplements are not subject to editorial revision. The references must be listed strictly in accordance with the style of the ordinary articles. In order to help reduce the printing expenses, authors of supplements are invited to suggest suitable full-page advertisements for inclusion, subject to the Editor's approval.

Editorial communications (incl. advertisements) should be sent to *Acta Oto-Laryngologica*, c/o Prof. C.-A. Hamberger Karolinska Sjukhuset, Pack, S-104 01 Stockholm 60, Sweden.

Business communications (subscriptions, back numbers, supplements and claims) should be addressed to The Almqvist & Wiksell Periodical Company P O Box 62, S-101 20 Stockholm, Sweden.

The *subscription rate* per regular volume, including supplements published simultaneously is Sw kr 150.00 or Sw kr 300.00 per year (two volumes) payable in advance, post-free. Subscriptions are only accepted per year.

Back volumes (supplements not included) will be available for Sw kr 150.00.

Supplements containing up to 50 pages Sw kr 35.00, up to 100 pages Sw kr 60.00, up to 150 pages Sw kr 80.00, up to 200 pages Sw kr 100.00 up to 300 pages Sw kr 125.00 + postage and handling.

List of supplements available on request.

CONTENTS

<i>Elfrack, A., Nordin, G. and Andersson, H. (Stockholm, Sweden): Audiologic Findings after Stereotactic Radiosurgery in Nine Cases of Acoustic Neuromas</i>	155	<i>Meir, S. and Guck, M. (Berkeley USA): Modification of the Macaque's Vestibulo-Ocular Reflex after Ablation of the Cerebellar Vermis</i>	235
<i>Liberman, M. C. and Brill, D. G. (Boston, USA): Hair Cell Condition and Auditory Nerve Response in Normal and Noise-Damaged Cochleas</i>	161	<i>Ornitz, E. M., Atwell, C. W., Weber, D. D., Hartmann, E. E. and Kaplan, A. R. (Los Angeles, USA): The Maturation of Vestibular Nystagmus in Infancy and Childhood</i>	244
<i>Galley, R. L., Fox, J. and Westfield, R. J. (Bethesda, USA): Uptake of Potassium Neurotransmitters in the Organ of Corti</i>	177	<i>Hayegawa, M. and Saito, Y. (Tokyo, Japan): Postural Variations in Nasal Resistance and Symptomatology in Allergic Rhinitis</i>	268
<i>Ajallier, L. E. and Aramant, J. (Lund, Sweden): Structural Changes in the Organ of Corti of the Guinea Pig after Obstruction of the Arterial Blood Flow to the Inner Ear</i>	183	<i>Golinski, R. (Bydgoszcz, Poland): Perinatal Atopic Rhinitis as an Early Stage of Bronchial Asthma</i>	257
<i>Chen, J. T. Y. and Hollenbeck, D. (Frankfurt am Main, FRG): Further Studies of the Membrane Potential of the Sarcoplasmic Reticulum of the Guinea Pig in vitro</i>	187	<i>Ilmarinen, P. (Aarhus, Denmark): Endoscopic Examination of the Nasopharynx</i>	273
<i>Salt, A. N. and Stapp, P. E. (Birmingham, England): The Effect of Cerebrospinal Fluid Pressure on Perilymphatic Flow in the Opened Cochlea</i>	193	<i>Tarjanne, W. (Kristiansand, Norway): Rhinoscopic Findings in Nickel Workers, with Special Emphasis on the Influence of Nickel Exposure and Smoking Habits</i>	279
<i>Kawachi, T. and Hawrick, P. E. (Research Triangle Park, USA): The Uptake of Mefenoxol in Guinea Pig Cochlea in Relation to Its Ototoxic Effect</i>	203	<i>Kragelund, A. S. (Copenhagen, Denmark): Carcinoma Occurring in Branchial Cleft Cysts</i>	289
<i>Andersson, M. (Stockholm, Sweden): Extracorporeal Preservation. Organ Culture of the Post-Natal Mammalian Inner Ear</i>	211	<i>Rasmussen, H., Jørgensen, N. J. and Thomsen, J. (Copenhagen, Denmark): Inherited Congenital Bilateral Atresia of the External Auditory Canal, Congenital Bilateral Vertical Tapes and Increased Intercochlear Distance</i>	296
<i>Harris, S., Brinner, J. and Creswell, S. (Lund, Sweden): Pulsatile Tinnitus and Therapeutic Embolization</i>	220	<i>Kobayashi, T. (Tokyo, Japan): Congenital Unilateral Lower Lip Palsy</i>	303
<i>Ghosh, P. and Kachar, S. K. (New Delhi, India): Vestibular Recruitment and De-recruitment</i>	227	<i>Rond-Petersen, K., Jørgensen, K. and Larsen, E. L. (Odense, Denmark): The Pharyngo-Oesophageal Sphincter after Laryngectomy</i>	310

Notes for contributors and subscribers

Original articles not published before are accepted in English, French or German. Manuscripts should be typewritten, double spaced, on one side only of the paper followed by a short summary in English and German and also if desired, in French and furnished with the author's address. Contributions from Denmark, Finland and Norway should be forwarded to one of the members of the Editorial Board of the respective countries; others direct to the Editor Prof C. A. Hamberger Karolinska Sjukhuset, Pack, S-104 01 Stockholm 60, Sweden.

Abstract and Summaries should consist of a single paragraph of about 100 (max. 150) words.

References in the text should be given by author and year, e.g. "as stated by Brown (1953)" or "as earlier reported (Brown, 1953 Brown & Smith, 1956)" and not by figures. In the list of references, the following alphabetical system should be followed, with italics indicated by underlining (title listing: Index Medicus)

Brown, A. 1953 Obliterative frontal sinusitis. *Ann Otol* 62 377

— 1954 *Arthritis and Rheumatoid Conditions*. John Wiley New York.

Brown, A. & Smith, B. 1956. On the chemistry of the endolymph. *Acta Otolaryngol* (Stockh) 46 408

Page proofs are sent to the author from the printing office and must be returned as soon as possible to Prof C. A. Hamberger Karolinska Sjukhuset, Pack, S-104 01 Stockholm 60 Sweden. Corrections must be made clearly and no extra matter added.

Acta Oto-Laryngologica covers the costs of eight normal printed pages including tables and illustrations Additional pages and illustrations as well as tables, or coloured illustrations, must be paid for by the author and ought to be avoided as far as possible. No more than one paper by the same author can be accepted for each number

Supplements Manuscripts exceeding 15 printed pages are published as supplements, the full cost being paid by the author. Supplements are not subject to editorial revision. The references must be listed strictly in accordance with the style of the ordinary articles. In order to help reduce the printing expenses, authors of supplements are invited to suggest suitable full-page advertisements for inclusion, subject to the Editor's approval.

Editorial communications (incl. advertisements) should be sent to Acta Oto-Laryngologica, c/o Prof. C.-A. Hamberger Karolinska Sjukhuset, Pack, S-104 01 Stockholm 60 Sweden.

Business communications (subscriptions, back numbers, supplements and claims) should be addressed to The Almqvist & Wiksell Periodical Company P O Box 62, S-101 20 Stockholm, Sweden.

The *subscription rate* per regular volume, including supplements published simultaneously is Sw kr 150.00 or Sw kr 300.00 per year (two volumes) payable in advance, post-free. Subscriptions are only accepted per year

Back volumes (supplements not included) will be available for Sw kr 150.00.

Supplements containing up to 50 pages Sw kr 35.00, up to 100 pages Sw kr 60.00, up to 150 pages Sw kr 80.00, up to 200 pages Sw kr 100.00, up to 300 pages Sw kr 125.00 + postage and handling.

List of supplements available on request.

CONTENTS

<i>Hirsch, A., Merck, G. and Andersson, H. (Stockholm, Sweden): Audiologic Findings after Stereotactic Radiosurgery in Nine Cases of Acoustic Neuromas</i>	153	<i>Blair, J. and Garth, M. (Berkeley USA): Modification of the Macaque's Vestibulo-Ocular Reflex after Ablation of the Cerebellar Verms</i>	231
<i>Liberman, M. C. and Best, D. G. (Boston, USA): Hair Cell Condition and Auditory Nerve Response in Normal and Noise-Damaged Cochleas</i>	161	<i>Ornitz, E. M. Ansell, C. W., Walter D. O. Harrison, E. E. and Kaplan, A. R. (Los Angeles, USA): The Maturation of Vestibular Nystagmus in Infancy and Childhood.</i>	24
<i>Gallay, R. L., Fox, J. and Wersheid, R. J. (Bethesda, USA): Uptake of Putative Neurotransmitters in the Organ of Corti</i>	177	<i>Hasegawa, M. and Sato, Y. (Tokyo, Japan): Post-natal Variations in Nasal Resistance and Symptomatology in Allergic Rhinitis</i>	26
<i>Afzelius, L.-E. and Asmussen, J. (Lund, Sweden): Structural Changes in the Organ of Corti of the Guinea Pig after Obstruction of the Arterial Blood Flow to the Inner Ear</i>	183	<i>Gulinski, R. (Bydgoszcz, Poland): Perennial Atopic Rhinitis as an Early Stage of Bronchial Asthma.</i>	25
<i>Chen, J. T. Y. and Hellebrecht, D. (Frankfurt am Main, FRG): Further Studies of the Membrane Potential of the Stria Cells of the Guinea Pig in vivo</i>	187	<i>Ilmarinen, P. (Aarhus, Denmark): Endoscopic Examination of the Nasopharynx</i>	27
<i>Salt, A. N. and Soop, P. E. (Birmingham, England): The Effect of Cerebrospinal Fluid Pressure on Perilymphatic Flow in the Opened Cochlea</i>	196	<i>Tarjanne, W. (Kristiansund, Norway): Rhinoscopic Findings in Nickel Workers, with Special Emphasis on the Influence of Nickel Exposure and Smoking Habits</i>	27
<i>Kowalski, T. and Hawrick, P. E. (Research Triangle Park, USA): The Uptake of Methyl in Guinea Pig Cochlea in Relation to Its Ototoxic Effect.</i>	203	<i>Krupinski, A. S. (Copenhagen, Denmark): Carcinoma Occurring in Branchial Cleft Cysts</i>	28
<i>Andersson, M. (Stockholm, Sweden): Extracorporeal Preservation. Organ Culture of the Post-Natal Mammalian Inner Ear</i>	211	<i>Rasmussen, N. Johnsen, N. J. and Thomsen, J. (Copenhagen, Denmark): Inherited Congenital Bilateral Atresia of the External Auditory Canal, Congenital Bilateral Vertical Tapes and Increased Interocular Distance</i>	28
<i>Harris, S., Aronson, J. and Crenshaw, E. (Lund, Sweden): Pediatric Thyroiditis and Therapeutic Embolization.</i>	220	<i>Kobayashi, T. (Tokyo, Japan): Congenital Unilateral Lower Lip Palsy</i>	30
<i>Ghosh, P. and Kacker, S. K. (New Delhi, India): Vestibular Recruitment and De-recruitment</i>	227	<i>Rosén-Petersen, K., Jørgensen, K. and Larsen, R. I. (Odense, Denmark): The Pharyngo-Oesophageal Sphincter after Laryngectomy</i>	31

Original articles not published before are accepted in English, French or German. *Manuscripts* should be typewritten, double spaced, on one side only of the paper followed by a short summary in English and German and also, if desired, in French and furnished with the author's address. Contributions from Denmark, Finland and Norway should be forwarded in one of the members of the *Editorial Board* of the respective countries, others direct to the Editor Prof C. A. Hamberger Karolinska Sjukhuset, Fack, S-104 01 Stockholm 60, Sweden.

Abstract and Summaries should consist of a single paragraph of about 100 (max. 150) words.

References in the text should be given by author and year e.g. "as stated by Brown (1953)" or "as earlier reported (Brown, 1953 Brown & Smith, 1956)" and not by figures. In the list of references, the following alphabetical system should be followed, with italics indicated by underlining (title listing *Index Medicus*)

Brown, A. 1953 Obliterative frontal sinusitis. *Ann Otol* 62 377

— 1954 *Arthritis and Rheumatoid Conditions*. John Wiley New York.

Brown, A. & Smith, B. 1956, On the chemistry of the endolymph. *Acta Otolaryngol* (Stockh) 46 408.

Page proofs are sent to the author from the printing office and must be returned as soon as possible to Prof C. A. Hamberger Karolinska Sjukhuset, Fack, S-104 01 Stockholm 60, Sweden. Corrections must be made clearly and no extra matter added.

Acta Oto-Laryngologica covers the costs of eight normal printed pages including tables and illustrations. Additional pages and illustrations as well as tables, or coloured illustrations, must be paid for by the author and ought to be avoided as far as possible. No more than one paper by the same author can be accepted for each number.

Supplements Manuscripts exceeding 15 printed pages are published as supplements, the full cost being paid by the author. Supplements are not subject to editorial revision. The references must be listed strictly in accordance with the style of the ordinary articles. In order to help reduce the printing expenses, authors of supplements are invited to suggest suitable full-page advertisements for inclusion, subject to the Editor's approval.

Editorial communications (incl. advertisements) should be sent to *Acta Oto-Laryngologica*, c/o Prof C.-A. Hamberger Karolinska Sjukhuset, Fack, S-104 01 Stockholm 60, Sweden.

Business communications (subscriptions, back numbers, supplements and claims) should be addressed to The Almqvist & Wiksell Periodical Company P O Box 62, S-101 20 Stockholm, Sweden.

The *subscription rate* per regular volume, including supplements published simultaneously is Sw kr 150.00 or Sw kr 300.00 per year (two volumes) payable in advance, post-free. Subscriptions are only accepted per year.

Back volumes (supplements not included) will be available for Sw kr 150.00.

Supplements containing up to 50 pages Sw kr 35.00, up to 100 pages Sw kr 60.00, up to 150 pages Sw kr 80.00, up to 200 pages Sw kr 100.00 up to 300 pages Sw kr 125.00 + postage and handling.

List of supplements available on request.

CONTENTS

<i>Rask-Andersen, H</i> (Uppsala, Sweden): The Vascular Supply of the Endolymphatic Sac	315	<i>Fischer, A. J. E. M., Haygen, P. L. M. and Kijpers, W</i> (Nijmegen, The Netherlands): Electronystagography in the Laboratory Rat	412
<i>Perier, D. and Axelsson, A.</i> (Gothenburg, Sweden): Methodological Aspects of Some Inner Ear Vascular Techniques	328	<i>Eriz, R. and Ehrenberger, K.</i> (Vienna, Austria): Cochleo-Vestibular Correlations in Meniere's Disease	420
<i>Goto, F., Fujita, T., Khand, Y., Kamei, M., Kamei, T. and Ishii, H.</i> (Gronova, Japan): Hyperbaric Oxygen and Sulfate Ganglion Blocks for Idiopathic Sudden Hearing Loss	335	<i>Amike, M., Euroeth, P., Warner, S. and Wersall, J.</i> (Stockholm, Sweden): In Vitro Preservation of Human Pharyngeal Tumours in Organotypic Differentiation	424
<i>Palmer, O.</i> (Helsinki, Finland): Long-Term Results of open Cavity and Tympanomastoid Surgery of the Chronic Ear	343	<i>Katircioglu, S., Karatepe, S., Erbenli, T., Gibray, E. and Samur, T.</i> (Istanbul, Turkey): Ultrastructural Findings of the Nasal Mucosa of "Ozena" in Atrophic Rhinitis	432
<i>Nikolay, T. G. W. and Clark, G. M.</i> (Melbourne, Australia): Critical Bands Following the Selective Destruction of Cochlear Inner and Outer Cells	350	<i>Lundberg, C. and Ljunger, J.</i> (Stockholm, Sweden): Bacterial Adherence to Epithelial Cells in the Nasopharynx in Children	438
<i>Omata, S., Takemura, Y. and Matsura, K.</i> (Osaka, Japan): Effects of Kanamycin on the Auditory Evoked Responses During Postnatal Development of the Hearing of the Rat	359	<i>Hellquist, H., Olafsson, J., Säljö, H. and Österberg, L. M.</i> (Linköping, Sweden): Amyloidosis of the Larynx	443
<i>Russell, N. J., Fox, K. E. and Brummett, R. E.</i> (Oregon, USA): Ototoxic Effects of the Interaction between Kanamycin and Ethacrynic Acid	369	<i>Stenqvist, O. and Bagge, U.</i> (Gothenburg, Sweden): Cuff Pressure and Microvascular Occlusion in the Tracheal Mucosa	451
<i>Rybak, L. P., Greco, T. P., Jain, S. K., Morikawa, T. and Mirkin, B. L.</i> (Minneapolis, USA): Elimination Kinetics of Fursemide in Perilymph and Serum of the Chinchilla	382	<i>Aszt, R., Draxner, B. and Faick, B.</i> (Uppsala and Stockholm, Sweden): Studies of the Effect of Peroral Furosemide on the Functional Size of the Human Maxillary Osseous	455
<i>Tat, M., Paulsen, H. and Haecke, A. B.</i> (Hellerup, Denmark): Screening Tympanometry during the First Year of Life	388	<i>Bende, M. and Flisberg, K.</i> (Helsingborg, Sweden): Vasopressin for Bleeding from the Head and Neck	459
<i>Stenqvist, L. E., Salvi, R. and Wiedner, B.</i> (Umeå, Sweden): The Role of the Pars Flaccida in the Mechanics of the Middle Ear	395	<i>Nielsen, M., Albrechtsen, R., Jakobsen, N. J. and Viskfeldt, J.</i> (Copenhagen, Denmark): Carcinoma of the Parotid Gland Following Stenography with Thorotrast	462
<i>Björger-Johansson, D. and Gelfoy, R. L.</i> (San Antonio, USA): Synaptic Structures in the Type II Hair Cell in Vestibular System of the Guinea Pig	401		

Notes for contributors and subscribers

Original articles not published before are accepted in English, French or German. *Manuscripts* should be typewritten, double spaced, on one side only of the paper followed by a short summary in English and German and also if desired, in French and furnished with the author's address. Contributions from Denmark, Finland and Norway should be forwarded to one of the members of the *Editorial Board* of the respective countries others direct to the Editor Prof C.-A. Hamberger Karolinska Sjukhuset, Fack, S-104 01 Stockholm 60, Sweden.

Abstract and Summaries should consist of a single paragraph of about 100 (max. 150) words.

References in the text should be given by author and year e.g. "as stated by Brown (1953)" or "as earlier reported (Brown, 1953 Brown & Smith, 1956)" and not by figures. In the list of references, the following alphabetical system should be followed, with italics indicated by underlining (title listing: *Index Medicus*)

Brown, A. 1953 Obliterative frontal sinusitis. *Ann Otol* 62 377

— 1954 *Arthritis and Rheumatoid Conditions*. John Wiley New York.

Brown, A. & Smith, B. 1956. On the chemistry of the endolymph. *Acta Otolaryngol* (Stockh) 46 408.

Page proofs are sent to the author from the printing office and must be returned as soon as possible to Prof C. A. Hamberger Karolinska Sjukhuset, Fack, S-104 01 Stockholm 60 Sweden. Corrections must be made clearly and no extra matter added.

Acta Oto-Laryngologica covers the costs of eight normal printed pages including tables and illustrations. Additional pages and illustrations as well as tables, or coloured illustrations, must be paid for by the author and ought to be avoided as far as possible. No more than one paper by the same author can be accepted for each number.

Supplements. Manuscripts exceeding 15 printed pages are published as supplements, the full cost being paid by the author. Supplements are not subject to editorial revision. The references must be listed strictly in accordance with the style of the ordinary articles. In order to help reduce the printing expenses, authors of supplements are invited to suggest suitable full-page advertisements for inclusion, subject to the Editor's approval.

Editorial communications (incl. advertisements) should be sent to *Acta Oto-Laryngologica*, c/o Prof C. A. Hamberger, Karolinska Sjukhuset, Fack, S-104 01 Stockholm 60, Sweden.

Business communications (subscriptions, back numbers, supplements and claims) should be addressed to The Almqvist & Wiksell Periodical Company P O Box 62, S-101 20 Stockholm, Sweden.

The *subscription rate* per regular volume, including supplements published simultaneously is Sw kr 150.00 or Sw kr 300.00 per year (two volumes) payable in advance, post free. Subscriptions are only accepted per year.

Back volumes (supplements not included) will be available for Sw kr 150.00.

Supplements containing up to 50 pages Sw kr 35.00 up to 100 pages Sw kr 60.00, up to 150 pages Sw kr 80.00 up to 200 pages Sw kr 100.00, up to 300 pages Sw kr 125.00 + postage and handling.

List of supplements available on request.

CONTENTS

<i>Rask-Andersson, H.</i> (Uppsala, Sweden): The Vascular Supply of the Endolymphatic Sac	315	<i>Fischer A. J. E. M. Herten, P. L. M. and Dijkster, W.</i> (Nijmegen, The Netherlands): Electrostylography in the Laboratory Rat	41
<i>Perner, D. and Axelsson, A.</i> (Göteborg, Sweden): Methodological Aspects of Some Inner Ear Vascular Techniques	328	<i>Brix, R. and Ekmann, K.</i> (Vienna, Austria): Cochleo-Vestibular Correlations in Meniere's Disease	42
<i>Goto, F., Fujita, T., Kikuchi, Y., Kamei, M., Kamei, T. and Ishii, H.</i> (Osaka, Japan): Hyperbaric Oxygen and Sialic Ganglion Blocks for Idiopathic Sudden Hearing Loss	335	<i>Andersson, M., Eklund, P., Werner, S. and Wernell, J.</i> (Stockholm, Sweden): In Vitro Preservation of Human Pituitary Tumours in Organotypic Differentiation	43
<i>Palqvist, B.</i> (Helsinki, Finland): Long-Term Results of open Cavity and Tympanomastoid Surgery of the Chronic Ear	343	<i>Katzberg, S., Karsay, S., Erlang, T., Gärsky, E. and Sany, T.</i> (Istanbul, Turkey): Ultrastructural Findings of the Nasal Mucosa of "Osmotic" in Atrophic Rhinitis	44
<i>Nienhuys, T. G. W. and Clark, G. M.</i> (Melbourne, Australia): Critical Bands Following the Selective Destruction of Cochlear Inner and Outer Cells	350	<i>Lundberg, C. and Lönnberg, J.</i> (Stockholm, Sweden): Bacterial Adherence to Epithelial Cells in the Nasopharynx in Children	45
<i>Omata, S., Takemoto, T. and Matsura, S.</i> (Osaka, Japan): Effects of Kanamycin on the Auditory Evoked Responses During Postnatal Development of the Hearing of the Rat	359	<i>Hellqvist, H., Olsson, J., Sjöberg, H. and Öster, L. M.</i> (Linköping, Sweden): Amyloidosis of the Larynx	46
<i>Razaf, N. J., Fox, K. E. and Brummett, R. E.</i> (Oregon, USA): Ototoxic Effects of the Interaction between Kanamycin and Ethacrynic Acid	369	<i>Ramqvist, G. and Bagge, U.</i> (Göteborg, Sweden): Cell Pressure and Microvascular Occlusions in the Tracheal Mucosa	47
<i>Robert, L. P., Green, T. P., John, S. K., Mortimer, T. and Wright, R. L.</i> (Minneapolis, USA): Elution Kinetics of Ferrocene in Perilymph and Serum of the Chinchilla	382	<i>Asst, R., Drenner, B. and Falck, B.</i> (Uppsala and Stockholm, Sweden): Studies of the Effect of Peroral Furosemide on the Functional Size of the Human Middle Ears	48
<i>Tou, M., Paulsen, O. and Hansén, A. B.</i> (Hellerup, Denmark): Screening Tympanometry during the First Year of Life	388	<i>Bond, M. and Fikberg, K.</i> (Helsingborg, Sweden): Vasopressin for Bleeding from the Head and Neck	49
<i>Sjöberg, L.-E., Sjölin, B. and Whithed, B.</i> (Umeå, Sweden): The Role of the Pars Flaccida in the Mechanics of the Middle Ear	395	<i>Nielsen, M., Albrechtsen, R., Johansen, N. J. and Viskum, J.</i> (Copenhagen, Denmark): Carcinoma of the Parotid Gland Following Sialography with Thorotrast	50
<i>Björn-Andersson, D. and Geller, R. L.</i> (San Antonio, USA): Synaptic Structures in the Type II Hair Cell in Vestibular System of the Guinea Pig	401		

Notes for contributors and subscribers

Original articles not published before are accepted in English, French or German. *Manuscripts* should be typewritten, double spaced, on one side only of the paper followed by a short summary in English and German, and also if desired, in French and furnished with the author's address. Contributions from Denmark, Finland and Norway should be forwarded to one of the members of the *Editorial Board* of the respective countries others direct to the Editor Prof C.-A. Hamberger Karolinska Sjukhuset, Pack, S-104 01 Stockholm 60, Sweden.

Abstract and Summaries should consist of a single paragraph of about 100 (max. 150) words.

References in the text should be given by author and year e.g. "as stated by Brown (1953)" or "as earlier reported (Brown, 1953 Brown & Smith, 1956)" and not by figures. In the list of references, the following alphabetical system should be followed, with italics indicated by underlining (title listing: *Index Medicus*)

Brown, A. 1953 Obliterative frontal sinusitis. *Ann Otol* 62, 377

— 1954 *Arthritis and Rheumatoid Conditions* John Wiley New York.

Brown, A. & Smith, B. 1956. On the chemistry of the endolymph. *Acta Otolaryngol* (Stockh) 46, 408.

Page proofs are sent to the author from the printing office and must be returned as soon as possible to Prof C. A. Hamberger Karolinska Sjukhuset, Pack, S-104 01 Stockholm 60, Sweden. Corrections must be made clearly and no extra matter added.

Acta Oto-Laryngologica covers the costs of eight normal printed pages including tables and illustrations. Additional pages and illustrations as well as tables, or coloured illustrations, must be paid for by the author and ought to be avoided as far as possible. No more than one paper by the same author can be accepted for each number

Supplements Manuscripts exceeding 15 printed pages are published as supplements, the full cost being paid by the author. Supplements are not subject to editorial revision. The references must be listed strictly in accordance with the style of the ordinary articles. In order to help reduce the printing expenses, authors of supplements are invited to suggest suitable full-page advertisements for inclusion, subject to the Editor's approval.

Editorial communications (incl. advertisements) should be sent to *Acta Oto-Laryngologica*, c/o Prof C.-A. Hamberger Karolinska Sjukhuset, Pack, S-104 01 Stockholm 60, Sweden.

Business communications (subscriptions, back numbers, supplements and claims) should be addressed to The Almqvist & Wiksell Periodical Company P O Box 62, S-101 20 Stockholm, Sweden.

The *subscription rate* per regular volume, including supplements published simultaneously is Sw kr 150.00 or Sw kr 300.00 per year (two volumes) payable in advance, post-free. Subscriptions are only accepted per year

Back volumes (supplements not included) will be available for Sw kr 150.00.

Supplements containing up to 50 pages Sw kr 35.00, up to 100 pages Sw kr 60.00, up to 150 pages Sw kr 80.00, up to 200 pages Sw kr 100.00, up to 300 pages Sw kr 125.00 + postage and handling.

List of supplements available on request.

MORPHOLOGICAL ALTERATION OF THE STRIA VASCULARIS AFTER ADMINISTRATION OF THE DIURETIC BUMETANIDE

Peter A. Santi and Arndt J. Duvall III

From the University of Minnesota Department of Otolaryngology Medical Research East
Minneapolis Minnesota, USA

(Received October 3 1978)

Abstract Chinchillas were given either a single injection of the diuretic bumetanide (18 mg/kg body weight) or saline-sodium hydroxide and sacrificed at 10 min 1 hr and 4 hr after the injection. Slight stria edema was present at 10 min, marked edema at 1 hr and no edema 24 h after bumetanide. This edema began in the first cochlear turn at 10 min and spread to the second turn by 1 hr. Along with edema, marginal cell bulging, potential capillary constriction and the formation of marginal cell interbranchous structures occurred after bumetanide treatment.

Bumetanide is an amino benzoic acid derivative which is related to furosemide in chemical structure and is classified as a "loop inhibiting" diuretic. Bumetanide's primary renal action is inhibition of sodium and water reabsorption in the loop of Henle (Hropot & Muschawick 1975).

Brown has investigated bumetanide ototoxicity in the cat and the guinea pig by measurements of cochlear microphonics (N1) and endocochlear potentials (Brown 1974 1975 1976a b). The ototoxicity of bumetanide was found to be less than that of furosemide and Brown's data suggest that bumetanide's primary cochlear effect was depression of the endocochlear potential. Since it is generally recognized that the source of the endocochlear potential is the stria vascularis, it is this cochlear tissue that is most likely to be affected by bumetanide.

Morphological changes in the stria vascularis after other "loop inhibiting" diuretics such as ethacrynic acid and furosemide have been previously described (e.g. Quick & Duvall 1970 Bosher et al 1973 Brummett et al 1977). Alterations in stria morphology

that have been described include edema, cyst like areas of edema near Reissner's membrane, marginal cell cytoplasmic changes, intermediate cell degeneration and generalized cell shrinkage. Similar stria alterations would be expected after bumetanide; however the effect of the drug on stria morphology is not known.

Due to the potential clinical significance of bumetanide and its use as a tool to develop quantitative techniques for the assessment of stria "pathology" the present investigation on the effect of bumetanide on the chinchilla stria vascularis was conducted.

METHODS

Fifty-four chinchillas were divided into eight groups. There were three bumetanide-treated groups with sacrifice time of 10 min 1 hr and 24 hr and a non-treated normal control group each containing 7 animals. The bumetanide control groups containing 13 4 and 5 animals per group received a saline-sodium hydroxide injection and were sacrificed at 10 min 1 hr and 24 h. In addition, 4 animals sacrificed 1 hr after bumetanide and 7 sacrificed 1 hr after saline-sodium hydroxide treatment, were used for examination of the stria surface. The animals were anesthetized with 60 mg/kg/body weight sodium pentobarbital (Diabotal) and received a single intravenous injection of bumetanide or saline-sodium hydroxide. To dissolve bumetanide, the powder was placed in 0.2 ml/kg/body weight 1 N so-

Original articles not published before are accepted in English, French or German. *Manuscripts* should be typewritten, double spaced, on one side only of the paper followed by a short summary in English and German, and also if desired, in French and furnished with the author's address. Contributions from Denmark, Finland and Norway should be forwarded to one of the members of the *Editorial Board* of the respective countries others direct to the Editor Prof. C. A. Hamberger Karolinska Sjukhuset, Fack, S-104 01 Stockholm 60 Sweden.

Abstract and Summaries should consist of a single paragraph of about 100 (max. 150) words.

References in the text should be given by author and year e.g. "as stated by Brown (1953)" or "as earlier reported (Brown, 1953 Brown & Smith, 1956)" and not by figure. In the list of references, the following alphabetical system should be followed, with italics indicated by underlining (title listing: *Index Medicus*)

Brown, A. 1953 Obliterative frontal sinusitis. *Ann Otol* 62, 377

— 1954 *Arthritis and Rheumatoid Conditions* John Wiley New York.

Brown, A. & Smith, B. 1956. On the chemistry of the endolymph. *Acta Otolaryngol* (Stockh) 46, 408

Page proofs are sent to the author from the printing office and must be returned as soon as possible to Prof. C.-A. Hamberger Karolinska Sjukhuset, Fack, S-104 01 Stockholm 60, Sweden. Corrections must be made clearly and no extra matter added.

Acta Oto-Laryngologica covers the costs of eight normal printed pages including tables and illustrations. Additional pages and illustrations as well as tables, or coloured illustrations, must be paid for by the author and ought to be avoided as far as possible. No more than one paper by the same author can be accepted for each number.

Supplements. Manuscripts exceeding 15 printed pages are published as supplements, the full cost being paid by the author. Supplements are not subject to editorial revision. The references must be listed strictly in accordance with the style of the ordinary articles. In order to help reduce the printing expenses, authors of supplements are invited to suggest suitable full-page advertisements for inclusion, subject to the Editor's approval.

Editorial communications (incl. advertisements) should be sent to *Acta Oto-Laryngologica*, c/o Prof. C. A. Hamberger Karolinska Sjukhuset, Fack, S-104 01 Stockholm 60, Sweden.

Business communications (subscriptions, back numbers, supplements and claims) should be addressed to The Almqvist & Wiksell Periodical Company P O Box 62, S-101 20 Stockholm, Sweden.

The *subscription rate* per regular volume, including supplements published simultaneously is Sw kr 150.00 or Sw kr 300.00 per year (two volumes) payable in advance, post-free. Subscriptions are only accepted per year.

Back volumes (supplements not included) will be available for Sw kr 150.00.

Supplements containing up to 50 pages Sw kr 35.00 up to 100 pages Sw kr 60.00, up to 150 pages Sw kr 80.00, up to 200 pages Sw kr 100.00, up to 300 pages Sw kr 125.00 + postage and handling.

List of supplements available on request.



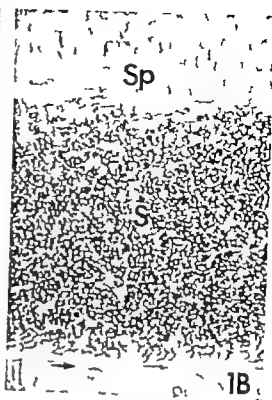

dium hydroxide and then added to 0.7 ml of saline. The solution was injected over a period of 15 sec into the right jugular vein.

After the specified time period the animals were decapitated and the cochleae were quickly (less than 2 min) removed from the animal and perfused through the round and oval windows with either 1–2% glutaraldehyde or 2% osmium tetroxide in phosphate buffer at pH 7.3 for light and electron microscopy.

For surface examination of the stria glutaraldehyde fixed cochleae were decalcified for 5 days with 5% EDTA. After decalcification the cochleae were cut mid modiolar and the complete stria in half turn segments were removed and mounted on slides in glycerol.

For light microscopy Epon-embedded whole scala media cross sections of each of the three cochlear turns were cut at 1 μ m thickness and stained with toluidine blue. Three measurements of stria thickness (the distance from the apex of the marginal cells to the base of the basal cells) were obtained along the stria's width (which extends from the attachment of Reissner's membrane to the spiral prominence). These thickness measurements were made with an eyepiece micrometer at intervals of 1.7 μ m at a light microscope magnification of $\times 600$. Approximately the same quadrant from each of the three cochlear turns was measured to give a mean stria thickness for each turn of every cochlea. The turn means were pooled within each group.

For electron microscopy the Epon-embedded blocks were sectioned at 60 nm, placed on grids and stained with uranyl acetate and lead citrate. The grids were examined and photographed in either a Zeiss 10 or a JEOL 100S transmission electron microscope.

RESULTS

Light microscope observations

The most striking morphological change in the stria vascularis after bumetanide was edema. Observations from 1 μ m cross sections of the

stria revealed slight edema at 10 min, marked edema at 1 hr and no edema 24 hr after bumetanide administration. Fluid accumulation within the stria increased its overall thickness and was used as a quantitative measure of stria pathology. It was found that some bumetanide-treated animals were more severely affected than others; however, no consistent morphological changes were observed in control animals.

Surface preparations of the stria vascularis were obtained from normal, 1 hr bumetanide and 1 hr control chinchillas. In normal and 1 hr control animals the endolymphatic surface of the stria was smooth and undifferentiated. Stria capillaries and pigment could be observed but marginal cell borders were indistinct (Fig. 1A). In contrast, surface preparations of 1 hr bumetanide treated strias revealed diffusely distributed edema which appeared more severe in the basal rather than apical turns. The edematous regions of the stria could be recognized due to bulging of the marginal cells into the endolymphatic space (Fig. 1B). In addition, stria capillaries (1 hr after bumetanide) appeared to have narrowed lumens containing fewer erythrocytes than capillaries in 1 hr control and normal animals.

Cross sections through some of the strias in the 1 hr bumetanide animals revealed increased

Fig. 1A A light photomicrograph of an unstained surface preparation of the stria vascularis in a 1 hr control (saline-sodium hydroxide) injected animal. The arrow indicates the attachment of Reissner's membrane. SP, Spiral prominence. S, stria vascularis. The endolymphatic surface of the stria appears smooth and undifferentiated and marginal cell borders were not clearly defined. $\times 700$.
Fig. 1B A light photomicrograph of an unstained surface preparation of the stria 1 hr after bumetanide administration. Note the attachment of Reissner's membrane (arrow), the spiral prominence (SP) and the edematous state of the stria (S) with bulging of the marginal cells into the scala media. $\times 700$.
Fig. 2 A cross section of a toluidine blue stained 1 μ m Epon section of the stria in a 1 hr bumetanide animal. Note the spiral ligament (SL) and the cystic area (C) of increased stria edema near Reissner's membrane (arrow). $\times 1700$.

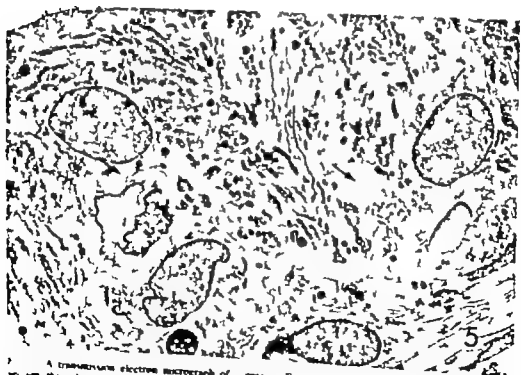

Fig. 4. A transmission electron micrograph of a cross section through the stria vascularis in a control animal. The stria microplasm appears normal. The marginal cell (M), the endothelial surface, intermediate cell (I), and basal cell (B) are present, and stria capillaries (C) are filled with erythrocytes. $\times 4000$.

Fig. 5. Ten minutes after busulfan administration the stria is slightly edematous. Expanded intercellular spaces (arrows) most commonly occur near capillaries and intermediate cells. $\times 4000$.

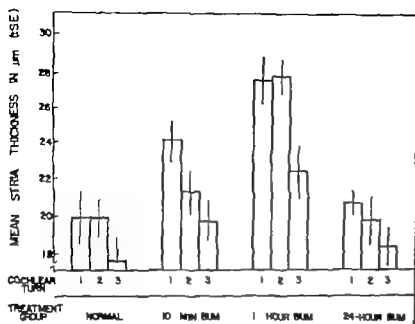

Fig 3 Mean stria thickness (\pm S.E.) measurements are plotted for each treatment and the three cochlear turns. After bumetanide stria edema begins at 10 min in the first turn and spreads to include the second turn at 1 hr. After 24 hrs stria thickness has returned to normal in all cochlear turns.

edema near the attachment of Reissner's membrane (Fig. 2). These regions were approximately twice as thick as adjacent areas of the stria and usually involved only the upper 20% (near Reissner's membrane) of the stria's width.

Measurements of mean stria thickness were obtained from the $1\ \mu\text{m}$ cross sections of osmium fixed tissues. The results of these measurements for the three cochlear turns of each of the four groups (normal, 10 min, 1 hr and 24 hr bumetanide) are shown in Fig. 3. Statistical tests (analyses of variance and subsequent *t*-tests with significance levels corrected for multiple comparisons) were conducted on the quantitative data. There were no significant differences between normal and control animals; thus only normals were compared with bumetanide groups with respect to sacrifice time and cochlear turn. A statistically significant difference was found between sacrifice time and cochlear turn ($p < 0.01$); however, there was no significant statistical interaction between these factors. The only significant differences among turns were between turns 1 and 3 in the 1 hr bumetanide group ($p < 0.002$) and between 1 and 3 in the 10 min bumetanide group ($p < 0.001$). The only significant differences among treatment groups were between

the normals and 1 hr group ($p < 0.001$) and 1 hr and 24 hr ($p < 0.001$) bumetanide animals.

Transmission electron microscope observations

Normal chinchilla stria morphology in a 1 hr control animal is shown in Fig. 4. The marginal cells form a relatively flat endolymphatic surface. Lightly stained intermediate cells and two layers of basal cells are also present. Stria capillaries appeared normal in size and were usually packed with erythrocytes.

Ten minutes after bumetanide administration only slight edema was present within the stria (Fig. 5). These fluid-filled intercellular spaces commonly occurred between stria capillaries, marginal and intermediate cells. No consistent organelle changes were found in the stria cells 10 min after bumetanide. The surface of the stria showed some slight bulging of the marginal cells into the endolymphatic space. Stria capillaries did not show any consistent changes 10 min after bumetanide.

One hour following bumetanide, large areas of intercellular spacing (edema) were evident among stria cells and capillaries (Fig. 6). For the most part these spaces were electron-lucent, but some sparsely distributed flocculent material could be observed near the cell



Fig. 4 A transmission electron micrograph of a cross-section through the stria in a control animal. Stria morphology appears normal: the marginal cells (M) have a flat rocky epithelial surface; intermediate (I) and basal (B) cells are present and stria apillae (A) are filled with erythrocytes. $\times 4700$.

Fig. 5 Ten minutes after bumetanide administration the stria is slightly edematous. Expanded intercellular space (arrows) most commonly occur near capillaries and inter-mediate cells. $\times 4900$.

membranes. The endolymphatic surface of the stria was no longer smooth but scalloped due to bulging of the marginal cells into the endolymphatic space. The marginal cells were separated by the edematous fluid up to their apical tight junctions which appeared strained (Fig. 7) but apparently intact. Marginal cell processes were elongated but retained their orientation towards the basal cell layer.

An unusual structure was observed in the infranuclear zone of the marginal cells in the 1 hr bumetanide animals. However these structures were also observed less frequently in the 10 min and 24 hr bumetanide treated animals in controls and even in apparently normal animals. The structures consist of a discrete somewhat spherically shaped network of plasmalemma infoldings or vesicles and tubules of the marginal cell (Fig. 8A, B, C). In glutaraldehyde fixed strias plasmalemma infoldings were clearly evident with some infoldings having communication with the intercellular space (Fig. 8B). In general these structures appeared more frequently and were more complex in the 1 hr than in the 10 min bumetanide animals. In glutaraldehyde fixed strias showing slight or no edema the space between the plasmalemma infoldings maintained an approximately normal intercellular distance of 10–20 nm. In animals with marked edema this intermembranous space was larger and more variable. In stria tissue fixed only with osmium tetroxide the plasmalemma infoldings were less clearly defined and this structure appeared to be primarily composed of electron lucent tubules and vesicles or vesicotubules (Fig. 8C).

One hour after bumetanide the intermediate cells appeared to have fewer processes (Fig. 6) but none were found that could be classified as degenerating. Nevertheless some broken intermediate and basal cell plasma membranes were observed in strias with marked edema. When compared with controls and normals some stria capillaries appeared constricted 1 hr after bumetanide with their endothelial nuclei having a crenated appearance. Capillary

lumina were narrower and not packed with erythrocytes as was commonly observed in normal and control animals. In addition some endothelial cells showed mitochondrial cristae damage and protrusions of the endothelial cell cytoplasm into the vessel lumen (Fig. 8D). Stria basal cells were the most stable cell type after bumetanide treatment as no consistent morphological changes in basal cell morphology were observed other than occasional broken plasmalemma membranes. The tight junctions of the basal cells appeared unaffected after bumetanide.

Twenty four hours after bumetanide administration no stria edema was present though stria morphology was not completely normal. The differentiation between stria cell processes was less distinct as the cytoplasm of the marginal cells was less osmophilic and appeared coarse (Fig. 9). Stria capillaries appeared to have returned to normal as they were packed with erythrocytes and did not appear constricted.

DISCUSSION

Surface examination of the stria vasculature 1 hr after bumetanide treatment revealed diffusely distributed edema which appeared more severe in the basal portion of the cochlea. Stria edema was characterized by increased stria thickness and bulging of the marginal cells into the endolymphatic space. Using edematous changes in stria thickness as a quantitative indicator of pathology it was shown that

Fig. 6 One hour after bumetanide administration the endolymphatic surface of the stria is scalloped due to bulging of the marginal cells. Stria edema is pronounced and marginal cell membrane structures (x) are found in the infranuclear zone of some marginal cells. The intermediate cells appear to have fewer processes but the basal cells are relatively unaffected after bumetanide. $\times 3900$. *Fig. 7* One hour after bumetanide the marginal cells appear to be compressed along their latero-basal borders and bulge into the scala media. Their apical cell junctions are strained but apparently intact (arrow). A marginal cell membranous structure (x) is also present. $\times 7800$.



membranes. The endolymphatic surface of the stria was no longer smooth but scalloped due to bulging of the marginal cells into the endolymphatic space. The marginal cells were separated by the edematous fluid up to their apical tight junctions which appeared strained (Fig. 7) but apparently intact. Marginal cell processes were elongated but retained their orientation towards the basal cell layer.

An unusual structure was observed in the infranuclear zone of the marginal cells in the 1 hr bumetanide animals. However these structures were also observed less frequently in the 10 min and 24 hr bumetanide treated animals in controls and even in apparently normal animals. The structures consist of a discrete somewhat spherically shaped network of plasmalemma infoldings or vesicles and tubules of the marginal cell (Fig. 8A, B, C). In glutaraldehyde fixed striae, plasmalemma infoldings were clearly evident with some infoldings having communication with the intercellular space (Fig. 8B). In general these structures appeared more frequently and were more complex in the 1 hr than in the 10 min bumetanide animals. In glutaraldehyde fixed striae showing slight or no edema the space between the plasmalemma infoldings maintained an approximately normal intercellular distance of 10–20 nm. In animals with marked edema this intermembranous space was larger and more variable. In stria tissue fixed only with osmium tetroxide the plasmalemma infoldings were less clearly defined and this structure appeared to be primarily composed of electron-lucent tubules and vesicles or vesicotubules (Fig. 8C).

One hour after bumetanide the intermediate cells appeared to have fewer processes (Fig. 6) but none were found that could be classified as degenerating. Nevertheless some broken intermediate and basal cell plasma membranes were observed in striae with marked edema. When compared with controls and normals some stria capillaries appeared constricted 1 hr after bumetanide with their endothelial nuclei having a crenated appearance. Capillary

lumina were narrower and not packed with erythrocytes as was commonly observed in normal and control animals. In addition some endothelial cells showed mitochondrial cristae damage and protrusions of the endothelial cell cytoplasm into the vessel lumen (Fig. 8D). Stria basal cells were the most stable cell type after bumetanide treatment as no consistent morphological changes in basal cell morphology were observed other than occasional broken plasmalemma membranes. The tight junctions of the basal cells appeared unaffected after bumetanide.

Twenty four hours after bumetanide administration no stria edema was present though stria morphology was not completely normal. The differentiation between stria cell processes was less distinct as the cytoplasm of the marginal cells was less osmophilic and appeared coarse (Fig. 9). Stria capillaries appeared to have returned to normal as they were packed with erythrocytes and did not appear constricted.

DISCUSSION

Surface examination of the stria vasculature 1 hr after bumetanide treatment revealed diffusely distributed edema which appeared more severe in the basal portion of the cochlea. Stria edema was characterized by increased stria thickness and bulging of the marginal cells into the endolymphatic space. Using edematous changes in stria thickness as a quantitative indicator of pathology it was shown that

Fig. 6 One hour after bumetanide administration the endolymphatic surface of the stria is scalloped due to bulging of the marginal cells. Stria edema is pronounced and marginal cell membrane structures (x) are found in the infranuclear zone of some marginal cells. The intermediate cells appear to have fewer processes but the basal cells are relatively unaffected after bumetanide. $\times 3900$.
Fig. 7 One hour after bumetanide the marginal cells appear to be compressed along their latero-basal borders and bulge into the scala media. Their apical cell junctions are strained but apparently intact (arrow). A marginal cell membranous structure (x) is also present. $\times 7800$.



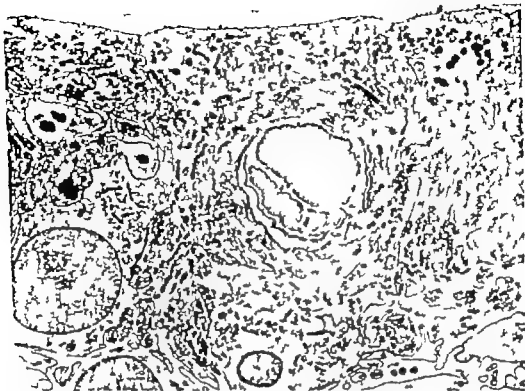

Fig. 9 The stria 4 hrs after bumetanide treatment. Stria capillaries are filled with erythrocytes and appear relatively normal. Marginal cell cytoplasm was less osmiophilic and appeared coarse. $\times 4300$

ively normal. Marginal cell cytoplasm was less osmiophilic and appeared coarse. $\times 4300$

(1) there were no statistically significant differences in stria thickness between normal (untreated) chinchillas and the control (saline-sodium hydroxide treated) animals at any sacrifice time (2) among the treatment conditions there were significant differences between normal and 1 hr and between 1 hr and 4 hr bumetanide treated animals and (3) stria thickness was greater in the basal rather than apical portion of the cochlea at 10 min and 1 hr after bumetanide.

Most previous investigators have reported that the basal rather than apical portion of the cochlea is more severely affected by ethacrynic acid. However, it is not clear from their data whether the cochlear base is more susceptible to the diuretic or whether the effect of the diuretic begins in the base of the cochlea and travels to the apex. By measuring edema in the three cochlear turns at different

sacrifice times the present results indicate that bumetanide's effect begins in the 1st turn at 10 min and extends to the 2nd and 3rd turns by 1 hr.

At 10 min after bumetanide treatment edema most commonly occurred around blood vessels and intermediate cells. This observation suggests that the edematous fluid may initially arise from the stria capillaries. At 1 hr after bumetanide treatment, when edema was greatest, stria capillaries appeared constricted and marginal cells bulged into the endolymphatic space. Thus, constricted capillaries and marginal cell bulging may be the passive result of increased hydrostatic pressure within the stria compartment. It should be noted that vessel contents (erythrocytes) and diameter appear to be related to the fixation method. When perilymphatic perfusion of the fixative is performed after decapitation, normal stria capil-

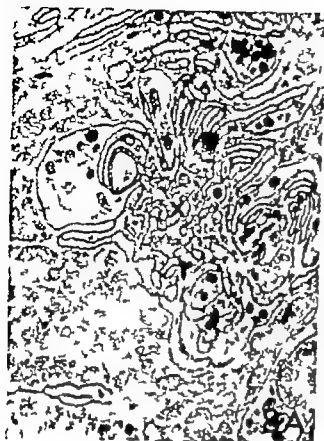

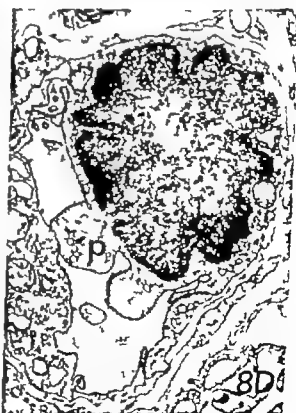

Fig 8A A marginal cell membranous structure (X) showing membranous infoldings of the marginal cell in a 10 mm bumetanide animal $\times 13\,400$

Fig 8B Marginal cell membranous infoldings showing communication with the intercellular space (arrow) in a glutaraldehyde-fixed stria 1 hr after bumetanide $\times 16\,000$

Fig 8C Marginal cell membranous structure showing vesicotubule (V) formation in an osmium-fixed stria 1 hr after bumetanide $\times 15\,200$

Fig 8D A constricted stria capillary showing endothelial protrusions (P) into the vessel lumen and mitochondria with cristae damage $\times 14\,600$

cellular metabolism—the formation of a discrete membranous structure in the intranuclear zone of the marginal cell. When osmium tetroxide fixation is used the structure appears to be primarily composed of vesicotubules which is probably due to fixation artifact. After glutaraldehyde fixation the structure appears as plasmalemma infoldings of the marginal cell some of which communicate with the intercellular space. Among the bumetanide treated animals this membranous structure occurred most frequently and with a more complex morphology in animals sacrificed 1 hr after bumetanide. We have observed this structure in other bumetanide treatment groups after acoustic trauma, in animals rendered experimentally diabetic and in bumetanide control and apparently normal animals. The morphology of this structure suggests that its function is related to fluid transport. Numerous other examples of cells with similar morphological specialization for transport of fluids have been described (for a review see Berndt & Oschman 1977). These fluid transporting cells have been reported to change morphology with different fixatives (Sedar 1962; Lillibridge 1968) and with changes in metabolic states. Both elaboration of the internal tubular structure or increased infolding and intercellular spacing has been described after these cells have been induced to increased fluid transport (Kessel & Beatty 1962; Shirai & Ueda, 1970; Kaye et al. 1966; Torney & Diamond 1967).

It has been suggested that stria marginal cells are the primary site for fluid transport and production of the positive endocochlear potential. Their morphology is similar to other fluid transporting cells and it seems likely that these plasmalemma infoldings found in chinchillas, are not degenerative but represent increased marginal cell fluid transport which may be related to the diuretic treatment.

ACKNOWLEDGEMENTS

This research was supported by NINCDS grants NS12125 and NS04615. The authors would like to thank

Dr W. E. Scott of Hoffmann-La Roche of Nutley, N.J. for supplying the bumetanide, Ms Pat Schachern for her excellent technical assistance and Dr Marilyn Carroll for her critical review of the manuscript and drawing of the graph.

ZUSAMMENFASSUNG

Chinchillas erhielten entweder eine einmalige Injektion von dem Diuretikum Bumetanide (18 mg/kg Körpergewicht) oder ein gleiches Volumen physiologische Kochsalzlösung. Die Tiere wurden getötet 10 min, wie 1 h und 24 h nach der Injektion. In den Bumetanide Tieren wurde leichtes Ödem in Stria, schwereres Ödem nach 1 h und kein Ödem nach 24 h gefunden. Das Ödem begann nach 10 min in der ersten Schneckenumwindung und erreichte die zweite Schneckenumwindung in der ersten Stunde. Zusätzlich zum Ödem wurden nach der Bumetanide Verabreichung Marginalzell-Querfalten als Bildung von Membranstrukturen und Andeutung von Kapillarkonstriktion beobachtet.

REFERENCES

- Berndt, M. J. & Oeschman, J. L. 1972. *Transporting Epithelia*. Academic Press, New York.
- Bosher, S. K., Smith, C. & Warren, R. L. 1973. The effects of ethacrynic acid upon the cochlear endolymph and stria vascularis. *Acta Otolaryngol* (Stockh) 75: 184.
- Brown, R. D. 1974. Otolotoxicity of the new loop diuretic, bumetanide, in cats. *J Int Res Commun* 2: 1525.
- 1975. Cochlear N depression produced by the new loop diuretic, bumetanide, in cats. *Neuropharmacology* 14: 547.
- 1976(a). Changes in cochlear microphonics (CM) and N of the guinea pig produced by intravenous bumetanide (BUM). *Pharmacology* 18: 183.
- 1976(b). Effect of bumetanide on the positive endocochlear dc potential of the cat. *Toxicol Appl Pharmacol* 38: 137.
- Brownell, R., Smith, C. A., Ueno, Y., Cameron, S. & Richter, R. 1977. The delayed effects of ethacrynic acid on the stria vascularis of the guinea pig. *Acta Otolaryngol* (Stockh) 83: 98.
- Hawkins, J. E., Johnson, L. O. & Preston, R. E. 1972. Cochlear microvasculature in normal and damaged stria. *Laryngoscope* 82: 1091.
- Hirayama, R. & Rodríguez Echandía, E. L. 1966. The fine structure of the stria vascularis of the cat inner ear. *Am J Anat* 116(2), 631.
- Hropot, M. & Muzichewsky, R. 1975. Microperfusion studies on diuretic action of the so-called 'high ceiling' diuretics. *Scand Int Cong Pharmacol Helsinki, Finland, July 20-25 Abstracts* p. 305.
- Kaye, G. I., Wheeler, H. O., Whitlock, R. T. & Lane, N. 1966. Fluid transport in the rabbit gallbladder. A combined physiological and electron microscopic study. *J Cell Biol* 30: 237.
- Kessel, R. G. & Beatty, H. W. 1962. Electron microscope studies on the gill filaments of *Fundulus heteroclitus*.

laries are usually filled with erythrocytes while 1 hr after bumetanide treatment stria capillaries appear constricted. When perilymphatic perfusion of the fixation is performed *in vivo* normal stria capillaries do not appear to fill with erythrocytes nor does it seem that stria capillaries are constricted 1 hr after bumetanide treatment. Further quantitative examination of stria capillaries are necessary to resolve this discrepancy. An additional finding which may be related to the vascular supply to the stria was the cyst like region of increased stria edema near Reissner's membrane. Similar cyst like areas of edema in the same region have also been reported in the cat after ethacrynic acid treatment (Silverstein & Yules 1971; Silverstein & Begin 1974). In the guinea pig (Hawkins et al 1972) and chinchilla branches of the radiating arterioles enter the stria near the attachment of Reissner's membrane. These vessels are the first to enter the stria and presumably contain the highest concentration of bumetanide and thus may be responsible for the localized increase in edema. We are currently attempting to describe quantitatively any potential changes in vascular permeability or capillary diameter after bumetanide treatment in order to resolve this point. Nevertheless there are at least three other potential sources for the edematous fluid: intercellular, perilymph and endolymph.

Brummett et al (1977) and Matz (1976) have described stria cell shrinkage after ethacrynic acid. Brummett et al have postulated that movement of intracellular fluids (containing ions) into the interstitial space contributes to edema formation. After ethacrynic acid or bumetanide stria cytoarchitecture drastically changes: large edematous spaces predominate, the marginal cells bulge at their apex and elongate at their base and the intermediate cells appear to have fewer processes. However without quantitative data it is difficult due to the drastic change in stria morphology to determine whether any stria cell volume changes have occurred and contributed to the formation of stria edema. We are presently

investigating any potential stria cell volume changes after bumetanide treatment using morphometric and stereological techniques.

Basal cells appeared to be relatively unaffected after bumetanide and other diuretics. Basal cells usually form several cell layers which are tightly joined by intercellular junctions (Reale et al 1975). These junctions seal the compartment of the stria from the perilymph of the spiral ligament. Since the junctions are extensive and appear to remain intact after diuretic treatment, it is unlikely that perilymph could enter the stria from the spiral ligament and contribute to the edematous swelling.

One hour after administration of bumetanide marked stria edema was present. The marginal cells bulged into the endolymphatic space and their apical junctions were strained but apparently intact. In the guinea pig Brummett et al (1977) have also reported time dependent marginal cell bulging after ethacrynic acid. Rawlins et al (1975) have reported widening of kidney tubule cell tight junctions after perfusing the tubule lumen with mannitol. At present it is not known whether bumetanide or any other diuretic is capable of widening marginal cell tight junctions and thus providing a paracellular route of fluid transport between the stria and the scala media.

Basal infoldings of the stria marginal cells have been described on the electron microscopic level in the human and several animal species. These membranous folds form numerous basal cell processes (packed with mitochondria) which apparently serve to increase the surface area of the cell. This description also applies to the chinchilla marginal cell as well. Rodríguez Echandía & Burgos (1965) and Hinojosa & Rodríguez-Echandía (1966) have noted that similar morphological specializations commonly occur in other cell types that are engaged in active fluid transport: e.g. renal tubule cells, nasal salt, rectal salt and salivary gland cells.

In the chinchilla we have observed under certain circumstances—presumably related to

PHYSIOLOGICAL ACTIVATION OF THE STAPEDIUS MUSCLE IN *GALLUS GALLUS*

S. A. Counter and E. Borg

From the Department of Physiology II, Karolinska Institute, Stockholm, Sweden

(Received June 12, 1978)

Abstract: The function of the avian middle ear muscle was investigated in the chicken *Gallus gallus* (domesticus). The avian species offers excellent conditions for study of middle ear muscle function since it possesses a single middle ear muscle, the stapedius, which is located extracranially. Electromyograms (EMG), measurements of impedance change, and volume change in the middle ear cavity were used to assess the muscle activity. The results showed that the middle ear muscle of *Gallus* does not exhibit an acoustic reflex. However, the stapedius is regularly activated during the animal's own vocalization. Measurements of the EMG and volume change showed the stapedial activity to increase systematically with increases in the vocal sound level. The use of volume change as a measure of stapedius function was found to be highly variable in the present experiments in that it allows for assessments of the magnitude of the stapedius contraction without altering the intact physiological state of the middle ear and is insensitive to the ambient noise and vocal sounds, that besuper the impedance technique.

The middle ear of Aves has received little experimental attention in comparison with Mammals. It differs from that of mammals in several significant respects. (a) The avian middle ear has a large, circular, convex tympanic membrane which bulges outward at the point where it attaches the ossicle. (b) It has a single, plunger-shaped ossicle, the columella, which is connected to a small cartilaginous extra-columella. (c) It also has an intracranial communication via a continuous air-filled space (Wada, 1974) and (d) the ear of birds has a single middle ear muscle, the stapedius, which is situated mainly outside the middle ear cavity and is innervated by a branch of the facial nerve (Smith, 1904; Pohlmán, 1971). The avian middle ear is thus largely simpler than the mammalian middle ear. Furthermore, the location of the stapedius muscle outside of the

middle ear cavity allows for physiological studies under intact middle ear conditions. Information regarding the physiology of the stapedius of Aves is however very sparse and partly contradictory.

Wada (1924) examined the function of the stapedius in pigeons during acoustic stimulation but failed to demonstrate any acoustic reflex activity. Golubeva (1977) on the other hand found regular acoustic reflexes in owls. Oecklinghaus & Schwartzkopff (1975) found that electrical stimulation of the stapedius of starlings caused an attenuation of pure tone cochlear microphonics. However, there appears to be no information regarding the muscle's function during vocalization.

In the present study several experiments were performed on the chicken *Gallus gallus* in order to answer certain basic questions about the physiology of the avian stapedius: (a) whether there is an acoustic reflex activation of the stapedius; (b) whether the stapedius is activated during vocalization. *Gallus* was considered a suitable preparation for these studies because of its capacity for middle (tonic) frequency hearing and spontaneous vocalization and its availability, size and growth control.

METHODS

The experiments were performed in 12 chickens 1-17 weeks old. Surgical preparations were performed under Nembutal anesthesia (60 mg/kg body weight). All measurements were made after at least 1 hour, which is ade-

- clitus from sea water and fresh water with special reference to the ultrastructural organization of the chloride cell" *J Ultrastruct Res* 6: 77
- Lillibridge C. H. 1968 Electron microscopic measurements of the thickness of various membranes in oxyntic cells from frog stomachs *J Ultrastruct Res* 23: 243
- Matz, G. J. 1976 The ototoxic effects of ethacrynic acid in man and animals *Laryngoscope* 86: 1065
- Quick, C. A. & Duvall A. J. III 1970 Early changes in the cochlear duct from ethacrynic acid: an electron microscopic evaluation. *Laryngoscope* 80: 954
- Rawlins F. A., González, E., Pérez-González, M. & Wittenbury G. 1975 Effect of transtubular osmotic gradients on the paracellular pathway in toad kidney proximal tubule: electron microscopic observations. *Pflügers Arch* 353(4): 287
- Reale E., Luciano L., Franke K., Pannese E., Wernbter G. & Iurato S. 1975 Intercellular junction in the vascular stria and spiral ligament *J Ultrastruct Res* 53: 284
- Rodríguez Echandía, E. L. & Burgos M. H. 1965 The fine structure of the stria vascularis of the guinea pig inner ear *Z Zellforsch* 67: 600
- Sedar A. W. 1964. Electron microscopy of the oxyntic cell in the gastric glands of the bullfrog *Rana catesbeiana*. III. Permanganate fixation of the endoplasmic reticulum *J Cell Biol* 14: 152.
- Silverstein H. & Yules, R. B. 1971 The effect of diuretics on cochlear potential and inner ear fluid *Laryngoscope* 81: 873
- Silverstein H. & Beggs R. 1974 Ethacrynic acid—as reversible ototoxicity *Laryngoscope* 84: 976
- Shima N. & Ueda, S. 1970 Development and degeneration of the chloride cell during seawater and freshwater adaptation of the Japanese eel, *Anguilla japonica* *Z Zellforsch* 103: 247
- Torney J. McD. & Diamond J. M. 1967 The ultrastructural route of fluid transport in the rabbit gallbladder *J Gen Physiol* 50: 2031

Peter A. Santi Ph.D.
Univ. of Minnesota
Medical Research East
2630 University Ave S.E.
Minneapolis
MN 55414
USA

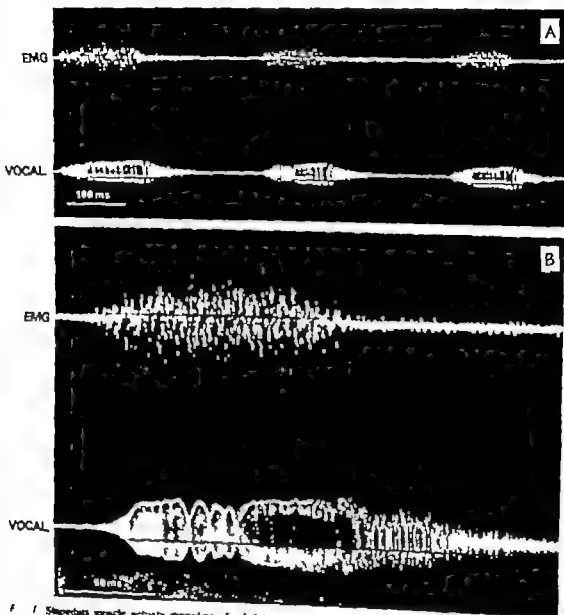

Fig. 1 Stapedius muscle activity recording of lightly anesthetized chicken during chirping. Upper trace: Electromyogram obtained with bipolar stainless steel electrode. Lower trace: vocal sound recorded 20 cm in front of the animal. A: slow time base. B: rapid time base.

served at higher levels were always associated with head movements.

B. Stapedius activity during the animal's own vocalization

The impedance changes could not be used as a measure of stapedius muscle activity during vocalization since the chirp sound itself dis-

torted the probe signal. However, we obtained regular evidence of stapedius muscle activity both as EMG and volume changes during vocalization. In addition, eardrum movements and movements of the stapedius muscle belly could be observed under the dissecting microscope during vocalization.

Fig. 1 shows EMG recordings obtained by

quate time for recovery of middle ear reflex function (Borg & Møller 1975). After the recovery period the animals moved and chirped spontaneously.

The activity of the stapedius muscle was assessed in three ways. Firstly, acoustic impedance change was recorded in both ears simultaneously with a technique developed by Møller (1961). In three of the experiments the outer ear canal was removed and a tube glued directly to the outer rim of the tympanic membrane. In four other experiments the rubber tube was inserted into the intact ear canal close to the ear drum and sealed with tissue glue. The impedance change was measured at 800 Hz with a tone level of 71 or 77 dB SPL (sound pressure level re 20 μ Pa).

Secondly, electromyograms (EMG) were obtained from the stapedius by a bipolar platinum electrode (0.1 mm \varnothing) or a bipolar stainless steel electrode isolated except at the tip. The bio-electric signals were amplified (Grass 7P3 amplifier), filtered (80–8000 Hz) and recorded on a Grass pen writer (79D) and on a Revox 35A magnetic tape recorder for later processing.

Thirdly, the volume changes in the middle ear cavity were measured by a 12-gauge cannula which was glued to a hole drilled in the temporal bone near the dorsal rim of the tympanic ring. Volume changes in the whole middle ear system were measured by a Grass PT5A volumetric pressure transducer. This device measures volume changes without introducing significant pressure changes into the system. Dynamic pressure changes as small as 0.002 mm Hg may be observed with this transducer. Volume changes were recorded on a Grass 79D system and a Tandberg FM magnetic tape-recorder.

The volume measurement technique was adapted for the present study because, like the impedance method, it allows physiological examination of stapedius muscle function without modifying the muscle or the middle ear as is necessary in conventional strain gauge measurements.

The sound stimulus was delivered ipsilaterally or contralaterally to the impedance measuring device by a procedure described by Møller (1961). The following acoustic stimuli were used: (a) pure tones at 2000 Hz up to 128 dB SPL, (b) 1/1 or 1/3 octave noise centered at 2000 Hz, (c) wide band noise. EMG measurements were also made during natural stimulation such as human vocalization, handclapping and chirping of other chickens in the sound field.

The birds vocalized often and spontaneously a few hours after the initiation of the experiment. In other instances vocalization was induced by light mechanical pressure on the chest. Animal vocalizations were measured at about 20 cm from the bird's beak by a $\frac{1}{2}$ -inch microphone (Brüel & Kjær 4133) and a Brüel & Kjær model 2607 sound level meter.

RESULTS

A. Acoustic reflexes

In none of the 7 birds tested were we able to induce a consistent EMG volume change or impedance change by pure tones, narrow band or broad-band noise, handclaps, human vocal sounds or chirps by other chickens. There were two exceptions to this rule. Firstly, in response to acoustic stimulation the preparation often started to vocalize, especially when other on-experimental chickens in the immediate laboratory area were emitting characteristic distress chirps. During this type of chirping response (which was apparently evoked reflexively by chirps from other animals) the stapedius muscle was activated.

Secondly, above about 115 dB SPL noise and in some cases also pure tones elicited general jerks of the head and corresponding impedance changes. However, it is believed that these impedance changes were due to the movement of the impedance device in relation to the animal's head rather than to stapedius muscle contractions. At stimulus levels up to about 110 dB SPL there were no impedance changes and those impedance changes ob-

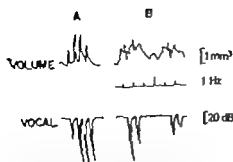

Fig. 3. Time course of volume change in the middle ear during chirping with both stapedius muscles intact (A) and after cutting them bilaterally (B).

graph seventy data points were averaged at 10 dB intervals from the lowest to the highest sound pressure levels on a single animal. This figure shows that the stapedius muscle is active at all levels of vocalization and it increases systematically as the chirp level increases.

Thus the volume of the middle ear cavity like the integrated EMG was found to change regularly during chirping (Fig. 2). In the intact animal with both stapedius muscles active the volume of the middle ear cavity increased 1–1.5 mm³ during chirping. Under the operating microscope the ear drum was observed to move in synchrony with stapedius movements and corresponding volume changes. It is important to note that the volume change was essentially equal in both ipsilateral and contralateral middle ears even when one stapedius was blocked or destroyed. This demonstrates that there is a direct pressure communication between the two middle ear cavities.

In order to determine whether the observed volume changes were due exclusively to the contraction of the stapedius the stapedial muscles were inactivated. After cutting both stapedius muscles the recorded volume change was markedly altered but clearly present during vocalization (Fig. 3A, B). Furthermore it was not possible to abolish this volume change even by additional removal of outer ear canal muscles and/or blocking of the eustachian tube.

These experiments indicate that the volume change in each middle ear is due to the ipsilateral stapedius muscle, the contralateral stapedius and to a lesser extent possibly the outer ear muscles or air pressed into the system via the eustachian tube or a deformation of the whole skull during vocalization. The importance of the influence of these factors for the control of sound transmission has yet to be investigated.

DISCUSSION

The present experiments show: (1) There is no specific acoustic reflex of the stapedius muscle of *Gallus gallus* (domesticus). (2) The stapedius is regularly activated during the animal's own vocalization and its activity increases in a systematic fashion during increases in the chirp sound level. (3) There are mechanisms other than stapedius which influence middle ear function during chirping. (4) There is a pressure communication between the two middle ear cavities.

The avian order evidently differs from that of mammals in that it does not generally demonstrate a specific acoustic middle ear muscle reflex. It is to be noted that a specific acoustic reflex of the tensor tympani muscle only occurs in certain mammalian species and not for instance in humans and monkeys (Kato 1913). Also with respect to the stapedius muscle reflex there exist considerable species differences. Humans for example have a significantly higher acoustic reflex threshold than do lower mammals (Borg 1972). As indicated earlier Wada (1924) also failed to find acoustic activation of the stapedius of pigeons. This finding is in agreement with those of the present study. The variation among the avian species is further emphasized by the experiments of Golubeva (1972) on owls in which both electromyographic and cochlear microphonic recordings demonstrated stapedius muscle activity during sound stimulation.

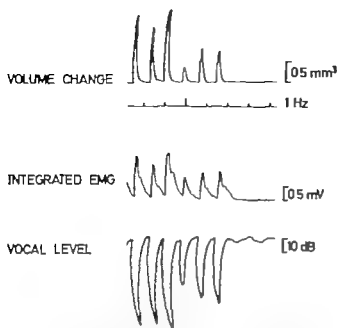

Fig 1A Time course amplitude relations of volume change in the middle ear (top trace) integrated EMG from the stapedius muscle (middle trace) and sound level of spontaneous chirps (lower trace) of a lightly anesthetized chicken. Vocal deflection downward.

a bipolar electrode in the stapedius (upper records) and microphone recordings of the chirping sound during spontaneous vocalization in a 4-week-old chicken. In Fig 1A a series of responses are illustrated on a slow time base to show the regularity in the correlation of chirp sound and stapedius activity. The inter-chirp intervals were generally quiescent and showed little or no spontaneous electrical activity. In Fig 1B a more detailed comparison of the EMG and the vocal sound is presented. This figure shows that the EMG starts simultaneously with the chirp sound and builds up slowly to a constant level. The electrical activity in the stapedius was found to start an average 2 ms after the first oscillographic sign of the vocalization sound (average from 54 recordings in 3 birds). In some of these recordings we obtained action potentials a few milliseconds before the start of vocalization. However, this was not a consistent pattern and such pre-vocal activity was thought to be due to occasional spontaneous background activity.

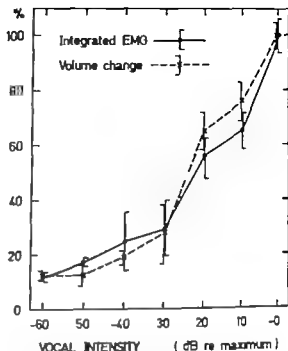

Fig 2B Amplitude of integrated EMG from the stapedius muscle (—) and volume change (---) in the middle ear in response to vocalization as a function of vocal sound level. Average (\pm S.E.M.) in 10 dB intervals. Each curve represents 70 data points.

In some cases motor unit potentials were recorded along with the summated electrical activity by the extracellular electrode. The width of the motor unit potentials was approximately 2 ms. The motor unit potential frequency increased during the rise and peak of the vocalization. At the beginning of the decay from the peak of the sound envelope there was often an inhibition of the EMG activity.

In order to relate the magnitude of the stapedius activity to the animal's vocal sound level, the amplitude of the integrated electromyogram and the amplitude of the volume change were examined.

Fig 2A shows a typical recording of the relationship of the middle ear volume change, integrated EMG activity, and vocalization level. This figure demonstrates the relationship between the intensity of vocalization and the magnitude of stapedius activity.

Fig 2B shows the mean values for the amplitude of the integrated EMG and volume change in relation to chirp sound level. In this

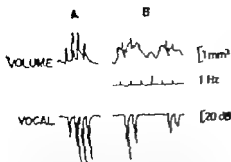

Fig. 3. Two courses of volume change in the middle ear during chirping with both stapedius muscles intact (A) and after cutting muscles bilaterally (B).

graph seventy data points were averaged at 10 dB intervals from the lowest to the highest sound pressure levels on a single animal. This figure shows that the stapedius muscle is active at all levels of vocalization and it increases systematically as the chirp level increases.

Thus the volume of the middle ear cavity like the integrated EMG was found to change regularly during chirping (Fig. 2). In the intact animal with both stapedius muscles active the volume of the middle ear cavity increased 1–1.5 mm³ during chirping. Under the operating microscope the ear drum was observed to move in synchrony with stapedius movements and corresponding volume changes. It is important to note that the volume change was essentially equal in both ipsilateral and contralateral middle ears even when one stapedius was blocked or destroyed. This demonstrates that there is a direct pressure communication between the two middle ear cavities.

In order to determine whether the observed volume changes were due exclusively to the contraction of the stapedius the stapedial muscles were inactivated. After cutting both stapedius muscles the recorded volume change was markedly altered but clearly present during vocalization (Fig. 3A–B). Furthermore it was not possible to abolish this volume change even by additional removal of outer ear canal muscles and/or blocking of the eustachian tube.

These experiments indicate that the volume change in each middle ear is due to the ipsilateral stapedius muscle, the contralateral stapedius and to a lesser extent possibly the outer ear muscles or air pressed into the system via the eustachian tube or a deformation of the whole skull during vocalization. The importance of the influence of these factors for the control of sound transmission has yet to be investigated.

DISCUSSION

The present experiments show: (1) There is no specific acoustic reflex of the stapedius muscle of *Gallus gallus* (domesticus). (2) The stapedius is regularly activated during the animal's own vocalization and its activity increases in a systematic fashion during increases in the chirp sound level. (3) There are mechanisms other than stapedius which influence middle ear function during chirping. (4) There is a pressure communication between the two middle ear cavities.

The avian order evidently differs from that of mammals in that it does not generally demonstrate a specific acoustic middle ear muscle reflex. It is to be noted that a specific acoustic reflex of the tensor tympani muscle only occurs in certain mammalian species and not for instance in humans and monkeys (Kato 1913). Also with respect to the stapedius muscle reflex there exist considerable species differences. Humans for example have a significantly higher acoustic reflex threshold than do lower mammals (Borg 1977). As indicated earlier Wada (1974) also failed to find acoustic activation of the stapedius of pigeons. This finding is in agreement with those of the present study. The variation among the avian species is further emphasized by the experiments of Golubeva (1977) on owls in which both electromyographic and cochlear macrophonic recordings demonstrated stapedius muscle activity during sound stimulation.

The activity of the stapedius muscle during vocalization is on the other hand well established in several mammalian species including humans (Borg & Zakrisson 1974). Unlike humans and bats (Henson 1965; Suga & Jen 1976) the stapedius of *Gallus* does not show electrical activity significantly before the start of the vocalization sound. However, since there is no acoustic reflex in chickens, a non-acoustic route of activation must be operating. Two possible routes are suggested: (1) directly from the CNS center for vocalization or (2) reflexively from receptors in the syrinx or in the vocal tract. Evidence exists in humans (Zakrisson & Borg 1977) that the larynx has to be intact if the stapedius is to be active during vocalization. In certain mammals electrical stimulation of laryngeal nerves has been found to elicit activation of the stapedius (McCall & Rabuzzi 1973; Suga & Jen 1976).

In the bat the stapedius muscle contraction efficiently attenuates the emitted orienting sounds within the middle ear and relaxes in order to receive the echoes unattenuated (Henson 1965). Since such functional demands do not seem to exist in the chicken it is not surprising to find that stapedius activity does not start before the sound and that the muscles are not particularly fast in their contraction properties (Borg et al. 1978).

The use of volume change as a measure of stapedius activity was found to be highly suitable in the present experiments. It is similar to the impedance technique in allowing for examination of stapedius function under intact physiological conditions. However, unlike impedance measurements the measurement of volume change is unaffected by acoustic disturbances, e.g. the animal's own vocal sounds.

In conclusion, stapedius muscle of *Gallus gallus* is regularly activated during vocalization. The muscle's activity is initiated from the CNS vocal centres or by other non-acoustic routes, since there is no acoustic reflex mechanism for the stapedius in this species.

ACKNOWLEDGEMENT

This work was supported by the Eppley Foundation for Research and the Swedish Medical Research Council (B79-14X-04958-03) and Magnus Bergvalls stiftelse.

ZUSAMMENFASSUNG

Die Funktion des Mittelohrmuskels beim Vogel wurde an Hähnchen der Gattung *Gallus gallus domesticus* untersucht. Die Aves bieten sehr günstige Vorbedingungen zum Studium der Mittelohrmuskel-Funktion, da sie nur einen einzigen Mittelohrmuskel, nämlich den Musculus stapedius besitzen, der extrakranial belegen ist. Zur Bestimmung der Aktivität des Muskels wurden Elektromyogramme (EMGs) aufgenommen und Messungen der Impedanzänderung und der Volumenänderung der Mittelohrhöhle durchgeführt. Aus diesen Messungen ergab sich, daß der Mittelohrmuskel vom Gallus keinen akustischen Reflex zeigt. Andererseits wird jedoch der Musculus stapedius regelmäßig während der Eigenvokalisation des Tieres aktiviert. Aus den EMG- und Volumenänderungsmessungen war weiterhin zu ersehen, daß die Stapediusaktivität systematisch mit der Zunahme des Schallpegels der Vokalisation ansteigt. Die Volumenänderung erwies sich in den vorliegenden Untersuchungen als ein sehr geeignetes Maß der Stapediusfunktion, da mit ihr das Umgebungsgeräusch und die rein akustische Auswirkung der Eigenvokalisation, die bei der Impedanztechnik berücksichtigt werden müssen, nicht beeinflußt werden.

REFERENCES

- Borg E 1972. Acoustic middle ear reflexes: a sensory-control system. *Acta Otolaryngol* (Stockh) Suppl. 304, 1.
- Borg E & Møller A R 1975. Effects of central depressants on the acoustic middle ear reflex in rabbit. *Acta Physiol Scand* 104, 327.
- Borg E & Zakrisson J E 1975. The activity of the stapedius in man during vocalization. *Acta Otolaryngol* (Stockh) 79, 3-5.
- Borg E, Counter S A & Rydqvist B 1978. Contraction properties and fiber composition of the stapedius muscle of *Gallus gallus*. *Acta Otolaryngol* (Stockh) In press.
- Golubeva T B 1977. The reflex activity of the tympanic muscle in the owl. *Acta Zool* 58, 173.
- Henson O W 1965. The activity and function of the middle ear muscles in echolocating bats. *J Physiol* (Lond) 180, 871.
- Kato T 1913. Zur Physiologie der Binnenmuskeln des Ohrs. *Pflüg Arch* 150, 569.
- McCall G & Rabuzzi B D 1973. Reflex contraction of the middle-ear muscles secondary to stimulation of laryngeal nerves. *J Speech & Hearing Res* 16, 56.
- Møller A R 1961. Bilateral contraction of the tympanic muscles in man examined by measuring acoustic impedance-changes. *Ann Otol* (St Louis) 70, 735.

The activity of the stapedius muscle during vocalization is on the other hand well established in several mammalian species including humans (Borg & Zakrisson 1974). Unlike humans and bats (Henson 1965; Suga & Jen 1976) the stapedius of *Gallus* does not show electrical activity significantly before the start of the vocalization sound. However, since there is no acoustic reflex in chickens, a non-acoustic route of activation must be operating. Two possible routes are suggested: (1) directly from the CNS center for vocalization or (2) reflexively from receptors in the syrinx or in the vocal tract. Evidence exists in humans (Zakrisson & Borg 1977) that the larynx has to be intact if the stapedius is to be active during vocalization. In certain mammals, electrical stimulation of laryngeal nerves has been found to elicit activation of the stapedius (McCall & Rabuzzi 1973; Suga & Jen 1976).

In the bat, the stapedius muscle contraction efficiently attenuates the emitted orienting sounds within the middle ear and relaxes in order to receive the echoes unattenuated (Henson 1965). Since such functional demands do not seem to exist in the chicken, it is not surprising to find that stapedius activity does not start before the sound and that the muscles are not particularly fast in their contraction properties (Borg et al. 1978).

The use of volume change as a measure of stapedius activity was found to be highly suitable in the present experiments. It is similar to the impedance technique in allowing for examination of stapedius function under intact physiological conditions. However, unlike impedance measurements, the measurement of volume change is unaffected by acoustic disturbances, e.g. the animal's own vocal sounds.

In conclusion, the stapedius muscle of *Gallus gallus* is regularly activated during vocalization. The muscle's activity is initiated from the CNS vocal centres or by other non-acoustic routes, since there is no acoustic reflex mechanism for the stapedius in this species.

ACKNOWLEDGEMENT

This work was supported by the Eppley Foundation for Research and the Swedish Medical Research Council (B79-14X-04958-03) and Magnus Bergvalls stiftelse.

ZUSAMMENFASSUNG

Die Funktion des Mittelohrmuskels beim Vogel wurde an Hähnchen der Gattung *Gallus gallus domesticus* untersucht. Die Aves bieten sehr günstige Vorbedingungen zum Studium der Mittelohrmuskelfunktion, da sie nur einen einzigen Mittelohrmuskel nämlich den m. stapedius besitzen, der extrakranial belegen ist. Zur Bestimmung der Aktivität des Muskels wurden Elektrogramme (EMGs) aufgenommen und Messungen der Impedanzänderung und der Volumenänderung der Mittelohrhöhle durchgeführt. Aus diesen Messungen ergab sich, daß der Mittelohrmuskel vom *Gallus* keinen akustischen Reflex zeigt. Andererseits wird jedoch der m. stapedius regelmäßig während der Eigenvokalisation des Tieres aktiviert. Aus den EMG- und Volumenänderungsmessungen war weiterhin zu ersehen, daß die Stapediusaktivität systematisch mit der Zunahme des Schallpegels der Vokalisation ansteigt. Die Volumenänderung erwies sich in den vorliegenden Untersuchungen als ein sehr geeignetes Maß der Stapediusfunktion, da mit ihr das Umgebungsgeräusch und die rein akustische Auswirkung der Eigenvokalisation, die bei der Impedanztechnik berücksichtigt werden müssen, nicht beeinflusst werden.

REFERENCES

- Borg, E. 1972. Acoustic middle ear reflexes: a sensor-control system. *Acta Otolaryngol* (Stockh) Suppl. 304, 1.
- Borg, E. & Möller, A. R. 1975. Effects of central depressants on the acoustic middle ear reflex in rabbit. *Acta Physiol Scand* 94, 327.
- Borg, E. & Zakrisson, J. E. 1975. The activity of the stapedius in man during vocalization. *Acta Otolaryngol* (Stockh) 79, 325.
- Borg, E., Counter, S. A. & Rydqvist, B. 1978. Contraction properties and fiber composition of the stapedius muscle of *Gallus gallus*. *Acta Otolaryngol* (Stockh) In press.
- Golubeva, T. B. 1972. The reflex activity of the tympanic muscle in the owl *Asio ot.* *Zhurn Evol Biol Fiziol* 8, 173.
- Henson, O. W. 1965. The activity and function of the middle ear muscles in echolocating bats. *J Physiol (Lond)* 180, 871.
- Kato, T. 1913. Zur Physiologie der Binnenmuskeln des Ohres. *Pflüg Arch* 150, 469.
- McCall, G. & Rabuzzi, D. D. 1973. Reflex contraction of the middle-ear muscles secondary to stimulation of laryngeal nerves. *J Speech & Hearing Res* 16, 56.
- Möller, A. R. 1961. Bilateral contraction of the tympanic muscles in man examined by measuring acoustic impedance-changes. *Ann Otol (St. Louis)* 70, 735.

- Oeckinghaus, H. & Schwartzkopf, J. 1975. Elektrische Aktivierung der Musclicornmuskels beim Star. *Naturwissenschaften* 65: 582.
- Rohlfman, A. O. 1921. The position and functional interpretation of the elastic ligaments in the middle-ear of *Gallus*. *J. Morph.* 35: 229.
- Smith, H. 1904. The middle-ear and columella of birds. *Quart. J. Microsc. Sci.* 48: 11.
- Suga, N. & Jen, P. H. S. 1976. Coordinated activities of middle-ear and laryngeal muscles in echolocating bats. *Science* 191: 950.
- Wada, Y. 1974. Beiträge zur vergleichenden Physiologie des Gehörorgans. *Pflug. Arch.* 202: 47.
- Zakrisson, J. E. & Borg, E. 1977. Stapediusreflexen och det egna talet. *Skand. Otolaryngologisk Förening* 1: 8.
- S. A. Coomber Ph.D.
Dept. of Physiology II
Karolinska Institutet
S-10401 Stockholm
Sweden

CONTRACTION PROPERTIES AND FUNCTIONAL MORPHOLOGY
OF THE AVIAN STAPEDIUS MUSCLE

E Borg S A Counter and B Rydqvist

From Department of Physiology II Karolinska Institutet Stockholm Sweden

(Received June 30 1978)

Abstract The influence of the stapedius muscle contraction on middle ear volume and acoustic impedance was investigated in the chicken *Gallus gallus*. The time course of twitch responses to electrical stimulation (measured as volume and impedance changes) was found to be largely independent of the stimulus voltage having a contraction time of ≈ 4 ms and a half-relaxation time of ≈ 10 ms. The stapedius muscle was therefore characterized as a fast twitch muscle. Slow contraction properties were also revealed. A summation of responses to repetitive stimulation beginning at 2.5 Hz and a slow decline to baseline were seen in volume and impedance change recordings. The morphological characteristics were consonant with that of a homogeneously fast muscle. Only fibres with high ATPase activity were identified and no fibres with "en grappe" or multiple innervation were observed. The slow characteristics were suggested to be due to viscoelastic elements in the middle ear. The chicken stapedius muscle is suggested to be analogous to both the stapedius and the tensor tympani of mammals.

Unlike that of mammals the middle ear of aves has a single muscle the stapedius associated with its ossicular structures. This muscle is innervated by a branch of the facial nerve (Smith 1904 Pohlman 1921). The muscle originates in a small depression at the base of the occipital bone and runs anteriorly and ventro-laterally then turns medially to attach the extrastapedial portion of the columella and the edge of the tympanic membrane (Smith 1904 Pohlman 1921). The stapedius muscle of the chicken *Gallus gallus* contracts regularly during vocalization (Counter & Borg 1979) and in this respect it is similar to that of many mammalian species (Henson 1965 Borg & Zakrisson 1975). In contrast to mammals the stapedius of certain avian species has been found to show no acoustic reflex (Wada 1924 Counter & Borg 1979 cf Golubeva 1972).

At the present time several biological features of the middle ear muscle of birds are in need of fuller definition particularly the contraction properties and fibre composition. The aim of this study was to determine the contraction properties and functional morphology of the stapedius muscle of *Gallus gallus*. In order to examine the contraction properties under intact physiological conditions measurements of the change in middle ear volume and impedance were used rather than the conventional strain gauge approach. The fibre composition was defined on the basis of ATPase staining and electron microscopy. In addition the end plate morphology was analysed on the basis of cholinesterase stained specimens.

METHODS

Male white leghorns from 4 to 12 weeks old were used. For the impedance and volume measurements the animals were anesthetized with nembutal (60 mg/kg body weight).

Physiology

The head was mounted on a rigid head holder and the body held in a wire cage. The stapedius was then surgically exposed and a stainless steel bipolar stimulating electrode was carefully placed on its surface by a micromanipulator. Electrical rectangular pulses of 5 ms duration were generated by a Grass model S4 stimulator. For measurements of middle ear volume change a 12-gauge metal cannula was inserted through the cranial base into the

middle ear cavity near the tympanic ring and sealed. The cannula was connected to a plastic tube which led to a Grass model PT5A volumetric pressure transducer. This device measures volume changes without introducing significant pressure changes into the system. Dynamic pressure changes as small as 0.3 Pa (0.002 mmHg) can be observed by this transducer. Signals representing volume changes were recorded on a Grass 79D system (frequency = 60 Hz), a Tandberg FM tape recorder and a Siemens 34T ink recorder. For impedance measurements the ear canal was surgically removed and a 0.5 cm diameter rubber tube was mounted and sealed around the rim of the tympanic membrane. Acoustic impedance change was measured at 800 Hz in one or both ears simultaneously by a technique developed by Möller (1961). The level of the probe tone was 77 dB SPL (sound pressure level re 20 μ Pa).

Morphology

For histochemical analysis stapedius muscles were frozen in isopentane previously cooled with liquid nitrogen to about -160°C . Sections 10–15 μm thick were cut in a cryostat at -20°C . The staining for myofibrillar adenosine triphosphatase (ATPase) was made according to Padykula & Herman (1955) at pH 9.4. In addition preincubation at pH 4.3 was performed (Dubowitz & Brooke 1973).

Cholinesterase activity at the end-plate of the stapedius muscle was demonstrated by a modified thioacetate acid method (Barnett & Palade 1959). 0.5 ml of concentrated thioacetate acid (Sigma) was added to 10 to 15 ml of 0.1 M Na-cacodylate buffer and titrated to pH 5.5–6.0 with 1 M NaOH. The best results were obtained in the more acidic range. The solution was diluted to 20 ml with 0.1 M Na-cacodylate buffer at the same pH as that of the titrated solution. Immediately before use 0.5 ml of 20 mM $\text{Pb}(\text{NO}_3)_2$ was added to 4.75 ml of the thioacetate acid solution which gave a final lead nitrate concentration of 1 mM. Visible deposits were obtained after 15–30 min.

To visualize the nerve innervating the stapedius muscle 1% osmium tetroxide (OsO_4) in 0.1 M Na-cacodylate buffer was applied to the muscle.

For electron microscopy the muscles were fixed in 2.5% glutaraldehyde and 2% paraformaldehyde in 0.1 M Na-cacodylate buffer at pH 7.1–7.3 to which was added 2 mM CaCl_2 and 2 mM MgCl_2 . The muscles were postfixed in 2% OsO_4 and mordanted with 1% tannic acid (Simionescu & Simionescu 1976). After dehydration in alcohol and embedding in Epon ultrathin sections were cut on LKB Ultratome, stained with uranylacetate and lead citrate and examined in a Zeiss EM9 electron microscope (see also Rydgqvist 1978).

RESULTS

Physiology

When the stapedius muscle was stimulated directly by single electrical pulses corresponding large volume and impedance changes were induced in the middle ear system. Fig. 1 shows superimposed single volume changes in response to a range of electrical stimuli from 2 to 12 volts. Monophasic increases in middle ear volume are seen corresponding to a net outward movement of the tympanic membrane. The peak amplitude of the twitch response increases in an approximately linear fashion with increase in the stimulus voltage and finally reaches a plateau. The pattern of impedance change (Fig. 2 inset) is similar to that for volume change shown in Fig. 1. However the impedance change responses reached saturation at slightly lower stimulus voltage than the volume changes and usually showed a double peak at the highest stimuli. Another characteristic feature of the volume and impedance change recordings was the delay in the return to baseline.

A more detailed description of the time course of twitch responses is illustrated in Fig. 2. The contraction time (T_{c} , Fig. 2A) and the half relaxation time ($T_{\text{c}} - T_{\text{h}}$, Fig. 2B)

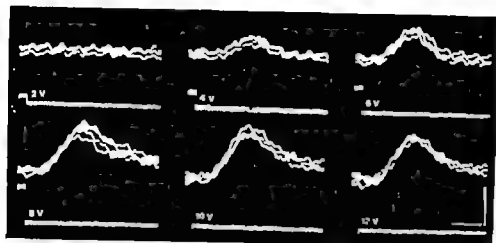

Fig 1 Superimposed single tracings representing volume increase in the middle ear cavity following electrical stimulation of ipsilateral stapedius muscle with rectangular 5 ms pulses. Vertical bar 1 mm³ change of volume. Time bar 20 ms.

measured as volume changes are shown for 3 animals as a function of stimulus voltage. The inset shows an averaged twitch response recorded as a change of acoustic impedance including the time intervals measured. Fig 2 illustrates that the contraction time is largely independent of the stimulus strength. The average contraction and half relaxation times measured as volume change were 22 (S.D. = 3) ms and 22 (± 1) ms respectively. The corresponding values for impedance change were 22 (± 3) and 22 (± 14) ms respectively. The latency (T_1) was on the average 13 ms for volume change and 11 ms for impedance change and was essentially independent of voltage. T_2

(from start of stimulation to 50% of maximum response) was on the average 22 ms for both volume and impedance change. Following T_2 , a (typically) slow decline to baseline can be observed.

When repetitive stimulation was used individual contraction responses were distinguished in the volume and impedance recordings up to about 40 Hz at which frequency complete fusion occurred. In both volume and impedance responses to repetitive stimulation two components were seen: (1) a rapid twitch-like component and (2) a slowly rising and decaying component. Fig 3 shows both volume (3A) and impedance (3B) changes to

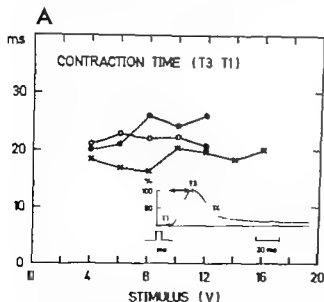

Fig 2 (A) Contraction time as a function of the voltage of 5 ms electrical pulse applied to the stapedius muscle in three chickens. Inset shows average impedance change



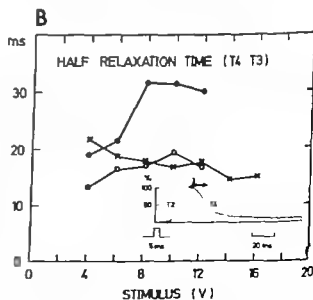

response ($n=1$) with measured time lags indicated. Arrow indicates contraction time ($T_2 - T_1$). (B) Half relaxation time ($T_4 - T_3$) as indicated in inset.



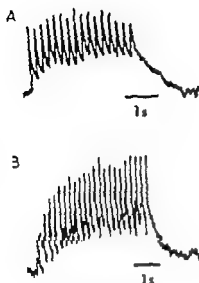

Fig. 3. Response to repetitive stimulation of stapedius muscle at 5 Hz. (A) Volume change. (B) Impedance change.

5 Hz stimuli in which the slow components are prominent. This slow feature was found to extend down to 2.5 Hz stimulation. It persisted for at least 1 sec after the end of stimulation. Frequently the slow component was somewhat more prominent in the recordings of the impedance change than in the volume change.

Morphology

In an attempt to further elucidate the slow and fast components of the physiological response a series of morphological investigations was undertaken. Morphological evidence for the presence of fast and slow fibres was examined first by the myosin-ATPase staining technique. As can be seen in Fig. 4A, only heavily stained fibres were observed (in pH 9.4). In low pH (4.3) only lightly stained fibres were observed (not shown). These findings clearly indicate the presence of predominantly fast elements.

Further analysis of the muscle composition was made by electron microscopy. The electron micrograph shown in Fig. 4B illustrates three typical muscle fibres with similar characteristics. These fibres showed well developed sarcomeres (see inset) thin and straight Z lines, symmetrical A and I bands and a clear M line. Sarcoplasmic reticulum and transverse tubules were clearly evident in each sarcomere. These findings conform to the criteria used by several investigators to define fast fibres (Fernand & Hess 1969; Teig & Dahl 1971; Huxley & Daley 1974).

The morphology of the innervation pattern has been used to distinguish between fast and

Fig. 4. (A) Cross section of stapedius muscle of chicken, ATPase stained at pH 9.4 (bar 100 μ m). (B) Electron micrograph of longitudinal section of stapedius muscle (bar 5 μ m). Inset shows details of sarcomere (bar 1 μ m).

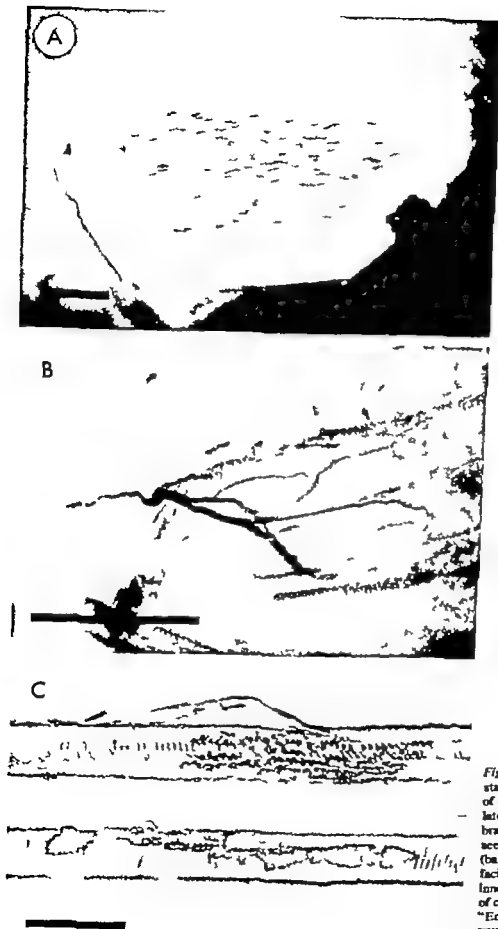

Fig 5 (A) Cholinesterase-stained whole stapedius muscle of chicken seen from a ventro-lateral view. Tympanic membrane to the left. End-plates are seen as elongated black spots (bar: 1 mm). (B) Branch of the facial nerve (myelin-stained) innervating the stapedius muscle of chicken (bar: 1 mm). (C) "End-plate" endings on two muscle fibres teased from the stapedius muscle (bar: 50 μm).

low muscle fibres (Ginsborg & MacKay 1960). Fig. 5A shows the pattern of distribution of end-plates in the stapedius muscle in a holinesterase-stained preparation. As is seen the end-plates are scattered over the entire muscle which would tend to suggest the presence of multiply innervated muscle fibres (presumably slow). However the abundant branching of the nerve fibre bundles (Fig. 5B) to different parts of the muscle belly may indicate that single end-plates are distributed over a wide area of the muscle. The individual innervation of single muscle fibres is substantiated by observations on cholinesterase stained, teased muscle fibres. In none of 54 fibres teased from four muscles and inspected along their entire length did we observe more than one end-plate per fibre. The innervation of fast muscle fibres is generally accepted to be by "en plaque" endings while that of slow fibres is usually by "en grappe" terminals. Fig. 5C show cholinesterase-stained end-plate regions of 2 muscle fibres. It can be seen that the elongated end-plates cover a substantial portion of the muscle fibre. The morphological features observed in these end-plates are consonant with the criteria for "en plaque" endings (Fernand & Hess 1969) thus implying fast contraction properties.

DISCUSSION

The contraction properties of the stapedius muscle of chicken clearly meet the criteria of fast muscle. The contraction time was found to be around 70 ms, as measured by middle ear volume and impedance changes. In addition, the physiological response patterns give evidence of slow components. This is most readily observed during the relaxation phase of the response and during repetitive stimulation at 2.5 Hz and above. The morphological analysis revealed a homogeneous muscle. Both the intensity of the ATPase staining and the presence of only "en plaque" neuromuscular junctions are compatible with the fast contraction properties observed (Bárány 1967; Teig & Dahl 1971). However on the

basis of the morphological findings it is difficult to account for the slow component of the responses described above.

There are three possible sources of this slow component.

1. the active contractile mechanism of the muscle fibres
2. non-contractile features and the topography of the whole muscle
3. the attachment of the stapedius muscle to the middle ear structure i.e. the eardrum, the columella and the ligaments

On the basis of the present findings however we were unable to clearly determine which of these alternatives is the most plausible. In studies presently underway using conventional strain gauge measurements from the tendon close to the muscle belly we observed no slow contraction properties (Borg et al. 1978). These findings implicate the third possibility i.e. the properties of the attachments of the stapedius muscle to the middle ear (ligaments, structures, tendons and tympanic membrane) are primarily responsible for the slow activity.

It is reasonable to compare this muscle to the stapedius and tensor tympani of mammals. The mammalian middle ear muscles have an inhomogeneous fibre composition (Teig & Dahl 1971). There is physiological evidence of fast and slow twitch fibres (Teig, 1972) and at least morphological evidence for slow tonic fibres (Fernand & Hess 1969; Hirayama & Daly 1974) in cats and rabbits. This is in contrast to the chicken middle ear muscle which has a homogeneous fibre composition.

Interestingly the physiological response patterns of the chicken stapedius revealed both fast and slow effects on the middle ear system in the *in situ* preparation. This information coupled with the anatomical topography of the avian middle ear system would suggest that the single middle ear muscle in birds is functionally analogous to the two intra-aural muscles in mammals. The avian stapedius is attached to the stapes-like columella and is in this respect similar to the mam-

malian stapedius in that they are both capable of controlling the vibration pattern at the oval window (Oecklinghaus & Schwartzkopff 1975). In addition, like the mammalian tensor tympani, it also directly influences the position of the eardrum and thus the pressure conditions in the middle ear.

In conclusion, the stapedius muscle of the chicken, although being a homogeneously fast muscle with respect to fibre composition, exhibits both fast and slow physiological response properties in its action on the middle ear.

ACKNOWLEDGEMENTS

We are indebted to Dr Jan Lännergren for valuable comments on the manuscript and to Marit Holm and Agneta Jansson for excellent technical assistance. This work was supported by the Eppley Foundation for Research and the Swedish Medical Research Council. K. A. Wallenbergs Stiftelse and Magnus Bergvalls Stiftelse.

ZUSAMMENFASSUNG

Der Einfluß der Stapediusmuskellkontraktionen auf das Mittelohrvolumen und die akustische Impedanz wurde am Hühnerchen *Gallus gallus* untersucht. Der zeitliche Verlauf der Einzelzuckungen bei elektrischer Stimulation wurde als Volumen- und Impedanzänderung gemessen und er erwies sich als weitgehend unabhängig von der Intensität des Stimulus, dessen Kontraktionszeit 22 ms und Relaxationszeit bis zu halber Höhe ebenfalls 22 ms war. Der Stapediusmuskel hatte also den Charakter eines „fast twitch“ Muskels. Langsame Kontraktionskomponenten konnten auch festgestellt werden und zwar in einem langsamen Abfall der Response zur Basislinie und weiterhin in einem Summationseffekt der Response bei repetitiver Stimulation, der bei einer Repetitionsfrequenz von 5 Hz sich in den Aufzeichnungen der Volumen- und Impedanzänderungen zu zeigen begann. Der morphologische Charakter war in Übereinstimmung mit dem eines homogenen schnellen Muskels. So wurden nur Fasern mit hoher ATPase-Aktivität gefunden, dagegen keine Fasern mit enger, Endigungen oder multipler Innervation beobachtet. Die langsamen Charakteristiken beruhen wahrscheinlich auf visco-elastischen Komponenten im Mittelohr. Die Annahme liegt nahe, daß der Stapediusmuskel beim Hühnerchen ein Analogon zu den beiden Mittelohrmuskeln, dem M. stapedius und dem M. tensor tympani, bei den Säugetieren ist.

REFERENCES

- Bárány M. 1967 ATPase activity of myosin correlated with muscle shortening. *J Gen Physiol* suppl 50: 197.
Barnett R. J. & Palade G. E. 1959 Enzymatic activity

- in the M band. *J Biophys Biochem Cytol* 6: 1.
Borg E. & Zakrisson J. E. 1975 The activity of the stapedius muscle in man during vocalization. *Acta Otolaryngol* (Stockh) 79: 325.
Borg E., Counter S. A. & Lännergren J. 1978 Analysis of avian middle ear muscle contractions by strain gauge volume and impedance change techniques. In preparation.
Counter S. A. & Borg E. 1979 Physiological activation of the stapedius muscle in *Gallus gallus*. *Acta Otolaryngol* (Stockh) 88: 13.
Dubowitz W. & Brooke M. H. 1973 *Muscle Biopsy: A Modern Approach*. W. B. Saunders Co. Ltd, London.
Fernand, V. S. V. & Hess A. 1969 The occurrence, structure and innervation of slow and twitch muscle fibers in the tensor tympani and stapedius of the cat. *J Physiol* (Lond) 200: 547.
Ginsborg B. L. & MacKay B. 1960 A histochemical demonstration of two types of motor innervation in avian skeletal muscle. *Histochemistry of Cholinesterase Symposium, Bibl Anat* (Basel) 2: 174.
Golubeva, T. B. 1972 The reflex activity of the tympanic muscle in the owl *Asio Otus*. *Zhurn Evol Biol Fluid* 8: 173.
Henson O. W. 1965 The activity and function of the middle ear muscles in echolocating bats. *J Physiol* (Lond) 180: 871.
Hirayama M. & Daly J. F. 1974 Ultrastructure of middle ear muscle in the rabbit. I. Stapedius muscle. *Acta Otolaryngol* (Stockh) 77: 13.
Möller A. R. 1961 Bilateral contraction of the tympanic muscles in man, examined by measuring acoustic impedance changes. *Ann Otol* (St Louis) 70: 735.
Oecklinghaus H. & Schwartzkopff J. 1975 Elektrische Aktivierung der Mittelohrmuskeln beim Star. *Neurophysiologischen* 65: 582.
Pridykula H. A. & Hermal E. 1955 The specificity of the histochemical method for adenosine triphosphatase. *J Histochem Cytochem* 3: 170.
Pohlman A. G. 1971 The position and functional interpretation of the elastic ligaments in the middle-ear of *Gallus*. *J Morph* 35: 229.
Rydqvist B. 1978 Triton detergents and the frog neuromuscular end-plate. An electrophysiological and ultrastructural study. *Acta Physiol Scand* 104: 82.
Simonescu N. & Simonescu M. 1976 Galloylglucosides of low molecular weight as mordant in electron microscopy. I. Procedure and evidence for mordanting effect. *J Cell Biol* 70: 608.
Smith, G. 1904 The middle-ear and columella of birds. *Quart J Micr Sci* 48: 11.
Telg E. & Dahl H. 1971 Actomyosin ATPase activity of middle ear muscles in the cat. *Histochem* 29: 1.
Telg E. 1977 Tension and contraction time of motor units of the middle-ear muscles in the cat. *Acta Physiol Scand* 84: 11.
Wada, Y. 1974 Beiträge zur vergleichenden Physiologie des Gehörorgans. *Pflügers Arch G s Physiol* 202: 47.
Erik Borg, M.D.
Department of Physiology, II
Karolinska Institute
S-10401 Stockholm, Sweden

ULTRASTRUCTURAL CHANGES OF THE NERVE ELEMENTS FOLLOWING DISRUPTION OF THE ORGAN OF CORTI

II Nerve Elements Outside the Organ of Corti

Y. Terayama, K. Kaneko, M. Tanaka and K. Kawamoto

From the Department of Otolaryngology, School of Medicine, Hokkaido University, Sapporo and Tohoku University, Sendai, Japan

(Received August 30, 1978)

Abstract. Various stages of changes in the nerve fibers, spiral ganglion cells and satellite cells from the guinea pig cochlea 7 to 137 days after perilymphatic perfusion with streptomycin solution (1 and 20%) were observed electron microscopically. Initially the axoplasm of the cochlear nerve fibers became swollen or pyknotic. Then the axons disappeared and myelin lamellae disrupted. The Schwann cells shrank and degenerated through their junctional membranes survived for some regeneration of the cochlear nerve fibers began with extension of sprout into the tube of the basement membrane and surviving Schwann cells, which still contained axon debris. Only one of the sprout matured for myelination. These regenerating cochlear nerve fibers were found in the osseous spiral lamina, modiolus and external auditory meatus, but these fibers atrophied and disappeared afterward. Retrograde degeneration occurred in the olivocochlear bundle. Some of the efferent myelinated fibers also showed temporary regeneration.

The bipolar spiral ganglion cell has two branches, one extending centrally to the cochlear nucleus and the other extending peripherally to the organ of Corti. Disruption of the organ of Corti or transection of the cochlear nerve in the internal auditory meatus was believed to induce degeneration and cause disappearance of almost all the cochlear nerve fibers and spiral ganglion cells as a result of retrograde degeneration. Recent studies, however, revealed regeneration of a number of unmyelinated and myelinated nerve fibers following degeneration of the organ of Corti from various causes or transection of the cochlear nerve in the internal auditory meatus (Johnson & Hawkins 1977; Lim 1976; Spendlin & Suter 1976; Wright 1976).

Our previously reported findings (Terayama et al. 1977) also showed that the nerve fibers surviving in the atrophic organ of Corti regenerated following the initial stage of degeneration. They became enclosed in the Schwann cells which entered the organ of Corti through the habenula perforata and they developed into myelinated or unmyelinated nerve fibers. The fibers became mature but finally atrophied and disappeared. In the less damaged organ of Corti, invasion of Schwann cells and regeneration of the nerve fibers were not observed in spite of the loss of a considerable number of nerve fibers in the organ of Corti.

The forementioned studies are mainly confined to the area from the spiral ganglion to the organ of Corti. The present study was made in order to observe the ultrastructural changes occurring in the nerve fibers and spiral ganglion cells in areas from the osseous spiral lamina to the internal auditory meatus of the same cochlea as used in our previous study.

MATERIALS AND METHOD

Young guinea pigs weighing from 200 to 300 g were used. Under nembutal anesthesia, streptomycin solution (SM) was gently perfused into the scala tympani through the round window membrane until the solution flowed out of a hole drilled adjacent to the oval window. The SM was made of a mixture of equal vol-

malian stapedius in that they are both capable of controlling the vibration pattern at the oval window (Oecklinghaus & Schwartzkopff 1975). In addition like the mammalian tensor tympani it also directly influences the position of the eardrum and thus the pressure conditions in the middle ear.

In conclusion the stapedius muscle of the chicken although being a homogeneously fast muscle with respect to fibre composition exhibits both fast and slow physiological response properties in its action on the middle ear.

ACKNOWLEDGEMENTS

We are indebted to Dr Jan Lännergren for valuable comments on the manuscript and to Marit Holm and Agneta Jansson for excellent technical assistance. This work was supported by the Eppley Foundation for Research and the Swedish Medical Research Council. E. A. Wallenbergs Stiftelse and Magnus Bergvalls Stiftelse.

ZUSAMMENFASSUNG

Der Einfluß der Stapediusmuskelkontraktionen auf das Mittelohrvolumen und die akustische Impedanz wurde am Huhn *Gallus gallus* untersucht. Der zeitliche Verlauf der Einzelzuckungen bei elektrischer Stimulation wurde als Volumen- und Impedanzänderung gemessen und er erwies sich als weitgehend unabhängig von der Intensität des Stimulus, dessen Kontraktionszeit 22 ms und Relaxationszeit bis zu halber Höhe ebenfalls 22 ms war. Der Stapediusmuskel hatte also den Charakter eines „fast twitch“ Muskels. Langsame Kontraktionskomponenten konnten auch festgestellt werden und zwar in einem langsamen Abfall der Response zur Basislinie und weiterhin in einem Summationseffekt der Response bei repetitiver Stimulation, der bei einer Repetitionsfrequenz von 2,5 Hz sich in den Aufzeichnungen der Volumen- und Impedanzänderungen zu zeigen begann. Der morphologische Charakter war in Übereinstimmung mit dem eines homogenen schnellen Muskels. So wurden nur Fasern mit hoher ATPase Aktivität gefunden, dagegen keine Fasern mit „en grappe“-Endigungen oder multipler Innervation beobachtet. Die langsamen Charakteristiken beruhen wahrscheinlich auf visco-elastischen Komponenten im Mittelohr. Die Annahme liegt nahe, daß der Stapediusmuskel beim Huhnchen ein Analogon zu den beiden Mittelohrmuskeln des *M. stapedius* und dem *M. tensor tympani* bei den Säugetieren ist.

REFERENCES

- Bárány M. 1967. ATPase activity of myosin correlated with muscle shortening. *J Gen Physiol* suppl 50 197.
- Barnett R. J. & Pahlke G. E. 1959. Enzymatic activity in the M band. *J Biophys Biochem Cytol* 6 163.
- Borg E. & Zakrisson, J. E. 1975. The activity of the stapedius muscle in man during vocalization. *Acta Otolaryngol* (Stockh) 79 325.
- Borg E., Counter S. A. & Lännergren J. 1978. Analysis of avian middle ear muscle contractions by strain gauge volume and impedance change techniques. In preparation.
- Counter S. A. & Borg, E. 1979. Physiological activation of the stapedius muscle in *Gallus gallus*. *Acta Otolaryngol* (Stockh) 83 13.
- Dubowitz, W. & Brooke M. H. 1973. *Muscle Biopsy: A Modern Approach*. W. B. Saunders Co. Ltd. London.
- Fernand V. S. V. & Hess A. 1969. The occurrence, structure and innervation of slow and twitch muscle fibers in the tensor tympani and stapedius of the cat. *J Physiol* (Lond) 200 547.
- Gunsberg B. L. & MacKay B. 1960. A histochemical demonstration of two types of motor innervation in avian skeletal muscle. *Histochemistry of Cholinesterase Symposium, Bibl Anat* (Basel) 2 174.
- Golubeva T. B. 1972. The reflex activity of the tympanic muscle in the owl *Asio Otus*. *Zhurn Evol Biol Fisiol* 8 173.
- Henson O. W. 1965. The activity and function of the middle ear muscles in echolocating bats. *J Physiol* (Lond) 180 871.
- Hirayama M. & Daly J. F. 1974. Ultrastructure of middle ear muscle in the rabbit. I. Stapedius muscle. *Acta Otolaryngol* (Stockh) 77 13.
- Möller A. R. 1961. Bilateral contraction of the tympanic muscles in man, examined by measuring acoustic impedance-changes. *Ann Otol* (St. Louis) 70 735.
- Oecklinghaus H. & Schwartzkopff J. 1975. Elektrische Aktivierung der Mittelohrmuskeln beim Star. *Naturwissenschaften* 65 582.
- Padykula H. A. & Herman E. 1955. The specificity of the histochemical method for adenosine triphosphatase. *J Histochem Cytochem* 3 170.
- Pohlman A. G. 1921. The position and functional interpretation of the elastic ligaments in the middle-ear of *Gallus*. *J Morph* 35 229.
- Rydgqvist B. 1978. Triton detergents and the frog neuromuscular end-plate. An electrophysiological and ultrastructural study. *Acta Physiol Scand* 104 82.
- Sinuosescu N. & Sinuosescu M. 1976. Galloylglucosides of low molecular weight as mordant in electron microscopy. I. Procedure and evidence for mordanting effect. *J Cell Biol* 70 608.
- Smith G. 1904. The middle-ear and columella of birds. *Quart J Micr Sci* 48 11.
- Teig E. & Dahl H. 1971. Actomyosin ATPase activity of middle ear muscles in the cat. *Histochemia* 29 1.
- Teig E. 1972. Tension and contraction time of motor units of the middle-ear muscles in the cat. *Acta Physiol Scand* 84 11.
- Wada Y. 1974. Beiträge zur vergleichenden Physiologie des Gehörganges. *Pflügers Arch Ges Physiol* 202 47.
- Erik Borg M.D.
Department of Physiol. ex II
Karolinska Institutet
S 10401 Stockholm S. eden

ULTRASTRUCTURAL CHANGES OF THE NERVE ELEMENTS FOLLOWING DISRUPTION OF THE ORGAN OF CORTI

II Nerve Elements Outside the Organ of Corti

Y Terayama K Kaneko K. Tanaka and K. Kawamoto

From the Department of Otolaryngology School of Medicine Hokkaido University Sapporo and Tohoku University Sendai Japan

(Received August 30 1978)

Abstract Various stages of changes in the nerve fibers, spiral ganglion cells, and satellite cells from the guinea pig cochleas 3 to 137 days after perilymphatic perfusion with streptomycin solution (1 and 20%) were observed with electron microscopy. Initially the axoplasm of the cochlear nerve fibers became swollen or pyknotic. Then, the axons disappeared and myelin lamellae disrupted. The Schwann cells shrank and degenerated, though their basement membranes survived for some time. Regeneration of the cochlear nerve fibers began with extension of axonal sprouts at the site of the basement membrane and surviving Schwann cells. Each still contained only debris. Only one of the axonal sprouts matured for any length. These regenerating cochlear nerve fibers were found in the osseous spiral lamina, modiolus and internal auditory meatus, but these fibers atrophied and disappeared afterward. Retrograde degeneration occurred in the olivo-cochlear bundle. Some of the efferent myelinated fibers also showed temporary regeneration.

Our previously reported findings (Terayama et al. 1977) also showed that the nerve fibers surviving in the atrophic organ of Corti regenerated following the initial stage of degeneration. They became enclosed in the Schwann cells which entered the organ of Corti through the habenula perforata and they developed into myelinated or unmyelinated nerve fibers. The fibers became mature but finally atrophied and disappeared. In the less damaged organ of Corti invasion of Schwann cells and regeneration of the nerve fibers were not observed in spite of the loss of a considerable number of nerve fibers in the organ of Corti.

The forementioned studies are mainly confined to the area from the spiral ganglion to the organ of Corti. The present study was made in order to observe the ultrastructural changes occurring in the nerve fibers and spiral ganglion cells in areas from the osseous spiral lamina to the internal auditory meatus of the same cochleas as used in our previous study.

The bipolar spiral ganglion cell has two branches: one extending centrally to the cochlear nucleus and the other extending peripherally to the organ of Corti. Disruption of the organ of Corti or transection of the cochlear nerve in the internal auditory meatus was believed to induce degeneration and cause disappearance of almost all the cochlear nerve fibers and spiral ganglion cells as a result of retrograde degeneration. Recent studies however revealed regeneration of a number of unmyelinated and myelinated nerve fibers following degeneration of the organ of Corti from various causes or transection of the cochlear nerve in the internal auditory meatus (Johnson & Hawkins 1977; Lim 1976; Spoendlin & Suter 1976; Wright 1976).

MATERIALS AND METHOD

Young guinea pigs weighing from 200 to 300 g were used. Under nembutal anesthesia streptomycin solution (SM) was gently perfused into the scala tympani through the round window membrane until the solution flowed out of a hole drilled adjacent to the oval window. The SM was made of a mixture of equal vol-

malian stapedius in that they are both capable of controlling the vibration pattern at the oval window (Oecklinghaus & Schwartzkopff 1975). In addition like the mammalian tensor tympani it also directly influences the position of the eardrum and thus the pressure conditions in the middle ear.

In conclusion the stapedius muscle of the chicken although being a homogeneously fast muscle with respect to fibre composition exhibits both fast and slow physiological response properties in its action on the middle ear.

ACKNOWLEDGEMENTS

We are indebted to Dr Jan Lännergren for valuable comments on the manuscript and to Marit Holm and Agneta Jansson for excellent technical assistance. This work was supported by the Eppley Foundation for Research and the Swedish Medical Research Council, K. A. Wallenbergs Stiftelse and Magnus Bergvalds Stiftelse.

ZUSAMMENFASSUNG

Der Einfluß der Stapediusmuskelkontraktionen auf das Mittelohrvolumen und die akustische Impedanz wurde am Hähnchen *Gallus gallus* untersucht. Der zeitliche Verlauf der Einzelzuckungen bei elektrischer Stimulation wurde als Volumen- und Impedanzänderung gemessen und er erwies sich als weitgehend unabhängig von der Intensität des Stimulus dessen Kontraktionszeit 22 ms und Relaxationszeit bis zu halber Höhe ebenfalls 22 ms war. Der Stapediusmuskel hatte also den Charakter eines fast twitch Muskels. Langsame Kontraktionskomponenten konnten auch festgestellt werden und zwar in einem langsamen Abfall der Response zur Basislinie und weiterhin in einem Summationseffekt der Response bei repetitiver Stimulation der bei einer Repetitionsfrequenz von 2.5 Hz sich in den Aufzeichnungen der Volumen- und Impedanzänderungen zu zeigen begann. Der morphologische Charakter war in Übereinstimmung mit dem eines homogenen schnellen Muskels. So wurden n = 1 Fasern mit hoher ATPase Aktivität gefunden dagegen keine Fasern mit „en grappe“ Endigungen oder multipler Innervation beobachtet. Die langsamen Charakteristiken beruhen wahrscheinlich auf visco-elastischen Komponenten im Mittelohr. Die Annahme liegt nahe daß der Stapediusmuskel beim Hähnchen ein Analogon zu den beiden Mittelohrmuskeln dem M. stapedius und dem M. tensor tympani bei den Säugetieren ist.

REFERENCES

- Bárdny M. 1967 ATPase activity of myosin correlated with muscle shortening. *J Gen Physiol* suppl 50 197.
- Barnett R. J. & Palade G. E. 1959 Enzymatic activity in the M band. *J Biophys Biochem Cytol* 6 163.
- Borg E. & Zakrisson J. E. 1975 The activity of the stapedius muscle in man during vocalization. *Acta Otolaryngol* (Stockh) 79 325.
- Borg E., Counter S. A. & Lännergren J. 1978. Analysis of avian middle ear muscle contractions by strain gauge volume and impedance change techniques in preparation.
- Counter S. A. & Borg E. 1979 Physiological activation of the stapedius muscle in *Gallus gallus*. *Acta Otolaryngol* (Stockh) 88 13.
- Dubowitz, W. & Brooke M. H. 1973 *Muscle Biopsy: A Modern Approach*. W. B. Saunders Co. Ltd. London.
- Fernand V. & Hess A. 1969 The occurrence, structure and innervation of slow and twitch muscle fibers in the tensor tympani and stapedius of the cat. *J Physiol* (Lond) 200 547.
- Ginsborg B. L. & MacKay B. 1960 A histochemical demonstration of two types of motor innervation in avian skeletal muscle. *Histochemistry of Cholinesterase Symposium Bibl Anat* (Basel) 2 174.
- Golubeva T. I. 1972. The reflex activity of the tympanic muscle in the owl *Asio Otus*. *Zhurn Evol Biol Fiziol* 8 173.
- Henson O. W. 1965 The activity and function of the middle ear muscles in echolocating bats. *J Physiol* (Lond) 180 871.
- Hirayama M. & Daly J. F. 1974 Ultrastructure of middle ear muscle in the rabbit I. Stapedius muscle. *Acta Otolaryngol* (Stockh) 77 13.
- Møller A. R. 1961 Bilateral contraction of the tympanic muscles in man examined by measuring acoustic impedance-changes. *Ann Otol* (St Louis) 70 735.
- Oecklinghaus H. & Schwartzkopff J. 1975 Elektrische Aktivierung der Mittelohrmuskeln beim Star. *Neurowissenschaften* 65 582.
- Padykula, H. A. & Herman E. 1955 The specificity of the histochemical method for adenosine triphosphatase. *J Histochem Cytochem* 3 170.
- Pohlman A. G. 1971 The position and functional interpretation of the elastic ligaments in the middle-ear of *Gallus J Morph* 35 229.
- Rydqvist H. 1978 Triton detergents and the frog neuromuscular end-plate: An electrophysiological and ultrastructural study. *Acta Physiol Scand* 104 82.
- Simionescu N. & Simionescu M. 1976. Galloylglucosides of low molecular weight as mordant in electron microscopy. I. Procedure and evidence for mordanting effect. *J Cell Biol* 70 608.
- Smith G. 1904 The middle-ear and columella of birds. *Quart J Microsc* 48 11.
- Teig, E. & Dahl H. 1971 Action of middle ear muscles in the chicken. *Acta Physiol Scand* 84 11.
- Teig E. 1977 Tension in units of the middle-ear in the chicken. *Acta Physiol Scand* 84 11.
- Wada Y. 1974 Beiträge des Gebärganges. *Pflügers Arch* 341 11.
- Erik Borg M.D. Department of Physiology Karolinska Institutet S-10401 Stockholm

ULTRASTRUCTURAL CHANGES OF THE NERVE ELEMENTS FOLLOWING DISRUPTION OF THE ORGAN OF CORTI

II Nerve Elements Outside the Organ of Corti

Y. Terayama, K. Kaneko, K. Tanaka and K. Kawamoto

From the Department of Otolaryngology, School of Medicine, Hokkaido University, Sapporo and Tohoku University, Sendai, Japan

(Received August 30, 1978)

Abstract. Various stages of changes in the nerve fibers, spiral ganglion cells, and satellite cells from the guinea pig cochlea 3 to 137 days after perilymphatic perfusion with streptomycin solution (1 and 20%) are observed electron microscopically. Initially the axoplasm of the cochlear nerve fibers became swollen or pyknotic. Then the axon disappeared and myelin lamellae disrupted. The Schwann cells shrank and degenerated, though their basement membranes survived for some time. Regeneration of the cochlear nerve fibers began with extension of axonal sprouts into the tube of the basement membrane and surviving Schwann cells, which still contained myelin debris. Only one of the axonal sprouts matured for myelination. These regenerating cochlear nerve fibers were found in the osseous spiral lamina, modiolus and internal auditory meatus, but these fibers atrophied and disappeared afterward. Retrograde degeneration occurred in the olivo-cochlear bundle. Some of the efferent myelinated fibers also showed temporary regeneration.

The bipolar spiral ganglion cell has two branches, one extending centrally to the cochlear nucleus and the other extending peripherally to the organ of Corti. Disruption of the organ of Corti or transection of the cochlear nerve in the internal auditory meatus was believed to induce degeneration and cause disappearance of almost all the cochlear nerve fibers and spiral ganglion cells as a result of retrograde degeneration. Recent studies, however, revealed regeneration of a number of demyelinated and myelinated nerve fibers following degeneration of the organ of Corti from various causes or transection of the cochlear nerve in the internal auditory meatus (Johnson & Hawkins 1977; Lim 1976; Spoendlin & Ster 1976; Wright 1976).

Our previously reported findings (Terayama et al. 1977) also showed that the nerve fibers surviving in the atrophic organ of Corti regenerated following the initial stage of degeneration. They became enclosed in the Schwann cells which entered the organ of Corti through the habenula perforata and they developed into myelinated or unmyelinated nerve fibers. The fibers became mature but finally atrophied and disappeared. In the less damaged organ of Corti, invasion of Schwann cells and regeneration of the nerve fibers were not observed in spite of the loss of a considerable number of nerve fibers in the organ of Corti.

The forementioned studies are mainly confined to the area from the spiral ganglion to the organ of Corti. The present study was made in order to observe the ultrastructural changes occurring in the nerve fibers and spiral ganglion cells in areas from the osseous spiral lamina to the internal auditory meatus of the same cochleae as used in our previous study.

MATERIALS AND METHOD

Young guinea pigs weighing from 200 to 300 g were used. Under nembutal anesthesia, streptomycin solution (SM) was gently perfused into the scala tympani through the round window membrane until the solution flowed out of a hole drilled adjacent to the oval window. The SM was made of a mixture of equal vol-



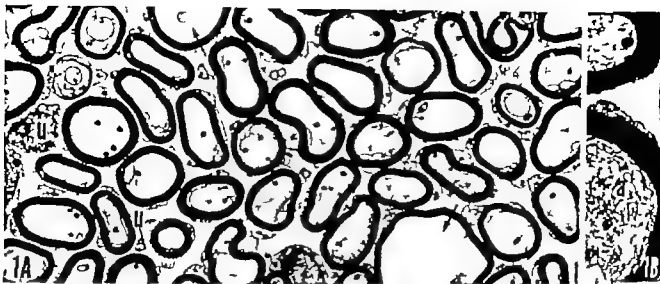

Fig 1 7 days after perfusion 20% SM Cochlear nerve fibers in the modiolus (A) Degenerating fibers (arrows) are scattered Among the myelinated fibers are a small

number of unmyelinated fibers ($\times 5100$) (B) Telodendrial-like organelles in the axoplasm (a) probably an early sign of degeneration $\times 10200$

umes of dihydrostreptomycin and streptomycin sulfate diluted in Ringer's solution at two different concentrations 2% and 20%

In the first group 28 cochleae from 18 animals were perfused with 20% SM solution

The postoperative survival time of the animals ranged from 3 to 137 days In the second group 8 cochleae from 4 animals were perfused with 2% SM solution by the same procedure used for the first group The survival

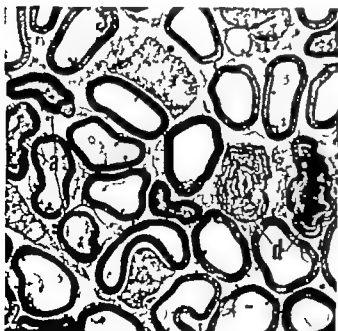

Fig 2 12 days after perfusion 20% SM Cochlear nerve trunk in the internal auditory meatus. The number of degenerating fibers has increased Some of them show evenly dense axoplasm (a) Others have lost axons and contain disintegrated myelin lamellae (d) An arrow indicates myelinating fiber with a thin myelin sheath $\times 5100$

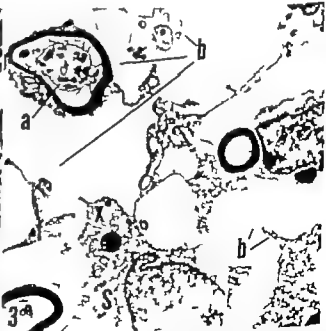

Fig 3 12 days after perfusion 20% SM A shrunken satellite cell (S) shows twigs-like processes (b) loosely surrounded by the basement membrane (b) In a branch (a) of a spiral ganglion cell dense bodies are accumulated f fibrocyte $\times 7200$ The inset is an enlargement of a process (x) $\times 16000$



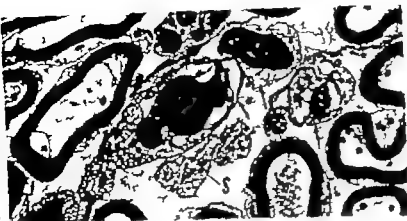

Fig. 4. 17 days after perfusion, 20% SM. The cochlear nerve in the modiolus. Second turn. A Schwann cell (S) lost both axons and myelin lamellae. Arrows indicate Schwann cells still enclosing myelin debris. 6120.

time of the animals was 31 to 76 days. In the third group 16 cochleae were perfused with Ringer's solution only. The animals were sacrificed 7 to 137 days postoperatively.

All specimens were fixed either by intra-aortic perfusion with 2.5% cacodylate buffered glutaraldehyde solution at pH 7.4 or by perilymphatic perfusion through the round window. The cochleae were removed and postfixed in 1% phosphate-buffered osmium tetroxide for one hour.

In this study the specimens fixed by intra-aortic perfusion were mainly used because the nervous tissues outside the organ of Corti were insufficiently fixed by perilymphatic perfusion. The specimens were dehydrated in acetone and embedded in Epon 812. Sectioning was done with an LKB Ultratome. The sections were double stained with uranyl acetate and lead citrate and were observed under electron microscope.

FINDINGS

The findings in animals perfused with 20% SM are as follows. Three days after perfusion, a few spiral ganglion cells showed myelin figures, vacuoles and granulated spherical bodies in their perikaryon as early signs of degeneration. The cochlear nerve fibers in the modiolus, however, did not yet show degeneration. The organ of Corti at this stage kept its normal contour but there was a loss of outer hair cells.

Four days after perfusion, Schwann cells entered the organ of Corti through the basilar perforate.

Seven days after perfusion, nerve fibers in the collapsed organ of Corti were enclosed by Schwann cells. The axons of the fibers showed extension and sprouting. In the area central to the organ of Corti, macrophages were scattered among the spiral ganglion cells. Some of the ganglion cells exhibited shrinkage of their cell bodies and decrease of endoplasmic reticulum and Golgi apparatus. Infolding of the cell membrane was found. Satellite cells were also severely degenerated. In the osseous spiral lamina, modiolus and internal auditory meatus, clear and swollen axoplasm of the nerve fibers was randomly observed (Fig. 1A). Many elongated tubular organelles appeared in the axoplasm (Fig. 1B).

From 10 to 14 days after perfusion, the organ of Corti collapsed into a mass containing debris, tectorial membrane, macrophages, fibrocytes and remaining nerve fibers. These nerve fibers already developed into myelinated or unmyelinated fibers. In the modiolus and internal auditory meatus, macrophages began to infiltrate the nerve fibers. They digested various debris within the vacuoles in the cytoplasm. Degenerating nerve fibers were distributed evenly in the cochlear nerve. The degeneration was shown as clear and swollen axoplasm with lysis of mitochondria or as dense axoplasm (Fig. 2). Then the nerve fibers

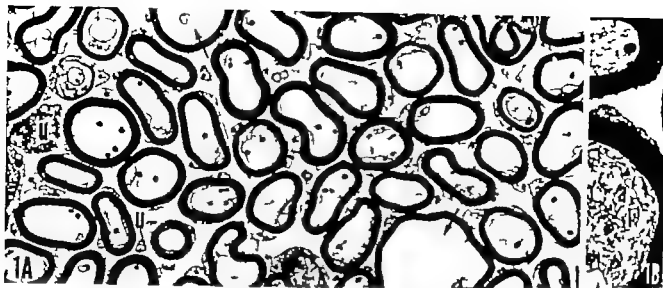

Fig 1 7 days after perfusion 20% SM Cochlear nerve fibers in the modiolus (A) Degenerating fibers (arrows) are scattered Among the myelinated fibers are a small

number of unmyelinated fibers (μ) $\times 5100$ (B) Tubelike organelles in the axoplasm (α) probably an early sign of degeneration $\times 10700$

umes of dihydrostreptomycin and streptomycin sulfate diluted in Ringer's solution at two different concentrations 2% and 20%

In the first group 28 cochleae from 18 animals were perfused with 20% SM solution

The postoperative survival time of the animals ranged from 3 to 137 days In the second group 8 cochleae from 4 animals were perfused with 2% SM solution by the same procedure used for the first group The survival

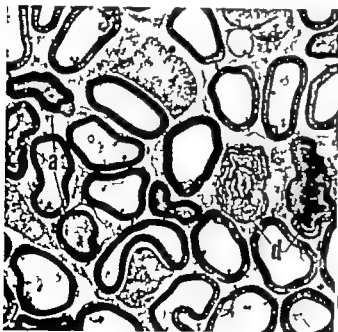

Fig 2 1 days after perfusion 20% SM Cochlear nerve trunk in the internal auditory meatus The number of degenerating fibers has increased Some of them show evenly dense axoplasm () Others have lost axons and contain disintegrated myelin lamellae (d) An arrow indicates myelinating fiber with a thin myelin sheath $\times 5100$



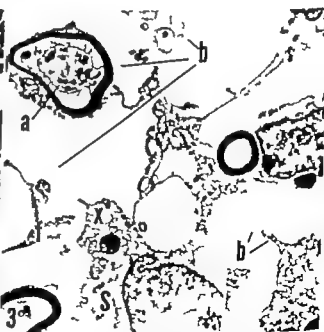

Fig 3 12 days after perfusion 20% SM A shrunken satellite cell (S) shows twig-like processes It is loosely surrounded by the basement membrane (b) In a branch () of spiral ganglion cell dense bodies are accumulated f fibrocyte $\times 7200$ The i set is an enlargement of a process (x) $\times 16000$



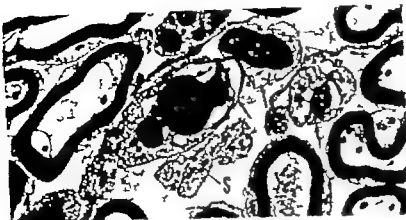

Fig. 4. 17 days after perfusion 20% SM. The cochlear nerve in the modiolus. Second turn. A Schwann cell (S) has both axons and myelin lamellae. Arrow indicates Schwann cells still enclosing myelin debris. 6120

time of the animals was 31 to 76 days. In the third group 16 cochleae were perfused with Ringer's solution only. The animals were sacrificed 7 to 137 days postoperatively.

All specimens were fixed either by intra-aortic perfusion with 2.5% cacodylate buffered glutaraldehyde solution at pH 7.4 or by perilymphatic perfusion through the round window. The cochleae were removed and postfixed in 1% phosphate-buffered osmium tetroxide for one hour.

In this study the specimens fixed by intra-aortic perfusion were mainly used because the nervous tissues outside the organ of Corti were insufficiently fixed by perilymphatic perfusion. The specimens were dehydrated in acetone and embedded in Epon 812. Sectioning was done with an LKB Ultratome. The sections were double stained with uranyl acetate and lead citrate and were observed under the electron microscope.

FINDINGS

The findings in animals perfused with 20% SM were as follows. Three days after perfusion a few spiral ganglion cells showed myelin figures, vacuoles and granulated spherical bodies of their perikaryon as early signs of degeneration. The cochlear nerve fibers in the modiolus however did not yet show degeneration. The organ of Corti at this stage kept its normal contour but there was a loss of outer hair cells.

Four days after perfusion Schwann cells entered the organ of Corti through the haubenula perforata.

Seven days after perfusion nerve fibers in the collapsed organ of Corti were enclosed by Schwann cells. The axons of the fibers showed extension and sprouting. In the area central to the organ of Corti macrophages were scattered among the spiral ganglion cells. Some of the ganglion cells exhibited shrinkage of their cell bodies and decrease of endoplasmic reticulum and Golgi apparatus. Infolding of the cell membrane was found. Satellite cells were also severely degenerated. In the osseous spiral lamina, modiolus and internal auditory meatus clear and swollen axoplasm of the nerve fibers was randomly observed (Fig. 1A). Many elongated tubular organelles appeared in the axoplasm (Fig. 1B).

From 10 to 14 days after perfusion the organ of Corti collapsed into a mass containing debris, tectorial membrane, macrophages, fibrocytes and remaining nerve fibers. These nerve fibers already developed into myelinated or unmyelinated fibers. In the modiolus and internal auditory meatus macrophages began to infiltrate the nerve fibers. They digested various debris within the vacuoles in the cytoplasm. Degenerating nerve fibers were distributed evenly in the cochlear nerve. The degeneration was shown as clear and swollen axoplasm with lysis of mitochondria or as dense axoplasm (Fig. 2). Then the nerve fibers

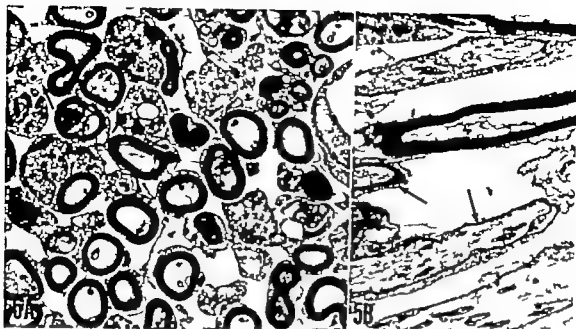

Fig. 5 Nerve fibers in the osseous spiral lamina of the second turn. Spiral section (A) 17 days after perfusion 70% SM. Fiber population is still dense. Nerve fibers in various stages of degeneration and regeneration are observed. A few fibers show axonal sprouting associated with myelin debris (arrows). Regenerating myelinated

fibers cannot be distinguished from proper unmyelinated fibers unless their Schwann cells still contain myelin debris. $\times 3470$. (B) 20 days after perfusion 70% SM. Two fibers (arrows) spirally coursing have thin myelinating sheaths. $\times 4900$.

which showed disappearance of axons and disrupted myelin lamellae increased in number (Fig. 2). The Schwann cells displayed hypertrophy. The population of nerve fibers in the osseous spiral lamina and cochlear nerve trunk was still dense.

Although very rare, some fibers began myelination of the newly developed axons 12 days after SM perfusion. They were recognizable by the thin myelin sheath encircling the axon (Fig. 2) as described below. The degenerative changes in the spiral ganglion cells and their satellite cells were more prominent than in the earlier stage. They often shrank into a mass composed only of protoplasm with twig-like processes and were loosely surrounded by basement membrane (Fig. 3). In this stage, spiral ganglion cells with normal appearance were still frequently encountered.

In a 14-day specimen, a small number of degenerating nerve fibers was also observed in the olivo-cochlear bundle. Among the intact nerve fibers, several shrunken Schwann cells

with loose and folded basement membranes were found.

From 17 to 20 days after SM perfusion, the nerve fibers remaining in the organ of Corti did not show any signs of degeneration and maturation was in progress. In the cochlear nerve trunk, Schwann cells which had lost their axons and myelin lamellae increased (Fig. 4). Throughout the areas observed, empty spots were found sparsely distributed among the degenerating nerve fibers and ganglion cells. Fiber density in the osseous spiral lamina was still unchanged but the number of intact fibers was reduced (Fig. 5A).

In a 20-day specimen, signs of regeneration were prominent. Numerous Schwann cells enclosed multiple sprouts of newly developed axonal processes and occupied the spaces between myelinated fibers. Thus the cochlear nerve, which is normally composed of almost exclusively myelinated fibers, appeared to be mainly composed of unmyelinated fibers (Fig. 6). Some of the regenerating fibers showed a

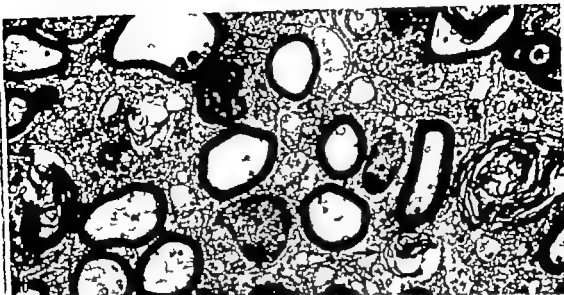

Fig. 6 20 days after perfusion, 20% SMI. Cross section of the cochlear nerve track in the lateral auditory meatus shows stage of axonal sprouting. The cochlear nerve which normally consists of myelinated fibers appears to

be mixed with unmyelinated fibers. Co-existence of myelin debris and axonal sprout in same Schwann cell (arrow) is occasionally seen. $\times 6000$

co-existence of axonal sprouts with debris of myelin lamellae derived from the original myelin sheath within the same Schwann cell (Figs 6-8). The co-existence of myelin debris made it easy to distinguish regenerating myelinated fibers from unmyelinated fibers. In the osseous spiral lamina nerve fibers with axonal sprouts and myelinating fibers were often found in both radial and spiral fibers

(Figs 5A-5B). The myelin lamellae of the myelinating fibers were still small in number.

Until this period the nerve fibers of the obvo-cochlear bundle in Rosenthal's canal and internal auditory meatus demonstrated only a small number of degenerated fibers. Fiber density of the bundle did not appear to be greatly reduced (Fig. 7A). Only a few myelinated fibers showed signs of regeneration



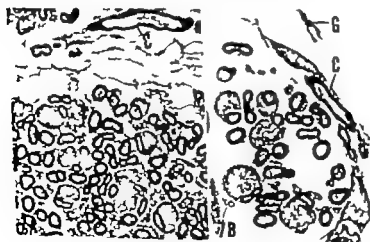

Fig. 7 Efferent fibers in the intra-ganglionic spiral bundle in the first turn, 20% SMI. Only few cochlear nerve fibers (C) survive. (A) 20 days after perfusion. Fiber population is still dense. $\times 1000$. (B) 35 days after perfusion, 20% SMI. Decrease in density of fibers is prominent. G shrinking ganglion cell $\times 1000$.

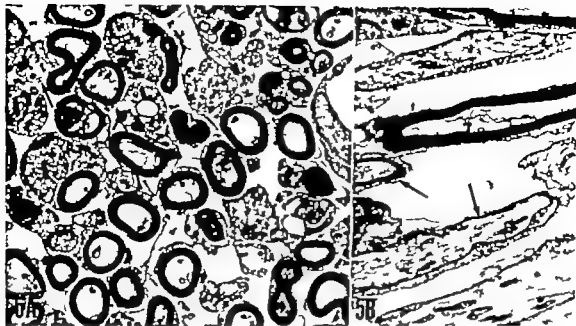

Fig 5 Nerve fibers in the osseous spiral lamina of the second turn. Spiral section (A) 17 days after perfusion 20% SM. Fiber population is still dense. Nerve fibers in various stages of degeneration and regeneration are observed. A few fibers show axonal sprouting associated with myelin debris (arrows). Regenerating myelinated

fibers cannot be distinguished from proper unmyelinated fibers unless their Schwann cells still contain debris. $\times 3420$ (B) 20 days after perfusion 20% SM. Fibers (arrows) sparsely coursing have thin myelin sheaths. $\times 4500$

which showed disappearance of axons and disrupted myelin lamellae increased in number (Fig 2). The Schwann cells displayed hypertrophy. The population of nerve fibers in the osseous spiral lamina and cochlear nerve trunk was still dense.

Although very rare, some fibers began myelination of the newly developed axons 12 days after SM perfusion. They were recognizable by the thin myelin sheath encircling the axon (Fig 2) as described below. The degenerative changes in the spiral ganglion cells and their satellite cells were more prominent than in the earlier stage. They often shrank into a mass composed only of protoplasm with twig-like processes and were loosely surrounded by basement membrane (Fig 3). In this stage, spiral ganglion cells with normal appearance were still frequently encountered.

In a 14-day specimen, a small number of degenerating nerve fibers was also observed in the olivo-cochlear bundle. Among the intact nerve fibers, several shrunken Schwann cells

with loose and folded basement membrane were found.

From 17 to 20 days after SM perfusion, nerve fibers remaining in the organ of Corti not show any signs of degeneration. Maturation was in progress. In the cochlear nerve trunk, Schwann cells which had their axons and myelin lamellae increased (Fig 4). Throughout the areas observed, empty spots were found sparsely distributed among the degenerating nerve fibers and ganglion cells. Fiber density in the osseous spiral lamina was still unchanged but the number of intact fibers was reduced (Fig 5A).

In a 20-day specimen, signs of regeneration were prominent. Numerous Schwann cells closed multiple sprouts of newly developed axonal processes and occupied the spaces between myelinated fibers. Thus the cochlear nerve, which is normally composed of almost exclusively myelinated fibers, appeared to be mainly composed of unmyelinated fibers (Fig 6). Some of the regenerating fibers showed

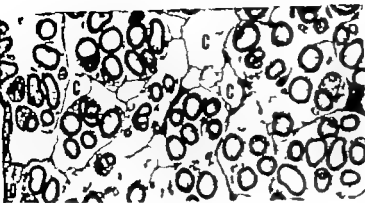

Fig 10 137 days after perfusion with 20% SM. Cross section of the cochlear nerve in the internal auditory meatus. Note diminution of fibers and shrinkage and vacancy of endoneurial compartments (C). $\times 17930$.

cochlear nerve trunk was reduced in diameter. The efferent olivo-cochlear bundle could not be found in the internal auditory meatus of the 137-day specimen. In Rosenthal's canal a small number of ganglion cells and nerve fibers still remained. They were scattered in an almost empty space with fibrocytes and fine collagen fibrils (Fig. 11).

The organ of Corti of the control animals perfused with Ringer's solution or 2% SM did not show collapse. The outer and inner hair cells were missing and were replaced by supporting cells. Although nerve fibers were markedly reduced in number, regeneration of the nerve fibers and invasion of Schwann cells into the organ of Corti were not found.

In the areas central to the organ of Corti of the control animals, degeneration and disappearance of the cochlear nerve fibers and ganglion cells were only sporadic. Degenerative

and regenerative processes of the nerve fibers and ganglion cells were the same as those after perfusion with 20% SM, but in lesser extent and milder grade. Regenerating fibers were more frequently found in the modiolus and internal auditory meatus than in the 20% SM group. In the olivo-cochlear bundle degenerating fibers were rarely found (Fig. 12).

DISCUSSION

Degenerative and regenerative processes of myelinated and unmyelinated fibers of the peripheral nerves at the fine structural level have been already established in various kinds of nerves of various species (Wechsler & Hager 1962; Nathanson & Pease 1963a, 1963b; Wettstein et al. 1963; Lampert, 1967; Haftek & Thomas 1968; Dyck & Hopkins 1972; Bray & Aguayo 1974; Murray 1976). The results of

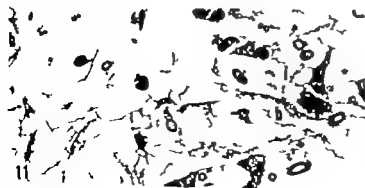

Fig 11 137 days post perfusion with 20% SM. Radial section of Rosenthal's canal, second turn. The area (f) was previously occupied by the intraganglionic spiral bundle. A small number of nerve fibers still survives. Thicker fibers are afferent, thinner are efferent. In this area, no ganglion cells remain. b bone. $\times 11315$.



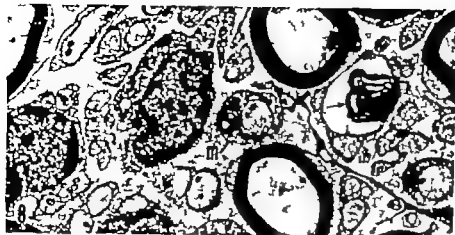

Fig. 8 35 days after perfusion 70% SM. A cross section of the cochlear nerve trunk in the internal auditory meatus shows stage of premyelination. Note decrease in number of axon sprouts enclosed in a single Schwann cell as a preparation for the myelination of one of the sprouts in a single Schwann cell. Thin arrows indicate myelin debris and thick arrows disappearing fibers with loose basement membranes. *m* myelinating fiber $\times 7470$

It was not possible to identify the regenerating unmyelinated fibers in the olivo-cochlear bundle because both regenerating myelinated and unmyelinated fibers at the stage of axonal sprouting were similar in appearance to normal unmyelinated fibers as reported by other authors (Dyck & Hopkins 1972; Bray & Aguayo 1974).

In a 35-day specimen the nerve fibers remaining in the organ of Corti had completely matured into myelinated or unmyelinated fibers. The latter often contained clusters of cored and agranulated vesicles in the axoplasm.

In the cochlear nerve trunk regenerating unmyelinated fibers were still abundant but most of them enclosed only one or two axons as shown in Fig. 8. Such decrease in number of axons in a Schwann cell would indicate a suppression of surplus axonal sprouts in the

premyelination stage. Myelinating axons were more frequently found than in the earlier stage (Figs 8, 9). Despite the fact that regeneration was in progress the total number of cochlear nerve fibers and ganglion cells steadily decreased throughout the observed areas. The nerve fibers in the olivo-cochlear bundle especially unmyelinated fibers also became markedly sparse during this period (Figs 7E, 11).

In the 64- and 137-day specimen the matured fibers remaining in the organ of Corti became thinner, probably due to atrophy. In the modiolus and internal auditory meatus the number of cochlear nerve fibers was so reduced that the endoneurial compartments in which bundles of nerve fibers were bordered by processes of fibrocytes became very small and frequently contained only a few nerve fibers or none at all (Fig. 10). Thus the whole

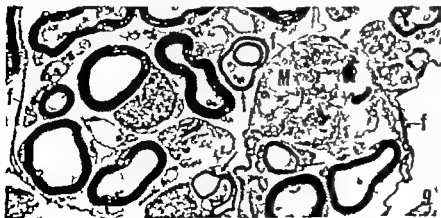

Fig. 11 64 days after perfusion 70% SM. Cross section of the cochlear nerve in the internal auditory meatus showing shrinkage of endoneurial compartments and new myelinated fibers with thin myelin sheath (arrows). *f* macrophage as endoneurial border $\times 5575$

nerves composed of purely myelinated or unmyelinated fibers since both myelinated and unmyelinated fibers mimic normal unmyelinated fibers at a certain stage of regeneration. Thus regenerating fibers are difficult to identify in a mixed nerve.

In our present study changes of the cochlear nerve fibers following disruption of the organ of Corti correspond well to the degenerative and regenerative changes observed in other peripheral nerve fibers. Contrary to nerves injured by crushing however the regenerated nerve fibers in this experiment survived only temporarily. The nerve fibers in the organ of Corti osseous spiral lamina, modiolus and internal auditory meatus progressively atrophied and decreased in number before and after maturation.

The modality of regeneration in the organ of Corti and in the areas central to this structure seemed somewhat different. In the disrupted organ of Corti surviving nerve axons extended were ensheathed by Schwann cells and matured whereas, in the modiolus and internal auditory meatus the axons of the cochlear nerve fibers disappeared and then new axonal sprouts extended into the band of Boengner. This is possibly one reason why the regenerative process in the organ of Corti precedes that outside the organ.

Identification of nerve fibers regenerated in the disrupted organ of Corti is of interest since if regenerating fibers are efferent they might be available for electrical stimulation by means of cochlear implant. Johnson and Hawkins (1977) and Wright (1976) using light microscopy found a few myelinated fibers in the degenerated organ of Corti of the genta mycin-intoxicated guinea pig, Dalmatian dog, and noise-exposed guinea pig. They thought that the myelinated nerve fibers would regenerate from spiral ganglion cells. Lam (1976) using the electron microscope observed regenerated unmyelinated nerve fibers in the osseous spiral lamina after kanamycin intoxication and assumed that the fibers were derived from type II unmyelinated spiral gan-

glion cells. After transection of the cochlear nerve in the internal auditory meatus of cats Spoendlin & Suter (1976) found much proliferation of the nerve fibers in the organ of Corti and the regenerating myelinated fibers crossing the spiral ganglion cells. They considered that the former fibers showed a ramification of afferent terminals and the latter were efferent fibers.

In our previous study (Terayama et al 1977) we thought that the regenerating myelinated and unmyelinated fibers in the collapsed organ of Corti were mainly the terminal portions of the efferent olivo-cochlear bundle since the nerve cells which are the nutritional source of the bundle would remain intact in the brain stem and the regenerated unmyelinated axons showed typical features of efferent fibers such as varicose enlargements and accumulation of vesicles.

In the present study regenerating myelinated fibers were randomly scattered in the intraganglionic spiral bundle and in the spirally coursing fibers in the osseous spiral lamina. In the osseous spiral lamina afferent and efferent fibers take radial and spiral courses respectively (Terayama et al 1969). These findings therefore support our previous assumption on regeneration of the efferent fibers.

At the later stage however prominent decrease of nerve fibers in the olivo-cochlear bundle was observed. This means that retrograde degeneration occurred in these fibers as previously suggested (Spoendlin 1975; Terayama et al 1977). In the control cochlea perfused with 2% SM most of the nerve fibers in the olivo-cochlear bundle survived although nerve fibers in the organ of Corti were markedly reduced in number. Therefore the extent of the retrograde degeneration seems to depend upon the grade of damage to the organ of Corti.

As to the cochlear nerve fibers regeneration could be easily recognized in the modiolus and internal auditory meatus since the cochlear nerve in these areas follows a separate course from other nerves and is almost exclusively

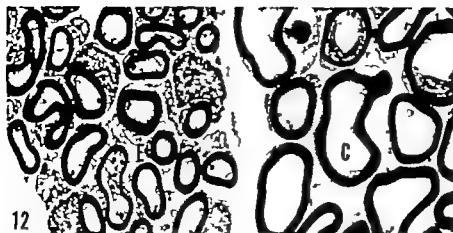

Fig 12 50 days postperfusion with 94 SM as a control Cross section of the cochlear nerve (C) and efferent olivo-cochlear bundle (E) in the internal auditory meatus Fiber population of the olivo-cochlear bundle is almost unchanged. $\times 3485$

these studies are summarized as follows and illustrated in Fig 13 by our findings. As the first sign of degeneration of myelinated fibers the axon of a nerve fiber becomes swollen and empty or evenly dense (Fig 13-2). Then the axon disappears and the myelin sheath disintegrates (Fig 13-3). If degeneration proceeds the Schwann cell decreases in size (Fig 13-4) and finally disappears leaving only the basement membrane (Fig 13-5) which also disappears later. If the nerve fiber survives and regenerates multiple axonal sprouts extend into the tube of the basement membrane and remaining Schwann cells. The tube is called band of Büngner (Figs 13-6-7). Therefore

the regenerating myelinated fibers in this stage appear as if they are unmyelinated fibers which normally enclose many axons in a single Schwann cell. Only one of these axons however becomes myelinated (Fig 13-8) and the remainder are suppressed and absorbed. The regenerative process of unmyelinated nerve fibers is principally similar in myelinated ones except for myelination and number of axons in a Schwann cell (Dyck & Hopkins 1972; Bray & Aguayo 1974). Further maturation completes the regeneration by increasing the diameter of axons and number of myelin lamellae.

These studies were so far made on the

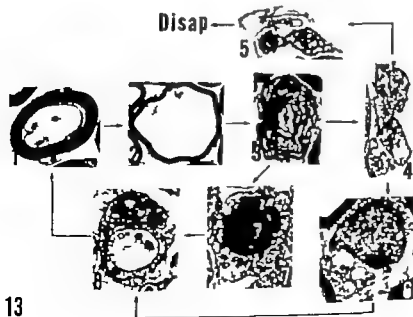

Fig 13 Sequential representation of degeneration and regeneration processes of the cochlear nerve fibers. For details see text: 1-3, 4-5 degeneration; 4-6, 8-1 and 3-7 regeneration and maturation. Disap disappearance.

nerves composed of purely myelinated or unmyelinated fibers since both myelinated and unmyelinated fibers mimic normal unmyelinated fibers at a certain stage of regeneration. Thus regenerating fibers are difficult to identify in a mixed nerve.

In our present study changes of the cochlear nerve fibers following disruption of the organ of Corti correspond well to the degenerative and regenerative changes observed in other peripheral nerve fibers. Contrary to nerves injured by crushing, however, the regenerated nerve fibers in this experiment survived only temporarily. The nerve fibers in the organ of Corti, osseous spiral lamina, modiolus and internal auditory meatus progressively atrophied and decreased in number before and after maturation.

The modality of regeneration in the organ of Corti and in the areas central to this structure seemed somewhat different. In the disrupted organ of Corti surviving nerve axons extended, were ensheathed by Schwann cells and matured, whereas in the modiolus and internal auditory meatus the axons of the cochlear nerve fibers disappeared and then new axonal sprouts extended into the band of Buenger. This is possibly one reason why the regenerative process in the organ of Corti precedes that outside the organ.

Identification of nerve fibers regenerated in the disrupted organ of Corti is of interest since if regenerating fibers are afferent they might be available for electrical stimulation by means of cochlear implant. Johnsson and Hawkins (1972) and Wright (1976) using light microscopy found a few myelinated fibers in the degenerated organ of Corti of the gentamycin-intoxicated guinea pig, Dalmatian dog, and noise-exposed guinea pig. They thought that the myelinated nerve fibers would regenerate from spiral ganglion cells. Lim (1976) using the electron microscope observed regenerated unmyelinated nerve fibers in the osseous spiral lamina after kanamycin intoxication and assumed that the fibers were derived from type II unmyelinated spiral gan-

glion cells. After transection of the cochlear nerve in the internal auditory meatus of cats, Spoendlin & Suter (1976) found much proliferation of the nerve fibers in the organ of Corti and the regenerating myelinated fibers crossing the spiral ganglion cells. They considered that the former fibers showed a ramification of afferent terminals and the latter were efferent fibers.

In our previous study (Terayama et al. 1977) we thought that the regenerating myelinated and unmyelinated fibers in the collapsed organ of Corti were mainly the terminal portions of the efferent olivo-cochlear bundle since the nerve cells which are the nutritional source of the bundle would remain intact in the brain stem and the regenerated unmyelinated axons showed typical features of efferent fibers such as varicose enlargements and accumulation of vesicles.

In the present study regenerating myelinated fibers were randomly scattered in the intraganglionic spiral bundle and in the spirally coursing fibers in the osseous spiral lamina. In the osseous spiral lamina, afferent and efferent fibers take radial and spiral courses respectively (Terayama et al. 1969). These findings therefore support our previous assumption on regeneration of the efferent fibers.

At the later stage, however, prominent decrease of nerve fibers in the olivo-cochlear bundle was observed. This means that retrograde degeneration occurred in these fibers as previously suggested (Spoendlin 1975; Terayama et al. 1977). In the control cochlea perfused with 1% SM, most of the nerve fibers in the olivo-cochlear bundle survived although nerve fibers in the organ of Corti were markedly reduced in number. Therefore the extent of the retrograde degeneration seems to depend upon the grade of damage to the organ of Corti.

As to the cochlear nerve fibers, regeneration could be easily recognized in the modiolus and internal auditory meatus since the cochlear nerve in these areas follows a separate course from other nerves and is almost exclusively



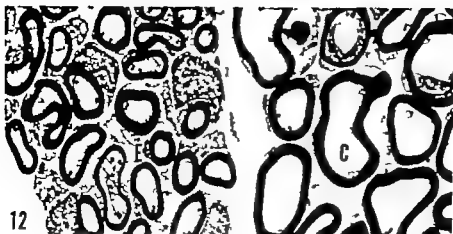

Fig 12 50 days postperfusion with 5% SM as a control. Cross sections of the cochlear nerve (C) and efferent olivo-cochlear bundle (E) in the internal auditory meatus. Fiber population of the olivo-cochlear bundle is almost unchanged $\times 3485$

these studies are summarized as follows and illustrated in Fig 13 by our findings. As the first sign of degeneration of myelinated fibers the axon of a nerve fiber becomes swollen and empty or evenly dense (Fig 13-2). Then the axon disappears and the myelin sheath disintegrates (Fig 13-3). If degeneration proceeds the Schwann cell decrease in size (Fig 13-4) and finally disappears leaving only the basement membrane (Fig 13-5) which also disappears later. If the nerve fiber survives and regenerates multiple axonal sprouts extend into the tube of the basement membrane and remaining Schwann cells. The tube is called band of Büngner (Figs 13-6-7). Therefore

the regenerating myelinated fibers in this stage appear as if they are unmyelinated fibers which normally enclose many axons in a single Schwann cell. Only one of these axons however becomes myelinated (Fig 13-8) and the remainder are suppressed and absorbed. The regenerative process of unmyelinated nerve fibers is principally similar in myelinated ones except for myelination and number of axons in a Schwann cell (Dyck & Hopkins 1972; Bray & Aguayo 1974). Further maturation completes the regeneration by increasing the diameter of axons and number of myelin lamellae.

These studies were so far made on the

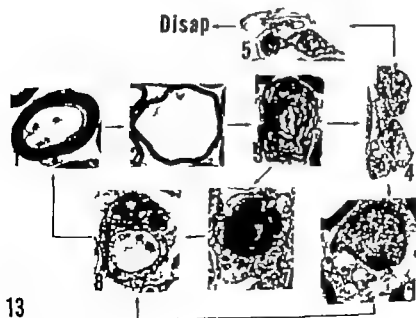

Fig 13 Sequential representation of degeneration and regeneration processes of the cochlear nerve fibers. For details see text: 1-3-4-5 degeneration; 4-6-8-1 and 3-7-8-1 regeneration and maturation; Disap disappearance.

LONG-TERM ELECTRODE IMPLANTATION FOR RECORDING COCHLEAR ELECTRICAL ACTIVITY IN GUINEA PIGS

M. Hildesheimer, C. Muchnik, Rubinstein, D. Creter and M. Rubinstein

*From the School for Communication Disorder, Speech and Hearing
Tel Aviv University Medical School, Chaim Sheba Medical Center
Tel Hashomer, Israel*

(Received April 27 1978)

Abstract Comparative measurements of the cochlear electrical activity over prolonged periods require long-term implantations of electrodes. During this time, changes in the electrode recording ability and/or impedance of the used conducting system, could erroneously be attributed to the experiment. To avoid this risk, an easy and reliable technique is described. The procedure uses the Fallopian canal as a route by which to approach the cochlear potentials' generators, while leaving the middle ear unapproached.

The recording of cochlear electrical activity in animals by various methods already described should, and in fact does, satisfy any researcher. Exceptions to the rule, however, are studies with implanted electrodes in which measurements have to be made and compared over prolonged periods.

Spoendlin & Baumgartner (1977) mentioned that permanently implanted electrodes posed considerable problems. However, in prolonged experiments, one must often use implanted electrodes despite the complex problems which arise. The most critical requirement is absolute reliability in test-retest recordings during several months after the implantation. The most common site used for placement of the electrode is the round window, but the opening of the bulla, the presence of a foreign body in the ear's air cells system and the prolonged contact between the electrode and the round window membrane represent a source of complication.

Alteration in the electrode itself, in the recording site, or in the stability of their mutual

contact, will induce changes in the recorded potentials which could erroneously be attributed to the on-going experiment. To avoid this risk, Spoendlin & Baumgartner (1977) placed the electrode in a small pit drilled close to the medial rim of the round window. Because of the unavoidable thickening of the mucosa around the electrode tip, they preferred to reopen the bulla and to place the electrode in the same location before each recording.

Of the disturbances which could occur over a long period of experimentation, the following should be borne in mind:

1. The path of the electrode which emerges through the skin represents a route for infection, and if the bulla is opened, propagation to the middle ear is always possible.
 2. The animal's tissue reaction to the foreign body could impair the middle ear function (thickening of the mucoperiosteum of middle ear walls and/or ossicles, bony growth effusion).
 3. Less frequent but still possible displacement of the electrode tip from its original position.
 4. Damage of the electrode insulation due to movement of the surrounding muscles.
 5. Broken electrode.
- Our idea was to use the Fallopian canal as a way of introducing the electrode closer to the eighth nerve. Being a closed bony canal, the tissue reaction to foreign bodies is limited to

composed of myelinated fibers. On the other hand there are several difficulties in identifying the kind of regenerating nerve fibers in the area peripheral to the spiral ganglion because afferent and efferent as well as myelinated and unmyelinated fibers are mixed. The nerve fibers radially coursing in the osseous spiral lamina exhibited regeneration. This finding strongly suggests that the cochlear nerve fibers regenerated not only in the central direction but also in the peripheral from the spiral ganglion cells. However this study could not clarify the relationship between regenerated fibers and ganglion cells. Furthermore it could not be ascertained whether the fibers actually reached the organ of Corti or not.

The present study revealed that some fibers in the cochlear nerve and efferent olivo-cochlear bundle could regenerate following degeneration. The regenerated cochlear nerve fibers however survived only temporarily and finally disappeared. Thus these fibers would not be able to serve a useful purpose for electric stimulation.

ACKNOWLEDGEMENT

The authors wish to express their appreciation to Dr R. S. Kimura, Massachusetts Eye and Ear Infirmary, Boston, USA, for preparation of this manuscript.

ZUSAMMENFASSUNG

Verschiedene Stadien der Veränderungen der Nervenfasern, Zellen des Spiralganglions und Satellitzellen der Meerschweinischnecke wurden 3 bis 137 Tage nach perilymphatischer Perfusion mit Streptomyzinklösungen (5% und 20%) elektronenmikroskopisch beobachtet. Anfänglich waren die Axoplasm der Cochleannervenfasern geschwollen oder pyknotisch. Dann verschwanden die Axone und zerplatzten die Myelinhülle. Die Schwannschen Zellen schrumpften und degenerierten während ihre Basalmembranen länger überlebten. Regeneration der Cochleannervenfasern begann mit Streckung der Axonsprossen in die Röhre der Basalmembran und Überlebens der Schwannschen Zellen, die noch Myelindeckel enthalten. Nerven der Axonsprossen reifte zur Myelinisierung. Diese regenerierten Cochleannervenfasern wurden in Lamina spiralis osseae Modiolus und innerem Gehörgang gefunden, aber die Regenerate atrophierten und verschwanden später. Retrograde Degeneration

geschah in die olivo-cochleäre Bündel. Einige der efferenten Markfasern auch zeigten vorübergehende Regeneration.

REFERENCES

- Bray G M & Aguayo A J 1974 Regeneration of peripheral unmyelinated nerves. Fate of the axonal sprouts which develop after injury. *J Anat* 117: 517.
- Dyck, P J & Hopkins A. P 1977 Electron microscopic observations on degeneration and regeneration of myelinated fibers. *Brain* 95: 223.
- Haftik J & Thomas P K 1968 Electron-microscopic observations on the effects of localized crush injuries on the connective tissues of peripheral nerve. *J Anat* 103: 233.
- Johnsson L-G & Hawkins J E 1972 Symposium on basic ear research II. Serial atrophy in clinical and experimental deafness. *Laryngoscope* 82: 1105.
- Lampert P W 1967 A comparative electron microscopic study of reactive degenerating, regenerating, and dystrophic axons. *J Neuropathol & Exp Neurol* 26: 345.
- Lim D J 1976 Ultrastructural cochlear changes following acoustic hyperstimulation and ototoxicity. *Ann Otol Rhinol Laryngol* 85: 740.
- Murray M 1976 Regeneration of retinal axons into the goldfish optic tectum. *J Comp Neurol* 168: 175.
- Nathanson E, J H & Pease D C 1963a Degenerative changes in rat dorsal roots during Wallerian degeneration. *J Ultrastructure Research* 9: 511.
- 1963b Regenerative changes in rat dorsal roots following Wallerian degeneration. *J Ultrastructure Res* 9: 433.
- Spoendlin H 1975 Retrograde degeneration of the cochlear nerve. *Acta Otolaryngol* (Stockh) 79: 266.
- Spoendlin H & Suter R 1976 Regeneration in the VIII nerve. *Acta Otolaryngol* (Stockh) 81: 228.
- Terayama Y, Yamamoto K & Sakamoto T 1969 The efferent olivo-cochlear bundle in the guinea pig cochlea. *Ann Otol Rhinol Laryngol* 78: 1254.
- Terayama Y, Kaneko Y, Kawamoto K & Sakai N 1977 Ultrastructural changes of the nerve elements following disruption of the organ of Corti. I. Nerve elements in the organ of Corti. *Acta Otolaryngol* (Stockh) 83: 291.
- Wechsler W & Hager H 1964 Elektronenmikroskopische Befunde zur Feinstruktur von Axonen erkrankender in regenerierenden Nervenfasern des Nerven schaudrus der weißen Ratte. *Act Neuropathol* 1: 459.
- Wettestein R. & Sotelo J R 1963 Electron microscopic study on the regenerative process of peripheral nerves of mice. *Z Zellforsch Mikrosk Anat* 59: 708.
- Wright C G 1976 Neural damage in the guinea pig cochlea after noise exposure. *Acta Otolaryngol* (Stockh) 82: 82.

Y Terayama M.D.
Dept of Otolaryngology
School of Medicine Hokkaido University
060 Sapporo
Hokkaido
Japan

LONG-TERM ELECTRODE IMPLANTATION FOR RECORDING COCHLEAR ELECTRICAL ACTIVITY IN GUINEA PIGS

M. Hildenheimer C. Muchnik Rubinstein D. Creter and M. Rubinstein

*From the School for Communication Disorders Speech and Hearing
Tel Aviv University Medical School Chaim Sheba Medical Center
Tel Hashomer Israel*

(Received April 27 1978)

Abstract Comparative measurements of the cochlear electrical activity over prolonged periods require long-term implantation of electrodes. During this time changes in the electrode recording ability and/or impairment of the sound-conducting system, could erroneously be attributed to the experimenter. To avoid this risk, an easy and reliable technique is described. The procedure uses the Fallopian canal as a route by which to approach the cochlear potentials generators while leaving the middle ear untouched.

The recording of cochlear electrical activity in animals by various methods already described should and in fact does satisfy any researcher. Exceptions to the rule however are studies with implanted electrodes in which measurements have to be made and compared over prolonged periods.

Spoendlin & Baumgartner (1977) mentioned that permanently implanted electrodes posed considerable problems. However in prolonged experiments one must often use implanted electrodes despite the complex problems which arise. The most critical requirement is absolute reliability in test-retest recordings during several months after the implantation. The most common site used for placement of the electrode is the round window but the opening of the bulla, the presence of a foreign body in the ear's air cells system and the prolonged contact between the electrode and the round window membrane represent a source of complication.

Alteration in the electrode itself in the recording site or in the stability of their mutual

contact will induce changes in the recorded potentials which could erroneously be attributed to the on-going experiment. To avoid this risk Spoendlin & Baumgartner (1977) placed the electrode in a small pit drilled close to the medial rim of the round window. Because of the unavoidable thickening of the mucosa around the electrode tip they preferred to reopen the bulla and to place the electrode in the same location before each recording.

Of the disturbances which could occur over a long period of experimentation, the following should be borne in mind:

- 1 The path of the electrode which emerges through the skin represents a route for infection and if the bulla is opened, propagation to the middle ear is always possible.

- 2 The animal's tissue reaction to the foreign body could impair the middle ear function (thickening of the mucoperforatorium of middle ear walls and/or ossicles bony growth effusion).

- 3 Less frequent but still possible: displacement of the electrode tip from its original position.

- 4 Damage of the electrode insulation due to movement of the surrounding muscles.

- 5 Broken electrode.

Our idea was to use the Fallopian canal as a way of introducing the electrode closer to the eighth nerve. Being a closed bony canal the tissue reaction to foreign bodies is limited to

composed of myelinated fibers. On the other hand there are several difficulties in identifying the kind of regenerating nerve fibers in the area peripheral to the spiral ganglion because afferent and efferent as well as myelinated and unmyelinated fibers are mixed. The nerve fibers radially coursing in the osseous spiral lamina exhibited regeneration. This finding strongly suggests that the cochlear nerve fibers regenerated not only in the central direction but also in the peripheral from the spiral ganglion cells. However this study could not clarify the relationship between regenerated fibers and ganglion cells. Furthermore it could not be ascertained whether the fibers actually reached the organ of Corti or not.

The present study revealed that some fibers in the cochlear nerve and efferent olivo-cochlear bundle could regenerate following degeneration. The regenerated cochlear nerve fibers however survived only temporarily and finally disappeared. Thus these fibers would not be able to serve a useful purpose for electric stimulation.

ACKNOWLEDGEMENT

The authors wish to express their appreciation to Dr R. S. Kimura, Massachusetts Eye and Ear Infirmary, Boston, USA, for preparation of this manuscript.

ZUSAMMENFASSUNG

Verschiedene Stadien der Veränderungen der Nervenfasern, Zellen des Spinalganglions und Satellitenzellen der Meerschweinischnecke wurden 3 bis 137 Tage nach perilymphatischer Perfusion mit Streptomycinlösungen (2% und 20%) elektronenmikroskopisch beobachtet. Anfanglich waren die Axoplasm der Cochlearnervenfasern geschwollen oder pyknotisch. Dann verschwanden die Axone und zerpöhlten die Myelinhülle. Die Schwannschen Zellen schrumpften und degenerierten während ihre Basalmembranen länger überlebten. Regeneration der Cochlearnervenfasern begann mit Streckung der Axonsprossen in die Röhre der Basalmembran und überlebender Schwannschen Zellen, die noch Myelindebris enthalten. Nur eines der Axonsprossen reifte zur Myelinisierung. Diese regenerierten Cochlearnervenfasern wurden in *Lamina spiralis ossea*, Modiolus und innerem Gehörgang gefunden, aber die Regenerate arborisierten und verschwanden später. Retrograde Dege-

neration geschah in die olivo-cochleäre Bündel. Einige der efferenten Markfasern auch zeigten vorübergehende Regeneration.

REFERENCES

- Bray G M & Aguayo A J 1974 Regeneration of peripheral unmyelinated nerves. Fate of the axonal sprouts which develop after injury. *J Amer* 117 571.
- Dyck, P J & Hopkins A. P 1972. Electron microscopic observations on degeneration and regeneration of unmyelinated fibers. *Brain* 95 223.
- Haftek, J & Thomas P. K. 1968. Electron-microscope observations on the effects of localized crush injuries on the connective tissues of peripheral nerve. *J Amer* 103 333.
- Johnsson L.-G & Hawkins J. E. 1972. Symposium on basic ear research. II. Strial atrophy in clinical and experimental deafness. *Laryngoscope* 82 1105.
- Lampert P. W. 1967. A comparative electron microscopic study of reactive degenerating, regenerating, and dystrophic axons. *J Neuropathol & Exp Neurol* 26 345.
- Lim D. J. 1976. Ultrastructural cochlear changes following acoustic hyperstimulation and ototoxicity. *Ann Otol Rhinol Laryngol* 85 740.
- Murray M. 1976. Regeneration of retinal axons into the goldfish optic tectum. *J Comp Neurol* 168 175.
- Nathaniel E. J. H. & Pease D. C. 1963a. Degenerative changes in rat dorsal roots during Wallerian degeneration. *J Ultrastructure Research* 9 511.
- 1963b. Regenerative changes in rat dorsal roots following Wallerian degeneration. *J Ultrastructure Res* 9 533.
- Spoendlin H. 1975. Retrograde degeneration of the cochlear nerve. *Acta Otolaryngol (Stockh)* 79 266.
- Spoendlin H. & Suter R. 1976. Regeneration in the VII nerve. *Acta Otolaryngol (Stockh)* 81 228.
- Terayama Y, Yamamoto K. & Sakamoto T. 1969. The efferent olivo-cochlear bundle in the guinea pig cochlea. *Ann Otol Rhinol Laryngol* 78 1254.
- Terayama Y, Kaneko Y, Kawamoto K. & Sakai N. 1977. Ultrastructural changes of the nerve elements following disruption of the organ of Corti. I. Nerve elements in the organ of Corti. *Acta Otolaryngol (Stockh)* 83 291.
- Wechsler W. & Hager H. 1962. Elektronenmikroskopische Befunde zur Feinstruktur von Axonveränderungen in regenerierenden Nervenfasern des Nervus Isthmialis der weißen Ratte. *Act Neuropathol* 1 489.
- Wettesten R. & Sotelo J. R. 1963. Electron microscopic study on the regenerative process of peripheral nerves of mice. *Z Zellforsch Mikrosk Anat* 59 708.
- Wright C. G. 1976. Neural damage in the guinea pig cochlea after noise exposure. *Acta Otolaryngol (Stockh)* 82 82.

Y Terayama M.D.

Dept of Otolaryngology
School of Medicine Hokkaido University
060 Sapporo
Hokkaido
Japan

Fig. 2. A typical recording of A.P. obtained from the electrode placed in the facial canal (unfiltered click at 80 dB SPL, sound field). Upper trace: direct recording. Middle trace: average of 32 prestimulations. Lower trace: time scale.

nerve was identified and cut at its emergence from the bony canal. A 4 cm length of stainless steel thread for bony suture (3/0 usp multifilament surgical steel Ethicon, Edinburgh) was prepared by covering it with a polyethylene tube leaving the two ends free. A drop of histoacryl (B Braun Melsungen A.G.) attached the polyethylene tube to the wire. A thick needle No 18x1½ passed from the vertex under the muscles was brought out in the superior part of the incision near the opening of the facial canal (Fig. 1).

One end of the electrode was inserted into the needle and by pulling it out the electrode was brought outside the skin in the desired place. The proximal uninsulated end was cut to 4.5 mm bent at approximately 60° and slowly introduced into the facial canal. There was no need to empty the canal by cauterizing the nerve.

We swabbed the opening of the facial canal and a drop of histoacryl fixed the electrode in place with the polyethylene tube to the bony surface. Two separate wire loops passing through the subcutaneous tissue in the neck region were used as reference and ground electrodes. For recordings performed a week after implantation there was no necessity to sedate the animal.

COMMENTS

The spread of acoustically evoked potentials through the non-homogeneous volume con-

ductor of the temporal bone is very complex. The pattern and magnitude of the cochlear action potentials complex change with the recording site as earlier reported (Durrant & Ronis 1975; Aran & De Sauvage 1977; Daigneault 1974). The action potentials recorded with the technique described by us is shown in Fig. 2.

Compared with the previously described method the improved technique developed by our group presents decided advantages. The middle ear air cell system and external auditory meatus remain untouched. It is easy and rapid to perform and relatively thick and resistant electrodes can be used.

The common limitation of these procedures (the previous and the presently described one) is that it can be used only in studies requiring implantation of electrodes in one ear only.

Sacrificing the facial nerve on both sides seriously impairs mastication inducing, in most of the animals, a progressive deterioration of their general condition.

ZUSAMMENFASSUNG

Vergleichende Meinungen der elektrischen Aktivität der Cochlea, die längere Zeit erfordern, verlangen eine langwährende Einplatzung der Elektroden. Änderungen in der Elektroden-Aufbauvermögen und/oder Minderung des Tonübertragungssystems während dieser Zeit konnten sofort folglichweise in der Geruchsorgane werden. Um diesen Fehler zu vermeiden, wird eine einfache und bewährte Methode beschrieben. Der Falloppan-Kanal wird benutzt, um der Cochlear Potential-Quelle nah zu kommen und das Mittelohr unberührt zu lassen.

REFERENCES

- Aran, J. M. & De Sauvage, R. C. 1977. Evolution of CM, SP and AP during electrolytic acid intoxication in the guinea pig. *Acta Otolaryngol* (Stockh) 83: 151-159.
- Daigneault, E. A. 1974. The source of the PI component of the cochlear round window recording. *Acta Otolaryngol* (Stockh) 77: 405-511.
- Durrant, J. D. & Ronis, M. L. 1975. Remote extracochlear versus intracochlear recordings in the guinea pig. *Ann Otol Rhinol Laryngol* 84, no. 1 part 1.
- Rubinstein, M., Perlman, T. P. & Hildebrand, M. 1975. Cochlear action potentials in experimentally induced

Skull and mandible.

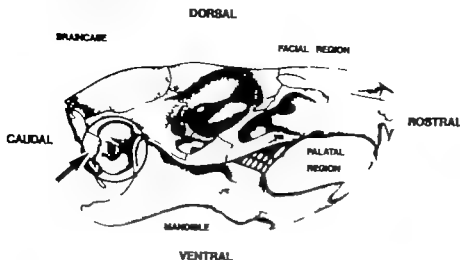

Fig 1a The circle encloses guinea pig's temporal bone. The arrow indicates the stylomastoid foramen through which the electrode is introduced

its content and the same holds true for some mild occasional infection propagating from outside along the electrode pathway. Besides this isolated canal passes at certain points very near to the potentials generators thus facilitating a sensitive and faithful recording.

A week after the implantation fibrous adhesions fixed the electrode to its walls ensuring stable contact and recording even in the presence of very strong acoustic vibrations. Mismanagement of the electrode by the animal itself or occurring accidentally during experiments will not cause displacement.

Rubinstein et al (1975) described a technique which in our opinion could avoid most

of the difficulties but still required opening of the superior bulla. During recent years we improved the technique making it easier to perform but conserving its main advantages, namely proximity to the potential generators and avoidance of the middle ear structures. We therefore consider it worthwhile to describe its simplicity and good and constant results.

PROCEDURE

The guinea pig chosen for this experiment was sedated with Nembutal and under anesthesia with Novocain a 2 cm incision was made in the retroauricular sulcus. The facial

Internal aspect of tympanic bulla

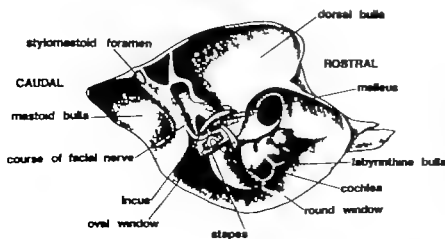

Fig 1b Opened bulla exposes the course of the facial nerve canal, forming the upper border of the oval window. The tip of the electrode should reach this part of the Fallopiian canal (Redrawn from: *Anatomy of the Guinea Pig* Cooper G & Schiller A L, Harvard University Press, Cambridge, Mass. 1975)

EFFECTS OF LOCAL APPLICATION OF OTOTOXIC ANTIBIOTICS ON COCHLEAR POTENTIALS IN GUINEA PIGS

Teruzo Konishi

*From the National Institute of Environmental Health Sciences
Research Triangle Park, North Carolina USA*

(Received May 30 1978)

Abstract The effects of neomycin, kanamycin and dihydrostreptomycin on the cochlear microphonic, the action potentials of the auditory nerve and the endocochlear potential were studied in guinea pigs in which these drugs were locally administered by perfusion. These drugs suppressed the cochlear responses markedly when applied to the endolymph but were less effective when applied to the perilymph. The mechanisms of action of antibiotics on the hair cells of the organ of Corti are discussed.

These antibiotics suppressed the cochlear microphonics (CM) when applied to the scala media in a very low concentration whereas the CM was only gradually suppressed by the perilymphatic administration of relatively high concentration.

METHODS

The ototoxicity of aminoglycosides has been well documented. The consensus of the numerous papers points to the sensory cells of the organ of Corti as the site of primary damage. However the route by which aminoglycosides reach the hair cells of the organ of Corti has not yet been well established and conflicting results have been reported to date.

Stupp et al (1966 1973) concluded that the organ specificity of the ototoxic antibiotics is due to their accumulation in the inner ear fluids as a result of slow efflux out of the perilymphatic space. On the other hand, Matsunaga et al (1971a) examined the effects of streptomycin and kanamycin on the microphonic potential of goldfish sacculus and found that these antibiotics suppressed microphonics only when administered intraluminally to the sacculus. Similar observations have been reported in the canal organ (Wernill & Flock, 1964) and in the excised semicircular canal of the frog (Harada et al 1967).

This study was designed to examine different effects of neomycin, kanamycin and dihydrostreptomycin on the cochlear potentials in guinea pig cochlea following their perilymphatic or endolymphatic administration.

Healthy guinea pigs (NIH strain) weighing 300 to 400 g were anesthetized with pentobarbital sodium and the sound-evoked cochlear responses were recorded with differential electrodes (Tanaka et al 1957). The technique for recording the CM, the action potentials of the auditory nerve (AP) and the endocochlear potential (EP) have been fully described previously (Butler et al. 1960). In most cases the AP in response to each of ten successive acoustic stimuli was averaged by a computer. In experiments which involved perilymphatic perfusion, the cochlear potentials were recorded from the basal turn of the cochlea. When endolymphatic perfusion was performed the cochlear potentials were recorded from the second turn. The tone bursts used as acoustic stimuli were delivered in a closed system. The system was calibrated by measuring the sound pressure in front of the tympanic membrane with a probe tube and a calibrated condenser microphone.

Perilymphatic perfusion

The perfusion technique employed was similar to that described elsewhere (Konishi &

- hypothyroidism in guinea pigs *Acta Otolaryngol* (Stockh) Suppl 331 3-10
- Spoendlin H & Baumgartner H 1977 Electrocochleography and cochlear pathology *Acta Otolaryngol* (Stockh) 83 130-135
- Prof M Rubinstein
School for Communication Disorders
Chaim Sheba Medical Center
Tel Hashome
Israel

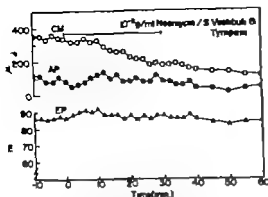

Fig. 1 Effects of neomycin (10^{-4} g/ml) on the cochlear microphonic (CM) and the action potential (AP) (top panel) and the endocochlear potential (EP) (bottom panel). Neomycin was applied to the scala vestibuli and tympani for a period denoted by the horizontal line. All responses were recorded from the basal turn of the cochlea. Acoustic stimuli were 6 kHz tone bursts at 70 dB SPL.

streptomycin were dissolved in an artificial endolymph which had the following composition (mM): NaCl 1 KCl 150. The concentrations of drugs ranged from 10^{-4} to 10^{-6} g/ml. The pH of the perfusate was between 7.1 and 7.3.

RESULTS

Perilymphatic application of neomycin, kanamycin and dihydrostreptomycin

The CM in response to 6 kHz tone bursts at 70 dB SPL was stable during the first 10 min when the scala vestibuli and tympani were perfused with artificial perilymph. As the perfusion continued the CM showed a gradual decrease in magnitude but the decrease did not exceed 30% of the initial value. When the perfusion was carried out in the scala vestibuli or tympani alone the suppression of the CM was less in both cases than when the entire perilymphatic space was perfused. The AP elicited by 6 kHz tone bursts at 70 dB SPL was temporarily suppressed during the first 2 to 5 min of perfusion. The decrease of the AP ranged from 10 to 30% of the original value after which the AP gradually showed full recovery and was stable during the rest of the

perfusion period. The EP showed a temporary increase of 5 to 10 mV during the first 5 to 10 min of the perfusion. The EP gradually returned to the pre-perfusion level during the remaining period of the perfusion.

Perfusion of the perilymphatic space with drug solutions was carried out under the same conditions as the control experiments. Fig. 1 shows an experiment in which neomycin at a concentration of 10^{-4} g/ml was applied to the scala vestibuli and tympani. The CM did not show any appreciable suppression during the first ten min of perfusion. Thereafter it was gradually suppressed until after 30 min it was measured to be about 50% of the initial value. The changes in the AP were quite similar to those observed in the control experiments during the first half of perfusion but the AP tended to decrease gradually as the perfusion continued. On the other hand the EP was stable except for an initial increase observed at the beginning of perfusion. After the perfusion stopped the CM continued to decrease in amplitude while the EP remained stable during the entire period of observation.

As shown in Table I the suppression of the CM and AP was related to the concentration of ototoxic antibiotics. The perfusion with oto-

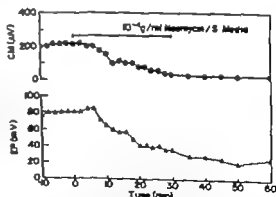

Fig. 2 Effects of neomycin (10^{-4} g/ml) on the cochlear microphonic (CM) (top panel) and the endocochlear potential (EP) (bottom panel). The scala media was perfused with artificial endolymph containing neomycin (10^{-4} g/ml) for a period denoted by the horizontal line. All responses were recorded from the second turn of the cochlea. Acoustic stimuli were 1 kHz tone bursts at 80 dB SPL.

Table 1 Summary of effects of perilymphatic perfusion with ototoxic antibiotics on cochlear microphonics (CM) action potential (AP) and endocochlear potential (EP)

SV: scala vestibuli; ST: scala tympani

Drugs	Site of perfusion	Concentration (g/ml)	Cases	Loss of responses at the end of perfusion					
				CM		AP		EP	
				>30%	<30%	>30%	<30%	>30%	<30%
Control	SV & ST		5	0	5	0	5	0	5
	SV		3	0	3	0	3	0	3
	ST		3	0	3	0	3	0	3
Neomycin	SV & ST	10^{-6}	3	0	3	0	3	0	3
	SV & ST	10^{-4}	3	1	2	2	1	0	3
	SV & ST	10^{-2}	4	3	1	2	2	0	4
	SV	10^{-6}			0	?	0	0	2
	ST	10^{-6}	2	2	0		0	0	
Kanamycin	SV & ST	10^{-6}	1	0	1	0	1	0	1
	SV & ST	10^{-4}	1	0	1	0	1	0	1
	SV & ST	10^{-2}	2	1	1		0	0	2
Dihydrostreptomycin	SV & ST	10^{-4}		0	2	0		0	
	SV & ST	10^{-2}		1	1	0		0	

The losses of cochlear responses at the end of perfusion were normalized by taking average pre-perfusion levels as 100%. Perfusion was at a rate of 2 μ l/min for a duration of 20 min. Responses were recorded from the basal of the cochlea. Acoustic stimuli were 6 kHz tone bursts at 70 dB SPL.

Kelsey 1968) When both scala vestibuli and tympani were perfused a perfusion pipette was inserted into the scala tympani of the basal turn of the cochlea and a hole that served as an outlet was made in the scala vestibuli of the basal turn. When the scala vestibuli or scala tympani was perfused separately a perfusion pipette was placed in a corresponding scala of the basal turn and an outlet was made at the apex of the cochlea. The rate of perfusion was about 2 μ l/min and the period of perfusion was 30 min. Sulfate compounds of neomycin, kanamycin or dihydrostreptomycin were dissolved in an artificial perilymph which had the following composition (mM): NaCl 137, KCl 5, CaCl_2 2, NaHPO_4 1, MgCl_2 1, NaHCO_3 12, glucose 11. The concentrations of antibiotics ranged from 10^{-3} to 10^{-6} g/ml. The solutions were freshly prepared before perfusions and kept at room temperature (24°C). The pH was normally about 7.5.

Endolymphatic perfusion

A microperfusion technique was employed for the endolymphatic administration of drugs.

The technique used was essentially the same as that reported by Matsuura et al. (1971b). A micropipette with a tip diameter of about 5 μ m was connected to a polyethylene tube. This system was filled with perfusate and was then connected to a polyethylene tube filled with mercury. The perfusion rate was controlled by changing the height of the mercury column and was determined by measuring the movement of a small air bubble in the tube. Before endolymphatic perfusion the scala vestibuli of the fourth turn was opened and Reissner's membrane was ruptured with a fine hook. The perfusion pipette was then inserted into the scala media of the basal turn. The rate of perfusion was 0.1 to 0.2 μ l/min which could be safely used without rapid deterioration of the CM. The period of perfusion was 30 min. The volume of the endolymph in guinea pigs estimated by Fernández (1952) on the basis of serial histological sections of the guinea pig cochlea is about 3 μ l. Therefore the endolymph in the scala media could be replaced by perfusate within 15 to 30 min. Sulfate compounds of neomycin, kanamycin or dihydro-

lymphatic perfusion with various ototoxic antibiotics on the CM and EP. In contrast to Table I the effective concentrations of antibiotics to suppress the CM or EP were lower than concentrations used in the perilymphatic perfusion. The suppression of the cochlear responses produced by endolymphatic administration was dependent on the concentrations of ototoxic antibiotics as seen in Table II. Although the number of experiments with kanamycin or dihydrostreptomycin was limited, there were no distinct differences among those three antibiotics in terms of ototoxicity.

DISCUSSION

The present studies clearly demonstrated that the concentrations of ototoxic antibiotics necessary to suppress the CM were always lower when administered to the endolymphatic than to the perilymphatic space. Matsuura et al. (1971a) reported that in goldfish, streptomycin and kanamycin suppressed the saccular microphonics only when administered intratympanally. On the basis of our present findings it is apparent that the concentration of ototoxic antibiotics in the endolymph is a critical factor in the cause of the dysfunction of the hair cells. Morphological studies by Duvall & Wertheim (1964), Hawkins & Engström (1964) and Kobonen (1965) described the first signs of hair cell degeneration during streptomycin intoxication to be a swelling and peculiar disarrangement of sensory hairs of the outer hair cells. In conjunction with these morphological findings, our results imply that the primary site of action of neomycin, kanamycin or dihydrostreptomycin may be the hair-bearing ends of hair cells.

Stupp et al. (1966, 1973) investigated the characteristic pharmacokinetics of ototoxic antibiotics administered systemically. Their quantitative bioassays indicated that high antibiotic concentrations were found in the perilymph with concentrations in the endolymph being almost as high. The half-life of the neomycin was about 15 hours in the inner ear

fluids being 10 times longer than the half-life in the blood. They concluded that the organ specificity of ototoxic antibiotics is a result of accumulation in the inner ear. Balogh et al. (1970) studied the distribution of tritiated dihydrostreptomycin injected intraperitoneally in guinea pigs. They reported that tritiated dihydrostreptomycin reached higher concentrations in the perilymph than in the endolymph. From their observations they assumed that dihydrostreptomycin probably entered the perilymphatic space from the spiral ligament and that the antibiotic reached the endolymph either directly from the stria vascularis or from the perilymphatic space. However, they failed to identify a preferential localization of dihydrostreptomycin. Ilberg et al. (1971) perfused the perilymphatic space with tritiated dihydrostreptomycin solution. Their results indicated that the specific sensitivity of the hair cells to dihydrostreptomycin was not only due to the long persistence of the substance in the perilymph but also to the specific affinity of the drug to their cytoplasm. From autoradiographic studies and bioassays of distribution of antibiotics the gradual suppression of the CM and AP observed during the perfusion of the perilymphatic space with ototoxic antibiotics can be explained if these drugs reach the endolymph as suggested by Balogh et al. (1970). A delay in the suppression of the CM may reflect the time which is necessary for drugs to reach a critical level before the CM is substantially suppressed.

Our data indicate that local application of antibiotics suppresses the CM relatively more than the EP. This is in agreement with reports by Davis et al. (1958) and Konishi et al. (1967) which demonstrated small effects of the systemic injection of streptomycin and kanamycin respectively on the EP. The relative insensitivity of the EP to systemic treatment with ototoxic antibiotics is quite different from the effect of ethacrynic acid which causes a rapid decline of the EP (Bosher et al. 1973). Further investigation of the mechanisms underlying specific tissue affinity of the two

Table II Summary of effects of endolymphatic perfusion with ototoxic antibiotics on cochlear microphonics (CM) and endocochlear potential (EP)

Drugs	Concentration (g/ml)	Cases	Loss of responses at the end of perfusion			
			CM		EP	
			>50%	<50%	>50%	<50%
Control		5	1	4	0	5
Neomycin	10^{-6}	4	2		0	4
	10^{-8}	5	4	1	1	4
	10^{-4}	5	5	0	1	2
Kanamycin	10^{-6}	3	1	2	0	3
	10^{-8}	3	3	0	1	2
	10^{-4}	2	2	0	1	1
Dihydrostreptomycin	10^{-6}	1	0	1	0	1
	10^{-8}	1	1	0	0	1
	10^{-4}	2		0	1	1

Perfusion was at a rate of 0.1 to 0.2 μ l/min. Responses were recorded from the second turn of the cochlea. Losses of responses at the end of perfusion were normalized by taking average pre-perfusion values as 100%. Acoustic stimuli were 1 kHz tone bursts at 80 dB SPL.

toxic antibiotics at concentrations of less than 10^{-4} g/ml did not suppress the CM or AP to a greater extent than that observed during control experiments. It was also found that kanamycin, dihydrostreptomycin and neomycin had similar ototoxic effects when applied to the perilymphatic space. By contrast when the perfusion with neomycin at a concentration of 10^{-8} g/ml was carried out in the scala vestibuli or scala tympani alone, the suppression of the CM and AP recorded at the end of perfusion was comparable to that observed during the perfusion of the entire perilymphatic space.

Endolymphatic application of neomycin, kanamycin and dihydrostreptomycin

When the scala media was perfused with artificial endolymph, the CM in response to 1 kHz tone bursts at 80 dB SPL remained little changed during the first 5 min of perfusion. It then gradually decreased in amplitude during the next ten min. Usually this decrease of the CM was accompanied by an increase of the negative summing potential (SP). Thereafter the CM stabilized and the negative SP gradually decreased. At the end of perfusion with control solution the CM was never suppressed

by more than 50%. The EP increased by 10 mV during the period when the CM was initially suppressed. This rise was followed by a gradual decline until the end of perfusion. The EP recorded at the end of perfusion ranged from 80 to 60% of the pre-perfusion level. After the end of perfusion there was no marked recovery of the CM or EP but none of the control animals showed any further decrease of these potentials.

Perfusion of the scala media was carried out with drug solutions under the same conditions as the controls. Fig. 2 shows the suppression of the CM and EP during and after the perfusion of the scala media with neomycin at a concentration of 10^{-4} g/ml. The CM showed a progressive decline commencing shortly after the perfusion started. In most cases the negative SP increased in magnitude. The magnitude of the CM reached the level of post mortem CM by the end of perfusion. The EP was also suppressed after the initial increase and the EP observed at the end of perfusion was approximately 50% of the pre-perfusion value. The CM and EP did not show recovery after the perfusion ended and the EP continued to decrease gradually in magnitude.

Table II summarizes the effects of endo-

lymphatic perfusion with various ototoxic antibiotics on the CM and EP. In contrast to Table I the effective concentrations of antibiotics to suppress the CM or EP were lower than concentrations used in the perilymphatic perfusion. The suppression of the cochlear responses produced by endolymphatic administration was dependent on the concentrations of ototoxic antibiotics as seen in Table II. Although the number of experiments with kanamycin or dihydrostreptomycin was limited, there were no distinct differences among those three antibiotics in terms of ototoxicity.

DISCUSSION

The present studies clearly demonstrated that the concentrations of ototoxic antibiotics necessary to suppress the CM were always lower when administered to the endolymphatic than to the perilymphatic space. Matsuzawa et al (1971a) reported that, in goldfish, streptomycin and kanamycin suppressed the saccular microphonics only when administered intralabyrinthally. On the basis of our present findings it is apparent that the concentration of ototoxic antibiotics in the endolymph is a critical factor in the cause of the dysfunction of the hair cells. Morphological studies by Duvall & Wertheim (1964), Hawkins & Engström (1964) and Kohonen (1965) described the first sign of hair cell degeneration during streptomycin intoxication to be a swelling and peculiar disarrangement of sensory hairs of the outer hair cells. In conjunction with these morphological findings, our results imply that the primary site of action of neomycin, kanamycin or dihydrostreptomycin may be the hair-bearing ends of hair cells.

Stupp et al (1966, 1973) investigated the characteristic pharmacokinetics of ototoxic antibiotics administered systemically. Their quantitative bioassays indicated that high antibiotic concentrations were found in the perilymph with concentrations in the endolymph being almost as high. The half-life of the neomycin was about 15 hours in the inner ear

fluids being 10 times longer than the half life in the blood. They concluded that the organ specificity of ototoxic antibiotics is a result of accumulation in the inner ear. Balogh et al (1970) studied the distribution of tritiated dihydrostreptomycin injected intraperitoneally in guinea pigs. They reported that tritiated dihydrostreptomycin reached higher concentrations in the perilymph than in the endolymph. From their observations they assumed that dihydrostreptomycin probably entered the perilymphatic space from the spiral ligament and that the antibiotic reached the endolymph either directly from the stria vascularis or from the perilymphatic space. However, they failed to identify a preferential localization of dihydrostreptomycin. Ilberg et al (1971) perfused the perilymphatic space with tritiated dihydrostreptomycin solution. Their results indicated that the specific sensitivity of the hair cells to dihydrostreptomycin was not only due to the long persistence of the substance in the perilymph but also to the specific affinity of the drug to their cytoplasm. From autoradiographic studies and bioassays of distribution of antibiotics the gradual suppression of the CM and AP observed during the perfusion of the perilymphatic space with ototoxic antibiotics can be explained if these drugs reach the endolymph as suggested by Balogh et al (1970). A delay in the suppression of the CM may reflect the time which is necessary for drugs to reach a critical level before the CM is substantially suppressed.

Our data indicate that local application of antibiotics suppresses the CM relatively more than the EP. This is in agreement with reports by Davis et al (1958) and Komishi et al (1967) which demonstrated small effects of the systemic injection of streptomycin and kanamycin respectively on the EP. The relative insensitivity of the EP to systemic treatment with ototoxic antibiotics is quite different from the effect of ethacrynic acid which causes a rapid decline of the EP (Bosher et al 1973). Further investigation of the mechanisms underlying specific tissue affinity of the two

groups of ototoxic drugs is necessary before the mode of action of these drugs can be elucidated

ZUSAMMENFASSUNG

Es wurde in Meerschweinchen bei lokaler Verabreichung mittels Durchströmung der Einfluß von Neomycin Kanamycin bzw. Dihydrostreptomycin auf die Cochlear mikrofonie das Wirkungspotential des Gehörnerven sowie das Endocochlearpotential untersucht. Die Unterdrückung der cochleären Reaktionen war besonders merklich wenn diese Mittel der Endolymph weniger spürbar wenn sie der Perilymphe zugeführt wurden. Der Wirkungsmechanismus der Antibiotika auf die Haarzellen des Cortischen Organs wird besprochen

REFERENCES

- Balogh K Jr Hiraide F & Ishii H 1970 Distribution of radioactive dihydrostreptomycin in the cochlea. An autoradiographic study *Ann Otol (St. Louis)* 19 641
- Bosher S K Smith C & Warren R L 1973 The effect of ethacrynic acid upon the cochlear endolymph and stria vasculans *Acta Otolaryngol (Stockh)* 75 184
- Butler R A Konishi T & Fernández C 1960 Temperature coefficients of cochlear potentials *Amer J Physiol* 199 688
- Davis H Deatherage H H Rosenblut B Fernández C Kimura R & Smith C A 1958 Modification of cochlear potentials with streptomycin and venous obstruction *Laryngoscope* 68 596
- Duvall A J & Wersall J 1964 Site of action of streptomycin upon inner ear sensory cell *Acta Otolaryngol (Stockh)* 57 581
- Fernández C 1952 Dimensions of the cochlea (guinea pig) *J Acoust Soc Amer* 24 519
- Harada Y Musso E & Mira E 1967 Action of streptomycin, dihydrostreptomycin, neomycin and kanamycin on the ampullar receptors of the frog. *Acta Otolaryngol (Stockh)* 64 377
- Hawkins J E Jr & Engström H 1964 Effect of kanamycin on cochlear cytoarchitecture. *Acta Otolaryngol (Stockh) Suppl* 188
- Ilberg C Spoendlin H & Arnold W 1971 Autoradiographical distribution of locally applied dihydrostreptomycin in the inner ear *Acta Otolaryngol (Stockh)* 71 159
- Kohonen A 1965 Effect on some ototoxic drugs upon the pattern and innervation of cochlear sensory cells in the guinea pig *Acta Otolaryngol (Stockh) Suppl* 208
- Konishi T & Kelsey E 1968 Effect of sodium deficiency on cochlear potentials *J Acoust Soc Amer* 43 402
- Konishi T Kelsey E & Singleton G T 1967 Nephritic potential in the scala media during early stage of anoxia. *Acta Otolaryngol (Stockh)* 64 107
- Matsuura S Ikeda K & Furukawa T 1971a Effects of streptomycin, kanamycin, gentamicin and other drugs on microphonic potentials of goldfish sacculus. *Jap J Physiol* 21 579
- Matsuura S Ikeda K & Furukawa T 1971b Effects of Na, K and calcium on microphonic potentials of the goldfish inner ear *Jap J Physiol* 21 563
- Stupp H Kupper K Lagler F Sous H & Quast M 1973 Inner ear concentrations and ototoxicity of different antibiotics in local and systemic application *Audiology* 12 350
- Stupp H Rauch S Sous H & Lagler F 1966 Untersuchungen über die Ursache der spezifisch ototoxischen Wirkung der basischen streptomycines antibiotika unter besonderer Berücksichtigung des kanamycines. *Acta Otolaryngol (Stockh)* 61 435
- Tasaki I Davis H & Lepoux J T 1952 The space-time pattern of the cochlear microphonics (guinea pig) as recorded by differential electrodes. *J Acoust Soc Amer* 24 502
- Wersall J & Flock A 1964 Suppression and restoration of the microphonic output from the lateral line organ after local application of streptomycin. *Life Science* 3 1151

T Konishi M.D
National Institute of Environmental Health Services
P O Box 12233
Research Triangle Park
North Carolina 27709
USA

SOME VASCULAR EFFECTS OF NOISE EXPOSURE IN THE CHINCHILLA COCHLEA

D Vertes A Axelsson and D M Lipscomb¹

*From the Department of Otolaryngology, Sahlgrenska Hospital,
University of Göteborg, Sweden*

(Received August 28 1978)

Abstract: Chinchillas were exposed to pink noise at levels ranging from 110 dB (for 8 hours) to 125 dB (for 15 min). After 3-week survival period the animals were killed and cochlear tissues were prepared using soft-tissue preparation technique. To evaluate discrete changes of the cochlear vasculature and minimize bias with respect to what was judged pathological, a method was used whereby experimental and control animals were mixed and randomly assessed without prior knowledge of the group to which the specimen belonged. The results were analysed by computer. Cochlear hair cell damage was slight. Statistically significant differences in the vasculature between noise-exposed and control animals were few. For example, in some cochlear vessels in the experimental animals, red blood cells were found to be less frequent, other vessels showed an increase or decrease in endothelial or perivascular cells. A more prominent difference between control and noise-exposed animals was an increased variability in several of the adopted vascular parameters, thus disturbing the normal regular pattern and appearance of the vascular bed. This was especially evident with respect to the frequency and spacing of red blood cells in the vessel lumen. Contrarily some parameters previously considered to be typical examples of vascular degeneration such as a sclerotic chondroid and perivascular spaces were found equally often in noise-exposed and control animals. Some possible explanations regarding the observed vascular changes are discussed.

It has been theorized that noise-induced changes in the cochlear vasculature precede and perhaps contribute to hair cell damage produced by acoustic trauma (Lawrence et al 1967 Spennlin 1971 Kellierhals 1972a b Lipscomb & Roettger 1973). In studying the blood supply of the cochlea quite often the material has been limited in some way such that relatively few vessels and/or vascular parameters have been examined. In micro-

circulation experiments for example only relatively few vessels in the external wall or spiral lamina are accessible for study. Further limitations are often made by the experimenter. Thus only those vessels thought to have an immediate and/or important effect on the sensory cells of the organ of Corti are studied. Most typically researchers describe the condition of the vessel of the basilar membrane (the outer spiral vessel) (Lawrence et al 1967 Lipscomb & Roettger 1973) and of the capillary network of the stria vascularis (Lawrence 1972 Duvall et al 1974).

In addition to limiting the number of vessels to be observed and analysed, researchers also often restrict the area of measurement and investigation. The condition of the vessel of the basilar membrane and/or stria vascularis then is not studied in the entire cochlea but is most typically studied in the area of the cochlea where greatest hair cell damage occurs.

It is often difficult to determine which vascular findings constitute pathology in the cochlear blood supply. Gross vascular changes such as greatly constricted collapsed extremely dilated or completely degenerated vessels are clearly seen. However more minute changes may be overlooked. At the light microscopic level two factors in

¹Department of Audiology and Speech Pathology, University of Tennessee, Knoxville, Tenn., USA.

Table 1 *Regularly occurring vessels of the chinchilla cochlea*

EXTERNAL WALL
<i>Scala vestibuli</i>
Radiating arterioles
Collecting venules
The vessel at the vestibular membrane
<i>Scala media</i>
Arteriovenous anastomoses
Sinus vascularis
The vessel of the spiral prominence
<i>Scala tympani</i>
The venules at the basilar membrane
Collecting venules
SPIRAL LAMINA
Radiating arterioles & collecting venules
The limbus vessels
The vessel of the basilar membrane
The vessel of the tympanic lip

particular have been examined for indications of vascular pathology. One is the frequency or so-called density of red blood corpuscles in the various vessels and the other is the presence and condition of various perivascular structures (Hawkins 1967, 1971; Lawrence et al. 1967; Lipscomb & Roettger 1973).

In the following study all the regularly occurring cochlear vessels in all cochlear turns of noise-exposed and control animals were examined. Ten vascular parameters each considered to reflect in some way the condition of the cochlear blood supply were examined.

MATERIAL AND METHODS

Seven chinchillas were bilaterally exposed once to pink noise of varying intensity and duration such that noise levels increased by 3 dB from 110 dB (for 8 hours) to 125 dB (for 1/4 hour). The time factor decreased by one-half for each 3 dB increase in noise intensity. Realistic speaker systems driven by a Mac Intosh 40 power amplifier were used to deliver the noise which was produced by a General Radio random noise generator and filtered by

a General Radio universal filter before amplification. The noise had a rolloff of approximately 3 dB/octave. When being noise-exposed each animal was kept in a restraining cage with its head at zero degrees azimuth approximately 4 inches from the plane of the speaker. Only one animal was exposed at each level from 110 dB to 125 dB while 2 animals were exposed at 125 dB. Four animals served as controls.

After a 3-week survival period the animals were killed without anesthesia by decapitation. The tissues were prepared using a so-called surface preparation technique previously described (Axelsson et al. 1974, 1975) with the exception of the injection of contrast in vessels. After immediate removal of the temporal bones by a ventral approach the bulla was opened and the stapes removed. A fixative solution of paraformaldehyde-glutaraldehyde was injected slowly through the round window. After remaining in the fixative for 24 hours the cochlea was transferred to 8% EDTA for decalcification. This solution was changed once every 12 hours until decalcification was complete. Dissection began with mid- or para-modiolar section of the cochlea after which both halves were examined for gross pathology. Specimens were then counterstained with Veronal-buffered osmium acid (0.5%) for approximately 10 minutes, dehydrated in successive stages of increasing concentrated alcohol, immersed in glycerol and stored.

One longitudinal half from each cochlea was further dissected and all structures in each of the three turns was placed on a randomly numbered slide. Using phase- or interference-contrast microscopy the observers examined experimental and control tissues without having prior knowledge of the experimental group to which they belonged. All the regularly occurring cochlear vessels shown in Table 1 were examined for evidence of pathological changes. Some of the changes measured as well as our rationale for choosing these particular parameters have previously been dis-

Table II Vascular parameters

frequency and spacing of red blood corpuscles
red blood corpuscle orientation in vessel lumen
frequency of perivascular spaces
frequency of vascular diameters
frequency of pericytes
size of pericytes
pericyte influence on vessel lumen
frequency of endothelial cell nuclei
size of endothelial cell nuclei
endothelial cell nucleus influence on vessel lumen

described (Axelsson & Vertes 1977). In addition to evaluating the number of red blood corpuscles and the frequency, size and influence of endothelial cell nuclei (hereafter referred to as endothelial cells) and pericytes, all of the parameters shown in Table II were also examined in each vessel. In essence, this means that in each cochlea all 10 vascular parameters were read in each of the 12 cochlear vessels in the spiral lamina and external wall in all cochlear turns. This amounts to over 700 observations per animal or nearly 8000 total observations. Missing hair cells and hair cells replaced by the collapsed phalangeal processes of the Denter cells were noted as "damaged" on the cytochromeogram (Engström et al. 1966). Representative findings were documented with phase contrast photomicrography.

In view of the large amount of data generated by this method, it was necessary to devise a computer technique by which to analyse the data. With respect to the vasculature, we were particularly interested in determining if differences existed between ears, among the cochlear turns and among vessel groups, i.e. arterioles vs. capillaries vs. venules or spiral lamina vessels vs. external wall vessels. All data regarding both hair cell and vascular pathology were evaluated by means of computer analysis. Differences between means were tested using the Mann-Whitney test (Siegel 1956). A 0.05 level of significance was adopted.

RESULTS

General findings

Gross examination of the cochlea after mid-modiolar sectioning showed that there was often a small hemorrhage in the area inside the round window. This finding was equally frequent in noise-exposed animals and controls. The condition of the vestibular membrane was also observed, and it appeared distended or normal in all cochleas; again, there seemed to be no difference between noise and control animals. At this level of observation, gross alterations were obvious neither in the sensorineural epithelium nor in the cochlear vasculature.

Sensorineural epithelium

The levels and durations of the noise exposure used in this study were apparently insufficient to cause any significant degree of inner or outer hair cell pathology. There were no gross differences between the animals having different noise exposures. The 2 animals which sustained greatest injury (10% and 7% total cell loss) had apparent hair cell damage at one ear only. In general, in both noise and control animals, the hair cell loss which did occur was not localized in any one specific area but was spread throughout the entire cochlea. Hair cell damage was greatest in the third row of outer hair cells and decreased toward the inner hair cells in all animals.

Cochlear vasculature

The condition of the vasculature at both the right and left ears of each animal was essentially similar. Unlike the sensory cell findings, differences in the cochlear vasculature between noise and control animals were found to increase from base to apex. When considering all vascular parameters as a group, noise and control animals were similar in turn one. However, differences between experimental and control animals increased in more apical turns and were greater in turn 3 than in turn 2.

Table III *Mean values significantly different in noise than controls*

Red blood cells <i>less</i> frequent and spaced further apart in
Radiating arterioles & collecting venules
spiral lamina
Limbus vessels
Red blood cell orientation in lumen different in
Vessel of the basilar membrane (oblique vs longitudinal)
Endothelial cell nuclei <i>more</i> frequent in
Vessel of the spiral prominence
Endothelial cell nuclei <i>less</i> frequent in
Vessel of the basilar membrane
Pericytes <i>more</i> frequent in
Limbus vessels
Vessel of the tympanic lip

Data analysis showed that the cochlear blood vessels seemed to form two distinct groups in terms of commonality of the vascular parameters we observed. This was true in spite of the fact that each group is composed of arterioles, capillaries and venules. One group was the external wall vessels and the other was the spiral lamina vessels. Noise induced vascular changes occurred more frequently in spiral lamina vessels than in external wall vessels.

Arterioles and venules were found to differ along several parameters in the control animals. Noise exposure, however, seemed to influence the arterioles and venules so that they became more similar, especially with respect to the manner in which the red blood cells were oriented within the lumen and to the frequency of endothelial cells and pericytes. Changes as a result of noise exposure more often occurred in venules than arterioles in this respect.

Statistically significant vascular changes may be divided into two types. One type involves a mean change in how often a parameter occurred and the other type includes variability changes. Changes in the mean values of the vascular parameters and the vessel in which they occur are shown in Table III. Those factors which were more variable

in noise than control animals and the vessels in which they occur are shown in Table IV. Some representative findings are also shown in Figs. 1 and 2. Instances in which the vascular parameters were significantly less variable in noise-exposed than control animals did not occur.

In addition to the computer analysed data collected on the vascular parameters shown in Table II, any extraordinary or unusual changes in the vessels were also noted. The collection of these comments indicated that the following factors were more common in noise-exposed animals than in controls. More frequent deposits of an osmophilic material, as seen in Fig. 3, were found surrounding the vessels in the region above the attachment of the vestibular membrane. In 2 animals exposed to 113 dB for 4 hours and one to 113 dB for 2 hours, sludging was seen in the central spiral lamina vessels and once in the limbus vessels. However, in 2 other animals exposed to 122 dB for 30 min and one to 122 dB for 15 min, the central spiral lamina vessels were found to have few red blood corpuscles. The vessel of the basilar membrane was usually empty of red blood corpuscles, however, in the experimental animal exposed to 122 dB.

Table IV *Variability significantly different in noise than controls*

Frequency and spacing of red blood cells more variable in
Collecting venules, scala vestibuli
external wall
Arteriovenous anastomoses
Radiating arterioles & collecting venules
spiral lamina
Limbus vessels
Vessel of the tympanic lip
Red blood cell orientation in vessel lumen more variable in
Collecting venules, scala tympani-external wall
Endothelial cell nuclei influence on vessel lumen more variable in
Collecting venules, scala tympani-external wall
Vessel of the tympanic lip
Pericyte size more variable in
Vessel of the basilar membrane

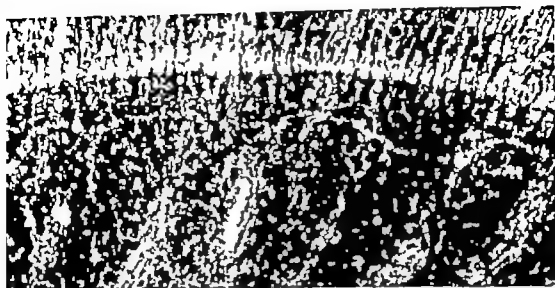

Fig. 1 Chinchilla spiral lamina, 2nd turn. In some vessels of some-exposed animals red blood cells were less frequent and spaced further apart. In this view lamina vessels (LVS) appear empty.

for 30 min the vessel of the basilar membrane in one area was found to be quite thick and packed with red blood cells. Finally the surface epithelium of the stria vascularis was often degenerated.

DISCUSSION

The aim of the present study was to make a thorough investigation of the effects of noise on the chinchilla cochlear vessels using computer analysis so as to identify discrete dif-



Fig. 2 Chinchilla spiral lamina, apical turn. In some-exposed animals the frequency of pericytes increased in some vessels. Three distinctive pericytes (arrows) can be seen in this nearly empty vessel of the tympanic lip (VSTL).

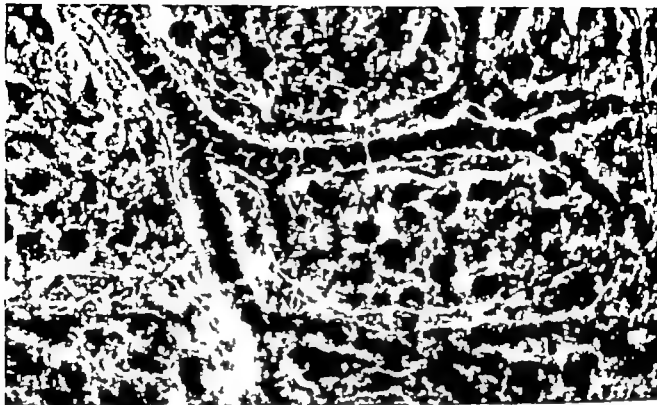

Fig. 3 Chinchilla external wall 2nd turn. In noise exposed animals deposits (arrows) were more frequently seen surrounding vessels close to the attachment of the

vestibular membrane. VSVN=vessel at the vestibular membrane.

ferences between experimental and control animals. Originally it was our intention to make a completely numerical analysis, thereby giving, for example, the number of red blood cells per vessel length or the diameter of vessels in microns. These "quantitative" measurements were going to replace our presently-used qualitative ones. Our present method involves assigning a subjective value to each parameter based on observations of vessels made within the whole microscopic field. This is done without knowing whether the specimen belongs to the control or experimental group. After consulting with statisticians, however, it was concluded that our present method is a quite satisfactory manner of evaluating vascular change.

Another purpose of our study was to obtain information about how our present technique might be modified to make it faster and easier. The results of this study have been quite helpful in this respect. We were able to determine, for example, that under the noise

conditions used, the vasculature in the chinchilla is similarly affected at both ears. Contrarily, however, we found that noise, at least of the sort used in this study, affected the cochlear turns differently; thus it is necessary to continue making our vascular readings throughout the cochlea.

The levels and durations of the basically low frequency pink noise used in this study produced very limited hair cell damage. No gross differences in hair cell damage were observable between animals exposed to different noise levels or durations. Contrarily, also in the chinchilla, similarly long and intense exposures to noises with most of their acoustic energy concentrated in the higher frequencies are known to cause significant hair cell pathology (Ward & Duvall 1971; Eldredge 1973; Clark et al. 1974; Hunter-Duvar & Bredberg 1974; Vertes & Nábelek 1977). Based on head and pinna diffraction and ear canal resonances in the chinchilla, however, it would be expected that to be equally damaging to the

ensory hair cells low frequency noise must be increased either in intensity or duration (Eldredge 1973). Whether or not the vascular pathology observed at these exposures contributed to the hair cell loss which did occur is unknown at this time.

A small perilymphatic hemorrhage present on the inside of the round window was a common finding in this study. Similar observations have repeatedly been made in control animals of different species as well as in investigations of barotrauma, mechanical lesions and noise exposure (Axelsson & Hallén 1973; Lamkin et al. 1975; Axelsson et al. 1977). Whether these hemorrhages result from our termination technique or represent an *in vivo* condition in these animals is not yet possible to determine. Other authors have often published photomicrographs showing hemorrhages in the intracochlear lymphatics but have seldom made any reference to either their presence or possible cause.

As stated in the introduction certain limitations are frequently made by experimenters studying the cochlear vasculature. Thus only a few of the regularly occurring cochlear vessels are studied, the two most common of which are the vessel of the basilar membrane and the capillaries of the stria vascularis. By evaluating isolated vessels the importance of the vascular bed as a single functional circulatory unit with different types of vessels influencing each other will be missed. Further the results of this study indicate that by so limiting the vessels to be studied, some important vessels will be overlooked. More importantly as seen in Tables III and IV these include the vessel of the tympanic lip, the limbus vessels and the collecting venules of the scala tympani of the external wall.

The second limitation regarded the location of measurement and investigation, i.e. the vasculature is often studied in the vicinity of greatest hair cell pathology. Our results showed that with this particular noise what hair cell damage did occur was spread throughout the cochlea. Vascular pathology however

increased from base to apex. The lack of agreement between the location of sensory hair cell and vascular pathology has been noted previously (Axelsson 1968; Bohne 1976; Fried et al. 1976). It would seem then that until a consistent correlation, if one exists, can be found between the location of noise induced hair cell loss and vascular pathology the vasculature must be studied throughout the entire cochlea.

The third limitation mentioned in the introduction dealt with factors thought to be indicators of vascular pathology. As mentioned the frequency or density of red blood corpuscles in the various vessels is most typically studied. Often in conjunction with this the frequency of endothelial cells and pericytes and their size and influence on the vessel lumen are examined. Our findings confirm the importance of these factors in that both the mean frequency and spacing and the variability of the frequency and spacing of red blood cells was found to differ between noise and control animals in quite a few of the cochlear vessels (see Figs 1 and 2). In addition one or more of the dimensions regarding the endothelial cells and pericytes as shown in Tables III and IV were also found to be significantly different between noise-exposed animals and controls. Contrarily the existence of perivascular spaces and avascular channels which are also quite frequently mentioned as degenerative phenomena contributed little to the differentiation of experimental from control animals. In the chinchilla then these two parameters would seem to be irrelevant at least with the levels and durations of the particular noise exposure used in this study.

The specific results of this study are not very easily explained. It is difficult to understand how a short-term, relatively innocuous noise which caused an average of 3% total hair cell damage is still able to cause temporary or perhaps permanent vascular pathology. The decreased mean frequency and/or increased variability of the frequency of red blood cells after noise would seem to reflect

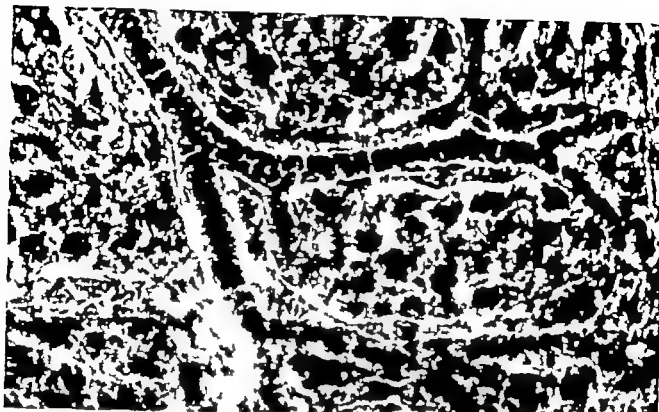

Fig 3 Chinchilla external wall and turn. In noise exposed animals deposits (arrows) were more frequently seen surrounding vessels close to the attachment of the

vestibular membrane VSM = vessel in the estibar membrane

ferences between experimental and control animals. Originally it was our intention to make a completely numerical analysis, there by giving, for example, the number of red blood cells per vessel length or the diameter of vessels in microns. These quantitative measurements were going to replace our presently-used qualitative ones. Our present method involves assigning a subjective value to each parameter based on observations of vessels made within the whole microscopic field. This is done without knowing whether the specimen belongs to the control or experimental group. After consulting with statisticians, however, it was concluded that our present method is a quite satisfactory manner of evaluating vascular change.

Another purpose of our study was to obtain information about how our present technique might be modified to make it faster and easier. The results of this study have been quite helpful in this respect. We were able to determine, for example, that under the noise

conditions used, the vasculature in the chinchilla is similarly affected at both ears. Contrarily, however, we found that noise, at least of the sort used in this study, affected the cochlear turns differently; thus it is necessary to continue making our vascular readings throughout the cochlea.

The levels and durations of the basically low frequency pink noise used in this study produced very limited hair cell damage. No gross differences in hair cell damage were observable between animals exposed to different noise levels or durations. Contrarily, also in the chinchilla, similarly long and intense exposures to noises with most of their acoustic energy concentrated in the higher frequencies are known to cause significant hair cell pathology (Ward & Duvall 1971; Eldredge 1973; Clark et al. 1974; Hunter Duvar & Bredberg 1974; Vertes & Nábelek 1977). Based on head and pinna diffraction and ear canal resonances in the chinchilla, however, it would be expected that to be equally damaging to the

- How B, Grimby G & Thulesius O 1948 Adaptive structural changes of the vascular walls in hypertension and their relation to the control of the peripheral resistance. *Acta Physiol Scand* 44: 255
- ed, M P, Dudek, S. E. & Bolze, B. A. 1976 Basal (ara cochlear lesions following internalizing of cochlear fluids. *Ann Otol Rhinol Laryng* 76: 688
- lans, J III Jr 1967 Vascular patterns of the membranous labyrinth. I. Third S. *memorandum on the Role of the Vestibular Organ in Space Exploration* (ed A Graybiel) p. 741 NASA Washington, D.C.
- 1971 The role of vasoconstriction in noise-induced hearing loss. *Ann Otol* 80: 903
- inter-Duvar I & Bredberg, G 1974 Effect of intense auditory stimulation. Hearing losses and inner ear changes in the chinchilla. *J Acoust Soc Amer* 55: 795
- Sierbals, B 1977a. Acoustic trauma and cochlear microcirculation. *Acta Otorhinolaryngol* 78: 91
- 1977b Pathogenesis of inner ear lesions in acute acoustic trauma. *Acta Otolaryngol* (Stockh) 73: 249
- ankus, R, Axelsson, A, McPherson, III & Miller J 1975 Experimental otal barotrauma. *Acta Otolaryngol* (Stockh), Suppl. 333: 1
- arrence, M 1972 Discussion Following pathogenesis of inner ear lesions in acute acoustic trauma (B Kellertahl) *Acta Otolaryngol* (Stockh) 73: 253
- 1973 I. *in vivo* studies of the microcirculation. *Acta Otorhinolaryngol* 70: 244
- erence M, Gonzalez, G & Hawkins, J E J 1967 Some physiological factors in noise induced hearing loss. *Amer Indus Hyg Assoc J* 28: 425
- Lipscomb D. & Roettger R. 1973 Capillary constriction in cochlear and vestibular tissues during noise stimulation. *Laryngoscope* 83: 299
- Perlman H & Kimura R. 1962 Cochlear blood flow in acoustic trauma. *Acta Otolaryngol* (Stockh) 54: 99
- Siegel S. 1956. *Nonparametric Statistics for the Behavioral Sciences*. McGraw-Hill, New York.
- Short, II 1966 Morphology of the interstitial arterioles in chronic human hypertension. *Brit Heart J* 28: 184
- Short, II S. & Thomson A. D 1959 The arteries of the small intestine in systemic hypertension. *J Path Bact* 78: 321
- Spoendlin H 1971 Primary structural changes in the organ of Corti after acoustic overstimulation. *Acta Otolaryngol* (Stockh) 71: 166
- Verter, II & Nalétek, I V 1977 An audiometric and histologic comparison of noise and drug-induced cochlear pathology in the chinchilla. I. *Les Colloque de l'Institut de la Santé et de la Recherche Médicale Inner ear biology XIV workshop* (ed M Portmann & J-M. Arna), vol 68, p. 265 INSERM Paris.
- Ward W D & Duvall A J 1971 Behavioral and ultrastructural correlates of acoustic trauma. *Ann Otol* 80: 881

A Axelsson M.D
Dept of Otolaryngology
Sahlgrenska sjukhuset
S-413 45 Göteborg
Sweden

an increase in the blood flow rate present at death 3 weeks post-exposure. An increased resistance caused by narrowed vessels could be responsible for such changes in blood flow. It is known that increases in transmural pressure lead to changes in vessel wall thickness (Folkow 1956 Folkow et al. 1958 Short & Thomson 1959 Short 1966) Perlman & Kimura (1962) found that while low level noise causes no visible change in the blood flow rate or in the vessel diameter there was a tendency for the flow rate to increase with increasing noise level. In the vessels examined flow rate returned to normal 30 minutes after the termination of the exposure. The authors noted only occasional vessel dilation and narrowing of vessels was uncommon. Reduction in blood flow rate was not observed. Changes in microcirculation can be understood to occur during acoustic overstimulation that they can still or again be present 3 weeks following such short-term and mild noise exposures as used in this study is surprising. Nevertheless the possibility cannot be rejected that even mild noise exposures can cause long-term or perhaps even permanent structural alterations in the cochlear vasculature.

ACKNOWLEDGMENT

This study was supported by the Swedish Labour Environmental Protection Fund (74/77).

ZUSAMMENFASSUNG

Chinchillas wurden mäßigem Lärm ausgesetzt. Drei Wochen später wurden die Tiere getötet und die Cochlea-Gewebe mit einer Häutchen-Präparatmethode untersucht. Um kleine Veränderungen in den Gefäßen der Cochlea zu beurteilen und subjektive Beeinträchtigung der Grenzen pathologische Veränderungen zu vermeiden wurden Experiment und Kontrolliere vermischt und randomisiert studiert ohne daß der Untersucher wußte zu welcher Gruppe das studierte Präparat gehörte. Die Befunde wurden mit Computer analysiert. Schaden der Haarzellen waren gering. Ein statistisch signifikanter Unterschied der Gefäße der larmexponierten und der Kontrolliere war auch ungewöhnlich. In einigen Gefäßen der Cochlea in den larmexponierten Tieren waren rote Blutkörperchen seltener als in den Kontrollieren.

In anderen Gefäßen konnte man eine Zunahme oder Abnahme der Anzahl von endotelialen und periendothelialen Zellen beobachten.

Ein deutlicher Unterschied zwischen Kontroll- und larmexponierten Tieren fand sich in Form einer erhöhten Variabilität in mehreren der benutzten Gefäßparameter. Dieses verminderte das normale regelmäßige Bild der Cochlea-Gefäße. Dieser Befund war besonders gewöhnlich betreffs Vorkommen und Dichte der roten Blutkörperchen im Gefäßlumen. Im Gegensatz dazu wurden andere Befunde die man früher als typische Beispiele einer Gefäßdegeneration angesehen hat z. B. sekundäre Kanäle und perivaskuläre Räume ebenso oft larmexponierten als in Kontrollierten gefunden.

REFERENCES

- Axelsson A 1968 The vascular anatomy of the cochlea in the guinea pig and in man. *Acta Otolaryngol* (Stockh) Suppl 243.
- Axelsson A & Hallén O 1973 The healing of the external cochlear wall in the guinea pig after mechanical injury. *Acta Otolaryngol* (Stockh) 76 136.
- Axelsson A & Vertes D 1977 Methodological aspects for the study of cochlear blood vessels. In *Les Colloques de l'Institut de la Santé et de la Recherche Médicale. Inner ear biology XIV Workshop* (ed M Portmann & J M Aran) vol. 68 pp. 265-276. INSERM Paris.
- Axelsson A, Hallén O, Miller J M & McPherson D L 1977 Experimentally induced round window membrane lesions. *Acta Otolaryngol* (Stockh) 84 1.
- Axelsson A, Miller J & Holmquist J 1974 Studies of cochlear vasculature and sensory structure: a modified method. *Ann Otol Rhinol Laryngol* 83 537.
- Axelsson A, Miller J & Larsson B 1975 A modified soft surface specimen technique for the examination of the cochlea. *Acta Otolaryngol* (Stockh) 80 16.
- Bohne A A 1976 Mechanisms of noise damage to the inner ear. In *Effects of Noise on Hearing* (ed D Henderson, R Hamernik, D Domanikh & J Mills) p 41. Raven Press, New York.
- Clark W W, Clark C S, Moody D B & Stebbins W C 1974 Noise induced hearing loss in the chinchilla as determined by a positive reinforcement technique. *J Acoust Soc Amer* 56 170.
- Duvaal A J III, Ward W D & Laubala K E 1974 Stria ultrastructure and vessel transport in acoustic trauma. *Acta Otol* 83 498.
- Eldredge D H 1973 Anatomical and physiological correlates of threshold shifts in the chinchilla after exposure to noise. In *Orders of Auditory Function* (ed W Taylor) p 103. Academic Press, New York.
- Engström H, Ades H & Andersson A 1966 *Structural Pattern of the Organ of Corti*. Williams & Wilkins, Baltimore.
- Folkow B 1956 Structural myogenic humoral and nervous factors controlling peripheral resistance. In *Hypotension. Drug Proc of a symposium on hypotensive drugs and the control of vascular tone in hypertension* (ed M Harrington) p 163. Pergamon Press, London.

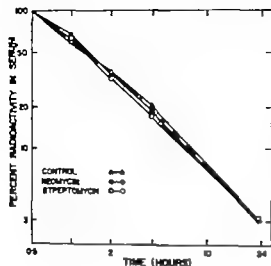

Fig. 1 Retention of radioactive calcium in serum. ^{45}Ca in serum is measured at 0.5, 2, 4 and 24 hours. Average points are shown for 13 control animals, 13 streptomycin-treated animals, and 13 neomycin-treated animals.

margin of the round window was broken away to make a wide opening. The specimens were then immersed in Millonig's OsO_4 solution pH 7.4. After 1–2 hours the bullae were taken through a graded series of dehydrations in ethanol and stored in a 70% solution of ethanol until the following day. The otolithic membranes were then dissected out from the vestibular system and transferred with a pipette into the specimen jars as described earlier (Hawkins & Johnsson 1975; Preston et al. 1975). The otoconia and the neuroepithelium of the maculae were examined for gross changes under the dissecting microscope. A few samples of neuroepithelium were also studied under phase contrast.

To determine the calcium metabolism in bone, small fragments of the otic capsule and of the midshaft of the femur were dissected at the time of sacrifice. The otic bone samples were obtained from the superior or horizontal ampulla and canal. The bone chips were carefully cleaned of soft tissue and dehydrated at 110°C until constant weight was achieved.

For scintillation counting, otolithic mem-

branes were air-dried of the ethanol and dissolved in 1 N HCl. Upon evaporation of the HCl, the scintillant was added and the radioactivity determined. Otic bone and femur chips were decalcified with concentrated formic acid for 3 days and an aliquot was drawn for liquid scintillation counting. Usually pairs of saccular or utricular otolithic membranes were examined together. Weights of the otolithic membranes were not obtained and the uptake of $^{45}\text{CaCl}_2$ was determined for each pair of membranes.

RESULTS

Morphological aspects

This part of the study will be reported in detail elsewhere. In most animals the otoconia covered the entire macula as described and pictured in the literature (Engström et al. 1966; Lindeman 1969; Johnsson & Hawkins 1967; Hawkins & Johnsson 1975; Preston et al. 1975). Abnormal appearing otolithic membranes were present in approximately one third of the animals. These guinea pigs had a markedly reduced number of otoconia in the saccule. The utricle had few or no otoconia above the striola line, giving the appearance of a curved groove or valley in the otoconial layer rather than the ridge commonly seen and referred to as the snowdrift line (Engström et al. 1966). The saccular and utricular findings always occurred hand in hand and were bilateral and more or less symmetrical. This abnormality was not caused by drug treatment, since it was found to roughly the same extent in drug-treated as in untreated control animals. Identification of these animals during dissection was both easy and necessary for the proper evaluation of the results. The markedly reduced and variable mass of otoconia rendered these particular guinea pigs unsuitable for the present incorporation study and they are referred to as "defective" in the text.

Many of the streptomycin-treated animals showed circumscribed defects of the neuroepithelium at the posterior third of the striola

INCORPORATION OF RADIOACTIVE CALCIUM INTO OTOLITHIC MEMBRANES OF THE GUINEA PIG AFTER AMINOGLYCOSIDE TREATMENT

Iris Mechugian Robert E Preston Lars-Göran Johnsson and Jochen Schacht

*From the Kresge Hearing Research Institute and Department of Otorhinolaryngology
University of Michigan Medical School Ann Arbor USA*

(Received October 13 1978)

Abstract The influence of neomycin and streptomycin on the calcium metabolism of the otolithic membranes was investigated in the guinea pig. After chronic treatment with either drug animals were injected intraperitoneally with radioactive calcium. Retention of calcium in the serum was unaffected by drug treatment as was the incorporation of radioactivity into bone (femur and otic capsule). Both drugs inhibited the calcium uptake into saccular and utricular otolithic membranes by 30 to 40%.

Preliminary experiments had demonstrated that the gerbil was highly resistant to the ototoxicity of neomycin and streptomycin. In the guinea pig the effects of aminoglycosides have been well established and therefore these animals were used in this study.

We have previously demonstrated uptake of radioactive calcium into both saccular and utricular otoconia in gerbils (Preston et al 1975). Such uptake could reflect growth of existing crystals neogenesis of otoconia or an exchange of Ca^{++} between endolymph and otoconial CaCO_3 . The reduction in size and number of otoconia with aging in man (Johnson & Hawkins 1972 Ross et al 1976) is in accord with our belief that otoconia are exposed to attrition and depend on an active metabolism for their maintenance.

It is not known which structures are involved in the formation and maintenance of the otoconia but it is tempting to speculate that the neuroepithelium underlying the otolithic membrane participates in this process. We therefore studied the effect of aminoglycosides on calcium incorporation because of their well known ototoxic action on the neuroepithelium. Two drugs known to produce different patterns of damage were chosen, streptomycin which causes injury mainly to crista ampullaris and the otolithic organs and neomycin which is primarily toxic to the cochlea but also affects the saccular neuroepithelium (Hawkins 1976).

METHODS

Forty-eight albino guinea pigs of either sex (250-300 g) were divided into three groups and subjected to the following treatments:

- (1) streptomycin sulfate in saline (700 mg streptomycin base/kg body weight) injected subcutaneously daily for 70-22 days
- (2) neomycin sulfate (100 mg neomycin base/kg body weight) injected subcutaneously daily for 70-22 days
- (3) saline (1 ml/kg body weight) injected subcutaneously daily for 20-22 days

Twenty four hours after the last injection each animal was given $^{45}\text{CaCl}_2$ in saline (4 $\mu\text{Ci/g}$ body weight) intraperitoneally.

Blood samples were obtained at 1/2 hour 1 hour 2 hours 4 hours and 24 hours after isotope injection. Each animal was lightly anesthetized with ether and 0.5-1.0 ml of blood was drawn with a pipette from the orbital venous plexus. The samples were then refrigerated and centrifuged to obtain serum for scintillation counting.

Twenty four hours after isotope injection the animals were killed by decapitation. The bullae were immediately removed and the

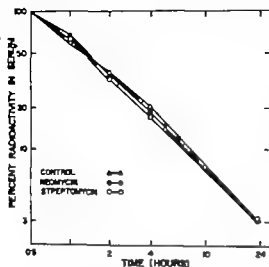

Fig. 1 Retention of radioactive calcium in serum. ^{45}Ca in serum was measured at 0.5, 1, 2, 4 and 24 hours. Average points are shown for 15 control animals, 15 streptomycin-treated animals, and 13 neomycin-treated animals.

margin of the round window was broken away to make a wide opening. The specimens were then immersed in Millonig's OsO_4 solution pH 7.4. After 1–2 hours the bullae were taken through a graded series of dehydrations in ethanol and stored in a 70% solution of ethanol until the following day. The otolithic membranes were then dissected out from the vestibular system and transferred with a pipette into the specimen jars as described earlier (Hawkins & Johnsson 1975; Preston et al. 1975). The otoconia and the neuroepithelium of the maculae were examined for gross changes under the dissecting microscope. A few samples of neuroepithelium were also studied under phase contrast.

To determine the calcium metabolism in bone, small fragments of the otic capsule and of the midshaft of the femur were dissected at the time of sacrifice. The otic bone samples were obtained from the superior or horizontal ampulla and canal. The bone chips were carefully cleaned of soft tissue and dehydrated at 110°C until constant weight was achieved.

For scintillation counting, otolithic mem-

branes were air-dried of the ethanol and dissolved in 1 N HCl. Upon evaporation of the HCl the scintillant was added and the radioactivity determined. Otic bone and femur chips were decalcified with concentrated formic acid for 3 days and an aliquot was drawn for liquid scintillation counting. Usually pairs of saccular or utricular otolithic membranes were examined together. Weights of the otolithic membranes were not obtained and the uptake of $^{45}\text{CaCl}_2$ was determined for each pair of membranes.

RESULTS

Morphological aspects

Thus part of the study will be reported in detail elsewhere. In most animals the otoconia covered the entire macula as described and pictured in the literature (Engström et al. 1966; Lindeman 1969; Johnsson & Hawkins 1967; Hawkins & Johnsson, 1975; Preston et al. 1975). Abnormal appearing otolithic membranes were present in approximately one third of the animals. These guinea pigs had a markedly reduced number of otoconia in the saccule. The utricle had few or no otoconia above the striola line giving the appearance of a curved groove or valley in the otoconial layer rather than the ridge commonly seen and referred to as the snowdrift line (Engström et al. 1966). The saccular and utricular findings always occurred *hand in hand* and were bilateral and more or less symmetrical. This abnormality was not caused by drug treatment since it was found to roughly the same extent in drug-treated as in untreated control animals. Identification of these animals during dissection was both easy and necessary for the proper evaluation of the results. The markedly reduced and variable mass of otoconia rendered these particular guinea pigs unsuitable for the present incorporation study and they are referred to as "defective" in the text.

Many of the streptomycin-treated animals showed circumscribed defects of the neuroepithelium at the posterior third of the striola

INCORPORATION OF RADIOACTIVE CALCIUM INTO OTOLITHIC MEMBRANES OF THE GUINEA PIG AFTER AMINOGLYCOSIDE TREATMENT

Iris Mechigian Robert E. Preston Lars-Göran Johnsson and Jochen Schacht

From the Kresg Hearing Research Institute and Department of Otorhinolaryngology
University of Michigan Medical School Ann Arbor USA

(Received October 23 1978)

Abstract The influence of neomycin and streptomycin on the calcium metabolism of the otolithic membranes was investigated in the guinea pig. After chronic treatment with either drug animals were injected intraperitoneally with radioactive calcium. Retention of calcium in the serum was unaffected by drug treatment, as was the incorporation of radioactivity into bone (femur and otic capsule). Both drugs inhibited the calcium uptake into saccular and utricular otolithic membranes by 30 to 40%.

Preliminary experiments had demonstrated that the gerbil was highly resistant to the ototoxicity of neomycin and streptomycin. In the guinea pig the effects of aminoglycosides have been well established and therefore these animals were used in this study.

We have previously demonstrated uptake of radioactive calcium into both saccular and utricular otoconia in gerbils (Preston et al 1975). Such uptake could reflect growth of existing crystals, neogenesis of otoconia or an exchange of Ca^{++} between endolymph and otoconial CaCO_3 . The reduction in size and number of otoconia with aging in man (Johnsson & Hawkins 1972; Ross et al 1976) is in accord with our belief that otoconia are exposed to attrition and depend on an active metabolism for their maintenance.

It is not known which structures are involved in the formation and maintenance of the otoconia, but it is tempting to speculate that the neuroepithelium underlying the otolithic membrane participates in this process. We therefore studied the effect of aminoglycosides on calcium incorporation because of their well known ototoxic action on the neuroepithelium. Two drugs known to produce different patterns of damage were chosen: streptomycin which causes injury mainly to crista ampullaris and the otolithic organs, and neomycin which is primarily toxic to the cochlea but also affects the saccular neuroepithelium (Hawkins 1976).

METHODS

Forty-eight albino guinea pigs of either sex (250-300 g) were divided into three groups and subjected to the following treatments:

- (1) streptomycin sulfate in saline (700 mg streptomycin base/kg body weight) injected subcutaneously daily for 20-22 days
- (2) neomycin sulfate (100 mg neomycin base/kg body weight) injected subcutaneously daily for 20-22 days
- (3) saline (1 ml/kg body weight) injected subcutaneously daily for 20-22 days

Twenty-four hours after the last injection, each animal was given $^{45}\text{CaCl}_2$ in saline (4 $\mu\text{Ci/g}$ body weight) intraperitoneally.

Blood samples were obtained at 1/2 hour, 1 hour, 2 hours, 4 hours and 24 hours after isotope injection. Each animal was lightly anesthetized with ether and 0.5-1.0 ml of blood was drawn with a pipette from the orbital venous plexus. The samples were then refrigerated and centrifuged to obtain serum for scintillation counting.

Twenty-four hours after isotope injection the animals were killed by decapitation. The bullae were immediately removed and the

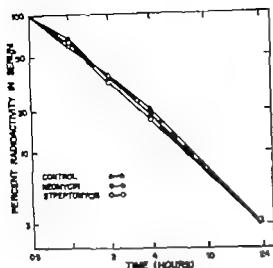

Fig 1 Retention of radioactive calcium in serum. ^{45}Ca in serum was measured at 0.5, 1, 2, 4 and 24 hours. Average points are shown for 15 control animals, 15 streptomycin-treated animals and 15 neomycin-treated animals.

margin of the round window was broken away to make a wide opening. The specimens were then immersed in Millonig's OsO_4 solution pH 7.4. After 1–2 hours the bullae were taken through a graded series of dehydrations in ethanol and stored in a 70% solution of ethanol until the following day. The otolithic membranes were then dissected out from the vestibular system and transferred with a pipette into the specimen jars as described earlier (Hawkins & Johnsson 1975; Preston et al 1975). The otoconia and the neuroepithelium of the maculae were examined for gross changes under the dissecting microscope. A few samples of neuroepithelium were also studied under phase contrast.

To determine the calcium metabolism in bone, small fragments of the otic capsule and of the midshaft of the femur were dissected at the time of sacrifice. The otic bone samples were obtained from the superior or horizontal ampulla and canal. The bone chips were carefully cleaned of soft tissue and dehydrated at 110°C until constant weight was achieved.

For scintillation counting, otolithic mem-

branes were air-dried of the ethanol and dissolved in 1 N HCl. Upon evaporation of the HCl, the scintillant was added and the radioactivity determined. Otic bone and femur chips were decalcified with concentrated formic acid for 3 days and an aliquot was drawn for liquid scintillation counting. Usually pairs of saccular or utricular otolithic membranes were examined together. Weights of the otolithic membranes were not obtained and the uptake of $^{45}\text{CaCl}_2$ was determined for each pair of membranes.

RESULTS

Morphological aspects

This part of the study will be reported in detail elsewhere. In most animals the otoconia covered the entire macula as described and pictured in the literature (Engström et al 1966; Lindeman 1969; Johnsson & Hawkins, 1967; Hawkins & Johnsson 1975; Preston et al 1975). Abnormal appearing otolithic membranes were present in approximately one third of the animals. These guinea pigs had a markedly reduced number of otoconia in the saccule. The utricle had few or no otoconia above the stria line, giving the appearance of a curved groove or valley in the otoconial layer rather than the ridge commonly seen and referred to as the snowdrift line (Engström et al 1966). The saccular and utricular findings always occurred hand in hand, were bilateral and more or less symmetrical. This abnormality was not caused by drug treatment since it was found to roughly the same extent in drug-treated as in untreated control animals. Identification of these animals during dissection was both easy and necessary for the proper evaluation of the results. The markedly reduced and variable mass of otoconia rendered these particular guinea pigs unsuitable for the present incorporation study and they are referred to as "defective" in the text.

Many of the streptomycin-treated animals showed circumscribed defects of the neuroepithelium at the posterior third of the stria

Table I Calcium incorporation into bone expressed as $\mu\text{moles Ca incorporated/gram}$

Treatment	Femur (μmoles)	Otic capsule (μmoles)
None (controls)	6 ± 10 (15)	78 ± 36 (14)
Streptomycin	23 ± 7 (15)	78 ± 41 (11)
Neomycin	25 ± 8 (13)	94 ± 68 (10)

Incorporation was calculated from radioactivity in bone samples and serum radioactivity over 24 hours (see text). Numbers are means \pm S.D. with numbers of animals in parentheses. Differences are not significant by *t* test.

line. These lesions were roundish and varied in size. If large enough the otoconia above the epithelial defect were missing. These membranes appeared totally different from the membranes found in the defective animals. Neomycin treated animals showed no visible changes of macular morphology.

Retention of ^{45}Ca in serum. Values for serum radioactivity plotted against time gave a straight line on a double logarithmic plot. A regression analysis of this curve was carried out for each animal and data were analyzed further only if a good fit of the regression curve to the data points was obtained ($r^2 > 0.9$). Five out of 48 animals did not fit this criterion.

The average slope of these curves (Fig. 1) for the normal animals was -90 ± 10 S.D. (log cpm $^{45}\text{Ca}/\log \text{time}$). This meant that approximately 5% of the radioactivity found 1/2 hour after injection was still present after 24 hours. There were no statistically significant differences between control animals and those receiving either neomycin or streptomycin.

^{45}Ca incorporation into otolithic membranes and bone. For each of the animals ^{45}Ca in the serum was integrated for the 24 hour period from isotope injection to sacrifice. This value was the basis to which calcium incorporation into otolithic membranes and bone was normalized.

Incorporation into neither femur nor otic capsule (Table I) was significantly affected by treatment of the animals with antibiotics.

In contrast calcium incorporation into oto-

lithic membranes was influenced by both neomycin and streptomycin (Table II). There was a significant 30–40% decrease in the rate of incorporation into both the saccular and utricular otolithic membranes.

No attempts were made to determine whether the guinea pigs with defective otolithic membranes showed less uptake in relation to the total mass of otoconia compared with the animals with a normal complement of otoconia. We can only conclude that the absolute incorporation per sample was much smaller in these animals.

DISCUSSION

The present study demonstrates an active incorporation of serum calcium into the otolithic membranes in the adult guinea pig. The significant finding is that neomycin and streptomycin specifically interfere with calcium uptake into the otolithic membranes. No effects were seen on the retention of calcium in the serum or on the uptake into femur and otic capsule.

The ototoxic drugs used in this experiment caused the expected degeneration of the macular neuroepithelium with its supporting elements whereby streptomycin caused more serious degeneration in the macula utriculi.

Table II Calcium incorporation into otolithic membranes expressed as $\mu\text{moles Ca incorporated/pair}$

Treatment	Sacculi (μmoles)	Utriculi (μmoles)
None (Normal controls)	11 ± 6 (9)	169 ± 36 (9)
Streptomycin	81 ± 31 (13)*	99 ± 53 (15)*
Neomycin	76 ± 15 (8)*	90 ± 3 (11)*
None ("defective" controls)	4 ± 18 (7)*	83 ± 48 (6)*

Incorporation was calculated from radioactivity in a pair of otolithic membranes and from serum radioactivity over 4 hr (see text). Numbers are means \pm S.D. with numbers of animals in parentheses. Significance of difference from normal controls was analysed by one way ANOVA. $0.02 > p > 0.01$ $p < 0.01$.

than neomycin did in the saccular macula. Streptomycin also had a more specific effect on the type I sensory cells. No visible effects of the neomycin on the macula utriculi was observed. In some of the streptomycin-treated animals, there was a circumscribed loss of otoconia which in all likelihood affected the amount of calcium uptake. The fact however that streptomycin also caused a decreased uptake in saccular membranes which displayed no visible loss of otoconia suggests that the total mass of otoconia was only one of several determining factors in this experiment.

It seems surprising that the two drugs which caused different degrees of morphological damage to the maculae apparently decreased the calcium uptake in both the saccule and utricle to more or less the same percentage. It seems likely that the observed uptake mainly reflects incorporation into the otoconial CaCO_3 which represents the largest part of the mass in the specimens. Since the samples also included the membranous portion (Johnson & Hawkins 1967) some calcium incorporation could have occurred into this layer of the membrane or into the organic substance holding the crystals together.

The mode of action of ototoxic drugs is complex. In addition to acting on the sensory cells they also alter the so-called "dark cells" in the labyrinth (Hawkins & Preston 1975) and thus probably affect the homeostasis of the inner ear fluids which in turn may cause sensory cell loss. In our experiments, the streptomycin dosage was sufficient to have damaged the "dark cells" in the wall of the utricle. The possible function of the dark cells in the maintenance of the otoconia remains enigmatic (Lam 1973) and it is impossible to say if or to what extent such changes affected the calcium incorporation.

Recently Schacht and collaborators (Schacht 1976; Schacht et al. 1977) have proposed a biochemical explanation for aminoglycoside-induced cochlear toxicity. Part of the suggested mechanism assumes a displacement of calcium from binding sites in the cell

membranes by the drugs. The basis for the decreased uptake of calcium into otolithic membranes in the presence of drugs remains uncertain. The cause may be manifold and as complex as the action of the drugs themselves. In order to account for the lack of effect on the bone one must invoke a site-specific mechanism in the vestibular system. This may be a specific site for calcium binding which is absent from other tissues in analogy to the proposed mechanism of the auditory toxicity. On the other hand, an elevated and persistent concentration of aminoglycosides in the inner ear fluids may be a contributing factor. Damage to the neuroepithelium and notably the supporting elements could be directly responsible for a decreased renewal of the otoconia. Yet the fact that neomycin decreased the calcium uptake in the utricle without visibly involving its neuroepithelium makes the hypothesis appear oversimplified.

It is evident from these experiments that the incorporation of serum calcium into the otolithic membranes can be influenced by ototoxic drugs. It is not clear how the calcium turnover of the otoconia relates to the systemic calcium metabolism and notably that of the bone which lies in such a close proximity to the maculae. Further studies of the metabolism of otoconia under the influence of other ototoxic drugs, calcium regulating hormones or weightlessness are needed.

ZUSAMMENFASSUNG

Der Einfluss von Neomycin und Streptomycin auf den Kalzium-Metabolismus der otolithischen Membranen wurde in Meerschweinchen untersucht. Nach chronischer Gabe der Antibiotika wurden die Tiere intraperitoneal mit radioaktivem Kalzium injiziert. Drogenbelastung hatte keinen Einfluss auf die Retention der Radioaktivität im Serum und den Kalziumabbau im Knochen (Femur und Labyrinthkapsel). Beide Antibiotika erniedrigten die Einbauraten in die otolithischen Membranen der Macula utriculi und sacculi um 30 bis 40%.

ACKNOWLEDGEMENT

This research is supported by Grant NS 11672 and Program Project Grant NS 05785 from the National Institutes of Health.

REFERENCES

- Engstrom H, Ades H W & Anderson A 1966 *Structural Pattern of the Organ of Corti* p 172. Almqvist & Wiksell Stockholm
- Hawkins J E Jr 1976 Drug ototoxicity. In *Handbook of Sensory Physiology* (ed W D Kandel & W D Neff) vol 5 p 707. Springer Verlag, Berlin
- Hawkins J E Jr & Johnsson L-G 1975 Microdissection and surface preparations of the inner ear. In *Handbook of Auditory and Vestibular Research Methods* (ed C A Smith & J A Vernon) p 5. Ch C Thomas Springfield Illinois
- Hawkins J E Jr & Preston R E 1975 Vestibular ototoxicity. In *The Vestibular System* (ed R F Naunton) p 371. Academic Press, New York
- Johnsson L-G & Hawkins J E jr 1972. Sensory and neural degeneration with aging as seen in microdissections of the human inner ear. *Ann Otol Rhinol Laryngol* 81: 179
- 1967 Otolithic membranes of the saccule and utricle in man. *Science* 157: 1454
- Lindeman H H 1969 Studies on the morphology of the sensory regions of the vestibular apparatus. *Adv Anat Embryol Cell Biol* 42: 1
- Lim D J 1973 Formation and fate of the otoconia: scanning and transmission electron microscopy. *Ann Otol Rhinol Laryngol* 82: 23
- Preston R E, Johnsson L-G, Hall J H & Schacht J 1975 Incorporation of radioactive calcium into otolithitic membranes and middle ear ossicles of the gerbil. *Acta Otolaryngol* (Stockh) 80: 269
- Ross M R, Johnsson L-G, Peacor D & Alford L F 1976 Observations on normal and degenerating human otoconia. *Ann Otol Rhinol Laryngol* 85: 318
- Schacht J 1976 Biochemistry of neomycin ototoxicity. *J Acoust Soc Amer* 59: 940
- Schacht J, Lodbl S & Weiner N D 1977 Effects of neomycin on polyphosphoinositides in inner ear tissues and monomolecular films. In *Membrane Tension* (ed M W Miller & A E. Shamoo), p 191. Plenum Press, New York

Dr Jochen Schacht
Kresge Hearing Research Institute
University of Michigan Medical School
Ann Arbor
Michigan 48109
USA

MELANIN CAPACITY TO ACCUMULATE DRUGS IN THE INTERNAL EAR

A Study on Lidocaine, Bupivacaine and Chlorpromazine

L. Lyttkens, B. Larsson, H. Göller, S. Englesson and J. Ståhle

*From the Departments of Otolaryngology, Ophthalmology, Anaesthesiology and Toxicology,
University of Uppsala, Uppsala, Sweden*

(Received July 17 1978)

Abstract. The distribution and retention of labelled lidocaine, bupivacaine and chlorpromazine in melanin in the internal ear after intravenous and intraperitoneal injection were assessed by whole-body autoradiography. Both young pigmented hooded rats and albino rats were studied. In the pigmented rats chlorpromazine showed the greatest accumulation, which was more pronounced in the cochlea than in the vestibular portion. The other two substances were evenly distributed in the internal ear. After single injection of chlorpromazine and of bupivacaine these substances were still bound to the melanin of the internal ear after 14 days, which was the longest survival time. Lidocaine, on the other hand, had disappeared after only 4 days. Strong uptake and retention of the three substances were observed in the eyes of pigmented animals. In albino animals there was very little, transient uptake in the internal ear of chlorpromazine and bupivacaine, but not of lidocaine. In studies *in vivo* on isolated bovine eye melanin there was considerably greater adsorption of chlorpromazine than of lidocaine and bupivacaine. An uptake was noted in the human eye in experiments *in vivo*. Clinical test revealed no acute or late damage to hearing or sight after large doses of lidocaine. The participation of melanin in different basal labyrinthine functions such as the energy transfer mechanism and the sound protective mechanism is discussed in the light of the results obtained. Further the theory is put forward that the melanin affinity of certain substances can be of both therapeutic and ototoxic importance.

The capacity of melanin to accumulate chloroquine has been well documented (Potts 1964, Ullberg et al 1970, Lindquist & Ullberg 1977, Lindquist 1973, Dencker & Lindquist 1975). Prolonged high-dose therapy is known to cause damage to the eyes (Meier Ruge 1973) as well as to the internal ears (Hart & Naumton 1964, Toone et al 1965). The strongest affinity for melanin has been noted

for polycyclic amines. Besides chloroquine this category also includes antibiotics of the amino-glycoside type and phenothiazine derivatives.

The uptake of drugs by melanin can be studied *in vitro* as well as *in vivo*. Differences in the uptake under these two conditions have been observed (Lindquist 1973). *In vitro* investigations of the uptake can be made according to the method of Potts (1964) using isolated beef eye melanin granules. With this technique (Lindquist 1973) a very high uptake of kanamycin (89%), streptomycin (60%) and chloroquine (85%) has been found. Low uptake has been reported for lidocaine (Englesson et al 1976) and no uptake of salicylic acid (Lindquist, 1973).

In vivo investigations based on whole-body autoradiography as described by Ullberg (1954, 1977) have revealed substantial accumulation of chloroquine and chlorpromazine in the melanin-bearing tissues in the eye, skin and hair-follicles (Lindquist & Ullberg, 1977). The same authors also observed for the first time an accumulation of chloroquine in the internal ear of pigmented animals. The detailed distribution of labelled chloroquine in the labyrinth was described shortly afterwards (Dencker & Lindquist 1975).

The aim of this study is twofold: (a) to study acute and late effects upon hearing and vision in man of large doses of lidocaine, which according to our previous findings ac-

cumulates in the melanin in the internal ear and (b) to investigate autoradiographically the adsorption of bupivacaine and chlorpromazine to melanin in the internal ear both *in vivo* and *in vitro*. Bupivacaine was selected because it is a long-acting local anaesthetic with a potential mitigating effect upon tinnitus. Chlorpromazine was investigated for two reasons. Firstly because this substance has a well documented local anaesthetic effect. Secondly the substance being a phenothiazine derivative it is richly accumulated by the melanin in the eye and the skin (Lindquist & Ullberg 1972) so that a substantial uptake in the internal ear could be expected.

Distribution of pigment in the internal ear

Areas of pigmentation are easily seen in the cochlea and the vestibular part of the labyrinth of pigmented animals and man but they appear to be absent from the labyrinth of albinos (Wolff 1931). The pigment in the internal ear is commonly considered to be melanin (Beck 1961). It appears in two different forms either freely as small round clusters of 7–10 μm or included in melanocytes (Savin 1965; Hilding & Ginzburg 1977). These melanocytes can have close contacts with capillaries and are found profusely in well vascularized areas of apparent secretory or metabolic importance.

In man the pigment cells are scattered throughout the internal ear except for the semicircular canals. Pigment cells are most common in the cochlea their density being greatest on the bony wall of the modiolus and the osseous spiral lamina (La Ferrière et al. 1974). In the modiolus they lie in the delicate connective tissue in the interstices of the cribriform area and along the connective tissue forming the proximal wall of the scala (Wolff 1931). They also occur in Reissner's membrane. The pigment cells in the stria vascularis are more abundant than in the spiral ligament (Savin 1965). In the stria vascularis the pigment cells are identical with the intermediate cells which are therefore considered

to be melanocytes derived from the neural crest (Hilding & Ginzburg 1977).

In the vestibular part of the labyrinth in man pigments are found in the walls of the utricle and saccule and in the crus commune and the ampullae but not in the semicircular canals. The pigments can be seen on both sides of the cristae (Sieber & Schmidt 1962) not inside the cells but dispersed as fine granulations or clusters (Savin 1965). Pigment cells in close relation to minor blood vessels are observed in the ampullar endings (Savin 1965).

In contrast to man no pigment cells are found in the delicate connective tissue within the interstices of the cribriform modiolus in lower mammals (Wolff 1931). Neither has pigment been observed in the walls of the saccule of pigmented guinea pigs (La Ferrière et al. 1974). An abundance of pigment proportional to the pigmentation of the fur (Beck 1961) can be seen in most guinea pigs in low magnification in the area of the spiral ligament and the stria vascularis (Stahle, Engström, Höglberg 1973). Conspicuous pigment cells also liberally adorn the walls of the utricle, the ampullae and the semicircular canals (La Ferrière et al. 1974). In rats a rich occurrence of pigmented cells in the stria vascularis has been observed by Hilding & Ginzburg (1977).

Kimura (1969) has described a close relationship between the dark cells and the subepithelial layers of melanocytes in the vestibular labyrinths of vertebrates such as the guinea pig, bat, opossum, monkey and man. The dark cells formed a distinct pattern in the ampullae, utricle and common crus. Melanocytes were organized subepithelially in patterns similar to those of the dark cells in all pigmented animals. The cell processes and even the cell bodies of the melanocytes were occasionally found among the basal infoldings of the dark cells. On the basis of their ultrastructural appearance the dark cells have been attributed a significant role in the active transport of electrolytes in the vestibular labyrinth (Kimura 1969). Similar qualities have been observed in the dark cells in the endolympha

tic sac (Lundquist, 1976; Harada & Gafar, 1976) where subepithelial pigments have been revealed in experimental animals (Lundquist et al., 1964). The resemblance in the distribution of pigment in the internal ear between different species of experimental animals and man makes us believe that general conclusions might be drawn from the experiments on young rats and/or from the experiments on human temporal bones and eyes.

Preliminary experimental and therapeutic trials

The observation of apparent accumulation of chloroquine in the pigment of the labyrinth led us to think that this characteristic of melanin could be of value for therapeutic purposes. Stimulated by earlier reports (Bárány, 1935; Fowler, 1953; Gejrot, 1963) on the mitigating effect of intravenously administered local anaesthetics on tinnitus, we assumed that this effect was due to some local action of the anaesthetics upon the internal ear. We started with a short experimental as well as a clinical investigation of lidocaine, which was accumulated in the modiolus in young pigmented rats. Albino rats, on the other hand, showed no accumulation at all of labelled lidocaine in the internal ear (Englsson et al., 1976).

These experiences led to some therapeutic trials in patients with severe and disabling tinnitus. Relief was achieved for up to 7 months after high-dose lidocaine treatment (Englsson et al., 1976). The limited knowledge of acute and late side-effects of high-dose lidocaine therapy motivated the clinical study reported in the following.

1. HIGH DOSE THERAPY WITH LIDOCAINE

A Clinical Toxicological Study in Man
Hearing and vision were studied in two different categories of subjects in order to analyse acute and late side-effects. (1) The first was a group of 9 patients who were given large doses of lidocaine as a general anaesthetic during middle ear reconstructive surgery, namely 6 mg per kg body weight per hour

intravenously. The total dose of lidocaine ranged between 750 and 2600 mg. Hearing and vision were tested in all cases shortly before surgery. A second test was performed on the first day after surgery in 4 cases and within a week after surgery in the remaining 5 (?). The second group comprised 11 children treated with lidocaine for convulsions during the neonatal period (Norell & Gamstorp, 1970). The dose given was initially 4 mg per kg body weight per hour intravenously with a gradual reduction over a period of 4-5 days. The dosage varied between 148 and 696 mg per kg body weight. The total amount of lidocaine administered to these children ranged between 394 and 2784 mg. The hearing and visual examinations, which were intended as a study of the late effects, were performed 5-7 years after the treatment.

The test methods for the two groups were essentially the same. Hearing was measured with a pure tone audiogram in all cases. The patients in the first group (the acute study) also underwent speech audiometry.

The ophthalmological examination comprised tests of visual acuity and colour vision, examination of the optic media, and ophthalmoscopy. The first group also underwent a visual field examination with red stimuli for central isopters using the Goldman perimeter.

The results were as follows. In the first group (study of acute effects) no differences were found in hearing and vision on comparing the immediately pre- and postoperative results.

In the follow-up of the 11 children exposed to large doses of lidocaine in the neonatal period, the ophthalmological examination showed no signs of disturbances which could be related to the treatment. Two of the children were mentally retarded and could not be completely examined. Some of the children had defective visual acuity which could be related to other circumstances. Hearing tests revealed a unilateral sensorineural hearing loss in one case. All other children had normal hearing.

II LIDOCAINE BUPIVACAINE AND CHLORPROMAZINE AFFINITY TO MELANIN IN EXPERIMENTAL ANIMALS AND IN TISSUE SECTIONS

Material and Methods

Labelled compounds ^{35}S -chlorpromazine with a specific activity of 7.2 mCi/mmol was obtained from the Radiochemical Centre Amersham England. It was dissolved in 28 mM HCl with a molar ratio of 1:1 thus yielding the hydrochloride.

Bupivacaine hydrochloride (kindly supplied by the manufacturer AB Bofors Nobel Pharma Södertälje Sweden) was tritiated by catalytic hydrogen exchange in solution with tritium gas yielding a specific activity of 5.7 Ci/mmol (Radiochemical Centre Amersham England). The ^3H bupivacaine hydrochloride was stored at -20°C dissolved in ethanol until used. The injectable solution was prepared by evaporation of the ethanol and the residue was redissolved in distilled water. The radiochemical purity was analysed by thin layer chromatography on silica gel in a solvent system of methanol 25% ammonium hydroxide (100:15 v/v) whereby no impurity was found. ^{14}C lidocaine hydrochloride (specific activity 2.85 mCi/mmol) was provided from New England Nuclear Boston Mass. USA.

Animals Young pigmented hooded rats (Lister) were used on day 11–18 post partum. Albino rats (Sprague Dawley) were used on day 13–14 post partum.

Whole-body autoradiography Whole-body autoradiography was performed as described by Ullberg (1954, 1977). Pigmented and albino rats were injected intraperitoneally with 20 μCi of ^{35}S -chlorpromazine hydrochloride.

The hooded rats were killed 20 min, 1 hour, 4 hours, 1 day, 4 days and 14 days and the albino rats 1 hour, 1 day, 4 days and 8 days after the injection by an overdose of chloroform.

Subsequently all animals were mounted in a gel of carboxymethyl cellulose followed by rapid freezing in a mixture of solid carbon

dioxide and hexane (-78°C). From every rat 20 μm and 60 μm thick whole-body sagittal sections were cut on tape (Minnesota Mining and Manufacturing Co. No. 688). After being freeze-dried at a temperature of -20°C , the sections were apposed to X-ray film (Industrex C and Kodirex Kodak) for exposure. A series of young pigmented and albino rats, identical with the above, were injected i.p. with 900 μCi per rat of ^3H bupivacaine hydrochloride. The survival times were similar to those of the previous series. 20 μm thick sections were cut and placed on ^3H film (Ceaverken Strängnäs Sweden) which is an X-ray film lacking the antiscratch gelatin layer and therefore sensitive to tritium radiation. \square gross autoradiography (Larsson & Ullberg, 1977a, b).

In vitro autoradiography To investigate the uptake of ^{35}S -chlorpromazine, ^3H -bupivacaine and ^{14}C lidocaine in the melanin of the human eye and the internal ear *in vitro* tape mounted sections from these organs were incubated in aqueous solutions of the three compounds and then autoradiographed.

All sections were allowed to freeze-dry. The incubation solutions consisted of 1.5 μCi ^{35}S -chlorpromazine hydrochloride, 250 μCi ^3H bupivacaine hydrochloride or 2 μCi ^{14}C lidocaine hydrochloride dissolved in 70 ml distilled water respectively. The sections were submerged for 10 minutes in 20 ml portions of incubation solution at room temperature and rinsed for 60 minutes in running tap water and then air-dried. Autoradiograms were made by apposition of the sections to appropriate X-ray films (Industrex-C (Kodak) for ^{35}S and ^{14}C , the ^3H film (Ceaverken) was used for ^3H). After exposure the sections were stained according to the Masson-Fontana method for melanin and subsequently mounted under cover glasses in Euparal. \square

In vitro investigation Melanin from bee eyes was prepared by a mechanical method described by Potts (1964). The reactions of the pigment with chlorpromazine hydrochloride and bupivacaine hydrochloride respectively

Table I Semiquantitative evaluation of whole-body autoradiograms after intraperitoneal injections of ^{35}S -chlorpromazine ^3H -bupivacaine and ^{14}C -lidocaine respectively in young hooded rats

The uptake in three different parts of the internal ear (modiolus, stria vascularis and vestibule) is related to the uptake in the eye which has been assigned the highest value throughout (+++). The scale used is relative in the increasing order - + ++ +++

Drug	Survival time	Site of accumulation			
		Modiolus	Stria vascularis	Vestibule	Eye
^{35}S -chlorpromazine	20 min	++	+	+	+++
^{35}S -chlorpromazine	1 hour	+	+	+	+++
^{35}S -chlorpromazine	4 hours	+	+	+	+++
^{35}S -chlorpromazine	1 day	+	++	+	+++
^{35}S -chlorpromazine	4 days	+	++	+	+++
^{35}S -chlorpromazine	14 days	+	+	-	+++
^3H -bupivacaine	20 min	+	+	+	+++
^3H -bupivacaine	1 hour	+	+	+	+++
^3H -bupivacaine	4 hours	+	+	+	+++
^3H -bupivacaine	1 day	+	+	+	+++
^3H -bupivacaine	4 days	+	+	+	+++
^3H -bupivacaine	14 days	+	+	+	+++
^{14}C -lidocaine ^a	1 hour	+	-	-	+++
^{14}C -lidocaine ^a	4 hours	+	-	-	+++
^{14}C -lidocaine ^a	1 day	+	-	-	+++
^{14}C -lidocaine ^a	4 days	-	-	-	+++
^{14}C -lidocaine ^a	14 days	-	-	-	+++

^aReport on lidocaine has been published earlier (Engelsson et al. 1976)

Note: there is no quantitative correspondence between different survival times or different drugs concerning the accumulation in the eye

were produced mainly according to the method of Potis (1964). 2.5 μmoles of the substance dissolved in 5 ml distilled water 1 ml M/15 Sørensen buffer (pH 7.0) and 1 ml of the 10 mg/ml-pigment suspension were mixed and incubated for 45 minutes at room temperature. In that time an equilibrium was established between the melanin-bound and non-bound substances and the two fractions were separated by centrifugation at 35 000 g for 10 minutes in a MSE 25 high-speed centrifuge. The concentration of the substance in the supernatant was measured by a Hitachi Perkin-Elmer 174 spectrophotometer at 307 nm for the chlorpromazine and at 335 nm for the bupivacaine. By referring these concentrations to corresponding values for the initial concentrations (obtained by replacing 1 ml pigment suspension with 1 ml distilled water in the reaction mixture) the melanin affinities could be calculated.

The experiments were carried out in duplicate.

Results

Pigmented rats

Accumulation of labelled lidocaine bupivacaine and chlorpromazine was studied at four points—the modiolus, stria vascularis, vestibule and eye.

The total radioactivity after survival times of 20 minutes to 14 days was evaluated semiquantitatively (Table I). A very strong uptake in the eyes dominated all autoradiograms (Fig. 1). Distinct accumulation was noted in the modiolus for all three substances (Figs 2, 3, 4). Local as well as specific variations in the labyrinthine uptake of the three compounds were observed. Chlorpromazine showed the most pronounced accumulation to the stria vascularis in comparison with the two other compounds (Fig. 4). This compound had the

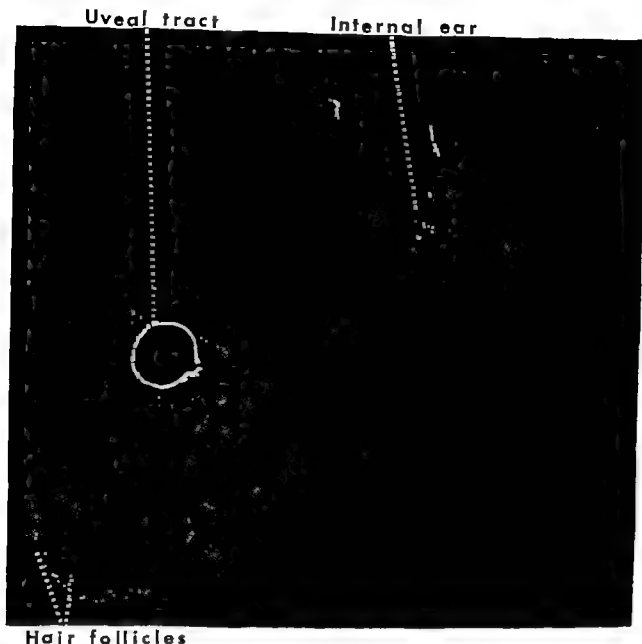

Fig. 1 Detail of an autoradiogram of a young hooded rat 4 hours after an intraperitoneal injection of ^3H bupivacaine. There is a high accumulation in the uveal tract

the internal ear (stria vascularis and modiolus) and the hair follicles $\times 5$

strongest affinity to melanin and lidocaine the weakest. Chlorpromazine and bupivacaine were discovered in all three studied parts of the internal ear while lidocaine was found in the modiolus but not in the stria vascularis or the vestibule. As regards regional differences a tendency to a stronger accumulation in the cochlea than in the vestibule was noted (Figs. 2 and 3).

The duration of the retention of the three compounds in the internal ear varied. Chlor

promazine and bupivacaine were both observed from 20 minutes after injection up to 14 days. Lidocaine on the other hand was not identified at its single place of uptake in the modiolus 4 days after injection (Table I).

Albino rats

No accumulation or retention was observed in the eyes of albino rats except for very weak radioactivity at one day in the rat injected with ^{35}S -chlorpromazine.



Fig. 2 Detail of an autoradiograph showing the internal ear of a young hooded rat 4 days after an intraperitoneal injection of ^3H -bupivacaine. Note the high accumulation in the stria vascularis (Arrows) and modiolus. $\times 6$

After the injection of ^{35}S -chlorpromazine there was a slight radioactivity at 1 hour and 1 day in the modiolus and stria vascularis of be albino rats but at 4 days the whole internal ear was empty. The accumulation of ^3H -bupivacaine in the internal ear was very slight and was limited to the stria vascularis at 1 hour and 1 day. No radioactivity was observed in the modiolus or vestibule and at 4 days the whole internal ear was emptied. There was no uptake in the internal ear of albino rats injected with ^{14}C -lidocaine as has been reported by our group previously (Englesson et al 1976).

In vitro investigations

These studies were carried out in two ways,

(1) using isolated bovine eye melanin and (2)



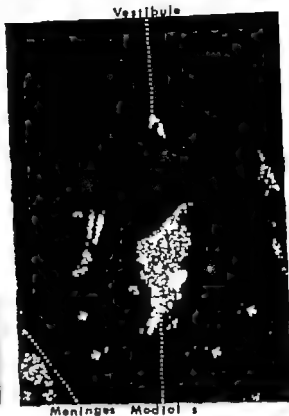

Fig. 3 Detail of an autoradiograph of a young hooded rat 1 hour after an intraperitoneal injection of ^{35}S -chlorpromazine. There is high accumulation in the internal ear. Besides the apparent uptake in the modiolus, the spiral osseous laminae are delineated as well as the stria vascularis (Arrows), at several levels. $\times 1$

by incubation of human temporal bone and human eye sections

(3) Chlorpromazine showed a high adsorption to isolated bovine eye melanin whereas the adsorption of lidocaine and bupivacaine

Table II Adsorption of different compounds to isolated bovine eye melanin

Compound	Relative adsorption in per cent	Compound (Landquist 1973)	Relative adsorption in per cent
Lidocaine	12	Salicylic acid	0
Bupivacaine	19	Streptomycin	60
Chlorpromazine	86	Quinine	68
		Kanamycin	89
		Chloroquine	97

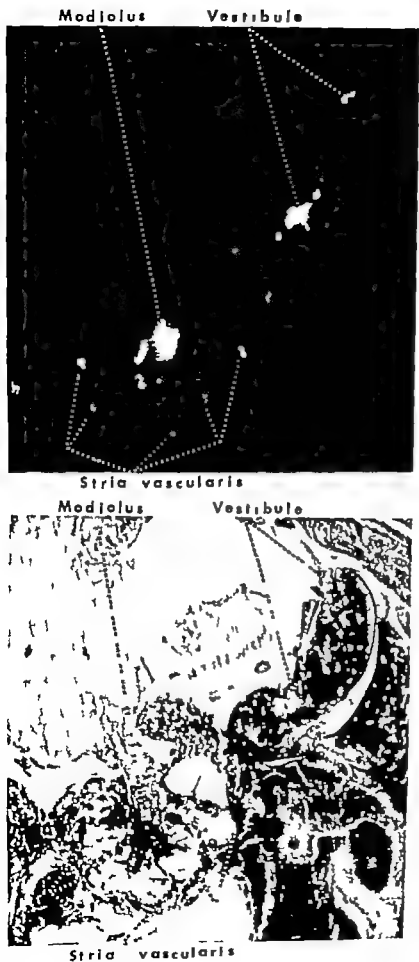

Fig 4 Detail of an autoradiogram (upper figure) with the corresponding section (lower figure) of a young hooded rat 4 days after an intraperitoneal injection of ^{35}S -chlorpromazine. Note the high accumulation in the melanin of the internal ear. The extent of the cochlea is apparent from the regular arrangement of the uptake in the stria vascularis. The localized radioactivity outside the cochlea correspond to vestibular structures and

Fig. 5 Autoradiogram showing the affinity of ^{35}S -chlorpromazine for human eye melanin *in vivo*. The eye is sagittally sectioned. The apparent uptake of radioactive substances in the iris and the ciliary body corresponds to the high melanin content of these tissues. 4

to this melanin was much lower (Table II). A comparison with other previously studied compounds such as antibiotics of the aminoglycoside type and chloroquine is presented in the table.

(2) The autoradiograms of human temporal bone sections from a newborn infant and a 76-year-old man showed no definite accumulation of labelled substances in the internal ear. These results are not quite conclusive owing to technical difficulties in preparing qualitatively acceptable whole temporal bone sections. Experiments with this purpose are in progress.

The eye from a 68-year-old man showed an apparent accumulation of chlorpromazine in the uveal tract (Fig. 5) and a scanty accumulation of bupivacaine and lidocaine at this site.

DISCUSSION

Melanin is present in the internal ear in both pigmented animals and in man and the

amount of melanin in the internal ear is related to the amount of pigment in the skin and iris (Bonzacconi 1965; Anticaglia 1970). The melanin in the internal ear can occur both as pigment in the melanocytes (mainly in the cochlea) and as free granulations and clusters $7\text{--}10\text{ }\mu\text{m}$ long (mainly in the vestibular portion).

Several reports imply that hearing is better preserved in coloured than in white populations. Bunch & Rauford (1931) studied the hearing in negro and in white American hospital patients with the same cultural background. The hearing was found to be better in the black than in the white patients in the frequency range above 2000 Hz and the differences increased with age. Post (1964) evaluated hearing examinations of American conscripts for the Second World War and noted that coloured males above middle-age had better hearing for high-frequency tones than white males of the same age groups. Roberts & Bayless (1967) studied a material from the Health Examina-

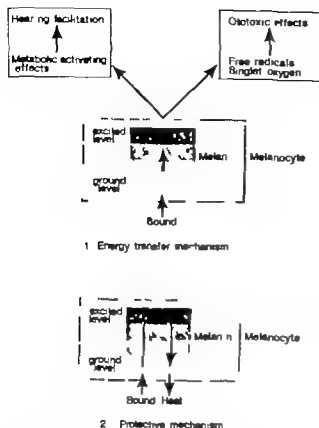

Fig 6 Melanin can be regarded as an amorphous semiconductor with a high redox potential. With these properties it is theoretically conceivable that melanin may take part in different processes in the internal ear as exemplified in this illustration

tion Survey by the National Center for Health Statistics. In summary they found better hearing in coloured groups especially men over 30 years of age. In 1972 Karsai investigated 836 dock workers with a relatively uniform background. He noted significantly better hearing for treble tones in the coloured men than in the white ones. Shephard & Goldstein (1964) made a study of coloured and white individuals both men and women and reported in contrast to all the authors cited above that the white groups had better hearing. Each of their groups only comprised about 20 persons however and the reliability of the results may therefore be questioned.

The transient effect of exposure to noise so called temporary threshold shift (TTS) was examined by Tota & Bocci (1967). Pure tone stimulation with 100 dB/1 000 Hz for 3 minutes was used and a significantly lower TTS was found in brown-eyed than in blue-eyed indi-

viduals. They considered the possibility that the melanin in the stria vascularis might have a protective effect whereby brown-eyed persons would be more resistant to noise damage than blue-eyed persons. Hood et al (1974) have since clearly confirmed the finding that the melanin content of the iris as determined by eye coloration bears a direct relationship to the temporary threshold shift. The same authors also found that for low levels of stimulus intensities there was little difference between brown-eyed and blue-eyed persons but with higher intensities the differences increased being highly significant at the 170 dB level. From their results they concluded that at lower stimulation levels (up to 100 dB) the function of melanin would be in auditory adaptation and at higher levels (120 dB) it would be in auditory fatigue. They therefore postulated a possible protective effect of melanin for high-noise levels.

Pigment defects with a genetic background are often found to be correlated to hearing loss the best known example being the Waardenburg-Klein syndrome. The hearing loss in these general pigment defects can vary from moderate sensorineural impairment to complete deafness. In these conditions pathological changes of the "Scheibe" type are found in the cochlea and saccule of the internal ear besides a lack of pigment there is an incompletely differentiated scala media in the cochlea and a poorly differentiated sensory epithelium in the saccule (for review see Deol 1968).

With knowledge of the physico-chemical properties of melanin the idea that it may be involved in the hearing process has been put forward (Proctor et al 1974). As seen from the above review of the literature findings have been made that may imply that hyperpigmentation has a positive impact and pigment deficiency a negative impact on hearing. In the light of these observations we consider that the possible role of melanin in the hearing and balance functions should be discussed and analysed further.

Melanin is a polymer of ring structures containing indole 5,6-quinone with tyrosine as its precursor. In the pigment granules the melanin is bound to proteins. Melanin can be regarded as an amorphous semiconductor and has a high redox potential. The electronic properties of the melanins are probably best explained in terms of the amorphous semiconductor theory (McGinness & Proctor 1973; McGinness et al. 1974) in which electronic states are closely coupled to vibrational modes of the polymer. Theoretically with these properties melanin might participate in different processes in the internal ear (Proctor et al. 1974). Thus (1) it could act as an energy transformer e.g. transforming mechanical to electrical energy and (2) it could have a protective effect in that the sound energy peaks could be cut off through excitation of the melanin with subsequent reversion to the resting state during emission of thermal energy (Fig. 6).

The energy transfer properties of melanin are influenced by coupling to chlorpromazine (Corry et al. 1976). For example the change of threshold-switching potentials (the potential at which the conductivity of melanin is abruptly changed) is decreased by a low concentration of chlorpromazine and increased by a high concentration of the same compound.

By ultrasonic treatment of melanin-containing melanoma cells in cell cultures another effect of chlorpromazine affinity to melanin has been tested (McGinness et al. 1976). These authors have shown that the toxic effect of ultrasonic irradiation is potentiated if chlorpromazine is bound to the melanin.

Theoretically the two postulated properties of melanin: energy transfer and sound protection may be altered by substances with melanin affinity. Both a beneficial and a noxious effect of substances with melanin affinity therefore have to be considered.

Treatment of severe tinnitus by intravenous administration of lidocaine has recently been reported (Englesson et al. 1976; Melding et al. 1978). We have now extended these experiments by studying in detail the accumula-

tion of lidocaine, chlorpromazine and bupivacaine in animal and human melanin. The purpose was to thoroughly evaluate the theoretical possibility of treating severe tinnitus with drugs that bind to melanin. The three tested substances all became adsorbed to inner ear melanin with chlorpromazine showing the highest uptake. Theoretically they would therefore seem suitable for trial in the treatment of various internal ear disorders.

It is also noteworthy that some antihistamines are effective motion sickness suppressors; for example the phenothiazine derivatives promethazine and its quaternary analogue *N*-hydroxyethylpromethazine. These preparations have a well known anticholinergic and sedative effect. No specific effect on the internal ear has been discussed previously; however *N*-hydroxyethylpromethazine binds to the melanin in the internal ear of young rats to a great extent (Larsson 1978, personal communication). It cannot be excluded that there may be a connection between the motion sickness suppression ability of these drugs and their property of adsorption to melanin in the vestibular part of the internal ear.

The possible ototoxic effect of these substances finally must be taken into consideration. Clinical studies of lidocaine however revealed no acute or late effects on the internal ear or the eye.

ACKNOWLEDGEMENT

This work was supported by the Swedish Medical Research Council (Project 877/77X-3908-05) and grant from Tytsä Skottm, Stockholm.

ZUSAMMENFASSUNG

Die Verteilung und das Verhältnis von markiertem Lidocain, Bupivacain und Chlorpromazin zum Melanin im Innenohr nach intravenöser und intraperitonealer Injektion wurden mit "whole-body"-Autoradiographie untersucht. Sowohl junge Ratten mit pigmentiertem Pelz als auch Albino-Ratten wurden studiert. Die pigmentierten Ratten zeigten die stärkste Anhäufung von Chlorpromazin, mehr als cockleuren als im embryonalen Teil. Die anderen beiden Substanzen waren gleichmäßig im inneren Ohr verteilt. Nach einer Injektion von Chlorpromazin und Bupivacain waren diese Substanzen nach 14 Tagen, ehe die Ratten überlebten, noch im Ohr und das Melan-

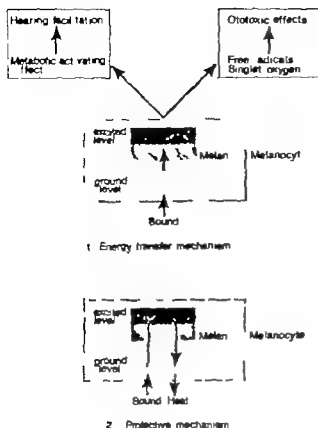

Fig. 6. Melanin can be regarded as an amorphous semiconductor with a high redox potential. With these properties it is theoretically conceivable that melanin may take part in different processes in the internal ear as exemplified in this illustration.

tion Survey by the National Center for Health Statistics. In summary they found better hearing in coloured groups, especially men over 30 years of age. In 1972 Karsai investigated 836 dock workers with a relatively uniform background. He noted significantly better hearing for treble tones in the coloured men than in the white ones. Shephard & Goldstein (1964) made a study of coloured and white individuals, both men and women, and reported in contrast to all the authors cited above that the white groups had better hearing. Each of their groups only comprised about 20 persons, however, and the reliability of the results may therefore be questioned.

The transient effect of exposure to noise, so called temporary threshold shift (TTS), was examined by Tota & Bocci (1967). Pure tone stimulation with 100 dB/1000 Hz for 3 minutes was used, and a significantly lower TTS was found in brown-eyed than in blue-eyed indi-

viduals. They considered the possibility that the melanin in the stria vasculans might have a protective effect, whereby brown-eyed persons would be more resistant to noise-damage than blue-eyed persons. Hood et al. (1976) have since clearly confirmed the finding that the melanin content of the iris, as determined by eye coloration, bears a direct relationship to the temporary threshold shift. The same authors also found that for low levels of stimulus intensities there was little difference between brown-eyed and blue-eyed persons, but with higher intensities the differences increased, being highly significant at the 170 dB level. From their results they concluded that at lower stimulation levels (up to 100 dB) the function of melanin would be in auditory adaptation, and at higher levels (120 dB) it would be in auditory fatigue. They therefore postulated a possible protective effect of melanin for high noise levels.

Pigment defects with a genetic background are often found to be correlated to hearing loss, the best known example being the Waardenburg-Klein syndrome. The hearing loss in these general pigment defects can vary from moderate sensorineural impairment to complete deafness. In these conditions pathological changes of the Scheib type are found in the cochlea and saccule of the internal ear; besides a lack of pigment, there is an incompletely differentiated scala media in the cochlea and a poorly differentiated sensory epithelium in the saccule (for review see Deol 1968).

With knowledge of the physico-chemical properties of melanin, the idea that it may be involved in the hearing process has been put forward (Proctor et al. 1974). As seen from the above review of the literature, findings have been made that may imply that hyperpigmentation has a positive impact and pigment deficiency a negative impact on hearing. In the light of these observations we consider that the possible role of melanin in the hearing and balance functions should be discussed and analysed further.

- berts, J. & Bayless P. 1967. Hearing levels of adults by race, region and area of residence. I. *Vital and Health Statistics Data from the National Health Survey*. National Center for Health Statistics, Series 11, No. 26.
- von C. 1965. The blood vessels and pigmentary cells of the inner ear. *Ann Otol Rhinol Laryngol* 74: 611.
- epherd C. III, Goldstein R. & Rosenblatt B. 1964. Race differences in auditory sensitivity. *J Speech Hearing Res* 7: 389.
- ber J. & Schunkit, H. 196... Histologische und histochemische Untersuchungen an bilagigen Bogenkanälen. *Z Laryng Rhinol Otol* 43: 46.
- ahle, J., Engström, B. & Höglberg, L. 1973. Inner ear microsurgery using laser. *Acta Otorhinolaryngol* 19: 88.
- ome E. C. Jr, Hayden, G. D. & Eliason H. M. 1965. Otorotoxicity of chloroquine. *Arthritis Rheum* 8: 475.
- ota, G. & Bocci G. 1967. L'importanza del colore dell'iride nella valutazione della resistenza dell'udito all'affaticamento. *Rev Oto-neuro-otol* 47: 183.
- Ullberg, S. 1954. Studies on the distribution and fate of ^{59}Fe -labelled benzyl-penicillin in the body. *Acta Radiol (Diagn)* (Stockh), Suppl. 118: 1.
- 1977. The technique of whole body autoradiography. Cryosectioning of large specimens. *Science Tools*. The LKB Instrumental Journal, Special Issue, p. 2. LKB-produkter AB, S-161 25 Bromma 1, Sweden.
- Ullberg, S., Lindquist N. G. & Sjöström S. E. 1970. Accumulation of chorio-retinotoxic drugs in the foetal eye. *Nature* 227: 1257.
- Wolff D. 1931. Melanin in the inner ear. *Arch Otolaryngol* 14: 195.

Jan Stahl, M.D.
Dept. of Otolaryngology
University Hospital
S-750 14 Uppsala, Sweden

nin im Innenohr gebunden. Degegen war Lidocain schon nach 4 Tagen nicht mehr nachweisbar. Eine starke Aufnahme und Retention der drei Substanzen wurde in den Augen der pigmentierten Tiere beobachtet. Bei den Albinos fand man eine sehr schwach vorübergehende Aufnahme von Chlorpromazin und Bupivacain im Innenohr jedoch nicht von Lidocain. Bei Beobachtungen *in vitro* von isobemtem Rindenaugen-Melanin fand man eine beträchtlich höhere Adsorption von Chlorpromazin als von Lidocain und Bupivacain. Eine schwache Aufnahme wurde bei Versuchen *in vitro* mit Menschenaugen gefunden. Klinische Tests nach großen Dosen Lidocain zeigten keine akuten oder späten Hör- oder Schschaden. Die Teilnahme des Melanins an verschiedenen basalen Labyrinthfunktionen wie des Energie Übertragungs-Mechanismus und des Laut Schutz Mechanismus wird an Hand der erhaltenen Resultate diskutiert. Weiterhin ist die Theorie aufgestellt worden daß die Melanin-affinität gewisser Substanzen sowohl von therapeutischer als auch ototoxischer Bedeutung sein kann.

REFERENCES

- Anticaglia J R. 1970 Extra-auditory effects of sound on the special senses. In *Physiology of Effect of Noise* (ed B L Welch & A S Welch) p 143 Plenum Press New York.
- Bárány H. 1935 Die Beeinflussung des Ohrens ausens durch intravenös injizierte Lokalanästhetika. *Acta Otolaryngol* (Stockh) 3: 701.
- Beck C. 1961 Das Pigment der Stria vascularis. *Archiv Ohren Nasen Kehlkopf-heilk. u. Z. Hals Nasen Ohren-heilkunde* 179: 51.
- Bonaccorsi P. 1965 Il colore dell'ride come Test di valutazione quantitativa nell'uomo della concentrazione di melana nella stria vascolare. *An. Lar. Otol. Rinol. Faring.* 64: 725.
- Busch C C & Rarford T S. 1931 Race and sex variation in auditory acuity. *Arch Otolaryngol* 13: 4-3.
- Corry P M, McGuinness J E & Armour E. 1976 Semi-conductor properties of melanins related to preferential killing of melanoma cells. *Proc 9th Int Pigm Cell Conf. Houston Texas 1975. Pigment Cell* vol 2 p 371. Karger Basel.
- Dencker L & Lindquist N G. 1975 Distribution of labelled chloroquine in the inner ear. *Arch Otolaryngol* 101: 185.
- Deol M S. 1968 Inherited diseases of the inner ear in man in the light of studies on the mouse. *J Med Genet* 5: 137.
- Englsson S, Larsson B, Lytthens L, Lindquist N G & Ståhle J. 1976 Accumulation of ¹⁴C-lidocaine in the inner ear. *Acta Otolaryngol* (Stockh) 82: 297.
- Fowler E P Jr. 1953 Intravenous procaine in the treatment of Ménière's disease. *Ann Otol Rhinol Laryngol* 64: 1186.
- Gejrot T. 1963 Intravenous xylocaine in the treatment of attacks of Ménière's disease. *Acta Otolaryngol* (Stockh) Suppl. 188: 190.
- Harada Y & Gafar H. 1976 Scanning electron microscopy of the endolymphatic sac epithelium. *ORL* 38: 257.
- Hart C W & Naumton R F. 1964 The outcrogy of chloroquine phosphate. *Arch Otolaryngol* 80: 47.
- Hilding D A & Ginzburg R D. 1977 Pigmentation of the stria vascularis. *Acta Otolaryngol* (Stockh) 4: 24.
- Hood J D., Poole J P & Freedman L. 1976. The influence of eye colour upon Temporary Threshold Shift. *Audiology* 15: 449.
- Karjal L K, Bergman M & Choo Y B. 1972. Hearing in ethnically different longshoremen. *Arch Otolaryngol* 96: 499.
- Kimura H S. 1969 Distribution, structure and function of dark cells in the vestibular labyrinth. *Ann Otol Rhinol Laryngol* 78: 542.
- La Ferriere K A, Arenberg, J K, Hawkins, J E & Johnson L G. 1974 Melanocytes of the vestibular labyrinth and their relationship to the microvasculature. *Ann Otol Rhinol Laryngol* 83: 685.
- Larsson B & Ullberg S. 1977a. A film for rapid registration of tritium. *Science Tools: the LKB Instrumental Journal special issue* p 30. LKB-produkter AB S-16125 Bromma 1 Sweden.
- Larsson B & Ullberg S. 1977b. A rapid film for gross autoradiography with tritium. *Acta Pharmacol Toxicol* (Suppl. 1) (Kbh) 41: 48.
- Lindquist N G. 1973 Accumulation of drugs on melanin. *Acta Radiol (Diagn)* (Stockh) Suppl. 323: 1.
- Lindquist N G & Ullberg S. 1972. The melanin affinity of chloroquine and chlorpromazine studied by whole body autoradiography. *Acta Pharmacol Toxicol* (Kbh) Suppl. 2: 1.
- Lundquist P G. 1965 The endolymphatic duct and sac in the guinea pig. *Acta Otolaryngol* (Stockh) Suppl. 201: 7.
- Lundquist P G, Kimura, R S & Wersäll, J. 1964 Ultrastructural organization of the epithelial lining in the endolymphatic duct and sac in the guinea pig. *Acta Otolaryngol* (Stockh) 57: 65.
- McGuinness J & Proctor P. 1973 The importance of the fact that melanin is black. *J Theor Biol* 39: 677.
- McGuinness J, Corry P & Proctor P. 1974 Amorphous semiconductor switching in melanins. *Science* 183: 853.
- McGuinness J, Corry P M & Armour E. 1976 Melanin-binding drugs and ultrasonic induced cytotoxicity. *Proc 9th Int Pigm Cell Conf. Houston Texas 1975. Pigment Cell* vol 2 p 316. Karger Basel.
- Meyer Ruge W. 1973 Zur Ätiologie und Pathogenese toxischer Arzneimittelnebenwirkungen an der Netzhaut. *Klin Monatsbl Augenheilkd* 163: 155.
- Melding P S, Goddey R J & Thorne P R. 1978. The use of intravenous lignocaine in the diagnosis and treatment of tinnitus. *J Laryngol Otol* 92: 115.
- Norell E & Gannström I. 1970 Neonatal seizures. Effect of lidocaine. *Acta Paediatr Scand* Suppl. 206: 97.
- Post, H H. 1964 Hearing acuity variation among negroes and whites. *Eugen Quart* 11: 65.
- Potts A M. 1964 The reaction of uvcal pigment *in vitro* with polycyclic compounds. *In est Ophthalmol* 3: 405.
- Proctor P, McGuinness J & Corry P. 1974 A hypothesis on the preferential destruction of melanized tissues. *J Theor Biol* 48: 19.

Table 1 Operative procedures, age and preoperative hearing levels

Operation	Age (years)		Average pure tone hearing level for 0.5, 1 and 2 kHz	
	Mean	Range	Mean	Range
Judicious fossa vestibular neurectomy, N=23	44	33-61	58	13-75
Microsurgical section of eighth nerve or labyrinth destruction, N=16	47	28-63	76	45-105
Saccus decompression, N=4	46	39-60	39	23-58

longed periods of time. This has clearly been a restraining factor in our policy with regard to surgery for Meniere's disease, which we have limited to those cases in which the vertiginous symptoms have become unbearable (Palva *et al.* 1976). Our observations led to the conclusion that surgical modalities other than labyrinth destruction or vestibular neurectomy have little lasting effect on the patient's most disturbing symptom, vertigo.

Continuing along this line we have limited our surgery to advanced stages of the disease and on the basis of earlier experience adopted vestibular neurectomy as the principal method of surgical treatment. In addition endolymphatic sac surgery has been carried out in bilateral cases and in cases where the sole hearing ear was affected by Meniere's disease. The patients operated upon have been followed regularly and their subjective symptoms and objective data recorded.

MATERIAL AND METHODS

The material consists of 42 patients (43 operated ears) with Meniere's disease. The age range is shown in Table 1; the majority of the patients were between 40 and 50 years old. Nineteen were female and 23 male patients. The disease was bilateral in 4 patients. In the neurectomy groups the few cases with good

hearing had a long history of incapacitating vertigo.

All patients were studied by pure tone and speech audiometry and most patients by means of Fowler's alternative loudness balance recruitment test, stapedius reflex and adaptation tests and vestibular function tests. The data on preoperative average (500-1000-2000 Hz) pure tone thresholds are also given in Table 1. All patients had a depressed vestibular function in caloric tests. The glycerol test (Klockhoff & Lundblom 1966) has been used only since 1977 and none of the cases operated on showed any significant improvement after intake of glycerol. Surgery was done between 1974 and 1977 and all cases have had at least one year of follow-up observation.

In the middle fossa approach the opening to the cerebrospinal fluid space was occluded

Table II

No. of surgical interventions	Neurectomy 23	Destruction + neurectomy 16	Saccus 4
Hearing			
improved	3		
no change	15		1
worse	1		1
complete loss	3	11	1
no data	1		1
Vestibular function			
extinguished	23	16	
impaired			1
no change			2
no data			1
Vertigo			
no symptoms	18	10	1
milder symptoms	5	4	3
no change		1	
more severe		1	
Preoperative walking			
full ability			
partial disability	19	9	3
total inability	4	7	1
Postoperative walking			
full ability	19	13	
partial ability	1	1	
total inability	3	2	2

VESTIBULAR NEURECTOMY AND SACCUS DECOMPRESSION SURGERY IN MENIERE'S DISEASE

T. Palva, J. Ylikoski, M. Paavolainen, E. Holopainen and T. Jauhainen

From the Department of Otolaryngology, University of Helsinki, Finland

(Received October 23 1978)

Abstract. Results of vestibular neurectomy, total eighth nerve section, and saccus decompression in 42 patients with Meniere's disease are reported. Vestibular nerve section was found in isolated cases to be a very effective method of abolishing the symptom of vertigo. Hearing is not affected but may be lost owing to opening of the vertical canal or disruption of blood supply. Saccus surgery might be the surgical treatment of choice in early cases with good hearing but in patients with fixed non-fluctuating hearing loss, rehabilitation can be effected only by vestibular neurectomy. In bilateral cases either sac surgery or the use of vestibulotoxic drugs is advised.

As regards its etiology, Meniere's disease has always been an unsolved mystery. The gross histopathological finding, dilatation of the membranous endolymphatic system (Hallpike & Cairns 1938), has given rise to much speculation, particularly concerning the choice between conservative and surgical treatment. Torok (1977) recently reviewed 823 articles on Meniere's disease published in the years 1957-75 and gave a rather gloomy picture of its management. All conservative forms of treatment had one aspect in common: they claimed to affect a cure of the vertiginous attacks in 60 to 80% of patients, at least for a limited observation time lasting from a few months up to a few years. Similarly, all surgical modalities discussed were reported to be successful to about the same extent for similar follow-up periods. Schuknecht (1977) even suggested that it is the surgical tissue insult to the labyrinth which together with the concomitant inflammatory and biochemical changes causes an alteration in the function of cells controlling fluid physiology. Thus, the symp-

toms of Meniere's disease could be alleviated, at least temporarily.

Although there are no data from man that endolymphatic sac obliteration has any effect upon the development of endolymphatic hydrops, data from guinea pigs (Kimura 1967) and cats (Schuknecht et al. 1968) have shown hydrops to occur. This is indirectly supported by records of surgery on human ears, many of which testify to the difficulties encountered in establishing a lumen in the sac (Shambaugh et al. 1969). In cases of acoustic neuroma on the other hand, a lumen is invariably found (Palva 1978). Obviously, some poorly known events occurring in the endolymphatic sac during the course of Meniere's disease cause the gradual disappearance of the sac epithelium. A corollary of this reasoning is that sac surgery when attempted should be done early, i.e. after the first attacks, before permanent loss of the resorptive function of the sac can establish itself.

The problem with early surgical treatment for Meniere's disease is the circumstance that a large proportion of the patients to be operated on manage fairly well with or without various conservative methods of management. One cannot be really sure subsequently whether early surgery has actually contributed to the cure at all, or whether it was the natural benign course of the disease or medication that caused the symptoms to disappear for pro-

estibular function remained unchanged. The classification of the material as suggested in the above-mentioned recommendation is presented in Table III.

The tables indicate that results of middle ear neurectomy were 100% successful in alleviating or controlling the vertigo. Labyrinth destruction and neurectomy resulted in relief of vertigo in 90% of the patients while in (10%) vertigo either remained the same or was made worse. This was due to poor selection of cases. In both patients the disease causing bilateral was activated in the better non-operated ear.

A brisk spontaneous nystagmus towards the healthy ear was observed in all neurectomy cases during the first postoperative days. It abated gradually but could be seen regularly during the first postoperative months in ENG-recordings. In the one year follow-up examinations only about 20% of the patients showed a weak spontaneous nystagmus less than 4/s towards the nonoperated ear. In comparison with the preoperative values the postoperative reactions to both cold and hot water were similar in 2/3 of the cases in the healthy ear and in 1/3 of the cases the healthy ear showed differences compatible with the directional preponderance observed preoperatively.

COMMENT

Although vestibular neurectomy has occasionally been employed in bilateral cases (Fisch 1976) we think that this is inadvisable. Abolishing the function of one labyrinth leaving the compensatory process to depend on the other though not equally affected labyrinth seems to involve too difficult an adjustment for these incapacitated persons. In bilateral cases therefore we now do bilateral saccus decompression and if relief is not thereby obtained we abolish most of the function with ototoxic drugs. It would of course be possible to perform bilateral nerve section but even when the possible compromise of the

cochlear function is disregarded patients with Meniere's disease might find it very difficult to manage as their balance would depend on vision and deep sensitivity alone.

In unilateral cases compensation seems to occur quite rapidly after vestibular neurectomy for the loss of one balance organ but it is of paramount importance to stress the necessity of early active exercises. These can be started very early. The patients are encouraged to walk—aided if necessary—on the second or at the latest on the third postoperative day. Allowing the patients to lie in bed for several days greatly delays postoperative rehabilitation. Another important point before the operation is undertaken is to make the patient understand that his active effort is needed for recovery and the surgeon must be convinced on discussion with the patient that the latter is really willing to resume his earlier activity. The senior author has refused to do any surgery on a few occasions when it became obvious that the patient had no genuine desire to start working but viewed the "unsuccessful" operation as a further final proof that he was totally incapable of working and expected to receive a lifelong pension even at a relatively young age.

Both vestibular neurectomy and labyrinth destruction and 8th nerve neurectomy were successful in abolishing the vertiginous attacks in all unilateral cases. Several patients reported some occasional unsteadiness and slight, slow up and down motion but these symptoms were felt to be of minor importance. These results are essentially similar to those reported by Fisch (1976) for example.

As to hearing the basic process is not affected by this surgery and major improvements cannot be expected. However some patients suffered total loss of hearing which either was due to inadvertent opening of the semicircular canal or resulted from some cause probably related to changes in the microcirculation in the nerve. The effect of total eighth nerve section on tinnitus is uncertain and it is our impression that there will be

Table III Results of one year follow up classified as recommended by the Committee on Hearing and Equilibrium

Operation	Postoperative group hearing and vertigo				
	A	B	C	D	Total
Neurectomy	4	15	4	0	23
Destruction and neurectomy	0	0	14	2	16
Sacculus decompression	0			0	4
Total	4	17	20		43

with a piece of temporal muscle in the trans-labyrinthine approach with abdominal fat

For decompression of the endolymphatic sac the steps after the simple mastoidectomy has been performed are exposure of the cerebellar dura medial to the descending part of the sigmoid sinus and removal of the bone over the sac. Primary identification of the posterior semicircular canal is not attempted as it is considered to involve substantial hazards in surgery. There is really no difficulty in establishing the area of the endolymphatic sac but it is a matter of considerable doubt whether its real lumen can be found. The sac is opened up with a sickle knife starting from its posterior margin close to the sigmoid sinus. If there is a good lumen opening of it discloses a fairly large free space under the operating microscope. During the early years of decompression surgery (Palva et al 1976) a small silicone tube was inserted into the sac lumen but this has now been replaced by one or two silver clips which are fixed to the upper lid of the sac to guarantee a permanent fistula into the mastoid. Opening of the sac into the CSF space is not considered advisable.

RESULTS

In the pre-operative testing the majority of the patients presented findings generally considered typical of cochlear hearing-loss. However there were also tests which yielded in-

formation contradictory of a cochlear lesion. In Fowler's loudness balance test 22 ears showed recruitment of loudness, whilst 21 showed no recruitment. Adaptation of threshold was normal (30 dB or less) in 21 ears but pathologic (over 30 dB) in 6 ears. In the reverse frequency Békésy audiogram 22 ears showed normal overlapping while in 4 ears the curves were separated as in usually the case in retrocochlear pathology. The stapedius reflex threshold was normal (ad 100 dB HL) in 17 cases, elevated (up to 120 dB HL) in 3 ears and unmeasurable (over 120 dB HL) in one.

Vestibular and total eighth nerve neurectomies formed the two main groups of surgery and only a small number of sacculus operations were performed (Table II). In addition there was one case in which vestibular neurectomy had been planned but in which a large vein was found high up in the meatus and ligated with disappearance of symptoms. The group of eighth nerve section includes two cases in which only total labyrinth destruction down the meatus was made without cutting of the nerves.

The postoperative course in the nerve section material was uncomplicated in all cases, the early symptoms of severe vertigo abating in 1 to 3 days. The patients all had a recovery period of 2 months before they were advised to start working again. Facial paralysis developed during the first postoperative week in 6 patients but all recovered well.

The results of the one year follow up are given in Tables II and III. Changes in hearing and vertigo are given according to the recommendations of the Committee on Hearing and Equilibrium (1972). It appears that hearing was as a rule unaffected in the middle fossa vestibular nerve section group excluding 3 patients who lost their remaining hearing. In 2 of these ears the cause was accidental opening of the vertical canal and in one the cause was unknown (the preoperative hearing levels in these cases were 78, 90 and 82 dB). Vestibular function was totally extinguished in all ears. In the ear in which the large vein was ligated

CERVICAL AND VESTIBULAR AFFERENT CONTROL OF OCULOMOTOR RESPONSE IN MAN

G R Barnes and L N Forbat

*From the RAF Institute of Aviation Medicine Farnborough Hant
and St Thomas Hospital Medical School London*

(Received October 23 1978)

Abstract: Oculomotor response in the absence of vision has been compared in a group of 12 normal humans in two experimental conditions testing (1) the vestibulo-ocular reflex by whole-body oscillations on a turntable and (2) the cervico-ocular reflex by oscillation of the body with the head held stationary. The stimulus was sinusoidal oscillation (peak angular velocity $\pm 50^\circ/\text{sec}$) at frequencies between 0.1 and 1.3 Hz. The slow-phase eye movements of the vestibulo-ocular response are compensatory for head movement and showed a mean gain of 0.4-0.90 increasing with frequency. The cervico-ocular response was found to be very variable. The slow-phase eye movements were of low velocity (mean gain 0.05) and did not generally compensate for body movement. During neck torsion, some subjects exhibited large overall eye deviations composed of both slow and fast phase eye movements.

In 1906 Barany first made observations which supported the existence of spinal afferents to the oculomotor system by eliciting a coordinated deviation of the eyes towards the direction of trunk movements when the head was held stationary in space. Similar responses were reported by de Kleijn (1971) and Grahe (1926). The existence of neural pathways projecting from the cervical receptors to the vestibular nuclei was demonstrated by Brodal et al (1964) and more recently Rubin et al (1975) has recorded from units in the vestibular nuclei of the cat which responded to both vestibular and neck torsional stimuli. Hikosaka & Maeda (1973) were also able to record, in the abducens nerve of the cat, activity resulting from electrical stimulation of the contralateral vestibular nerve which was inhibited by stimulation of the contralateral neck joint. It seems probable that it is the neck

joint receptors rather than muscle spindles which are the primary source of neck afferents involved in the cervico-ocular response (McCouch et al 1951; Diamond & de Jong 1969).

In a recent review Dichgans (1974) concluded that neck-to-eye afferents almost certainly cooperate with the vestibulo-ocular reflex to stabilise the eye on visual targets during both active and passive movements of the head on the trunk. However it is important to distinguish between phasic and tonic reflexes in this respect. In newborn children torsion of the neck causes horizontal ocular movements (Barany 1918) and as long as the torsion is maintained the eyes remain in a compensatory position. But in adults when optic fixation is abolished the sustained tonic compensatory response is rarely observed (Grahe 1926).

More recently the nature of the phasic neck-eye reflex in humans has been studied by Meiry (1966) and Takemori & Suzuki (1971). Meiry concluded that during passive rotation of the trunk with the head fixed a slow-phase eye movement was generated which was essentially compensatory in nature and which had a gain of approximately 0.3 at frequencies below 0.1 Hz, decreasing to less than 0.1 at frequencies above 0.4 Hz. Meiry compared responses to both active and passive head movements and suggested that the vestibulo-ocular and cervico-ocular reflex responses were algebraically summed during voluntary head movements.

no change in tinnitus in longstanding cases. However there are certain patients with shorter tinnitus duration who experience great relief tinnitus either diminishing or changing in quality and therefore we plan to continue to do eighth nerve section in cases of very poor hearing. In many instances the source of tinnitus is obviously at the level of the cochlear nuclei and thus lies outside the possibility of cure by surgery.

The most encouraging aspect of treatment by vestibular nerve section is that the majority of these patients are able to resume their earlier work. However as stress and emotional factors which are very much affected by physical fatigue definitely play a role we recommend the employer not to place these persons in shift work and not to employ them in work where noise levels are very high or strongly vibrating tools are used.

Finally surgical treatment of Ménière's patients might logically include as recently also suggested by Morrison (1976) more early sacculus decompression operations in patients whose hearing is still normal or nearly normal during the periods between attacks. Late surgery of the sac after near total occlusion of the lumen and fibrosis does not in our limited experience give expected relief. From a physiological viewpoint decompression and opening of the sac attack the likely site of the disease while neurectomy will remain symptomatic treatment.

ZUSAMMENFASSUNG

Neurektomie des Vestibulärnervens, totale Unterbrechung des 8. Hirnnervens und Dekompression des Sacculus sind Methoden der operativen Behandlung in der Ménièreschen Erkrankung an 42 Patienten, die in diesem Rapport berichtet sind. Sehr gute Ergebnisse in der Behandlung des Schwindels waren mit Vestibulärneurektomie zu gewinnen. Dabei war gewöhnlich keine Änderung des Gehörs

nachweisbar, ausgenommen diejenigen Fälle, wo eine Öffnung der vertikalen Bogengänge oder eine Blutungsstörung verursachte. Sacculosoperation: Methode der Wahl in den früheren Fällen sein, da eine gute Hörleistung haben, aber Patienten, die eine dauernde nichtfluktuierende Schwerhörigkeit haben. Man nur mit Hilfe von Vestibulärneurektomie eine erfolgreiche Behandlung anbieten. Bei den bilateralen Fällen werden entweder eine Sacculosoperation oder vestibuläre toxische Medikamente empfohlen.

REFERENCES

- Committee on Hearing and Equilibrium (Chairman: H. Alford) 1972. Report of Subcommittee on Equilibrium and its Measurement. *Ménière's disease: Criteria: diagnosis and evaluation of therapy for reports*. *Trans Am Acad Ophthalmol Otolaryngol* 76: 1402.
- Fisch U 1976. Surgical treatment of vertigo. *J Laryngol Otol* 90: 75.
- Hallpike C. S. & Cairns H 1938. Observations on the pathology of Ménière's syndrome. *J Laryngol Otol* 62: 625.
- Kimura R. S. 1967. Experimental blockage of the endolymphatic duct and sac and its effect on the inner ear. *Ann Otol Rhinol Laryngol* 76: 664.
- Klockhoff I & Lindblom U 1966. Endolymphatic hydrops revealed by glycerol test. *Acta Otolaryngol (Stockh)* 61: 459.
- Morrison A. W. 1976. The surgery of vertigo. Sac drainage for idiopathic endolymphatic hydrops. *Laryngol Otol* 90: 87.
- Palva, T. 1978. Unpublished data.
- Palva, T., Kärja J. & Palva, A. 1976. Surgical treatment of Ménière's disease. *Acta Otolaryngol (Stockh)* 130: 303.
- Schulke H. F. 1977. Pathology of Ménière's disease and its relation to the sac and duct procedures. *Ann Otol Rhinol Laryngol* 86: 677.
- Schulke H. F., Northrop C. & Igarashi M. 1978. Cochlear pathology after destruction of the endolymphatic sac in the cat. *Acta Otolaryngol (Stockh)* 479.
- Shambaugh G. E. Jr, Clemis J. D. & Arenberg, I. 1969. Endolymphatic duct and sac in Ménière's disease. *Arch Otolaryngol* 89: 816.
- Torok N. 1977. Old and new in Ménière's disease. *Laryngoscope* 87: 1870.

T. Palva
Department of Otolaryngology
University of Helsinki
Finland

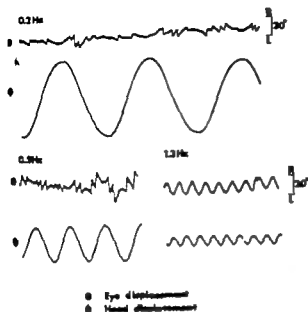

Fig. 1 Typical responses of the vestibulo-ocular reflex to whole-body angular oscillation about the yaw axis at various frequencies of stimulation.

be carried out without any alteration in dark adaptation. Such calibrations were performed at the beginning and end of each experimental condition. During the experiment, which was conducted in the dark, the subjects were instructed to stare blankly to the front with the eyes open.

The subjects were six male and six female volunteers, all had normal mobility of the head and neck, and none had any known neurological defect.

Analysis

For the analysis of the results the analogue eye and turntable displacement signals from the tape recorder were first differentiated to obtain velocity and digitised for subsequent computer processing. Gain and phase relationships were obtained by directly comparing the head velocity with slow-phase eye velocity using a least square error technique. All saccadic components and their associated points on the head velocity waveform were rejected from the regression analysis by a threshold exclusion process, so that no interpolation between successive slow-phase components was required. Directional preponderance

was also computed. A particular advantage of this analysis procedure is that it is not dependent on a high fidelity stimulus waveform. A minimum of 8 cycles of the stimulus waveform were analysed for each frequency and no part of any record was rejected.

RESULTS

Qualitative features of the vestibulo-ocular reflex

The eye movements resulting from whole body oscillation, stimulating principally the horizontal semicircular canals are shown in Fig. 1. The responses are those of one subject at three of the six stimulus frequencies but they are typical of the responses of all subjects.

As noted previously (Merry 1966; Benson 1974; Hixson, 1974) the slow phase eye movements were essentially compensatory for head movement, the velocity being modulated in the same approximately sinusoidal manner as the input waveform. The fast phase eye movements on the other hand were anticomensatory and in general biased the eye towards the direction of head movement, a feature

The vestibulo-ocular reflex plays an important part in eye stabilization during voluntary head movement in normal subjects. Patients with loss of vestibular function exhibit impaired ocular stabilization (Bender & Feldman 1967) but there can be considerable adaptation and recovery of head-eye coordination (Atkin & Bender 1968). Dichgans et al (1973) showed that in the monkey the recovery of eye stabilization could be partly attributed to the cervico-ocular reflex which became potentiated following labyrinthectomy. However it was noted that the gain of the reflex was less during passive than during active neck torsion.

This paper describes experiments which were designed to test the vestibulo-ocular and cervico-ocular reflex responses of normal subjects over a range of frequencies (0.2–1.3 Hz) representative of normal head movement. The analysis of the oculomotor response was carried out with the aid of a newly-developed technique and the results form a basis upon which to assess the effects of labyrinthectomy in man (Barnes 1978).

METHODS

Apparatus

The apparatus consisted of a rigid portable aluminium framework erected around a small low friction turntable on which a rigid padded seat and footplate were mounted. The subject was secured into the seat with a full shoulder and lap harness.

An adjustable aluminium helmet was secured on the head and two aluminium sections attached to the rear of the helmet enabled the head to be immobilised in either of two positions. First when testing the response of the vestibulo-ocular reflex alone the helmet was clamped to the seat so that both head and body were coupled to the turntable. Second the helmet was clamped to the rigid framework which enabled the body to be oscillated whilst the head was maintained in a fixed position thus stimulating

the cervico-ocular reflex. In this second configuration further stabilisation of the head was provided by the use of a pre-moulded dental bite which was rigidly attached to an adjustable crossbar coupled to the framework.

Procedure

In both experimental conditions the motor stimulus was a sinusoidal oscillation about the yaw axis each subject being exposed to a range of frequencies of oscillation between 0.2 and 1.3 Hz presented according to a balanced randomised design. Turntable motion was provided manually by the experimenter who stood behind the subject and rotated the chair smoothly in an oscillatory manner. The experimenter gauged the angular displacement of the turntable by viewing markings on the turntable deck which were illuminated by a low intensity light source invisible to the subject. The requisite frequency of turntable oscillation was obtained by synchronisation with a low intensity repetitive audio source. The peak amplitudes of angular displacement were chosen so that peak angular velocity was maintained at approximately $\pm 50^\circ/\text{s}$ throughout the frequency range. The turntable motion was lightly sprung enabling a smooth approximately sinusoidal waveform to be produced even at the lowest frequency (0.2 Hz).

The angular displacement of the turntable was transduced by a potentiometer and angular acceleration of the subject's head was measured with an angular accelerometer attached to the top of the helmet. Eye displacement was recorded by the electro-oculographic technique using silver/silver chloride disc electrodes placed beside the external canthus of each eye. All signals were recorded on an FM tape recorder for subsequent analysis.

The subject wore red filter goggles throughout the experiment. This enabled calibration of eye movements to target light sources to



Fig. 3. Gain and phase relationships between slow phase eye velocity and vestibular velocity for the responses of the vestibulo-ocular and cervico-ocular reflex to angular oscillations about the yaw axis.

the predominant activity was contained within the saccadic components. The slow-phase component was very small and in contrast to the response of the vestibular reflex, the saccades formed the compensatory response in a very regular pattern. In the results shown in Fig. 2, which are from one subject, there is a preponderance of saccadic activity towards the left, although this was not explicable in terms of any spontaneous nystagmus. However this subject did report a sensation of increased stiffness of the neck when moved to the left.

The type III response which occurred in one of the subjects (Fig. 111) was typified by large amplitude pendular eye movements often asymmetric in form with overall eye displacement generally compensatory for body motion. It was difficult to delimitate the eye movements into fast and slow components. There were many saccade-like movements with velocities exceeding 100°/s but there

were also eye movements intermediate in velocity between normal slow and fast phases (i.e. 50–100°/s) which were difficult to classify.

Quantitative analysis of the vestibulo-ocular reflex

The gain and phase relationships for the vestibulo-ocular reflex response are illustrated in Fig. 3. The mean level of gain increased from 0.54 at 0.2 Hz to 0.90 at 1.3 Hz. Analysis of variance revealed a highly significant ($p < 0.001$) increase in gain with frequency and also a highly significant difference between subjects. The values of gain and phase were comparable to those obtained in previous experiments (Benson 1974; Hixson 1974; Barr et al. 1976) for similar conditions.

The directional preponderance here defined as the mean difference between slow phase eye velocity to the right and to the left in the vestibular response of these normal subjects was very small (mean over all frequencies = 0.08°/s) as was the standard deviation (S.D. = 1.88°/s). This reflects the symmetry of the response in normal subjects and provides a standard with which to compare the responses of patients with peripheral vestibular lesions (Barnes 1978).

Quantitative analysis of the cervico-ocular reflex

The responses of the cervico-ocular reflex were analysed in two ways. First for all types of eye movement an analysis of the type described for the vestibular reflex was used to estimate the slow-phase velocity. In this, all eye movements with a velocity greater than 100°/s were assumed to be saccades. The gain and phase relationships are shown in Fig. 3.

The slow phase component of the cervico-ocular reflex exhibited a very low gain in all subjects which, when meaned over frequency, ranged from 0.02 to 0.14. There was no significant difference between the responses to different frequencies of stimulation, a much larger inter-subject variability

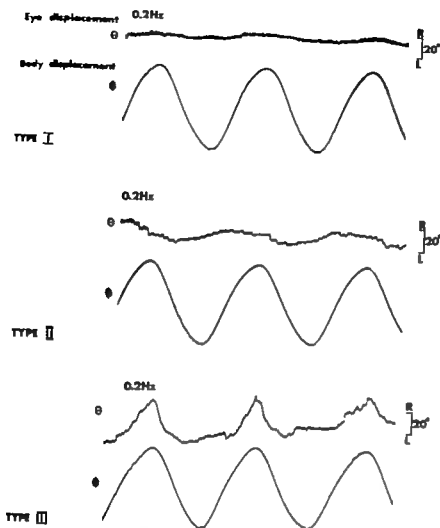

Fig 2 Examples of the Type I, II and III responses of the cervico-ocular reflex to angular oscillation of the bob about the yaw axis with the head stationary

which has been noted previously (Barnes 1975 1976). The net saccadic activity was apparently evenly distributed to both halves of the input sinewave although there were marked variations in the amplitude and timing of the saccades as is shown in Fig 1.

Qualitative features of the cervico-ocular reflex

The oculomotor response resulting from neck torsion was by no means as stereotyped as that elicited from vestibular stimulation. The examples in Fig 2 serve to illustrate the variety of responses which have been divided into three broad classifications. In general each subject exhibited only one of the three types of eye movement throughout the range of stimulus frequencies.

The Type I response (Fig 2 I) was the most

common (7 out of 12 subjects) and was typified by small amplitude ($\pm 3-4^\circ$) low velocity eye movements modulated in accord with the stimulus waveform but without saccadic activity. Such small eye movements were elicited even when there was a substantial angular movement of the body with respect to the head. This type of response is of a similar form to that described by Meiry (1966). In some of the Type I responses the slow phase eye movements were sparsely interspersed with saccadic movements having eye velocities ranging from 100–400°/s. There appeared to be no repeatable pattern of saccadic activity as there was in the vestibulo-ocular response.

The Type II response (illustrated in Fig 2 II) occurred in 3 subjects and was characterized by an overall eye displacement in which

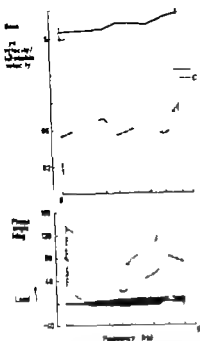

Fig. 3. Gain and phase relationships between slow phase eye velocity and turntable velocity for the responses of the vestibulo-ocular and cervico-ocular reflex to angular oscillation about the yaw axis.

the predominant activity was contained within the saccadic components. The slow-phase component was very small and in contrast to the response of the vestibular reflex, the saccades formed the compensatory response in a very regular pattern. In the results shown in Fig. 2, which are from one subject, there is a preponderance of saccadic activity towards the left although this was not explicable in terms of any spontaneous nystagmus. However this subject did report a sensation of increased stiffness of the neck when moved to the left.

The type III response which occurred in 2 of the subjects (Fig. III) was typified by large amplitude pendular eye movements, often asymmetric in form with overall eye displacement generally compensatory for body motion. It was difficult to delineate the eye movements into fast and slow components. There were many saccade-like movements with velocities exceeding 100°/s, but there

were also eye movements intermediate in velocity between normal slow and fast phases (ie 50–100°/s) which were difficult to classify.

Quantitative analysis of the vestibulo-ocular reflex

The gain and phase relationships for the vestibulo-ocular reflex response are illustrated in Fig. 3. The mean level of gain increased from 0.54 at 0.2 Hz to 0.90 at 1.3 Hz. Analysis of variance revealed a highly significant ($p < 0.001$) increase in gain with frequency and also a highly significant difference between subjects. The values of gain and phase were comparable to those obtained in previous experiments (Benson 1974; Hixson, 1974; Barr et al. 1976) for similar conditions.

The directional preponderance here defined as the mean difference between slow phase eye velocity to the right and to the left in the vestibular response of these normal subjects was very small (mean over all frequencies = 0.08°/s) as was the standard deviation (S.D. = 1.88°/s). This reflects the symmetry of the response in normal subjects and provides a standard with which to compare the responses of patients with peripheral vestibular lesions (Barnes 1978).

Quantitative analysis of the cervico-ocular reflex

The responses of the cervico-ocular reflex were analysed in two ways. First for all types of eye movement an analysis of the type described for the vestibular reflex was used to estimate the slow-phase velocity. In this, all eye movements with a velocity greater than 100°/s were assumed to be saccades. The gain and phase relationships are shown in Fig. 3.

The slow phase component of the cervico-ocular reflex exhibited a very low gain in all subjects which when meaned over frequency ranged from 0.02 to 0.14. There was no significant difference between the responses to different frequencies of stimulation, a much larger inter subject variability

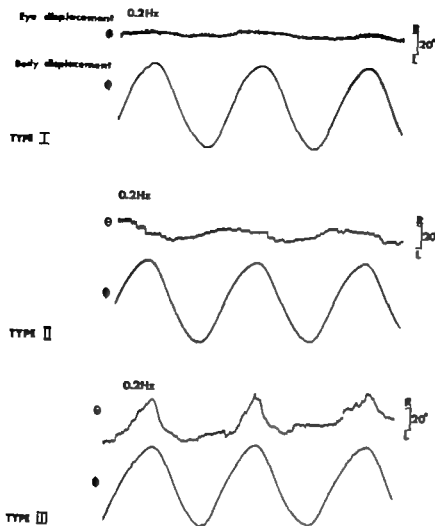

Fig 2 Examples of the Type I and III responses of the cervico-ocular reflex to angular oscillation of the head about the yaw axis with the body stationary

which has been noted previously (Barnes 1975 1976). The net saccadic activity was apparently evenly distributed to both halves of the input sinewave although there were marked variations in the amplitude and timing of the saccades as is shown in Fig 1.

Qualitative features of the cervico-ocular reflex

The oculomotor response resulting from neck torsion was by no means as stereotyped as that elicited from vestibular stimulation. The examples in Fig 2 serve to illustrate the variety of responses which have been divided into three broad classifications. In general each subject exhibited only one of the three types of eye movement throughout the range of stimulus frequencies.

The Type I response (Fig 2 I) was the most

common (7 out of 12 subjects) and was typified by small amplitude ($\pm 3-4^\circ$) low velocity eye movements modulated in accord with the stimulus waveform but without saccadic activity. Such small eye movements were elicited even when there was a substantial angular movement of the body with respect to the head. This type of response is of a similar form to that described by Meiry (1966). In some of the Type I responses the slow phase eye movements were sparsely interspersed with saccadic movements having eye velocities ranging from 100–400°/s. There appeared to be no repeatable pattern of saccadic activity as there was in the vestibular ocular response.

The Type II response (illustrated in Fig 2 II) occurred in 3 subjects and was characterized by an overall eye displacement in which

Fig. 3. Gain and phase relationships between slow phase eye velocity and rotatable velocity for the responses of the vestibulo-ocular and cervico-ocular reflex to angular oscillations about the yaw axis.

the predominant activity was contained within the saccadic components. The slow-phase component was very small and in contrast to the response of the vestibular reflex the saccades formed the compensatory response in a very regular pattern. In the results shown in Fig. 2, which are from one subject there is a preponderance of saccadic activity towards the left, although this was not explicable in terms of any spontaneous nystagmus. However this subject did report a sensation of increased stiffness of the neck when moved to the left.

The type III response which occurred in 6 of the subjects (Fig. 2 III) was typified by large amplitude pendular eye movements, often asymmetric in form with overall eye displacement generally compensatory for body motion. It was difficult to delineate the eye movements into fast and slow components. There were many saccade-like movements with velocities exceeding 100°/s but there

were also eye movements intermediate in velocity between normal slow and fast phases (i.e. 50–100°/s) which were difficult to classify.

Quantitative analysis of the vestibulo-ocular reflex

The gain and phase relationships for the vestibulo-ocular reflex response are illustrated in Fig. 3. The mean level of gain increased from 0.54 at 0.2 Hz to 0.90 at 1.3 Hz. Analysis of variance revealed a highly significant ($p < 0.001$) increase in gain with frequency and also a highly significant difference between subjects. The values of gain and phase were comparable to those obtained in previous experiments (Benson 1974; Huxson 1974; Barr et al. 1976) for similar conditions.

The directional preponderance here defined as the mean difference between slow phase eye velocity to the right and to the left in the vestibular response of these normal subjects was very small (mean over all frequencies = 0.08°/s) as was the standard deviation ($S.D. = 1.88°/s$). This reflects the symmetry of the response in normal subjects and provides a standard with which to compare the responses of patients with peripheral vestibular lesions (Barnes 1978).

Quantitative analysis of the cervico-ocular reflex

The responses of the cervico-ocular reflex were analysed in two ways. First for all types of eye movement an analysis of the type described for the vestibular reflex was used to estimate the slow-phase velocity. In this, all eye movements with a velocity greater than 100°/s were assumed to be saccades. The gain and phase relationships are shown in Fig. 3.

The slow phase component of the cervico-ocular reflex exhibited a very low gain in all subjects which when meaned over frequency ranged from 0.02 to 0.14. There was no significant difference between the responses to different frequencies of stimulation, a much larger inter-subject variability

Table 1 *Gain and phase relationships between eye position and turntable position during sinusoidal oscillation of the body with respect to the head fixed in space. Mean of 5 subjects who showed substantial overall eye displacement*

	Frequency (Hz)					
	0.2	0.4	0.5	0.8	1.0	1.3
Gain						
Mean	0.19	0.35	0.30	0.33	0.24	0.32
S D	0.13	0.29	0.20	0.16	0.23	0.26
Phase (deg)						
Mean	111.90	12.90	11.30	13.10	28.70	16.50
S D	73.50	54.10	38.40	37.60	86.30	63.70

being found than for the vestibular reflex. The gain, meaned over all subjects, ranged from 0.041 to 0.065 and was comparable with values obtained by Meiry (1966) over the common frequency range and by Takemori & Suzuki (1971) at a frequency of 0.25 Hz.

The phase relationship between body and eye movement was rather complex, although for most subjects there was a large phase lead; this is reflected by the mean values (Fig. 3) which ranged from 21° to 80°. The responses were thus not truly compensatory. Inspection revealed that 4 of the subjects exhibited responses which were more closely compensatory with mean phase lead ranging from 4° to 26°, but there was no significant difference in the gain of the reflex for these 4 subjects as compared with the remaining eight.

The directional preponderance in the cervico-ocular response was very small and comparable in all subjects to that of the vestibulo-ocular reflex with an overall mean of $-0.71^\circ/\text{s}$ and a standard deviation of $1.38^\circ/\text{sec}$.

The cervico-ocular responses have also been analysed by consideration of the overall angular displacement of the eye, which for Types II and III responses was often considerable, as is demonstrated by the examples in Fig. 2. The same type of statistical analysis was used as for eye velocity; that is

a least squares error technique comparing eye displacement with head displacement. Only 5 of the subjects had significant eye displacement responses which were generally phase advanced with respect to head displacement. The mean gain and phase relationships for these 5 subjects are presented in Table 1.

DISCUSSION

The vestibulo-ocular reflex

The response of the vestibulo-ocular reflex obtained in this experiment was very similar to that observed by other authors (Benson 1974; Hixson 1974) as demonstrated in Fig. 1. The slightly lower values of the gain obtained here may be attributable to a different subject population, but it is probable that two other factors are important.

First, a novel method of analysis was employed in which the whole of the response waveform was considered. This would appear to be a less biased procedure than that normally used in which only peak slow-phase components are measured to obtain the gain, and phase is estimated by crossover points at zero eye velocity. This method of determining phase is particularly prone to error and the problem is exacerbated by the apparently non-linear nature of the slow-phase eye velocity. Close study of waveforms has shown that even when the sinusoidal angular velocity of the head is provided by a servo-controlled turntable and contains negligible distortion, the slow-phase eye velocity exhibits more phase lag when measured relative to peaks rather than zeros. Such distortion is averaged out by the regression procedure used here.

The second important difference between this experiment and others lies in the nature of the experimental conditions. It has been known for some time that the subject's level of arousal can modify the vestibulo-ocular response to a considerable extent (Collins et al. 1961). In order to maintain a high level of arousal it has become customary to instruct

he subject to perform mental arithmetic during stimulation, particularly when the experiment is conducted with the eyes closed. We found that conducting the experiment in complete darkness with the eyes open was sufficient to maintain a high level of arousal as indicated by the level of saccadic activity in the response. However Barr et al. (1976) have recently shown that the gain of the vestibular reflex can be modified by the instruction set to the subject, the gain being close to unity when observing an imaginary stationary target and reduced when observing an imaginary target moving with the head. Subjects in our experiment were given no such explicit instructions but were simply told to stare blankly ahead in the dark. The wide variation in gain observed in our experiment and in those of other authors (Benson 1974; Hixson 1974) may reflect different modes of subject response with regard to imaginary target sources.

The cervico-ocular reflex

A recent review of the dynamic response to neck torsion has been made by Dichgans (1974) who concluded from the work of de Kleijn (1921), Grahe (1926) and Meiry (1966) that the effects of neck and labyrinthine stimulation on the oculomotor system were additive. There is clearly a large species difference the reflex being potent in the rabbit but functionally inactive in the monkey (Dichgans 1974) during passive head movements. Previous experiments on human subjects (Meiry 1966; Takemori & Suzuki 1971) indicate a gain decreasing from approximately 0.3 below 1 Hz to about 0.08 at frequencies above 0.4 Hz. Our results also indicate that if the slow-phase eye movements alone are considered the cervico-ocular reflex has a low gain (0.04–0.06) at frequencies between 0.2 and 1.3 Hz. Thus the reflex would appear to be of little functional significance in assisting the process of ocular stabilisation during voluntary head movements (frequency approx. 0.5–2.0 Hz). Indeed in many of the

responses observed the phase of the reflex was inappropriate for true compensation. However there are two important points which need to be considered.

First several of our subjects exhibited large overall displacements of the eye which were generally of a compensatory nature consisting of both slow and fast phase activity. Such eye movements cannot be dismissed as irrelevant. In a study of the rabbit cervico-ocular reflex Isono (1955) classified 3 types of eye movement namely slow staircase and fast which were not dissimilar to those described here. Likewise Takemori & Suzuki (1971) reported that in human subjects the eye movements evoked by neck torsion were much larger with the eyes closed than with the eyes covered suggesting some correlation with behavioural state. It is not inconceivable that the pendular eye movements observed in our experiment (Type III) may represent the effects of drowsiness which are known to produce such eye movements. Large eye deviations were not observed by Takemori & Suzuki (1971) or by ourselves when the subject was static and the modulated nature of the response suggests that there may have been some entrainment with the stimulus.

The second proviso which must be made in the interpretation of the results is that as far as voluntary head movements are concerned the nature of the stimulus was not a natural one particularly with regard to the degree of muscle tone. During a voluntary torsional movement of the head about the neck, any muscle spindle activity is likely to differ from that produced by an unresisted passive stimulus. However in an attempt to simulate the influence of muscle tone by instructing the subject to resist the movement of the body it was not possible to observe any difference in the cervico-ocular response.

The variability of the response to neck torsion suggests that the cervico-ocular reflex may be semi-redundant in human subjects with normally functioning labyrinths at least for passively induced movements although

it is difficult to assess its role during voluntary movements. It is clear however that a reflex as observed functionally in newborn children is latent in the adult and can be potentiated in patients with vestibular lesions. Frenzel (1928) was able to induce a nystagmus in response to torsion of the neck in patients with bilateral labyrinthine lesions and found that anaesthesia of neck muscles and joints reduced this nystagmus. Further evidence of the partial recovery of head-eye coordination by the potentiation of the cervico-ocular reflex has been provided by Atkin & Bender (1968) and by Dichgans et al (1973) in the monkey. However, experiments by Barnes (1978) suggest that in subjects with bilateral labyrinthine loss the passively induced cervico-ocular response cannot always be elicited even though the patient exhibits good head-eye coordination during voluntary movements.

In view of the evidence presented here and from the neurophysiological findings (e.g. Hikosaka & Maeda 1973; Rubin et al 1975) it appears probable that in normal humans the cervical afferent information serves to modulate the activity of second order vestibular neurons facilitating the action of the vestibulo-ocular reflex. However the role of information from neck afferents seems likely to be important in other aspects of control (Abrahams & Rose 1975; Lindsay et al 1976; Wilson et al 1976) where afferent information from joints, muscles and the visual cortex are all involved in monitoring and modifying system response in order to achieve optimum coordination of head, eye and body movements.

ZUSAMMENFASSUNG

Verglichen wurde die Okulomotorreaktion ohne Seilvermögen während zweier experimenteller Situationen in einer Gruppe von 1 normalen Menschen. Untersucht wurde a) die vestibulo-okuläre Reaktion während einer Kopf- und Körper betreffenden Oszillation auf einer Drehscheibe und b) die zerviko-okuläre Reaktion während einer Oszillation, die nur den eigentlichen Körper betraf, während der Kopf stillgehalten wurde. Der Stimulus war eine sinusförmige Oszillation (Spitzenwinkelgeschwindigkeit ± 50 Grad/sec) mit Frequenzen zwischen 0,4 und

0,3 Hz. Die Augenbewegungen während der langsamen Phase der vestibulo-okulären Reaktion glichen die Kopfbewegungen aus und wiesen eine durchschnittliche, mit der Frequenz ansteigende Erhöhung von 0,54 N auf. Bei der zerviko-okulären Reaktion dagegen wurden große Unterschiede festgestellt. Die Phase der langsamen Augenbewegungen war von geringer Geschwindigkeit (durchschnittliche Erhöhung 0,05) und glich im allgemeinen die Körperbewegungen nicht aus. Während der Halsdrehung zeigten einige Versuchspersonen Symptome großer totaler Augenabweichungen (Schielen), die in Augenbewegungen der langsamen und schnellen Phase bestanden.

REFERENCES

- Abrahams, V. C. & Rose, P. K. 1975. Projections of extra-ocular neck muscle and retinal afferents to superior colliculus in the cat: their connections to cells of origin of tectospinal tract. *J. Neurophysiol.* 38, 10.
- Atkin, A. & Bender, M. B. 1968. Ocular stabilization during oscillatory head movements. *Arch. Neurol.* 19, 559.
- Bárány, R. 1906. Augenbewegungen durch Thoraxbewegungen ausgelöst. *Zbl. Physiol.* 20, 298.
- Bárány, R. 1918. Über einige Augen- und Halsmuskelflexe bei Neugeborenen. *Acta Otolaryngol. (Stockh.)* 1, 97.
- Barnes, G. R. 1975. The role of the vestibular system in head-eye coordination. *J. Physiol.* 246, 99.
- Barnes, G. R. 1976. The role of the vestibulo-ocular reflex in visual target acquisition. *J. Physiol.* 258, 61.
- Barnes, G. R. 1978. Head-eye coordination in normal and in patients with vestibular disorders. *Proc. Barrow Soc. Uppsala, Sw.* In *Advances in Oto-Rhino-Laryngology* 25, 15. Harger, Basel.
- Barr, C. C., Schulthess, L. W. & Robinson, D. A. 1971. Voluntary non-visual control of the human vestibulo-ocular reflex. *Acta Otolaryngol. (Stockh.)* 81, 365.
- Bender, M. B. & Feldman, M. 1967. Visual illusion during head movement in lesions of the brain stem. *Arch. Neurol.* 17, 354.
- Benson, A. J. 1974. Modification of the response to angular accelerations by linear accelerations. In *Handbook of sensory physiology*, vol. 6 (2), pp. 281-310. (ed. H. Kornhuber). Springer Verlag, Heidelberg.
- Bremont, A. & De Jong, J. M. B. V. 1969. On cervical nystagmus and related disorders. *Brain* 92, 437.
- Brodal, A., Pompeiano, O. & Walberg, F. 1966. The vestibular nuclei and their connections. In *Anatomy and functional correlations*. Oliver & Boyd, London.
- Collins, W. E., Crampton, G. H. & Posner, J. B. 1961. Effects of mental activity on vestibular nystagmus and the electroencephalogram. *Nature* 190, 4771, 194.
- Dichgans, J. 1974. Spinal afferents to the oculomotor system. Physiological and clinical aspects. In *Basic mechanisms of oculomotor function and their clinical implications* (ed. Lennestrand & Bach-y-Rita). Wenner-Gren Center International Symposium Series, 24, 799.
- Dichgans, J., Bittel, E., Morasso, P. & Tagliasco, A.

- 1973 Mechanisms underlying recovery of eye-head coordination following bilateral labyrinthectomy in monkeys *Exp Brain Res* 18 548.
- 1923 Rückkopplung als Halsreflex und Schlingfeldverlagerung des labyrinthären Drehnystagmus durch Halsreflex *Z Hals-Nasen-Ohrenheilk* 21 177
- 1926 Beckenreflexe auf die Augen beim Menschen und ihre Bedeutung für die Drehschwachnuzprüfung des Vestibularapparates. *Z H N-Nasen-Ohrenheilk* 13 613
- 1973 Cervical effects on abducens motoneurons and their interaction with the vestibulo-ocular reflex *Exp Brain Res* 18 512.
- 1974 Frequency response of the oculo-vestibular system during yaw oscillation NAMRL 1212, Pensacola, Fla.
- 1955 Studies on pressure reflexes from the skin. *J Physiol Soc Jap* 17 318 and 360
- 1971 Tonische Labyrinth und Halsreflexe auf die Augen *Pflügers Arch Ges Physiol* 186 82.
- 1976 Asymmetric tonic labyrinth reflexes and their interaction with neck reflexes in the decerebrate cat. *J Physiol* 261 583
- 1951 Location of receptors for tonic neck reflexes. *J Neurophysiol* 14 191
- 1966 The vestibular system and human dynamic space orientation NASA CR-628 Washington D. C.
- 1975 Integration of vestibular and neck afferent information in the vestibular nuclei *Brain Res* 96 99
- 1971 Eye deviations from neck section in humans. *Ann Otol Rhinol Laryngol* (St. Louis) 80 439
- 1976 Mossy fibre neck and second order labyrinthine projections to cat flocculus. *J Neurophysiol* 39 301

G R Barnes
RAF Institute of Aviation Medicine
Farnborough
England

COMPARATIVE STUDY OF THE INFLUENCE OF AMINOGLYCOSIDE ANTIBIOTICS ON THE ACTIVITY OF THE HORIZONTAL SEMICIRCULAR CANAL IN THE FROG

A Gallais

*From the Laboratory of Sensorial Neurophysiology Cellular Physiology and Biochemistry Research Center
University of Rouen Rouen France*

(Received October 9 1978)

Abstract This work is an electrophysiological study made in the frog. The technique allows one to test and to compare the actions of a number of aminoglycoside antibiotics directly introduced into the labyrinthine cavity on the spontaneous activity of a vestibular receptor—the horizontal semicircular canal. The effects of aminoglycoside solutions have been compared with those of physiological solutions (NaCl 7 g/l Ringer) and of penicillin (not ototoxic). The results obtained show: (1) After the introduction of a physiological solution the activity disappears only very briefly (electrical artefact probably) after a few minutes the activity returns to its initial value. A similar phenomenon is obtained with penicillin. (2) When used at a dose of 10 µg all the aminoglycosides studied generally induced an important and lasting decrease in semicircular canal activity. (3) These aminoglycosides have been classified according to their vestibular local toxicity. Their descending order of influence is as follows: streptomycin dihydrostreptomycin amikacin (BBK 8) neomycin sisomicin gentamicin and lividomycin tobramycin kanamycin. (4) A parallel can be drawn between local vestibular toxicity and clinical ototoxicity. The role and importance of the hemolabyrinthine barrier are noted and the notion of ototoxicity is discussed.

test the toxic action of various aminoglycosides upon one vestibular end organ (the horizontal semicircular canal) in the frog; (2) to make a comparative study of the actions of these antibiotics.

We have also compared the action of aminoglycoside solutions with that of physiological solutions (NaCl 7‰ and Ringer) and of penicillin G (antibiotic which is usually thought to be non-ototoxic).

The frog was chosen for various reasons previously specified (Gallais et al. in press) but as it is well known that the semicircular canals are very similar among the vertebrates the conclusions drawn from this study are probably applicable to mammals in general and to man in particular.

METHODS

It is well known that chronic injections of aminoglycoside antibiotics lead to auditory and equilibrium disorders. Injuries of the inner ear induced by these antibiotics have been extensively described. A number of studies (Hawkins & Lurie 1953 Vallancien 1955 Ardoun et al. 1963 Wersäll & Flock 1964 Harada et al. 1967) suggest that the histological damage may be preceded by functional troubles occurring as soon as the antibiotic comes into contact with the receptor—that is what we have intended to study.

The electrophysiological method described by Gallais et al. (in press) allowed us (1) to

In the frog the effects of the antibiotics or physiological solutions were tested on the spontaneous activity of the ampullary nerve of the horizontal semicircular canal. The recordings were made on isolated head preparations (because the experiments are much easier in this condition). Each solution was studied in 11 to 20 preparations. The technique used for opening the labyrinthine capsule and recording the activity of the ampullary nerve has been described previously (Caston et al. 1977).

This work was supported by a grant from INSERM (contrat de Recherche libre no 77 117 6).

Jallars et al. in press) The method of introduction of the solution into the inner ear was the same for all the compounds. 0.5 μ l of the solution was injected into the labyrinthine cavity under paraffin oil (previously introduced in order to prevent nerves and membranous structures from drying) in contact with the horizontal canal ampulla by means of a macrosyringe. This must be done without moving the electrode in order to compare the activity after introduction of the solution with the one recorded before introduction. This very small volume was selected in order to prevent the electrode from coming into contact with water.

1. Aminoglycosides (generally as sulphates)
2. were in solution in NaCl 7 g/l. The 0.5 μ l contained 10 μ g of aminoglycoside sulphate or 10 μ g of penicillin G (benzylpenicillinate sodium).

3. This dose was chosen because preliminary studies showed that it allowed comparisons to be made between the different drugs tested.
4. Ten micrograms is the amount of streptomycin (most ototoxic antibiotic) for which the activity reappeared faintly after it had been completely suppressed. At that dose the graphs of all aminoglycosides are well spaced out between the graphs of streptomycin and of penicillin (Fig. 2) a smaller dose would not permit observation of significant differences between the various antibiotics.

In the following, we always use the words amount or dose of antibiotic and never concentration of the solution because the concentration at the receptor site cannot be estimated since neither the exact volume of the labyrinthine cavity nor the distribution of the drug in the perilymph, endolymph and various tissues are known.

The activity was recorded for 80 to 100 min. 15 min before injection of the solution (initial value) and 65 to 85 min after that injection. Measures were rarely done during a longer period of time as in most cases the spontaneous activity of the vestibular receptors recorded on isolated head prepara-

tions begins to decrease 2 or 3 hours after section of the head.

The number of spikes per second was computed every 5 min before the injection every minute during the first 5 min after the injection then every 5 or 10 min. The spontaneous frequency of the activity of the ampullary nerve of a canal can be very different from one frog to another (generally this frequency is 100 to 300 spikes/s) so in order to compare the action of different drugs we have in every frog expressed the activity observed after the injection as a percentage of the one recorded before the injection (conventionally fixed to 100). For each group of frogs we have drawn the curve of the mean spontaneous activity of the horizontal canal nerve and compared these mean curves.

The results were treated statistically. Mann and Whitney test (comparison between two groups), Kruskal and Wallis test (comparison between several groups) were used.

RESULTS

Effects of physiological solutions

NaCl 7 g/l pH 7.8 Twelve frogs (control group) were administered 0.5 μ l NaCl 7 g/l into the labyrinthine cavity. Immediately after the introduction of the solution the activity was completely suppressed in most of the animals but it quickly increased and returned to a value not significantly different ($p=0.05$) from its initial one within 5–10 min (Fig. 1).

NaCl 7 g/l pH 4.5 As the antibiotic solutions were acid (pH 4 to 6) we studied in 16 frogs the effect of a NaCl solution 7 g/l pH 4.5 in order to test the effect of pH on the ampullary nerve activity. pH 4.5 was obtained by adding a microdrop of sulphuric acid to the solution. Though the mean spontaneous activity remained slightly less when the pH was 4.5 the effect of NaCl 7 g/l pH 4.5 and that of NaCl 7 g/l pH 7.8 are not significantly different ($p=0.05$) (Fig. 2).

Ringier Fig. 2 shows that the mean curve (obtained from 15 frogs) is nearly the same

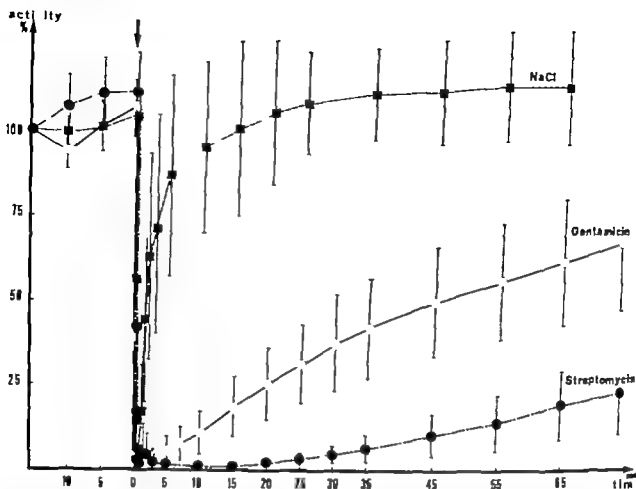

Fig. 1 Influence of solutions of NaCl 7 g/l (pH 7.8) gentamicin and streptomycin on the spontaneous activity of the ampullary nerve of the horizontal semicircular canal. Abscissa: time in minutes; ordinate: activity recorded on the ampullary nerve expressed as percentage of its initial value (arbitrarily fixed at 100). Each point

on the curves represents the mean activity recorded in 1 to 15 preparations. At the arrow 0.5 μ l of a NaCl 7 g/l solution or 0.5 μ l containing 10 μ g of gentamicin or streptomycin in solution in NaCl 7 g/l are introduced into the labyrinthine cavity. Standard errors: $p=0.05$.

as with NaCl pH 7.8 (there is no significant difference between the two curves).

Thus the introduction of any physiological solution into the labyrinthine cavity in contact with the horizontal canal ampulla induced a transient disturbance of vestibular spontaneous activity: in all cases this activity was restored within 15 min.

Effects of aminoglycoside antibiotics

Streptomycin. We used streptomycin first because according to the literature it appears to be the most ototoxic antibiotic. The effect was tested in 12 frogs. In every case the antibiotic elicited a complete and almost immediate disappearance of the vestibular nervous activity: this activity was suppressed for 15 to 45 min

then it was gradually restored but 75 min after the introduction of the solution it was only 15 to 20% of its initial value (Fig. 1).

Gentamicin. We studied the effect of this antibiotic in 15 frogs. In almost all of them the activity completely disappeared for 5 to 20 min after its introduction; then the activity reappeared and gradually increased. The mean value reached 75 min after the introduction of the antibiotic was near 70%. Fig. 1 shows that the restoration of the activity was much more rapid with gentamicin than with streptomycin: the differences between the curves are significant ($p=0.05$) from the first minutes after the introduction of the antibiotics.

Neomycin. Twenty frogs were studied

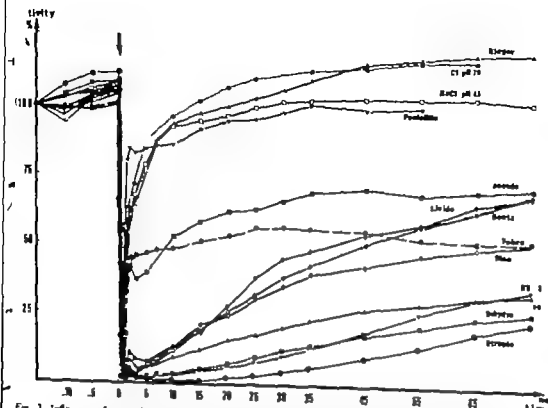

Fig. 2 Influence of several physiological solutions and antibiotics on the spontaneous activity of the ampullary nerve of the horizontal semicircular canal. Abrupt decrease as in caption to Fig. 1. Each point on the curves represents the mean activity recorded in 11 to 20

preparations. Standard errors have been omitted for clarity. At the arrow, 0.5 µl of the physiological solutions or 0.5 µl containing 10 µg of antibiotics in solution in NaCl 7 g/l are introduced into the labyrinthine cavity.

From Fig. 2 it can be seen that the action of neomycin was less than that of streptomycin but greater than that of gentamicin. After its initial and sudden decrease the activity was completely or almost completely abolished for 5 to 20 min (i.e. as long as with gentamicin) but it reappeared more slowly: as 75 min after the introduction of neomycin the mean activity had reached only one third of its initial value.

Dihydrostreptomycin. The ototoxicity of this antibiotic is also well known but in man it is considered as toxic mainly for cochlear cells and to a lesser degree for vestibular receptors. We wanted to know whether its toxicity is the same as that of streptomycin or is much smaller when introduced direct into the labyrinthine cavity.

Seventeen frogs were studied. Fig. 3 shows that the restoration of the activity after its initial decrease was only slightly greater than in the case of streptomycin nevertheless the differences between the two curves are significant except for the first 10 min and the last 10.

Other aminoglycosides. Some other aminoglycosides have been tested and their actions compared with those of the antibiotics mentioned above.

Chlindamycin. The mean curve obtained from 11 frogs was very close to that of gentamicin (Fig. 2) the differences between the two curves are not significant ($p=0.05$).

Sisomicin. Its effect (studied in 16 frogs) was smaller than that of streptomycin but greater than that of gentamicin (Fig. 2).

activity

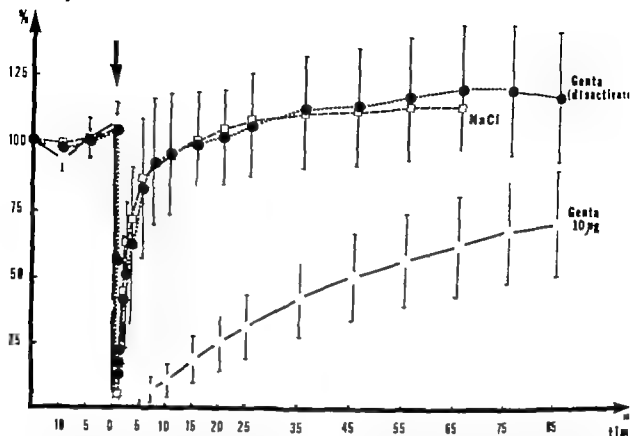

Fig 3 Comparison of the actions of NaCl 7 g/l gentamicin and disactivated gentamicin on the spontaneous activity of the ampullary nerve of the horizontal semicircular canal. Abscissa ordinate as in Fig. 1 Each point on the curves represents the mean activity recorded in 1 to 15 preparations. For NaCl standard errors have been omitted as they almost entirely overlap those of activated gentamicin. At the arrow 0.5 µl of a Na 7 g/l solution or 0.5 µl containing 10 µg of gentamicin disactivated gentamicin are introduced into the labyrinth cavity

Amikacin (BBA 8) its effect was studied in 20 frogs. For the first 45 min after its introduction into the labyrinthic cavity this antibiotic behaved as dihydrostreptomycin (the mean curves of the two aminoglycosides are almost identical) the amikacin curve then reached that of neomycin (Fig 2)

Kanandomycin its effect studied in 15 frogs was not so great as those of the above mentioned aminoglycosides. Kanandomycin induced only a very brief decrease in activity (30 s to 2 min). The activity recovered 50% of its initial value in less than 10 min but 35 min after the introduction of the antibiotic the curve had nearly reached a steady level. At the end of the experiment the value of the activity was 70% (no greater than that of gentamicin and lividomycin Fig 2)

Tobramycin its effect studied in 20 frogs

was nearly the same as that of kanandomycin since the decrease in activity was generally shorter than 2 min the activity recovered 50% of its initial value within 5 to 10 min after which it remained almost constant (Fig 7)

Effect of penicillin

Penicillin whose effect has been studied in 1 frogs gave results which were not significantly different from those of controls (the mean curve is very close to that of NaCl 7 g/l pH 4.5 Fig 2)

Effect of a disactivated aminoglycoside

We have used a disactivated aminoglycoside (i.e. without any antibacterial activity) the *N* penta acetylated gentamicin. Its influence when tested on the horizontal semicircular canal activity in 12 frogs did not differ signifi-

cantly from that of the controls (the mean curve is nearly the same as that of NaCl 7 g/l pH 7.8 Fig. 3)

DISCUSSION

As we have seen in Results when any ionic solution is introduced into the labyrinthic cavity the activity recorded immediately drops and generally disappears. This seems to be an electrical phenomenon as the ionic solution contacts the electrode and impairment of ion exchanges between the solution and the cells probably occurs.

With NaCl (7 g/l) Ringer penicillin and deactivated gentamicin these impairments are of very short duration so we may consider these solutions as non-ototoxic as for penicillin, Federspil et al (1976) drew similar conclusions.

The results are not the same with aminoglycoside antibiotics as the activity is still low 10 min after introduction of the solution into the labyrinthic cavity: no activity (or nearly none) with streptomycin dihydrostreptomycin and amikacin 10% of the initial value of activity with the other aminoglycosides (except for kanendomycin and tobramycin with which the activity recovers 50% of its initial value) (Fig. 2).

Solutions of aminoglycoside antibiotics are acid (pH generally between 4 and 6) but results obtained show that the acidity is of no great importance since the activity recovers just as quickly with NaCl 7 g/l pH 4.5 as with NaCl 7 g/l pH 7.8.

Other authors have found impairments of the activity of the labyrinthic or of the lateral line receptors after local application of these antibiotics. Wenzell & Flock (1964) on the macrophonic output from the lateral line organ of *Lota tybergheimi* (1962) Feinmesser & Schmer (1965) on cochlear potentials of the guinea pig, Harada et al (1967) on action potentials of the isolated posterior semicircular canal of the frog.

As we have seen the functional disorders

induced by aminoglycoside antibiotics immediately after their introduction into the labyrinthic cavity are not the same as those induced by NaCl 7 g/l Ringer or penicillin neither are they due to acidity. Hence they seem to depend on these antibiotics specifically. We therefore studied the action of the aminoglycosides locally injected in order to make a comparison between them. For this comparison we consider (1) the slope of the curve which is steep or shallow according to whether the activity reappears and increases quickly or slowly after the rapid drop which follows the introduction of the antibiotic into the inner ear cavity (2) the percentage of activity that the semicircular canal recovers after a given time (for example 75 min after instillation of antibiotic).

According to the results that we have obtained we can classify the aminoglycosides studied in terms of their toxicity for the horizontal semicircular canal of the frog when they are introduced in contact with the receptor and used at the same dose. This classification is as follows: streptomycin > dihydrostreptomycin > amikacin (BBK 8) > neomycin > sisomicin > gentamicin = lividomycin > tobramycin > kanendomycin.

These aminoglycosides can be divided into three groups with respect to the criteria noted above.

1 Streptomycin dihydrostreptomycin neomycin amikacin, the slopes of their curves are very shallow and after 75 min the activity recovers only one-third of its initial value sometimes less (streptomycin).

Gentamicin lividomycin sisomicin, the slopes of their curves are pretty steep during the first 30 min but then the gradient decreases and the activity recovers after 75 min between 1/2 and 2/3 of its initial value.

3 Kanendomycin and tobramycin, the curves are at first steeply inclined, representing a quick recovery of the activity (50% of the initial value, the activity disappearing only during the short-circuit) then the slope becomes much less steep moreover the activity

recovers 2/3 (kanendomycin) or 1/2 (tobramycin) of its initial value 75 min after instillation of the antibiotic.

In the experimental conditions of our study the percentage of activity recovered by the receptor after introduction of the antibiotic is limited by the absence of blood flow (the latter would make for elimination of the antibiotic) and by the comparatively short time during which measurements are made (at most 80 to 90 min from instillation of the antibiotic into the ear) therefore it may be that the effect of a given dose of an antibiotic on the semicircular canal activity is greater in our experiments than it would be in intact animals.

It may be noted that local toxicity of an antibiotic is related to its chemical structure: the molecules of streptomycin and of dihydrostreptomycin have nearly the same structure and their local toxicity does not differ greatly. The same is true of gentamicin and sisomicin. In both cases the second molecule is obtained by hydrogenation or dehydrogenation of the first one. On the other hand we may be surprised by the differences in toxicity between kanendomycin and amikacin: as only a radical is different between the two molecules. But in fact adding an additional radical to a molecule is very important: since penta acetylated gentamicin has lost its antibiotic properties and is without any toxicity in our experimental conditions, thus it seems that the presence of free NH_2 radicals in this molecule is important for its vestibular toxicity.

Let us compare our results with those of Harada et al. (1967) regarding also a semicircular canal of the frog. These authors noted as we did that (i) antibiotics act immediately after their injection, (ii) streptomycin is the most active aminoglycoside and (iii) the action of dihydrostreptomycin is significantly weaker than that of streptomycin. However these authors found that the actions of kanamycin and neomycin are nearly identical whereas in our experiments it appears that kanamycin is not so toxic: the discrepancy

between their results and ours may be due to the fact that we used kanendomycin (i.e. kanamycin B) whereas according to the statement they used kanamycin (i.e. also exclusively kanamycin A). Moreover the conditions of the experiments were not identical as these authors worked *in vitro* while we worked on receptors *in situ*: thus they could remove the antibiotic from the bathing solution and study the reversibility of its action whereas we could not. We do not know exactly what happens after a substance has been introduced into the ear: from the perilymph and/or the endolymph it probably spreads to all the labyrinthine receptors and perhaps outside the ear. But in any case it cannot be eliminated by the blood flow. In other respects in our experiments the receptors are still connected to the brain which influences the vestibular receptors by means of the efferent vestibular system (Gribenski & Caston 1972). It can be surmised that this system enhances or reduces the disorders due to the action of aminoglycosides on the vestibular receptors.

CONCLUSION

When intramuscular or intravenous injection of a drug does not produce auditory or vestibular disorders, the drug is said to be non-ototoxic. We can refer to this kind of ototoxicity as *clinical ototoxicity*. On the other hand it appears from this study that an aminoglycoside antibiotic can impair the function of a vestibular receptor when introduced into the labyrinthine cavity: we can refer to this kind of ototoxicity as *local ototoxicity*.

A drug having no local ototoxicity is unlikely to have clinical ototoxicity: such is the case with penicillin (Stupp et al. 1973). On the contrary a drug having local ototoxicity may have strong (e.g. streptomycin) or weak (e.g. amikacin; Brummet & Fox 1977; Federici & Schätzle 1977) clinical ototoxicity depending on how much and how quickly the drug penetrates and accumulates in the labyrinthine cavity (as is known: ototoxicity of aminoglycosides).

inglycosides is due to retention of these antibiotics in the labyrinthine fluids. Voldrich (1965) Stupp et al. 1966 1973 Meyer zum Gotteberg & Stupp 1969 Von Ilberg et al. (1971) Quante et al. 1974 Federspil et al. 1976 (1977). This in turn depends on two conditions (1) The drug can or cannot pass through the hemolabyrinthic barrier: in the first case the drug will accumulate in the labyrinthine fluids more especially when its blood concentration is high (this is conditioned by the frequency and the number of the injections) (2) The drug is either quickly excreted through the kidneys or else it is not (if it is then only small concentrations of it will be found in the perilymph and endolymph even if the drug can pass through the hemolabyrinthic barrier and clinical ototoxicity will probably not occur). That might explain the discrepancy which appears between local and clinical ototoxicities with dihydrostreptomycin and amikacin (whereas all other aminoglycoside antibiotics studied show a close correlation between these two kinds of ototoxicity). Moreover whereas local ototoxicity is probably similar in frog and in man since as already said organization and functioning of the peripheral vestibular apparatus are similar this does not hold good for clinical ototoxicity: clinical ototoxicity of any aminoglycoside antibiotic is likely to be very different in frog and in man for between them important differences exist with regard to hemolabyrinthic barrier structure and function of kidneys and metabolism of drugs.

Therefore even for clinical use it is important to know whether a drug has local ototoxicity or not: in fact, a drug which is ototoxic when introduced into the inner ear though usually not ototoxic from a clinical point of view can be clinically ototoxic in special circumstances renal failure (Wernall et al. 1969). Disorders of the permeability of the hemolabyrinthic barrier and/or of kidney functioning due to simultaneous administration of another drug (i.e. furosemide or ethacrynic

The method used in this study enables us to decide rapidly and with a very small quantity of a drug whether the drug in question has local ototoxicity or not and if it has to compare its local ototoxicity with that of a number of well-known aminoglycoside antibiotics. Such a comparison would be convenient when such a drug has to be administered for clinical purposes.

RÉSUMÉ

C travail est une étude électrophysiologique permettant de tester et de comparer, chez la Grenouille, l'action de divers aminoglycosides, introduit directement dans la cavité labyrinthique sur l'activité spontanée d'un récepteur vestibulaire: le canal semi-circulaire horizontal. Les actions des solutions d'amino-glycosides ont été comparées à celles de solutions physiologiques (NaCl 7 g/l Ringer) et la pénicilline (non ototoxique). Les résultats obtenus montrent que: 1) L'introduction d'une solution physiologique ne provoque qu'une chute d'activité de très courte durée (artefact électrique probablement); après quelques minutes l'activité retrouve sa valeur initiale. 2) En est de même avec la pénicilline. 3) Tous les aminoglycosides étudiés provoquent, à la dose employée (10 µl), une altération plus ou moins marquée et plus ou moins durable de l'activité du canal semi-circulaire. 4) Un classement de ces aminoglycosides peut être établi en fonction de leur toxicité vestibulaire locale. Dans l'ordre d'importance décroissante nous trouvons: la streptomycine, la dihydrostreptomycine, l'amikacine (BBK 8), la neomycine, la sisomicine, la gentamicine et la tobramycine, la tobramycine, la kanamycine. 5) Un certain parallélisme peut être établi entre la toxicité vestibulaire locale et la toxicité chronique. Le rôle et l'importance de la barrière hémolabyrinthique sont indiqués et la notion d'ototoxicité est discutée.

ZUSAMMENFASSUNG

Diese Untersuchung ist eine elektrophysiologische Studie zur Prüfung der Toxizität von Aminoglykosiden auf die Spontanktivität eines vestibulären Endorgans (horizontaler Bogengang). Die Aminoglykoside wurden in die Labyrinthhöhle von Laubfroschen gerade bereinigt. Sie wurden mit physiologischen Lösungen (0.7% NaCl Ringer) und mit Penicillin G (ohne Ototoxizität) verglichen. Die Ergebnisse zeigen: 1) Wenn eine physiologische Lösung oder Penicillin bereinigt wird, zeigt sich ein kurzer Aktivitätsabfall (elektrisches Artefakt) welcher schnell wieder verschwindet. 2) Bei Verwendung der Dosis von 10 µl verursachen die studierten Aminoglykoside im allgemeinen eine wichtige und anhaltende Abnahme der semizirkulären Leitfähigkeit. Sie ist mehr oder weniger stark und lang. 3) Wir haben die Aminoglykosideordnung nach lokaler vestibulärer Toxizität:

engesetzt. In abnehmender Ordnung finden wir: Streptomycin, Dihydrostreptomycin, Amikacin, Neomycin, Sisomycin, Gentamicin und Lividomycin. Tobramycin, Kanamycin. 4) Es kann eine Parallele gezogen werden zwischen lokaler Ototoxizität und klinischer Ototoxizität. Die Funktion und die Bedeutung der hämolytischen Grenze wird gezeigt. Die Frage der Ototoxizität wird diskutiert.

REFERENCES

- Ardouin P, Saff L & Jobard P 1963 Etude électrophysiologique et histologique de l'ototoxicité de certains antibiotiques. *Acta Otolaryngol* (Stockh) 56 106
- Brummett R E & Fox K E 1977 Comparative ototoxicity of BBK8 (amikacin), gentamicin, sisomicin and tobramycin in the guinea pig. *Proc West Pharmacol Soc* 20 449
- Caston J, Gallais A & Gribenski A 1977 Influence of some ototoxic antibiotics on the spontaneous activity of a semicircular canal. *Nuovo Arch Ital Otol* 5 1
- Federspil P, Schätzle W & Tiesler E 1976 Pharmacokinetics and ototoxicity of gentamicin, tobramycin and amikacin. *J Infect Dis* 134 3200
- Federspil P & Schätzle W 1977 Experimental evaluation of the ototoxicity of tobramycin, sisomicin, amikacin and netilmicin. *Coll Insem* 68 319
- Feunmesser M & Sohmer H 1965 Influence of streptomycin and dihydrostreptomycin on the cochlear potentials of the guinea pig. *A Otol* 74 48
- Gallais A, Caston J & Zittoun A Vestibular effects of antibiotics introduced in the inner ear: behavioral and electrophysiological studies in the frog. *Acta Otolaryngol* (Stockh) in press
- Gribenski A & Caston J 1976 Topic influence of the efferent vestibular system on the spontaneous afferent activity from semicircular canals in the frog (*Rana esculenta*). *Exp Brain Res* 26 75
- Harada Y, Musso E & Mira E 1967 Action of streptomycin, dihydrostreptomycin, neomycin and kanamycin on the ampullar receptors of the frog. *Acta Otolaryngol* (Stockh) 64 377
- Hawkins J E Jr & Larle M H 1953 The ototoxicity of dihydrostreptomycin and neomycin in the cat. *ORL* 62 1128
- von Ilberg C, Spoendlin H & Arnold W 1971 4 radiographical distribution of locally applied dihydrostreptomycin in the inner ear. *Acta Otolaryngol* (Stockh) 71 159
- Meyer zum Gottesberge A & Stupp H F 1968 Seromycinpiegel in der perilymphe des Menschen. *Acta Otolaryngol* (Stockh) 67 171
- Quante M, Strauss P & Rosin H 1974 Gentamicin level in the guinea pig's perilymph and liquor sac to the dosis distribution. *Arch Otorhinolaryngol* 295
- Stupp H, Rauch H, Sous H & Lagier F 1966 Untersuchungen über die Ursache der spezifisch toxischen Wirkung der basischen Streptomycinderivate unter besonderer Berücksichtigung des Kanamycins. *Acta Otolaryngol* (Stockh) 61 435
- Stupp H, Köpper K, Lagier F, Sous H & Que M 1973 Inner ear concentrations and effects of different antibiotics in local and systemic application. *Audiology* 12 350
- Tybergheim J 1966 Influence of some streptomycin antibiotics on the cochlear microphonic in the guinea pig. *Acta Otolaryngol* (Stockh) Suppl 171 1
- Vallancien B 1955 Effets de quelques toxiques sur potentiels d'action du vestibule de la grenouille. *Arch Otorhinolaryngol* 17 157
- Voldrich L 1965 The kinetics of streptomycin, dihydrostreptomycin and neomycin in the inner ear. *Acta Otolaryngol* (Stockh) 60 243
- Wernick J & Flock A 1964 Suppression and restoration of the microphonic output from the lateral line after local application of streptomycin. *Life Science* 1151
- Wernick J, Lundquist P G & Björkroth B 1969 Toxicity of gentamicin. *J Infect Dis* 119 410

Dr A Gallais

Université de Rouen

Laboratoire de Neurophysiologie et Acoustique

10 Boulevard de Broglie

B.P. 67

76130 Mont-Saint-Aignan

France

CALORIC PATTERN TEST WITH SPECIAL REFERENCE TO FAILURE OF FIXATION-SUPPRESSION

I Kato Y Sato M Aoyagi K Mizukoshi
Y Kimura Y Koike and N Hayano²

From the Department of Otolaryngology Yamagata University and the Departments of
²Otolaryngology and ³Neurosurgery Niigata University Japan

(Received July 17 1978)

Abstract. Fixation-suppression of caloric nystagmus was studied in 1230 consecutive cases. An analysis of caloric nystagmus with failure of fixation-suppression (FFS) made it possible to classify patterns of FFS into three types. Type I FFS was observed bilaterally in caloric nystagmus. Type II FFS was recognized unilaterally on either side. Type III FFS was seen in either direction of nystagmus. On the basis of these three types the underlying anatomical substrate responsible for FFS is discussed.

Ocular fixation of vestibular nystagmus as the junction of the visual and the vestibular systems has been used clinically with increasing experimental findings (Takemori & Cohen 1974).

We standardized the effects of eye opening and ocular fixation on caloric nystagmus (Kato et al. 1977) and have utilized this procedure as a routine test since 1974. In the present paper we review the significance of this test reporting cases with failure of fixation-suppression of caloric nystagmus (FFS) (Coats 1970).

MATERIALS AND METHODS

The subjects were 1289 patients who visited the Electronystagmography (ENG) Laboratory and 19 others who were admitted to the Neurosurgical Division with lesions documented by objective evidence. Of 1318 patients 88 patients were excluded: 30 were postoperative cases, 51 had incomplete clinical or ENG data, 4 were taking either di-

phenylhydantoin or barbiturates, 3 had congenital nystagmus. Of the remaining 1230 patients 122 showed FFS in the caloric test (Table I). (1) and (2) contained cases with lesions documented by roentgenographical, operative or post-mortem evidence. Patients in (3) had one or more ENG abnormalities indicative of brainstem or cerebellar lesions (Coats 1970) and clinical evidence of central nervous system disorder. Cases with organic mercurial intoxication had been diagnosed as having Minamata disease by the staff of Niigata University (Mizukoshi et al. 1975; Ino & Mizukoshi 1977). Degenerative diseases were divided into three clinical groups (Baloh, Kon-

Table I Incidence of FFS in brain lesions at different locations

	FFS
(1) Cerebrum	
Tumor	2/6
Vascular	1/4
(2) Brainstem & cerebellar tumor	
Brainstem tumor (intrinsic)	1/3
Brainstem tumor (extrinsic)	1/2
Cerebellopontine angle tumor	6/13
Cerebellar tumor	3/7
(3) Brainstem & cerebellum	
Vascular	23/34
Head injury	9/18
Brainstem and/or cerebellar disorders	17/31
Basilar impression	1/1
(4) Organic mercurial intoxication	32/87
Degenerative or inflammatory	4/32

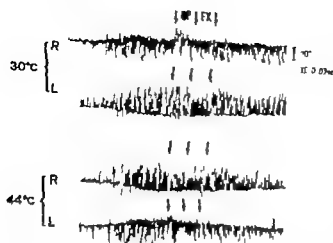

Fig 1 ENG recordings in a typical case of Type I. The effects of OP and FX upon slow-phase velocity cannot be observed in both nystagmus directions

rad & Honrubia 1975) 12 cases with clinically demonstrated cerebellar atrophy (group I) 9 with brainstem plus cerebellar atrophy (group II) 4 with Friedreich ataxia and 2 with spastic spinal paraplegia (group III). In addition one case with progressive multifocal leukoencephalopathy (PML) and 4 cases with brainstem encephalitis were included.

Recording procedure

Eye movements were recorded with a Sanei ENG apparatus (4 channels) with a rectilinear pen linkage.

Electrodes were placed lateral to the outer canthi to record horizontal eye movements and above and below the right eye to record vertical eye movements. A ground electrode was located on the forehead.

Test procedure

ENG examination was carried out with the eyes closed in a dimly illuminated room.

To test the effect of eye opening (OP) and ocular fixation (FX) upon caloric nystagmus the caloric test was modified as follows. Patients were requested to open their eyes 55 sec after the onset of irrigation for 10 sec at which time the eyes were covered with thick white paper at a distance of about 10 cm (Figs 1-4

OP). Then they were asked to fix gaze up the examiner's index finger held about 30 cm away during the following 10 sec (Figs 1-4 FX). Mean maximum intensity of slow-phase eye velocity was determined during the control period from 50-55 sec after the onset of irrigation. The slow-phase velocity induced by OP and FX was obtained during the first 10 sec of each 10-sec period and compared with the control period. Alertness was maintained by mental arithmetic throughout the caloric test.

Details of the caloric test and calculation of the percentage reduction in slow phase velocity were described previously (Kato et al 1977).

Cases with less than 20% reduction in slow phase velocity of caloric nystagmus by OP and FX were referred to as FVS (Failure of Visual Suppression of Caloric Nystagmus). Cases with less than 50% reduction induced by FX were referred to as FFS (Failure of Fixation Suppression of Caloric Nystagmus) (Cott 1970). The experimental results will be presented only for FFS in order to avoid confusion with FVS as will be described in the discussion.

If the paper speed of the ENG recording runs at 0.3 cm/sec the degree of fixation

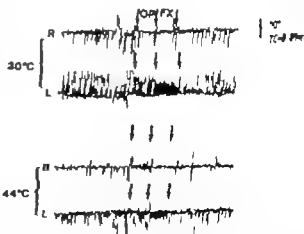

Fig 2 A representative case of Type II. The effects of OP and FX are not observed when caloric stimuli are applied to the non-affected ear irrespective of the water temperature.

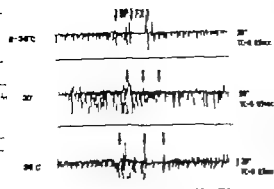

Fig. 3 FFS is related to the growth and reduction of tumor in patient with postoperative recurrence of acoustic neuroma. A follow-up study using ENG shows negative FFS (the upper trace) which is later followed by positive FFS (the second trace) on admission. Postoperative stimulation (the third trace) shows FVS (see Discussion) but not FFS.

suppression in slow-phase velocity can be evaluated as a pattern, which we have called the caloric pattern test.

RESULTS

Of 1230 cases 122 showed FFS (Table I). Of the cases with FFS 77 were subjected to the alternate cold and hot caloric test at water temperatures of 30°C and 44°C and could be classified as follows:

Type I

FFS was observed bilaterally in caloric nystagmus. Diffuse involvement of the central nervous system such as degenerative or inflammatory diseases and organic mercurial intoxication were recognized.

Type II

FFS was seen unilaterally on either side regardless of the water temperature applied as caloric stimuli. Cerebellopontine angle syndromes such as acoustic tumor meningioma, and epidermoid were included.

Type III

FFS was recognized in either direction of nystagmus depending upon the water tem-

perature used as caloric stimuli. Vascular disorders, head trauma, and unilateral tumors of the cerebellar hemisphere were included.

Now typical cases of ENG for Types I, II and III will be presented.

Fig. 1 a representative of Type I shows caloric nystagmus in a case with olivopontocerebellar atrophy.

Caloric nystagmus is shown only by derived curves. Upward deflections in the ENG represent eye movements to the right. Upper two traces are caloric nystagmus induced by water at 30°C, right (R) and left (L) ear stimulation respectively. Lower two traces are nystagmus induced by water at 44°C, right (R) and left (L) ear stimulation respectively. The period of OP and FX during maximum intensity of caloric nystagmus is indicated by vertical arrows. Bottom trace is time base of 1 mark/sec. Calibration and time constant (TC) are indicated on the upper right in most of the traces. The following Figures 2 to 4 use the same abbreviations and test conditions as does Fig. 1.

As can be seen from Fig. 1 effects of FX were not observed in both nystagmus directions and nystagmus frequency was increased during FX.

The ENG shown in Fig. 2 was recorded from a case of tentorial meningioma at the

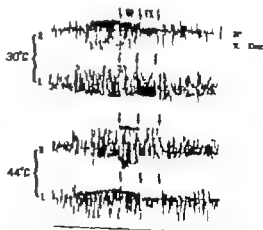

Fig. 4 A representative case of Type III. FVS and FFS are observed only in caloric nystagmus to the right.

taken as positive in calculation FFS was observed in Type I or Type III

DISCUSSION

When subjects are induced to fix gaze during the elicitation of caloric nystagmus nystagmus is not suppressed and is sometimes activated. This is called failure of fixation-suppression of caloric nystagmus (Coats 1970) paradoxical caloric response (Maccario Backman & Korein 1972) or ocular fixation reversal phenomenon (Torok 1973) and is regarded as a sign of central ENG abnormality (Coats 1970).

Coats (1970) maintained that FFS was found in patients with brainstem and cerebellar lesions rather than in those with cerebral lesions.

In our cases FFS tended to be found in those with brainstem or cerebellar lesions. However 3 of 12 cases of cerebral lesion were suspected of FFS so that it is not clear whether lesions of the brainstem and the cerebellum are the only neuronal substrates required in FFS.

In normal subjects there was a significant difference in percentage reduction of slow phase velocity under the test conditions for FVS and those for FFS (Kato et al 1977).

This led us to assume that there might be a difference in the range of defense between the two tests.

Studies of many cases up to the present time show

- (1) When FFS is positive FVS is also certainly positive and never becomes negative.
- (2) In cases in which FFS is positive in preoperative examinations of tumor of the cerebellar hemisphere acoustic tumor and so forth it turns out to be dramatically negative in postoperative examinations but FVS remains positive.
- (3) FVS is observed infrequently in cases of cerebral lesion.

However examination of FVS is at times difficult to judge because the percentage reduction in slow-phase velocity is small. Prob-

ably nystagmus is inhibited due to the closure (Tjernström 1973) and may be released when patients are asked to open their eyes and are placed under conditions for FVS. Therefore examination of FFS alone may be sufficient.

As to the neuroanatomic substrate responsible for FFS there are still many unknown points. In animal experiments loss of visual suppression (VS) of caloric nystagmus was produced after flocculus lesions (Takemori & Cohen 1974). At that time loss of VS was observed in the nystagmus directed toward the lesion site.

When our cases are compared with data obtained from the animal experiment FFS is observed bilaterally in Type I. It is found in cases with cerebellar degeneration acute intoxication of diphenylhydantoin (not presented in this paper) and organic mercurial intoxication. This suggests bilateral diffuse involvement of the central nervous system.

That FFS is observed in either direction of nystagmus depending upon caloric stimuli is represented in Type III can also be explained by the experimental data. It is Type II that comes into question. When caloric stimuli are applied to the non-affected ear caloric nystagmus under cold stimulus takes a direction opposite to that under hot stimulus and vice versa (Fig. 2).

Why is FFS observed only when caloric stimuli are applied to the non-affected ear? According to Kato et al (1976) and Mizukoshi et al (1976) FFS was observed with high incidence when the acoustic tumor was in Stage III chronologically (Cushing 1917) at a time when abnormal ENG findings were observed in all cases showing that the disease was considerably advanced.

Is it not possible to assume that the influence of the tumor has extended to the non-affected side on the basis of ENG findings?

Presumably Type II may be a subdivision of Type I and FFS ought to be observed bilaterally. But FFS on the affected side is cut off due to severe hypoexcitability of the ver-

tabular function on that side and consequently FFS might be noted only on the non-affected side.

Nevertheless the fact that FFS is observed in caloric nystagmus of which direction differs in the alternate cold and hot caloric test can not fully be explained by the animal experiments alone.

As shown in Table I FFS was definitely recognized in cases with brainstem lesion, which was also confirmed by Coats (1970), Demarez & Ledoux (1970) and Alpert (1974). Hence the neuroanatomic substrate in the brainstem related to FFS is the crucial point to be discussed. The flocculus receives visual signals through a climbing fiber pathway via the inferior olive (Brodal 1940; Mackawa & Simpson 1973) and through a mossy fiber pathway presumably via the superior colliculus (Mackawa & Takeda 1975). A recent animal experiment has revealed that the lateral pretecto-olivary-floccular pathway (Mackawa & Simpson 1973) has no relevance to the immediate modification of the vestibulo-ocular reflex by visual stimuli. A mossy fiber pathway via the superior colliculus is related to the immediate adjustment of vestibulo-ocular reflex by visual stimuli (Kato et al. in press). These experimental results are well compatible with the present clinical studies that neither FFS nor reduced amounts of fixation-suppression were observed even in a case of a pontine glioma large enough to cover almost the entire inferior olive (Fig. 6). While in a case of mid-brain tumor FFS was evident. Furthermore a very recent animal experiment has shown that the reticular tegmental pontine nucleus conveys visual signals to the flocculus through a mossy fiber pathway (Kawasaki et al. 1978; Takeda & Mackawa 1978). Therefore with the advance of studies relevant to fixation-suppression of caloric nystagmus in the brainstem the three types of FFS described could be clearly delineated.

It is hoped that the caloric pattern test will be used routinely to detect lesions in the brainstem and the cerebellum.

ACKNOWLEDGMENT

The authors thank Prof. K. Ueki, Dept. of Neurosurgery, Nagata University for allowing us to study his patient and for use of the clinical records. The authors also present their gratitude to Drs S. Takeda, I. Ohama and F. Ikuta, Dept. of Neuropathology, Brain Research Institute, Nagata University for their histological assistance. This research was carried out under Prof. H. Imai, Dept. of Otolaryngology, Nagata University.

ZUSAMMENFASSUNG

Bei 1230 Patienten wurde der Effekt der Okularfixation auf kalorischen Nystagmus während der maximalen Winkelgeschwindigkeit der langsamen Phase untersucht. Von der Analyse des kalorischen Nystagmus mit FFS (failure of fixation-suppression of caloric nystagmus) aus konnten die Form des FFS in folgende 3 Typen klassifiziert werden: Typus I FFS wurde in bilateral-symmetrischem kalorischen Nystagmus beobachtet, Typus II FFS wurde unilateral in jeder Seite beobachtet, Typus III FFS wurde in einer bestimmten Richtung des kalorischen Nystagmus beobachtet. Von diesen 3 Typen wurde unterliegende neuroanatomische Struktur für FFS diskutiert.

REFERENCES

- Alpert, J. N. 1974. Failure of fixation suppression: A pathologic effect of vision on caloric nystagmus. *Neurology* (Minneapolis) 24: 891.
- Baloh, R. W., Konrad, H. R. & Honrubia, V. 1975. Vestibulo-ocular function in patients with cerebellar atrophy. *Neurology* (Minneapolis) 25: 160.
- Boniver, R. & Demarez, J. P. 1977. Interest of the study of the influence of ocular fixation during caloric tests in postoculocerebellar tumors. *O.R.L.* 39: 203.
- Brodal, A. 1940. Experimentelle Untersuchungen über die olivocerebelläre Lokalisation. *Z. Ges. Neurol. Psychiatr.* 169: 1.
- Coats, A. C. 1970. Central electro-oculographic abnormalities. *Arch. Otolaryngol.* 92: 43.
- Cushing, H. 1917. *Tumors of Nervous System and Syndromes of Cerebellar Origin*. Appleton & Co., New York.
- Demarez, J. P. & Ledoux, A. 1970. Automatic fixation mechanisms and vestibular stimulation. *Acta Otolaryngol.* 77: 90.
- Hood, J. D., Kayan, A. & Leach, J. 1973. Rebound nystagmus. *Brain* 96: 307.
- Imai, H. & Mizukoshi, K. 1977. Otorhinolaryngoscopic findings in intoxication by organomercurial compounds. In *Minamata Disease: Methylmercury Poisoning in Minamata and Nagata, Japan* (ed. T. Tsubaki & K. Erukayama), pp. 194-208. Kodansha Ltd. (Tokyo) and Elsevier Scientific Publishing Company (Amsterdam, Oxford, New York).
- Kato, I., Aoyagi, M. & Mizukoshi, K. 1976. Visual fixation test. *Jap. Jour. Otol.* (Tokyo) 79: 1073 (in Japanese).

- Kato I, Kimura Y, Aoyagi M, Mizukoshi K & Kawasaki T 1977 Visual suppression of caloric nystagmus in normal individuals *Acta Otolaryngol* (Stockh) 83: 245
- Kato I, Sato Y, Aoyagi M, Mizukoshi K, Watanabe Y & Ito H 1977 Four cases with polyphasic positional nystagmus. Oral presentation at the Extraordinary Meeting of Vth Barany Society London
- Kato I, Kawasaki T, Aoyagi M & Sato Y Loss of visual suppression of caloric nystagmus in cats *Acta Otolaryngol* (Stockh) (submitted)
- Kawasaki T, Kato I & Sato S 1978. A possible pathway relevant to visual suppression of caloric nystagmus. Oral Presentation at the Japan Physiological Society Niigata.
- Maccario M, Backman J R. & Korein J 1977 Paradoxical caloric response in altered states of consciousness *Neurology* (Minneapolis) 22: 781
- Maekawa, K & Simpson J I 1973 Climbing fiber responses evoked in vestibulocerebellum of rabbit from visual system. *J Neurophysiol* 36: 649
- Maekawa K & Takeda T 1973 Mossy fiber responses evoked in the cerebellar flocculus of rabbits by stimulation of the optic pathway *Brain Res* 98: 590
- Mizukoshi K, Nagaba M, Ohts Y, Ishikawa I, Aoyagi M, Watanabe Y, Kato I & Ito, H 1977 Neurotoxicological studies upon intoxication by organomercury compounds. *ORL* 37: 74
- Mizukoshi K, Koike Y, Kato Y & Nakai, O 1977 Neurotoxicological approach to cerebellopontine angle syndrome *Pract Otol* (Kyoto) 69: 663 (in Japanese)
- Takeda T & Maekawa K. 1978 Personal communication
- Takemori N & Cohen B 1974 Loss of visual suppression of vestibular nystagmus after flocculus lesion *Brain Res* 72: 213
- Tjernström Ö 1973 Nystagmus inhibition as an effect of eye-closure *Acta Otolaryngol* (Stockh) 75: 408
- Torok, N 1973 Differential diagnosis of the caloric nystagmus. *Equilibrium Res* 3: 70

I Kato M.D

Department of Otolaryngology
School of Medicine
Yamagata University
Zao-Ida
990 Yamagata City
Japan

THE INFLUENCE OF PNEUMATIZATION OF MASTOID BONE ON CALORIC NYSTAGMUS RESPONSE

A Clinical Study and a Mathematical Model

W H Zangemeister and O Bock

From the Neurological University Clinic, Hamburg-Eppendorf, FRG

(Received August 8 1978)

Abstract Posing the problem whether and why the pneumatization of mastoid bone has any influence on caloric nystagmus, we examined 15 large or extensively (L.P.) and 15 poorly (P.P.) pneumatized subjects. Following water irrigation (44° and 30°C, 30 sec) we checked the parameters maximum SPV, max. frequency, latency duration and time of max. response by ENG recordings. Both groups differed significantly for all parameters except duration ($p < 0.001$). On comparing these findings with an earlier proposed model (Bock & Bromm, 1977) we could show good correspondence for the P.P. group by doubling the parameter 'thermal diffusivity of mastoid bone'. An even better correspondence could be found by doubling the parameter 'coefficient of temperature changes by perfusion'. The theoretical and practical implications and conclusions of our findings are discussed.

Slight differences of temperature pass quickly through the mastoid bone (Frenzel 1925, Dohleman 1925). An extensively developed pneumatization of mastoid bone could therefore act as a better heat insulation than a poor pneumatization. In view of this consideration we tried to answer two questions. (1) Is there a relationship between the pneumatization of the mastoid bone and the degree of caloric response? (2) Could we explain our results by using a mathematical model of caloric nystagmus?

METHODS

In cooperation with the E.N.T. Clinic of the University of Hamburg we examined 15 subjects with extensive or large pneumatization (L.P.) and 15 subjects with poor pneumatization (P.P.) on either one or both sides. None of

them had a history of vertigo or vestibular attacks. By using roentgenograms (position of Schueller) we were able to decide the degree of pneumatization of the mastoid bone. Following Diamant (1940) we evaluated a smaller area than 6 cm² in this projection as L.P. Every subject underwent a caloric test using 30 cm³ hot and cold water (44° and 30°C) for 30 sec. This test was performed in darkness with eyes closed while the subjects had to solve simple mathematical tasks to confirm a high level of vigilance. Time intervals between individual caloricizations were 20 min. Before and after each test we checked the calibration. Nystagmus measuring was performed by ENG recordings using an 8-channel EEG amplifier with paper writer (Fa. Schwarzer). The bandwidth of the whole system ranged between 0 and 50 Hz. The caloric response was calculated from the ENG recordings by checking five parameters: latency duration, time of maximum response, maximum slow phase velocity (SPV) and maximum frequency during the interval of culmination (15 seconds).

Clinical study

Table I and Fig. 1 summarize the main results. Highly significant differences ($p < 0.001$) between the two groups are to be seen. The maximum SPV in the P.P. group amounts to nearly twice the value of the L.P. group and the maximum frequency has a significantly higher level as well. The time of maximum

- Kato I, Kimura Y, Aoyagi M, Mizukoshi K & Kawasaki T 1977 Visual suppression of caloric nystagmus in normal individuals. *Acta Otolaryngol* (Stockh) 83: 245
- Kato I, Sato Y, Aoyagi M, Mizukoshi K, Watanabe Y & Ino H 1977 Four cases with polyphasic positional nystagmus. Oral presentation at the Extraordinary Meeting of VIth Barany Society, London
- Kato I, Kawasaki T, Aoyagi M & Sato Y Loss of visual suppression of caloric nystagmus in cats. *Acta Otolaryngol* (Stockh) (submitted)
- Kawasaki T, Kato I & Sato Y 1978 A possible pathway relevant to visual suppression of caloric nystagmus. Oral Presentation at the Japan Physiological Society, Niigata
- Maccario M, Backman J R. & Korein J 1972. Paradoxical caloric response in altered states of consciousness. *Neurology* (Minneapolis) 22: 781
- Mackawa K & Simpson J I 1973 Climbing fiber responses evoked in vestibulocerebellum of rabbit from visual system. *J Neurophysiol* 36: 649
- Mackawa K & Takeda T 1975 Mossy fiber responses evoked in the cerebellar flocculus of rabbits by stimulation of the optic pathway. *Brain Res* 98: 590
- Mizukoshi K, Nagaba, M., Ohno, Y, Ishikawa, I, Aoyagi M, Watanabe, Y, Kato I & Ino H. 1977 Neurotoxicological studies upon intoxication by organic mercury compounds. *ORL* 37: 74
- Mizukoshi K, Koike Y., Kato Y & Nakai, O 1971 Neurological approach to cerebelloposture eye syndrome. *Pract Otol* (Kyoto) 69: 665 (in Japanese)
- Takeda T & Mackawa, K. 1978. Personal communication
- Takemori S & Cohen B 1974 Loss of visual suppression of vestibular nystagmus after flocculus lesion. *Brain Res* 72: 213
- Tjernström O 1973 Nystagmus inhibition as a reflex of eye-closure. *Acta Otolaryngol* (Stockh) 75: 408
- Torok N 1973 Differential diagnosis of the caloric nystagmus. *Equilibrium Res* 3: 70

I Kato M.D

Department of Otolaryngology

School of Medicine

Yamagata University

Zao-Ida

990 Yamagata City

Japan

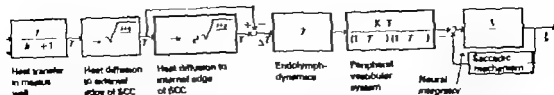

Fig. 2. Mathematical model of caloric nystagmus as proposed by Bock & Brown (1977).

Model parameters

Heat transfer coefficient $h=1$ sec (during irrigation) or ∞ sec (else).

Blood perfusion coefficient $f=0.008$ sec⁻¹.

Thermal diffusivity of vascularized part of petrous bone $=0.0016$ cm²/sec.

Thermal diffusivity of compact part of petrous bone $=0.014$ cm²/sec.

changes caused by blood perfusion' to $f'=0.004$ sec in addition to a changed thermal diffusivity $a=0.0034$ cm²/sec (curve 3).

DISCUSSION

Our clinical results show a highly significant difference between P-P and L-P ears. This difference is in respect to time course and intensity of the caloric response. All values for the L-P group agree closely with earlier findings by Henriksen (1956), Hamersma (1957), Pfaltz (1957), Jongkees (1953), Hinchcliffe (1967). We were able to calculate a similar result from experimental data given by Reker

Distance meatus-external SCC edge $=0.6$ cm.

Distance meatus-internal SCC edge $=1$ cm.

Vestibular system gain $K=8$.

SCC long time constant $T=8$ sec.

Time constant of mechanoneural transmission $T=100$ sec.

is the Laplace operator

(1977) in 3 subjects with P-P. According to this calculation there is a significant difference in the caloric response (see Table III) when stimulating with 10°C water. Although we could not find any other papers with quantified data, Frenzel (1925) wrote in his "Beiträge zur Theorie und Methodik der therapeutischen Vestibularerregung: daß die Ausbreitung des Temperaturgefalles auf dem Knochenwege und nicht via Trommelfell-Paukenluft erfolgt. Diese Knochenleitung hat eine luftumgebende Zirkumferenz und ist kompakt." In the same year Dohlman (1925) noted: "Hieraus wäre zu schließen, daß die Wärmeleitung von der Verteilung zwischen Knochen und lufthaltigen Räumen abhängig sein muß." Slight differences in temperature pass very quickly through the mas-

Table III. Maximum slow phase velocity (degrees per second) and standard deviations (in parentheses).

Calculated from U. Reker (1977) (Arch. Oto-Rhino-Laryng. 14: 247-256, Table I).

Temperatures (100 cm ³ 15 sec)	Pneumatization		s.d.
	Poor (n=7)	Extended or modern (n=22)	
30°C	14.2 (± 7.4)	13.8 (± 4.6)	s.
20°C	28.4 (± 15.3)	25.3 (± 8.9)	n.s.
10°C	47.6 (± 16.1)	31.2 (± 7.1)	p < 0.01

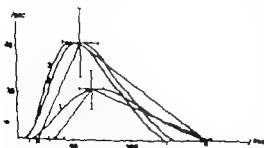

Fig. 3. Nystagmus slow phase velocity as predicted by the model: large or extensive (1), poor (2), $f=0.0040$ poor (3), $f=0.0034$ / $a=0.004$. Experimental values L-P (●) and P-P (■) including standard deviations.

Table I Caloric responses (mean values standard deviation in parentheses) in subjects with poor pneumatization ($n=15$) compared with subjects with large or extensive pneumatization ($n=15$)

	Poor	Large or extensive	
Slow phase velocity (degree/sec)	42.1 (± 14.8)	71.8 (± 8.7)	$p < 0.001$
Frequency (sec)	2.59 (± 0.90)	2.07 (± 0.06)	$p < 0.001$
Time of maximum response (sec)	57.0 (± 16.1)	66.1 (± 10.7)	$p < 0.001$
Latency (sec)	19.9 (± 9.2)	24.8 (± 6.5)	$p < 0.01$
Duration (sec)	146.8 (± 31.7)	141.8 (± 34.5)	$p < 0.05$

response and latency is significantly earlier for the P P group than for L P group. The whole caloric response lasts longer for the P P group ($p < 0.05$). On the whole the caloric response of the P P group appears to be both stronger and earlier.

As we can see from Table II there are similar results when comparing the caloric response in those 7 subjects with P P on one side only. These intra individual differences are highly significant ($p < 0.001$).

Mathematical model

As shown in Tables I and II these differences are presumed to be caused by the different thermal diffusivity of the mastoid bone in the two groups. To check this assumption we performed calculations using a mathematical model of caloric nystagmus. The model used here (Fig. 2) was analysed in detail in a previous paper (Bock & Bromm 1977). It con-

sists of a series of differential equations, describing the thermal properties of the mastoid bone and the vestibular reaction to the thermal gradient across the lateral semicircular canal. Model output is eye position according to the ENG signal derived from human subjects. Compared with the original data of Bock & Bromm (1977) parameter values (a specification for them is given in the caption to Fig. 2) were slightly altered to adapt the model to our present clinical results of clinically healthy subjects. Curve 1 in Fig. 3 shows nystagmus SPV as predicted by the model. To allow a better comparison with the clinical results, data from Table I are also plotted in Fig. 3. Curve 2 is obtained by changing the parameter thermal diffusivity from $a = 0.0016 \text{ cm}^2/\text{sec}$ to $a = 0.0040 \text{ cm}^2/\text{sec}$. Now there is a rather good correspondence with clinical results of P P ears. An even better match can be achieved by diminishing the parameter 'heat

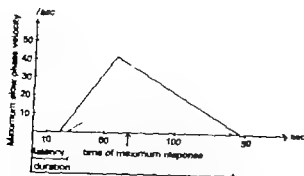

Fig. 1 Caloric response in subjects with poor (—) $n=15$ pneumatization and a large/extensive one (---) $n=15$ as calculated from Table I.

Table II Differences of caloric responses in 7 subjects with poor pneumatization on one side and large/extensive pneumatization on the other

	Mean value	Standard deviation	
Slow phase velocity (degree/sec)	17.4	± 11.2	$p < 0.001$
Frequency (sec)	1.25	± 0.47	$p < 0.001$
Time of maximum response (sec)	10.6	± 9.3	$p < 0.001$
Latency (sec)	9.6	± 5.1	$p < 0.001$
Duration (sec)	33.1	± 44.4	$p < 0.05$

wenn der Parameter "Wärmeleistung durch das Felsenbein" etwa verdoppelt wird. Eine noch bessere Anpassung ergibt sich, wenn der Koeffizient für durchblutungsbiologische Temperaturanänderungen verkleinert wird. Die theoretischen und praktischen Implikationen und Folgerungen dieser Ergebnisse werden diskutiert.

REFERENCES

- Bock, O. & Bronen, B. 1977 A mathematical model of caloric nystagmus. *Biol Cybernetics* 27: 27.
- Ducloux, M. 1940 Otus and pneumatization. *Acta Otolaryngol* (Stockh), Suppl. 41.
- Dobson, G. 1925 Physiologische und physiologische Studien zur Theorie des calorischen Nystagmus. *Acta Otolaryngol* (Stockh), Suppl. 5.
- Frenzel, H. 1925 Beiträge zur Theorie und Methodik der thermischen Vestibuläreizung. *Arch Ohr Nas Kehlkopf* 113: 233.
- Häusser, H. 1957 The Caloric Test. Sc D Thesis, Bergen.
- Henriksson, N. G. 1956 The speed of slow component and duration in caloric nystagmus. *Acta Otolaryngol* (Stockh), Suppl. 125.
- Hirschbühl, H. 1967 Normal values for caloric test using EOG. *J Laryngol Otol* 81: 221.
- Jongkees, L. B. W. 1953 Die normale kalorische Labyrinthreaktion. *Fortschr Hals-Nasen-Ohrenheilk* 172: 131.
- Mawer, R. 1953 Zur Physiologie der Schädelpneumatisation. *Acta Otolaryngol* (Stockh), Suppl. 163: 471.
- Pfütz, C. R. 1957 Die normale kalorische Labyrinthreaktion. *Arch Ohr Nas Kehlkopf* 172: 131.
- Raker, U. 1977 Caloric diagnosis, maximum stimulus and suppression of habituation effects. *Arch Otorhino-Laryngol* 214: 247.
- Dr W. H. Zangemeister
Neurologische Universitätsklinik
D-2000 Hamburg 20
Martiusstr. 52

toid bone. An extensively developed pneumatization of mastoid bone could therefore act as a better heat insulation as Maurer noted in 1953 that a caloric reaction could be released from an extensive or large pneumatized mastoid only by very strong stimulation and with very low intensity and long latency respectively rather than by thermal stimuli through the meatus acusticus externus.

From our clinical findings we could assume that the difference between the two groups could be caused by a differing thermal diffusivity of the mastoid bone. If this assumption were true the response of a mathematical model of caloric nystagmus would fit the caloric test results of the L P and P P ears as well. This should depend on the value of the parameter: heat diffusivity of mastoid bone while leaving all the other model parameters unchanged.

Theoretical predictions of caloric nystagmus are all within the ± 1 S D range of clinical values except for duration. There is a particularly good fit for slow phase velocity in the cumulation interval and time of maximum SPV which are more reliable parameters of caloric nystagmus.

Because the only change made in the model to predict curve 2 instead of curve 1 was to increase the value of α (thermal diffusivity of mastoid bone) by the factor 2.5 our results support the assumption that the different vestibular reaction in P P ears is caused by a greater thermal diffusivity α . We could not find any reliable measurements of α in bones having differing degrees of pneumatization. Nevertheless the above assumption of α change by a factor of 2.5 appears reasonable. Because α of air is about 1/20 the value of pure bone it can be assumed that heat transport takes place predominantly through the bone. In the cross-section of a temporal bone with poor pneumatization there is more bone and less air per area and consequently the heat can be transported more easily. In addition the length of the heat path curving along the walls of air cells is diminished as the air

cells are smaller thus improving the heat transport potential of the bone.

Furthermore our theoretical results suggest that blood Perfusion f might be reduced in ears with P P which can be explained by a reduction of the well perfused mucosa of the cells.

Summarizing our clinical and theoretical results respectively we would conclude that ears with poor pneumatization of the mastoid bone might have a better heat transmission to the horizontal semicircular canal than ears with an extensively developed pneumatization. As we can see from the mathematical model of caloric nystagmus this might be due not only to the degree of pneumatization but also to an altered vascularization.

When stimulating with a caloric test we find another response as usually formulated. A nystagmus of shorter latency stronger intensity and reaching the time of maximum intensity faster. Therefore we propose a careful examination of the pneumatization of the mastoid bone in ears with a very strong caloric response on both sides or a striking side difference in this test without a history of vestibular disorders.

ACKNOWLEDGMENTS

We are very grateful to Prof. W. Firing for his helpful advice and to Ms. Christine Stumpek for preparing tables and figures.

ZUSAMMENFASSUNG

Zur Frage, ob und wie sich der Pneumatisationsgrad des Felsenbeines auf die kalorische Nystagmusreaktion auswirkt, untersuchten wir 15 Probanden mit geringer Pneumatisation (P P) und 15 mit ausgedehnter (L P). Pneumatisation: Nach einer Wasserspülung (44° u. 30°C 30 sec) wurde die kalorische Antwort mit ENG aufgezeichnet und nach den Parametern Max. Geschwindigkeit der langsamen Phase, max. Kulminationsfrequenz, Latenz, Dauer, Zeitpunkt der max. Reaktion ausgewertet. Im statistischen Gruppenvergleich und in intradi-individuellen Vergleich der nur einseitig wenig pneumatisierten Probanden fanden sich außer für die Dauer hochsignifikante Unterschiede ($p < 0.001$). Vergleicht man diese Ergebnisse mit einem frühe entwickelten Modell des kalorischen Nystagmus (Bock & Bronn 1977) so ergibt sich eine gute Übereinstimmung für die P P-Gruppe.

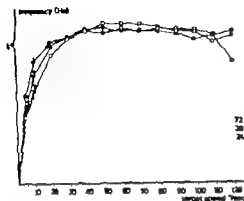

Fig. 1. The correlation between the frequency of the OKN and the target speed. The standard error of the mean is indicated. All 16°/sec (O—O) rotator with 72 targets, (●—●) rotator with 36 targets, (□—□) rotator with 24 targets.

only minor significance has been attached to the target frequency. Very often this is not stated in the text and it may even be impossible to calculate from the information given.

The aim of this paper is to emphasize the significance of the angular speed of the target and of the frequency of the targets for the regularity of the optokinetic response in normal human beings. A standard procedure of the optokinetic test for clinical purposes is proposed.

MATERIAL AND METHOD

The investigation was carried out on 6 healthy persons aged 18–39 years. The subjects had no history of neurological or vestibular disease including cerebral commotion. None of the subjects had abnormal spontaneous or positional nystagmus. All had normal vision with or without corrective lenses. No subject had taken any drugs or alcohol in the preceding 48 hours.

Clockwise and counter-clockwise horizontal OKN was elicited by a rotator which projected lightslits onto a semicircular screen covering 140 degrees of the circumference in the horizontal plane and 30 degrees in the vertical plane. Vertical OKN was not studied.

Three rotators with equally spaced lightslits were used. The number of slits were 24, 36 and 72 respectively. Each subject was investigated three times with each of the rotators. The target was presented in steps from 5, 10, 20, 30, 120 degrees/sec clockwise and counterclockwise, making a total of 1404 recordings of OKN.

Binocular eye deflections were recorded using an Elenammingograph under a.c. amplification with a time constant of 2.5 sec. Electrodes were attached lateral to both outer canthi and to the forehead above the bridge of the nose.

Calibration was performed with eye deflections of 10 degrees every 30 sec in order to counteract the alteration of the corneo-retinal potential difference as the nature of the test made it impossible to obtain total darkness.

The frequency and the eye velocity of the slow phase (EV) were calculated from a 10 second period of even response. If the demand for a period of even response could not be fulfilled the test was discarded. The EV was calculated by the method advocated by Jongkees.

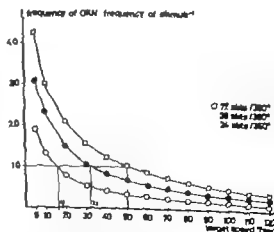

Fig. 2. The ratio between the frequency of the OKN and the frequency of the targets correlated to the target speeds. The ratio is 1/1 (synchronous response) at 16°/sec (rotator with 72 targets, O—O), 32°/sec (rotator with 36 targets, ●—●), and 50°/sec (rotator with 24 targets, □—□). The information in this figure gives the following general equation for synchronous response: $A/\sqrt{B} \times B = 3.23$, where A is the number of targets per 360 degrees, and B is the target speed.

THE SIGNIFICANCE OF THE TARGET FREQUENCY AND THE TARGET SPEED IN OPTOKINETIC NYSTAGMUS (OKN)

S Holm Jensen and E Petersen

From the ENT Department Kommunehospitalet Copenhagen Denmark

(Received May 16 1978)

Abstract The significance of the frequency of the stimuli (target frequency) and the angular velocity of the stimuli (target speed) on horizontal optokinetic nystagmus (OKN) was investigated in 6 normal human subjects using target frequencies from 1 Hz to 24 Hz and target speeds from 5°/sec to 170°/sec. Regularity and reproducibility of the OKN were obtained only in test conditions where each transit of targets was followed by an optokinetic response either as one beat or as a sequence of beats. This is called synchronous response and was found when the target frequency was below 3 Hz and the target speeds below 20-30°/sec depending on the actual frequency. At higher target frequencies and target speeds the eyes were unable to take up every target resulting in uneven responses (hyposynchronous response). Very low target frequencies and target speeds were likewise unsuitable due to drifting of the eyes from one target to another. A target frequency and a target speed close to the upper limit for synchronous response is advocated in clinical tests of OKN. 2 Hz and 20°/sec is proposed as a suitable combination of frequency and target speed.

nystagmus unfit for scientific or clinical purposes.

Since the classical works of Bárány (1909) and Cords (1926) several authors have stressed the fact that OKN is a reliable test to disclose lesions especially in the temporal lobe of the cerebrum but also in the cerebellum and the brain stem and that OKN should be included in the test battery of every thorough otoneurological examination. Nevertheless the test has never been standardized for clinical purposes although several suggestions have been made (Blomberg 1960 Suzuki & Komatsuzaki 1962 Mizukoshi et al 1977). Furthermore the literature is to some extent contradictory concerning optimum test conditions.

Optokinetic nystagmus (OKN) may be defined as involuntary rhythmic movements of the eyes caused by unidirectional motion of the visual field.

OKN is characterized by alternating slow and fast eye movements due to change in the fixation. OKN is thereby distinguishable from pendular nystagmus which in normal persons is characterized by sinusoidal eye movements as the fixation of the eyes is constant.

Attention is essential (ter Braak 1936) and OKN should never be tested while diverting the subject. In our opinion the best way to secure a lasting arousal has been to ask the subject to count the moving stripes or targets. Otherwise the subject tends to lose interest in the test situation which results in an uneven

The two variables of major significance to the regularity of the OKN are the target speed and the target frequency. The maximum angular velocity of a moving stimulus or target which may be accurately followed by the human eye is about 30°/sec. When the velocity of the target exceeds this value the eye movements lag behind and are frequently interspersed with saccadic movements which tend to reduce the constantly accumulating errors of positioning (Westheimer 1954). In optokinetic tests substantially faster target speeds involve large variations of the velocity in the slow phase (Miyoshi & Pfaltz 1974 Mizukoshi et al 1977). The maximum frequency at which the eye may fixate on every target of the optokinetic drum is 3-4 Hz in normal human subjects (Ino 1970). In the literature



TARGET SPEED 8 /sec
TARGET FREQUENCY 0.3 Hz

Fig. 4. Optokinetic response to slow moving targets. The w phases are interrupted by saccades in both directions as to poorly sustained fixation upon the targets. The horizontal response with preservation of fixation on any target is indicated by the dotted line.

The distribution of the coefficients of variation (CV) i.e. the ratios of the standard deviation to the mean value (s/x) is shown in Fig.

The CV is high at low speeds 10°/sec or less. For the faster speeds no systematic changes in the CV are noticeable. The reason for the high level at low speeds seems to be one of two possibilities: (1) at very slow speeds the eyes tend to drift from one target to another both in the direction of the movement and in the opposite direction thus breaking the uniformity of the nystagmus (Fig. 4) (2) One transit of a target before the eyes may result in a single nystagmic beat (primary beat), a larger nystagmic beat plus one or more small beats (secondary beats) or the nystagmus may be composed entirely of several small beats with no visible connection between the stimulus and the optokinetic response (secondary beats) (Fig. 5).

Eye velocity of the slow phase (EV)

The mean EV increased with the increased target speed from 5 /sec to 80-90°/sec (Fig. 6). A further rise in the target speed resulted in a slight decrease of the EV. The gain of the nystagmus i.e. the quotient $EV \times \text{target speed}^{-1}$ exceeds 100% for the lower speeds where the frequency of the OKN exceeds the frequency of the targets (hypersynchronous response). The gain of the OKN was 100% at about 30°/sec and less than 100% beyond this in the hypersynchronous area. This is in agreement with Westheimer's (1954) observations of the

gain of smooth pursuit movements of the human eye.

There was no systematic difference in the area of 100% gain between tests with the three different rotators. This indicates that the gain of the nystagmus is independent of the target frequency.

The variation coefficient of the EV indicated two levels (Fig. 3) (1) a low level for target speeds close to and below the area of synchronous response and (2) a high level for the target speeds in the hypsynchronous area which coincided with the occurrence of uneven responses which were discarded due to the demand for regularity.

DISCUSSION

Generally it is recommended to investigate OKN at that particular target speed which secures a maximum response judged by the EV, the frequency of the OKN or the sum of the amplitudes (Enoksson 1956; Bergmann et

Fig. 5. Three patterns of optokinetic response. Top row. The amplitudes are of equal height. Each nystagmic beat represents the transit of one target (primary beat). Middle row. The OKN is composed of larger beats (primary beats) and small beats which do not correspond to the transit of the targets (secondary beats). Bottom row. The OKN is almost entirely composed of small, secondary beats.

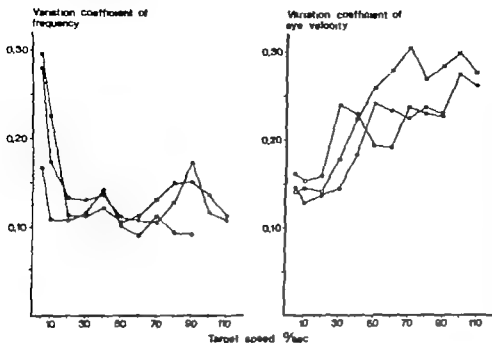

Fig. 3 The correlation between the target speed and the coefficient of variation for the frequency of the OKN (left) and the coefficient of variation for the eye velocity of the slow phase (right) (○—○) rotator with 77 targets, (●—●) rotator with 36 targets, (□—□) rotator with 4 targets

& Philipzoon (1964) without consideration of the time used by the fast phase. In fact this value is slightly less than the true eye velocity but the error is insignificant.

RESULTS

An analysis of the variances revealed no inter-subject differences. All 6 subjects were able to perform the required period of even optokinetic response up to a target speed of 30°/sec. However, with higher target speeds an increasing number of tests were discarded due to the demand for regularity and at 120°/sec only 5 of the 36 tests were accepted.

Frequency of the OKN

The frequency of the OKN increased with increasing target speed until a level of 3–3.4 Hz was reached at 40°/sec. Target speeds beyond 40°/sec did not influence the frequency of the OKN apart from a slight decline in response frequency at the faster speeds close to 120°/sec (Fig. 1). Before the maximum level of the response frequency was reached the mean frequency differed with the three different rotators. The mean frequency was highest in the case of the rotator with 72 lightslits and

smallest with the 24-slit rotator. The significance of this difference is indicated in the figure by the standard error of the mean \pm 10°/sec.

The initial rapid increase in frequency of the OKN followed by a steady level indicated that no direct correlation exists between the frequency of the OKN and the frequency of the targets.

The relationship between these two factors is shown in Fig. 2 where the ratio between the frequency of the OKN and the frequency of the targets is given as a function of the target speeds. At slower speeds the quotient is greater than 1. At target speeds of 50, 32 and 16°/sec for the three rotators with 24, 36 and 72 lightslits respectively the quotient is 1 and at faster target speeds the quotient is less than 1.

From the information given in Fig. 3 it is possible to compute the target frequency most liable to secure an optokinetic response with equal frequency of the eye movements and the targets, which may be called a synchronous response. Accordingly response frequencies which exceed the target frequency may be called hypersynchronous responses and the reverse hyposynchronous response.

if the targets should not exceed 30°/sec which is the upper limit for the eyes to follow a moving target with smooth eye movements. The minor importance of this factor is obvious from other investigations where satisfactory results have been obtained at a faster target speed. Mizukoshi et al (1977) reported good results with a target speed of 60°/sec and a target frequency of 2 Hz but lower speeds were not investigated.

The optokinetic response to a single target may be composed of one or several beats. Brucher's definition of synchronous response as an identity between the frequency of the targets and the frequency of the responses seems unsatisfactory. In our opinion synchronous response should be defined as optokinetic nystagmus when each transit of targets is followed by an optokinetic response either as one beat or as a sequence of beats. This would make Brucher's term 'hypersynchronous response' superfluous. OKN may then be divided into two types: synchronous when each target is fixed and hyposynchronous when the frequency of the targets is too high for the eyes to follow so that one or several of the targets go unnoticed. It is in this latter type of OKN that great variations occur which may even be regarded as pathological (false positives).

According to the revised definition of synchronous response a target frequency of 3 Hz is too high because it does not leave enough room for the occurrence of secondary beats. This is confirmed by the present experiment where an increasing number of tests were discarded with increasing target frequency above 2 Hz due to the demand for regularity. On the other hand the frequency should not be much lower than 2 Hz as low frequencies tend to produce variation in the frequency and the regularity of the eye movements as previously described (Fig. 4). Thus 2 Hz seems to be a safe limit for an even optokinetic test. Also it must be expected that only test conditions close to the upper limits of synchronous responses may prove suitable to disclose a

pathological optokinetic response. This problem will be discussed in a future publication.

CONCLUSION

(1) The frequency of the targets (stimuli) plays an important role for the regularity and reproductiveness of the optokinetic response.

(2) For clinical purposes the target frequency should not exceed the upper limit for synchronous response i.e. the eyes must be able to respond to each transit of targets.

(3) The upper limit for synchronous response is inversely proportional to the target frequency and the target speed.

ZUSAMMENFASSUNG

Die Bedeutung von der Frequenz und der Geschwindigkeit des optokinetischen Reizes der horizontalen OKN wird bei 6 gesunden Versuchspersonen untersucht mit Veränderungen der Reizfrequenz zwischen 1/3 Hz und 24 Hz und Veränderungen der Reizstärke von 5°/sec auf 120°/sec. Der OKN war nie regelmäßig und reproduzierbar zu beobachten wenn die Augen jeden Streifen der Dreizylinder fixierten könnten, was als synchrone Reaktion bezeichnet wurde. Eine synchrone Reaktion wurde gefunden entweder als eine einzelnes Nystagmuszucken oder als mehrere Zuckungen für jeden Streifen, wenn die Reizfrequenz unter 3 Hz war und die Reizstärke zwischen 20°/sec 30°/sec abhängig von der aktuellen Frequenz. Mit einer größeren Reizfrequenz und Reizstärke waren die Augen nicht in der Lage jeden Streifen zu fixieren und der OKN war unregelmäßig (hyposynchrone Reaktion). Sehr niedrige Reizfrequenzen und Reizstärken sind unvorteilhaft weil die Augen dann von einem Streifen zu dem anderen gleiten wollen. Eine Reizfrequenz und eine Reizstärke gleich unter der oberen Grenze der synchronen Reaktion sei in klinischen Untersuchungen von OKN zu empfehlen. 2 Hz und 20°/sec sei als eine günstige Kombination der Reizfrequenz und der Reizstärke vorzuschlagen.

REFERENCES

- Bárány R. 1920. Zur Klinik und Theorie des Ersten Nystagmus. *Acta Otolaryngol* (Stockh) 5: 260.
- Bergmann, F., Chabornitz, H., Getzmann, J. & Zieg, S. 1963. Optokinetic nystagmus and its interaction with central nystagmus. *J. Physiol* 168: 318.
- Bloomberg, L. H. 1960. The optokinetic fusion limit. *Acta Otolaryngol* (Stockh) 51: 455.
- ter Braak, J. W. G. 1976. Untersuchungen über optokinetischen Nystagmus. *Arch. Neerl. Physiol* 21: 309.
- Brucher S. 1964. *Laux oculogires frontales du sangle Arcois*, Bruxelles Maloine, Paris (Thesis).

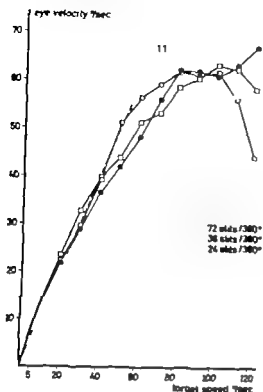

Fig. 6. The correlation between the eye velocity of the slow phase and the target speed.

al 1963 Honrubia et al 1968). The actual speed of the drum varies according to the equipment but is often between 60–90°/sec. Mizukoshi et al (1977) in their acceleration test estimated the 60°/sec to be superior to the 90°/sec due to wider ranges in the normal response at the faster speed. Several authors have observed large variations in the normal response at fast target speeds (Miyoshi & Pfaltz 1974) but even so the optokinetic fusion limit, i.e. the upper limit for a continuous optokinetic response, has been proposed as a measure of optokinetic normality (Blomberg 1960). On the other hand Honrubia et al (1968) have warned against too low target speeds due to large ranges of the frequency and of the amplitudes similar to the findings in this study. However target speeds as low as 3°/sec have been used without any apparent problems (Coats 1968). Other authors have recommended the use of several different target speeds (as many as three) and have suggested the presence of a pathological response if asymmetry is obvious with one or

more of these (Coats 1968, Enoksson 1968). One of the reasons for the discrepancies is the advocated target speed may be the difference of the target frequency. This factor is to some extent overlooked in the discussion of the optimum conditions for the OKN. Miyoshi & Pfaltz (1973) claimed that the EV decreased in accordance with the increase in the frequency of stimuli (targets) while the frequency of the OKN increased with an increasing number of targets up to a value of 1°/360 degrees. Other authors have found little or no influence on the frequency of the OKN of a change in the frequency of the target (Mackensen 1954, Enoksson 1956, Honrubia et al 1967).

Brucher (1964) working with monkeys, was the first to stress the changing ratio between stimulus frequency and response frequency and introduced the terms hypersynchronous, synchronous and hyposynchronous response. Smith & Bridgman (1943) measured the efficiency of "optic nystagmus" in the guinea pig by an index based on the number of fixations passing a point in the visual field during each response; the nystagmus index. In all of their tests however the indices were greater than 1 and the responses were in what Brucher referred to as the hyposynchronous area. Honrubia et al (1967) in the cat and Komatsu et al (1969) in the monkey observed an excess of response frequency at low target speeds but stressed the fact that the frequency of the OKN was more dependent on the velocity of the optokinetic drum than on the number of stripes.

Our findings indicate that test conditions which secure a synchronous response are superior to tests where the maximum strength of optokinetics is elicited. The two important conditions are (1) the eyes must be able to take up every target and (2) the eyes must be able to cope with the speed of the targets. The last factor is less important than the first. The frequency of the targets should not exceed approximately 3 Hz since this is the upper limit of fixation on all targets. Also, the speed

VESTIBULAR UNITARY RESPONSES TO VISUAL STIMULATION IN THE RABBIT

T Kubo T Matsunaga and M Igarashi

From the Department of Otorhinolaryngology and Communicative Sciences
Baylor College of Medicine Houston Texas USA

(Received July 17 1978)

Abstract Vestibular nucleus (VN) neurons, identified by table rotation about the vertical axis, were tested for response to moving visual field, and to electric stimulation of the optic chiasm (OX) and superior colliculus. Incremental responses during the rotations were induced by visual stimulus in cerebellectomized animals. Stimulation applied to the OX was ineffective during positive response in these neurons as well as any other unit. Thus, specific visual pathway to VN is located inside the brainstem and cerebellar nodules. Effects of repetitive stimulations (60 Hz) to OX were more pronounced in the cerebellectomized than in the intact animal. Cerebellar inhibitory role on visual-vestibular linkage was suggested.

Integration of visual and vestibular inputs is important to maintain proper coordination of the eye head and body movements. Vestibular nuclei (VN) are considered to be one of the visual-vestibular integrative centers, as both lesion placement in vestibular nuclei and labyrinthectomy decrease the slow eye speed of optokinetic nystagmus and mutate the optokinetic after nystagmus (Henn et al. 1973 Uemura & Cohen 1973 Newlin 1976 Zee et al. 1976).

It has been established recently by means of microelectrode technique that VN neurons both respond to rotatory stimulation also respond to optokinetic stimulation in the goldfish (Allum et al. 1976) rabbit (Diehlmann & Randt 1972) and rhesus monkey (Waespe & Henn, 1977). However, little is known about the linkage from the visual system to the VN and related synaptic events.

The experiment reported here attempted to demonstrate how VN neurons, some of which

have been influenced by moving visual field stimulation, respond to optic nerve and superior colliculus stimulations.

METHODS

Twelve albino rabbits, 8 intact and 4 cerebellectomized, were used in this experiment. These were anesthetized with urethane (1.2 g/kg, i.p.). The trachea and femoral vein were cannulated and immobilized with gallamine triethiodide (8-10 mg/kg, i.v.) and the animals were maintained on artificial respiration.

The animal's head was fixed on a stereotaxic frame. The incision was such that the bregma was 1.5 mm above the level of lambda (Sawyer et al. 1954). Thus, the vertical canals as well as the horizontal canals could be stimulated by table rotation about the vertical axis (i.e. sinusoidal rotation controlled by a d.c. motor). The table was rotated in an earth-fixed white screen with vertical black stripes either in the dark or in the light. Thus the rotation in the dark resulted in pure vestibular stimulation and that in the light resulted in visual and vestibular stimulation combined.

Bipolar steel electrodes were inserted into the optic chiasm (OX) and superior colliculus (SCl and SCc) ipsi- and contralateral to the recording site (SCl and SCc). Final electrode tip position was assessed by using the mass responses to a

Department of Otorhinolaryngology, Osaka University Medical School, Osaka 553, Japan.

- Coats A C 1968 Central and peripheral optokinetic asymmetry *Ann Otol* 77 938
- Cords, R. 1926. Optisch-motorisches Feld und optisch-motorisches Bahn *Arch Ophthalmol* 117 58
- Enoksson P 1956 Optokinetic lesions in brain lesions *Acta Ophthalmol* 34 163
- Honrubia V Scott B & Ward P 1967 Experimental studies on optokinetic nystagmus I Normal cats *Acta Otolaryngol* (Stockh) 64 388
- Honrubia, V Downey W L Mitchell D P & Ward P H 1968 Experimental studies on optokinetic nystagmus II Normal Humans *Acta Otolaryngol* (Stockh) 65 441
- Ino H 1970 Optokinetic nystagmus in *Vestibular Function on Earth and Space* (ed J Stahle) Pergamon Press Oxford New York
- Jongkees L B W & Philipzoon A J 1964 Electro-nystagmography *Acta Otolaryngol* (Stockh) Suppl 189
- Komatsuzaki A Harris H E & Alpert J & Cohen E 1969 Horizontal nystagmus of rhesus monkeys *Acta Otolaryngol* (Stockh) 67 535
- Mackensen G 1954 Investigations of the physiology of the optokinetic hystagmus *Graefes Arch Ophthal* 155 284
- Miyoshi T & Pfaltz, C. R. 1973 Upon the correlation between the optokinetic stimulus and the induced nystagmus. *ORL* 35 52.
- Miyoshi T & Pfaltz, C. R. 1974 Studies on the correlation between optokinetic stimulus and induced nystagmus *ORL* 36 65
- Mizukoshi K Fabian ■ & Stahle J 1977 Optokinetic test comprising both acceleration and constant velocity stimulation (ACV-OKN test). *Acta Otolaryngol* (Stockh) 84 155
- Smith K. H & Bridgman M 1943 The normal mechanisms of movement vision and optic nystagmus *Psychol* 33 165
- Suzuki J I & Komatsuzaki A 1966 Clinical applications of optokinetic nystagmus *Acta Otolaryngol* (Stockh) 54 49
- Westheimer G 1954 Eye movements response to a horizontally moving visual stimulus. *Arch Ophthalmol* 52 9

S Holm-Jensen
ENT Department
Hvidovre Hospital
DK 2650 Hvidovre
Denmark

VESTIBULAR UNITARY RESPONSES TO VISUAL STIMULATION IN THE RABBIT

T Kubo T Matsumaga¹ and M Igarashi

From the Department of Otorhinolaryngology and Communicative Sciences
Baylor College of Medicine Houston Texas USA

(Received July 17 1978)

Unitary Vestibular nucleus (VN) neurons, identified by sinusoidal rotation about the vertical axis, were tested for their response to moving visual field, and to electric stimulation on the optic chiasm (OX) and superior colliculus (SC). Incremental responses during the rotation were inhibited by visual stimulation in cerebellectomized animals. Single-pulse stimulation applied to the OX was ineffective producing positive response in these neurons as well as in any other unit. Thus, such a visual pathway to VN must be located outside the brainstem and contains synapses. Effects of repetitive stimulation (60 Hz) on OX and SC were more predominant in the cerebellectomized animal than in the intact animal. Cerebellar inhibitory control on visual-vestibular linkage was suggested.

The integration of visual and vestibular inputs is most important to maintain proper coordination of the eye head and body movements. The vestibular nuclei (VN) are considered to be one of the visual-vestibular integrative centers as both lesion placement in vestibular nuclei and labyrinthectomy decrease the slow phase eye speed of optokinetic nystagmus and eliminate the optokinetic after-nystagmus (Cohen et al 1973 Uemura & Cohen 1973 Collewijn 1976 Zee et al 1976).

It has been established recently by means of microelectrode technique that VN neurons which respond to rotatory stimulation also respond to optokinetic stimulation in the goldfish (Allum et al 1976) rabbit (Dachyans & Brandt 1972) and rhesus monkey (Waespe & Henn 1977). However little is known about the linkage from the visual system to the VN and related synaptic events.

The experiment reported here attempted to
some of which

have been influenced by moving visual field stimulation, respond to optic nerve and superior colliculus stimulations.

METHODS

Twelve albino rabbits 8 intact and 4 cerebellectomized were used in this experiment. These were anesthetized with urethane (1.2 g/kg, i.p.). The trachea and femoral vein were cannulated and immobilized with gelatin methiodide (8-10 mg/kg i.v.) and the animals were maintained on artificial respiration.

The animal's head was fixed on a stereotaxic frame. The inclination was such that the bregma was 1.5 mm above the level of lambda (Sawyer et al. 1954). Thus the vertical canals as well as the horizontal canals could be stimulated by table rotation about the vertical axis (i.e. sinusoidal rotation controlled by a d.c. motor). The table was rotated in an earth-fixed white screen with vertical black stripes either in the dark or in the light. Thus the rotation in the dark resulted in pure vestibular stimulation and that in the light resulted in visual and vestibular stimulation combined.

Bipolar steel electrodes were inserted into the optic chiasm (OX) and superior colliculus (SC) and contralateral to the recording site (SCi and SCc). Final electrode tip position was assessed by using the mass responses to a

STIMULATING SITES

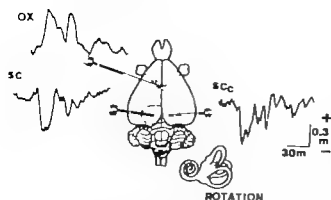

Fig 1 The figure shows stimulus sites in the visual system and optically evoked responses recorded in these areas. The electrode tip on OX was usually fixed about 1 mm above the skull base, thus ensuring the amplitude of evoked response was large enough. The electrode tip position in SC was about 5–3.5 mm caudal to the rostral edge of SC 1–2 mm lateral to the midline and 2.5–3.5 mm deep from the surface of SC. Recording was done from left VN.

flash of light (Fig 1). Electrical pulses of 0.05 msec and varying intensity were applied repetitively at a rate of 50–70 Hz for 5–10 sec.

Vestibular neuronal activity was extracellularly recorded by a glass microelectrode filled with lithium carmine or 3 M KCl. Representative recording sites were labeled by dye deposition (Mitarai, 1960). Unitary activity was displayed on an oscilloscope using a conventional circuit. Discharge frequency was recorded on oscillographic paper through the pulse discriminator and F/V converter.

At the end of the experiment each brain was perfused with 10% formalin saline and embedded in paraffin. Recording sites were verified on 30 μ m serial coronal sections stained with cresyl violet.

RESULT

A total of 71 VN neurons responding to rotational stimulation were tested by OX stimulation. These were mostly located in medial VN (65 units) and others were in superior VN (3 units) and in lateral VN (3 units). Fig 2A shows the discharge frequency of a type II VN

neuron which is excited by contralateral rotation and inhibited by ipsilateral rotation (Duensing & Schaefer, 1958) of a cerebellar ablated animal during rotation in the dark and in light. The excitatory responses to rotation by vestibular stimulation (clockwise rotation) are partly inhibited by the presence of visual signal. Such differences in response were found in 7 out of 22 units in cerebellar ablated animals; however, 7 neurons (including 2 positive units) were found by histological examination to be located in the abducens nucleus and per VI nucleus.

Fig 2B shows the firing rate of the neuron shown in Fig 2A during repetitive stimulation of OX ipsi- and contralateral SC. A weak intensity stimulus of OX inhibits the discharge (a); in contrast, a strong stimulus induces facilitation and nystagmus bursts (b). On visual inspection, we ascertained that these bursts coincided with left-beating ocular nystagmus. Ipsi- and contralateral SC stimulations cause similar facilitatory responses (c and d).

Effects of repetitive stimulation of OX upon vestibular unitary activity are summarized in Table I. As the response sensitivity of each unit was variable, each column included a wide range of changes in discharge frequency. Inhibition of the firing was generally converted into facilitation when stimulus intensity was increased (Fig 2B, a and b). As a result, there were few units showing an inhibitory response. The intact animal group contains more "no response changes" than did the cerebellar ablated group. Such a difference in responsiveness between the intact and cerebellar ablated animal groups was significant (χ^2 test, $p < 0.01$). Between type I and II neuron groups, the frequency ratios of negative and positive responses did not differ significantly (not shown in Table).

In 32 neurons, the responsiveness to OX, SCi and SCc stimulations could be examined successively (Table II). Seven units did not respond to stimulation of three different sites, while 15 units exhibited a uniform response

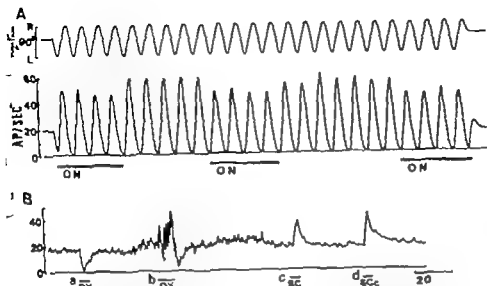

Fig. 2. Discharge rate of type-II neurons. The neuron was located in the lateral border of left nodal VN. Its firing increased during clockwise rotation and decreased during counterclockwise. Straight lines (marked with OX) under the discharge curve in (A) indicate the presence of light. Note that incremental responses with the light OX are consistently smaller than those in the dark. (B) Dis-

charge rate of same neuron shown in (A). () OX is repetitively stimulated at 60 Hz by small electric current (2 V) and in (b) by larger current (9 V). Discharge is inhibited in () and increased in (b). Lines () and (d) indicate repetitive stimulations applied on ipsi- and contralateral SC, respectively. Smaller excitatory responses are shown.

(i.e. either facilitation or inhibition). Varying combinations of responses were observed in the remaining 10 units.

DISCUSSION

Repetitive stimulation applied to OX or SC occasionally induced ocular nystagmus when the effect of the drug (gallamine triethiodide, a neuromuscular transmission inhibitor) waned.

In these cases some VN unit activity was found to be coincidental with the ocular movement. This result is consistent with observations in squirrel monkeys which showed that vestibular neuronal excitation is maintained as long as the ocular nystagmus continues (Waespe & Henn 1977a, 1977b).

Recordings from the VN of several species (Diehgans & Brandt 1972; Allum et al. 1976; Waespe & Henn 1977) indicated some nonlinearities between optokinetic stimulus and vestibular response such as considerable time lag and saturation effect. It is noted in these

Table I. The numbers and percentages of VN neurons examined by repetitive stimulation on OX.

	No response	Facilitation	Inhibition	Total
Lateral	77	11	4	92
	84.3%	12.1%	4.3%	100%
Cerebellar	6	19	4	29
neurons	20.7%	65.5%	13.8%	100%

Table II. Response characteristics of VN neurons to OX, SCi and SCc stimulations.

Number of unit	No response	Facilitation	Inhibition	Others
37	7	13	3	14

reports that there was a less direct connection between the visual system and the VN than between the vestibular labyrinth and the VN.

Since the effects of repetitive stimulations on SC were usually no stronger than that of OX stimulation it is unlikely that the SC lies in the midway of the path from the optic nerve to the VN. Hobbelen & Collewyn (1971) and Collewyn (1975) also suggested that the pretectal nucleus is a more likely relay station for optokinetic signals to the oculomotor nuclei than the superior colliculus. It was shown by Maekawa & Simpson (1973) that visual impulses through the accessory optic tract and pretectum were transmitted to the cerebellar flocculus via the inferior olive. Therefore this pretecto-olivo-cerebellar pathway has been considered to be one of the responsible visual paths transmitting optokinetic signals to the VN (Allum et al. 1976; Waespe & Henn 1977). It is obvious in this experiment however that visual signals influence VN unit activity even in the absence of cerebellum. Therefore it may be postulated that another visual pathway to the VN exists inside the brainstem. Since in our previous paper (Kubo et al. 1978) the pontine reticular neurons were described as responding to single shock stimulation of OX with relatively short latency such visual cells in the brainstem may transmit optokinetic information to the VN. Present results VN neurons do not respond to single shock stimulus applied to OX but do respond to repetitive stimulation thus indicating multisynaptic connections between the visual and vestibular systems.

The cerebellum is considered to play a role in modifying visual-vestibular interaction. In cerebellectomized animals unitary discharges during rotation were influenced by the presence of a visual stimulus whereas no positive unit was found in the intact animals (19 units were examined). The response of the VN unit to OX stimulation was no more frequently observed in the intact animal than in the cerebellectomized. These differences may reflect

the cerebellar inhibitory control of the vestibular system (Highstein 1973; Robinson 1976). However since alertness of the animal is a very important factor when inducing optokinetic response in the VN (Waespe & Henn 1977a) and the number of units is limited, the present experimental findings do not necessarily indicate complete obliteration of the visual signal by the cerebellum in the intact animal.

ADDENDUM

After this paper was accepted the report that demonstrated positive effect of optokinetic stimulation on vestibular nucleus neurons of cerebellectomized cats was published (Keller E. L. & Precht W. 1978). Persistence of visual response in vestibular nucleus neurons of cerebellectomized cat. *Exp Brain Res* 32, 591.

ACKNOWLEDGEMENTS

The authors express their appreciation to Mrs E. Marley, Miss I. Lanig and Mrs June Brown for their technical assistance.

The present study was partly supported by NINCDS grant NS-10940 and NS-7237.

ZUSAMMENFASSUNG

Vestibuläre Nukleus-Neurone (VN) die sich durch eine höhlenförmige Rotation um die vertikale Axis kennzeichnen wurden auf ihre Reaktion zu einem in Bewegung stehenden Sichtfeld und zu einer elektrischen Aortgang auf die Sehnervenkreuzung (OX) und Super-Colliculus (SC) geprüft. Die zunehmenden Reaktionen während der Rotation wurden durch eine visuelle Reizung in zerebellierten Tieren gehemmt. Eine einzelne Pulsanreizung auf die OX war ohne Wirkung, eine positive Reaktion in diesen Neuronen hervorzurufen. Desgleichen auch in allen anderen Einheiten. Infolgedessen muß sich eine Sehnervbahn zu den VN im Inneren des Hirnstammes gelegen sein und viele Nervenübergangsstellen haben. Die Resultate von wiederholten Anreizungen (60 Hz) auf die OX und SC waren mehr überwiegend in den zerebellierten Tieren als in normalen Tieren. Eine zerebellarhemmende Kontrolle auf die visuelle vestibuläre Verbindung wurde vorgeschlagen.

REFERENCES

- Allum J. H. J., Graf W., Diebhaus J. & Schmidt C. L. 1976 Visual-vestibular interactions in the vestibular nuclei of the goldfish. *Exp Brain Res* 26, 463.

- Cohen, B. Uemura, T. & Takemori S. 1973 Effects of labyrinthectomy on optokinetic nystagmus and optokinetic after-nystagmus. *Equilibrium Res* 3: 88.
- Colewijn, H. 1975 Direction selective units in the rabbit's nucleus of the optic tract. *Brain Res* 100: 489.
- 1976. Impairment of optokinetic (after-) nystagmus by labyrinthectomy in the rabbit. *Exp Neurol* 52: 146.
- Dichgans, J. & Brandt, Th. 1972. Visual-vestibular interaction and motion perception. *Abh Ophthal* (Basel) 42: 327.
- Düsing, F. & Schaefer, K. 1958. Die Aktivität einzelner Neurone im Bereich der Vestibulariskerne bei Horizontalbeschleunigungen unter besonderer Berücksichtigung des vestibulären Nystagmus. *Arch Psychiatr Neurol* 199: 345.
- Highstein, S. M. 1973 Synaptic linkage in the vestibulo-ocular and cerebello-vestibular pathways to the Vth nucleus in the rabbit. *Exp Brain Res* 17: 301.
- Hobbeles, J. F. & Collewijn, H. 1971 Effect of cerebro-cortical and collicular ablations upon the optokinetic reactions in the rabbit. *Docum Ophthal* (Dordr. Haag) 30: 227.
- Kubo, T. Matsunaga, T. & Hayashi, Y. 1978. Convergence of visual and vestibular inputs on postula reticular formation of the rabbit. *Brain Res* 147: 177.
- Martinez, K. & Sampson, J. I. 1973 Climbing fiber responses evoked in the vestibulo-cerebellum of rabbit from visual system. *J Neurophysiol* 36: 649.
- Mittas, G. 1960 Determination of ultramicroelectrode tip position in the retina in relation to S potential. *J Gen Physiol* 43: 95.
- Robinson, D. A. 1976 Adaptive gain control of vestibulo-ocular reflex by the cerebellum. *J Neurophysiol* 39: 954.
- Sawyer, C. H. Everett, J. W. & Green, J. D. 1954 The rabbit diencephalon in stereotaxic coordinates. *J Comp Neurol* 101: 801.
- Uemura, T. & Cohen, B. 1973 Effects of vestibular nucleus lesions on vestibulo-ocular reflexes and posture in monkeys. *Acta Otolaryngol* (Stockh) Suppl 315: 1.
- Waespe, W. & Henn, V. 1977 Neuronal activity in the vestibular nuclei of the alert monkey during vestibular and optokinetic stimulation. *Exp Brain Res* 27: 523.
- 1977b Vestibular nucleus activity during optokinetic after-nystagmus (OKAN) in the alert monkey. *Exp Brain Res* 59: 323.
- Zee, D. S., Yee, R. D. & Robinson, D. A. 1976 Optokinetic responses in labyrinthine-defective human beings. *Brain Res* 115: 423.

Takashi Kubo M.D

Department of Otorhinolaryngology and
Communication Sciences
Baylor College of Medicine
Houston, Texas 77030
USA

reports that there was a less direct connection between the visual system and the VN than between the vestibular labyrinth and the VN.

Since the effects of repetitive stimulations on SC were usually no stronger than that of OX stimulation it is unlikely that the SC lies in the midway of the path from the optic nerve to the VN. Hobbelen & Collewyn (1971) and Collewyn (1975) also suggested that the pretectal nucleus is a more likely relay station for optokinetic signals to the oculomotor nuclei than the superior colliculus. It was shown by Maekawa & Simpson (1973) that visual impulses through the accessory optic tract and pretectum were transmitted to the cerebellar flocculus via the inferior olive. Therefore this pretecto-olivo-cerebellar pathway has been considered to be one of the responsible visual paths transmitting optokinetic signals to the VN (Allum et al. 1976; Waespe & Henn 1977). It is obvious in this experiment however that visual signals influence VN unit activity even in the absence of cerebellum. Therefore it may be postulated that another visual pathway to the VN exists inside the brainstem. Since in our previous paper (Kubo et al. 1978) the pontine reticular neurons were described as responding to single shock stimulation of OX with relatively short latency such visual cells in the brainstem may transmit optokinetic information to the VN. Present results VN neurons do not respond to single shock stimulus applied to OX but do respond to repetitive stimulation thus indicating multisynaptic connections between the visual and vestibular systems.

The cerebellum is considered to play a role in modifying visual-vestibular interaction. In cerebellectomized animals unitary discharges during rotation were influenced by the presence of a visual stimulus whereas no positive unit was found in the intact animals (19 units were examined). The response of the VN unit to OX stimulation was no more frequently observed in the intact animal than in the cerebellectomized. These differences may reflect

the cerebellar inhibitory control of the vestibular system (Highstein 1973; Robinson 1976). However since alertness of the animal is a very important factor when inducing optokinetic response in the VN (Waespe & Henn 1977a) and the number of units is limited the present experimental findings do not necessarily indicate complete obliteration of the visual signal by the cerebellum in the intact animal.

ADDENDUM

After this paper was accepted the report that demonstrated positive effect of optokinetic stimulation on vestibular nucleus neurons of cerebellectomized cats was published (Keller E. L. & Precht W. 1978). Persistence of visual response in vestibular nucleus neurons of cerebellectomized cat. *Exp Brain Res* 32: 591.

ACKNOWLEDGEMENTS

The authors express their appreciation to Mrs E. Markey, Miss I. Lang and Mrs June Brown for their technical assistance.

The present study was partly supported by NINDS grant NS-10940 and NS-7237.

ZUSAMMENFASSUNG

Vestibuläre Nukleus-Neurone (VN) die sich durch eine hohlenförmige Rotation um die vertikale Achse kennzeichnen wurden auf ihre Reaktion zu einem in Bewegung stehenden Sichtfeld und zu einer elektrischen Anregung auf die Schnervenkreuzung (OX) und Super-Colliculus (SC) geprüft. Die zunehmenden Reaktionen während der Rotation wurden durch eine visuelle Reizung in cerebellectomisierten Tieren gehemmt. Eine einzelne Pulsanregung auf die OX war ohne Wirkung, eine positive Reaktion in diesen Neuronen hervorgerufen. Dagegen auch in allen anderen Einheiten. Infolgedessen muß sich die Schnervenbahn zu den VN an weiteren des Hirnstammes gelegen sein und viele Nervenübergangsstellen haben. Die Resultate von wiederholten Anregungen (60 Hz) auf die OX und SC war mehr überwiegend in den cerebellectomisierten Tieren als in normalen Tieren. Eine cerebelläre hemmende Kontrolle auf die visuelle-vestibuläre Vertikaldung wurde vorgeschlagen.

REFERENCES

- Allum, J. H. J., Graf W., Dichgans, J. & Schmidt C. L. 1976 Visual-vestibular interaction in the vestibular nuclei of the goldfish. *Exp Brain Res* 26: 463.

Table 1 Influence of myringotomy on recovery from acute otitis media

	Recovered (%)	
	Myringotomy (N=68)	No myringotomy (N=90)
Follow-up After 2 weeks	71	42 $P<0.001$
After 4 weeks	90	71 $P<0.01$

cotton swab attached to a metallic thread. Myringotomy was not performed on the next 90 children. Specimens for bacterial culture from these children were taken from the nasopharynx as in the previous group. These children received pain-relieving ear drops (Chlorprin c anaesthetic®) which the parents had permission to apply temporarily while the child complained of earache. In addition the parents were advised to come again to the Ear Department if the child's earache did not subside or if fever persisted.

All the children received 80 000–100 000 IU/kg/4 hrs of V penicillin p.o. divided into three doses for a 10-day period.

In both groups the follow-up examinations were performed by the same doctor who had performed the initial clinical examination. The first follow-up examination was performed 14 days and the second 28 days from the occurrence of the initial infection. The middle ear infection was regarded as having been cured/not cured on the basis of the same criteria upon which the initial diagnosis had been made. Myringotomy was not performed at the first follow-up examination even though the infection persisted if it had not initially been performed. In the group that had initially been treated with myringotomy, remyngotomy was performed if necessary at both follow-up exams. In the group in which myringotomy had not been performed initially, myringotomy was performed only at second follow-up exam if necessary.

If the middle-ear infection persisted at the time of the first follow-up examination the

children received p.n. amoxicillin 20 mg/kg/4 hours divided into three doses for a 10-day period.

Bacterial culture specimens were taken in conjunction with both follow-up exams, both from the middle ear and from the nasopharynx as at the initial examination. All specimens were cultured immediately onto plates.

RESULTS

Of the children treated initially with myringotomy 71% (48/68) were cured at the time of the first follow-up and 90% were cured at the second follow-up. Of the children treated initially without myringotomy 42% (38/90) were cured at the time of the first follow-up and 71% (64/90) at the time of second follow-up (Table 1). Myringotomy had to be performed on 5 of the children from the latter group before the first follow-up due to either persisting fever or ear pain. In addition myringotomy had to be performed on one child from the same group between the two follow-ups even though he had been judged as having been cured at the time of the first follow-up.

Amoxicillin had to be given to 29% (70/68) of the myringotomy patients at the first follow-up and to 49% (44/90) of the patients in the no-myringotomy group.

At the second follow-up myringotomy had to be performed on 10% (7/68) of the patients initially treated with myringotomy and on 22% (20/90) of those initially treated without myringotomy.

81% (25/31) of the "severe" middle-ear infections had been cured at the time of the second follow-up exam in the myringotomy group and correspondingly 57% (70/35) in the group treated without myringotomy.

If the patient had not previously had any middle-ear infections the cure rate was 100% (16/16) in the myringotomy group compared to 87% (26/30) in the group treated without myringotomy. If the children had previously had 1–2 middle-ear infections the corresponding figures were 100% (20/20) in the myringo-

MYRINGOTOMY IN THE TREATMENT OF ACUTE OTITIS MEDIA
IN CHILDRENH Puhakka E Virolainen E Aantaa P Tuohimaa
J Eskola and O Ruuskanen*From the Departments of Otolaryngology and Pediatrics Turku University Central Hospital
and the Department of Medical Microbiology University of Turku Turku Finland*

(Received June 30 1978)

Abstract The treatment of acute otitis media was studied in 158 children. All children (mean age 4 years) received penicillin orally 80 000-100 000 IU per day for 10 days. Myringotomy was performed on 68 children at the time of the diagnosis. The other 90 children were treated with penicillin and ear drops. The bacteriological findings from the nasopharynx at the time of diagnosis were equivalent in both groups. After weeks 42% of the children without myringotomy and 71% of the children with myringotomy were cured. The children who were not cured were treated with amoxicillin for 10 days. Four weeks after diagnosis 71% and 90% of the children respectively were cured. The differences between the two groups are significant. The observations indicate that myringotomy clearly accelerates the recovery from acute otitis media.

Acute otitis media is a common complication of febrile colds in small children. The correct diagnosis is more difficult to make than is commonly realized. Ear pain may be absent in more than 75% of cases (Bluestone & Shurn 1974). The treatment of otitis media today consists according to present practice of antibiotics and myringotomy (Palva & Karma 1973). The necessity of myringotomy however has been debated. Failure to perform myringotomy is claimed by some to increase the risk of developing secretory otitis media. On the other hand otitis media has been shown to be cured with the use of antibiotics alone (Roddey et al 1966; Herberts et al 1971; Bergholtz & Rudberg 1972; Lorentzen & Haugsten 1977). In this study the effect of myringotomy on the recovery from acute otitis media in children has been examined.

PATIENTS AND METHODS

The material for this study consisted of 158 children who had come during calling hours to the Ear Department of Turku University Central Hospital (TYKS) because of ear pain or suspected acute otitis media. The majority of the children were below school age; the youngest was 6 months and the oldest 15 years. The average age was 4 years. 88 of the patients were girls and 70 were boys.

The parents were questioned as to the number of previous middle-ear infections and their treatment. Prerequisites for inclusion in the study were that antibiotic therapy had not previously been instituted for the present infection and that the child was not allergic to penicillin.

The diagnosis of acute otitis media was made on the basis of the redness, bulging and mobility of the tympanic membrane. These findings were subjectively graded on a scale of 0, 1 and 2. 0 signified normal and 2 a clearly pathologic finding. When all three parameters were graded as 2 the infection was regarded as being "severe".

The patients were divided for the study into two groups: Myringotomy and complete removal of the inflammatory secretions by suction were performed on the first 68 children. Specimens for bacterial culture were taken from both the middle-ear secretions and transnasally from the nasopharynx with a charcoal

secretions in the middle-ear cavity. Such authors would like to limit the use of myringotomy to cases in which pain cannot be controlled by other means (Rowe 1975). It is apparent, however, that failure to perform myringotomy fosters the development of secretory otitis media. The present study clearly shows that myringotomy is necessary in the treatment of acute otitis media in children despite improvement in the antibiotics available. On the other hand, mild middle-ear infections can be treated with antibiotics alone, but it is necessary in these cases too to insure that a follow-up exam is performed, possibly including a hearing examination. Myringotomy should always be performed in cases of recurrent otitis media.

Penicillin in doses of 80 000–100 000 IU/kg/24 hrs p.o. which is effective against the majority of haemophilus bacteria has been recommended as the primary treatment of acute otitis media (Lundgren 1972). However, it is worth mentioning that G-penicillin has been shown to be more effective than V-penicillin against haemophilus (British Medical Journal 1976). In this study 71% of the children in the myringotomy group recovered with penicillin. Amoxicillin had to be employed with 79% of the myringotomy patients, and with 49% of those treated initially without myringotomy. The choice of antibiotic in very young children can be more difficult because the incidence of haemophilus infections in younger children is greater than in older children. For this reason ampicillin or amoxicillin has been recommended as primary treatment (Laudal et al 1970). Erythromycin-sulfa combinations have been considered to be almost equally effective alternatives (Howe & Ploussard 1972; Howard et al 1976).

The results of bacterial cultures from the nasopharynx are known to correlate well with those of the middle ear (Lundgren 1972; Nylén 1975). In this study the most common bacteria in the nasopharynx were pneumococcus and haemophilus, and can be regarded as the cause of the otitis media. Worth noting is

the fact that the incidence of haemophilus in the nasopharynx did not markedly decrease after either penicillin or amoxicillin therapy. In contrast the incidence of pneumococcus in the nasopharynx clearly decreased as a result of penicillin therapy. Haemophilus was cultured from the nasopharynx in 48–55% of children who had not recovered. Haemophilus was also surprisingly abundant in the cultures of the nasopharynx of those children who had recovered. It seems that despite antibiotic treatment, haemophilus appears abundantly in the nasopharynx and this at least partially explains recurrent otitis media.

Recurrent otitis media in children can create a real problem in therapy. The increase in the number of children in various forms of daycare at least partially explains these continually recurring infections. Children who are cared for at home have been shown to have fewer respiratory and middle-ear infections than day care centre children (Strangert, 1976).

The role of allergy in the development and recurrence of otitis media in children is obvious. 15% of children under school age are atopic and they are known to have more frequent middle-ear infections than healthy children (Kjellman 1977). The role of food allergy as a cause of otitis media has also been discussed (Wilson 1971). At least in the treatment of children with secretory otitis media an attempt should be made to clarify an allergic etiology and to take this possibility into account in planning treatment (Viscomi 1975).

ZUSAMMENFASSUNG

158 Kinder mit akuter Mittelohrentzündung wurden untersucht. Alle Kinder (durchschnittlich vier Jahre alt) erhielten 80 000–100 000 I.E. Penicillin per os täglich während zehn Tagen. Trommelfellpunktionen wurden bei 68 Kindern gemacht. Die anderen 90 Kinder wurden mit Penicillin und Ohrstropfen behandelt. Die Bakterien von Nasopharynx waren in beiden Gruppen häufig. Nach zwei Wochen waren 42% von Kindern ohne Punktion und 71% von Kindern mit Punktion geheilt. Die Kinder, die nicht geheilt waren, erhielten dann Amoxicillin während zehn Tagen. Nach vier Wochen von Diagnose waren 71% und 90% der Kinder geheilt. Die Differenzen zwischen

Table II Recovery from acute otitis media in myringotomy and no-myringotomy groups 4 weeks after initiation of treatment compared with the number of previous middle-ear infections

Previous middle-ear infections	Recovery rate (%)
<i>Myringotomy</i>	
0	100 (16/16)
1-	100 (20/20)
more than 2	78 (25/32)
<i>No myringotomy</i>	
0	87 (26/30)
1-	62 (13/21)
more than 2	64 (25/39)

tomy group and 62% (13/21) in the no-myringotomy group. On the other hand, if the children had had three or more middle-ear infections the corresponding figures were 78% (25/32) and 64% (25/39) (Table II).

The results of the bacterial cultures taken transnasally from the nasopharynx at the initial examination are presented in Table III. The most common bacteria were pneumococcus and haemophilus. There were no significant differences between the two groups in regard to the results of the bacterial cultures. Haemophilus was found in the culture of the nasopharynx taken at both follow-up exams in both groups with about the same frequency as

Table III Results of bacterial cultures taken from the nasopharynx in both the myringotomy and no-myringotomy groups before initiation of treatment (%)

	Myringotomy (N=68)	No myringotomy (N=90)
<i>Diplococcus pneumoniae</i>	31	34
<i>Haemophilus influenzae</i>	30	26
<i>Diplococcus pneumoniae</i> + <i>Haemophilus influenzae</i>	6	1
<i>Streptococcus pyogenes</i> (A)	6	3
<i>Staphylococcus aureus</i>	3	1
Non-pathogenic bacteria or negative culture	4	35

Table IV Results of bacterial culture of the nasopharynx of those children who had not recovered from otitis media at the time of the first follow-up exam (%)

All children had been treated with penicillin for 10 days

	Myringotomy (N=20)	No myringotomy (N=52)
<i>Diplococcus pneumoniae</i>	15	4
<i>Haemophilus influenzae</i>	55	48
<i>Streptococcus pyogenes</i> (A)	0	0
<i>Staphylococcus aureus</i>	10	
Non-pathogenic bacteria or negative culture	20	26

before initiation of treatment. In contrast pneumococcus was cultured clearly less frequently after treatment than before. Haemophilus was the most common bacteria in the nasopharynx after penicillin therapy in those children in whom the middle-ear infection persisted at the time of the first follow-up (Table IV). In this respect there was no significant difference between the two groups. At the time of the diagnosis haemophilus was cultured from the nasopharynx of 41 of the 158 children making up the entire material. Haemophilus persisted in the nasopharynx in 33% of these, despite penicillin therapy. 22 of these 33 children were classified as not having recovered at the time of the first follow-up and received amoxicillin, after which haemophilus could no longer be cultured from the nasopharynx at the time of the second follow-up in 8 of these 22 children.

DISCUSSION

Numerous studies have been presented in the literature in which there is an attempt to minimize the importance of myringotomy in the treatment of otitis media in children (Roddey et al 1966; Herberts et al 1971; Bergholtz & Rudberg 1972; Lorentzen & Haugsten 1977). It has even been suggested that myringotomy acts as trauma which stimulates

NON TRAUMATIC CEREBROSPINAL RHINORRHEA AND CHONDRODYSTROPHY

Th Lemke and W Pirsig

*From the Hospital of Otorhinolaryngology University Hamburg-Eppendorf
Hamburg West Germany*

(Received May 29 1978)

Abstract Two chondrodystrophic males have developed non-traumatic cerebrospinal rhinorrhea within their second decade. Hydrocephalus was the cause of cerebrospinal fluid leakage in both cases. To lower the intracranial pressure the neurosurgeon performed ventriculo-lumbarostomy. The fistula was closed by the rhinocranial extradural route. With respect to the atrophic brain in cases of hydrocephalus, the fronto-nasal approach appeared to be the best and least traumatic way of exposing the frontal base of the skull.

The clinical entity of cerebrospinal rhinorrhea was described by Sir St. Clair Thomson in 1899. He selected "1 cases of so-called spontaneous cerebrospinal fluid fistulas" from the literature. As the term "spontaneous cerebrospinal fluid rhinorrhea" is considered not to be very exact, many authors prefer a classification of "traumatic and non-traumatic" rhinorrhea (Table 1). Traumatic cerebrospinal rhinorrhea is a relatively common event for neurosurgeons and ENT specialists, while the non-traumatic form is seldom observed.

In this report we describe patients with non-traumatic cerebrospinal rhinorrhea and chondrodystrophy. Hitherto this combination has not been described.

CASE REPORTS

A male, aged twenty, was first seen at the age of seventeen. Except for chondrodystrophy he had an uneventful history up to his fifteenth year, when a watery, clear fluid was

dripping from his left nostril when bending his head forward. On admission we considered hydrocephalus. The hydrocephalus was confirmed by X-ray of the skull, encephalography after insufflation of air, and ventriculography. Furthermore a pneumatocephalus behind the right frontal sinus was visible. As shown in the X-ray plate (Fig. 1) the frontal brain was extremely atrophied. A fluid level in the left maxillary sinus (Fig. 2) could be verified to be cerebrospinal fluid. The site of the cerebrospinal fluid leakage could not be detected, but according to the clinical signs it was thought to be on the left side.

As the hydrocephalus was due to obstruction of the cerebrospinal fluid circulation in the posterior cranial fossa, a neurosurgical decompression of the posterior fossa was done, and an Arnold-Chiari malformation was discovered. As this intervention failed to lower the intracranial pressure, a craniocervicalostomy was performed. The cerebrospinal rhinorrhea ceased, but the arachnoid did not resorb. Surgery by the fronto-nasal approach on the left frontal base of the skull was unsuccessful in detecting the cerebrospinal fluid fistula. Because of recurrence of cerebrospinal rhinorrhea and pneumatocephalus, surgery by the fronto-nasal approach was done on the right side. A round fistula 4 mm in diameter in the posterior wall of the frontal sinus was plugged with muscle fascial graft and tissue adhesive. The patient has now been free of

den Gruppen waren statistisch bedeutend. Die Trommelfunktion beschleunigte die Heilung der akuten Mittelohrentzündung.

REFERENCES

- Bergholtz L. & Rudberg R. 1977. Behandling av otitis media acuta. *Läkartidningen* 69: 392.
- Bluestone C. D. & Shurin P. A. 1974. Middle ear disease in children. Pathogenesis, diagnosis and management. *Pediatr Clin N Am* 21: 379.
- British Medical Journal 1976. Antibiotics for otitis media. Vol 1: 1407.
- Herberts G., Jeppson P. H., Nylén O. & Branefors Helander P. 1971. Acute otitis media. Etiological and therapeutic aspects on acute otitis media. *Pract Oto-rhino-laryngol* 33: 191.
- Howard J. B., Nelson J. D., Clahsen J. & Hinton-Jackson L. 1976. Otitis media of infancy and early childhood. *Am J Dis Child* 130: 965.
- Howie V. M. & Ploussard J. H. 1977. Efficacy of fixed combination antibiotics versus separate components in otitis media. *Clin Pediatr* 11: 205.
- Kjellman N. I. M. 1977. Atopic disease in seven year old children. Incidence in relation to family history. *Acta Paediatr Scand* 66: 465.
- Laxdal O. E., Merida J. & Trefor Jones R. H. 1970. Treatment of acute otitis media, a controlled study of 147 children. *CMAA Journal* 102: 763.
- Lorentzen P. & Haugsten P. 1977. Treatment of acute suppurative otitis media. *J Laryngol Otol* 91: 331.
- Lundgren K. 1977. Otitis media acuta hos barn. Etisk studie av etiologi och terapi. Dissertation. Lund University.
- Nylén O. 1973. Otitis media acuta. En klinisk bakteriologisk och serologisk studie. Dissertation. Göteborg University.
- Palva, T. & Karma P. 1973. Treatment of acute otitis media. *Duodecim* 89: 1216.
- Roddey O. F., Earle R. & Haggerty R. 1966. Myringotomy in acute otitis media. A controlled study. *JAMA* 197: 849.
- Rowe H. S. 1975. Acute suppurative otitis media. *Pediatrics* 56: 285.
- Strangert, K. 1976. Infections in young children attending day-care centers. Dissertation. Karolinska Institute.
- Visconti G. J. 1975. Allergic secretory otitis media: an approach to management. *Laryngoscope* 85: 741.
- Wilson W. H. 1971. Acute suppurative otitis media: a method for terminating recurrent episodes. *Laryngoscope* 81: 1401.

H. Puhakka M.D.
Department of Otolaryngology
Turku University Central Hospital
SF-20520 Turku 5
Finland



Fig 2 Patient II S with cerebrospinal fluid level in the left frontal sinus.



Fig 3 Chondrodystrophic patient L B with hydrocephalus, spontaneous pneumocephalus, enlargement of the lateral ventricle, brain atrophy and air bubble behind the frontal sinus.

hospital again. X-ray and tomography of the skull (Fig. 3) showed a spontaneous pneumocele of both lateral ventricles, air in the subarachnoidal spaces and an air bubble behind the right frontal sinus. The brain was extremely atrophied. Surgery by the fronto-nasal approach on the right frontal base of the skull failed to detect a fistula, and the left side was therefore exposed again. A round fistula 3 mm in diameter in the most frontal area of the cribriform plate was plugged with fascial graft, cartilage and a mucosal flap fixed with tissue adhesive. No cerebrospinal rhinorrhea has been observed for more than 3 years. In the meantime the patient has developed a symptomatic epilepsy.

COMMENTS

Both of our patients with chondrodystrophy developed a manifest hydrocephalus and non-

traumatic cerebrospinal rhinorrhea during their second decade. In both cases the hydrocephalus was unknown on admission and in one patient we detected the increased intracranial pressure only after surgical exposure of the frontal base of the skull. The cause of hydrocephalus was an Arnold-Chiari malformation in one case; in the other patient the obstruction of the subarachnoidal spaces could not be distinguished. In spite of scintigraphy, tomography and encephalography after insufflation of air, the site of the cerebrospinal fluid fistula could not be detected. Therefore both sides of the frontal base of the skull had to be exposed by the fronto-nasal approach. In one patient even a second intervention on the same side was necessary in order to close the leakage in the cribriform plate which was overlooked during the first intervention. Both fistulas had a round smooth configuration, as is typical of non-traumatic fistulas. There were no signs of bone fracture or fissure in the exposed frontal base of the skull. In spite of the history of head injury in one of our patients we believe in a non-trau-

Table 1 Classification of cerebrospinal rhinorrhea (according to Ommaya et al 1968)



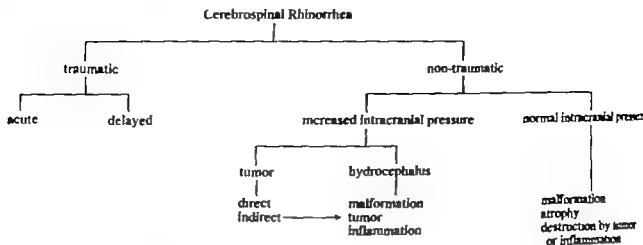

rhinorrhea and pneumatocephalus for more than 3 years

The second case refers to a male of 25 years first seen at the age of nineteen. He was born with chondrodystrophy. At the age of 15 and 17 he had two minor head injuries without fracture of the skull. On admission we observed secretion of a clear watery fluid from his left nostril. The chemical analysis confirmed a cerebrospinal rhinorrhea. At the ENT Hospital surgery by the fronto-nasal approach on the left frontal base of the skull failed to reveal the cerebrospinal fluid fistula.

Scintigraphy and encephalography after insufflation of air showed a hydrocephalus with obstruction of the cerebrospinal fluid circulation in the subarachnoidal spaces and a cerebrospinal fluid fistula into the nasal cavity. A localisation of the fistula was not possible. To lower the intracranial pressure a ventricular cardiostomy was performed by the neurosurgeon and the rhinorrhea ceased.

Over the next 2 years the patient developed mental debility and was no longer able to follow the lessons at school. He became increasingly somnolent and had to be admitted in the



Fig 1 Chondrodystrophic patient D. 3 with hydrocephalus, spontaneous pneumatocephalus, enlargement of the lateral ventricle, brain atrophy and Arnold-Chiari malformation.

anial bone. In the thin areas of the base of the skull this may cause a cerebrospinal fluid leak. Therefore the thin ethmoid is the prelected region of high pressure rhinorrhea. The leak can be considered as a spontaneous leaking of hydrocephalus. This can be illustrated by a case of Nadimi (1972). An acoustic neurinoma caused deafness, blindness and paraplegia. After onset of cerebrospinal rhinorrhea 3 years later the patient became able to hear and to walk again. The frontal lobes had prolapsed through the destroyed ethmoid into both nasal cavities.

This type of spontaneous decompression of the high intracranial pressure by cerebrospinal rhinorrhea was observed in our two cases. Chondrodystrophy is known to be a cause of hydrocephalus, but the frequency of this combination is unknown. In the skull this leads to a disproportion between the normally growing calotte and the base of the skull with its endochondral ossification. This results in a prolongation of the frontal cranial fossa, while the middle and posterior areas of the base of the skull are shortened in all diameters. Furthermore we find a premature synostosis of all bony sutures of the base of the skull. This may result in a disturbance of the cerebrospinal fluid circulation in the posterior cranial fossa as in our two patients. In one case an Arnold-Chiari malformation has been verified. Another case of Arnold-Chiari malformation, hydrocephalus and cerebrospinal fluid leak is reported by Youngs & Peyton (1953).

High pressure cerebrospinal fluid leaks should be treated in cooperation of neurosurgeons and rhinosurgeons. At first the increased intracranial pressure must be lowered by neurosurgical intervention, because it is impossible to close the fistula while intracranial pressure is high. In our 2 cases this was achieved by ventriculocardiostomy of Pudenz. The second step is to close the fistula, even if cerebrospinal rhinorrhea ceased. Our second case demonstrates that drainage of the cerebrospinal fluid may lead to aspiration of air and germs through the fistula. Thus the pa-

tients runs the risk of contracting meningitis. We think that it is easier and less traumatic for the patient to attempt a closure of the fistula by the rhinosurgical extradural way. The fronto-nasal approach has proved to be of use thanks to the adequate exposure of the frontal base of the skull, preservation of the olfactory nerves, closing of the ethmoid cells and drainage of the sinuses into the nasal cavity. The main advantage of the fronto-nasal approach especially in cases of brain atrophy and hydrocephalus is that this vulnerable remaining brain is not touched at all. Every neurosurgical intradural approach must lead to injury of this atrophied brain. Even in the case of a second rhinosurgical intervention as was necessary in both of our patients, the risk for the patient is less than by any intradural approach. Both of our patients stand as good examples of cooperation between neurosurgeons and ENT specialists.

ACKNOWLEDGEMENTS

We are grateful for his help to Prof. Dr. Rudolf Kestrick, head of the Neurosurgical Department, Hamburg University. Prof. Dr. Andreas Thümler, head of the Neuro-radiological Department, University Hamburg, we would like to thank for the performance of the roentgenography.

ZUSAMMENFASSUNG

Bei zwei chondrodystrophen Männern trat im zweiten Lebensjahrzeit eine nicht-traumatische Rhinoliquorrhoe auf. Als Ursache der Liquorleiste wurde in beiden Fällen ein Hydrozephalus festgestellt. Zunächst wurde der intrakranielle Druck durch eine vom Neurochirurgen vorgenommene Ventriculocardiostomie gesenkt. Anschließend wurde die Liquorleiste auf rhinosurgischem extraduralem Wege verschlossen. In Anbetracht der Hirnatrophie beim Hydrozephalus erschien der paranasale Zugang zur Frontobasis als der am besten geeignete und am wenigsten traumatisierende Eingriff.

REFERENCES

- Barrat, J. 1926. A case of cerebrospinal rhinorrhoea. *Med J Aust* 2: 182.
- Brett, R. E. 1935. Rhinorrhea and paraplegia of the central nervous system. *J nerv ment Dis* 81: 654.
- Cushing, H. 1921. Acoustic neuromas. *Laryngoscope* (St. Louis) 31: 209.

Table II *Non traumatic cerebrospinal rhinorrhea by increased intracranial pressure*

Author	Year	Cause of hydrocephalus	Localisation of the fistula	Ventilation
Müller	1876	Unknown since 11th month of life	Cribriform plate	Autopsy
Leber (Locke)	1883	Unknown since birth	Sella	Autopsy
Nothnagel (Locke)	1883	Tumor of lamina quadrigemina	Cribriform plate	Autopsy
Gutsche (Locke)	1895	Pituitary tumor	Ethmoid	Autopsy
Wollenberg (Locke)	1898	Tumor of occipital lobe	Ethmoid and frontal sinus	Autopsy
Meyer (Locke)	1905	Pituitary tumor	Ethmoid rupture of lateral ventricle	Autopsy
Vigouroux (Locke)	1908	Papilloma of IV ventricle	Ethmoid	Autopsy
Souques (Rovlt)	1917	Acoustic Neurinoma	Cribriform plate rupture of lateral ventricle	Autopsy
Cushing	1911	Acoustic Neurinoma	Ethmoid rupture of the lateral ventricle	Autopsy
Barrett	1926	B lateral acoustic neurinomas	Ethmoid	Autopsy
Locke	1926	Acoustic neurinoma and tumor of the frontal lobe	Cribriform plate	Autopsy
Mankowsky	1929	Pituitary tumor	Unknown	Clinical
Britt	1935	Medulloblastoma	Ethmoid and cribriform plate	Autopsy
Shea	1938	Arachnoiditis	Ethmoid	Autopsy
Som	1940	Pituitary tumor	Ethmoid	Autopsy
MacDonald	1945	Arachnoiditis	Cribriform plate	Clinical
Youngs	1953	Arnold-Chiari malformation	Unknown	Operative
Menning	1964	Aqueductal stenosis	Sella	Clinical
Seeger	1964	Medulloblastoma	Unknown	Operative
Mukherji	1965	Tuberculoma of the frontal lobe	Cribriform plate	Operative
Rozsival	1966	Astrocytoma	Ethmoid	Operative
		Meningioma	Ethmoid	Operative
Houdart	1967	Aqueductal stenosis	Frontal sinus	Operative
		Aqueductal stenosis	Ethmoid	Operative
		Arachnoiditis	Ethmoid	Operative
Lehnhardt	1968	Unknown	Sella	Operative
Onumaya	1968	Pituitary tumor ()	Unknown	Clinical
		Acoustic neurinoma ()	Unknown	Clinical
		Pituitary tumor ()	Unknown	Operative
		Tumor of III ventricle	Cribriform plate	Operative
		Glioma of cerebellum ()	Cribriform plate	Operative
Rovlt	1969	Cyst of III Ventricle	Ethmoid rupture of lateral ventricle	Operative
		Papilloma of III ventricle	Unknown	Clinical
		Meningioma	Cribriform plate rupture of lateral ventricle	Operative
Nadimi	1977	Aqueductal stenosis	Cribriform plate	Operative
		Meningioma ()	Ethmoid	Clinical
		Acoustic neurinoma	Ethmoid	Autopsy
		Papilloma of IV ventricle	Multiple ethmoid	Autopsy
		Acoustic neurinoma	Ethmoid	Autopsy

matic origin of the cerebrospinal rhinorrhea (for both cases)

As shown in Table I non traumatic cerebrospinal rhinorrhea with increased intracranial pressure can be caused by tumor or hydrocephalus. From the literature we selected a total of 44 cases of this group (Table II). Tumor is the most frequent cause of non-traumatic cerebrospinal rhinorrhea and the fistulas are predominantly observed in the ethmoid

sinus including the cribriform plate. It is obvious from this review that the detection of brain tumors is the main diagnostic goal. Only 9 of 45 cases of non traumatic cerebrospinal rhinorrhea were due to hydrocephalus and the ethmoid sinus was the site of predilection in these cases too.

Long-term increased intracranial pressure leads to enlargement of the cerebrospinal fluid spaces at the expense of the brain and the

EMBRYONAL RHABDOMYOSARCOMA OF THE MIDDLE EAR

P. R. De

From the ENT Department, Dudley Road Hospital, Birmingham, U.K.

(Received, June 27 1978)

Abstract An embryonic sarcoma of the middle ear occurring in a child has been described. The mainstay of treatment has been triple therapy. The child is well 4 years and 3 months after diagnosis.

Embryonal rhabdomyosarcoma of the middle ear is very rare indeed but in children it is the most common tumour of this region. It was first described by Soderberg in 1933. Since then 47 cases have been reported. The following is another isolated case.

CASE REPORT

R. M., a 4½-year-old boy presented in the ENT Clinic of the North Staffordshire Royal Infirmary on 16.1.74 with intermittent earache and recent bleeding from the left ear. He had had a left aural discharge for 7 years. In the past the child had been treated medically for a mild congenital pyloric stenosis.

On examination there was a polyp filling the left external auditory meatus. The right ear, nose and throat were normal. The child had a squint for which he was awaiting treatment. No abnormality was found in general or systemic examination.

On 18.1.74 microscopic examination of the left ear was carried out under general anaesthesia. The entire left external auditory meatus was filled by a pale fleshy friable polyp. This was removed revealing a small posterior defect in the pars tensa of the tympanic membrane which did not expose the incus or the head of the stapes.

Investigations

Histological examination of the resected

fragments of polyp showed loose embryonic mesenchyme partly covered by attenuated squamous epithelium (Figs 1 and 2). Mitoses were numerous. No definite rhabdomyoblasts could be identified on staining with phosphotungstic acid haematoxylin. The histological appearance was characteristic of an embryonic sarcoma without maturation toward striated muscle. Left Aural Polyp Embryonic Sarcoma.

Tomogram of the mastoid showed sclerosis of the whole of the left mastoid region. Radiological examination of the chest did not reveal any metastasis. (Haematological examination of the chest did not reveal any metastasis.) Haematological examination was normal. Left aural swab was sterile on culture.

Treatment and follow-up

The tumour field was treated with Cobalt 60, the dosage employed being 5500 R in 5½ weeks. Initially there was no obvious metastatic enlargement of the lymph nodes of neck but after about a week of radiotherapy a node became palpable in the left supraclavicular region. Liver, spleen and other nodes were not palpable. The supraclavicular node was included in the field of radiation.

Treatment also included the following cytotoxic agents. Vincristine injection -0.7 mg weekly for 12 weeks. Actinomycin D injection -0.25 mg for 5 days every week for 3 months. Endoxan tabs -5 mg orally 3 times daily for 7 days repeated every sixth week.

The child was restless and needed Valium 4 mg orally and 400 mg of Pentothal rectally prior to treatment and injections.

- Houdart R, Coghlan, L, Hurth M & Mamo H 1967 Rhinorrhée spontanée et hydrocéphalie. A propos de trois observations. *Neuro-chirurgie* 13 484
- Lehnhardt E. 1968 Discussion on Kley *Arch Ohren Nasen Kehlkopfhell* 191 463
- Locke C. E. 1926 The spontaneous escape of cerebrospinal fluid through the nose *Arch Neurol Psychiat (Chic)* 15 309
- MacDonald R. 1945 The occurrence of spontaneous cerebrospinal rhinorrhea in the literature the experience of the writer and other diplomates of the American Boards of Otolaryngology and Neurosurgeons *Laryngoscope* (St Louis) 55 552
- Mankowsky B N 1979 Zur Frage über spontanen Liquorfluß bei Hirntumoren *Z Ges Neurol Psychiat* 119 514
- Menning H 1964 Heilung einer schwierigen Liquor fistel durch rhinochirurgisches Vorgehen *Z Laryngol Rhinol* 43 41
- Müller Ch 1826 Case of hydrocephalus chronicus, with some unusual symptoms and appearances on dissection *Trans Med-Chir Soc Edinb* 2 243
- Mukherji K C 1965 A case of spontaneous cerebrospinal fluid rhinorrhea associated with cerebral tuberculoma. *Neurology (Bombay)* 13 74 (Ref *Zbl Hals Nasen Ohrenheilk* 90 175)
- Nadimi M & Wrede F 1972. Liquoristel ohne Schädel-trauma *Fortschr Neurol Psychiat* 40 573
- Ommaya A K, Di Chiro G, Baldwin M & Pennybecker J B 1968 Non-traumatic cerebrospinal fluid rhinorrhea. *J Neurol Neurosurg Psychiat* 31 214
- Pirsig W & Treeck H H 1977 Rhinochirurgische Behandlung von rhinobasalen Liquoristeten. In *Hals Nasen-Ohrenheilkunde in Praxis und Klinik* (ed. J. B. renders R. Link & F. Zöllner) Band 1 91 Thier Stuttgart.
- Rovit R L, Schechter M M. & Nelson K. 199 Spontaneous high-pressure cerebrospinal rhinorrhea due to lesons obstructing flow of cerebrospinal fluid. *J Neurosurg* 30 406.
- Rozsival V & Nádvorník, R. 1966 The spontaneous rhinorrhea nasalis. *Ročník Chir* 45 771 (Ref *Zbl Hals Nasen Ohrenheilk* 93 473)
- Schechter M M, Rovit R. L. & Schachter J M 199 Rhinorrhea and hydrocephalus. Observations on spontaneous cerebrospinal fluid fistulae in patients with increased intracranial pressure *Acta Radiol (Stock)* 9 101
- Seeger W 1964 Zur Frage der spontanen rhinogenen Liquoristeten *Neurochirurgia* (Stuttg) 7 173
- Shen J J 1938 Cerebrospinal rhinorrhea with autopsy report. *Ann Otol* (St Louis) 47 53
- Som M L. & Kramer R. 1940 Cerebrospinal rhinorrhea pathological findings *Laryngoscope* (St. Louis) 50 1167
- Youngs N A & Peyton W 1953 Spontaneous cerebrospinal rhinorrhea secondary to the Arnold-Chiari malformation *Laryngoscope* (St. Louis) 63 41

Prof Dr med Wolfgang Pirsig
Univ HNO-Klinik
Martinststr 52
D-2000 Hamburg 20
BRD

EMBRYONAL RHABDOMYOSARCOMA OF THE MIDDLE EAR

P. R. De

From the E.N.T. Department, Dudley Road Hospital, Birmingham, U.K.

(Received June 27 1978)

Abstract An embryonic sarcoma of the middle ear occurring in a child has been described. The mainstay of treatment has been triple therapy. The child is well 4 years and 1 month after diagnosis.

Embryonal rhabdomyosarcoma of the middle ear is very rare indeed, but in children it is the most common tumour of this region. It was first described by Soderberg in 1933. Since then 47 cases have been reported. The following is another isolated case.

CASE REPORT

R. M., a 4½ year-old boy presented in the E.N.T. Clinic of the North Staffordshire Royal Infirmary on 16.1.74 with intermittent earache and recent bleeding from the left ear. He had had a left aural discharge for 7 years. In the past the child had been treated medically for a mild congenital pyloric stenosis.

On examination there was a polyp filling the left external auditory meatus. The right ear, nose and throat were normal. The child had a squint for which he was awaiting treatment. No abnormality was found in general or systemic examination.

On 18.1.74 microscopic examination of the left ear was carried out under general anaesthesia. The entire left external auditory meatus was filled by a pale fleshy friable polyp. This was removed revealing a small antero-posterior defect in the pars tensa of the tympanic membrane which did not expose the malleus or the head of the stapes.

Investigations

Histological examination of the resected

fragments of polyp showed loose embryonic mesenchyme partly covered by attenuated squamous epithelium (Figs 1 and 2). Mitoses were numerous. No definite rhabdomyoblasts could be identified on staining with phosphotungstic acid haematoxylin. The histological appearance was characteristic of an embryonic sarcoma without maturation toward striped muscle. **Left Aural Polyp Embryonic Sarcoma.**

Tomogram of the mastoid showed sclerosis of the whole of the left mastoid region. Radiological examination of the chest did not reveal any metastasis. (Haematological examination of the chest did not reveal any metastasis.) Haematological examination was normal. Left aural swab was sterile on culture.

Treatment and follow-up

The tumour field was treated with Cobalt 60, the dosage employed being 5500 R in 5½ weeks. Initially there was no obvious metastatic enlargement of the lymph nodes of neck, but after about a week of radiotherapy a node became palpable in the left supraclavicular region. Liver, spleen and other nodes were not palpable. The supraclavicular node was included in the field of radiation.

Treatment also included the following cytotoxic agents: Vincristine injection - 0.7 mg weekly for 12 weeks; Actinomycin D injection - 0.25 mg for 5 days every week for 3 months; Endoxan tabs - 5 mg orally 3 times daily for 7 days repeated every sixth week.

The child was restless and needed Valium 4 mg orally and 400 mg of Pentothal rectally prior to treatment and injections.

Fig 1 Photomicrograph of L. auris polyp showing malignant embryonic mesenchyme covered by squamous epithelium. Haematoxylin and eosin $\times 100$



Fig 2 High power photomicrograph showing stellate anastrophic malignant mesenchymal cells with mitoses beneath squamous epithelium. Haematoxylin and eosin $\times 400$

Syrup Fersamal 10 ml daily was prescribed because his haemoglobin fell to 65% but he was unable to tolerate it. He ate well and was gaining weight normally.

The tympanic membrane became normal. The supraclavicular node became smaller but a tender 1 cm node became palpable behind the left mastoid process.

The leucocyte count fell to 900/cm, the platelet count was 40 000/cm. He developed a Proteus Morganii infection of the intestine and a complete alopecia as side effects of cytotoxic therapy.

On 3/10/74 the ear was re-examined under general anaesthesia. The external canal was normal though expanded. The tympanic membrane was intact and myringotomy did not reveal any tumour. There was no evidence of recurrence either locally or in the cervical glands.

The child was last reviewed on 28/2/76 when the ear was found to be clinically normal and he had normal hearing.

DISCUSSION

Rhabdomyosarcoma is a highly malignant tumour arising from the mesenchymal connective tissue. About 77.7% of cases occur in children under the age of 12 years and 43.5% under the age of 5 years (Barnes & Maxwell 1972). The tumour occurs most frequently in the urogenital tract and less frequently in the orbit, nasopharynx, palate and middle ear. Approximately 75% of tumours occur in male patients (Horn & Enterline 1958).

Most of the non-botryoid rhabdomyosarcomas arising from the skeletal muscles appear as soft fleshy pink or grey pink, but there is

great variation in the size consistency colour and extent of invasion of necrosis. The botryoid variety of rhabdomyosarcomas take the gross appearance of oedematous often myxomatous polyp having the grape-like form as their name implies. This polypoid grape-like appearance is due to the non-neoplastic proliferation of the surface epithelium.

Not all non-botryoidal sarcomas arise from skeletal muscle e.g. rhabdomyosarcomas arising from the distal phalanx of thumb and mandible.

Horn & Enterline (1958) recognised 4 histological types of rhabdomyosarcoma.

1 Pleomorphic—spindle cell tumour with strap-like cells and brightly eosinophilic cytoplasm and often with multiple nuclei in tandem a number have cross-striations. This occurs in adults.

2 Alveolar—alveoli separated by trabeculae and lined by cells like epithelium and giant cells with cross-striations. This occurs in adults.

3 Embryonal—consists of thin spindle cells ending in slim processes a myxomatous matrix may separate the cells some of which contain myofibrils with perhaps cross-striations. This occurs in children.

4 Sarcoma Botryoids—occurs in relation to mucous membrane they resemble the embryonic variety but in addition there is often a concentration of cells immediately beneath the mucous membrane. This occurs in children.

In general the rhabdomyosarcomas spread both locally as well as distally. The distant metastasis appears to be a greater threat to cure of the patient with rhabdomyosarcomas. The commonest site of distant metastasis is lungs. Lymph nodes are also involved but the incidence is not high.

When rhabdomyosarcoma occurs in the middle ear it usually has a rapid local spread involving the cranial nerves. Systemic and lymphatic spread are often well advanced at the time of clinical presentation. On naked eye examination the tumour mimics a chronic

suppurative otitis media with a polyp. It is therefore very important that all aural polyps especially those occurring in children should be histologically examined.

The average survival of embryonic sarcoma of the ear is 7.2 months (Jaffe et al. 1971). Much longer survival up to 47 months has been reported by Conte & Sagerman (1971) and Barnes & Maxwell (1977) report a patient alive 17 years after diagnosis. As the reported cases were in an advanced state when first diagnosed it is difficult to draw any conclusion as to the effectiveness of treatment. However the general opinion is that surgery radiotherapy and chemotherapy may materially increase the prospect of survival as shown by Donaldson et al. (1973).

In our case there was no systemic spread at initial presentation. The cervical node enlargement which occurred later was minimal. The triple therapy in this case seems to have greatly improved the prognosis. The child was last seen in Out Patients about three months ago when he was found well.

ZUSAMMENFASSUNG

Ein Fall eines Embryosarkoms des Mittelohres bei einem Kind ist beschrieben. Behandlung bestand aus Radiotherapie und drei chirurgischen Misseilen. Das Kind ist wohl 4 Jahre und 1 Monat nach der Diagnose.

ACKNOWLEDGEMENTS

I would like to thank M. D. W. Stuart, under whose care the patient was treated to allow me to report this case and for his advice in preparing it, and also Dr B. G. Ockendon for her able suggestions and for preparation of the photomicrographs and reporting the sections.

REFERENCES

- Barnes, P. H. & Maxwell, M. J. 1972. Embryonic Rhabdomyosarcoma of the middle ear. *J. Laryngol. Otol.* 85, 1149.
- Conte, J. J. & Sagerman, R. H. 1971. Embryonal Rhabdo-

- myosarcoma of the middle ear with long term survival
N Engl J Med 284 97
- Donaldson S S Castro J R Wilbur J R & Jesse
R H 1973 Rhabdomyosarcoma of head and neck in
children *Cancer* 31 6
- Jaffe B F Fox J E & Bastakis J G 1971 Rhabdo-
myosarcoma of the middle ear and mastoid *Cancer* 27
79
- Söderberg F 1933 Rhabdomyome épipharyngé ayant
envahi l'oreille et les méninges *Acta Otolaryngol*
(Stockh) 18 453

Steward J K & Marden H H Recent read-
cancer research—tumors in children, Ch. 8 197

P R De F.R.C.S. D.L.O.
Senio Regl trar
E N T Department
Dudley Road Hospital
Dudley Road
Birmingham B18 7QH
U K

ROLE OF THE TENSOR VELI PALATINI MUSCLE IN MOVEMENT OF THE SOFT PALATE

I Honjo, N Okazaki and T Nozoe

From the Department of Otolaryngology, Kansai Medical University, Osaka, Japan

(Received August 8, 1978)

Abstract. To examine the role of the tensor veli palatini muscle in palatal movement, we conducted 1) quantitative measurement of palatal movement by selective stimulation of the tensor and levator muscles, and 2) EMG recording of the two muscles during phonation. The results were: 1) negligible palatal movement upon tensor stimulation, despite marked velar elevation by levator stimulation, and 2) little EMG activity of the tensor and marked EMG activity of the levator during phonation. It was concluded that the tensor plays no role in the palatal function.

Of the muscles related to the palate, the levator and the tensor veli palatini are regarded as the main muscles involved in the function of the soft palate. These two muscles are also thought to have another function, that of dilating the Eustachian tube. Our recent work (Honjo et al. 1979) however demonstrated that the levator had no direct connection to the tubal function, its activity being limited to velopharyngeal closure. It therefore seems doubtful after all that the tensor has two activities, in palatal movement and tubal dilation.

It is the purpose of this study to re-examine whether the tensor muscle plays any role in palatal function, by utilizing the technique of selective stimulation of the muscle and objective measurement of palatal movement through a force transducer.

METHOD

Stimulation of the tensor and the levator muscles was done on 5 dogs. Velar movement was evaluated first visually and then objectively by the transducer.

After intravenous injection of Nembutal, tracheotomy was performed. The hamular process of the pterygoid was exposed through a longitudinal incision on the lateral side of the soft palate. The tensor, which runs cranially from the process, was easily identified, while the levator was found to lie across the velum about 10 mm dorsal to the process. The procedure was performed with little bleeding and minimum damage to the muscles. Bipolar hooked electrodes were inserted into both muscles for either electrical stimulation or EMG recording (Fig. 1).

As illustrated in Fig. 2, a point on the oral surface of the soft palate was tightly connected to the transducer by a thread. The transducer transformed any slight elevation of the palate into an electrical signal as a function of tension. Palatal movement was measured at two points at its midline, which represented the an-

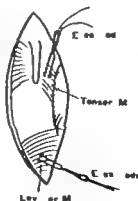

Fig. 1. Insertion of the hooked electrodes into the tensor and the levator muscles.

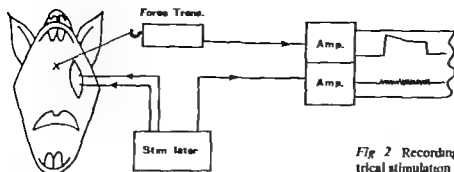

Fig 2 Recording of palatal movement and of the electrical stimulation of the muscles

terior and posterior halves of the palate. Then the two muscles were stimulated independently by an electrical current of 100 pulses per second at a voltage of either 5 or 10 volts. Thus the degree of velar elevation was recorded simultaneously with the stimulation. In addition to palatal movement, dilation of the Eustachian tube was recorded in some cases as a sudden drop of ear pressure. The procedure was reported in detail previously (Honjo et al 1979).

Second EMG of the two muscles was recorded during phonation (barking).

RESULTS

Visual observation of the soft palate revealed that the levator stimulation produced drastic movement of its posterior half in the dorso-cranial direction. In contrast tensor stimula-

tion produced no movement of the soft palate other than a slight tonic movement in a limited area near the hamular process.

The results of objective measurement by the force transducer were as follows.

1 Stimulation of the levator produced marked elevation of the soft palate. As shown in Fig 3 its posterior half moved drastically in the cranial direction while its anterior half moved slightly (Fig 4). This would seem to be due to the anatomical fact that the levator runs through the posterior third of the soft palate.

2 Stimulation of the tensor produced no forward movement of the palate at the two points examined (Figs 5 and 6). From the anatomical point of view the anterior palatal half would be expected to show some kind of movement since the tendon of the tensor lies on the palate in the area between the hamular processes.

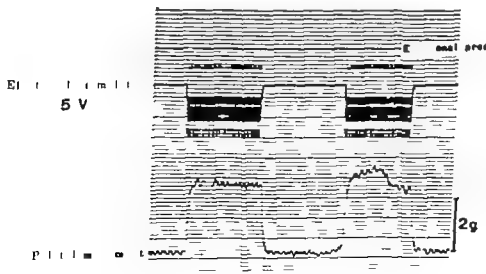

Fig 3 Marked elevation in the posterior half of the palate due to levator stimulation, but no total opening.

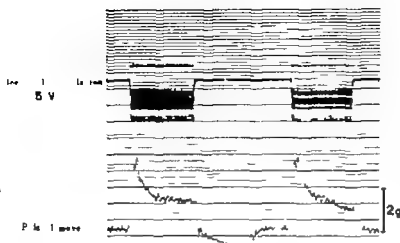

Fig 4 Slight movement in the anterior half of the palate due to levator stimulation.

However the area failed to show any response such as elevation or depression. On the other hand tensor stimulation produced tubal opening consistently as observed in Figs 5 and 6.

EMG activity of the tensor and the levator is shown in Fig. 7. During phonation the tensor was found to show slight activity while the levator showed marked activity.

DISCUSSION

Although the tensor and the levator veli palatini muscles are classified as palatal muscles they are regarded also to act in dilating the

Eustachian tube. However our recent experimental work (Honyo et al. 1979) failed to demonstrate any effect of the levator upon tubal function, thus indicating that the activity of the levator is limited to velopharyngeal closure alone.

Consequently it seemed improbable that the tensor would have two different functions, one for the palate and one for the tube. Our hypothesis was that the tensor had only one major function related to the tube and that its relation to the palate was not significant.

Tröltsch (1947) and Rüdinger (1867) called

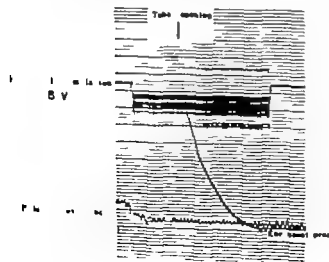

Fig 5 Tensor stimulation, provoking tubal opening but no movement of the posterior half of the palate.

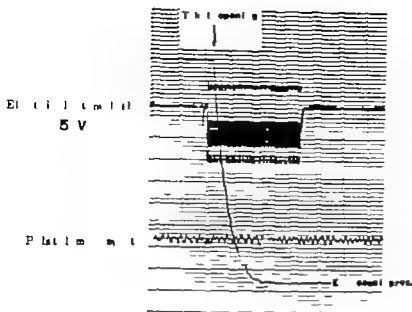

Fig 6 Tensor stimulation provoking an opening but no movement of its anterior half of the palate

the tensor the abductor tubae or dilator tubae. Through electrical stimulation of the 5th nerve Rich (1920) found that the tensor exerted no effect upon the soft palate that could be detected by oral examination. However, the opinion that the tensor contributes to the palatal function by tensing and somewhat de-

pressing its anterior part is still maintained (Hamilton 1976, Hollinshead 1968). An anatomical study by Körner (1947) and Zölzer (1942) which divided the tensor into two functional parts—one for palatal function and another for both the palate and the tube—seems to support this opinion.

Selective stimulation of the tensor muscle in this study had no effect upon movement of the palate; it produced neither elevation nor depression. In contrast to the tensor, the levator produced drastic palatal movement, as usually observed during phonation or swallowing. The slight EMG activity of the tensor seen during phonation agreed with the above finding, indicating the smaller contribution of the tensor to the palatal function.

It is concluded that the tensor plays no role in the palatal function, though it is essential in dilating the tube. In consequence, we propose to call the tensor muscle not the palatal muscle but the tubal muscle, or more exactly, the dilator of the tube, as Rüdinger formerly did.

ZUSAMMENFASSUNG

Um die Rolle des M. tensor vel palatini bei der Gaumenbewegung zu untersuchen, wurden 1. die quantitative Messung der Gaumenbewegung durch einzelne Reize des M. tensor oder M. levator, 2. die EMG-Aufnahmen

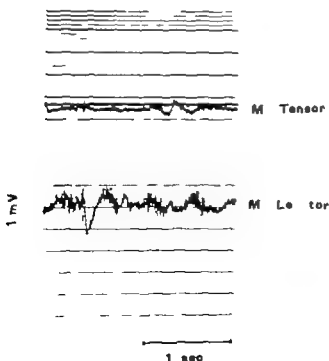

Fig 7 EMG of the tensor and levator during phonation

er beiden Muskeln bei der Phonation ausgeführt. Die Ergebnisse waren: 1. bei der Tensorreizung war die Nasenbewegung fast nicht nachweisbar trotz der deutlichen Gewissenbewegung durch die Levatorreizung. 2. deutliche elektromyographische Entladung von M. levator und geringe Entladung von M. tensor bei der Phonation. 3. wurde gezeigt daß der M. tensor keine Rolle bei der Nasenbewegung spielt.

REFERENCES

- Larsson, W. J. 1976 *Textbook of Human Anatomy*. 2nd Edition. The Macmillan Press Ltd. London and Basingstoke.
- Lofgren, W. H. 1968 *Anatomy for Surgeon*. Volume 1 *The Head and Neck*, 2nd Edition. Harper & Row Publishers, Inc., Hagerstown, Maryland.
- Kozu, I., Okazaki, M. & Kiyomura, T. 1979 Experimental study of the Eustachian tube function with regard to its related muscles. *Acta Otolaryngol* (Stockh) 87: 84.
- Körner, F. 1942. Die Mus. tensor und levator veli palatini. *Z. Anat. Entwickl. gesch.* 111: 408.
- Rich, A. R. 1920. The innervation of the tensor veli palatini and levator veli palatini muscles. *Johns Hopkins Hosp. Bull.* 31: 305.
- Rüdinger, N. 1867. Beiträge zur Anatomie und Histologie der Tuba Eustachii des Menschen und der Säugetiere. *Musch. Otol.* 1: 4.
- Von Trolldenier, cited from Körner 1942.
- Zöllner, F. 1942. *Anatomie, Physiologie, Pathologie und Klinik der Ohrtrompete und ihrer diagnostisch-therapeutische Beziehungen zu allen Nachbarschaftserkrankungen*. Springer Verlag, Berlin.
- I. Hongo
Dept. of Otolaryngology
Kansai Medical University
Furukasacho
Moriguchi
Osaka
Japan

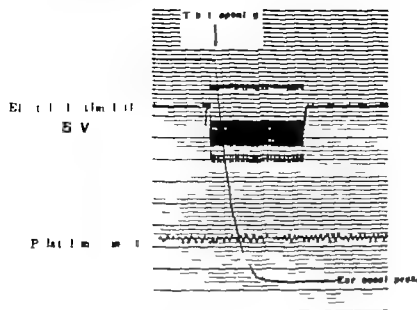

Fig 6 Tensor stimulation produced tubal opening but no movement of its anterior half of the palate

the tensor the abductor tubae or dilator tubae. Through electrical stimulation of the 5th nerve Rich (1920) found that the tensor exerted no effect upon the soft palate that could be detected by oral examination. However, the opinion that the tensor contributes to the palatal function by tensing and somewhat de-

pressing its anterior part is still maintained (Hamilton 1976, Hollinshead 1968). An anatomical study by Körner (1947) and Zöllner (1942) which divided the tensor into two functional parts—one for palatal function and the other for both the palate and the tube—seems to support this opinion.

Selective stimulation of the tensor muscle in this study had no effect upon movement of the palate; it produced neither elevation nor depression. In contrast to the tensor, the levator produced drastic palatal movement as usually observed during phonation or swallowing. The slight EMG activity of the tensor seen during phonation agreed with the above finding indicating the smaller contribution of the tensor to the palatal function.

It is concluded that the tensor plays no role in the palatal function, though it is essential in dilating the tube. In consequence, we would propose to call the tensor muscle not the palatal muscle but the tubal muscle, or more exactly the dilator of the tube, as Rudinger formerly did.

ZUSAMMENFASSUNG

Um die Rolle des M. tensor vel palatini bei der Gaumenbewegung zu untersuchen, wurden 1. die quantitative Messung der Gaumenbewegung durch einzelne Reize des M. tensor oder M. levator, 2. die EMG-Auf-

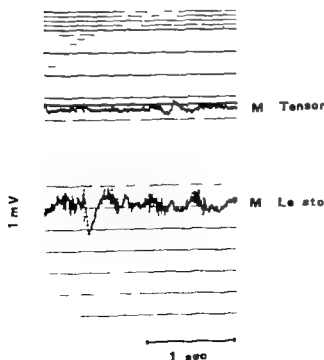

Fig 7 EMG of the tensor and levator during phonation

er beiden Muskeln bei der Phonation, angeschlossen. Die Ergebnisse zeigen, daß bei der Tensorerregung nur die Zusammenbewegung fast nicht nachweisbar trotz der deutlichen Gesamtbewegung durch die Levatorerregung. — Erstliche elektromyographische Entladung von M. levator und — zweig. Entladung von M. tensor bei der Phonation. — wurde gezeigt, daß der M. tensor keine Rolle bei der Zusammenbewegung spielt.

REFERENCES

- Isambard, W. J. 1976. *Textbook of Human Anatomy*. 2nd Edition. The Macmillan Press Ltd. London and Basingstoke.
- Johannsson, W. H. 1968. *Anatomy for Surgeons*. Volume 1. The Head and Neck, 2nd Edition. Harper & Row Publishers Inc. Hagerstown, Maryland.
- Kojima, I., Otazaki, N. & Kamezawa, T. 1979. Experimental study of the Eustachian tube function with regard to its related muscles. *Acta Otolaryngol.* (Stockh.) 87: 84.
- Körner, F. 1942. Die Musc. tensor und levator veli palatini. *Z. Anat. Entwicklungsgesch.* 111: 508.
- Rich, A. R. 1920. The innervation of the tensor veli palatini and levator veli palatini muscles. *Johns Hopkins Hosp. Bull.* 31: 305.
- Rüdiger, N. 1867. Beiträge zur Anatomie und Histologie der Tube Eustachii des Menschen und der Säugthiere. *Nachricht. J.* 4.
- Von Trotsch, cited from Körner 1942.
- Zöllner, F. 1942. *Anatomie, Physiologie, Pathologie und Klinik der Ohrtrompete: und ihrer diagnostisch-therapeutischen Beziehungen zu allen Nachbarschafts-erkrankungen*. Springer Verlag, Berlin.
- I. Hongo
Dept. of Otolaryngology
Kansai Medical University
Fushimochi
Moriguchi
Osaka
Japan

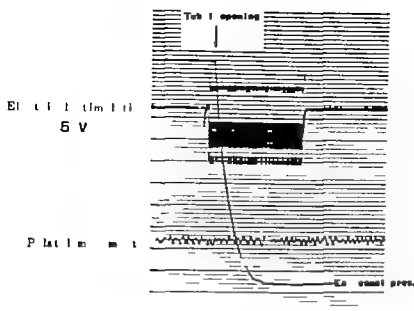

Fig 6 Tensor stimulation, producing tub opening but no movement of its entire half of the palate

the tensor the abductor tubae or dilator tubae. Through electrical stimulation of the 5th nerve Rich (1920) found that the tensor exerted no effect upon the soft palate that could be detected by oral examination. However, the opinion that the tensor contributes to the palatal function by tensing and somewhat de-

pressing its anterior part is still maintained (Hamilton 1976, Hollinshead 1968). An anatomical study by Körner (1947) and Zöfel (1942) which divided the tensor into two functional parts—one for palatal function and another for both the palate and the tube—seems to support this opinion.

Selective stimulation of the tensor muscle in this study had no effect upon movement of the palate; it produced neither elevation nor depression. In contrast to the tensor, the levator produced drastic palatal movement, as usually observed during phonation or swallowing. The slight EMG activity of the tensor seen during phonation agreed with the above finding, indicating the smaller contribution of the tensor to the palatal function.

It is concluded that the tensor plays no role in the palatal function, though it is essential in dilating the tube. In consequence, we propose to call the tensor muscle not the palatal muscle but the tubal muscle, or more exactly the dilator of the tube, as Rudinger formerly did.

ZUSAMMENFASSUNG

Um die Rolle des M. tensor palatini bei der Gaumenbewegung zu untersuchen, wurden die quantitative Messung der Gaumenbewegung durch einzelne Reize des M. tensor oder M. levator mit der EMG-Aufnahme

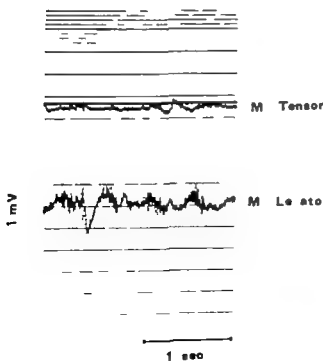

Fig 7 EMG of the tensor and levator during phonation

beiden Muskeln bei der Phonation ausgeführt. Die gebogene Kurve 1 bei der Tensorreizung war die Lippenbewegung fast nicht nachweisbar trotz der deutlichen Gaumenbewegung durch die Levatorreizung. Ähnliche elektromyographische Entladung von M. levator wurde gezeigt, daß der M. tensor keine Rolle bei der Lippenbewegung spielt.

REFERENCES

- Samitson, W. J. 1976. *Textbook of Human Anatomy*. 2nd Edition. The Macmillan Press Ltd. London and Basingstoke.
- Sisson, W. H. 1968. *Anatomy for Surgeons*. Volume 1. *The Head and Neck*. 2nd Edition. Harper & Row Publishers, Inc., Hagerstown, Maryland.
- Imajo, I., Okazaki, N. & Kikuzawa, T. 1979. Experimental study of the Eustachian tube function with regard to its related muscles. *Acta Otolaryngol* (Stockh) 87: 84.
- Körner, F. 1942. Die Mus. tensor und levator veli palatini. *Z. Anat. Entwicklungsgesch.* 111: 508.
- Rich, A. R. 1970. The innervation of the tensor veli palatini and levator veli palatini muscles. *J. Neurophysiol.* 33: 305.
- Rüdinger, N. 1867. Beiträge zur Anatomie und Histologie der Tube Eustachii des Menschen und der Säugetiere. *Arch. Otolaryng.* 4.
- Von Trötschel, cited from Körner 1942.
- Zöllner, F. 1942. *Anatomie, Physiologie, Pathologie und Klinik der Ohrtrompete und ihrer diagnostisch-therapeutischen Beziehungen zu allen Nachbarabschnitten*. Springer Verlag, Berlin.
- Imajo, I.
Dept. of Otolaryngology
Kansas Medical University
Kansas City
Moriguchi
Osaka
Japan

LARYNGEAL CHONDROSARCOMA IN SWEDEN

Y Östberg, L. Boquist and H. Diamant

From the Departments of Otorhinolaryngology and Pathology, University of Umeå, Umeå, Sweden

(Received June 1 1978)

Abstract Between 1958 and 1977 5 cases of posterior cricoid chondrosarcoma were reported to the Swedish Cancer Registry. These cases and one recently observed case of laryngeal chondrosarcoma are presented in this study of one female and five male patients. The tumours grow slowly and recur locally but have not metastasized and none of the patients has died from tumour disease. The clinical and morphological findings indicate that these tumours represent secondary chondrosarcomas developing from pre-existing benign echondromas. The reason for the uniformity as to localization is not known. The microscopic appearance varied in different parts of the same tumour. The presently obtained data and review of the literature indicate that laryngeal chondrosarcomas are extremely rare, locally invasive but usually not metastasizing tumours. Conservative laryngeal operation is suggested as primary treatment. Total laryngectomy is necessary only after local recurrences inolving a major portion of the cricoid cartilage.

ditional cases of cricoid chondrosarcoma, all previously reported in the literature. They constitute all available laryngeal chondrosarcomas in the files of the Swedish Cancer Registry during the last 20 years. To this is added one case recently treated at our hospital.

SUMMARY OF CASE REPORTS

During the years 1958 to 1972 five laryngeal chondrosarcomas were reported to the Swedish Cancer Registry and in 1977 still one was seen at the Department of Otorhinolaryngology, University of Umeå, Umeå, Sweden. The present series consists of these 6 cases: 5 men aged 54-65 years and one woman, 5 years of age (Fig. 1).

The initial main symptoms were dysphagia (4 cases), inspiratory stridor (1 case) and dysphagia (1 case). In all patients indirect laryngoscopy revealed a smooth, hard, posterior subglottic tumour covered by a normal mucous membrane. This was later confirmed by laryngograms and direct laryngoscopy. The average duration of symptoms before microscopic diagnosis was about 3 years.

All original light microscopic slides were collected and new sections cut from the tissue blocks were stained with haematoxylin-eosin, van Gieson's stain and periodic acid-Schiff (PAS). At light microscopic study of this material all original diagnoses could be confirmed.

Laryngeal chondrosarcoma is extremely rare, constituting less than 0.1% of all malignant tumours of the larynx (Sirota & Hurwitz 1952; Pohl 1968; Krajina 1975). In 1970 Huizenga & Balogh reported 8 laryngeal chondrosarcomas and reviewed 37 cases found in the literature. We now present 44 additional cases reported in the literature (Reinhard 1960; Pohl 1968; Kastenbauer & Federspil 1969; Ghalib et al. 1969; Al-Saleem et al. 1970; Hyams & Rabuzzi 1970; Birnmeier 1971; Lawson et al. 1972; Jones 1973; Swerdlow et al. 1974; Bryce 1975; Zizmor et al. 1975; Krajina 1975; Mitschke 1975; Chambers & Friedel 1976). Thus up to now a total of 81 cases of laryngeal chondrosarcoma have been reported in the literature. About 85% of these tumours have affected males, usually about 60 years of age, and have originated in the posterior cricoid lamina. We also present five ad-

A summary of this paper was read at the XXth Nordic Congress on Oto-Rhino-Laryngology, Oslo, 1978.

LARYNGEAL CHONDROSARCOMAS IN SWEDEN 1950-1978

PATIENT	BORN	♂ 1962	♂ 1963	♂ 1966	♀ 1905	♂ 1912	♂ 1917
FIRST SIGN OF DISEASE		1962	1960	1957	1955	1908	1972
SYMPTOM		DYSPHONIA	DYSPHONIA	DYSPHONIA	DYSPIREA	DYSPHONIA	DYSPHAGIA
TUMOUR ORIGIN		CRICOID	CRICOID	CRICOID	CRICOID	CRICOID	CRICOID
MICROSCOPIC DIAGNOSIS, YEAR		CHONDROMA 1963	CHONDRO-SARCOMA 1964	CHONDROMA (with atypia) 1960	CHONDROMA (with atypia) 1957	CHONDROMA 1966	CHONDRO-SARCOMA 1977
RECURRENCE I		1963		1960	1956	1966	
MICROSCOPIC DIAGNOSIS		CHONDRO-SARCOMA		CHONDRO-SARCOMA	CHONDROMA (with atypia)	CHONDRO-SARCOMA	
RECURRENCE II					1958	1971	
LARYNGECTOMY		1963	NO	1961	1964	1971	NO
MICROSCOPIC DIAGNOSIS					CHONDRO-SARCOMA		
RECURRENCE III		1963				1973	
STATUS 1977-78		DIED 1967 INTERCURRENT DISEASE NO TUMOUR RECURRENCE	NO RECURRENCE	NO RECURRENCE	DIED 1968 INTERCURRENT DISEASE NO TUMOUR RECURRENCE	NO RECURRENCE	NO RECURRENCE

Fig. 1. Summary of data about the 6 cases in the presently reported series. No metastases have been found in these

cases and no patient has died from the malignant tumour disease.

Four of the cases were initially chondromas but in two of these there was some suspicion of incipient malignancy. During the following 2 years all these cases showed one or two local recurrences and microscopic signs of true chondrosarcoma (Fig. 2). All tumours originated from the posterior cricoid lamina.

The initial treatment was in all cases local excision, through a laryngofissure or an endolaryngeal approach. Tracheostomy was always done. Radical laryngectomy was performed in four of the cases after one or two local recurrences. Only in one of these cases the microscopic diagnosis of chondrosarcoma seems to have urged a laryngectomy.

At present (June 1978) none of the two non-laryngectomized patients has got a tracheostomy tube. One of them has been free from tumour recurrence for 14 years after the diagnosis of a chondrosarcoma. Small local re-

currences were found shortly after laryngectomy in patients. The recurrent tumours were excised without difficulty. There have been no lymph node or distant metastases nor any further local recurrences. None of the patients have died from their malignant tumour.

DISCUSSION

Chondrosarcomas are malignant tumours which originate from cartilaginous tissue and tend to maintain a cartilaginous appearance during their growth. In contrast to osteosarcomas chondrosarcomas possess no osteoid component (McKenna et al. 1966). This distinction is not only of academic interest but is also of great clinical importance since the treatment and prognosis is quite different for these two kinds of neoplasm (Lichtenstein & Jaffe 1943). A chondrosarcoma usually exhibits a slow progress and metastasizes late in

LARYNGEAL CHONDROSARCOMA IN SWEDEN

Y Östberg L Boquist and H Diamant

From the Departments of Otorhinolaryngology and Pathology University of Umeå Umeå Sweden

(Received June 21 1978)

Abstract Between 1958 and 1972 5 cases of posterior cricoid chondrosarcoma were reported to the Swedish Cancer Registry. These cases and one recently observed case of laryngeal chondrosarcoma are presented in this study of one female and five male patients. The tumours grow slowly and recur locally but have not metastasized and none of the patients has died from tumour disease. The clinical and morphological findings indicate that these tumours represent secondary chondrosarcomas developing from pre-existing benign cricoid chondromas. The reason for the uniformity as to localization is not known. The microscopic appearance varied in different parts of the same tumour. The presently obtained data and review of the literature indicate that laryngeal chondrosarcomas are extremely rare locally invasive but usually not metastasizing tumours. Conservative laryngeal operation is suggested as primary treatment. Total laryngectomy is necessary only after local recurrences involving a major portion of the cricoid cartilage.

Laryngeal chondrosarcoma is extremely rare constituting less than 0.1% of all malignant tumours of the larynx (Sirota & Hurwitz 1952; Pohl 1968; Krafina 1975). In 1970 Huizenga & Balogh reported 8 laryngeal chondrosarcomas and reviewed 37 cases found in the literature. We now present 44 additional cases reported in the literature (Reinhard 1960; Pohl 1968; Kastenbauer & Federspil 1969; Ghalib et al 1969; Al Saleem et al 1970; Hyams & Rabuzzi 1970; Birmmeyer 1971; Lawson et al 1972; Jones 1973; Swardlow et al 1974; Bryce 1975; Zizmor et al 1975; Krafina 1975; Mitschke 1975; Chambers & Friedel 1976). Thus up to now a total of 81 cases of laryngeal chondrosarcoma have been reported in the literature. About 85% of these tumours have affected males usually about 60 years of age and have originated in the posterior cricoid lamina. We also present five ad-

ditional cases of cricoid chondrosarcoma, 22 previously reported in the literature. They constitute all available laryngeal chondrosarcomas in the files of the Swedish Cancer Registry during the last 70 years. To this we added one case recently treated at our hospital.

SUMMARY OF CASE REPORTS

During the years 1958 to 1977 five laryngeal chondrosarcomas were reported to the Swedish Cancer Registry and in 1977 still one case was seen at the Department of Otorhinolaryngology University of Umeå Umeå Sweden. The present series consists of these 6 cases: 5 men aged 54-65 years and one woman, 49 years of age (Fig. 1).

The initial main symptoms were dysphagia (4 cases), inspiratory stridor (1 case) and dysphagia (1 case). In all patients indirect laryngoscopy revealed a smooth hard posterior subglottic tumour covered by a normal mucous membrane. This was later confirmed by laryngograms and direct laryngoscopy. The average duration of symptoms before microscopic diagnosis was about 3 years.

All original light microscopic slides were collected and new sections cut from the tissue blocks were stained with haematoxylin-eosin, van Gieson's stain and periodic acid-Schiff (PAS). At light microscopic study of this material all original diagnoses could be confirmed.

the course of the disease whereas an osteosarcoma often presents distant metastases already at the time of the diagnosis (Lichtenstein 1959).

Chondrosarcomas localized to the skeleton are relatively common tumours but only roughly half as common as osteosarcomas. Most chondrosarcomas appear in patients 50 to 60 years of age. They are only seldom encountered in young people. They are slightly more frequent in males than in females. Chondrosarcomas seem to originate in all bones which are preformed from cartilaginous tissue. Central chondrosarcomas are usually localized to the interior of a bone while peripheral chondrosarcomas develop in relation to the surface of a bone. Some of them appear de novo and are called primary chondrosarcomas. Thus these lesions are malignant from the beginning, and some of these tumours run a fulminant course. On the other hand the slow clinical course of many chondrosarcomas, and the roentgenographical macroscopic histopathologic and cytologic characteristics indicate that these chondrosarcomas probably have developed from a pre-existing benign cartilaginous tumour. Such lesions are called secondary chondrosarcomas (Jaffe 1961 Barnes & Catto 1966). Secondary laryngeal chondrosarcomas originate from echondromas i.e. chondromas arising in an already existing cartilaginous tissue (cf Barocchini & McCoy 1968 Hellmich 1969).

Tumours interpreted as secondary laryngeal chondrosarcomas were present in our series (Fig. 1). Like laryngeal chondrosarcomas reported from other countries (Barocchini & McCoy 1968 Huizenga & Balogh 1970) those occurring in Sweden were predominant

ly cricoid appearing on the endolaryngeal surface of the posterior plate in elderly men. The reason for this uniformity as to localization is at present unknown.

Another characteristic of laryngeal chondrosarcomas is a slow growth. When symptoms appear usually late in the course of the disease these are due to the obstruction of either the airway or the upper digestive tract caused by the bulk of the tumour (Link 1949). A long history of hoarseness, dyspnea or dysphagia and a subglottic, non-ulcerating mass originating from the posterior cricoid cartilage suggest a chondrosarcoma. The radiographic appearance of chondromas is identical with that of chondrosarcomas. Differentiation between the two kinds of chondromatous tumours is possible first on macroscopic study (Zizmor et al. 1975). The final diagnosis is usually made on material obtained at biopsy (Putney & Moran 1964).

Light microscopically there is no difference between chondrosarcomas of the larynx and those of other parts of the body (O'Neal & Ackerman 1952 Goethals et al. 1963 Marcove & Huvos 1971). The histopathological criteria of malignancy were defined by Lichtenstein and Jaffe (1943) as follows. Many cells with plump nuclei more than an occasional cell with two such nuclei and especially giant cartilage cells with large single or multiple nuclei with clumps of chromatin (Fig. 2). These criteria are now universally accepted (Goethals et al. 1963 Erlanson & Huvos 1974). However the macroscopic diagnosis of chondrosarcoma may be difficult. Misdiagnoses have been reported to be a problem (Ungerecht 1951 O'Neal & Ackerman 1952 Sirota & Hurwitz, 1952). This seems to be due to the fact that there often is a fairly pronounced variability in the degree of differentiation from one region to the other within one and the same cartilaginous tumour (Al Saleem et al. 1970 Dahlin & Beabout, 1971). Therefore when only a biopsy specimen is available to the pathologist chondrosarcomas may be underdiagnosed (Reinhard 1960).

Fig. 2 Photomicrographs of representative areas of laryngeal chondrosarcomas. Note the lobular hypercellularity, variation in size and abnormal clustering of anaplastic cartilage cells (Fig. 2a, 30 \times), and the plump nuclei (Fig. 2b, 1000 \times). Benign cells are clearly seen in areas of marked degeneration of the intercellular matrix (Fig. 2, 400 \times). Multinucleated giant cartilage cells are also demonstrated (Fig. 2d, 1000 \times). Van Geesou, stain.

- Marcove R. C. & Havos A. G. 1971 Cartilaginous tumors of the rib. *Cancer* 27 794
- Marpekte, H. 1973 Chondroma des Kehlkopfes und ihre Behandlung. *Wien Med Wochenschrift* 125 153
- McKenna, R. J. Schuman P. P. Soong, K. Y. & Higginbottom, H. L. 1966 Sarcomata of the osteogenic series (osteosarcoma, fibrosarcoma, chondrosarcoma and sarcomata arising in the bone). *J Bone Joint Surg* 48 1
- O'Neal, L. W. & Ackerman, L. B. 1952 Chondrosarcoma of bone. *Cancer* 5 551
- Pohl, W. 1968 Über Sarkome des Kehlkopfes. *Z Laryngol Rhinol Otol* 47 716
- Pitney F. J. & Marx, J. J. 1964 Cartilaginous tumors of the larynx. *Ann Otol Rhinol Laryngol* 73 370
- Reinhard, M. 1960 Die Knorpelgeschwülste des Kehlkopfes und ihre Behandlung. *HNO (Berlin)* 8 121
- Sirota H. H. & Hurwitz, A. 1952 Chondrosarcoma of the larynx. *Arch Otolaryngol* 56 790
- Swerdlow R. S. Soen M. L. & Biller H. F. 1974 Cartilaginous tumors of the larynx. *Arch Otolaryngol* 100 269
- Ungerstedt K. 1951 Multiple Chondrome und Chondrosarkome des Larynx und Trachea mit chondromyxomatösen Reziden. *Arch Ohr Nas Kehlkopfheilk* 160 158
- Zimmer J. Noyk, A. M. & Lawl J. S. 1975 Radiologic diagnosis of chondroma and chondrosarcoma of the larynx. *Arch Otolaryngol* 101 23

Yngv. Östberg M.D.
Dept. of Otorhinolaryngology
University of Umeå
S-901 87 Umeå Sweden

Chambers & Friedel 1976) The clinical and roentgenographical data should always be considered when making a diagnosis of chondrosarcoma whether localized to the larynx or not

When reviewing cases of laryngeal chondrosarcoma it appears that with the exception of 2 or 3 cases these neoplasms do not metastasize (Goethals et al 1963 Putney & Moran 1964 Huizenga & Balogh 1970 Kurtz 1975) They are only locally invasive and give rise to local recurrences Thus the biological behaviour of chondrosarcomas in the larynx seems to differ from that of chondrosarcomas in non laryngeal sites Recurrences usually appear first after many years of tumour growth and conservative laryngeal operations can still be employed unless the endocr cartilage has been extensively damaged

Surgery is the only kind of therapy which should be used for laryngeal chondrosarcomas Irradiation therapy is of no value since this kind of tumour is highly radioresistant Surgical removal of the tumour with preservation of laryngeal function is usually tried in the first instance but becomes more difficult to perform after one or more recurrences (Lawson et al 1972 Jones 1973 Swerdlow et al 1974) Total laryngectomy is necessary only when the entire endocr cartilage is involved and when any partial procedure would compromise the larynx because of loss of endocr support

ZUSAMMENFASSUNG

In der Zeit von 1958 bis 1977 wurden fünf Patienten mit hinterem Ringknorpelchondrosarkom zum Schwedischen Cancerregister rapportiert Diese Patienten und ein neu beobachteter Fall von Kehlkopfchondrosarkom werden in dieser Studie von einem weiblichen und fünf männlichen Patienten beschrieben Die Geschwülste wuchsen langsam und rezidivierten lokal aber sie haben nicht metastasiert und keiner der Patienten ist an seiner Krankheit gestorben Die klinischen und morphologischen Ergebnisse deuten darauf hin daß diese Geschwülste sekundäre Chondrosarkome repräsentieren die aus oberer existerenden gutartigen Elchondromen entstanden sind Der Grund zu der Gleichförmigkeit der Lokalisation ist unbekannt Das makroskopische Bild variierte innerhalb verschiedener Teile ein und desselben Tumors.

Die jetzt erhaltenen Daten und Ergebnisse in der Weltliteratur deuten darauf hin daß Chondrosarkome des Kehlkopfes extrem seltene lokal infiltrierende aber gewöhnlich nicht metastasierende Tumoren sind konservative Larynxeingriffe sind als primäre Behandlung eingeschlagen Totale Laryngektomie ist nur nach einem lokalen Rezidiv notwendig das das größere Teil des Ringknorpels umfaßt

REFERENCES

- Al-Saleem T Tucker G F Peake A R & Noms C M 1970 Cartilaginous tumors of the larynx *Am Otol* 79 33
- Barnes R & Catto M 1966 Chondrosarcoma of bone *J Bone Joint Surg* 48 779
- Barocchini L M & McCoy G 1968 Cartilaginous tumours of the larynx. *Ann Otol Rhinol Laryngol* 77 146
- Birumeyer G 1971 Das Chondrosarkom des Kehlkopfes und dessen Prognose *Z Laryngol Rhinol Otol* 9 120
- Bryce D P 1975 The laryngeal subglottis. *J Laryngol* 89 667
- Chambers R G & Friedel W 1976 Chondrosarcomas of the larynx *Laryngoscope* 86 713
- Dahlén D C & Beabout J W 1971 Dedifferentiation of low grade chondrosarcomas *Cancer* 28 461
- Eriksson R A & Huvos A G 1974 Chondrosarcoma. A light and electron microscopic study *Cancer* 34 164
- Ghalib S H Warner E D & McGowan E L 1969 Laryngeal chondrosarcoma after thyroid irradiation *JAMA* 210 176
- Goethals P L Dahlén D C & Devine H D 1961 Cartilaginous tumours of the larynx. *Surg Gynecol Obstet* 117 77
- Hellmich S 1969 Das Kehlkopfchondrom. *Z Laryngol Rhinol Otol* 48 790
- Huizenga C & Balogh K 1970 Cartilaginous tumors of the larynx *Cancer* 26 701
- Hymus V J & Rabbazzi D D 1970 Cartilaginous tumors of the larynx *Laryngoscope* 80 755
- Jaffe H L 1961 Tumors and Tumor Conditions of the Bones and Joints Lea & Febiger Philadelphia
- Jones H M 1973 Cartilaginous tumours of the head and neck. *J Laryngol* 87 135
- Kastenbauer E & Federl P 1969 Zur Klinik der Chondrome im Kehlkopfbereich *HNO* 17 45
- Krajina Z 1975 Laryngeal sarcoma *Can J Otolaryngol* 4 303
- Kurtz D M 1975 Primary cartilaginous laryngeal neoplasms *New York State Journal of Medicine* Jan. 1975
- Lawson V G Bryce D P & Brynner T D R 1972 Chondroma and chondrosarcoma of the larynx *Can J Otolaryngol* 1 13
- Lichtenstein L 1949 *Bone Tumors* C V Mosby Co., St. Louis
- Lichtenstein L & Jaffe H L 1943 Chondrosarcoma of bone *Am J Path* 19 553
- Li M M 1949 Chondroma and chondrosarcoma of the larynx *Am Otol Rhinol Laryngol* 58 70



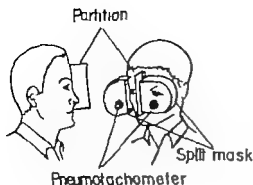

Fig. 1 Split mask with pneumotachometers and adherent curtain, midline partition.

of each half and connected to a Valdyne MP45-3 differential pressure transducer. The edges of the mask were fortified with closed cell neoprene foam to facilitate the achievement of a good air seal (Fig. 1). When applied to the face the halves of the mask were separated by an airtight pliable partition of masking tape which was attached to the mid-line skin from forehead to upper lip with a colostomy adhesive. The efficiency of this barrier to airflow was tested on several occasions by blocking one nasal cavity with petrolatum gauze when the subject breathed vigorously; no airflow was recorded from the pneumotachometer in the obstructed side. In any case since the pneumotachometer presented a large leak small leaks between sides of the mask would likely cause little flow between the two sides. The air seal between face and mask was tested immediately before and after each measurement by obstructing the pneumotachometers while the subject attempted to breathe vigorously through the nose. With careful application of the mask leaks did not present a problem.

Pressure. Trans-nasal driving pressure was measured through a peroral tube to the pharynx by a Statham PM 5 transducer. Subjects were trained to maintain a free airway prior to a series of experiments and this was ensured by observation of a regularly repeating sigmoid trace displayed by an x y oscillo-

scope monitor during each period of measurement. It was felt that familiarization of the subject with the technique made an important contribution to the success of the experiment.

Display and recording. Pressure and flow signals were handled by an Electronics for Medicine DR-8 monitor with SGM carrier amplifiers multitrace and x y display and a camera attachment for recording.

Data processing. Amplifier output was transmitted via a buffered interface of our own construction to an analogue to digital converter in an Intel 8080 A microprocessor. Integration of the flow signal every 20 milliseconds and summation gave a printout of minute volume. The product of volume and pressure gave a measure of work. The computer was programmed to allow any number of breaths to be chosen and to separate inspiratory and expiratory phases. A calculation was included in the computer programme to compensate for the resistance of the pneumotachometers at all anticipated flow rates. Each printout also included time, date, identification of subject and experiment, ambient conditions and breathing characteristics; other relevant data were added as required.

Typical experiment. In a typical experiment the subject was seated at rest, the mid-line facial skin prepared with colostomy adhesive, the partition was shaped for the subject's profile and applied. The two halves of the split mask were then placed and held in position by the subject and the absence of leak confirmed. An oropharyngeal tube was passed between the lips and the x y monitor observed. When a regularly repeating curve was established the

Table 1 Nasal breathing parameters at rest with split mask ($n=140$)

		$\bar{x} \pm S.D.$
Minute ventilation	(l min ⁻¹)	11.3 \pm 2.7
Tidal volume	(l BTPS)	0.76 \pm 0.26
Respiration rate	(breaths min ⁻¹)	15.9 \pm 4.7

WORK OF NASAL BREATHING MEASUREMENT OF EACH NOSTRIL INDEPENDENTLY USING A SPLIT MASK

P Cole V Nunnmaa S Mintz and F Silverman

From the Gage Research Institute University of Toronto Toronto Canada

(Received October 11 1978)

Abstract The work of nasal breathing was determined in human subjects as a measure of impedance to respiratory airflow. The nasal cavities were examined separately and simultaneously with a split mask. Flow and pressure signals were fed to a microprocessor for on-line computation and printout of expired volumes and work of nasal breathing. An alternating resistive nasal cycle of 3-4 hours duration was demonstrated in the majority of normal resting subjects. Reciprocity of the resistive changes in each nasal cavity maintained a constant total nasal respiratory work load of about 0.1 Joules/litre. Moderate changes in breathing rate and tidal volume had little influence on work. Inspiratory work was 1.6 times that of expiration. Increases in resistance of the dependent nostril were seen when the lateral decubitus position was adopted. Increase in cephalic venous pressure and pathological nasal obstruction increased the work of nasal breathing.

The purposes of this study were (a) to examine nasal aerodynamic function in terms of flow resistive work as a measure of impedance to air flow and (b) to assess separately and in a non invasive manner the resistive behavior of the nasal cavities and their response to various stimuli. In recent years many rhinologists have measured the constantly changing flow resistive characteristics of the nasal cavities in terms of nasal resistance. Uncertainty concerning the meaning of resistance (P/V) as obtained from the marked sigmoid $P-V$ curve (Rohrer 1915) by different observers was avoided in this study by on line computation of flow and pressure signals throughout the respiratory cycle to provide a printout of volume and work (Butler 1960). Some techniques have necessitated the invasion of the nasal cavities with plugs or probes. To avoid this

a split mask was developed to investigate the two nasal cavities separately and simultaneously without invading the nostrils. Many previous workers have shown changes in nasal resistance to occur with apparent spontaneity and also in response to various stimuli such as exercise posture medication and in disease states. We have repeated much of this work through a different approach and details of our experiments are presented below.

METHODS

Subjects The procedures which were followed were in accordance with the ethical standards of the Committee for Human Experimentation of the University of Toronto. Subjects were selected from student volunteers and laboratory personnel; they were classed as normal if they denied nasal symptoms during the preceding three weeks, had no history of chronic nasal disease, hay fever, serious nasal injury or surgery and showed no evidence of obstructive nasal abnormality on clinical examination. Eleven normal subjects were selected. Six subjects with nasal obstruction were referred by practicing physicians. The clinical status of all subjects was assessed by an ENT practitioner.

Airflow Airflow was measured by means of a split Scuba type mask with a Fleisch No. 1 or 2 pneumotachometer secured in the face piece.

The investigation was supported by a grant from the Physicians Services Inc. Foundation of Ontario, Canada.

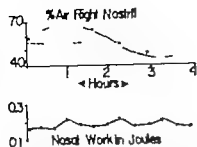

Fig. 2 Nasal cycle as percentage of respiratory air which passes through right nasal cavity. Work of nasal breathing does not fluctuate with cycle but remains at about 0.15 Joules/litre during 4 hours.

made of nasal work of breathing and distribution of airflow immediately and at five minute intervals.

RESULTS

Results for the pattern of breathing, work of breathing and the nasal cycle were obtained from eleven normal subjects. Measurements were made of ten consecutive breaths every 30 min for four hours; some measurements were repeated and some rejected which produced a total of 140 useable observations. The effects of changes in ventilation on work of nasal breathing were measured in a second group of twelve normal subjects. In the tables results are expressed as the mean (\bar{x}) \pm one standard deviation and n refers to the number of observations, each consisting of a group of 10 consecutive breaths.

Pattern of breathing. The pattern of breathing of normal subjects wearing a split mask and oropharyngeal tube shows some elevation of minute ventilation above expected values of 6–10 litres at complete rest (Cotes 1965) but is otherwise unremarkable (Table I).

Work of breathing at rest. The work of nasal breathing of the two nasal cavities combined remained constant in individual subjects at rest during periods as long as four hours at 0.20 ± 0.05 Joules/litre (Table II, Fig. 2) and the work of inspiration was 1.6 times that of expiration (Table III).

Work of nasal breathing and ventilation. Work of nasal breathing in the individual subject showed little change with variation in ventilation and breathing rate within the resting range (Fig. 3).

Nasal cycle. An alternating cycle of airflow between the two nasal cavities was clear to visual inspection as in Fig. 2. In ten of sixteen series of experiments the cycle was of 3–4 hours duration and the most marked fluctuation in airflow showed a ratio of 4:1 between the two sides alternately. In three subjects variation in distribution of airflow occurred but an obviously regular cycle was not recognised in three subjects; variation was very slight.

Posture and venous pressure. Change from sitting to supine had no measurable effect on work of nasal breathing or on the distribution of airflow with six normal subjects. On the change to a lateral position from supine, airflow distribution altered to favour the uppermost side—this response was immediate and sustained but varied in magnitude even in individual subjects. On some occasions the lower nasal cavity became almost completely obstructed as much as 95% of the air passing through the uppermost nostril. The total work of nasal breathing increased in response to lateral posture change but the magnitude of this response was inconsistent also. It was felt that superimposition of the postural response on the nasal cycle could contribute to these irregularities. During the short periods of 20 min in which the postures were maintained the stabilising effect of the reciprocity of the cycle upon total work of nasal breathing was temporarily disrupted.

Table III *Inspiratory and expiratory work of nasal breathing in normal subjects (n=11)*

	Joules/l ($\bar{x} \pm S.D.$)
Inspired work	0.13 ± 0.04
Expired work	0.08 ± 0.02
Work ratio I/E	1.6

Table II Work of nasal breathing in normal and obstructed subjects

		Work In Joules					
		per breath		per minute		per litre	
Subject	n	\bar{x}	S D	\bar{x}	S D	\bar{x}	S D
<i>Normal</i>							
PK	13	0.19	0.07	7	0.7	0.19	0.03
SR	11	0.15	0.04	1.5	0.5	0.14	0.03
TP	13	0.20	0.08	4	1.0	0.1	0.05
KH	13	0.4	0.10	3	0.7	0.30	0.08
MI	1	0.08	0.0	0	0.6	0.13	0.03
NWe	13	0.10	0.04	1.0	0.7	0.16	0.04
FP	14	0.15	0.06	1.5	0.6	0.18	0.04
RB	13	0.14	0.06	1.8	1.1	0.20	0.05
KM	15	0.15	0.05	1.0	0.6	0.14	0.05
NW	13	0.10	0.03	1.8	0.5	0.20	0.03
DC	10	0.15	0.04	3.7	0.5	0.28	0.0
Total	140						
\bar{x}		0.16				0.20	
S D		0.05		0.06		0.05	
<i>Obstructed</i>							
LS	9	0.46	0.25	5.7	0	0.49	0.11
JC	11	0.43	0.18	6.4	1.0	0.39	0.08
LL	10	0.4	0.08	3.4	1.4	0.40	0.11
GM	13	0.45	0.20	6.8	4	0.40	0.08
VN	10	0.37	0.09	4.8	1.3	0.44	0.07
BA	13	0.41	0.11	3.5	0.8	0.63	0.07
Total	66						
\bar{x}		0.39		5.1		0.46	
S D		0.07		1.3		0.08	

microprocessor was activated with appropriate commands e.g. record 10 breaths. The τ monitor was watched to ensure that all breaths were normal after a suitable interval a printout of (usually) 10 breaths was obtained. The mask was again checked for leaks. A leak or an abnormal τ tracing led to rejection of the result and when feasible a repetition of the observation.

Ventilatory pattern and total nasal work of breathing. A complete scuba type mask with a Fleish No. 2 pneumotachometer in the face piece and an oropharyngeal pressure tube were employed as described above.

(a) Tidal volume—recordings were made while the subject breathed in time with a metronome at 20 breaths/min⁻¹. Ten consecutive breaths were recorded at different average tidal volumes from 0.3–2.5 litres. The subject attempted to maintain a constant tidal volume with each group of 10 breaths.

(b) Breathing rate—again the metronome was used for rates which were incrementally increased from 10 to 60 breaths/min. After practice the subject was able to approximate an average tidal volume of 750 ml for 10 consecutive breaths. Recordings within 5% of the tidal volume were accepted.

(c) Work load—minute ventilation and work of nasal breathing were recorded while the subject pedalled an ergometer against incremental loading.

Posture and venous pressure. The subject sat at the head of a stretcher; the mask was applied and bilateral flow and work measurements were made on several occasions until the airflow distribution and work of breathing were confidently established. Various postures were then assumed and manoeuvres performed which were likely to influence cephalic venous pressure. Recording commenced together with the stimulus measurements were

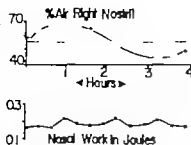

Fig. 2. Nasal cycle as percentage of respiratory air: the beam passes through right nasal cavity. Work of nasal breathing does not fluctuate with cycle but remains at about 0.2 Joules/litre during 4 hours.

made of nasal work of breathing and distribution of airflow immediately and at five minute intervals.

RESULTS

Results for the pattern of breathing, work of breathing and the nasal cycle were obtained from eleven normal subjects. Measurements were made of ten consecutive breaths every 10 min for four hours; some measurements were repeated and some rejected, which produced a total of 140 useable observations. The effects of changes in ventilation on work of nasal breathing were measured in a second group of twelve normal subjects. In the tables results are expressed as the mean (\bar{x}) \pm one standard deviation and n refers to the number of observations, each consisting of a group of 10 consecutive breaths.

Pattern of breathing. The pattern of breathing of normal subjects wearing a split mask and oropharyngeal tube shows some elevation of minute ventilation above expected values of 6–10 litres at complete rest (Cotes 1965) but is otherwise unremarkable (Table I).

Work of breathing at rest. The work of nasal breathing of the two nasal cavities combined remained constant in individual subjects at rest during periods as long as four hours at 0.20 ± 0.05 Joules/litre (Table II, Fig. 2) and the work of inspiration was 1.6 times that of

Work of nasal breathing and ventilation. Work of nasal breathing in the individual subject showed little change with variation in ventilation and breathing rate within the resting range (Fig. 3).

Nasal cycle. An alternating cycle of airflow between the two nasal cavities was clear to visual inspection as in Fig. 2. In ten of sixteen series of experiments the cycle was of 3–4 hours duration and the most marked fluctuation in airflow showed a ratio of 4:1 between the two sides alternately. In three subjects variation in distribution of airflow occurred but an obviously regular cycle was not recognised in three subjects variation was very slight.

Posture and venous pressure. Change from sitting to supine had no measurable effect on work of nasal breathing or on the distribution of airflow with six normal subjects. On the change to a lateral position from supine, airflow distribution altered to favour the uppermost side—this response was immediate and sustained but varied in magnitude even in individual subjects. On some occasions the lower nasal cavity became almost completely obstructed as much as 95% of the air passing through the uppermost nostril. The total work of nasal breathing increased in response to lateral posture change but the magnitude of this response was inconsistent also. It was felt that superimposition of the postural response on the nasal cycle could contribute to these irregularities. During the short periods of 20 min in which the postures were maintained the stabilising effect of the reciprocity of the cycle upon total work of nasal breathing was temporarily disrupted.

Table III. Inspiratory and expiratory work of nasal breathing in normal subjects ($n=11$).

	Joules/litre ($\bar{x} \pm S.D.$)
Inspired work	0.13 ± 0.04
Expired work	0.08 ± 0.02
Work ratio I/E	1.6

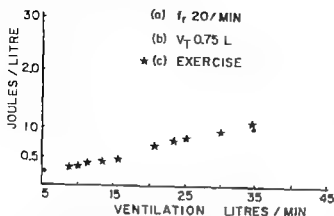

Fig. 3 Work of nasal breathing at (a) a constant frequency but increasing ventilation (b) constant tidal volume but increasing frequency (c) increasing ventilation induced by exercise. At physiological ventilation rates work is independent of frequency or tidal volume.

Unilateral jugular compression or valsalva manoeuvre produced no measurable effect whereas bilateral jugular compression and head hanging over the edge of the stretcher produced a marked increase in work of breathing. In some instances it was more than doubled but there was no change in distribution of airflow. Recovery to the previous resting state accompanied cessation of the manoeuvre and was almost immediate. Response and recovery were sufficiently rapid to be demonstrated in a 10 breath observation period which occupied less than one minute.

Vasoactive medication: Xylometazoline 0.1% abolished the nasal cycle, reduced total nasal work of breathing from a mean of 0.18 ± 0.02 to 0.05 ± 0.02 Joules/litre ($p < 0.05$) and the distribution of airflow coincided with the arithmetic mean of the observations taken over a proceeding lengthy period in each of six subjects tested. Metacholine abolished the nasal cycle and increased the work of nasal breathing in each of 2 subjects.

Nasal obstruction: Six patients with clinical nasal obstruction showed increased work of breathing at rest (Table 2) and in four of the patients obstruction was due to mucosal swelling; their work of nasal breathing was reduced to the normal range after local application of Xylometazoline 0.1%.

DISCUSSION

The curvilinear relationship between pressure and flow of respiratory air as it passes through the nose was recognised by Rohrer in 1915 and since that time many observers have made use of this aerodynamic relationship to quantify nasal obstruction to airflow. In general the most common nasal airway resistance methods either approximate the $P-V$ relationship throughout the respiratory cycle or select the relationship at a particular point of pressure or flow rate. In neither case has a consistent method been followed by different observers (Kern 1978; Cole 1976).

We have chosen to portray nasal impedance to respiratory airflow in terms of work of breathing (Butler 1960). We feel that this precise summation of $P-V$ relationships throughout the laminar and turbulent portions of the cycle during tidal breathing is unambiguous and allows estimation of flow resistive work throughout tidal breathing thus providing a useful assessment of impedance to airflow through the nose. Work is a clearly defined term in this context as distinct from resistance; it has meaning in the physiological economy of the body and it may be used to compare aerodynamically different airways. It should also be noted that use of the work of breathing avoids a problem raised by resistance measurements at a given flow rate when utilizing the split mask. For instance if a certain flow rate is used for the whole nose what appropriate rates should be chosen for the separate nostrils? Konno (1969) who employed a split mask, calculated resistance at a low flow rate of 0.1 litres/sec i.e. he used the more linear portion of the curve where the $P-V$ relationships are simple. However most of the respiratory airflow takes place in the region of turbulence (Knapp et al. 1970).

The two nasal cavities were examined separately and simultaneously without invading either with a plug or a probe (Konno 1969). The disadvantages of invading the nasal cavities are shown by the increases in resistance which follow application of slight stimuli such

as saline air jets cotton pledgets or even a nasal speculum (McLenn 1976). Each side normally manifests a constantly changing flow resistance brought about by vasoactivity and the degree of distension of the capacitance vessels of the nasal mucosa especially of the inferior turbinates (Stoksted, 1953; Malm 1974; Eccles, 1977).

Clinical observation and various methods of resistance measurement have demonstrated the cycling congestion and decongestion in each nasal cavity and its alternation with the opposite side since it was noted by Kayser almost a century ago. The two cycles may become irregular out of phase or otherwise disrupted by disease, postural change, altered venous pressure, vasoactive medication, allergens or other irritants (Ogura & Stoksted 1958). The manifestations were clearly verified by our technique which demonstrated ample sensitivity for detection and measurement of the flow resistive changes. We were also able to show a marked difference in energy expenditure between respiratory phases at rest, inspiratory flow resistive work was greater than that of expiration, a feature which is not evident from a study of the literature.

We demonstrated the separate flow resistive changes of the nasal cavities in terms of distribution of airflow and found them to be reciprocal in the majority of normal subjects; combined flow resistive work remained constant at 0.7 ± 0.05 Joules/litre over periods of several hours in normal individual subjects at rest. The stable level of the combined work of nasal breathing is maintained although the distribution in airflow between the two nasal cavities is constantly changing, because these changes are reciprocal. An increase in obstruction to airflow through one side is accompanied by a corresponding decrease in the other. Furthermore total nasal work of breathing shows little change with the moderate changes in ventilation of the resting subject (Fig. 3). Although both hyperventilation and exercise bring about changes in nasal resistance (Richerson and Seeborn 1968; Dallimore & Eccles 1977)

these were not evident in the ventilation ranges we employed. All three curves have a similar small inclination at resting levels. With increasing exercise the work of nasal breathing increases until mouth breathing occurs.

In healthy subjects at rest the magnitude of the work of nasal breathing determined by our methods is 0.2 Joules/litre by Butler's (1960) methods 0.3 Joules/litre and by his calculations which employed the formulae of Otis, Fenn & Rahn (1950) 0.26 Joules/litre. The work of nasal breathing of about 0.2–0.3 Joules/litre found by Butler (1960) and our selves exceeds the flow resistive work of the other airways combined during mouth breathing. This latter figure as obtained by several observers (Butler 1960; Hedstrand 1969; Ballantine et al. 1970) is about 0.1–0.2 Joules/litre. A change from mouth to nasal breathing at rest therefore increases total flow resistive work from 0.1–0.2 Joules/litre to 0.3–0.4 Joules/litre, a factor of two. The addition to the nasal passages of the remaining flow resistive components of the extra thoracic airways (trachea, larynx, pharynx) establishes respiratory airflow resistance as mainly extra thoracic and its proportion increases with increasing ventilation. The large resistive difference between the pulmonary and extra thoracic airways is due in part to turbulent air flow in the latter which causes an exponential increase with increasing flow rate, whereas the streamlined pulmonary airways with their enormous combined cross-sectional area and their slow and more laminar air flow provide much less resistance. Furthermore dynamic luminal changes of the major resistive segments of the extra thoracic airway (larynx, nose and mouth) augment the amplitude of their resistive contribution.

The present writers believe that the series of experiments outlined above indicate that the techniques they have described and employed provide a sensitive measure of nasal impedance to respiratory air flow. The results we have obtained are consistent with clinical and instrumental observations of the past and the

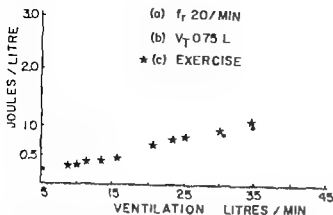

Fig. 3 Work of nasal breathing at (a) a constant frequency but increasing ventilation (b) constant tidal volume but increasing frequency (c) increasing ventilation induced by exercise. At physiological ventilation rates work is independent of frequency or tidal volume.

Unilateral jugular compression or valsalva manoeuvre produced no measurable effect whereas bilateral jugular compression and head hanging over the edge of the stretcher produced a marked increase in work of breathing. In some instances it was more than doubled but there was no change in distribution of airflow. Recovery to the previous resting state accompanied cessation of the manoeuvre and was almost immediate. Response and recovery were sufficiently rapid to be demonstrated in a 10 breath observation period which occupied less than one minute.

Vasoactive medication. Xylometazoline 0.1% abolished the nasal cycle, reduced total nasal work of breathing from a mean of 0.18 ± 0.02 to 0.05 ± 0.02 Joules/litre ($p < 0.05$) and the distribution of airflow coincided with the arithmetic mean of the observations taken over a proceeding lengthy period in each of six subjects tested. Metacholine abolished the nasal cycle and increased the work of nasal breathing in each of 2 subjects.

Nasal obstruction. Six patients with clinical nasal obstruction showed increased work of breathing at rest (Table 2) and in four of the patients obstruction was due to mucosal swelling; their work of nasal breathing was reduced to the normal range after local application of Xylometazoline 0.1%.

DISCUSSION

The curvilinear relationship between pressure and flow of respiratory air as it passes through the nose was recognised by Rohrer in 1915 and since that time many observers have made use of this aerodynamic relationship to quantify nasal obstruction to airflow. In general the most common nasal airway resistance methods either approximate the P/V relationship throughout the respiratory cycle or select the relationship at a particular point of pressure or flow rate. In neither case has a consistent method been followed by different observers (Kern 1978; Cole 1976).

We have chosen to portray nasal impedance to respiratory airflow in terms of work of breathing (Butler 1960). We feel that this precise summation of P/V relationships throughout the laminar and turbulent portions of the cycle during tidal breathing is unambiguous and allows estimation of flow resistive work throughout tidal breathing thus providing a useful assessment of impedance to airflow through the nose. Work is a clearly defined term in this context as distinct from resistance; it has meaning in the physiological economy of the body and it may be used to compare aerodynamically different airways. It should also be noted that use of the work of breathing avoids a problem raised by resistance measurements at a given flow rate when utilizing the split mask. For instance if a certain flow rate is used for the whole nose what appropriate rates should be chosen for the separate nostrils? Konno (1969) who employed a split mask calculated resistance at a low flow rate of 0.1 litres/sec i.e. he used the more linear portion of the curve where the P/V relationships are simple. However most of the respiratory airflow takes place in the region of turbulence (Knapp et al. 1970).

The two nasal cavities were examined separately and simultaneously without invading either with a plug or a probe (Konno 1969). The disadvantages of invading the nasal cavities are shown by the increases in resistance which follow application of slight stimuli such

as saline air jets cotton pledgets or even a nasal speculum (McLean 1976). Each side normally manifests a constantly changing flow resistance brought about by vasoactivity and the degree of distension of the capacitance vessels of the nasal mucosa especially of the inferior turbinates (Stoksted 1953; Malm 1974; Eccles, 1977).

Clinical observation and various methods of resistance measurement have demonstrated the cycling congestion and decongestion in each nasal cavity and its alternation with the opposite side since it was noted by Kayser almost a century ago. The two cycles may become irregular out of phase or otherwise disrupted by disease postural change altered venous pressure vasoactive medication allergens or other irritants (Ogura & Stoksted 1958). The manifestations were clearly verified by our technique which demonstrated ample sensitivity for detection and measurement of the flow resistive changes. We were also able to show a marked difference in energy expenditure between respiratory phases at rest, inspiratory flow resistive work was greater than that of expiration a feature which is not evident from a study of the literature.

We demonstrated the separate flow resistive changes of the nasal cavities in terms of distribution of airflow and found them to be reciprocal in the majority of normal subjects; combined flow resistive work remained constant at $0. \pm 0.03$ Joules/litre over periods of several hours in normal individual subjects at rest. The stable level of the combined work of nasal breathing is maintained although the distribution in airflow between the two nasal cavities is constantly changing because these changes are reciprocal. An increase in obstruction to airflow through one side is accompanied by a corresponding decrease in the other. Furthermore total nasal work of breathing shows little change with the moderate changes in ventilation of the resting subject (Fig. 3). Although both hyperventilation and exercise bring about changes in nasal resistance (Richerson and Seebohm, 1968; Dallimore & Eccles 1977)

these were not evident in the ventilation ranges we employed. All three curves have a similar small inclination at resting levels. With increasing exercise the work of nasal breathing increases until mouth breathing occurs.

In healthy subjects at rest the magnitude of the work of nasal breathing determined by our methods is 0.1-0.3 Joules/litre by Butler's (1960) methods 0.3 Joules/litre and by his calculations which employed the formulae of Otis Fern & Rahn (1950) 0.1-0.6 Joules/litre. The work of nasal breathing of about 0.1-0.3 Joules/litre found by Butler (1960) and ourselves exceeds the flow resistive work of the other airways combined during mouth breathing. This latter figure as obtained by several observers (Butler 1960; Hedstrand 1969; Ballantine et al. 1970) is about 0.1-0.2 Joules/litre. A change from mouth to nasal breathing at rest therefore increases total flow resistive work from 0.1-0.2 Joules/litre to 0.3-0.4 Joules/litre a factor of two. The addition to the nasal passages of the remaining flow resistive components of the extra thoracic airways (trachea larynx pharynx) establishes respiratory airflow resistance as mainly extra thoracic and its proportion increases with increasing ventilation. The large resistive difference between the pulmonary and extra thoracic airways is due in part to turbulent air flow in the latter which causes an exponential increase with increasing flow rate whereas the streamlined pulmonary airways with their enormous combined cross-sectional area and their slow and more laminar air flow provide much less resistance. Furthermore dynamic luminal changes of the major resistive segments of the extra thoracic airway (larynx nose and mouth) augment the amplitude of their resistive contribution.

The present writers believe that the series of experiments outlined above indicate that the techniques they have described and employed provide a sensitive measure of nasal impedance to respiratory air flow. The results we have obtained are consistent with clinical and instrumental observations of the past and the

techniques provide a useful tool for application to a wider field of respiratory airflow phenomena in the extra thoracic airway phenomena which are usually ignored in respiratory function assessment

ACKNOWLEDGEMENT

The authors would like to express their gratitude to Oscar Fastag for constructing the computer interface and writing the computer programs

ZUSAMMENFASSUNG

Die Arbeit von Nasenatmung wurde bei Menschen als eine Messung von Widerstand gegen den Atemluftfluß festgesetzt. Die Nasenhöhlen wurden separat und gleichzeitig mit einer geschnittenen Maske betrachtet. Fluß und Drucksignale wurden einem Mikroprozessor übermittelt für augenblickliche Ausrechnung und Abdruck der Atemungsvolumen und der Nasenatmungsarbeit. Ein alternierender widerstandsfähiger Nasenzyklus von drei bis vier Stunden zeigte sich bei der Mehrheit von normalen ruhenden Menschen. Wechselwirkung der widerstandsfähigen Wechsel jeder Nasenhöhle hielt eine unveränderte ganzliche Nasenatmung von um 0,1 Joules/l. Mäßige Wechsel der Atemungshäufigkeit und des Atemungsvolumens hatten kleinen Einfluß auf die Arbeit. Einatmungsarbeit war 1,6 mehr als die Ausatmungsarbeit. Die Vergrößerungen in der Widerstandsfähigkeit des abhängigen Nasenlochs sah man wenn das Individuum auf der Seite lag. Vergrößerung im venösen Druck im Kopf und pathologische Nasenhinderung vergrößerten die Arbeit der Nasenatmung.

REFERENCES

- Ballantine T V N, Proctor H J & Brouward N D
1970 The work of breathing. *Ann Surg* 171 590
Butler J 1960 The work of breathing through the nose
Clin Sci 19 55

- Cole P 1976 The extra thoracic airways. *J Otolaryngol* 5 74
Cotes J E 1974 *Lung function*. Blackwell, Oxford.
Dallimore N S & Eccles, R 1977 Changes in intranasal resistance associated with exercise. Hyperventilation and rebreathing. *Acta Otolaryngol* (Stockh) 416.
Eccles R 1977 Cyclic changes in human nasal resistance to airflow. *J Physiol* 277 75P
Hedstrand V 1969 Mechanical work of breathing in normal subjects analysed with a computer technique. *Scand J Clin Lab Invest* 24 83
Kayser R 1887 Bedeutung der Nase und der menschlichen Atemweg für die Respiration. *Pflügers Arch* (J Physiol) 41
Kern E B 1978 Standardisation of rhinomanometry. *Rhinology* 15 115
Knapp J Z, Kuschner H K & Connell J T 1979 A non-linear model for nasal flow resistance. *ACEMB* Washington No 1970.
Koano A 1969 Air flow resistance in the nasal cavity. Bilateral rhinometry. *Jap J Otol* 77 49
Malm L 1974 Physiological and pharmacological studies of the cat's nasal vessels. Thesis based on 5 papers. Malmö and Lund
McLean J A et al 1976 The effect of topical vasoconstrictors on nasal airway resistance. *J Allergy Clin Immunol* 58 663
Ogura J H & Stoksted P 1978 Rhinomanometry: some rhinologic diseases. *Laryngoscope* 88, 2001
Otis A B, Fern W O & Rahn H 1950 Mechanical breathing in men. *J Appl Physiol* 3 97
Richerson H B & Seebohm P M 1968 Nasal response to exercise. *J Allergy* 41 769
Stoksted P 1973 Measurement of resistance of the airways during respiration at rest. *Acta Otolaryngol* (Stockh) Suppl 109 143

P Cole
The Gage Research Institute
University of Toronto
3 College St
Toronto
Canada

TOTAL INFORMATION from Language and Language Behavior Abstracts

Lengthy informative English abstracts—regardless of source language—which include authors' mailing addresses.

Complete entries—author name, book review subject, and periodical source at your fingertips

Noncross advertisements for books and journals of interest to language practitioners

NOW over 1200 periodicals searched from 40 countries—in 32 languages—from 23 disciplines

Complete copy service for most articles

ACCESS TO THE WORLD'S STUDIES ON LANGUAGE—IN ONE CONVENIENT PLACE!

What's the alternative?

Time consuming manual search through dusty incomplete archives

Limited access to foreign and specialized sources

Need for professional translators to restrain informed

Make sure YOU have access to

LANGUAGE AND LANGUAGE BEHAVIOR ABSTRACTS when you need it

For complete information about current and back volumes, write to: P.O. Box 22208, San Diego, CA 92122, U.S.A.



techniques provide a useful tool for application to a wider field of respiratory airflow phenomena in the extra thoracic airway phenomena which are usually ignored in respiratory function assessment

ACKNOWLEDGEMENT

The authors would like to express their gratitude to Oscar Fastag for constructing the computer interface and writing the computer programs.

ZUSAMMENFASSUNG

Die Arbeit von Nasenatmung wurde bei Menschen als eine Messung von Widerstand gegen den Atemluftfluß festgesetzt. Die Nasenhöhlen wurden separat und gleichzeitig mit einer geschnittenen Maske betrachtet. Fuß und Drucksignale wurden einem Mikroprozessor übermittelt für augenblickliche Ausrechnung und Abdruck der Atemungsvolumen und der Nasenatmungsarbeit. Ein alternierender widerstandsfähiger Nasenzyklus von drei bis vier Stunden zeigte sich bei der Mehrheit von normalen ruhenden Menschen. Wechselwirkung der widerstandsfähigen Wechsel jeder Nasenhöhle hielt eine unveränderte ganzliche Nasenatmung von um 0.2 Joules/l. Mäßige Wechsel der Atemungshäufigkeit und des Atemungsvolumens hatten kleinen Einfluß auf die Arbeit. Einatmungsarbeit war 1.6 mehr als die Ausatmungsarbeit. Die Vergrößerungen in der Widerstandsfähigkeit des abblugigen Nasenlochs sah man wenn das Individuum auf der Seite lag. Vergrößerung im venösen Druck im Kopf und pathologische Nasenhemmung vergrößerten die Arbeit der Nasenatmung.

REFERENCES

- Ballantine T V N Proctor H J & Broussard N D 1970 The work of breathing. *Ann Surg* 171 490
Butler J 1960 The work of breathing through the nose. *Clin Sci* 19 35

- Cole P 1976 The extra thoracic airways. *J Otol* 5 74
Cotes J E 1975 *Lung function*. Blackwell Oxford
Dallimore N S & Eccles R 1977 Changes in nasal resistance associated with exercise, hyperinflation and rebreathing. *Acta Otolaryngol (Stock)* 416
Eccles R 1977 Cycle changes in human nasal resistance to airflow. *J Physiol* 272 75P
Hedstrand V 1969 Mechanical work of breathing: normal subjects analysed with a computer technique. *Scand J Clin Lab Invest* 24 83
Hayser R 1887 Bedeutung der Nase und der Atemungsweg für die Respiration. *Pflügers Arch/Er Physiol* 141
Hern E B 1978 Standardisation of rhinomanometry. *Rhinology* 15 115
Knapp J Z Kustner H K & Connell J T 1970 A non-linear model for nasal flow resistance. ACERTB Washington, Nov 1970
Kornio A 1969 Air flow resistance in the nasal cavity. Bilateral rhinometry. *Jap J Otol* 7 49
Malm L 1974 Physiological and pharmacological studies of the cat's nasal cavity. Thesis based on 4 papers. Malmö and Lund
McLean J A et al 1976 The effect of topical isoproterenol on nasal airway resistance. *J Clin Immunol* 38 463
Ogura J H & Stoksted P 1978 Rhinomanometry in some rhinologic diseases. *Laryngoscope* 88 2004
Otis A B Fenn W O & Rahn H 1950 Mechanical breathing in men. *J Appl Physiol* 4 97
Richardson H B & Seeborn P M 1968 Nasal airway response to exercise. *J Allergy* 41 269
Stoksted P 1953 Measurement of resistance of the nasal airway during respiration at rest. *Acta Otolaryngol (Stock)* Suppl 109 143

P. CH

The Gage Research Institute
University of Toronto
223 College St
Toronto
Canada

TOTAL INFORMATION from

Language and Language Behavior Abstracts

Lengthy informative English abstracts—regardless of source language—which include authors' mailing addresses

Complete indexes—author, subject, book review, subject, and periodical sources at your fingertips

Numerous advertisements for books and journals of interest to language practitioners

NOW over 1200 periodicals searched from 40 countries—in 32 languages—from 25 disciplines

Complete copy service for most articles

ACCESS TO THE WORLD'S STUDIES ON LANGUAGE—IN ONE CONVENIENT PLACE!

What's the alternative?

Time-consuming manual search through dusty incomplete archives

Limited access to foreign and specialized sources

Need for professional translators to remain informed

Make sure YOU have access to
LANGUAGE AND LANGUAGE BEHAVIOR ABSTRACTS when you need it

For complete information, best current and back volumes, write to: P.O. Box 22206, San Diego, CA, 92122, USA.



Plasti-Pore® Implants.

Exclusively from Richards

Richards Plasti-Pore has proven to be an excellent implant material that has been used successfully in many otological prostheses. The high density polyethylene has a porous structure that allows the ingrowth of soft tissue. This tissue ingrowth enhances the fixation of otological implants and reduces the likelihood of loosening, migration, and expulsion. Plasti-Pore material is also useful in reconstructive surgery as a tissue-inviting replacement for diseased bone or tissue voids.



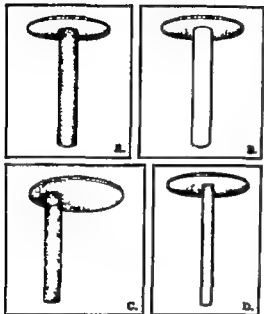

TORP® Implants

(Total Ossicular Replacement Prothesis)

A. Shea® TORP Implant

Used to replace the entire ossicular chain. Placed from the oval window to the drum. Broad surface prevents tilting and distributes pressure over a larger area.

B. Shea® Plasti-Pore and Teflon® TORP

Designed for cases in which a tissue-inviting material is needed beneath the drum and a solid Teflon® shaft in the oval window. The flange is Plasti-Pore.

Made for John J. Shea, M.D. Memphis, Tennessee

C. Austin® Off-Centered TORP

Modification of the Plasti-Pore columella provides a direct—rather than angled—union between footplate and prosthesis.

Made for David F. Austin, M.D. Chicago, Illinois

D. Causse® Modification of Shea TORP

Offers the same unique features of the basic columella design, but with a slimmer shaft.

Made for Jean R. Causse, M.D. Geneva, France

PORP Implants

(Partial Ossicular Replacement Prothesis)

A. Richards PORP®

Designed to replace the ossicular chain from the drum to the stapes. Hollow post accommodates the stapes, and broad-faced flange interfaces the tympanum.

Made for Ralph Capriles, M.D. Pittsburgh, Pennsylvania

B. Robinson® PORP®

Features an elliptical head which helps to deter impingement on the posterior auditory canal. Socket-type cup seats on the stapes superstructure.

Made for Wendell Robinson, M.D. Providence, Rhode Island
Registered trademark of Wendell Robinson

C. Modified Plasti-Pore PORP®

Offers visibility of the stapes superstructure through the culminated stem.

Made for Leslie J. Beck, M.D. Chicago, Illinois

D. Off-Centered Plasti-Pore PORP

Off-center position of shaft provides direct (rather than angled) stapes-to-tympanum placement.

Cannulated shaft allows visibility of stapes during surgery.

E. Grate® Malleus-To-Stapes Strut

Reduced upper portion conforms to the shape of the malleus. Hollow post seats on the stapes superstructure.

Made for M. R. Grate, M.D. Tallahassee, Florida

F. Shea® Plasti-Pore Strut

Reduced portion fits the shape of the malleus. Portion that rests on the footplate can be trimmed for a more conforming fit.

Made for M. Coyte Shea, Jr. M.D. Memphis, Tennessee





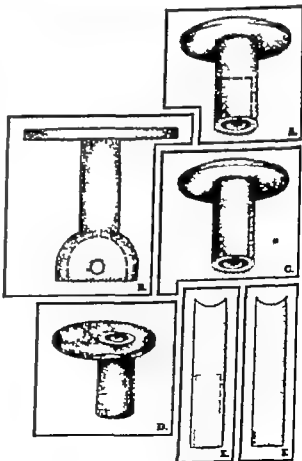

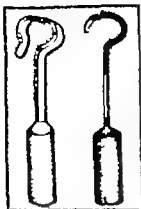

Piston Design Implant

Plasti-Pore Piston

with Armstrong-style Platinum Ribbon Loop
or Stainless Steel Wire Loop

Plasti-Pore Piston allows soft tissue ingrowth for stabilization of the implant in the oval window niche or tissue graft. Platinum ribbon loop facilitates closure; flat cross-section provides wide area of contact to discourage post movement. Similar prostheses available with round, Stainless Steel wire loop.

Other Plasti-Pore Products

A. Oval Window Seal

The Plasti-Pore disc acts as a collar for the end of the piston, helping to provide seal over the oval window and restrict to discourage tissues to grow back over the window and up to the piston.

B. Plasti-Pore Bobbin Drain Tube

The combination of the bobbin design and Plasti-Pore material results in a long-term ventilation. Teflon lining helps to prevent tissue growth and clogging of the lumen and seal.

C. Armstrong® Teflon®

Plasti-Pore Drain Tube

The Armstrong Teflon Drain Tube is modified in the version with Plasti-Pore sleeve encasing the lumen. Beveled flange at Teflon.

Write for: W. Armstrong, M.D. Clinician, South Carolina.

D. Plasti-Pore Reconstruction Disc

Plasti-Pore discs of varying sizes provide tissue-mating replacement for tissue voids. Especially suited for radical mastoid surgery to restore contour.



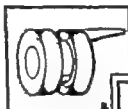

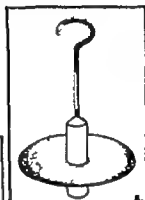

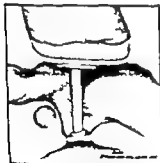

TORP Implant



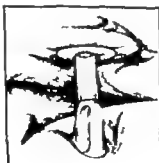

PORP Implant



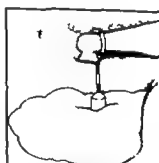

Piston Design Implant

Plasti-Pore and TORP are registered trademarks.
Richards Manufacturing Co. Inc.

Model: registered trademark, the St. Paul Company

Richards Manufacturing Co. Inc. 1979
All rights reserved.

RICHARDS
Memphis Tennessee 38118 U.S.

Sales and Distribution Centers: MEMPHIS, TORONTO,
TUTTLEBORN, W. GERMANY, PARIS, MILANO, SAO PAULO,
IN SCANDINAVIA, Richards Scandinavia AB, Box 8300,
S-402 24, GÖTEBORG S, SWEDEN. Telefon 031-67 02 13

A world of information at your fingertips

Excerpta Medica



Abstract Journal

Otorhinolaryngology

The information in this journal is organized on an anatomical basis with separate chapters for each part of the body falling within the otorhinolaryngological area. Particular attention is also given to the skull face and mouth (including the teeth tongue salivary glands etc.) and there are special chapters for hearing speech disorders phoniatrics and otorhinolaryngological anesthesia.

Annual subscription rate US\$ 201.50/Dfl. 494.00 Postage included
Quotations on back volumes will be provided on request
The Dutch Guilder price is definitive

Excerpta Medica

P.O. Box 1126 1000BC AMSTERDAM The Netherlands



Robert S Pollack (San Francisco, California)

Tumor Surgery of the Head and Neck



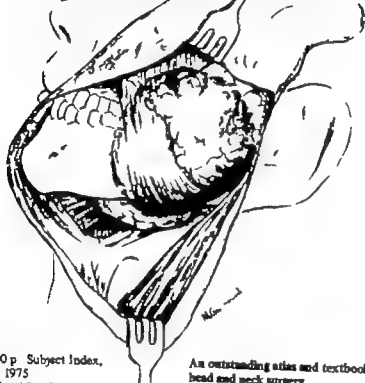

X + 200 p. Subject Index,
90 fig. 1975
SF 73 - / DM 70 - /
approx. US \$ 26.75
ISBN 3-8055-2097-1

*An outstanding atlas and textbook of
head and neck surgery*

*Includes carefully prepared chapters on
radiation therapy versus surgery
diagnostic and therapeutic use of radio-
active isotopes, chemotherapy and care
of the advanced cancer patient.*

*This book is a valuable addition to the
library of the trainee, resident surgeon,
and the practicing physician.*

The illustrative material is excellent.



■ Karger
Basel München Paris London
New York Sydney

amplaid 702

compliance and acoustic reflex meter

Compliance
Contralateral reflex
Ipsilateral reflex

direct reading
compliance meter

pressure range from
- 500 mm H₂O to
+ 500 mm H₂O with
automatic pressure
limits

digital store of
maximum compliance
value to existing
acoustic reflex
measurements

entirely linear
calibration of put/output
function over the entire
compliance range
(0 to 6 cc)

direct reading reflex
meter in variation of
the maximum compliance
value

50 contralateral and
ipsilateral reflex eliciting
pure tone stimuli
(0.5, 1, 2, and 4 K Hz) and
broad band noise as well
as low and high-pass
filtered noise

microprobe incorporating
all transducers and large
selection of tips to fit all
ears

output to X-Y plotter
and strip-chart recorder



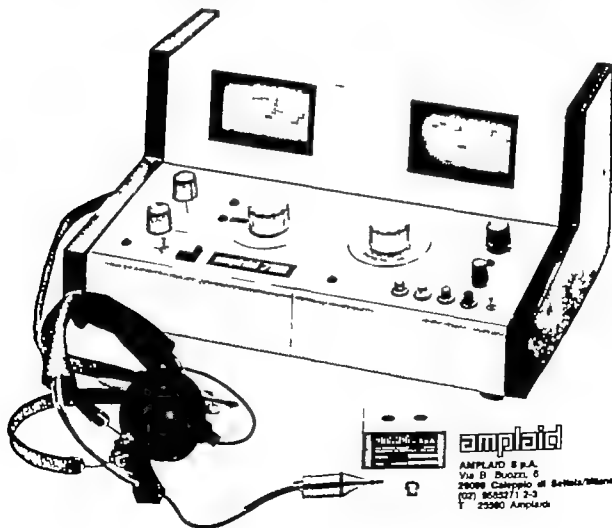

amplaid

AMPLAID S.p.A.
Via B. Buozzi, 6
20086 Calepio di Sesto/Milano Italy
(02) 855371/2-3
T. 25360 Amplaid

re 251 Table 4

column headings were misplaced and there were also two errors on line 3 in the bottom. The corrected table should read

Table IV Nystagmus parameters representing the time course of the response from the beginning of acceleration to the end of secondary nystagmus

	Correlation with log ₁₀ age (or age) ¹	Mean \pm S.D.	
		23 infants ²	23 children ²
sk (maximum) value of slow component shift			
Displacement (deg per beat)	-0.35 ^a (-0.43) ^b	50.6 \pm 17.1	39.0 \pm 15.6 ^a
Latency from beginning acceleration (sec)	0.47 ^b	12.0 \pm 4.0	16.7 \pm 6.3 ^b
sk (maximum) value of slow component velocity primary nystagmus			
Velocity (deg/sec)	-0.20	90.9 \pm 32.7	76.6 \pm 16.0
Latency from beginning acceleration (sec)	0.43 ^b	14.0 \pm 2.0	15.7 \pm 1.7 ^b
sk (maximum) value of slow component shift secondary nystagmus			
Displacement (deg per beat)	0.56 ^a	34.4 \pm 5.8	40.0 \pm 6.6 ^b
Latency from beginning acceleration to end of primary nystagmus (sec)	0.53 ^a (0.46) ^a	3.9 \pm 3.5	8.5 \pm 4.5 ^a
Latency from beginning acceleration to start of secondary nystagmus (sec)	0.75 ^a	36.2 \pm 5.9	48.5 \pm 7.4 ^a
sk (maximum) value of a slow component shift displacement, secondary nystagmus			
Displacement (deg per beat)	-0.32 ^a (-0.41) ^b	33.2 \pm 14.8	27.2 \pm 10.7
Latency from beginning acceleration (sec)	0.56 ^a	67.9 \pm 12.1	92.1 \pm 18.7 ^a
sk (maximum) value of slow component velocity secondary nystagmus			
Velocity (deg/sec)	-0.43 ^b	38.3 \pm 31.1	39.2 \pm 6.0 ^a
Latency from beginning acceleration (sec)	0.47 ^b	68.1 \pm 16.9	98.1 \pm 32.4 ^a
Latency from beginning acceleration to end of secondary nystagmus (sec)	0.71	125.1 \pm 23.5	174.1 \pm 23.2 ^a

¹ The linear correlation coefficient was calculated after log transformation of age except in those instances where the scattergrams suggested a linear relationship between the nystagmus parameter and age. The majority of nystagmus parameters in this table showed an exponential relationship to age.

² The probability that r is significantly different from zero (two-sided test) is: * <0.05; ** <0.01; *** <0.001.

Under 14 months old

Over 2 years old.

The probability that the differences between the means of the infants and those of the children are significant, using two-sample t -test with separate variances and an approximate degree of freedom solution (two-sided test) is:

* 0.05 < 0.01 < 0.001

age 253 line 12

The word "changes" should read "change"

age 255 line 12

The word "no" should read "to"

age 256 6th reference

Hornrubia should read "Hornrubia"

AUDIOLOGIC FINDINGS AFTER STEREOTACTIC RADIOSURGERY IN NINE CASES OF ACOUSTIC NEURINOMAS

Anita Hirsch Georg Norén^a and Henry Anderson

From the ^aDepartment of Audiology and the ^bDepartment of Neurosurgery
Karolinska Sjukhuset Stockholm, Sweden

(Received October 17 1978)

Abstract. Nine cases of acoustic neuromas were treated by stereotactic radiosurgery between 1969 and 1974. The follow-up period can now be regarded as sufficiently long for preliminary evaluation of the results. An arrest of growth or shrinkage of the tumour was observed in 4 of the 9 cases. In one case open surgery was performed 2 years after irradiation and histological examination showed regressive changes of the type expected after irradiation. Audiological examination revealed that in the majority of cases radiosurgery could be performed without causing serious damage to the hearing function. The average hearing loss present before treatment decreased on average only 20.0 dB in the most successful 7 cases. None of the patients suffered facial nerve involvement. In small and medium-sized acoustic tumours the method offers a satisfactory therapeutic alternative worthy of consideration.

Anatomical experience and improved techniques in oto- and neurosurgery have made it possible to carry out total removal of acoustic neuromas with low mortality rate and in the majority of cases with a functional preservation of the facial nerve and in a few cases also of hearing ability. At the same time advances in audiology and radiology have made it possible to make an early diagnosis before the acoustic nerve has suffered severe damage and at a stage when the tumour still is likely to be small and removal comparatively easy.

In his series of 200 cases House (1968) reports the results in 24 cases of small and medium-sized tumours operated on with the middle fossa approach. The hearing was reported 'saved' in 7 cases and in 14 the facial nerve function was also preserved. Glasscock et al (1978) in tumours of the same size and with the same surgical approach succeeded in maintaining some hearing in 6 out of 19 specific attempts. The authors report good facial

function in one of these cases and no facial weakness in another which has to be interpreted as some degree of facial nerve dysfunction in the remaining 11 cases. Yasargil et al (1977) and DiTulio et al (1978) report preserved facial nerve function in about 80% of cases of small and medium-sized acoustic tumours (30 and 34 cases respectively) removed by micro-neurosurgery. In 2 cases the hearing was preserved. With respect to preserved facial nerve function good results have been reported with the translabyrinthine approach (Palva et al 1978) but as the organ of hearing is here intentionally sacrificed this method is of little interest in connection with the present study.

Even under the best conditions open intracranial surgery of all descriptions is accompanied by a certain risk of serious complications. As long as surgical removal of acoustic tumours irrespective of approach seems in the majority of cases likely to cause total or severe impairment to hearing and involves a not insignificant risk of facial nerve dysfunction, the search for alternative treatment procedures is desirable.

This paper deals with the results in the first nine cases of acoustic neuromas treated by stereotactic radiosurgery (Leksell 1971a).

METHODS

Audiological investigation included pure tone audiometry speech discrimination test, Fow-

This investigation was supported by research grant from 'Stiftelsen Tystra Skolan' Stockholm, Sweden.

Table 1 The result of the preoperative audiological tests and ENG examinations of the nine irradiated cases

Case no.	Age	Threshold (dB)	Dror score (%)	Fowler's test	Tone decay	Stapedius reflex test		Caloric response
						Threshold	Decay	
1	34	55	70	Recr	Normal	Elevated	(*)	Reduced
2	47	55	70	Recr	Normal	Elevated	Normal	Reduced
3	55	32	64	No recr	Abnormal	Elevated	(*)	Absent
4	44	28	100	Recr	Normal	Elevated	Pathol.	Normal
	49	20	96	Recr	Normal	Elevated	Pathol.	Reduced
6	57	45	78	Recr	Normal	Elevated	Pathol.	Reduced
7	55	55	58	No recr	Abnormal	Elevated	(*)	Absent
8	40	42	2	Recr	Abnormal	Elevated	(*)	Reduced
9	61	55	40	No recr	Normal	Elevated	Pathol.	Normal

*Threshold: Tone threshold given as mean of test frequencies 0.5, 1 and 2 kHz.

Test not applicable due to elevation of reflex threshold.

The aim when planning the treatment was to irradiate the periphery of the neurinoma with approximately 50% of the central dose: 50 to 100 Gy in this series. This was accomplished by making the periphery coincide as closely as possible with the steepest part of decline of the radiation field thus minimizing the dose to structures in the vicinity. In order to fulfil these demands, tumours of a size not exceeding about 1.5 cm were preferred for this series. This limitation refers to the gamma unit I which was taken into use in 1967. Gamma unit II (introduced 1975) which has a larger almost spherical field of radiation, was used for re-irradiation in two of the cases.

By using plain X-rays, pneumoencephalograms and in some of the cases metrizamide cisternograms (Grepe 1975) the exact localization and extension of the tumour was determined.

MATERIAL

Nine cases of acoustic neuromas, 5 women and 4 men (age range 21 to 61 years) were treated during 1969-74 in gamma unit I. Three tumours were left-sided and 6 right-sided. In one patient (case no. 1) with Recklinghausen's disease and bilateral tumours, the smaller tumour on the right side was treated in gamma unit I and the contralateral tumour later treated in gamma unit II. In 7 cases the primary symptoms were hearing loss and/or

tinnitus: one patient complained of vertigo and one showed trigeminal symptoms.

The results of preoperative audiological tests and ENG examinations are shown in table 1. From the table it is evident that conventional tests of speech discrimination, ABLB and tone decay test had low diagnostic value. In contrast to stapedius reflex measurements which identified every case.

RESULTS

The follow-up period after irradiation is now 4 to 9 years. In Table II hearing function pro-

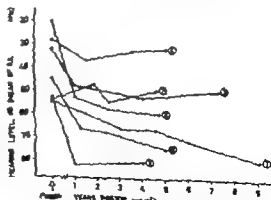

Fig. 3 Preoperative tone threshold values and post-operative course of hearing in 7 of the 9 irradiated cases (case no. 1 is circles). Excluded are case no. 2, which was scheduled to open neurosurgery followed by total debulking, and case no. 8 where the irradiation hit the tumour extensively (see text).

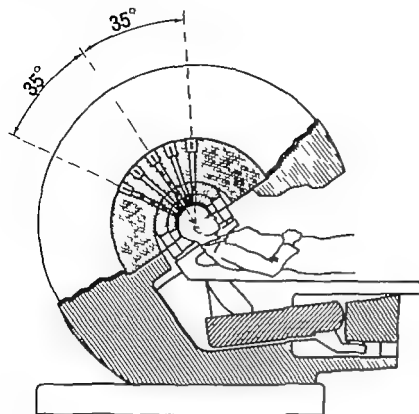

Fig. 1 The gamma unit

ler test (ABLB) tone decay test and stapedius reflex measurements including reflex decay test. The reflex measurements were made using the technique described by Anderson (1969).

The Fowler test was regarded as positive if an imbalance of 15 dB or more was recorded (mean at 0.5, 1.0 and 2.0 kHz or applicable test frequencies from these). In the threshold decay test the corresponding requirement was a threshold shift of more than 25 dB at 2.0 kHz or more than 15 dB at 1.0 kHz. The stapedius reflex threshold was regarded as elevated if more than three of the six test frequencies outranged that of normal distribution (Anderson & Wedenberg 1968). Reflex decay was classified pathological when the half life of the response amplitude was below 5 sec on stimulation with 0.5 and 1.0 kHz, 10 dB above the individual reflex threshold (Anderson et al. 1970).

The tumours were irradiated according to the technique described by Leksell (1951, 1971b) by 179 gamma radiating ^{60}Co sources arranged as a part of a sphere (Fig. 1). All

beams run through a system of collimators cross-firing at the centre of the sphere giving rise at this point to a very well-defined field of radiation characterized by an extremely steep dose gradient (Fig. 2). By means of a fixation device attached to the head the patient was positioned in the apparatus in such a way that the field of radiation coincided exactly with the target point, the tumour.

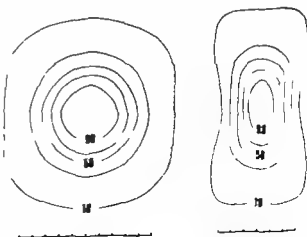

Fig. 2 Frontal (left) and sagittal sections of the dose distribution of the gamma unit. The numbers indicate the relative dose in per cent. Scale in mm.

Table 1 The result of the preoperative audiological tests and ENG examinations of the nine treated cases

Case no	Age	Threshold (dB)	Discr score (%)	Fowler's test	Tone decay	Stapedius reflex test		Caloric response
						Threshold	Decay	
1	34	35	70	Recr	Normal	Elevated	(*)	Reduced
	47	33	70	Recr	Normal	Elevated	Normal	Reduced
3	55	37	64	No recr	Abnormal	Elevated	(*)	Absent
4	4	28	100	Recr	Normal	Elevated	Pathol.	Normal
5	49	20	96	Recr	Normal	Elevated	Pathol.	Reduced
6	57	45	78	Recr	Normal	Elevated	Pathol.	Reduced
7	35	35	58	No recr	Abnormal	Elevated	(*)	Absent
8	49	42	2	Recr	Abnormal	Elevated	(*)	Reduced
9	61	53	40	No recr	Normal	Elevated	Pathol.	Normal

Threshold: Tone threshold given as mean of test frequencies 0.5, 1 and 2 kHz.

Test not applicable due to elevation of reflex threshold.

The aim when planning the treatment was to irradiate the periphery of the neurinoma with approximately 50% of the central dose 50 to 100 Gy in this series. This was accomplished by making the periphery coincide as closely as possible with the steepest part of decline of the radiation field thus minimizing the dose to structures in the vicinity. In order to fulfil these demands, tumours of a size not exceeding about 1.5 cm were preferred for this series. This limitation refers to the gamma unit I which was taken into use in 1967. Gamma unit II (introduced 1975) which has a larger almost spherical field of radiation was used for re-irradiation in two of the cases.

By using plain X-rays, pneumoencephalograms and in some of the cases metrizamide cisternograms (Grepe 1975) the exact localization and extension of the tumour was determined.

MATERIAL

Nine cases of acoustic neuromas, 5 women and 4 men (age range 23 to 61 years) were treated during 1969-74 in gamma unit I. Three tumours were left sided and 6 right sided. In one patient (case no. 1) with Recklinghausen's disease and bilateral tumours the smaller tumour on the right side was treated in gamma unit I and the contralateral tumour later treated in gamma unit II. In 7 cases the primary symptom was hearing loss and/or

tinnitus; one patient complained of vertigo and one showed trigeminal symptoms.

The results of preoperative audiological tests and ENG examinations are shown in table I. From the table it is evident that conventional tests of speech discrimination, ABLB and tone decay test had low diagnostic value. In contrast to stapedius reflex measurements which identified every case.

RESULTS

The follow-up period after irradiation is now 4 to 9 years. In Table II hearing function pre-

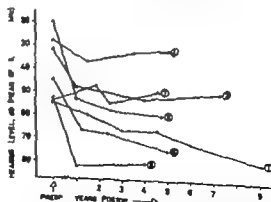

Fig. 3. Postoperative tone threshold values and postoperative course of hearing in 7 of the 9 irradiated cases (case no. 1 in circles). Excluded are case no. 2, which was subjected to open microsurgery followed by total deafness, and case no. 8 where the irradiation hit the tumour eccentrically (see text).

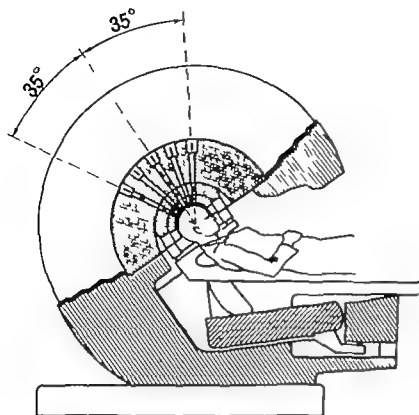

Fig 1 The gamma unit

ler test (ABLB) tone decay test and stapedius reflex measurements including reflex decay test. The reflex measurements were made using the technique described by Anderson (1969).

The Fowler test was regarded as positive if an imbalance of 15 dB or more was recorded (mean at 0.5, 1.0 and 2.0 kHz or applicable test frequencies from these). In the threshold decay test the corresponding requirement was a threshold shift of more than 25 dB at 2.0 kHz or more than 15 dB at 1.0 kHz. The stapedius reflex threshold was regarded as elevated if more than three of the six test frequencies outranged that of normal distribution (Anderson & Wedenberg 1968). Reflex decay was classified pathological when the half life of the response amplitude was below 5 sec on stimulation with 0.5 and 1.0 kHz, 10 dB above the individual reflex threshold (Anderson et al 1970).

The tumours were irradiated according to the technique described by Leksell (1951, 1971b) by 179 gamma-radiating ^{60}Co sources arranged as a part of a sphere (Fig 1). All

beams run through a system of collimators cross-firing at the centre of the sphere giving rise at this point to a very well-defined field of radiation characterized by an extremely steep dose gradient (Fig 2). By means of a fixation device attached to the head the patient was positioned in the apparatus in such a way that the field of radiation coincided exactly with the target point, the tumour.

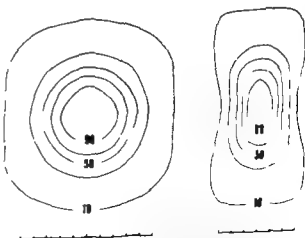

Fig 2 Frontal (left) and sagittal sections of the dose distribution of the gamma unit. The numbers indicate the relative dose in per cent. Scale in mm.

	Facial nerve loss	Side effects	Return to normal life
	N	No	Yes, hearing aid on op. ear
	No	No	Yes
I	No	N	Yes
	No	Tingling in the cheek	Yes
yr	No	N	Yes, hearing aid on op. ear
yr	No	N	Yes
n	No	No	Yes
n	No	No	Yes

1 3 5 7 and 9) In 2 cases (nos. 4 and 8) there was an initial growth which was arrested by further irradiation. During the first year of observation one neurinoma showed an enlargement from 9 to 10 mm. after which the growth ceased (case no. 6).

The 8 cases treated by stereotactic surgery only are unlikely to require further treatment, the patients have resumed a normal life and none have a facial nerve involvement.

DISCUSSION

The open surgical treatment of acoustic neurinomas has in the hands of a limited number of skilled oto- and neurosurgeons reached a high degree of perfection. Radical removal is the rule even in the case of large tumours. The facial nerve function can often be preserved. However with respect to maintained hearing function the outcome seems rather

hazardous despite anatomical preservation of the cochlear nerve.

The results in the present series show that it is possible to treat acoustic neurinomas by stereotactic radiosurgery with arrest of growth and even shrinkage of the tumour. The experience gained in this first study indicates that this method offers a promising alternative to traditional surgery in cases of small and medium-sized acoustic tumours. In contrast to the results of open surgery this can be achieved without risk of damage to the facial nerve and with a high probability of preserved hearing. True enough some deterioration in hearing threshold is generally seen during the first years after irradiation but after that the hearing level in most cases shows a clear and promising tendency towards stabilization or even a slight improvement. In one case (no. 7) this improvement in threshold seems to have occurred without preceding impairment.

The postoperative speech examination in this series indicates an average reduction of discrimination score of 34%. It is, however, not possible to say whether this figure reflects the true tendency as the individual postoperative scores were too scattered to fit into a general pattern.

It is interesting to note some changes in the stapedius reflex recordings that appeared in three of the patients after irradiation (cases 3, 4 and 7). The follow-up examinations showed here a tendency towards successive normalization of both reflex threshold and reflex decay, a process which in the extreme case 3 led to a complete recovery of reflex threshold and reflex responses with complete absence of reflex decay. As in this case the recovery in reflex status was paralleled with a normalization also in the ABLB test, the audiometric pattern here postoperatively changed into that of a cochlear impairment.

CONCLUSIONS

The follow-up period can now be regarded as sufficient for a preliminary evaluation of ste

Table II *Tumour size and hearing function pre and postoperatively*

Case no	Preop.		1-2 yr postop			4-5 yr postop		Present status	
	Thresh. Discr	Tumour size (mm)	Thresh Discr	Tumour size (mm)	Further treatment	Thresh Discr	Tumour size (mm)	Thresh. Discr	Tumour size (mm)
1	55 dB 70 %	12	60 dB —	12	—	67 dB 0 %	10	80 dB —	10
2	53 dB 70 %	30	63 dB 62 %	30	Open surgery	—	—	—	—
3	32 dB 64 %	24	48 dB 60 %	23	—	53 dB 48 %	18	50 dB 46 %	11
4	28 dB 100 %	~30	37 dB 88 %	~30	Re-irrad	35 dB 90 %	7	3 dB 90 %	27
5	20 dB 96 %	14	53 dB 80 %	11	—	60 dB 26 %	9	60 dB 26 %	9
6	45 dB 78 %	9	68 dB 40 %	10	—	75 dB 38 %	10	75 dB 38 %	10
7	55 dB 58 %	13	48 dB 68 %	11	—	50 dB 56 %	8	50 dB 56 %	8
8	42 dB 2 %	10	Deaf	14	Re-irrad	Deaf	13	Deaf	13
9	53 dB 40 %	9	81 dB 26 %	—	—	81 dB 10 %	7	81 dB 10 %	7

"Thresh" Tone threshold given as mean of test frequencies 0.5, 1 and 2 kHz. Discr Denotes discrimination score in speech test.

* Intracapsular removal performed one year before gamma irradiation.

and postoperative is expressed as tone threshold (mean 0.5, 1.0 and 2.0 kHz) and speech discrimination score. The occurrence of neurological complications is also stated. Seven of the 9 cases have retained hearing function including ability to discriminate speech. One of them (no. 1) claims to benefit from a hearing aid in the treated ear although no discrimination can be demonstrated in the speech test. These 7 cases showed between preoperative examination and follow-up on average an increase in tone threshold of 20.0 dB and a mean reduction in the discrimination score of 34%. The most pronounced change in tone thresholds was recorded between preoperative examination and the first follow-up at 1 to 2 years. After that period the threshold sensitivity stabilized or showed a much slower decline. In 3 cases the initial drop was followed by a slight improvement in threshold (Fig. 3). With respect to discrimina-

tion scores the picture is too inconsistent to serve as basis for an evaluation of the tendency.

Two cases suffered total loss of hearing: case 2 in connexion with surgical removal of the tumour (see below) and case 8 where positive cisternography at one year follow-up revealed that the radiation field had been eccentrically placed in the tumour. In case number 2 the patient primarily refused open surgery. Radiosurgery was therefore attempted. Two years later when there had been no decrease in tumour size the patient consented to operation. Histological examination of the removed tumour tissue showed regressive changes of the type expected after irradiation. Surgery resulted in deafness and a total facial nerve loss.

Table II also gives information on the size of the tumours and it is evident that 5 out of 9 tumours diminished after radiosurgery (cases

HAIR CELL CONDITION AND AUDITORY NERVE RESPONSE
IN NORMAL AND NOISE-DAMAGED COCHLEAS

M C Liberman and D G Beil

From the Eaton-Peabody Laboratory of Auditory Physiology, Massachusetts Eye and Ear Infirmary, Boston and the Department of Otolaryngology, Harvard Medical School, Boston, Massachusetts, USA

(Received October 10, 1978)

Abstract Histological and physiological data are presented from cat born and raised in a low-noise environment and from cats with long-standing, noise-induced threshold shifts. Even after 1½-year survival from acoustic trauma, there were threshold elevations of roughly 40 dB in the response of single auditory-nerve fibers which could not be correlated with significant loss of hair cells. An attempt was made to correlate these threshold differences with differences in the condition of the sensory cells as seen in light-microscopic examination of epoxy-embedded surface preparations. Of all the histological features evaluated, the orderliness of the stereocilia, on both inner and outer hair cells, showed the closest correlation with single-unit thresholds. The final analysis, most of the threshold shift in the noise-exposed ears could be accounted for by loss or damage to sensory cells clearly visible under the light microscope.

In the search for the structural bases of noise induced permanent threshold shift, most work has been focused on the sensory cell population in the cochlea. It has been noted that under some circumstances there can be significant noise induced threshold shift without any significant loss of sensory cells (Hunter-Duvar & Elliott, 1977 and 1973; Ades et al. 1974; Liberman & Kiang, 1978; Ruggero, 1978). One interpretation of this finding is that there has been sublethal damage to the sensory cells remaining in the cochlea. Anatomical studies at the ultrastructural level have made it clear that there are noise-related alterations in the condition of those hair cells which remain after acoustic trauma (Engström, 1970; Spoendlin, 1971; Lindemann & Bredberg, 1972; Wersäll, 1973).

Some of the structural changes described in the electron microscope can be seen in a

light microscopic examination of a "surface preparation" of the cochlea (Engström, Ades & Andersson, 1966). As was pointed out by Engström et al. (1966), careful examination of hair cells in the light microscope can provide much information about the condition of the stereocilia, the nucleus and the cytoplasm, and about the distribution of lysosomes and even mitochondria. Although a light microscopic analysis has the obvious disadvantage of significantly lower resolution, only with the light microscope is it feasible to study the entire cochlea and thus make a systematic study of any hair cell pathologies.

The aim of the present study was to make such a systematic study of the condition of hair cells remaining in ears with permanent threshold shift associated with minimal hair cell loss. Threshold shift was evaluated at the level of single-unit responses in the auditory nerve.

METHODS

The animals used in this study included 6 cats born and raised in a low-noise chamber (Liberman, 1978) and 9 routine cats (obtained from local animal suppliers) exposed to acoustic trauma. All of the routine animals weighed less than 1 kg at the time of the noise exposure (Table I). All the details of the noise-exposure technique were as previously described (Kiang, Liberman & Levine, 1976). Seven of the routine animals were exposed to narrow-band noise with center frequency at either

reotactic radiosurgery in the treatment of acoustic neuromas. The experience gained in this first study indicate that radiosurgery offers an alternative to traditional surgical methods in cases of small and medium sized acoustic tumours. A great advantage is that the risk of severe damage to facial nerve and impaired hearing function is minimized the latter an important fact when approaching such difficult problems as bilateral tumours. The non invasive radiosurgical procedure and the very short and uneventful postoperative course are factors that would make it possible to perform this treatment on an outpatient basis.

ZUSAMMENFASSUNG

Von 1969 bis 1974 wurden 9 Patienten mit Akustikus-neuromen mit stereotaktischer Radiochirurgie behandelt und die Nachbeobachtungszeit kann jetzt für eine vorläufige Beurteilung des Wertes dieser Behandlungsmethode als ausreichend angesehen werden. In 8 von den 9 Fällen wurde Wachstumsstillstand oder Verkleinerung des Tumors beobachtet. In einem Fall wurde 2 Jahre nach der Bestrahlung der Tumor herausoperiert, und man fand bei der histologischen Untersuchung des Präparats regressive Veränderungen des Typs wie er nach Strahlenbehandlung zu erwarten ist. Audiologische Untersuchungen ergaben daß der radiochirurgische Eingriff in der Mehrzahl der Fälle zu keiner wesentlichen Verschlechterung des Hörvermögens geführt hat. In den erfolgreichsten 7 Fällen wurde die präoperative Hörminderung nur um durchschnittlich 20 dB verstärkt. In keinem Fall kam es zu einer Schädigung des N. facialis. Dieses Verfahren stellt eine befriedigende Alternative in der Behandlung von kleinen oder mittelgroßen Akustikus-tumoren dar die wert ist, in Betracht gezogen zu werden.

REFERENCES

- Anderson H & Wedenberg, E. 1968. Audiometry, identification of normal hearing carriers of genes for deafness. *Acta Otolaryngol* (Stockh) 65 535.
- Anderson H. 1969. *Acoustic Intra-Aural Reflexes in Clinical Diagnosis*. Thesis, Stockholm.
- Anderson H, Barr B & Wedenberg, E. 1970. *Sensorineural Hearing Loss* (ed. G E W Watsonholme & John Knight) p 275 Churchill, London.
- DiTulio M V, Malkasian, D & Rand R W. 1973. A critical comparison of neurosurgical and otolaryngological approaches to acoustic neuromas. *J Neurosurg* 48 1.
- Glasscock M E, James W H, Müller G W, Drake F D & Kanok, M M. 1978. Preservation of hearing in tumors of the internal auditory canal and cerebellopontine angle. *Laryngoscope* 88 43.
- Grepe A. 1975. Cisternography with the non-ionic water soluble contrast medium metrizamide. *Acta Radiol (Diagn)* (Stockh) 16 146.
- House W F (ed.) 1968. Acoustic neuroma. Monograph II. *Arch Otolaryngol* 88 576.
- Leksell, L. 1951. The stereotaxic method and radiosurgery of the brain. *Acta Chir Scand* 102 316.
- Leksell, L. 1971a. A note on the treatment of acoustic tumours. *Acta Chir Scand* 137 763.
- Leksell, L. 1971b. *Stereotaxis and Radiosurgery. An Operative System*. Charles C. Thomas, Springfield II.
- Palva T, Jauhainen, T., Sjöblom, C. J & Ylikoski, I. 1978. Diagnosis and surgery of acoustic tumours. *Acta Otolaryngol* (Stockh) 86 233.
- Yasargil M G, Smith, R D & Gasser J C. 1977. Microsurgical approach to acoustic neuromas. *Advances and Technical Standards in Neurosurgery* (ed. H Kravynbühl) 4 93. Springer Verlag.

Dr Anita Hirsch
Department of Audiology
Karolinska sjukhuset
S-10401 Stockholm
S. eden

HAIR CELL CONDITION AND AUDITORY NERVE RESPONSE
IN NORMAL AND NOISE-DAMAGED COCHLEAS

M. C. Liberman and D. G. Beil

From the Eaton-Peabody Laboratory of Auditory Physiology, Massachusetts Eye and Ear Infirmary, Boston, and the Department of Otolaryngology, Harvard Medical School, Boston, Massachusetts, USA

(Received October 10, 1978)

Abstract. Histological and physiological data are presented from cats born and raised in a low-noise environment and from cats with long-standing, noise-induced threshold shifts. Even after 1½-year survival from acoustic trauma, there are threshold elevations of roughly 40 dB in the response of single auditory-nerve fibers.

which could not be correlated with significant loss of hair cells. An attempt was made to correlate these threshold differences with differences in the condition of the sensory cells as seen in light microscopic examination of epoxy-embedded surface preparations. Of all the histological features evaluated, the orderliness of the stereocilia, on both inner and outer hair cells, showed the closest correlation with single-unit thresholds. In the final analysis, most of the threshold shift in the noise-exposed ears could be accounted for by loss or damage to sensory cells clearly visible under the light microscope.

In the search for the structural bases of noise-induced permanent threshold shift, most work has been focused on the sensory cell population in the cochlea. It has been noted that under some circumstances, there can be significant noise-induced threshold shift without any significant loss of sensory cells (Hunter-Duvar & Elliott, 1972 and 1973; Ades et al. 1974; Liberman & Kiang, 1978; Ruggero, 1978). One interpretation of this finding is that there has been sublethal damage to the sensory cells remaining in the cochlea. Anatomical studies at the ultrastructural level have made it clear that there are noise-related alterations in the condition of those hair cells which remain after acoustic trauma (Engström, Ades & Bredberg, 1970; Spoendlin, 1971; Lindemann & Bredberg, 1973; Westfall, 1973).

Some of the structural changes described in the electron microscope can be seen in a

light microscopic examination of a "surface preparation" of the cochlea (Engström, Ades & Andersson, 1966). As was pointed out by Engström et al. (1966), careful examination of hair cells in the light microscope can provide much information about the condition of the stereocilia, the nucleus and the cytoplasm, and about the distribution of lysosomes and even mitochondria. Although a light microscopic analysis has the obvious disadvantage of significantly lower resolution, only with the light microscope is it feasible to study the entire cochlea and thus make a systematic study of any hair cell pathologies.

The aim of the present study was to make such a systematic study of the condition of hair cells remaining in ears with permanent threshold shift associated with minimal hair cell loss. Threshold shift was evaluated at the level of single-unit responses in the auditory nerve.

METHODS

The animals used in this study included 8 cats born and raised in a low-noise chamber (Liberman, 1978) and 9 routine cats (obtained from local animal suppliers) exposed to acoustic trauma. All of the routine animals weighed less than 2 kg at the time of the noise exposure (Table 1). All the details of the noise-exposure technique were as previously described (Kiang, Liberman & Levine, 1976). Seven of the routine animals were exposed to narrow-band noise with center frequency at either

Table 1 Information on traumatized animals including weight at time of noise exposure center frequency bandwidth and intensity (at tragus) of traumatizing stimulus duration of exposure and survival time between exposure and auditory-nerve experiment

Cat no	Weight (kg)	Center Frequency (kHz)	Bandwidth (Hz)	Intensity (dB SPL)	Duration (hours)	Survival Time (days)
101	1.0	3.0	50	111	1	487
104	0.7	0.75	50	112	2	509
106	1.8	6.0	200	116	2	693
108	1.3	3.0	4 500	108	2	637
110	0.5	1.5	50	111	2	570
111	1.8	3.0	4 500	115	1	626
112	0.4	1.5	50	110		598
114	0.7	0.75	50	111		713
116	1.7	5.5	1 000	115	2	1.5

0.75, 1.5, 3 or 6 kHz. Two other routine animals were exposed to a two-octave band of noise with cutoff frequencies at 1.5 and 6 kHz. The auditory-nerve experiment was carried out from 125 to 713 days after the noise exposure (Table 1). The chamber raised animals were from 3 to 6 months old at the time of sacrifice.

The techniques involved in exposing the auditory nerve, recording from single auditory nerve fibers, presenting and calibrating the acoustic stimuli and processing responses have been described in previous publications (Kiang et al. 1965; Liberman 1978). Electric shocks were used in all experiments as search stimuli while advancing the microelectrode (Liberman 1978).

Fixation and tissue preparation

After the auditory nerve experiment the cochleas were prepared for histological examination as epon-embedded surface preparations (Bohne 1972; Spoendlin & Brun 1974). Cochleas were fixed by perfusion with glutaraldehyde in a phosphate buffer at pH 7.3, postfixated with osmium tetroxide in phosphate buffer, dehydrated and embedded in epon. After hardening the superficial epon and petrous bone were drilled away leaving an epon cast of the cochlear scalae containing the intact organ of Corti. By a series of razor cuts

the entire length of the organ of Corti could be divided into approximately 30 pieces without losing any hair cells. For each piece, excess epon above and below the organ of Corti was ground away until all the hair cells could be examined with a 100 \times oil-immersion objective. The resolution increased steadily as the piece was thinned.

Cytocochleograms

Because some of the hair cell loss described in the results is minimal, the exact way in which the cytocochleograms were derived is of some importance. In each piece of the cochlea the IHCs were numbered consecutively from the basal to the apical end of the piece. The locations of any missing IHCs were noted by recording the appropriate position number. The notation of outer hair cell (OHC) loss was complicated by the scattered irregularities of the OHC pattern in the reticular lamina. Hair cell loss marked by phalangeal scars (Engström, Ades & Andersson 1966) is easy to interpret. In some cases, however, there are no scars in regions where less than a full complement of OHCs is present. Although this irregularity is more common in the apical regions, it can be seen throughout the cochlea. For the cytocochleograms in this paper, these irregularities as well as those marked by scars are treated as "miss

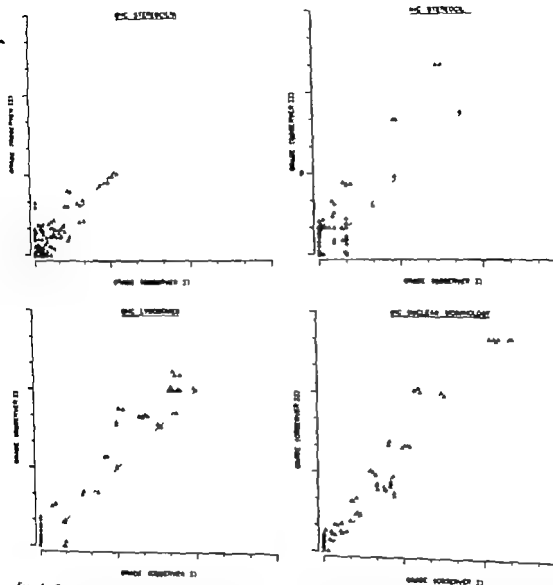

Fig. 1. Comparison of the evaluation of four aspects of hair cell conditions as performed by two observers. The dotted lines indicate where all points would fall if

there were perfect agreement between the observers. Each point represents the grade given by each observer as averaged over 5% of the length of a given cochlea.

ing hair cells (unless otherwise specified). Supernumerary OHCs are ignored.

Cochlear lengths were determined by tracing the union of the pillar heads at a magnification of $100\times$. The average length for an entire cochlea was 24.5 mm. Cochlear lengths with individual pieces were estimated by interpolation based on the location number of the particular hair cells in question. For the final

cytococholeograms the total length of the cochlea was divided into 100 bins (linearly spaced). Each bin contained approximately 76 IHC and 17 OHC locations from each row.

Hair cell condition analysis

The analysis of hair cell condition was performed by two observers. During this analysis neither observer had knowledge of the physical

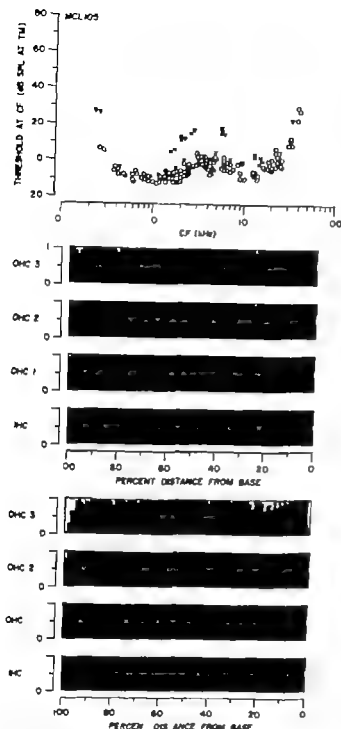

Fig 2 Comparison of single-unit thresholds and two types of cytochromeochleograms for the standard cat. Each point in uppermost panel represents the threshold at the CF of a different unit. The threshold is given in dB re 0.0002 dynes per square centimeter as measured near the tympanic membrane (TM). In this and all subsequent figures \circ represent units with SRs greater than 18 spikes per second ∇ represent units with SRs less than 0.5 spikes per second \times represent units with intermediate SRs. The cytochromeochleogram plot with a bin width of 1% of cochlear length the fraction of hair cells remaining (in black). In the upper plot a hair cell is considered to be missing only if there is a phalangeal scar. In the lower one scarless hair cell absence is also included (see Methods).

logical data associated with the cochlear slides because all identifying marks on the slides were obscured and the slides from all cochleas were intermixed. The slides were divided into 20 groups according to cochlear location. The task was to compare at one sitting all the slides from one group and grade them on a series of histological features. The features evaluated were (1) the orderliness of the stereocilia for each of the four rows of hair cells (2) the quantity of subcuticular osmiophilic bodies (lysosomes) (Engström & Ades 1960 Lim & Melnick 1971) within the OHC cytoplasm (one grade for all three rows) or within the cytoplasm of the IHCs and their associated supporting cells (3) the degree of pyknosis of the IHC cytoplasm (4) the degree of crenation of the IHC nuclei and (5) the amount of crenation and/or swelling of the OHC cytoplasm. For each of these five features the observers assigned grades between A and D where A and D were meant to represent the best and worst cases, respectively. The extremes between which each feature could vary were identified in a preliminary analysis of the histological material. The agreement between the two independent sets of observations can be seen in Fig 1.

RESULTS

A Correlating physiopathology and patterns of hair cell loss

For this study the auditory-nerve response from animals born and raised in a low-noise

Fig 3 Comparison of normalized threshold plots and cytochromeochleograms for 4 of the chamber-raised animal. The normalized threshold is defined as the difference between a given unit's threshold at CF and the average threshold at CF for the units of similar CF and the same SR group from the standard cat (NCL105). In this and all subsequent figures a vertical arrow associated with a filled triangle indicates that a low SR unit was isolated with a weak response to a tone at the highest levels routinely presented. The cytochromeochleogram in this and all subsequent figures are made according to the criteria described for the low SR cytochromeochleogram in Fig 2.



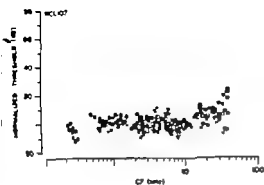

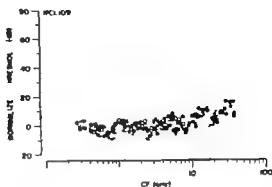

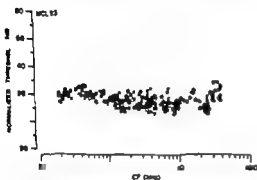

environment will serve as a physiological standard against which data from noise exposed (NE) ears will be compared. Single units recorded from a chamber raised (CR) animals show exceptionally low thresholds at the characteristic frequency (CF). The threshold distribution obtained in the most sensitive of these animals is shown in Fig. 2. In this particular case minimum thresholds at all CF regions were 10 to 15 dB lower than ever seen in routine animals. Note the significant differences in threshold for units with different spontaneous discharge rates (SRs). In all subsequent plots of threshold at CF the data will be normalized with respect to the distribution seen in MCL 105 (Fig. 2) hereinafter termed the standard cat. Thresholds for units from each of the three SR groups (Liberman 1978) will be normalized with respect to the average threshold for units from the same SR group (and the same CF region) from this standard cat.

There was very little hair cell loss seen in the cochlea from the standard animal (Fig. 2). There were no missing IHCs and only seven of the 3015 first row OHCs had been replaced by scars. The great majority of deviations from the "ideal" hair cell array occurred in the form of scarless absence mainly in the third row OHCs (lower cytochleogram). These deviations may represent congenital absence rather than acquired losses.

The cytochleograms and normalized threshold plots for four other CR animals are shown in Fig. 3. For two of the cases MCL 107 and 109 the normalized thresholds at all CF regions and for all SR groups are near zero indicating that the threshold distributions were almost identical with that of the standard cat. The cytochleograms are also similar to the standard almost no missing cells anywhere except among the third-row OHCs. In the other two cases MCL 93 and 94 the thresholds were higher than the standard. However only for MCL 94 was there a more than standard amount of hair cell loss especially throughout the first and second row

of OHCs. The degree of hair cell loss in this case cannot be correlated with a significant threshold shift for the high- or medium-SR units (compare MCL 93 and 94). It may however be correlated with the exceptionally high thresholds of the low SR units. In the data from MCL 94 the low SR units showed thresholds up to 70 dB higher than their counterparts in the standard animal. Thus it appears that the thresholds of the low SR units have been shifted to a greater degree than the high or medium-SR units resulting in a greater threshold spread at any one region of CF.

All of the cases exposed to acoustic trauma showed an apparently larger threshold shift for the low-SR units than for the high-SR units of similar CF. Cytochleograms and normalized threshold plots for four of these cases are shown in Fig. 4. The threshold "shift" for the high SR units in these cases is less than 40 dB except for CFs greater than 70 kHz. Similar threshold shift can be seen among the less sensitive of routine-normal animals (Liberman & Kuang 1978). Thus the noise-induced lesions if any are minimal in these four cases. In each case the low-SR units showed threshold shift of greater than 50 dB in some CF region. Correspondingly each of the cytochleograms showed significantly more scattered OHC loss in the first and second rows than any of the cochleas from CR cats (except MCL 94). These data suggest that threshold shift in the low SR units might be a sensitive indicator of minimal cochlear damage.

When the hair cell loss becomes more substantial the thresholds of high- and medium-SR units shift dramatically. Two cases in

Fig. 4 Comparison of cytochleograms and normalized threshold plots for 4 noise-exposed cats showing minimal lesions. The crosshatching of the cytochleograms for the apical regions of two cochleas is to signify some uncertainty as to the precise pattern of hair cell loss. Technical difficulties in these pieces of the cochlea made it very difficult to assign outer hair cells to the different rows.



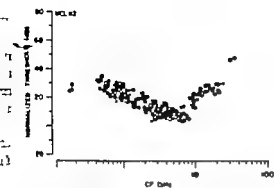

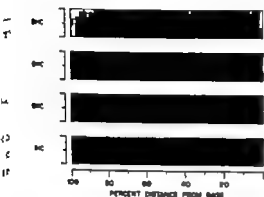

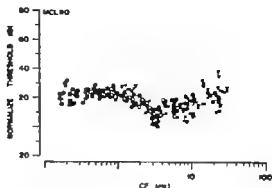

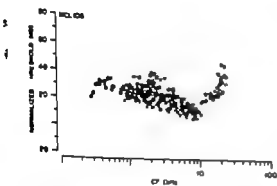

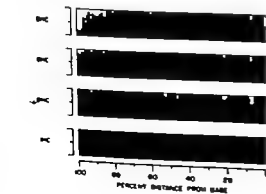

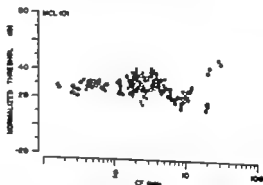

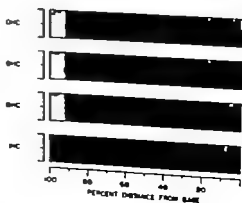

environment will serve as a physiological standard against which data from noise exposed (NE) ears will be compared. Single units recorded from 'chamber raised' (CR) animals show exceptionally low thresholds at the characteristic frequency (CF). The threshold distribution obtained in the most sensitive of these animals is shown in Fig. 2. In this particular case minimum thresholds at all CF regions were 10 to 15 dB lower than ever seen in routine animals. Note the significant differences in threshold for units with different spontaneous discharge rates (SRs). In all subsequent plots of threshold at CF the data will be normalized with respect to the distribution seen in MCL 105 (Fig. 2) hereinafter termed the "standard cat". Thresholds for units from each of the three SR groups (Liberman 1978) will be normalized with respect to the average threshold for units from the same SR group (and the same CF region) from this standard cat.

There was very little hair cell loss seen in the cochlea from the standard animal (Fig. 2). There were no missing IHCs and only seven of the 3015 first row OHCs had been replaced by scars. The great majority of deviations from the "ideal" hair cell array occurred in the form of scarless absence mainly in the third-row OHCs (lower cytocochleogram). These deviations may represent congenital absence rather than acquired losses.

The cytocochleograms and normalized threshold plots for four other CR animals are shown in Fig. 3. For two of the cases MCL 107 and 109 the normalized thresholds at all CF regions and for all SR groups are near zero indicating that the threshold distributions were almost identical with that of the standard cat. The cytocochleograms are also similar to the standard: almost no missing cells anywhere except among the third-row OHCs. In the other two cases MCL 93 and 94 the thresholds were higher than the standard. However only for MCL 94 was there a more-than standard amount of hair cell loss especially throughout the first and second row

of OHCs. The degree of hair cell loss in this case cannot be correlated with a significant threshold shift for the high or medium-SR units (compare MCL 93 and 94). It may however be correlated with the exceptionally high thresholds of the low SR units. In the data from MCL 94 the low SR units showed thresholds up to 70 dB higher than their counterparts in the standard animal. Thus it appears that the thresholds of the low SR units have been shifted to a greater degree than the high- or medium-SR units resulting in a greater threshold spread at any one region of CF.

All of the cases exposed to acoustic trauma showed an apparently larger threshold shift for the low SR units than for the high-SR units of similar CF. Cytocochleograms and normalized threshold plots for four of these cases are shown in Fig. 4. The threshold "shift" for the high SR units in these cases is less than 40 dB except for CFs greater than 70 kHz. Similar threshold shift can be seen among the less sensitive of routine normal animals (Liberman & Kiang 1978). Thus the noise-induced lesions if any are minimal in these four cases. In each case the low SR units showed threshold shift of greater than 50 dB in some CF region. Correspondingly each of the cytocochleograms showed significantly more scattered OHC loss in the first and second rows than any of the cochleas from CR cats (except MCL 94). These data suggest that threshold shift in the low SR units might be a sensitive indicator of minimal cochlear damage.

When the hair cell loss becomes more substantial the thresholds of high- and medium-SR units shift dramatically. Two cases in

Fig. 4. Comparison of cytocochleograms and normalized threshold plots for 4 noise-exposed cats showing minimal lesions. The crosshatching of the cytocochleograms for the apical region of two cochleas is to signify some uncertainty as to the precise pattern of hair cell loss. Technical difficulties in these pieces of the cochlea made it very difficult to assign outer hair cells to the different rows.

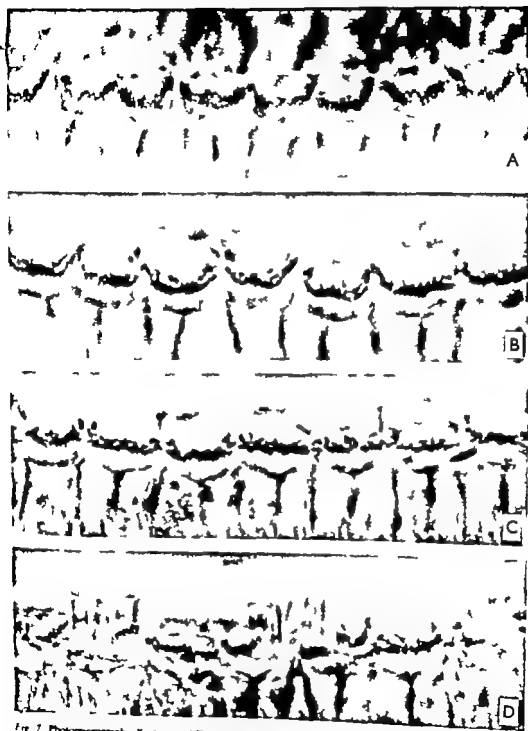

Fig. 7. Photomicrographs illustrating different degrees of disorganization of the IHC stereocilia. The letter indicates the grade assigned to the stereocilia in each region. The top micrograph (A) is taken from MCL93 (one of the chamber-raised animals) in the cochlear region 70% of

the distance from the base. Panel B shows stereocilia from MCL101 from the cochlear region 66% of the way from base to apex. The micrographs labeled C and D were taken from MCL104 in the cochlear regions 74% and 86% of the distance from the base respectively.

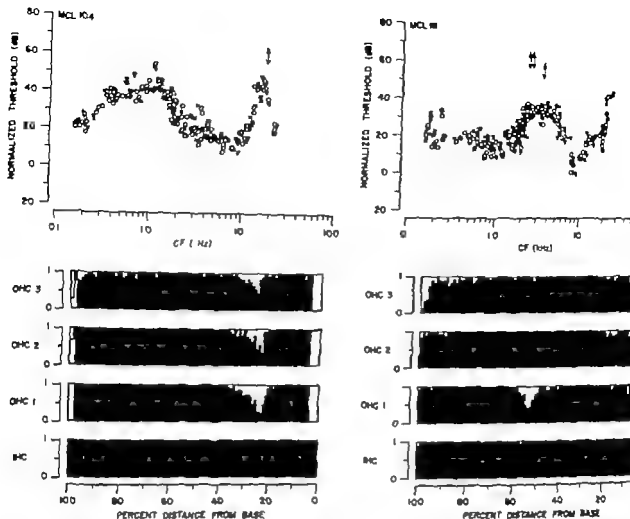

Fig 5 Comparison of normalized threshold plots and cytochrome-oxidase histograms for noise-exposed animals. All conventions for data display are as described in the exp'to to Figs 3 and 4

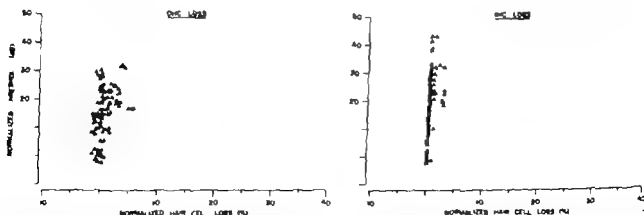

Fig 6 Correlation between the amount of hair cell loss and the average threshold shift for all cochlear regions from all cats in the study. The percentage loss of outer and inner hair cells (horizontal axis) is averaged over 5% increments of cochlear length. To arrive at the "threshold shift" associated with any given 5% length of the cochlea

from a given case the appropriate CF boundaries are determined and the average difference in threshold at CF is determined between the high-SR units from that case and the average threshold at CF for high-SR units of similar CF from the standard cat (MCL 105).

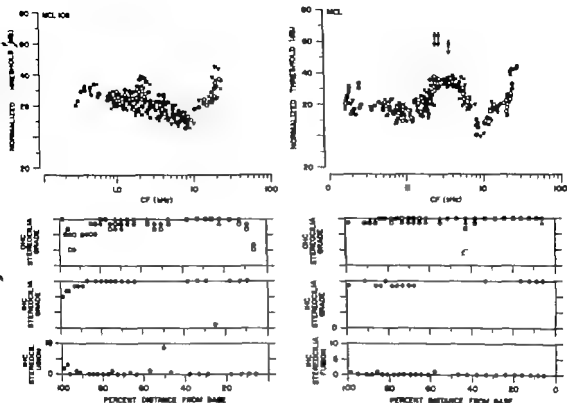

Fig. 9. Comparison of normalized threshold plot and the condition of the stereocilia for 2 noise-exposed ears. All

conventions for data display are as described in the caption to Fig. 8.

regions of stereocilia according to how closely they approached either extreme.

The ratings given to all the stereocilia from the CR cats are shown in Fig. 8. In the great majority of the slides from these cochleas, the IHC and OHC stereocilia were given the highest ratings ("A" or "A+") for orderliness.

In each of the NE animals, there was at least one cochlear region in which the IHC or OHC stereocilia appeared significantly more disorderly than in the cochleas of CR animals. The pattern of stereocilia abnormalities in two NE ears is shown in Fig. 9. Note, especially for MCL 111 that the cochlear region showing the greatest disorderliness of the stereocilia was associated with the CF region showing maximal threshold shift. In that region the worst damage seemed to have

been to the IHCs and first row OHCs a pattern which has been reported in other studies of acoustic trauma (Soudijn 1976). For MCL 108 the extreme disorderliness of the IHC stereocilia in the cochlear region 20–30% of the distance from the base is probably artifactual. Evidence for this interpretation will be presented below.

A summary of the correlation between threshold at CF and the condition of the stereocilia is shown in Fig. 10. Damage to the stereocilia from either hair cell group was correlated with threshold shift but the best correlation resulted by combining the degree of damage to the OHC and IHC stereocilia in each region of the cochlea (as has been done in the figure). For this scatterplot, data from the apical 15% or the basal 30% of the cochlea have been excluded. In these regions there

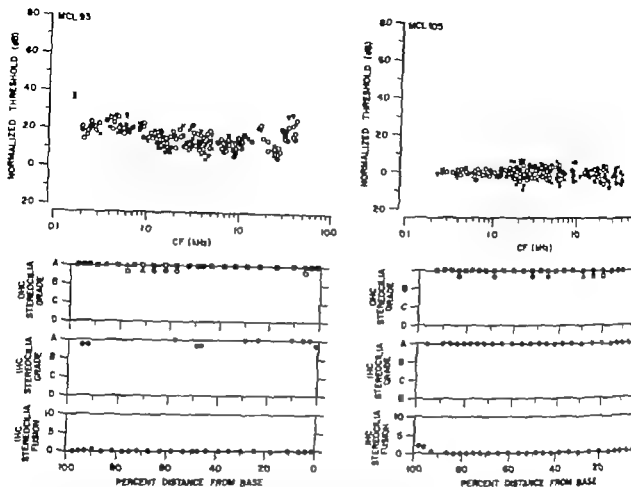

Fig. 8 Comparison of normalized threshold plots and condition of stereocilia in data from 2 chamber-raised cats. In the lower three panels of each column squares represent OHC1, triangles OHC2, circles OHC3 and

filled circles IHC. The vertical axis for the bottom panel of each column is an estimate of the percentage of IHC stereocilia which were fused.

which the average OHC loss exceeds 20% (in any 1% increment of cochlear length) are shown in Fig. 5. Both cases show a focal lesion of OHCs especially severe for the first row. In the CF regions correlated with these losses the high SR thresholds are shifted by more than 40 dB. The correlation between OHC loss and threshold shift among the high and medium SR units is shown more explicitly in Fig. 6. Note that in many cases there is significant threshold shift which cannot be associated with hair cell loss even after more than one year survival from acoustic trauma.

II Correlating physiopathology and patterns of hair cell damage

There were clear differences in the condition of the hair cells which remained in the coch-

lea of NH and CR animals. One cytological difference which is easy to see but difficult to describe is the orderliness of the stereocilia. The top panel of Fig. 7 shows some stereocilia from one of the CR animals. Each ciliary tuft shows a very regular array of stereocilia. Contrast this micrograph with that in the bottom panel. In the latter case many of the stereocilia have been bent near the roots so that they lie flat against the cuticular plate. Those tufts that remain erect appear "ruffled" when compared with those from the CR ear. The stereocilia shown in the top and bottom micrographs illustrate the most and least orderly of the stereocilia seen in the case from this study. These extremes were given ratings of "A" and "D" respectively and the task of the observers was to rate all other

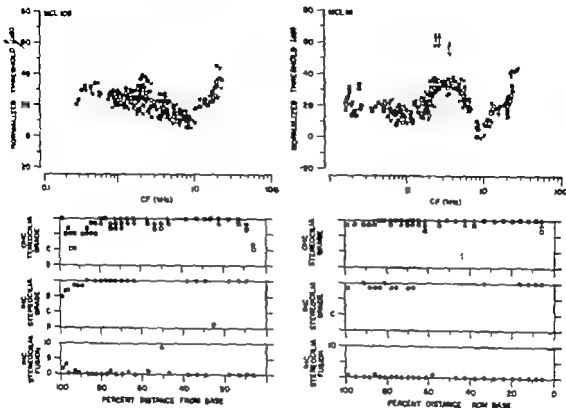

Fig. 9. Comparison of normalized threshold plots and the condition of the stereocilia for 2 non-exposed ears. All

conventions for data display as described in the caption to Fig. 8.

regions of stereocilia according to how closely they approached either extreme.

The ratings given to all the stereocilia from 1 of the CR cuts are shown in Fig. 8. In the great majority of the slides from these cochleas the IHC and OHC stereocilia were given the highest ratings ('A' or 'A-') for orderliness.

In each of the NE animals there was at least one cochlear region in which the IHC or OHC stereocilia appeared significantly more disorderly than in the cochleas of CR animals. The pattern of stereocilia abnormalities in two NE ears is shown in Fig. 9. Note especially for MCL 111 that the cochlear region showing the greatest disorderliness of the stereocilia was associated with the CF region showing maximal threshold shift. In that region the worst damage seemed to have

been to the IHCs and first-row OHCs, a pattern which has been reported in other studies of acoustic trauma (Soudijn 1976). For MCL 108 the extreme disorderliness of the IHC stereocilia in the cochlear region 70–30% of the distance from the base is probably artifactual. Evidence for this interpretation will be presented below.

A summary of the correlation between threshold at CF and the condition of the stereocilia is shown in Fig. 10. Damage to the stereocilia from either hair cell group was correlated with threshold shift, but the best correlation resulted by combining the degree of damage to the OHC and IHC stereocilia in each region of the cochlea (as has been done in the figure). For this scatterplot data from the apical 15% or the basal 30% of the cochlea have been excluded. In these regions there

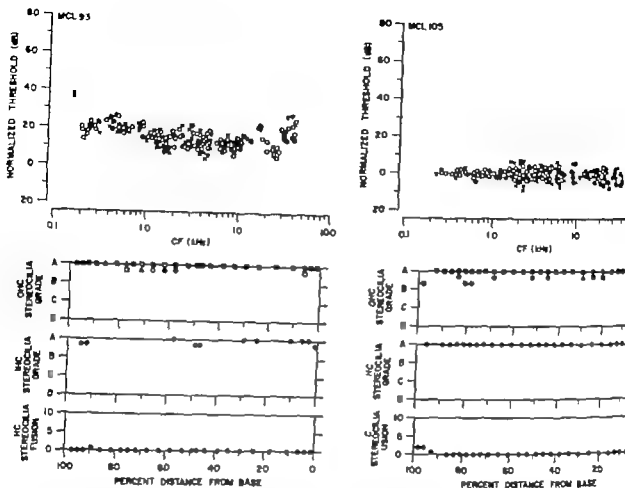

Fig. 8 Comparison of normalized threshold plots and condition of stereocilia in data from 2 chamber-raised cats. In the lower three panels of each column squares represent OHC1, triangles OHC2, circles OHC3 and

filled circles IHC. The vertical axis for the bottom of each column is an estimate of the percentage of IHC stereocilia which were fused.

which the average OHC loss exceeds 20% (in any 1% increment of cochlear length) are shown in Fig. 5. Both cases show a focal lesion of OHCs especially severe for the first row. In the CF regions correlated with these losses the high SR thresholds are shifted by more than 40 dB. The correlation between OHC loss and threshold shift among the high and medium SR units is shown more explicitly in Fig. 6. Note that in many cases there is significant threshold shift which cannot be associated with hair cell loss even after more than one year survival from acoustic trauma.

B. Correlating physiopathology and patterns of hair cell damage

There were clear differences in the condition of the hair cells which remained in the cochlea

of NE and CR animals. One cytological difference which is easy to see but difficult to describe is the orderliness of the stereocilia. The top panel of Fig. 7 shows some stereocilia from one of the CR animals. Each stereociliary tuft shows a very regular array of stereocilia. Contrast this micrograph with that in the bottom panel. In the latter case many of the stereocilia have been bent near their roots so that they lie flat against the cuticular plate. Those tufts that remain erect appear "ruffled" when compared with those from the CR ear. The stereocilia shown in the top and bottom micrographs illustrate the most and least orderly of the stereocilia seen in the cats from this study. These extremes were given ratings of "A" and "D" respectively and the task of the observers was to rate all other

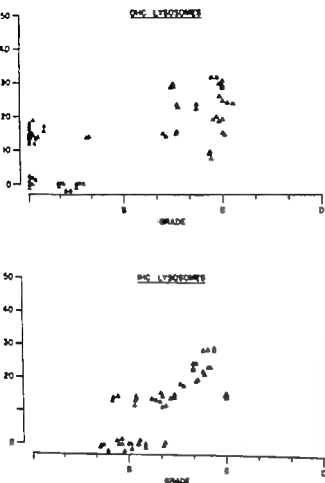

Fig 11 Correlation between average threshold shift and estimates of lysosome density associated with OHCs or IHCs. Average threshold shift is derived as described in the caption to Fig. 6. The average grade for lysosome activity for either IHC or OHCs is averaged across given 5% increment of cochlear length and averaged across both observers as well. Filled triangles represent data from chamber raised animals

attributed to errors in determining sound pressure at the tympanic membrane at high frequencies and perhaps to inaccuracies in the cochlea map (outside of the 0.4 to 14 kHz range the map is based solely on extrapolation). Another possible reason for the weak correlation in the basal and apical extremes is that the histological picture there can be confused by artifactual changes in stereocilia condition. During the evaluation of hair cell condition both observers noted the occurrence of what they considered to be gross mechanical artifact in the histological material. Identifiable artifacts were limited to the apical 15% and basal 30% of the cochlea. Every piece in which a mechanical artifact was noted also showed significant disorder

liness of the stereocilia. For example the cochlea from MCL 108 (Fig. 9) showed a clear mechanical artifact at a location roughly 25% of the distance from the base. In this case the artifact was seen as a clear break in the organ of Corti which probably occurred immediately after fixation. There was a blood clot on the underside of the basilar membrane and an attempt had been made to remove it with a fine probe. Disruption of the stereocilia extended for 1.4 mm toward the base from the point of basilar-membrane rupture (and not at all apical to it). Similar abrupt changes in the orderliness of stereocilia were associated with each case of mechanical artifact. Thus it appears that mechanical disruption of the organ of Corti during tissue

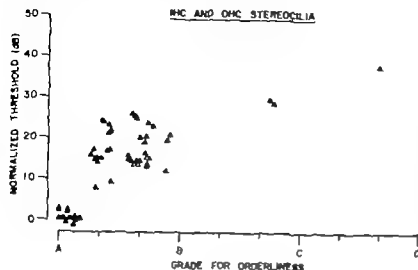

Fig. 10 Correlation between disorderliness of the stereocilia on OHCs and IHCs in the threshold shift seen in high-SR mice. Data are included from all animals in this study. The abscissa is derived as described in the caption to Fig. 6. The ordinate is derived by averaging over each 30% cochlear length for each case the grade assigned by the two observers for the orderliness of the stereocilia on all four rows of sensory cells.

were several cases in which significant disorderliness of the stereocilia could not be associated with significant threshold shifts. Possible reasons for this discrepancy will be discussed below.

Fusion of the stereocilia was more common in the NE ears than in the CR ears. In the latter, fusion was completely confined to the IHCs in the apical 30% of the cochlea where in each case a few scattered IHCs might show fusion of less than 1/3 of their cilia. Among the NE ears, fusion was more severe in that (1) it was seen throughout the upper 50% of the cochlea, (2) it was seen on more IHCs in each case, and (3) on any given cell, all of the stereocilia could be fused. The location and extent of this fusion, however, was not closely correlated with the degree of threshold shift. MCL 108 (Fig. 9) showed some of the most extensive fusion of all the cases, but the threshold shift in the associated CF region was only moderate, and there was no threshold notch associated with the region showing the worst fusion. This lack of correlation is not surprising in view of the fact that even in the worst region of this worst case, less than 10% of the stereocilia were involved.

The density of subcuticular lysosomes was also significantly lower in the hair cells from CR animals than in data from NE animals (Fig. 11). This resulted in a weak correlation across all animals between threshold and

lysosome density. However, among the NE there was no correlation (Fig. 11) and in any one animal, notches in the threshold distribution were not associated with peaks in the lysosome density. It may be that the differences in lysosome density among our animals are correlated with age rather than noise exposure. The CR animals were all less than 6 months old, while the animals with chronic acoustic trauma were all at least 1 year old. When a young CR animal was exposed to acoustic trauma and sacrificed 7 months later, there was no obvious increase in lysosome density in the hair cells from the damaged region (Liberman unpublished observation).

DISCUSSION

A. Artifacts and the assessment of hair cell condition

Of all the indices of hair cell damage we examined in the light microscope, the only one which was strongly correlated with threshold shift was the orderliness of the stereocilia. This correlation, however, was strong only if one excluded data from the apical 15% and the basal 30% of the length of the cochlea. According to our cochlear length-frequency map, the excluded CF regions would be those below 0.4 kHz or above 15 kHz. The lack of correlation for CF above 15 kHz could be

In general the longitudinal and radial distribution of the worst stereocilia damage is complementary to the longitudinal and radial distribution of the "imprints" of the stereocilia in the underside of the tectorial membrane. That is to say fusion is most common on the apical IHCs and only for apical IHCs has it been difficult to demonstrate that the sensory hairs insert into the substance of the tectorial membrane (Kimura 1966 Hoshino 1976). Perhaps the insertion of the stereocilia into the tectorial membrane reduces the opportunities for contact between adjacent stereocilia, thus reducing the opportunity for noise induced fusion and disorderliness. This type of speculation could be extended to explain the observation that among the OHCs the stereocilia on the first row cells are most vulnerable to disorderliness (Soudijn 1976 Hunter Duvar 1977). The OHC I stereocilia are significantly shorter than those on the other two rows and thus may be less firmly anchored in the tectorial membrane.

C Contribution of hair cell populations to single-unit thresholds

In our data the selective loss of OHCs appears to be correlated with elevation of thresholds at CF (Figs 5 and 6). Similar results have been reported in other studies with less restricted lesions (Ryan & Dallos 1975 Evans & Harrison 1975 Dallos & Harris, 1978). In our cases of chronic acoustic trauma, most of the threshold shift could be accounted for by structural changes in the organ of Corti which were clearly visible in the light microscope (Figs 8 and 10). Although threshold shift was not always associated with hair cell loss in most cases it could be correlated with damage to either OHC or IHC stereocilia. It may be that disruption of the stereocilia on either hair cell group alters events at the mechanomechanical level thereby elevating the thresholds at CF.

Minimal cochlear damage seems to raise the thresholds of low SR units more than that of

the high or medium classes thus increasing the threshold spread in each region of CF (Figs 3 and 4). In the data from the most sensitive of the chamber-raised animals the low SR units were about 30-40 dB less sensitive than the high SR units and 10-20 dB less sensitive than the medium-SR units. In all noise-exposed animals in most routine normal animals and even in one of the chamber-raised animals, the low SR units were as much as 70 dB less sensitive than high SR units of similar CF. In many cases this increased threshold spread could be correlated with scattered OHC loss (Figs 3 and 4).

The suggestion that low SR units might be sensitive indicators of low levels of cochlear damage could be useful in interpreting physiological data from the auditory nerve. The pattern of thresholds for high-SR units allows certain predictions to be made about the pattern of hair cell loss in the cochlea (Liberman & Kiang 1978). However when comparing the high-SR thresholds for two different animals it is always possible that differences in transmission characteristics of earlier stages such as the middle ear could add threshold differences (on the order of 20-30 dB) which might obscure the correlations with cochlear histopathology. Differences between ears in amount of threshold spread however cannot be attributed to conductive lesions.

The possibility that the low SR units are more easily damaged than high- or medium-SR units strengthens the overall impression that this small subset of auditory-nerve units is quite different from all other units recorded from the nerve bundle (Liberman 1978). The morphological significance of this distinction is not yet clear.

ACKNOWLEDGMENTS

The authors would like to acknowledge the assistance of E. M. Marr, K. E. Machel, and G. S. Roberts. Thanks are also due to N. Y. S. Kiang and T. F. Weiss for helpful criticism of the work and the manuscript. This work was supported by US Public Health Service Grant 5P01NS13126.

processing typically causes disorderliness of the hair cell stereocilia

If this conclusion is true it has serious consequences for the study of stereocilia condition via the scanning electron microscope (SEM). Preparation of the cochlea for the SEM involves much more handling of the cochlea than our preparation since for the SEM the bone of the cochlea must be drilled away extensively the organ of Corti is often cut and adjacent tissue of the cochlear duct is removed. In some SEM studies on stereocilia condition including pioneering efforts (Engström Ades & Bredberg 1970) and more recent work (Soudijn 1976) the hair cells (especially IHCs) which are described as "normal" would have been rated as significantly abnormal by our criteria. Moreover the disorderliness of stereocilia that we associated with mechanical artifact can be similar in degree to that described in SEM studies as noise-induced damage (Hunter Duvar 1977).

B Cellular reactions to acoustic trauma

The noise-exposed animals in this study had times as long as 2 years. Since these are longer than in most other studies it is of some interest to compare results with those for shorter survivals.

When survival times are from one to three months there can routinely be up to 50 dB of noise-induced threshold shift when there is only minimal hair cell loss in the appropriate region of the cochlea (Liberman & Kiang 1978). Among the long term survival cats in the present study there were three for which the threshold shift exceeded 40 dB. In each of these cases there were focal regions of significant hair cell loss in that part of the cochlea associated with the CF regions showing threshold shifts (Figs 5 and 6). If these 3 cases are taken to represent typical patterns for acoustic trauma of long-standing then there is a significant difference in the relation between hair cell loss and threshold shift at 2 month survival and at 1½ year survival. If the threshold shifts have stabilized by 2

months after the trauma then some of hair cells which were present (but dysfunctional) at survival times of a few months had, by survival times of 1½ years, been eliminated. Current suggestions for cellular mechanisms underlying the noise-induced loss of hair cells (Bohne 1976) seem inadequate to explain a loss of hair cells which might occur many months after the insult.

There is another difference in the correlations found between histopathology and pathophysiology at short and long survivals. When data were analyzed from animals with survival times of a few months there were many cases in which significant noise induced threshold shift could not be correlated with either hair cell loss or stereocilia damage (Liberman & Kiang 1978) whereas in the present study almost all threshold shift could be correlated with one or the other measure. This discrepancy does not have to be attributed to the difference in survival times, since a different histological technique (celloidin sections) was used in the previous study. Although we evaluated the stereocilia in the sectioned material it was clear at the time that different degrees of orderliness were difficult to discriminate with that technique. Furthermore we have recently seen correlation between disorderliness of the stereocilia and threshold shift in ears with minimal hair cell loss at survival times as short as 2 months, using the surface preparation technique (Liberman unpublished observation).

In both the short and long-term material we have examined fusion of stereocilia was confined almost exclusively to the IHCs, in the apical half of the cochlea. Although fusion was seen in the data from chamber-raised animals it was significantly more common in most of the noise-exposed ears. In cochleas with large regions of hair cell loss the regions bordering the loss typically show isolated IHCs with severely fused and/or very disordered stereocilia whereas isolated OHCs can have stereocilia that look essentially normal (Liberman unpublished observation).

In general the longitudinal and radial distribution of the worst stereocilia damage is complementary to the longitudinal and radial distribution of the "imprints" of the stereocilia in the underside of the tectorial membrane. That is to say fusion is most common on the apical IHCs and only for apical IHCs has it been difficult to demonstrate that the sensory hairs insert into the substance of the tectorial membrane (Kimura, 1966; Hoshino, 1976). Perhaps the insertion of the stereocilia into the tectorial membrane reduces the opportunities for contact between adjacent stereocilia thus reducing the opportunity for noise-induced fusion and disorderliness. This type of speculation could be extended to explain the observation that, among the OHCs, the stereocilia on the first-row cells are most vulnerable to disorderliness (Soudjin, 1976; Hunter-Duvar, 1977). The OHC stereocilia are significantly shorter than those on the other two rows and thus may be less firmly anchored in the tectorial membrane.

C. Contribution of hair cell populations to single-unit thresholds

In our data the selective loss of OHCs appears to be correlated with elevation of thresholds at CF (Figs 5 and 6). Similar results have been reported in other studies with less restricted lesions (Ryan & Dallos, 1975; Evans & Harrison, 1974; Dallos & Harris, 1978). In our cases of chronic acoustic trauma most of the threshold shift could be accounted for by structural changes in the organ of Corti which were clearly visible in the light microscope (Figs. 6 and 10). Although threshold shift was not always associated with hair cell loss in most cases it could be correlated with damage to either OHC or IHC stereocilia. It may be that disruption of the stereocilia on either hair cell group alters events at the micromechanical level thereby elevating the thresholds at CF.

Minimal cochlear damage seems to raise the thresholds of low SR units more than that of

the high or medium classes thus increasing the threshold spread in each region of CF (Figs. 3 and 4). In the data from the most sensitive of the chamber-raised animals the low SR units were about 30–40 dB less sensitive than the high SR units and 10–20 dB less sensitive than the medium-SR units. In all noise-exposed animals in most routine normal animals and even in one of the chamber-raised animals the low SR units were as much as 70 dB less sensitive than high-SR units of similar CF. In many cases this increased threshold spread could be correlated with scattered OHC loss (Figs. 3 and 4).

The suggestion that low SR units might be sensitive indicators of low levels of cochlear damage could be useful in interpreting physiological data from the auditory nerve. The pattern of thresholds for high-SR units allows certain predictions to be made about the pattern of hair cell loss in the cochlea (Lieberman & Kiang, 1978). However when comparing the high-SR thresholds for two different animals it is always possible that differences in transmission characteristics of earlier stages such as the middle ear could add threshold differences (on the order of 20–30 dB) which might obscure the correlations with cochlear histopathology. Differences between ears in amount of threshold spread however cannot be attributed to conductive lesions.

The possibility that the low SR units are more easily damaged than high- or medium-SR units strengthens the overall impression that this small subset of auditory-nerve units is quite different from all other units recorded from the nerve bundle (Lieberman, 1978). The morphological significance of this distinction is not yet clear.

ACKNOWLEDGMENTS

The authors would like to acknowledge the assistance of E. M. Marr, K. E. Michel and G. S. Roberts. Thanks are also due to N. Y. S. Kiang and T. F. Weiss for helpful criticism of the work and the manuscript. This work was supported by US Public Health Service Grant 5P01NS13126.

ZUSAMMENFASSUNG

Es werden Ergebnisse einer physiologischen und histologischen Studie gezeigt welche cinesteils an speziell lärmgeschützt aufgewachsenen Katzen unternommen wurden anderenteils an Katzen welche vorgängig akustisch traumatisiert worden waren. Die bis anderthalb Jahre nach der Traumatisierung beobachteten Katzen hatten in den elektrophysiologisch abgeleiteten Einzelnervenfaserpontentialen bis zu -40 dB erhöhte Hörschwellen was zeitweise nicht mit einem signifikanten Haarzellenverlust indering (Beobachtungen an in Epon eingebetteten Oberflächenpräparaten) Unter all den untersuchten histologischen Merkmalen war es eine regellose Anordnung der Stereocilien in den äußeren und inneren Haarzellen welche am besten mit den Nervenfaserschwelien korreliert waren. Zum Schluß zeigte sich daß die meisten Hörschwellenänderungen in den Bärnerponierten Cochleas entweder durch einen Verlust oder durch eine Schädigung der Haarzellen — beide Parameter deutlich sichtbar unter dem Lichtmikroskop — erklärt werden konnten.

REFERENCES

- Ades H W, Trahiotis C, Kokko-Cunningham A & Averbuch B 1974 Comparison of hearing thresholds and morphological changes in the chinchilla after exposure to 4 kHz tones. *Acta Otolaryngol* (Stockh) 78 197.
- Bohne II A 1972 Location of small cochlear lesions by phase contrast microscopy prior to thin sectioning. *Laryngoscope* 82 1.
- 1976 Mechanisms of noise damage in the inner ear. In *Effects of Noise on Hearing* (ed D H Henderson, R P Hamernik, II S Dosarighi & J H Mills), p 309. Raven Press, New York.
- Dallos P & Harris D 1978 Properties of auditory nerve responses in the absence of outer hair cells. *J Neurophys* 41 365.
- Engström H & Ades H W 1960 Effect of high intensity noise on inner ear sensory epithelia. *Acta Otolaryngol* (Stockh) Suppl 158 19.
- Engström H, Ades II W & Anderson A 1966 *Structural Pattern of the Organ of Corti*. Williams & Wilkins, Baltimore.
- Engström H, Ades H W & Bredberg G 1970 Normal structure at the organ of Corti and the effect of noise induced damage. In *Sensory Hearing Loss* (ed G E W Wolstenholme, J Knight), p 177. J & A Churchill, London.
- Evans E F & Harrison R V 1975 Correlation between cochlear outer hair cell damage and deterioration of cochlear nerve tuning properties in the guinea pig. *J Physiol* 256 43.
- Hoshino T 1976 Attachment of the inner sensory cell hairs to the tectorial membrane. A scanning electron microscope study. *ORL* 38 11.
- Hunter-Duvar I M 1977 Morphology of the normal and the acoustically damaged cochlea. In *Scanning Electron Microscopy*, vol II, p 421. IIT Res. Institute, Chicago.
- Hunter-Duvar I M & Elliott D N 1972 Effect of intense auditory stimulation bearing losses and ear changes in the squirrel monkey. *J Acoust Soc Am* 52 1181.
- 1973 Effects of intense auditory stimulation bearing losses and inner ear changes in the squirrel monkey. *J Acoust Soc Am* 54 1179.
- Kiang N Y S, Liberman M C & Levine R A 1976 Auditory-nerve activity in cats exposed to ototoxic drugs and high-intensity sounds. *Ann Otol Rhinol Laryngol* 85 752.
- Kiang N Y S, Watanabe T, Thomas E C & Clark L F 1965 *Discharge Patterns of Single Fibers in the Cat's Auditory Nerve*. MIT Press, Cambridge, Massachusetts.
- Kimura R 1966 Hairs of the cochlear sensory cell and their attachment to the tectorial membrane. *Acta Otolaryngol* (Stockh) 61 55.
- Liberman M C 1978 Auditory-nerve response from cats raised in a low-noise chamber. *J Acoust Soc Am* 63 44.
- Liberman, M C & Kiang, N Y S 1978 Acoustic trauma in cats: cochlear pathology and auditory nerve activity. *Acta Otolaryngol* (Stockh) Suppl 358 1.
- Lim D J & Merelick W 1971 Acoustic damage of the cochlea. *Arch Otolaryngol* 94 294.
- Lindemann H H & Bredberg G 1972 Scanning electron microscopy of the organ of Corti after intense auditory stimulation: effects on stereocilia and cochlear surface of hair cells. *Arch Otol Rhinol Laryngol* 203 1.
- Ruggero M A 1978 Auditory-nerve correlates of acoustic trauma. *J Acoust Soc Am* 64 136.
- Ryan A & Dallos P 1975 Effect of absence of cochlear outer hair cells on behavioural auditory threshold. *Nature* 253 44.
- Soudijn E R 1976 Scanning electron microscopic study of the organ of Corti in normal and sound-damaged guinea pigs. *Ann Otol Rhinol Laryngol* Suppl 29 1.
- Spoendlin H H 1971 Primary ultrastructural changes in the organ of Corti after acoustic overstimulation. *Acta Otolaryngol* (Stockh) 71 166.
- Spoendlin H & Brun J P 1974 The block-surface technique for evaluation of cochlear pathology. *Arch Otol Rhinol Laryngol* 203 137.
- Wersäll J 1973 Problems and pitfalls in studies of cochlear hair cell pathology. In *Basic Mechanisms of Hearing* (ed A R Møller), p 35. Academic Press, New York.
- M Charles Liberman
Eaton-Peabody Laboratory
Massachusetts Eye and Ear Infirmary
243 Charles Street
Boston
Massachusetts 01114
USA

UPTAKE OF PUTATIVE NEUROTRANSMITTERS IN THE ORGAN OF CORTI

R. L. Gulley, J. Fex and R. J. Wenthold

*From the Laboratory of Neurootology, NINCDS, National Institute of Health,
Bethesda, Maryland*

(Received October 16, 1978)

Abstract In vitro uptake of putative neurotransmitters into the organ of Corti of the guinea pig was studied by autoradiography. After incubation in ^3H -glycine the label was heaviest over the inner hair cell, but was not confined to the synaptic region of the cell. After incubation in ^3H -GABA, ^3H -glutamate and ^3H -aspartate heavy labeling was seen over the fibers and terminals of the efferent olivocochlear bundle. Leucine, an amino acid not thought to be a neurotransmitter, was uniformly taken up by all cochlear structures. The fact that GABA, glutamate and aspartate are taken up into efferents, which are almost certainly cholinergic, suggests that high affinity uptake of these substances is not restricted to terminals in which these substances are released as neurotransmitters.

Most putative neurotransmitters are taken up into neuronal and glial elements through a high-affinity sodium-dependent process. The physiological role of this process has not been determined, but it is believed to be active in the removal of neurotransmitters from the synaptic cleft. Some putative neurotransmitters, for example catecholamines, are specifically taken-up into presynaptic terminals from which they are released (Molnoff & Axelrod, 1971; Iversen, 1974; Iversen et al., 1975). Using radioactive substances and autoradiography, this uptake process provides a method for identifying synapses which may use a specific catecholamine neurotransmitter (Molnoff & Axelrod, 1971; Iversen & Schon, 1973; Schon & Iversen, 1974). Uptake has also been used to localize putative amino acid synapses (Schon & Iversen, 1974; Iversen, 1974; Iversen et al., 1975), although evidence for an uptake of these substances into specific presynaptic terminals is less compelling.

The mammalian cochlea has synapses between hair cells and afferent fibers and synapses between efferent fibers and hair cells or afferent fibers. Evidence suggests ACh may be the major transmitter for the efferent system (Fex, 1974; Fex & Wenthold, 1976; Godfrey et al., 1976; Guth et al., 1976; Fex & Adams, 1978). However, little information is available on the neurotransmitter for the hair cells. In the present study we have mapped autoradiographically the distribution of silver grains over the organ of Corti incubated in vitro in solutions containing different putative neurotransmitters. In vitro conditions were used to control better the concentration and availability of the substances tested. It was intended that these studies might help to characterize the hair cell neurotransmitter.

METHODS AND MATERIALS

NIH guinea pigs weighing between 250 and 325 g were decapitated, the left temporal bone was taken out and the bulla was opened and chipped away, as was most of the bone around the cochlea. The cochlea was dissected in a phosphate-buffered saline solution containing 170 mM NaCl, 5 mM KCl, 10 mM glucose, 1.3 mM MgSO_4 and 20 mM NaPO_4 at pH 7.4, bubbled with 95% O_2 + 5% CO_2 . The cochlear shell and part of the spiral ligament with the stria vascularis was removed. The bony modiolus with the organ of Corti from the end of the first turn to apex, was transferred under

ZUSAMMENFASSUNG

Es werden Ergebnisse einer physiologischen und histologischen Studie gezeigt welche einerseits an speziell lärmgeschützt aufgewachsenen Katzen unternommen wurden, andererseits an Katzen, welche vorläufig akustisch traumatisiert worden waren. Die bis anderthalb Jahre nach der Traumatisierung beobachteten Katzen hatten in den elektrophysiologisch abgeleiteten Einzel-nervenfaserpotentialen bis zu -40 dB erhöhte Hörschwellen was zeitweise nicht mit einem signifikanten Haarzellenverlust inbegriff (Beobachtungen an in Epon eingebetteten Oberflächenpräparaten). Unter all den untersuchten histologischen Merkmalen war es eine regellose Anordnung der Stereocilien in den äußeren und inneren Haarzellen welche am besten mit den Nerven-faserhörschwellen korreliert waren. Zum Schluß zeigte sich daß die meisten Hörschwellenänderungen in den lärmexponierten Cochleas entweder durch einen Verlust oder durch eine Schädigung der Haarzellen — beide Parameter deutlich sichtbar unter dem Lichtmikroskop — erklärt werden konnten.

REFERENCES

- Ades H W, Truhorsky C, Kokko-Cunningham A. & Averbuch B 1974 Comparison of hearing thresholds and morphological changes in the chinchilla after exposure to 4 kHz tones. *Acta Otolaryngol* (Stockh) 78 197.
- Bohne B A 1972 Location of small cochlear lesions by phase contrast microscopy prior to thin sectioning. *Laryngoscope* 82 1.
- 1976 Mechanisms of noise damage in the inner ear. In *Effects of Noise on Hearing* (ed D H Henderson, R P Hamernik, D S Dosanjh & J H Mills) p 309. Raven Press, New York.
- Dalkos P & Harris D 1978 Properties of auditory-nerve responses in the absence of outer hair cells. *J Neurophys* 41 365.
- Engström H & Ades H W 1960 Effect of high intensity noise on inner ear sensory epithelia. *Acta Otolaryngol* (Stockh) Suppl 158 19.
- Engström H, Ades H W & Andersson A 1966. *Structure of Pattern of the Organ of Corti*. Williams & Wilkins, Baltimore.
- Engström H, Ades H W & Bredberg, G 1970 Normal structure at the organ of Corti and the effect of noise induced damage. In *Sensorineural Hearing Loss* (ed G E W Wolstenholme, J Knight) p 177. J & A Churchill, London.
- Evans E F & Harrison R V 1975 Correlation between cochlear outer hair cell damage and deterioration of cochlear nerve tuning properties in the guinea pig. *J Physiol* 256 43.
- Hoashido T 1976 Attachment of the inner sensory cell hairs to the tectorial membrane. A scanning electron microscope study. *ORL* 38 11.
- Hunter-Duvar I M 1977 Morphology of the normal and the acoustically damaged cochlea. In *Scanning Electron Microscopy*, vol II, p 471. IIT Research Institute, Chicago.
- Hunter-Duvar I M & Elliott, D N 1972. Effects of intense auditory stimulation: hearing losses and inner ear changes in the squirrel monkey. I. *J Acoust Soc Am* 52 1181.
- 1973 Effects of intense auditory stimulation: hearing losses and inner ear changes in the squirrel monkey. II. *J Acoust Soc Am* 54 1179.
- Kiang N Y S, Liberman M C. & Levine R A 1976 Auditory-nerve activity in cats exposed to ototoxic drugs and high-intensity sounds. *Ann Otol Rhinol Laryngol* 85 75.
- Kiang N Y S, Watanabe T, Thomas E. C & Clark, L F 1965 *Discharge Patterns of Single Fibers in the Cat's Auditory Nerve*. MIT Press, Cambridge, Massachusetts.
- Klimm R S 1966 Hairs of the cochlear sensory cells and their attachment to the tectorial membrane. *Ann Otolaryngol* (Stockh) 61 55.
- Liberman M C 1978 Auditory-nerve response from cats raised in a low-noise chamber. *J Acoust Soc Am* 63 442.
- Liberman M C. & Kiang N Y S 1978. Acoustic trauma in cats: cochlear pathology and auditory nerve activity. *Acta Otolaryngol* (Stockh) Suppl 358 1.
- Lim D J & Melnick W 1971 Acoustic damage of the cochlea. *Arch Otolaryngol* 94 794.
- Llodermann H H & Bredberg G 1972. Scanning electron microscopy of the organ of Corti after intense auditory stimulation: effects on stereocilia and concave surface of hair cells. *Arch Ohr Nas Kehlkopf* 203 1.
- Roggero M A 1978 Auditory-nerve correlates of acoustic trauma. *J Acoust Soc Am* 64 136.
- Ryan A & Dallos P 1975 Effect of absence of cochlear outer hair cells on behavioural auditory threshold. *Nature* 253 44.
- Soudijn E E 1976 Scanning electron microscopic study of the organ of Corti in normal and sound-damaged guinea pigs. *Ann Otol Rhinol Laryngol* 85 Suppl 29 1.
- Spoendlin H H 1971 Primary ultrastructural changes in the organ of Corti after acoustic overstimulation. *Acta Otolaryngol* (Stockh) 71 166.
- Spoendlin H & Brun J P 1974 The block-surface technique for evaluation of cochlear pathology. *Arch Otol Rhinol Laryngol* 208 137.
- Wersäll J 1973 Problems and pitfalls in studies of cochlear hair cell pathology. In *Basic Mechanisms in Hearing* (ed A R Møller) p 235. Academic Press, New York.
- M Charles Liberman
Eaton-Peabody Laboratory
Massachusetts Eye and Ear Infirmary
743 Charles Street
Boston
Massachusetts 02114
USA

Table 1 Distribution of label over the organ of Corti after incubation with tritiated putative neurotransmitters

	H ₂ OABA	H ₂ Glutamate	H ₂ Aspartate	H ₂ Glycine
<i>Neural structures</i>				
Inner hair cells	-	-	-	+
Outer hair cells	-	-	-	-
Inner spiral bundle	++	++	++	-
Tunnel spiral bundle	++	++	++	-
Tunnel crossing fibers	+	+	-	-
Base of outer hair cells	-	+	-	-
Nerve fiber region of habenula	-	-	-	-
<i>Non-neural structures</i>				
Stria vascularis	-	-	+	++
Basilar membrane	-	+	++	-
Reissner's membrane	-	++	+	++
Habenula	+	-	-	+
Schwann cells	+	-	-	-

a. The amount of label over each cochlear structure is expressed relative to background for that amino acid

hair cells (Fig. 5). These grains are evenly distributed over the entire cell including over the region of the cell which contributes to the reticular lamina. The efferent and afferent fiber bundles are unlabeled as are the outer hair cells.

Leucine

After incubation in ³H-leucine there is a uniform distribution of label over all structures of the organ of Corti: modiolus, stria vascularis and Reissner's membrane (Fig. 6). The label does not accumulate preferentially over any region or structure in the organ of Corti.

DISCUSSION

Glutamic acid and aspartic acid are generally considered to be excitatory neurotransmitters based on their high concentrations in neuronal tissue and their neuronal excitatory effects. They have been suggested as the afferent transmitters in the acousticolateralis system (Steinbach & Bennett 1971; Steinbach 1974; Teeter & Bennett 1975) but the evidence is weak and other studies have shown that glutamic acid and aspartic acid are not potent excitants in the cochlea (Klinke & Oertel 1977; Bobbin & Thompson, 1978). Glycine and

GABA are considered to be inhibitory putative neurotransmitters. GABA has been suggested as the hair cell neurotransmitter based on its synthesis and the uptake of its precursor in the basilar papilla and lateral line organ (Flock & Lam 1974). However studies have shown a low concentration of GABA and its synthesizing enzyme in the organ of Corti (Tachibana & Kuriyama 1974; Fex & Wenthold 1976; Godfrey et al. 1976) indicating it is unlikely that GABA serves as a major transmitter in any capacity in the cochlea.

Our results show that all substances studied are accumulated by cochlear structures. Leucine not considered a neurotransmitter is heavily taken up and uniformly distributed throughout the cochlea, probably reflecting protein synthesis. Glycine is concentrated in inner hair cells but not specifically in the synaptic region.

In the present study glutamic acid, aspartic acid and GABA appear to be associated with efferent fibers and terminals. In the guinea pig, after entering the organ of Corti through the habenula, efferent fibers from the olivocochlear bundle travel within the inner spiral bundle and tunnel spiral bundle (Wright & Preston, 1973; Wright 1975; Wright & Preston, 1975). Within the inner spiral bundle

fluid to a conical Beem capsule for incubation and further processing.

The bony modiolus and organ of Corti were incubated for 20 minutes at 30°C in 100 µl of the buffer with the radioactive substance at a concentration of 10^{-4} M. The ^3H amino acids used for incubation were obtained from New England Nuclear Boston, Massachusetts at the following specific activities: GABA 36.7 Ci/mmole, glutamic acid 23.4 Ci/mmole, aspartic acid 17.8 Ci/mmole, glycine 9.4 Ci/mmole, leucine 50.0 Ci/mmole. After a brief wash in the buffered saline, the tissue was fixed for 1 hour in 4% paraformaldehyde in 0.1 M sodium cacodylate with 20 mM CaCl_2 . The spiral was dissected into turns, washed in 0.2 M sodium cacodylate with 20 mM CaCl_2 and postfixed in 2% OsO_4 in 0.1 M sodium cacodylate. The tissue was then dehydrated in methanol and embedded in Araldite. From each turn, 30 sections, 1–2 µm thick, were cut and placed on slides. The slides were dipped in NTB 2 Kodak emulsion and stored at 4°C for 4 weeks before developing in D-19. The sections were stained with methylene blue—Azure II.

RESULTS

The distribution of the ^3H amino acids over the various cells and regions of the organ of Corti is summarized in Table I.

GABA

In vitro incubation of the organ of Corti in ^3H -GABA yields a pattern of labeling like that seen after in vivo incubation (Richrath et al. 1974). There is a heavy accumulation of label over the inner spiral bundle, tunnel spiral bundle, and tunnel crossing fibers (Fig. 1). In the second turn, most outer hair cells in row 1 and some hair cells in rows 2 and 3 have a cluster of silver grains at their base (Fig. 2). No clusters of silver grains are present at the base of outer hair cells in the apical turns. Neither outer nor inner hair cells have a sig-

nificant accumulation of grains over them. Outer spiral bundles generally have no silver grains over them than surrounding supporting cells. Schwann cells in the bony spiral and habenula are always heavily labeled. Scattered silver grains are present over cellular structures in the organ of Corti surrounding regions including the stria vascularis and Reissner's membrane.

Glutamate

As after incubation in ^3H -GABA, the distribution of silver grains over the organ of Corti after incubation in ^3H glutamate is heavy over the inner spiral bundle and tunnel spiral bundle (Fig. 3). Label over the tunnel crossing fibers and at the base of the outer hair cells is present (Fig. 3) but fewer hair cells and tunnel crossing fibers are labeled than after incubation in GABA. Label is not present over the habenula or over the nerve fibers in the bony spiral. The stria vascularis, basilar membrane, Reissner's membrane are generally heavily labeled. No significant accumulation of label is found over inner or outer hair cells.

Aspartate

After incubation in ^3H aspartate, the inner spiral bundle and tunnel spiral bundle are heavily labeled (Fig. 4). No label is seen over either the tunnel crossing fibers or over the base of outer hair cells. As with ^3H glutamate, the stria vascularis and basilar membrane are heavily labeled and inner and outer hair cells have no significant label over them. The bases of the pillar cells have many silver grains over them (Fig. 4).

Glycine

In general, cells of the organ of Corti accumulate less label after incubation in ^3H glycine than after incubation in the other amino acids. The stria vascularis and Reissner's membrane, however, are heavily labeled. The heaviest accumulation of silver grains over the organ of Corti is over inner

Table 1 Distribution of label over the organ of Corti after incubation with tritiated putative neurotransmitters

	H_3 -GABA	H_3 -Glutamate	H_3 -Aspartate	H_3 -Glycine
<i>Neural structures</i>				
Inner hair cells	-	-	-	+
Outer hair cells	-	-	-	-
Inner spiral bundle	++	++	++	-
Tunnel spiral bundle	++	++	++	-
Tunnel crossing fibers	++	+	-	-
Base of outer hair cells	++	+	-	-
Nerve fiber region of habesula	+	-	-	-
<i>Non-neural structures</i>				
Stria vascularis	-	+	++	++
Basilar membrane	-	++	++	-
Reissner's membrane	-	++	+	++
Habesula	+	-	-	-
Schwann cells	++	-	-	-

The amount of label over each cochlear structure is expressed relative to background for that amino acid.

hair cells (Fig. 5). These grains are evenly distributed over the entire cell including over the region of the cell which contributes to the reticular lamina. The efferent and afferent fiber bundles are unlabeled as are the outer hair cells.

Lectine

After incubation in 3H -leucine there is a uniform distribution of label over all structures of the organ of Corti: modiolus, stria vascularis and Reissner's membrane (Fig. 6). The label does not accumulate preferentially over any region or structure in the organ of Corti.

DISCUSSION

Glutamic acid and aspartic acid are generally considered to be excitatory neurotransmitters based on their high concentrations in neuronal tissue and their neuronal excitatory effects. They have been suggested as the afferent transmitters in the acousticolateralis system (Steinbach & Bennett 1971; Steinbach 1974; Teeter & Bennett, 1975) but the evidence is weak and other studies have shown that glutamic acid and aspartic acid are not potent excitants in the cochlea (Klinke & Oertel 1977; Bobbin & Thompson 1978). Glycine and

GABA are considered to be inhibitory putative neurotransmitters. GABA has been suggested as the hair cell neurotransmitter based on its synthesis and the uptake of its precursor into the basilar papilla and lateral line organ (Flores & Lam 1974). However, studies have shown a low concentration of GABA and its synthesizing enzyme in the organ of Corti (Tachibana & Kuriyama, 1974; Fex & Wentholm 1976; Godfrey et al. 1976) indicating it is unlikely that GABA serves as a major transmitter in any capacity in the cochlea.

Our results show that all substances studied are accumulated by cochlear structures. Leucine, not considered a neurotransmitter, is heavily taken up and uniformly distributed throughout the cochlea, probably reflecting protein synthesis. Glycine is concentrated in inner hair cells but not specifically in the synaptic region.

In the present study glutamic acid, aspartic acid and GABA appear to be associated with efferent fibers and terminals. In the guinea pig after entering the organ of Corti through the habesula, efferent fibers from the olivocochlear bundle travel within the inner spiral bundle and tunnel spiral bundle (Wright & Preston 1973; Wright 1975; Wright & Preston 1975). Within the inner spiral bundle

fluid to a conical Beem capsule for incubation and further processing

The bony modiolus and organ of Corti were incubated for 20 minutes at 30°C in 100 µl of the buffer with the radioactive substance at a concentration of 10^{-6} M. The ^3H amino acids used for incubation were obtained from New England Nuclear Boston Massachusetts at the following specific activities: GABA 36.7 Ci/mmol, glutamic acid 23.4 Ci/mmol, aspartic acid 17.8 Ci/mmol, glycine 9.4 Ci/mmol, leucine 50.0 Ci/mmol. After a brief wash in the buffered saline the tissue was fixed for 1 hour in 4% paraformaldehyde in 0.1 M sodium cacodylate with 20 mM CaCl_2 . The spiral was dissected into turns, washed in 0.2 M sodium cacodylate with 20 mM CaCl_2 and postfixed in 2% OsO_4 in 0.1 M sodium cacodylate. The tissue was then dehydrated in methanol and embedded in Araldite. From each turn 30 sections 1–2 µm thick were cut and placed on slides. The slides were dipped in NTB 2 Kodak emulsion and stored at 4°C for 4 weeks before developing in D-19. The sections were stained with methylene blue–Azure II.

RESULTS

The distribution of the ^3H -amino acids over the various cells and regions of the organ of Corti is summarized in Table I.

GABA

In vitro incubation of the organ of Corti in ^3H -GABA yields a pattern of labeling like that seen after in vivo incubation (Richrath et al 1974). There is a heavy accumulation of label over the inner spiral bundle, tunnel spiral bundle and tunnel crossing fibers (Fig. 1). In the second turn, most outer hair cells in row 1 and some hair cells in rows 2 and 3 have a cluster of silver grains at their base (Fig. 2). No clusters of silver grains are present at the base of outer hair cells in the apical turns. Neither outer nor inner hair cells have a sig-

nificant accumulation of grains over them. Outer spiral bundles generally have no more silver grains over them than surrounding supporting cells. Schwann cells in the bony spiral lip and habenula are always heavily labeled. Scattered silver grains are present over most cellular structures in the organ of Corti and surrounding regions including the stria vascularis and Reissner's membrane.

Glutamate

As after incubation in ^3H -GABA, the distribution of silver grains over the organ of Corti after incubation in ^3H -glutamate is heavy over the inner spiral bundle and tunnel spiral bundle (Fig. 3). Label over the tunnel crossing fibers and at the base of the outer hair cells is present (Fig. 3) but fewer hair cells and tunnel crossing fibers are labeled than after incubation in ^3H -GABA. Label is not present over the habenula or over the nerve fibers in the bony spiral lip. The stria vascularis, basilar membrane and Reissner's membrane are generally heavily labeled. No significant accumulation of label is found over inner or outer hair cells.

Aspartate

After incubation in ^3H -aspartate the inner spiral bundle and tunnel spiral bundle are heavily labeled (Fig. 4). No label is seen over either the tunnel crossing fibers or over the base of outer hair cells. As with ^3H -glutamate, the stria vascularis and basilar membrane are heavily labeled and inner and outer hair cells have no significant label over them. The heads of the pillar cells have many silver grains over them (Fig. 4).

Glycine

In general, cells of the organ of Corti accumulate less label after incubation in ^3H -glycine than after incubation in the other amino acids. The stria vascularis and Reissner's membrane, however, are heavily labeled. The heaviest accumulation of silver grains over the organ of Corti is over inner

any fibers synapse on the radial afferents which terminate on inner hair cells. In turns 2 and 3 efferent fibers cross the tunnel as tunnel crossing fibers and synapse on most outer hair cells in row 1 and some outer hair cells in rows 2 and 3 (Wright & Preston 1973). The number of tunnel crossing fibers decreases progressively towards the apex. The uptake of ^3H -GABA is heaviest in those regions of the organ of Corti containing efferent fibers and terminals. Like the distribution of efferent terminals on the outer hair cells there is less labeling over the base of outer hair cells in the apical turns and row 1 outer hair cells are more consistently labeled than hair cells in rows 2 and 3. This pattern of labeling is similar to that described by Richrath et al. (1974) after *in vivo* incubation of the organ of Corti in ^3H -GABA. The uptake of ^3H -glutamate is similar to that of ^3H -GABA although fewer outer hair cells in turns 2 and 3 have label over their base. Using ^3H aspartate the inner

spiral bundle and tunnel spiral bundle are labeled however no label was seen over the bases of any outer hair cells or tunnel crossing fibers.

The fact that GABA, glutamate and aspartate are taken up into efferents which are almost certainly cholinergic suggests that high affinity uptake of these substances is not restricted to terminals in which they are stored for release as neurotransmitter substances. It appears unlikely that high affinity uptake can be useful for identifying the neurotransmitter of the hair cell to efferent synapses.

ACKNOWLEDGEMENT

We thank Mrs G. R. Nefes for her technical assistance in this project.

ZUSAMMENFASSUNG

Die Verteilung von Silberkörnchen über dem Cortischen Organ des Meerschweinchens wurde in Autoradiogrammen nach Inkubation *in vitro* mit ^3H -markierten putativen synaptischen Transmitteren hochmagnifisch untersucht. Nach Inkubation mit ^3H -Glycyl fand sich eine kräftige Silberkörnchenbeladung über den inneren Haarzellen, die aber nicht auf die synaptischen Response beschränkt war. Inkubation mit ^3H -GABA, -Glutamat und Aspartat führte zu einer kräftigen Markierung der Fasern und Endigungen der efferenten olivo-kochleären Bündels. Lediglich das ventrale Ende der Transmitter ist, wurde von allen cochleären Strukturen gleichmäßig aufgenommen. Die Tatsache daß GABA, Glutamat und Aspartat von efferenten, hochaffinitätsmäßig cholinergen Fasern aufgenommen werden spricht dafür daß „high affinity uptake“ dieser Substanzen nicht auf die Nervenzendigungen beschränkt ist, in denen sie als Transmitter freigesetzt werden.

REFERENCES

- Bolton R. P. & Thompson, M. H. 1978. Effect of putative transmitter on efferent cochlear transmission. *Ann. Otol. Rhinol. Laryngol.* 87, 185.
- Fex, J. 1974. Neural excitatory processes of the inner ear. In *Handbook of Sensory Physiology* (ed. W. D. Keidel & W. D. Neff), vol. VII, pp. 585-646. Springer, Berlin.
- Fex, J. & Adams, J. C. 1978. Alpha-bungarotoxin blocks reversibly cholinergic inhibition in the cochlea. *Brain Res.* (in press).
- F., J. & Wrenthold, J. J. 1976. Choline acetyltransferase, glutamate decarboxylase and tyrosine hydroxylase in the cochlea and cochlear nucleus of the guinea pig. *Brain Res.* 100, 375.

Fig. 1. Autoradiograph of the 2nd turn of an organ of Corti incubated in ^3H -GABA. Label is present over the inner spiral bundle (arrow), tunnel spiral bundle (arrow head), tunnel crossing fibers (small arrows). Schwann cells in the bony spiral lamina (H) are also heavily labeled. $\times 1000$.

Fig. 2. Autoradiograph of the 2nd turn of an organ of Corti incubated in ^3H -GABA. A cluster of silver grains (arrow) is present beneath the base of an outer hair cell in row 1. $\times 200$.

Fig. 3. Autoradiograph of the 3rd turn of an organ of Corti incubated in ^3H -glutamate. The autoradiograph label is present over all cochlear structures, but is heavy over the inner spiral bundle (H), tunnel spiral bundle (arrow head), tunnel crossing fibers (small arrows) and beneath the base of row 1 outer hair cell (arrow). $\times 800$.

Fig. 4. Autoradiograph of the 2nd turn of an organ of Corti incubated in ^3H -aspartate. Heavy labeling is present over the inner spiral bundle (arrow) and tunnel spiral bundle (arrow head). The heads of the pillar cells (star) in the reticular lamina are also heavily labeled. $\times 800$.

Fig. 5. Autoradiograph of the inner hair cell region of the 3rd turn of an organ of Corti incubated in ^3H -glycine. The inner hair cell (H) has more label over it than surrounding structures. The label over the inner hair cell is uniformly distributed over the entire cell. $\times 900$.

Fig. 6. Autoradiograph of the 2nd turn of an organ of Corti incubated in ^3H -leucine. Label is uniformly distributed over all cochlear structures. $\times 900$.



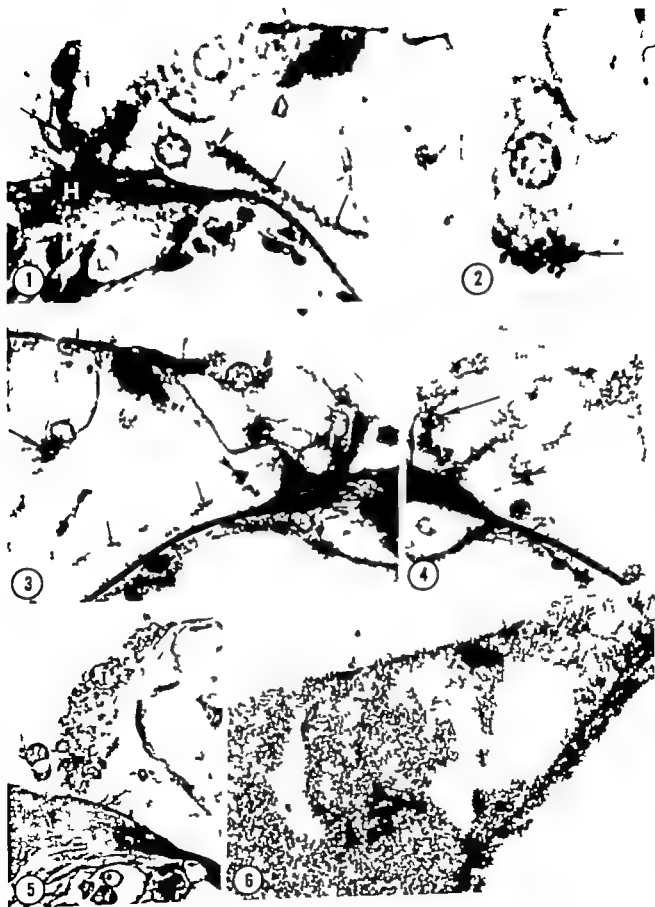

any fibers synapse on the radial afferents which terminate on inner hair cells. In turns 2 and 3 efferent fibers cross the tunnel as well as crossing fibers and synapse on most outer hair cells in row 1 and some outer hair cells in rows 2 and 3 (Wright & Preston 1973). The number of tunnel crossing fibers decreases progressively towards the apex. The uptake of ^3H -GABA is heaviest in those regions of the organ of Corti containing efferent fibers and terminals. Like the distribution of different terminals on the outer hair cells, there is less labeling over the base of outer hair cells in the apical turns and row 1 outer hair cells are more consistently labeled than hair cells in rows 2 and 3. This pattern of labeling is similar to that described by Ruchardt et al. (1974) after *in vivo* incubation of the organ of Corti in ^3H -GABA. The uptake of ^3H -glutamate is similar to that of ^3H -GABA although fewer outer hair cells in turns 2 and 3 have label over their base. Using ^3H -aspartate the inner

spiral bundle and tunnel spiral bundle are labeled; however, no label was seen over the bases of any outer hair cells or tunnel crossing fibers.

The fact that GABA, glutamate and aspartate are taken up into efferents which are almost certainly cholinergic suggests that high affinity uptake of these substances is not restricted to terminals in which they are stored for release as neurotransmitter substances. It appears unlikely that high affinity uptake can be useful for identifying the neurotransmitter of the hair cell to afferent synapses.

ACKNOWLEDGEMENT

We thank Mrs G. R. Nelson for her technical assistance in this project.

ZUSAMMENFASSUNG

Die Verteilung von Silberkornern über das Cortische Organ des Meerschweinchens wurde in Autoradiogrammen nach Inkubation *in vitro* mit ^3H -markierten neuroaktiven synaptischen Transmitteren lichtmikroskopisch untersucht. Nach Inkubation mit ^3H -Glycin fand sich eine kräftige Silberkornbeladung über den inneren Haarzellen, die aber nicht auf die synaptischen Region beschränkt war. Inkubation mit ^3H -GABA, -Glutamat und -Aspartat führte zu einer kräftigen Markierung der Fasern und Endigungen des efferenten olivokochlearen Bündels. Letzteres, das vermutlich kein Transmitter ist, wurde von allen cochlearen Strukturen gleichmäßig aufgenommen. Die Tatsache, daß GABA, Glutamat und Aspartat von efferenten, höchstwahrscheinlich cholinergen Fasern aufgenommen werden, spricht dafür, daß „high affinity uptake“ dieser Substanzen nicht auf die Nervenzendigungen beschränkt ist, in denen sie als Transmitter freigesetzt werden.

REFERENCES

- Bobbitt, R. P. & Thompson, M. H. 1978. Effects of putative transmitters on afferent cochlear transmission. *Ann. Otol. Rhinol. Laryngol.* **87**, 185.
- Pek, J. 1974. Neural excitatory processes of the inner ear. In *Handbook of Sensory Physiology* (ed. W. D. Keidel & W. D. Neff), vol. VII, pp. 585-646. Springer, Berlin.
- Felix, J. & Adams, J. C. 1978. Alpha-bungarotoxin blocks reversibly cholinergic inhibition in the cochlea. *Brain Res.* (in press).
- Felix, J. & Westhead, R. J. 1976. Choline acetyltransferase, glutamate decarboxylase and tyrosine hydroxylase in the cochlea and cochlear nucleus of the guinea pig. *Brain Res.* **109**, 575.

- Flock A & Lam D M K 1974 Neurotransmitter synthesis in inner ear and lateral line sense organs *Nature* (London) 249 142.
- Godfrey D A, Carter J A, Berger S J & Matschnsky F M 1976 Levels of putative transmitter amino acids in the guinea pig cochlea *J Histochem Cytochem* 24 468
- Godfrey D A, Krganowski J J & Matschnsky F M 1976 Activities of enzymes of the cholinergic system in the guinea pig cochlea *J Histochem Cytochem* 24 470
- Guth P S, Norris C H & Bobbin R P 1976 The pharmacology of transmission in the peripheral auditory system *Pharm Rev* 28 93
- Iversen L L & Schon F 1973 The use of autoradiographic techniques for the identification and mapping of transmitter specific neurons in CNS. In *New Concepts in Transmitter Regulation* (ed A Mandell) pp 153-195 Plenum Press, New York.
- Iversen L L 1974 Uptake mechanisms for neurotransmitter amines *Biochem Pharm* 23 1977
- Iversen L L, Dick F, Kelley J S & Schon F 1975 Uptake and localization of transmitter amino acids in the nervous system. In *Metabolic Compartmentation and Neurotransmission* (ed S Berl, D D Clark & D Schneider) pp 65-89 Plenum Press, New York
- Klinke R & Oertel W 1977 Amino acids—putative afferent transmitter in the cochlea *Exp Brain Res* 30 145
- Mollinoff P B & Axelrod J 1971 Biochemistry of catecholamines *Ann Rev Biochem* 40 465
- Richrath W, Kraus H & Fromme H G 1974 Lokalisation von ^3H - γ -Aminobuttersäure in der Cochlea *Arch Oto-Rhino-Laryngol* 208 283
- Schon F & Iversen L L 1974 The use of autoradiographic techniques for the identification and mapping of transmitter-specific neurons in the brain *Lf Sciences* 13 157
- Steinbach A B 1974 Transmission from receptor cell to afferent nerve fibers. In *Synaptic Transmission and Neuronal Interaction* (ed M V L Bennett) pp 125-140 Raven Press, New York.
- Steinbach A B & Bennett M V L 1971 Effects of divalent ions and drugs on synaptic transmission at phasic electroreceptors in a mormonid fish *J Gen Physiol* 58 580
- Tachibana M & Kuriyama K 1974 Gamma-aminobutyric acid in the lower auditory pathway of the guinea pig *Brain Res* 69 370
- Teeter J H & Bennett, M V L 1975 Synaptic transmission in an acousticolateralis receptor *Neuroscience Abstracts* 1 648
- Wright C G & Preston R. E. 1973 Degeneration and distribution of efferent nerve fibers in the guinea pig organ of Corti: A light and scanning electron microscopic study *Brain Res* 38 37
- Wright, C G 1975 Cochlear innervation in the guinea pig. I The inner spiral bundle region. *Acta Otolaryngol* (Stockh) 80 220
- Wright C G & Preston R. E. 1975 Cochlear innervation in the guinea pig. II The spiral tunnel bundle *Acta Otolaryngol* (Stockh) 80 335

Dr Jorgen Fex
LNO/INNCDS
National Institutes of Health
Bldg 365D32
Bethesda
Maryland
USA 20014

STRUCTURAL CHANGES IN THE ORGAN OF CORTI OF THE GUINEA PIG AFTER OBSTRUCTION OF THE ARTERIAL BLOOD FLOW TO THE INNER EAR

Lars-Erik Afzelius and Jarle Aarås

From the Department of Otorhinolaryngology, University Hospital, Lund, Sweden

(Received December 8, 1978)

Abstract Forty-one young guinea pigs were studied after obstruction of the anterior inferior cerebellar artery in order to ascertain the effects on the surface specimens of the organ of Corti. Most of the animals had damage in the third and fourth turns (22) and a minority of these had decussate and destruction cysts (5). Our hypothesis is that one of the causes of Ménière disease is an interference with the inner ear circulation and our plans for testing this hypothesis are given.

A comprehensive study of the circulation in the inner ear of normal guinea pigs was made by Axelsson in 1968.

Several authors have studied the pathological changes and lesions in the receptor organs of the inner ear after experimental obstruction of the supplying and draining vessels. Kimura & Perlman (1956) found after acute venous obstruction in the guinea pig a degeneration of the sensory epithelium of the organ of Corti with a loss of outer hair cells which were more vulnerable than the inner hair cells. After acute arterial obstruction the damage was more pronounced than after the venous obstruction (Kimura & Perlman 1958). Perlman et al (1959) completed this study with intermittent closure of the internal auditory artery and they found histological changes in the labyrinth after one hour of obstruction. In none of these studies was any vestibular hydrops reported.

Degenerative changes in the organ of Corti occur most often in the basal turn e.g. after treatment with ototoxic drugs (Hawkins & Lurie 1953, Lurie 1955, Benitez et al. 1962)

and atrophic changes associated with ageing (Schuknecht, 1955, Schuknecht & Igarnish 1964). On the other hand Alford et al (1965) and Bernstein & Silverstein (1966) have shown changes in the apical turn of the cochlea after obstruction of the arterial supply. Bernstein & Silverstein (1966) have also revised the preparations from Kimura & Perlman (1958) and found the same damage in the apical turn. Bernstein & Schuknecht (1967) also showed lesions of the apical region of the cochlea after experimental trauma to the round and oval windows.

All these studies were made on conventional histological preparations. To make a more detailed description of the histological status of the neuroepithelial surface the preparation technique *ad modum* Engström et al (1966) is more suitable.

The aim of the present study was to investigate the location and extent of damage in the organ of Corti after obstruction of the anterior inferior cerebellar artery in the guinea pig using the technique according to Engström et al. (1966).

MATERIAL AND METHOD

Forty-one healthy young guinea pigs weighing about 250 grams were used. Before the experiment their hearing was tested by Preyer's reflex and all the animals were found to have a normal reflex threshold.

The animals were anaesthetized by intra-

- Flock, A. & Lam D. M. K. 1974 Neurotransmitter synthesis in inner ear and lateral line sense organs. *Nature* (London) 249: 142.
- Godfrey D. A., Carter J. A., Berger S. J. & Matschinsky F. M. 1976 Levels of putative transmitter amino acids in the guinea pig cochlea. *J. Histochem. Cytochem.* 24: 468.
- Godfrey D. A., Krganowski J. J. & Matschinsky F. M. 1976 Activities of enzymes of the cholinergic system in the guinea pig cochlea. *J. Histochem. Cytochem.* 24: 470.
- Guth P. S., Norris C. H. & Bobbin R. P. 1976 The pharmacology of transmission in the peripheral auditory system. *Pharm. Rev.* 28: 95.
- Iversen L. L. & Schon F. 1973 The use of autoradiographic techniques for the identification and mapping of transmitter specific neurons in CNS. In *New Concepts in Transmitter Regulation* (ed. A. Mandell) pp. 153-195. Plenum Press, New York.
- Iversen L. L. 1974 Uptake mechanisms for neurotransmitter amines. *Biochem. Pharm.* 23: 1977.
- Iversen L. L., Dick, F., Kelley J. S. & Schon F. 1975 Uptake and localization of transmitter amino acids in the nervous system. In *Metabolic Compartmentation and Neurotransmission* (ed. S. Berl, D. D. Clark & D. Schneider) pp. 65-89. Plenum Press, New York.
- Klinke R. & Oertel W. 1977 Amino acids—putative afferent transmitter in the cochlea. *Exp. Brain Res.* 30: 145.
- Mobnoff P. B. & Axelrod J. 1971 Biochemistry of catecholamines. *Ann. Rev. Biochem.* 40: 465.
- Richrath W., Kraus H. & Fromme H. G. 1974 Lokalisation von ^3H - γ -Aminobuttersäure in der Cochlea. *Arch. Oto-Rhino-Laryngol.* 208: 283.
- Schon F. & Iversen L. L. 1974 The use of autoradiographic techniques for the identification and mapping of transmitter specific neurons in the brain. *Life Sciences* 15: 157.
- Steinbach A. II. 1974 Transmission from receptor cells to afferent nerve fibers. In *Synaptic Transmission and Neuronal Interaction* (ed. M. V. L. Bennett) pp. 105-140. Raven Press, New York.
- Steinbach A. B. & Bennett M. V. L. 1971 Effects of divalent ions and drugs on synaptic transmission at phasic electroreceptors in a mormonid fish. *J. Gen. Physiol.* 58: 580.
- Tachibana M. & Kuriyama K. 1974 Gamma-aminobutyric acid in the lower auditory pathway of the guinea pig. *Brain Res.* 69: 370.
- Teeter J. H. & Bennett M. V. L. 1975 Synaptic transmission in an acousticolateralis receptor. *Neuroscience Abstracts* 1: 648.
- Wright C. G. & Preston R. E. 1973 Degeneration and distribution of efferent nerve fibers in the guinea pig organ of Corti: A light and scanning electron microscopic study. *Brain Res.* 38: 37.
- Wright C. G. 1975 Cochlear innervation in the guinea pig. I. The inner spiral bundle region. *Acta Otolaryngol.* (Stockh.) 80: 220.
- Wright C. G. & Preston R. E. 1975 Cochlear innervation in the guinea pig. II. The spiral tunnel bundle. *Acta Otolaryngol.* (Stockh.) 80: 335.

Dr Jorgen Fex
LNO/MNCDS
National Institutes of Health
Bldg 36/5D32
Bethesda
Maryland
USA 20014

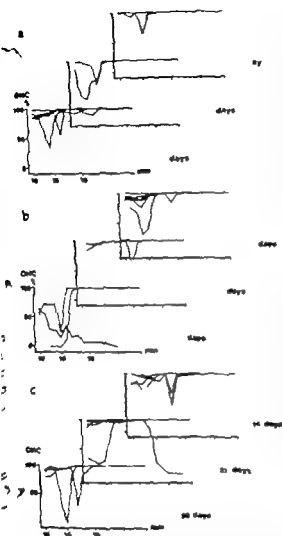

Fig. 2. A summary of the surface specimens from three animals sacrificed 18 hours or more after the occlusion of the anterior inferior cerebellar artery: covers 1-4 days, b 5-8 days and c 14-28 days. OHC = outer hair cell. The hair cell loss is here graphically shown as percentage loss in each millimetre in relation to the location in the organ of Corti from base to apex.

shown damage in the apical turn of the cochlea (Alford et al. 1965; Bernstein & Silverstein 1966). These studies, however, were done on sectioned specimens which give no exact information on the location of and variation in the damage. By using a method with surface preparation a more detailed examination can be made.

In the present study the damage was found in the third and apical turn of the cochlea at a maximum of 15-17 mm from the base and leaving in most of the cases (17) the last apical mm intact. In the two cases with damage in the basal turn we strongly suspect that not only was the arterial supply blocked but the venous drainage as well. It seems that the damage can first be seen after 17 hours and the destruction increases during the first week after obstruction of the arterial supply. Even after an observation time of 4 weeks there were no pathological changes in the basal turn with the above-mentioned exceptions.

In 3 animals we found a pronounced loss of balance and a destruction nystagmus post-operatively and thus there must also have been an interference with the blood supply to the vestibular part of the inner ear.

This study has thus shown that obstruction of the anterior inferior cerebellar artery gives rise in a majority of the animals to damage in the third and fourth turns of the organ of Corti. This part corresponds to a low tone loss in the audiogram.

There were 8 animals sacrificed 18 hours and later postoperatively which showed no damage to the organ of Corti. According to Axelsson (1968) there are some cases where a good collateral circulation is established and those animals with an intact organ of Corti after the obstruction of the arterial supply probably had such a circulation.

The results of this study on damage to the outer hair cells in the third and fourth turns of the cochlea in a majority of the animals and loss of balance with destruction nystagmus in some animals have raised the question whether disturbances in the circulation in the an-

rected towards the healthy ear. The majority of the animals were unsteady during the first postoperative hours but no nystagmus was seen.

DISCUSSION

Previous studies on the effects of obstruction of the anterior inferior cerebellar artery have

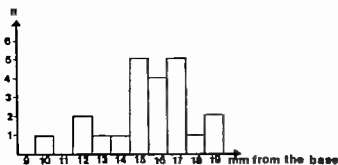

Fig. 1 The location of the maximal destruction on the surface specimen in those 22 animals with a defined maximum

peritoneal injection of Nembutal 30 mg/kg body weight. A submental incision was made. The styloid process was exposed and fractured medially to give a good exposure of the auditory bulla. After having removed the anterior wall of the bulla an excellent approach to the middle ear cavity was established. By removing the medial wall of the bulla at the level of the basal turn of the cochlea the anterior inferior cerebellar artery was visualized under the dura. For good access to the vessel the dura was opened wide. To ensure complete obstruction of the blood flow the vessel was avulsed. Haemostasis was achieved with a piece of Surgicel. The wound was closed with skin sutures.

The animals were sacrificed after 3, 6, 12, 18 and 24 hours and 3, 4, 5, 7, 14, 21 and 28 days respectively after the operation. After decapitation the temporal bones were removed and the tympanic bulla opened. With the temporal bone submerged in the fixation fluid of 1.5% buffered osmium tetroxide the round window membrane was opened, the stapes was extracted or pushed into the vestibule and through a small opening in the apex the cochlea was perfused with the fixation fluid. The specimen was kept submerged in the osmium tetroxide solution for 2 hours and subsequently stored in 70% alcohol until micropreparation. The preparation was performed under a stereo microscope and a surface specimen of the whole organ of Corti was made. This technique is described in detail by Engström et al. (1966).

The surface preparations were studied in a phase-contrast microscope and the whole organ of Corti from base to apex was investigated. The hair cell loss was thoroughly registered for each row separately and is graphically shown as hair cell loss in each millimetre in relation to the location in the organ of Corti from base to apex.

The non-operated ear served as a control for hereditary and acquired inner ear disease.

RESULTS

Among those 7 animals sacrificed within 12 hours after the occlusion there was no hair cell damage.

Of the 34 animals sacrificed 18 hours or later after the occlusion 23 (67.6%) had more or less pronounced damage of the hair cells. Another 3 (8.8%) could not be studied because of damage during micropreparation at the usual location of the pathological findings. The remaining 8 were intact and no damage of the hair cells was seen.

Fig. 1 shows the location of maximum damage of the hair cells in 22 of the 23 animals damaged. The 23rd was excluded because the entire organ of Corti was destroyed. Three of the 23 animals had additional changes: one was totally destroyed from the 15th mm to the apex, one also had a maximum at 11 mm and the third was also damaged from 1 to 8 mm. All the surface specimens are illustrated separately in Fig. 2 a-c which also illustrates how the damage process continues during the first week after the obstruction.

It seems that with exception of the 2 above-mentioned animals no damage will occur from the 1st to the 9th mm whatever the time elapsed after the arterial occlusion.

In all the damaged surface specimens the pathological changes were found in the outer hair cells while the inner hair cells seem almost resistant to the loss of blood supply from the anterior inferior cerebellar artery. Three of the animals had a pronounced loss of balance postoperatively and a clear

FURTHER STUDIES OF THE MEMBRANE POTENTIAL OF THE STRIA CELLS OF THE GUINEA PIG IN VITRO

J T Y Chou and D Heffenbrecht

From the Department of Otolaryngology and the *Department of Pharmacology
Johann Wolfgang Goethe-University Frankfurt am Main, Western Germany

(Received May 8, 1978)

Negative membrane potentials from the stria
vascularis of the guinea pig have been recorded *in vivo*.
The negative membrane potentials from the stria cells
also have been recorded for as long as 2 minutes *in*
vitro. They varied from -20 mV to -49 mV irrespective
whether the stria vascularis was immersed in Ringer's
solution or in K-Ringer solution (approximating to the
position of an endolymph). Labelling of the inserted
cells from which the membrane potential had been
recorded demonstrated that the microelectrode tip was
in the cell. These cells will continue to show electrical
activity for some time when immersed in suitable media.

The membrane potential of stria cells of the
guinea pig *in vitro* has been found (Chou et al.
1975) to be approximately -30 mV in both
Ringer's solution and K-Ringer's solution in
which sodium ions have been replaced by
150 mM potassium ions. The composition of
the latter medium may be regarded as ap-
proximating to that of an endolymph. The
insertion of a microelectrode into a stria cell
is always very difficult and since the stria
cells are small a high degree of accuracy is
essential. In the present series of experiments
both *in vivo* and *in vitro* measurements have
been made. Electrodes with tip diameters not
greater than 0.5 μ m have been used with the
aid of the electrode tip located by elec-
trochromic dye injection. To facilitate inter-
pretation of the results the surface structure
of the stria vascularis has been examined using
scanning electron microscope.

METHODS

A series of experiments were performed
on more than 50 guinea pigs (weighing

260-800 g). In order to measure the membrane
potentials of the stria cells *in vivo* and *in vitro*
For the latter two separate media were used.
(1) Krebs-Ringer's solution with substrates,
and (2) Ringer's solution in which Na⁺ is re-
placed by 150 mM K⁺. This medium was pre-
pared according to the formula given by Kuy-
pers (1969). Substrates were added and the pH
adjusted to 7.4 (Misrahy et al. 1958).

Electrodes

Electrodes were prepared by drawing out
Corning glass, with an outer diameter of 1.5
mm (Supplier: Ernst Keller & Co. A.G.
Glasapparate-Fabrik 4002-Basel, Switzerland)
using a vertical electrode puller (Modell GA
10286, Firma Heinz Albrecht, München, FGR).
Before drawing out the glass tube a fine glass
fibre of about 25-40 μ m in diameter was placed
inside it. This facilitated the subsequent filling
with potassium chloride solution. As de-
scribed by K. Tasaki and his co-workers
(Tasaki et al. 1968) the remarkable charac-
teristic of electrodes filled by this method is
their low electrical resistance. The resistance
of the electrodes was between 20 and 50 M Ω .

The sizes of the electrode tips were mea-
sured with a $\times 100$ flat-field objective but with-
out using immersion oil, which would have
contaminated them. The working distance of a
 $\times 100$ objective is minute in the range 110-
160 μ m so that care must be taken to ensure
that the lens does not touch the tip of the
electrode. Alternatively a $\times 40$ objective with

terior inferior cerebellar artery might be part of the etiology of Meniere's disease. Only 3 animals lost their balance and developed nystagmus though the majority of animals were somewhat unsteady postoperatively.

Patients who do not have a good collateral circulation in the apical part of the cochlea might possibly develop Meniere's disease if the blood flow in the anterior inferior cerebellar artery is interrupted. A spasm in the supplying vessel could then lead to an attack of vertigo combined with a low tone loss.

In order to test the hypothesis that intermittent obstruction of the arterial blood flow is a possible etiological factor in Ménière's disease we are trying to find a method by which to achieve intermittent obstruction of the vessel in conscious animals. Further we intend to perform bilateral obstruction and test the hearing on the assumption that these animals have a loss of their basal hearing capacity. The study will be completed with nystagmographic examinations during and after the arterial obstruction.

ZUSAMMENFASSUNG

41 Meerschweinchen wurden auf oberflächliche Veränderungen im Cortischen Organ untersucht nach Abklemmung der Arteria cerebellaris anterior inferior. Die meisten Tiere zeigten Lausen in der dritten und vierten Windung; darunter befanden sich welche die auch Schwindel und Destruktionsnystagmus zeigten. Unsere Hypothese ist demnach daß eine Erklärung für die Ménièresche Krankheit in einer Kreislaufstörung im Innenohr liegen könnte. Unsere Pläne für die Untersuchung dieser Hypothese werden erläutert.

REFERENCES

- Alford III R., Shaver E. F., Rosenberg, J. J. & Geyford, F. R. 1965. Physiologic and histopathologic effects of microembolism of the internal auditory artery. *Ann Otol Rhinol Laryngol* 74: 723.
- Axelsson A. 1968. The vascular anatomy of the cochlea in the guinea pig and in man. *Acta Otolaryngol (Stockh)* Suppl. 243.
- Benitez J. T. & Brandenburg J. H. 1966. Pathologic changes in human ear after lumbectomy. *Arch Otolaryngol* 75: 192.
- Bernstein, J. M. & Schuknecht H. F. 1967. Lesions of the apical region of the cochlea. *J Laryngol Otol* 81: 1.
- Bernstein J. M. & Silverstein, H. 1966. Anterior cerebellar and labyrinthine artery. *Arch Otolaryngol* 83: 422.
- Engström, H., Ades, H. W. & Andersson A. 1946. *Structure and Pattern of the Organ of Corti*. Almqvist & Wiksell, Uppsala.
- Hawkins, J. E. & Lurie M. H. 1953. The ototoxicity of dihydrostreptomycin and neomycin in the cat. *Acta Otol Rhinol Laryngol* 6: 1128.
- Kimura, R. & Perlman H. B. 1956. Extensive vessel obstruction of the labyrinth. A. Cochlear changes. B. Vestibular changes. *Ann Otol Rhinol Laryngol* 65: 132 and 620.
- Kimura, R. & Perlman, H. B. 1958. Arterial obstruction of the labyrinth. Part I. Cochlear changes. Part II. Vestibular changes. *Ann Otol Rhinol Laryngol* 67: 5 and 25.
- Lurie M. H. 1955. Wherry memorial lecture; ototoxicity of drugs. *Trans Am Acad Ophthalmol Otolaryngol* 59: 111.
- Perlman H. B., Kimura, R. & Fernández C. 1959. Experiments on the temporary obstruction of the internal auditory artery. *Laryngoscope* 69: 991.
- Schuknecht H. F. 1955. Presbycusis. *Laryngoscope* 65: 402.
- Schuknecht H. F. & Iguchi, M. 1964. Pathology of slowly progressive sensorineural deafness. *Trans Am Acad Ophthalmol Otolaryngol* 68: 222.
- Lars Erik Afzelius M.D.
Dept of Otorhinolaryngology
University Hospital
S-220 05 Lund
Sweden



Fig. 2 (A) Scanning electron microscope photograph of the surface of the stria vascularis of guinea pig, to show the surface prominences (*P*) and posterior microvilli. (B) A cochlea which has been cut in half with the pigmented stria facing upwards. A recording electrode (*E*) is held in vertical position, with its movement allowing insertion in the direction of its axis and perpendicular to the surface of the stria cell (*SV*).

(4) 30 mm in diameter and 10 mm deep was used to hold the opened cochlea which had to remain fully immersed. The external cochlear wall (*p*) was firmly fixed to the base of the trough by means of a small drop of *histo-acril blue* (Supplier B Braun Melsungen A G 3508 Melsungen FGR). Care was taken to ensure that the stria vascularis was facing upwards in the manner shown in Fig. B. The trough attached to the holder (*j*)—details of this instrument are given in Chou et al. 1975—and an illuminated glass fibre (\varnothing 5 mm) (*f*) was placed just below the trough and specimen. This method of illumination avoids any

heating of the specimens by the light source or reflection of light by the medium. The stria vascularis attached to the inner wall of the cochlea, was observed through a binocular microscope.

The trough contained about 3 ml of the medium (*m*) which was changed continuously except during recording. The recording was carried out at 36°C a temperature close to the guinea pig's body temperature with a few readings taken at room temperature. The whole procedure from removal of the half cochlea to the first recording from a stria cell can be easily accomplished within 5 minutes.

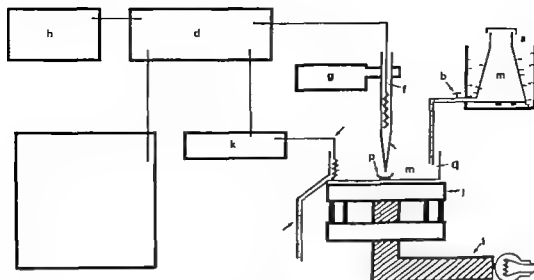

Fig. 1. Diagram of apparatus used for electrical recording from the stria vascularis of the guinea pig. *a* medium reservoir in thermostat, *b* screw clip on inflow lead, *c* outflow, *d* amplifier and bridge, *e* microelectrode, *f* silver-silver chloride wire, *g* Leitz micromanipulator.

h stimulator, *j* Jolter, *k* voltage calibrator, *l* illuminated glass fibre, *m* modum, *n* reference electrode, *o* oscilloscope and electronic recorder, *p* specimen: cochlear wall and stria vascularis, *q* trough.

a working distance in the range 200–600 μm can be used. In this case the tube length of the microscope must be extended in order to obtain a clear reading with the least diminution of quality of the image. The tips of the electrodes were measured and examined immediately before use so that any with a very fine tip that had become blocked by small air bubbles could be discarded. According to this method, the measured external diameter of the electrode tips used in these experiments were about 0.6–0.8 μm but because of the quality of the image, the apparent size as measured is subject to considerable error.

It is desirable to have a reliable measurement of the exact size of the electrode tip. Representative samples of electrodes were therefore submitted to Dr L. Schmidt and Dr M. Schneider of Senckenbergisches Zentrum der Pathologie of the J. W. Goethe Universität Frankfurt am Main for examination in the scanning electron microscope. With their permission two photographs of typical electrodes are reproduced in Fig. 4 (C, D). They show that the electrode external diameters at the tips are about 0.28 and 0.38 μm .

In vivo

The technique for exposing the cochlea and inserting the electrode through the spiral ligament and stria vascularis into the scala media has been described in a previous paper (Chou et al. 1975). The microelectrode was mounted on the holder of a Leitz manipulator. The fine vertical mechanical drive of the manipulator performed a very exact movement. One small division was calculated to be equivalent to 1 μm . The rate of electrode insertion (from the small hole made on the cochlear wall through spiral ligament and stria vascularis) was coordinated with the speed of the electronic recorder. For example, a 25 μm advance of the electrode tip corresponded to a recording distance of 1 cm in 15 seconds.

In vitro

The apparatus and electrical circuit for *in vitro* experiments are shown diagrammatically in Fig. 1. The cochlea was exposed and cut in half so that the part with intact stria vascularis but without modiolus could be immersed immediately and thoroughly washed in one or other of the two media. A trough

Fig. 4. (A) Stria vascularis of the guinea pig, from the basal turn of the cochlea, labelled with potassium ferricyanide. The dark spot (I) on the right was produced by electrophoretic dye-injection, to identify stria cell. The basic was cut longitudinally (10 μ m). (B) Stria cell near the Reissner's membrane was intensely marked by electrophoretic dye-injection (I). RV, remnant of Reissner's membrane. SV, Stria vascularis; SL, spiral ligament; CW, cochlear wall. Transverse section from the second turn of the cochlea (10 μ m). (C, D) Photomicrographs of typical electrodes obtained with scanning electron microscope. The gap in the horizontal bar represents 0.5 μ m. tip diameter = 0.28 μ m. D: tip diameter = 0.38 μ m.

- (3) Slow: about 25 μ m per second or less. A progressive negative deflection was always observed before the rise to the positive endocochlear potential (Fig. 3A).

In 86 measured recordings from 86 different cochleae, when glass microelectrodes filled with 3 M KCl were inserted slowly there was always a negative deflection before the positive endocochlear potential was recorded. The average value of this negative potential was -12 mV with a maximum value of about -17 mV.

Fig. 3A shows a recording of the endocochlear potential from the basal turn of the cochlea. The electrode passed through an aperture made in the cochlear wall, the spiral ligament and stria vascularis. A progressive negative potential was observed just before the positive potential. The negative potential (that in Fig. 3A is about -10 mV) indicates that the electrode tip was within tissue (N.B. In these recordings the time runs from the right to the left).

II Electrodes filled with isotonic KCl (110 mM)

In these experiments from 30 cochleae the expected negative potential when the electrode was passing through the stria vascularis was not observed. Positive endocochlear potentials were of the order of 70 mV (Fig. 3B).

Membrane potential of Stria Cells *in vitro*

Although *in vitro* there was a most convincing relationship between the observed structure and the negative potential inside the stria vascularis the exact correlation remained in doubt. *In vitro* experiments were therefore carried out with the apparatus already described. Before presenting these results, one feature of the material and a technique must be briefly described.

Surface structure of the stria vascularis

When viewed in the scanning electron microscope it can be seen that the surface of the stria vascularis is not smooth (Fig. 2A). There are prominences on the surface approximately 1.5 μ m in diameter as well as numerous microvilli.

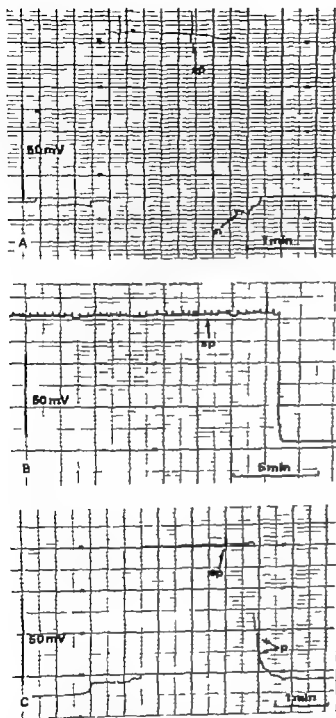

Fig 3 Typical recordings of the endocochlear potential from the scala media of guinea pigs. The small spikes (sp) shown in all three recordings correspond to the movement of the tympanic membrane (N.B. The time runs from right to left on the recordings) (A) Electrode filled with 3 M KCl. There is always a negative potential (n) just before the registration of the endocochlear potential. Rate of insertion 25 $\mu\text{m}/15$ sec. Electrode tip diameter approx. 0.4 μm . (B) Electrode filled with 110 mM KCl. No negative potential was observed before the positive endocochlear potential. Rate of insertion 25 $\mu\text{m}/15$ sec. Electrode tip diameter approx. 0.4 μm . (C) Electrode filled with 3 M KCl. The tip diameter was approx. 5 μm . Distinct positive steps (p) are shown until the endocochlear potential registered. Rate of insertion, 25 $\mu\text{m}/15$ sec.

Recording Equipment

This is illustrated in Fig 1. The glass micro-electrode—with a silver-silver chloride wire (f)—was connected to a Keithley 604 differential amplifier or a bridge circuit (d) and the reference electrode (n) was placed in the medium. The output was displayed on a Tektronix oscilloscope 5113 or registered on an electronic recorder (o). Usually a recording speed of 4 cm per minute was used. The voltages of the oscilloscope and electronic recorder were accurately calibrated (A). The stimulator (h) was used to provide pulses for measurement and checking of the electrode resistance before and after insertion.

RESULTS

Measurements of Endocochlear Potentials and Membrane potentials of Stria Cells *in vivo*

Throughout the investigations it was observed that the results obtained were dependent upon (1) the diameter of the electrode tip (2) the concentration of the electrolyte filling the electrode and (3) the rate at which the electrode was inserted into the scala media through the spiral ligament and stria vasculans.

Two electrolyte concentrations were used for the study of the positive endocochlear potential and membrane potential of stria vasculans cells *in vivo*: 3 M KCl and isotonic (110 mM) KCl solutions.

1. Electrodes filled with 3 M KCl

These were inserted through the spiral ligament and stria vasculans into the scala media at different rates.

- (1) Fast: in the order of 150 μm or more per second. No deflection or very small negative deflection was observed before the positive endocochlear potential.
- (2) Moderately fast: 50 μm per 15 sec to 75 μm per 15 sec. A negative deflection was always observed before the positive endocochlear potential.

higher than 150 mM. Microanalysis by flame photometry has been used to determine the contents of dried stria tissue but the technique for obtaining uncontaminated stria still needs to be improved.

Membrane potentials that are insensitive to the external potassium concentration are known to exist. For example the membrane potentials of somatic muscle cells from *Ascaris* are insensitive to the external potassium concentration (del Castillo et al. 1964; Bradney & Caldwell, 1964, 1971). So is the *Nitella* (Katsuo 1968). Muscle fibres can make their membrane potentials insensitive to external concentrations of potassium by equilibration in Ringer's solution that contains higher concentrations of potassium (Beague et al. 1975).

In the present series of experiments an unstable positive potential was frequently observed before the microelectrode was properly inserted into a stria cell. This was followed by a stable negative potential or sometimes a small unstable negative potential as shown in Fig. 5E. The unstable positive potential is believed to be an insertion artefact caused by bending of the electrode tip or otherwise subjecting it to stress prior to insertion through the cell membrane. Since the reading was made *in vivo* such a positive potential (or positive steps) could not be related to the positive endocochlear potential.

A small unstable negative potential (see Fig. 5E c) was observed fairly often. This appeared to be because the electrode was inserted in the position of one of the prominiences shown in Fig. 4A. This interpretation was supported by the height of the negative potential as well as its instability. Since the Jolter instrument gives only a small forward vibration of 1–2 μm each time the electrode tip (with a diameter of less than 0.5 μm) would not have been brought into contact with any other structure. When the microelectrode was properly inserted into a stria cell there was always an abrupt deflection followed by a stable negative membrane potential (Fig. 5E, d). When the electrode was finally withdrawn

from the cell (e) the recorded potential returned to zero.

Comparison with other findings

Prazma (1975) reported that during penetration of spiral ligament he recorded a small negative potential in the range of 4–20 mV. As the electrode approached the basal cells of the stria vascularis the potential reversed its polarity to positive readings. He concluded that the marginal cells of the stria facing the endolymphatic space have a positive intracellular potential similar to the potential of the scala media. Unfortunately in his photographs a standard scale was not provided and the particular turn of the cochlea from which the recordings were made was not mentioned. With the recording method he has described the depth of penetration of the electrode should correspond approximately to the thickness of the stria vascularis but the positive potential area in his recordings varied widely from 10 μm to 37 μm . Although the thickness of the stria vascularis is not uniform in the optimal position for insertion (which is in the central region of stria-spiral ligament) in the first or second turn of the cochlea (were a small hole can be made through which the electrode can be advanced into the endolymphatic space) the thickness is in the range 25–37 μm . This is for guinea pigs 8 months to 2 years old of body weight 230–600 grams. It would thus seem that the cause of those unstable positive potentials encountered before the electrode had definitely penetrated into the endolymphatic space must have been factors other than the so-called positive intracellular potential of the stria cells.

Similar vague positive steps were reported by Sellick & Johnstone (1975). To quote

Electrode penetrations of the stria from the serosal side never show a negative potential only vague positive steps until EP is recorded. Attempts to penetrate the cells from mucosal side have been largely unsuccessful however some negative potentials of about -30 mV were recorded but were not stable enough to

DISCUSSION

The membrane potential of the stria vascularis was always negative irrespective of whether the measurement was carried out *in vivo* or *in vitro*. The method of approaching the stria cells *in vivo* described is far from satisfactory since the microelectrode must pass through the bony aperture and spiral ligament so that each time as the fine tip is inserted through a cell it is liable to be damaged. However the method does have the advantage that anatomically the stria vascularis is the only tissue in the immediate vicinity of the scala media and the positive endocochlear potential can be taken as an indication of where the electrode is located. The chart records (Fig. 3A, B, C) show clearly the positive potential that is universally accepted as that of the endocochlear potential. The spiral ligament which is sandwiched between the cochlear wall on the outside and the stria vascularis on the side of the scala media, consists of connective tissue cells and bundles of fibrils that are loosely held together (Spoendlin 1970) with vessels also present (Smith 1957) and no potential was recorded in the spiral ligament. The observed negative potential indicates therefore that the electrode tip was truly in the stria vascularis. This observation confirms the report by Békésy (1952a, 1952b, 1960) that "inside the stria cells [the potential] was always negative but the ligamentum spirale did not show potential difference against the perilymph".

Distinct positive steps (or recordings) were often observed when an electrode with tip diameter larger than $3\text{ }\mu\text{m}$ was used for recording the endocochlear potential (Fig. 3C). The reason is apparent since an electrode with such a large tip can be expected to cause general damage to the cell membrane during insertion while the pressure on the stria tissue as a whole is far greater than that produced by a microelectrode with a fine tip acting on a small area of the cell membrane (Békésy 1952a).

When the medium for the *in vitro* method is carefully prepared with the medium saturated with oxygen and essential substrates present the stria can maintain its activity. It was shown by tissue respiration studies some time ago (Chou & Rodgers 1962) that when the oxygen supply for the isolated stria vascularis is adequate it remains in an active state. The stria and many other tissues (e.g. cortex of kidney, liver, coroid plexus etc.) can maintain their active oxygen consumption in Ringer's solution in a Cartesian diver for at least 40 minutes. Three microlitres was sufficient medium to maintain one small piece of tissue for the Cartesian diver method. It had not previously been demonstrated that the stria vascularis showed a high rate of oxygen consumption *in vitro* although it is usually referred to as active.

The negative potential recorded from the stria vascularis revealed two significant facts:

- (1) that with the technique that has been used the electrode is placed truly within a stria cell. The recorded potential could possibly be due to an artefact (see Fig. 4A, B).
- (2) the potential of the stria cell is negative with respect to the extracellular medium.

The negative membrane potential observed when K Ringer's solution was used as the medium suggests but does not prove that the concentration of potassium ions within the cells might be higher than that of the surrounding medium. It is well known that potassium can depolarize the membrane potentials of muscle fibres. The linear relation between the membrane potential and the logarithm of the external potassium concentration has been taken as evidence that this potential arises from the difference between the concentrations of potassium ions inside and outside the cell (Höber 1905, Bernstein 1912, Hodgkin 1951). This interpretation could also be applied to stria tissue. If the internal ionic concentration of potassium in the stria cells were

den zeigten während der Experimente *in vitro* elektrische Aktivität, wenn sie sich in einem Medium mit entsprechenden Bedingungen befanden.

REFERENCES

- Amaze, L. A., Spodis, R. A. & Ortiz, O. 1975 The independence of membrane potential and potassium activation of the sodium pump in muscle. *Biochem Biophys. Acta* 389 189.
- de Békésy, G. 1952 The resting membrane potentials inside the cochlear partition. *J. Acous. Soc. Am.* 24 72.
- 1957b Resting membrane potentials inside the cochlear partition. *Nature* 169 41.
- 1960 *Experiments in Hearing* (transl. and ed. by E. G. Wever) p. 653. McGraw Hill Book Co. New York.
- Benabian, J. 1912. *Elektrobiologie*. Vieweg, Braunschweig.
- Brading, A. F. & Caldwell III, C. 1964 The effect of ions on the resting membrane potentials of muscle cells in *Ascaris lumbricoides*. *J. Physiol.* 173 36.
- 1971 The resting membrane potential of somatic muscle cells of *Ascaris lumbricoides*. *J. Physiol.* 217 605.
- del Castillo, J. de Meño, W. C. & Morales, T. 1964 Influence of ions on the membrane potential of *Ascaris* muscle. *J. Gen. Physiol.* 48 129.
- Choi, J. T. Y. & Rodgers, K. 1962, Respiration of tissues lining the mammalian membranes labyrinth. *J. Laryngol.* 76 341.
- Choi, J. T. Y., Ohtsura, H. & Vostera, K.-H. 1975 Resting membrane potential of the stria cells of the guinea pig. *Experimenta* 31 554.
- Hober, R. 1905 Über den Einfluß der Salze auf den Ruhestrom des Fröscheskelets. *Pflüg Arch. Ges. Physiol.* 186 599.
- Hodgkin, A. L. 1951 The ionic basis of electrical activity in nerve and muscle. *Biol. Rev.* 26 339.
- Katase, H. 1968. Influence of H⁺ on the membrane potential and ion fluxes of Nifed. *J. Gen. Physiol.* 52 60.
- Kolgers, W. 1969 *Cation Transport and Cochlear Function*. Centrale Druckerij, Nijmegen, The Netherlands.
- Mearns, G. A., Hildeeth, K. M., Clark, A. C. & Shlambarger, E. W. 1958 Measurement of the pH of the endolymph in the cochlea of guinea pigs. *Amer. J. Physiol.* 194 (2) 393.
- Nastuk, W. L. & Hodgkin, A. L. 1940 The electrical activity of single muscle fibres. *J. Cell Comp. Physiol.* 35 39.
- Prazma, J. 1975 Electrophysiology of the lateral wall of the cochlea. *Arch. Oto-Rhino-Laryngol.* 209 1.
- Selick, P. M. & Johstone, B. M. 1975 Production and role of inner ear fluid. *Progr. in Neurobiol.* 5 337.
- Smith, C. A. 1957 Structure of the stria vascularis and the spiral prominence. *Ann. Oto-Rhino-Laryngol.* 66 521.
- Spoendlin, H. 1970 *Ultrastructure of the Peripheral Nervous System and Sense Organs* (ed. A. Bischoff). Auditory vestibular olfactory and gustatory organs, p. 202. Georg Thieme Verlag, Stuttgart.
- Tasaki, I. & Spyropoulos, C. S. 1959 Stria vascularis as source of endocochlear potential. *J. Neurophysiol.* 22 149.
- Tasaki, K., Tsukahara, Y., Ito, S., Wayner, M. J. & Yu, W. Y. 1968 A simple direct and rapid method for filling microelectrodes. *Physiol. Behav.* 3 1009.
- Watanabe, Y. 1966 Location of synaptic action in an abdominal ganglion of the crayfish by aid of histological methods. *J. Fac. Soc. Hokkaido Univ. ser. 4 Zool.* 15 103.

Professor Dr J. T. Y. Choi
Zentrum der H. N. O. Kliniken
der J. W. Goethe-Universität
6000 Frankfurt/Main
Theodor-Stern-Kai 7
Western Germany

observe their behaviour during anoxia (Johnston unpublished) (Sellick & Johnstone 1975 p 357 para 2) They did not say what concentration of electrolyte was in their electrodes their interpretations seem to lack clarity and as the print in italics shows are mutually contradictory To assess their results further we would need to have more complete details of the solutions they used their method of insertion of the electrodes *in vivo* and the original recordings The necessity for using electrodes filled with 3 M KCl to record intracellular potentials is well known and was explained in detail by Nastuk & Hodgkin (1950) Békésy (1952a) also strongly recommended use of this concentration for recording the endocochlear potential

A positive potential on the surface of the stria vascularis was first demonstrated by Tasaki & Spyropoulos in 1959 They moved the tip of their recording electrode along over the exposed surface of the stria A positive potential of the order of 10 mV was measured on a few occasions rising to 30–55 mV They observed that the sharp edge of the glass pipette electrode could damage the cells it came in contact with and so distort the potential At that time the prominences on the surface of the stria vascularis shown in Fig 2A were not known although the presence of microvilli had been demonstrated by electron microscopists Their electrode tip was about half the size of a stria cell so that by moving it along the surface of the stria tissue those prominences would inevitably have been touched or damaged Because of the recorded value of +10 mV with occasional values of +30 mV to +55 mV they came to the conclusion that the endocochlear potential (+80 mV) is produced by cells in the stria vascularis However it would be difficult to explain how stria cells possessing only +30 mV or +55 mV could produce and maintain a stable endocochlear potential with a value of +80 mV

In the *in vitro* experiments positive potentials of about 8–12 mV were often observed before the stable membrane potential from the

stria cells was recorded (see Fig 5E) A similar positive potential is also observed when an electrode tip is forced through a muscle fibre Such positive potentials are also noticed if a thin layer of connective tissue covers the muscle or the movement of the electrode is not exactly parallel to the axis of the electrode during insertion Vague positive steps from such causes or the +30 mV to +50 mV potential from the surface of the stria cells are thus not directly related to the production of the +80 mV endocochlear potential In his thesis Kuypers (1969) presented what seems to be satisfactory evidence for the suggestion that the stria vascularis is the most likely site for the production of the endocochlear potential

The main purpose of the work reported in this paper has been to demonstrate that there are stable negative membrane potentials in the stria vascularis Concentrations of potassium up to 150 mM did not affect the membrane potential *In vitro* the stria cells continue to show electrical activity for some time when immersed in suitable media

ACKNOWLEDGEMENTS

This work was supported by grants from Deutsche Forschungsgemeinschaft and Klinikum der J W Goethe Universität Frankfurt am Main We are indebted to Mr B Jackson for his valuable suggestions to Miss Procter for her secretarial help and to Miss Dornberger for her technical assistance We would like to thank Dr H Waldogel of Firma Carl Zeiss Frankfurt am Main for providing facilities to use the Novascen Raster Electron microscope (for Fig 2A) to Dr L Schmitt and Dr M Schneider for examining electrodes with the scanning electron microscope We are particularly grateful to Dr K Little of Oxford and Dr K F A Ross Reader in Anatomy Aberdeen University Scotland for their helpful advice and correction during the preparation of this manuscript

ZUSAMMENFASSUNG

Es ist gelungen negative Potentiale der Stria vascularis an einem lebenden Meerschweinchen abzuleiten. In dagegen schwankten die Ergebnisse zwischen -70 mV bis -49 mV sowohl in Ringerlösung als auch in künstlicher Endolymph. Anschließend Messung der Stelle bewies daß sich die Spitze der Elektrode während der elektrischen Ableitungen in der Stromzelle befand. Die

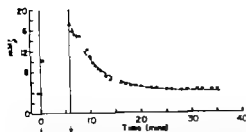

Fig. 1 The response of potassium-ion electrode in the second turn of scala tympani (ST) to 6 min 20 mM K^+ perfusion at $14 \mu\text{m/min}$ through ST. The curve fitted to the data is only an approximation to the more complex recovery repeatedly observed. Under perfusion conditions the K^+ electrode readings are always lower than the concentration of the solution being perfused. This is difficult to explain on the basis of electrode behaviour entirely.

tion of that used by Moscovitch et al. (1973). Long pipettes were pulled from uniform capillary tubing and their tips broken to $50 \mu\text{m}$ O.D. A calibration scale was attached to the pipette body and the inner surface was made hydrophobic with 2% Repelcote (Hopkin & Williams). A short side arm which was attached to the pipette 4 cm from the tip was connected to a micrometer-driven syringe and the assembly was filled with Ringer's solution. The syringe was used to locate the fluid meniscus in the calibrated arm at a suitable point and to return it there after a period of fluid efflux measurement. The tip of the micropipette was fitted tightly into the hole drilled in scala tympani and the animal was orientated such that the measuring arm of the pipette assembly was held horizontally.

Fluid production rates were determined by using the meniscus movement over millimetre segments. Results were discarded if after the measurement period any sign of leakage was apparent around the point of insertion of the pipette into the cochlea. The rate measured under these conditions was compared with that measured in the same preparation immediately after the pressure exerted by the CSF had been released by surgically opening the crista magna. This was achieved by exposing the foramen magnum

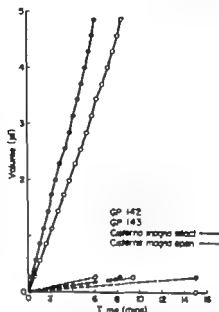

Fig. 2 Cumulative displacement of perilymph from the basal turn of scala tympani measured using hydrophobic pipettes. Dashed lines indicate the effect on fluid production rate by surgically releasing cerebrospinal fluid pressure in 2 animals (open and closed circles). At low volume production rates consecutive measurements from the same preparation are plotted.

and rupturing the dura mater at this site by means of a dural hook. Care was taken to maintain the patency of the slit.

RESULTS

Ringer's solution containing elevated potassium levels were perfused usually at rates of $14 \mu\text{m/min}$ for a period of 6 min using a Braun perfusion pump. These perfusion parameters were found to be optimal for obtaining a stable K^+ concentration within a short enough time but without causing any mechanical effects on responses by the perfusion pressure. Ion-sensitive electrodes sited in the second turn of ST measured K^+ concentration and showed that a stable concentration was reached within 2 min. At the end of the perfusion the pump was turned off and the replacement of the perfusate was allowed to occur spontaneously. When monitoring the

THE EFFECT OF CEREBROSPINAL FLUID PRESSURE ON PERILYMPHATIC FLOW IN THE OPENED COCHLEA

A N Salt¹ and P E Stopp

*From the Neurocommunications Research Unit The Medical School
University of Birmingham Birmingham England*

(Received November 6, 1978)

Abstract Scala tympani of guinea pigs was perfused with elevated potassium solutions whose concentrations were measured with ion-sensitive pipettes. It was noted that, upon spontaneous recovery the concentration curve showed a break approximately 3 min after perfusion ceased. When the CSF pressure was released by opening the cisterna magna, cochlear flow was markedly reduced, and the recovery curve became smoothly exponential following a much slower return to control levels. This finding lends support to the idea proposed by Moscovitch, Gannon & Laszlo (1973) that longitudinal flow of CSF contributes to perilymph efflux in the patent cochlea.

In studies in which we artificially raised the potassium concentration in scala tympani (ST) (Salt & Stopp 1979) we observed that during spontaneous recovery the K^+ concentration did not follow an exponential curve as one might have expected. This observation has led us to study the mechanisms involved in regulating potassium concentration and has involved experiments which throw some light on the validity of two major hypotheses which are current: namely that perilymph originates from cerebrospinal fluid (Altmann & Waltner 1947, 1950; Gisselsson 1949) or alternatively that it arises as a blood ultrafiltrate in the perilymphatic capillary bed (Citron, Exley & Hallpike 1956; Palva & Raunio 1967; Schneider 1974).

The guinea pig is commonly used for cochlear studies including those of perfusion. Its aqueduct has a fairly wide lumen and contains less connective tissue than is found in most other species; therefore it is possible for bulk

flow to occur from this reservoir into the perilymphatic space of scala tympani. Moscovitch et al (1973) suggested that in cochlear perfusion experiments when the cochlea is patent such a longitudinal flow of CSF through the aqueduct could be a complicating factor. We decided to test this idea by opening the cisterna magna to release the CSF pressure and comparing the efflux rates from the basal turn of ST before and after this manoeuvre. This paper reports these findings.

METHODS

Guinea pigs weighing from 400 to 700 g were anaesthetized with 1.2 g/kg urethane injected intraperitoneally. They were tracheotomized but allowed to breathe spontaneously and their normal body temperature was maintained throughout the experiment.

The techniques involved for perfusing and recording from the cochlea are identical with those described in an earlier paper (Salt & Stopp 1979) except that in the efflux studies only a single hole was made in ST, that being located approximately 2 mm from the round window.

The method used to measure the rate of fluid efflux from the cochlea was a modifica-

¹Present address: Environmental Biophysics Branch
National Institute of Environmental Health Science,
Research Triangle Park, N.C. 27709, U.S.A.

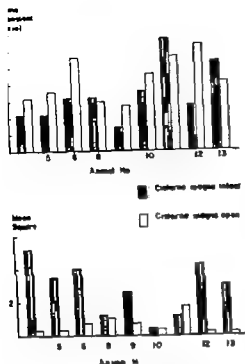

Fig. 4. Top: A comparison of the time constants for K^+ concentration recovery before and after cisterna capsule is opened in nine preparations. Recovery is from a perfusion of 20 mM K^+ solution through scala tympani at rate of 14 μ l/min for 6 min. The mean of the time constant with the cisterna intact is 6.7 min and that after the cisterna was opened is 8.6 min. Bottom: The corresponding mean square deviations of the data points from the fitted curves for each of the above animals.

fitted curves to characterize the recovery process. The upper graph of Fig. 4 shows the change in recovery rate for individual animals. The mean value of the time constant for K^+ concentration recovery in these nine experiments was 6.7 min with the cisterna intact, and 8.6 min with it opened. This difference is significant at $p < 0.05$. It should also be noted that the mean square deviations of the data points from the fitted curves were significantly reduced (F -test, $p > 0.01$) by the operation. This indicates that after the operation the potassium recovery curves were significantly closer to smooth exponential declines than before operation and supports the suggestion

that the compound appearance of the curves may well be related to the presence of longitudinal flow of CSF along ST which Moscovitch et al. proposed.

DISCUSSION

Our experiments in which the rate of fluid efflux from the perforated ST was measured before and after release of CSF pressure strongly support the hypothesis put forward by others (e.g. Gisselsson 1949; Moscovitch et al. 1973) that this efflux takes place as a result of CSF entering the cochlea via the cochlear aqueduct. It is presumed that this flow arises as the direct consequence of the perforation of the otic capsule which releases the perilymphatic pressure and generates a pressure gradient across the cochlear aqueduct. We have shown that this flow significantly affects the time course of the recovery after the normal perilymph composition has been changed by perfusion. The potassium sensitive electrodes in our experiments were for practical reasons placed in the second turn. The break which we observed in the recovery curves would therefore be explicable in terms of the CSF having entered the cochlea at a single point (the cochlear aqueduct) and having taken a few minutes (the time to the break) to displace the contents of the ST between the aqueduct and the electrode. It was unfortunately not practicable to get a recording electrode close to the perfusion pipette to verify this hypothesis. The calculated time to displace the contents of the lower turn at the rate of efflux measured would be nearer 6–8 min than the ~3 min observed. However as Moscovitch et al. discussed, it is possible that the volume production measured may be an underestimate of the actual efflux under these conditions and the possible ineffectiveness of perfusion in the fluid between the cochlear aqueduct and the perfusion pipette (the hook region) could make the effective space to be cleared even smaller.

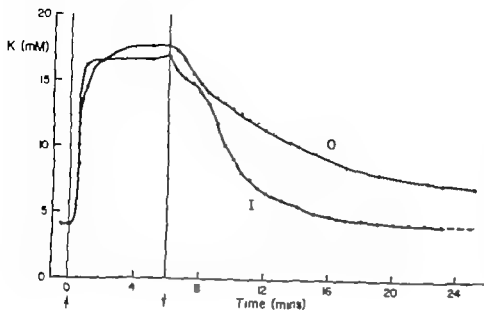

Fig. 3 The effect of releasing the CSF pressure on the time course of recovery from a 70 mM K⁺ perfusion in one preparation. O open cisterna magna, I intact preparation. Potassium concentration was measured with an ion sensitive electrode in ST II. A 14 μ l/min perfusion was for a duration of 6 min, as indicated by the arrows.

K⁺ recovery curve we noted that it was not smooth but showed a break approximately 3 min after perfusion had ceased (Fig. 1). As this pattern occurred consistently it suggested to us that two processes might be involved in the recovery and we therefore attempted to separate these components by releasing the CSF pressure by opening the cisterna magna.

The values for cochlear fluid efflux with cisterna magna intact were between 0.23 and 0.7 μ l/min which are of the same order of magnitude as the 0.8–1.0 μ l/min recorded by Moscovitch et al. However these rates were dramatically reduced to between 0 and 0.045 μ l/min (mean 0.016) after CSF pressure had been released (Fig. 2).

It is possible that if the cochlear fluid originates as an ultrafiltrate of blood then any reduction in the blood pressure taking place as a result of our manipulation could have given rise to the effect observed. However the mean arterial pressure as measured in the left carotid artery was found to be unchanged by the operation so that no general change in blood pressure could have produced the effect observed. These findings therefore add support to the hypothesis that the efflux of fluid from ST when the cochlea is opened to atmospheric pressure indeed originates from CSF

which has entered the scala due to the pressure gradient across the cochlear aqueduct.

To determine what effect this introduction of CSF into the cochlea might have on the concentration of solutes in ST and especially on the recovery process we monitored potassium levels during and following perfusion in both the intact and opened cisterna magna conditions.

Fig. 3 illustrates the results of one such experiment. While the perfusate was being introduced (at 14 μ l/min) there was an insignificant difference between the concentrations recorded with the cisterna intact and subsequently with it open. However as soon as perfusion ceased the curves under the two conditions began to deviate from each other almost at once. The recovery curve in the intact preparation shows the characteristic two-slope feature referred to previously; whereas that in the 'opened' condition not only shows a much slower return to control level but exhibits a smooth approximately exponential decline.

To try to make a quantitative comparison between these two situations exponential curves were fitted to the recovery points using a least squares fitting routine. We used the time constant of the recovery and the mean square deviation of the data points from the

THE UPTAKE OF METHYL MERCURY IN GUINEA PIG COCHLEA IN RELATION TO ITS OTOTOXIC EFFECT

Teruzo Konishi and Philip E. Hamrick

*From the National Institute of Environmental Health Sciences Research Triangle Park,
North Carolina USA*

(Received September 8, 1978)

Abstract Guinea pigs were treated for 7 days by daily rhizomastoid injections of methyl mercury chloride labeled with ^{203}Hg , the total dose of which was 17 mg Hg/kg. In these animals the cochlear microphonics and whole-nerve action potentials were suppressed in the basal turn and there was no marked loss in the third turn of the cochlea. The endocochlear potential was not decreased in magnitude. At the end of the treatment there was no accumulation of mercury in the perilymph, endolymph and cerebrospinal fluid. Uptake and elimination of mercury in the cochlear fluids were studied in guinea pigs which were treated by single intravenous injection of ^{203}Hg -labeled methyl mercury the dose of which ranged from 0.2 to 17 mg Hg/kg. The results indicated that mercury concentration ratio of the blood relative to cochlear fluids was comparable with the blood to plasma ratio reported previously. In contrast to lack of accumulation in the extra cellular environment, it is likely that tissues of the sensory end organs in the cochlea accumulated methyl mercury.

The toxicity of methyl mercury was first described by Hunter et al. (1940) and Hunter & Russel (1954). Since several outbreaks of mass poisoning have recently been reported (Takeuchi 1972, Löfroth 1969, Kurland et al. 1960), organic mercury compounds have come to be considered as dangerous pollutants. Otoneurological symptoms resulting from methyl mercury intoxication (known as Minamata disease) have been reported by Nosaka et al. (1970) and Fujisaki et al. (1971). They include ataxia, loss of hearing and poor speech discrimination. Morphological studies in guinea pigs indicate that the sensorineural hearing loss is caused by the degeneration of hair cells of the organ of Corti (Falk et al. 1974). Although numerous reports have been published dealing with uptake and distribution

of organic mercury compounds in various organs (Berlin & Ullberg, 1971; Suzuki et al. 1963; Yoshino et al. 1966; Swensson & Ulfvarson, 1968; Takeda et al. 1968; Norrath & Clarkson 1970; Piper et al. 1971; Kameda, 1972) none of these furnishes data on the distribution of methyl mercury in the cochlear fluids and there is little information available regarding the relationship between the magnitude of the cochlear potentials and the distribution of methyl mercury in the cochlear fluids.

The experiments to be reported here were designed to investigate the distribution of methyl mercury labeled with ^{203}Hg and/or ^{14}C and relate its distribution to changes in the cochlear potentials in guinea pigs.

METHODS

Healthy guinea pigs (NIH strain) of about 250 g weight were used as experimental animals. The control and treated animals were drawn from the same litter. The experiments were carried out under anesthesia with pentobarbital sodium. The present investigation involves two separate experiments. In the initial experiments guinea pigs were injected intravenously with a single dose of ^{203}Hg -labeled methyl mercury chloride (0.2 mg Hg/kg, 1.7 mg Hg/kg and 17 mg Hg/kg) as a tracer to study the kinetics and distribution of mercury in the blood, perilymph, endolymph and cerebrospinal fluid (CSF). In the second experi-

The potassium concentration commences to fall immediately on cessation of perfusion before the CSF plug could have reached the recording electrode and indeed recovery still takes place at a finite rate in the virtual absence of any CSF efflux (cisterna magna open). This strongly suggests that a local mechanism exists which normally determines the perilymphatic composition at least as far as potassium concentration is concerned. Our measurements yield a time constant of 8.6 min for this mechanism which in terms of the cochlear half life proposed by Schnieder (1974) corresponds to a value of about 5.9 min for the half life of the potassium recovery process.

ACKNOWLEDGEMENT

The authors would like to thank Mrs Joan Edwards for her technical and photographic assistance and Mr T G Williamson for preparing the illustrative material. A N S was supported by a Science Research Council Studentship.

ZUSAMMENFASSUNG

Die Scala tympani bei Meerschweinchen wurde mit erhöhten Kaliumkonzentrationen perfundiert, deren Konzentrationen mit ionenempfindlichen Pipetten gemessen wurden. Es wurde beobachtet, daß die Konzentrationskurve nach spontaner Erhöhung eine Unterbrechung ca. 3 Minuten nach Perfusionsende zeigte. Nachdem der Druck des Liquors cerebrospinalis durch Öffnen der Cisterna magna vermindert wurde, saß der Fluß durch die Cochlea

geringer geworden und die Erhöhungskurve glatt exponential geworden, sie kehrte viel langsamer zu den Kontrollniveaus zurück. Dieses Ergebnis spricht für die Theorie von Moscovitch, Gannon & Lazzio (1973), daß in der normalen Cochlea der langsamerste Fluß des Liquors cerebrospinalis zu dem perilymphatischen Abfluß beiträgt.

REFERENCES

- Altmann F & Waltner J ■ 1947 The circulation of the labyrinthine fluids. *Ann Otol Rhinol Laryngol* 56: 684.
- 1950 New investigations on the physiology of the labyrinthine fluids. *Laryngoscope* 60: 777.
- Citron L, Exley D & Hallpike C S ■ 1956. Formation, circulation and chemical properties of the labyrinthine fluids. *Brit Med J* 11: 12-101.
- Gustafsson L ■ 1949 The passage of fluorescent sodium to the labyrinthine fluids. *Acta Otolaryngol (Stockh)* 37: 768.
- Moscovitch ■ H, Gannon R. P & Lazzio C. A. 1973 Perilymph displacement by cerebrospinal fluid in the cochlea. *Ann Otol Rhinol Laryngol* 82: 53.
- Palva, T & Rautio V ■ 1967 Disc electrophoretic studies of human perilymph. *Ann Otol Rhinol Laryngol* 76: 3.
- Salt A N & Stopp P E 1979 The effect of raising the scala tympani potassium concentration on the tone induced cochlear responses of the guinea pig. *Exp Brain Res* (in press).
- Schnieder E. A ■ 1974 A contribution to the physiology of the perilymph. Part I The origins of perilymph. *Ann Otol Rhinol Laryngol* 83: 76.
- P E Stopp Ph.D
Neurocommunications Research Unit
Medical School
University of Birmingham
Birmingham B15 2TJ
England

THE UPTAKE OF METHYL MERCURY IN GUINEA PIG COCHLEA
IN RELATION TO ITS OTOTOXIC EFFECT

Teruzo Konishi and Philip E. Hamrick

*From the National Institute of Environmental Health Sciences Research Triangle Park,
North Carolina, USA*

(Received September 8, 1978)

Abstract. Guinea pigs were treated for 7 days by daily intramuscular injection of methyl mercury chloride labeled with ^{203}Hg , the total dose of which was 17 mg Hg/kg. In these animals the cochlear microphonics and whole-nerve action potentials were suppressed in the basal turn; there was no marked loss in the third turn of the cochlea. The endocochlear potential was not decreased in any turn. At the end of the treatment there was no accumulation of mercury in the perilymph, endolymph or cerebrospinal fluid. Uptake and elimination of mercury in the cochlear fluids were studied in guinea pigs which were treated by single intramuscular injection of ^{203}Hg -labeled methyl mercury the dose of which ranged from 0.2 to 17 mg Hg/kg. The results indicated that mercury concentration ratio of the blood relative to cochlear fluids was comparable with the blood to plasma ratio reported previously. In contrast to lack of accumulation in the extra cellular environment, it is likely that changes of the sensory end organs in the cochlea accumulated methyl mercury.

The toxicity of methyl mercury was first described by Hunter et al. (1940) and Hunter & Russel (1954). Since several outbreaks of mass poisoning have recently been reported (Takeuchi, 1972; Lofroth, 1969; Kurland et al., 1960), organic mercury compounds have come to be considered as dangerous pollutants. Otoneurological symptoms resulting from methyl mercury intoxication (known as Minamato disease) have been reported by Nosaka et al. (1970) and Fujisaki et al. (1971). They include ataxia, loss of hearing and poor speech discrimination. Morphological studies in guinea pigs indicate that the sensorineural hearing loss is caused by the degeneration of hair cells of the organ of Corti (Falk et al., 1974). Although numerous reports have been published dealing with uptake and distribution

of organic mercury compounds in various organs (Berlin & Ullberg, 1971; Suzuki et al., 1963; Yoshino et al., 1966; Swenson & Ulfvarson, 1968; Takeda et al., 1968; Norseth & Clarkson, 1970; Piper et al., 1971; Kamada, 1972), none of these furnishes data on the distribution of methyl mercury in the cochlear fluids and there is little information available regarding the relationship between the magnitude of the cochlear potentials and the distribution of methyl mercury in the cochlear fluids.

The experiments to be reported here were designed to investigate the distribution of methyl mercury labeled with ^{203}Hg and/or ^{201}Hg and relate its distribution to changes in the cochlear potentials in guinea pigs.

METHODS

Healthy guinea pigs (NIH strain) of about 250 g weight were used as experimental animals. The control and treated animals were drawn from the same litter. The experiments were carried out under anesthesia with pentobarbital sodium. The present investigation involves two separate experiments. In the initial experiments guinea pigs were injected intravenously with a single dose of ^{203}Hg -labeled methyl mercury chloride (0.2 mg Hg/kg, 17 mg Hg/kg and 17 mg Hg/kg) as a tracer to study the kinetics and distribution of mercury in the blood, perilymph, endolymph and cerebrospinal fluid (CSF). In the second experi-

ment = total of 17 mg Hg/kg of ^{14}C labeled methyl mercury chloride was injected intramuscularly in seven doses over a period of 7 days. While receiving volatile radioactive methyl mercury the animals were housed inside a chemical hood (Klein & Herman 1971). In the acute experiment ^{203}Hg -labeled methyl mercury chloride was injected into the superficial jugular vein. In experiments with repeated injection of ^{14}C labeled methyl mercury chloride the solution was injected intramuscularly. The ^{14}C labeled methyl mercury chloride was dissolved with 0.02 M Na_2CO_3 and the ^{203}Hg labeled methyl mercury chloride was already dissolved in 0.02 M Na_2CO_3 as purchased. The control guinea pigs were treated with intramuscular injection of 0.02 M Na_2CO_3 solution.

A liquid scintillation counter was used to determine the concentration of ^{14}C and ^{203}Hg isotopes in both single and dual labeled mode. Greater than 40% efficiency was maintained even for the most highly quenched samples and the efficiency was usually greater than 50%. The activity in the endolymph, perilymph and CSF was always low so 100 minutes of counting time was used. The volume of the perilymph or CSF samples was about 20 μl and the endolymph sample ranged from 1.0 to 1.5 μl . Great care was used when taking the samples to prevent contamination with blood which had a high activity. Blood sample volumes were 10 μl in all cases. All samples except those of the endolymph had enough activity so that the accuracy in counting was within 5%. In the endolymph samples the counting rates were only 2 to 10 cpm above a background of 10 to 11 cpm so that these values were only reliable within about 20%. The counting accuracy could have been improved by increasing the specific activity and adding more total activity. The total activity was kept small in order to reduce any radiation-induced artifacts. Using the above procedures the maximum whole body radiation dose to the guinea pigs for the duration of the experiments was less than 10 rads.

The stimulus-related cochlear potentials were recorded from the basal and third turns of the cochlea with differential electrodes using a technique for recording the cochlear microphonic (CM) and the whole-nerve action potential (AP) has been fully described elsewhere (Konishi et al. 1961). The tone bursts or acoustic stimuli were generated by a one-condenser earphone and delivered to the external ear canal in a closed system. The pressure level was measured near the tympanic membrane by using a calibrated probe tube. The input-output functions of the CM and AP as well as the magnitude of the endocochlear potential (EP) were measured in both methyl mercury treated animals and controls.

The technique of collection of the endolymph was essentially the same as that described elsewhere (Mendelsohn & Konishi 1969). Smooth collection of the endolymph sample resulted in a change no greater than 1 mV in EP. Samples of the perilymph were obtained with micropipettes. The pipette was inserted into the scala vestibuli of the cochlea and connected to a withdrawal pump via a polyethylene tube filled with water equilibrated mineral oil. The rate of withdrawal of the perilymph was 20 $\mu\text{l}/\text{min}$. The samples of CSF were obtained from the cisterna magna. The collection technique was essentially the same as that used for perilymph collection. Extreme care was taken to avoid contamination of those samples with blood. The samples were examined under a microscope and if samples contained blood they were discarded. The blood samples were obtained by cardiac puncture. For periodic collection of blood samples, if necessary, the superficial jugular vein was cannulated with a polyethylene tube.

RESULTS

Changes in cochlear potential

No clinical signs of mercury poisoning were observed in 6 guinea pigs exposed to methyl

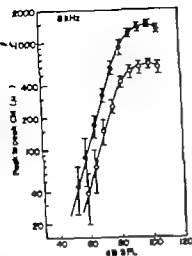

Fig. 1 Input-output function of cochlear microphonic (CM) peak-to-peak voltage at 8 kHz measured with differential electrodes in the basal turn of the cochlea. The input-output function (○) (mean values) is obtained from 6 guinea pigs treated with daily administration of 2.4 mg Hg/kg of 14 C-labeled methyl mercury chloride for 7 days (total dose, 17 mg Hg/kg). The data were obtained one day after the last injection. The input-output function (●) (mean values) obtained from 10 control guinea pigs is shown for comparison. Vertical range bars indicate standard deviations.

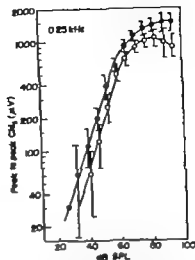

Fig. 2 Input-output function of cochlear microphonic (CM) response to 0.25 kHz tone bursts recorded in the third turn of the cochlea. ● Control mean values ○ mean values obtained from the same group of guinea pigs treated with 14 C-labeled methyl mercury chloride as shown in Fig. 1.

mercury by daily injections of 14 C-labeled methyl mercury chloride (2.4 mg Hg/kg) over 7 days (a total dose of 17 mg Hg/kg). When the cochlear potentials were recorded one day after the last treatment the peak-to-peak CM voltage in the basal turn of the cochlea in response to 8 kHz tone bursts was suppressed as shown in Fig. 1. Also shown for comparison are the mean values and standard deviations obtained from 10 control guinea pigs treated with Na_2CO_3 . All guinea pigs treated with methyl mercury appeared more than one standard deviation less sensitive than control animals except for intensities lower than 70 dB SPL. The mean value of the maximum CM output was 0.5 mV compared with 1.4 mV in controls. The sensitivity of the CM expressed by the sound intensity necessary to elicit 100 μV peak-to-peak CM voltage was also reduced in animals treated with methyl mercury by 6 dB. Fig. 1 shows the peak-to-peak CM voltage

for 0.25 kHz tone bursts recorded in the third turn as a function of the sound intensity. The input-output function of the CM recorded from the third turn of the cochlea did not show deviations larger than one standard deviation from that obtained in control guinea pigs (Fig. 2). The input-output function of the CM in response to 0.25 kHz tone bursts recorded from the basal turn of the cochlea of guinea pigs treated with methyl mercury did not show a decrease of the maximum output of the CM but the sensitivity of the CM was reduced by 6 dB.

Striking suppression of the tone-evoked responses in methyl mercury treated guinea pigs was seen in the AP. Fig. 3 shows the amplitude of AP as a function of the sound intensity. For comparison the means and standard deviations in control guinea pigs are shown. The AP rose abruptly from a just detectable level of the AP and the hump around 60 dB SPL normally observed in control guinea pigs was not seen.

The mean EP recorded in the basal turn in guinea pigs treated with methyl mercury was 85.3 mV with a standard deviation of 3.2 mV. These values were comparable to those

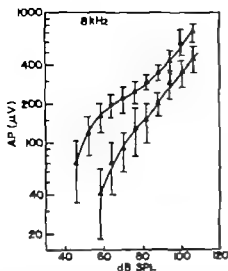

Fig. 3 Whole-nerve action potentials are plotted as function of sound intensities of 8 kHz tone bursts. \blacktriangle Control mean values \triangle mean values obtained from the same group of ^{14}C -labeled methyl mercury chloride treated guinea pigs as shown in Fig. 1

obtained in control guinea pigs ($83.8 \pm 4.2 \text{ mV}$) although the CM and AP were considerably suppressed in the basal turn of the cochlea.

Uptake of methyl mercury in the cochlear fluids

The kinetics of methyl mercury uptake and elimination were obtained in 8 guinea pigs treated with a single intravenous injection of 0.2 mg Hg/kg of ^{203}Hg labeled methyl mercury chloride. As shown in Fig. 4 the mercury level in the whole blood dropped rapidly during the first day after injection when it was distributed throughout the body. After the initial fast de-

cline the blood level fell more slowly with a half life of about one week. The concentration of mercury in the perilymph and CSF rose during the first day reaching a peak near the end of the first 24 hours. After peak concentrations were reached the concentration in the perilymph, endolymph and CSF appeared to diminish rapidly in the initial phase and then to fall slowly with a half life similar to that in whole blood of about one week.

When the dose of a single injection of methyl mercury was increased to 1.7 mg Hg/kg in 8 guinea pigs the kinetics of mercury uptake and elimination were similar to those observed in guinea pigs treated with 0.2 mg Hg/kg of methyl mercury with the initial drop in blood concentration being slower (Fig. 5). In 8 guinea pigs treated with a large dose of methyl mercury (1.7 mg Hg/kg) the mercury levels in the perilymph and CSF reached their peaks earlier than in guinea pigs treated with 0.2 or 1.7 mg Hg/kg . The initial decline of the mercury concentrations in the whole blood was also slower than in those animals treated with 0.2 mg Hg/kg of methyl mercury. The endolymph showed a peak concentration near the end of the first day. The concentration of mercury after 10 days was approximately $10^{-2} \mu\text{g/g}$ in the perilymph and CSF (Fig. 6).

The distribution of mercury was determined in 6 guinea pigs in which the ^{14}C -labeled methyl mercury was injected intramuscularly each day for 7 days. The total dose was 17 mg

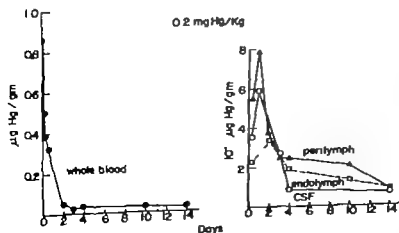

Fig. 4 Total mercury in whole blood (left panel) and perilymph, endolymph and cerebrospinal fluid (right panel) after intravenous injection of 0.2 mg Hg/kg of methyl mercury chloride labeled with ^{203}Hg . Each point represents a single determination.

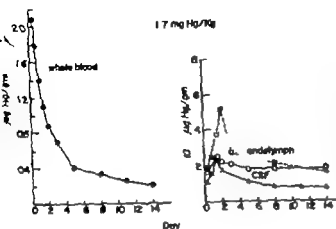

Fig 3 Total mercury in whole blood (left panel) and in perilymph, endolymph and cerebrospinal fluid (right panel) after intravenous injection of 17 mg Hg/kg of methyl mercury chloride labeled with ^{203}Hg . Each point represents a single determination.

Hg/kg. One day after the last injection the concentration of mercury in the whole blood, perilymph, endolymph and CSF was respectively 7.12 $\mu\text{g/g}$, $2.89 \times 10^{-2} \mu\text{g/g}$, $1.38 \times 10^{-2} \mu\text{g/g}$ and $2.64 \times 10^{-2} \mu\text{g/g}$. These values were very nearly equal to those obtained in the intravenous injection of 17 mg Hg/kg after 7 days, indicating that the method of injection of methyl mercury was little effect on the resultant distribution.

Since methyl mercury chloride is broken down in the body, there is a question whether the concentration of methyl mercury observed in the samples is in the form of methyl mercury or of inorganic mercury. In order to examine this possibility a dual-labeled experiment was carried out in which ^{14}C -labeled methyl mercury and ^{203}Hg -labeled methyl mercury

were injected intravenously. The injection ratio of ^{203}Hg to ^{14}C was 0.5. Ratios of 0.44 and 0.46 were observed in the whole blood and CSF respectively after 7 days, indicating that the mercury observed in the whole blood and CSF remained primarily in the form of methyl mercury.

DISCUSSION

Audiological studies demonstrated a hearing loss in the high frequency range in more than 80% of patients with methyl mercury poisoning at Minamata Bay in the 1950's (Kurland et al 1960). Mizukoshi et al (1975) reported that hearing impairment in the early stages of the intoxication is caused by cochlear lesions but the severe hearing disturbance and loss of

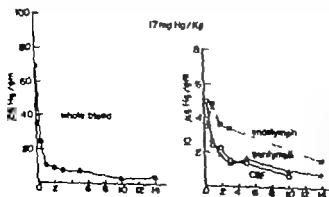

Fig 4 Total mercury in whole blood (left panel) and in perilymph, endolymph and cerebrospinal fluid (right panel) after intravenous injection of 17 mg Hg/kg of methyl mercury chloride labeled with ^{203}Hg . Each point represents a single determination.

speech discrimination at the later stages are attributed to retrocochlear lesions. Similar observations were made by Fujisaki et al (1971) and Nosaka et al (1970). Falk et al (1974) reported on the basis of their histological studies that acute methyl mercury intoxication in guinea pigs resulted in degeneration of the outer hair cells of the organ of Corti at the upper turns of the cochlea. Our data demonstrate that the CM in the basal turn and the AP are considerably suppressed by methyl mercury whereas the CM recorded in the third turn remained little changed. These findings confirm the conclusion made by Falk et al (1974) that methyl mercury poisoning resulted in the dysfunction of hair cells but the reason for the apparent disagreement between CM findings and site of maximal morphologic damage was not determined. Recently Anniko & Sarkady (1978) reported that administration of mercury chloride resulted in morphological changes in the sensory epithelium in the apical part of the guinea pig cochlea in the early stage of intoxication although there is evidence in the literature that clinical symptoms of poisoning by inorganic mercury are different from those elicited by short-chain alkyl mercury salts (methyl, ethyl and propyl compounds) (Swenson & Ulfvarson 1968). The fact that the EP was not suppressed in magnitude by methyl mercury indicates that methyl mercury does not interfere with the electrogenic pump mechanism in the stria vascularis. This is in agreement with morphological findings (Falk et al 1974) that the stria vascularis and spiral ligament are not affected by methyl mercury. The present study demonstrates suppression of the AP in methyl mercury treated guinea pigs indicating effects of methyl mercury on the neural structures. Abnormal myelin sheath has been reported in rats treated with methyl mercury (Herman et al 1973). Similar observations were made by Miyakawa et al (1970). Since methyl mercury has a strong affinity to the neural tissue, possible degeneration of the central auditory system cannot be excluded. However, our findings suggest that the primary

site of action of methyl mercury is peripheral, specifically the sensory organ of the basal turn of the cochlea which results in a characteristic hearing loss in the high frequency range.

There seems to be little doubt that after intravenous administration of methyl mercury the cochlear fluids and CSF do not actively concentrate mercury. Stupp et al (1973) studied the kinetics of streptomycin and kanamycin and concluded the organ specificity of ototoxic antibiotics is a result of accumulation in the cochlear fluids. These antibiotics reach the inner ear by passive filtration from the blood but slow elimination results in a rapid increase of their concentrations in the perilymph and endolymph. The elimination of mercury in the endolymph and perilymph was comparable to that in CSF at low dose (0.7 mg Hg/kg). The data (Figs 5 and 6) indicate a slight decrease in the rate of elimination with higher doses (1.7 and 17 mg Hg/kg). However, there is no large increase in concentration as occurs in the case of the ototoxic antibiotics.

The half-life of mercury in the whole blood in guinea pigs is comparable with that in rats reported by Norseth & Clarkson (1970) and Yoshino et al (1966). Norseth & Clarkson (1970) reported that mercury in the blood is almost totally bound in the red blood cells and the blood-to-plasma ratio of about 300 does not change for 50 days after injection. The blood plasma contains only 0.5% or less of mercury contained in the blood. Most of the mercury is bound to protein (Hughes 1957; Berlin 1963) and there is very little free in the plasma water. As the mercury concentration ratio of the blood relative of CSF or the cochlear fluids is greater than 200:1, it is most likely that the mercury level in the cochlear fluids and CSF is comparable to the mercury level in the plasma. It has been reported by Hughes (1957) that the intracellular mercury content is higher than that of the extracellular medium. Variations of the extracellular concentrations such as those which were observed in CSF, perilymph and endolymph may have

little effect on the intracellular concentrations of mercury in the cochlear tissues. The intracellular mercury content may be determined by the number of binding sites available for the tissue (Hughes, 1957; Passow et al. 1961). This may account for suppression of the CM and AP by methyl mercury even though the concentration in the extracellular fluids is small.

Biotransformation of methyl mercury has been studied in rat by Norseth & Clarkson (1970). They reported that small amounts of inorganic mercury was detectable in plasma, brain and tissues involved in excretion. Our experiments with dual-labeled methyl mercury indicated that the mercury in CSF and whole blood is in the form of organic mercury. Therefore it is likely that the methyl mercury in the cochlear fluids is not biotransformed to any great extent.

ZUSAMMENFASSUNG

Meerschweinchen bekamen sieben Tage lang tägliche subkutane Verabreichungen von ^{14}C -markiertem Methylquecksilberchlorid dessen Gesamtdosis 17 mg Hg/kg betrug. In dieser Tierart wurden die Cochlearmikrophonie und die Ganzton-Wirkungspotentiale in der Basalmembran untersucht, aber es konnten keine wesentlichen Veränderungen in der dritten Cochlearrinde registriert werden. Die Stärke des Endocochlearpotentials wurde nicht beeinträchtigt. Am Behandlungsende gab es keine Quecksilberabscheidung in der Perilymphe, der Endolympe oder in der Zerschneidungsfaser. Quecksilberaufnahme und -verbreitung in den Cochlearisaggregaten wurde im Meerschweinchen untersucht, dessen eine Extralimbe vom ^{203}Hg -markierten Methylquecksilber injiziert wurde, die zwischen 0,1 mg Hg/kg und 17 mg Hg/kg lag. Die Befunde zeigten, daß die Quecksilberkonzentrationsverhältnisse im Blut des Cochlearisaggregates gegenüber mit dem oben berichteten Blut-Plasma-Verhältnis vergleichbar ist. Im Gegensatz zu dem Fehlen einer Konzentration im Extrazellulärraum durch die peripheren Endorgane der Cochlea Methylquecksilber angemessen hat-

toradiographie als revealed in studies of body distribution of mercury and cadmium. In *Proceedings of Symposium International Limits Tolerables*, Paris, p. 223.

Berlin, M. & Ullberg, S. 1971. Accumulation and retention of mercury in the mouse. II. An autoradiographic comparison of phenyl mercuric acetate with inorganic mercury. *Arch Environ Health* 6: 589-601.

Falk, E. A., Klein, R., Hassanen, J. K., Sanders, G. M. & Talley, F. A. 1974. Acute methyl mercury intoxication and ototoxicity in guinea pigs. *Arch Pathol* 97: 297-303.

Fujisaki, R., Ohno, Y. & Okabe, K. 1971. Hearing disturbance in chronic intoxication with organic mercury. *Audiology (Japan)* 14: 484.

Herman, S. P., Klein, R., Talley, F. A. & Krizman, M. R. 1973. An ultrastructural study of methyl mercury-induced primary sensory neuropathy in the rat. *Lab Invest* 28: 104-118.

Hughes, W. L. 1957. A physicochemical rationale for the biological activity of mercury and its compounds. *Ann NY Acad Sci* 63: 454-460.

Heater, D., Bonford, R. R. & Russell, D. S. 1940. Poisoning by methyl mercury compounds. *Quart J Med* 33: 193-213.

Hunter, D. & Russell, D. S. 1954. Focal cerebral and cerebellar atrophy in a human subject due to organic mercury compounds. *J Neurol Neurosurg Psychiatr* 17: 235.

Kameda, T. 1972. Pathological study of toxic polymyopathy IV. Mercury contents in peripheral nerves of rats poisoned with methyl mercury chloride. *J Kanto Med Soc* 45: 1000-1005.

Klein, R. & Herman, S. 1971. Precautions with alkyl mercury. *Science* 172: 872.

Koshida, T., Butler, R. A. & Fernandez, C. 1961. Effect of azoxia on cochlear potentials. *J Assoc Amer* 33: 349-356.

Kurihara, L. T., Faro, S. M. & Stadler, H. 1960. Minamata disease: the outbreak of a neurologic disorder in Minamata, Japan, and its relationship to the ingestion of seafood contaminated by mercury compounds. *World Neurol* 1: 370-391.

Loftis, O. 1969. Methyl mercury: A Review of Health Hazards and Side Effects Associated with the Emission of Mercury Compounds into Natural Systems. Ecological Research Committee, Swedish Natural Science Research Council, Stockholm.

Mendelsohn, M. & Koshida, T. 1969. The effect of azoxia on the caton content of the endolymph. *Ann Otol (St. Louis)* 78: 65-76.

Miyakawa, T., Doshimaru, M. & Sumiyoshi, S. 1970. Experimental organic mercury poisoning—pathological changes in peripheral nerves. *Acta Neuropathol* 15: 43.

Mizukoshi, K., Nagata, M., Ohno, Y., Ishikawa, K., Aoyagi, M., Watanabe, Y., Kato, I. & Ito, H. 1975. Neurological studies upon intoxication by organic mercury compounds. *ORL (Basel)* 37: 74.

Norseth, T. & Clarkson, T. 1970. Studies on the biotransformation of ^{203}Hg -labeled methyl mercury chloride in rats. *Arch Environ Health* 21: 717-727.

REFERENCES

- Asada, M. & Sarkady, L. 1978. Cochlear pathology following exposure to mercury. *Acta Otolaryngol (Stockh)* 85: 13-224.
- Berlin, M. 1963. Advantages and disadvantages of whole-body assay and whole-body section in au-

speech discrimination at the later stages are attributed to retrocochlear lesions. Similar observations were made by Fujisaki et al (1971) and Nosaka et al (1970). Falk et al (1974) reported on the basis of their histological studies that acute methyl mercury intoxication in guinea pigs resulted in degeneration of the outer hair cells of the organ of Corti at the upper turns of the cochlea. Our data demonstrate that the CM in the basal turn and the AP are considerably suppressed by methyl mercury whereas the CM recorded in the third turn remained little changed. These findings confirm the conclusion made by Falk et al (1974) that methyl mercury poisoning resulted in the dysfunction of hair cells but the reason for the apparent disagreement between CM findings and site of maximal morphologic damage was not determined. Recently Anniko & Sarkady (1978) reported that administration of mercury chloride resulted in morphological changes in the sensory epithelium in the apical part of the guinea pig cochlea in the early stage of intoxication although there is evidence in the literature that clinical symptoms of poisoning by inorganic mercury are different from those elicited by short-chain alkyl mercury salts (methyl ethyl and propyl compounds) (Swenson & Ulfvarson 1968). The fact that the EP was not suppressed in magnitude by methyl mercury indicates that methyl mercury does not interfere with the electrogenic pump mechanism in the stria vascularis. This is in agreement with morphological findings (Falk et al 1974) that the stria vascularis and spiral ligament are not affected by methyl mercury. The present study demonstrates suppression of the AP in methyl mercury-treated guinea pigs indicating effects of methyl mercury on the neural structures. Abnormal myelin sheath has been reported in rats treated with methyl mercury (Henman et al 1973). Similar observations were made by Miyakawa et al (1970). Since methyl mercury has a strong affinity to the neural tissue possible degeneration of the central auditory system cannot be excluded. However, our findings suggest that the prim-

ary site of action of methyl mercury is peripheral specifically the sensory organ of the basal turn of the cochlea which results in characteristic hearing loss in the high frequency range.

There seems to be little doubt that after intravenous administration of methyl mercury the cochlear fluids and CSF do not actively concentrate mercury. Stupp et al (1973) studied the kinetics of streptomycin and kanamycin and concluded the organ specificity of ototoxic antibiotics is a result of accumulation in the cochlear fluids. These antibiotics reach the inner ear by passive filtration from the blood but slow elimination results in a rapid increase of their concentrations in the perilymph and endolymph. The elimination of mercury in the endolymph and perilymph was comparable to that in CSF at low dose (0.2 mg Hg/kg). The data (Figs 5 and 6) indicate a slight decrease in the rate of elimination with higher doses (1.7 and 17 mg Hg/kg). However, there is no large increase in concentration as occurs in the case of the ototoxic antibiotics.

The half-life of mercury in the whole blood in guinea pigs is comparable with that in rats reported by Norseth & Clarkson (1970) and Yoshino et al (1966). Norseth & Clarkson (1970) reported that mercury in the blood is almost totally bound in the red blood cells and the blood-to-plasma ratio of about 300 does not change for 50 days after injection. The blood plasma contains only 0.5% or less of mercury contained in the blood. Most of the mercury is bound to protein (Hughes 1957; Berlin 1963) and there is very little free in the plasma water. As the mercury concentration ratio of the blood relative of CSF or the cochlear fluids is greater than 200:1 it is most likely that the mercury level in the cochlear fluids and CSF is comparable to the mercury level in the plasma. It has been reported by Hughes (1957) that the intracellular mercury content is higher than that of the extracellular medium. Variations of the extracellular concentrations such as those which were observed in CSF, perilymph and endolymph may have

EXTRACORPOREAL PRESERVATION

Organ Culture of the Post Natal Mammalian Inner Ear

Martt Anniko

From the Department of Otorhinolaryngology, Karolinska Institute and King Gustaf V Research Institute, Karolinska Institute, Stockholm S-141 86

(Received, October 30, 1978)

Abstract. Postnatal (newborn and mature) inner ear organs from CBA/CBA mouse and guinea pig were analyzed concerning hair cell survival *in vitro*. After only a few days in the artificial surroundings, transformation of hair cell characteristics occurred, in form of either loss of sensory hairs (cochlear hair cells) or hair fusion (vestibular hair cells) although the cells still survived for considerably longer time. Nuclear myelin figures became evident after 2-3 weeks in culture. However, considerable individual variation among hair cells was observed concerning the structure of the cell at this stage *in vitro*. Completely normal hair cells could in rare cases be recognized after week in organ culture (cochlear outer hair cells of the IACBA mouse). Loss of the surface structures of hair cells is likely to constitute an irreversible transformation not in agreement with the true hair cell characteristics.

The introduction of new methods in the field of scientific investigation offers prospects for the further extension of our knowledge. Research concerning the inner ear has frequently focused interest on developmental biology, the normal structure and function of the labyrinthine organs and problems connected with various fields of ototoxicity. As the human inner ear is such a complex organ, the objective of animal experimentation is to find model systems whose principles can also be applied in man.

Animal investigations performed *in vivo* can in part be undertaken even *in vitro* which in general offers more controlled conditions. The technique for *in vitro* studies on the inner ear was introduced by Friedmann (review

1965) and Van De Water & Ruben (1971) and allowed a detailed analysis of embryogenesis and cytodifferentiation of the mammalian inner ear comparable to human conditions (Van De Water et al. 1977, Anniko et al. 1979, Nordemar & Anniko 1979).

In ototoxicity studies, differences frequently occur between species and also between individual animals for a variety of reasons: resorption after administration, distribution in body compartments, serum levels, kidney function, etc. Friedmann & Bird (1961) described ototoxic damage to embryonic fowl hair cells following streptomycin administration. However, the situation in mammals can differ. Sensitivity to ototoxic drugs is also likely to differ between developing embryonic sensory cells and fully mature physiologically functioning hair cells. Whether or not the *in vitro* system can be applied in toxicity testing requires further analysis, describing not only the possibilities but also the limitations of extracorporeal preservation of the inner ear. Embryonic and postnatal tissue have to be evaluated separately in such conditions.

The fundamental principle in an *in vitro* system is to obtain standardized and well controlled conditions comparable to those *in vivo*, enabling the study of strictly defined

Supported by grants from the Karolinska Institute, the Swedish Medical Research Council (grant no. 12X 720) and the Swedish Society of Medical Sciences.

- Nosaka Y, Sadanaga, M, Shiga, A, Ohgi H, Asano S, Kiyofuji T & Togashi N 1970 Auditory vestibular gustatory and speech disturbances in Minamata disease. *Jap J Otol* (Tokyo) 73: 1006
- Passow H, Rothstein A & Clarkson T W 1961 The general pharmacology of heavy metals. *Pharmacol Res* 13: 185-224
- Piper R. C, Miller V L. & Dickenson E O 1971 Toxicity and distribution of mercury in pigs with acute methyl mercurialism. *Amer J Vet Res* 32: 263-273
- Stopp K, Kupper K, Lagler F, Sous H & Quante M 1973 Inner ear concentrations and ototoxicity of different antibiotics in local and systemic application. *Audiology* 12: 350-363
- Suzuki T, Miyama, T & Katsumuma, H 1963 Comparative study of bodily distribution of mercury in mice after subcutaneous administration of methyl ethyl and n-propyl mercury acetates. *Jap J Exp Med* 33: 227-282.
- Swenson A & Ulfvarson U 1968. Distribution and excretion of mercury compounds in rats over a 14 period after a single injection. *Acta Pharmacol Tox* 26: 273-283
- Takeda, Y, Kumugi T, Hoshino O & Ukita, T. H. Distribution of inorganic aryl and alkyl mercury compounds in rats. *Toxicol Appl Pharmacol* 13: 156-16
- Takenuchi T 1972. Biological reactions and pathological changes of human beings and animals under the condition of organic mercury contamination. In: *Environmental Mercury Contamination* (ed R. Hart & B. D. Dinman), pp 247-289. Ann Arbor Science Publisher, Ann Arbor, Michigan, USA.
- Yoshino Y, Mizui, T & Nakao K. 1966. Distribution of mercury in the brain and its subcellular localization in experimental mercury poisoning. *J Neurochem* 12: 397-406

T Konishi M.D
Research Triangle Park
NC 27709 USA

Fig. 1 Light microscopy (LM) Explant of the cochlea in loop from the newborn CBA/CBA mouse cultured 4 days *in vitro*

myelin figures increased in number intracellularly. Explantation of single coils revealed well preserved cochlear hair cells during the first 1–3 days whereafter a great variation in hair cell survival became apparent. Degenerating and ultrastructurally quite normal hair cells could be observed adjacent to each other. In general, inner hair cells were less vulnerable than outer hair cells during the early stages of *in vitro* culture (Figs 4 and 5).

2. Crista ampullaris The general configuration of the organ was maintained during the entire observation period. The shape of both types of hair cells and sensory hairs appeared normal during the first day in culture. On the second day *in vitro* a small number of fusions of stereocilia became apparent, while most sensory hairs still displayed a preserved ultrastructure (Fig. 6). It was no longer possible to determine types of hair cells. Cell junctions



Fig. 2 L.M. Approximately half coil from 8-month guinea pig cochlea. The stria vascularis and Reissner's membrane have been removed. Cultured *in vitro* for 4 days.

parameters. The hair cells comprise only one cell layer facing the endolymph and are to a great extent surrounded by a water phase even during normal conditions receiving oxygen and nutrients largely by diffusion via the endolymph. The present study was intended to determine whether or not the postnatal inner ear can be adapted to *in vitro* conditions.

MATERIAL AND METHODS

In the literature the CBA/CBA mouse is most frequently used in developmental investigations and it was therefore chosen for the present study so as to provide optimal reference material. The guinea pig has been extensively studied with regard to ototoxicity investigations. The inner ear organs from this animal were therefore analysed concerning survival after explantation of mature inner ears.

CBA/CBA mouse

Inner ears of newborn and 2 month-old CBA/CBA mice were explanted for comparative study to an *in vitro* system consisting of Neuman and Tytell's (N & T) serumless medium freshly supplemented with 10% fetal calf serum (FCS) and 1% L-glutamine. The inner ear organs were dissected free from surrounding cartilage and/or bone and explanted individually. The cochlea was preserved either *in toto* or dissected into individual turns (Fig. 1). The vestibular organs except for the utricle were kept within their ampullar enlargements.

Guinea pig (pigmented)

The animals used weighed approx. 300 g. Following decapitation the labyrinth was dissected in Hanks BSS (balanced salt solution) and all explanted organs were placed in the culture medium within 3 min. The medium consisted of Neuman and Tytell's serumless medium supplemented with 20% guinea pig serum and 1% L-glutamine. The cochleae were either cultured *in toto* preserving the tissues

in the outlines of the endo- and perilymphatic spaces after removing the surrounding bone or else individual half-coils were placed in the medium after removal of the stria vascularis and Reissner's membrane (Fig. 2).

General culture technique

The specimens were preserved at maximal air humidity at a temperature of $+37 \pm 0.2^\circ\text{C}$. The medium was changed every second day and did not contain antibiotics/antimycotics. The gas phase consisted of normal air.

Morphological documentation

After 1–7 days *in vitro* the specimens were fixed with 3% glutaraldehyde in 0.133 M sodium phosphate buffer, post-fixed in 1% osmic tetroxide and after dehydration in alcohol embedded in Epon. Sections for light microscopy were stained with toluidine blue and thin sections for electron microscopy with uranyl acetate and lead citrate. A Philips 400 microscope was used for ultrastructural studies.

RESULTS

Hair cells were observed during the first week of *in vitro* preservation with special regard to early changes of the hair cell characteristics/ultrastructure.

CBA/CBA Mouse

Newborn animal

1 Cochlea. In cochleae explanted *in toto* and containing all structures comprising the membranous labyrinth surviving inner and outer hair cells were observed after one week. However following explantation nerve endings disintegrated during the first day. On the second day loss of sensory hairs started but without hair fusion. Even when hair cells had lost their sensory hairs the rootlets were still observed penetrating into the cuticular region (Fig. 3). Cell organelles showed a normal ultrastructure but on the third day *in vitro*

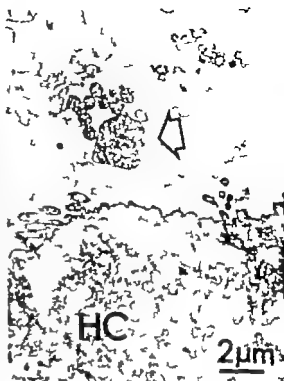

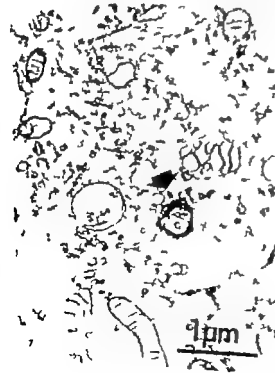

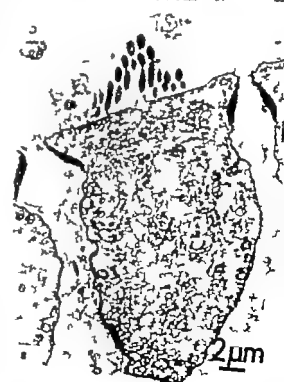

Fig 4 LM. Disintegrating tissue from the outer hair cell region from a cochlea explanted as a half coil (newborn CBA/CBA mouse). Section of a specimen cultured *in vitro* for 4 days.



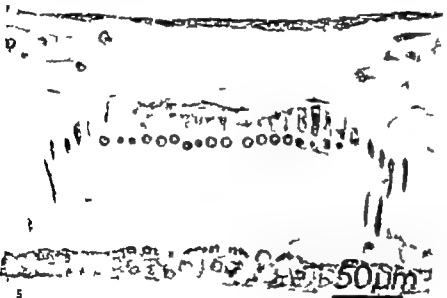

Fig 5 LM. Serial section from the same specimen as in Fig 4 shows inner hair cells in place.

and cell organelles were ultrastructurally unchanged. A short stubby kinocilium frequently occurred on supporting cells as also thin microvilli irregularly arranged on the surface facing the endolymphatic partition.

Following 3 days in culture a few myelin figures were observed in the hair cell cytoplasm (Fig 7). Only occasionally was the cytoplasm of some hair cells more vesiculated than that of surrounding hair cells indicative of an early stage of vesicular degeneration.

As time went on *in vitro* fusion of either stereocilia alone or also including the kinocilium became more frequent as also did the formation of myelin figures intracellularly.

Fig 3 Electron micrograph (EM). Outer hair cell from the newborn CBA/CBA mouse cochlea cultured *in vitro* for 4 days. Sensory hairs are lost but their rootlets penetrating into the cuticle are still identifiable. Mitochondria are rather unaffected by the *in vitro* conditions. Rough endoplasmic reticulum (ER) is found in the cytoplasm.

Fig 6 EM. Hair cell (HC) of the crista ampullaris from newborn CBA/CBA mouse cultured days *in vitro* revealing normal morphology. A part of the neighbouring sensory hair bundle shows hair fusion (arrow).

Fig 7 EM. Detail from the cytoplasm of a vestibular hair cell from mature CBA/CBA mouse. A minimal myelin figure is observed (arrow) as also some accumulation. Cultured *in vitro* for 4 days.

Fig 8 EM. Preserved outer hair cell from guinea pig cochlea cultured *in vitro* for 3 days.

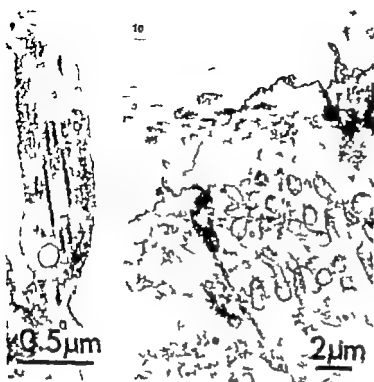

Fig 10 EM Hair cell from the sensory germinous pig cristae ampullaris after 5 days in culture showing normal ultrastructure

Fig 11 EM Hair cell region in the mature germinous pig cristae ampullaris after 1 week in culture. In some specimens widespread vacuolar type of degeneration occurred with formation of dark osmophilic structures resembling accumulation of degenerating mitochondria (arrow)

tion giant hairs were observed (Fig. 9C). In these pathologic giant hairs one or several stereocilia could be identified but there also occurred a regular arrangement of microtubule/microfilaments in its cytoplasmic portion parallel with the enclosed sensory hairs

and continuing into the inner parts of the hair cell. Adjacent hair cells could however still reveal preserved sensory hairs (Fig. 10). Intracellularly many mitochondria were ultrastructurally intact but other mitochondria were clumped together indicative of a degenera-

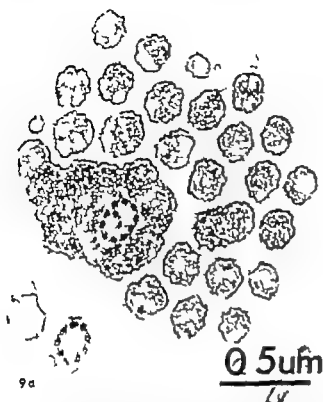

Fig 9 EM Crista ampullaris from the guinea pig. (A) Sensory hair fusion including the kinocilium after 3 days *in vitro*. (B) The sensory hairs are in part incorporated with the upper part of the hair cell (HC) cytoplasm while others still reveal a normal structure. Cultured *in vitro* for 4 days. (C) After 3 days or sometimes after a longer period of *in vitro* culture, giant hairs had occasionally formed, indicating a fusion of several adjacent stereocilia.



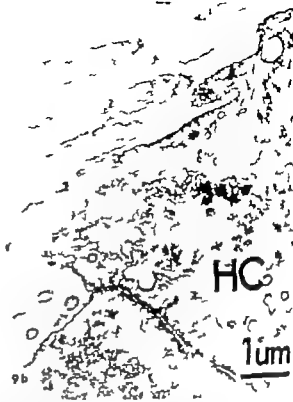

Mature animal

The structural findings were similar to cells observed in inner ear organs of the newborn and no great difference in the reaction to the artificial environment occurred.

Guinea Pig

Labyrinths from only adult animals were explanted. A difference in vulnerability occurred between the vestibular and cochlear partitions of the inner ear.

Cochlea

During dissection the bony walls of the cochlea were removed leaving the membranous structures intact. However, the stria vascularis was frequently falling over the organ of Corti.

Nerve endings disintegrated during the first day in culture. On the second and third

days *in vitro* both outer and inner hair cells could show a vesicular type of cell degeneration. On the third and fourth days after explantation many inner hair cells were still structurally preserved including sensory hairs while outer hair cells had frequently lost their structural organization and showed vesicular degeneration (Fig 8). Other inner hair cells were devoid of sensory hairs. Hair fusion did not occur but myelin figures had often formed intracellularly. A considerable variability subsequently became apparent in hair cell adjustment to the *in vitro* conditions—stability was lost in the *in vitro* system.

days *in vitro* both outer and inner hair cells could show a vesicular type of cell degeneration. On the third and fourth days after explantation many inner hair cells were still structurally preserved including sensory hairs while outer hair cells had frequently lost their structural organization and showed vesicular degeneration (Fig 8). Other inner hair cells were devoid of sensory hairs. Hair fusion did not occur but myelin figures had often formed intracellularly. A considerable variability subsequently became apparent in hair cell adjustment to the *in vitro* conditions—stability was lost in the *in vitro* system.

Crista ampullaris

After 2 days in culture extracellular spaces were evident in the general structure of the cristae ampullares. Sensory hair fusions started on the second day *in vitro* (Fig 9A and B). Already on the third day after explantation

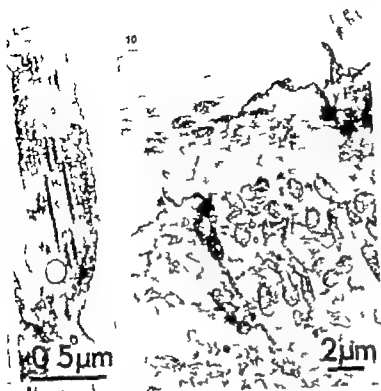

Fig 10 EM Hair cell from the mature guinea pig crista ampullaris after 5 days in culture showing normal ultrastructure



Fig 11 EM Hair cell region in the mature guinea pig crista ampullaris after 1 week in culture. In some specimens a dispersed vesicular type of degeneration occurred with the presence of dark osmophilic structures resembling accumulation of degenerating mitochondria (arrow).

tion giant hairs were observed (Fig 9C). In these pathologic giant hairs one or several stereocilia could be identified but there also occurred a regular arrangement of microtubules/microfilaments in its cytoplasmic portion parallel with the enclosed sensory hairs

and continuing into the inner parts of the hair cell. Adjacent hair cells could, however, still reveal preserved sensory hairs (Fig 10). Intracellularly many mitochondria were ultrastructurally intact but other mitochondria were clumped together, indicative of a degener-

tive process (Fig. 11) Vesicular degeneration of a few hair cells and cytoplasmic myelin figures was observed. In rare cases remnants of nerve chalice around vestibular hair cells of type I could be identified thereby determining type of hair cell. After 5 days in culture a considerable morphological variation occurred concerning cell survival among individual hair cells though the majority of hair cells were present—although ultrastructurally changed—after 1 week *in vitro*.

DISCUSSION

There is little published information defining the *in vitro* conditions of the differentiated mammalian inner ear. Sobkowicz et al (1975) described preservation of hair cells and development of the innervation pattern in the organ of Corti of newborn mouse up to 27 days in culture but disorganization frequently occurred both among hair cells and in other parts of the organ of Corti after 2 weeks *in vitro*. According to Weibel (1957) the organ of Corti in mouse is still immature at birth even in its basal turn and requires about 13 days of postnatal development to become fully differentiated. The degenerative process would thus start when explanted to *in vitro* conditions once a maturation is completed either obtained *in vivo* or *in vitro*. Okano et al (1975) reported hair cell degeneration (phase contrast microscopy) after a few days *in vitro* concerning the cochlea of the newborn puppy.

Yamasuta & Vosteen (1975) maintained cochlear hair cells of the newborn guinea pig for more than 20 days *in vitro* when the organ of Corti was cultured *in toto* (light microscopic observation of the living explant). They also suggested that hair cells cannot develop (regenerate) *in vitro*—a fact analysed by Ruben as early as 1967 describing how cells differentiating into hair cells pass their terminal mitosis before such a maturation occurs.

Previous studies have described the preservation of hair cells without regard to early subtle ultrastructural changes in the hair cells.

Anniko & Van De Water (1978) were successful in culturing the newborn mouse ampullaris for one week but hair cells could not be identified with certainty even at ultrastructural level.

Alterations in the hair cell fine structure is the first step towards a transformation of the hair cell characteristics no longer in agreement with the structure and function of highly specialized neuroepithelial cell. Sensory hair loss (cochlear hair cells) or function (vestibular hair cells) is probably beyond complete recovery. This alteration must interfere with the physiological function of the cell thereby changing its characteristics to a more primitive type of cell and only preserving basal metabolism when adjusting it to *in vitro* environment.

Injury to sensory hairs of the inner ear cells is an early feature in hair cell pathology (Wersäll et al 1971; Hawkins 1977) indicating that the neuroepithelial cells have lost their capacity to function as receptors for external impulses. Also intracytoplasmic myelin figures are frequently observed in inner ear pathology but this is probably not a definite injury to the hair cell as is loss of sensory hairs and might be overtaken if the toxic exposure is withdrawn before the hair cell passes the point of no return in biochemical/physiological/structural damage (reversible pathology/recovery).

The specialized surface structure of the hair cell can be obtained *in vitro* in embryonic tissue (Anniko et al 1979) but is also the structure to be lost—except for degenerated adjacent nerve terminals—when explanted postnatal inner ear organs to the *in vitro* environment. The hair cell itself may survive for one week or more but it is not likely that this cell still possesses the characteristic of a hair cell either physiologically or morphologically thus indicating an early irreversible transformation which can be detected only at the ultrastructural level. Also when a specific pathologic transformation pattern occurs in hair cells of explanted postnatal inner

organs following exposure to toxic stimuli
e.g. aminoglycoside antibiotics such an effect
is difficult to establish in the present *in vitro*
system

ZUSAMMENFASSUNG

Postnatale, neugeborene und vollentwickelte-Innenohr-
organe von CBA/CBA-Mäusen und Mäuschchen werden das Überleben der Haarzellen betreffend in einem
in-vitro-System analysiert. Nach nur einigen Tagen in
der artifiziellen Umgebung geschah eine Transformation
der Charakteristik der Haarzellen entweder mit Verlust
der sensorischen Haare (cochleäre Haarzellen) oder einer
Haarform (vestibuläre Haarzellen) obwohl die Haar-
zelle selbst bedeutend längere Zeit überlebte. Intrazell-
uläre Myofibrillen wiesen sich nach 2-3 Tagen *in vitro*
Man merkte jedoch eine bedeutende individuelle Vari-
ation unter den Haarzellen die Ultrastruktur der Zelle
in diesem Stadium betreffend. Vollständig normale Haar-
zellen konnten in seltenen Fällen nach 1 Woche in der
Organkultur wahrgenommen werden (cochleäre innere
Haarzellen der CBA/CBA-Mäuse). Ein Verlust der Ober-
flächenstruktur der Haarzellen wird wahrscheinlich eine
unvermeidliche Transformation die nicht mit der wirk-
lichen Charakteristik der Haarzellen übereinstimmt, aus-
machen.

REFERENCES

- Amiko M, Nordemar H & Van De Water T R. 1979
Embryogenesis of the inner ear. I. Development and
differentiation of the mammalian crista ampullaris *in*
vitro and *in vivo*. *Arch Oto-Rhino-Laryngol* 1 press
Amiko, M & Van De Water T R. 1978. Organ culture
of the postnatal mouse crista ampullaris. *Arch Oto-*
Rhino-Laryngol 229 179-182
Fredricson, I. 1965 The ear. In *Cells and Tissues in*

- Culture* (ed. E. M. Wilmer) vol. II pp 521-547
Academic Press, London and New York.
Hawkins, J. E. 1977 Conditions of the inner hair
cells after aminoglycoside intoxication. *Colloques*
I.N.S.E.R.M. Symposium 68 327-334
Nordemar H & Amiko, M. Late embryologic devel-
opment and maturation *in vitro* of the hair cells in
the mammalian crista ampullaris. T. to be published.
Okano Y., Yameshita, T & Iwai H. 1975 *In vitro*
morphological study of cochlear epithelium. *Arch Oto-*
Rhino-Laryngol 209 151-158
Ruben, R. J. 1967 Development of the inner ear of the
mouse: radioautographic study of terminal mitosis.
Acta Otolaryngol (Stockh) Suppl. 220 1-44
Sobkowicz, H. M., Bereman, B & Rose, J. E. 1975
Organotypic development of the organ of Corti in
culture. *J. Neurocytology* 4 543-572.
Van De Water T R. & Ruben, R. J. 1971. Organ culture
of the mammalian inner ear. *Acta Otolaryngol*
(Stockh) 71 303-312.
Van De Water T R., Amiko M, Nordemar H &
Wernall, J. 1977 Embryonic development of the
sensory cells in the mouse utricle of mouse. *Col-*
loques I.N.S.E.R.M. Symposium 68 pp. 25-36.
Welbel, E. R. 1957 Zur Kenntnis der Differenzierungs-
vorgänge im Epithel des Ductus Cochlearis. *Acta*
Anatomica 29 53-90
Werdill, J., Björkroth B, Flock, Å & Lundquist, P.-G.
1971 Sensory hair fusion in vestibular sensory cells
after gentamicin exposure. *Arch Klin. Exp. Otorin-*
laryng. Kehllophthal 200 1-14
Yameshita, T & Vosteen K. H. 1975 Tissue culture of
the organ of Corti and the isolated hair cells from
the newborn guinea-pig. *Acta Otolaryngol* (Stockh)
Suppl. 230 77-90.

Matti Axelson, M.D.
Dept of Otorhinolaryngology
Karolinska Hospital
S-10401 Stockholm
Sweden

PULSATILE TINNITUS AND THERAPEUTIC EMBOLIZATION

S. Harris¹, J. Brismar² and S. Cronqvist²*From the ENT Department Malmö General Hospital University of Lund Malmö S. eden, and the ²Department of Neuroradiology University of Lund Lund S. eden*

(Received November 7 1978)

Abstract Fifteen patients with disabling pulse synchronous tinnitus were investigated with super-selective angiography demonstrating an arteriovenous malformation in 8 cases, chemodectoma of the jugular bulb in 3 and a local arterial stenosis in one case. In 12 of these cases the murmur could be registered objectively while in the 3 cases with a negative angiographic finding no such murmur could be heard. An observation which may be of importance when selecting patients for further angiographic examination. The cases with a tumour and those with an arteriovenous malformation were all treated with gelatin sponge embolization. The immediate effect on the tinnitus was good in all cases and lasted more than months in 75% of the cases. No serious side effects were registered. In selected cases embolization is recommended alone or in combination with surgery.

glomus in 3 cases, an arteriovenous malformation in 8 and a stenosis of the external carotid artery in one (Table I). All these 13 patients also exhibited other objective signs. In the 3 patients with a tumour this could be observed through the ear drum and in the remaining 9 patients with vascular disorders there was an audible murmur to be heard at auscultation. In the 3 cases in which a murmur could not be registered, extensive angiography was negative, demonstrating no arteriovenous malformation and no signs of tumour.

Pulsatile tinnitus is a rarely occurring symptom of vascular origin. When intense and of long duration the bruit may be agonizing to such a degree as to cause social disability and to provoke severe depressive reactions necessitating active therapeutic measures. Encouraged by the experiences of mainly French radiologists (Djundjian et al. 1973; Manelfe et al. 1974) we have over the last 5 years or so applied therapeutic intra-arterial embolization in selected cases. This paper deals with our experiences concerning the selection of patients deemed suitable for this form of therapy and our assessment of the therapeutic results.

CLINICAL MATERIAL

The material consisted of all 15 patients examined since 1972 with selective angiography because of severe pulsatile tinnitus. The examination gave positive diagnostic information in 12 cases, revealing a tumour of the jugular

TECHNIQUE

Routine angiographic techniques were used with transfemoral or transcatheterization. The catheters used varied in inner diameter from 1.10 to 1.40 mm and in outer diameter from 1.57 to 1.90 mm. As contrast medium Isopaque Cerebral 60% (Nyegaard) was used in the first 10 cases, Amipaque (Nyegaard) in the last 5.

For embolization absorbable gelatin sponge (Spongostan Ferrosan AB) was used cut into thin strips measuring about 1 x 1 x 8 mm. The strips were placed one at a time into the tip of a syringe filled with saline. Contrast medium was injected immediately before and after each embolization and followed by fluoroscopy in order to check the position of the catheter tip and the result. The number of emboli needed for occlusion of the feeding vessels varied from one to more than 70 depending on the size of the lesion and the size of the vessel. The final result of the treat-

Table 1 Treatment and results in patients with positive angiographic findings

Case	Age Sex	Diagnosis	Arterial supply	Embolization	Results, immediate	Results, late
1 A A.	9 67	Spontaneous carotid- cervical fistula	cca dx (arm, ma, spha) +++ cca sin ++ lca dx + lca sin +	1) rca dx 2) rca dx (2 m later) 3) rca sin (1 w later)	Arterial supply eli- minated Tinnitus eliminated	2 years later still good effect on vas. No tinnitus
H B	8 23	Right-sided retromeric mal- form.	on dx ligated rca dx +++ spha ++	1) cca dx 2) rca dx (2 m later) 3) spha dx, rca dx (5 years later)	Good effect on vas. Tinnitus reduced	Slightly reduced vasc. after 5 years Tinnitus returned to same severity in 1 month after all three treat- ments
1 N	8 71	Left-sided retromeric s. mal- form.	on sin +++ rca sin ++	on sin	Good effect on vas. Tinnitus eliminated	Slight effect on vasc. 1 month later. But still audible but reduced and tolerable 3 years after treatment
1 M L	8 68	Left-sided retromeric mal- form.	on sin +++ rca sin +++	1) cca sin 2) cca sin (2 m later)	Good effect on vas. Tinnitus markedly reduced	Tinnitus still reduced after 3 years
5 P N	9 43	Left-sided retromeric mal-mal-on sin ++ form	rca sin +++ rca sin +++ spha sin +	sin sin on sin	Good effect on vas Tinnitus eliminated	Tinnitus as before treatment after 2 months. Angiography reveals retrograde filling of lca from cca. Therefore no further embolization
5 M M	9 30	Left-sided mengeal mal- form	rca sin +++	rca sin	Arterial supply eli- minated Tinnitus eliminated	After 6 months, no tinnitus
1 H M	8 70	Left-sided retromeric malform	rca sin ++ lca sin +	rca	Good effect on vas. supply Tinnitus reduced	After 4 months, still reduced and tolerable tinnitus
1 B E	8 57	Right-sided retromeric malform	on dx +++ sca dx + rca dx ++ spha dx +	on dx sca dx rca dx	Good effect on vas. supply Tinnitus eli- minated	After 2 months, still no tinnitus
9 D P	9 64	Right-sided jugular glo- meruloma	spha dx + rca dx	1) spha dx 2) spha dx (3 m later)	Good effect on vas. supply. Tini- tus markedly reduced after each embolization	1 year after last treatment, still good effect on tinnitus
0 A P	8 35	Left-sided jugular glo- meroma	spha sin + rca sin + lca sin +	1) spha sin rca sin 2) spha dx (2 w later)	Vascular sup- ply almost eli- minated. Tini- tus eliminated	1½ years after treat- ment, still no tinnitus
6 T N	9 67	Right-sided jugular glo- meroma	spha dx + cca dx + lca dx	spha dx on d	Arterial supply almost eliminated Tinnitus eliminated	Not known
1 L	9 72	Stenosis of cca sin		0 therapy		

Abbreviations used are explained in Fig. 1. The arterial supply was classified as follows: ++ = major feeders, + = significant contribution to the arterial supply, 0 = minor contribution.

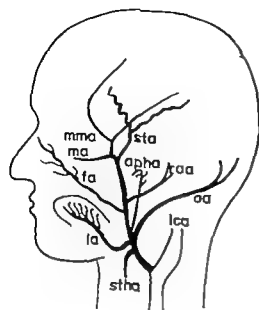

Fig 1 Major branches from the external carotid artery
Abbreviations

- stha = superior thyroid artery
- la = lingual artery
- fa = facial artery
- rma = maxillary artery
- rma = middle meningeal artery
- sta = superficial temporal artery
- apha = ascending pharyngeal artery
- rca = retroauricular artery
- oa = occipital artery
- eca = external carotid artery
- lca = internal carotid artery

ment was always documented angiographically before withdrawal of the catheter from the external carotid artery

RESULTS

The results in the individual cases are presented in Table I. Embolization was performed once in 6 patients, twice in 3, and three times in 2 patients with varying intervals depending upon severity of persisting tinnitus or to recurrent symptoms. In the tumour group the effect was persistent in 2 cases with a follow up for more than one year. Of the 8 patients with an arteriovenous malformation the tinnitus returned to its original severity in only 2. A lasting satisfactory effect of the embolization was thus encountered in 75% of the patients treated.

It should be pointed out that after treatment all of the patients experienced some pain attributable to the regions supplied by the embolized vessel. The pain was most pronounced on the day following the treatment and was isolated cases so marked that heavy sedation was necessary. One patient with a jugular tumour (no. 10) treated twice with embolization of the ascending pharyngeal artery on both sides developed a transitory facial palsy after each treatment. Another patient with left sided retroauricular arteriovenous malformation (no. 3) developed aphasia after the treatment. The symptoms disappeared during the subsequent 24 hours.

DISCUSSION

The disorders causing pulsatile tinnitus may be of different types. Holgate et al (1971) have described the symptom in connection with vascular tumours in the cerebello-pontine angle. Neumann & Grossgerge (1977) have reported on a high-positioned jugular bulb or an internal carotid artery without bony covering towards the middle ear as a probable explanation. Most frequently however the symptoms are due to an arteriovenous malformation or to a tumour of the jugular glomus or to a local arterial stenosis as in our cases.

The audible sound may result from turbulence in the blood stream secondary to a change in the blood's velocity as it passes through an arteriovenous fistula or a highly vascularized tumour of the jugular glomus. In cases of local vascular stenosis the intraluminal irregularity itself might be responsible for the turbulence. In all of our patients with an arteriovenous fistula, symptoms occurred spontaneously. In other materials skull fracture has been described in connection with the development of the fistulas (Stoll & Kühner 1975). The three jugular tumours in our series were all considered inoperable. The embolization in these cases was not intended to have a curative effect but was performed in order to give relief to the patient. On the other hand



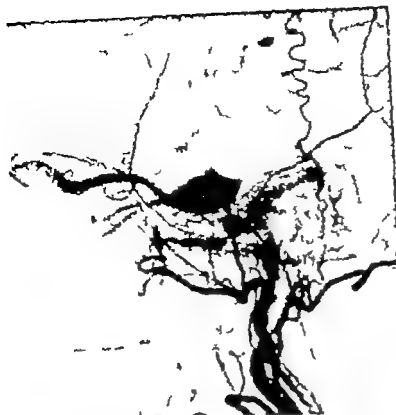

Fig. 3 a. Spontaneous carotid-cavernous fistula (case 1)
Lateral projection

It is known (Hekster et al., 1973) that operation may be facilitated by preoperative embolization and this is our definite experience with tumours in the facial region.

In our cases with an arteriovenous malformation operation was thought to be of no or limited value mostly due to its extensive blood supply and/or to its extensive size. In some cases on the other hand embolization of small vessels close to the nidus of the arteriovenous malformation was considered to be a more appropriate measure than operation with ligation of larger more centrally localized vessel.

In order to obtain the best possible results a thorough charting of the arterial supply should be performed prior to embolization. This includes selective angiography of all the major vessels that can possibly be involved in supplying a tumour—or an arteriovenous malformation. After such a charting the ves-

sels suitable for superselective catheterization can be chosen and properly embolized. It should be stressed that the new non-ionic contrast agent, Amipaque is a definite improvement on earlier used media, since scarcely any discomfort is experienced by the patient.

The method of embolizing vessels supplying an arteriovenous malformation is well documented (Newton & Adams, 1968; Djindjian et al., 1973; Manelfe et al., 1974) and since a surgical approach often requires a rather extensive procedure in order to be effective (Hugosson & Bergström, 1974) embolization is well worth trying. In elderly patients and in patients who decline surgery it is the sole alternative. In this context it should be pointed out that some malformations, such as spontaneously occurring carotid-cavernous fistulas seem to have a great tendency to spontaneous occlusion secondary to thrombosis sometimes evidently initiated by small changes in

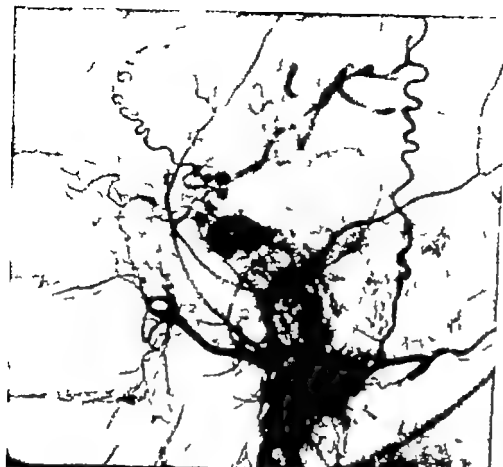

Fig 2b The same case (no 1) 2 years after embolization

the blood flow through the fistula (Brismar & Brismar 1976)

The aim of an embolization need not necessarily be a complete occlusion of all feeding arteries. A decrease in blood flow with a reduction in the intensity of the tinnitus as a result is often enough. Such an intentional limitation of possible therapeutic results is motivated as it decreases the evident risk involved in embolization. This risk is connected with the possibility of a spillover of embolization material from the external artery to the internal carotid artery. Evidently this occurred in one of our cases referred to above (no 3) though without lasting effects. To avoid such a displacement of foreign material the tip of the catheter should always be as far peripheral as possible with one or more major branches from the external carotid artery central to the tip. Any displaced embolus will then pass into one of these branches and not reach the internal carotid artery.

Due to the risk involved embolization should be regarded as a surgical procedure and the patient must consequently be adequately and extensively informed before treatment. In view of the limited number of patients for whom embolization is a conceivable therapeutic alternative it is preferable that this form of treatment should be concentrated on a limited number of clinics.

ZUSAMMENFASSUNG

Fünfzehn Patienten mit schwerer Behinderung durch puls-synchrones Ohrensausen sind mit superselektiver Angiographie untersucht worden. Die Befunde deuteten in acht Fällen auf arteriovenöse Mißbildungen, in drei Fällen auf Chemodektome des Bulbus V. jugularis und in einem Fall auf eine lokalisierte arterielle Stenose. In zwölf dieser Fälle konnten die Pulsationen bei der Untersuchung beseitigt werden. In drei Fällen mit negativem angiographischem Befund konnten keine Pulsationsgeräusche auskultiert werden. Für die Auswahl von Patienten zur fortgesetzten angiographischen Untersuchung wird eine Anamnese als zweckmäßig richtet. Sämtliche Fälle mit Tumor oder arteriovenöser Mißbildung wurden mit Embolisierung durch Gelatineschwämme behandelt. Der unmittelbare



Fig 3 Right-sided jugular glomus tumour. Internal carotid angiography (case 9). Lateral projection.



Fig 3b Case 9 Selective angiography of right ascending pharyngeal artery which in this case is a branch on the internal carotid artery



Fig 3c Case 9 Selective angiography of right ascending pharyngeal artery 2 months after embolization. Lateral projection.

Effekt auf das Ohrensauen war in sämtlichen Fällen gut und in 75% der Fälle von mehr als zweimonatiger Dauer. Keinerlei ernsthafte Nebenerscheinungen wurden bemerkt. In ausgewählten Fällen wurde eine Embolisierung als einzige Behandlung oder in Verbindung mit einem chirurgischen Eingriff empfohlen.

REFERENCES

- Brismar G & Brismar J 1976 Spontaneous carotid cavernous fistulas. Phlebographic appearance and relation to thrombosis. *Acta Radiol Diagn Scand* 17 180.
- Djindjian R, Cophignon J, Thérion J, Merland J J & Houdart, R. 1973 Embolisation by superselective arteriography from the femoral route I: neuro-radiology. Review of 60 cases I. Technique. Indications. complications. *Neuroradiology* 6 20.
- Djindjian R & Merland, J J 1977 *Superselective Arteriography of the External Carotid Artery*. Springer Verlag.
- Heister R E, M. Luyendyk, W & Matncall B 1971 Transfemoral catheter embolization: a method of treatment of glomus jugulare tumors. *Neuroradiology* 5 708.
- Holgate R, Wotzman G, Noyek A, Makarewicz L & Coates R. 1977 Pulsatile tinnitus. The role of angiography. *J Otolaryngol Suppl* 3 6, 49.
- Hugosson R. & Bergström, K. 1974 Surgical treatment of dural arteriovenous malformation in the region of the sigmoid sinus. *J Neurol Neurosurg Psychiatry* 37 97.
- Maselle C., Fardou H, Davic, J & Combes, P-F 1974 Embolisation thérapeutique par cathétérisme fémoral percutané. *Ann Radiol* 17 571.
- Neumann O & Grosgerge H 1977 Objektives Ohrgeräusch und Tubenfunktionsstörung mit Myoclonus tympanicus durch Lateral-Verlagerung der A. carotis interna. *HNO* 25 4, 4-427.
- Newton T H & Adams J E 1968 Angiographic demonstration and non-surgical embolization of spinal cord angioma. *Radiology* 91 873.
- Stoll, W & Kühner A 1975 Objektive Ohrgeräusche durch arteriovenöse Missbildungen im Bereich des Sinus transversus und Sinus sigmoidalis. *Laryng Rhinol Otol* 54 388.

S. Harris M.D.
ENT Department
Malmö General Hospital
S-214 01 Malmö
Sweden

VESTIBULAR RECRUITMENT AND DECRUITMENT

P. Ghosh and S. K. Kacker

From the ENT Department All India Institute of Medical Sciences New Delhi, India

(Received June 8, 1977)

Abstract Serial Thermal Vestibulometry with the application of increasing caloric stimuli (corresponding to decreasing temperature of water at successive irrigation of the ears) was performed on normal subjects and patients with lesions in the central nervous system involving the striaocoustic subsystem. The normal values and slope values (i.e. increase in degrees of velocity of slow component of nystagmus in response to each 4°C change in water temperature) were computed to yield values of the normal vestibulograms. The values obtained in patients are compared with those of the Normograms and the following diagnostic patterns observed: (a) Hypograms, (b) Hypergrams, (c) Central Vestibular Recruitment, and (d) Central Vestibular Decruitment. Central Vestibular Recruitment has been explained on the basis of the locus of the lesion leading to involvement of the nystagmogenic area in the lower part of the reticular formation, supra-segmental neurones in the vicinity of the vestibular nuclear complex, and partial destruction of the complex itself each being responsible alone or in combination. Hypergrams presumably result from supra-segmental lesions, e.g. in cerebrum, cerebellum and stem components. Central decruitment follows actual lesions in the vestibular subsystem. Hypograms are found in vestibular nuclear pathology. Furthermore it helps in charting plan for therapy viz. head and balance exercises, in particular in the sense that this exercise is not helpful in cases with central decruitment but is in peripheral one. An explanation for this has been put forward.

Recruitment with regard to the auditory system is an established phenomenon. It is expected that the vestibular component of the striaocoustic subsystem as is very rightly termed by Hinchcliffe may also show an identical phenomenon. The term recruitment was originally used by the neurologists. Recruitment is used to describe the phenomenon whereby many reflexes either excitatory or

inhibitory in nature gradually increase to a maximum as a stimulus is prolonged even though its intensity remains unaltered and the phenomenon reflects activation of an increasing number of excitatory or inhibitory neurones (Eisenberg, 1958). In fact, it implies an outburst of response as a function of summation to a series of individual stimuli.

Liton & McCabe (1966) described 'Thermal Vestibulometry' and demonstrated a normal hypofunctioning curve e.g. in Meniere's disease and a descending curve as the stimulus is gradually increased indicating the presence of vestibular decay (cf. auditory decay) in central nervous system lesions. They failed to demonstrate vestibular recruitment though they had postulated it theoretically. van Egmond et al. (1949) observed a recruitment like phenomenon in cupulometry. Albano (1957) and Horak (1962) also observed this phenomenon. Torok (1970) noted both vestibular recruitment and decruitment. He is of the opinion that sensory or loudness decruitment is not identical with neural adaptation but vestibular decruitment is somewhat similar to it. Steffen & Linthicum (1970) did not show vestibular recruitment in their continuous thermal vestibulometry. Claussen (1977) demonstrated hyperactivity in the Major Butterflies in central nervous system lesions but this hyperactivity is not recruitment, since multiple stimuli were not applied. In this connection one may consider the difference be-

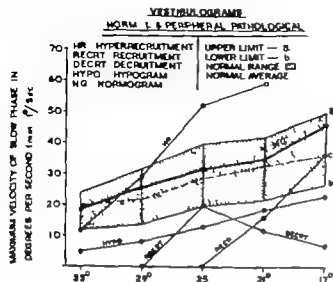

Fig. 1 Normal and peripheral pathological vestibulogram

tween one type of hyperactivity e.g. phonophobia, and another oxycoxia as used in connection with the auditory system. The former is hyperacusia observed at a level far above the threshold e.g. in paralysis of the stapedius muscle and the latter a real increase in the sensitivity of the endorgan observed at a slightly suprathreshold level which we refer to as recruitment. Hyperactivity resulting from a lesion in the suprasegmental part of the central nervous system shows hyperactivity near the threshold and not in the sense of activating an increasing number of neurones consequent upon application of multiple stimuli.

What is being described here we believe is true vestibular recruitment a real cumulative increase in the sensitivity/activity of the ves-

tibular sub-system and recruitment implying neuronal lesion in response to gradually increasing stimuli. We shall confine ourselves to the aspect of 'central' recruitment and decrement the peripheral aspects can be found elsewhere (Ghosh et al. 1976; Sarma et al. 1977).

MATERIAL AND METHOD

Normal young subjects with no auditory or vestibular symptoms or signs were subjected to serial thermal vestibulometry the irrigating water temperature being 33°, 29°, 25°, 21° and 17°C in increasing order with 4°C intervals between the successive stimuli. The ear under test was irrigated for 40 seconds at each temperature with 5 minutes rest intervals. The subjects were in supine position with the head raised 30° above the horizontal level and the same set-up was used as described by Hallpike. Cawthorne & Fitzgerald in their classical bithermal caloric test. Electronystagmographic recordings were made through horizontal electrodes fixed at the outer canthi using a Cardiotrace 3050. The maximum velocity of the slow phase was calculated at each stimulus and the values plotted on a graph with the temperature on the abscissa and the maximum velocity on the ordinate resulting in the Thermal Vestibulogram (Fig. 1). Statistical evaluation was done and the maximum, minimum and mean values and the normal range of reaction was obtained (Fig. 1). The accompanying table shows the values.

This group is hereafter referred to as the control group and the vestibulogram resulting

Table 1 Maximum velocity values (degrees/second) obtained by thermal vestibulography

	33°C		29°C		25°C		21°C		17°C	
	Right	Left	R	L	R	L	R	L	R	L
Mean	19.18	20	4.0	26.45	32.27	31.0	35.82	34.64	41.09	41.45
S.D.	6.13	4.83	9.49	7.55	11.17	9.84	11.05	11.83	13.06	12.16
Range										
Maximum	5.31	25.65	33.49	34.00	43.44	40.84	46.87	46.47	54.15	53.61
Minimum	13.05	15.99	14.51	18.90	21.10	1.16	4.77	22.81	28.03	29.29

Table 11 The normal slope values

	33-29°C	29-25°C	25-21°C	21-17°C
Range	1-7/sec	2-10/sec	3-4/sec	3-7/sec
Mean	4/sec	8/sec	3/sec	5/sec

from the values given as a normal thermal vestibulogram (Fig. 1). Here the curve shows a gradually ascending pattern maintaining a fairly linear relation to the increase in stimulus strength. Changes in degrees of the velocity of the slow phase per second per change of 4°C water temperature were calculated which constitute the slope values (Table 11). Lastly the ears are irrigated with water at 45°C i.e. 8°C above body temperature (to compare with the response at 29°C i.e. 8°C below body temperature) for studying the phenomenon of DP. The following types of curves were obtained.

1 Normal (Fig. 1 NG)

2 Hypofunctioning (Fig. 1 HYPO) All values lie below the shaded area.

3 Hyperfunctioning or Hyperactive (Fig. 2 HA) The values lie above the shaded area.

4 Recruiting. (a) Peripheral (Fig. 1 RECRT) Here the initial values are low but later these increase very rapidly as the stimuli are increased. The curve does not maintain the normal slope values and consequently is not parallel with the normal curves (maximum minimum and mean) i.e. at certain stimuli the slope values are higher than the normal ones. Here the nystagmus often decreases on fixation. (b) Central (Fig. 2 CR) Here the initial values are higher than normal and fixation often increases the nystagmus. Subsequently the rise is steeper with increasingly higher slope values and the curve lies above the shaded area. In quite a number of cases this is followed by a decline in the curve. Decruitment (vide infra)

5 Hyperrecruitment (Fig. 1 HR) Here the initial values are low and there is a very steep rise in the curve reaching above the shaded

area. Fixation reduces the nystagmus and this is associated with peripheral lesions.

6 Vestibular Decay or Decruitment. (a) Peripheral (Fig. 1 DECRT) Here the initial values are normal or hypo subsequently the curve descends with successive stronger stimuli. Fixation reduces the nystagmus in these instances. (b) Central (Fig. 2, CD) Here the initial values are high (hyper) and then descend subsequently despite an increase in stimuli. Fixation increases the nystagmus in this case. This is thought to be due to neural involvement in the suprasegmental part of the vestibular subsystem.

OBSERVATIONS

(a) Peripheral patterns (hypogram, peripheral recruitment, hyperrecruitment and peripheral decruitment) have been discussed elsewhere in connection with the peripheral lesions (Ghosh et al. 1976; Sarma et al. 1977). These patterns were noted in Meniere's disease, streptomycin toxicity, head injury, syphilis (congenital), presbycusis (may rightly be termed Presbyatonia of Labyrinth), post-stapectomy and juvenile diabetes mellitus.

(b) Central patterns (i) Hypergrams (Fig. 2, HA), (ii) Central recruitment (Fig. 2 CR), (iii) Central decruitment (Fig. 2 CD). These

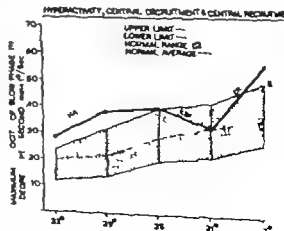

Fig. 2 Hyperactivity, central decruitment, and central recruitment.

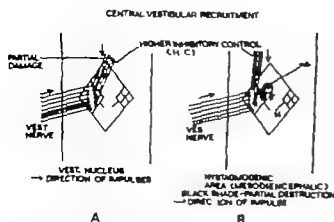

Fig 3 Central vestibular recruitment Mechanism of Higher Inhibitory Control (HIC) and effect of partial damage of efferent supraspinal neurones (3A) and nystagmogenic area (3B-na)

curves are not hypothetical and have been derived from the values obtained in the actual ENG's of patients suffering from different central nervous system lesions. These are the clear-cut typical varieties that we have come across. But there is a continuum of a wide variety of curves showing atypical dispositions. Lesions of the cerebral cortex (parieto-temporal regions), brain stem and cerebellum showed hypergrams. One case of parieto-temporal region was associated with central recruitment. Central recruitment was noted mostly in cases of brain stem lesion in the vicinity of the vestibular nuclear complex, so also the phenomenon of central vestibular de-recruitment. Frequently this was observed bilaterally as is usual with respect to auditory tone decay in brain stem lesions.

DISCUSSIONS

In the conventional bithermal test only two temperatures are used. This test may at times be fallacious since the patient may respond to stimuli outside these two. Moreover distortion, dissociation or reversion is usually evident when strong stimuli e.g. ice-cold water, water at very low temperatures (e.g. at 21°C, 17°C etc.) are used, so also the vegetative reactions (Ghosh & Sen 1970, Jadav et al 1971). Initial nystagmus (induced) may change on applying stronger stimuli using the

same identical subnormal body temperature indicating the presence of brain stem lesion which aspect cannot be assessed by the conventional bithermal test (Ghosh & Sen 1970). Weaker stimuli stimulate certain vestibular neurones which have been deranged by lesion with consequent altered reactivity. Stronger stimuli more and more neurones brought into action in a quant way resulting the altered response referred to above. This perhaps is identical with the phenomenon of central recruitment. Reisco & Stroud (1966) observed dysrhythmia in a case of medullary blastoma of the vermis with bithermal test but this disappeared when tested with strong stimulus (18°C) for 60 seconds. Risco-Ma Clure showed this in a proven lesion of the roof and lateral walls of the fourth ventricle. In the bithermal test the phenomena of summation and adaptation can not be ascertained whereas in serial vestibulometry it can be. It is a test of a much wider value than the bithermal one, helping to localize the lesion more precisely. It has been rightly pointed out by Litton & McCabe (1966) that the bithermal test has the same disadvantage as looking at landscape down a long, fixed and narrow tube. The present test induces ampullofugal deflection of the cupula in the horizontal semicircular duct bringing about depression in the

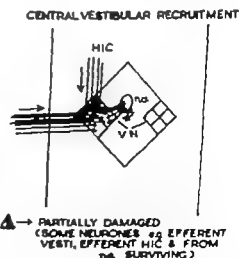

Fig 4 Central vestibular recruitment showing effect of partial destruction of vestibular nuclear complex.

CENTRAL VESTIBULAR RECRUITMENT



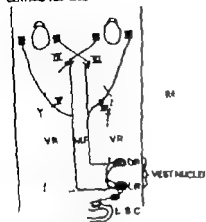

SPiegel's CONCEPT
 OR - GUSTO POCATORY CELLS
 LR - LEXORODORY
 MR - MEDIAL LONGITUDINAL FASCICULUS
 VN - VESTIBULAR NUCLEUS
 LVC - LATERAL VESTIBULAR NUCLEUS
 ● - DAMAGED (TOTAL OR PARTIAL)

Fig. 3 Depicts Spiegel's concept concerning relationship between ipsilateral and contralateral conjugate deviation via inhibition of antagonistic muscles.

resting potential in the vestibular nucleus complex with its obvious fallacies. But multiple stimuli tend to minimise the above-mentioned fallacy and since identical stimuli (below body temperature) are applied in both the ears under the same controlled conditions the results are well acceptable.

The hypofunctional curves were found in lesions in the peripheral vestibular apparatus up to the vestibular nuclei and as such the vestibular nucleus complex is included in the peripheral vestibular component so far as the caloric induced nystagmography is concerned. Hyperfunctioning suggests a release phenomenon due to the partial/total withdrawal of the suprasegmental control from the vestibular nuclei (Ghosh & Sen, 1970). This hyperactivity is present starting from the initial stimuli with or without the presence of any sudden rise in the curve in response to gradually increasing stimuli (recruitment) or decruitment. This was found in brain lesions (cerebrum, cerebellum and brainstem-high) post-head-injury etc. Central vestibular recruitment is a

very interesting and useful phenomenon observed in our studies. If the initial values are higher than normal or high normal and increasing rapidly above the shaded area of the normal range we call it Central Vestibular Recruitment. Here hyperactivity is associated with sudden increase in the response as the stimuli are increased i.e. all the values lie above the shaded area of normal range. This was noted in cases of lesions in the brainstem and one case of an extensive space-occupying lesion in the temporo-parietal region. The possible mechanisms of central vestibular recruitment are as follows:

1. Efferent suprasegmental neurones inhibit the vestibular nuclei. When they are damaged largely or totally there would be hyperactivity at all stimuli levels. But if they are damaged partially (Fig. 3A) there would be hyperactivity initially. If the stimuli are then increased in a graduated way the summated impulses consequent upon the increased neural activities would at a certain stimulus level surge above the level of the residual suprasegmental inhibitory control (offered by the surviving neurones) and would submerge it. These residual efferent neurones then fail to contain the very strong summated impulses after exerting the initial check on the weaker stimuli generated at the beginning of the test before the stimuli culminated into the strong summated effect. A sudden response of high order follows accounting for the 'Central Recruitment'. This was more evident when no appreciable time lag was allowed between the application of the successive stimuli thereby facilitating the generation of the summation effect. Perhaps this is the cause of the fatigue which follows the attainment of the maximum summation effect and not infrequently following recruitment the decruitment observed in neural lesions. This aspect warrants further investigation.

2. Lachmann & Bergmann (1961) have shown that by stimulating the labyrinth the stimuli arrive first at the vestibular nuclei but nystagmus can appear only after the centre of

the reticular formation (i.e. nystagmogenic area) has been brought into action. In a partial lesion in the nystagmogenic area or in the neuronal connection between this and the vestibular nuclear complex (Fig. 3B) the nystagmus will be low upon low caloric stimuli during the initial stage due to activation of fewer neurones in the above mentioned areas. There is often associated hyperactivity because of the suprasegmental neuronal involvement. With increasing stimulus more and more neurones of the nystagmogenic area are brought into action leading at a certain stage to a sudden increase in the response with heightened nystagmus accounting for the Central Vestibular Recruitment. When there was no initial hyperactivity the effect of fixation on nystagmus helped to differentiate between peripheral and central lesions.

3. Partial destruction of the vestibular nuclear complex (Fig. 4). Initial stimuli would show diminution of the threshold response but stronger stimuli can excite a large number of neurones belonging to the vestibulo-ocular-reticular system leading to Central Vestibular Recruitment. Similar hypothesis may hold good in the case of peripheral recruitment resulting from epithelial lesion in the labyrinth. Both would show identical curves in vestibulograph i.e. initial hyporeaction associated with recruitment. But in suspected cases of brain lesion the nystagmus increases upon fixation since the nuclear complex is not completely destroyed and the suprasegmental influence is still retained to a certain extent. This points to differing loci of pathology viz. vestibular nuclear complex and the crista ampullaris under test but same *modus operandi*.

4. According to Spiegel (1944) innervation of one longitudinal fasciculus in the ipsilateral conjugate deviation of the eyes is associated with inhibition of the antagonistic muscles producing conjugate deviation of the opposite side (Fig. 5). This is brought about by the reciprocal mechanism through the internuncial connections between the levo- and dextro-

rotatory nuclear components in the vestibular nuclei. Let us suppose that the LR cell (levorotatory cells) are partially damaged. The DR cells will produce conjugate deviation of the eyes to the right with nystagmus to the left. Simultaneously impulses will be sent to the LR cells from the DR cells through the internuncial connection inhibiting the tendency to conjugate deviation to the left and consequently nystagmus to the right. Now since the LR cells are damaged the inhibitory effect is ineffective and the nystagmus to the left is opposed to an extent by virtue of the antagonistic influence of the surviving neurones & the partially damaged LR cells acting on the inhibited neural mechanism responsible for causing conjugate deviation to the left. So it follows that during the initial phase of stimulation causing nystagmus to the left the nystagmus cannot be strong because of the inhibition by the LR cells. But under the impact of gradually increasing stimuli a stage is attained when the DR cells will be very strongly stimulated sending their very strong inhibitory impulses to the LR cells and thus submerging the impulses spontaneously emanating from the surviving neurones in the partially damaged LR cells which were formerly long not inhibited by the DR cells. Consequently the tendency to produce conjugate deviation to the left is nullified. Moreover the impulses sent by the DR cells will inhibit the LR cells (the surviving neurones) and thereby the conjugate deviation to the left is further depressed so also the occult nystagmus to the right. The result is sudden uninhibited increase in the nystagmus to the left accounting for the Central Vestibular Recruitment. Here too if suprasegmental neurones are involved one expects hypergram initially if not hypogram which can be unfolded by studying the effect of fixation on nystagmus.

It appears that either of the above mechanisms—alone or in combination depending on the locus and extent of the pathology—is responsible for the phenomenon of Central Vestibular Recruitment.

Vestibular Decay was present in two forms. (i) one with initial supranormal values which we think to be of central origin and (ii) the other with initial low (normal or subnormal) values which have been thought to be due to peripheral neural lesions (Ghosh et al 1976 Sarma et al 1977). This is perhaps associated with retrograde neural degeneration following endorgan lesion. This localization has clinical and therapeutic implication. Though decay is quite often interchangeably used with habituation they are not the same phenomenon. The former implies fatigue falling off of response or decline of response due to impairment of functional neuronal units under the impact of continuous or rapidly repeated stimuli whereas the latter implies the developing of a habit or getting used to it, i.e. a learning process under the above conditions. For this learning process the reticular/centrocephalic system is the key mechanism which functions in conjunction with the vestibular subsystem when a patient undergoes head and balance exercises. If there is central vestibular decruitment the exercise is unlikely to offer any material help because the neural substrate necessary for habituation is at fault in central lesions. If on the other hand there is peripheral decruitment the exercise will help rehabilitate the patient since the above neural mechanism is available for the process. So it follows that during the exercise one should not prescribe the drugs which will suppress the above systems (e.g. sternell and other tranquillizers) and which thereby delay the learning process or render the systems non-responsive or ineffective. Hence except during attacks of severe vertigo the tranquillizers should be withdrawn during the period the patient is undergoing head and balance exercises.

Thus the serial thermal vestibulometry offers a visual graphic representation of the vestibular dynamics. One is apt to diagnose a case instantaneously on seeing the patterns of the Thermal Vestibulogram (comparable to audiogram) thereby obviating the tedious practice of going through the whole mystag-

mogram as has been suggested by Claussen (1972).

This is the preliminary report of our study. A more intensive study is necessary and in progress in our laboratory in order to understand more about vestibular dynamics including recruitments decruitments hyper and hyposensitivities etc. this has also given us a better insight into the nebulous subject of intermittent vertebrobasilar insufficiency (1977).

ACKNOWLEDGEMENT

Part of this work pertaining to the peripheral lesions has been accepted as thesis for the degree of M.S. (E.N.T.) conferred on Dr A. Sarma (Sarma et al., 1977). We are thankful to Prof. P. N. Tandon, Head of the Dept. of Neurosurgery and his team for the facilities and for co-operation. We acknowledge our gratitude to Prof. C. Claussen, President, Neurological and Equilibrio-metric Society Reg. Wurtzburg, West Germany for his valuable suggestions. We are also grateful to the Director and the Medical Superintendent of All India Institute of Medical Sciences, New Delhi, for the facilities and for permitting us to use the hospital records.

ZUSAMMENFASSUNG

„Serial thermal vestibulometry“ auf der Anwendung von zunehmenden kalorischen Reizen (entsprechend abnehmender Wassertemperatur bei aufeinander folgender Spülung der Ohren) wurde durchgeführt an normalen Versuchspersonen und Patienten mit Verletzungen im zentralen Nervensystem, insbesondere des statokinestischen Unterstrukturs. Die normalen Werte und „Slope“-Werte (d.h. Steigerung von Geschwindigkeitsgraden der langsamen Komponenten des Nystagmus als Reaktion auf jede 4°C-Veränderung der Wassertemperatur) wurden berechnet, um Werte des normalen Vestibulogrammes zu erhalten. Die von Patienten erhaltenen Werte werden mit denen von Normalpersonen erhaltenen verglichen, dabei wurden die folgenden diagnostischen Muster beobachtet: a) Hypogramme, b) Hypergramme, c) zentrales vestibuläres „Recruitment“ und d) zentrales vestibuläres „Decruitment“. Zentrales vestibuläres „Recruitment“ ist auf der Basis der Verletzungsart, erklärt was zu Einbeziehung der vestibulären Formation, supragenoculären Neurozes in der Umgebung des vestibulären nukleären Komplexes und teilweise Zerstörung des Komplexes als solchen führt, dabei ist jeder Faktor allein oder eine Kombination von Faktoren dafür verantwortlich. Hypergramme entstehen wahrscheinlich aus supragenoculären Verletzungen, z.B. in Cerebellum, Cerebellum und Statokinestischen Zentrales „Decruitment“ folgt auf akute Verletzungen im vestibulären Unterstrukturs. Hypogramme werden bei vestibulären nukleären Pathologie vorgefunden. Dies hilft bei Ausarbeitung eines Planes für die Therapie.

nämlich Kopf und Balanceübungen. Insbesondere darum weil diese Übung bei Fällen mit zentralen „Recruitment“ nicht nützlich ist, dahingegen bei peripheralem von Hilfe ist. Eine Erklärung dessen ist dargelegt worden.

REFERENCES

- Albano G 1957 II recruitment vestibular *Arch Ital Otol* 68 363
- Claussen C F & Schlachta, I von 1977 Butterfly chart for caloric nystagmus evaluation *Arch Otolaryngol* 96 371
- Eisenberg Rita B 1958 Loudness recruitment and differential diagnosis. *Arch Otolaryngol* 68 199
- Ghosh P & Sen D K 1970 Nystagmus and brain lesions *Neurology (India)* 18 34
- Ghosh P, Sarma A, Kacker S K & Tandon P N 1976. Serial thermal vestibulometry and vestibular recruitment: Proc Neuro-otol Equilib Soc Reg Spain p 119 (ed. C. F. Claussen)
- Horak, J 196... Vestibular recruitment *Cesk Otolaryngol* 11 740
- Jadav W R, Sinha, A, Tandon P N, Kacker S K and Banerjee A K. 1971 Cold caloric test in altered states of consciousness. *Laryngoscope* 81 391
- Kacker S K, Ghosh P, Tandon P N, Mapocha, J P, Dogra H S & Wadhwa S 1977 Intermittent Vertebro-basilar Insufficiency (grand round-symposium held on March 8 1977 All India Institute Of Medical Sciences New Delhi India)
- Lachmann J & Bergmann, F 1961 Mutual influence of nystagmogenic centres during labyrinthine nystagmus. *Acta Otolaryngol* (Stockh) 53
- Littton W B & McCabe B. F 1966. Neural sory lesions vestibular signs. *Laryngoscope*
- Riesco-MacChure & Stroud M H 1960. Dys postcaloric nystagmus. Its clinical *Laryngoscope* 70 690
- Sarma, A, Kacker S K. & Ghosh, P 1971 vestibulometry in peripheral labyrinthine *Indian Otolaryngol* in press
- Spiegel E. A & Sommer I 1944 *Neurology ear nose and throat* p 667 quoted by Pe
- The Vetroanatomic Basis for Clinical* pp 247-248 McGraw-Hill Book Company, York, 1961
- Steffen, T N, Liothicum, F H Jr & Church Continuous thermal vestibulometry: A new of caloric examination *Ann Otol Rhinol L* 619
- Torok N 1970 A new parameter of vestibular *Ann Otol Rhinol Laryngol* 79 808
- van Egmond, A A J, Groen J J, Huik J J L. B W 1949 The turning test with small stimuli. Deviations in the cupulogram. Note on the pathology of cupulometry. *Otol* 63 306.

P Ghosh M.S
ENT Dept
All India Institute of Medicine
New Delhi-110016
India

MODIFICATION OF THE MACAQUE'S VESTIBULO-OCULAR REFLEX AFTER ABLATION OF THE CEREBELLAR VERMIS

S. Blair and M. Gavin

From the Department of Physiology-Anatomy, University of California, Berkeley, CA, USA

(Received November 6, 1978)

Abstract 1. Macaque the vestibulo-ocular reflex (VOR) as evaluated by the time constant of nystagmus in a modified Barany spinning test, show regular patterns of change with time after ablation of the vermis cerebelli. 2. One day after ablation the time constant is in the low normal range, it then increases, and after one week assumes values in the high normal range. While the time constant is high, the VOR is resistant to modification by repeated testing, but may be modified by unidirectional optokinetic nystagmus and by experience with reversing spectacles. These results suggest that the vermis of the cerebellum plays no crucial role in modifications of the VOR in visual space, but is involved when the VOR is modified by repeated vestibular experiences.

Because it has anatomical and physiological relationships with other structures involved in eye movement, the vermis of the cerebellum has long been recognized as a possible important nexus in oculomotor function (Crosby et al. 1962, Fuchs & Kornhuber 1969, Baker et al. 1972, Ron & Robinson 1973, Gardner & Fuchs 1975, Lind & Wolfe 1977). Aschoff & Cohen (1971) and Ritchie (1976) have described defects in visual-oculomotor behavior that attend upon lesions of the vermal cortex in monkeys. In 1963 Singleton showed in the cat that damage to the vermal cortex interfered severely with acquisition and retention of habituation of nystagmus elicited by caloric stimulation. Following this lead we have tested several stimuli to modification of the vestibulo-ocular reflex (VOR) in monkeys with total vermal ablations. To sharpen the analysis we have used a rapidly performed and easily quantitated test of vestibulo-ocular function, a modification of the Barany spin-

ning test. We have also evaluated our vermis-ectomized monkeys to determine what portion of the clinical oculomotor syndromes seen after complete cerebellectomy (Westheimer & Blair 1973) and hemocerebellectomy (Westheimer & Blair 1974) might be attributed to removal of the vermis alone.

METHODS

These observations compare a large series of normal *Macaca speciosa* and *Macaca mulatta* with three *M. speciosa* and one *M. mulatta* which had complete cerebellar vermal ablations.

To permit immobilization of the head during testing, three stainless steel screws were implanted in the calvarium of each monkey. During testing the monkey sat upright in a chair that could be rotated around a vertical axis either at a chosen constant velocity or in a sinusoidal pattern. Performance was evaluated by direct observation and by analysis of vertical and horizontal electro-oculograms. Electro-oculograms were recorded via non-polarizing skin electrodes and Grass P11 amplifiers and were calibrated by repeatedly attracting the monkey's gaze to known points in the oculomotor field. Time signal electro-oculograms, chair movement and photoelectric indication of covering of the monkey's eyes were recorded on a Mingograf 800. Velocity of eye

This research was supported in part by Grant EY 00099 from The National Eye Institute, United States Public Health Service.

and chair movement was measured directly from the Mingograf records.

The evaluations included: 1) Spontaneous eye movements: binocular conjugacy and convergence; saccadic frequency; dynamics: amplitude and distribution over the oculomotor field; gaze holding; and smooth pursuit. 2) Vestibular eye movements—the modified Bárány spinning test (B-test). The monkey in his chair with his eyes covered was accelerated around a vertical axis through a velocity step¹ usually of 100°/sec then held at constant velocity until his nystagmus subsided. The B test was evaluated by plotting the velocity of the smooth phase of nystagmus as a function of time following the velocity step. In the normal monkey this time course is approximately exponential so that its temporal aspect can be described by a single parameter: the time constant, i.e. the time required for the smooth phase velocity to drop to 37% of the value it has at any particular time. In normal inexperienced *M. speciosa* the average time constant is 24.7 sec with a range from 7 to 80 sec (values for 35 monkeys in their first B-test). Regression lines and statistics for B-tests were calculated on a logarithmic transformation of velocity measurements.

The vestibulo-ocular reflex was modified by three procedures:

(1) *Repeated B-testing*. In the normal monkey repeated B-tests decrease the time constant of nystagmus in the B-test. The decrease in time constant occurs slowly in monkeys who newly experience the B test and more rapidly (after 3–4 tests) in monkeys who have often experienced this modification. The fully modified VOR shows a time constant of about 7 sec.

(2) *Unidirectional optokinetic nystagmus*. In the normal monkey unidirectional optokinetic nystagmus occasions an asymmetry in vestibular nystagmus (Tibbings 1970; Young & Henn 1973; Ornitz et al 1974). This asymmetry is manifest in the B-test as an increase in time constant of vestibular nystagmus in one direction (the direction of smooth phase

optokinetic nystagmus) and/or a decrease in the time constant of nystagmus in the opposite direction. The modification is achieved by accelerating the monkey to a constant rotational velocity of about 100°/sec, waiting until vestibular nystagmus subsides, then uncovering the monkey's eyes for a chosen period of time so that he sees the laboratory environment apparently rotating around him. This elicits optokinetic nystagmus. The monkey's eyes are then covered and all optokinetic nystagmus allowed to subside. Subsequent testing evaluates symmetry of the VOR.

(3) *Head-attached reversing-prism spectacles*. Head-attached optical devices disturb the usual stabilization of the image of visual space on the retina by the VOR: they modify movement of the image on the retina during head movement. Such image movement requires modification of the VOR if stabilization is again to be attained. This modification of the VOR does occur (Miles & Fuller 1971; Gauthier & Robinson 1975; Gonshor & Millville Jones 1976) and is measured by sexual rotation of the blindfolded monkey. The effects of optical devices may best be described by the VOR gain that would be required if the monkey were to stabilize the image on the retina during head movement while wearing the device. Our monkeys wore and viewed their environment exclusively through a pair of Dove prisms bases placed bitemporally, horizontal field of view 22°, vertical field of view 17°. These devices were worn while the monkey sat in his chair with his head free to move. No special training was provided but head movement was encouraged by offering him a rich and changing visual environment.

Vermal ablations were performed by suction via a suboccipital incision and were intended to remove all vermal cortex and underlying white matter and roof nuclei. The extent of

¹ Humane treatment of the monkey demand that acceleration be accomplished over a 1–2 second time period thus acceleration is not a true velocity step.



Fig. 1 Cerebellum of *M. speciosa* after total ablation of the cerebellar vermis. The ablation included all of the fastigial nuclei and parts of the interposed nuclei, but spared the dentate nuclei.

vermal ablation was eventually determined by gross (Fig. 1) and microscopic examination the dentate nuclei were spared the fastigial and varying portions of the interposed nuclei were removed. In two monkeys there were small areas of intact residual vermal cortex. We could find no correlation between variations in nuclear and cortical ablation and the slight variations in the subsequent vestibulo-oculomotor syndrome. There was incidental to surgery damage to the left fourth nerve in one monkey causing transient weakness of intorsion and in-cyclorotation in the right eye.

RESULTS

I Oculomotor and somatic motor status after vermisectomy

The vermisectomized monkey is fully conjugate, shows no defect of pursuit or gaze holding, and converges normally. He makes saccades of all normal sizes of normal dynamic characteristics and in all directions throughout the oculomotor field. Visual suppression of vestibular nystagmus is normal. After surgery the frequency of spontaneous saccades increases significantly from a norm of about 1.75 saccades/sec to about 3 saccades/sec. This polysaccadia changes little

with time after surgery (Fig. 2). When the vermisectomized monkey is blindfolded his polysaccadia disappears (Fig. 3) but when he is given a vestibular input while blindfolded his nystagmus has a higher frequency than normal. Along with his polysaccadia, the vermisectomized monkey has a tendency to make short trains of repetitive alternating and nearly equal saccades—a pattern which looks like a square wave on the electro-oculogram record. Another abnormality perhaps related to the polysaccadia, is an apparent saccadic dysmetria, manifested by a use of multiple saccades when the monkey attempts to fixate an object. Ritchie (1976) has investigated this dysmetria in detail in trained monkeys with vermal lesions. All of our vermisectomized monkeys had the severe and lasting truncal ataxia characteristic in animals with vermal lesions.

II Changes in time constant of nystagmus in the B-test after vermisectomy

After vermisectomy the time constant of nystagmus in the B-test shows a regular pattern of change. In normal monkeys the time constant of nystagmus in the B-test may have any value from 7 to 60 sec when first tested but the time constant falls to an unchanging 6–8 sec

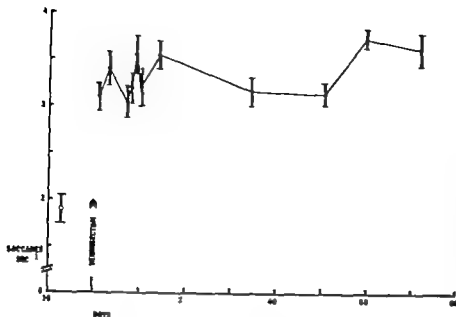

Fig. 2. Polysaccadia in the vermisectomized monkey dies little with time. Before surgery (○). The variation in saccadic frequency after surgery (●). The variations are not correlated with experimental procedures.

if the monkey is tested frequently. Immediately after vermisectomy the time constant of nystagmus is always 6 to 10 sec and this value is not influenced by the pre surgery time constant. During the first week after surgery the time constant of nystagmus increases to values in excess of 20 sec and (excepting experimentally induced temporary modifications) maintains values in this range for as long as 60 days. Fig. 4 shows the time course of the changes in time constant after vermisectomy.

III. Modification of the vestibulo-ocular reflex by repeated testing

After vermisectomy the vestibulo-ocular reflex is resistant to modification by repeated testing. Fig. 5A shows that in a normal mon-

key the time constant of nystagmus in the B-test decreases exponentially to about 7 sec when the monkey is repeatedly tested on one day. In the first days after vermisectomy when the time constant in the B-test is high, repeated testing effects a slight, but sometimes statistically significant, increase in time constant. For the next 3-4 weeks after vermisectomy while the time constant in the B-test is high, repeated testing either has no effect on the time constant or if it does reduce the time constant cannot reduce it to a value near 7 sec. Fig. 4 shows the time course after vermisectomy of susceptibility to modification of the VOR by repeated testing. Fig. 5B shows that in the vermisectomized monkey the time constant in the B-test decreases exponentially when the monkey is repeatedly tested on one

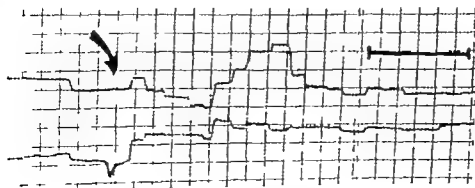

Fig. 3. Polysaccadia in the vermisectomized monkey disappears when his eyes are covered. At arrow the eyes are uncovered and polysaccadia returns. Time bar = 1 second.

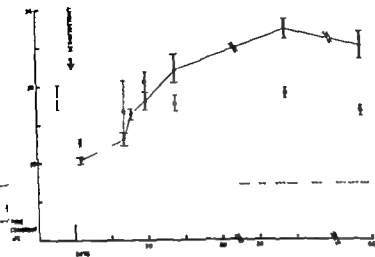

Fig. 4. The time constant of nystagmus in modified Barany spinning test (B-test) shows regular pattern of change after ablation of the cerebellar crust: the time constant is low during the first week after surgery then assumes high values. Before surgery (O) after surgery (●). After craniectomy the time constant of nystagmus in the B-test is not modified in the usual way by re-

peated testing: immediately after surgery the time constant increases when the animal is repeatedly tested, much later the time constant decreases slightly when the animal is repeatedly tested. Time constant after repeated testing (□). Dashed line shows the 7-second nystagmus time constant to which normal monkeys may be reduced by repeated testing.

day but that it reaches a plateau at a value well above 7 seconds.

IV *Modification of the vestibulo-ocular reflex by unidirectional optokinetic nystagmus*
After vermisectomy the VOR shows the usual modification by unidirectional optokinetic nystagmus. Fig. 6A shows for a normal mon-

key the asymmetry of time constant of nystagmus in the B-test induced by optokinetic nystagmus. Fig. 6B shows for a vermisectomized monkey a similar modification.

V *Modification of the vestibulo-ocular reflex by reversing spectacles*

After vermisectomy the VOR shows the usual

Fig. 5. Repeated B tests reduce time constant of nystagmus in the B test approximately exponentially with number of tests, both before and after craniectomy but the



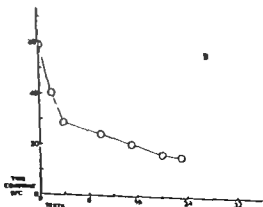

modification is more complete before vermisectomy (A) than after (B). The data points shown fit an exponential curve with correlation coefficients of (A) 0.95 (B) 0.96.

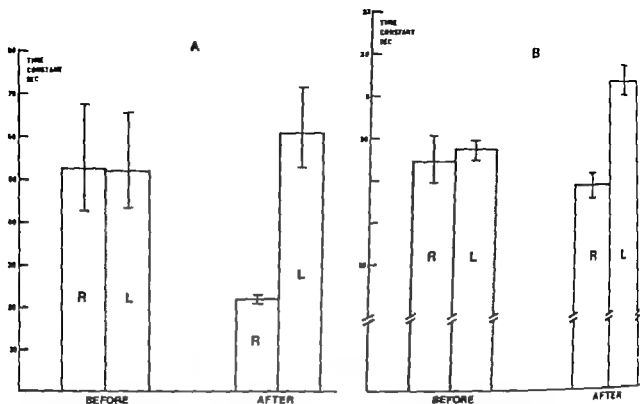

Fig. 6 Optokinetic nystagmus induces asymmetry of time constant of nystagmus in the B-test both in normal and in vermisectomized monkeys. (A) In normal monkey after

15 minutes of nystagmus. (B) In vermisectomized monkey after 9 minutes of nystagmus.

modification when the monkey wears reversing prisms. Our normal monkeys who wear reversing prisms show a reduction in gain or reversal of the VOR as tested by sinusoidal rotation. Accompanying this is a complex modification of the pattern of nystagmus in the B-test: the smooth phase direction in the B-test never reverses, but the time course of nystagmus is no longer exponential and smooth phase velocity is low and highly variable. These changes in the B-test are shown in Fig. 7A. Similar changes take place, and at least as rapidly, in vermisectomized monkeys who wear reversing prisms, as shown in Fig. 7B. Our monkeys have worn reversing prisms during the first week after vermisectomy (the period when the time constant of nystagmus in the B-test is low) and during the eighth or ninth week after vermisectomy (the period when the time constant of nystagmus in the B-test is high). The modification of the VOR is similar at either time.

DISCUSSION

The vermis of the cerebellum is apparently not significantly involved in gaze-holding and pursuit oculomotor functions that are severely impaired when the entire cerebellum is ablated (Westheimer & Blair, 1973) or when an entire half-cerebellum is ablated (Westheimer & Blair, 1974). The only oculomotor signs characteristic of the vermisectomized monkey are polysaccades and saccadic dysmetria. Ritchie (1976) has already discussed saccadic behavior after causing vermal lesions in the monkey. It remains to be pointed out that the saccades in the vermisectomized monkey, just as in the completely cerebellectomized monkey, are normal in their dynamic characteristics, even if they are not perfectly integrated into the visual-oculomotor behavior of the monkey. This observation emphasizes the important distinction between those neural substrates necessary for generation of saccades

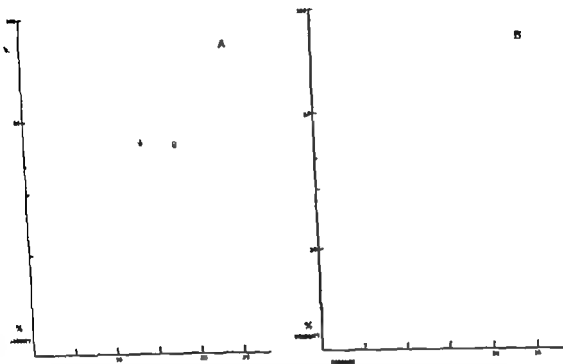

Fig. 7. Reversing prism spectacles modify the pattern of nystagmus in the B-test in normal and in vermisectomized monkeys: the time course is no longer spontaneous and smooth phase velocity is low and highly variable. (A) Normal monkey before (●) and after 7 days (○) and 14 days (*) wearing reversing prism spectacles. (B) Ver-

misectomized monkey before (●) and after 8 days (○) wearing reversing prism spectacles. Gain in vestibulo-ocular reflex, as tested by sinusoidal rotation at 0.5 Hz was, in (A) 0.6 after 7 days, and 0 after 14 days, in (B) 0.1 after 8 days. Ordinate in A and B shows nystagmus velocity as % of B-test velocity step.

movements and those neural substrates that ensure that the movements generated will suit the monkey's needs.

The modified Bárány spinning test (B-test) highlights a particular feature of the vestibulo-ocular reflex: the discrepancy between cupular time constant and nystagmus time constant. The time constant that governs endolymph (and thus cupular) displacement during and following unidirectional accelerations is about 6 seconds (measured from primary vestibular afferents in the squirrel monkey by Goldberg & Fernandez 1971). In *Macaca* the cupular time constant is probably also about 6 seconds, but in the B-test the time constant of nystagmus varies from 7 to 80 seconds and is easily modified by experimental manipulation. The difference

between cupular time constant and nystagmus time constant must manifest the way in which information carried by primary vestibular afferents is processed in the central nervous system. The present experiments direct attention to the way in which vermisectomy alters this processing and alters the effect of at least one experimental manipulation which ordinarily changes this processing.

After vermisectomy the time constant of nystagmus in the B-test changes with time in a consistent pattern—it is very short (near the cupular time constant) for a few days, then becomes very long (sometimes near the maximum seen in normal monkeys) for an extended period of time. This course of events suggests that vermisectomy first inhibits then releases from inhibition, some extra-vestibular neuronal

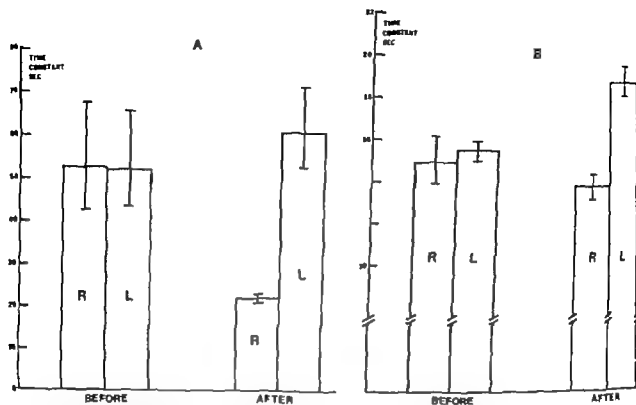

Fig. 6 Optokinetic nystagmus induces asymmetry of time constant of nystagmus in the B-test both in normal and in vermisectomized monkeys (A) In normal monkey after

15 minutes of nystagmus (B) In vermisectomized monkey after 9 minutes of nystagmus.

modification when the monkey wears reversing prisms. Our normal monkeys who wear reversing prisms show a reduction in gain or reversal of the VOR as tested by sinusoidal rotation. Accompanying this is a complex modification of the pattern of nystagmus in the B-test: the smooth phase direction in the B-test never reverses but the time course of nystagmus is no longer exponential and smooth phase velocity is low and highly variable. These changes in the B-test are shown in Fig. 7A. Similar changes take place and at least as rapidly in vermisectomized monkeys who wear reversing prisms as shown in Fig. 7B. Our monkeys have worn reversing prisms during the first week after vermisectomy (the period when the time constant of nystagmus in the B-test is low) and during the eighth or ninth week after vermisectomy (the period when the time constant of nystagmus in the B-test is high). The modification of the VOR is similar at either time.

DISCUSSION

The vermis of the cerebellum is apparently not significantly involved in gaze-holding or pursuit oculomotor functions that are severely impaired when the entire cerebellum is ablated (Westheimer & Blair 1973) or when an entire half-cerebellum is ablated (Westheimer & Blair 1974). The only oculomotor sign characteristic of the vermisectomized monkey are polysaccades and saccadic dysmetria. Ritchie (1976) has already discussed saccadic behavior after causing vermal lesions in the monkey. It remains to be pointed out that the saccades in the vermisectomized monkey, just as in the completely cerebellectomized monkey, are normal in their dynamic characteristics even if they are not perfectly integrated into the visual-oculomotor behavior of the monkey. This observation emphasizes the important distinction between those neural substrates necessary for generation of saccadic



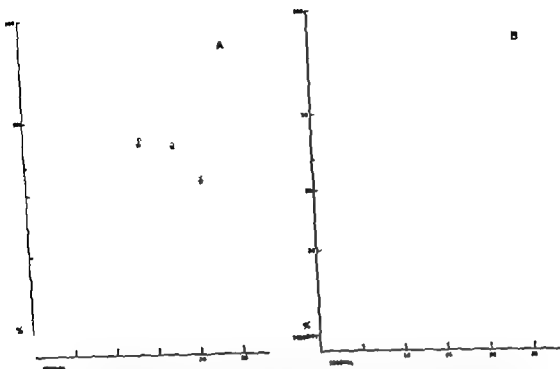

7 Reversing prism spectacles modify the pattern of nystagmus in the B-test in normal and vermisectomized monkeys: the time course is no longer exponential and both phase velocity is low and highly variable. (A) normal monkey before (●) and after 7 days (○) and 14 days (△) wearing reversing prism spectacles. (B) Ver-

misectomized monkey before (●) and after 8 days (○) wearing reversing prism spectacles. Gains in vestibulo-ocular reflex, as tested by sinusoidal rotation at 0.5 Hz are: in (A) 0.6 after 7 days, and 0 after 14 days; in (B) 0.12 after 8 days. Ordinate in A and B shows nystagmus velocity in % of B-test velocity step.

overments and those neural substrates that insure that the movements generated will suit the monkey's needs.

The modified Bárány spinning test (B-test) highlights a particular feature of the vestibular ocular reflex: the discrepancy between cupular time constant and nystagmus time constant. The time constant that governs endolymph (and thus cupular) displacement during and following unidirectional accelerations is about 6 seconds (measured from primary vestibular afferents in the squirrel monkey by Goldberg & Fernandez, 1971). In *Alouatta* the cupular time constant is probably also about 6 seconds but in the B-test the time constant of nystagmus varies from 7 to 80 seconds and is easily modified by experimental manipulation. The difference

between cupular time constant and nystagmus time constant must manifest the way in which information carried by primary vestibular afferents is processed in the central nervous system. The present experiments direct attention to the way in which vermisectomy alters this processing and alters the effect of at least one experimental manipulation which ordinarily changes this processing.

After vermisectomy the time constant of nystagmus in the B-test changes with time in a consistent pattern—it is very short (near the cupular time constant) for a few days then becomes very long (sometimes near the maximum seen in normal monkeys) for an extended period of time. This course of events suggests that vermisectomy first inhibits then releases from inhibition some extra-vestibular neuronal

circuitry which processes vestibular input into nystagmus velocity. A parallel sequence of changes may be seen in the phenomena of spinal shock after transection of the spinal cord: spinal reflexes are at first hyporeactive then hyperactive (Sherrington 1906). That the neuronal circuitry essential to generation of a long nystagmus time constant remains intact after vermisectomy is shown by the ultimate return of a long time constant and by the modifiability of the long time constant. For the modifying of vestibular nystagmus visual sensory inputs (optokinetic nystagmus reversing prism spectacles) are at least as effective in the vermisectomized monkey as in the normal monkey. In contrast repeated B-testing does not modify vestibular nystagmus in the vermisectomized monkey to the same extent as in the normal monkey. Visual inputs probably exert their effects through pathways in the flocculi (Lasberger & Fuchs 1974) and floccular pathways are spared by vermisectomy. Sensory input to the vermis is partly visual but is also proprioceptive in lobules V, VI and VII and vestibular in lobules IX and X (Fuchs & Kornhuber 1969; Baker et al. 1972; Gardner & Fuchs 1975; Precht, Simpson & Llinas 1976). The relative failure of repeated B-testing to modify vestibular nystagmus after vermisectomy may indicate that this particular modification depends on processing both of canal signals and eye movement proprioceptive signals in the vermis of the cerebellum and that the modification results when a discrepancy (not accounted for by e.g. current visual input) exists between canal signals and eye movement signals.

ZUSAMMENFASSUNG

Nach Entfernung des Vermis cerebelli zeigt der vestibulo-okuläre Reflex (VOR) bei Makaken regelmäßige Veränderungen bei Anwendung des Bärnyschen Drehtestes. Ein Tag nach der Operation liegt die Zeitkonstante des Nystagmus im unteren Normalbereich, steigt danach langsam an und erreicht nach einer Woche Werte im oberen Normalbereich. Nachdem die Zeitkonstante sich auf dem hohen Niveau stabilisiert hat, kann sie durch wiederholte Anwendung des Drehtestes nicht so stark reduziert

werden, wie dies beim intakten Tier möglich ist. Sens bleibt die Veränderbarkeit des VOR durch Auslösung von optokinetischem Nystagmus und Anwendung von Umkehr-Prismen erhalten. Diese misse lassen darauf schließen, daß der Vermis eine Rolle spielt, wohl aber bei Modifikationen der bulbäre Zuflüsse.

REFERENCES

- Aschoff J. & Cohen B. 1971. Changes in saccadic movements produced by cerebellar cortical lesion. *Neurol.* 82, 133-133.
- Baker R., Precht W. & Llinas, R. 1972. Climbing fiber projections of extraocular afferents to the cerebellum. *Brain Res.* 38, 440-440.
- Crosby E., Humphrey T. & Lauer E. 1966. *The Anatomy of the Nervous System*. Macmillan, New York.
- Fuchs A. & Kornhuber H. 1969. Extraocular afferents to the cerebellum of the cat. *J. Physiol.* 200, 713-722.
- Gardner E. D. & Fuchs A. F. 1975. Single responses to natural vestibular stimuli and eye movements in deep cerebellar nuclei of the alert monkey. *J. Neurophysiol.* 38, 627-649.
- Gauthier G. & Robinson, D. A. 1975. Adaptation human vestibuloocular reflex III magnifying. *Brain Res.* 92, 331-335.
- Goldberg, J. M. & Fernandez, C. 1971. Physiological peripheral neurons innervating semicircular canals in the squirrel monkey. I. Resting discharge and response to constant angular accelerations. *J. Neurophysiol.* 635-660.
- Gonzalez A. & Melville Jones, G. 1976. Extreme tubulo-ocular adaptation induced by prolonged reversal of vision. *J. Physiol.* 26, 381-414.
- Lasberger S. G. & Fuchs, A. F. 1974. Response of Purkinje cells to adequate vestibular stimulation in the alert monkey: fixation and compensatory eye movements. *Brain Res.* 69, 347-353.
- Llinas R. & Wolfe J. W. 1977. Functional linkage between the electrical activity in the vermal cerebellar cortex and saccadic eye movements. *Exp. Brain Res.* 29, 1-14.
- Miles F. A. & Fuller J. H. 1974. Adaptive plasticity in the vestibulo-ocular responses of the rhesus monkey. *Brain Res.* 80, 51-516.
- Ornitz, E. M., Brown, M. B., Mason A. & Putnam N. H. 1974. The effect of visual input on post-torsion nystagmus in normal children. *Acta Otolaryng.* (Stockh.) 77, 418-425.
- Precht, W., Simpson J. & Llinas R. 1976. Response of Purkinje cells in rabbit nodulus and uvula to natural vestibular and visual stimuli. *Pflügers Arch.* 367, 1-1.
- Richey L. 1976. Effects of cerebellar lesions on saccadic eye movement. *J. Neurophysiol.* 39, 60-60.
- Ross S. & Robinson D. A. 1973. Eye movement evoked by cerebellar stimulation in the alert monkey. *J. Neurophysiol.* 36, 1004-1023.

- Sternberg, C. III 1906 *The Integrative Action of the Nervous System*. Yale University press, New Haven.
- Thompson, G. T. 1967 Relationships of the cerebellar nodulus to vestibular function: study of the effects of nodectomy on habituation. *Laryngoscope* 77 1579-1620.
- Tabbing, L. 1970. Observations on central mechanisms common to vestibular and optokinetic nystagmus. *Acta Otolaryngol* (Stockh) 69 434-442.
- Westheimer G. & Blair S. 1973 Oculomotor defects in cerebellectomized monkeys. *Invest Ophthalmol* 12 618-621.
- Westheimer G. & Blair S. 1974 Functional organization of primate oculomotor system revealed by cerebellectomy. *Exp Brain Res* 21 463-472.
- Young, L. R. & Hess, V. S. 1973 Selective habituation of vestibular nystagmus by visual stimulation. *Acta Otolaryngol* (Stockh) 77 159-166.

S. Blair M.D. Ph.D.
Dept of Physiology-Anatomy
University of California
Berkeley
CA 94720
USA

THE MATURATION OF VESTIBULAR NYSTAGMUS IN INFANCY AND CHILDHOOD

Edward M Ornitz Constance W Atwell¹ Donald O Walter
Elizabeth Eugenie Hartmann² and Andrea R Kaplan

*From the Mental Retardation and Child Psychiatry Division Department of Psychiatry
and Biobehavioral Research Institute UCLA School of Medicine
Los Angeles California USA*

(Received July 17 1978)

Abstract The displacements durations and velocities of the slow and fast components of both the primary and secondary nystagmus induced by constant angular acceleration were measured in 46 normal children 1 month to 11 years old. There were significant changes in nystagmus parameters in respect to maturation. The young infant had larger amplitude higher velocity beats than the older child during both the primary and the secondary nystagmus. Parameters describing both the primary and the secondary nystagmus reached their peak values and terminated earlier in the infant than in the older child. Although the slow component velocity during the secondary nystagmus was much slower than during the primary nystagmus at all ages the secondary nystagmus/primary nystagmus ratio was significantly greater in early infancy. Thus in infancy as compared with later childhood the vigor of the secondary nystagmus was disproportionately greater than the primary nystagmus. These results were discussed in relation to the maturation both of vestibular responsiveness and of vestibular adaptation.

This report provides quantitative data on the maturation of vestibular function during infancy and early childhood. The vestibular nystagmus data are collected in a way which permits assessment of vestibular adaptation the magnitude of which is quantitatively indexed by the time course of the total nystagmus response including the secondary nystagmus response (Young & Oman 1969 Malcolm & Jones 1970).

There is insufficient information on the time course of vestibular nystagmus in children and none on secondary nystagmus. Several studies on normal children measured post-rotatory nystagmus durations in 6-9-month-olds (Kantner et al 1976) 3-5-year-olds (Steinberg & Rendle-Short 1977) and 3-7-year-olds (Ornitz et al 1974) using the

Bárány procedure which precludes stimulation swing and caloric stimulation have been used to elicit nystagmus in infants up to 11 months old (Eviatar et al 1974) and in 1-year-olds (Van der Laan & Oosterveld 1974). The latter study found that preadolescent children had lower nystagmus frequency higher amplitudes and higher velocities than older age groups. In the comprehensive study of maturational changes within the childhood years Tibbling (1974) measured velocities and amplitudes of the slow and fast components of the primary nystagmus following an intense brief acceleration; however any secondary nystagmus was not reported.

METHODS

Subjects

Nystagmus recordings of sufficient quality for data analysis were obtained from 46 normal children (24 boys and 22 girls) 1 month to 11 years old (Table I).

Stimulation

A remotely controlled chair (Tonnie's Medizinische Elektronik Freiburg/Breisgau) accelerated at $10^\circ/\text{sec}^2$ for 18 sec constant

¹ Permanent affiliation: Pitzer College Claremont California, USA.

² Permanent affiliation: Claremont Graduate School Claremont, California USA.



Fig. 1 Six-month-old infant watching calibration lights.

2. During accelerations, head is motorflexed by additional padding behind occiput.

velocity at $180^\circ/\text{sec}$ was continued for 200 sec in absolute darkness. Proper positioning was maintained by partial fixation of the subject's head with an occipital support, an elastic head strap and a chin rest. The chin rest was not used for infants under 14 months who were strapped into a modified infant car seat which in turn, was rigidly set into the rotating chair (Fig. 1). Positioning the angle of the car seat and a padded neck collar assured correct positioning of the infant's head.

Children, years and older, came for six sessions at 3 to 7 day intervals, and received up to six rotations (including acceleration magnitudes other than the $10^\circ/\text{sec}^2$ reported here) per session. Infants under 14 months came for one or two sessions and received 2 to 4 rotations per session.

Each session began with 10 min of partial

Ocular Following 10° From Center

3 YR. OLD CHILD



Ocular Following

9 MO. OLD INFANT



Ocular Following

2 sec

Fig. 2 Ocular calibration. The square wave indicates the position of the calibration light. [Instantaneous motion of the light from the center of the subject's visual field 10° degrees to the right or left is indicated by downward deflection of the square wave. The 3-year-old child is following the light from center 10° degrees to the right (upward deflection of the ocular tracing). The 9-month-old infant is following from center 10° degrees to the left (downward deflection of the ocular tracing).]

dark adaptation (dark room, red lights) followed by 5 min of absolute darkness before the first calibration. Ocular displacement was calibrated while the subject followed the instantaneous movement of a pinpoint red light through 10° degrees of arc to the right or left of midline visual fixation in absolute darkness. Calibration was considered adequate only if 7 or more saccadic eye movements varied by less than 7% and followed the calibration light by no more than 0.5 sec (Fig. 2). Calibration was repeated within 5 min of the beginning or end of each trial. At least 8 min elapsed from the end of one rotation to the beginning of the next. An adult was in the room at all times, playing with the child between rotations and singing to the child during rotations.

Singing to the child during rotations both reassured the child and counteracted drowsiness. Comparisons between trials when this procedure was used and when it was not used showed that there was no effect on ocular position or motion.

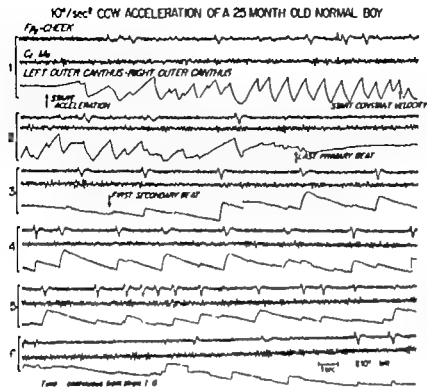

Fig. 3. Example of a successful trial: ECG (upper channel), EFG (middle) and d.c. oculogram (lower channels). Each panel is all consistent with relaxed alertness. There is vigorous primary and secondary nystagmus. Torsion (shown from panels 1 through 3) is shown in panel 1. Constant rotation continues through the 6 panels.

Recording and subject monitoring

Horizontal eye movements were recorded bipolarly from silver-silver chloride electrodes at the outer canthi on a Grass 78 polygraph using a paper speed of 30 mm/sec after d.c.

amplification. Vertical eye movements were recorded through a c.c. motion from electrodes placed directly above and below one eye. EFG was recorded on one or more vertex or parieto-occipital

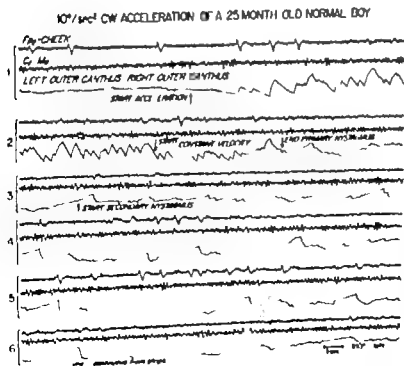

Fig. 4. Example of an unsuccessful trial. The primary nystagmus persists 1.5 sec after the end of acceleration as placed by slow irregular oscillation in d.c. oculogram. Blink artifacts are in panel 3 and 6 and the EFG shows activity. Also the secondary nystagmus lags. It appears irregular because imposed low roll rate eye move-

Fig. 5. Example of nystagmus measurement during 14 sec of secondary nystagmus. The horizontal and vertical lines associated with each nystagmus beat correspond to the duration and amplitudes of the slow and fast components.

Other segments of the record are coded 0 for no ocular activity, 2 for non-nystagmic eye movements, and 7 for questionable nystagmus beats until all elapsed time is accounted for.

ions. A closed circuit infrared TV system permitted observation of the child in absolute darkness through 180 degrees of rotation. Changes from an alert to drowsy state were monitored by visual observation of facial expression and body posture, by increases in amplitude and slow activity in the EEG by decreased blinking, and by the development of slow rolling movements in the oculogram. Eye closure was monitored visually and by absence of frequent blink artifact in the vertical oculogram. Head and facial movements were monitored visually and by the presence of movement artifact and muscle tension in scalp and facial leads. Trials were discarded if drowsiness, eye closure, head movement or facial movement were detected by any of these procedures. Fig. 3 illustrates a successful trial while Fig. 4 shows a discarded trial in which the same subject is drowsy.

Data measurements

All 14 sec of polygraph record for each trial were measured and coded by two persons independently with final judgement by consensus. Four measurements were made for each beat (identified as nystagmus: slow component amplitude (a_s), slow component duration (d_s), fast component amplitude (a_f), and fast component duration (d_f). Slow and fast component velocities were calculated as $v_s = a_s/d_s$ and $v_f = a_f/d_f$ for each beat. Each 0.2 sec of the polygraph record was accounted for either by the presence of part of a measurable nystagmus beat or by a series of codes indicating the elapsed time of eye movements other than nystagmus (e.g. saccades) movement artifact, questionable nystagmus (too irregular

to measure) or absence of any activity in the d.c. oculogram (Fig. 5).

Data sampling

One successful CW and CCW trial were obtained for each of the 46 subjects. It was necessary to record from 84 infants and children to obtain these data. For these 46 subjects it was necessary to attempt additional recordings which were rejected due to drowsiness, eye closure or excessive movement. Tables I and II indicate the rejection rate for subjects and trials relative to subject age.

Data analysis

The amplitudes, durations and velocities of the individual nystagmus beats were utilized in

Four subjects had more than one successful trial in each direction. For these subjects, data from two or more trials in one direction were averaged before further data analysis.

Table 1. The relative success in recording nystagmus from infants and children of different ages.

Age	Number of subjects attempted	Number of subjects successfully recorded	Percent of subjects successfully recorded
<5 months	7	3	71.4
5-7 months	13	6	46.1
8-10 months	17	6	35.2
11-13 months	18	6	33.3
2-3 years	9	9	100.0
4-6 years	18	12	66.7
9-11 years		2	100.0
Total subjects	84	46	54.7

Table II *The relative success in obtaining nystagmus recordings from the 46 infants and children who actually were recorded in relation to age*

Age	Number of trials attempted	Number of successful trials	Percent of successful trials
<5 months	15	10	66.7
5-7 months	21	12	57.1
8-10 months	31	1	3.2
11-13 months	26	12	46.2
2-3 years	49	23	46.9
4-6 years	66	36	54.6
9-11 years	8	4	50.0
Total	16	109	50.5

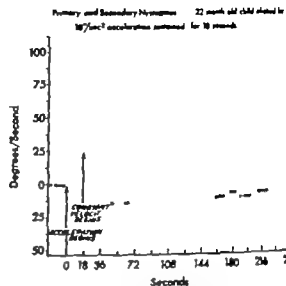

Fig. 6 Slow component velocity averaged every 3 seconds. Secondary nystagmus is indicated by negative values.

Table III *Nystagmus parameters calculated by summing and/or averaging nystagmus separately during each of the 3 phases of nystagmus*

	Peraccelleration primary nystagmus			Postaccelleration primary nystagmus		
	Correlation with age (or log age)	Mean \pm 1 S D		Correlation with age (or log age)	Mean \pm 1 S D	
	r^2	23 infants ^a	23 children	r^2	23 infants ^a	23 children
Total number of beats	0.53	21.5 \pm 4.5	27.5 \pm 11.7 ^a	0.58 ^c	15.0 \pm 6.4	4.6
Frequency (beats per sec)	0.54	1.2 \pm 0.3	1.6 \pm 0.6 ^a	0.41	1.0 \pm 0.2	1.1
Slow component						
Total displacement (deg)	-0.44	757.9 \pm 239.9	577.7 \pm 151.7 ^b	0.20	368.8 \pm 172.6	448.1
Mean unit displacement (deg per beat)	-0.54	36.0 \pm 11.8	4.4 \pm 11.2 ^c	-0.47 ^b	25.8 \pm 8.8	19.8
Total duration (sec)	-0.2	11.7 \pm 1.6	11.1 \pm 1.7	0.46 ^b	9.0 \pm 3.7	1.9
Mean unit duration (sec per beat)	-0.50 ^a	0.6 \pm 0.1	0.5 \pm 0.2 ^a	-0.29	0.6 \pm 0.1	0.6
Average velocity (deg/sec)	-0.40 ^b	65.0 \pm 18.9	51.4 \pm 9.6	-0.28	40.6 \pm 12.0	31.6
Fast component						
Total displacement (deg)	-0.40 ^b	757.2 \pm 251.7	467.4 \pm 158.8 ^b	0.70	363.2 \pm 175.1	445.7
Mean unit displacement (deg per beat)	-0.57 ^a	35.9 \pm 11.9	3.8 \pm 11.1	-0.40 ^b	25.1 \pm 8.3	70.5
Total duration (sec)	0.36	2.9 \pm 0.5	3.3 \pm 1.0	0.52	1.6 \pm 0.7	0.6
Mean unit duration (sec per beat)	-0.16	0.1 \pm 0.03	0.1 \pm 0.05	0.03	0.1 \pm 0.03	0.1
Average velocity (deg/sec)	-0.54	63.0 \pm 20.8	18.1 \pm 58.0 ^c	-0.45	31.1 \pm 66.8	175.3

The linear correlation coefficient r was calculated after log transformation of age in those instances where perus scattergrams suggested an exponential relationship between the nystagmus parameter and age.

The probability that is significantly different from zero (two-sided test) is: <0.05 <0.01 <0.001

Under 14 months old

Over 2 years old

The probability that the differences between the means of the infants and those of the children are significant two-sample t -test with separate variances and an approximate degrees of freedom solution (two-sided test) is: <0.01 <0.001

the calculation of several parameters during each of three phases of the response to acceleration. The phases of each trial were defined as the peracceleration primary nystagmus, the postacceleration primary nystagmus, and the secondary nystagmus.

The main parameters which were calculated during each phase for both the slow and the fast components separately were (1) the total amplitude (ocular displacement) in degrees, (2) the total duration (total time during which e.g. slow component displacement occurred) in seconds, and (3) the average velocity in degrees/sec. The average velocity within a given phase of a single trial was calculated as

$$\frac{a + a_2 + \dots + a_n}{d + d_2 + \dots + d_n}$$

where a_i and d_i are the amplitudes and durations of the e.g. slow components of the indi-

vidual nystagmus beats. Additional parameters included the total number of beats, the frequency of nystagmus in beats per second, the mean unit displacement in degrees per beat, and the mean unit duration (e.g. of the slow components) in seconds per beat. The total times taken up by absence of ocular activity, non-nystagmic eye movements, questionable nystagmus, or artifact in the nystagmogram were also calculated.

Fig. 6 illustrates the time course of the nystagmus using the slow component velocities averaged every 3 sec from a single subject. The magnitudes and the latencies from the onset of acceleration to the midpoint of the sec intervals showing the peak primary nystagmus and the peak secondary nystagmus were calculated for each subject for two parameters: slow component amplitude per beat (peak unit displacement) and slow component velocity. The time course of the nystagmus was further delineated by calculation of the latencies from start of acceleration to the end of the primary nystagmus, to the beginning of secondary nystagmus, and to the end of secondary nystagmus.

The data from each subject a CW and CCW trials were averaged and these means were used for comparisons based on age. Because of the possibility of directional preponderance, comparisons based on age were also made using the maximum values from each child's pair of CW and CCW trials. Since these analyses yielded very similar results, only the results based on averages of CW and CCW trials will be reported.

RESULTS

Table III shows the linear correlations between nystagmus parameters and age for each of the three phases of nystagmus. Twenty of the 36 correlations were significant at the 1% level or better. Fourteen of these 20 significant correlation coefficients were negative, indicating a general tendency for nystagmus parameters to decrease with increasing age. Thus, a more vigorous nystagmus in early in-

Secondary nystagmus		
Correlation with age r log ₁₀ p ²	Mean ± 1 S.D.	
	23 infants ^a	23 children ^a
0.25 0.10	43.4 ± 15.9 0.6 ± 0.1	33.2 ± 24.3 0.4 ± 0.2
0.23 0.49 ^b 0.09	99.3 ± 342.4 13.2 ± 5.5 35.5 ± 17.0	493.6 ± 324.9 9.2 ± 3.6 ^a 45.9 ± 21.0
0.04 0.49 ^b 1-0.51 ^c	0.8 ± 0.3 16.7 ± 7.0	1.0 ± 0.4 9.9 ± 2.0 ^a
0.21	652.5 ± 399.8	593.0 ± 346.9
0.44 ^b 0.16	14.9 ± 5.8 5.8 ± 1.6	11.5 ± 3.8 ^a 5.0 ± 2.3
0.02 -0.50 ^c	0.1 ± 0.02 167.2 ± 47.3	0.1 ± 0.03 125.6 ± 33.1

fancy is attenuated with maturation. Dividing the subjects into two age groups—infants under 14 months and children over 2 years—generally confirmed this impression (see right hand columns of Table III).

The positive correlation coefficients in Table IV indicate that many temporal (latency) parameters increase significantly with increasing age. Also, the elapsed time from the end of primary to the beginning of secondary nystagmus is significantly longer with increasing age. Table IV also shows that the maximum unit displacement during the primary nystagmus and the maximum velocity during the secondary nystagmus are greater in early infancy than in later childhood. Fig. 7 illustrates these differences. In infancy the nystagmus response is more intense in respect to magnitude and timing: each phase of nystagmus reaches its peak value earlier and is finished earlier. Fig. 8 illustrates the effect of increasing age on one nystagmus parameter: the time from the beginning of acceleration to the start of secondary nystagmus increases exponentially with age, with the greatest increments of change prior to 30 months.

Table V shows the influence of age on the proportion of secondary nystagmus (occurring long after the stimulus of acceleration has ended) to primary nystagmus (which is more directly influenced by the acceleration). The velocity of the slow component during secondary nystagmus relative to the primary nystagmus is significantly greater during early infancy than later in childhood.

In order to assess the interrelationships amongst the many nystagmus parameters and their possible clustering into subsets, we performed a factor analysis on all 57 variables in Tables III–IV–V. The data were described by four factors: (1) primarily variables which involved mean unit displacement (displacement per beat) or velocity; (2) parameters describing the time course of the nystagmus response (Table IV); (3) variables which involved frequency (beats per second) or mean unit duration (seconds per beat); and (4) total displacement

duration or number of beats occurring during the secondary nystagmus or expressed as ratios of the secondary to the primary nystagmus. A stepwise discriminant analysis also performed on all variables using the infants and 23 children as groups. The variables (latency to the end of secondary nystagmus and the peak (maximum) slow component velocity during the secondary nystagmus) which together correctly classified 100% of the subjects into their age groups came from the first two factors identified by the factor analysis.

Directional preponderance

The possibility that the occurrence of directional preponderance might vary with age was tested by computing the value

$$\left| \frac{CW - CCW}{CW + CCW} \right|$$

for each of the nystagmus parameters listed in Tables III and IV. Only eight parameters showed significant differences between the infants and the children, and seven of these differences were marginal ($p < 0.05$).² However, in all but one of these parameters the computation was greater for the infants than for the older children. Since in most subjects there was only one CW and one CCW trial, the relatively few differences may represent either a greater tendency toward directional preponderance or a greater trial to trial variability (greater lability of response) in younger subjects.

Habituation

Since the children over 2 years old receive more rotations than the infants under 14 months, the possible influence of habituation in the older children was studied. For

slow and fast component average velocity and component total duration, mean unit and total displacement during the postacceleration primary nystagmus, fast component average velocity, mean unit displacement and total duration during the secondary nystagmus.

Only the fast component mean unit displacement of the postacceleration primary nystagmus showed a significant difference between the two age groups ($p < 0.002$).

Table IV Nystagmus parameters representing the time course of the response from the beginning of acceleration to the end of secondary nystagmus

Correlation with Age ^a r (age) ^b	Mean \pm 1 S.D.		
	23 infants ^c	23 children	
Peak (maximum) value of slow component unit displacement, primary nystagmus	-0.35 (-0.43) ^d	50.6 \pm 17.1	39.0 \pm 15.6 ^e
Displacement (deg per beat)	0.47 ^d	12.0 \pm 4.0	16.7 \pm 6.3 ^e
Latency from beginning acceleration (sec)			
Peak (maximum) value of slow component velocity, primary nystagmus	-0.20	90.9 \pm 32.7	76.6 \pm 16.0
Velocity (deg/sec)	0.43	14.0 \pm 2.0	15.7 \pm 1.7 ^e
Latency from beginning acceleration (sec)			
Latency beginning acceleration to end of primary nystagmus (sec)	0.58 ^d	34.4 \pm 5.8	40.0 \pm 6.6 ^e
Elapsed time from end of primary to beginning of secondary nystagmus (sec)	0.53 ^d (0.46) ^d	3.9 \pm 3.5	8.5 \pm 4.5 ^e
Latency beginning acceleration to start of secondary nystagmus (sec)	0.75 ^d	38.2 \pm 5.9	48.5 \pm 7.4 ^e
Peak (maximum) value of slow component unit displacement, secondary nystagmus	-0.32 ^d (-0.41) ^d	35.2 \pm 14.8	71.1 \pm 10.7
Displacement (deg per beat)	0.56 ^d	67.9 \pm 12.1	92.1 \pm 18.7 ^e
Latency from beginning acceleration (sec)			
Peak (maximum) value of slow component velocity, secondary nystagmus	-0.48 ^d	38.3 \pm 21.1	19.2 \pm 6.0 ^e
Velocity (deg/sec)	-0.49 ^d	68.1 \pm 16.9	98.1 \pm 32.4
Latency from beginning acceleration (sec)			
Latency from beginning acceleration to end of secondary nystagmus (sec)	0.71	125.1 \pm 23.3	174.1 \pm 23.2 ^e

The linear correlation coefficient was calculated after log transformation of age, except in those instances where removal of the scatterpoints suggested a linear relationship between the nystagmus parameter and age. The majority of nystagmus parameters in this table showed an exponential relationship to age.

The probability that a significantly different from zero (two-sided test) is: <0.05 <0.01 <0.001.

^aUnder 14 months old.

^bOver 2 years old.

^cThe probability that the differences between the means of the infants and those of the children are significant, using two-sample *t*-test with separate variances and an approximate degree of freedom solution (two-sided test) is: <0.05 <0.01 <0.001.

analysis the maximum value for each of six representative nystagmus parameters was identified for each of the 21 children between 23 and 83 months of age. These 21 trials were then dichotomized into those occurring during the first session in the laboratory versus later days and those occurring relatively early in the session (first to third trial) versus later in the session (fourth trial or later). A two-by-two analysis of variance (with age as a continuous covariable) revealed no significant dependence on either order of session or trial within session for any of the variables.

DISCUSSION

There are three major findings of this investigation. First, the young infant has larger amplitude, higher velocity beats than the older child during both the primary and secondary nystagmus evoked by constant angular acceleration. Second, parameters describing both the primary and secondary nystagmus reach

Slow component total displacement, mean unit displacement, and average velocity, each during the period of acceleration primary and during the secondary nystagmus.

fancy is attenuated with maturation. Dividing the subjects into two age groups (infants under 14 months and children over 2 years) generally confirmed this impression (see right hand columns of Table III).

The positive correlation coefficients in Table IV indicate that many temporal (latency) parameters increase significantly with increasing age. Also, the elapsed time from the end of primary to the beginning of secondary nystagmus is significantly longer with increasing age. Table IV also shows that the maximum unit displacement during the primary nystagmus and the maximum velocity during the secondary nystagmus are greater in early infancy than in later childhood. Fig. 7 illustrates these differences in infancy: the nystagmus response is more intense in respect to magnitude and timing; each phase of nystagmus reaches its peak value earlier and is finished earlier. Fig. 8 illustrates the effect of increasing age on one nystagmus parameter: the time from the beginning of acceleration to the start of secondary nystagmus increases exponentially with age, with the greatest increments of change prior to 30 months.

Table V shows the influence of age on the proportion of secondary nystagmus (occurring long after the stimulus of acceleration has ended) to primary nystagmus (which is more directly influenced by the acceleration). The velocity of the slow component during secondary nystagmus relative to the primary nystagmus is significantly greater during early infancy than later in childhood.

In order to assess the interrelationships amongst the many nystagmus parameters and their possible clustering into subsets, we performed a factor analysis on all 57 variables in Tables III, IV, V. The data were described by four factors: (1) primarily variables which involved mean unit displacement (displacement per beat) or velocity; (2) parameters describing the time course of the nystagmus response (Table IV); (3) variables which involved frequency (beats per second) or mean unit duration (seconds per beat); and (4) total displace-

ments, durations or number of beats ends during the secondary nystagmus or expressed as ratios of the secondary to the primary nystagmus. A stepwise discriminant analysis was also performed on all variables using the 21 infants and 23 children as groups. The two variables (latency to the end of secondary nystagmus and the peak (maximum) slow component velocity during the secondary nystagmus) which together correctly classified 89% of the subjects into their age groups came from the first two factors identified by the factor analysis.

Directional preponderance

The possibility that the occurrence of directional preponderance might vary with age was tested by computing the value

$$\left| \frac{CW - CCW}{CW + CCW} \right|$$

for each of the nystagmus parameters listed in Tables III and IV. Only eight parameters showed significant differences between the infants and the children, and seven of these differences were marginal ($p < 0.05$). However, in all but one of these parameters, the computation was greater for the infants than the older children. Since in most subjects there was only one CW and one CCW trial, these relatively few differences may represent either a greater tendency toward directional preponderance or a greater trial to trial variability (or greater lability of response) in younger subjects.

Habituation

Since the children over 2 years old received more rotations than the infants under 14 months, the possible influence of habituation in the older children was studied. For this

Slow and fast component average velocity and fast component total duration, mean unit and total displacement during the postacceleration primary nystagmus, as well as fast component average velocity, mean unit displacement and total duration during the secondary nystagmus.

Only the fast component mean unit displacement during the postacceleration primary nystagmus showed a strong significant difference between the two age groups ($p < 0.002$).

Table V The proportion of secondary to primary nystagmus (the ratio secondary nystagmus/primary nystagmus)

	Correlation with age (or log ₁₀ age) ¹ <i>r</i> ²	Mean \pm S.D.	
		11 infants ³	23 children ⁴
total number of beats	-0.35*	1.25 \pm 0.43	1.12 \pm 0.46
slow component			
total displacement	-0.16	0.52 \pm 0.20	0.52 \pm 0.27
peak (maximum) total displacement	0.17	0.65 \pm 0.18	0.86 \pm 0.39*
total duration	-0.05	1.72 \pm 0.63	2.05 \pm 0.89
average velocity	-0.37* (-0.51)*	0.31 \pm 0.07	0.24 \pm 0.05*
peak (maximum velocity)	-0.55 (-0.65)*	0.42 \pm 0.12	0.25 \pm 0.07*
fast component			
total displacement	-0.11	0.39 \pm 0.22	0.62 \pm 0.28
total duration	-0.24	0.88 \pm 0.31	0.87 \pm 0.34
average velocity	0.20	0.67 \pm 0.11	0.72 \pm 0.14

¹The linear correlation coefficient was calculated after log transformation of age in those cases where personal data suggested an exponential relationship between the nystagmus parameter and age.

²The probability that *r* is significantly different from zero (two-sided test) is: <0.05 <0.01 <0.001

³Under 14 months old.

⁴Over 2 years old.

⁵The probability that the differences between the means of the infants and those of the children are significant, using a sample *t*-test with separate variances and an approximate degrees of freedom solution (two-sided test) is: <0.05 <0.01 <0.001

When, during development, do vestibular responsiveness and vestibular adaptation appear and mature? The vestibular system is both anatomically complete and functionally responsive at or before birth. The endolymphatic and bony labyrinths (Dayal et al. 1973) and the number of myelinated vestibular nerve fibers (Bergström 1973) and vestibular hair cells (Rosenball 1972) are mature at birth. Newborn infants respond to acceleration: the eyes deviate in the expected direction of the slow component (Tibbling, 1969) although the fast component, with its probable pontine origin (Cohen, 1972) may not occur.

Green (1963, 1965) studied postrotatory nystagmus durations and thresholds in two infants using Frenzel glasses. His impression of complete development of inhibition by 3 months of age may have been due to the suppressive effect of light, even in the absence of fixation (Ornitz et al. 1974; Levy et al. 1977) rather than to maturation of a central regulatory mechanism. The data in the present report and those of Tibbling (1969) both collected in absolute darkness demonstrate a continuing

decrease of mean unit displacement and velocity of both the slow and fast components of the primary nystagmus up to at least 7 years of age, suggesting the continuous development of a modifying influence throughout early childhood. In addition our data show similar decrements of the secondary nystagmus.

It should be noted, however, that measures of the time course of the nystagmus response (latencies and durations) and also the slow component velocity of the secondary nystagmus tend to change exponentially with age with the greatest changes prior to 30 months (see e.g., Fig. 8). Thus there may be two maturational sequences: one involving primarily the nystagmus displacement, and the mean velocity of the primary nystagmus develops gradually (linearly with respect to age) throughout early childhood; the other involving timing parameters, and also the slow component velocity of the secondary nystagmus tends to mature more rapidly during the first 30 months of life. We suggest the possibility that the first sequence involves the maturation of vestibular responsiveness while the second

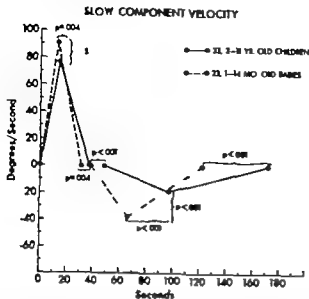

Fig 7 Comparison of slow component velocity in children and babies. The graphed values are group averages. Negative values indicate the secondary nystagmus. The probabilities (p) indicate the significance of the differences between the magnitudes and latencies in the two age groups.

their peak values and terminate earlier in the infant than in the older child. Finally, although the slow component velocity during the secondary nystagmus is much slower than during the primary nystagmus at all ages, the secondary/primary nystagmus ratio is significantly greater in early infancy. This means that in infancy, as compared with later childhood, the vigor of the secondary nystagmus is disproportionately greater than the primary nystagmus. These results will be discussed in relation to the maturation both of vestibular responsiveness and of vestibular adaptation.

For the purposes of this discussion, vestibular responsiveness will refer to the primary response of the vestibular system to stimulation. This is the response which is characterized by the simple second order torsion pendulum model (Van Egmond et al., 1949) and is indexed by the slow component velocity of the primary nystagmus in response to brief accelerations. Vestibular adaptation (the regulation or limitation of vestibular responsiveness) refers to the short term (several to many seconds) changes in response to a continuing stimulus. The peaking of the slow component

LATENCY OF SECONDARY NYSTAGMUS

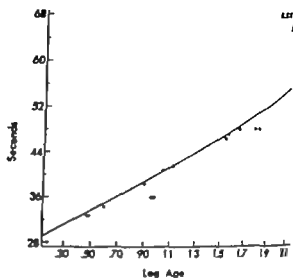

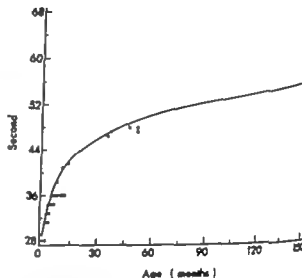

Fig 8 Latency to onset of secondary nystagmus plotted both as a function of log age and as a function of age (same data in both graphs)

unit displacement and velocity prior to termination of acceleration, particularly in the infants (Table IV), suggests that in the immature human at least, vestibular adaptation to a continuing stimulus is occurring during the primary nystagmus. Adequate characterization of this adaptation requires supplementation of the torsion pendulum equation with an appropriate adaptation term (Young & Oman, 1969; Malcolm & Jones, 1970). This adaptation term also accounts for the secondary nystagmus, which can therefore be used to index this aspect of the vestibular response.

secondary nystagmus relative to primary nystagmus implies greater vestibular adaptation. Our results therefore suggest that adaptation is greatest in early infancy and that maturation involves a progressive reduction of this neurophysiologic function during the childhood years. What is a possible function of more vigorous vestibular adaptation during early infancy? We might speculate that strong adaptation is protective when the infant is preambulatory and subject to passive motion and therefore no unpredictable stimulation of its vestibular apparatus.

Perusal of Table III reveals that during the secondary nystagmus, the fast component total displacement is considerably greater than the slow component total displacement. This result is consistent with the work of Honrubia et al. (1977) who found that the average position of the eye is biased toward the side of the orbit determined by the direction of the fast component. For the children the eyes appear to have moved on the average 118 degrees further in the direction of the fast than the slow component. Individual children may have considerably larger displacements. Since this is anatomically impossible we examined all recorded eye movements for one subject. Fig. 9 plots for this subject, all ocular displacements. It can be seen that those segments of the record which we had coded as apparent absence of ocular activity actually represent slow deviations in the direction of the slow components of nystagmus—deviations which when summed with those of the slow components, nullify the apparent discrepancy between the fast and slow component displacement (Fig. 9 inset). These very slow deviations were not followed by a fast component, thus they did not fit our definition of nystagmus. i.e. a slow deviation followed by a fast deviation in the opposite direction. In a subsequent report (in preparation) we will provide more extensive data on this finding and its possible relation to maturation.

Malcolm & Jones (1970) find no discontinuity (no period without nystagmus) between the

end of primary nystagmus and the beginning of secondary nystagmus in their adult data. They treat this finding as evidence against the existence of a threshold for cupula deviation. Our data, however show (Table IV) such a discontinuity and the elapsed time free of nystagmus increases significantly with increasing age. Further research will be required to determine whether magnitude of acceleration or other factors can account for these differences.

ACKNOWLEDGEMENTS

This investigation was supported by the William T. Grant Foundation, NICHD Grant HD-05644, and NIMH Grant MH 26798.

The statistical consultation of Dr Donald Outlier is gratefully acknowledged. Skilled technical assistance was provided by Mrs Amy Mo, Miss Laurie Manciel, and Mrs Susan Olson.

ZUSAMMENFASSUNG

Die Amplituden, Dauer und Geschwindigkeiten der langsamen und schnellen Komponenten des durch eine konstante Winkelbeschleunigung induzierten primären und sekundären Nystagmus wurden in 46 Kindern im Alter von 1 Monat bis 11 Jahre gemessen. Die Befunde weisen bedeutende Unterschiede der Nystagmusparameter im Verhältnis zum Reifegrad der Kinder auf. Das Kleinkind zeigte größere Amplituden und Geschwindigkeiten während des primären und auch des sekundären Nystagmus als das ältere Kind. Die Parameter des primären sowie auch des sekundären Nystagmus erreichten ihren höchsten Wert früher beim Kleinkind als bei älteren Kindern und erreichten auch früher. Obwohl die Geschwindigkeit der langsamen Komponente während des sekundären Nystagmus bei allen Altersgruppen bei langsamer was als während des primären Nystagmus, was das Verhältnis sekundärer/primärer Nystagmusgeschwindigkeiten bedeutend größer im Säuglingsalter. Daher war die Stärke des primären Nystagmus unerkennbar größer als die des sekundären Nystagmus, beim Kleinkind im Vergleich zu späterem Kindesalter. Die Befunde sind in Bezug auf die Entwicklung der vestibulären Erregbarkeit sowie der vestibulären Anpassung besprochen.

REFERENCES

- Bergstrom, B. 1975 Morphology of the vestibular nerve II. The number of myelinated vestibular nerve fibers in man at various ages. *Acta Otolaryngol* (Stockh) 76 173-175.

A fact possibly explained by the finding of Law et al. (1977) that the duration of the fast component depends, in part, on the velocity of the slow component.

SECONDARY NYSTAGMUS

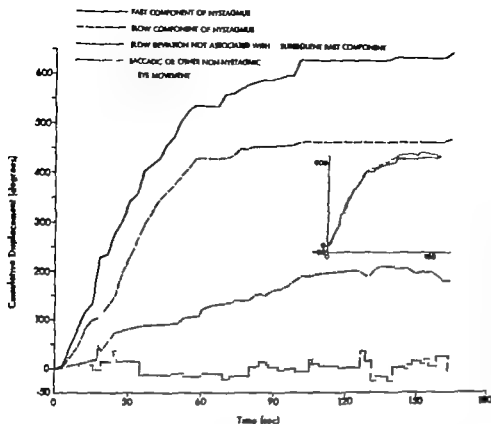

Fig 9 Cumulative ocular displacement during secondary nystagmus from a single trial from one subject. The inset compares the fast component displacements (—) with the sum (---) of the slow component displacements and the displacements due to slow deviation not associated with subsequent fast components.

sequence involves the more rapid maturation of vestibular adaptation.

Fig 7 illustrates the influence of maturation on the slow component velocity of the secondary nystagmus. The immature response is not only more vigorous but begins peaks and terminates earlier with increasing maturation; there is a temporal extension coupled with a decreased vigor of the response.

Although the genesis of the secondary nystagmus is not completely understood, it clearly occurs when there is no longer an external stimulus to the vestibular end-organ. Therefore, the secondary nystagmus must be generated by an internal stimulus or by a memory of the preceding stimulation. Since there is in the adult a quantitative relationship between slow component velocities during the secondary and the primary nystagmus (Malcolm & Jones 1970), our finding that the secondary nystagmus/primary nystagmus ratio decreases with age suggests an excessive (or inadequately inhibited) internal stimulus in the younger infants.

The secondary nystagmus has been attributed to an adaptive process which is superimposed on the primary vestibular response to acceleration (Young & Oman 1969; Malcolm & Jones 1970). Malcolm & Jones (1970) have described this adaptive process in terms of a shifting reference level which constantly changes so as to minimize the difference between the distortion of the cupula induced by the acceleration and the reference level itself. The time course of the nystagmus (measured as change in slow component velocity) and the appearance of the secondary nystagmus in response to a prolonged acceleration of sufficient magnitude can be thought of as determined by the modification of the response of the cupula by this adaptive influence. The shape of the curve of the hypothesized reference level (the adaptive influence) with respect to time (Malcolm & Jones 1970) is such that a greater magnitude of the reference level results in a smaller primary nystagmus and a larger secondary nystagmus. Thus, greater slow component velocity during

PERENNIAL ATOPIC RHINITIS AS AN EARLY STAGE OF BRONCHIAL ASTHMA

Ryszard Gniazdowski

From the Internal and Allergic Disease Clinic of the Medical Academy in Gdańsk (Bydgoszcz Branch) and Otolaryngological Section of the District Allergological Outpatient Department Bydgoszcz, Poland

(Received August 8, 1978)

Abstract Etiologic factors and incidence of bronchial hyperreactivity as stigmas of bronchial asthma were studied in 237 patients suffering from perennial atopic rhinitis. All patients underwent detailed laryngologic and allergologic examinations and pulmonary function tests at rest, after exercise and after histamine inhalation. Most often the patients were sensitized to house dust, animal epidermis and fur, environmental dusts, poultry dander or fungal allergens. Bronchial hyperreactivity typical of bronchial asthma, was observed in 48.52% of patients. Results were analysed statistically. It was concluded that early institution of causal therapy can cure the symptoms of rhinitis and prevent evolution of the disease into atopic bronchial asthma in patients already suffering from bronchial hyperreactivity.

Perennial atopic rhinitis and allergic bronchial asthma, regarded as two different disease entities, are of interest to various medical specialties, e.g. otolaryngology and internal medicine. According to a number of authors, the two diseases coexist in 17.49% to 85.30% of cases in different populations (Blair 1974, Bystrzanowska et al. 1976, Dawson et al. 1969, Koivikko 1974, Martynowski & Gniazdowski 1976, Ōzkanoglu, 1967, Pearson, 1973, Romański & Jonak 1969, Strömme 1966).

The majority of authors believe that symptoms of nasal allergy precede bronchial asthma (Gay 1946, Hansen, 1957, Kogan 1951, Sienkiewicz 1963). In Trofimchenko's material (1975) symptoms of nasal allergy preceded bronchial asthma in 54.4% of cases, appeared simultaneously with bronchial asthma in 36.9%, whereas bronchial asthma appeared

first in only 8.7% of cases. In Sienkiewicz's material the respective proportions were 64.18%, 22.39% and 13.43% and in our own patients 80.56%, 15.28% and 4.18%. The mean duration of the interval between appearance of perennial atopic rhinitis and onset of bronchial asthma in our patients was about 12 years.

According to Herxheimer (1975) bronchial asthma in the course of perennial atopic rhinitis is so frequent that every case of rhinitis should be regarded as a serious warning of the possibility of bronchial asthma. Other authors regard rhinitis as a preasthmatic state (Romański 1976, Trofimchenko 1975). Halpern (1968) and Romański (1976) believe that perennial atopic rhinitis and atopic bronchial asthma are actually symptoms of the same disease developing at two different levels of the respiratory system.

This raises the questions whether clinical coincidence of these two diseases has a common cause and whether predisposition to bronchial asthma can be predicted in patients suffering from perennial atopic rhinitis.

The tendency to react with bronchospasm to various environmental stimuli is a well-known symptom common to all bronchial asthma patients. Romański (1976) regards this symptom as a stigma of asthmatic disease. Although the pathogenesis of bronchial asthma is not the same in all cases of this disease

- Cohen B 1972 Origin of quick phases of nystagmus. In *Basic Aspects of Central Vestibular Mechanisms* (ed A. Brodal & O. Pompeiano) Elsevier Publishing Co. Amsterdam/London/New York. *Progress in Brain Research* 37: 1-649.
- Dayal V S, Farkashidy J & Kokshanian, A 1973 Embryology of the ear. *Can J Otolaryngol* 2: 136-142.
- Eviatar L, Eviatar A & Naray I 1974 Maturation and neurovestibular responses in infants. *Develop Med Child Neurol* 16: 433-446.
- Groen J J 1963 Postnatal changes in vestibular reactions. *Acta Otolaryngol (Stockh)* 56: 390-396.
- 1965 Central regulation of the vestibular system. *Acta Otolaryngol (Stockh)* 59: 211-216.
- Hornubek, V, Baloh R W, Lau C G & Süls A W 1977 The patterns of eye movements during physiologic vestibular nystagmus in man. *Trans Am Acad Ophthalmol Otolaryngol* 84: 339-347.
- Kantner R M, Clark, D L, Allen L C & Chase M F 1976 Effects of vestibular stimulation on nystagmus response and motor performance in the developmentally delayed infant. *Physical Therapy* 56: 414-421.
- Lau C G, Hornubek, V & Baloh R W The pattern of eye movement trajectories during physiological nystagmus in humans. Bárány Society Meeting, London, 1977 (in press).
- Levy D L, Proctor L R & Holzman P S 1977 Visual interference on vestibular response. *Arch Otolaryngol* 103: 287-291.
- Malcolm R & Jones G M 1970. A quantitative study of vestibular adaptation in humans. *Acta Otolaryngol (Stockh)* 70: 126-133.
- Ornitz, E M, Brown M H, Mason, A & Putnam, N J 1974 The effect of visual input on postrotatory nystagmus in normal children. *Acta Otolaryngol (Stockh)* 77: 418-425.
- Rosenhall U 1972. Vestibular macular strapping in man. *Ann Otol Rhinol Laryngol* 81: 339-351.
- Steinberg M. & Rendle-Short J 1977 Vestibular function in young children with minor neurologic impairment. *Develop Med Child Neurol* 19: 639-651.
- Tibbling L. 1969 The rotatory nystagmus response in children. *Acta Otolaryngol (Stockh)* 68: 459-467.
- Van der Laan, F L & Oosterveld W J 1974 Age and vestibular function. *Aerospace Medicine* 45: 548-54.
- Van Egmond A. A. J, Groen, J J & Jongkees, L. B. J 1949 The mechanics of the semicircular canal. *Physiol* 110: 1-17.
- Wendt, G R. 1951 Vestibular function. In *Handbook of Experimental Psychology* (ed S. S. Stevens), 1: 1191-1223. Wiley, New York.
- Young L. R. & Oman, C. M 1969 Model for vestibular adaptation to horizontal rotation. *Aerospace Medicine* 40: 1076-1080.

Edward M. Ornitz, M.D.
Dept of Psychiatry
760 Westwood Plaza
Los Angeles
CA 90024 USA

Table I Tests with mixtures of inhalatory allergens

No of allergen mixture	Name of allergen mixture	Number of allergens in mixture (-84)	Patients with strongly positive skin reactions (+++—++++)				Total	% of examined patients (N=137)
			Women	% women	Men	% men		
1	Common household dust	1	96	66.67	59	63.44	155	83.40
2	Feather from feather bed	1	38	26.39	15	16.13	53	22.36
3	Animal dander	7	40	27.78	18	19.35	58	24.47
4	Dander from domestic birds	3	13	9.03	9	9.68	22	9.28
5	Trees I	1	—	—	—	—	—	—
6	Trees	9	7	4.86	2	2.15	9	3.80
7	Trees 3	6	3	2.08	—	—	3	1.27
8	Scrubs	3	1	0.69	4	4.30	5	2.11
9/10	Grasses	16	12	8.33	11	11.83	23	9.70
11	Weeds	7	9	6.25	4	4.30	13	5.48
12	Environmental dust I	3	17	11.81	11	11.83	28	11.81
13	Environmental dust II	8	5	3.47	4	4.30	9	3.79
14	Moulds 1	8	6	4.17	—	—	6	2.55
15	Moulds 2	7	6	4.17	3	3.23	9	3.80
16	Moulds 3	4	5	3.47	5	5.38	10	4.22

stages of the disease have been described. paroxysmal catarrhal vasodilative chronic edema, hyperplastic and polypomatous (Gniazdowski 1977; Luchaczew & Goldman, 1967).

Mathematical analysis of the data showed significant correlation between age and duration of illness of the subjects and clinical stage of the disease.

Of 38 patients (16.04%) who were under treatment for recurrent purulent sinusitis, 15 (39.47%) were operated on.

2 Allergologic Studies

Test results with a panel of inhalatory allergens are set out in Table I.

The allergens encountered most often were house dust (pos. 1) animal dander (pos. 3) and feathers (pos. 2). Sensitization to environmental dust (pos. 12) poultry dander (pos. 4) and fungal allergens (pos. 14–16) was not uncommon. Hypersensitivity to seasonally occurring plant allergens (pos. 5–11) was associated in 33 cases (13.92%) with hypersen-

sitivity to substances constantly present in the environment.

In all cases natural or provoked nasal test confirmed true clinical hypersensitivity to the various inhalatory allergens.

Serum levels of IgE were elevated in 189 subjects (81.47%). Using the PRIST method, IgE levels between 100 and 500 units/ml of serum were demonstrated in 51 cases, between 501 and 1000 units/ml in 31 and over 1000 units/ml in 97 cases.

More or less numerous eosinophils were observed in nasal smears in all cases, depending on whether the material was obtained during or after an attack of perennial atopic rhinitis. Eosinophils were numerous in the cytologic picture of secretion at the culmination of or soon after an acute allergic attack of perennial atopic rhinitis in all cases, but present in variable numbers in material from the period between attacks. Providing multiple smears were examined eosinophilia was observed in all cases. In the peripheral blood, eosinophilia was present in 53.16% of our patients.

characteristic experimentally reproducible bronchial hyperreactivity to histamine (Kreukniel & Pijper 1973) and cholinergic substances (Chai et al 1975 Spector & Farr 1975) can be observed in all cases and in a majority of cases also to physical exercise (Anderson et al 1975 Dziedziczko 1975)

On the basis of these data, the present study was undertaken on the causal factors of perennial atopic rhinitis and incidence of bronchial hyperreactivity as a stigma of bronchial asthma in our patients

MATERIAL

From the population of patients being treated for perennial atopic rhinitis at the Otolaryngological Section of the Outpatient Department of Allergic Diseases in Bydgoszcz in the years 1973 to 1977 a group of 237 patients age 15 to 54 years (144 women 60.76% \bar{x} = 32.98 years 93 men 39.24% \bar{x} = 27.40 years) was selected. All patients had indisputable symptoms of perennial atopic rhinitis and no inter-nistically detectable disorders of the lower respiratory tract or systemic disease with a possible influence on respiratory function. In the examined patients were 45 (18.98%) pupils and students 75 (31.65%) intellectual workers 108 (45.57%) manual workers and 9 (3.80%) farmers. A history of contact at work with physical or chemical irritants of the respiratory tract was elicited in 66 patients (27.85%).

The control group for the spirographic studies in perennial atopic rhinitis consisted of patients examined at our Clinic (Dziedziczko 1976) suffering from atopic bronchial asthma (106 patients) or entirely healthy (128 subjects)

METHODS

Clinical study in all cases included

1) Subjective objective otolaryngologic and internistic roentgenologic and laboratory studies

2) Allergologic studies (a) intradermal skin tests with allergens produced by SEVAC Co

(Czechoslovakia) (b) provocation tests; (c) serum IgE level by the RIST method in 14 and by the PRIST method in 218 patients; (d) eosinophilia in nasal smears and in peripheral blood

3) Spirometric studies at rest: vital capacity (VC) one second forced expiratory volume (FEV₁) expiratory total time (ETT) spirographic index (SI) of Dubois de Montreuil (Medicor expirograph) and after exercise: PWC₁₇₀ type (Monark bicycle ergometer) and inhalation of histamine in rising doses (ultrasonic nebulizer TUR USI 31) by the method described by Dziedziczko (1976). The spirographic parameters were calculated as percentage decrease. A decrease of the value of FEV₁ by more than 10% was considered significant. Bronchial hyperreactivity was scored as follows: extremely high (+++) very high (++) and high (+)

Results were analyzed statistically using the chi square test (Gniazdowski 1977)

RESULTS

1 Physical Examination

In the group of patients with perennial atopic rhinitis the course of the disease was mild in 74 (31.22%) moderately severe in 146 (46.42%) and severe in 53 (22.36%) patients. A family history of allergic disease was elicited from 163 patients (66.78%) including 143 (43.04%) in whom several family members suffered from allergic disease. Allergic disease of other organs or systems preceding or coincident with symptoms of perennial atopic rhinitis was observed in 100 patients (42.20%): urticaria in 74 (31.22%) Quincke's edema 25 (10.55%) drug allergy in 14 (5.91%) alimentary allergy in 9 (3.80%).

Besides local symptoms of perennial atopic rhinitis numerous general symptoms are known. Clinical course of the illness state of the nasal mucous membrane and roentgenographic picture of the paranasal sinuses conform to a pattern on the basis of which 5

	% of examined patients (N=237)
3	60.76
0	39.24
0	100.0

family history of allergy in only one member and 5 in several members (Table V).

No patient with a mild course of perennial atopic rhinitis showed an increase in bronchial hyperreactivity after exercise. Of patients with moderately severe course 8 had positive exercise test results and of those with a severe course 4 patients (Table VI).

The results of the exercise tests in various stages of perennial atopic rhinitis were positively correlated with the stage of advancement of the disease. Five of 12 patients in the polypomatous stage had positive exercise tests.

Results of exercise tests in different professional groups showed bronchial hyperreactivity in 1 farm worker, 7 intellectual workers, 2 pupils and students and 2 manual workers.

Of 66 patients (27.85%) exposed to irritant substances at their place of work, 3 (4.55%) had positive exercise test results showing bronchial hyperreactivity.

(b) Inhalatory histamine provocation tests

Inhalation of histamine in a dose of 0.125 mg/ml for 3 min induced bronchospasm in 57 patients (24.05%) (very high bronchial hyperreactivity: ++), and after inhalation of 0.25 mg/ml in 46 patients (19.41%) (high bron-

chial hyperreactivity: +) (Table II). Bronchospasm after histamine was observed most often in patients over 30 years of age (Table III) and more often in women than in men.

High (+) and very high (++) bronchial hyperreactivity were most frequent in patients in whom the first clinical symptoms of allergic rhinitis appeared between the ages of 10 and 19 years (Table IV).

Fourteen (18.97%) of 74 (31.22%) patients without a history of hereditary allergy showed high (+) and very high (++) bronchial hyperreactivity including 8 women (5.5%) and 6 men (6.45%). Of 163 patients (68.78%) with family histories of hereditary allergy, 89 (54.60%) showed bronchial hyperreactivity: 62 women (43.05%) and 27 men (29.03%) (Table V).

In our population, high (+) and very high (++) hyperreactivity were most frequent in patients with moderately severe clinical course of illness (Table VI).

The results of histamine provocation in different stages of perennial atopic rhinitis in patients with very high (++) bronchial hyperreactivity showed significant positive correlation between the stage of advancement of the disease and numbers of patients in the groups (in the hyperplastic stage 50.88%). In patients with high (+) bronchial reactivity, correlation of this degree was not observed.

The test of provocation by inhalation of histamine was positive in 22 (48.89%) of pupils and students, 26 (34.66%) intellectual workers, 52 (48.15%) manual workers and 3 (33.33%) farmers.

In 66 patients exposed to respiratory irritant substances during work, positive histamine tests were obtained in 31 (46.97%) including 21 women (31.82%) and 10 men (15.15%).

(c) Spirographic results in control groups

The Laboratory of Pathophysiology of the Respiratory and Circulatory Systems, Internal and Allergic Diseases Clinic, Medical Academy in Gdańsk (Bydgoszcz Branch) performed the

Table II *Bronchial reactivity in the examined patients*

		Number of patients								
		without bronchial hyperreactivity (n=122)		with bronchial hyperreactivity TH (total hyperreactivity)=155						
No	Sex	(-)	% n	+ n=46	% n	++ n=57	% n	+++ n=12	% n	Total (TH 115)
1	Females	66	54.10	31	67.39	40	70.18	7	58.33	78
	% women	45.83		21.53		27.78		4.86		54.17
2	Males	56	45.90	15	32.61	17	29.82	5	41.67	37
	% men	60.21		16.13		18.28		5.38		39.79
Total		122	100.0	46	100.0	57	100.0	12	100.0	115
% of examined patients (N=237)		51.48		19.41		24.05		5.06		48.52

3 Spirographic Studies

Spirographic studies showed bronchospasm typical of bronchial asthma in 115 patients i.e. 48.52% of the study population

(a) Exercise tests

Extreme (+++) bronchial hyperreactivity was observed in 12 cases (5.06%) namely in 7 women (4.86%) and 5 men (5.38%) (Table II). Only one of the 12 patients was in the

age group under 30 years and 4 in the group under 40 years (Table III). Clinical symptoms of perennial atopic rhinitis in 6 patients of the group appeared before the age of 15 months, between the ages of 20 and 30 and only one above 45 years (Table IV).

In the group of patients without a history of hereditary allergic diseases a positive finding in the exercise tests was obtained in 6 men. Of the remaining 11 patients 6 had

Table III *Age of the examined patients and bronchial reactivity*

		Number of patients										% of examined patients (N=237)	
No	Age group (-)	without bron- chial hyper- reactivity (n=122)		with bronchial hyperreactivity TH (total hyperreactivity)=155						Total (TH=115)	% TH		All pa- tients
		% n		+ n=46	% n	++ n=57	% n	+++ n=12	% n				
1	15-19	38	31.14	3	6.52	2	3.51	-	-	5	4.35	43	18.14
2	20-24	28	22.95	4	8.70	5	8.77	-	-	9	7.83	37	15.61
3	25-29	22	22.95	10	21.74	5	8.77	1	8.33	16	13.91	44	18.56
4	30-34	1	9.84	7	15.22	7	12.28	1	8.33	15	13.04	27	11.39
5	35-39	5	4.10	8	17.39	9	15.79	2	16.67	19	16.52	24	10.13
5	40-44	4	3.28	6	13.04	12	1.05		16.67	20	17.40	24	10.13
6	45-49	3	2.46	5	10.87	9	15.79	3	25.00	17	14.78	20	8.44
8	50-54	4	3.28	3	6.52	8	15.04	3	25.00	14	12.17	18	7.60
Total		122	100.0	46	100.0	57	100.0	12	100.0	115	100.0	237	100.0
% of examined patients (N=237)		51.48		19.41		24.05		5.06		48.52		100.0	

patients	% of examined patients (N=37)
306	
675	
1350	
1899	
156	
1266	
970	
928	
591	
16	
0.84	
100.0	

DISCUSSION

1 With the passing years the clinical picture of perennial atopic rhinitis is changing. As a result of evolution of the disease the mucous membrane of the nose and paranasal sinuses which at first was only swollen (vasodilatation) and edematous becomes hypertrophic and develops irreversible anatomic proliferative and polypomatous changes. This situation is probably due to changing pathomechanism of perennial atopic rhinitis in the course of evolution of the disease. The symptoms of disease at first are caused exclusively by an allergic reaction of the immediate type in response to contact with exogenous allergens but may become more acute under the influence of non-immunologic complications (e.g. disorders of innervation of blood vessels or development of a different type of allergy e.g. bacterial) (Bram et al. 1974 Gniardowski 1978 Taylor 1973 Taylor & Shrivalkar 1971). These complex reactions lead to chronic hyperplastic-hypertrophic (suppurative polypous) rhinopansinusitis (Hansel 1977) and

may be the main cause of evolution in the course of perennial atopic rhinitis and the differences between the clinical stages of the disease described above.

We believe that in the evaluation of perennial atopic rhinitis a thorough examination of the state of the paranasal sinuses is of paramount importance and that the application of strict criteria of advancement of the disease can give a better understanding of the phenomena observed and can be helpful in planning therapy.

2 In the clinical material of the present study it is evident that, as a rule perennial atopic rhinitis developed in predisposed individuals with a hereditary predisposition to atopy, high levels of total IgE in the blood serum, symptoms of coexisting allergy in other organs and eosinophilia in nasal smears and peripheral blood. Symptoms of perennial atopic rhinitis are initially induced by hypersensitivity to inhaled exogenous allergens especially to the following substances: house dust, animal danders, feathers, environmental and poultry dusts and fungi besides sensitization to the allergenic plant pollens. Patients with perennial atopic rhinitis in the Bydgoszcz region are hypersensitive to the same allergens as patients from other parts of Poland (Bystrzanowska et al. 1973 Chyrek, Borowska et al. 1970). Evidently these allergens have a decidedly cosmopolitan character and sensitize atopic individuals throughout the world regardless of geographic or climatic zone (Romański & Jonak 1969). Hypersensitivity to inhaled allergens often induces attacks of bronchial asthma, the atopic form of which throughout the world is due to the same allergens mentioned above (Romański, 1976). Atopic bronchial asthma is also dependent on systemic factors identical with those in patients with perennial atopic rhinitis.

3 In the light of current knowledge every thing seems to point to bronchial hyperactivity as a factor predisposing to bronchial asthma in some subjects. This characteristic stigma of bronchial asthma may be either congenital or acquired. At present inhalation

Table IV Age of the examined patients at onset of the first symptoms of perennial rhinitis versus bronchial reactivity

		Number of patients							
		without bronchial hyperreactivity (n=122)		with bronchial hyperreactivity TH (total hyperreactivity)=115					
No	Age group (-)	%		+	%	++	%	+++	%
		n		n=46	n	n=57		n=12	
1	0-4	2	1.64	1	2.17	8	14.04	1	8.33
2	5-9	7	5.74	4	8.70		3.51	3	25.0
3	10-14	15	12.29	5	10.87	10	17.54		16.67
4	15-19	23	18.86	12	26.09	10	17.54	-	22
5	20-24	25	20.49	4	8.70	4	7.02	4	33.34
6	25-29	19	15.57	7	15.22	3	5.26	1	8.33
7	30-34	14	11.47	4	8.70	5	8.77	-	9
8	35-39	6	4.92	5	10.87	11	19.30	-	16
9	40-44	8	6.56		4.34	4	7.02	-	6
10	45-49	2	1.64	1	2.17	-	-	1	8.33
11	50-54	1	0.82	1	2.17	-	-	-	-
Total		122	100.0	46	100.0	57	100.0	12	100.0
% of examined patients (N=237)		51.48		19.41		4.05		5.06	48.52

tests of sensitivity of bronchi to physical exercise (Dziedziczko 1976). Bronchospasm was observed in all cases of bronchial asthma and 6.5% of healthy non-atopic subjects, sportsmen in whom repeated specialist medical examinations showed no abnormalities of atopy.

Table V Heredity and bronchial reactivity in the patients population with perennial rhinitis

		Number of patients							
		without hereditary encumbrance (n=74)		with hereditary encumbrance TH (total hyperreactivity)=163					
No	Bronchial reactivity degree	%		In one member of the family (n=62)	%	In many members of the family (n=101)	%	Total (TH=163)	%
				n		n		TH	All patients
1	(-)	59	79.73	26	41.91	37	36.63	63	38.65
2	+	7	9.46	13	20.97	6	5.74	39	23.93
3	++	7	9.46	17	27.42	33	32.68	50	30.67
4	+++	1	1.35	6	9.68	5	4.95	11	6.75
Total		74	100.0	62	100.0	101	100.0	163	100.0
Patients with bronchial hyperreactivity (% n)		15	20.27	36	58.06	64	63.37	100	61.35
								115	48.57

pa- ti	% of examined patients (N = 37)
	31.22
	46.42
	22.36
	100.00

clearly show that although bronchial hyperreactivity may sometimes be detected in apparently healthy subjects it is usually associated with a congenital predisposition to allergic diseases i.e. atopy.

Our observations on the incidence of bronchial hyperreactivity in patients with perennial atopic rhinitis agree with the results of other investigators who used different study methods and criteria, using acetylcholine (Ionescu 1973; Mohr et al. 1967), metacholine (Grossman & Putnam, 1975) as well as histamine (Goldman & Owczarenko 1970) yet obtained the same results as we did.

From the practical point of view it is of importance to know the extent to which bronchial hyperreactivity present in patients with perennial atopic rhinitis can induce the physician to take measures aimed at sparing these patients from the occurrence of atopic bronchial asthma.

This information is of clinical importance because (a) it reminds otolaryngologists that perennial atopic rhinitis is a systemic symptom of atopic diathesis (b) it calls attention to the fact that since the same allergens are responsible for symptoms of allergic rhinitis and bronchial asthma, appropriate measures such as removal of allergens from the patient's surroundings or early specific desensitizing therapy can effectively control the symptoms

of perennial atopic rhinitis and prevent evolution of the disease. Moreover the allergic reaction in the bronchi can be prevented. In addition atopic subjects especially patients with concomitant bronchial hyperreactivity can be advised to choose as far as possible work at which they will be spared contact with common allergens and non-specific irritants of the respiratory system.

On the basis of these findings, perennial atopic rhinitis deserves a new look. Although it is an ubiquitous disease in everyday otolaryngologic practice sight is often lost of the fact that perennial atopic rhinitis is very often the first alarm signal warning against the possibility of developing bronchial asthma, a much more serious disease with unquestioned social impact.

CONCLUSIONS

The following general conclusions may be formulated.

(1) Perennial atopic rhinitis and atopic bronchial asthma are two manifestations of atopic disease caused by the same allergens particularly house dust, animal danders (feathers and some environmental dusts besides dusts from poultry and fungi).

(2) The course of perennial atopic rhinitis may be divided into the following consecutive stages: paroxysmal catarrhal vasodilative chronic edema, hyperplastic and polypous. The disease progresses in untreated patients.

(3) In one-half of cases perennial atopic rhinitis can be diagnosed objectively on the basis of exercise tests and the histamine test in bronchial hyperreactivity. The patients are prone to develop bronchial asthma.

Mathematical analysis of the spirographic data shows statistically significant correlation between bronchial hyperreactivity and stage of nasal catarrh, age of patient and heredity.

(4) Appropriate early causal treatment (elimination of the allergen or specific desensitization) in patients with perennial atopic rhinitis cause speedy regression of symptoms.

Table VI The clinical course of the disease and bronchial reactivity

No	Clinical course	Number of patients without bronchial hyperreactivity (n=122)		with bronchial hyperreactivity TH (total hyperreactivity)=115						Total (TH 115)	%
		(-)	% n	+ n=46	% n	++ n=57	% n	+++ n=12	% n		
1	Mild	48	39.45	15	32.61	11	19.30	-	-	26	
2	Moderately severe	51	41.80	21	45.65	30	52.63	8	66.67	59	
3	Severe	23	18.86	10	21.74	16	28.07	4	33.33	30	
All patients											
% of examined patients		1.2	100.0	46	100.0	57	100.0	12	100.0	115	
(N=137)		51.48		19.41		24.05		5.06		48.52	

tests with histamine or acetylcholine and exercise tests enable us to detect the state of bronchial hyperreactivity in bronchial asthma patients in the period between attacks in subjects without clinical symptoms of the disease in a state of asthma readiness or preasthmatic state.

Our observations on the exercise and histamine tests in perennial atopic rhinitis patients are highly interesting. A total of 115 patients (48.52% of the population studied) had symptoms of bronchial hyperreactivity identical with those in bronchial asthma patients (Tables II-VI). Mathematical analysis of our data showed statistically significant correlation between bronchial hyperreactivity and age of patients (Table III), heredity (Table V) and stage of advancement of the disease. Bronchial hyperreactivity was not significantly correlated with sex, age at onset of first clinical symptoms of the disease or intensity of symptoms (Tables IV and VI) or type of work and exposure to respiratory tract irritants during work.

Everyday clinical observations show that in higher age groups and after many years' duration of perennial atopic rhinitis the disease evolves in most patients. It may be concluded that the longer duration of perennial atopic rhinitis and the greater changes in the mucous membrane of the nose and paranasal sinuses

the greater the degree of bronchial hyperreactivity.

In our material bronchial hyperreactivity type of occupation and exposure to respiratory irritants during work were not correlated contrast to our previous results (Dziedziec et al. 1977) of a study on the workers of chemical plant in Bydgoszcz where constant contact with respiratory irritants eliminates workers with bronchial hyperreactivity (rate of absence from work) who soon left for a different job. An unfavorable ambient microclimate at work can influence evolution of the disease.

Another interesting observation was made when studying bronchial hyperreactivity in the exercise and histamine tests in patients with rhinitis vasomotorica nonallergica: 22.2% positive results and in adults with fever in 58% (Dziedziec & Gniewowski 1977a) in pupils and students with hay fever in 55% (Dziedziec & Gniewowski 1975) and in subglottic laryngitis in 64.6% (Gniewowski & Dziedziec 1977) in atopic patients with nasal polyps in 53.3% and in non-atopic patients with nasal polyps in 52% (Romański et al. 1978). Moreover bronchial hyperreactivity was observed in 6.51% healthy non-atopic subjects and in 8.37% healthy subjects with a history of hereditary atopy (Dziedziec).

- Koppe B. B. 1951 *Diagnostyka ostrzeżona* PZWL, Warsaw
- Kovtiko, A. 1974 Childhood asthma in Finland. *Acta Allergol* 29: 30.
- Kreuker, J. & Pijsen M. M. 1973 Response to inhaled histamine and to inhaled allergens in atopic patients. *Respiration* 30: 345
- Luchaczew A. G. & Goldkorn, I. J. 1967 *Chroniczująca się alergiczna rinosin* Medicina, Moscow
- Martynowski, A. & Gniazdowski, R. 1976. Pytkowica (pollinosis) *dziś*. *Prac Pol* 51: 531
- Molner C., Jota, C. G. & Bojor H. 1967 Contribution à l'étude des relations entre la rhinite allergique et l'asthme bronchique. *Rev Roum Med Int* 4: 219
- Özkanoglu K. 1967 Pollens, mold spores and other inhalants as etiologic agents of respiratory allergy in the central part of Turkey. *J Allergy* 40: 1
- Pearson, R. S. B. 1973 Asthma in Barbados. *Clin Allergy* 3: 289
- Romański, B. 1976. *Alergologia dla internistów* PZWL, Warsaw
- Romański, B. & Jonak, J. 1969 Etude étiologique de 50 cas de coryza spasmodique éphéridique. *Moroc Med* 130: 700
- Romański, B. Gniazdowski, R., Dziedziczko A. & Maczek, M. 1978. Polipy nosa skłonność do dyschrony ostrzeżonej. *Otolaryngol* 8 Pol 37: 257
- Sichrzycki, C. 1963 Badania kliniczne nad etiologią alergicznych nieżytów nosa. *Klinika Otolaryngologiczna AM w Gdańsku* Gdańsk.
- Spector S. L. & Farr R. S. 1975 A comparison of methacholine and histamine inhalations in asthmatics. *J Allergy Clin Immunol* 56: 308
- Strömme, O. 1966. Nose and asthma. In: *Internista V Congress proceedings* Pressa Traiectina, Utrecht 4 p. 43
- Taylor G. & Shilvalkar R. R. 1971 Desodur: cromoglycate: laboratory studies and clinical trial in allergic rhinitis. *Clin Allergy* 1: 189
- Taylor M. 1973 The nasal vasomotor reaction. *Otolaryngol Clin N Am* 6: 645
- Trofimienko S. L. 1975 Atopická skupa (bytowaja) forma chronicznej alergicznej rinosin jak przedstawa. *Min Zdravooch ZSRR, Rostow na Donu*.
- Ryszard Gniazdowski, M. D.
Otolaryngological Section of the District
Allergological Outpatient Department
ul. Carol Szubkowskiej 9
Szpital Wągrów 05-094 Białogóra
Poland

of rhinitis and prevent local complications (nose and paranasal sinuses) besides effectively preventing future development of bronchial asthma in patients with bronchial hyperactivity

ZUSAMMENFASSUNG

Man hat die Proben bei 237 Kranken unternommen um die ätiologischen Faktoren und die Häufigkeit des Auftretens der Bronchialüberempfindlichkeit als „Stigma des Bronchialasthmas bei allergischem ganzjährigem Nasenkatarrh zu bestimmen. Bei allen Patienten wurden ausführliche laryngologische, allergische und spiropgraphische Untersuchungen im Ruhezustand (CV VEMS DET IS) nach einer Anstrengung (PWC_{17m}) und nach der Einatmung des Histamins durchgeführt. Daraus ergeben sich folgende Schlußfolgerungen: 1. Allergischer ganzjähriger Nasenkatarrh und allergisches Bronchialasthma gehören zu den zwei Symptomen der atopischen Krankheit. Sie ist durch dieselben Allergene wie Staub, Federn, Ober- und Tierhaut, Schimmelpilze hervorgerufen. 2. Im Krankheitsverlauf des allergischen, ganzjährigen Nasenkatarrhs sind folgende Entwicklungsstadien zu nennen: Krankheitsanfall, Katarrh, Gefäßschwellung, langwierige Schwellung, Wachstum, Polyp 3. III der Hälfte des Krankenguts mit den Fällen des Nasenkatarrhs kommt zum Vorschein Symptom Bronchialüberempfindlichkeit, was durch einfache Anstrengungsproben und Provokationsversuch der Einatmung des Histamins objektiv nachzuweisen ist. Diese Kranken sind besonders anfällig für Bronchialasthma. Die statistischen Angaben der spiropgraphischen Proben zeigen daß es statistisch eine Wechselbeziehung zwischen der Bronchialüberempfindlichkeit und dem Nasenkatarrhfortschritt, dem Krankheitsalter und der erblichen Belastung gibt. 4. Rechtzeitige Unternehmung der Ursachentherapie (die Beseitigung der Allergene, die Desensibilisierung) kann zur Zurückbildung des allergischen Katarrhs beitragen sowie auch zur Vorbeugung der nachweisbaren Veränderung im Nasenschleimhaut und Nasennebenhöhle führen. Die Therapie kann auch diese Kranken vor dem Bronchialasthma schützen, bei denen schon die Bronchialüberempfindlichkeit aufgetreten ist.

REFERENCES

- Anderson S. D., Silverman M., Konig, P. & Godfrey S. 1975. Exercise induced asthma. *Brit J Dis Child* 69: 1.
- Blair H. 1974. The incidence of asthma, hay fever and infantile eczema in an East London Group Practice of 9145 patients. *Clin Allergy* 4: 389.
- Brain, D. J., Singh K. P., Trotter C. M. & Viner A. S. 1974. Sodium cromoglycate 2 per cent solution in perennial rhinitis: a clinical and histological study. *J Laryngol Otol* 88: 1001.
- Bystrzanowska, T., Majchrzak M. & Poplawski B. 1973. Testy śródskórne u chorych na alergię nieżytu nosa. *Pol Tyg Lek* 28: 1533.
- 1976. Wyniki leczenia odczulaniem atopcznej nieżytu nosa. *Pol Tyg Lek* 31: 881.
- Chai H., Parr R. S., Froeblich, L. A., Madson, L. A., McLean J. A., Rosenthal, R. R., Steffer A. L., Spector S. L. & Townley R. G. 1975. Standardization of bronchial inhalation challenge procedure. *J Allergy Clin Immunol* 56: 323.
- Chyrek-Borowska, B., Obrzut, D. & Tyska, M. 1977. Znaczenie testów śródskórnych w diagnostyce leczenia alergicznych nieżytów nosa. *Otolaryngol* 24: 305.
- Dawson H., Horobin G., Halsey R. & Mordel, I. 1969. A survey of childhood asthma in Aberdeen. *Lancet* i: 828.
- Dziedzicko A. 1975. Dychawica oskrzelowa powojkowa. *Pol Tyg Lek* 36: 1483.
- 1976. Badania nad możliwością wczesnego rozpoznania dychawicy oskrzelowej przy użyciu próby wysiłkowych i testów farmakologicznych. *Wiśn. Filia w Bydgoszczy Bydgoszcz*.
- Dziedzicko A., Gniazdowski R. & Zmudzinski. 1977. Wartość badań spiropgraphicznych i testów praktycznych w ocenie przewidywanej tolerancji i czystości powietrza zakładu pracy. *Med Pracy* 35: 7.
- Dziedzicko A. & Gniazdowski, R. 1977a. The frequency and importance of bronchial hyperactivity in patients with allergic and non-allergic rhinitis. *Otolaryngol* (Stockh) 84: 422.
- 1977b. Badanie reaktywności oskrzeli na wysiłek histaminowy u dzieci i młodzieży w przebiegu sezonowego nieżytu nosa, jako próba ujawnienia składowych do dychawicy oskrzelowej. *Pol Tyg Lek* 32: 609.
- Gary L. N. 1946. *The diagnosis and Treatment of Childhood Asthma*. Williams & Wilkins Co. Baltimore.
- Gniazdowski R. 1977. *Przemysłowy atopowy nieżyt* jako stadium stopnia choroby astmatycznej. *Wiśn. Bydgoszcz*.
- Gniazdowski R. 1978. Wyniki leczenia imunologicznego nieżytu nosa. *Otolaryngol* 3: 771.
- Gniazdowski R. & Dziedzicko A. 1977. Ocena i znaczenie oskrzeli u dzieci z przebiegiem podostrej zapalenia oskrzeli. *Pol Tyg Lek* 32: 617.
- Goldman, I. I. & Owczarenko S. I. 1970. Ktokolwiek posiadał bronchologiczny aparat w trybie chronicznej alergicznej rinosinusopatii. *Kwart. ORL* 4: 45.
- Grossman J. & Putnam J. S. 1975. Small airway constriction in allergic rhinitis. *J Allergy Clin Immunol* 55: 49.
- Halpern, H. N. 1968. *Allergy*. PZWL, Warszawa.
- Hansel F. K. 1927. Histopathologic studies of the nose and sinuses in allergy. *J Allergy* 1: 43.
- Hansen K. 1957. *Allergie*. Thieme Stuttgart.
- Herxheimer H. 1975. *A C. Ide to Bronchial Asthma*. Academic Press London.
- Ionescu M. 1973. Rinosinuzita alergica si alergii cailei respiratorii inferioare. Valoarea testelor de provocare bronchica cu acetilcolina in depistarea astmatizantilor. *Oto-rino-laryngol* 18: 38.

Date		Dry			Before tonight like you, clearly wet and symptom.
Time		morning	afternoon	night	Defining morning afternoon and night can be rough.
Symptom	Snoring	4	1	3	Number of snoring attack if you give three answers at a time, count it as one
	Nasal secretion	3	0	3	Enter number of your blowing nose
	Nasal blockage	+	+	+	You suffocate to breathe (0) blockage causes breathing hard (++) can breathe freely but more easily (+) not easily (-)
	Difficulty sleeping	+	—	+	Not small (0) small slightly (0) small beds (+) normal (-)
	Body fat	0	—	+	Feel too hard to do work (0) not much hard to do work (++) between (0) and (++) -- (+) no hardness (-)
	Other	see		bedside	What symptoms other than nasal ones
Cause	Cause of attack	cleaning		bedside	Presumable cause of morning
	Place where attack occurred	home	office	home	Place where snoring occurred
	Other	Frequent during business by			Presumable other causes
Therapy	Snoring	2	2	2	8 sprays/day (morning, noon, evening, before sleeping) 1 spray each laterally/nostril
	Other	Nasal wash, 1 ml of antihistamine, cold remedy			Therapy given at that or at home
Other symptoms noted		teeth, nose and mouth			Other diseases connected either nasal allergy and possibly other symptoms noted as unusual

FR / Nasal allergy diary

30° and 0° from the horizontal plane. NR was recorded when the nasal airflow was 0.25 l/sec. NR at an angle of 90° was determined first and followed by at angles of 60°, 30° and 0°. A subject was kept in a new position for 1 min at each angle before NR was determined. Increase or decrease of NR was calculated at each angle in comparison with the NR of the 90° angle. Postural variations of NR were tested at the end of the first, the second and the third week.

RESULT

Normal subjects

The postural variations of NR in normal subjects are shown in Fig. 4. The mean value of NR gradually increased from that at the angle of 90° to the angle of 0°. However it was a very slight change.

Patients with allergic rhinitis

The postural variations of NR in patients with allergic rhinitis were remarkable. Fig. 5 shows

the postural variations of NR which were observed at the end of the first, the second and the third week. The improvement in postural variation of NR was induced by Beclomethasone Dipropionate therapy. However 2 out of 15 patients did not show any remarkable postural variation even though they had nasal symptoms of allergic rhinitis.

All patients showed an improvement in nasal symptoms of allergic rhinitis following Beclomethasone Dipropionate therapy though not in every patient was there always a co-

Subject	0	+	++	0
Snoring	more than 10	9-10	less than 5	0
Nasal secretion	more than 10	9-10	less than 5	0
Nasal blockage	nasal blockage very serious, breathing through mouth, could be very heavy and	nasal blockage moderate, breathing through mouth, could be very heavy and	no breathing through mouth, less nasal blockage present	0
Other symptoms	3	2	1	0

Fig. 2 Nasal symptom scoring method.

POSTURAL VARIATIONS IN NASAL RESISTANCE AND SYMPTOMATOLOGY IN ALLERGIC RHINITIS

M Hasegawa and Y Saito

From the Department of Otorhinolaryngology Tokyo Medical and Dental University Tokyo Japan

(Received November 9 1978)

Abstract Variations in nasal resistance (NR) which was induced by positional change of the head were examined in 15 normal subjects and 15 patients with allergic rhinitis. Nasal symptoms were also observed in 15 patients and nasal symptom scores were calculated. Concerning the postural variations of NR, patients with allergic rhinitis showed much more remarkable change than normal subjects. Nasal symptom scores of all patients decreased after nasal insufflation of Beclomethasone Dipropionate for 2 weeks. Coincidence between improvement in postural variations of NR and that of nasal symptom score was not always seen in each patient. However as a mean value of 15 patients postural variations of NR improved after nasal insufflation of Beclomethasone Dipropionate.

in patient with allergic rhinitis. NR was about three times higher in the horizontal recumbent position than in the sitting position.

The aim of this study was to learn whether postural variations of NR are related to the severity of the symptoms of allergic rhinitis and whether these change according to the improvement of nasal symptoms following the Beclomethasone Dipropionate therapy.

SUBJECTS AND METHODS

Nasal resistance (NR) is not always constant even in normal subjects. It is influenced by several factors: i.e. positional changes of the head, breath holding, rebreathing, hyperventilation, exercise, temperature and humidity (Seeborn & Hamilton 1958; Salzman et al 1971; Hasegawa et al 1976; Dallimore & Eccles 1977). Kayser (1895) and Heetderks (1927) reported that lying on one side caused obstruction of the lower passage of the nose. Connor et al (1957) and Hamberger (1961) reported that nasal congestion was caused by interrupted sympathetic nerve impulses. Malm (1973) demonstrated that stimulation of sympathetic nerve fibers caused the decrease of venous blood flow and increase of nasal patency in the nose.

Concerning the postural variations of NR, Runderantz (1969) reported that the different response was seen between normal subjects and in patients suffering from allergic rhinitis. Normal subjects showed a slight increase of NR in horizontal recumbent position while

Fifteen normal subjects (8 males 24-31 years of age, 7 females 19-28 years of age) and 15 patients with allergic rhinitis (7 males, 18-6 years of age, 8 females 20-48 years of age) were examined. All of the patients had perennial allergic rhinitis that was caused by house dust. All the patients were treated only with nasal insufflation of Beclomethasone Dipropionate aerosol 50 µg for each nostril four times a day (total dose of a day is 400 µg).

They recorded their nasal symptoms of allergic rhinitis in a nasal allergy diary in 3 weeks. During the first week they were not treated. In the second and the third week they themselves insufflated Beclomethasone Dipropionate into each nostril. The nasal allergy diary was filled in by the patients as shown in Fig. 1. Nasal symptom scores were calculated according to the nasal symptom scoring method (Fig. 2).

NR was determined by the posterior method of rhinomanometry (Fig. 3). Postural variations of NR were observed at angles 90°-60°

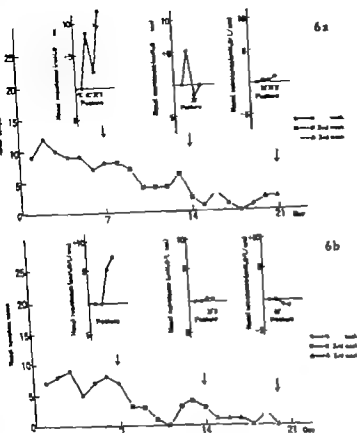

Fig. 6. Improvement in postural variations of nasal resistance and nasal symptom score are coincident. () Case 1 (female age 48) (b) Case 2 (female age 39).

hypotony due to a preponderance of the parasympathetic autonomous system is presumed to be the cause.

In our study 2 out of 15 patients did not show any remarkable postural variations of NR. We cannot understand why a positional change of the head failed to cause an increase in NR in these patients. They were no different from the other patients as regards symptoms, the duration of the disease or allergen.

All the patients demonstrated an improvement in nasal symptom scores following Beclomethasone Dipropionate therapy. Beclomethasone Dipropionate is a synthetic corticosteroid which differs from ordinary corticosteroids in several aspects. As one characteristic property this steroid has no significant systemic activity when it is used locally. A daily dose of 400 µg Beclomethasone Dipro-

pionate did not affect the plasma cortisol and was effective in about 75% of patients suffering from perennial rhinitis (Gibson et al 1974, Hansen & Mygind 1974). Moreover according to Mygind et al. (1976) it was also effective in about 80% of patients suffering from moderate to severe nasal polyposis.

In our study a coincidence between the improvement in postural variations and nasal symptom scores was not always seen in each patient. The cause of this discrepancy in the two examinations cannot be indicated with certainty. However as a mean value of the 15 patients postural variations of NR were improved more in the second week than in the first week, and more in the third week than in the second.

Beclomethasone Dipropionate brought about an improvement in postural variations of NR. The pathological mechanism which

Fig 3 Nasal resistance meter NRI (mercury)

incidence between the improvement in nasal symptoms and the improvement in postural variation of NR

DISCUSSION

Postural variations of NR in patients with allergic rhinitis were first reported by Rund-

crantz in 1964. In 1969 he also reported the fact that this phenomenon was recognized not only in allergic rhinitis but also during a common cold. This pathological mechanisms has not yet been elucidated. However vascular

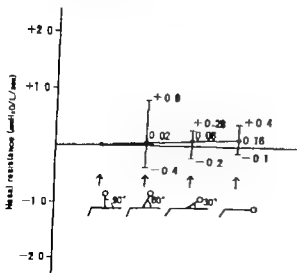

Fig 4 Postural variations of nasal resistance: 15 normal subject

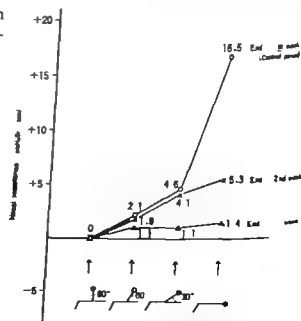

Fig 5 Improvement in postural variations of nasal resistance following administration of Beclomethasone Dipropionate in patients (15) with allergic rhinitis.

ENDOSCOPIC EXAMINATION OF THE NASOPHARYNX

Peter Ilum

From the Department of Otolaryngology University of Aarhus Denmark

(Received June 12, 1978)

Abstract Endoscopic examination of the nasopharynx is a simple and rapid procedure. The inspection can be made through the nose. This method is recommended for screening. If abnormalities of the nasopharynx are disclosed and are to be studied in detail and particularly if such abnormalities are to be documented photographically it is necessary to inspect them through the oropharynx while the soft palate is drawn forward. It is possible under direct vision to take representative biopsy specimens, and it is easy to take photographs for the purpose of documentation, comparison and education. This procedure can to a great extent replace diagnostic excision of tissue from the nasopharynx under general anaesthesia. Especially its view to early diagnosis of malignant disease of the nasopharynx. It is important to extend the use of this method, which can be performed with little discomfort to the patient.

diameter and with a field of vision of 90° can also be used for rhinoscopy (sinoscopy and transconoscopy) a Storz uvula retractor for these optics and a 90° pharyngo-laryngoscope with a visual field of 60°. The palate retractor employed is usually a length of rubber tubing fastened to a metal plate. The light source is a combined cold-light generator and flash unit. For photographic exposures a Storz lightweight camera with a motorized film transport and an objective with a focal length of 90 mm weight 320 g, is used.

Owing to the situation of this region inspection of the nasopharynx is often difficult. The need for a method of examination which would be more effective than the conventional study using a postnasal mirror was felt relatively early. The first nasopharyngoscope for inspection through the oropharynx was devised by Hays (1909). During the last decade or so the method has gained ground because of the considerable technical advances which have occurred (Bercl et al 1967 Butler 1976 Ward et al 1976). Owing to the development of Hopkins optics and cold light it is now possible to obtain an excellent view of the nasopharynx to secure biopsy specimens under direct vision and to take colour photographs for the purpose of documentation and education.

*Technique**Equipment*

The Storz equipment used (Fig. 1) comprises 70° and 120° Hopkins optics both 4 mm in

Fig. 1

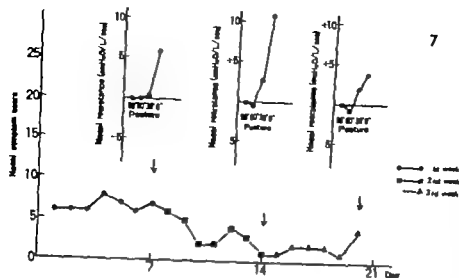

Fig 7 Case 3 (male, age 47)
Postural variations in nasal resistance and improvement in nasal symptom score are not coincident

causes postural variations in patients suffering from allergic rhinitis is presumably explained by the venous stasis related to allergic reaction. If this is so, the anti-inflammatory effect of Beclomethasone Dipropionate may have reduced the vascular hypotony.

ACKNOWLEDGEMENTS

We are indebted to Shin-Nihon-Jitsugyo Co. Ltd and Glaxo Co. Ltd for the supply of Beconase nasal spray (Beclomethasone Dipropionate).

ZUSAMMENFASSUNG

Die durch die Änderung der Kopf Lage hervorgerufenen Variationen der nasalen Luftdurchlässigkeit (NLD) wurde bei 15 gesunden Probanden und bei 15 Patienten mit allergischer Rhinitis untersucht. Dabei wurden bei 15 Patienten auch die nasalen Symptome kontrolliert und die nasal symptom scores kalkuliert. Bezüglich der posturalen Variationen der NLD zeigten die Patienten mit allergischer Rhinitis viel deutlichere Änderungen als normale Personen. Die „nasal symptom scores“ verminderten sich bei allen Patienten durch die zehntägige nasale Anwendung von Beclomethason dipropionat. Die Verbesserung der posturalen Änderungen der NLD geht bei einigen Patienten nicht immer parallel mit derjenigen der „nasal symptom scores“. Jedoch haben sich die postural bedingten Variationen der NLD—als einen Mittelwert an 15 Patienten gesehen—durch die nasale Anwendung des Beclomethason dipropionats verbessert.

REFERENCES

- Connor P K J, Kinard S A, Ford R, McConn R G & Moyer J H 1957 Use of pyrrolbutamine in treatment of rauwolfia induced nasal congestion. *Geriatrics* 12 185.
- Dallimore N S & Eccles R 1977 Changes in human nasal resistance associated with exercise, hyper ventilation and rebreathing. *Acta Otolaryngol (Stockh)* 84 416.
- Gibson G J, Maberly D J, Lal, S. A.E., M. H. & Butler A. G 1974 Double-blind cross-over trial comparing intranasal beclomethasone dipropionate with placebo in perennial rhinitis. *Br Med J* 78 903.
- Hamberger C. A 1961 *Acta Otolaryngol (Stockh)* 5 120.
- Hansen I & Mygind N 1974 Local effect of intranasal beclomethasone dipropionate aerosol in perennial rhinitis. *Acta Allergol* 29 281.
- Hasegawa M, Saito Y, Watanabe K & Takayama S 1976 Changes of nasal airway resistance caused by breath holding. I. Result in normal subjects. *J. Jpn Otol Tokyo* 79 30.
- Heerderiks D H 1927 Observations on the reaction of normal nasal mucous membrane. *Am J Med Sci* 174 231.
- Kayser R 1895 Die exakte Messung der Luftdurchlässigkeit der Nase. *Arch Laryngol* 3 101.
- Malm L 1973 Stimulation of sympathetic nerve to the nose in cats. *Acta Otolaryngol (Stockh)* 519.
- Mygind, N, Prytz, S, Sørensen H & Pedersen C 1976 Long-term treatment of nasal polyps with beclomethasone dipropionate aerosol. *Acta Otolaryngol (Stockh)* 82 25.
- Runderantz, H 1964 Posture and congestion of the mucosa in allergic rhinitis. *Scand J Clin Lab Invest* 38 283.
- Runderantz H 1969 Postural variations of nasal patency. *Acta Otolaryngol (Stockh)* 68 435.
- Salzman H S, Proctor D F, Swift D L & Everberg A 1971 Nasal resistance: Description of methods, effect of temperature and humidity changes. *Am J Otol* 80 736.
- Seeborn P M & Hamilton W K 1958 A method for measuring nasal resistance without intranasal instrumentation. *J Allergy* 29 56.
- Makoto Hasegawa M.D.
Department of Otorhinolaryngology
Tokyo Medical and Dental University
1-5-45 Yushima Bunkyo-ku
Tokyo
Japan

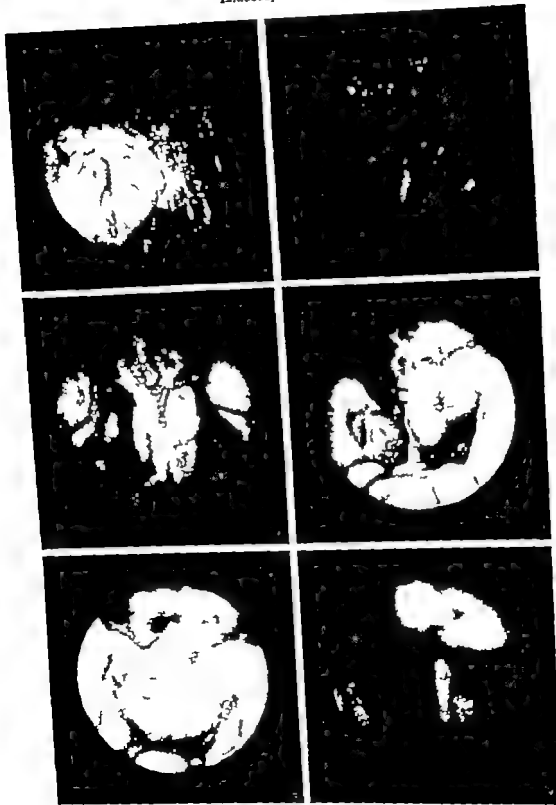

Fig 2

Anaesthesia

For pernasal screening examination of the nasopharynx it is fully sufficient to apply topical anaesthesia to the nasal mucosa. When the inspection is performed through the oropharynx it is also necessary to spray a surface anaesthetic on the base of the tongue and the posterior wall of the pharynx including the nasopharynx.



Fig 3

Method

Pernasal nasopharyngoscopy is performed with 70° optics introduced along the floor of the nasal cavity. The posterior margin of the septum is identified and the opposite side of the nasopharynx is then inspected where an excellent view of the region around the opening of the Eustachian tube can be obtained (Fig 4). This method is best as a screening procedure and does not cause any discomfort to the patient.

In the presence of abnormalities of the nasopharynx which are to be subjected to close examination and particularly if the findings are to be documented photographically it is necessary to perform the inspection through the oropharynx which requires that the soft palate is pulled forward during the examination. When 70 and 120 optics are used a uvula retractor can be applied. However a better view is obtained by pulling the soft palate forward by reins (Fig 5). By this method rubber catheters are introduced through the two nostrils and led forward through the mouth. The soft palate is then pulled forward and the reins can be fixed to a metal plate resting on the upper lip. The

use of the 90° optics gives an appreciably larger magnification than the 70° and 120° optics because of the narrower field of vision and it is therefore particularly well suited for the inspection of the choanae, the lower part of the choanae which it is very difficult to inspect by means of a mirror is also distinctly seen (Figs 6 and 7).

Biopsy

By means of a straight biopsy forceps introduced through one nostril and the optics through the other or by inspection through the oropharynx biopsy specimens can be taken under direct vision (Fig. 3). A curved biopsy forceps introduced through the mouth may also be used.

Endoscopic Photographs

Normal appearance (Figs 4-5)

Fig. 4 shows the appearance of the normal right opening of the Eustachian tube photographed through 70° optics introduced through the left side of the nose. Similarly Fig. 5 shows the normal nasopharynx. (In the endoscope the picture is viewed upside down but is here turned 180° so that the right side of the nasopharynx is seen to the left in the photo.) In the upper part of the posterior wall of the nasopharynx remnants of partially trophied adenoids are visible. Note the excellent view of the openings of the Eustachian tubes.

Pathological conditions of the posterior part of the nasal cavity (Figs 6-8)

Such conditions are often best inspected by nasopharyngoscopy. In Fig. 6 papillomata are visible on both sides of the septum whereas the choanae are otherwise perfectly normal.

Nasal polypi may often be seen in the choanae. As surgical removal of polyps from the posterior part of the nose is difficult it will often be an advantage to do this under direct vision (Fig. 7).

The solitary non-allergic choanal polypus arises from the maxillary sinus with a thin

pedicle. It is seen to protrude into the nasopharynx. In extreme cases it may hang down into the oropharynx (Fig. 8).

Choanal atresia (Fig. 9)

Both unilateral and bilateral choanal atresia can easily be visualized through the endoscope even in infants. During surgical treatment, it is of importance that it can be seen directly how much the osium is dilated and that the proper position of the inserted tube can be checked.

Tumours (Figs 10-12)

Endoscopic examination of the nasopharynx is of particular importance in the diagnosis of tumours. Nasopharyngoscopy is also a valuable aid in early detection of recurrence after surgical treatment or radiotherapy.

Fig. 10 shows a prominent malignant lymphoma of the posterior wall of the nasopharynx.

Fig. 11 shows the recurrence of a squamous-cell carcinoma in the upper part of the nasopharynx 12 months after radiotherapy.

A juvenile angiofibroma arising from the top of the left side of the nasopharynx partly covered by fibrous materials and small blood clots is seen in Fig. 12.

Other diseases of the nasopharynx (Figs 13-15)

Fig. 13 shows large adenoid vegetations and ample amounts of mucopus in a 6-year-old girl with adenoiditis.

A large smooth swelling of the posterior wall of the nasopharynx is shown in Fig. 14. It appeared to be a cyst (Thornwaldt's cyst).

Osler's disease is manifested by frequent haemorrhages from ectatic small vessels principally from the nasal mucosa. Fig. 15 shows telangiectases in a patient with a moderate tendency to bleeding and multiple telangiectic lesions on the lips, tongue and face. In addition considerable swelling is seen of the posterior ends of the inferior turbinates which have a cyanotic hue.



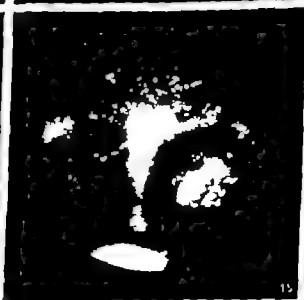

use of the 90° optics gives an appreciably larger magnification than the 70° and 170° optics because of the narrower field of vision and it is therefore particularly well suited for the inspection of the choanae the lower part of the choanae which it is very difficult to inspect by means of a mirror is also distinctly seen (Figs 6 and 7)

Biopsy

By means of a straight biopsy forceps introduced through one nostril and the optics through the other or by inspection through oropharynx biopsy specimens can be taken under direct vision (Fig. 3) A curved biopsy forceps introduced through the mouth may also be used

Endoscopic Photographs

Normal appearance (Figs 4-5)

Fig. 4 shows the appearance of the normal right opening of the Eustachian tube photographed through 70° optics introduced through the left side of the nose. Similarly Fig. 5 shows the normal nasopharynx (In the endoscope the picture is viewed upside down. It is here turned 180° so that the right side of the nasopharynx is seen to the left in the photo.) In the upper part of the posterior wall of the nasopharynx remnants of partially atrophied adenoids are visible. Note the excellent view of the openings of the Eustachian tubes.

Pathological conditions of the posterior part of the nasal cavity (Figs 6-8)

Such conditions are often best inspected by nasopharyngoscopy. In Fig. 6 papillomata are visible on both sides of the septum whereas the choanae are otherwise perfectly normal.

Nasal polyps may often be seen in the choanae. As surgical removal of polypi from the posterior part of the nose is difficult it will often be an advantage to do this under direct vision (Fig. 7).

The solitary non-allergic choanal polypus arises from the maxillary sinus with a thin

pedicle. It is seen to protrude into the nasopharynx. In extreme cases it may hang down into the oropharynx (Fig. 8).

Choanal atresia (Fig. 9)

Both unilateral and bilateral choanal atresia can easily be visualized through the endoscope even in infants. During surgical treatment it is of importance that it can be seen directly how much the ostium is dilated and that the proper position of the inserted tube can be checked.

Tumours (Figs 10-12)

Endoscopic examination of the nasopharynx is of particular importance in the diagnosis of tumours. Nasopharyngoscopy is also a valuable aid in early detection of recurrence after surgical treatment or radiotherapy.

Fig. 10 shows a prominent malignant lymphoma of the posterior wall of the nasopharynx.

Fig. 11 shows the recurrence of a squamous-cell carcinoma in the upper part of the nasopharynx 12 months after radiotherapy.

A juvenile angiofibroma arising from the top of the left side of the nasopharynx partly covered by fibrous materials and small blood clots is seen in Fig. 12.

Other diseases of the nasopharynx (Figs 13-15)

Fig. 13 shows large adenoid vegetations and ample amounts of mucus in a 6-year-old girl with adenoiditis.

A large smooth swelling of the posterior wall of the nasopharynx is shown in Fig. 14. It appeared to be a cyst (Thorwaldt's cyst).

Oster's disease is manifested by frequent haemorrhages from ectatic small vessels principally from the nasal mucosa. Fig. 15 shows telangiectases in a patient with a moderate tendency to bleeding and multiple telangiectic lesions on the lips, tongue and face. In addition considerable swelling is seen of the posterior ends of the inferior turbinates which have a cyanotic hue.

DISCUSSION

Diseases localized in the nasopharynx are difficult to diagnose and their symptoms are often uncharacteristic. Conventional indirect nasopharyngoscopy is difficult to perform and very often even an experienced examiner will manage to catch only a brief glimpse of the region which is quite insufficient to exclude the presence of a neoplasm. It has been shown that 40% of the patients in whom malignant tumours of the nasopharynx are diagnosed have had symptoms for more than 6 months and 20% for more than 12 months and that they have often applied for otological attention for their symptoms (Bertelsen et al 1975). It is therefore evident that there is a very great need for a better method of examination. Pernasal nasopharyngoscopy with optics (by some authors termed salpingoscopy) is a reasonably good and rapid screening method without discomforts to the patient. Inspection through the oropharynx with the soft palate drawn forward gives a good view of the region with only modest discomfort to the patient. The method provides a possibility of securing representative biopsy specimens and of taking photographs for the purpose of documentation, comparison

and education. By this technique it is possible to avoid many diagnostic excursions from the nasopharynx under general anaesthesia.

ACKNOWLEDGMENT

Karl Storz, Tuttlingen, has given financial support with publication of the colour photographs for which I wish to express my gratitude.

REFERENCES

- Berci G, Fleming W, B, Dunlop E, E, Mader J, P, Campbell J, J & Koert, L. A. 1967 New endoscopic technique for examination and cinematography of the nasopharynx. *Cancer* (New York) 20: 107.
 Bertelsen K, Andersen A, P, Elbrood O & Lund C. 1975 Malignant tumours of the nasopharynx. *Acta Radiol* 14: 177.
 Butler C. T. 1976 Endoscopy of the upper airway (Thesis). *Excerpta Medica*, Amsterdam.
 Hays H. 1909 The pharyngoscope: a new electric instrument for examination of the pharynx, posterior nares, Eustachian tubes and larynx. *Laryngoscope* 19: 528.
 Ward P, H, Berci G & Calcatera, T. C. 1976 Later endoscopic examination of the larynx and oropharynx. In *Endoscopy* (ed G Berci) p. 97. Lippincott-Century-Crofts, New York.

Peter Illum
 Dept. of Otolaryngology
 University of Aarhus
 DK-8000 Aarhus C,
 Denmark

RHINOSCOPICAL FINDINGS IN NICKEL WORKERS WITH SPECIAL EMPHASIS ON THE INFLUENCE OF NICKEL EXPOSURE AND SMOKING HABITS

William Torjussen¹From ¹Trondheim County Hospital and Falckbridge Hølleherik A/S Kristiansund S. Norway

(Received November 24 1978)

Ultraviolet Rhinoscopy and X-ray examination were performed on 316 nickel workers and 57 controls, to study the significance of these methods in detecting cancerous and precancerous mucosal changes. The clinical and radiological findings were compared with histopathological data and mucosal nickel concentrations determined at nasal biopsy material from the middle turbinates, with duration of nickel exposure and with tobacco smoking habits. The nickel-exposed subjects had statistically significantly more pathological changes (43%) than the controls (26%), ($P < 0.001$), mainly due to differences in the frequency of hyperplastic rhinitis. Thirteen nickel workers (4%) had nasal polyps. Two of these cases, both employed at the nickel refinery for 25 years, appeared to have nasal carcinomas, according to histological examination. No distinct association was established between rhinoscopic findings and epithelial dysplasia found by histological examination. The explanatory values for the rhinoscopic findings of different factors, such as working category, age, duration of nickel exposure, grams tobacco smoked per week, and nickel content of nasal mucus, were evaluated by applying stepwise multiple regression analysis. Number of years from first employment at the nickel refinery and tobacco consumption are the only explanatory factors that showed statistically significant correlations to the rhinoscopic findings. The radiological examination revealed few characteristic findings. Chemical analysis of cigarettes handrolled by nickel workers showed high nickel concentrations compared with non-contaminated cigarettes.

(Pedersen et al. 1973) Histological examinations of biopsy specimens from the nasal mucosa in these workers have revealed dysplasia of the surface epithelium (Torjussen & Solberg, 1976, 1978). Tobacco smoking seems to be another factor that influences the histopathology of the nasal mucosal epithelium in both nickel workers and controls (Torjussen & Solberg in press 1978).

The present investigation was undertaken to study the significance of rhinoscopy and X-ray examination of paranasal sinuses in detecting cancerous and precancerous mucosal changes in nickel workers. Our rhinoscopic and X-ray findings have been compared with histopathological and chemical data obtained on nasal biopsies from the same subjects (Torjussen & Solberg, in press 1978; Torjussen et al. 1978) to duration of nickel exposure and to tobacco smoking habits. In this connection the nickel content in cigarettes was determined.

MATERIALS AND METHODS

The nickel refining process

The raw material for the nickel production at the plant is converter matte (approximately 50% nickel, 30% copper, 20% sulphur and some trace metals) which is refined through several processes including crushing, roasting, smelting and electrolysis. Workers involved in the first three processes mentioned are exposed mainly to dry dust containing nickel compounds which are almost insoluble in water (nickel subsulphide and oxide). The

Reports on increased risk of respiratory tract cancers in nickel workers have been reviewed in comprehensive monographs and surveys (Sunderman et al. 1975; IARC report 1976; NIOSH report 1977). Sunderman (1977) has at March 1977 collected 477 nickel-induced lung cancer cases and 143 nasal cancers from the literature.

The particularly high risk for nasal carcinoma in nickel workers has been emphasized in a report from a Norwegian nickel refinery

Table 1 Primary selected (370) and attendants, number of nickel workers (318) and controls (57), mean age and number of years from the first nickel exposure distributed by category of work

Work category and category of subjects	No. of workers primarily selected	No. of attendants n (%)	Mean age (yr) (range)	Mean time (yr) from first nickel exposure (range)
Roasting/smeltng	13	97 (79%)	50.9 (4-70)	19.9 (8-40)
Electrolysis	163	144 (89%)	50.9 (48-69)	20.9 (8-44)
Non-process work	84	77 (9%)	51.1 (30-67)	23.2 (8-41)
Nickel workers	370 (100%)	318 (86%)	51.1 (4-70)	21.1 (8-44)
Controls		57	50.7 (39-67)	-

electrolysis workers are mostly exposed to aerosols of water soluble composites (nickel sulphate and chloride). Non process workers not directly involved in the above mentioned processes are generally exposed to miscellaneous nickel compounds.

The nickel exposed group

Subjects employed at least 8 years at the plant and working with crushing, roasting, smelting and electrolysis were all selected for the investigation. An additional 20% of the non process workers employed at least 8 years at the refinery were selected at random by a computer. This primary selected material comprised 370 individuals. Some 318 subjects (86% 316 men and 2 women) consented to attend the investigation, 37 persons (10%) refused and 15 (4%) were ill and unable to participate. All the participants were allocated to one of three categories of work where they were employed October 1st 1976 (Table 1) and the investigation was completed during the subsequent 3 months. Forty six of the participants had been employed in more than one work category but only 28 of these were according to this procedure allocated to the work category with the shortest employment. Duration of nickel exposure is reckoned as years from first employment at the plant.

The control group

This group consisted of 57 male volunteer patients at the Central County Hospital. None

transferred by age with the nickel-exposed group and selected consecutively during the last 3 months of the year 1977 (Table 1). Subjects with former or present employment in the nickel industry with existing diseases of the nose or paranasal sinuses or with general systemic diseases were excluded. Twenty two of the patients were registered at the ear, nose and throat department and 35 at the surgical department of the hospital.

Previous history

Previous nasal diseases and subjective nasal complaints, occupational history in nickel exposure and smoking habits were evaluated by a questionnaire and an interview. Subjects who had stopped smoking less than one year before the start of the investigation were registered as smokers.

Rhinoscopic examination

The examination was done without access to the personal or occupational data and with the subjects lying horizontally. Cases of acute nasal inflammation were not evaluated until cured. On the basis of the rhinoscopic findings the cases were given scores according to the following characteristics:

- 0 no abnormalities
- 1 hyperplastic rhinitis i.e. marked swelling of the turbinates
 - p middle one still, after

Table II Subjective nasal complaints in nickel workers (318) and in controls (57)

Subject category	N of subject	No. of subjects without nasal complaints (%)	No. of subjects with nasal complaints (%)	Types of nasal complaints			
				Obstruction (%)	Recurrent epistaxis (%)	Allergy (%)	Recurrent long-lasting secretion, chronic sinusitis (%)
Nickel workers	318	41 (76)	76 (24)	54 (17)	18 (6)	6 (2)	19 (6)
Controls	57	43 (75)	14 (25)	8 (14)	1 (2)	1 (2)	5 (9)
Total	375	283 (76)	90 (24)	62 (17)	19 (5)	7 (2)	24 (6)

of adrenalin to the nasal mucous membrane (Fig. 7)

1. polypoid mucosal surface with or without single or multiple polyps
2. more localized swelling or thickening of the mucous membrane giving suspicion of a neoplastic tumorous lesion

X-ray examination

Radiologic examination of the paranasal sinuses included occipito-mental occipito-frontal and lateral projections. These were examined independently by a radiologist and the author without access to clinical or epidemiological information. The findings were grouped according to either of the following characteristics:

1. abnormalities also including insignificant thickening of the maxillary sinus mucosa (i.e. less than 2 mm)

Abnormal finding including all positive X-ray findings related to the paranasal sinuses and not mentioned above

The grouping by both examiners was identical in 349 of the 375 cases. The authors' results were used in the further study.

Histological examination

Biopsies were taken from the anterior curvature of either of the two middle turbinates immersed in 3% glutaraldehyde in 0.1 M cacodylate buffer at pH 7.4 embedded in Epon cut into semithin sections and stained with toluidine blue. The results of the histopathologic

ical gradings of these specimens are reported in detail elsewhere (Torjussen & Solberg in press 1978) and are only used in the present study for comparison with the clinical findings (Table VI).

Chemical examination

Nickel concentrations in nasal mucosa ($\mu\text{g}/100 \text{ g wet weight}$) were determined by atomic absorption spectrometry (Torjussen et al 1977). The results are reported elsewhere (Torjussen et al 1978) and are only used in this study for the multiple regression analysis (see below).

Nickel contents in tobacco and cigarette paper were analysed by the same technique as for the above-mentioned tissue analyses (Torjussen et al 1977) as follows:

1. Ten samples (mean weight 0.3 g) of Norwegian-produced cigarette tobacco (Tiede mams gul) and 10 cigarette papers were analysed separately. The utmost care was taken to avoid nickel contamination.

Samples (mean weight 0.9 g) of the same tobacco and cigarette papers were distributed among 20 randomly selected process workers on duty: 10 from the roasting/smeltering department and 10 from the electrolytic department, all heavy smokers. Each worker was asked to roll one cigarette. The tobacco and the cigarette papers were analysed separately.

3. The tobacco and cigarette papers from 10 U.S. produced cigarettes (Full Mall) were analysed separately for nickel content.

Table III Rhinoscopic findings in nickel workers distributed by category of work and in controls

Work category and category of subjects	No. of subjects	Rhinoscopic findings		
		No abnormalities n (%)	Hyperplastic rhinitis n (%)	Polyposid mucosa, polyps, tumour n (%)
Roasting/smelting	97	5 (54)	39 (40)	6 (6)
Electrolysis	144	83 (58)	55 (38)	6 (4)
Non-process work	77	46 (60)	29 (38)	7 (*)
Nickel workers	318	181 (57)	123 (39)	14 (4)
Controls	57	47 (74)	14 (24)	1 (2)
All	375	223 (59)	137 (37)	15 (4)

Includes 7 men with nasal carcinoma, diagnosed by rhinoscopy as nasal polyps.
One man 32 years old with allergic rhinitis.

Statistical analysis

In an attempt to explain the rhinoscopic findings (Y) from 0 to 3 by means of several independent variables (X_1, X_2, \dots, X_7) the following model equation was applied

$$Y = a + b_1 X_1 + b_2 X_2 + b_3 X_3 + b_4 X_4 + b_5 X_5 + b_6 X_6 + b_7 X_7$$

where

- a = constant factor
 b_1, b_2, \dots, b_7 = regression coefficients
 X_1 = 1 if the subject was working with crushing, roasting and smelting otherwise 0
 X_2 = 1 if the subject was working with electrolytic processes otherwise 0
 X_3 = 1 if the subject was working with non-process work at the refinery otherwise 0
 X_4 = the age of the subject in years
 X_5 = number of years from first employment at the plant
 X_6 = grams tobacco per week
 X_7 = $\mu\text{g Ni}/100 \text{ g}$ nasal mucosa wet weight

regression analysis forward method was performed by calculating simple and partial correlation coefficients between the rhinoscopic findings (Y) and each of the independent variables (X_1, X_2, \dots, X_7). This analysis was based on a standard program for multiple regression (NRSR) developed at The Norwegian Computing Centre Blindern Oslo and conducted on a Univac 1108 computer. The final equation was calculated from the above-mentioned model. The significance levels for the correlation coefficients were tested with Student's t test. The χ^2 test was applied for calculating the significance levels of some tabulated differences. The significance levels for differences between means were calculated with Student's t -test. A level of statistical significance of less than 5% was required.

RESULTS

Subjective nasal complaints and rhinoscopic findings

The subjective nasal complaints in nickel workers and in controls are summarized in Table II. No predominant nasal symptom was found in the nickel-exposed group as compared with the controls.

Forty two of the controls (74%) and 181 of the nickel workers (57%) showed normal

To test the explanatory values of each of the independent variables a stepwise multivariate

Fig. 1 Rhinoscopic scores (0-3) and duration of nickel exposure in 318 nickel workers. The mean exposure time for each rhinoscopic group is marked with horizontal lines.

rhinoscopic findings (Table III). The increased number of cases with pathological findings in the nickel-exposed group (41%) compared with the control group (7%) is statistically significant ($0.01 < P < 0.02$). No significant difference of the rhinoscopic findings was observed between the three work categories in the nickel-exposed group.

Hyperplastic rhinitis was the most common pathological finding both in controls and in nickel workers and was also mainly responsible for the difference in frequency of pathological findings between the nickel-exposed group and the controls. Moreover the mucosal hyperplasia in the nickel workers seemed to be more pronounced and localized to the middle turbinate as compared with the controls giving the surface an uneven appearance with small point like impressions. Polypoid mucosa with or without polyps was diagnosed in 13 nickel workers (4%) (Fig. 1) and in one of the controls (2%) (Table III). Again, the

nickel workers showed more pronounced changes, often with single or multiple polyps. Nasal polyps in 2 subjects working with roasting and smelting processes appeared at histological examination to be nasal carcinomas. These workers were in full employment without serious symptoms at diagnosis. Both had started at the nickel refinery 28 years previously. One nickel worker was clinically suspected to have a neoplastic tumorous lesion of the middle turbinate but the diagnosis was not confirmed by histological examination. In the nickel-exposed group 3 cases of perforation of the nasal septum were found, in 2 probably following an operative resection of the nasal septum. No cases of pronounced mucosal atrophy were observed.

Rhinoscopy and duration of nickel exposure

Figure 1 shows the association between the rhinoscopic scores and the duration of nickel exposure in the 318 nickel workers. The sim-

Table III Rhinoscopic findings in nickel workers distributed by category of work, and controls

Work category and category of subjects	No of subjects	Rhinoscopic findings		
		No abnormalities n (%)	Hyperplastic rhinitis n (%)	Polypoid mucosa, polyps, tumour n (%)
Roasting/smelting	97	52 (54)	39 (40)	6 (6)
Electrolysis	144	83 (58)	55 (38)	6 (4)
Non-process work	77	46 (60)	29 (38)	(2)
Nickel workers	318	181 (57)	123 (39)	14 (4)
Controls	57	47 (74)	14 (24)	3 (2)
All	375	223 (59)	137 (37)	15 (4)

Includes 7 men with nasal carcinoma diagnosed by rhinoscopy as nasal polyps
One man, 37 years old with allergic rhinitis

Statistical analysis

In an attempt to explain the rhinoscopic findings (Y) from 0 to 3 by means of several independent variables ($X_1, X_2, X_3, X_4, X_5, X_6, X_7$) the following model equation was applied

$$Y = a + b_1 X_1 + b_2 X_2 + b_3 X_3 + b_4 X_4 + b_5 X_5 + b_6 X_6 + b_7 X_7$$

where

a = constant factor

$b_1, b_2, b_3, b_4, b_5, b_6, b_7$ = regression coefficients

X_1 = 1 if the subject was working with crushing, roasting and smelting otherwise 0

X_2 = 1 if the subject was working with electrolytic processes otherwise 0

X_3 = 1 if the subject was working with non-process work at the refinery otherwise 0

X_4 = the age of the subject in years

X_5 = number of years from first employment at the plant

X_6 = grams tobacco per week

X_7 = $\mu\text{g Ni}/100 \text{ g}$ nasal mucosa wet weight

To test the explanatory values of each of the independent variables a stepwise multivariate

regression analysis forward method was performed by calculating simple and partial correlation coefficients between the rhinoscopic findings (Y) and each of the independent variables ($X_1, X_2, X_3, X_4, X_5, X_6, X_7$). This analysis was based on a standard program for multiple regression (NRSR) developed at The Norwegian Computing Centre Blindern Oslo and conducted on a Univac 1108 computer. The final equation was calculated from the above mentioned model. The significance levels for the correlation coefficients were tested with Student's t -test. The χ^2 -test was applied for calculating the significance levels of some tabulated differences. The significance levels for differences between means were calculated with Student's t -test. A level of statistical significance of less than 5% was required.

RESULTS

Subjective nasal complaints and rhinoscopic findings

The subjective nasal complaints in nickel workers and in controls are summarized in Table II. No predominant nasal symptom was found in the nickel-exposed group as compared with the controls.

Forty-two of the controls (74%) and 181 of the nickel workers (57%) showed normal



Fig. 1 Rhinoscopic scores (0-3) and duration of nickel exposure in 318 nickel workers. The mean exposure time for each rhinoscopic group is marked with horizontal lines.

rhinoscopic findings (Table III). The total number of cases with pathological changes in the nickel-exposed group (43%) compared with the control group (26%) is statistically significant ($0.01 < P < 0.02$). No significant difference of the rhinoscopic findings was observed between the three work groups. In the nickel-exposed group, rhinitis was the most common rhinoscopic finding, both in controls and in nickel workers, and was also mainly responsible for the difference in frequency of pathological findings between the nickel-exposed group and the controls. Moreover, the mucosal changes in the nickel workers seemed to be more pronounced and localized to the middle turbinate as compared with the controls, giving the surface an uneven appearance with small point-like impressions. Polypoid changes with or without polyps was diagnosed in 3 nickel workers (4%) (Fig. 1) and in one control (2%) (Table III). Again, the

nickel workers showed more pronounced changes, often with single or multiple polyps. Nasal polyps in 2 subjects working with roasting and smelting processes appeared at histological examination to be nasal carcinomas. These workers were in full employment without serious symptoms at diagnosis. Both had started at the nickel refinery 20 years previously. One nickel worker was clinically suspected to have a neoplastic tumorous lesion of the middle turbinate, but the diagnosis was not confirmed by histological examination. In the nickel-exposed group, 3 cases of perforation of the nasal septum were found, in 2 probably following an operative resection of the nasal septum. No cases of pronounced mucosal atrophy were observed.

Rhinoscopy and duration of nickel exposure

Figure 1 shows the association between the rhinoscopic scores and the duration of nickel exposure in the 318 nickel workers. The sim-

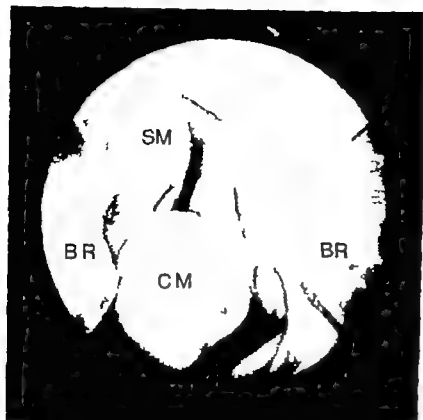

Fig. 3. Hyperplastic nasal middle turbinate after application of adrenalin to the mucous membrane. The photo refers to a 47-year-old electrolytic worker employed at a nickel refinery for 18 years and smokes 40 grams tobacco per week. Photograph taken through Wolf Lumina, 170° C.U. Co media. SM: septal mucous membrane; BR: branches of the nasal speculum.

ple correlation between these two parameters is not statistically significant ($r=0.096$, $n=375$, $P<0.06$) whereas the partial correlation is statistically significant ($r=0.100$, $n=375$, $P<0.05$) (Table VIII).

Rhinoscopies, smoking habits and tobacco consumption

The frequency of subjects who smoked was about the same in both groups in the material

(Table IV). The nickel workers, however, smoked larger amounts of tobacco than controls. This difference in tobacco consumption is not statistically significant. There is a tendency towards more smokers in groups with abnormal rhinoscopy. Both simple and partial correlations between the rhinoscopy scores (Y) and the tobacco consumption (X₂) are statistically significant ($P<0.05$) (Table VIII).

Table IV. Tobacco smoking in nickel workers and in controls, distributed by rhinoscopic findings.

Rhinoscopic findings	Nickel workers				Controls			
	No. of subjects with clinical findings n	Non-smoker (%)	Smokers n (%)	Grams tobacco/smoker/week	No. of subjects with clinical findings n	Non-smokers n (%)	Smokers n (%)	Grams tobacco/smoker/week
No abnormalities	181	75 (41)	106 (59)	77.5	4	11 (43)	4 (57)	74.4
Hyperplastic rhinitis	123	41 (33)	82 (67)	84.6	14	3 (21)	11 (79)	70.3
Polypoid mucosa	14	5 (36)	9 (64)	81.2	1	0 (0)	1 (100)	75.0
Polyp/tumour	14	1 (7)	13 (93)	80.7	57	1 (2)	56 (98)	73.0
Total	318	111 (35)	207 (65)	80.7	126	15 (12)	111 (88)	73.0

Table V The mean nickel content in hand-rolled cigarettes of Norwegian prepared tobacco and in one type of U.S. produced cigarette

Cigarette types	Mean nickel content \pm 1 S.D. (range) $\mu\text{g/g}$		Mean nickel content/cigarette ($\mu\text{g/cigarette}$)
	Tobacco ($\mu\text{g/g}$ fresh wt.)	Cigarette paper ($\mu\text{g/paper}$)	
Leaf-tobacco (Tiedemanns gul) ($N=10$)	0.29 ± 0.10 (0.1–0.4)	0.05 ± 0.03 (0.0–0.1)	0.34
U.S. cigarettes (Full Mail) ($N=10$)	2.08 ± 0.65 (0.8–3.2)	0.05 ± 0.03 (0.0–0.1)	2.13
Cigarettes rolled by 10 electro-lytic work. (Tiedemanns) ($N=10$)	4.81 ± 2.98 (1.7–10.6)	6.53 ± 6.20 (0.7–22.6)	11.34
Cigarettes rolled by 10 roast/smelt. work. (Tiedemanns) ($N=10$)	13.34 ± 8.59 (1.1–29.7)	27.63 ± 40.6 (2.4–128.0)	40.97

The nickel content in tobacco and cigarette papers is shown in Table V. The tested U.S. tobacco contained about 7 times more nickel than the Norwegian. The cigarettes rolled by the nickel process workers were markedly nickel-contaminated as compared with the cigarette material. The cigarette papers in particular were heavily contaminated. The cigarettes rolled by the subjects working with roasting and smelting processes were particularly nickel enriched with an averagely increased content about 120 times the non-contaminated level. The correlation between the nickel content in paper and tobacco of the 20 nickel-contaminated cigarettes is statistically significant ($r=0.72$, $P<0.01$).

Rhinoscopy and histopathology

Table VI and VIII demonstrates the lack of correlation between rhinoscopic findings and histology of the mucosal biopsies in nickel workers and controls.

X-ray examination

No significant difference in sinus X-ray findings was found between nickel workers and controls (Table VII). Even in subjects with markedly pathological rhinoscopy the X-ray examination revealed normal findings in more than 50% of the cases. One of the men with a nasal carcinoma showed normal X-ray findings. In the second case X-ray revealed mark-

Table VI Rhinoscopic findings in nickel workers and in controls distributed by histological findings

Histological changes of the nasal mucosa	Nickel workers		Controls		
	No. of subjects with histological findings	Normal rhinoscopy (%)	Abnormal rhinoscopy (%)	No. of subjects with histological findings	Normal rhinoscopy (%)
Without carcinoma/epithelial dysplasia	77	199 (57)	119 (43)	46	42 (75)
With carcinoma/epithelial dysplasia	40	22 (55)	18* (45)	1	0 (0)
Total	318	181 (57)	137 (43)	57	42 (74)

*Includes men with nasal carcinoma.
A carpenter, 65 years old with epithelial dysplasia.

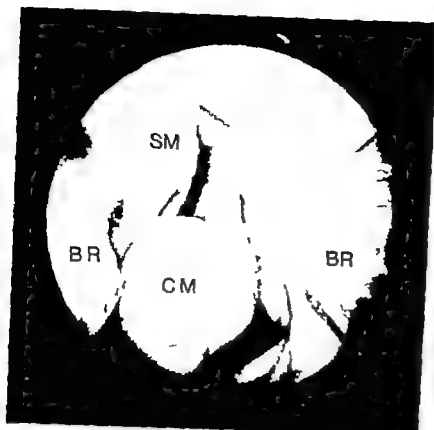

Fig. 2 Hyperplastic nasal middle turbinate after application of adrenalin to the mucous membrane. The photo refers to a 57-year-old electrolytic worker employed at the nickel refinery for 18 years and smoking grams tobacco per week. Photographed through Wolf Lumina 170° CM Cough media. SM: septal mucous membrane BR: branches of the nasal speculum

ple correlation between these two parameters is not statistically significant ($r=0.096$ $n=375$ $P<0.06$) whereas the partial correlation is statistically significant ($r=0.100$ $n=375$ $P<0.05$) (Table VIII).

Rhinoscopic smoking habits and tobacco consumption

The frequency of subjects who smoked was about the same in both groups in the material

(Table IV). The nickel workers however smoked larger amounts of tobacco than the controls. This difference in tobacco consumption is not statistically significant. There is a tendency towards more smokers in groups with abnormal rhinoscopy. Both simple and partial correlations between the rhinoscopic scores (X) and the tobacco consumption in grams per week (Y) are statistically significant ($P<0.05$) (Table VIII).

Table IV Tobacco smoking in nickel workers and in controls distributed by rhinoscopic findings

Rhinoscopic findings	Nickel workers				Controls			
	No. of subjects with clinical findings	Non-smokers n (%)	Smokers n (%)	Grams tobacco/smoker/week	No. of subjects with clinical findings	Non-smokers n (%)	Smokers n (%)	Grams tobacco/smoker/week
No abnormalities	181	75 (41)	106 (59)	77.5	4	18 (43)	4 (57)	74.4
Hyperplastic rhinitis	123	41 (33)	82 (67)	84.6	14	3 (11)	11 (79)	70.3
Polypoid rhinoscopia polyp/tumour	14	5 (36)	9 (64)	81.7	1	0 (0)	1 (100)	73.0
Total	318	121 (38)	197 (62)	80.7	57	11 (37)	36 (63)	73.2

Rhinoscopic findings were chosen on the basis of previous experiences from the above-mentioned pilot study.

The rhinoscopic findings revealed few specific characteristics of the nasal mucosa in nickel workers even though the number of abnormal findings was increased and, on average, they were more pronounced than in the controls. The lack of association between rhinoscopy and histology limits the value of these findings, however. Two cases among 13 with a rhinoscopic diagnosis of nasal polyps (15%) turned out to be nasal carcinomas, by histological examination. This leads us to conclude that all nickel workers with nasal polyps should be subjected to biopsy and histological examination.

Reports comparable to ours are scarce. Tatanskaya (1960) and Kuchann (1970) reported increased frequency of chronic atrophic rhinitis, sinusitis and severe damage to the nasal mucosa in workers who were chronically exposed to inhalation of nickel aerosols. Their results, which are not consistent with our findings, were based on incompletely described diagnoses and without the use of controls.

The frequencies of the abnormal radiograms were fairly equal in nickel workers and in controls and did not correlate with the rhinoscopic findings. Moreover, the radiological examination revealed few characteristic findings. One possible explanation is that the early mucosal changes in nickel-induced carcinoma start in the nasal cavity adjacent to the middle turbinate and first at a later stage affect the paranasal sinuses (Virtue 1977, Torjussen et al 1978).

The multiple regression analysis indicated the number of years from first employment at the nickel refinery and the amounts of tobacco consumed as the only factors that partly could explain the rhinoscopic findings and rejected the explanatory value of work categories, age and nickel content of the nasal mucosa. It is interesting to state that tobacco among several other carcinogens also contains

nickel. Sunderman et al (1975) summarized reports on the mean nickel content of various sources of tobacco from $2 \mu\text{g}$ to $6.2 \mu\text{g}$ /cigarette, consistent with our results. These figures are far below the presently reported amounts of nickel in cigarettes hand-rolled by nickel workers. It remains to be analysed how much nickel is contained in such contaminated cigarettes and which can be retrieved from the cigarette smoke that when inhaled leads to increased exposure of the respiratory epithelium to nickel compounds.

The conclusion to be drawn from this study is that rhinoscopy and X-ray examination are inadequate screening methods for detecting early carcinoma or precancerous mucosal changes in nickel workers. Although the frequency and the degree of pathological findings by rhinoscopy are higher in nickel-exposed individuals, the clinical examination must be combined with histological or possibly cytological examination in order to determine the nature of the mucosal changes.

ACKNOWLEDGMENT

The investigation has been supported by grants from Norsk Forskning til Kreftens Bekjempelse, Landsforeningen mot Krefst, and Falck-bridges Nikkelverk A/S Norway.

ZUSAMMENFASSUNG

Rhinoskopie und Röntgenuntersuchungen wurden an 318 Nickelarbeitern und 57 Kontrollen durchgeführt, um die Bedeutung dieser Methoden bei der Entdeckung von präkanzerösen und kanzerösen Veränderungen der Schleimhaut zu studieren. Die klinischen und radiologischen Untersuchungen wurden verglichen mit histopathologischen Befunden und Nickelkonzentrationsmessungen der Schleimhaut der mittleren Nasenmuschel und in Beziehung gesetzt zur Nickelexposition und den Rauchgewohnheiten. Der Nikotingehalt der Zigaretten wurde bestimmt. Die nickel-exponierten Personen hatten statistisch signifikant ($0.01 < P < 0.02$) mehr pathologische Veränderungen (43%) als die Kontrollen (26%), hauptsächlich als Folge der Unterschiede in der Häufigkeit hyperplastischer Rhinitis. 13 Nickelarbeiter (4%) hatten Nasenpolypen. In dieser Fälle die 28 Jahre lang in einer Nickelfabrik gearbeitet hatten, zeigte die histologische Untersuchung ein Nasenkarzinom. Keine eindeutige Beziehung wurde gefunden zwischen den rhinoskopischen Befunden und histologisch erkannten Epi-

Table VII Sinus X-ray findings in nickel workers and in controls distributed by rhinoscopic findings

Rhinoscopic findings	Nickel workers			Controls		
	No. of subjects with clinical findings <i>n</i>	Normal X-ray findings <i>n</i> (%)	Abnormal X-ray findings <i>n</i> (%)	No. of subjects with clinical findings <i>n</i>	Normal X-ray findings (%)	Abnormal X-ray findings (%)
No abnormalities	181	164 (91)	17 (9)	42	37 (88)	5 (12)
Hyperplastic rhinitis	123	106 (86)	17 (14)	14	10 (71)	4 (29)
Polypoid mucosa polyps/tumour	14	8 (57)	6 (43)	1	1 (100)	0 (0)
Total	318	278 (87)	40 (13)	57	48 (84)	9 (16)

edly pathological changes compatible with bony destruction and nickel content in nasal mucosa (λ_7) (Table VIII)

Statistical analysis and final equation

Table VIII shows the simple and partial coefficients of correlation between the rhinoscopic scores (Y) and the different explanatory factors (λ_1 , X_2 , λ_7) applied in the model equation. Only tobacco consumption (X_2) and number of years from first employment at the nickel refinery (λ_7) showed a statistically significant correlation to the scores for the rhinoscopic findings, whereas no correlations were found between rhinoscopic scores and working categories (λ_1 , λ_2 , X_3), age (λ_4)

Hence the calculation gave the following final equation

$$Y = 0.279 + 0.00584 \lambda_7 + 0.00131 X_2$$

DISCUSSION

The present clinical study is part of a comprehensive survey on the carcinogenic risk in nickel workers where histological, chemical and histochemical techniques have been applied on different types of samples collected from the same subjects (Torjussen & Haug, 1978; Torjussen & Solberg, 1978; Torjussen et al., 1978; Torjussen & Solberg, 1978, in press). A histopathological pilot study of nasal biopsies revealed carcinoma and epithelial dysplasia in nickel workers with at least 10 years employment in process work (Torjussen & Solberg, 1976, 1978). Planning of the present material was based upon these findings. The hospital patients used as controls were chosen as being convenient subjects for contributing nasal biopsies.

The rhinoscopic examinations and the judgement of the findings were based on the examiner's previous training and experience. Precautions against the influence of bias were taken as far as practically possible. The applied characteristics for evaluating the rhino-

Table VIII Simple and partial correlation coefficients between rhinoscopic scores (Y) from 0 to 3 and some explanatory factors (see text)

Correlation between rhinoscopic score (Y) and	Correlation coefficients ($N=375$)	
	Simple	Partial
Roasting/smelting (Y)	0.08453	—
Electrolysis (Y)	0.03340	—
Non-process work (Y_2)	-0.02319	—
Age in years (X)	0.04909	—
Years from first nickel exposure (Y_3)	0.09645	0.1000
Grams tobacco per week (X_2)	0.10669*	0.10997
$\mu\text{g Ni}/100 \text{ g nasal mucosa } (X)$	0.08365	—

$P < 0.05$

CARCINOMA OCCURRING IN BRANCHIAL CLEFT CYSTS

Annelise S. Kroghdahl

From the Department of Pathology, Rigshospitalet and The Radion Centre, Finsen Institute, Copenhagen, Denmark

(Received October 3 1978)

Abstract In order to find histological data in the differentiation between branchial cleft carcinomas and metastatic carcinomas the specimens from 154 patients with branchial cleft cysts and 7 patients with an isolated tumour in the neck, with inclusion a primary tumour were reviewed and compared with 10 normal lymph nodes. Absence of lymph node structures as peripheral lobulations, interlobular trabeculae and perinodular spaces in branchial cleft cysts, are found valuable for distinguishing primary carcinoma of branchial cleft cyst from metastases. A correct diagnosis of this rare tumour is important in order to avoid overtreatment of these patients, who have good prognosis if treated with surgical excision only.

Branchial cleft cysts are congenital anomalies located along the anterior border of the sternocleidomastoid muscle and occur most frequently in the upper one third of the neck (Dehner 1975). Microscopically the cysts are lined by different types of epithelium. The cyst wall contains varying amount of lymphoid tissue with or without germinal centres.

The fact that the branchial cleft cysts are located in the same region as the deep cervical lymph nodes makes it difficult or impossible to distinguish a primary carcinoma occurring in the epithelium of a branchial cleft cyst from a metastatic lesion.

As the treatment and the prognosis of branchial cleft carcinoma (BCC) and metastatic carcinoma are essentially different and make neoplastic diseases in this region a differential diagnostic problem, a review of BCC which are diagnosed in a 10-year period at the department of pathology, Rigshospitalet was performed.

MATERIAL AND METHODS

The material was obtained from consecutive operations carried out in the period 1967-76 at the department of maxillofacial surgery and the department of otolaryngology, Rigshospitalet, Copenhagen. 161 patients were operated on for a mass in the lateral aspect of the neck with no other primary tumours elsewhere.

The diagnosis of branchial cleft cyst was made in 154 patients. 68 of these patients were men, ages at operation ranging from 19 to 76 years (average 41) and 70 were women, ages ranging from 16 to 73 years (average 33). There were 16 children, ages ranging from 2 to 14 years (average 8). There were 9 boys and 7 girls.

Carcinoma was the diagnosis in 7 patients. 6 of these were men, ages at operation ranging from 53 to 76 years (average 62).

The paraffin sections from all branchial cleft cysts and carcinoma were reviewed histologically. The presence of normal lymph node structures was registered. The specimens from the carcinomas were re-cut and stained with haematoxylin-eosin (Van Gieson-Hansen's stain, periodic acid Schiff (PAS) and silver impregnation.

RESULTS

Benign lesion

When reviewing the 154 branchial cleft cysts a comparison with 10 normal lymph nodes from the same region was performed.

rhinodysplasien. Der Erkenntniswert für die rhinoskopischen Befunde von solch verschiedenen Faktoren wie Arbeitskategorie, Alter, Expositions-dauer, Tabakverbrauch in g/Woche, Nickelgehalt der Nasenschleimhaut wurde durch eine stufenweise Multivariante Regressions-Analyse evaluiert. Nur die Beschäftigungsdauer, die der Nickelraffinerie und der Tabakverbrauch zeigten eine statistisch signifikante Korrelation zu den rhinoskopischen Befunden. Die Röntgenuntersuchungen zeigten wenig charakteristische Befunde. Die chemische Untersuchung der durch die Nickelarbeiter selbstgerollten Zigaretten zeigte einen hohen Nickelgehalt verglichen mit nichtkontaminierten Zigaretten.

REFERENCES

- IARC Monographs on the evaluation of the carcinogenic risk of chemicals to man: Nickel and nickel compounds in cadmium and nickel. Lyon, France: International Agency for Research on Cancer, 1976. Vol. 11, pp. 75-112.
- Kucharin G M. 1970 Occupational disorders of the nose and nasal sinuses in workers of an electrolytic nickel refining plant. *Gig Tr Prof Zabol* 14: 38 (Russ.).
- NIOSH criteria for a recommended standard: Occupational exposure to inorganic nickel. Washington, D.C.: U.S. Department of Health, Education and Welfare, 1977. 282 pp.
- Pedersen E A, Hogetveit A C & Andersen, A. 1973. Cancer of respiratory organs among workers at a nickel refinery in Norway. *Int J Cancer* 1: 32.
- Sunderman F W Jr. 1977. A review of the metabolism and toxicology of nickel. *Am Clin Lab Sci* 7: 377.
- Sunderman F W Jr, Coulston F, Elkhorn, G I, Fellows J A, Mastromatteo E., Reno, H T & Samutz M H. 1975. Nickel. Academy of Sciences, Washington, D.C.
- Tatarskaya, A A. 1960. Occupational diseases of the upper respiratory tract in persons engaged in departments of electrolytic refining of nickel. *Gig Tr Prof Zabol* 6: 35 (Russ.).
- Torjussen W & Solberg L. Å. 1976. Histological findings in the nasal mucosa of nickel workers. A preliminary report. *Acta Otolaryngol* (Stockh) 8: 266.
- Torjussen, W, Andersen, I & Zachariassen, H. 1977. Nickel content in human palatine tonsils. Analysis of small tissue samples by flameless atomic absorption spectrophotometry. *Cf. Chem* 23: 1018.
- Torjussen W, Haug F M & Andersen, I. 1979. Concentration and distribution of heavy metals in nasal mucosa of nickel-exposed workers and of controls studied with atomic absorption spectrophotometric analysis and with Tinman's sulphide silver method. *Acta Otolaryngol* (Stockh) 86: 449.
- Torjussen W & Andersen, I. 1979. Nickel concentrations in nasal mucosa, plasma, and urine in active and retired nickel workers. *Ann Clin Lab Sci* (in press).
- Torjussen W, Solberg, L. Å & Hogetveit A. C. 1979. Histopathological changes of nasal mucosa in nickel workers. A pilot study. *Cancer* (in press).
- Virtue J A. 1972. The relationship between refining of nickel and cancer of the nasal cavity. *Can J Otolaryngol* 1: 37.
- W Torjussen M.D.
Central County Hospital
N-4601 Kristiansand S
Norway

CARCINOMA OCCURRING IN BRANCHIAL CLEFT CYSTS

Annalise S. Krogdahl

From the Department of Pathology Rigshospitalet and The Radium Centre, Finsen Institute, Copenhagen, Denmark

(Received October 3 1978)

Abstract In order to find histological data to the differentiation between branchial cleft carcinomas and metastatic carcinomas, the specimens from 14 patients with branchial cleft cysts and 7 patients with an isolated tumour in the neck with unknown primary tumour were reviewed and compared with 10 normal lymph nodes. Absence of lymph node structures as peripheral lobulations, interlobular trabeculae and perinodular sclerosis in branchial cleft cysts, are found valuable for distinguishing primary carcinoma of branchial cleft cyst from metastases. A correct diagnosis of this rare tumour is important in order to avoid overtreatment of these patients, who have good prognosis if treated with surgical excision only.

Branchial cleft cysts are congenital anomalies located along the anterior border of the sternocleidomastoid muscle and occur most frequently in the upper one third of the neck (Dehner 1975). Microscopically the cysts are lined by different types of epithelium. The cyst wall contains varying amount of lymphoid tissue with or without germinal centres.

The fact that the branchial cleft cysts are located in the same region as the deep cervical lymph nodes makes it difficult or impossible to distinguish a primary carcinoma occurring in the epithelium of a branchial cleft cyst from a metastatic lesion.

As the treatment and the prognosis of branchial cleft carcinoma (BCC) and metastatic carcinoma are essentially different and make neoplastic diseases in this region a differential-diagnostic problem a review of BCC which are diagnosed in a 10-year period at the department of pathology Rigshospitalet, was performed.

MATERIAL AND METHODS

The material was obtained from consecutive operations carried out in the period 1967-76 at the department of maxillofacial surgery and the department of otolaryngology Rigshospitalet, Copenhagen. 161 patients were operated on for a mass in the lateral aspect of the neck with no other primary tumours elsewhere.

The diagnosis of branchial cleft cyst was made in 14 patients. 11 of these patients were men, ages at operation ranging from 19 to 76 years (average 41) and 70 were women, ages ranging from 16 to 73 years (average 33). There were 16 children, ages ranging from 2 to 14 years (average 8). There were 9 boys and 7 girls.

Carcinoma was the diagnosis in 7 patients. 6 of these were men, ages at operation ranging from 53 to 76 years (average 64).

The paraffin sections from all branchial cleft cysts and carcinoma were reviewed histologically. The presence of normal lymph node structures was registered. The specimens from the carcinomas were re-cut and stained with haematoxylin-eosin, Van Gieson-Hansen's stain, periodic acid Schiff (PAS) and silver impregnation.

RESULTS

Benign lesion

When reviewing the 14 branchial cleft cysts a comparison with 10 normal lymph nodes from the same region was performed.

theildysplasien. Der Erkenntniswert für die rhinoskopischen Befunde von solchen verschiedenen Faktoren wie Arbeitskategorie, Alter, Exponierungsdauer, Tabakverbrauch in g/Woche, Nickelgehalt der Nasenschleimhaut wurde durch eine stufenweise Multivariante Regressions-Analyse evaluiert. Nur die Beschäftigungsdauer in der Nickelraffinerie und der Tabakverbrauch zeigten eine statistisch signifikante Korrelation zu den rhinoskopischen Befunden. Die Röntgenuntersuchungen zeigten wenig charakteristische Befunde. Die chemische Untersuchung der durch die Nickelarbeiter selbstgerollten Zigaretten zeigte einen hohen Nickelgehalt verglichen mit nichtkontaminierten Zigaretten.

REFERENCES

- IARC Monographs on the evaluation of the carcinogenic risk of chemicals to man. Nickel and nickel compounds in cadmium and nickel. Lyon, France: International Agency for Research on Cancer, 1976. Vol 11, pp 75-112.
- Kucharik G M. 1970 Occupational disorders of the nose and nasal sinuses in workers of an electrolytic nickel refining plant. *Gig Tr Prof Zabol* 14: 38 (Rus.)
- NIOSH criteria for a recommended standard. Occupational exposure to inorganic nickel. Washington, D.C.: U.S. Department of Health, Education and Welfare, 1977. 282 pp.
- Pedersen E A, Høgetveit, A. C. & Andersen A. 1973. Cancer of respiratory organs among workers at a nickel refinery in Norway. *Int J Cancer* 12: 3.
- Sunderman F W Jr. 1977. A review of the metabolism and toxicology of nickel. *Ann Clin Lab Sci* 7: 377.
- Sunderman F W Jr, Coulston F, Eichhorn G I, Fellows J A, Mastromatteo E, Reno H T & Samitz M H. 1975. Nickel. Academy of Sciences, Washington D.C.
- Tatarskaya, A. A. 1960. Occupational diseases of the upper respiratory tract in persons engaged in departments of electrolytic refining of nickel. *Gig Tr Prof Zabol* 6: 35 (Rus.)
- Torjussen W & Solberg L. Å. 1976. Histological findings in the nasal mucosa of nickel workers. A preliminary report. *Acta Otolaryngol* (Stockh) 82: 266.
- Torjussen W, Andersen, I. & Zachariassen, H. 1977. Nickel content in human palatine tonsils: Analysis of small tissue samples by flameless atomic absorption spectrophotometry. *Clin Chem* 23: 1018.
- Torjussen W, Haug, F. M. S. & Andersen, I. 1973. Concentration and distribution of heavy metals in nasal mucosa of nickel-exposed workers and of controls studied with atomic absorption spectrophotometric analysis and with Timm's sulphide silver method. *Acta Otolaryngol* (Stockh) 86: 449.
- Torjussen W & Andersen, I. 1979. Nickel concentrations in nasal mucosa, plasma, and urine in active and retired nickel workers. *Ann Clin Lab Sci* (in press).
- Torjussen W, Solberg, L. Å. & Høgetveit, A. C. 1979. Histopathological changes of nasal mucosa in nickel workers. A pilot study. *Cancer* (in press).
- Virtue J A. 1972. The relationship between refining of nickel and cancer of the nasal cavity. *Can J Otolaryngol* 1: 37.

W Torjussen M.D.
Central Con. tr. Hospt. I
N-4601 Krustia sand S
Norway

Table I Histological findings in 154 branchial cleft cysts

Structures occurring in branchial cleft cysts	Numbers	Per cent
Normal epithelium	154	100
Thick connective tissue capsule		
No lymphocytes	27	18
Subcapsular sinus	80	52
Medullary sinuses	42	27
Germinal centres	94	61
Thin connective tissue capsule	127	82

The morphology in the lymphatic tissue in lymph nodes was found to differ clearly from the lymphatic tissue in the wall of branchial cleft cysts (Figs 1 and 2). No peripheral lobulation characteristic for the cortical area in lymph nodes was seen in the cysts. Neither inter-nodular trabeculae nor perinodular sinuses were seen in any of the cysts.

Subcapsular sinus, medullary sinus, germinal centres and a thin connective tissue capsule were common features and were seen in 52%, 27%, 61% and 82% respectively of the branchial cleft cysts (Table I). Normal epithelium and a thick connective tissue capsule with varying numbers of lymphocytes were seen only in the cysts. Normal epithelium was seen in all the cysts. A thick connective tissue capsule was found in 18% of the cases.

Malignant lesion

When reviewing the seven carcinomas found in patients with an isolated mass in the neck

and no primary tumour elsewhere, the morphologic differences found in the lymphatic tissue of the branchial cleft cysts and the lymph nodes were used (Table II). Two cases were excluded according to these criteria as being metastatic carcinomas.

As seen in Table II, one case (case III) only shows structures occurring in both BCC and lymph nodes and could not be classified by histological preparations alone, but an aspiration biopsy performed one month before operation showed normal ciliated columnar epithelium cells. This information confirmed the diagnosis as normal ciliated columnar epithelium cells cannot be found in a metastasis from a squamous cell carcinoma. In 4 cases a carcinoma in a wall typical of a branchial cleft cyst, lined by an atypical epithelium could be demonstrated (Figs 3 and 4).

The most important clinical data in the 5 patients with BCC are presented in Table III.

An extensive search for another primary tumour in all patients was negative.

Only one patient (case II) had been treated for a malignant tumour—3 years earlier. It was a well-differentiated squamous cell carcinoma on the right ear. There was no sign of recurrence when he got a carcinoma in the branchial cleft cyst which clinically had been present for 30 years.

None of the patients had metastases at operation. In case IV, two tumours were found, but histologically both were branchial cleft cysts with carcinoma arising in the wall.

Table II The histologic features of the cyst wall in five cases of diagnosed branchial cleft carcinoma

Structures occurring in branchial cleft cysts	Case I	Case II	Case III	Case IV		Case V
				Tumour 1	Tumour 2	
Normal and atypical epithelium	+	+	-	+	+	+
Thick connective tissue capsule	+	-	-	-	+	-
Subcapsular sinus	-	-	+	-	+	+
Medullary sinuses	-	-	+	-	-	+
Germinal centres	-	-	+	+	-	+
Thin connective tissue capsule	-	-	+	-	-	+



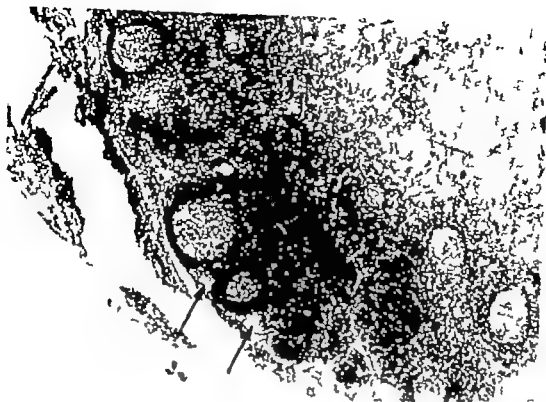

Fig 1 Lymph node showing the characteristic lobulated cortical area. The germinal centres are surrounded by internodular trabeculae and perinodular sinuses indicated by arrows (HE, $\times 35$)

Fig 2 Branchial cleft cyst lined by squamous epithelium with abundant lymphoid tissue and germinal centres in the connective tissue wall. No peripheral lobulation, internodular trabeculae or perinodular sinuses are seen (HE, $\times 35$) (Compare Fig. 1)

Table III Clinical data in five cases of carcinoma in branchial cleft cysts found in a 10-year period from 1967 to 1976

Case no	Case I	Case II	Case III	Case IV	Case V
Age at operation/sex	70/M	76/M	53/F	68/M	57/M
Duration before operation	months	30 years	6 weeks	6 months	12 months
Location in carotid triangle	Right	Right	Left	Left	Left
Finding at operation	Cyst	Cyst	Cyst	Necrotic metastases	Cyst
Treatment in addition to excision	Neck dis		Radiation therapy	Neck dis, radiation therapy	Radiation therapy
Observed later (years) about recurrence or other primary tumours	10 alive	8 alive	3 alive	3 alive	11 alive
Histological diagnosis	Branchial cleft carcinoma	Cystic and solid carcinoma	Branchial carcinoma or metastasis	Possible branchial cleft carcinoma	Possible branchial cleft carcinoma
Histological diagnosis by re-examng	BCC	BCC	BCC	BCC	BCC

The indication for postoperative radiation therapy was the uncertainty of the diagnosis. In one patient (case II) there was a rapidly growing local recurrence after the out-patient removal of the cystic tumour in the neck.

DISCUSSION

The existence of BCC has been disputed and questioned since Martin, Morfit & Ehrlich (1950) reviewed 50 cases published in the world literature and stated that they had not seen a single proven case. For the hypothetical diagnosis of BCC, Martin and his co-workers established four criteria.

(1) The cervical tumour must have occurred somewhere along a line extending from a point just anterior to the tragus of the ear downward along the anterior border of the sternomastoid muscle to the clavicle.

(2) The histological appearance of the growth must be consistent with an origin from tissue known to be present in branchial vestige.

(3) The patient must have survived and have been followed by periodic examinations for at least 5 years without the development of any other lesion which could possibly have been the primary tumour.

(4) The best criterion of all would be the histologic demonstration of a cancer developing in the wall of an epithelial-lined cyst situated in the lateral aspect of the neck.

Since 1950 another 15 cases have been published. Only one case described by Benisch & Som (1973) satisfies all four criteria established by Martin et al. None of the other cases fulfils the third criterion (Bernstein, Scardino, Tomaszewski & Cohen 1976; Collins & Edgerton 1959; Goldschmidt 1961; Hansson & Lindström 1972; Katubig & Damjanov 1969; Rossberg & Rosenmann 1964; Schurting & Arthur 1967; Stackpole & Pearce 1961; Stockdale 1960; Strong & Sommers 1958) but all meet the fourth criterion which Martin and his co-workers themselves regard as being the only absolute proof for the diagnosis of BCC. Two cases described by Lane (1958) lack picture documentation.

In the present material all 5 cases satisfy the first and the second criterion. Cases I and III satisfy the third and all but case III satisfy the fourth criterion.

By reviewing those cases reported after 1950 including the present series, only 2 cases out of 18 cases satisfy all the four criteria (Benisch et al. present series case I). 15 cases out of 18 cases fulfil the fourth criterion. In



Fig 3 Branchial cleft cyst lined by squamous epithelium with epithelial atypia. The cyst wall is infiltrated by carcinoma of low differentiation (arrow) (case II HE, $\times 140$)



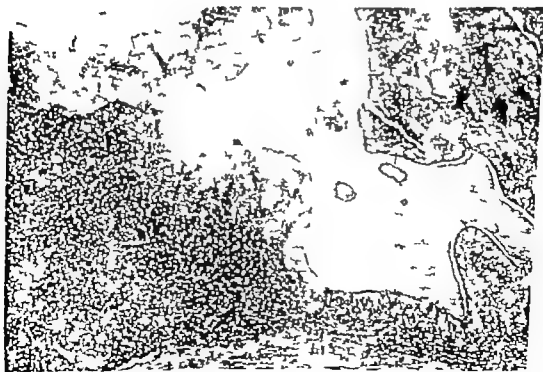

Fig 4 Segment of branchial cleft cyst with papillary squamous cell carcinoma. The cyst wall shows abundant lymphoid tissue with medullary sinuses. No peripheral lobulation, internodular trabeculae and perinodular sinuses are seen (case V HE, $\times 35$)

- Goldschmidt, F. 1961. Zerkymoskopiertes Karzinom in der Wand einer branchiogenen Zyste. *Mische Ohrenheilk.* 31: 335.
- Headrick, J. W. 1967. Occult cancer with cervical lymph node metastasis. I. *Cancer of the Head and Neck* (ed. J. Conley), session 1, pp. 41-45. Butterworth Inc., Washington, D.C.
- Harvor, C. G. & Lindström, J. 1972. Primary branchiogenic carcinoma. Report of a case. *ORL* 34: 82.
- Katubg, C. & Danjanov, J. 1969. Branchial cleft carcinoma. *Arch Otolaryngol* 89: 97.
- Lane, L. S. 1958. Branchiogenic cyst carcinoma. *Am J Surg* 96: 776.
- Martin, H., Moritz, H. M. & Ehrlich, H. 1940. The case for branchiogenic cancer (malignant branchioma). *Ann Surg* 132: 867.
- Rossberg, G. V. & Rosemann, G. 1964. Über das „branchiogene Karzinom“. *Z Laryng Rhinol Otol* 43: 141.
- Schluring, A. & Arthur, J. 1967. Branchiogenic carcinoma does exist. *E. Ear Nose Throat Mon* 46: 752.
- Stackpole, R. H. & Pearson, J. M. 1961. Branchial cleft carcinoma. *Arch Surg* 82: 347.
- Stockdale, C. R. 1960. Branchial carcinoma. Report of a case. *Oral Surg* 13: 136.
- Strong, M. S. & Sommers, S. C. 1958. Branchiogenic carcinoma. *Arch Otolaryngol* 68: 764.
- Amelise S. Krogdahl M.D.
Vikram V. Pandey M.A.
DK-2830 Vikram
Dronowal

view of these well-documented cases I believe that there should be a modification of these criteria.

The location of BCC makes it possible to be mistaken for metastatic carcinoma. Histologically the diagnosis of BCC can be made only when a cyst wall clearly exists without perinodular sinuses, internodular trabeculae and peripheral lobulation. Metastatic cancer must be suspected in all cases where doubt exists.

Isolated tumours in the neck where no primary lesion is found do not preclude a metastatic cancer as cervical metastases with a silent primary lesion occur in about 16% of all cases of cancer in the nasopharynx (Hendrick 1967).

A 5-year survival is an important supplementary information in the retrospective work but has only theoretical importance as the diagnosis of BCC has to be made in the actual situation so that the therapy can be prepared accordingly.

Another primary tumour (Strong et al. case II) developed within five years does not exclude a BCC at the same time. It may be a manifestation of the well-known phenomenon that two tumours in the upper respiratory tract can develop simultaneously or shortly after each other.

Bernstein et al. exclude all cases of well-documented BCC in patients who have received irradiation towards the neck because a possible primary tumour may be fallen within the beam of cancer lethal radiation which does not exclude a BCC.

The treatment of tumours of the neck depends on the histological diagnosis. Metastases from a primary unknown tumour are treated with megavolt radiation while BCC are treated with excision of tumour and perhaps neck dissection. In the present material 4 out of 5 patients with BCC have received postoperative radiation therapy the indication in 3 of the cases was the uncertainty of the diagnosis.

To diagnose BCC the whole cyst must be cut up so that the material includes many

specimens. The most important is to search for remains of normal epithelium.

Germinal centres, medullary sinuses and subcapsular sinus are structures normally occurring in a branchial cleft cyst. On the other hand peripheral lobulation, internodular trabeculae or perinodular sinuses are not found, why the occurrence of these structures excludes the diagnosis of BCC if a cyst wall with normal epithelium does not exist.

Cases where an atypical carcinomatous epithelium lines the cysts comprised for instance of necroses or keratin accumulation must not be mistaken for BCC.

Even if BCC is a rare tumour the diagnosis is important in order to avoid over treatment of these patients who have a good prognosis compared with patients with metastatic cancer. So one cannot wait to establish the diagnosis until all four criteria are fulfilled but must work towards the diagnosis BCC as a pathologic entity.

ZUSAMMENFASSUNG

Um histologische Kriterien zur Unterscheidung von branchiogenen Carcinomen und Carcinommetastasen zu finden, wurden histologische Proben von 154 Patienten mit branchiogenen Cysten und von 7 Patienten mit einem soliden Hals-tumor ohne erkennbaren Primärtumor untersucht und mit 10 normalen Lymphdrüsen verglichen. Auf Grund fehlender Lymphdrüsenmerkmale wie periphere Lobulierung, internoduläre Trabeculae und perinoduläre Sinusoidale in branchiogenen Cysten, ist es dem Autor möglich ein primäres branchiogenes Carcinom von Metastasen zu unterscheiden. Die präzise Diagnose dieses seltenen Tumors ist wichtig, um eine Überbehandlung dieser Patienten zu verhindern, die nach chirurgischer Exzision allein eine gute Prognose haben.

REFERENCES

- Berisch H M & Som M L. 1973 Branchial cleft carcinoma. *Arch Otolaryngol* 98: 208.
- Bernstein A, Scardino P T, Tomaszewski M M & Cohen M H. 1976 Carcinoma arising in a branchial cleft cyst. *Cancer* 37: 417.
- Collins N P & Edgerton M T. 1959 Primary branchial carcinoma. *Cancer* 12: 235.
- Dehner P L. 1973 Jaws and somatic structures of neck. In *Pathology of Infancy and Childhood* (ed J M Kissane) 2nd ed. chap 38 pp 1057-1074. C V Mosby Co. St Louis.

Goldschmidt, F 1961 Zirkumskriptes Karzinom in der Wand einer bronchiogenen Zyste. *Maschr Ohrenheilk* 95 135

Hendrick, J W 1967 Occult cancer with cervical lymph node metastasis. In *Cancer of the Head and Neck* (ed. J Conley) section 1 pp 41-55. Butterworth Inc., Washington, D.C.

Hansson, C. O & Lindström, J 1972. Primary bronchiogenic carcinoma. Report of case. *ORL* 34 82.

Katsberg, C & Denlanov, J 1969 Branchial cleft carcinoma. *Arch Otolaryngol* 89 92.

Laue, L. S 1948 Branchiogenic cyst carcinoma. *Am J Surg* 96 776

Martin, H, Moritz, H M & Ehrlich, H 1940 The case for bronchiogenic cancer (malignant branchioma). *Ann Surg* 132 867

Rosenberg, O V & Rosenzweig, G 1964 Über das „bronchiogene Karzinom“. *Z Laryng Rhinol Otol* 43 141

Schwartz, A & Arthur, J 1967 Bronchiogenic carcinoma does exist. *E Ear Nose Throat Mon* 46 752.

Stackpole, R. H & Pearce, J M 1961 Branchial cleft carcinoma. *Arch Surg* 82 347

Stockdale, C. R. 1960 Branchial carcinoma. Report of case. *Oral Surg* 13 136.

Strong, M S & Sommers, S. C. 1958. Bronchiogenic carcinoma. *Arch Otolaryngol* 68 764

Annelise S. Kroghdahl, M.D.

Viken Vardes 30 A

DK-480 Viken

Norway

INHERITED CONGENITAL BILATERAL ATRESIA OF THE EXTERNAL AUDITORY CANAL CONGENITAL BILATERAL VERTICAL TALUS AND INCREASED INTEROCULAR DISTANCE

N Rasmussen N J Johnsen and J Thomsen

From the University ENT Department Rigshospitalet Copenhagen Denmark

(Received November 4 1978)

Abstract Six out of twenty descendants of a reportedly affected grandfather have congenital bilateral symmetrical and isolated subtotal atresia of the external auditory canal. Four of the six affected descendants have bilateral foot anomalies—two affected cousins having congenital vertical talus. All of the three affected boys in the third generation have increased interocular distance. Short fifth fingers, bilateral single transverse palmar creases, pyloric stenosis and congenital exotropia were found infrequently and are considered coincidental features. Apart from the atresia, oto-rhinolaryngologic examination, mental function, dermatoglyphics, IgA kidney function and heart function of the affected descendants were all normal. The karyotype of four affected descendants examined was normal. An autosomal dominant inheritance with variable expressivity is suggested.

The association of congenital first and second pharyngeal arch malformations with congenital anomalies of the extremities is frequently described in the literature. Some of the cases fit well-defined syndromes (Konigsmark & Gorlin 1976) whereas others seem to occur sporadically (Rapin & Ruben 1976).

The present syndrome—which we could not find described in the earlier literature—reveals an inherited association between congenital bilateral symmetrical and isolated sub-total atresia of the external auditory canal, congenital bilateral foot deformities—especially congenital vertical talus—and an increased interocular distance.

MATERIAL AND METHODS

The interocular distance is described by the formula

$$IP = 0.17 + 0.59 \times IC + 0.41 \times OC$$

(corrected formula, original formula erroneous) where IP = interpupillary distance, IC = inner canthal and OC = outer canthal distance (Feingold & Bossert 1974).

By using an IP/age graph with percentages, an estimate of possible ocular hypertelorism is obtained.

The interocular distance is also expressed by the canthal index = $(IC/OC) \times 100$ (Günther 1933). Both values are given in Table I.

Dermatoglyphics (shown in Table II) are designated according to Holt (1968) and Penrose & Loesch (1970).

Karyotyping was performed using the G-banding technique as well as the reverse-banding technique (Dutrillaux & Lejeune 1971).

The family members will be described according to the numbering in the pedigree (Fig. 1).

I 1 The grandfather died several years ago. He was hard-of-hearing and had something with his feet. Further information is not available. He had been married once earlier.

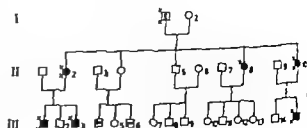

Fig. 1. Pedigree Symbols. ● ■ = examined affected; □ = reportedly affected; ○ = congenital bilateral atresia; ■ = congenital bilateral foot-deformities; ⊗ = mental deficiency.

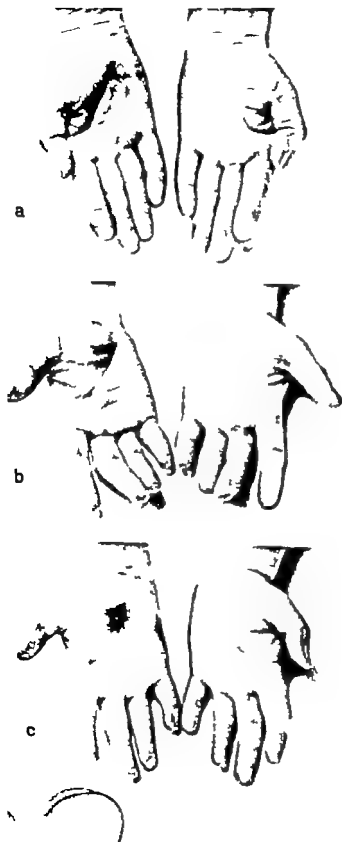

Fig 2 Hands of three family members: (a) III-1 (b) III-2 (c) III-3

Table 1 *Interocular distance of three examined affected family members*

	Age (years)	IC	OC	IP	Per centile	CI
III 1	14	3.7	9.2	6.13	75%	40.2
III 3	10	3.3	9.1	5.85	80%	36.3
III 15	8	3.3	8.3	5.5	75%	39.8

Normal <38<eurypia<4<hypertelorism

present family having no contact with the offspring of this earlier marriage. It has not been possible to trace these descendants.

II 2 Reportedly normal. She too died several years ago and no further information is available.

II 1 The reason for the examination of this non-descendant was a peculiarity of the fifth finger on both hands bearing some resemblance to the fifth fingers of his two affected sons III 1 and III 3 (Fig 2). Apart from this bilateral clinodactyly normal dermatoglyphics were found (Table II).

II 2 A 47 year-old female with congenital bilateral atresia of the external auditory canal and congenital bilateral club foot. Examination

of the hands revealed slight bilateral clinodactyly with normal dermatoglyphics. Normal appearance and position of the pinnae. Normal position of the external auditory canal. No cervical cysts or fistulas. No preauricular pits. No increased interocular distance. Left normal. No heart or kidney defects. No mental retardation. Present hearingloss: TI right 55 dB, TI left 45 dB. Normal bone conduction. She has never been treated for atresia or club foot. Normal karyotype.

II 4 Reportedly normal.

II 5 Reportedly normal.

II 8 A 42 year-old female with congenital bilateral atresia of the external auditory canal. No other deformities are recorded. No mental retardation. The right ear was operated on in 1951 and the left ear in 1954, both at other clinics. From the operation in 1954 it is recorded that the ossicles were normal although the mobility of the malleus was decreased. A reoperation of the left ear was performed at our clinic in 1966. No further information can be gathered from this operation because of the earlier removal of ossicles and severe inflammation. Vestibular function was assessed by rotation and found to be normal. Hearing-loss

Table II *Dermatoglyphics of three examined family members*

w = whorls u = ulnar loops r = radial loops
atd = maximal atd angle

Fingers											
Left					Right					TRC	
V	IV	III	II	I	I	II	III	IV	V		
II 1	w	w	u	r	w	w	w	w	w	183	
III 1	u	w	u	r	u		r	u	w	122	
III 3	u	w	w	w	w	w	w	w	u	164	
Palms											
Left				Right				a-b count			
Loops	Trirad		atd	Loops	Triradil		atd				
II 1	IV V	tt 4	60°	I III V	tt 4	73	77				
III 1	III	tt 4	35°	III	tt 4	37°	69				
III 3	III V	tt 4	68°	III V	tt 4	36	77				



Fig 3 Increased interocular distance and left exotropia in III 1

in 1966: TI right 60 dB TI left, 55 dB Normal bone conduction. She has not been seen at our clinic since 1966

II 10 A 39-year-old female with congenital bilateral symmetrical narrowing of the external auditory canal and congenital bilateral pes excavatus. No increased interocular distance Normal appearance and position of the pinnae Normal position of the external auditory canal. No cervical fistulas or cysts No preauricular pits The ear drums could not be visualized. Impedance audiometry revealed normal middle ear pressures, small middle ear compliances (0.5 cc) bilaterally normal stapedial reflexes in the right ear but absent reflexes in the left Present hearing loss. TI right 70 dB TI left 70 dB Normal bone conduction

III 1 A 14-year-old boy with congenital



Fig 4 Tomography of the temporal bones in III 1 (Arrows indicate bony atresia plate.)

bilateral atresia of the external auditory canal congenital pes excavatus dxt, congenital talus verticalis sin strabismus divergens sin increased interocular distance (Fig. 3 and Table I) and bilateral clinodactyly (Fig. b) Normal

Table 1 Interocular distance of three examined affected family members

	Age (years)	IC	OC	IP	Per centile	CI
III 1	14	3.7	9.2	6.13	75%	40.2
III 3	10	3.3	9.1	5.83	80%	36.3
III 15	8	3.3	8.3	5.5	75%	39.8

Normal <38 <eurypia <4 <hypertelorism

present family having no contact with the offspring of this earlier marriage. It has not been possible to trace these descendants.

II 2 Reportedly normal. She too died several years ago and no further information is available.

II 1 The reason for the examination of this non-descendant was a peculiarity of the fifth finger on both hands bearing some resemblance to the fifth fingers of his two affected sons III 1 and III 3 (Fig. 2). Apart from this bilateral clinodactyly, normal dermatoglyphics were found (Table II).

II 2 A 47 year-old female with congenital bilateral atresia of the external auditory canal and congenital bilateral club foot. Examination

of the hands revealed slight bilateral clinodactyly with normal dermatoglyphics. Normal appearance and position of the pinnae. Normal position of the external auditory canal. No cervical cysts or fistulas. No preauricular pits. No increased interocular distance. Left normal. No heart or kidney defects. No mental retardation. Present hearingloss: TI right 55 dB, TI left 45 dB. Normal bone conduction. She has never been treated for atresia or club foot. Normal karyotype.

II 4 Reportedly normal.

II 5 Reportedly normal.

II 8 A 42 year-old female with congenital bilateral atresia of the external auditory canal. No other deformities are recorded. No mental retardation. The right ear was operated on in 1951 and the left ear in 1954, both at other clinics. From the operation in 1954 it is recorded that the ossicles were normal, although the mobility of the malleus was decreased. A reoperation of the left ear was performed at our clinic in 1966. No further information can be gathered from this operation because of the earlier removal of ossicles and severe inflammation. Vestibular function was assessed by rotation and found to be normal. Hearing-loss

Table II Dermatoglyphics of three examined family members

w = whorls, u = ulnar loops, r = radial loops
atd = maximal atd angle

	Fingers										TRC
	Left					Right					
	V	IV	III	II	I	I	II	III	IV	V	
II 1	w	w	u	r	w	w	w	w	w	w	183
III 1	u	w	u		u	u		u	w	u	122
III 3	u	w	w	w	w	w	w	w	w	u	164
	Palms										a-b count
	Left			Right							
	Loops	Triradial	atd	Loops	Triradial	atd					
II 1	IV V	tr 4	60°	I III V	tr 4	73°					77
III 1	III	tr 4	35°	III	tr 4	37°					69
III 3	III V	tr 4	68°	III V	tr 4	36°					77

Table III Syndromes with bilateral congenital atresia of the external auditory canal

acrobulo-facial dysostosis
acrobulo-dynostosis
akrocrurlo-vertebral dysplasia
marfanoid long arm deletion syndrome
mandibulo-facial dysplasia
cross, mental atresia, and conduction hearing loss
cross, hypertelorism, facial lefting, and conduction hearing loss
malformations, cervical fistulas or nodules, and mixed hearing loss
atresia of the external auditory canal and conduction hearing loss
mandibulo-facial dysplasia
ophthalmic syndrome and mixed deafness
apert's disease of bone
cross, mental, and middle ear anomalies
op ears, macrognathia, and conduction deafness
from B. W. Kozlowski & R. J. Gorlin 1976. <i>Genetic and Metabolic Diseases</i> . W. B. Saunders company Philadelphia, London Toronto

Normal position of the external auditory canals. No cervical cysts or fistulas. No preauricular pits. No known heart or kidney defects. No mental retardation. Hands not examined.

From the age of 2 months he received orthopedic treatment for his foot deformities and was operated on bilaterally at the age of 2 years with good results. At 6 years of age he was submitted to our clinic. X-ray tomography revealed symmetrically narrowed external auditory canals. At the subsequent operation of the right ear the middle ear was found normal except for a malleus fixation. The mental stenosis was only slightly less pronounced than the subtotal atresia found when operating on his cousins. Present hearing loss: TL right 25 dB, TL left, 35 dB. Normal bone conduction. Normal karyotype.

DISCUSSION

The collection of data concerning this family has been rather difficult and is not entirely satisfactory as a consistent examination of all family members has not been possible. One reason is that many of the family members have been extremely reluctant to pass on information which seems to be due to a strong

tendency within the family not to recognize or accept the family disease. Although this might be quite understandable one consequence has been that none of the three affected boys received any audiological treatment before school age. This is not acceptable in Denmark.

Although the material is therefore not altogether satisfactory there is no doubt that the family represents an hereditary syndrome. This is primarily characterized by the finding of congenital bilateral symmetrical and isolated subtotal atresia of the external auditory canal in all of the 6 affected descendants of the affected grandfather.

The incidence of moderate to severe forms of congenital atresia of the external auditory canal has been estimated as 1 in 5 to 70 000 live births (Jafek et al 1975). Of 311 examined atretic auditory canals these authors found only 9 to be isolated. 29% of the patients examined had bilateral atresia. Judging from this American material a cautious estimate would rate the incidence of the present atresia to be around 1 in 1 000 000 live births.

Secondly 4 out of the 6 affected descendants have bilateral foot anomalies—two consins having congenital vertical talus. Based on a Danish material (Becker Andersen & Reimann 1974) the incidence of congenital vertical talus is 1 in 10 000 live births as only 19 patients were recorded with this deformity over a 10-year period out of approximately 70 000 live births a year covered by their clinic.

Finally all of the 3 affected boys in the third generation have an increased interocular distance of the same magnitude though the increase is not sufficient to be defined as ocular hypertelorism.

We find the full syndrome to consist of

- 1 congenital bilateral symmetrical and isolated subtotal atresia of the external auditory canal
- bilateral congenital vertical talus (or possibly other bilateral foot-deformity)
- 3 increased interocular distance although not ocular hypertelorism.

Fig 5 The feet of III 15 at the age of 16 months. (Arrows indicate vertical talus.)

dermatoglyphics (Table II) Normal position and appearance of the pinnae Normal position of the external auditory canal No cervical cysts or fistulas No preauricular pits IgA normal No known heart or kidney defects No mental retardation

He underwent surgery for the talus verticis at the age of 3 months and later at the age of 6 years with moderate effect At the age of 7 he was submitted to our clinic as his hearing impairment was immediately recognized when beginning at school Tomography of the temporal bones revealed both external ear canals to be almost obliterated by a 3 mm wide bony formation the external auditory

canals measuring 2 mm on the right ear 1.5 mm on the left (Fig 4) No other anomalies were revealed by the X ray examination. The right ear was operated twice at the age of seven The middle ear appeared perfectly normal Present hearing loss TI right 24 dB, TI left 45 dB Normal bone conduction Normal karyotype

III 2 Normal hearing normal feet Otherwise not examined

III 3 A 10-year-old boy with congenital bilateral atresia of the external auditory canal pyloric stenosis increased interocular distance (Table I) bilateral clinodactyly and bilateral single transverse palmar crease (Fig 2c and Table II) Dermatoglyphics otherwise rare though normal Normal appearance and position of the pinnae Normal position of the external auditory canal No cervical cysts or fistulas No preauricular pits No known heart or kidney defects No mental retardation

At the age of one month operated on for pyloric stenosis No subsequent problems As in the case of the older brother he was also submitted to our clinic at the age of 7 after having started school His right ear was operated on once at the age of 7 after confirmation by X ray tomography of a symmetric subtotal atresia of the external auditory canals being approximately 2-3 mm wide At the operation a normal middle ear was found except for a slight deformity of the manubrium mallei Present hearing-loss TI right 30 dB; TI left 45 dB Normal bone conduction Normal karyotype

III 4+6 A 20-year-old and a 15-year-old male with severe mental retardation Both had been thoroughly examined as children without finding any physical defects The cause of the mental retardation has not been established

III 5 7 8 9 10 11 12 13 and 14 All are reportedly normal

III 15 An 8-year-old boy with congenital bilateral atresia of the external auditory canal congenital bilateral talus verticis (Fig 5) and increased interocular distance (Table I) Normal appearance and position of the pinnae

CONGENITAL UNILATERAL LOWER LIP PALSY

Takeo Kobayashi

From the Department of Otolaryngology, University of Tokyo, Tokyo, Japan

(Received, October 30 1978)

Abstract. Thirty-nine cases of congenital facial asymmetry in which one corner of the mouth does not dip inward symmetrically with the other are presented. The author has termed this condition congenital unilateral lower lip palsy (CULLP). CULLP was the most frequent condition in congenital facial anomalies seen in our clinic. Complications were purely cosmetic. No functional disorders in pronouncing labial sounds or in suckling were observed. As for pathogenesis, an insufficiency of the unilateral depressor labii inferior muscle is the most likely cause. An important point is that the lower lip does not draw down as normal whereas the contralateral lip is paralyzed. As far as facial asymmetry is concerned, CULLP is a minor deformity. Nevertheless possible association with other anomalies must be seriously considered. In examining patients, especially neonates, as for treatment, selective facial nerve blocking is successfully done in our clinic.

Congenital asymmetry of facial movement in neonates is rather infrequent and has a variety of causes. Among the children referred to our clinic for evaluation of congenital facial paralysis, it was noted that a number did not show the typical features of either a central or complete peripheral paralysis of the face. They had a very limited facial palsy of congenital origin. This special type of palsy has been reported in Japanese journals by the present author as a special entity called congenital unilateral lower lip palsy (CULLP) (Kobayashi 1974, 1975). This condition has not received much attention in otolaryngology thus far.

DEFINITION AND REVIEW OF LITERATURE

CULLP is a minor congenital anomaly affecting the muscle normally employed to draw

down the unilateral lower lip. This condition does not appear to be associated with any evidence of birth trauma.

Marino (1953) described paralysis of the muscle of the chin in the adult. The most frequent cause in his cases was section of the facial nerve branch during incision and drainage for abscess of the angle of the mandible. Other surgery included radical neck dissection and submaxillary gland removal. He also observed obstetric poliomyelitic and cryptogenic cases. Hoefnagel & Penry (1960) reported six cases with a characteristic form of congenital facial paralysis due to unilateral weakness of the lower lip depressor muscles. Subsequently Cayler (1969), McHugh (1969), Verger et al (1970), Pape & Pickering (1972), Nelson & Eng (1972), Perlman & Reisner (1973) and Papadatos et al (1974) reported the same condition using different nomenclature.

CASE MATERIAL

For the last 8 years (1969-77) 39 cases of CULLP have been seen at our facial nerve clinic. During this period 43 cases of congenital anomalies of facial movement were encountered. CULLP was the most frequent. Other known entities were birth trauma, Moebius syndrome and Bonnevie-Ullrich syndrome. The remainder did not fit into any known entity (Table I).

The patients ranged in age from months to 54 years. Twenty-two cases were male and 17 cases were female. Twenty-four patients had CULLP on the left side, 15 on the right. In all

The other congenital defects described within this family must at present be considered to be coincidental.

The mode of inheritance is most likely autosomal dominant with variable expressivity. A recessive mode of inheritance is unlikely due to the rarity of the described traits. An X-linked dominant mode of inheritance seems ruled out by the fact that one daughter in the second generation is reportedly normal but this could be explained by variable expressivity.

Because of the distinct features of the described syndrome and lack of features suggesting relationship to other known syndromes with bilateral congenital atresia of the external auditory canal (Table III) we find this syndrome to be yet another contribution to possible later identification of the chromosomal sites of genes governing the development of the human being.

The presentation of this syndrome finally serves as a reminder of the importance of thorough examination of the entire family as well as of the proband with a congenital malformation.

ACKNOWLEDGEMENTS

Dermatoglyphics and karyotyping using the reverse banding technique was performed by Dr Erik Niebuhr and his staff at the University Institute of Medical Genetics, Copenhagen. His help and advice is very much appreciated. Karyotyping using the G-banding technique was performed by Prof John Philip, Div. of Clinical Genetics, Dept. of Obstetrics and Gynecology YA and Dept. of Pediatrics, Rigshospitalet, Copenhagen. Dr E. Hjalmar Larsen of the Orthopaedic Hospital Copenhagen kindly supplied us with literature and records concerning these patients with congenital vertical talus.

ZUSAMMENFASSUNG

Von 20 Nachkommen eines Mannes, der angeblich unter einer Ohr- und Fußkrankheit gelitten hat, leiden 6 an

einer kongenitalen bilateralen, symmetrischen, isolierten subtotalen Atresie des äußeren Gehörganges. Vier von diesen 6 Nachkommen haben dann bilaterale Fußanomalien und von diesen 4 haben 3 einen kongenitalen vertikalen Talus. In der 3. Generation haben die 3 betroffenen Knaben vergrößerten Interdigitalen Abstände. Obwohl unter den Nachkommen einige Fälle mit lauten 5. Finger bilateraler einzeltransversaler Handgelenksfurche, pyklorer Stenose und kongeniter Exotropie gefunden worden sind, werden diese als zufällig zusammenfallende Befunde beobachtet. Bei den betroffenen Nachkommen sind – abgesehen von den Ohrtraumata – auch die ORL-Untersuchung, als auch der mentale Zustand, der Fingerabdruck, IgA und die Nieren- und Herzfunktion normal. Die Karyotype der 4 betroffenen Nachkommen, die untersucht worden sind, waren normal. Ein autosomal dominanter Erbgang mit variabler Expressivität könnte hier vorliegen.

REFERENCES

- Becker Andersen H & Rasmussen I 1974 Congenital vertical talus. *Acta Orthop Scand* 43 130.
- Dutrillaux B & Lejeune J 1971 Sur une nouvelle technique d'analyse du caryotype humain. *C R Acad Sci [D] (Paris)* 272 2638.
- Feingold M & Bossert W H 1974 Normal values for selected physical parameters, an aid to syndrome delineation. *Birth Defects* 10 (13), 1.
- Glanthier H 1933 Konstitutionsbedingte Anomalien des Augenabstandes und der Interorbitalbreite. *Virchows Arch [Pathol Anat]* 290 373.
- Holt S B 1968. *The Genetics of Dermal Ridges*. Charles C. Thomas, Springfield Illinois.
- Jafek B W, Nager G T, Strife J & Gayler R W 1975 Congenital aural atresia: an analysis of 31 cases. *Trans Am Acad Ophthalmol Otolaryngol* 68 588.
- Kondrachinek W & Gorlin R J 1976. *Genetics of Metabolic Deafness*. Saunders, Philadelphia.
- Penrose L S & Loesch D 1970 Topological classification of palmar dermatoglyphics. *J Neurol Defic* 14 111.
- Rapin I & Ruben R J 1976. Patterns of anomalies in children with malformed ears. *Laryngoscope* 86 1469.

N Rasmussen
University ENT Department
Rigshospitalet
Blegdamsvej 9
DK 2100 Copenhagen
Denmark



Fig 1 Congenital unilateral lower lip palsy (a) Right-sided palsy (b) left-sided palsy

datos *et al* (1974). By contrast Cayler's cases (1969) from a cardiac clinic were predominantly right-sided. According to Perlman the frequency of associated major congenital anomalies cardiac and others may be related to the side of the lesion.

There was no significant sex difference in any of the studies.

Pathology

Which muscle is affected in CULLP? There are four muscles in the sublabial area: M. orbicularis oris, M. depressor anguli oris, M. depressor labii inferioris and M. mentalis (Fig. 7). These muscles are innervated by the marginalis mandibular branch of the facial nerve. Hoefnagel & Penry (1960) speculated

that this condition was due to a unilateral weakness of the mentalis and the depressor labii inferioris. McHugh *et al* (1969) reported weakness of the depressor anguli oris muscle in electrodiagnosis. However no reporters proved their speculations by biopsy or surgery. The present author concludes from visual inspection of patients' appearance and electromyography that the insufficiency of the depressor labii inferioris muscle plays the most important role. However he does not deny that the insufficiency of the other muscles might play some part in CULLP. Fig. 3 shows the apparent difference in muscle activity between the two sides.

There is a variety of degrees of congenital facial asymmetry. CULLP is the most limited



Fig 7 Anatomy of the lower face (Hollanderhead)

Table I *Statistics from Facial Nerve Clinic University of Tokyo Department of Otolaryngology (Jan 1970 to Dec 1977)*

Bell's palsy	254
Hunt's syndrome	67
Trauma	
Accidental	51
Surgical	71
Otitis media	
Acute	4
Chronic	77
Neonatal	
CULLP	39
Birth trauma	
Boonevie-Ullrich syndrome	1
Möbius syndrome	3
Others	4
Polymyositis	7
Tumor	
VII nerve	5
VIII nerve	5
Intracerebral	3
Parotid	6
Leukemia	3
Others	3
Hypocalcemia	
Etiology unknown	34
Hemifacial spasm	101
Others	29
Total	722

cases the abnormality was noticed at birth. There were no difficulties in suckling in early infancy.

No fetotoxic drug intake or maternal rubella was noted during pregnancy. There were no difficult deliveries. In no cases were obstetrical forceps used. No hereditary factor was found.

Concerning the presence of other anomalies (Table II) there were 18 cases of ear anomalies. There were 3 cases of cardiac defects, 2 of delayed speech development and 2 of abnormal minor neurological signs including ipsilateral hemifacial hyperhidrosis, contralateral pyramidal tract signs, anisocoria and abnormal EEG finding. Other abnormalities found in our cases were congenital dislocation of the hip, torticollis, scoliosis, webbed neck, pes valgus and small penis.

One case underwent chromosomal analysis with normal result.

DISCUSSION

Complaint

Patients' chief complaint was an inability to draw down the lower lip unilaterally. At rest, position, facial asymmetry was not noticeable but became evident particularly when crying and laughing. Hence the term asymmetric crying face was reported by Pape & Pickens (1972). Other mimetic movements such as forehead wrinkling, eye closure and pouting were common. An important point is that it is the drawn-down lower lip that is normal and the contralateral lower lip that is paralysed. Occasionally the physicians who referred patients to us misunderstood the involved side. Fig. 1 shows a typical appearance.

Complaints were purely cosmetic. No functional disorders in pronouncing of labial plosive sounds or suckling were noticed. Adult patients were mostly young women, possibly because males only slightly affected by CULLP ignored it.

Frequency—side—sex

Perlman & Reisner (1973) found 41 cases of CULLP among 6360 newborns (an incidence of 0.6%) in Israel. Papadatos et al. (1971) detected 37 cases in 4530 neonates (an incidence of 0.8%) in Greece. Our recent survey revealed 2 cases in 2071 newborns over a 12-month period in Yoneyama Maternity Hospital in suburban Tokyo. The incidence in Japan was lower than abroad.

In our cases the left-sided palsy was more frequent. This finding coincides with the reports of Perlman & Reisner (1973) and Papa-

Table II *Associated anomalies*

Ear anomaly	18
Cardiac defect	3
Abnormal neurological sign	
Delayed speech	2
Congenital dislocation of the hip	1
Torticollis	1
Scoliosis	1
Webbed neck	1
Pes valgus	1
Small penis	1



Fig 5 (a) Before the blocking (b) after the blocking

factor might be involved. However he favored a multifactorial etiology as the monozygous twins among his cases showed discordance.

Association with other anomalies

In 30 out of 39 patients in the present series facial asymmetry coexisted with other anomalies. In three instances cardiac anomalies were found. Cayler (1969) paid special attention to cardiac anomalies and described a "cardio-facial syndrome". According to Cayler the association might be related to the proximity of the hyoid arch to the cardiac primordium and/or to the chronologically close embryonic development of facial innervation and cardiac septation. Further extended survey by Pape & Pickering (1977) revealed an association with urogenital musculoskeletal respiratory gastrointestinal and cardiac anomalies. In

this connection it is suggested that CULLP be used as an index for the presence of congenital malformations.

Treatment

Treatment is rather difficult. If patients or their families do not mind no treatment is necessary. In some children the cosmetic defect lessened with increasing age. It is not clear whether this is due to conscious avoidance of crying and grimacing, which de-emphasizes the imbalance or due to true improvement of muscle force. However treatment is important, especially for the young woman who is psychologically affected by her facial asymmetry. Marino excised a portion of the marginal mandibular branch of the facial nerve of the unaffected side. This is selective neurectomy. Selective myectomy can also be done (Freeman 1964). Through a sublabial incision the depressor labii inferior muscle is excised.

We do a selective facial nerve branch block using evoked electromyography (Totsuka et al 1972). In most cases the block is performed under sedation such as intravenously administered diazepam. With apprehensive patients however endotracheal anesthesia is employed (Figs 4 and 5).

Step 1 A pair of surface electrodes are attached in the infra-auricular region of the affected side. A square wave electrical pulse of 3 msec in duration and of 50 to 80 V intensity is applied through the electrodes and the facial nerve trunk is stimulated percutaneously. A minimal threshold of intensity for eliciting the contraction of the pertinent muscle is then determined. A coaxial needle electrode is inserted into the pertinent muscle and the evoked EMG response is observed on an oscilloscope display.

Step 2 As stimulating needle electrodes a pair of hypodermic needles insulated except for the tip are inserted at possible sites for the peripheral course taken by the nerve branch innervating the pertinent muscle. A pair of needles is singled out and electrical

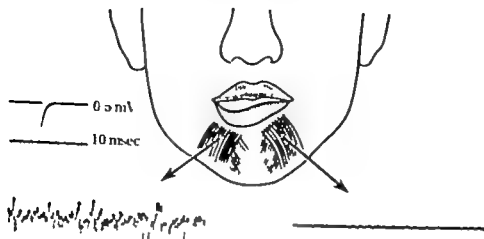

Fig 3 Electromyograph of the depressor labii inferioris muscles.

facial palsy that we have observed. The most difficult point to understand is why the lower lip area is predominantly affected.

Pathogenesis

The present author admits that he is ignorant of the true pathogenesis of this abnormality. Marino (1953) reported cases due to obstetrical trauma. However this trauma usually has a favorable prognosis and is therefore not likely to be the cause of CULLP which has an unfavorable prognosis.

Congenital absence of a single muscle is not uncommon. The pectoralis major, gastrocnemius, serratus posterior and abdominalis are often absent. McHugh et al (1969) reported a rare case with the absence of the frontalis and orbicularis oculi muscles in which he did a biopsy but did not find any muscle fibers. He described this as agenesis. Nelson & Eng (1972) speculated that congenital hypoplasia of the depressor anguli oris muscle might provide an explanation for the entity currently under discussion.

In the present cases anomalies of the external ears were found in 18 cases. In one of these cases chromosomal analysis was performed and showed no abnormality. However Cayler

(1969) observed chromosomal aberration in three cases and postulated that CULLP might be due to subclinical viral infection occurring in the mother during the fifth week of pregnancy. Though no abnormalities during pregnancy were identified by careful history taking in the present series, some doubt might have influenced the fetus during the developmental period of the facial musculature. In Thalidomide babies and maternal rubella syndrome, maxillofacial anomalies involving the lower half of the face motivated by the marginal mandibular branch are frequently found (Peet 1971, Nager 1971, d'Avignon & Barr 1964).

Perlman & Reisner (1973) discussed the hereditary factor. In his series three patients had an incidence of facial asymmetry in more than one family member. Papadatos et al (1974) observed that 13 out of 74 parents were affected and suggested that the hereditary



Fig 4 Selective facial nerve branch blocking. S. stimulator.



Fig 5 (a) Before the blocking; (b) after the blocking.

factor might be involved. However he favored a multifactorial etiology as the monozygous twins among his cases showed discordance.

Association with other anomalies

In 20 out of 39 patients in the present series facial asymmetry coexisted with other anomalies. In three instances cardiac anomalies were found. Cayler (1969) paid special attention to cardiac anomalies and described a 'cardio-facial syndrome'. According to Cayler the association might be related to the proximity of the hyoid arch to the cardiac primordium and/or to the chronologically close embryonic development of facial innervation and cardiac septation. Further extended survey by Pape & Pickering (1977) revealed an association with urogenital musculoskeletal respiratory gastrointestinal and cardiac anomalies. In

this connection it is suggested that CULLP be used as an index for the presence of congenital malformations.

Treatment

Treatment is rather difficult. If patients or their families do not mind no treatment is necessary. In some children the cosmetic defect lessened with increasing age. It is not clear whether this is due to conscious avoidance of crying and grimacing, which de-emphasizes the imbalance, or due to true improvement of muscle force. However treatment is important especially for the young woman who is psychologically affected by her facial asymmetry. Marmo excised a portion of the marginal mandibular branch of the facial nerve of the unaffected side. This is selective neurectomy. Selective myectomy can also be done (Freeman 1964). Through a sublabial incision the depressor labii inferior muscle is excised.

We do a selective facial nerve branch block using evoked electromyography (Totanka et al 1972). In most cases the block is performed under sedation such as intravenously administered diazepam. With apprehensive patients however endotracheal anesthesia is employed (Figs 4 and 5).

Step 1 A pair of surface electrodes are attached in the infra-auricular region of the affected side. A square wave electrical pulse of 3 msec in duration and of 50 to 80 V intensity is applied through the electrodes and the facial nerve trunk is stimulated percutaneously. A minimal threshold of intensity for eliciting the contraction of the pertinent muscle is then determined. A coaxial needle electrode is inserted into the pertinent muscle and the evoked EMG response is observed on an oscilloscope display.

Step 2 As stimulating needle electrodes a pair of hypodermic needles insulated except for the tip are inserted at possible sites for the peripheral course taken by the nerve branch innervating the pertinent muscle. A pair of needles is singled out, and electrical

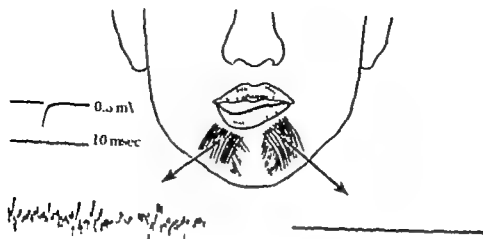

Fig 3 Electromyography of the depressor labii inferior muscles.

facial palsy that we have observed. The most difficult point to understand is why the lower lip area is predominantly affected.

Pathogenesis

The present author admits that he is ignorant of the true pathogenesis of this abnormality. Marino (1953) reported cases due to obstetrical trauma. However, this trauma usually has a favorable prognosis and is therefore not likely to be the cause of CULLP, which has an unfavorable prognosis.

Congenital absence of a single muscle is not uncommon. The pectoralis major, gastrocnemius, serratus posterior and abdominalis are often absent. McHugh et al (1969) reported a rare case with the absence of the frontalis and orbicularis oculi muscles, in which he did a biopsy but did not find any muscle fibers. He described this as agenesia. Nelson & Eng (1972) speculated that congenital hypoplasia of the depressor anguli oris muscle might provide an explanation for the entity currently under discussion.

In the present cases, anomalies of the external ears were found in 18 cases. In one of these cases, chromosomal analysis was performed and showed no abnormality. However, Cayler

(1969) observed chromosomal aberration in three cases and postulated that CULLP might be due to subclinical viral infection occurring in the mother during the fifth week of pregnancy. Though no abnormalities during pregnancy were identified by careful histology, taking in the present series some "noise" might have influenced the fetus during the developmental period of the facial musculature. In Thalidomide babies and maternal rubella syndrome, maxillofacial anomalies involving the lower half of the face innervated by the marginal mandibular branch are frequently found (Peet 1971; Nager 1971; d'Avignon & Barr 1964).

Perlman & Reisner (1973) discussed the hereditary factor. In his series, three patients had an incidence of facial asymmetry in more than one family member. Papadatos et al (1974) observed that 13 out of 74 patients were affected and suggested that the hereditary



Fig 4 Selective facial nerve branch blocking. S. stimulus

- Nager G T 1971 Congenital aural atresia: anatomy and surgical management. *Birth defect original article series* 7: 33
- Nelson, K. B & Eng, G. D 1972. Congenital hypoplasia of the depressor anguli oris muscle: differentiation from congenital facial palsy. *J Pediatrics* (St Louis) 81: 16
- Papadatos, C, Alexiou D, Nicolopoulos, B, Mikropoulos, H & Hadzigeorgiou E 1974 Congenital hypoplasia of depressor anguli oris muscle: A genetically determined condition. *Arch Dis Child* 49: 977
- Pope, A. E. & Pickering, D 1972. Asymmetric crying. *Lancet*: An index of other congenital anomalies. *J Pediatrics* 81: 1
- Reed, E. W 1971 *Congenital Absence of the Ear* chap 1 General considerations. Livingstone
- Reisman, M & Reissner, S. H 1973 Asymmetric crying faces and congenital anomalies. *Arch Dis Child* 48: 627
- Totsuka O, Kobayashi T, Hirose, H & Fumazaka, S. 1972. Selective facial nerve branch blocking. *Arch Otol* 95: 360
- Verger P, Golliard, J M, Sandler B, Lalgie, J L. & Eschepasse P 1970 Paralyse faciale congénitale partielle limitée à la musculature labiale inférieure. *Rev Pediatr* 6: 397
- Takeo Kobayashi
University of Tok Faculty of Medicine
Dept of Otolaryngology
Hongo Bunko o-ku
Tok 113
Japan

stimulation is applied while observing the evoked EMG response. If the tips of the needles are at some distance from the nerve branch the threshold for evoking the response will be high. Successive pairs of needles are then selected and the corresponding thresholds are determined. When an evoked response is obtained with a minimum intensity of stimulation it can be concluded that the tip of one of the electrodes being sampled is closest to the branch.

Step 3 Approximately 2 ml of 5% phenol in glycerin is injected through chosen needle electrode during continued observation of evoked responses on an oscilloscope display. If the block is effective the amplitude of the evoked response will gradually diminish and finally disappear when electrical stimulation is again given via surface electrodes to the nerve trunk.

Diagnosis differential diagnosis

CULLP is easily recognizable in newborns. The asymmetry is most conspicuous on crying. EMG study shows diminished voluntary activity. Electrical silence or sparse low voltage units are detected in the depressor labii inferior muscle. No neurogenic pattern is observed. According to Nelson & Eng (1972) nerve excitability may be elevated and conduction latency may be prolonged.

Central nuclear and peripheral facial palsy due to a variety of causes should always be differentiated. Other important diseases which should be ruled out are macrostomia first and second arch syndrome and Treacher Collins syndrome.

Terminology

This condition has been given a variety of names in the earlier literature. Since no definite conclusion has been made concerning the defective muscle the author feels that congenital unilateral lower lip palsy (CULLP) is the most suitable at the present time. In CULLP the word palsy includes not only

genuine palsy of the nerve but muscle insufficiency in a broad sense. In this connection the term congenital unilateral lower lip insufficiency syndrome might also be employed.

ACKNOWLEDGEMENT

The author is grateful to Drs T. Kikuchi, M. Chino and M. Higunashi, University of Tokyo, and Dr A. S. U. S. Naval Regional Medical Center at Yokosuka, their valuable help in this study.

ZUSAMMENFASSUNG

Neununddreißig Fälle mit angeborener Gesichtslähmung wurden dargestellt, bei denen sich ein Mund nicht symmetrisch mit dem andern abwärts bewegt. Autor bezeichnete diesen Zustand als „angeborene einseitige Unterlippenlähmung (CULLP)“. CULLP ist häufigste Fall bezüglich Gesichtsanomalien der in unserer Klinik beobachtet wurde. Beschwerden waren rein motorischer Art. Funktionelle Störungen bei der Aussprache von Lippenlauten oder beim Stillen saugen waren nicht beobachtet. Bezüglich der Pathogenese ist Insuffizienz des einseitigen M. depressor labii inferior wahrscheinlich. Wichtig ist, daß die gegenüberliegende Lippe normal und die gegenüberliegende Lippe paralytisch ist. CULLP stellt sowohl es die Gesichtssymmetrie betrifft, eine geringfügige Mißbildung. Mögliche Assoziationen zu anderen Anomalien werden jedoch ernsthaft bei der Untersuchung von Patienten insbesondere Neugeborenen, in Erwägung gezogen. Behandlung wird in unserer Klinik erfolgreich seit der Blockieren von Gesichtsnerven durchgeführt.

REFERENCES

- Cayler G G 1969 Cardiofacial syndrome. Congenital heart disease and facial weakness: a hitherto unrecognized association. *Arch Dis Child* 44: 69.
- d'Avignon M & Barr J 1964 Ear abnormalities in cranial nerve palsies in Thalidomide children. *Am J Otol* 80: 136.
- Freeman B S 1964 *Facial Palsy in Reconstructive Plastic Surgery* (ed J H Converse) vol. 3 chap. 1. Saunders, Philadelphia.
- Hofmeier D & Penry J K 1960 Partial facial paralysis in young children. *New Engl J Med* 262: 1126.
- Kobayashi T 1974 Congenital unilateral lower lip palsy (a tentative designation). *J Internal Medicine* (in Japanese) 34: 867.
- Kobayashi T 1975 Congenital unilateral lower lip palsy. *Pediatric Japan* (in Japanese) 16: 808.
- Marino H 1953 Paralysis of the muscles of the chin. *Surg Gynecol Obstet* 96: 433.
- McHugh H E, Sowden K A & Levitt M N 1964 Facial paralysis and muscle agenesis in the newborn. *Arch Otolaryngol* 89: 157.

Table I The values of the maximum resting zone of the pharyngo-oesophageal sphincter together with the extent of the sphincter in normal and laryngectomized patients respectively (The patient numbers refer to Table II)

	Normal values Mean \pm S.D. 8 normal subjects	Individual values of 3 laryngectomized patients		
		No. 10	No. 12	No. 15
Maximum resting sphincter tone	22.4 \pm 9.6 mmHg	3.2 mmHg	7.6 mmHg	4.8 mmHg
Extent of sphincter region	3.3 \pm 1.3 cm	3.8 cm	4.8 cm	2.5 cm

METHOD

Both the patients and the volunteers were subjected to manometric investigation of the pharyngo-oesophageal sphincter. In addition the patients were given a voice test.

The pressure measurements were carried out with a continuously perfused low-compliance system with three side holes corresponding to the pressure registering parts of the catheter. In the normal subjects registration was carried out of the maximum resting tone of the sphincter as well as of the extent of the sphincter region. The corresponding sphincter parameters were also registered in the patients as far as it was possible to demonstrate a high pressure zone corresponding to the pharyngo-oesophageal sphincter. Each parameter was registered five times. The pressure measurements were carried out as described by Roed Petersen (1978).

All the patients took part in the voice test, which consisted of reading of a standard text containing 220 syllables. The reading was recorded on tape with registration of the reading speed. The intelligibility of the tape recording was evaluated by all three of the present authors using the following grades based on the quality and having no regard to the speed of reading: good (IV) middle (III) poor (II) unintelligible (I).

RESULTS

A well defined zone with increasing resting tone corresponding to the pharyngo-oesophageal

geal sphincter was registered in all the normal subjects. The normal values calculated as mean values and standard deviation based on the mean values of the individual subjects are shown in Table I.

It was only possible to register a sphincter tone in 3 of the 17 laryngectomized patients; the values for these 3 patients are also shown in Table I. In the remaining 14 patients a resting pharyngo-oesophageal sphincter pressure was recorded similar to the intra-oesophageal pressure.

The results of the voice test are shown for the individual patients in Table II and III. At the same time the patients using a vibrator are indicated as well as those troubled by dysphagia.

DISCUSSION

As stated in the survey of Diederich & Youngstrom (1966) of a laryngeal speech the generally accepted hypothesis is that the neoglottis in laryngectomized patients is situated in the pharyngo-oesophageal sphincter. However, this hypothesis was first rendered probable following electromyographic studies carried out by Shipp in 1970.

Shipp (1970) studied 18 laryngectomized patients by measuring the activity of the inferior pharyngeal muscle during air insufflation and during phonation. During glossopharyngeal air injection which was employed by 17 of the patients muscle activity was registered which could be interpreted as an ex-

THE PHARYNGO-OESOPHAGEAL SPHINCTER AFTER LARYNGECTOMY

A Manometric Investigation

Karsten Roed Petersen Karsten Jorgensen and Bent Ivan Larsen

The Institutes of Surgery and Otorhinolaryngology Odense University Odense Denmark

(Received October 23 1978)

Abstract The function of the pharyngo-oesophageal sphincter in patients subjected to total laryngectomy has been evaluated by manometric measurement and the results related to the patient's ability to speak with an oesophageal voice as well as to the occurrence of dysphagia. Seventeen totally laryngectomized patients were studied. The intelligibility of the patient's oesophageal voice was classified according to the scale: good (group IV) middle (group III) poor (group II) and unintelligible (group I). The manometric investigation was carried out with a continuously perfused low compliance system with three side holes, and the results of the patient investigation were compared with those from a normal material. It was possible in three patients only to demonstrate a resting tone corresponding to the pharyngo-oesophageal sphincter. The pressure was lower in these patients than in the normal material. No correlation was found between any of the three parameters: sphincter pressure intelligibility and the presence of dysphagia.

The importance of the pharyngo-oesophageal sphincter for the development of an intelligible oesophageal voice in patients subjected to laryngectomy has been previously studied in a number of investigations by means of radiography. In addition a few investigations have been reported during recent years concerning manometric measurement of the sphincter region in these patients (Reichbach et al 1970 Sandberg 1970 Månsson & Sandberg 1974). Attention has also been given to the possibility that the dysphagia which can occur in laryngectomized patients can be attributed to a dysfunction of the sphincter (Schobinger 1958 Sandberg 1970).

The object of the present investigation has been to determine whether it is possible to

demonstrate by means of manometric measurement a correlation between the resting tone of the sphincter the patient's ability to develop an intelligible oesophageal voice and the possible presence of dysphagia.

MATERIAL

The total material comprises 20 patients who during the period 1971 to 1977 were subjected to laryngectomy following primary radical therapy for cancer of the larynx. Two of the patients were unable to complete the manometric examination owing to dyspnoea and bronchial asthma, respectively; a further patient refused to take part in the investigation. The average age of the remaining 17 patients (all men) was at the time of investigation 61 years (range 19–74 years) and the average period of observation 3 years and one month (range 6 months – 6½ years). Twelve of the patients had developed the ability to use oesophageal voice while the other 5 patients had to use a vibrator. Two of the patients were inconvenienced by pharyngo-oesophageal dysphagia with a feeling of food stuck in the throat but without this giving rise to any loss of weight. Both of these patients used a vibrator.

The normal material consisted of 8 volunteers (6 men and 2 women) having no gastro-oesophageal disease; their average age was 53 years (range 51–67 years).

tion to the normal material were included in the groups II, III and IV. The patient in group II used a vibrator. Of the 14 patients in the material who had no demonstrable resting tone, 4 used a vibrator: the distribution of these 4 patients was 3 in group I and one in group II. Of the remaining 12 patients who were able to produce an intelligible oesophageal voice, 8 belonged to group IV, 3 to group III and one to group II. Thus the present work does not differ from the other manometric investigations with regard to the results of the pressure measurements inasmuch as we also find that the pharyngo-oesophageal sphincter tone is reduced or absent after laryngectomy. On the other hand we find no correlation between pressure and the quality of the oesophageal voice or the lack of ability to develop such a voice. This must be interpreted in the following manner: that a low pressure in the sphincter is an enhancing element but not a sufficient basis for the patient to learn to speak with an oesophageal voice. It must be accepted on the basis of the work of Shipp (1970) that patients are able to develop voluntary control of the pharyngo-oesophageal sphincter which is of importance for the development of the voice. Thus a low sphincter pressure and the ability to develop voluntary control of the sphincter are prerequisites of an intelligible oesophageal voice.

In our material 2 of the patients (1.4%) were inconvenienced by dysphagia. Schönbinger (1958) found in comparison a frequency of 74% among 42 patients while Sandberg (1970) had a frequency of 5% (one patient of 20). This patient suffered from dysphagia and had manometric signs of pharyngo-oesophageal sphincter spasm. Furthermore he was unable to speak with an oesophageal voice. Sandberg (1970) concluded that difficulty in swallowing occurring after laryngectomy appears to be of lesser importance with regard to the patient's nutritional condition, but that the basic disturbance in the swallowing mechanism can explain why the patient is unable to develop an intelligible oesophageal voice. We

found in agreement with Sandberg (1970) that the 2 patients who were troubled by dysphagia both belonged to group I but in contrast to Sandberg's patient ours had practically no sphincter tone. We are thus unable to confirm the theory of a causal relationship between dysphagia and absence of the ability to develop an oesophageal voice as a result of sphincter spasms.

ZUSAMMENFASSUNG

Mittels einer „low-compliance“-Dreipunktsanometrie mit kontinuierlicher Perfusion wurde die Funktion des pharyngo-oesophagealen Sphinkters in 17 total laryngotomierten Patienten beurteilt anhand einer normalen Kontrollgruppe. Außerdem wurden Dysphagiehäufigkeit und Verständlichkeit der erworbenen Oesophagussprache den Ergebnissen der Druckmessungen gegenübergestellt. Die Verständlichkeit der alaryngealen Sprache wurde wie folgt unterteilt: gut verständlich (Gruppe IV) mittel-mäßig (Gruppe III) schlecht (Gruppe II) und nicht verständlich (Gruppe I). Bei nur drei der Patienten ließ sich ein Ruhetonus nachweisen: diese Druckwerte waren wesentlich niedriger als die der Kontrollgruppe. Es konnte kein Zusammenhang zwischen dem drei Parametern Sphinkterdruck, Verständlichkeit der alaryngealen Sprache und Dysphagiehäufigkeit nachgewiesen werden.

REFERENCES

- Diederich, W. M. & Youngstrom, K. A. 1966. *Alaryngeal Speech*. Charles C. Thomas, Springfield, Ill.
- Månsson, L. & Sandberg, M. 1974. Manometry of the pharynx and the esophagus in relation to laryngectomy. *J. Franc. Otorhinolaryngol.* 3, 737.
- Reichbach, E. J. & Warren, C. S. 1970. Esophageal manometrics in the postlaryngectomy patient. *Gastroenterology* 58, 987.
- Road-Petersen, K. 1978. Manometric investigations of the pharyngo-oesophageal sphincter. In press. (Dan Med Bull).
- Samuel, P. & Adams, F. G. 1970. The role of oesophageal and diaphragmatic movement in alaryngeal speech. *J. Laryngol.* 90, 1105.
- Sandberg, N. 1970. Motility of the pharynx and esophagus after laryngectomy. *Acta Otolaryngol. (Stockh.)*, 263, 1-4.
- Schönbinger, R. 1958. Spasms of the cricopharyngeal muscle as cause of dysphagia after total laryngectomy. *Arch. Otolaryngol.* 67, 271.
- Shipp, T. 1970. EMG of pharyngo-oesophageal musculature during alaryngeal voice production. *J. Speech Hear Res.* 13, 184.
- A. Road-Petersen
Carl Plougs Vange 3
DK 5230 Odense M, Denmark

Table II *The intelligibility of the oesophageal voice of 17 totally laryngectomized patients divided into four groups (as described in the text)*

The numbers of syllables per second in those cases where the voice was intelligible whether the patient used a vibrator or whether they suffered from dysphagia are also shown

Pat no	Intelligibility group	No of syllables per second	Vibrator	Dysphagia
1	IV	4.2		
2	IV	2.5		
3	IV	9		
4	IV	3.2		
5	IV	2.6		
6	II	3.0	+	
7	IV	2		
8	III	1.7		
9	I	-	+	+
10	III	2.0		
11	I	-	+	+
12	II	1.1	+	
13	III	1.6		
14	IV	2.7		
15	IV	1.9		
16	II	0		
17	I	-	+	

pression of either distension during air insufflation or as being caused by muscle contraction. The contraction could occur either at the same time as the glossus pressure was performed or afterwards in such a manner that the contraction in the latter case involved a proximal closure of the air column. A single patient insufflated air by swallowing during which time an electromyographic pattern was registered corresponding to ordinary swallowing. During phonation contraction complexes occurred which showed considerable variation between the individual patients but the main principle was still present that the patients with a good oesophageal voice were able to carry out a more differentiated contraction than patients with a poorly developed voice.

The importance of the pharyngo-oesophageal sphincter with regard to alaryngeal speech has also been discussed by Samuel & Adams (1970) who using x ray examination demonstrated that after one syllable has been spoken a segment of the distal oesophagus collapses

at the same time as the diaphragm is elevated and the neoglottis closes. This is repeated on average three times after which the patient is able to fill the oesophagus with air. These investigations thus support the assumption that the pharyngo-oesophageal sphincter has an independent function during alaryngeal speech.

Sandberg (1970) and Månsson & Sandberg (1974) found by using manometric measurements with a fluid filled non perfusing cath and intermittently perfusing catheter respectively that the resting tone of the pharyngo-oesophageal sphincter was reduced postoperatively in relation to the preoperative value. However one of Sandberg's patients suffered from spasms of the pharyngo-oesophageal sphincter postoperatively. This patient has not been able to learn to speak with an oesophageal voice the cause being considered to be spasms of the sphincter.

Reichbach & Winans (1970) studied 13 laryngectomized patients manometrically by means of a continuously perfused system. The authors found by comparing these patients with a normal material that the resting tone of the pharyngo-oesophageal sphincter was significantly reduced postoperatively. They also found that patients with a good oesophageal voice had a significantly lower sphincter pressure than patients with a poor oesophageal voice. The authors explained this as being dependent on that air intake which they considered as being the most difficult part of alaryngeal speech was easier to carry out with a low sphincter pressure. This is in full agreement with the fact that air intake occurs frequently by means of inhalation or injection (glossal or glossopharyngeal pressure) against a passive sphincter and only in rare cases does this take place by swallowing during which the sphincter relaxes (Diederich & Youngerstrom 1966).

Only three of the laryngectomized patients in the present material had a demonstrable resting tone corresponding to the pharyngo-oesophageal sphincter. These 3 patients were those in whom the sphincter tone was reduced in n

THE VASCULAR SUPPLY OF THE ENDOLYMPHATIC SAC

H. Rask Andersen

From the Department of Otolaryngology University Hospital Uppsala and Department of Human Anatomy University of Uppsala, Sweden

(Received January 29 1979)

Abstract The vascular anatomy of the endolymphatic sac in guinea pigs was examined following intravascular injection of silicone rubber (Microfil). Methacrylate resins of low viscosity (Microc) was used to obtain vascular corrosion casts for scanning electron microscopy which allowed more accurate differentiation between arteries and veins. The extensive vascular system around the sac comprises both arteries and veins as well as lymphatic vessels. The arterial supply is derived mainly from the posterior meningeal artery in the posterior cranial fossa. In some cases small artery also leads to the sac from the posterior vestibular artery in the labyrinth (in 7 of the 35 animals investigated). It courses together with the vein of the vestibular aqueduct along the walls of the endolymphatic duct. The blood is drained over the meningeal portion of the endolymphatic sac. The sac becomes lodged in rich network of capillaries, venules, veins and a few small arteries. A few venous trunks from both sac walls fuse with the vein of the vestibular aqueduct, which drains blood from the vestibule to the sigmoid sinus. Scanning electron microscopy also revealed numerous anastomosing vessels within bone channels, adjacent bone marrow sinuses, which also probably contribute to the vascular supply of the endolymphatic sac.

Although the vascular structure of the inner ear has been studied extensively (Eichler 1892 Siebenmann 1894 Shambaugh, 1903 Nabeya, 1974 Smith 1954 Axelsson 1968 Hansen 1971) the blood vessels of the endolymphatic sac have received scant attention. It was previously believed that the endolymphatic sac was only surrounded by venous ramifications anastomosing on the one hand with the labyrinthine vessels and on the other with the sigmoid sinus through the vein of the vestibular aqueduct.

In human embryos the endolymphatic sac is encased in a bony capsule. The plexus which

becomes resolved into a few main channels connected with branches of the original network (Streeter 1916). The most constant channel to have developed through the plexus is the vein of the vestibular aqueduct which is present in most mammals. This vein and the inferior cochlear vein provide dual venous drainage of the labyrinth. In man the vein of the vestibular aqueduct collects blood from the utricle and the semicircular canals (Fig. 1 from Siebenmann 1894) and runs separately from the endolymphatic duct in a bony canal originally named the *accessory canal of the vestibular aqueduct* (Fig. 2A, B, C). In recent years this canal has been called the *paravestibular canal* (PVC) (Ogura & Clemis, 1971; Wilbrand et al. 1974; Stahle & Wilbrand 1974) and has been shown to contain a minute artery (Ogura & Clemis 1971; Stahle & Wilbrand 1974).

Obstruction of the labyrinthine artery causes rapid disintegration of the organ of Corti as well as histopathological changes in the vestibular membranous labyrinth (Perlmann et al. 1959). The endolymphatic sac however remains intact, except for its liquid contents which become more proteinaceous and acidophilic. The reason for this is believed to be that this portion of the labyrinth receives tributaries from the posterior meningeal artery (PMA) in the posterior cranial fossa (Bast &

Address for offprints: Department of Otolaryngology University Hospital S-750 14 Uppsala, Sweden.

SUBSCRIBE TO

Acta Oto-Laryngologica

and you will keep abreast with the latest developments in this field of medicine

Acta Oto Laryngologica will bring you brief up-to-date articles on the subject from university departments and other research centres throughout the world. Short preliminary reports on important findings are published promptly.

Acta Oto Laryngologica only publishes articles which have been carefully examined by the editors.

Supplements are supplied free to all subscribers.

Acta Oto-Laryngologica is published on a non profit basis.

In 1979 Vols. 87-88 consisting of 6 issues each will be published.

Subscription price per year/2 volumes Sw. Kr. 300.00

(approx. US \$73.50) including free supplements and postage.

Editor: C. A. Hamberger M.D.

Karolinska Sjukhuset, Fack, S-104 01 Stockholm 60 Sweden

Send your order to-day to

The Almqvist & Wiksell Periodical Company

P.O. Box 62, S-101 20 Stockholm, Sweden



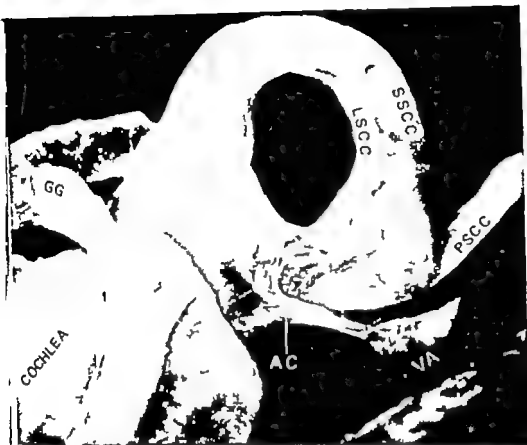

Fig 2A Plastic mould. Human right ear. The accessory canal (AC) starts superiorly to the proximal end of the vestibular aqueduct (VA). (The bony labyrinth has been macerated and filled with plastic medium.) Abbreviations:

SSCC superior semicircular canal, PSCC posterior semicircular canal, LSCC lateral semicircular canal, GG geniculate ganglion, FC facial canal, CC common crus, CA cochlear aqueduct.

absolute ethanol and finally cleared in methyl salicylate (wintergreen oil). The bones were then inspected in a stereomicroscope (Wild-Heerbrugg M15) and photographed in a light microscope (Wild-Heerbrugg M20).

Micro-cast preparation

To distinguish arteries from veins, a further 20 guinea pigs were perfused with methacrylate resin of low viscosity (Mercox Japan Vilene Company Ltd, Tokyo, Japan) to obtain vascular corrosion casts for scanning electron microscopy (SEM). Except for slight modifications the procedure was the same as described by Hodde et al (1977) and as given in the general instructions from the Mercox manu-

facturer. To ascertain that the fixation was satisfactory for proper imprinting of the corrosion cast, at least 200 ml of 2.5% glutaraldehyde solution in 0.1 M Sørensen's phosphate buffer pH 7.4 was injected and to prevent vasoconstriction, a solution of 2% procaine chloride was also injected prior to the perfusion with methacrylate resin. In order to study the degree of vascular anastomosis with the surrounding bone vessels, the petrous bone around the sac was macerated in 20% KOH but otherwise kept intact. After maceration the preparations were rinsed in redistilled water, air-dried and covered with gold in a Polaron SEM coating unit E5000 at 1.2 kV and 10 mA for 4 min. Finally the specimens

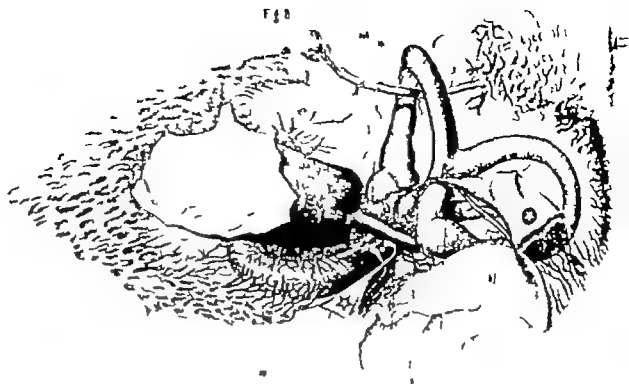

Fig 1 Drawing of a right human bony labyrinth demonstrating the vestibular (○) and cochlear (●) aqueducts and their accessory canals (from Siebenmann, 1890)

Anson 1949) In the guinea pig (Smith 1953) as well as in the pig embryo (Shambaugh 1903) a small artery which branches from the posterior vestibular artery (PVA) in the labyrinth and courses with the endolymphatic duct inside the vestibular aqueduct has also been described

As there is reason to believe that the endolymphatic sac plays a significant part in the normal inner ear metabolism and that disturbances of its function may lead to labyrinthine disorders it would seem of crucial importance to examine its vascular anatomy and to determine whether and if so how it is supplied arterially with blood. This may also have implications during various surgical operations on the endolymphatic sac (Arenberg et al 1977)

The present investigation was therefore undertaken to study the vascular system of the endolymphatic sac

MATERIAL AND METHODS

Silicone rubber (Microfil) injection

Thirty five healthy pigmented guinea pigs weighing 200 to 300 g were used. They were anaesthetized with sodium pentobarbital (Nembutal) and heparinized through the femoral vein. The thoracic cavity was opened and the aorta was clamped above the diaphragm. A cannula was then inserted through the left ventricle and the vascular system was perfused with warm saline solution until the fluid flowing out through the right atrium became clear. Microfil 122 (Canton Biomedical Products Boulder Colo. USA) was then infused into the ascending aorta at a pressure of 25–150 mmHg. The indic capillaries were inspected to check whether the filling was complete. The temporal bones were removed and fixed overnight in 10% formalin dehydrated through a series of graded ethanols and



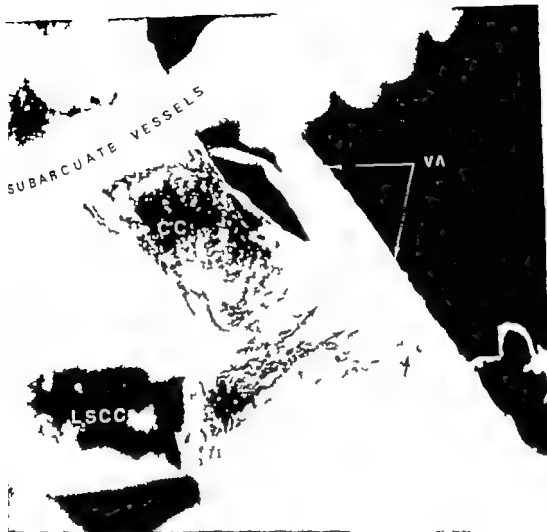

Fig. 2C Plastic model of right human labyrinth, anterior view. Several small channels (black arrow) draw some of the vestibular blood through the vein of the vestibular aqueduct, which courses within the ac-

cessory canal of the vestibular aqueduct. This canal is seen medial to the aqueduct (VA). For other abbreviations, see Fig. 2A.

different regions: each vascular area was then related to the length of the region rather than to its subepithelial tissue area, and mean values for the different regions were calculated.

FINDINGS

Vascular injections

By dehydration of the soft and bony tissue and clearing in wintergreen oil, the specimens became partially transparent and the three-dimen-

sional outline of the vascular tree was clearly defined. The specimens were filled to various degrees. Some showed complete capillary filling, but most of them were incompletely filled. One striking observation was that despite incomplete injection in some cases, with total lack of intralabyrinthine filling, the vessels of the endolymphatic sac were often well outlined. At SEM of vascular corrosion casts the surface imprints of the arteries and veins were seen to have a typical pattern (Figs 4A-F and

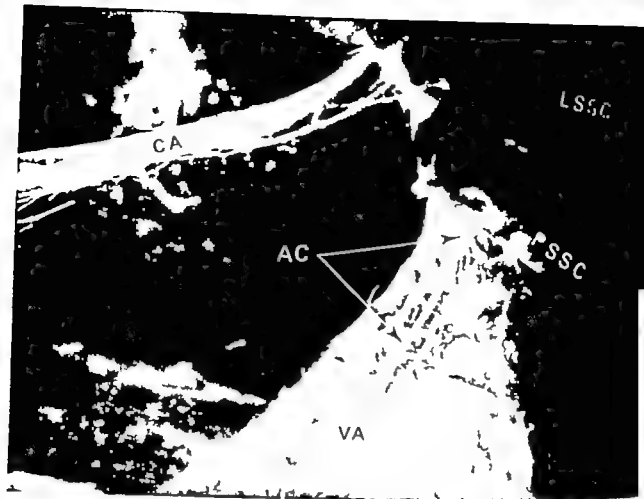

Fig 2B Plastic mould of a right human labyrinth. Inferior view illustrating the peripheral widening of the vestibular aqueduct. The accessory canal (AC) joins the

aqueduct at its intermediate portion. For other abbreviations see Fig. A.

were examined in a scanning electron microscope (JEOL JSM U3).

Histological sectioning

Ten guinea pigs were perfused with 2% glutaraldehyde and 1% formaldehyde in 0.1 M Sørensen's phosphate buffer pH 7.4, 850 mosmol and 0.05 M Na-cacodylate buffer pH 7.4, 830 mosmol. In 5 animals the temporal bones were decalcified and fixed in a solution of 0.1 M Na EDTA, 2.5% glutaraldehyde and 0.05 M Na-cacodylate pH 7.2–7.4, 900 mosmol for 2 months while in the other 5 animals the entire sac was removed from the petrous pyramid and immersed in the perfusion fixative for 24 h, post fixed in 1% osmium tetroxide, dehydrated in alcohol and propylene oxide, embedded in Epon 812 (Luft 1961),

trimmed and sectioned on an LKB Ultratome. Serial sections of the sac were made both perpendicular and parallel to its longitudinal axis by rough cutting (sections 1–2 μ m). Every 10th section was stained for light microscopy with toluidine blue or 1% paraphenylenediamine. Ultrathin sections (500–800 Å) were also made and contrasted with uranyl acetate and lead citrate and examined in JEOL 100 B electron microscope. In order to get an idea of the vascular density in the different parts of the sac, the vascular area was then calculated on histological sections by means of a mesural ocular and an optical scale (1/100 mm). Differences in the epithelial morphology served as guidance for the subdivisions of the sac. Owing to the large differences in the width of the perisaccular connective tissue in the



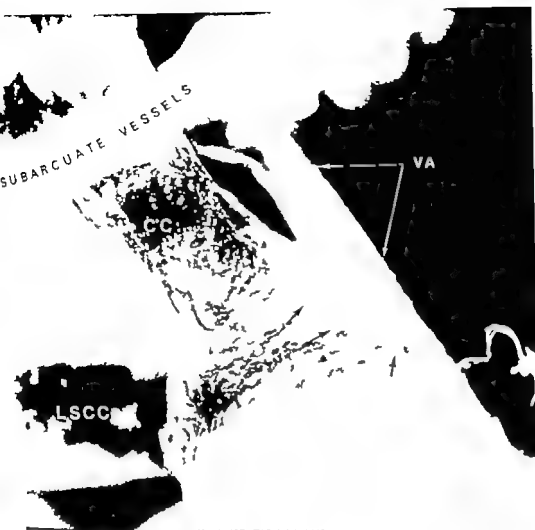

Fig. 1. Plastic mould of right human labyrinth, showing the vascular supply. Several small black arrows point to the end of the subarcuate aqueduct. Back corners within the ac-

cessory canal of the vestibular aqueduct. This canal is seen medial to the aqueduct (VA). For other abbreviations, see Fig. 2A.

in regions each vascular area was then divided into the length of the region rather than the epithelial tissue area and mean values for different regions were calculated.

FINDINGS

Vascular injections

Hydration of the soft and bony tissue and filling in with Wintergreen oil the specimens became partially transparent and the three-dimen-

sional outline of the vascular tree was clearly defined. The specimens were filled to various degrees. Some showed complete capillary filling, but most of them were incompletely filled. One striking observation was that despite incomplete injection in some cases, with total lack of intralabyrinthine filling the vessels of the endolymphatic sac were often well outlined. At SEM of vascular corrosion casts the surface imprints of the arteries and veins were seen to have a typical pattern (Figs. 4A-F and

5) which allowed accurate differentiation between the two types of vessels. The arteries displayed oval depressions which were surrounded by a furrow and whose long diameter lay in the longitudinal axis of the vessel. A characteristic imprint is shown in Fig. 5B where the PMA and arterioli radiating to the sac are seen. Corresponding veins displayed a surface pattern with round depressions more randomly distributed (Fig. 5F). Differences in the surface structure on the casts corresponded to different endothelial outlines in the arteries and veins. Usually there was no characteristic surface pattern on vessels with a diameter of less than 6–8 μm .

The entire endolymphatic sac was surrounded by a dense vascular network which received branches from the PMA (Fig. 4A). The PMA entered the posterior cranial fossa close to the jugular vein, crossed the sigmoid sinus and broke up into a number of small branches. Some of them supplied the sac from the medial and distal directions. The PMA was accompanied by two meningeal veins which sometimes anastomosed with the sac vessels. The radiating arterioli which supplied the sac were about 20–50 μm in diameter and soon divided into capillaries (6–7 μm) over the sac. In 7 of the 35 animals a small artery arose from the posterior vestibular artery near the common crus and accompanied the vein of the vestibular aqueduct inside the bony aqueduct. It extended to the intermediate sac (Fig. 3B).

Anastomoses were observed between periaqueductal bone marrow sinusoids and perisaccular vessels. The perilabyrinthine bone marrow usually extended between the posterior semicircular canal and the vestibular aqueduct lying close to the anterior surface of the aqueduct. At SEM many small openings of bony canals were demonstrated on the anterior surface of the vestibular aqueduct where blood vessels emerged (Fig. 4C) and microfil injection verified these direct communications between sac and bone marrow vessels inside the vestibular aqueduct (Fig. 3B).

The principal vascular supply and the distri-

butory pattern of the endolymphatic sac vessels in the guinea pig are shown in Fig. 3C. The small arterial branch from the PMA can be seen. There is a dual arterial supply and centrally directed venous drainage towards the midportion of the sac. Its folded epithelium is invested in an extensive vascular network which by histology is also a prominent and characteristic feature of this area.

Histology

The relative vascular supply (vascular area/tissue length) of the different morphological regions of the endolymphatic sac was measured on serial sections and is plotted in a diagram in Fig. 6. The width of the perisaccular connective tissue in these regions is also shown. The most vascularized zone of the endolymphatic sac was its intermediate area around the operculum of the vestibular aqueduct. The proximal sac was less vascularized than the distal sac. The width of the perisaccular tissue layer was directly related to the degree of vascular supply except for the region of the endolymphatic duct where the vascularization was poor in relation to the well developed surrounding loose tissue.

The endolymphatic duct was accompanied by the vein of the vestibular aqueduct which was sometimes split up into two or three venules. In addition a small artery from the PVA sometimes coursed together with the vein. The proximal sac displayed capillaries and some thin walled venules which increased in number distally. In this region numerous small bony vascular channels contributed to the vascular supply.

The intermediate sac exhibited a complex pattern of vascularization being richly supplied with different kinds of vessels (Fig. 7A–D). In this area a large number of thin-walled irregular veins of varying size were predominant. Their irregular shape was clearly demonstrated by SEM of the vascular corrosion casts (Fig. 4D). Many small arteries and capillaries were also revealed by this method in this area of the endolymphatic sac (Fig. 4).

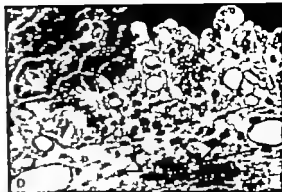

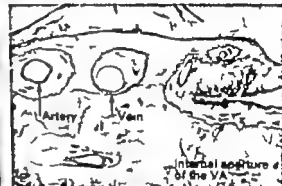

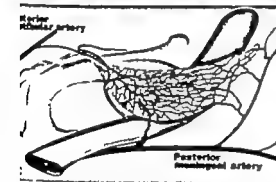

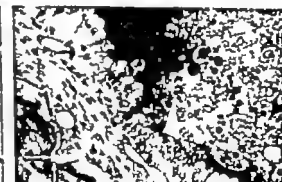

Fig 3A Guinea pig, right ear. Demonstration of the rich vascular plexus surrounding the endolymphatic sac by intravascular injection of silicone rubber. The bone tissue has been made transparent in methyl salicylate.

Fig 3B Guinea pig, left ear. Serial processing as in Fig 3A, showing the left vestibular aqueduct, which after clarification of the bone tissue is seen to house both an artery and a vein.

Fig 3C Basic pattern of the vascular supply of the endolymphatic sac in the guinea pig. The sac overlies the uproot sinus and receives arterial tributaries medially and distally in branches from the posterior meningeal artery (PMA). A small artery reaches the proximal sac from the labyrinth and the posterior vestibular artery (PVA). It courses with the vein of the vestibular aqueduct parallel to the endolymphatic duct. Blood is drained in the central direction to the intermediate portion of the sac into the sin of the vestibular aqueduct down to the uproot sinus. The extensive vascular anastomoses in surrounding bony channels are indicated.

Fig 3D Histological section showing part of the intermediate sac, its rugose epithelium free cells and the numerous perisaccular vessels. The capillaries are lying close to the epithelial layer while the thin-walled veins are situated peripherally. Guinea pig, paraphenylenediamine staining, phase contrast microscopy 400.

Fig 3E Histological section demonstrating the vein of the vestibular aqueduct (right) and the artery of the endolymphatic duct near the internal (vestibular) aperture of the vestibular aqueduct. Guinea pig, paraphenylenediamine staining, phase contrast microscopy 250.

Fig 3F Histological section at the intermediate portion of the endolymphatic sac showing opening of a vascular bony channel into the vestibular aqueduct. Serial sections demonstrate direct communication with the periaqueductal bone marrow sinuoids. Note the large number of subepithelially situated free cells as well as the numerous freely flowing cells in the endolymphatic space. Guinea pig, toluidine staining, 500.



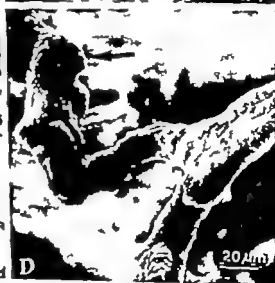

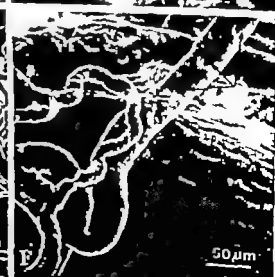

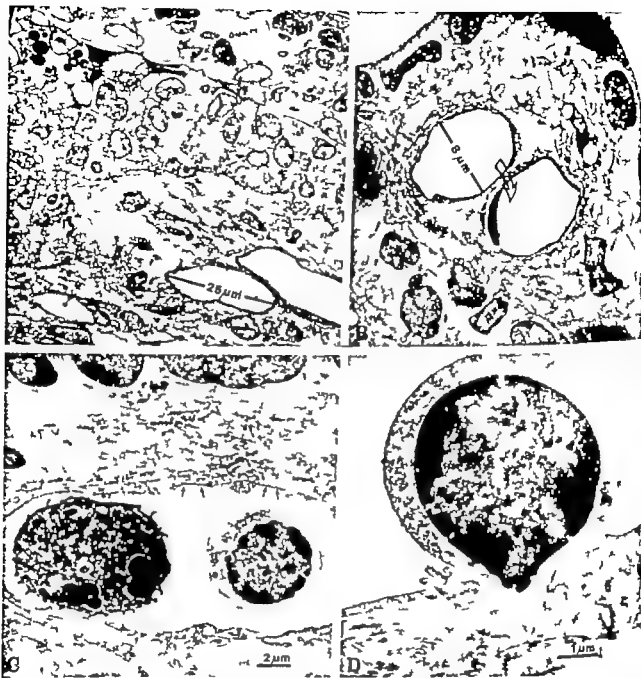

Fig 7A-D Transmission electron microscopy (TEM) of endolymphatic sac vessels: intermediate portion in the guinea pig. (A) The intermediate sac epithelium is highly specialized and the loose perisaccular tissue contains numerous irregularly shaped thin-walled veins $\times 1400$. (B) Vascularized epithelial buds with capillary loops in a connective tissue core were frequently observed $\times 3400$. (C) A thin-walled perisaccular vessel. The endothelial

wall has numerous pores (arrows) covered by a thin membrane. The vessel contains a polymorphonuclear leucocyte (left) and a lymphocyte (right) and a flocculent precipitate of plasma. $\times 6000$. (D) Lymphocyte diapedesis through the endothelial walls of the perisaccular veins was a common finding. Serial sections demonstrate a passage through the endothelial cell into the perisaccular connective tissue rather than between cells $\times 15000$.

thelial walls (Fig 7C D). High resolution microscopy revealed lymphocyte and monocyte diapedesis (with a suggestion of pseudopods too) through the vascular wall and migra-

tion into the perisaccular tissue. Lymphocytes were also found subepithelially between epithelial cells and in the endolymphatic space.

Lymph vessels

Lymph vessels were scattered along the sub-epithelial tissue of the sac. They were tenuous and irregular built up of a slender endothelial cell layer without a basal lamina, which made them easy to distinguish from veins which were often situated nearby. They were most easily observed in the areolar tissue in the medial wall of the intermediate sac at the external aperture of the vestibular aqueduct. A collection of small lymph vessels (5–20 μ m) formed a fine network in a spongy connective tissue layer containing long, stellate reticular cells and a few bundles of collagen fibres. The lumina of the lymph vessels often contained a proteinaceous precipitate and numerous white blood cells.

DISCUSSION

Arterial blood reaches the endolymphatic sac from two directions. The PMA which is a branch of the external carotid artery supplies the intermediate and distal sac with many (2–10) small radiating arteries. In addition a small artery from the labyrinth supplies the endolymphatic duct and proximal sac. This is a branch of the PVA which in turn arises from the labyrinthine artery. The existence of this branch was verified histologically. It was not invariably observed which may have been due to incomplete injection or to the fact that it is an anatomic variant which is not always present. It seems to be of minor importance for the vascular supply to the sac as it is so finely calibred and furthermore despite poor filling of intralabyrinthine vessels in some cases the vessels of the endolymphatic sac were well outlined provided the PMA was adequately perfused. Anson & Bast (1949) described a similar artery in man arising from the PMA and coursing with the endolymphatic duct for a short distance. The branch described in this paper seems to run in the opposite direction but it cannot be ruled out that anastomoses exist between labyrinthine and meningeal arteries through the vestibular

aqueduct, which could constitute an additional contribution to the arterial supply of the membranous labyrinth.

The endolymphatic sac is a metabolically active structure. In studies on the protein metabolism of the inner ear comparisons of the turnover rates of different structures of the inner ear have revealed that the synthetic activity of the intermediate sac is higher than that of the stria vascularis and the planum semilunatum but lower than that of the cochlear ganglionic cells (Koburg et al. 1967). There is intense enzymic activity (Ishii et al. 1966; Schilitze & Haubrich, 1966) and the cells of the mid-portion have many morphological characteristics indicating high cellular activity. The sac capillaries have extremely thin walls and often exhibit endothelial pores indicative of fluid transport (Lundquist 1965). In the present investigation by using SEM of vascular corrosion casts numerous arteries which split up and supply the active epithelium around the endolymphatic sac were clearly demonstrated. Also the extensive folds of epithelium in the sac contain cores of vascular connective tissue with capillaries arranged as loops as described earlier by Bast & Anson (1949). The complex plicate structure will therefore be surrounded by an extensive vascular system which seems consistent with its supposed function of reabsorption of water, electrolytes and high molecular substances.

The highly vascularized loosely textured connective tissue which is found exclusively around the proximal and intermediate portions of the endolymphatic sac is probably of great significance for the proper functioning of the sac. Hallpike & Cairns (1938) noted that the area of the perinuclear connective tissue was diminished in patients with Meniere's disease and Zechner & Altmann (1969) described extensive fibrosis of the perisaccular framework in some cases particularly in patients with Meniere's disease and to a lesser extent in healed labyrinthitis. The areas of areolar connective tissue were absent and the vascularization was definitely diminished. Such changes

may be due to vascular disturbances primarily affecting the arterial sac supply or they may be a secondary phenomenon due to increased endolymphatic pressure causing compression of tissue against the bony aqueduct. If an arterial supply is indispensable for normal functioning of the sac and a vascular organization similar to that in the guinea pig exists in man, an operation such as ligation of the external carotid artery could jeopardize the nutritional supply of the sac and lead to functional disturbances. However, the small arterial branch from the labyrinth may establish an important anastomosis under such circumstances.

This dual arterial supply and the fact that this portion of the labyrinth is nourished from a branch other than the vertebral arterial system (PMA) which in turn is a branch of the external carotid artery is interesting. Portions of the external carotid artery develop early as a remnant of a small part of the first aortic arch. It is therefore possible that the arterial anastomoses over the sac walls may constitute an embryonic remnant of the early connections between the external and internal arterial systems.

The most prominent type of blood vessel encountered around the endolymphatic sac is the thin walled irregular sinusoid like vessel. This type of vessel is unique to the inner ear and they have been classified as sinusoids (Lundquist et al. 1971). However, they seem to belong to the venous side of the vascular tree, anastomosing freely with the bone marrow sinusoids and allowing the passage of fluid, metabolites and free cells across its endothelial wall. According to the original description of sinusoids the term should be restricted to those vessels in the liver, spleen and endocrine organs with a specific histogenesis. The sac vessels are probably structurally differentiated venules and veins adapted to fit a specific function exerted by the endolymphatic sac tissue.

It is inevitable to discuss the function of the endolymphatic sac vessels in relation to the

origin of the free luminal cells of the sac. A striking property of the endolymphatic sac is its great ability to phagocytose, exerted both by epithelial cells and free luminal cells (Güdel, 1927; Andersen, 1948; Lundquist, 1965). In contrast to other areas of the membranous labyrinth, the lumina of the proximal and intermediate portions of the sac contain numerous white blood cells and histiocytes whose origin and fate are unknown. Histological serial sections in this investigation showed a simultaneous occurrence of luminal cells, increased endolymph stainability and increased vascularity of the proximal perisaccular tissue. The freely floating cells of the sac probably derive from its perisaccular tissue and sac epithelium rather than from inside the labyrinth (Schätzle & Haubrich, 1966). The rich vascular network surrounding the sac, comprising both the perisaccular vessels and bone marrow sinusoids, seems able to provide the endolymphatic space with a multitude of these free cells.

This may imply that the perilymphatic space, especially the periaqueductal bone marrow space which is connected to the vestibular aqueduct, is important for the proper functioning of the endolymphatic sac. This observation is clinically relevant since it has been found in a tomographic study that in most patients with Meniere's disease the periaqueductal pneumatization of bone marrow space of the pyramid is either absent or sparse as compared with a group of healthy individuals and that this absence or sparsity reduces the tomographic visibility of the vestibular aqueduct (Stahlé & Wilbrand, 1974).

ACKNOWLEDGEMENT

This work was supported by grants from the Swedish Medical Research Council, Project No. B77 17X, 1968-69 and the Medical Faculty, University of Uppsala.

ZUSAMMENFASSUNG

Die Gefässanatomie des Sacculus endolymphaticus beim Menschen. Die Gefässanatomie des Sacculus endolymphaticus beim Menschen. Die Gefässanatomie des Sacculus endolymphaticus beim Menschen.

ren wurde angewandt, um Korrosionsgefäßabgüsse für Raster-Elektronenmikroskopie zu bekommen, womit eine genauere Unterscheidung zwischen Venen und Arterien erzielt wurde. Das ausgedehnte Gefäßsystem um den Saccus herum enthält sowohl Arterien als auch Venen und Lymphgefäße. Die Gefäßversorgung kommt hauptsächlich von der inneren Seite posterior der hinteren Schadelgrube. Eine kleine Arterie erreicht den Saccus nach von der erstbark posterior im Labyrinth (bei 7 von 35 untersuchten Tieren). Sie verläuft genau parallel mit der Vene des Aquaeductus vestibuli entlang der Wandung des Ductus endolymphaticus. Der Blutstrom geht über den intermediären Abschnitt des Saccus und knipst diesen mit einem dichten Netz von Kapillaren, Venolen, Venen und einigen kleinen Arterien. Einzelne Venenäste von der Saccuswandung verzweigen sich mit der Vene des Aquaeductus vestibuli welche das Vestibulum bildet in den Sinus sigmoides dringt. Mit der Raster-Elektronenmikroskopie konnten auch zahlreiche Gefäßanastomosen mit benachbarten Knochenmarksinus oder knöchernen Gefäßkanälen dargestellt werden. Diese Verbindungen tragen ausschließend zur Gefäßversorgung des Saccus endolymphaticus bei.

REFERENCES

- Andersen, H. C. 1948. Passage of trypan blue into the endolymphatic system of the labyrinth. *Acta Otolaryngol* (Stockh.) 36: 273.
- Arnsberg, I. K., Rank Andersen, H., Wilbrand, H. & Ståhle, J. 1977. The surgical anatomy of the endolymphatic sac. *Arch Otolaryngol* 103: 1.
- Axelsson, A. 1968. The vascular anatomy of the cochlea in guinea pig and man. *Acta Otolaryngol* (Stockh.) Suppl. 43.
- Bast, T. H. & Arnold, B. J. 1949. *The temporal bone and the ear*. Charles C. Thomas, Springfield, Illinois.
- Eichler, O. 1892. Anatomische Untersuchungen über die Wege des Blutstromes im menschlichen Ohrlabyrinth. *K. sächs. Ges. d. Wiss. Bd. 18. Abhandl. Math. Phys. Class.*
- Gould, S. R. 1977. The circulation of endolymph. *Am. J. Anat.* 79: 57.
- Hallpike, C. S. & Cairns, H. 1938. Observations on the pathology of Meniere's syndrome. *J. Laryngol.* 53: 623.
- Hansen, C. C. 1971. Vascular anatomy of the human temporal bone. I. II. III. *Arch. Klin. Exp. Ohren. Nase. Kehlkopfheilkd.* 200: 83.
- Hodde, H. C., Miodonski, A., Bakker, C., Veitman, W. A. M. 1977. Scanning electron microscopy of microcirculation with special attention on arteriovenous differences and application to the rat cochlea. I. Scanning electron microscopy. 1977 vol. II. Proceedings of the Workshop on Biomedical Applications SEM and General Organ Systems.
- Ishii, T., Schervier, H. & Balogh, I. 1966. Metabolic activities of the endolymphatic sac: An enzyme histochemical and autoradiographic study. *Acta Otolaryngol* (Stockh.) 62: 61.
- Koburg, E., Hanbrich, J. & Kernback, B. 1967. Autoradiographische Untersuchungen zum Stoffwechsel des Ductus und Saccus endolymphaticus. *Acta Otolaryngol* (Stockh.) 64: 146.
- Luft, J. H. 1961. Improvements in epoxy resins embedding methods. *J. Biophys. Biochem. Cytol.* 9: 409.
- Lundquist, P. G. 1965. The endolymphatic duct and sac in the guinea pig. An electron microscopic and x-perimental investigation. *Acta Otolaryngol* (Stockh.), Suppl. 201.
- Lundquist, P. G. 1976. Aspects on endolymphatic sac morphology and function. *Arch. Otolaryngol* 212: 231.
- Nabeysa, D. A. 1923. A study in the comparative anatomy of the blood vascular system of the internal ear in mammalia and in homo. (Jap.) *Kioto Acta Scholae Med.* 6: 1.
- Ogura, Y. & Clemens, J. D. 1971. A study of the gross anatomy of the human vestibular aqueduct. *Ann. Otol.* 80: 813.
- Perlman, H. B., Kanoni, R. S. & Fernandez, C. 1959. Experiments on temporary obstruction of the internal auditory artery. *Laryngoscope* 63: 591.
- Schäfer, W. & Hanbrich, J. 1966. Über die Verteilung von Chylolokates, Estern und Eiweißbausteinen im Saccus endolymphaticus des Meer-Schwammes. *Arch. Klin. Exp. Ohren. Nase. Kehlkopfheilkd.* 186: 373.
- Shambaugh, G. E. 1903. *The distribution of blood vessels in the labyrinth of the ear of the sea scrofa domestica*. Vol. 10. Univ. of Chicago Press, Chicago.
- Siebenmann, F. 1890. *Die Korrosionsanatomie des menschlichen Labyrinthes der menschlichen Ohre*. J. F. Bergmann, Wiesbaden.
- Siebenmann, F. 1894. *Die Blutgefäße im Labyrinth des menschlichen Ohres*. J. F. Bergmann, Wiesbaden.
- Silverstein, H. 1966. Biochemical and physiologic studies of the endolymphatic sac in the cat. *Laryngoscope* 76: 498.
- Smith, C. A. 1953. The capillaries of the vestibular membranous labyrinth in the guinea pig. *Laryngoscope* 63: 87.
- Ståhle, J. & Wilbrand, H. F. 1974. The para-vestibular canaliculi. *Can. J. Otolaryngol* 3: 26.
- Streeter, G. L. 1916. The vascular drainage of the endolymphatic sac and its topographic relation to the transverse sinus in the human embryo. *Am. J. Anat.* 19: 67.
- Wilbrand, H. F., Rank Andersen, H. & Gehrmann, D. 1974. The vestibular aqueduct and the para-vestibular canal. An anatomic and roentgenologic investigation. *Acta Radiol* (Diagn.) 15: 337.
- Zechner, G. & Altmann, F. 1969. Histochemical studies of the human endolymphatic duct and sac. *Pract. Otolaryngol* 31: 65.

Dr H. Rank Andersen
ENT-Department
Akademiska sjukhuset
S-750 14 Uppsala
Sweden

may be due to vascular disturbances primarily affecting the arterial sac supply or they may be a secondary phenomenon due to increased endolymphatic pressure causing compression of tissue against the bony aqueduct. If an arterial supply is indispensable for normal functioning of the sac and a vascular organization similar to that in the guinea pig exists in man, an operation such as ligation of the external carotid artery could jeopardize the nutritive supply of the sac and lead to functional disturbances. However, the small arterial branch from the labyrinth may establish an important anastomosis under such circumstances.

This dual arterial supply and the fact that this portion of the labyrinth is nourished from a branch other than the vertebral arterial system (PMA) which in turn is a branch of the external carotid artery is interesting. Portions of the external carotid artery develop early as a remnant of a small part of the first aortic arch. It is therefore possible that the arterial anastomoses over the sac walls may constitute an embryonic remnant of the early connections between the external and internal arterial systems.

The most prominent type of blood vessel encountered around the endolymphatic sac is the thin walled irregular sinusoid-like vessel. This type of vessel is unique to the inner ear and they have been classified as sinusoids (Lundquist et al. 1971). However, they seem to belong to the venous side of the vascular tree, anastomosing freely with the bone marrow sinusoids and allowing the passage of fluid metabolites and free cells across its endothelial wall. According to the original description of sinusoids, the term should be restricted to those vessels in the liver, spleen and endocrine organs with a specific histogenesis. The sac vessels are probably structurally differentiated venules and veins adapted to fit a specific function exerted by the endolymphatic sac tissue.

It is inevitable to discuss the function of the endolymphatic sac vessels in relation to the

origin of the free luminal cells of the sac. A striking property of the endolymphatic sac is its great ability to phagocytose, exerted both by epithelial cells and free luminal cells (Geiß, 1927; Andersen, 1948; Lundquist, 1965). In contrast to other areas of the membranes labyrinth, the lumina of the proximal and intermediate portions of the sac contain numerous white blood cells and histiocytes whose origin and fate are unknown. Histological serial sections in this investigation showed a simultaneous occurrence of luminal cells, increased endolymph stainability and increased vascularity of the proximal perisaccular tissue. The freely floating cells of the sac probably derive from its perisaccular tissue and sac epithelium rather than from inside the labyrinth (Schätzle & Haubrich, 1966). The rich vascular network surrounding the sac, comprising both the perisaccular vessels and bone marrow sinusoids, seems able to provide the endolymphatic space with a multitude of these free cells.

This may imply that the perilymphatic space, especially the periaqueductal bone marrow space, which is connected to the vestibular aqueduct, is important for the proper functioning of the endolymphatic sac. This observation is clinically relevant since it has been found in a tomographic study that in most patients with Meniere's disease, the periaqueductal pneumatization of bone marrow space of the pyramid is either absent or sparse as compared with a group of healthy individuals and that this absence or sparsity reduces the tomographic visibility of the vestibular aqueduct (Stahle & Wilbrand, 1974).

ACKNOWLEDGEMENT

This work was supported by grants from the Swedish Medical Research Council, Project No. B77 17X 1968, and the Medical Faculty, University of Uppsala.

ZUSAMMENFASSUNG

Die Gefäßanatomie des Sacculus endolymphaticus beim Meerschweinchen wurde mit intravaskulärer Injektion von Silikonknetmasse (Microfil) untersucht. Methacrylat

satisfactory results. It gives the most even contrast without penetrating the vessel wall.

Soft-surface specimen technique and contrast injection

A modification of the contrast injection method is its use in conjunction with techniques for evaluating the sensorineural epithelium. After contrast injection, preparations are decalcified, stained with osmium and all areas of the cochlea are removed for viewing with phase-contrast microscopy as surface preparations. The advantage of decalcified over undecalcified material is that all parts of the cochlea as well as the spiral ganglion, modiolus and acoustic nerve become accessible for observation. The technique itself is advantageous for studying the inner ear vessels in relation to the lightly-stained sensorineuro-epithelium. Areas with pronounced sensory cell loss can be carefully evaluated with respect to the vasculature. This method is also suitable for studies of mechanical lesions and in addition can be used for studies of congenital disorders where both sensorineuro-epithelium and vasculature might be expected to be affected.

1. Surface specimen methods in decalcified preparations without vascular perfusion
2. Using the double-blind assessment technique
3. While the contrast injection and surface specimen techniques proved useful for observing areas of gross vascular pathology, more detailed information on the status of individual vessels was either missing or impossible to evaluate. By perfusing the vessels with contrast injections we gained visibility but lost valuable information about the intravascular contents. We needed a technique which allowed us to evaluate more discrete intra- and peri-vascular changes without sacrificing visibility. After much trial and error we are at present using a surface specimen method with decalcified preparations in which vascular perfusion is omitted. This method allows us to study intravascular cellular elements as

well as the vascular lumen and perivascular elements. As in the previous technique the vasculature can be studied in relation to the sensorineuro-epithelium in all parts of the cochlea. Again decalcification permits all areas of the cochlea to be examined. We have not yet been able to determine the extent of artifactual change in the sensorineuro-epithelium or vasculature after careful decalcification with EDTA or Versene. At least with magnifications up to 500 \times gross artifactual changes have not interfered with our measurements. Our present method will be presented in greater detail.

Preparation and Dissection

Animals are sacrificed without anesthesia by decapitation with sharp scissors or a guillotine. The temporal bones are immediately removed by a dorsal approach and the bullae opened. Under low-power magnification the stapes is removed and a small opening is carefully made in the cochlear apex. The cochlea is then fixed with 2% glutaraldehyde which is slowly injected through the oval window and apical openings. After 24 hours in the fixative the cochlea is decalcified in 8% EDTA which is changed daily until the decalcification process is complete. The time necessary for decalcification can vary according to the experimental animal used and according to the experimental treatment undergone. Cochlear implants for example of ten lead to chronic otitis and new bony growth in the bulla and thus specimens require a longer time to decalcify. Generally at least in the guinea pig decalcification does not usually exceed 7 days. A mid or paramodiolar apico-basal section of the cochlea is then made using a single-edged razor blade. On the cut surface all structures are examined for gross changes such as the presence of debris—possibly from degenerating tissue, fibrous growth around an electrode or other type of implant. A rough appraisal of the vasculature is also made, being especially attentive for intracochlear hemorrhage at the

METHODOLOGICAL ASPECTS OF SOME INNER EAR VASCULAR TECHNIQUES

D. Vertes and A. Axelsson

*From the Department of Otolaryngology, Sahlgren's Hospital
University of Göteborg, Sweden*

(Received December 15 1978)

Abstract Modifications of preparation technique assessing cochlear vasculature together with suggestions regarding their applicability to various types of research projects are presented. Detailed information is given regarding the soft-surface dissection and preparation technique along with selected parameters for evaluating the cochlear vasculature. Some basic requirements for any histological technique studying the inner ear blood supply are suggested.

The inner ear vasculature has been a subject of interest for many researchers. Most early work was aimed at determining and charting the cochlear vascular anatomy. This was usually accomplished by using a vascular contrast perfusion technique. Our own research also began with such a technique. As our scientific questions evolved beyond that of basic anatomy, it became necessary to modify and improve our histological technique. It is our intention to present some of these modifications of the basic contrast injection technique with suggestions regarding their applicability to various types of research projects.

Different Types of Methods for Studying Cochlear Vasculature (Fig. 1)

(1) Contrast injection technique and light microscopy (Eichler 1892, Siebenmann 1894, Nabeya 1923, Smith 1951, Axelsson 1968, 1972).

(2) A combination of contrast injection and surface specimen methods in decalcified preparations using phase contrast microscopy (Axelsson et al. 1974, 1975).

(3) Surface specimen methods in decalcified preparations without vascular perfusion

using phase contrast microscopy and double-blind assessment (Axelsson & Vertes, 1977; Vertes et al. in press).

Contrast injection techniques

The cochlear vessels have been perfused with solutions such as India ink, Berlin blue and more recently Methacrylate resin (Hodde et al. 1977). The basic idea is to wash out the extravascular elements and fill the vessels, even the most delicate capillaries, with a contrast medium. Using the conventional contrast injection method, the vascular anatomy is observed in decalcified specimens with light microscopy. External wall and spiral lamina preparations are usually mounted on glass slides in glycerin. When resin is used, all cochlear tissues are macerated and only the casts of the vessels remain. These are then visualized using scanning electron microscopy. The advantage of the contrast injection method is that it gives an excellent view of all cochlear vessels, and consequently is good for studies of normal anatomy. It can also be adopted to study gross injury, healing and possible regeneration of the cochlear vasculature such as occur after mechanical lesions (Axelsson & Hallén 1973). Since this method involves removal of the blood elements, it is not suitable for examining more minute influences on the cochlear vasculature. One disadvantage of this technique is that it is often difficult to get an even and complete contrast injection. Having evaluated many different contrast media we have found Berlin blue to give the most

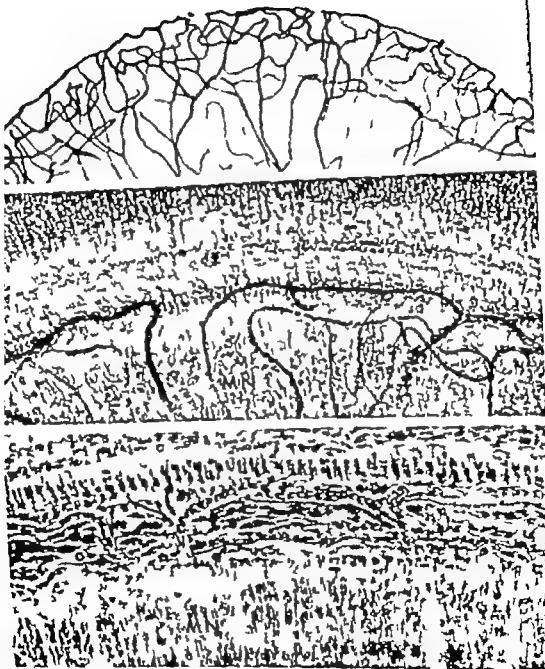

Fig. 1. Three methods for studying cochlear vascularization. (a) Contrast injection, light microscopy. This method is appropriate for studies of vascular anatomy and major vascular pathology at low magnifications. (b) Contrast injection, osmium staining, phase-contrast microscopy. This method can be used for studying vessels in relation

to sensorineuro-epithelium, M₁ myelinated nerve fibres. (c) No contrast injection, osmium staining, phase-contrast microscopy. This method shows detailed intralabyrinthine and perivascular histology in addition to the sensorineuro-epithelium, M₁ myelinated nerve fibres.

Table I Regularly occurring vessels of the cochlea

EXTERNAL WALL
Scala Vestibuli
Radiating arterioles
Collecting venules
The vessel at the vestibular membrane
Scala Media
Arteriovenous anastomoses
Stria vasculans
The vessel of the spiral prominence
Scala Tympani
The venules at the basilar membrane
Collecting venules
SPIRAL LAMINA
Radiating arterioles & Collecting venules
The limbus vessels
The vessel of the basilar membrane
The vessel of the tympanic lip

round window and at the cochlear aqueduct. The condition and position of the vestibular and basilar membranes are also assessed at this time. The cochlea is then counterstained in 0.5% osmic acid for up to 10 minutes, dehydrated in an alcohol series of increasing concentration and stored in glycerin. Further dissection consists of removing surface specimens in successive half turns: first by making cuts through the modiolus as close as possible to the organ of Corti. After this, the modiolus is gripped firmly with a pair of forceps and the specimen is eased away from the membranous external wall. The basilar membrane usually separates quite easily from the spiral ligament at the Claudius cell layer. In the basal turn, however, where dissection is most difficult, fine glass knives may assist in freeing

Table II Evaluation of red blood corpuscles

Density	— frequency and spacing of red blood corpuscles in vessel lumen
Columns	— number of rows of red blood corpuscles in vessel lumen
Aggregation & plasma gaps	— spaces between collections of red blood corpuscles
Orientations	— manner and plane in which red blood corpuscles are located in vessel lumen

Table III Evaluation of perivascular cells

Perivascular cell frequency	— occurrence of endothelial cell nuclei and/or pericyte
Perivascular cell size	— diameter and length of endothelial cell nuclei and/or pericyte
Perivascular cell compressing lumen frequency	— occurrence of narrowed vessel lumen caused by endothelial cell nuclei and/or pericyte

the specimen from the external wall. The vestibular and tectorial membranes are removed from those specimens in which cell counts will be made. The entire spiral ligament, including the radiating arterioles of the scala vestibuli, the stria vasculans and the collecting venules of the scala tympani, is then removed. This is done using a type of scoop which is easily inserted between the membranous and bony (but decalcified) external walls. The modiolar and external wall specimens are placed on a glass slide for further examination using phase or interference contrast microscopy.

Evaluation of the Vasculature

All examinations are done double-blind, that is, without knowing whether the specimen belongs to the control or experimental group. The method involves assigning a subjective value to each of the adopted parameters based on observations of vessels made within the whole microscopic field. Three major aspects of the vasculature—red blood corpuscles, perivascular cell and the vessel lumen—are investigated in all the regularly occurring cochlear vessels (See Table I). Specific parameters and their definitions are shown in cochlear vessels Table I. Specific parameters and their definitions are shown in Tables II, III and IV. Examples are given in Figs. 1 and 2.

Table IV Evaluation of vessel lumen

Lumen irregularity	— local narrowing and widening of vessel lumen
Vessel lumen diameter	— width of vessel lumen

He V Additional vascular parameters

vascular space
 with lacking blood corpuscles
 in blood corpuscle
 shadows in self-bound clear spaces within vessel
 men
 osmophilic materials which surround ves-
 sels and are larger than perivascular cells
 shadows — prolonged or amebiform pigment cells
 fibers having 3 arms or prolongations
 nuclei — pyknotic formed of fine granulations which
 appear free in the cytoplasm
 inner clump — clusters or collections of granula
 whole in total surface structure — bound, clear space
 when the strand bed
 as between cells — spaces occurring between spiral
 surface cells
 very to be seen in VSBW and VSTL — cells of loose
 connective tissue located between the spiral vessels of
 the spiral lamina
 raspberry sponger — narrowing of vessel usually
 both sides simultaneously — presumably by per-
 vascular elements that surround it

oted in all or selected cochlear vessels
 fragmentary cells are defined according to
 Javin (1965). All values are recorded on a
 work sheet which can be directly programmed
 or computer analysis

DISCUSSION

The following criteria are thought to be im-
 portant requirements for the study of the coch-
 lear blood supply: 1) It must be possible to
 remove the entire vasculature with a mini-
 mum of tissue loss. 2) In order to be able to
 evaluate localized changes, all vessels must
 be visible throughout the cochlea. 3) Elements
 inside and outside the vessels should be seen.
 4) The structural relationships between and
 among vessels should be obvious and they
 should be as similar as possible to the *in-vivo*
 condition. 5) The structural relationships be-
 tween vessels and other supporting sensory
 and nerve cells should be obvious and they
 should be as similar as possible to the *in-vivo*
 condition. 6) The method should be com-
 patible with other techniques by which hair
 cell or nerve damage is estimated. 7) The
 method should be simple, reproducible and
 rapid.

After having evaluated the cochlear vascu-
 lature for a number of years using a variety
 of histological techniques, we believe that our
 present method satisfies most of these re-
 quirements quite well. The double-blind as-
 sessment technique is thought to be especially
 important in eliminating or at least diminish-
 ing experimental bias resulting from ex-
 pected results.

We would like to point out that our method
 of evaluating the vasculature is quite flex-
 ible. Since we still do not know for certain
 which parameters are significant in the evalua-
 tion of vascular pathology, we have sought to
 develop a system which would allow the ad-
 dition or deletion of factors without necessitat-
 ing a change in the entire system. Thus, future
 simplification of the system—by deleting some
 parameters—is possible in the event that
 those parameters do not distinguish between
 control and experimental animals.

With the exception of anatomical studies,
 the cochlear vasculature is very rarely de-
 scribed in its entirety. Thus, while there is a
 wealth of data on the effect of various stres-
 sors on individual cochlear vessels both at the
 light and electron microscopic levels, our
 knowledge is limited as to how the cochlear
 vascular system as a whole is affected. Just
 as accurate estimates of hair cell damage
 can only be obtained by evaluating the entire
 cochlea, so does it seem equally important
 to evaluate the vasculature in all areas of the
 cochlea. The appearance of any one cochlear
 vessel at any instant is clearly dependent on
 the interaction of all the vessels in the vas-
 culature supplying and draining the cochlea.
 We believe our technique can contribute im-
 portant information about this cochlear vas-
 cular system.

ZUSAMMENFASSUNG

Modifikationen der Methoden für die Darstellung der
 Cochleazelle und deren Verknüpfungsmöglichkeiten
 bei verschiedenen Untersuchungen werden beschrieben.
 Genaue Information und über Drivktion und Präpara-
 tion mit der "eichen-Hilfchen" (soft-surface) Technik

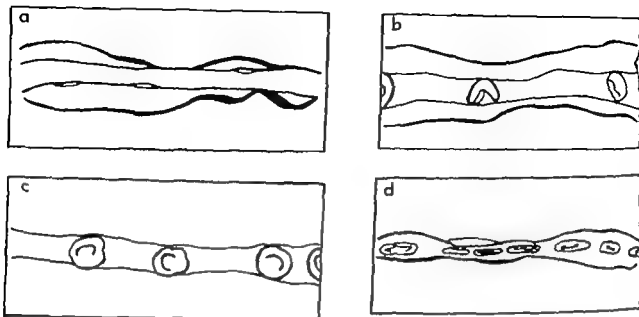

Fig 2 Schematic representation of cochlear vessels (a) Density (0): no visible cellular components. Vessels lacking blood corpuscles present. Perivascular space present. Perivascular cell diameter slim. Perivascular cell length short. (b) Density (1): spaces greater than a length of 5 red blood cells between individual red blood cells. Orientation: Ob, oblique. P, perivascular space present. (c) Density (2): approximately equal spaces with

lengths from 1-4 red blood cells between individual red blood cells. Orientation: Ok, transverse. (d) Density (3): red blood cells lying close to each other but not touching. Orientation: pressed longitudinal and Ok, longitudinal. Lumen irregularity present. Perivascular cell diameter slum. Perivascular cell length, extended. Perivascular cell compressing lumen present.

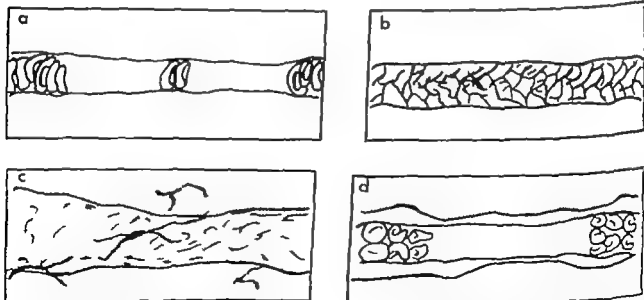

Fig 3 Schematic representation of cochlear vessel (a) Density (4): touching and overlapping red blood cells which still appear in disc formation. Orientation: Ok, transverse. Plasma gap present. (b) Density (5): overlapping red blood cells no longer in disc projections in which cell boundaries can still be distinguished. Orientation: pressed oblique. Number of rows ~ 3 . (c) Den-

sity (6): overlapping amorphous mass of red blood cells in which cell boundaries cannot be seen. Lumen diameter dilated. Melanocyte present. (d) Density (7): touching and overlapping red blood cells which still appear in disc formations. Orientation: Ok, transverse. Plasma gaps present. Number of rows Perivascular space present.

HYPERBARIC OXYGEN AND STELLATE GANGLION BLOCKS FOR IDIOPATHIC SUDDEN HEARING LOSS

F Goto T Fujita, Y Kitani, KI Kanno T Kamei and H Ishii

From the Department of Anesthesiology, Gama University Hospital, Maebashi, Gunma, Japan

(Received January 8, 1979)

Abstract Ninety-one patients suffering from idiopathic sudden hearing loss are presented. Twenty-two patients are given medical treatment (vasodilators, steroid hormones and vitamins) alone (group 1). Forty-nine patients were treated with stellate ganglion block (SGB) plus oxygen hyperbaric therapy (OHP) (group 2) and 20 patients are treated with SGB plus OHP along with medical treatment (group 3). The SGB plus OHP treated patients are given hyperbaric oxygen, which induced Moor's anterior approach of SGB and then exposed to oxygen at pressure of 2.4 ATA for 90 min. In group 1, 69% of the patients treated within one week after onset exhibited over 10 dB pure tone average improvement, with only 33% patients treated one to two weeks after onset exhibiting over 10 dB. However, 74% of the patients in group 2 and 100% of the patients in group 3 who were treated within one week after onset exhibited over 10 dB improvement. More significantly, of the patients which experienced complete loss of hearing, 83% in group 2 and 100% in group 3 exhibited over 10 dB improvement, compared to only 33% in group 1. Moreover, 8 (40%) patients in group 3 recovered to within 20 dB of their normal hearing levels. In group 2, 17 patients were treated in to 24 days after onset and 12 (71%) patients had over 10 dB improvement. SGB plus OHP therapy is shown effective in the treatment of sudden idiopathic hearing loss even when patients were treated more than two weeks after onset.

ganglion (SGB) in the therapy for sudden hearing loss. Haug et al. (1976) reporting recently on a total of 56 patients indicated symptomatic improvement in 70% of the cases in which SGB was performed compared to only 20% of the non-SGB treated patients. Significantly 91% of the patients who improved were treated within the first two weeks following the onset of symptoms. The authors therefore stressed the importance of early treatment.

Appel et al. (1970) and Lamm (1971) reported an initial experience with the use of hyperbaric oxygen therapy (OHP) in the treatment of inner ear disorders. Yanagita (1974) and Yanagita et al. (1976) also reported better results in patients treated with OHP than in patients treated with vasodilators, steroid hormones, vitamins or SGB.

Conversely, constriction of cerebral blood vessels upon induction of oxygen was reported by Lambertsen et al. (1953). Mizuta et al. (1974) reported that depressed cochlear microphonics due to hyperbaric oxygen induction was allayed with the resection of the superior cervical ganglion in guinea pigs.

This report is a presentation of the results from a series of studies on OHP combined with SGB in order to inhibit constriction of blood vessels due to induction of hyperbaric oxygen.

MATERIAL AND METHODS

The typical patient is one who suddenly becomes hard of hearing or deaf in one ear for no apparent reason. Associated symptoms are

The cause of sudden idiopathic deafness is thought to be vascular or viral in origin, resulting in a reduced blood supply to cochlea. However, there does not seem to be any agreement among otolaryngologists regarding treatment for sudden hearing loss. Many researchers have reported varying degrees of success of treatment through the incorporation of a number of compounds such as vasodilators, anticoagulants, vitamins, steroid hormones and tranquilizers.

Schubert (1949) and Hilger (1940) reported the results of treatment by blocking the stellate

gegeben Zweckmäßige Parametern für die Beurteilung werden vorgeschlagen. Die Anforderungen die grundsätzlich bei jeder histologischen Technik zum Studium der Gefäße des Innenohres gestellt werden müssen werden vorgeschlagen.

ACKNOWLEDGEMENT

This study was supported by the Swedish Labour Environmental Protection Fund (74/72).

The authors appreciate the assistance of Inga-Britt Cristofferson with the illustrations for this manuscript.

REFERENCES

- Axelsson A 1968 The vascular anatomy of the cochlea in the guinea pig and in man. *Acta Otolaryngol* (Stockh) Suppl. 43: 1.
- 1977 The demonstration of the cochlear vessels in the guinea pig by contrast injection. *J Laryngol Otol* 86: 11.
- Axelsson A & Hallén O 1973 The healing of the external cochlear wall in the guinea pig after mechanical injury. *Acta Otolaryngol* (Stockh) 76: 136.
- Axelsson A & Vertes D 1977 Methodological aspects for the study of cochlear blood vessels. In *Les Colloques de l'Institut de la Santé et de la Recherche Médicale: Inner ear biology XIV Workshop* (ed M Portmann & J M Aran) vol 68 pp 265–70. INSERM Paris.
- Axelsson A, Müller J & Holmquist J 1974 Studies of cochlear vasculature and sensory structures. A modified method. *Ann Otol Rhinol Laryngol* 83: 537.
- Axelsson A, Müller J & Larsson B 1975 A modified soft surface specimen technique for examination of the inner ear. *Acta Otolaryngol* (Stockh) 80: 26.
- Eichler O 1892 Anatomische Untersuchungen über Wege des Blutstromes im menschlichen Ohr. *Abhandl. der mathem.-phys. Classe der kaiserl. böhmischen Gesellschaft der Wissenschaften* 18: 10.
- Hodde K C, Miodonski A, Bakker C & Velozo W A M 1977 Scanning electron microscopy of microcorrosion casts with special attention on intravenous differences and application to the rat cochlea. In *Scanning Electron Microscopy Vol. II Proceedings of the Workshop on Biomedical Applications SEM and General Organ Systems* pp 477–484. IIT Research Inst. Chicago.
- Nabeya D 1923 A study in the comparative anatomy of the blood-vascular system of the internal ear in mammals and in Homo (Japanese). *Acta Sci Med Univ Imp Kioto* 6: 1.
- Savin C 1965 The blood vessels and pigmentation of the inner ear. *Ann Otol Rhinol Laryngol* 74: 611.
- Siebenbrunn F 1894 *Die Blutgefäße im Labyrinth des menschlichen Ohres*. J F Bergmann, Wiesbaden.
- South C A 1951 Capillary areas of the cochlea in the guinea pig. *Laryngoscope* 61: 1073.
- Vertes D, Axelsson A & Lipscomb D Some vascular effects of noise exposure in the chinchilla cochlea. *Acta Otolaryngol* (Stockh). In press.

Dianne Vertes, Ph.D.
Department of Otolaryngology
S. Högrenska sjukhuset
S-41345 Göteborg
Sweden

Table II Extent of loss and pure tone improvement

Cases treated within two weeks after onset

Extent of loss (average 500-4000 Hz)	N	Age (mean)±s	Interval before treatment (days) (mean)±s	Pure tone improvement (dB) (mean)±s	Improved cases	Recover- ed cases*
Group 1 (medical treatment)						
20-49 dB		36	5	36	2 (100%)	2
50-79 dB	8	42	6	4	11 (75%)	1
80 dB	1	40±6	8±1	11±4*	4 (33%)†	0
Group 2 (SGB + OHP)						
20-49 dB		33	9	21	2 (100%)	1
50-79 dB	5	44	7	22	2 (40%)	1
80 dB	12	40±4	9±1	38±8*	10 (83%)†	1
Group 3 (SGB + OHP + medical treatment)						
20-49 dB	3	31	7	26	3 (100%)	2
50-79 dB	6	39	7	37	6 (100%)	4
80 dB	11	36±4	9±1	42±6*	11 (100%)†	2

The data of total hearing loss type patients (80 dB) alone were analysed statistically.

The patients achieved over 10 dB pure tone improvement (average 250-4000 Hz).

The patients stabilized within 20 dB (500-4000 Hz) hearing loss.

Statistical analysis: b. a. $P < 0.01$ > d. $P < 0.05$ > d. $P < 0.01$.

and OHP within two weeks after onset of hearing loss. Patients treated after two weeks following the onset of symptoms were treated with SGB and OHP alone as medical treatment has little effect on patients treated two weeks or more following the onset of symptoms. Also 15 patients treated with SGB and OHP two weeks following the onset of symptoms had already been treated with medical drugs but exhibited no significant improvement. Of course hearing level recovery rates were compared by examination of the audiogram for the first day and the last SGB and OHP therapy day.

Hearing was considered to have improved when recovery of a pure tone average (250-4000 Hz) of over 10 dB was attained. In two cases the improvement rate fluctuated following the development of sudden loss of hearing and they are excluded from the final results. Patients whose audiogram stabilized within 20 dB (500-4000 Hz) of hearing loss were considered to have recovered normal hearing ability.

Student's *t* test for paired or unpaired comparisons was used for statistical analysis with a *P* value of less than 0.05 considered to represent a statistically significant change.

RESULTS

Table I shows the per cent of improved patients according to the method of therapy and the number of days treatment was delayed following the onset of symptoms. Sixty-two (68%) patients achieved substantial hearing improvement. Forty-six improved cases were treated within two weeks after the onset of symptoms. Every patient in group 3 improved. In groups 1 and 2 the rate of improvement in patients treated within one week following the onset of symptoms was similar. However in group 1 patients treated later than one week following the onset did not achieve over 30 dB pure tone improvement and only 3 (33%) patients were actually found to have improved. Thirty patients received SGB plus OHP therapy following more than two weeks after onset

Table I Pure tone average improvement in patients treated with stellate ganglion blocks (SGB) and hyperbaric oxygen therapy (OHP) as compared with those in whom medical treatment was used

Interval before treatment	Pure tone improvement (average 250-4000 Hz)					Improved Cases*
	No	Over 30 dB	79-20 dB	19-10 dB	9-0 dB	
Group 1 (medical treatment)						
Within one week	13	5			4	9 (69%)
Within two weeks	9	0 ^a	2	1	6	3 (33%)
Group 2 (SGB + OHP)						
Within one week	6	3	1	1	1	6 (100%)
Within two weeks	13	5 ^a	2	2	4	9 (69%)
Within four weeks	9		3	2		7 (78%)
Within six weeks	8	0	1	4	3	5 (63%)
After six weeks	13	1	1	2	9	4 (31%)
Group 3 (SGB + OHP + medical treatment)						
Within one week	11	7	2		0	11 (100%)
Within two weeks	9	4	2	3	0	9 (100%)
Total	91	27	16	19	29	61 (66%)

The patients achieved over 10 dB pure tone improvement (average 250-4000 Hz). Statistical analysis: a>b P<0.05, b>a n.s., c>d P<0.01, f>d P<0.01.

tinnitus, quality distortion of sound, recruitment, intolerance to loud sounds and at times fullness in the ear and vertigo also without apparent cause. Conditions that are known to produce abrupt, usually unilateral sensorineural losses such as mumps, measles, acoustic tumors, ear surgery and ototoxic drugs were excluded from this case report.

SGB and OHP therapy were employed for 69 patients suffering from sudden sensorineural hearing loss in this series. The control group (22 patients) was treated with dexamethasone, vitamin B, kallidin (kallikrein, Bayer) and nucleoside mixed with hydroxy methyl-propanol. All patients were informed of the nature of treatment in detail and written consent obtained prior to initiation of therapy. The average age of the patients was 39 years. Forty-eight (53%) were men and 43 (47%) were women and all patients were suffering from sudden unilateral hearing loss.

The SGB procedure incorporated was Moor's (1965) anterior approach. The technique consists of an injection of 6 to 8 ml

0.25% bupivacaine and observation of the patients until the onset of Horner syndrome. Thirty min following the injection, patients were exposed to oxygen pressures of 2.4 ATA for 90 min. Each patient was routinely treated 20 times during a period of 4 weeks. Once a week, patients were reevaluated audiologically. Patients were divided into three recovery groups depending upon the degree of improvement. Group A (8 patients) consisted of patients which recovered completely within 20 treatment periods. Patients exhibiting consistent improvement rates but not yet fully recovered following 20 treatment periods were placed in group B (22 patients). Patients whose rate of recovery had stabilized within 20 treatment periods and showed no further signs of possible improvement were placed in group C (39 patients). Patients in group B continued to receive treatment for up to one to three weeks as their recovery rates after 20 periods indicated that significant recovery was possible with further treatment. Of the 69 patients, 70 were treated with drugs combined with SGB.

Case 1 JTY Male



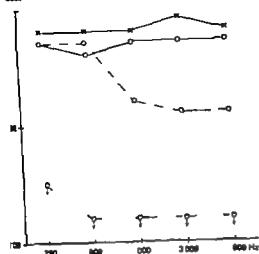

onset of hearing disturbance 12.1.1957

o — o 2.12.57 before treatment

o — o 12.25.57 after ten treatment periods

o — o 8.19.57 after twenty treatment periods

x — x 1.19.57 left ear

Case 2 AZY Female



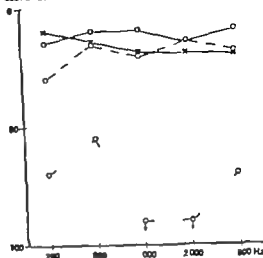

onset of hearing disturbance 7.1957

o — o 7.25.57 before treatment

o — o 8.4.57 after seven treatment periods

o — o 8.10.57 after eleven treatment periods

x — x 10.1957 left ear

Fig. 1 Pure tone audiometric test results obtained prior and after SGB and OHP therapy

SGB Hoarseness and light brachial plexus paralysis due to SGB were sometimes observed but disappeared within a few hours.

CASE REPORTS

The following cases are presented in more detail to demonstrate certain notable aspects of the history and/or the effect of treatment.

The two cases shown in Fig. 1 were treated with SGB and OHP alone. Case 1 is a total hearing loss type but the patient recovered normal hearing level after 20 treatment periods with SGB and OHP. Case 2 was a middle tone deafness type and recovered completely with only 11 treatment periods.

Two young cases in Fig. 2 were treated with vasodilators, steroid hormones and vitamins for two months. Hearing in the left ear of case 4 was recovered with medical treatment but

the audiogram of the right ear did not change. In both cases the effect of the treatment with SGB and OHP therapy was not significant for the first few weeks but pure tone hearing level increased remarkably during the following 10 treatment periods.

DISCUSSION

The major difficulty in evaluating the results of treatment involves the lack of a pertinent control series and the fact that spontaneous recovery has been reported by many otologists (Simmons 1973). For this reason there is no general agreement on the accepted form of treatment or whether any treatment is in fact worthwhile in the majority of cases. Simmons (1973) suspected that the incidence of sudden hearing loss is probably much more frequent than is documented. Spontaneous recovery

Table III Age at onset of symptoms

Cases treated with stellate ganglion blocks and hyperbaric oxygen therapy

Age	No	Pure tone improvement* (average 250-4000 Hz)	Improved cases ^b	Recovered cases ^c
Under 30	19	31±5 dB	17 (89%) ^a	6 (32%) ^a
30-39	14	3±7 dB	11 (79%) ^f	5 (36%) ^a
40-49	17	20±4 dB ^e	12 (71%) ^a	1 (6%) ^f
Over 50	19	16±4 dB ^d	10 (53%) ^a	1 (5%) ^f
Total	69	25±3 dB	50 (72%)	13 (19%)

Mean ± S.E.M.

Statistical analysis a>d $P<0.05$ b>d $P<0.01$ e>h $P<0.01$ f>b $P<0.05$ p>s $P<0.02$, q>s $P<0.02$.

The patients achieved over 10 dB pure tone improvement (average 250-4000 Hz)

The patients stabilized within 20 dB (500-2000 Hz) hearing loss

of symptoms. Of these sixteen (53%) patients had over 10 dB improvement and 3 patients achieved over 30 dB. Two patients stabilized within 20 dB (500-2000 Hz) of hearing loss (one audiogram is shown in Fig 2 [case 4]).

Table II shows the effect of SGB plus OHP or medical treatment in patients suffering from sudden hearing loss in cases treated within two weeks of the onset of symptoms. Twenty-two patients were treated with drugs alone (group 1). Nineteen patients were treated with SGB plus OHP (group 2) and 20 patients were treated with SGB OHP and medical treatment (group 3). The patients were divided into three groups relative to the degree of hearing loss. In all three groups the data on total hearing loss patients (80 dB+) were analysed statistically. In group 2 83% of the patients improved and 100% of the patients improved in group 3 compared to only 33% in group 1. The average pure tone improvement was also significantly higher in groups 2 and 3. Recovery in 14 patients (3 patients each in groups 1 and 2, 8 patients in group 3) was accompanied by stabilization at a point within 20 dB (500-2000 Hz) of the normal range.

Table III shows the age at the onset of symptoms. There was a fairly even distribution of patients in the 12-29, 30-39, 40-49 and 50 age brackets. The rate of improvement in

the overfifty bracket was significantly low. On the other hand in the under 30 age bracket, 11 patients (89%) exhibited pure tone improvement of over 10 dB and six patients recovered within 20 dB hearing loss. Eleven of the 13 patients who recovered were under 40 years of age.

Every fourth improved patient (Table I, group 2) treated after six weeks following the onset of symptoms was under 40 years old.

Vertigo was present in 38 (42%) patients. Twenty-one of the 27 patients which exhibited over 30 dB pure tone improvement (Table I) and 11 of the 14 patients which recovered completely (Table II) did not have vertigo. Statistical comparison of the rate of improvement between these two groups cannot be carried out as the large number of patients who had no vertigo received therapy at an early stage.

Complications as a result of SGB and OHP therapy were very rare. One patient suffered convulsions for a brief time in the hyperbaric oxygen chamber but exhibited no further complications after the convulsions had ceased and was again subjected to SGB and OHP therapy two days later. Three patients were unable to undergo OHP therapy because of otalgia during atmospheric pressure changes. They were treated with medical treatment and

40% chance that normal hearing level will be regained with SGB and OHP combined with medical treatment within two weeks after onset (Table I group 3). Moreover 12 (71%) patients treated later than two to six weeks following the onset achieved over 10 dB pure tone improvement (Table I group 2). However the delay in time from the onset of symptoms to initiation of our therapy seems to be an important factor and in this respect is similar to the results forwarded in earlier reports.

Murata et al (1974) have shown that depressed cochlear microphonics due to induction of hyperbaric oxygen was allayed by the resection of the cervical ganglion. Medical drugs such as vasodilators, vitamins, steroid hormones and the like also seem to be effective in increasing cochlear blood flow (Suga & Soow 1969). We believe that SGB and OHP therapy is effective in the treatment of sudden idiopathic hearing loss. However when this therapy is not combined with medical treatment, the results are less significant.

In the light of data contained in reports cited here and the results presented in this paper it would seem appropriate to further expand the application of SGB plus OHP accompanied by medical treatment to patients who receive their initial treatment more than two weeks following the onset of hearing loss.

ZUSAMMENFASSUNG

Vorgelegt werden 91 Patienten die aus plötzlichem, idiopathischem Gehörverlust leiden. 22 Patienten (Gruppe 1) werden nur medikamentös behandelt (mit Vasodilatoren-Mittel, Steroid-Hormonen und Vitaminen). 49 Patienten (Gruppe 2) werden mit SGB behandelt und erhielten zusätzlich eine hyperbare Sauerstofftherapie. OHP und 20 Patienten (Gruppe 3) erhielten SGB plus OHP plus medikamentöse Behandlung. Die Patienten, die mit SGB und OHP behandelt wurden (Gruppen 2, 3) erzielten Bspw. schon das die vorübergehende SGB-Behandlungsmethode am Moor erzielte und dann wie schon 90 Minuten lang Sauerstoff unter dem Druck von 4 ATA zugeführt. In Gruppe 1 wurde bei 60% der Patienten, die innerhalb einer Woche nach Ausbruch der Krankheit behandelt wurden, eine durchschlagende

Besserung der reinen Tonaufnahmefähigkeit von über 10 dB festgestellt, wobei nur 33% der Patienten, die eine bis zwei Wochen nach Ausbruch der Krankheit behandelt wurden, eine Besserung von über 10 dB erzielten. In denselben zeigten 74% der Gruppe 2 und 100% der Gruppe 3 die innerhalb von zwei Wochen nach Krankheitsausbruch behandelt wurden, über 10 dB Besserung. Noch bedeutender war es, daß von den Patienten mit totalem Gehörverlust 83% aus Gruppe 2 und 100% aus Gruppe 3 eine Besserung von über 10 dB zeigten, verglichen mit nur 33% aus Gruppe 1. Darüber hinaus erlangten 8 (40%) Patienten aus Gruppe 3 bis zu 20 dB des normalen Niveaus ihres Hörvermögens zurück. In Gruppe 2 wurden 17 Patienten zwei bis sechs Wochen nach Ausbruch der Krankheit behandelt und 12 (71%) von ihnen hatten eine Steigerung von über 10 dB. SGB mit zusätzlicher OHP-Behandlung erwies sich bei der Behandlung von plötzlichem idiopathischem Gehörverlust als wirkungsvoll, selbst wenn die Patienten später als 2 Wochen nach Krankheitsausbruch behandelt wurden.

ACKNOWLEDGEMENT

The authors are grateful to Mr H. Watanabe for his devoted technical assistance.

REFERENCES

- Appel, A., Pech, A. & Demard, F. 1970. L'ablation de l'oxigène hyperbare en oto-rhino-laryngologie. *Ann. Otolaryngol. Chir. Cervico-Fac.* (Paris) 87, 735.
- Haug, O., Draper, W. L. & Haug, S. A. 1976. Stellate ganglion blocks for idiopathic sensor-neural hearing loss. *Arch. Otolaryngol.* 102, 5.
- Häbler, J. A. 1950. V. vorderer labyrinthischer Schenkel. *Ann. Otol. Rhinol. Laryngol.* 59, 1102.
- Lambert, C. J., Kough, R. H., Cooper, D. Y., Emmel, G. L., Lorchick, H. H. & Schmidt, C. F. 1953. Oxygen toxicity. Effects in man of oxygen inhalation at 1 and 3.5 atmospheres upon blood gas transport, cerebral circulation and cerebral metabolism. *J. Appl. Physiol.* 5, 471.
- Lamm, H. & Rimpel, L. 1971. Hyperbare Sauerstofftherapie bei inneren und Vestibularstörungen. *HNO* 19, 363.
- Moor, D. C. 1965. Anterior approach for block of the stellate ganglion. *I. Regional block. Anesthesia 4th ed.* Charles C. Thomas Publisher, Springfield, Part II, p. 123.
- Murata, K., Takeda, T. & Iwa, H. 1974. Cochlear microphonics in oxygen at high pressure. *Arch. Otolaryngol.* 204, 77.
- Schubert, K. 1949. Zur Diagnostik und Therapie des Meniere. *Archivum Fovea* 3, 45.
- Shaw, F. T. & Sheehy, J. L. 1975. Sudden sensor-neural hearing impairment. A report of 1220 cases. *Laryngoscope* 85, 389.
- Sheehy, J. L. 1960. Vasodilator therapy in sensory-neural hearing loss. *Laryngoscope* 70, 885.
- Sonnen, F. B. 1973. Sudden idiopathic sensor-neural hearing loss. Some observations. *Laryngoscope* 83, 1221.

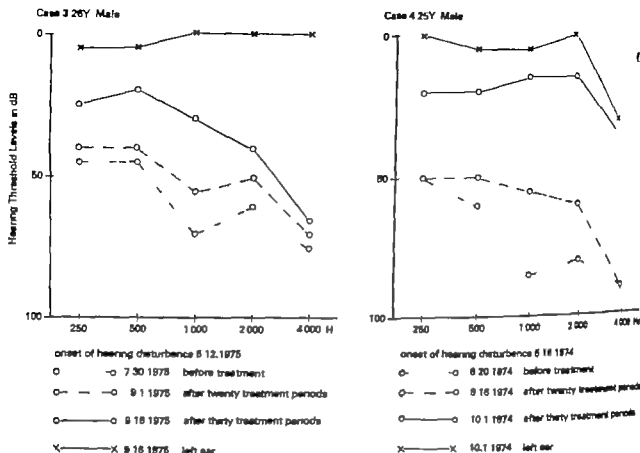

Fig. 2 Pure tone audiometric test results obtained prior to and after SGB and OHP therapy

does occur sometimes within a few hours after the onset. When that interval is three days or less 88% of the patients can be expected to recover completely. He suggested that the recovery rate for patients treated within two weeks after onset is independent of the type of treatment. Shaha & Sheehy (1975) reviewed 1200 cases and reported the effects of medical treatment with vasodilators for 380 patients. Of the treated group 40% exhibited significant hearing improvement. There was a direct relationship between the time of onset of treatment and the number of patients who showed improvement. However the rate of recovery is very low among the patients who experienced complete loss of hearing (Sheehy 1960). It is most important to compare the recovery rate of the patients which experienced total hearing loss when the effects of the treatments is discussed. In our study the patients

were divided into three groups by the degree of hearing loss (Table II). In the total hearing loss type patients the recovery rate and the average pure tone improvement were significantly higher in SGB and OHP treated group than in the medically treated group.

Age is also an important factor. Patients under 40 years old almost always improved even when the initiation of treatment was delayed. Of 9 improved cases (Table I group 7), seven treated later than four weeks after onset were under 40 years old.

Haug et al. (1976) reported the effects of SGB and Yanagita (1974) and Yanagita et al. (1976) reported good results following treatment with OHP. However the incidence of significant pure tone improvement in patients treated two weeks after onset was very low. Our study shows that there is a 100% chance that patients will recover over 10 dB and a

LONG-TERM RESULTS OF OPEN CAVITY AND TYMPANOMASTOID SURGERY OF THE CHRONIC EAR

O Palmgren

From the Department of Otolaryngology, University of Helsinki, Helsinki, Finland

(Received October 23, 1978)

Abstract. The results of surgery for chronic middle ear infection in 307 patients (347 ears) are reported. All ears are operated on according to one of two procedures: (1) the open cavity was left open after removal of the posterior canal wall, or (2) tympanomastoidectomy with intact canal wall was done. When necessary removal of the ossicles in the tympanum with or without reconstruction of the sound-conducting mechanism of the middle ear is performed. Cholesteatoma was present in 36.6% of the ears. Open cavity surgery with no reconstruction was done in 53.1%, the remaining 47.9% tympanomastoidectomy was performed and in approx. half of these ears reconstruction was undertaken. The postoperative follow-up period averaged 9 years. Residual cholesteatoma was found in 9.7%. In 4.7% of the ears undergoing tympanomastoidectomy retraction pocket cholesteatoma developed. During the follow-up period 13.7% of the ears required revision surgery. Nineteen per cent of the ears with open cavities are discharging and in addition, crusting was observed in 13.7%. In the tympanomastoidectomy group discharging ears are seen in 7.6%. As a rule hearing is not affected by surgery. The mean elevation of the pure tone threshold was 6.5 dB on account of sensorineural loss, while the speech reception threshold shift is 11 dB. The results testify to the importance of removing the posterior canal wall in ears with chronic middle ear infection associated with cholesteatoma.

Surgical treatment has been used for chronic middle ear infection for a little more than 100 years. To begin with surgeons were content to open the antrum only and maintain drainage of the mastoid process in various ways but it was not very long before the radical operation with open cavity was introduced. With various modifications this method has been the favored procedure for some 80 years. The open cavity needs regular postoperative care however and aided by the development of microsurgery otologic surgeons have made attempts at improvements.

Efforts at eliminating the large open cavity resulted in the introduction of two methods referred to as the canal wall down and intact canal wall methods. Their foremost advocates have been T. Palva (1962) and Jansen (1963). In Palva's opinion the bony wall of the ear canal must be removed in radical surgery of a chronically infected ear with cholesteatoma. Jansen again claims that the bony wall can be retained in such an ear with the combined approach tympanoplasty (CAT). Palva obliterates the cavity with a musculoperiosteal flap and reconstructs the ear canal with cortical bone chips, bone paste and fascia while Jansen considers an air filled cavity necessary.

For the last 10 years the intact canal wall method has been the favored procedure all over the world. At the first international conference on cholesteatoma held in Iowa City in 1977 most of the participants, however reported a high frequency of cholesteatoma recurrence following this operation and its popularity is steadily declining.

Comprehensive studies on long term results of surgery for chronic middle ear infection are rare. Therefore this study on open radical cavities and tympanomastoidectomies has been carried out, the aim being to provide data with which surgical results obtained with newer methods can be compared in the future when long-term results are available.

MATERIAL AND METHODS

The material consists of patients who underwent surgery for chronic middle ear infection

- Suga F & Snow J B Jr 1969 Cochlear blood flow in response to vasodilating drugs and some related agents *Laryngoscope* 79 1946
- Yanagita, N & Miyake H 1974 Sudden deafness and hyperbaric oxygen therapy Clinical report of 25 patients *Fourth International Hyperbaric Congress Proceedings* p 389
- Yanagita, N Takimoto I Murahashi K & Miyake H 1976 Hyperbaric oxygen therapy for sudden deafness. *Otologia* (Fukuoka) 22 (Supp. 4) 981

Professor F Goto Ph.D
Department of Anaesthesiology
Gunma University Hospital
Maebashi
Gunma
Japan

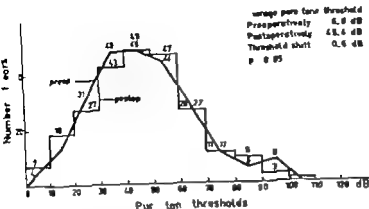

Fig 1 Pre-and postoperative pure tone thresholds. Short-term results obtained in 41 ears.

operations such as obliteration of the cavity enlargement of the external meatus closure of a fistula behind the ear etc

Complications

Complications following surgery were rare. In one ear an opening developed in the posterior semicircular canal. In one ear the stapes were inadvertently removed and in two ears dura and arachnoid ruptures occurred. In one case so much bone was removed that a brain prolapse occurred into the cavity. In another ear a gauze strip was mistakenly left in the posterior part of the open cavity and it was only after its removal 6 years later that the ear ceased to discharge.

In 5 cases massive infection of the operative wound developed resulting in 3 ears in retroauricular fistulae. Perichondritis occurred in the concha of one ear. In 3 cases the facial nerve became paralytic though in 1 of them it regained its function.

Cholesteatoma recurrence

At primary surgery cholesteatoma was found in 46% of the ears. In 9% of the ears in which primary surgery had revealed cholesteatoma, cholesteatoma recurred necessitating a second operation. In addition, cholesteatoma was found at secondary surgery in 4% of ears which at primary surgery had been free from cholesteatoma.

Labyrinth fistula

Fistula of the labyrinth was seen in 8% of all ears included in the study. Ninety-two per cent of the fistulae occurred in cholesteatoma ears and the remaining 8% developed in ears which had earlier been subjected to surgery. In all instances the fistula was seen in the lateral semicircular canal. Twelve per cent of the ears were deaf prior to surgery and 4% became so as a result of the operation. In the rest of the ears with fistulae hearing was generally speaking unchanged after surgery. The cholesteatoma lining covering the fistula was removed in all but 3 cases. In 2 of these cases, the operation cavity was smooth and uninfected when seen at the follow-up examination while in the third infection and also cholesteatoma were present in the cavity.

Hearing result

Five (7%) of the 282 ears examined at the follow-up examination were preoperatively deaf i.e. did not hear at 120 dB HL at 0.5, 1 and 4 kHz by air conduction. Three ears (1%) heard all these frequencies prior to surgery but did not do so postoperatively. Preoperatively their pure tone threshold by air conduction was on average 81 dB. In addition, 7 ears (3%) lost the ability to hear at 120 dB HL at one or two frequencies in the speech area.

When examined at the follow-up 17% of the ears were found not to hear at 120 dB HL at 4 kHz. The percentage of ears preoperative

in the Department of Otolaryngology Helsinki University Finland in the years 1964-1968. The study includes the patients who had been operated on according to either of the following methods: (i) the posterior bony wall of the ear canal was removed and the operative cavity left open, or (ii) a tympanomastoidectomy was performed in which the canal wall was left intact. When necessary, disease in the tympanum was removed and in part of the ears the sound-conducting mechanism of the middle ear reconstructed.

The entire material comprises 307 patients. In 40 patients both ears were operated on, which gives a total of 347 ears. Of these 347, 282 were examined at a follow-up examination, while data on 17 patients was obtained by letter. Nineteen patients had died and 29 patients did not respond to the request to attend the follow-up examination. The mean observation period was 9.4 years.

At the follow-up examination the radical operative cavity and the middle ear were examined when necessary with the aid of a microscope. If moisture or pus was present, a swab for bacterial culture was taken. In the audiometric test, pure tone thresholds (ISO) by air and bone conduction were recorded with appropriate masking, whereupon the speech reception threshold and maximal discrimination score were determined. The average pure tone threshold was calculated as the mean of the thresholds for the frequencies of 0.5, 1 and 2 kHz. In addition, the threshold values at 4 kHz by air and bone conduction were evaluated separately.

The statistical relevance of the results of the audiometric testing was tested by the bilateral *t* test (Student's *t* test).

RESULTS

All ears included in the study were discharging prior to the operation, either continuously or intermittently. If the patient had to wait for surgery, the ear was as a rule treated with antibiotics and/or ear drops and mechanically cleansed.

Open cavity surgery

In the entire material, open cavity radical mastoid surgery was performed on 183 patients (53%). In these ears, cholesteatoma was present in 78%. 90% of the ears were discharging prior to surgery, 84% at the time of surgery, and 19% at the time of the follow-up examination. In addition, slight moisture under the secretion crusts was observed in 13% of the ears. Subjectively, the ears were dry but needed regular cleansing.

In 5% of the ears, revision surgery had to be performed on account of residual cholesteatoma, which constitutes 6% of the ears with cholesteatoma at the primary operation.

Tympanomastoidectomy

Tympanomastoidectomy was performed in 164 ears (47%) of the entire material. In these ears, the bony wall of the external meatus was left intact. The sound-conducting mechanism in the middle ear was reconstructed in 57% of these ears. In approx. half of the ears, the ossicular chain was intact, however, and the tympanic surgery consisted only in a myringoplasty. Cholesteatoma was present in 30% of the ears and 73% had been discharging preoperatively. 60% of the ears were discharging at the time of surgery, and 26% at the time of the follow-up examination. Of the cholesteatoma ears, 15% were reoperated on because of cholesteatoma. In addition, a retraction pocket cholesteatoma developed in 8 ears (4%) without cholesteatoma at primary surgery.

Revision surgery

During the follow-up period, 17% of the ears in the entire material were reoperated on. Surgical procedures were carried out twice in 13%, thrice in 3%, and four times in 1% of the ears. In the majority of these cases, secondary surgery was done because of persistent infection in the ear. In some of these ears, measures to improve hearing were performed at the same time. The rest of the revision surgery was planned as second-stage

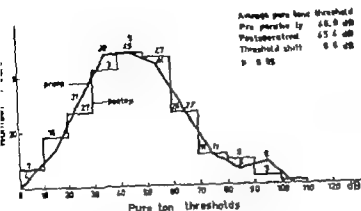

Fig 1 Pre- and post-operative pure tone thresholds. Short-term results obtained in 41 ears.

operations such as obliteration of the cavity enlargement of the external meatus closure of a fistula behind the ear etc

Complications

Complications following surgery were rare. In one ear an opening developed in the posterior semicircular canal. In one ear the stapes were inadvertently removed and in two ears dura and arachnoid ruptures occurred. In one case so much bone was removed that a brain prolapse occurred into the cavity. In another ear a gauze strip was mistakenly left in the posterior part of the open cavity and it was only after its removal 8 years later that the ear ceased to discharge.

In 5 cases massive infection of the operative wound developed, resulting in 3 ears in retroauricular fistulae. Perichondritis occurred in the concha of one ear. In 3 cases the facial nerve became paralytic though in 2 of them it regained its function.

Cholesteatoma recurrence

At primary surgery cholesteatoma was found in 36% of the ears. In 9% of the ears in which primary surgery had revealed cholesteatoma cholesteatoma recurred necessitating a second operation. In addition cholesteatoma was found at secondary surgery in 4% of ears which at primary surgery had been free from cholesteatoma.

Labyrinth fistula

Fistula of the labyrinth was seen in 8% of all ears included in the study. Ninety-two per cent of the fistulae occurred in cholesteatoma ears and the remaining 8% developed in ears which had earlier been subjected to surgery. In all instances the fistula was seen in the lateral semicircular canal. Twelve per cent of the ears were deaf prior to surgery and 4% became so as a result of the operation. In the rest of the ears with fistulae hearing was, generally speaking, unchanged after surgery. The cholesteatoma lining covering the fistula was removed in all but 3 cases. In 2 of these cases the operation cavity was smooth and uninfected when seen at the follow-up examination while in the third infection and also cholesteatoma were present in the cavity.

Hearing results

Five (2%) of the 282 ears examined at the follow-up examination were preoperatively deaf i.e. did not hear at 120 dB HL at 0.5, 1 and 2 kHz by air conduction. Three ears (1%) heard all these frequencies prior to surgery but did not do so postoperatively. Preoperatively their pure tone threshold by air conduction was on average 81 dB. In addition 7 ears (3%) lost the ability to hear at 120 dB HL at one or two frequencies in the speech area.

When examined at the follow-up 12% of the ears were found not to hear at 120 dB HL at 4 kHz. The percentage of ears preoperative

in the Department of Otolaryngology Helsinki University Finland in the years 1964-1968. The study includes the patients who had been operated on according to either of the following methods: (i) the posterior bony wall of the ear canal was removed and the operative cavity left open or (ii) a tympanomastoidectomy was performed in which the canal wall was left intact. When necessary, disease in the tympanum was removed and in part of the ears the sound-conducting mechanism of the middle ear reconstructed.

The entire material comprises 307 patients. In 40 patients both ears were operated on which gives a total of 347 ears. Of these 347, 282 were examined at a follow-up examination while data on 17 patients was obtained by letter. Nineteen patients had died and 29 patients did not respond to the request to attend the follow-up examination. The mean observation period was 9.4 years.

At the follow-up examination the radical operative cavity and the middle ear were examined when necessary with the aid of a microscope. If moisture or pus was present a swab for bacterial culture was taken. In the audiometric test pure tone thresholds (ISO) by air and bone conduction were recorded with appropriate masking whereupon the speech reception threshold and maximal discrimination score were determined. The average pure tone threshold was calculated as the mean of the thresholds for the frequencies of 0.5, 1 and 2 kHz. In addition the threshold values at 4 kHz by air and bone conduction were evaluated separately.

The statistical relevance of the results of the audiometric testing was tested by the bilateral *t* test (Student's *t* test).

RESULTS

All ears included in the study were discharging prior to the operation either continuously or intermittently. If the patient had to wait for surgery the ear was as a rule treated with antibiotics and/or ear drops and mechanically cleansed.

Open cavity surgery

In the entire material open cavity radical mastoid surgery was performed on 183 patients (53%). In these ears cholesteatoma was present in 78%. 90% of the ears were discharging prior to surgery, 84% at the time of surgery and 19% at the time of the follow-up examination. In addition slight moisture under the secretion crusts was observed in 13% of the ears. Subjectively the ears were dry but needed regular cleansing.

In 5% of the ears revision surgery had to be performed on account of residual cholesteatoma which constitutes 6% of the ears with cholesteatoma at the primary operation.

Tympanomastoidectomy

Tympanomastoidectomy was performed in 164 ears (47%) of the entire material. In these ears the bony wall of the external meatus was left intact. The sound-conducting mechanism in the middle ear was reconstructed in 77% of these ears. In approx. half of the ears the ossicular chain was intact; however and the tympanic surgery consisted only in a myringoplasty. Cholesteatoma was present in 30% of the ears and 73% had been discharging pre-operatively. 60% of the ears were discharging at the time of surgery and 26% at the time of the follow-up examination. Of the cholesteatoma ears 15% were reoperated on because of cholesteatoma. In addition a retraction pocket cholesteatoma developed in 8 ears (4%) without cholesteatoma at primary surgery.

Revision surgery

During the follow-up period 17% of the ears in the entire material were reoperated on. Surgical procedures were carried out twice in 13%, thrice in 3% and four times in 1% of the ears. In the majority of these cases 13% secondary surgery was done because of persistent infection in the ear. In some of these ears measures to improve hearing were performed at the same time. The rest of the revision surgery was planned as second-stage

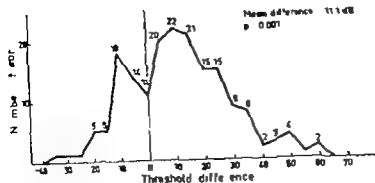

Fig 3 The difference between pre and postoperative speech reception thresholds. Long-term result obtained in 178 ears

In comparison, the percentages of postoperatively infected ears are fairly high in the present material. The explanation may be sought in the operative technique: on the one hand, the bone work was not sufficiently radical, and, on the other, removal of infected tissue in the tympanum was not sufficient. As the operations were performed at a teaching clinic, the skill and experience of the surgeons varied considerably. The cautious operative technique had the advantage, however, that surgical accidents were rare.

Residual cholesteatoma was seen in 9% of the operated ears. In the group operated on according to the canal wall down technique, the cholesteatoma recurrence rate was only 6% as against 15% in the group in which canal wall intact was employed. In addition, cholesteatoma was found in 4% of the ears which at primary surgery had been free of cholesteatoma. The total cholesteatoma frequency during the follow-up period was thus 8%.

In the literature the reported postoperative cholesteatoma frequency shows great variations. Sadé (1977) recorded cholesteatoma recurrence following intact wall operation in 15% of the patients and the recurrence rate was as high as 48% if at primary surgery the cholesteatoma was large or the patient older than 10 years of age. Cody & Taylor (1977) reported and/or residual cholesteatoma in 35% in addition to which precholesteatoma in the form of an attic retraction pocket or a facial

recess retraction pocket or both occurred in 70%. Smyth (1977) reported postoperative cholesteatoma in 35%. Glasscock (1977) in 26% while Jansen (1977) reports such cholesteatoma in 3% of his patients.

With canal wall down surgery results are consistently better. Cody & Taylor (1977) found postoperative cholesteatoma in 16%. A. Palva et al (1977) in 3% of children under 16 years of age. Lee & Schuknecht (1971) in 2.2% and T. Palva et al (1977) in 2% of their patients.

In light of these figures and considering the experience of the surgeons, the open cavity results in the present series must be considered satisfactory. They are distinctly better than most of the well-controlled figures in intact canal wall technique series reported by highly experienced surgeons. The long observation time probably increases the cholesteatoma frequency in this material.

Fistula of the labyrinth occurred in 8% of all ears and in 13% if only ears with cholesteatoma are taken into account. Other authors have reported similar figures: Sheehy et al (1977) 10%, Wayoff & Frost (1977) 11% and T. Palva et al (1977) 8%.

In 2 of the 3 ears of the present material in which cholesteatoma lining was left covering the fistula, this area was smooth and uninfected when seen at the follow-up examination, while in the third case it was infected and covered with cholesteatoma.

Sheehy (1970) T. Palva et al (1971) and

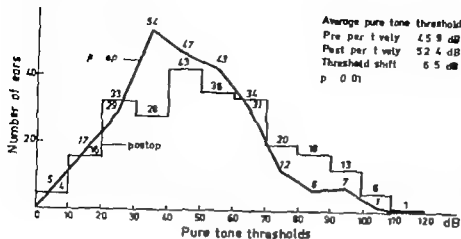

Fig 2 Pre and postoperative tone thresholds. Long-term results obtained in 25 ears.

ly deaf to this frequency was 5 while 6% of the ears which had heard this tone preoperatively had lost this range by the time of the follow up examination

Figs 1 and 2 show the mean pure tone thresholds for air conduction. The preoperative thresholds are compared with the values obtained after both short and long observation periods. It appears that generally speaking surgery did not cause impairment of hearing; the preoperative curve runs almost parallel with the short term results. However, the long term results show a statistically significant deterioration of hearing: the mean preoperative level was 45.9 dB as against 52.4 dB postoperatively. Thus the mean threshold shift was 6.5 dB.

Fig 3 illustrates the differences between pre and postoperative speech reception thresholds. The long term results show a highly significant impairment: the mean threshold shift being 11.1 dB. The short term results did not show any change in speech reception threshold.

A highly significant sensorineural hearing loss at 4 kHz: mean 12.2 dB was observed. The corresponding short term threshold shift was only 4 dB. In order to determine the effect of the patient's age on postoperative hearing, the threshold shifts of the 50 youngest and the 50 oldest patients were compared. The mean ages of these two groups were 21 and 55 years. In the long term results the correspond-

ing pre and postoperative differences were -4 dB and -15 dB, indicating that hearing in the older group deteriorated on average twice as much as in the group of younger patients during the 9-year follow-up period.

DISCUSSION

During the follow up period revision surgery was performed in 13% of all ears examined. In spite of this, removal of disease was found to be unsuccessful in 19% in the open cavity group. Crusts had collected in the cavity in a further 13% but subjectively these ears were dry. In the tympanomastoidectomy group revision surgery was done in 26% of the ears.

Results of surgery vary considerably in the literature, depending on the severity of the middle ear infection, cholesteatoma frequency, surgical techniques, duration of operative procedures and the skill of the surgeon. Furthermore, the criteria for presence of middle ear infection have yet to be agreed upon. Thus Palva et al (1968) reported postoperative infections in 20% of the patients in their open cavity series; 13% of the infections being of short duration, however. Lee & Shuknecht (1971) reported 16% and in addition crusts were observed in 14% of the patients. Pfaltz et al (1975) 7%. A Palva et al (1977) 8% in children with cholesteatoma. T. Palva et al (1977) 10% and Glasscock (1977) finally a postoperative infection rate of 14%.

Tympanomastoidectomy unterzogen wurden, etwa 1/2 klee sich ein Cholesteatom-Rekursionsbeutel. Während der Beobachtungsperiode erforderten 13% der Öhren eines erneuten chirurgischen Eingriff. Bei neunzehn von hundert Öhren mit offener Kavität kam Ausfluß vor und außerdem wurden bei 13% der Fälle Krusten festgestellt. In der Tympanomastoidectomy-Gruppe kam bei 1% der Fälle Verletzung der Öhrschnecke vor. Im allgemeinen wurde das präoperative Gehör nicht durch chirurgische Eingriffe beeinträchtigt. Der Mittelwert der reinen Töne-Hörsehe belief sich aufgrund des sensorischen Verlustes auf 6,5 dB. Während sich die Sprachhörschwelle auf 1 dB verschlechterte. Die Ergebnisse sprechen für eine Entfernung des inneren Ohrkanals für Öhren mit chronischer Mittelohrentzündung, wobei gleichzeitig Cholesteatome auftreten, deutlich.

REFERENCES

- Jody D T R. & Taylor W F 1977 Mastoidectomy for acquired cholesteatoma: long-term results. In *Cholesteatoma First international conference* Iowa City Iowa (ed B F McCabe J Sade & M Abramson), pp. 337-341. Aesculapian Publ. Co. Birmingham, Ala.
- Glick R R 1973 Surgery on only hearing ears. *Ann Otol Rhinol Laryngol* 82: 790.
- Guzack M E, III 1977 Results in cholesteatoma surgery. In *Cholesteatoma First international conference* Iowa City Iowa (ed B F McCabe J Sade & M Abramson), pp. 401-403. Aesculapian Publ. Co. Birmingham, Ala.
- Jensen C 1963 Cartilage-tympanoplasty. *Laryngoscope* 73: 1288.
- Jensen C 1964 The combined approach for tympanoplasty. *J Laryngol Otol* 82: 779.
- Jensen C 1977 Evaluation of surgery for cholesteatoma. In *Cholesteatoma First international conference* Iowa City Iowa (ed B F McCabe J Sade & M Abramson), pp. 352-354. Aesculapian Publ. Co. Birmingham, Ala.
- Lee K. & Schachschmidt H P 1971 Results of tympanoplasty and mastoidectomy at the Massachusetts Eye and Ear Infirmary. *Laryngoscope* 81: 529.
- Palmgren O 1977 Operationsresultat vid aktiv kronisk mellanörreinfektion — en klinisk studie vid lång observationstid. Thesis, University of Helsinki, Finland.
- Palva A, Karimä P & Kärjä J 1977 Cholesteatoma in children. *Arch Otolaryngol* 103: 74.
- Palva T 1962 Reconstruction of ear canal in surgery for chronic ear. *Arch Otolaryngol* 75: 329.
- Palva T, Karimä P & Palva A 1977 Cholesteatoma surgery canal wall down and mastoid obliteration. In *Cholesteatoma First international conference* Iowa City Iowa (ed B F McCabe J Sade & M Abramson), pp. 363-367. Aesculapian Publ. Co. Birmingham, Ala.
- Palva T, Kärjä J & Palva A 1971 Opening of the labyrinth during chronic ear surgery. *Arch Otolaryngol* 93: 75.
- Palva T, Palva A. & Salmivalli A 1968. Radical mastoidectomy with cavity obliteration. *Arch Otolaryngol* 88: 119.
- Palva T & Pulkkinen K 1960. Hearing after surgery in chronically discharging ears II Radical operation. *Acta Otolaryngol (Stockh)* 52: 175.
- Paparella M M 1977 Sensorifacial hearing loss result from chronic otitis media. I. *Cholesteatoma First international conference* Iowa City Iowa (ed B F McCabe J Sade & M Abramson), pp. 438-451. Aesculapian Publ. Co. Birmingham, Ala.
- Platiz C R, Platiz R. & Schmid P 1975 Reconstructive surgery in chronic otitis media. Statistical analysis of long-term results. *ORL* 37: 57.
- Sade J 1977 Postoperative cholesteatoma recurrence. In *Cholesteatoma First international conference* Iowa City Iowa (ed B F McCabe J Sade & M Abramson), pp. 384-389. Aesculapian Publ. Co. Birmingham, Ala.
- Sherry J L 1970. Tympanoplasty with mastoidectomy — a re-evaluation. *Laryngoscope* 80: 1212.
- Sherry J L, Brackmann E D & Graham M D 1977 Complications of cholesteatoma. A report on 1024 cases. In *Cholesteatoma First international conference* Iowa City Iowa (ed B F McCabe J Sade & M Abramson), pp. 420-429. Aesculapian Publ. Co. Birmingham, Ala.
- Smyth G E L 1977 Postoperative cholesteatoma. In *Cholesteatoma First international conference* Iowa City Iowa (ed B F McCabe J Sade & M Abramson), pp. 355-362. Aesculapian Publ. Co. Birmingham, Ala.
- Wayoff M R & Frost J M 1977 Analysis of one hundred cases of fistulas of the external semi-circular canal. In *Cholesteatoma First international conference* Iowa City Iowa (ed B F McCabe J Sade & M Abramson), pp. 463-4. Aesculapian Publ. Co. Birmingham, Ala.

Dr Olof Palmgren
Department of Otolaryngology
University Hospital
SF-00290 Helsinki 29
Finland

Gacek (1973) have recommended removal of cholesteatoma lining overlying the fistula. This removal should be the last step before proceeding to reconstruction of the sound conducting mechanism in the middle ear and be performed by an experienced surgeon so that the inner ear is not damaged.

An adequate removal of disease must be considered the guiding rule in operative treatment of chronic middle ear infection especially in the presence of cholesteatoma. A prerequisite for successful removal is a good view and as a rule the bony posterior and superior canal wall has to be removed. It is always necessary for inexperienced surgeons to remove the bony wall totally if cholesteatoma is present. The cavity can be filled with flap *ad modum* Palva. With growing experience reconstruction of the ear canal and total obliteration of the operative cavity can be undertaken as a routine measure. An operation at which the ear canal is left intact (CAT) cannot be recommended in ears with cholesteatoma as the long term frequency rate of residual cholesteatoma is too high even when the operation is performed by highly experienced surgeons. When the bony wall of the ear canal is left intact in ears without cholesteatoma a sufficiently long observation time will reveal that cholesteatoma develops in a number of ears as an adhesive process draws the squamous epithelium of the ear canal and drum into the mastoid cavity. This can be avoided if the operative cavity is primarily obliterated.

Myringoplasties were performed as early as in the 19th century but it was not until the last 25 years that tympanoplastic procedures could be performed. At first there was a great deal of optimism in regard to the improvement in hearing achieved by these operations. Gradually lasting hearing improvement has become rare and conversely studies reporting poor hearing results much more common. Jansen claimed that 77% of ears operated on according to the CAT technique had average hearing levels of 30 dB or better while only 6% had a hearing level poorer than 40 dB.

On the other hand Cody & Taylor (1977) found that hearing results were poor with all of the three operative methods they used and only slightly better with the CAT method. A Palva et al (1977) reported deterioration of hearing from the 34 to the 37 dB level on average in their series of children with cholesteatoma.

In this material hearing was not directly affected by surgery. By the end of the follow up period (mean 9 years) the pure tone threshold had been raised by 6.5 dB on average. This loss was sensorineural because the air bone gap had not changed to any appreciable degree. For 4 kHz a slight combined loss of hearing occurred in connection with the operation but chiefly impairment occurred postoperatively and was of a sensorineural character. Prebycusis obviously accounts for the observation that in the 50 oldest patients the threshold elevation at 4 kHz was twice as great as in the 50 youngest patients. Hearing losses other than these are probably due to adhesive changes in the tympanum which have impaired the mobility of the labyrinth windows as pointed out by T. Palva & Pulkkinen (1960) and which give a picture similar to that found in sensorineural hearing loss. Diffusion of toxins through the round window membrane in infected ears (Paparella, 1977) may also explain the recorded impairment in hearing to some degree.

ZUSAMMENFASSUNG

Die Ergebnisse der chirurgischen Behandlung chronischer Mittelohrentzündungen bei 307 Patienten (347 Ohren) werden beschrieben. Ohren wurden nach zwei Verfahren operiert: die Operationskavität wurde offengelassen nach Entfernung des hinteren Ohrkanals oder es wurde eine Tympanomastoidektomie bei mehrerem Ohrkanal vorgenommen. Falls erforderlich wurde die Beseitigung einer Mittelohrentzündung mit oder ohne Wiederaufbau des Schallleitungsapparats des Mittelohrs ausgeführt. Cholesteatome kamen bei 56% der Ohren vor. Offene Kautschukchirurgie ohne Rekonstruktion wurde 53% der Fälle ausgeübt. In den übrigen Fällen (47%) erfolgte Tympanomastoidektomie und bei etwa der Hälfte dieser Ohren wurde eine Rekonstruktion vorgenommen. Die postoperative Beobachtungsperiode dauerte durchschnittlich 9 Jahre. Nachträgliche Cholesteatome wurden bei 9% der Fälle festgestellt. Bei 4% der Ohren, die einer

Tympanomastoidektomie unterzogen wurden, entwickelten sich ein Cholesteatom-Rekursionsbeutel. Während der Beobachtungsperiode erforderten 13% der Ohren einen erneuten chirurgischen Eingriff. Bei neunzehn von hundert Ohren mit offenen Kavitäten kam Ausfluß vor und infiziert wurden bei 13% der Fälle Krusten festgestellt. In der Tympanomastoidektomie-Gruppe kann bei 2% der Fälle Verengung der Ohren- oder im allgemeinen Werte des postoperativen Gehör nicht durch chirurgische Empfindlichkeit. Der Mittelwert der typischen Tonschwellen belief sich aufgrund des sensorischen Verlustes auf 6,3 dB, während sich die Sprachhörweite auf 11 dB verschlechterte. Die Ergebnisse sprechen für eine Lösung des lateralen Otitis media für Ohren mit chronischer Mittelohrentzündung, wobei gleichzeitig Cholesteatome auftreten, deutlich.

REFERENCES

- dy B T R & Taylor W F 1977 Mastoidectomy for acquired cholesteatomas: long-term results. In *Cholesteatomas. First international conference*. Iowa City Iowa (ed. B F McCabe, J Sade & M Abramson), pp 37-51. Aesculapian Publ. Co. Birmingham, Ala.
- eck, R R. 1973 Surgery on only hearing ears. *Ann Otol Rhinol Laryngol* 82: 290.
- enock, M E III 1977 Results in cholesteatoma surgery. In *Cholesteatomas. First international conference*. Iowa City Iowa (ed. B F McCabe, J Sade & M Abramson), pp 401-403. Aesculapian Publ. Co. Birmingham, Ala.
- mes, C 1963 Cartilage-tympanoplasty. *Laryngoscope* 73: 1288.
- mes, C. 1968. The combined approach for tympanoplasty. *J Laryngol Otol* 82: 779.
- mes, C 1977 Evaluation of surgery for cholesteatomas. In *Cholesteatomas. First international conference*. Iowa City Iowa (ed. B F McCabe, J Sade & M Abramson), pp 352-54. Aesculapian Publ. Co. Birmingham, Ala.
- ne, X & Schicknecht H F 1971 Results of tympanoplasty and mastoidectomy at the Massachusetts Eye and Ear Infirmary. *Laryngoscope* 81: 529.
- vinger, O 1977 Operativresultat vid aktiv kronisk middleareinfektion — en klinisk studie vid Högskolelaboratoriet Thales, University of Helsinki, Finland.
- hira, A, Karra, P & Karja, J 1977 Cholesteatomas in children. *Arch Otolaryngol* 103: 74.
- hira, T 1962 Reconstruction of ear canal in surgery for chronic ear. *Arch Otolaryngol* 73: 329.
- Palva, T., Karra, P & Palva, A. 1977 Cholesteatoma surgery canal wall down and mastoid obliteration. In *Cholesteatomas. First international conference*. Iowa City Iowa (ed. B F McCabe, J Sade & M Abramson), pp 363-67. Aesculapian Publ. Co., Birmingham, Ala.
- Palva, T, Kilgill, J & Palva, A 1971 Opening of the labyrinth during chronic ear surgery. *Arch Otolaryngol* 93: 75.
- Palva, T, Palva, A & Salminen, A 1968 Radical mastoidectomy with cavity obliteration. *Arch Otolaryngol* 88: 119.
- Palva, T & Pulkkinen, K. 1960 Hearing after surgery in chronically discharging ears. II. Radical operation. *Acta Otolaryngol (Stockh)* 52: 175.
- Paparella M M 1977 Sensorineural hearing loss resulting from chronic otitis media. In *Cholesteatomas. First international conference*. Iowa City Iowa (ed. B F McCabe, J Sade & M Abramson), pp 438-51. Aesculapian Publ. Co. Birmingham, Ala.
- Pfaltz, C, R, Pfaltz, R & Schaud P 1973 Reconstructive surgery in chronic otitis media. Statistical analysis of long-term results. *ORL* 37: 257.
- Sade J 1977 Postoperative cholesteatoma recurrence. I. *Cholesteatomas. First international conference*. Iowa City Iowa (ed. B F McCabe, J Sade & M Abramson), pp 384-89. Aesculapian Publ. Co. Birmingham, Ala.
- Sheehy J L 1970 Tympanoplasty with mastoidectomy — a re-evaluation. *Laryngoscope* 80: 1212.
- Sheehy J L, Brackmann, E D & Graham, M D 1977 Complications of cholesteatomas. A report on 1024 cases. In *Cholesteatomas. First international conference*. Iowa City Iowa (ed. B F McCabe, J Sade & M Abramson), pp 420-29. Aesculapian Publ. Co. Birmingham, Ala.
- Smyth G D L 1977 Postoperative cholesteatoma. I. *Cholesteatomas. First international conference*. Iowa City Iowa (ed. B F McCabe, J Sade & M Abramson), pp 345-6. Aesculapian Publ. Co. Birmingham, Ala.
- Wayoff M R & Frost, J M 1977 Analysis of one hundred cases of fistulas of the external semi-circular canal. I. *Cholesteatomas. First international conference*. Iowa City Iowa (ed. B F McCabe, J Sade & M Abramson), pp 463-4. Aesculapian Publ. Co. Birmingham, Ala.

Dr Olof Palmgren
Department of Otolaryngology
University Hospital
SF-00290 Helsinki 29
Finland

Gacek (1973) have recommended removal of cholesteatoma lining overlying the fistula. This removal should be the last step before proceeding to reconstruction of the sound conducting mechanism in the middle ear and be performed by an experienced surgeon so that the inner ear is not damaged.

An adequate removal of disease must be considered the guiding rule in operative treatment of chronic middle ear infection especially in the presence of cholesteatoma. A prerequisite for successful removal is a good view and as a rule the bony posterior and superior canal wall has to be removed. It is always necessary for inexperienced surgeons to remove the bony wall totally if cholesteatoma is present. The cavity can be filled with flap *ad modum* Palva. With growing experience reconstruction of the ear canal and total obliteration of the operative cavity can be undertaken as a routine measure. An operation at which the ear canal is left intact (CAT) cannot be recommended in ears with cholesteatoma as the long-term frequency rate of residual cholesteatoma is too high even when the operation is performed by highly experienced surgeons. When the bony wall of the ear canal is left intact in ears without cholesteatoma, a sufficiently long observation time will reveal that cholesteatoma develops in a number of ears as an adhesive process draws the squamous epithelium of the ear canal and drum into the mastoid cavity. This can be avoided if the operative cavity is primarily obliterated.

Myringoplasties were performed as early as in the 19th century but it was not until the last 25 years that tympanoplastic procedures could be performed. At first there was a great deal of optimism in regard to the improvement in hearing achieved by these operations. Gradually lasting hearing improvement has become rare and conversely studies reporting poor hearing results much more common. Jansen claimed that 77% of ears operated on according to the CAT technique had average hearing levels of 30 dB or better while only 6% had a hearing level poorer than 40 dB.

On the other hand Cody & Taylor (1977) found that hearing results were poor with all of the three operative methods they used and only slightly better with the CAT method. A Palva et al (1977) reported deterioration of hearing from the 34 to the 37 dB level on average in their series of children with cholesteatoma.

In this material hearing was not directly affected by surgery. By the end of the follow-up period (mean 9 years) the pure tone threshold had been raised by 6.5 dB on average. This loss was sensorineural because the air bone gap had not changed to any appreciable degree. For 4 kHz a slight combined loss of hearing occurred in connection with the operation but chiefly impairment occurred postoperatively and was of a sensorineural character. Prebycusis obviously accounts for the observation that in the 50 oldest patients the threshold elevation at 4 kHz was twice as great as in the 50 youngest patients. Hearing losses other than these are probably due to adhesive changes in the tympanum which have impaired the mobility of the labyrinth windows as pointed out by T. Palva & Pulkkinen (1960) and which give a picture similar to that found in sensorineural hearing loss. Diffusion of toxins through the round window membrane in infected ears (Paparella 1977) may also explain the recorded impairment in hearing to some degree.

ZUSAMMENFASSUNG

Die Ergebnisse der chirurgischen Behandlung chronischer Mittellohrentzündungen bei 107 Patienten (147 Ohren) werden beschrieben. Ohren wurden nach zwei Verfahren operiert: die Operationskavität wurde offengelassen nach Entfernung des hinteren Ohrkanals, oder es wurde eine Tympanomastoidektomie bei unversehrtem Ohrkanal vorgenommen. Falls erforderlich, wurde die Beseitigung einer Mittellohrentzündung mit oder ohne Wiederaufbau des Schallleitungsapparats des Mittelohrs ausgeführt. Cholesteatome kamen bei 36% der Ohren vor. Offene Kavität chirurgie ohne Rekonstruktion wurde in 51% der Fälle ausgeübt. In den übrigen Fällen (47%) erfolgte Tympanomastoidektomie und bei etwa der Hälfte dieser Ohren wurde eine Rekonstruktion vorgenommen. Die postoperative Beobachtungsperiode dauerte durchschnittlich 9 Jahre. Nachträgliche Cholesteatome wurden bei 9% der Fälle festgestellt. Bei 4% der Ohren die einer

ympanomastoidektomie unterzogen wurden, entwickelten sich ein Cholesteatom-Rezidivrisiko. Während Beobachtungsperiode erforderten 13% der Ohren ein weiteres chirurgisches Eingriff. Bei neunzehn von fünf Ohren mit offener Kavität kam Ausfluss vor. Außerdem wurde bei 13% der Fälle Juxta-ten festgestellt. In der Tympanomastoidektomie-Gruppe kann bei der Fülle Veresterung der Ohren vor. Im allgemeinen ist das postoperativ Gebör nicht durch chirurgische pro beeinträchtigt. Der Mittelwert der reinen Ton-schwellen belief sich aufgrund des sensorineuralen Ver-tes auf 6,3 dB. Während sich die Sprachhörschwelle auf 15 verschlechterte. Die Ergebnisse sprechen für eine Erhaltung des hinteren Orlkanals für Ohren mit chro-nischer Mittelohrentzündung, wobei gleichzeitig Chole-steatome auftreten, deutlich.

REFERENCES

- by D. T. R. & Tyler W. F. 1977 Mastoidectomy for acquired cholesteatoma: long-term results. In *Cholesteatoma: First international conference* Iowa City Iowa (ed. B. F. McCabe J. Sade & M. Abramson), pp. 37-51. Aesculapian Publ. Co., Birmingham, Ala.
- ed. R. R. 1973 Surgery on only hearing ears. *Ann Otol Rhinol Laryngol* 82: 290.
- meek, M. E. III 1977 Results in cholesteatoma surgery. In *Cholesteatoma: First international conference* Iowa City Iowa (ed. B. F. McCabe J. Sade & M. Abramson), pp. 401-63. Aesculapian Publ. Co., Birmingham, Ala.
- son, C. 1963. Cartilage tympanoplasty. *Laryngoscope* 73: 1288.
- son, C. 1968. The combined approach for tympanoplas-ty. *J Laryngol Otol* 82: 779.
- son, C. 1977. Evaluation of surgery for cholesteatoma. In *Cholesteatoma: First international conference* Iowa City Iowa (ed. B. F. McCabe J. Sade and M. Abramson), pp. 357-54. Aesculapian Publ. Co. Birmingham, Ala.
- tt, K. & Schickeloch, H. F. 1971. Results of tympanoplas-ty and mastoidectomy at the Massachusetts Eye and Ear Infirmary. *Laryngoscope* 81: 539.
- langer, O. 1977. Operationsresultat vid aktiv kronisk mellanörmittentzündation — en klinisk studie vid Högskolekliniken, University of Helsinki, Finland.
- hva, A. Karim, P. & Karj, J. 1977 Cholesteatoma in children. *Arch Otolaryngol* 103: 74.
- hva, T. 1964. Reconstruction of ear canal in surgery for chronic ear. *Arch Otolaryngol* 75: 329.
- Palva, T. Karim, P. & Palva, A. 1977 Cholesteatoma surgery canal wall down and mastoid obliteration. In *Cholesteatoma: First international conference* Iowa City Iowa (ed. B. F. McCabe J. Sade & M. Abramson), pp. 363-67. Aesculapian Publ. Co. Birmingham, Ala.
- Palva, T., Karj, J. & Pal, A. 1971. Opening of the labyrinth during chronic ear surgery. *Arch Otolaryngol* 93: 74.
- Palva, T. Palva, A. & Salminen, A. 1968. Radical mas-toidectomy with cavity obliteration. *Arch Otolaryngol* 88: 119.
- Palva, T. & Pulkkinen, K. 1960. Hearing after surgery in chronically discharging ears. II. Radical operation. *Acta Otolaryngol* (Stockh) 52: 175.
- Paparella, M. M. 1977 Sensorineural hearing loss result-ing from chronic otitis media. In *Cholesteatoma: First international conference* Iowa City Iowa (ed. B. F. McCabe J. Sade & M. Abramson), pp. 438-51. Aesculapian Publ. Co. Birmingham, Ala.
- Pfaff, C. R., Pfaff, R. & Schmid, P. 1975. Reconstruc-tive surgery in chronic otitis media. Statistical analysis of long-term results. *OAL* 37: 257.
- Sade, J. 1977. Postoperative cholesteatoma recurrence. In *Cholesteatoma: First international conference* Iowa City Iowa (ed. B. F. McCabe J. Sade & M. Abramson), pp. 384-89. Aesculapian Publ. Co. Birmingham, Ala.
- Shetty, J. L. 1970. Tympanoplasty with mastoidectomy — a re-evaluation. *Laryngoscope* 80: 112.
- Shetty, J. L., Brackman, E. D. & Graham, M. D. 1977. Complications of cholesteatoma. A report on 1024 cases. In *Cholesteatoma: First international conference* Iowa City Iowa (ed. B. F. McCabe J. Sade & M. Abramson), pp. 470-29. Aesculapian Publ. Co. Birmingham, Ala.
- Smyth, G. D. L. 1977. Postoperative cholesteatoma. In *Cholesteatoma: First international conference* Iowa City Iowa (ed. B. F. McCabe J. Sade and M. Abramson), pp. 355-64. Aesculapian Publ. Co. Birmingham, Ala.
- Weyoff, M. R. & Frost, J. M. 1977. Analysis of one hun-dred cases of fistulas of the external semi-circular canal. In *Cholesteatoma: First international conference* Iowa City Iowa (ed. B. F. McCabe J. Sade & M. Abramson), pp. 463-4. Aesculapian Publ. Co. Birmingham, Ala.

Dr Olof Palmgren
Department of Otolaryngology
University Hospital
SF-00290 Helsingfors 29
Finland

CRITICAL BANDS FOLLOWING THE SELECTIVE DESTRUCTION OF COCHLEAR INNER AND OUTER HAIR CELLS

Terry G W Nienhuys and Graeme M Clark

*From the Child Deafness Research Laboratory, Department of Otolaryngology,
University of Melbourne, Victoria, Australia*

(Received January 8 1979)

Abstract Critical bandwidths and absolute intensity thresholds were measured in cats before and after kanamycin treatment which induced selective inner and outer hair cell losses. Hair cell losses were measured from cochleograms constructed from surface preparations of the organ of Corti. Results suggested that for the test frequencies and stimulus intensities employed critical bandwidths were not affected for frequencies tonotopically located in cochlear regions where only outer hair cells were lost. Critical bands were widened or not measurable only when inner hair cell losses exceeding 40% were also associated with complete loss of outer hair cells. The experiment suggests that cochlear frequency selectivity can be mediated by inner hair cells alone.

It has been suggested that inner and outer hair cells of the cochlea may play differential roles in frequency coding. Evidence has normally come from either physiological or behavioural experiments in which outer hair cells have been selectively destroyed using an ototoxic drug and the consequent cochlear function observed relates to inner hair cell activity alone.

The physiological study of Kiang et al (1970) showed broadened auditory nerve frequency tuning curves in cats following selective destruction of outer hair cells by means of kanamycin sulphate. Since then Evans (1975a) has argued for an inner-outer hair cell interaction to explain frequency sharpening at a cochlear level and has reported high threshold broad tuning curves in cochleae subjected to various kinds of trauma (Evans 1972, Evans 1974, Evans & Klinke 1974). Similarly Zwislocki (1975) has proposed a model of hair

cell interaction to explain cochlear frequency sharpening.

Behavioural experiments are less numerous. Selective outer hair cell destruction consistently results in elevations of behavioural auditory thresholds of up to 50 dB (Schuknecht, 1953, Ryan & Dallos 1975). Few studies however have examined the effects of outer hair cell destruction on behavioural measures of frequency coding at the cochlear level. Dallos & Ryan (1975) and Dallos et al (1977) found that frequency selectivity as reflected in psychophysical tuning curves was unaffected by selective outer hair cell destruction in the chinchilla. It is however possible that psychophysical tuning curves reflect processing in higher auditory centres in addition to frequency selectivity at a cochlear level (Dallos et al 1977).

Nienhuys & Clark (1978) found that frequency discrimination in cats remained unaltered for frequencies related to regions where all outer hair cells were destroyed but 50% of inner hair cells were intact. However frequency discrimination is the ability to discriminate two non simultaneous pure tones differing only in frequency (Cardozo 1974) and is a different task from frequency selectivity which is the ability to separate out components of a simultaneous complex signal (Evans 1975b).

Therefore to further examine the effect of outer hair cell elimination on cochlear frequency selectivity critical bandwidths were

behaviourally measured in cats before and after selective outer hair cell destruction using kanamycin sulphate. The critical bandwidth has been commonly viewed as a measure of cochlear frequency selectivity (Evans 1975a; Sharf 1970; Zwicker 1970) and in contrast to psychophysical tuning curves, extensive information is available concerning critical bands in both humans and animals.

METHOD

Plan of the experiment

Mossuralized cats were trained to criterion performance in the conditioned suppression of an ongoing licking response to the presentation of a series of tone bursts. Each cat's behavioural absolute intensity threshold at frequencies 1, 4, 8, 10, 12 and 16 kHz were measured twice over 12 days. Critical bandwidths were behaviourally estimated at central frequencies of 1, 4, 8, 10 and 12 kHz over 30 days. Cats were then treated with kanamycin sulphate (Kantrex) 700 mg/kg/day (i.m.) for 10 days, followed by a 14-day recovery period. Post-drug absolute thresholds were then measured (12 days) followed by post-drug critical bandwidth measurements (36 days). Finally all absolute thresholds were measured again (17 days). Immediately before sacrificing each cat, cochlear microphonic thresholds were measured. Surface preparations of the organ of Corti were then prepared and cochleograms constructed from them.

Subjects

Four adult cats were selected for this experiment (Nos 1, 2, 3, 4). The contralateral middle and inner ear of each cat were surgically destroyed. After removing the ossicular chain the middle ear was filled with dental cement. The inner ear was then perfused with absolute alcohol which was applied through the round window and removed by suction from a hole drilled in the apical turn.

Conditioning apparatus

A conditioning box was placed inside a sound attenuated chamber with sound-absorbent inner walls. The box was 58 cm high, 41 cm long and 70 cm wide. It had no ceiling and its floor consisted of 5 mm diameter brass bars set 5 mm apart through which brief shocks of 4 mA at 170 volts could be applied to the cat's feet. A licking spout was fixed at one end of the box 10 cm above floor level and milk was pumped by an infusion apparatus at a variable rate around 7 ml/min. The speaker was mounted so that its axis lay 7 cm to the left of the cat's test ear. The opposing wall of the box was constructed of half-inch chicken wire. All remaining inside walls of the box were lined with thick woollen carpet.

Absolute intensity threshold testing

Absolute intensity thresholds were determined using the conditioned suppression procedure. Cats were required to lick steadily in the absence of a test stimulus and to suppress licking in the presence of a test stimulus. The essential first step was to establish a baseline ongoing licking response. Cats were fluid deprived and maintained on dry pellet cat food. A continuous milk flow of about 7 ml/min soon achieved a regular lick rate of 22 to 38 licks per 10 sec in all cats. Training was continued until all cats licked steadily for 20 min over 4 consecutive days.

The test tone was presented for periods of 10 sec during which ten sinusoidal pure-tone bursts of 700 msec duration with a rise-fall time of 2.5 msec and separated by 300 msec silent intervals were given. At the end of each 10-sec period, a brief unavoidable electric shock was applied to the cat's feet. This sequence constituted a test trial. A circuit was designed which counted all cat licks.

To produce tone bursts the output of a Datapulse 410 generator was gated by a Grason-Stadler 829E electronic switch coupled to a Grason-Stadler 4711 interval timer which was triggered externally by computer. For test

frequencies of 1 and 4 kHz a Philips AD5060 speaker was used and for 8 10 12 and 16 kHz a Richard Allen DT20 treble speaker was employed. Sound pressure levels were measured with a Brüel & Kjær 4134 amplifier and half-inch condenser microphone placed beside the ear of a cat cadaver simulating a licking cat.

During the 10-sec period of tone bursts cessation of licking in anticipation of the electric shock indicated that the cat had heard the tones. During suppression training tone bursts were presented at 60 dB SPL.

The suppression response was measured by calculating the suppression ratio $((P-D)/P)$ where P equals the number of responses during the 10-second period immediately preceding the warning stimulus and D equals the number of responses occurring during the warning stimulus. The suppression response was considered to have been established when the mean suppression ratio for test trials was 0.75 or higher on each of three successive daily sessions. Test trials were separated by intervals of 60 to 90 seconds and interspersed with sham trials as recommended by Smith (1970).

Thresholds were measured using a response adjustment technique with discrete stimulus stepping under experimenter control. If a response occurred stimulus intensity was reduced by 10 dB; if not intensity was increased by 10 dB. Cats' detection performance soon came to equilibrium near threshold and step sizes were reduced to 5 dB. When six consecutive response reversals occurred at 5 dB step sizes the threshold was taken as the median of the two intensities presented at equilibrium. Thus a single threshold was measured in a daily session involving about 20 test trials. The absolute threshold for each frequency was then taken as the mean of two thresholds measured in two daily sessions.

Critical bandwidth measurements

Critical bandwidths were behaviourally estimated at test frequencies of 1 4 8 10 and 12

kHz using the narrow band masking method. This method finds the masked threshold of pure tone signals which are centred in a series of narrow bands of noise of variable width and constant total power. As the noise bandwidth is increased power is added to the noise band, increasing its masking effect until the bandwidth exceeds the critical band (Greenwood 1961a). That bandwidth beyond which masked thresholds decline at 3 dB per octave bandwidth may be taken as the critical one. This technique has previously been employed and found adequate by Pickles (1975).

At each test frequency six bandwidths were used in random order. Bandwidths increased in octave steps so that they ranged well above and below the critical bandwidths found for cats by Pickles (1975). A Hewlett Packard 8057A generator produced white noise which was passed through a variable low pass filter (Krohn Hite 3750R) with a high-frequency cutoff of 24 dB per octave. The result was modulated by a carrier sinusoid in a balanced modulator (Datapulse 410 function generator) producing bandpass noise. The modulated signal was passed through a Brüel & Kjær 2120 frequency analyser acting as a high-pass filter and also controlling the total noise intensity of the final noise band. The accuracy of the output noise band at each frequency was checked using equipment described earlier. All noise bands around 1 and 4 kHz were produced at 50 dB SPL with an accuracy of ± 4 dB and around 8 10 and 12 kHz with an accuracy of ± 5 dB.

The technique for behavioural measurement of masked thresholds was the same as that used for absolute thresholds except that noise bands were now added. As described in the Results Section all cats showed a flattened masked-threshold bandwidth function at 12 kHz following drug treatment. This may have occurred because the drug induced threshold elevations had raised all masked thresholds including those within the critical band to a maximal level. To check this possibility all masked thresholds at 12 kHz were retested at

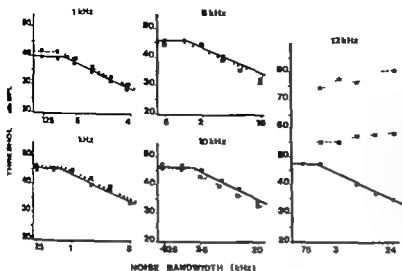

Fig. 1 Masked threshold-noise bandwidth plots and best-fitting two-part regression lines for cat 3 in the pre-drug (○—○) and post-drug (■—■) conditions. Retested masked thresholds for 12 kHz with noise (increase of 30 dB are also shown (closed stars dotted lines).

noise intensity levels which were raised from 40 dB SPL by an amount equivalent to each cat's threshold elevation at 1 kHz. A Quad 302 amplifier was inserted to enable pure-tone burst levels to be raised by 70 dB SPL for this procedure.

Surface preparations

Immediately following final behavioural test day, cats were anaesthetized with pentobarbital sodium (Sagatal 60 mg/kg i.p.) and a silver-silver chloride electrode was placed on the round window membrane of the left ear. Cochlear microphonic thresholds were measured for 30 msec pure tone bursts at 1, 3, 4, 8, 10, 12, 16 and 20 kHz for cats 1, 3 and 4. Finally all cats were perfused so that surface preparations could be made according to the technique described by Engström et al. (1966). Cochleograms were drawn by counting all hair cells in 0.0782 mm segments under calibrated differential interference microscopy.

RESULTS

Absolute intensity threshold measurements

The mean pre-drug absolute thresholds at each frequency across all cats compared favourably with those found by Elliott et al. (1960) in normal cats, ranging from -8 dB SPL at 1

kHz to -11.5 dB SPL at 10 kHz. The mean difference between the two post-drug threshold values across all cats was only 0.75 dB SPL (S.D. 3.0 dB SPL). This result suggested that the kanamycin-induced threshold shifts had stabilized during the 14-day waiting period following drug treatment and no significant subsequent elevations occurred during the 36 days of post-drug initial bandwidth testing. Table 1 shows the absolute intensity threshold shifts at each test frequency which resulted from kanamycin treatment. These shifts were calculated as the difference between the pre-drug threshold and the mean of the two post-drug thresholds for each cat at each test frequency.

Critical bandwidth measurements

Masked thresholds at each masker bandwidth for each test frequency were plotted for each cat. Fig. 1 illustrates these for cat 3. Critical bandwidths were calculated using Pickles (1975) technique. That is for masker bandwidths smaller than the critical bandwidth masked thresholds should be unaltered producing an expected straight-line regression function of zero slope. For masker bandwidths wider than the critical bandwidth masked thresholds should reduce at 3 dB per octave masker bandwidth. Therefore for all cats at

Table 1 *Post-drug absolute intensity threshold shifts and outer and inner hair cell losses pre-drug and post-drug critical bandwidths for all cats at each test frequency (1 4 8 10 and 12 kHz)*

	Test Frequency (kHz)				
	1	4	8	10	12
<i>Cat 1</i>					
Intensity threshold shift (dB)	1	1	25.5	33.5	39
Inner hair cell loss (%)	0	0	20	70	70
Outer hair cell loss (%)	0	50	100	100	100
Pre-drug critical bandwidth (kHz)	0.380	0.700	1.100	1.400	1.700
Post-drug critical bandwidth (kHz)	0.280	0.600	1.100	1.50	
<i>Cat 2</i>					
Intensity threshold shift (dB)	-2	12	18.5	36.5	39
Inner hair cell loss (%)	0	0	10	20	90
Outer hair cell loss (%)	0	40	60	100	100
Pre-drug critical bandwidth (kHz)	0.410	0.570	1.450	1.450	1.700
Post-drug critical bandwidth (kHz)	0.410	0.560	1.100	1.250	
<i>Cat 3</i>					
Intensity threshold shift (dB)	3	16	76	26.5	30.5
Inner hair cell loss (%)	0	0	0	10	60
Outer hair cell loss (%)	0	50	100	100	100
Pre-drug critical bandwidth (kHz)	0.320	0.620	1.200	1.500	1.350
Post-drug critical bandwidth (kHz)	0.560	0.710	1.100	1.300	
<i>Cat 4</i>					
Intensity threshold shift (dB)	4.5	15	24	30	34
Inner hair cell loss (%)	0	0	0	10	40
Outer hair cell loss (%)	0	60	100	100	100
Pre-drug critical bandwidth (kHz)	0.370	0.620	1.400	1.200	1.700
Post-drug critical bandwidth (kHz)	0.420	0.700	1.600	1.125	-

all test frequencies in the pre-drug condition the expected two-part function was tested for statistical acceptability. Within the critical band the mean slope of -0.24 dB per octave (S D 0.63 dB per octave) was not significantly different from zero slope ($t=1.699$, 19 d.f.). Beyond the critical band the mean slope of -3.24 dB per octave (S D 0.62 dB per octave) was not significantly different from -3 dB per octave ($t=1.738$, 19 d.f.). The resultant pre-drug critical bandwidth measurements are shown in Table 1.

In the post-drug condition masked threshold masker bandwidth functions showed the expected two-part function at each test frequency except 12 kHz in all cats. At 1, 4, 8 and 10 kHz the mean slope of regression lines within the critical band was 0.13 dB per

octave (S D 0.72 dB per octave) not significantly different from zero slope ($t=0.696$, 15 d.f.). Beyond the critical band the mean slope was -3.21 dB per octave (S D 0.48 dB per octave) not significantly different from -3 dB per octave ($t=1.717$, 15 d.f.). Resultant post-drug critical bandwidths are also shown in Table 1.

The critical bandwidth could not be found for any cat at 12 kHz in the post-drug condition as masker bandwidth-threshold functions did not show the expected two-part function. This suggested that at 12 kHz in the post-drug condition the critical bandwidth function was either widened beyond the widest bandwidths tested (24 kHz) or completely obliterated. This effect persisted when all masker intensity levels at 12 kHz test frequency were

increased for each cat from 50 dB by an amount equivalent to that cat's absolute intensity threshold elevations. Fig. 1 demonstrates this for cat 3.

F ratios were calculated for critical bandwidth measures across all cats at test frequencies of 1, 4, 8 and 10 kHz to test for significant differences between the pre-drug and the post-drug conditions. No *F* ratio reached significance at any test frequency ($\alpha=0.05$ 16 d.f.).

It is possible that while critical bandwidths did not alter following drug treatment, masked threshold levels were altered as a result of signal-to-noise ratio variations. This possibility was excluded by calculating the mean difference between pre- and post-drug masked thresholds for each cat at each frequency other than 12 kHz. This mean ranged from as low as 0.08 dB (S.D. 0.76 dB) for cat 4 at 1 kHz to a maximum of 4.17 dB (S.D. 2.14 dB) for cat 1 at 8 kHz.

Histological correlates

Table 1 shows the percent inner and outer hair cell losses for each cat at each test frequency. The losses ranged from zero in all cats at cochlear regions corresponding to 1 kHz to total hair cell loss in all cats for regions corresponding to 16 kHz.

Table 1 reveals a good correspondence between behavioural and histological measures of hair cell lesions. Behavioural threshold elevations increased with the degree of outer hair cell loss in all cats. For cats 3 and 4 at 8 kHz where complete selective outer hair cell destruction occurred, threshold elevations were 26 dB and 24 dB respectively. Threshold elevations increased further when inner hair cells also became involved in the lesions. This result is consistent with findings by Schuknecht (1953) in cats and Ryan & Dallos (1975) in chinchillas.

Furthermore, critical bandwidths were not affected for any test frequencies associated with cochlear regions which suffered up to total outer hair cell loss. Critical bandwidths

were affected however when inner hair cell losses of 40% or more occurred in addition to outer hair cell loss. When this occurred, masked threshold bandwidth functions were flattened suggesting destruction or widening of the critical band mechanism.

DISCUSSION

The results of this experiment suggest that outer hair cell elimination in a cochlear region does not affect critical bandwidths for those test frequencies tonotopically located in the affected cochlear region. Rather, cochlear frequency selectivity is affected only when more than 40% of inner hair cells are also involved in the lesion. This conclusion depends upon certain assumptions.

First, it was assumed that (a) hair cells appearing normal under differential interference microscopy were functionally normal, (b) hair cell lesions were stable and did not deteriorate during the 36 days of post-drug initial bandwidth testing, and (c) ototoxic effects were localized at the hair cell level, leaving associated neural elements unaffected. Assumptions (a) and (c) were similar to those made by Ryan & Dallos (1975).

A detailed knowledge of the effect of aminoglycoside antibiotics on hair cell activity and intracellular histopathology is not yet available. However, Wersäll (1973) reported that intracellular changes occur most rapidly immediately after drug treatment in guinea pigs, followed by a period of relative stability. Accordingly, Ryan & Dallos (1975) and the present study have found stable behavioural auditory thresholds around 7–14 days following drug administration. In addition, the present study found stable thresholds again at 36 days after initial post-drug testing. These findings lend support to assumption (b) above. When survival times extend beyond about 3 months, long-term hair cell degeneration may be expected (Aran & Darrouzet 1975) accompanied by secondary degeneration of the spiral ganglion and the acoustic nerve (Ostyn & Tyberg-

hein 1968) which does not occur at earlier stages (Galasińska-Pomykoł et al 1975). Therefore the present study was designed to be completed before such long term changes took place supporting assumption (c). Assumption (a) is supported in part by the correlation between auditory threshold elevations and the degree of hair cell loss seen in Table I. This assumption may not be critical in any case since the results showed that the inner hair cells were functioning at least well enough to mediate critical bandwidths normally.

Second it was assumed that critical bandwidths reflect cochlear frequency selectivity and are not primarily elaborated by higher auditory centres. Since Fletcher (1940) first described the critical band its locus has been assumed to be at the cochlea (Sharf 1970). This assumption has been supported by findings that the critical bandwidth appears as an exponential function of distance along the basilar membrane and that critical bandwidths correspond to regular basilar membrane distance (Greenwood 1974, Pickles 1975). Zwislocki (1965) has postulated that critical bandwidths correspond to equal numbers of cochlear neurons. Similarly critical bandwidths have been reported to be proportional to frequency difference limens (Fletcher 1940, Sharf 1970, Zwicker 1970) although evidence for this is conflicting (Moore 1974, Pickles 1975, Watson 1963).

The most significant evidence for the view that the critical band mechanism resides in the cochlea comes from studies which make direct comparisons between critical bandwidths and recorded effective bandwidths of single auditory nerve fibres. Evans (1975a) and Evans & Wilson (1971) showed that the effective bandwidth of frequency tuning curves in cats agree well with critical bandwidths measured in man by Zwicker et al (1957). However when Pickles (1975) compared critical bandwidths in cats with the neural data of Evans & Wilson (1971) of the same species he found that the critical bandwidths were consistently

wider than the nerve fibre bandwidths. This result persisted when Pickles & Comis (1976) measured nerve fibre bandwidths using acoustic stimulation similar to the narrow-band masking technique employed in the psychoacoustic study.

However mean pre-drug critical bandwidths across cats in the present study were consistently smaller than Pickles (1975) reported at all frequencies higher than 1 kHz. Therefore the present mean critical bandwidth values show overlapping with the neural bandwidth data of Evans & Wilson (1971) which did not occur for Pickles' mean critical bandwidth data. It may be that differing behavioural techniques account for the discrepancy between these and Pickles' data. Seaton & Trahiotis (1973) suggested that frequency resolving power measurements in animals can depend upon the behavioural technique employed. Certainly cats' critical bandwidths still need to be measured with techniques other than narrow-band masking. Nevertheless it appears that the difference between physiological and psychophysical bandwidths may not be as great as Pickles (1975) reported.

Further evidence for a cochlear locus of the critical band should derive from observations of impaired cochleae. In human studies evidence of disturbed critical bands in impaired cochleae has been confusing (de Boer 1959, de Boer & Bouwmeester 1974, Martin 1974). However by using animals the present study could directly compare behavioural and histological data. Results showed that the critical band mechanism was disturbed only in cochlear regions suffering significant hair cell lesions. This suggests a tonotopic location of critical bands as postulated by Greenwood (1961b) and would not be expected if critical bands were primarily elaborated in auditory centres higher than the cochlea.

A potential difficulty in the procedure of this experiment is the accuracy of the frequency-to-place relationships inferred for each cochleogram on the basis of organ of Corti length according to the formula provided by Kiang

Mal (1970) It may be that these relationships do not hold for all organ of Corti lengths. For instance, Certainly the results of cochlear microphonic threshold measurements taken from cats 1, 3 and 4 tend to support the frequency maps. Cat 1 for instance showed a cochlear microphonic threshold elevation at 4 kHz of 37 dB from the mean threshold at 1 and 3 kHz, and the elevation increased to more than 40 dB for frequencies of 8 kHz and above. This is the expected cochlear microphonic threshold elevation pattern in view of the finding that outer hair cells are the most influential in cochlear microphonic production, exceeding that of inner hair cells by about 40 dB (Dallos & Wang 1974). Similar agreement between the pattern of hair cell losses and cochlear microphonic threshold elevations were found for cats 3 and 4.

If cochlear frequency sharpening is reflected in both behavioural critical bandwidths and the bandwidth of neural tuning curves, then broadened critical bands should be expected under conditions of selective outer hair cell elimination in the same way as neural curves appear to be broadened as reported by Kiang et al. (1970) and Evans (1975a, b). This expectation was not supported by the present experiment. Instead normal critical bandwidths depended only upon the integrity of more than 40% of the population of inner hair cells in the relevant cochlear region. It appears that selective outer hair cell elimination does not affect this frequency analytic function and that inner hair cells alone can account for the cochlear frequency sharpening at least for the moderate stimulus intensity levels employed in this experiment.

These results may be accounted for by a model of inner-outer hair cell interaction proposed by Dallos et al. (1977). The model derives from tuning curves measured in normal and kanamycin-treated chinchillas. The authors describe an outer hair cell contribution to tuning curves which is schematized as a flat-topped filter providing a frequency dependent gain on inner hair cell

activity whose effect is greatest at and immediately surrounding the characteristic frequency. Thus when outer hair cells are selectively eliminated the tuning curve tip is truncated but its bandwidth is not widened. Cochlear frequency selectivity can therefore be mediated by inner hair cell activity alone while outer hair cells allow the inner hair cells to function at low signal levels around the characteristic frequency. Accordingly Russell & Selick (1977) have recorded intracellularly from inner hair cells in the guinea pig cochlea, and found that inner hair cells are tuned as sharply as auditory nerve fibres.

Finally since it was found that critical bandwidths were not affected until at least 40% of inner hair cells were missing there appears to be a considerable redundancy in the inner hair cell system.

ACKNOWLEDGEMENT

This research was supported from the National Health and Medical Research Council of Australia. The authors wish to thank M. R. Shepherd and Mr R. J. Waltherden for technical assistance.

ZUSAMMENFASSUNG

Kritische Bandbreiten und absolute Frequenzschwellenwerte wurden bei Katzen vor und nach Behandlung mit Kanamycin gemessen, welche Verlust von inneren und äußeren Haarzellen bewirkte. Die Verluste von Haarzellen wurden an Cochleogrammen gemessen, die von Oberflächenpräparaten für das Organ von Corti konstruiert wurden. Die Resultate lassen darauf schließen, daß für die Versuchsfrequenzen und Reizintensitäten, die benutzt wurden, kritische Bandbreiten für Frequenzen, die tonotopisch im Zoon der Cochlea lokalisiert waren, wo nur äußere Haarzellen verloren wurden, nicht beeinflusst wurden. Die kritischen Bandbreiten wurden nur dann verbreitert oder nicht ausßer wenn Verluste von inneren Haarzellen, die 40% überstiegen auch vom kompletten Verlust von äußeren Haarzellen begleitet waren. Das Experiment läßt darauf schließen, daß die cochleäre Frequenzselektivität von den inneren Haarzellen allein beeinflusst werden kann.

REFERENCES

- Arad, J.-M. & Derronzet, J. 1975 Observation of click evoked compound VIII nerve responses before, during and over seven months after kanamycin treatment in the guinea pig. *Acta Otolaryngol* (Stockh) 79: 4.
- Cardozo, B. L. 1974. Frequency discrimination at the threshold. In *Facts and Models in Hearing* (ed. E.

- Zwicker & E Terhardt) Springer Verlag Berlin-Hesdelberg-New York
- Dallos, P & Ryan, A 1975 Frequency selectivity mediated by inner hair cells alone *J Acoust Soc Am* 57 Suppl 1 S40.
- Dallos P, Ryan A, Harris D, McGee T & Ozdammar O 1977 Cochlear frequency selectivity in the presence of hair cell damage. In *Psychophysics and Physiology of Hearing* (ed E F Evans & J P Wilson) Academic Press New York and London
- Dallos P & Wang C Y 1974 Bioelectric correlates of Kanamycin intoxication *Audiology* 13 777
- de Boer E 1949 Measurement of the critical bandwidth in cases of perception deafness *3rd Int Cong on Acoustics* p 100 Stuttgart
- de Boer E & Bouwmeester J 1974 Critical bands and sensorineural hearing loss *Audiology* 13 236.
- Elliott D N, Stein L. & Harrison III J 1960 Determination of absolute-intensity thresholds and frequency-difference thresholds in cats *J Acoust Soc Am* 32 380
- Engström H, Ades H W & Anderson A 1966. *Structural Pattern of the Organ of Corti* Almqvist & Wiksell Stockholm
- Evans E F 1972. The frequency response and other properties of single fibres in the guinea pig cochlear nerve *J Physiol* 226 263
- 1974 The effects of hypoxia on the tuning of single fibres in the cochlear nerve *J Physiol* 238 65
- 1975a The sharpening of cochlear frequency selectivity in the normal and abnormal cochlea. *Audiology* 14 419
- 1975b Normal and abnormal functioning of the cochlear nerve *Symp Zool Soc London* Vol 37 133
- Evans E F & Klinke R. 1974 Reversible effects of cyanide and furosemide on the tuning of single cochlear fibres *J Physiol* 242 129P
- Evans E F & Wilson J P 1971 Frequency sharpening of the cochlea: the effective bandwidth of cochlear nerve fibres *7th Int Cong on Acoustics* 3 453 Akademiai Kiado Budapest
- Fletcher H 1940 Auditory patterns. *Rev Modern Phys* 12 47
- Galasitskaja-Pomykol I, Krochmalas, E, Oldak, B & Hryszko S 1975 Karyometric studies of the ventral cochlear nucleus in kanamycin treated guinea pigs *Laryngol Rhinol Otol* 54 418
- Greenwood D D 1961a Auditory masking and the critical band. *J Acoust Soc Am* 33 484
- 1961b Critical bandwidth and the frequency coordinates of the basilar membrane. *J Acoust Soc Am* 33 1344
- 1974 Critical bandwidth in man and some other species in relation to the travelling wave envelope. In *Sensation and Measurement* (ed H R Moskowitz, B Sharf & J C. Stevens) D Reidel Dordrecht Holland
- Kiang N Y S, Moxon E. C. & Levine R. A. 1970. Auditory nerve activity in cats with normal and abnormal cochleas. In *Sensorineural Hearing Loss* (ed G E W Wolstenholme & J Knight) Churchill London
- Martin, M C 1974 Critical bands and sensorineural hearing loss *Scand Audiol* 3 133
- Moore B C J 1974 Relation between the critical bandwidth and the frequency-difference limen *J Acoust Soc Am* 55 359
- Nienhuys T G W & Clark, G M. 1978. Frequency discrimination following the selective destruction of cochlear inner and outer hair cells. *Science* 199 1376
- Ostyn F & Tyberghem, J 1968 Influence of some streptomycetes antibiotics on the inner ear of the guinea pig. *Acta Otolaryngol* (Stockh) Suppl. 34
- Pickles J O 1975 Normal critical bands in the cat *Acta Otolaryngol* (Stockh) 80 45
- Pickles J O & Cornis B D 1976 Auditory-nerve fibre bandwidths and critical bandwidths in the cat *J Acoust Soc Am* 60 1151
- Russell I J & Sellick P M 1977 Tuning properties of cochlear hair cells *Nature* 267 858.
- Ryan A & Dallos P 1975 Effect of absence of cochlear outer hair cells on behavioural auditory threshold. *Nature* 253 44
- Schuknecht, H F 1953 Techniques for study of cochlear function and pathology in experimental animals: development of the anatomical frequency scale for the cat *AMA Arch Otolaryngol* 58 377
- Seaton, W H & Trahiotis C. 1974 Comparison of direct and indirect measures of critical bands in monaural chinchilla. *J Acoust Soc Am* 53 376, 555
- Sharf B 1970 Critical bands. In *Foundations of Modern Auditory Theory* (ed J V Tobias) Academic Press, New York and London
- Smith J 1970 Conditioned suppression as an animal psychophysical technique. In *Animal Psychophysics: the design and conduct of sensory experiments* (ed W C. Stebbins) Appleton-Century-Crofts, New York
- Watson C S 1963 Masking of pure tones by noise for the cat. *J Acoust Soc Am* 35 167
- Wersäll J 1973 Problems and pitfalls in studies of cochlear hair cell pathology. In *Basic Mechanisms in Hearing* (ed A R. Møller) Academic Press, New York and London.
- Zwicker E 1970. Masking and psychological excitation as consequences of the cat's frequency analysis. In *Frequency Analysis and Periodicity Detection in Hearing* (ed R. Plomp & G F Smoorenberg). Sijthoff-Land
- Zwicker E, Flottorp G & Stevens, S S 1957 Critical bandwidth in loudness summation *J Acoust Soc Am* 29 548.
- Zwislocki J J 1965 Analysis of some auditory characteristics. In *Handbook of Mathematical Psychology* (ed R D Luce III, R Bush & E Galanter) III Wiley New York
- 1975 Phase opposition between inner and outer hair cells and auditory sound analysis *Audiology* 14 441.

Professor Graeme M Clark
The Royal Victorian Eye and
Ear Hospital
East Melbourne
Vic 3002
Australia

EFFECTS OF KANAMYCIN ON THE AUDITORY EVOKED RESPONSES DURING POSTNATAL DEVELOPMENT OF THE HEARING OF THE RAT

S Ozako, T Tokimoto and S Matsuura

From the Department of Physiology and the Department of Otorhinolaryngology, Osaka City University Medical School, Osaka, Japan

(Received February 20 1979)

Abstract. The ototoxic effects of kanamycin were studied rats during the early postnatal period and at an adult age. Brain stem potentials as well as auditory cortical potentials were used for the estimating of ototoxic damage. The auditory potentials decreased promptly and markedly in the animals which were treated daily with 400 mg/kg body weight of kanamycin starting from the 11th day after birth. In these animals, the auditory potentials were almost completely abolished within 10 days after the beginning of the kanamycin treatment. However, when the same amount of kanamycin was applied earlier or later than that, avoiding the period of the sexual appearance and the greatest development of auditory functions (from the 11th to the 15th day after birth in the rat), the auditory potentials were not apparently damaged. In light and scanning electronmicroscopy marked ototoxic changes were observed which underlay the functional damage. The meaning of these findings is discussed.

The ototoxic effects of aminoglycosidic antibiotics have been intensely studied since the initial clinical reports on streptomycin appeared (Hinsshaw & Feldman 1945; Brown & Hinsshaw 1946). It has been established in both clinical and experimental studies that aminoglycosidic antibiotics suppress cochlear and vestibular functions by primarily damaging sensory hair cells (Hawkins 1959; Jørgensen & Schmidt 1962; Kobonen & Tarkkanen 1969). It is also well known that the ototoxic effects of aminoglycosidic antibiotics usually appear very slowly following systemic administration of the drugs in the adult animals (Hawkins, 1959; Aran and Darrouzet 1975; Farkashady et al. 1963). However little information is available on the susceptibility of auditory organs during their maturation process, since most of the investigations on the ototoxicity have been conducted on the adult animals.

In the present study, rats in the early post-

natal period were treated with kanamycin and the damage thereby produced in hearing was studied by recording auditory evoked responses (Jewett & Romano 1972; Tokimoto et al. 1977). Rats were used because their auditory function as in mice is very poorly developed at birth (Kikuchi & Hilding, 1965). In some of the animals morphological studies of the sensory epithelium of the inner ear were studied with light and scanning electron microscopy.

It was found in the present study that there is a specially susceptible period (critical period) which lasted for about a week in the early post-natal period. The mechanism underlying this finding was discussed from a point of view that the slow appearance of the ototoxic effects in adult animals may be attributable to their slow accumulation in the endolymphatic space (Stupp et al. 1966; Voldrich 1965; Watanabe et al. 1969; Toyoda & Tachibana, 1978).

MATERIAL AND METHODS

More than 105 rats from 18 different litters were used at various ages from birth to adulthood. Recording electrodes were mounted on the scalp of each animal before they were used for the experiment. The operation was carried out under anesthesia with sodium pentobarbital (30 mg/kg intraperitoneal) following a pre application of ether. The small incision was made to the skin and some muscles were removed before two small pin-type recording electrodes were pricked into the skull. They

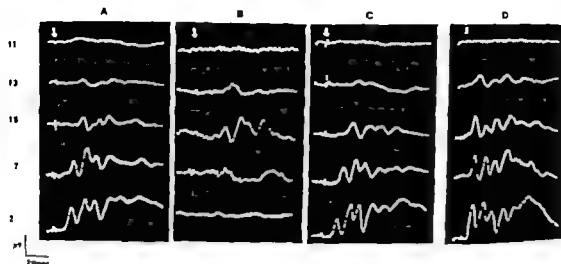

Fig. 1 Sample records of BSRs indicating effect of kanamycin on hearing in neonatal rats. Five responses in each column were obtained from one and the same rat on different dates. Kanamycin (400 mg/kg) was applied from 1st to 10th day after birth (A) from 11th to 20th (B)

and from 15th to 23rd (C) (D) Control records from a rat without administration of kanamycin. Figures on the left indicate the days after birth. Stimulus: single wave of sound at 4000 Hz and 80 dB SPL.

were fixed to the place with the help of dental cement or aron alpha. The electrodes once mounted could usually be used throughout the course of the experiment. When the electrodes were taken off they were refixed to the original site as far as possible.

Kanamycin (daily dose of 400 mg/kg, 200 mg/kg or less) was applied for certain days according to the schedule of the experiment. In animals which received a daily dose of 400 mg/kg the increase in the body weight was slowed down as compared with the control. Some of the animals, especially younger ones, died during the course of experiments but they were less than 10% in number. None of the rats which received a daily dose of 200 mg/kg or less died. In some animals gentamycin (150 mg/kg) and dehydrokanamycin B (DKB, 200 mg/kg) were also applied.

Summated auditory responses were recorded under light anesthesia (25 mg/kg pentobarbitone or ether only) at an interval of a few days. Younger rats mostly recovered completely from the anesthesia within 4 or 5 hours and began to suckle. If they did not begin to suckle several hours after the recording the data were discarded. Data on adult animals were also discarded when they awakened too

slowly after anesthesia in recording session.

Methods for recording have been described elsewhere (Tokimoto et al. 1977). Potentials were averaged with an averaging computer (Nihon Kohden ATAC 201). 999 responses for the brainstem responses and 100 responses for the cortical evoked potentials. The analysis time used was 10 msec for the brain stem responses (BSR) and 100–250 msec for the auditory evoked cortical responses (AEP). The output of the averaging computer was recorded by a camera or X-Y recorder (TOA XYR 1A). Electroencephalogram was monitored on an oscilloscope (Tektronix 5130N).

For sound stimulation, tone pips or one cycle of sound wave of various intensities and frequencies were delivered through a loud speaker placed about 20 cm from the animal. The rate of stimulation was about 1/sec for the AEP and 5–10/sec for the BSR. The sound intensity was measured with a condenser microphone placed in between two ears and expressed with reference to the sound pressure level (0.0002 dyne/cm²). In some of the experiments, simulated AEPs were evoked by delivering electrical shocks to the eighth nerve fibers within the cochlea. For the stimulation a pair of tungsten wire electrodes (tip dia-

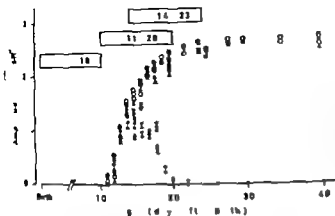

Fig. 2. Amplitude of BSRs plotted against animals' ages. Summary of results from three groups of rats treated with kanamycin (400 mg/kg daily for 10 days) with different time schedules. Periods of drug administration are shown together with symbols.

meter 0.1 mm, interpolar distance about 0.3 mm) were inserted into the cochlea near its apex.

For microscopy cochleas on either side were excised under ether anaesthesia. Immediately after the excision cochleas were washed several times and fixed with 2.5% glutaraldehyde. Post fixation of the tissue was performed in buffered 1% OsO₄. Further processing of the specimen was done by alcohol dehydration and one cochlea was used for the scanning electron microscopy and the other for light microscopy. For the former critical point drying and sputtering with thin gold layer was made and the specimen was examined with an electron microscope (JSM 50A).

RESULTS

Effects on BSR of kanamycin administered at different stages of development

It was found in the present study that the effect of kanamycin on the BSR in the early neonatal period was quite different depending on the schedules of its administration. In the present series of experiment kanamycin was administered to neonatal rats with three different schedules. Typical results from one such experiment are illustrated in Fig. 1.

In normal rats not treated with kanamycin the BSR usually appeared first from the 11th to the 13th day after birth and showed a rapid development thereafter as shown in Fig. 1D (Jewett & Romano 1977; Tokimoto et al.

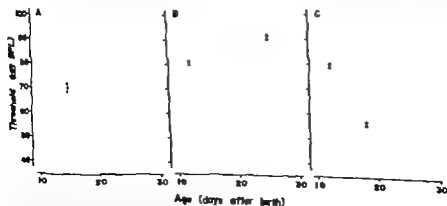

Fig. 3. Threshold sound intensity for BSRs in rats treated with kanamycin (400 mg/kg daily for 10 days) with three different time schedules. Kanamycin was applied from 1st to 20th (B) and

from 11th to 20th (C). Open circles in (A) denote control obtained from the normal rats. Sound, 4000 Hz and 80 dB SPL.

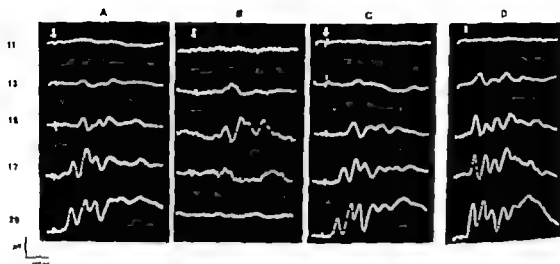

Fig. 1 Sample records of BSRs indicating effect of kanamycin on hearing in neonatal rats. Five responses in each column were obtained from one and the same rat on different dates. Kanamycin (400 mg/kg) was applied from 1st to 10th day after birth (A) from 11th to 20th (B)

and from 15th to 20th (C) (D) Control records from rat without administration of kanamycin. Figures on the left indicate the days after birth. Stimulus: single wave sound at 4000 Hz and 80 dB SPL.

were fixed to the place with the help of dental cement or aron alpha. The electrodes once mounted could usually be used throughout the course of the experiment. When the electrodes were taken off, they were refixed to the original site as far as possible.

Kanamycin (daily dose of 400 mg/kg, 200 mg/kg or less) was applied for certain days according to the schedule of the experiment. In animals which received a daily dose of 400 mg/kg, the increase in the body weight was slowed down as compared with the control. Some of the animals, especially younger ones, died during the course of experiments, but they were less than 10% in number. None of the rats which received a daily dose of 200 mg/kg or less died. In some animals, gentamycin (150 mg/kg) and dehydrokanamycin B (DKB, 200 mg/kg) were also applied.

Summated auditory responses were recorded under light anesthesia (25 mg/kg pentobarbitone or ether only) at an interval of a few days. Younger rats mostly recovered completely from the anesthesia within 4 or 5 hours and began to suckle. If they did not begin to suckle several hours after the recording, the data were discarded. Data on adult animals were also discarded when they awakened too

slowly after anesthesia in recording session.

Methods for recording have been described elsewhere (Tokimoto et al. 1977). Potentials were averaged with an averaging computer (Nihon Kohden ATAC 201). 999 responses for the brainstem responses and 100 responses for the cortical evoked potentials. The analysis time used was 10 msec for the brainstem responses (BSR) and 100–250 msec for the auditory evoked cortical responses (AEP). The output of the averaging computer was recorded by a camera or X-Y recorder (TOXYR 1A). Electroencephalogram was monitored on an oscilloscope (Tektronix 5130N).

For sound stimulation, tone pips or one cycle of sound wave of various intensities at frequencies were delivered through a loudspeaker placed about 20 cm from the animal. The rate of stimulation was about 1/sec for the AEP and 5–10/sec for the BSR. The sound intensity was measured with a condenser microphone placed in between two ears and expressed with reference to the sound pressure level (0.0002 dyne/cm²). In some of the experiments, simulated AEPs were evoked by delivering electrical shocks to the eighth nerve fibers within the cochlea. For the stimulation, a pair of tungsten wire electrodes (tip dia

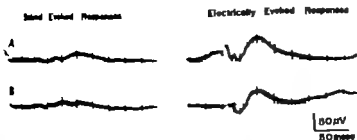

Fig. 5 Sound-evoked cortical responses (AEP) and electrically stimulated responses recorded from 2 rat. treated with kanamycin. Kanamycin was applied from 11th to 20th day: 400 mg/kg in (A) and 200 mg/kg in (B). Potentials were recorded on 23rd day after birth in (A) and on 25th day in (B).

depressed the auditory responses when applied from the 11th to the 20th day after birth. Namely the most effective actions were observed when these antibiotics were applied during the period which includes the phase of greatest development of the hearing.

Effects of kanamycin on the threshold sound intensity required for the production of the BSR

In this series of experiment the effect of kanamycin was measured by observing changes in the threshold sound intensity required just to evoke the BSR in neonatal rats. Sound frequency was 8000 Hz. Kanamycin (400 mg/kg) was applied daily for 10 days to 13 rats with three different schedules as in the previous series of experiment. Generally speaking, results obtained with this method were more or less similar to those obtained with the constant sound intensity.

In normal rats the threshold of the auditory responses decreased with the lapse of day following their initial appearance and became below 50 dB SPL within about 3 weeks after the birth. Now in a group of rats to which the drug application continued until just before the first appearance of the auditory response the time course of changes in the threshold was about the same as that observed in the control rats (Fig. 3A). It was observed however that the reduction in the threshold took place less rapidly and also insufficiently as compared with the control. The final threshold was 5 to 20 dB higher than the control. But such differences were no more observed when the drug application was stopped 4 or 5

days prior to the first appearance of the BSR (open marks in Fig. 3A).

On the contrary in a group of rats to which the same dose of kanamycin (400 mg/kg) was applied from the 11th to the 20th day after birth the threshold which had so far been decreasing began to increase after 4-5 days following the start of the drug application. The threshold continued to increase even after the end of the drug application eventually leading to a state in which no BSR was evoked even with the maximum intensity of the stimulus (110 dB SPL, Fig. 3B).

When the administration of kanamycin (400 mg/kg) started about 2 weeks after the birth no detectable effect was produced on the time course of changes in the threshold (Fig. 3C).

Effects of kanamycin on auditory responses of the adult rats

As a control experiment effects of kanamycin (400 mg/kg daily) on the BSRs were observed in more than 15 adult rats. All the rats used were more than 2 months old when the drug administration started. Fig. 4A shows sample responses from a same rat. Stimulus sound used was 4000 Hz and 80 dB SPL. In Fig. 4B normalized amplitude of the BSRs of all the animals tested are plotted against the number of days following the start of the drug administration. In normalizing the amplitude the average value of more than three BSRs obtained from each rat prior to the start of the drug application was taken as the norm and expressed as 100%. Responses recorded without the drug application usually fell within

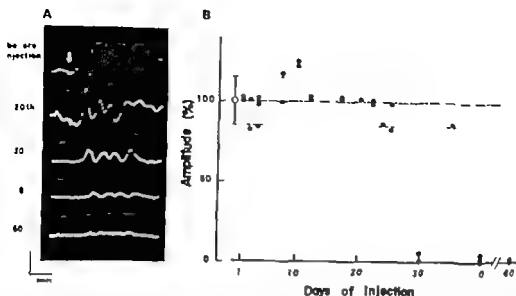

Fig. 4. Changes in amplitude of the BSRs in adult rat treated with kanamycin with a daily dose of 400 mg/kg. (A) Sample records showing development of drug effect in one and the same rat during drug application. Attached

figures denote days after starting drug application. (B) Summary of results obtained from 16 rats. See text for further explanations.

1977). Now in a group of rats kanamycin (400 mg/kg) was daily applied from the first day of the birth to the 10th day. However as shown in Fig. 1A the pattern development of the BSR in this group of rats was not much different from that observed in the control rat. Results obtained in 7 other rats in this group are plotted with filled triangles in Fig. 2. The only difference in this group of rats was a slightly smaller size of BSR as compared with the control group (open circles). But even this small difference in the amplitude was no more apparent when kanamycin was administered only up to the 8th day, namely when the administration of the drug was stopped 3–4 days before the initial appearance of the BSR.

On the contrary, a marked suppression of the BSRs was observed in the group of rats to which kanamycin (400 mg/kg) was administered from the 11th to the 20th day after birth. As shown in Fig. 1B the BSRs in this group of rats developed apparently normally up to the 15th day or so but responses tended to decrease rapidly thereafter and were almost abolished after the 20th day. More than 15 rats were treated with kanamycin with this schedule and the results obtained were

plotted in Fig. 2 with filled circles. Without any exception the BSRs in this group of rats began to decline markedly after the 15th day of the birth, i.e. the fourth day following the start of the drug administration and the BSRs were almost totally abolished after the 20th day of the birth. Also almost no recovery was observed after the end of the drug administration. With this schedule of administration, kanamycin at a daily dose of 200 mg/kg produced a quite marked effect on the BSR. Namely the amplitude of the BSR was depressed in the average below 30% of the control.

When the start of the drug application was delayed slightly, i.e. until after a few days following the start of the initial rapid phase of development of the BSR, the application of the same daily dose of kanamycin (400 mg/kg) for 10 days produced almost no effect on the BSRs (Fig. 1C). Results obtained from 7 rats of this group are plotted in Fig. 2 with filled squares.

Effects of gentamicin and DKB on BSR and AEP were similar to those of kanamycin. Gentamicin and DKB with a daily dose of 150 and 200 mg/kg respectively almost completely

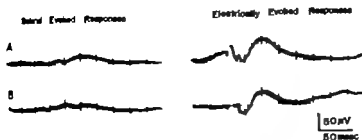

Fig 5 Sound-evoked cortical responses (AEP) and electrically stimulated responses recorded from 2 rats treated with kanamycin. Kanamycin was applied from 11th to 20th day 400 mg/kg in (A) and 200 mg/kg in (B). Potentials were recorded on 23rd day after birth in (A) and on 25th day in (B).

depressed the auditory responses when applied from the 11th to the 20th day after birth. Namely the most effective actions were observed when these antibiotics were applied during the period which includes the phase of greatest development of the hearing.

Effects of kanamycin on the threshold sound intensity required for the production of the BSR

In this series of experiment the effect of kanamycin was measured by observing changes in the threshold sound intensity required just to evoke the BSR in neonatal rats. Sound frequency was 8000 Hz. Kanamycin (400 mg/kg) was applied daily for 10 days to 13 rats with three different schedules as in the previous series of experiment. Generally speaking, results obtained with this method were more or less similar to those obtained with the constant sound intensity.

In normal rats, the threshold of the auditory responses decreased with the lapse of day following their initial appearance and became below 50 dB SPL within about 3 weeks after the birth. Now in a group of rats to which the drug application continued until just before the first appearance of the auditory response the time course of changes in the threshold was about the same as that observed in the control rats (Fig. 3 A). It was observed however that the reduction in the threshold took place less rapidly and also insufficiently as compared with the control. The final threshold was 5 to 20 dB higher than the control. But such differences were no more observed when the drug application was stopped 4 or 5

days prior to the first appearance of the BSR (open marks in Fig. 3 A).

On the contrary in a group of rats to which the same dose of kanamycin (400 mg/kg) was applied from the 11th to the 20th day after birth the threshold which had so far been decreasing began to increase after 4-5 days following the start of the drug application. The threshold continued to increase even after the end of the drug application eventually leading to a state in which no BSR was evoked even with the maximum intensity of the stimulus (110 dB SPL, Fig. 3 B).

When the administration of kanamycin (400 mg/kg) started about 2 weeks after the birth no detectable effect was produced on the time course of changes in the threshold (Fig. 3 C).

Effects of kanamycin on auditory responses of the adult rats

As a control experiment effects of kanamycin (400 mg/kg, daily) on the BSRs were observed in more than 15 adult rats. All the rats used were more than 2 months old when the drug administration started. Fig. 4 A shows sample responses from a same rat. Stimulus sound used was 4000 Hz and 80 dB SPL. In Fig. 4 B normalized amplitude of the BSRs of all the animals tested are plotted against the number of days following the start of the drug administration. In normalizing the amplitude the average value of more than three BSRs obtained from each rat prior to the start of the drug application was taken as the norm and expressed as 100%. Responses recorded with out the drug application usually fell within

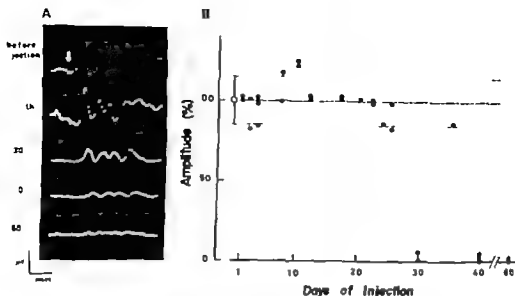

Fig 4 Changes in amplitude of the BSRs in adult rat treated with kanamycin with a daily dose of 400 mg/kg. (A) Sample records showing development of drug effect in one and the same rat during drug application. Attached

figures denote days after starting drug application (B) Summary of results obtained from 16 rats. See text for further explanations

1977) Now in a group of rats kanamycin (400 mg/kg) was daily applied from the first day of the birth to the 10th day. However as shown in Fig 1A the pattern development of the BSR in this group of rats was not much different from that observed in the control rat. Results obtained in 7 other rats in this group are plotted with filled triangles in Fig 2. The only difference in this group of rats was a slightly smaller size of BSR as compared with the control group (open circles). But even this small difference in the amplitude was no more apparent when kanamycin was administered only up to the 8th day, namely when the administration of the drug was stopped 3–4 days before the initial appearance of the BSR.

On the contrary a marked suppression of the BSRs was observed in the group of rats to which kanamycin (400 mg/kg) was administered from the 11th to the 20th day after birth. As shown in Fig 1B the BSRs in this group of rats developed apparently normally up to the 15th day or so but responses tended to decrease rapidly thereafter and were almost abolished after the 20th day. More than 15 rats were treated with kanamycin with this schedule and the results obtained were

plotted in Fig 2 with filled circles. Without any exception the BSRs in this group of rats began to decline markedly after the 15th day of the birth, i.e. the fourth day following the start of the drug administration and the BSRs were almost totally abolished after the 20th day of the birth. Also almost no recovery was observed after the end of the drug administration. With this schedule of administration kanamycin at a daily dose of 200 mg/kg produced a quite marked effect on the BSR. Namely the amplitude of the BSR was depressed in the average below 30% of the control.

When the start of the drug application was delayed slightly, i.e. until after a few days following the start of the initial rapid phase of development of the BSR, the application of the same daily dose of kanamycin (400 mg/kg) for 10 days produced almost no effect on the BSRs (Fig 1C). Results obtained from 7 rats of this group are plotted in Fig 2 with filled squares.

Effects of gentamicin and DKB on BSR and AEP were similar to those of kanamycin. Gentamicin and DKB with a daily dose of 140 and 200 mg/kg respectively almost completely

Fig 3 Sound-evoked cortical responses (AEP) and electrically stimulated responses recorded from rats treated with kanamycin. Kanamycin was applied from 11th to 20th day 400 mg/kg in (A) and 200 mg/kg in (B). Potentials were recorded on 23rd day after birth in (A) and on 25th day in (B).

depressed the auditory responses when applied from the 11th to the 20th day after birth. Namely the most effective actions were observed when these antibiotics were applied during the period which includes the phase of greatest development of the hearing.

Effects of kanamycin on the threshold sound intensity required for the production of the BSR

In this series of experiment, the effect of kanamycin was measured by observing changes in the threshold sound intensity required just to evoke the BSR in neonatal rats. Sound frequency was 8000 Hz. Kanamycin (400 mg/kg) was applied daily for 10 days to 13 rats with three different schedules as in the previous series of experiment. Generally speaking, results obtained with this method were more or less similar to those obtained with the constant sound intensity.

In normal rats the threshold of the auditory responses decreased with the lapse of day following their formal appearance and became below 50 dB SPL within about 3 weeks after the birth. Now in a group of rats to which the drug application continued until just before the first appearance of the auditory response the time course of changes in the threshold was about the same as that observed in the control rats (Fig. 3 A). It was observed however that the reduction in the threshold took place less rapidly and also insufficiently as compared with the control. The final threshold was 5 to 20 dB higher than the control. But, such differences were no more observed when the drug application was stopped 4 or 5

days prior to the first appearance of the BSR (open marks in Fig. 3 A).

On the contrary in a group of rats to which the same dose of kanamycin (400 mg/kg) was applied from the 11th to the 20th day after birth the threshold which had so far been decreasing began to increase after 4-5 days following the start of the drug application. The threshold continued to increase even after the end of the drug application eventually leading to a state in which no BSR was evoked even with the maximum intensity of the stimulus (110 dB SPL, Fig. 3 B).

When the administration of kanamycin (400 mg/kg) started about 2 weeks after the birth no detectable effect was produced on the time course of changes in the threshold (Fig. 3 C).

Effects of kanamycin on auditory responses of the adult rats

As a control experiment effects of kanamycin (400 mg/kg, daily) on the BSRs were observed in more than 15 adult rats. All the rats used were more than 7 months old when the drug administration started. Fig. 4 A shows sample responses from a same rat. Stimulus sound used was 4000 Hz and 80 dB SPL. In Fig. 4 B normalized amplitude of the BSRs of all the animals tested are plotted against the number of days following the start of the drug administration. In normalizing the amplitude the average value of more than three BSRs obtained from each rat prior to the start of the drug application was taken as the norm and expressed as 100%. Responses recorded without the drug application usually fell within

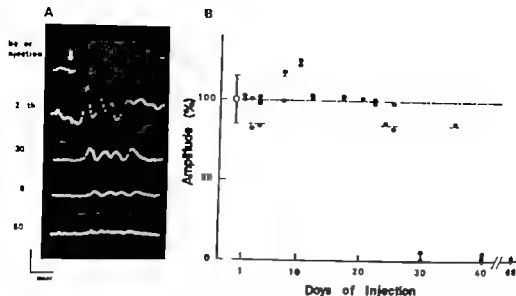

Fig 4 Changes in amplitude of the BSRs in adult rat treated with kanamycin with a daily dose of 400 mg/kg (A) Sample records showing development of drug effect in one and the same rat during drug application. Attached

figures denote days after starting drug application (B) Summary of results obtained from 16 rats. See text for further explanations.

1977) Now in a group of rats kanamycin (400 mg/kg) was daily applied from the first day of the birth to the 10th day. However as shown in Fig 1A the pattern development of the BSR in this group of rats was not much different from that observed in the control rat. Results obtained in 7 other rats in this group are plotted with filled triangles in Fig 2. The only difference in this group of rats was a slightly smaller size of BSR as compared with the control group (open circles). But even this small difference in the amplitude was no more apparent when kanamycin was administered only up to the 8th day, namely when the administration of the drug was stopped 3-4 days before the initial appearance of the BSR.

On the contrary a marked suppression of the BSRs was observed in the group of rats to which kanamycin (400 mg/kg) was administered from the 11th to the 20th day after birth. As shown in Fig. 1B the BSRs in this group of rats developed apparently normally up to the 15th day or so but responses tended to decrease rapidly thereafter and were almost abolished after the 20th day. More than 15 rats were treated with kanamycin with this schedule and the results obtained were

plotted in Fig 2 with filled circles. Without any exception the BSRs in this group of rats began to decline markedly after the 15th day of the birth i.e. the fourth day following the start of the drug administration and the BSRs were almost totally abolished after the 20th day of the birth. Also almost no recovery was observed after the end of the drug administration. With this schedule of administration kanamycin at a daily dose of 200 mg/kg produced a quite marked effect on the BSR. Namely the amplitude of the BSR was depressed in the average below 30% of the control.

When the start of the drug application was delayed slightly i.e. until after a few days following the start of the initial rapid phase of development of the BSR the application of the same daily dose of kanamycin (400 mg/kg) for 10 days produced almost no effect on the BSRs (Fig 1C). Results obtained from 7 rats of this group are plotted in Fig 2 with filled squares.

Effects of gentamicin and DKB on BSR and AEP were similar to those of kanamycin. Gentamicin and DKB with a daily dose of 140 and 200 mg/kg respectively almost completely

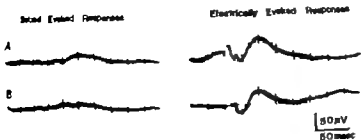

Fig 3 Sound-evoked cortical responses (AEP) and electrically stimulated responses recorded from rats treated with kanamycin. Kanamycin was applied from 11th to 20th day: 400 mg/kg in (A) and 200 mg/kg in (B). Potentials were recorded on 23rd day after birth in (A) and on 25th day in (B).

depressed the auditory responses when applied from the 11th to the 20th day after birth. Namely the most effective actions were observed when these antibiotics were applied during the period which includes the phase of greatest development of the hearing.

Effects of kanamycin on the threshold sound intensity required for the production of the BSR

In this series of experiment, the effect of kanamycin was measured by observing changes in the threshold sound intensity required just to evoke the BSR in neonatal rats. Sound frequency was 8000 Hz. Kanamycin (400 mg/kg) was applied daily for 10 days to 13 rats with three different schedules as in the previous series of experiment. Generally speaking, results obtained with this method were more or less similar to those obtained with the constant sound intensity.

In normal rats the threshold of the auditory responses decreased with the lapse of day following their initial appearance and became below 50 dB SPL within about 3 weeks after the birth. Now in a group of rats to which the drug application continued until just before the first appearance of the auditory response the time course of changes in the threshold was about the same as that observed in the control rats (Fig. 3A). It was observed however that the reduction in the threshold took place less rapidly and also insufficiently as compared with the control. The final threshold was 5 to 20 dB higher than the control. But, such differences were no more observed when the drug application was stopped 4 or 5

days prior to the first appearance of the BSR (open marks in Fig. 3A).

On the contrary in a group of rats to which the same dose of kanamycin (400 mg/kg) was applied from the 11th to the 20th day after birth the threshold which had so far been decreasing began to increase after 4-5 days following the start of the drug application. The threshold continued to increase even after the end of the drug application eventually leading to a state in which no BSR was evoked even with the maximum intensity of the stimulus (110 dB SPL, Fig. 3B).

When the administration of kanamycin (400 mg/kg) started about 2 weeks after the birth, no detectable effect was produced on the time course of changes in the threshold (Fig. 3C).

Effects of kanamycin on auditory responses of the adult rats

As a control experiment, effects of kanamycin (400 mg/kg daily) on the BSRs were observed in more than 15 adult rats. All the rats used were more than 2 months old when the drug administration started. Fig. 4A shows sample responses from a same rat. Stimulus sound used was 4000 Hz and 80 dB SPL. In Fig. 4B normalized amplitude of the BSRs of all the animals tested are plotted against the number of days following the start of the drug administration. In normalizing the amplitude the average value of more than three BSRs obtained from each rat prior to the start of the drug application was taken as the norm and expressed as 100%. Responses recorded without the drug application usually fell within



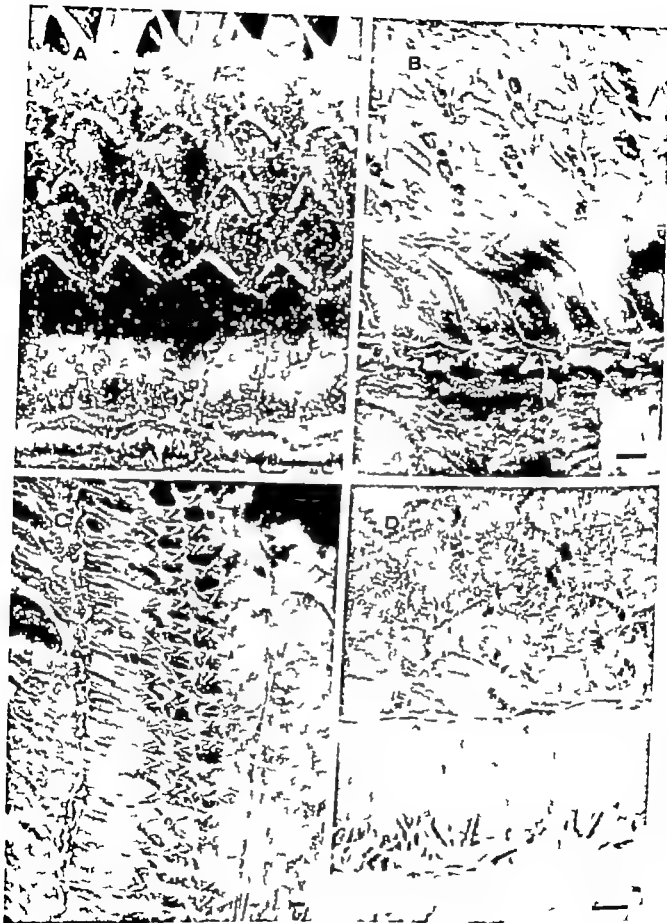

+15% of the norm as shown with broken lines in Fig. 4B.

Effects of kanamycin in adult rats appeared very slowly. The decrease in the amplitude of the BSRs took place only after 3 weeks following the start of the drug application. Thereafter, however, reduction in the BSR's amplitude progressed more or less quickly leading to their total abolition. In some animals the depression produced by kanamycin was preceded by a slight enhancement of the response (15–40%). Similar enhancement has been observed in the compound eighth nerve action potential of the guinea pig (Aran & Derrouzet, 1975) and in the microphonic potentials of the goldfish saccule (Matsuura et al. 1971). Usually no change in the response amplitude was observed prior to the end of the first week of kanamycin treatment.

Electrically simulated cortical auditory responses in animals treated with kanamycin

It has been demonstrated that the hair cells were easily damaged by aminoglycosidic antibiotics, but nerve fibers and their endings showed a much greater resistance (Duvall & Wernick 1964; Farokshidi et al. 1963). Huang et al. (1976) have reported that many cochlear afferent fibers in kanamycin-treated animals were found responsive to electrical stimulation, though they were unresponsive to sound. In the present study the intactness of the cochlear afferent fibers was demonstrated by delivering single electrical stimulation to the cochlea and by observing the cortical responses evoked by the stimulation. The stimulus was applied through a bipolar electrode inserted into the modiolus. Kanamycin (400 and 700 mg/kg) was applied to two groups of rats for 10 days from the 11th to the 20th day after birth. As shown in Fig. 5

left auditory evoked cortical responses in these rats were very small in amplitude and evoked with a longer latency. Stimulus sound used was 1000 Hz and 90 dB SPL. But, the simulated cortical responses evoked by electrical stimulation of the auditory nerve were not different from those observed in normal animals (Fig. 5 right). The stimulus intensity necessary to evoke maximum cortical responses in these treated animals stayed more or less in the same range as in normal rats.

Morphological changes produced by kanamycin of hair cells in various developmental stages

Fig. 6A shows what the normal sensory epithelium of the 18-day-old rat looks like. As has been reported by many investigators (Hawkins, 1959; Bosher & Warren 1971; Mikaelian & Ruben 1963; Kikuchi & Hilding 1965) the organ of Corti of the rat develops almost fully within 3 weeks after birth. When kanamycin sulfate (400 mg/kg) was applied for 4 days starting from the 11th day after birth and the animals were sacrificed on the following day, evident damage was detected in the organ of Corti, as shown in Fig. 6B, C. In these pictures a sporadic loss of sensory hairs was observed along with the fusion of hairs which was more frequent. Various other changes indicating a moderate injury to the sensory hairs existed, but the degree of cellular damage was not uniform among animals treated in the same way. When kanamycin was administered for a longer period, i.e. for 7–10 days starting from the 11th day after birth, pronounced damage was inflicted on almost every outer hair cell in every turn. There was a near-total or complete loss of the outer hair cells in the basal turn while the inner hair cells seemed to be well preserved (Fig. 6D). When kanamycin was applied before or after the period of the greatest development of hearing, the organ of Corti showed almost no change after treatment with the drug for 7–10 days. Thus a clear correlation was found between the functional losses as demonstrated in

Fig. 6. Scanning electronmicroscopic pictures of the sensory hairs. (A) Normal rat 18 days old. (B) rat 15 days old to which kanamycin was applied from 11th to 14th day after birth. (C) same as (B), but obtained from different rat. (D) rat 29 days old to which kanamycin was applied from 11th to 18th day after birth. Calibration, 2 μ m.

the BSRs and the damage to the hair cells as revealed by scanning electronmicroscopy

DISCUSSION

Aran & Darrouzet (1975) reported that click evoked VIII nerve responses in the guinea pig recorded with implanted electrodes decreased very markedly in amplitude within 8–10 days when treated with kanamycin for 8 days on a 400 mg/kg basis while in the present experiment auditory evoked responses of the adult rats (older than 60 days) showed almost no sign of decrease until 20 days even when the same daily doses of kanamycin were applied (Fig. 4). Thus the result of the present study indicates that rats are less susceptible to kanamycin than cats and guinea pigs in agreement with an earlier report by Hawkins (1959).

The main purpose of the present study is to demonstrate the presence of a specially susceptible period to kanamycin was fairly well attained. When kanamycin (400 mg/kg to 200 mg/kg) was applied daily from the 11th day after birth the BSR began to decrease within 4 days and almost disappeared within 10 days. The depressive action was quite drastic and different from those observed at other stages of development namely a daily administration of kanamycin (400 mg/kg) for 7–10 days barely modified the BSR when delivered preceding or following that special period.

The critical period observed in connection with the special susceptibility to kanamycin seems to coincide with the period of very rapid development in terms of the morphology and physiology of the inner ear. Bosher & Warren (1971) reported that the endocochlear potential and the cochlear microphonic potential in rats showed a sudden increase in size during the short period extending from the 11th to the 15th day after birth. The same thing was observed with the BSR (Tokimoto et al. 1977). At the beginning of the above period the stria vascularis tectorial membrane and the organ of Corti including the hair

cells supporting cells and the tunnel of Corti are completely differentiated. In particular the scala media and the perilymphatic space are fully formed at the period but there remains some rudimentary cells of Claudius lining the external sulcus (Bosher & Warren, 1971). Similar findings were reported by Mikaelian & Ruben (1965) in the normal CB-1 mouse. Kikuchi & Hilding (1965) also reported that in normal mice the organ of Corti appeared fully mature with stria vascularis almost complete at the time when cochlear microphonic potentials could be first recorded.

In this connection it is tempting to speculate on the mechanism which underlies the specially susceptible period to the kanamycin. It is now generally accepted that aminoglycoside antibiotics affect primarily the organ of Corti especially the hair cells (Duvall & Wersäll 1964; Hawkins & Engström 1964; Kohonen & Tarkkanen 1969) although damage to stria vascularis plexus cochlearis and supporting cells has also been reported (Mootz et al. 1972; Reddy & Igarashi 1962). One hypothesis by which to explain the presence of the critical period is that the antibiotics might gain access more easily during the critical period to the site of action on hair cells. Although direct evidence allowing one to localize the site of action of the antibiotics on the hair cells are still lacking a very prompt and reversible depression which appeared immediately after a local application to the excised lateral line and ampullar tissues as well as the decline in the microphonic potentials of the goldfish saccule upon intraluminal application may suggest a direct interference with the receptor mechanism acting on rather superficial structures presumably located on the hair-bearing surface of the sensory hair cells. At least initially their bonds with the substratum do not seem to be deep (Harada et al. 1967; Wersäll & Flock 1964; Matsuura et al. 1971; Duvall & Wersäll 1964; Hawkins & Engström 1964; Kohonen 1965; Wersäll et al. 1973; Stockhorst & Schacht 1977; Theopold 1977). Therefore the very slow initiation

if the ototoxic action of the antibiotics upon repeated systemic application and no occurrence of the ototoxic action in their single application in adult animals may be ascribed to a slow accumulation of the drugs in the inner ear and their protracted elimination (Vordlich 1965 Toyoda & Tachibana 1978 Mootz et al. 1972, Tachibana et al. 1978) and also to the difficulty in gaining access to the topical site of action on the hair cells from the perilymphatic spaces (Hamada et al. 1967 Nuttall et al. 1977).

In line with the above interpretation the rapid development of ototoxic effects of the antibiotics which appeared at the stages of the greatest development (from the 11th to the 15th day after birth) could mean that the drugs easily invade the endolymphatic space through structures such as the stria vascularis which has just started functioning or through the external sulcus which reaches full maturity only about 15 days after birth. According to this explanation it would not be necessary to assume an especially elevated susceptibility of the part of hair cells vis-à-vis the antibiotics at a certain developmental stage. Of course further investigation is necessary before the mechanism underlying the crucial period can be more fully elucidated. In particular the processes involved in the invasion and elimination of the antibiotics to and from the peri- and endolymphatic spaces must be clarified in greater detail (Tachibana et al. 1978 Mootz et al. 1972 Nuttall et al. 1977 Toyoda & Tachibana 1978).

However a finding especially relevant to the present study is the augmentation of the ototoxic effects by some diuretics. Namely a much faster occurrence of ototoxic effects of systemically applied aminoglycoside antibiotics was demonstrated in the adult guinea pigs in connection with the use of furosemide or ethacrynic acid. The effect appeared after the auditory responses had almost fully recovered from the depressive effect of the diuretics alone (Bosher et al. 1973) when a single dose of antibiotic was applied combined with

the diuretics (Brummelt et al. 1975 West et al. 1973 Nakai 1977). Ethacrynic acid produces even with a single administration morphologically detectable transient damage to the stria vascularis (Quick & Duvall 1970) along with abnormalities in membrane permeability (Bosher et al. 1973). Thus there seem to be many similarities between the critical period and the enhancement of the ototoxic effects by the diuretics. It seems quite probable that the two phenomena may share a common factor i.e. a facilitated entry of the antibiotics into the endolymphatic space.

ACKNOWLEDGEMENT

We thank Dr T. Furukawa for his helpful comments on the manuscript. We are also grateful to Messrs Y. Sogawa and Y. Nishio for their successful technical help in electron microscopy.

ZUSAMMENFASSUNG

Untersucht wurde die spezifisch ototoxische Wirkung des Kanamycins auf die akustischen Funktionen der Ratzen während der verschiedenen Stadien der postnatalen Entwicklung und im erwachsenen Alter. Zur Erfassung einer akustischen Schädigung wurden die Hörstärkenpotentiale sowie die kortikalen Potentiale abgelesen. Die akustischen Potentiale fielen in dramatischer Weise in den Tieren ab die mit Kanamycin (400 mg/kg Körpergewicht) vom 11ten Tage an nach Geburt täglich behandelt wurden, und fast keine Potentiale wurden am 15ten Tage nach dem Beginn der Kanamycin-Behandlung beobachtet. Wenn das Kanamycin (400 mg/kg) täglich für 10 Tage abgelesen wurde – unter Vermeidung der Periode der schnellsten und größten Entwicklungsstufe von auditiven Funktionen der Ratzen (am 11ten bis zum 15ten Tage nach Geburt) – wurden die Potentiale kaum schädlich verändert. Licht- und rasterelektronenmikroskopisch fanden wir entsprechend den Funktionsstörungen, stark und bedeutend toxische Veränderungen an den äußeren Haarzellen nach der Kanamycin-Injektion (400 mg/kg) während der schnellsten und größten Entwicklungsperiode. Die Bedrohung der Reiztöne wurde dokumentiert.

REFERENCES

- Arns, J.-M. & Barrouzet, J. 1975 Observation of click evoked compound VIII nerve responses before, during and over seven months after kanamycin treatment in the guinea pig. *Acta Otolaryngol.* (Stockh.) 79, 24.
- Bosher, S. K., Smith, C. & Warren, R. L. 1973 The effects of ethacrynic acid upon the cochlear endo-

the BSRs and the damage to the hair cells as revealed by scanning electron microscopy

DISCUSSION

Aran & Darrouzet (1975) reported that click evoked VIII nerve responses in the guinea pig recorded with implanted electrodes decreased very markedly in amplitude within 8–10 days when treated with kanamycin for 8 days on a 400 mg/kg basis while in the present experiment auditory evoked responses of the adult rats (older than 60 days) showed almost no sign of decrease until 20 days even when the same daily doses of kanamycin were applied (Fig. 4). Thus the result of the present study indicates that rats are less susceptible to kanamycin than cats and guinea pigs in agreement with an earlier report by Hawkins (1959).

The main purpose of the present study is to demonstrate the presence of a specially susceptible period to kanamycin was fairly well attained. When kanamycin (400 mg/kg to 200 mg/kg) was applied daily from the 11th day after birth the BSR began to decrease within 4 days and almost disappeared within 10 days. The depressive action was quite drastic and different from those observed at other stages of development namely a daily administration of kanamycin (400 mg/kg) for 7–10 days barely modified the BSR when delivered preceding or following that special period.

The critical period observed in connection with the special susceptibility to kanamycin seems to coincide with the period of very rapid development in terms of the morphology and physiology of the inner ear. Boshier & Warren (1971) reported that the endocochlear potential and the cochlear microphonic potential in rats showed a sudden increase in size during the short period extending from the 11th to the 15th day after birth. The same thing was observed with the BSR (Tokimoto et al. 1977). At the beginning of the above period the stria vascularis, tectorial membrane and the organ of Corti including the hair

cells, supporting cells and the tunnel of Corti are completely differentiated. In particular the scala media and the perilymphatic space are fully formed at the period but there remains some rudimentary cells of Claudius lining the external sulcus (Boshier & Warren, 1971). Similar findings were reported by Mikaelian & Ruben (1965) in the normal CB-1 mouse. Kikuchi & Hilding (1965) also reported that in normal mice the organ of Corti appeared fully mature with stria vascularis almost complete at the time when cochlear microphonic potentials could be first recorded.

In this connection it is tempting to speculate on the mechanism which underlies the specially susceptible period to the kanamycin. It is now generally accepted that aminoglycoside antibiotics affect primarily the organ of Corti especially the hair cells (Duvall & Wersäll 1964; Hawkins & Engström 1964; Kohonen & Tarkkanen 1969) although damage to stria vascularis plexus cochlearis and supporting cells has also been reported (Mootz et al. 1972; Reddy & Igarashi 1962). One hypothesis by which to explain the presence of the critical period is that the antibiotics might gain access more easily during the critical period to the site of action on hair cells. Although direct evidence allowing one to localize the site of action of the antibiotics on the hair cells are still lacking, a very prompt and reversible depression which appeared immediately after a local application to the excised lateral line and ampullar tissues as well as the decline in the microphonic potentials of the goldfish saccule upon intraluminal application may suggest a direct interference with the receptor mechanism acting on rather superficial structures presumably located on the hair bearing surface of the sensory hair cells. At least initially their bonds with the substratum do not seem to be deep (Harada et al. 1967; Wersäll & Flock 1964; Matsuura et al. 1971; Duvall & Wersäll 1964; Hawkins & Engström 1964; Kohonen 1965; Wersäll et al. 1973; Stockhorst & Schacht 1977; Theopold 1977). Therefore the very slow initiation

OTOTOXIC EFFECTS OF THE INTERACTION BETWEEN KANAMYCIN AND ETHACRYNIC ACID

Cochlear Ultrastructure Correlated with Cochlear Potentials and Kanamycin Levels

Nancy J. Russell, Kaye E. Fox and Robert E. Brummett

From the Department of Pharmacology and the Kresge Hearing Research Laboratory, University of Oregon Health Sciences Center, Portland, Oregon, USA

(Received, November 24, 1978)

Abstract. The effects of the interaction between kanamycin (KAN) and ethacrynic acid (EA) on the ultrastructure of the guinea pig cochlea were studied 3, 4, 6 and 24 hours following administration of EA (400 mg/kg) to animals pretreated 2 h earlier with KAN (400 mg/kg). Appropriate saline (SAL) controls were included giving 4 treatment groups: KAN/EA, KAN/SAL, SAL/EA and SAL/SAL. The outer hair cells of the organ of Corti showed nuclear and plasma membrane changes at 3 h and were completely destroyed by 4 h. The inner hair cells were unaffected. Severe swelling was seen in the stria vascularis of both KAN/EA and SAL/EA animals at 3 h and was gone by 4 h. KAN/EA had a greater effect on the stria than had SAL/EA. These results were consistent with the time course of the effect of the drugs on the cochlear and electrocochlear potentials. KAN concentrations in perilymph were unaffected by treatment with EA.

Permanent hearing losses are produced by aminoglycoside antibiotics such as streptomycin, neomycin, kanamycin, gentamicin and tobramycin. Destruction of sensory hair cells of the inner ear in man and in experimental animals has been found after prolonged treatment with large doses of these antibiotics (Hawkins et al. 1952; McGee & Olszewski 1953; Frost et al. 1960; Ruben & Daly 1968; Webster et al. 1970; Brummett et al. 1971).

Rapid onset hearing losses of a transient nature are produced by another group of drugs, the potent loop-inhibiting diuretics which include ethacrynic acid and furosemide (Ng et al. 1969; Schwartz et al. 1970; Brummett et al. 1977). As the ototoxic effects of both groups of drugs became more widely known, clinical cases were reported indicating

that patients who had received simultaneous therapy with an aminoglycoside antibiotic and a loop-inhibiting diuretic suffered severe permanent hearing losses of rapid onset (Mathog & Klein 1969; Johnson & Hamilton 1970; Meriwether et al. 1971). This result was unexpected since the doses of drugs from both groups were well below those known to cause ototoxicity when used singly. It was concluded that the loop-inhibiting diuretics interacted with the aminoglycoside antibiotics to produce the augmented ototoxic effect.

The interaction of aminoglycoside antibiotics with the loop-inhibiting diuretics was subsequently confirmed in animal experiments. Hair cell loss has been demonstrated in the guinea pig cochlea as a result of the interaction of kanamycin and ethacrynic acid (West et al. 1973; and Prazma et al. 1974) and kanamycin and furosemide (Brummett et al. 1975). More recently the interaction of 3,4-dideoxykanamycin with ethacrynic acid has been reported by Nakai (1977). In addition, additive ototoxic effects of streptomycin and ethacrynic acid have been found in the feline vestibular system as a result of the interaction of these drugs (Mathog & Capps 1977). No interaction has been found between kanamycin and thiazides, mercurials, carbonic anhydrase inhibitors or osmotic diuretics (Brummett et al. 1974).

This research was supported by NINCDS Grant NS 12806.

- lymph and stria vasculata. *Acta Otolaryngol* (Stockh) 75 184
- Bosher S K. & Warren R. L. 1971 A study of the electrochemistry and osmotic relationships of the cochlear fluids in the neonatal rat at the time of the development of the endocochlear potential. *J Physiol* 21 739
- Brown H A. & Hinshaw H C. 1946 Toxic reaction of streptomycin on the eighth nerve apparatus. *Proc Staff Meet Mayo Clinic* 21 347
- Brummett R. E., Traynor J., Brown R. & Himes D. 1975 Cochlear damage resulting from kanamycin and furosemide. *Acta Otolaryngol* (Stockh) 80 86
- Duvall A. J. & Wersall J. 1964 Site of action of streptomycin upon inner ear sensory cells. *Acta Otolaryngol* (Stockh) 57 381
- Farkashidi J., Black R. G. & Briant T. D. R. 1963 The effect of kanamycin on the internal ear: An electrophysiological and electronmicroscopic study. *Laryngoscope* 73 713
- Harada, Y., Musso E. & Mura, E. 1967 Action of streptomycin, dihydrostreptomycin, neomycin and kanamycin on the ampullar receptors of the frog. *Acta Otolaryngol* (Stockh) 64 327
- Hawkins J. E. 1959 The ototoxicity of kanamycin. *Ann Otol* 68 698
- Hawkins J. E. & Engstrom, H. 1964 Effect of kanamycin on cochlear cytoarchitecture. *Acta Otolaryngol* (Stockh) Suppl 188 100
- Hinshaw H. C. & Feldman W. H. 1945 Streptomycin in treatment of clinical tuberculosis. A preliminary report. *Proc Staff Meet Mayo Clinic* 20 313
- Jewett D. L. & Romano M. N. 1977 Neonatal development of auditory system potentials averaged from the scalp of rat and cat. *Biol Research* 36 101
- Jørgensen M. B. & Schmidt M. R. 1966 The ototoxic effect of kanamycin. A clinical and histological study. *Acta Otolaryngol* (Stockh) 55 537
- Kiang, N. Y. S., Liberman M. C. & Levin, R. A. 1976 Auditory nerve activity in cats exposed to ototoxic drugs and high intensity sound. *Ann Otol* 75 75
- Kikuchi K. & Hilding D. 1965 The development of the organ of Corti in the mouse. *Acta Otolaryngol* (Stockh) 60 207
- Kohonen, A. 1965 Effect of some ototoxic drugs upon the pattern and innervation of cochlear sensory cells in the guinea-pig. *Acta Otolaryngol* (Stockh) Suppl 208 1
- Kohonen A. & Turkkannen J. 1969 Cochlear damage from ototoxic antibiotics by intratympanic application. *Acta Otolaryngol* (Stockh) 68 90
- Matsuzaki H., Ikeda K. & Furukawa, T. 1971 Effects of streptomycin, kanamycin, gentamicin and other drugs on the microphonic potentials of goldfish sacculus. *Jap J Physiol* 21 579
- Mikaelian D. & Ruben R. J. 1965 Development of hearing in the normal CBA mouse. *Acta Otolaryngol* (Stockh) 59 451
- Mootz, W., Schoendorf J. & Werner G. 1972 Elektronen mikroskopische Untersuchungen am Plexus Cochlearis nach Kanamycin-Intoxikation. *Acta Otolaryngol* (Stockh) 73 38
- Nakai Y. 1977 Combined effect of 3,4-dideoxykanamycin B and potent diuretics on the cochlea. A scanning and transmission electronmicroscopic evaluation. *Laryngoscope* 87 1548
- Nuttall A. L., Marques, D. M. & Lawrence M. 1977 Effects of perilymphatic perfusion with acoustically on the cochlear microphonic potential in the guinea pig. *Acta Otolaryngol* (Stockh) 83 393
- Quick, C. A. & Duvall A. J. 1970 Early changes in the cochlear duct from ethacrynic acid. An electronmicroscopic evaluation. *Laryngoscope* 80 944
- Reddy J. B. & Igarashi M. 1966 Changes produced by kanamycin. *Arch Otolaryngol* 76 146
- Stockhorst E. & Schach J. 1977 Radioactive labeling of phospholipids and proteins by cochlear perfusion in the guinea pig and the effect of neomycin. *Acta Otolaryngol* (Stockh) 83 401
- Stupp H., Rauch S., Sours, H. & Lager F. 1966 Untersuchungen über die Ursache der spezifischen ototoxischen Wirkung der basischen Streptomycin-antibiotika unter besonderer Berücksichtigung des Kanamycins. *Acta Otolaryngol* (Stockh) 61 435
- Tachibana, M., Saito H., Yamamichi I. & Morooka, H. 1978 A possible involvement of acidic glycosaminoglycans in kanamycin ototoxicity. *Acta Otolaryngol* (Stockh) 86 15
- Theopold H. M. 1977 Comparative surface studies of ototoxic effects of various aminoglycoside antibiotics on the organ of corti in the guinea pig. *Acta Otolaryngol* (Stockh) 84 57
- Tokimoto T., Osako S. & Matsuzaki, S. 1977 Development of auditory evoked cortical and brain stem responses during the early postnatal period in the rat. *Osaka City Med J* 23 141
- Toyoda, Y. & Tachibana, M. 1978 Tissue levels of kanamycin in correlation with oto- and nephrotoxicity. *Acta Otolaryngol* (Stockh) 86 9
- Vordrich L. 1965 The kinetics of streptomycin, kanamycin and neomycin in the inner ear. *Acta Otolaryngol* (Stockh) 60 243
- Watanabe Y., Nakajima, R. & Oda, R. 1969 Kanamycin levels in the guinea pig inner ear. *Abstr Excerpta Med Int Congr Ser* 189 152
- Wersall J., Björkroth, B., Flock Å. & Lundquist P.-G. 1973 Experiments on ototoxic effects of antibiotics. *Adv Oto-Rhino-Laryngol* 20 14
- Wersall J. & Flock Å. 1964 Suppression and restoration of the microphonic output from the lateral bulla organ after local application of streptomycin. *Life Sci* 3 1151
- West, H. A., Brummett R. E. & Himes, H. L. 1973 Interaction of kanamycin and ethacrynic acid. *Arch Otolaryngol* 98 32
- S. Osako
Department of Otorhinolaryngology
Osaka City University Medical School
Asahi-machi Abeno-ku
Osaka 545 Japan

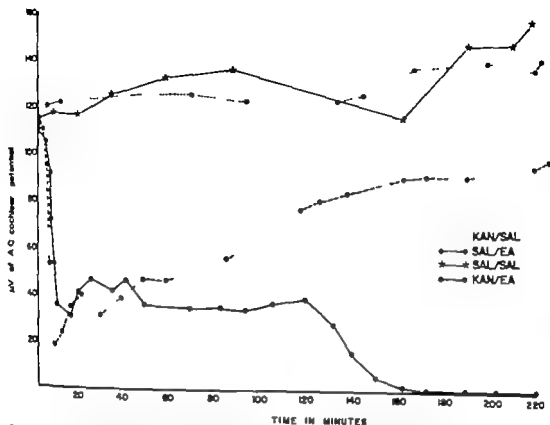

Fig. 1. a.c. cochlear potentials from guinea pigs following the second injection of the indicated treatments (see Methods). The sound stimulus was at 7 kHz and of sufficient intensity (about 1 dyne/cm²) to produce 100 to 120

μV of cochlear potential (zero-time values). In the series of experiments shown the animals cochleae were perfused at 4 h for preparation for EM.

Descriptions of the methods used in measuring the a.c. cochlear potential including animal preparation, sound pressure measurement, and radiation artifact elimination were reported earlier (Brummett et al. 1972; West et al. 1973). The d.c. endocochlear potential was measured with a small microelectrode (tip diameter 2–3 μm) filled with synthetic endolymph (Bosher & Warren 1968) which was inserted into the scala media through the round window membrane. Details of this method have been reported previously (Brummett et al. 1977).

Kanamycin concentrations were measured in blood and perilymph of all animals prepared for EM study. Concentrations of kanamycin were measured in both fluids by an enzymatic

method described by Broughall & Reeves (1975). This method utilizes an aminoglycoside acetylating enzyme to acetylate kanamycin using radiolabeled coenzyme A. The assay method was sensitive to 0.5 μg/ml of kanamycin. Perilymph collection, plasma preparation and their assay are described elsewhere (Brummett et al. 1978).

Immediately after termination of the electrophysiological studies the electrodes were removed from the cochlea and the cochlea perfused *in situ* with Dalton's osmium-dichromate (Dalton, 1955). Next the bulla was opened to expose the cochlea and the cochlear tissues fixed further by immersion. The cochlea was thoroughly dehydrated then embedded *in toto* in Spurr low viscosity resin (Spurr

The present investigation followed the progression of ultrastructural changes induced in the cochlear tissues of the guinea pig as a result of the interaction of kanamycin and ethacrynic acid and correlated these changes with changes in cochlear function and kanamycin levels. Changes in cochlear function were determined by monitoring the a.c. cochlear and d.c. endocochlear potentials. At predetermined times during the course of the interaction cochlear tissues were examined by electron microscopy and kanamycin concentrations in plasma and perilymph determined.

METHODS AND MATERIALS

A total of 22 young adult guinea pigs (300–350 g) with a positive Preyer pinna reflex were used in these experiments. An electron microscopic (EM) study was made four times during the interaction between kanamycin and ethacrynic acid (3, 4, 6 and 24 h). Animals of the 3-, 4- and 6-h series were anesthetized with intraperitoneal injection of Dial (60 mg/kg) with urethane (240 mg/kg). Baseline determinations were made of the ability of the left cochlea to generate an a.c. cochlear potential. Next a single 400 mg/kg dose of kanamycin or an equal volume of saline (0.15 M NaCl) was injected subcutaneously. Two hours later sufficient sound (about 1 dyne/cm²) at 7 kHz was introduced into the ear to generate 100 to 120 μ V of a.c. cochlear potential. This was followed by a single 40 mg/kg intravenous dose of ethacrynic acid or an equal volume of saline (0.07 M NaCl) given over a one minute period exactly 2 h after the initial injection of kanamycin or saline. The time at which ethacrynic acid or its saline equivalent was injected is referred to as zero time. The a.c. cochlear potential was monitored continuously throughout the experiment. At specific times the d.c. endocochlear potential of the same cochlea was measured and that cochlea perfused with fixative for EM preparation. Immediately following the perfusion blood was withdrawn from the left ventricle of the heart into a he-

parinized syringe and perilymph was taken from the right cochlea. The perilymph and plasma prepared from the blood were assayed for kanamycin.

Animals of the 24-hour series were given a single 400 mg/kg dose of kanamycin (saline) and then anesthetized with pentobarbital (35 mg/kg i.p.) one hour later. Animals were surgically prepared under sterile conditions for recording the a.c. cochlear potential and control measurements were then made. Two hours after the injection of kanamycin (saline) a single injection of 40 mg/kg of ethacrynic acid (or saline) was given over a minute. The a.c. cochlear potential was monitored at 7 kHz for 18–20 min following the second injection. Then the incisions were closed and the animals allowed to recover from the anesthetic. Approximately 23 h later the animals were anesthetized with the Dial-urethane mixture and the a.c. cochlear potential measured. At 24 h the d.c. potential was measured, the left cochlea perfused with fixative and blood and perilymph taken as described for the shorter time series.

Thus at each of the four times chosen for our EM studies four different treatment regimens resulted: kanamycin followed in 2 h by ethacrynic acid (KAN/EA), saline in place of kanamycin followed in 2 h by ethacrynic acid (SAL/EA), kanamycin followed in 2 h by saline (KAN/SAL) and saline in place of both drugs (SAL/SAL). The study was performed on a blind basis and the code broken only after all data from each animal of a given series had been fully evaluated.

A separate series of experiments was performed on a group of 6 guinea pigs to measure the d.c. endocochlear potential from zero time (time of the second injection) to 4 h. These animals were treated with either KAN/EA, KAN/SAL or SAL/EA and prepared in a manner identical with the 3-, 4- and 6-h studies described above. In these studies however the d.c. endocochlear potentials rather than the a.c. cochlear potentials were monitored continuously.

Table I *d.c.* endocochlear potentials (mV) of guinea pigs obtained just prior to preparation for electron microscopic examination

Treatment	Time after second injection (h)			
	1	4	6	24
KAN/SAL	62	89	96	82
SAL/SAL	75	82	88	82
KAN/EA	67	28	13	38
SAL/EA	61	60	83	58

See Methods

guinea pigs were monitored continuously over a 4-h period (Fig. 7). During the first 20 min after KAN/EA or SAL/EA the *d.c.* endocochlear potential fell and recovered parallel with that of the *a.c.* cochlear potential. Although the KAN/EA animals did not show a second drop in their *d.c.* endocochlear potentials during this study the single *d.c.* measurements recorded on the KAN/EA animals of the 3, 4, 6 and 24 h series indicated that the *d.c.* levels fell just as or slightly later than 4 h after KAN/EA (Table I). These latter data show that at 3 h, when the *a.c.* cochlear potentials were at very low levels, the *d.c.* endocochlear potentials of the KAN/EA and SAL/EA animals were similar, but by 4 and 6 h the *d.c.* endocochlear potentials of the KAN/EA animals were less than 30% of those of the SAL/EA

Table II Plasma and perilymph concentrations of kanamycin in guinea pigs obtained just prior to preparation for electron microscopic examination

Time after second injection (h)	Treatment	Kanamycin concentration (μ g/ml)	
		Plasma	Perilymph
3	KAN/SAL	707	107
3	KAN/EA	1 607	97
4	KAN/SAL	283	77
4	KAN/EA	987	173
6	KAN/SAL	190	63
6	KAN/EA	263	66
24	KAN/SAL	10	6.1
24	KAN/EA	2.1	7.3

See Methods

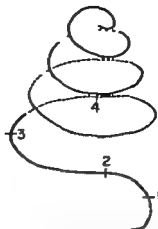

Fig. 3 Specific sites in the basal end of the cochlea that were examined by electron microscopy for determination of ultrastructural changes in cochlear tissues.

animals and other controls. Partial recovery of the *d.c.* potential of the KAN/EA animals was evident by 24 h.

Pharmacokinetics

The concentrations of kanamycin found in the plasma and in the perilymph of the right ear at the 3, 4, 6 and 24 h sampling times are shown in Table II. At 3, 6 and 24 h the perilymph kanamycin levels of the animals receiving KAN/EA were similar to those receiving KAN/SAL. On the other hand the KAN/EA animal in the 4 h series had a significantly higher perilymph kanamycin level than its KAN/SAL control. Measurement of perilymph kanamycin levels in additional KAN/EA and KAN/SAL animals showed that similar high kanamycin levels occurred at 4 h after KAN/SAL. Thus there appears to be no difference between the level of kanamycin in the perilymph after KAN/EA and KAN/SAL. The plasma kanamycin concentrations after KAN/EA were consistently higher than those after KAN/SAL by a factor of about 2.

Ultrastructure

Electron microscopic studies were made at four specific sites at the basal end of the cochlea (Fig. 3). The ultrastructural changes de-

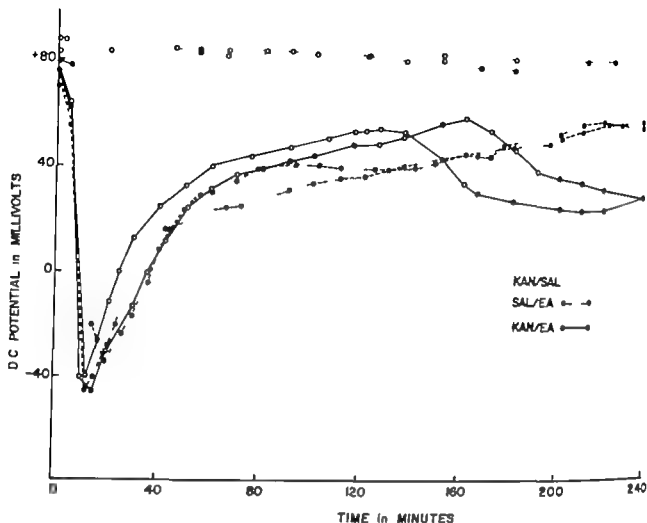

Fig. 2 d.c. endocochlear potentials from guinea pigs following the second injection of the indicated treatments

(see Methods). Results are shown for two animals in each treatment group.

1969). Four areas of the basal turn of each cochlea were prepared for study of the stria and organ of Corti (Fig. 3). Thin sections of 500–900 Å were cut with a diamond knife on a Porter Blum MT 2B ultramicrotome placed on uncoated copper grids, stained with uranyl acetate (Watson 1958) and lead citrate (Venable & Coggeshall 1965) and viewed with a Philips 300 electron microscope.

RESULTS

All animals, except those in the 24-hour series, were monitored continuously throughout the experimental period so that the patterns of changes in the a.c. cochlear potential output following drug administration could be determined. Animals receiving identical drug treat-

ments had patterns similar to those shown for the 4-h series in Fig. 1. KAN/SAL or SAL/SAL animals exhibited no change in their a.c. cochlear potential during the course of the experiments. However, after SAL/EA or KAN/EA there was an immediate fall in the a.c. cochlear potential that reached a minimum within 10–20 min. This was followed by a period of gradual recovery during the next 1½ h. In the SAL/EA animals recovery continued until pre-drug a.c. potential levels were reached. However, in KAN/EA animals there was a second fall in the a.c. cochlear potential at about 2 h that reached zero by 3–4 h.

To determine if the a.c. cochlear potential changes were accompanied by changes in the d.c. endocochlear potential, the d.c. endocochlear potentials of a separate group of 6

Table I *d.c. endolymphatic potentials (mV) of guinea pigs obtained just prior to preparation for electron microscopic examination*

Treatment*	Time after second injection (h)			
	3	4	6	24
KAN/SAL	62	89	98	82
SAL/SAL	75	82	84	82
KAN/EA	67	28	13	38
SAL/EA	61	60	83	58

* See Methods.

guinea pigs were monitored continuously over a 4-h period (Fig. 2). During the first 20 min after KAN/EA or SAL/EA the *d.c.* endocochlear potential fell and recovered parallel with that of the *a.c.* cochlear potential. Although the KAN/EA animals did not show a second drop in their *d.c.* endocochlear potentials during this study the single *d.c.* measurements recorded on the KAN/EA animals of the 3, 4, 6 and 24 h series indicated that the *d.c.* levels fell just at or slightly later than 4 h after KAN/EA (Table I). These latter data show that at 3 h, when the *a.c.* cochlear potentials were at very low levels, the *d.c.* endocochlear potentials of the KAN/EA and SAL/EA animals were similar but by 4 and 6 h the *d.c.* endocochlear potentials of the KAN/EA animals were less than 30% of those of the SAL/EA

Table II *Plasma and perilymph concentrations of kanamycin in guinea pigs obtained just prior to preparation for electron microscopic examination*

Time after second injection (h)	Treatment*	Kanamycin concentration ($\mu\text{g/ml}$)	
		Plasma	Perilymph
3	KAN/SAL	707	107
3	KAN/EA	1607	97
4	KAN/SAL	283	72
4	KAN/EA	987	173
6	KAN/SAL	150	53
6	KAN/EA	263	66
24	KAN/SAL	10	6.1
24	KAN/EA	2.1	7.3

* See Methods.

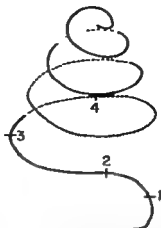

Fig. 3 Specific sites in the basal end of the cochlea that were examined by electron microscopy for determination of ultrastructural changes in cochlear tissues.

animals and other controls. Partial recovery of the *d.c.* potential of the KAN/EA animals was evident by 24 h.

Pharmacokinetics

The concentrations of kanamycin found in the plasma and in the perilymph of the right ear at the 3, 4, 6 and 24 h sampling times are shown in Table II. At 3, 6 and 24 h the perilymph kanamycin levels of the animals receiving KAN/EA were similar to those receiving KAN/SAL. On the other hand the KAN/EA animal in the 4 h series had a significantly higher perilymph kanamycin level than its KAN/SAL control. Measurement of perilymph kanamycin levels in additional KAN/EA and KAN/SAL animals showed that similar high kanamycin levels occurred at 4 h after KAN/SAL. Thus there appears to be no difference between the level of kanamycin in the perilymph after KAN/EA and KAN/SAL. The plasma kanamycin concentrations after KAN/EA were consistently higher than those after KAN/SAL by a factor of about 2.

Ultrastructure

Electron microscopic studies were made at four specific sites at the basal end of the cochlea (Fig. 3). The ultrastructural changes de-

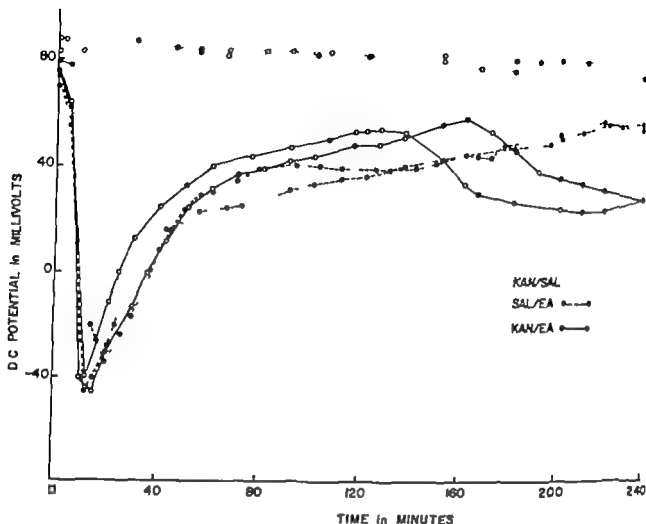

Fig. 2 d.c. endocochlear potentials from guinea pigs following the second injection of the indicated treatments

(see Methods) Results are shown for two animals in each treatment group

1969) Four areas of the basal turn of each cochlea were prepared for study of the stria and organ of Corti (Fig. 3). Thin sections of 500–900 Å were cut with a diamond knife on a Porter Blum MT 2B ultramicrotome placed on uncoated copper grids, stained with uranyl acetate (Watson 1958) and lead citrate (Venable & Coggeshall 1965) and viewed with a Philips 300 electron microscope.

RESULTS

All animals, except those in the 24-hour series, were monitored continuously throughout the experimental period so that the patterns of changes in the a.c. cochlear potential output following drug administration could be determined. Animals receiving identical drug treat-

ments had patterns similar to those shown for the 4-h series in Fig. 1. KAN/SAL or SAL/SAL animals exhibited no change in their a.c. cochlear potential during the course of the experiments. However, after SAL/EA or KAN/EA there was an immediate fall in the a.c. cochlear potential that reached a minimum within 10–20 min. This was followed by a period of gradual recovery during the next 1½ h. In the SAL/EA animals recovery continued until pre-drug a.c. potential levels were reached. However, in KAN/EA animals there was a second fall in the a.c. cochlear potential at about 2 h that reached zero by 3–4 h.

To determine if the a.c. cochlear potential changes were accompanied by changes in the d.c. endocochlear potential, the d.c. endocochlear potentials of a separate group of 6

scribed below were similar at each of the four sites within a given cochlea unless specifically noted.

Stria vascularis

The ultrastructure of the stria vascularis of the SAL/SAL controls (Fig. 4A) was similar to that described by Hinojosa & Rodriguez-Esteban (1966) in their ultrastructural studies of the cat cochlea. The stria vascularis of the SAL/SAL animals measured 25 μm basal cell to marginal cell and was composed of cells tightly apposed to one another (Fig. 4A). Within the cytoplasm of the marginal cells were numerous small vesicles (0.10–0.25 μm diameter). Following treatment with SAL/EA (Fig. 4B) or KAN/EA (Fig. 4C) but not after KAN/SAL, accumulations of intercellular fluid were seen within the stria vascularis. Although both SAL/EA and KAN/EA caused the stria to swell, the extent and time courses of the swelling differed.

After SAL/EA the stria showed moderate but variable swelling at 3 h characterized by enlarged intercellular spaces (Fig. 4B). By 4 and 6 h after SAL/EA the swelling was less pronounced and by 24 h few signs of edema remained. At 3, 4 and 6 h after SAL/EA, numerous large vesicles of up to 3 μm in diameter were found in the cytoplasm of the marginal cells (Fig. 4B) but at 24 h few were found.

Strial swelling 3 h after KAN/EA was greater and less variable (Fig. 4C) than that seen 3 h after SAL/EA. Swelling was less at 4 and 6 h after KAN/EA but still greater than that seen in the 4 and 6 h SAL/EA animals. The tight junctions of the marginal and basal cell layers appeared to be intact even in the severely swollen stria of the 3 h KAN/EA animal. As a result fluid accumulated around the intermediate cells and capillaries separating them from the marginal and basal cells until only a lacy network of protoplasmic processes connected them. The luminal surfaces of the swollen stria vascularis were convex and bulged into the endolymphatic space. The stria vascularis of the 6 h KAN/EA animal showed some areas with large fluid accumulations between the basal and intermediate cells and other areas which exhibited only moderate edema (Fig. 5). At 24 h little if any swelling remained. In fact 74 h after KAN/EA the stria vascularis was thinner than the SAL/SAL controls and contained some cell debris and degenerating cells suggesting that the earlier severe swelling resulted in significant cell death (Fig. 6).

Hair cells

Inner hair cells (IHCs) and outer hair cells (OHCs) were normal in appearance after SAL/SAL (Fig. 7A) and KAN/SAL. Minor changes were seen in the OHCs after treatment with SAL/EA but these were not evident until 24 h after drug treatment, at which time the OHCs of the basal turn were slightly swollen at the level of the nucleus.

Significant damage was seen in the OHCs as a result of the interaction between kanamycin and ethacrynic acid. In the 3 h KAN/EA animal OHCs in the area of the round window membrane were swollen and their nuclei had become round and the chromatin clumped. Higher in the basal turn (Site 4 Fig. 3) the hair cells were still elongated (Fig. 7B) but the nuclei had lost their oval shape and instead were rounder with an irregular nuclear envelope and clumped chromatin. In addition

Fig. 4. Electron micrographs of stria vascularis of the basal turn 3 h after drug treatment. (A) SAL/SAL control. The stria is composed of three layers of closely apposed cells. The marginal cells, *m*, which border the scala media, *sm*, contain numerous small vesicles. Along the lower border and attached to the spiral ligament, *al* are the basal cells. *b*. Between the basal and marginal cells are the intermediate cells, and small blood vessels. 400 (B) 3 h after treatment with ethacrynic acid alone (SAL/EA). The stria is edematous. Large intercellular spaces are found particularly around the intermediate cells. Marginal cells contain numerous vacuoles (arrow). 2400 (C) 3 h after KAN/EA the stria vascularis is even more swollen than after SAL/EA. Large intercellular spaces are present around intermediate cells and between cells of the basal and marginal layers extending to the inner end of their tight junctions. Serial thickness is nearly twice that of the SAL/SAL controls. 400



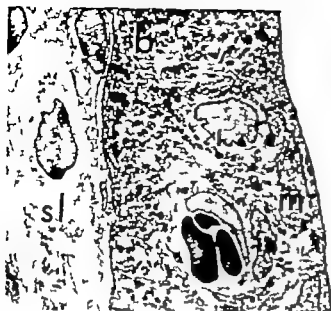

s m

4A



4B



4C

scribed below were similar in each of the four sites within a given cochlea unless specifically noted.

Stria vascularis

The ultrastructure of the stria vascularis of the SAL/SAL controls (Fig. 4A) was similar to that described by Hinojosa & Rodriguez Echazua (1966) in their ultrastructural studies of the cat cochlea. The stria vascularis of the SAL/SAL animals measured 25 μ m basal cell to marginal cell and was composed of cells tightly apposed to one another (Fig. 4A). Within the cytoplasm of the marginal cells were numerous small vesicles (0.10–0.25 μ m diameter). Following treatment with SAL/EA (Fig. 4B) or KAN/EA (Fig. 4C) but not after KAN/SAL, accumulations of intercellular fluid were seen within the stria vascularis. Although both SAL/EA and KAN/EA caused the stria to swell, the extent and time courses of the swelling differed.

After SAL/EA the stria showed moderate but variable swelling at 3 h characterized by enlarged intercellular spaces (Fig. 4B). By 4 and 6 h after SAL/EA the swelling was less pronounced and by 24 h few signs of edema remained. At 3, 4 and 6 h after SAL/EA, numerous large vesicles of up to 3 μ m in diameter were found in the cytoplasm of the marginal cells (Fig. 4B) but at 24 h few were found.

Strial swelling 3 h after KAN/EA was greater and less variable (Fig. 4C) than that seen 3 h after SAL/EA. Swelling was less at 4 and 6 h after KAN/EA but still greater than that seen in the 4 and 6 h SAL/EA animals. The tight junctions of the marginal and basal cell layers appeared to be intact even in the severely swollen stria of the 3 h KAN/EA animal. As a result, fluid accumulated around the intermediate cells and capillaries separating them from the marginal and basal cells until only a lacy network of protoplasmic processes connected them. The luminal surfaces of the swollen stria vascularis were convex and bulged into the endolymphatic space. The stria vascularis of the 6 h KAN/EA animal showed some areas with large fluid accumulations between the basal and intermediate cells and other areas which exhibited only moderate edema (Fig. 5). At 24 h little if any swelling remained. In fact, 24 h after KAN/EA the stria vascularis was thinner than the SAL/SAL controls and contained some cell debris and degenerating cells suggesting that the earlier severe swelling resulted in significant cell death (Fig. 6).

Hair cells

Inner hair cells (IHCs) and outer hair cells (OHCs) were normal in appearance after SAL/SAL (Fig. 7A) and KAN/SAL. Minor changes were seen in the OHCs after treatment with SAL/EA but these were not evident until 24 h after drug treatment, at which time the OHCs of the basal turn were slightly swollen at the level of the nucleus.

Significant damage was seen in the OHCs as a result of the interaction between kanamycin and ethacrynic acid. In the 3 h KAN/EA animal, OHCs in the area of the round window membrane were swollen and their nuclei had become round and the chromatin clumped. Higher in the basal turn (Site 4, Fig. 3) the hair cells were still elongated (Fig. 7B) but the nuclei had lost their oval shape and instead were rounder with an irregular nuclear envelope and clumped chromatin. In addition

Fig. 4. Electron micrographs of stria vascularis of the basal turn 3 h after drug treatment. (A) SAL/SAL control. The stria is composed of three layers of closely apposed cells. The marginal cells, *m*, which border the scala media, *sm*, contain numerous small vesicles. Along the lower border and attached to the spiral ligament, *sl* are the basal cells, *b*. Between the basal and marginal cells are the intermediate cells and small blood vessels. $\times 2400$. (B) 3 h after treatment with ethacrynic acid alone (SAL/EA), the stria is edematous. Large intercellular spaces are found particularly around the intermediate cells. Marginal cells contain numerous vacuoles (arrow). $\times 2400$. (C) 3 h after KAN/EA the stria vascularis is even more swollen than after SAL/EA. Large intercellular spaces are present around intermediate cells and between cells of the basal and marginal layers extending to the inner end of their tight junctions. Strial thickness is nearly twice that of the SAL/SAL controls. $\times 400$.



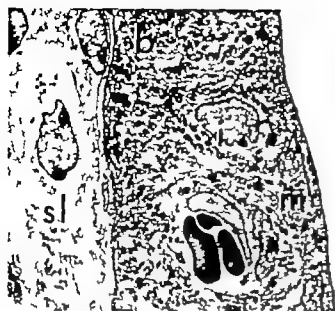

s m

4.



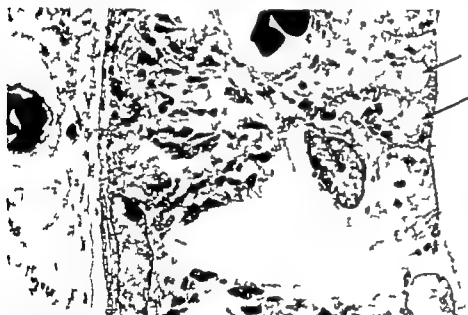

4



4

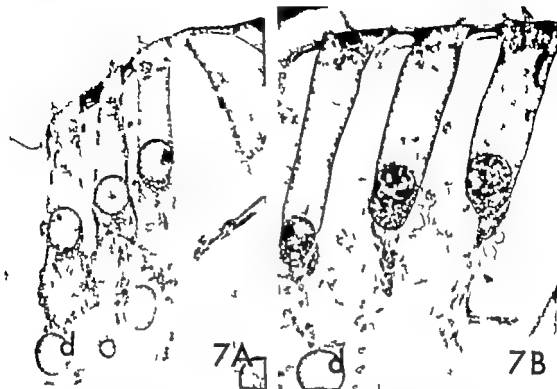

Fig. 7 Outer hair cells of the basal turn 3 h after treatment. (A) SAL/SAL control. Hair cells are elongated and nuclei are similar in appearance to those of the supporting Deiter's cells. *d* basement. 1800 (B) 3 h after

KAN/EA. Hair cell of the upper region of the basal turn (see 4) are still intact but the nucleus has a crumpled appearance and contains clumped chromatin. Nuclei of the Deiter's cells *d* look normal. 1800

were severely swollen and contained swollen nuclei. The stereocilia of these cells were also severely altered. Most of the cilia had a fused appearance due to the plasma membrane having lifted partially off the fibrous cores in a sheet (Fig. 10). Few lateral subsurface cisternae were found along the rounded surfaces of the swollen OHCs and some of these cisternae were dilated. Mitochondria that normally lie in close proximity to the lateral cisternae were either swollen or absent. In addition, few free ribosomes and little cytoplasmic ground substance remained in these swollen cells.

Twenty-four hours after KAN/EA the OHCs including their cuticular plate had disappeared from all three rows. Concomitant with the loss of these cells the pillar cells had become distorted and the tunnel filled in by the

adjacent cells (Fig. 11). The Nuel spaces and areas originally occupied by the OHCs had been filled in by Deiter's and Hensen's cells. Phalangeal processes of the Deiter's cells filled in spaces in the reticular lamina. Occasionally openings in the reticular lamina were seen.

The ultrastructure of the IHCs of the basal turn was normal in all KAN/EA animals even though all of the OHCs showed marked evidence of cell damage at 6 h (Fig. 9). Likewise the IHCs were normal in appearance at 24 h while the OHCs had been completely destroyed.

DISCUSSION

We have examined the ultrastructure of cochlear tissues 3, 4, 6 and 24 h after combined



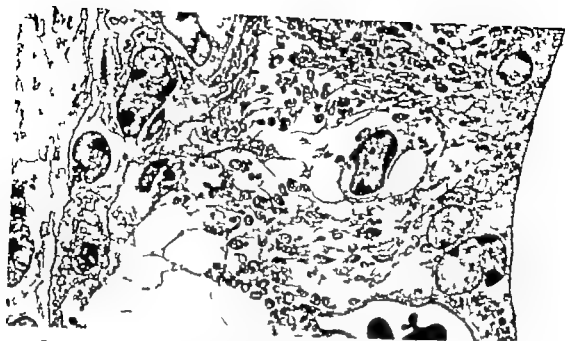

Fig 5 Stria vascularis 6 h after KAN/EA. Swelling is highly variable due to some reduction in fluid between the intermediate and marginal cells. The largest accumulations of fluid are seen (the basal portion of the stria near the spiral ligament) $\times 400$.

Fig 6 Stria vascularis 4 h after KAN/EA. The stria is no longer edematous but is thinner than normal probably as a result of cell death, as suggested by the damaged cell shown here $\times 400$.

the plasma membranes at the apical ends of the OHCs and stereocilia were deeply crinkled and in some areas the lateral subsurface cisternae that normally lie in layers along the lateral plasma membrane of the OHCs were missing (Fig 8).

At 4 and 6 h post-drug all three rows of OHCs in the basal turn of the KAN/EA animal were damaged (Fig 9). Frequently all that was

left of the innermost outer hair cell was the apical end with the cuticular plate containing a few fibrous cores and dense rootlets of stereocilia. Junctional complexes were still present between the Deiters' cells and these apical cell remnants. Cells of the middle and outermost rows of OHCs were generally identifiable but grossly distorted, with little remaining of the innermost OHC. Many hair cells seen at 6

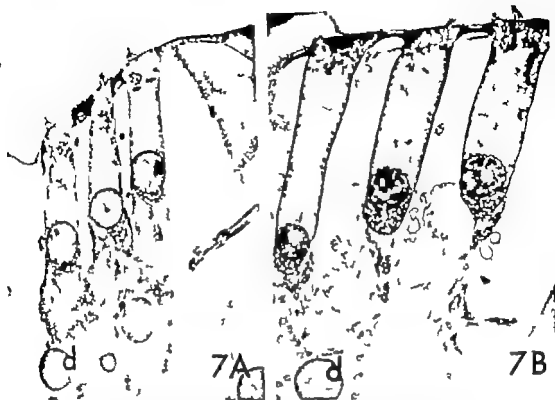

Fig. 7 Outer hair cells of the basal turn 3 h after treatment. (A) SAL/SAL control. Hair cells are elongated and nuclei are similar in appearance to those of the supporting Deiters cells, *d*, beneath. 1800. (B) 3 h after

KAN/EA. Hair cells of the upper region of the basal turn (site 4) are still intact but the nucleus has a condensed appearance and contains clumped chromatin. Nuclei of the Deiters cells *d* look normal. 1800.

were severely swollen and contained swollen nuclei. The stereocilia of these cells were also severely altered. Most of the cilia had a fused appearance due to the plasma membrane having lifted partially off the fibrous cores in a sheet (Fig. 10). Few lateral subsurface cisternae were found along the rounded surfaces of the swollen OHCs and some of these cisternae were dilated. Mitochondria that normally lie in close proximity to the lateral cisternae were either swollen or absent. In addition, few free ribosomes and little cytoplasmic ground substance remained in these swollen cells.

Twenty-four h after KAN/EA the OHCs, including their cuticular plate, had disappeared from all three rows. Concomitant with the loss of these cells, the pillar cells had become distorted and the tunnel filled in by the

adjacent cells (Fig. 11). The Nuel spaces and areas originally occupied by the OHCs had been filled in by Deiters and Hensen's cells. Phalangeal processes of the Deiters cells filled in spaces in the reticular lamina. Occasionally openings in the reticular lamina were seen.

The ultrastructure of the IHCs of the basal turn was normal in all KAN/EA animals even though all of the OHCs showed marked evidence of cell damage at 6 h (Fig. 9). Likewise the IHCs were normal in appearance at 24 h while the OHCs had been completely destroyed.

DISCUSSION

We have examined the ultrastructure of cochlear tissues 3, 4, 6 and 24 h after combined



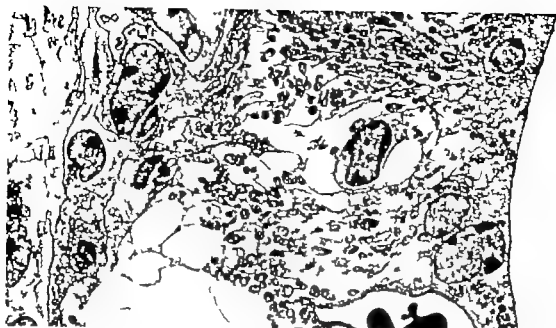

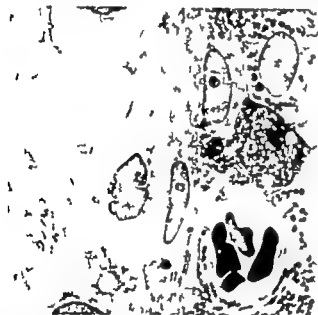

Fig 5 Stria vascularis 6 h after KAN/EA. Swelling is highly variable due to some reduction in fluid between the intermediate and marginal cell. The largest accumulations of fluid are seen in the basal portion of the stria near the spiral ligament. $\times 400$

Fig 6 Stria vascularis 4 h after KAN/EA. The stria vascularis is no longer edematous but is thinner than normal probably as a result of cell death as suggested by the damaged cell shown here. $\times 400$.

the plasma membranes at the apical ends of the OHCs and stereocilia were deeply crinkled and in some areas the lateral subsurface cisternae that normally lie in layers along the lateral plasma membrane of the OHCs were missing (Fig 8).

At 4 and 6 h post-drug, all three rows of OHCs in the basal turn of the KAN/EA animal were damaged (Fig 9). Frequently all that was

left of the innermost outer hair cell was the apical end with the cuticular plate containing a few fibrous cores and dense rootlets of the cilia. Junctional complexes were still present, between the Deiters' cells and these apical cell remnants. Cells of the middle and outermost rows of OHCs were generally identifiable but grossly distorted, with little remaining of the innermost OHC. Many hair cells seen at 6 h



Fig 10 Stereocilia of outer hair cells 6 h after KAN/EA. The stereocilia are distorted and the plasma membrane has lifted off their fibrous axial cores. 10 000

distorted and clumping of nuclear chromatin. However in contrast to the findings of Lundquist & Wersäll (1966) the mitochondria appeared unchanged. Examination of earlier

time periods will be necessary to determine whether the membrane or nuclear alterations occur first.

The speed and severity of the ototoxicity produced by the interaction between single doses of kanamycin (400 mg/kg) and ethacrynic acid (40 mg/kg) compared with the 12 or more days required to produce ototoxicity in guinea pigs given daily doses (400 mg/kg) of kanamycin alone (Lundquist & Wersäll 1966) leads to the speculation that the interaction effects are due to an acceleration of kanamycin ototoxicity by ethacrynic acid. One hypothesis we propose is that ethacrynic acid alters the permeability of the hair cells, thereby allowing more kanamycin to enter the cells. When administered to animals by itself kanamycin produces its ototoxic effects only



Fig 11 Organ of Corti 4 h after KAN/EA. All three rows of outer hair cells in the basal turn have been selectively destroyed (*). The pillar cells (P) have collapsed and the tunnel (R) is filled in by adjacent cells. 400



Fig 8 Plasma membrane of outer hair cells 3 h after KAN/EA. The sub-surface cisternae which normally lie along the plasma membrane of each outer hair cell have begun to disappear (arrow) particularly in areas where the cell has expanded $\times 2000$

drug therapy and have determined that hair cells are damaged within several hours of treatment with ethacrynic acid when preceded

by kanamycin. At 3 h after KAN/EA the OHCs of the basal turn of the cochlea are already dying and by 24 h most of the OHCs are completely gone.

The pattern of the OHC damage and early appearance of nuclear changes was similar to that found by others in studies of the ototoxic effects of large daily doses of kanamycin alone (Kohonen 1965; Lundquist & Wersäll 1966; Ostyn & Tybergheim 1978) and other aminoglycoside antibiotics (Kohonen 1965; Ostyn & Tybergheim 1968; Wersäll et al 1973; Ylikoski et al 1974). Damage had progressed furthest in the basal regions and least in the more apical region. Although we found no damage to the inner hair cells by 24 h after KAN/EA, an early study (West et al 1977) found that most IHCs were gone 30 days after KAN/EA. The reason for this delay in IHC death is unknown.

The earliest ultrastructural changes we observed occurred in the nucleus and plasma membrane of the outer hair cells of the basal turn. As early as 3 h after KAN/EA we observed changes in the plasma membrane accompanied by a loss of the lateral subsurface

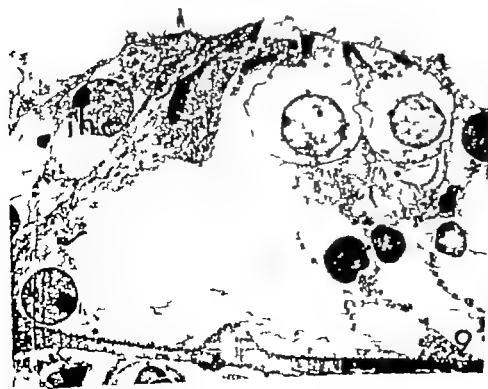

Fig 9 Organ of Corti 6 h after KAN/EA. The outer hair cells show severe damage whereas the inner hair cell (IHC) looks normal. All membranes of the outer hair cells show significant damage and each cell and its nucleus are grossly swollen $\times 1800$

- Boyer S K, Smith, C. and Warren, R. L. 1973 The effects of ethacrynic acid on the cochlear endolymph and stria vascularis. *Acta Otolaryngol* (Stockh) 73 184
- Broughall, I. M. & Reeves, D. S. 1975 The acetyltransferase enzyme method for the assay of serum gentamicin concentrations and comparison with other methods. *J Clin Path* 28 140.
- Brown, R. E., McKib, M. & Vernon, J. 1971 Ototoxicity of tobramycin in guinea pigs. *Arch Otolaryngol* 94 59
- Brown, R. E., Hames, D., Salas, B. & Vernon, J. 1972 A comparative study of the ototoxicity of tobramycin and gentamicin. *Arch Otolaryngol* 96 505
- Brown, R. E., West, B., Traynor J. & Manor M. 1974 Otolotoxic interaction between aminoglycoside antibiotics and furosemide. *Tex Appl Pharm* 29 45
- Brown, R. E., Traynor J., Brown, R. & Hames, D. 1975 Cochlear damage resulting from kanamycin and furosemide. *Acta Otolaryngol* (Stockh) 80 86.
- Brown, R. E., Smith, C. A., Ueno Y., Cameron, S. & Richter, R. 1977 Delayed effects of ethacrynic acid on the stria vascularis of the guinea pig. *Acta Otolaryngol* (Stockh) 83 98.
- Brown, R. E., Fox, K. E., Brown, R. & Hames, D. 1978 Cooperative ototoxic liability of neilmicin (SCH 20399) and gentamicin. *Arch Otolaryngol* 104 579
- Dalen, A. J. 1955 A chrome-osmium fixative for electron microscopy. *Anal Rec* 121 281
- Fox, K. E. & Brown, R. E. 1979 The relationship between the cytotoxicity of kanamycin and ethacrynic acid for mammalian cells *in vivo* and their ototoxicity *in vivo*. *Acta Otolaryngol* (Stockh) 87 72.
- Frank, J. O., Harkness, J. E. & Daly J. F. 1960 Kanamycin II. Ototoxicity. *Ann Rev Resp Dis* 22 23
- Harkness, J. E., Rabenry N. J. & Lane M. H. 1957 The ototoxicity of streptomycin. *Ann Otolaryngol* 61 793
- Knapp, R. & Rodriguez-Echazua, E. L. 1966. The fine structure of the stria vascularis of the cat. *Ann NY Acad Sci* 118 631
- Kobayashi, A. H. & Hamilton, C. H. 1970 Kanamycin ototoxicity—possible potentiation by other drugs. *South Med J* 63 511
- Kohonen, A. 1965 Effect of some ototoxic drugs upon the pattern and innervation of the cochlear cells in the guinea pig. *Acta Otolaryngol* (Stockh) Suppl 208 9
- Lundquist, P.-G. & Wernell, J. 1966 Kanamycin induced changes in cochlear hair cells of the guinea pig. *Z Zellforsch Mikrosk Anat* 72 543
- Marburg, R. H. & Kiers, W. J. Jr 1969 Ototoxicity of ethacrynic acid and aminoglycoside antibiotics in animals. *N Eng J Med* 280 1223
- Marburg, R. H. & Capps, M. J. 1977 Otolotoxic interaction of ethacrynic acid and streptomycin. *Ann Otol* 86 158
- McGee T. M. & Olszewski, J. 1953 Streptomycin sulfate and dihydrostreptomycin toxicity. *Arch Otolaryngol* 53 295
- Merrithew W. D., Mangi, R. J. & Serpick, A. A. 1971 Deafness following standard intravenous doses of ethacrynic acid. *JAMA* 216 795
- Nakai Y. 1977 Combined effect of 3, 4-dioxystreptomycin B and potent diuretics on the cochlea. *Laryngoscope* 87 1548.
- Ng, P. S. Y., Conely C. E. & Ing, T. S. 1969 Deafness after ethacrynic acid. *Lancet* 673
- Ostyn, F. & Tyberghein, J. 1978 Influence of some streptomycins antibiotics on the inner ear of the guinea pig. *Acta Otolaryngol* (Stockh) Suppl. 234 5
- Prazma, J., Browder J. P. & Fischer N. D. 1974 Ethacrynic acid ototoxicity potentiation by kanamycin. *Ann Otolaryngol* 83 1
- Quick, C. H. & Duvall, A. J. 1970. Early changes in the cochlear duct from ethacrynic acid. An electron microscopic evaluation. *Laryngoscope* 80 954.
- Raben, R. J. & Daly J. F. 1968 Neomycin ototoxicity and neopharmacology. *Laryngoscope* 78 1734
- Schwartz, G. H., David D. S., Raggio R. R., Steazel K. H. & Raben, A. L. 1970. Ototoxicity induced by furosemide. *N Eng J Med* 282 1413
- Spear, A. R. 1969 A low-viscosity epoxy resin embedding medium for electron microscopy. *J Ultramicroscopy* 26 31
- Venable J. H. & Coggeshall, R. 1965 A simplified lead citrate stain for use in electron microscopy. *J Cell Biol* 25 407
- Watson, M. L. 1958 Staining of tissue sections for electron microscopy with heavy metals. *J Biophys Biochem Cytol* 4 475
- Webster J. C., McGee T. M., Carroll R., Branstetter, J. J. & Williams M. I. 1970. Ototoxicity of gentamicin. *Trans Amer Acad Otolaryngol* 74 1155
- Wernell, J., Björkroth, B., Flock, A. & Lundquist, P.-G. 1973 Experiments on ototoxic effects of antibiotics. *Adv Otorhinolaryngol* 29 14.
- West, B. A., Brown, R. E. & Hames, M. L. 1973 Interaction of kanamycin and ethacrynic acid—severe cochlear damage in guinea pigs. *Arch Otolaryngol* 98, 32
- Ylikoski, J., Wernell, J. & Björkroth, M. 1974 Correlative studies on the cochlear pathology and hearing loss in guinea-pigs after intoxication with ototoxic antibiotics. *Acta Otolaryngol* (Stockh), Suppl. 326 5

Nancy J. Russell Ph.D.
Dept of Pharmacology
Kresge Hearing Research Laboratory
University of Oregon
Portland Oregon 97201
USA

after chronic treatment and with a significant latency before the onset of perceptible cochlear damage. However during chronic treatment the long half life of kanamycin in perilymph (about 10 h) compared with its short half life in plasma (1 to 2 h Brummett & Fox unpublished observations) would allow the accumulation of high lethal drug concentrations in the hair cells whereas the concentrations at peripheral sites (e.g. neuromuscular junctions cardiovascular system) would not accumulate to toxic levels. On this basis the single dose interaction studied here might result from ethacrynic acid causing accelerated accumulation of lethal concentrations of kanamycin in the hair cells.

Another feasible hypothesis would be that ethacrynic acid acts directly on the hair cells causing them to die. We have recently shown that low concentrations of ethacrynic acid are toxic to mammalian cells in culture (50% growth inhibition at 2.3×10^{-8} M [Fox & Brummett 1978]). Thus the interaction effect could be due to some kanamycin induced changes that expose the hair cells to lethal concentrations of ethacrynic acid.

Finally we must consider the possibility that ethacrynic acid and kanamycin are acting indirectly through effects at sites in the cochlea other than the hair cells. Such indirect effects may alter ionic or metabolic environments upon which the cochlear hair cells depend for maintenance of function. Our ultrastructural studies and those of others (Quick & Duvall 1970 Boshier et al 1973 Brummett et al 1977) show that a single intravenous dose of ethacrynic acid produces rapid swelling of the stria vascularis. In addition Boshier et al (1973) have found that the structural changes in the stria vascularis are accompanied by major alterations of potassium and sodium concentrations in the endolymph. Such changes in ionic composition of the endolymph may sensitize the hair cells to the toxic effects of kanamycin or may in themselves lead to hair cell damage. The reason that the hair cells are unaffected after a single

injection of ethacrynic acid alone may be cause of the relatively short duration of action of the drug. On the other hand we have shown that the stria effects of ethacrynic acid enhanced in the presence of kanamycin may be that kanamycin prolongs the effect of ethacrynic acid on the stria vascularis as well as increasing its magnitude resulting in sustained ionic changes which ultimately destroy the hair cells.

As yet the site(s) and mechanism(s) of ototoxic interaction of kanamycin and ethacrynic acid have not been elucidated. We know that the interaction produces rapid cell destruction that first appears as changes in the nucleus and plasma membranes of OHCs of the basal turn of the cochlea. We also know that the interaction has a dramatic effect on the stria vascularis. How these effects combine to produce the interaction remains an intriguing problem.

ZUSAMMENFASSUNG

Die Wechselwirkungen von Kanamycin (KAN) und Ethacrynsäure (EA) an der cochleären Feststruktur wurde an Meeresschnecken untersucht. Ethacrynsäure (40 mg/kg) wurde 2 Stunden nach Kanamycin (400 mg/kg) injiziert und Messungen wurden 3, 4, 6 und 8 Stunden nach Ethacrynsäureverabreichung unter verschiedenen Kontrollbedingungen mit physiologischer Kochsalzlösung durchgeführt, wie folgt eingeschlossen: KAN/EA, KAN/SAL/EA und SAL/SAL. Nach 3 Stunden wurden Veränderungen der Zellkerne und Plasmamembranen äußerer Haarzellen des Cortischen Organs gefunden. Zellen waren völlig zerstört nach 24 Stunden. Die inneren Haarzellen waren nicht betroffen. Die Stria vascularis Tieren die KAN/EA oder SAL/EA erhalten hatten zeigte nach 3 Stunden starke Schwellung die nach 8 Stunden verschwunden war. KAN/EA hatte stärkere Wirkung an der Stria als SAL/EA. Diese Befunde stimmen mit dem zeitlichen Verlauf der Wirkungen der Pharmaka auf die endocochleären Wechsel- und Gleichstrom-Potentiale überein. EA hatte keinen Einfluß auf KAN Konzentrationen der Perilymphe.

REFERENCES

- Boshier S K & Warren R L. 1968 Observations of cochlear endolymph of the rat. A quantitative study of its electrical potential and ionic composition determined by means of flame spectrophotometry. *Proc R Soc B* 171 227.

- Isler S K, Smith C and Warren R L 1973 The effects of ethacrynic acid on the cochlear endolymph and vasa vasculata. *Acta Otolaryngol* (Stockh) 73 184
- Struphal J M & Kerecs D S 1975 The acetyltransferase enzyme method for the assay of active gentamicin concentrations and a comparison with other methods. *J Clin Path* 28 140.
- 1 Brummett R E, Melkie M & Vernon J 1971 Ototoxicity of tobramycin in guinea pigs. *Arch Otolaryngol* 94 29
- Brummett R E, Rimes D, Sausa H & Vernon J 1972 A comparative study of the ototoxicity of tobramycin and gentamicin. *Arch Otolaryngol* 96 505
- Brummett R E, West B, Traynor J & Manor N 1974 Ototoxic interaction between aminoglycoside antibiotics and diuretics. *Toxicol Appl Pharm* 29 45
- Brummett R E, Traynor J, Brown R & Humes D 1975 Cochlear damage resulting from kanamycin and furosemide. *Acta Otolaryngol* (Stockh) 80 86.
- 1 Brummett R E, Smith C A, Ueno Y, Cameron S & Richter R 1977 Delayed effects of ethacrynic acid on the vasa vasculata of the guinea pig. *Acta Otolaryngol* (Stockh) 83 98.
- 1 Brummett R E, Fox K E, Brown R & Humes D 1978 Comparative ototoxic liability of acetazolamide (CCH 20649) and gentamicin. *Arch Otolaryngol* 104 59
- Dolan A J 1955 A chrome-osmium fixative for electron microscopy. *Anal Rec* 121 281
- Fox K E & Brummett R E 1979 The relationship between the cytotoxicity of kanamycin and ethacrynic acid for mammalian cells *in vitro* and their ototoxicity. *Acta Otolaryngol* (Stockh) 87 77
- 1 Fox J D, Hawkins J E & Daly J F 1960 Kanamycin II. Ototoxicity. *Ann Rev Resp Dis* 32 23
- 1 Furukawa J E, Roberts N J & Lurie M H 1952 The ototoxicity of streptomycin. *Ann Otolaryngol* 61 799
- 1 Goyos R & Rodriguez Eckstein E L 1966 The fine structure of the vasa vasculata of the cat inner ear. *Ann N Y Acad Sci* 138 621
- 1 Humes D A H & Hamilton C H 1970 Kanamycin ototoxicity—possible potentiation by other drugs. *Saudi Med J* 1 511
- 1 Katsura A 1965 Effect of some diuretic drugs upon the pattern and innervation of the cochlear cells in the guinea pig. *Acta Otolaryngol* (Stockh) Suppl 208 9
- 1 Lindqvist P-O & Wersäll J 1966 Kanamycin induced changes in cochlear hair cells of the guinea pig. *Zellforsch Mikrosk Anat* 72 543
- 1 Mahop R H & Klein W J 1969 Ototoxicity of ethacrynic acid and aminoglycoside antibiotics in utero. *N Eng J Med* 280 1223
- 1 Mahop R H & Carey M J 1977 Ototoxic interaction of ethacrynic acid and streptomycin. *Ann Otol* 86 158
- McGee T M & Olszewski J 1953 Streptomycin sulfate and dihydrostreptomycin toxicity. *Arch Otolaryngol* 58 295
- Meriwether W D, Mang R J & Serpick A A 1971 Deafness following standard intravenous doses of ethacrynic acid. *JAMA* 216 795
- 1 Nakai Y 1977 Combined effect of 3,4-dideoxykanamycin B and potent diuretics on the cochlea. *Laryngoscope* 87 1548.
- Ng P S Y, Conely C E & Ing T S 1969 Deafness after ethacrynic acid. *Lancet* i 673
- 1 Ostyn F & Tybergren J 1978 Influence of some streptomycin antibiotics on the inner ear of the guinea pig. *Acta Otolaryngol* (Stockh) Suppl 234 5
- 1 Prazma J, Browder J P & Fischer H D 1974 Ethacrynic acid ototoxicity potentiation by kanamycin. *Ann Otolaryngol* 83 1
- 1 Quack C H & Duval A J 1970 Early changes in the cochlear duct from ethacrynic acid. An electron microscopic evaluation. *Laryngoscope* 80 954
- 1 Rubin R J & Daly J F 1968 Neomycin ototoxicity and nephrotoxicity. *Laryngoscope* 78 1734
- 1 Schwartz G H, David D S, Riggo R R, Steenzel K H & Rubin A L 1970 Ototoxicity induced by furosemide. *N Eng J Med* 282 1413
- 1 Spurr A R 1969 A low-viscosity epoxy resin embedding medium for electron microscopy. *J Microsc R* 26 31
- 1 Venable J H & Coggeshall R 1965 A simplified lead citrate stain for use in electron microscopy. *J Cell Biol* 25 407
- 1 Walston M L 1958 Staining of tissue sections for electron microscopy with heavy metals. *J Biophys Biochem Cytol* 4 475
- 1 Webster J C, McGee T M, Carroll R, Benitez J J & Williams M I 1970 Ototoxicity of gentamicin. *Trans Amer Acad Ophthalmol Otol* 74 1155
- 1 Wersäll J, Björkroth B, Flock A & Lindqvist P-O 1973 Experiments on ototoxic effects of antibiotics. *Acta Otolaryngol* 20 14
- 1 West B A, Brummett R E & Humes D L 1973 Interaction of kanamycin and ethacrynic acid—severe cochlear damage in guinea pigs. *Arch Otolaryngol* 98 32
- 1 Yokoski J, Wersäll J & Björkroth B 1974 Correlative studies on the cochlear pathology and hearing loss in guinea-pigs after intoxication with ototoxic antibiotics. *Acta Otolaryngol* (Stockh) Suppl 326 5

Nancy J Russell Ph D
Dept of Pharmacology
Krege Hearing Research Laboratory
Univ. of Oregon
Portland Oregon 97201
USA

after chronic treatment and with a significant latency before the onset of perceptible cochlear damage. However, during chronic treatment the long half life of kanamycin in perilymph (about 10 h) compared with its short half life in plasma (1 to 2 h, Brummett & Fox unpublished observations) would allow the accumulation of high lethal drug concentrations in the hair cells, whereas the concentrations at peripheral sites (e.g., neuromuscular junctions, cardiovascular system) would not accumulate to toxic levels. On this basis the single dose interaction studied here might result from ethacrynic acid causing accelerated accumulation of lethal concentrations of kanamycin in the hair cells.

Another feasible hypothesis would be that ethacrynic acid acts directly on the hair cells causing them to die. We have recently shown that low concentrations of ethacrynic acid are toxic to mammalian cells in culture (50% growth inhibition at 2.3×10^{-6} M [Fox & Brummett 1978]). Thus the interaction effect could be due to some kanamycin induced changes that expose the hair cells to lethal concentrations of ethacrynic acid.

Finally, we must consider the possibility that ethacrynic acid and kanamycin are acting indirectly through effects at sites in the cochlea other than the hair cells. Such indirect effects may alter ionic or metabolic environments upon which the cochlear hair cells depend for maintenance of function. Our ultrastructural studies and those of others (Quick & Duvall 1970, Bosher et al 1973, Brummett et al 1977) show that a single intravenous dose of ethacrynic acid produces rapid swelling of the stria vascularis. In addition, Bosher et al (1973) have found that the structural changes in the stria vascularis are accompanied by major alterations of potassium and sodium concentrations in the endolymph. Such changes in ionic composition of the endolymph may sensitize the hair cells to the toxic effects of kanamycin or may in themselves lead to hair cell damage. The reason that the hair cells are unaffected after a single

injection of ethacrynic acid alone may be because of the relatively short duration of action of the drug. On the other hand we have shown that the stria effects of ethacrynic acid are enhanced in the presence of kanamycin. It may be that kanamycin prolongs the effect of ethacrynic acid on the stria vascularis as well as increasing its magnitude, resulting in sustained ionic changes which ultimately destroy the hair cells.

As yet the site(s) and mechanism(s) of the ototoxic interaction of kanamycin and ethacrynic acid have not been elucidated. We do know that the interaction produces rapid hair cell destruction that first appears as changes in the nucleus and plasma membranes of the OHCs of the basal turn of the cochlea. We also know that the interaction has a dramatic effect on the stria vascularis. How these effects combine to produce the interaction remains an intriguing problem.

ZUSAMMENFASSUNG

Die Wechselwirkungen von Kanamycin (KAN) und Ethacrynsäure (EA) an der cochleären Feinstruktur werden an Meerschweinchen untersucht. Ethacrynsäure (40 mg/kg) wurde 3 Stunden nach Kanamycin (400 mg/kg) gegeben und Messungen wurden 3, 4, 6 und 24 Stunden nach Ethacrynsäureverabreichung unternommen. Kontrolluntersuchungen mit physiologischer Kochsalzlösung (SAL) wurden wie folgt eingeschlossen: KAN/EA, KAN/SAL, SAL/EA und SAL/SAL. Nach 3 Stunden wurden Veränderungen der Zellkerne und Plasmamembranen der äußeren Haarzellen des Cortischen Organs gefunden, die Zellen waren völlig zerstört nach 4 Stunden. Die inneren Haarzellen waren nicht betroffen. Die Stria vascularis von Tieren die KAN/EA oder SAL/EA erhalten hatten, zeigt nach 3 Stunden starke Schwellung, die nach 4 Stunden verschwunden war. KAN/EA hatte eine stärkere Wirkung an der Stria als SAL/EA. Diese Befunde stimmen mit dem zeitlichen Verlauf der Wirkungen dieser Pharmaka auf die endocochleären Wechsel- und Gleichstrom-Potentiale überein. EA hatte keinen Einfluß auf die KAN Konzentrationen der Perilymphe.

REFERENCES

- Bosher S K, & Warren R L. 1968 Observations of the cochlear endolymph of the rat. A quantitative study of its electrical potential and ionic composition determined by means of flame spectrophotometry. *Proc R Soc B* 171: 227.

and serum, and to correlate perilymph concentration with changes in endocochlear potential.

MATERIALS AND METHODS

Chinchillas weighing 450–550 g were anesthetized with sodium pentobarbital (30 mg/kg i.p.). Tracheostomy was performed and the animal was promptly ventilated with a Narco respirator. Paralysis of skeletal muscle was obtained with gallamine triethiodide (10 mg/kg i.m.). The animal's head was securely fixed and a jugular vein cannulated. The round window was exposed and a reference electrode placed in the neck muscles. The endocochlear potential (EP) microelectrode was inserted into the endolymphatic space with a stereotaxic manipulator via the round window through the basilar membrane until the scala media was entered. EP was continuously recorded using a high impedance dual electrometer (W P Instruments, F-223) and a Beckman 60-cation strip chart recorder. FU was injected via the jugular vein cannula.

Pharmacokinetic studies were carried out by collecting serum and perilymph, at various times after an injection of FU (100 mg/kg i.v.). Perilymph was collected by careful exposure of the round window membrane using a post-auricular incision and removal of fluid samples with small capillary micropipettes. Care was taken to avoid blood contamination and perilymph samples found by microscopic inspection to have red blood cells were discarded. Samples averaged 5 μ l and only one animal was used per sample. Blood samples were obtained by venipuncture of the jugular vein using syringe and needle. They were centrifuged to separate cells from serum, taking care to avoid hemolysis.

Concentrations of furosemide in body fluids were determined by high pressure liquid chromatography and ultraviolet detection at 235 nm. The lower limit of detection by this method was 0.5 ng of FU. Concentrations were extrapolated from standard curves pre-

pared from known concentrations of FU which were linear from 0.050 to 500 μ g/ml. Sample volumes were 3–10 μ l for perilymph and 50 μ l for other fluids. Samples prepared from untreated animals showed no interfering substances.

Animals were studied 5, 15, 30 and 60 min after injection of FU. The mean and standard error (S.E.M.) of 5 to 12 animals was used to compute each point of the decay curve. Assuming first-order elimination kinetics the elimination constant (K_{el}) and half life ($t_{1/2}$) were calculated by least squares fit of the mean data for both serum and perilymph. The slope of each line represents K_{el} . $t_{1/2}$ is calculated from $t_{1/2} = \ln 2 / K_{el}$.

Multiple dose studies were carried out by injecting 7 chinchillas with FU (25 mg/kg intraperitoneally) every 12 hours for 5 days. Four animals were alive 17 hours after the last dose. At this time the single dose experiment was performed as described previously using 100 mg/kg intravenously and body fluids collected 60 min later. The results of this chronic study were compared with naive animals receiving furosemide as part of the pharmacokinetic study. Statistical significance was determined by using Student's *T* test.

RESULTS

The levels of furosemide in perilymph and serum of the chinchilla after intravenous injection are shown plotted against time in Fig. 1. The respective K_{el} and $t_{1/2}$ values are 0.0206 min⁻¹ and 33.6 min for serum and 0.00526 min⁻¹ and 131 min for perilymph ($P < 0.01$). Thus, the elimination from perilymph in the time period studied was only one fourth as rapid as elimination from serum.

The concentration of furosemide in perilymph was somewhat higher at 15 min (5.2 μ g/ml) than at 5 minutes (4.2 μ g/ml) and may reflect incomplete equilibration with serum. If only the data from animals studied at 15, 30 and 60 min are considered, the K_{el} for perilymph increases to 0.00913 min⁻¹ and $t_{1/2}$ = dc

ELIMINATION KINETICS OF FUROSEMIDE IN PERILYMPH AND SERUM OF THE CHINCHILLA*

Neuropharmacologic Correlates

L. P. Rybak¹ T. P. Green² S. E. Juhn¹ T. Morizono¹ and B. L. Mink^{2,3}*From the Departments of ¹Otolaryngology Pharmacology and Pediatrics Division of Clinical Pharmacology University of Minnesota Medical School Minneapolis Minnesota USA*

(Received February 14 1979)

Summary This study was done to determine the comparative elimination kinetics of furosemide from chinchilla perilymph and serum and to correlate perilymph concentration with changes in endocochlear potential. The elimination kinetics of furosemide (FU) were determined in sera and perilymph obtained from chinchillas injected with 100 mg/kg i.v. of FU. Concentrations of FU exhibited a linear decay pattern in serum and perilymph over the initial 60 minutes. The rate of decline of furosemide levels in perilymph was about four times slower than the rate of fall in serum. Chronic treatment (25 mg/kg i.p. every 12 hours) did not appear to influence the level of drug at 60 minutes after a dose of FU (100 mg/kg i.v.). Chinchillas were also studied following doses of FU ranging from 5-200 mg/kg i.v. to see the effect on endocochlear potential (EP). A positive correlation was found between FU dosage, the maximum millivolt reduction of EP and the time to initiation of recovery of EP. The perilymph concentration of furosemide when the EP began to recover was 5 µg/ml (1.5×10^{-6} M). Knowledge of furosemide kinetics may ultimately be applied to prevent ototoxicity in patients.

Furosemide (4-chloro-N (2-furylmethyl)-5-sulfamyl anthranilic acid) is one of the potent loop diuretics—which have been used clinically for the treatment of congestive heart failure in adults (Kim et al. 1971) as well as infants (Ross et al. 1978) to reduce edema associated with renal failure (Kleinknecht et al. 1976 Vereerstraeten et al. 1975) and to manage hypertension (Mroczek et al. 1975 Kim et al. 1971).

Clinical episodes of transient (Vargish et al. 1970 Heidland & Wigand 1970 Venkateswaran 1971 Wigand & Heidland 1971 Bourke 1976) and permanent (Lloyd-Mostyn & Lord 1971 Brown et al. 1974 Quick & Hoppe 1975 Rifkin et al. 1978) hearing loss

have been reported. Most cases have followed high dose intravenous administration, but Rifkin et al. have recently reported hearing loss after oral furosemide (Rifkin et al. 1978).

Electrophysiologic studies have demonstrated a dose-related fall in endolymphatic potential (Kusakari et al. 1978) and cochlear N_1 (Brown & McElwee 1972 Brown 1975) after administration of furosemide with both metanide (Brown 1976) or ethacrynic acid. Cochlear microphonics (Goldman et al. 1973) and evoked response audiometry (Jung & Roskopf 1975) have also been used to study the ototoxicity due to furosemide. The mechanisms of ototoxicity due to furosemide are unknown.

Brusilow found that furosemide 40 mg/kg given to guinea pigs intravenously caused an increase in sodium concentration and a decrease in potassium concentration of endolymph. These electrolyte changes were blocked by pretreatment with propranolol (Brusilow 1976).

Nakashima (1978) has recently reported a blockade of furosemide effect on EP using iodinated contrast dye pre-treatment.

The present study was undertaken to determine the comparative elimination kinetics of furosemide (FU) from chinchilla perilymph

A preliminary report of this investigation was presented at the Committee for Research in Otolaryngology American Academy of Otolaryngology and Association for Research in Otolaryngology September 9 1978, Las Vegas, Nevada.

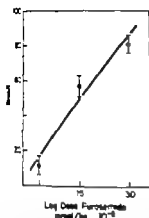

Fig. 3 Maximal mV reduction in EP after various doses of injected furosemide. Each point represents the mean reduction of EP in mV \pm standard error

which lasted for a brief period (minutes) before full recovery occurred. However, doses of 30 and 100 mg/kg reduced the EP to negative values and the EP remained depressed for longer periods of time. When the administered dose of FU was plotted against maximal reduction of EP in millivolts, a log linear relationship was generated (Fig. 3). The time to initial recovery of EP to positive values can also be expressed as a function of dose (Fig. 4).

DISCUSSION

The perilymph levels of FU have been specifically analysed and its pharmacokinetic parameters in this biological compartment compared. The prolonged persistence of FU in perilymph when compared with serum may relate to the drug's ototoxicity. Slow egress from the perilymph might be explained by trapping of furosemide (a weak acid) in its ionized form, since perilymph is somewhat more alkaline than serum (Ledoux 1943). This would result in a decreased ability of the drug to penetrate membranes bordering on the perilymph. Alternately the long half life may be due to incomplete equilibration of serum and perilymph resulting in continued slow transport from serum into the perilymph. The lack of accumulation in the multiple

dose study suggests that most of the drug is eliminated from the perilymph before successive i.p. doses are given 12 hours later, thus resulting in no difference in drug level after the intravenous injection was given.

The distinct concentration gradient between serum and perilymph is obvious, suggesting a blood-labyrinth barrier for furosemide. Since furosemide is 90–95% protein bound in serum (Rane et al. 1978), diffusion of only the free fraction into perilymph would be expected to yield concentrations at least 5–10 times those observed.

Presumably most of the FU in the perilymph of these experimental animals was derived from blood rather than from CSF, since there was such a large concentration gradient favoring diffusion of FU from blood into perilymph. On the other hand, the concentrations of FU in CSF were never more than one fourth as great as the simultaneous level in perilymph. This would make it appear unlikely that FU would passively diffuse from CSF into the perilymphatic space, since the concentration gradient favors diffusion of this drug in the opposite direction, namely from perilymph to the subarachnoid space. Since the FU level is distinctly different in these two fluid com-

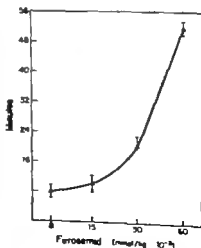

Fig. 4 Time of initial recovery of EP after various doses of injected furosemide. Each point represents the mean time in minutes \pm standard error

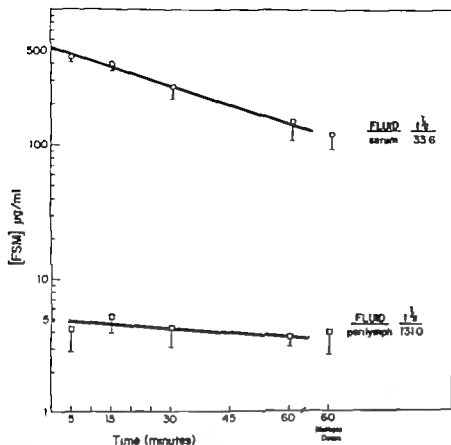

Fig 1 Furosemide kinetics in serum and perilymph after intravenous injection (100 mg/kg).

creased to 75.9 min. The difference between this elimination and that in serum however remains significant ($P < 0.025$). There was approximately a 100-fold gradient in the FU concentrations of serum and perilymph suggesting the presence of a blood labyrinth barrier for this drug.

Concentrations of FU in cerebrospinal fluid

(CSF) were also measured in each animal (data not shown). Cerebrospinal fluid free of blood contamination was obtained by careful puncture of the atlanto-occipital membrane in gentle withdrawal using a tuberculin syringe. FU concentrations in CSF showed a steady decline from the initial mean peak value of 1.4 µg/ml and the rate of decrease was comparable to that of serum ($t_{1/2} = 22.9$ min for CSF, 33.6 min for serum). Peak concentrations of FU in CSF were only about one-fourth as great as the peak level in perilymph.

Chinchillas treated with FU chronically in a dose high enough to produce considerable mortality did not demonstrate any accumulation of the drug in serum or perilymph ($0.3 > P < 0.2$ (Fig 1)).

The response of EP as a function of time following different doses of FU is shown in Fig 2. The points at zero time represent the resting EP in the chinchilla which averaged +65 to +75 mV (somewhat lower than was found in the normal guinea pig). The 25 mg/kg dose produced a slight depressant effect on EP

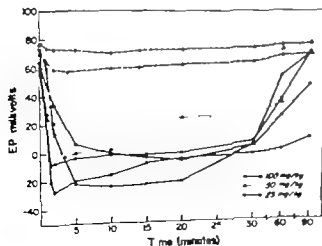

Fig 2 Time course of EP after various doses of injected furosemide.

der verbrauchten Menge und dem maximalen Potential-
stahl (mV) und der Zellspannung zum Beginn der Erhol-
ung des EP. Zum Zeitpunkt der beginnenden Erholung
des EP betrug die Konzentration des PU in der Peri-
lympe $5 \mu\text{g/ml}$ ($1.5 \cdot 10^{-4} \text{ M}$). Es ist erwartet, daß die
Kenntnis der Konzentrationskinetik des FU zur Vermeidung
des Otorisikts bei Patienten angewendet werden
kann.

ACKNOWLEDGEMENTS

The authors wish to acknowledge the helpful assistance
of Dr S. Singh in the initial phase of the study. Excellent
technical assistance was provided by Darryl Emery and
Vicki Sauer.

This research was partially supported by grants from
the USPHS (NS12LS), the Pharmaceutical Manufac-
turers Association Foundation (T. P. G.), The Minnesota
Medical Foundation and the Graduate School, University
of Minnesota.

REFERENCES

1. Bennett, B., Dalton, E. & Lindstrom, B. 1977. Elimina-
tion of furosemide in healthy subjects and in those
with renal failure. *Clin Pharmacol Ther* 22: 70.
2. Bentz, E. 1976. Furosemide, bumetanide and ototoxic-
ity. *Lancet* i: 917.
3. Brown, C. B., Ogg, C. S., Cameron, J. S. & Bewick, M.
1974. High dose furosemide as acute reversible intrin-
sic renal failure. *Scot Med J* 19 (Suppl.): 33.
4. Brown, R. H. & McElwain, T. W. J. 1972. Effects of
intratympanic and intravenously administered etha-
crynate and furosemide on cochlear N in cats. *Toxicol Appl Pharmacol* 22: 589.
5. Brown, R. D. 1975. Comparison of the cochlear toxicity
of sodium ethacrynic acid, furosemide, and the cysteine
salt of Sobate ethacrynic acid in cats. *Toxicol Appl
Pharmacol* 17: 220.
6. Brown, R. D. 1976. Effect of bumetanide on the positive
endo-cochlear dc potential of the cat. *Toxicol Appl
Pharmacol* 34: 137.
7. Brundage, S. W. 1976. Propranolol antagonism to the effect
of furosemide on the composition of endolymph in
guinea pigs. *Canad J Physiol Pharmacol* 54: 42.
8. Fedorov, P. & Marmen, H. 1973. Experimentelle Unter-
suchungen zur Otorisik des Furosemids. *Res Exp
Med* 187: 175.
9. Ferg, A. 1976. Observations on the stria vascularis of the
guinea pig cochlea and the changes resulting from
the administration of the diuretic furosemide. *Clin
Otolaryngol* 1: 11.
10. Goldman, W. J., Bielanski, T. C. & Martin, P. A. 1973.
Cochlear microphonic potential response of the dog to
diuretic compounds. *Toxicol Appl Pharmacol* 25: 259.
11. Hinchey, H. & Wignall, M. E. 1970. The effect of furo-
semide at high doses on auditory sensitivity in patient
with uremia. *Klin Wochr* 47: 1057.

12. Jung, W. & Rosskopf, K. 1975. Evoked Response Audi-
ometry (ERA) am Meerschweinchen vor und nach
Laut-induziertem Hörsturz. *Laryngol Rhinol* 54: 411.
13. Klein, K. E., Oncul, G., Moyer, J. H. & Schwartz, C.
1971. Ethacrynic acid and furosemide. Diuretic and
hemodynamic effects and clinical uses. *Amer J Cardiol*
27: 407.
14. Kleinkecht, D., Ganeval, D., Gonzalez-Doque, L. A.
et al. 1976. Furosemide in Acute oliguric renal failure
—A controlled trial. *Nephron* 17: 51.
15. Kuzakari, J. (Se.), Conery, T. U. et al. 1978. Effect
of ethacrynic acid, furosemide and ouabain upon the
endolymphatic potential and upon high energy phos-
phates of the stria vascularis. *Laryngoscope* 88: 12.
16. Ledoux, A. 1943. Le pH des liquides labyrinthiques
(Chat). *Bull Soc Roy Sci Lige* 12: 254.
17. Lloyd-Morstin, R. M. & Lord, J. J. 1971. Ototoxicity of
intravenous furosemide. *Lancet* i: 1156.
18. Mroczek, W. J., Davidson, M. & Flannery, F. A. 1974.
Large dose furosemide therapy for hypertension. Long
term use in 22 patients. *Amer J Cardiol* 33: 546.
19. Nakashima, H. 1978. Blocking effect of radio-contrast
media on cochlear depression. *Ann Otol* 87: 32.
20. Palchik, S. & Thalmann, R. 1977. Influence of "loop
diuretics upon Na+K+ ATPase and adenylate cyclase
of the stria vascularis. *Arch Otolaryngol* 217: 347.
21. Quack, C. A. & Hoppe, W. 1975. Permanent deafness
associated with furosemide administration. *Ann Otol*
84: 94.
22. Rame, A., Villeneuve, J. P., Stoeck, W. J. et al. 1978.
Plasma binding and disposition of furosemide in the
nephrotic syndrome and in uremia. *Clin Pharmacol
Ther* 24: 199.
23. Rifkin, S. I., de Quersada, A. M., Pickering, M. J., et al.
1978. Deafness associated with oral furosemide. *South
Med J* 71: 86.
24. Ross, B. S., Pollak, A. & Ott, W. 1978. The pharmacologic
effects of furosemide therapy in the low-birth-weight
infant. *J Pediatr* 92: 149.
25. Rupp, W. 1974. Pharmacokinetics and pharmacodynamics
of lasix. *Scot Med J* 17 (Suppl): 5.
26. Schwartz, G. N., David, D. S., Ragno, R. R. et al. 1970.
Ototoxicity induced by furosemide. *New Engl J Med*
282: 1413.
27. Vargish, T., Benjamin, R. & Shuckman, L. 1970. Deaf-
ness from furosemide. *Ann Intern Med* 72: 761.
28. Venkateswarar, P. S. 1971. Treatment deafness from
high doses of furosemide. *Brit Med J* 1: 113.
29. Verstraeten, P. J. C., Dopels, F. & Toussaint, C.
1975. Effects of large doses of furosemide in end-stage
chronic renal failure. *Nephron* 14: 333.
30. Wignall, M. E. & Hinchey, A. 1971. Ototoxic side-effects
of high doses of furosemide in patients with uremia.
Postgrad Med J 47 (Suppl): 54.

L. P. Rybak, M.D.
Dept. of Otolaryngology
University of Minnesota
Medical School
Minneapolis, MN 55435

partments it does not seem likely that the latter event takes place to any great degree.

The lack of accumulation of furosemide after multiple doses may explain the fact that hearing loss associated with this drug is usually temporary in patients and the lack of permanent histologic changes recorded after multiple doses in animals (Federspil & Mause 1973; Forge 1976). The electrophysiological response of the cochlea in terms of EP after various doses of furosemide administration is demonstrated in this study.

The EP behavior over time after various doses of furosemide injection also demonstrated that the EP remained depressed for longer periods of time with higher doses in the chinchilla. Kusakari et al (1978) reported similar findings in guinea pigs.

A linear relationship between log dose of furosemide and maximal millivolts reduction of EP was observed. Similar findings with another loop diuretic (bumetanide) in cats have been reported (Brown 1976). It is interesting to observe that the time required for the initiation of EP recovery is also dose related.

The perilymph concentration of furosemide extrapolated from the kinetic study at the time corresponding to EP recovery after the 100 mg/kg dose was approximately 5 µg/ml (1.5×10^{-3} M).

These new findings suggest that the functional disturbances of the cochlea may be closely related to the amount of drug administered. There seems to be a threshold blood level which may cause a functional disturbance of hearing. The precise threshold in patients is not known.

In human studies when a massive dose of FU was given over a short period of time a reversible hearing loss was recorded audiometrically (Heidland & Wigand 1970). On the other hand when FU was given by slow infusion (5.6 mg/min) no audiometric changes could be detected. These findings suggest that an abrupt elevation of serum concentration may increase the concentration of FU in peri-

lymph resulting in the measured functional disturbances on audiograms.

There have been two reports that suggest ototoxic blood levels of FU. In the first patients achieving blood levels greater than 100 µg/ml were said to be at a risk for permanent deafness (Brown et al 1974). However, some of these patients were also receiving aminoglycoside antibiotics. The second report states that a serum concentration of FU above 50 µg/ml was associated with a high incidence of auditory disturbances (Beerman et al 1977). No audiometric documentation was provided, however. Since our study demonstrated dose-related cochlear disturbance and that furosemide is transported into the perilymph, the risks of high blood level affecting hearing are partially explained. Further audiological studies of patients receiving various doses of FU with measurement of blood levels are warranted.

The present study has demonstrated dose-related changes in EP after FU administration in chinchillas. Furthermore, the establishment of a quantitative relationship between the furosemide concentration of blood and perilymph provides a possible pharmacokinetic means of predicting the threshold concentration of furosemide in perilymph by measuring the blood concentration.

ZUSAMMENFASSUNG

Die Untersuchung wurde unternommen zur Bestimmung der vergleichenden Ausscheidungskinetik des Furosemids (FU) aus der Perilymphe und dem Blutserum in Chinchillas und fernerhin um die Perilymphkonzentration mit Veränderung im endocochleären Potential (EP) zu korrelieren. Nach der intravenösen Injektion von FU (100 mg/kg) wurde die Ausscheidungskinetik des FU in Blutserum und Perilymphe von Chinchilla bestimmt. Die Spiegel der FU Werte zeigten linearen Abfall in Perilymphe und Blutserum während der ersten 60 Minuten. Die Geschwindigkeit des Abfalls des EP Spiegels in der Perilymphe war ungefähr 4mal langsamer als der Abfall im Serum. Chronische Verabreichung (25 mg/kg i.p. alle 12 Stunden) hatte keinen Einfluss auf den Serumspiegel oder Perilymphspiegel des FU mittels 60 Minuten nach einer intravenösen Gabe von FU (100 mg/kg). Nach erschienenen intraendocochleären Gabe von FU (25–200 mg/kg) wurde auch das EP gemessen. Eine positive Korrelation wurde gefunden zwischen

Table I. Percentages of ears of differing tympanogram type at different ages

Tympanogram type	1-4 days (N=300) %	3 months (N=252) %	6 months (N=236) %	9 months (N=236) %	12 months (N=206) %
A	90	82	88	47	40
C	10	17	27	38	28
C ₁		1	10	11	19
B			1	4	13

on suspicion of ear disease. From the time when the infant was 3 months of age the parents kept a daily record of the duration and severity of catarrhal, just as other febrile disorders, diseases and possible antibiotic treatment were registered.

The parents of 32 infants (16 boys and 16 girls) did not wish to participate further in the investigations but the withdrawal occurred primarily (26 children) within the first 6 months. Since furthermore, not all participants appeared at all investigations the material has gradually been somewhat reduced (Table I). However 90 children (40 girls and 50 boys) have regularly been examined.

RESULTS

In previous studies each ear was considered individually and for practical reasons the middle ear pressures were subdivided into four types: type A middle ear pressure from 0 to -99 mmH₂O; type C -100 to -199; type C₁ -200 to -350 mmH₂O and type B flat curve without an impedance minimum.

The results obtained at birth and at 3 and

6 months after birth have been discussed in detail earlier (Poulsen & Tos 1978) (Table I).

At 9 months the tympanograms were significantly worse. Only 47% of the ears had a type A tympanogram (Table I) which is highly significant (χ^2 test $p < 0.001$) compared with the evaluation at 6 months. In contrast, the increase from 1% to 4% of the type B tympanogram is not significant.

At 12 months a significant increase in the type B tympanogram ($p < 0.01$) was found compared with the evaluation at 9 months. In addition there was a further reduction—though not significant ($p > 0.05$)—in the type A tympanogram, such that only 40% of the ears had normal tympanometry at the age of 1 year (Table I).

Seven children (5 boys and 2 girls) with flat curves at two investigations at least were tubulated on the right ear and had paracentesis performed with evacuation of mucus in the left ear between the 9- and 12-month investigation. In all of these children secretory otitis with mucous secretion and a thickened middle ear mucosa was found in the middle ear. At the 12-month investigation these chil-

Table II. Percentages of ears of differing tympanogram type in girls and boys at different ages

Tympanogram type	1-4 days		3 months		6 months		9 months		12 months	
	Girls (N=136) %	Boys (N=164) %	Girls (N=106) %	Boys (N=146) %	Girls (N=108) %	Boys (N=130) %	Girls (N=102) %	Boys (N=134) %	Girls (N=94) %	Boys (N=112) %
A	92	87	77	86	65	62	49	46	39	41
C	8	13	1	14	25	27	39	37	4	30
C ₁			2		9	10	10	11	28	1
B					1	1	2	6	9	17

SCREENING TYMPANOMETRY DURING THE FIRST YEAR OF LIFE

M. Tos, G. Poulsen and A. B. Hancke

(Received December 4, 1978)

Abstract 150 healthy children were regularly investigated with tympanometry during the first year of life. Normal middle ear pressure was found in nearly all children at birth. At the age of 6 months 62% of the ears had a pressure of 0-99 mmH₂O. In 37% the pressure was between -100 and -350 mmH₂O and 1% had flat curves. At the age of 9 months the tympanograms further deteriorated and at 12 months only 40% of the ears had a pressure of 0 to -99 mmH₂O. 28% had a pressure of -100 to -199 mmH₂O, 19% a pressure of -200 to -350 mmH₂O and 13% had flat curves indicating secretory otitis. At 1 year the tympanograms were worse than in any other age group investigated so far. The dominant cause of the reduced middle ear ventilation was catarrhitis, the frequency of which increased during the period from 6 to 12 months.

Relatively few children are treated for secretory otitis at the age of 1 year. This may either be because the disease is not yet very frequent and not fully developed, or because it does not give symptoms and is not diagnosed. In order to determine the frequency of secretory otitis and tubal dysfunction, the time of the onset of the disease and its etiology, we have performed tympanometry in a group of healthy children at regular intervals from birth.

The results of the tympanometric examination in newborns and at follow up investigations 3 and 6 months after birth have been published earlier (Poulsen & Tos 1978). In the present study the results of the investigations at 9 and 12 months are presented and correlated to the tympanometric findings during the first six months of life (Table I). Similar investigations of 1 year-old children have not been published earlier. Among healthy 2 year-old children we found flat curves in 10.8% of the ears and in 39.5% a

middle ear pressure of -100 to -350 mmH₂O (Tos et al 1978a). At the second investigation 2 months later we found flat curves in 14% of the ears and a middle ear pressure of -100 to -350 mmH₂O in 38.6%. However, the ears were not the same as in the first investigation, as 52.8% of the ears had a different type of tympanogram (Tos et al 1978b). In 26% it had improved and in a similar percentage it had deteriorated. The type B tympanogram was improved in 30% of the ears, indicating a large spontaneous recovery from secretory otitis. Similar results were obtained among 3-year-old children (Fiellau-Nikolajsen et al 1977; Fiellau-Nikolajsen & Lous 1979). In 7-year-old children the tympanograms were significantly better; only 13% of the ears had a pressure below -100 mmH₂O, of these 2% had flat curves (Renvall et al 1975).

MATERIAL AND METHOD

The material originally comprised 151 healthy newborn infants, 82 boys and 69 girls, born consecutively from January to April 1977 at the maternity ward of Gentofte Hospital. Some 2-4 days after birth tympanometry was performed with a Madsen ZO 70 impedance apparatus. For practical reasons the middle ear pressure was rounded off to the nearest 25 mm interval, e.g. 0, 25, 50, 75, 100 mmH₂O, etc. Tympanometry was systematically repeated every third month, and furthermore the parents were requested to appear for a further examination if catarrhitis occurred or

Table I. Percentages of ears of differing tympanogram type at different ages

Tympanogram type	4 days (N=300) %	3 months (N=252) %	6 months (N=238) %	9 months (N=236) %	12 months (N=206) %
A	90	82	62	47	40
C ₁	10	17	37	38	28
C ₂		1	10	11	11
B			1	4	13

on suspicion of ear disease. From the time when the infant was 3 months of age the parents kept a daily record of the duration and severity of catarrhalis just as other febrile disorders, diseases and possible antibiotic treatment were registered.

The parents of 32 infants (16 boys and 16 girls) did not wish to participate further in the investigations, but the withdrawal occurred primarily (26 children) within the first 6 months. Since furthermore not all paracetamol appeared at all investigations the material has gradually been somewhat reduced (Table I). However 90 children (40 girls and 50 boys) have regularly been examined

RESULTS

As in previous studies each ear was considered individually and for practical reasons the middle ear pressures were subdivided into four types: type A middle ear pressure from 0 to -99 mmH₂O; type C₁ -100 to -199 mmH₂O; type C₂ -200 to -350 mmH₂O and type B: flat curve without an impedance minimum.

The results obtained at birth and at 3 and

6 months after birth have been discussed in detail earlier (Poulsen & Tos 1978) (Table I).

At 9 months the tympanograms were significantly worse. Only 47% of the ears had a type A tympanogram (Table I) which is highly significant (χ^2 test, $p < 0.001$) compared with the evaluation at 6 months. In contrast, the increase from 1% to 4% of the type B tympanogram is not significant.

At 12 months a significant increase in the type B tympanogram ($p < 0.01$) was found compared with the evaluation at 9 months. In addition there was a further reduction—though not significant ($p > 0.05$)—in the type A tympanogram such that only 40% of the ears had normal tympanometry at the age of 1 year (Table I).

Seven children (5 boys and 2 girls) with flat curves at two investigations at least were tubulated on the right ear and had paracentesis performed with evacuation of mucus in the left ear between the 9- and 12-month investigation. In all of these children, secretory otitis with mucous secretion and a thickened middle ear mucosa was found in the middle ear. At the 12-month investigation these chil-

Table II. Percentages of ears of differing tympanogram type in girls and boys at different ages

Tympanogram type	4 days		3 months		6 months		9 months		12 months	
	Girls (N=136) %	Boys (N=164) %	Girls (N=106) %	Boys (N=146) %	Girls (N=108) %	Boys (N=130) %	Girls (N=102) %	Boys (N=134) %	Girls (N=94) %	Boys (N=112) %
A	97	87	77	86	65	62	49	46	39	41
C ₁	8	13	21	14	25	22	39	37	24	30
C ₂					9	10	10	11	28	12
B			2		1	1		6	9	17

SCREENING TYMPANOMETRY DURING
THE FIRST YEAR OF LIFE

M Tos G Poulsen and A B Hancke

(Received December 4 1978)

Abstract 150 healthy children were regularly investigated with tympanometry during the first year of life. Normal middle ear pressure was found in nearly all children at birth. At the age of 6 months 62% of the ears had a pressure of 0-99 mmH₂O. In 37% the pressure was between -100 and -350 mmH₂O and 1% had flat curves. At the age of 9 months the tympanograms further deteriorated and at 12 months only 40% of the ears had a pressure of 0 to -99 mmH₂O. 28% had a pressure of -100 to -199 mmH₂O. 19% a pressure of -200 to -350 mmH₂O and 13% had flat curves indicating secretory otitis. At 1 year the tympanograms were worse than in any other age group investigated so far. The dominant cause of the reduced middle ear ventilation was catarrhalis, the frequency of which increased during the period from 6 to 12 months.

Relatively few children are treated for secretory otitis at the age of 1 year. This may either be because the disease is not yet very frequent and not fully developed or because it does not give symptoms and is not diagnosed. In order to determine the frequency of secretory otitis and tubal dysfunction the time of the onset of the disease and its etiology we have performed tympanometry in a group of healthy children at regular intervals from birth.

The results of the tympanometric examination in newborns and at follow up investigations 3 and 6 months after birth have been published earlier (Poulsen & Tos 1978). In the present study the results of the investigations at 9 and 12 months are presented and correlated to the tympanometric findings during the first six months of life (Table I). Similar investigations of 1 year-old children have not been published earlier. Among healthy 2 year-old children we found flat curves in 10.8% of the ears and in 39.5% a

middle ear pressure of -100 to -350 mmf (Tos et al 1978a). At the second investigation 2 months later we found flat curves 14% of the ears and a middle ear pressure -100 to -350 mmH₂O in 38.6%. However the ears were not the same as in the first investigation as 52.8% of the ears had a different type of tympanogram (Tos et al 1978b). In 26% it had improved and in a similar percentage it had deteriorated. Type B tympanogram was improved in 50% of the ears indicating a large spontaneous recovery from secretory otitis. Similar results were obtained among 3-year-old children (Fiellau Nikolajsen et al 1977; Fiellau-Nikolajsen & Lous 1979). In 7 year-old children the tympanograms were significantly better: only 13% of the ears had a pressure below -100 mmH₂O, of these 2% had flat curve (Renvall et al 1975).

MATERIAL AND METHOD

The material originally comprised 151 healthy newborn infants: 82 boys and 69 girls born consecutively from January to April 1977 on the maternity ward of Gentofte Hospital. Some 2-4 days after birth tympanometry was performed with a Madsen ZO 70 impedance apparatus. For practical reasons the middle ear pressure was round off to the nearest 25 mm interval e.g. 0, 25, 50, 75, 100 mmH₂O etc. Tympanometry was systematically repeated every third month and furthermore the parents were requested to appear for a further examination if catarrhalis occurred.

Table I. Percentages of ears of differing tympanogram type at different ages

Tympanogram type	1-4 days (N=300) %	3 months (N=252) %	6 months (N=238) %	9 months (N=236) %	12 months (N=206) %
A	90	82	62	47	40
C ₁	10	17	27	38	28
C ₂		1	10	11	19
B			1	4	13

on suspicion of ear disease. From the time when the infant was 3 months of age the parents kept a daily record of the duration and severity of catarrhalis just as other febrile disorders, diseases and possible antibiotic treatment were registered.

The parents of 32 infants (16 boys and 16 girls) did not wish to participate further in the investigations but the withdrawal occurred primarily (26 children) within the first 6 months. Since furthermore not all participants appeared at all investigations the material has gradually been somewhat reduced (Table I). However 90 children (40 girls and 50 boys) have regularly been examined.

RESULTS

In previous studies each ear was considered individually and for practical reasons the middle ear pressures were subdivided into four types: type A, middle ear pressure from 0 to -99 mmH₂O; type C₁ -100 to -199 mmH₂O; type C₂ -200 to -350 mmH₂O and type B, flat curve without an impedance minimum.

The results obtained at birth and at 3 and

6 months after birth have been discussed in detail earlier (Poulsen & Tos 1978) (Table I).

At 9 months the tympanograms were significantly worse. Only 47% of the ears had a type A tympanogram (Table I) which is highly significant (χ^2 test, $p < 0.001$) compared with the evaluation at 6 months. In contrast the increase from 1% to 4% of the type B tympanogram is not significant.

At 12 months a significant increase in the type B tympanogram ($p < 0.01$) was found compared with the evaluation at 9 months. In addition there was a further reduction—though not significant ($p > 0.05$)—in the type A tympanogram such that only 40% of the ears had normal tympanometry at the age of 1 year (Table I).

Seven children (5 boys and 2 girls) with flat curves at two investigations at least were tubulated on the right ear and had paracentesis performed with evacuation of mucus in the left ear between the 9- and 12-month investigation. In all of these children secretory otitis with mucous secretion and a thickened middle ear mucosa was found in the middle ear. At the 1-month investigation these chil-

Table II. Percentages of ears of differing tympanogram type in girls and boys at different ages

Tympanogram type	1-4 days		3 months		6 months		9 months		12 months	
	Girls (N=136) %	Boys (N=164) %	Girls (N=106) %	Boys (N=146) %	Girls (N=108) %	Boys (N=130) %	Girls (N=102) %	Boys (N=134) %	Girls (N=94) %	Boys (N=112) %
A	97	87	77	86	88	62	49	46	39	41
C ₁	3	13	21	14	23	27	39	37	24	30
C ₂			2		9	10	10	11	28	12
B					1	1	2	6	9	17

Table III Alterations of tympanogram type in 180 ears of 90 children from 6 to 9 months of age

Types at 9 months of age	Types at 6 months of age				Total at 9-month evaluation (N=180) %
	A (N=105) %	C (N=55) %	C ₂ (N=16) %	B (N=4) %	

<i>(a) Percentages of each type separately</i>					
A	56	35	25	25	46
C	33	49	38	—	38
C ₂	10	9	19	—	10
B	1	7	19	75	6

<i>(b) Percentages of all 180 ears</i>					
A	33	11	2	1	
C	19	15	3	—	
C ₂	6	3	—	—	
B	1	2			

dren were included in the group with flat curves—they had a flat curve immediately before treatment and will in all probability also have it at the investigation at 12 months since they had secretory otitis.

There were no significant sex differences in the frequency of tubal dysfunction and in the incidence of secretory otitis at the ages of 3, 6 and 9 months (Table II). At 12 months there tended to be more type B tympanograms in boys than in girls but the difference was not significant ($p > 0.05$).

The middle ear pressure was determined in 90 children (180 ears) at all five investigations. The total distribution of these tympano-

grams was the same at the different ages as in the whole material (Tables I, III & IV) indicating that the children who were withdrawn from the investigation did not have a special distribution of tympanogram types.

The types of tympanogram changed quite often from investigation to investigation during the first 6 months of life especially from 3 to 6 months a deterioration occurred mainly from type A to C₁ (18%) and C₂ (7%) but also an improvement from C₁ to A (9%) (Poulsen & Tos 1978).

Table III shows the change in tympanogram type from 6 to 9 months.

Change of type A of the 105 ears that had

Table IV Alterations of tympanogram type in 180 ears of 90 children from 9 to 12 months of age

Types at 12 months of age	Types at 9 months of age				Total at 12-month evaluation (N = 180) %
	A (N = 83) %	C (N = 68) %	C ₂ (N = 18) %	B (N = 11) %	
(a) Percentages of each type separately					
A	58	31	11	9	40
C	29	31	22	9	28
C ₂	10	27	44	—	19
B	2	12	22	82	13
(b) Percentages of all 180 ears					
A	27	1	1	1	
C	13	1	2	1	
C ₂	5	10	4	—	
B	1	4		5	

Table V Alterations of tympanogram type in 180 ears of 90 children 6-12 months of age

Types at 12 months of age	Types at 6 months of age				Total at 12 months (N=180) %
	A (N=105) %	C ₁ (N=35) %	C ₂ (N=16) %	B (N=4) %	
<i>(a) Percentages of each type separately</i>					
A	45	42	6	III	40
C ₁	31	20	38		28
C ₂	17	70	38		19
B	7	18	19	75	13
<i>(b) Percentages of all 180 ears</i>					
A	76	13	1	1	
C ₁	18	6	3	-	
C ₂	10	6	3		
B	4	6	2	2	

a type A tympanogram at 6 months 56% still had type A at the 9-month evaluation while the rest showed a deterioration to C (33%) and C₂ (10%) in 1% to type B (Table IIIa)

Change of type C 55 ears had a type C tympanogram at the 6-month evaluation (Table IIIa). Of these 49% were unchanged 35% improved to type A the remaining deteriorated to type C₂ and B

Change of type C 25% of type C₂ improved to type A 38% to type C while 19% deteriorated to type B (Table IIIa)

Change of type B Of the 4 ears with a type B tympanogram at the 6-month evaluation 3 remained type B (Table IIIa)

In total 52% of the ears did not change type (Table IIIb) while the tympanogram deteriorated in 33% and improved in 17%

The change of tympanogram type from 9 to 12 months was even larger than earlier (Table IV) in total 48% of the ears did not change type while in 36% it deteriorated and in 16% improved (Table IVb). The changes showed the same pattern as earlier: 58% of the type A tympanograms remained unchanged the rest deteriorated, mainly to type C and C₂ (Table IVa). Of type C 31% improved 31% were unchanged the rest deteriorated. Of type C₂ 44% were unchanged 33% improved to types A and C 22% deteriorated to type B

The majority of the ears having a type B tympanogram at the 9-month evaluation remained unchanged at the 12 month evaluation

The total deterioration in tympanogram types from 6 to 9 months (Table V) was considerable. Thus the type of tympanogram deteriorated in 46% of the ears improved in 18% while in 37% it was the same at both evaluations (Table Vb). Deterioration to a flat curve occurred especially in ears that had a type C₂ and C tympanogram at the age of 6 months (Table Va)

Catarrhalis and middle ear pressure

The children's parents kept a daily record of the occurrence and severity of any catarrhalis. During the first 3 months 23% of the children have had catarrhalis and the distribution of tympanograms at the 3-month evaluation was significantly worse in this group (Poulsen & Toa 1978). During the period from 3 to 6 months, only 32% of the children did not have catarrhalis, 49% had a few milder episodes of a total duration of one week per month, i.e. less than one-fourth of the observation period. 20% had many or severe or prolonged catarrhalis. The tympanometry showed the best conditions in the group without catarrhalis, slightly worse in the group with a few catarrhalis, and still worse in the group with many catarrhalis. The difference

Table VI Incidence of catarrhala during the period from 3 to 6 months after birth in 118 children related to tympanogram type at the 6-month evaluation

Tympanogram type	Incidence of catarrhala			Total (N=226)
	None (N=72) %	Few (N=108) %	Many (N=46) %	
A	72	39	48	61
C	22	3	28	28
C ₁	6	8	17	9
B		1	7	2

between the group without catarrhala and the group with many catarrhala is significant ($p < 0.02$) while it is insignificant ($p > 0.05$) (Table V) between the group with few catarrhala and the group with many catarrhala.

From 6 to 9 months only 3% of the children did not have catarrhala 40% have had a few and the remainder many catarrhala (Table VI). There were significantly fewer ears with a type A tympanogram ($p < 0.001$) in the group with much catarrhala compared with the group with little catarrhala.

Also in the period from 9 to 12 months only 3% of the children had no catarrhala 46% had a little and the remainder many catarrhala. The 12 month evaluation again showed a gradual deterioration of the tympanograms with increasing frequency of catarrhala (Table VII). By testing the number of type A tympanograms there were no significant differences between the group with a few catarrhala and the group with many catarrhala ($p > 0.05$) while there were significantly more ears with a type B tympanogram ($p < 0.001$) in the group with many catarrhala.

DISCUSSION AND CONCLUSION

Tympanometry performed regularly during the first year of life illustrates the very dynamic course of the tubal dysfunction permitting several conclusions to be drawn

(1) The middle ear pressure gradually declines from birth at which time it is normal in nearly all children (Poulsen & Tos, 1978) to the age of 1 year when only 40% of the ears have a normal tympanogram while 13% have a flat curve indicating secretory otitis. The deterioration occurs especially during the last 6 months of the first year. The tympanograms at the age of 1 year are worse than at any other age hitherto investigated. A type A tympanogram was found in 50% of the 2 year-old children (Tos et al 1978a) in 62% of the 3-year-olds (Fiellau-Nikolajsen et al 1977) and in 86% of the 7 year-olds (Renvald et al 1975).

(2) The normal middle ear pressure is found in nearly all children at birth (Keith 1973; Bennett 1975) and in most children during the first 3 months. This indicates that the cause of the deterioration of the middle ear ventilation during the first year of life is acquisitive. The most frequent cause is catarrhala, which in this age group increases in frequency and where a significant relationship may be demonstrated between the frequency and severity of the catarrhala and the reduced ventilation of the middle ear (Tables VI-VIII). In viral or bacterial rhinitis and rhinopharyngitis the mucosa is swollen with hypersecretion and reduced function of the ciliae which first of all reduce or abolish the ventilation of the rhinopharynx and thereby of the middle ear.

Table VII Incidence of catarrhala during the period 6-9 months after birth in 118 children related to tympanogram type at the 9-month evaluation

Tympanogram type	Incidence of catarrhala			Total (N=136)
	None (N=8) %	Few (N=94) %	Many (N=134) %	
A	100	63	35	48
C		25	48	37
C ₁		1	10	11
B		1	7	4

Table VIII Incidence of catarrhalia during the period 6-12 months after birth in 108 children, related to tympanogram type at the 12-month evaluation

Tympanogram type	Incidence of catarrhalia			
	None (N=8) %	Few (N=100) %	Many (N=118) %	Total (N=216) %
A	75	42	30	38
C ₁	25	20	30	26
C ₂		23	22	23
B		5	19	13

(Tos & Bonding 1977) Secondly the inflammatory changes propagate from the nose and rhinopharynx to the histologically identical mucosa of the pharyngeal part of the Eustachian tube resulting in an internal tubal occlusion. The inflammatory oedema with vessel dilatation of the tubal mucosa together with the hypersecretion from the mucous glands will cause a transient occlusion of lumen and reduced ventilation. When analysing the etiological factors among the 2 year olds (Tos et al. 1979) we also found a highly significant correlation between catarrhalia and deterioration of the tympanometric conditions. When catarrhalia improved from the first to the second investigation the tubal function likewise improved and vice versa (Tos et al. 1978b). Also acute otitis causes deterioration of the tubal function.

(3) The changes in middle ear pressure from investigation to investigation (Tables III-V) are comprehensible when related to the etiological factors. Catarrhalia, causing a change from type A to C or C₂ at one investigation, may have improved or ceased before the next investigation with consequent improvement in the middle ear pressure. Conversely catarrhalia may recur before a normalization has begun thus deteriorating the pressure. The variability in the distribution of the tympanograms at the age of 1 year is thus due to a combination of spontaneous

improvement of the preceding etiological factors and of the preceding reduced middle ear ventilation just as it is influenced by new etiological factors. The deterioration of the tympanogram occurs primarily from type A to C and C₂ the improvement in reverse order. The changes in tympanogram types in both 2 year-olds and 3-year-olds are likewise considerable at the different evaluations (Tos et al. 1978b, Fiellau-Nikolajsen & Lous 1978).

(4) The percentage of ears with a flat curve and secretory otitis is very small during the first 6 months which is concordant with the secretory pathogenesis of the disease (Tos 1976). It takes some time before a chronically reduced function of the tube manifesting itself as either a type C or C₂ leads to such metaplastic changes of the middle ear mucosa that the increased production of mucus and exudate cause secretion to accumulate in the middle ear. At the ages of 9 and 12 months there is a considerable increase in the number of ears with a flat curve since some of those who earlier had a chronic tubal occlusion manifesting itself as type C₂ and C now have a type B tympanogram. Tympanometrically there is thus a gradual change from type C₂ to B i.e. from chronic tubal dysfunction to manifest secretory otitis. This gradual transition may also be demonstrated by quantitative histology in a child with chronically reduced tubal occlusion manifesting itself as a type C₂ we found the same qualitative changes (Tos 1979) as in the incipient stage of secretory otitis (Tos & Bak-Pedersen 1976) and in manifest secretory otitis with mucous secretion (Tos & Bak-Pedersen, 1973, 1975) but quantitatively these changes are considerably less pronounced in chronic tubal occlusion than in secretory otitis.

(5) There were no significant sex differences regarding the incidence of secretory otitis at the age of 1 or 2 years. Among school children Brooks (1977) found more boys than girls with effusion and Davison (1966) found twice as many boys

ZUSAMMENFASSUNG

150 gesunde Kinder wurden während des ersten Lebensjahres regelmäßig mit Tympanometrie untersucht. Bei der Geburt wurde bei beinahe allen Kindern normaler Mittelohrdruck gefunden. Im Alter von 11 Monaten hatten 62% der Ohren einen Druck von 0 bis -99 mmH₂O, 37% von -100 bis -350 und 1% flache Kurve. Im Alter von 9 Monaten wurden die Tympanometrieverhältnisse noch verschlechtert und im Alter von 11 Monaten hatten nur 40% der Ohren einen Druck von 0 bis -99 mmH₂O, 28% von -100 bis -199, 19% von -200 bis -350 mmH₂O und 13% hatten flache Kurve, deutend auf eine sekretorische Otitis. Beim Alter von einem Jahr waren die Tympanometrieverhältnisse die schlechtesten von allen bisher untersuchten Jahrgängen. Die überwiegende Ursache der verschlechterten Ventilation des Mittelohrs war Catarrh, dessen Häufigkeit im Alter von 11 bis 12 Monaten zugenommen hat.

REFERENCES

- Bennett, M. 1975 Acoustic impedance bridge measurements with the neonate. *Br J Audiol* 9: 117.
- Brooks, D. M. 1977 Mass screening with acoustic impedance. In *Proceedings of the Third International Symposium on Impedance Audiometry* (ed. J. Jerger & J. Northern). American Massachusetts.
- Davison, F. W. 1966 Prevention of recurrent otitis media in children. *Ann Otol Rhi & Laryngol* 75: 735.
- Fjellau-Nikolajsen, M., Lous, J., Vang, Pedersen, S. & Schousboe, H. H. 1977 Tympanometry in 3-year-old children (I). *Scand Audiol* 6: 14.
- Fjellau-Nikolajsen, F. & Lous, J. 1979 Tympanometry in 3-year-old children (II). *Arch Otolaryngol* (in press).
- Kerth, R. W. 1973 Impedance audiometry with neonates. *Arch Otolaryngol* 97: 465.
- Poulsen, G. & Tos, M. 1978. Screening tympanometry in newborn infants and during the first six months of life. *Scand Audiol* 7: 159.
- Renvall, U., Lidén, G., Jungert, S. & Nilsson, E. 1971 Impedance audiometry in the detection of secretory otitis media. *Scand Audiol* 4: 119.
- Tos, M. 1976 Pathologie und Pathogenese der chronischen sekretorischen Otitis im Kindesalter. *HNO* 4: 37.
- Tos, M. 1979 Histopathology of the middle ear mucosa in tubal occlusion in man. In *Proceedings Symposium on Physiology and Pathology of Eustachian Tube and Middle Ear*. Freiburg 1977. In press.
- Tos, M. & Bak, Pedersen, K. 1973 Density of mucous glands in a biopsy material of chronic secretory otitis media. *Acta Otolaryngol* (Stockh) 75: 55.
- Tos, M. & Bak, Pedersen, K. 1975 Density of goblet cells in chronic secretory otitis media. Findings in biopsy material. *Laryngoscope* 85: 377.
- Tos, M. & Bak, Pedersen, K. 1976. Secretory otitis. Histopathology and goblet cell density in the Eustachian tube and middle ear in children. *J Or Laryngol* 90: 475.
- Tos, M. & Bonding, P. 1977 Middle-ear pressure during and after prolonged nasotracheal and nasogastric intubation. *Acta Otolaryngol* (Stockh) 83: 353.
- Tos, M., Poulsen, G. & Borch, J. 1978a. Tympanometry in year-old children. *ORL* 40: 77.
- 1978b. Tympanometry in 2 year-old children. Change of tympanograms at the reevaluation. *ORL* 40: 206.
- 1979. Etiological factors in secretory otitis. *Acta Otolaryngol* In press.

M. To M.D.
ENT University Clinic
Gentofte Hospital
Copenhagen
Denmark

THE ROLE OF THE PARS FLACCIDA IN THE MECHANICS OF THE MIDDLE EAR

L. E. Stenfors B. Salén and E. Winblad

*From the Departments of Otorhinolaryngology and Pathology
University of Umeå, Umeå, Sweden*

(Received March 5 1979)

Abstract. The role played by the pars flaccida in the functioning of the middle ear is not altogether clear. The aim of our research was to study the movements of pars flaccida in altering the air volume in the middle ear. By using a sound placed either in the tympanic bulla or in the Eustachian tube in the rat, the middle ear can be used freely as a resonator. Its exact volumes of air. Pars flaccida reacted promptly to the changes, while pars tensa remained immobile. A large air volume caused perforation of the pars flaccida. It seems that pars flaccida functions not so much in maintaining constant middle ear pressure when certain limits, by changing its position

rigid pars tensa. The pars flaccida, often called the membrana Shrapnellii after its discoverer was considered not to have anything to do with sound transmission. It ought instead to function as a safety bellows preventing the pars tensa from moving under larger pressure or volume change in the middle ear for instance when sneezing, coughing, and also by low frequency noise.

In spite of Shrapnell's brilliant work regarding the pars flaccida, it fell almost into obscurity. This is all the more remarkable as most pathological ear conditions involve the pars flaccida in particular.

Instead greatest interest was concentrated on the eardrum a sound transmitting part, that is the pars tensa. A few reports did appear concerning the pars flaccida but these were rather contradictory. Kessel (1892) stated that the pars flaccida was merely a part of the auditory meatus skin which extended over the incisura Rivini. Marx (1935) confirmed this viewpoint as he saw connective tissue filaments from the pars flaccida pass diffusely into the auditory meatus skin's subcutis. He stated further that the upper part of the pars flaccida is extremely difficult to visualize by otoscopic examination. Öltman (1940) stated that lamina propria was entirely absent in the pars flaccida, which observation Hentzer (1969) completely refuted. Tonndorf & Khanna (1970) supported the suggestion of v. Békésy (1941) namely that the pars flaccida only plays a passive role in sound transmission.

After Gabriello Fallopio (1561) described in some detail the structure of the middle ear and the membrana tympani there was a lag of more than 250 years before the eardrum's nature was again investigated. In 1832 an Englishman Henry Jones Shrapnell published his article "On the form and structure of the membrana tympani". He stated that three-quarters of the eardrum's stroma consisted of a relatively inelastic connective tissue plate attached to the hammer-handle and inserted in the sulcus tympanicus. This part he termed the pars tensa and considered that it served the purpose of sound transmission. The remaining quarter of the eardrum situated in between the hammer folds and the incisura Rivini, just where the sulcus tympanicus is absent, he termed the pars flaccida as a consequence of this membrane part having a completely different structure from the pars tensa. It was limp and upon blowing/sucking air through the Eustachian tube it could be made to bubble out or in in contrast to the

ZUSAMMENFASSUNG

150 gesunde Kinder wurden während des ersten Lebensjahres regelmäßig mit Tympanometrie untersucht. Bei der Geburt wurde bei beinahe allen Kindern normaler Mittelohrdruck gefunden. Im Alter von 6 Monaten hatten 62% der Ohren einen Druck von 0 bis -99 mmH₂O, 37% von -100 bis -350 und 1% flache Kurve. Im Alter von 9 Monaten wurden die Tympanometrieverhältnisse noch verschlechtert und im Alter von 12 Monaten hatten nur 40% der Ohren einen Druck von 0 bis -99 mmH₂O, 48% von -100 bis -199, 19% von -200 bis -350 mmH₂O und 13% hatten flache Kurve, deutend auf eine sekretorische Otitis. Beim Alter von einem Jahr waren die Tympanometrieverhältnisse die schlechtesten von allen bisher untersuchten Jahrgängen. Die überwiegende Ursache der verschlechterten Ventilation des Mittelohrs war Catarrhalla, dessen Häufigkeit im Alter von 6 bis 12 Monaten zugenommen hat.

REFERENCES

- Bennett M 1975 Acoustic impedance bridge measurements with the neonate. *Br J Audiol* 9: 117.
 Brooks D M 1977 Mass screening with acoustic impedance. In *Proceedings of the Third International Symposium on Impedance Audiometry* (ed J Jerger & J Northern). American Massachusetts.
 Davison F W 1966 Prevention of recurrent otitis media in children. *Ann Otol Rhinol Laryngol* 75: 735.
 Fellau-Nikolaussen M, Lous J, Vang Pedersen S & Schousboe H H 1977 Tympanometry in 3-year-old children (I). *Scand Audiol* 6: 14.
 Fellau-Nikolaussen F & Lous J 1979 Tympanometry in 3-year-old children (II). *Arch Otolaryngol* (in press).
 Keith R W 1973 Impedance audiometry with neonates. *Arch Otolaryngol* 97: 463.

- Poulsen G & Tos M 1978 Screening tympanometry newborn infants and during the first six months life. *Scand Audiol* 7: 159.
 Renvall U, Liden G, Jungert S & Nilsson E 1978 Impedance audiometry in the detection of secretory otitis media. *Scand Audiol* 4: 119.
 Tos M 1976 Pathologie und Pathogenese der chronischen sekretorischen Otitis im Kindesalter. *HNO* 37.
 Tos M 1979 Histopathology of the middle ear mucosa in tubal occlusion in man. In *Proceedings Symposium on Physiology and Pathology of the Eustachian Tube, Middle Ear*. Freiburg 1977. In press.
 Tos M & Bak Pedersen K 1973 Density of mucous glands in a biopsy material of chronic secretory otitis media. *Acta Otolaryngol* (Stockh) 75: 55.
 Tos M & Bak Pedersen K 1975 Density of goblet cells in chronic secretory otitis media. Findings in biopsy material. *Laryngoscope* 85: 377.
 Tos M & Bak Pedersen K 1976 Secretory otitis. Histopathology and goblet cell density in the eustachian tube and middle ear in children. *J Laryngol* 90: 475.
 Tos M & Bonding P 1977 Middle-ear pressure before and after prolonged nasotracheal and nasogastric intubation. *Acta Otolaryngol* (Stockh) 83: 353.
 Tos M, Poulsen G & Borch J 1978a Tympanometry in year-old children. *ORL* 40: 77.
 — 1978b Tympanometry in year-old children. Characteristics of tympanograms at the reevaluation. *ORL* 40: 20.
 — 1979 Etiological factors in secretory otitis. *Otolaryngol*. In press.

M To M.D.
 ENT University Clinic
 Gentofte Hospital
 Copenhagen
 Denmark

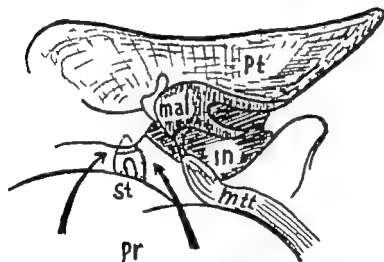

Fig 2 Photograph taken through the operating microscope and schematic drawing showing normal right middle ear of the rat. Arrows indicate the passages from the middle ear to the atticus (atticus tympanicus).

ant. et post.) Stapes (*st*) malleus tensor tympani (*mtt*) promontorium (*pr*) incus (*in*) malleus (*mal*) pars tensa (*pt*) 10

auditory meatus. The pars flaccida is pearly in colour, thick and opaque and extremely elastic and allows thus the processus brevis to follow the movements of the pars tensa. The latter, by contrast, is thin and transparent

with a typical fibrous structure (Kirikae 1960).

Anatomically there is great similarity between the rat and human middle ear. The tubal opening in the middle ear lies considerably

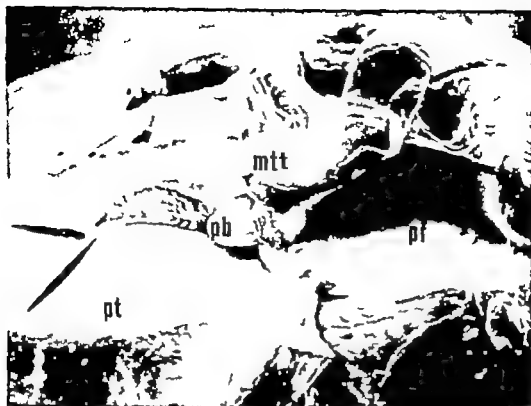

Fig. 1 Scanning electron micrograph (SEM) of a normal right tympanic membrane of rat viewed from the middle ear. Pars flaccida (pf) to the right is bordered by incisura tympanica Rivini (ir), processus brevis (pb) and malleus (m).

situated lateral to collum mallei (cm). Musculus tensor tympani (mtt). In pars tensa (pt) going from the umbo are seen two fissures caused by the critical-point drying in the preparation procedure for SEM $\times 4$.

but that this eardrum part's morphological structure is an absolute necessity to facilitate the required mobility in the pars tensa and the handle.

Lim (1968a, b, 1970) was the first to show that there was no elastin to be found in the pars tensa—only collagen—while the pars flaccida was rich in elastic filaments. He states further that the pars flaccida is thicker and more porous than the pars tensa. Furthermore the pars flaccida does not have so regularly orientated connective tissue architecture.

As Cornelius (1825) v. Tröltsch (1860) and Proctor (1964, 1971) have shown, the atticus or epitympanum forms an almost completely separate sac from the rest of the middle ear—a situation brought about by the auditory bone chain and the mucosal folds together with ligaments and muscles. The only permanent passages between the atticus and the mesotympanum are, as is known, the two canals

coursing in front of and behind the stapes, viz. the isthmus tympanicus anterior and posterior.

With the intention of reproducing Sharpnell's observations concerning the structure of the pars flaccida and its physiological function, we initiated a study of the pars flaccida, using induced volume changes in the middle ear.

MATERIAL AND METHOD

We chose the rat as experimental animal as it has a large pars flaccida which is relatively easy to observe. The pars flaccida occupies $1/4-1/3$ of the eardrum's area and lies distinct between the prominent processus brevis on the hammer and the incisura tympanica Rivini which is orientated dorsally in a wedge shape (Fig. 1). The pars flaccida continues without any sharp demarcation into the skin of the

RESULTS

With the sound lying either in the bulla tympanica or in the tuba auditiva the position of the enclosed middle ear volume could be altered. An inward displacement of the micro-liter syringe piston equivalent to a value of 2.5 μ l produced maximum bulging of the pars flaccida, while it retracted maximally when 2.5 μ l was aspirated (Fig. 4). This effect could be observed in the microscope and documented by photomicrography and cinephotomicrography. The extreme positions could be maintained as long as the air in the middle ear system did not escape. If the animal swallowed, however, the pars flaccida immediately returned to the normal position. With these positional changes of the pars flaccida, the pars tensa remained virtually immobile.

When the volume increase in the microliter syringe exceeded +3.5 μ l the pars tensa began to bulge outwards in both the rear quadrants at the same time as the eardrum could perforate. Such a perforation was always local and led to the pars flaccida and was always point-like, as if a needle had been stuck into an inflated balloon, i.e. it was never ragged or fringed as is the case with a traumatic pars tensa perforation.

DISCUSSION

It can be assumed that temporary pressure variations occur in the middle ear, e.g. when coughing, sneezing, hawking, sniffing, etc. The rat's middle ear is constructed in such a way (see material) that a stream of air via the tuba auditiva passes along the bulla tympanica's rear wall through the isthmus tympanicus anteriorly and posteriorly into the attic. The forepart of the mesotympanum is incompletely demarcated against the rear by the keel-shaped handle and the mass of the tensor tympani muscle. It may be assumed that the pars flaccida functions as a safety valve, a defence mechanism that reacts instantly to pressure variations in the middle ear. A rapid pressure change in the middle

ear instantly alters the position of the pars flaccida. Otherwise a pressure increase in the middle ear could be thought to cause lateral displacement of the pars tensa part of the eardrum with the hammer-handle and this could damage the oval window and inner ear. The tensor tympani muscle presumably counteracts such a lateral displacement to some degree. The weakness of the pars flaccida and its way of perforating is reminiscent of the various pathological processes which quite often affect just the pars flaccida and the epitympanum.

In man the pars flaccida is relatively smaller than the corresponding eardrum part in the rat. It would be surprising if the membrana Shrapnellii in man were to completely lack any functional importance and it can be assumed that the human pars flaccida also plays a part in balancing the middle ear pressure.

CONCLUSION

Our studies on the rat's middle ear indicate that the function of pars flaccida is to maintain a constant middle ear pressure within certain limits. An alteration in the middle ear pressure can cause an instant change in the total middle ear air volume through a change in the position of the elastic accommodating pars flaccida.

We hope that further animal studies will make it possible to establish whether pars flaccida's function can have some connection with the origin of retraction pockets and cholesteatoma in the atticus.

ACKNOWLEDGEMENT

This work was supported by grants from the Medical Faculty, University of Umeå, and the Malmberg Fund, Umeå.

ZUSAMMENFASSUNG

Die Rolle der Pars flaccida in der Funktion des Mittelohrs ist wenig bekannt. Ziel dieser Untersuchung war zu sehen wie sich die Pars flaccida verhält, wenn das Gesamtvolumen des Mittelohrs variiert wurde. Man sonduerte entweder die Bulla tympanica oder Tuba auditiva

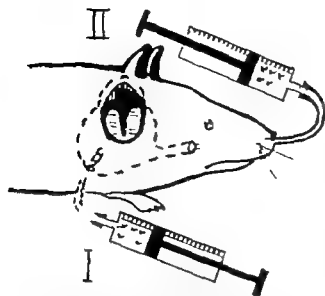

Fig. 3 Schematic drawing showing the experimental design. Group I (70 rat ears). Air injection from a micro-litre syringe through a plastic tube into the bulla tympani. Group II (20 rat ears). Air injection into the tuba auditiva Eustachii.

more infratympanally in the rat than in man and the entrance to the tympanic cavity is sharply demarcated medially. The tensor tympani muscle issues from a bony projection on the neck of the hammer, crosses over the promontorium and lower down in front of and

medial to the tympanic opening of the tuba auditiva. The hammer handle is keel-shaped and the frontal part of the mesotympanum thus incompletely cut off by the hammer handle and the belly of the tensor tympani muscle (Fig. 2).

The experimental design is shown in Fig. 3. Two groups of 20 rats (Sprague Dawley, weighing approx. 450 g) were studied. Intraperitoneal Ketalar® narcosis was used (18 mg/kg bodyweight). In the first group of 20 rats the bulla tympanica was laid bare and the auditory meatus transected immediately outside the temporal bone, thus visualizing the drum. The bulla was opened using a drill, and a catheter connected to a micro-litre syringe was fitted into it.

In the second group of 20 rats the auditory meatus was transected close to the antrum tympanicum. In these animals the sond was placed in the tuba auditiva. In order to reach this site the lower jaw had to be resected and the soft palate split. The sond in the eustachian tube was connected to a micro-litre syringe and the movements of the pars flaccida were visualized through microscope.



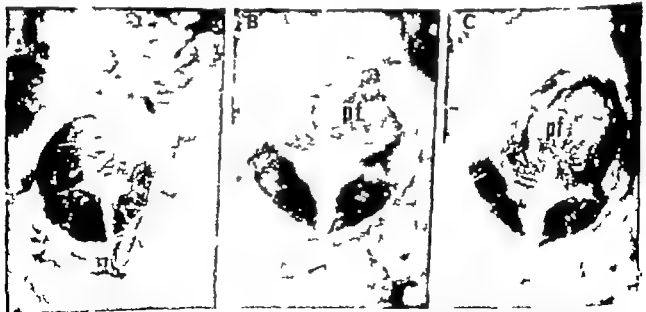

Fig. 4 Photograph of the right tympanic membrane of the rat from the external auditory meatus through the operating microscope $\times 10$. (A) Pars flaccida (pf) in normal position. (B) After air insufflation in the middle ear. Note

the extremely protruded pars flaccida (pf). (C) After aspiration, pars flaccida retract and the middle ear bone structures can be seen indistinctly behind.

SYNAPTIC STRUCTURES IN THE TYPE II HAIR CELL IN THE VESTIBULAR SYSTEM OF THE GUINEA PIG

A Free e fracture and TEM Study

D Bagger Sjöbäck and R. L. Gulley^a

From the ^aDepartment of Otolaryngology, Karolinska Hospital and King Gustaf Research Institute, Stockholm, Sweden and ^bDepartment of Anatomy, The University of Texas Health Science Center at San Antonio, San Antonio, Texas, USA

(Received February 3 1979)

Abstract. The synaptic contacts of the type II hair cell in the vestibular system of the guinea pig was described in electron-sectioned and freeze-fractured specimens. Synaptic bodies were present at the apposition with both large and small afferent terminals. About 20% of the synaptic bodies observed consisted of complexes of two or more adjacent synaptic discs. In freeze-fracture replicas, the cytoplasmic leaflet of the hair cell plasmalemma beneath the synaptic body had a bar-shaped aggregate of large particles. The size and shape of the particle aggregate was the same as that of the synaptic body. Small plasmalemmal deformations, interpreted as sites of synaptic vesicle exocytosis, were found immediately adjacent to the particle aggregate. On the postsynaptic membrane, an aggregate of intramembrane particles was present at the synaptic junction. The type II hair cell had no gap junction or close membrane appositions between it and the adjacent afferent fiber. Efferent boutons ending on the type II hair cell had no intramembrane particle specialization on the postsynaptic membrane, however these efferent boutons ending on large and small afferent fibers had an aggregate of medium-sized particles on the external leaflet of the postsynaptic membrane beneath the postsynaptic active zones.

In electron microscopic studies two types of receptor cells are present in the epithelia of the vestibular end organs (Wersäll 1956). A flask-shaped type I hair cell is seen only in higher vertebrates while a cylindrically shaped type II hair cell is found in all vertebrates. The two cells are not uniformly distributed in the sensory epithelia. Type II hair cells are more abundant in the periphery than type I hair cells which predominate in the central region of the epithelium. Nerve fibers of different sizes innervate different parts of the sensory epithelium. The central parts of the

crista ampullaris and otolith organs receive thick fibers while thin fibers in general terminate in the periphery of the epithelia. As one might predict from these differences in the innervation of the two regions the two hair cells have a different innervation. The thick nerve fibers form a calyx around the type I hair cells while the type II cells are contacted by small nerve terminals emanating chiefly from the thin fibers. Two patterns of spontaneous activity have been identified in vestibular nerve fibers. Fibers from central portions of the sensory epithelia have irregular firing patterns whereas fibers from the peripheral portions of the epithelia have regular firing patterns (Fernández et al. 1971, Goldberg & Fernández, 1972). The irregularly firing units may correspond to the thick fibers innervating the type I hair cell which predominate in the central portion of the epithelium, whereas the regularly firing units may correspond to thin fibers innervating the type II hair cells which predominate in the periphery of the epithelium (Walsh et al. 1977). These physiological differences may be related to differences in the synaptic contacts between the two types of hair cells and their afferent fibers (Wersäll 1956, Spoendlin 1966, Hamilton 1968, Wersäll & Bagger Sjöbäck, 1974, Gulley & Bagger Sjöbäck 1979). The synapse between the type I hair cell and dendritic calyx has very few typical chemical synaptic junctions (Gulley & Bagger Sjöbäck 1979). While gap junctions

der Ratte und konnte eine bestimmte Luftmenge in das Mittelohr einführen oder aus ihm absaugen. Die Pars flaccida reagierte mit einer maximalen Ausbuchtung bzw. Einziehung während die Pars tensa sich nicht bewegte. Wurde eine größere Luftmenge eingeführt, konnte das Trommelfell reißen und dann in der Pars flaccida. Unsere Auffassung ist, daß die Pars flaccida zur Aufgabe hat innerhalb gewisser Grenzen einen konstanten Druck im Mittelohr aufrechtzuerhalten und zwar durch Änderung ihrer Lage.

REFERENCES

- von Békésy G 1941 Über die Messung der Schwingungsamplitude der Gehörknöchelchen mittels einer kapazitiven Sonde *Akust.Zsch* 6: 1
- Cornelius F 1825 Quote from Adam Politzer 1907 *Geschichte der Ohrenheilkunde* 365 Stuttgart Verlag von Ferdinand Enke
- Fallopia G 1561 *Observationes Anatomicae*: Quote from Wever E G Lawrence M 1934 *Physiological Acoustics* p 5 University Press at Princeton New Jersey
- Hentzer E 1969 Ultrastructure of the human tympanic membrane *Acta Otolaryngol* (Stockh) 68: 376
- Kessel Y 1897 Die Histologie der Ohrmuschel des menschlichen Gehörgangs, Trommelfells und Mittelohres. In *Handbuch der Ohrenheilkunde* Bd 1 von H. Schwarze Vogel Leipzig
- Kimikae J 1960 *The Structure and Function of the Middle Ear* p 41 University of Tokyo Press Tokyo
- Lim D 1968a Tympanic membrane I Pars tensa *Acta Otolaryngol* (Stockh) 66: 181
- 1968b Tympanic membrane II Pars flaccida *Acta Otolaryngol* (Stockh) 66: 575
- Lim D 1970 Human tympanic membrane. An ultrastructural observation *Acta Otolaryngol* (Stockh) 70: 176
- Marx H 1935 Über den Bau der schrapnellischen Membran Beitr z pract und theoret Hals Nasen Ohren heilk 31: 431
- Ottman H 1940 Über den Bau der schrapnellischen Membran und ihre Beziehungen zum Bau der Mittelohröhre *Arch Ohren Kehlkopfheilk* 147: 325
- Proctor B 1964 The development of the middle ear spaces and their surgical significance *J Laryngol* 74: 631
- Proctor B 1971 Arthro-aditus block and the tympanic diaphragm *Ann Otol* 80: 371
- Schrapnell H J 1832 On the form and structure of the membrana tympani *London Med Gazette* 10: 120
- Toussard J & Khanna, B M 1970 The role of the tympanic membrane in middle ear transmission *Am Otol* 69: 743
- D. Lars Eric Stenfors
Department of Otorhinolaryngology
University of Umeå
S-901 87 Umeå
Sweden

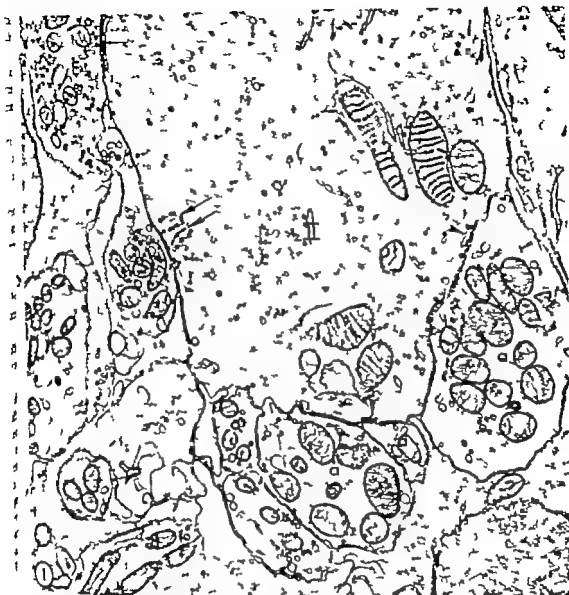

Fig. 1. Thin section through the base of type II hair cell (H) in the crista ampullaris. Five afferent dendrites (D) and one efferent bouton (E) terminate on the hair cell. At the apposition of one of the afferent dendrites, two synaptic bodies (arrow) are present. At the apposition of the efferent bouton and hair cell, cristae of smooth

endoplasmic reticulum (small arrow) lies under the hair cell plasmalemma. Similar cristae are seen at other locations along the plasmalemma (arrowheads). This bouton is illustrated at higher magnification in Fig. 8. 16720

Type II hair cells are usually located adjacent to type I hair cells; two or more type II hair cells are seldom adjacent to each other in a given section. In contrast to the type I hair cell which is contacted by a single afferent terminal, the type II hair cell is contacted by multiple

afferent terminals and also by efferent boutons (Fig. 1). Most synaptic contacts between the type II hair cell and afferent terminals occur at or near the base of the hair cell. Occasionally the contour of the cell is very irregular with deep infoldings of the cell membrane

are not present between these two cells other ephaptic interactions are possible at regions of close membrane apposition (Spoendlin 1966; Hamilton 1968; Gulley & Bagger-Sjöback 1979). In contrast the type II hair cell and its afferent dendrites have only chemical synaptic junctions (Wersäll 1956; Spoendlin 1966; Wersäll and Bagger-Sjöback 1974).

The current study uses freeze-fractured and thin sectioned material to describe the contacts between the type II hair cell and its afferent dendrites to elucidate further the differences between the synaptic junctions of the type I and type II hair cells.

METHODS AND MATERIALS

Fourteen adult NIH strain guinea pigs were sacrificed by intracardiac perfusion with a solution of 0.2 M sodium cacodylate, 20 mM calcium chloride and 1% sodium nitrite followed by 3% glutaraldehyde, 2% paraformaldehyde, 0.1 M sodium cacodylate and 20 mM calcium chloride at 37°C. Immediately following perfusion the maculae of the saccule and utricle and the cristae ampullaris of the semicircular canals from both sides were removed and placed in the aldehyde solution at room temperature.

The maculae and cristae from 12 animals were prepared for study with the freeze fracture technique. After 2 hours in the fixative the tissue from these animals was washed briefly in 0.2 M sodium cacodylate with 20 mM calcium chloride and placed in 20% glycerol in 0.1 M sodium cacodylate for 2 hours. The tissue was frozen on golden discs in liquefied monochlorodifluoromethane (Freon 22) and was fractured and replicated at -119°C on a Balzers 301 apparatus with two electron beam guns and a quartz crystal monitor for standardizing the thickness of the replica. The replicas cleaned successively in cold methanol, Clorox and distilled water were mounted on Formvar and carbon-coated grids and examined in a Siemens Elmiskop 101 electron microscope.

Two animals were prepared for thin-section studies. After 12 hours in fixative the tissue was washed briefly in 0.2 M sodium cacodylate with 20 mM calcium chloride and postfixed in 1.5% potassium ferrocyanide, 1% osmium tetroxide in 0.05 M sodium cacodylate at 4°C. The tissue was dehydrated in a graded series of methanol and embedded in Spur resin mixture. Thin sections were cut and examined in a Siemens Elmiskop 101 electron microscope.

Identification of hair cells and nerve endings was accomplished by correlating structures seen in freeze fracture replicas with thin-sectioned material. The synaptic contacts of type II hair cells were more difficult to identify than similar features in type I hair cells. However, each of the specific features of the hair cell and dendritic plasmalemma were identified in examples in which the identification of the cell to which the structure belonged was unequivocal.

To quantitate the distribution of afferent dendrites on the type II hair cell, additional thin sections from four different cristae ampullares were cut perpendicular to the apical-basal axis of the epithelium and mounted on Formvar and carbon-coated slot grids. Each hair cell in a single section was photographed at 3000× initial magnification. Adjacent sections were not photographed. When sections from the same specimen block were used, the sections were separated by at least 30 µm. Profiles of 72 different type II hair cells were studied. The sections used were taken from both central and peripheral portions of the epithelium. No differences were seen in the innervation of the type II hair cells in the different regions of the epithelium.

RESULTS

Type II hair cells are principally found in the periphery of cristae ampullares and other organs. These hair cells are cylindrical or somewhat longer than the more central located flask-shaped type I hair cell. Type



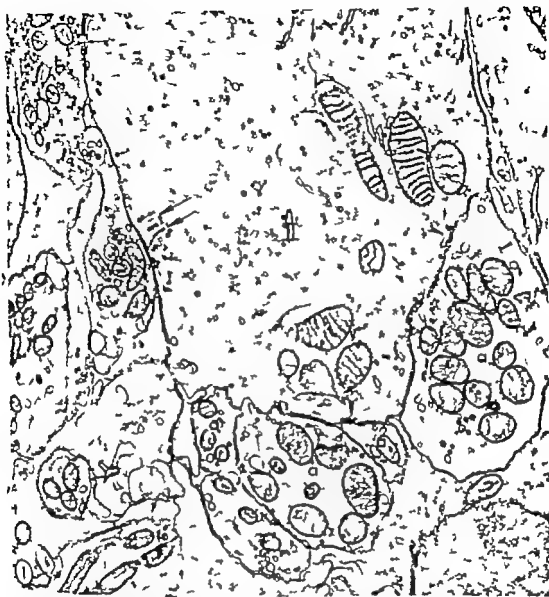

Fig. 1. This section through the base of a type II hair cell (C) is the crista ampullaris. Five afferent dendrites (D) and one efferent bouton (E) terminate on the hair cell. At the apposition of one of the afferent dendrites, two synaptic bodies (arrows) are present. At the apposition of the afferent bouton and hair cell, a cistern of smooth

endoplasmic reticulum (small arrow) lies under the hair cell plasmalemma. Sarcular cisterns are seen at other locations along the plasmalemma (arrow heads). This bouton is illustrated at higher magnification in Fig. 2.

16720

Type II hair cells are usually located adjacent to type I hair cells; two or more type II hair cells are seldom adjacent to each other in a given section. In contrast to the type I hair cell which is contacted by a single afferent terminal, the type II hair cell is contacted by multiple

afferent terminals and also by efferent boutons (Fig. 1). Most synaptic contacts between the type II hair cell and afferent terminals occur at or near the base of the hair cell. Occasionally the contour of the cell is very irregular with deep infoldings of the cell membrane

are not present between these two cells other ephaptic interactions are possible at regions of close membrane apposition (Spoendlin 1966 Hamilton 1968 Gulley & Bagger Sjöbäck 1979). In contrast the type II hair cell and its afferent dendrites have only chemical synaptic junctions (Wersäll 1956 Spoendlin 1966 Wersäll and Bagger Sjöbäck 1974).

The current study uses freeze-fractured and thin sectioned material to describe the contacts between the type II hair cell and its afferent dendrites to elucidate further the differences between the synaptic junctions of the type I and type II hair cells.

METHODS AND MATERIALS

Fourteen adult NIH strain guinea pigs were sacrificed by intracardiac perfusion with a solution of 0.2 M sodium cacodylate 20 mM calcium chloride and 1% sodium nitrite followed by 3% glutaraldehyde 2% paraformaldehyde 0.1 M sodium cacodylate and 20 mM calcium chloride at 37°C. Immediately following perfusion the maculae of the saccule and utricle and the cristae ampullaris of the semicircular canals from both sides were removed and placed in the aldehyde solution at room temperature.

The maculae and cristae from 12 animals were prepared for study with the freeze fracture technique. After 2 hours in the fixative the tissue from these animals was washed briefly in 0.2 M sodium cacodylate with 20 mM calcium chloride and placed in 20% glycerol in 0.1 M sodium cacodylate for 2 hours. The tissue was frozen on golden discs in liquefied monochlorodifluoromethane (Freon 22) and was fractured and replicated at -119°C on a Balzers 301 apparatus with two electron beam guns and a quartz crystal monitor for standardizing the thickness of the replica. The replicas cleaned successively in cold methanol, Clorox and distilled water were mounted on Formvar and carbon-coated grids and examined in a Siemens Elmiskop 101 electron microscope.

Two animals were prepared for thin-section studies. After 12 hours in fixative the tissue was washed briefly in 0.2 M sodium cacodylate with 20 mM calcium chloride and postfixated in 1.5% potassium ferrocyanide 1% osmium tetroxide in 0.05 M sodium cacodylate at 4°C. The tissue was dehydrated in a graded series of methanol and embedded in Spurr resin mixture. Thin sections were cut and examined in a Siemens Elmiskop 101 electron microscope.

Identification of hair cells and nerve endings was accomplished by correlating structures seen in freeze-fracture replicas with thin-sectioned material. The synaptic contacts of type II hair cells were more difficult to identify than similar features in type I hair cells. However, each of the specific features of the hair cell dendritic plasmalemma were identified in examples in which the identification of the cell to which the structure belonged was unequivocal.

To quantitate the distribution of afferent dendrites on the type II hair cell, additional thin sections from four different cristae ampullares were cut perpendicular to the apical-basal axis of the epithelium and mounted on Formvar and carbon-coated slot grids. Each hair cell in a single section was photographed at 3000× initial magnification. Adjacent sections were not photographed. When sections from the same specimen block were used, the sections were separated by at least 30 µm. Profiles of 72 different type II hair cells were studied. The sections used were taken from both central and peripheral portions of the epithelium. No differences were seen in the innervation of the type II hair cells in the different regions of the epithelium.

RESULTS

Type II hair cells are principally found in the periphery of cristae ampullares and otolith organs. These hair cells are cylindrical and somewhat longer than the more centrally located flask-shaped type I hair cell. Type

Afferent terminals are typically present at the ends of the thick processes formed by the invagination.

Two types of afferent processes contact type II hair cells. A majority of these processes originate from thin afferent fibers and terminate as small boutons on the hair cell. These terminals, containing mitochondria and numerous vesicles of varying sizes, are principally distributed along the base of the hair cell but are also present near the apex of the cell. Large afferent terminals, which are collaterals of the thick fibers that give rise to the calyces around the type I hair cell, are also present on the type II hair cell. These large terminals envelop part of the base and extend along the

side of the hair cell (Fig. 2). A single example was seen where the type II hair cell synapsed with the stem of the thick afferent fiber immediately before it formed a calyx with a type I hair cell.

Of the 77 profiles of type II hair cells used for quantitation, 46 of the profiles had only small afferent terminals. The number of small terminals on these cells ranged from one to nine with a mean of 4.0 ± 1.9 boutons/profile. The other 76 profiles of type II hair cells were innervated by a single large afferent terminal and from one to five small afferent terminals (7.6 ± 1.7 small afferent terminals/profile).

The synaptic junction of the hair cell with both types of afferent terminals is the same (cf. Figs. 1 and 7). The afferent terminal and hair cell are separated by a 25–30 nm extracellular space. At the synaptic junction, the hair cell is slightly indented by a shallow dome-shaped evagination of the afferent terminal (Figs. 3–5). The presynaptic membrane is lined by one or more modified presynaptic densities, the synaptic bodies. At most junctions only a single synaptic body is present, however at about 20% of both large and small afferent terminals two or more parallel synaptic bodies are present, separated by 60–70 nm (Fig. 4A). Infrequently a pair of synaptic bodies is arranged with one synaptic body perpendicular to the other (Fig. 4C). The synaptic body has a dense fibrillar disc measuring 650 nm in length, 60 nm in width and 300 nm in height, oriented perpendicularly to the plasmalemma (Fig. 3). While this disc is typically solid, infrequent examples are found where the disc has a hollow core surrounded by dense fibrillar material (Fig. 4B). The disc is supported by a base 40 nm in width, consisting of two triangular-shaped dense fibrillar pedicles adjacent to the underlying presynaptic membrane. The pedicles enmeshed in a fibrillar material are separated by 15–20 nm. The entire synaptic body is surrounded by a single file of round synaptic vesicles, measuring about 35 nm in diameter. Coated invaginations of the plasmalemma and coated cytoplasmic vesicles are

Fig. 1 Thin section through a synaptic body at the apposition of type II hair cell (H) and small afferent terminal (A). At the synaptic junction, the hair cell is slightly invaginated by a shallow dome-shaped protrusion of the afferent dendrite and the opposing plasmalemmae are separated by 25–30 nm wide extracellular spaces. The synaptic body consists of a pedicle made up of two fibrillar densities (small arrow) embedded in less dense fibrillar network and a synaptic disc (arrow) surrounded by synaptic vesicles. Thin fibrillar strands extend between the disc and the surrounding vesicles. A coated vesicle (terminal) present outside the active zone. The post-synaptic membrane is lined by prominent postsynaptic density (between arrow heads). 70 400

Fig. 4 (A–D) Thin sections through synaptic bodies on the type II hair cell illustrating the variation in the structure, morphology and orientation of the synaptic body. (A) A complex of three, adjacent parallel synaptic bodies spaced 30–50 nm apart. Each disc is surrounded by a shell of synaptic vesicles, with adjacent discs sharing a file of vesicles. The postsynaptic membrane is cut tangentially showing the postsynaptic density, however postsynaptic basal bodies (arrow heads) are seen. (B) Thin section through a synaptic disc. The plane of section presumably is above and approximately parallel to the junctional membrane. The core of the disc is hollow. (C) Two synaptic discs, separated by 30–50 nm, are arranged perpendicular to each other. A single file of synaptic vesicles at the apposing region of the discs is equidistant between the two discs. (D) A synaptic body is cut approximately perpendicularly along its long axis. The synaptic body sits atop a shallow dome-shaped evagination of the hair cell plasmalemma opposite a similarly shaped evagination of the afferent terminal. A portion of the pedicle and synaptic disc are present (arrow head). The postsynaptic density (between arrow) extends beyond the length of the synaptic body lining the cytoplasmic aspect of the evaginated dendritic plasmalemma. (A) 30 800 (B) 42 400 (C) 44 800 (D) 48 400

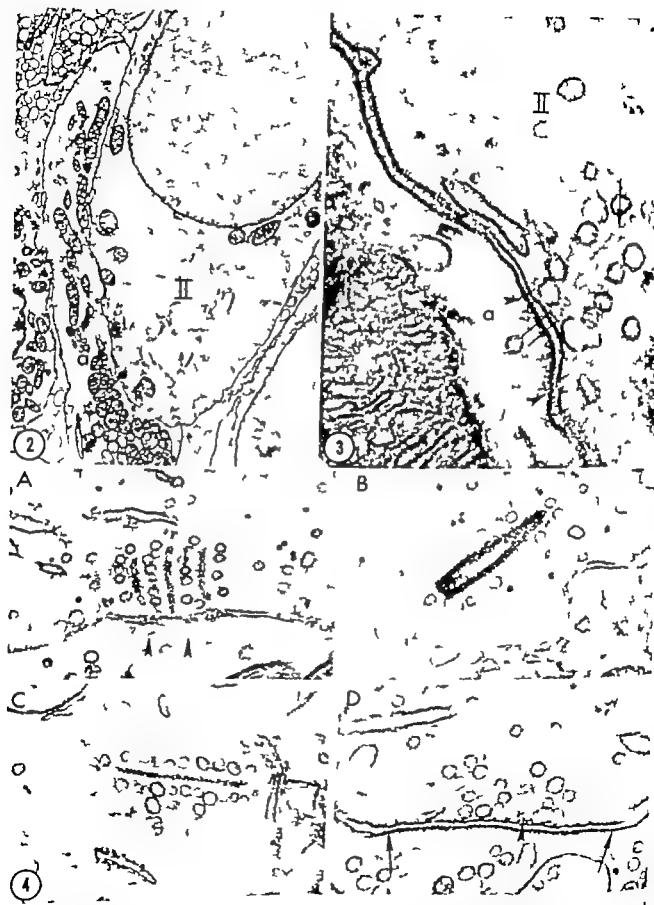

Fig. 2. Thin section through type II hair cell (II) in the crista ampullaris. A single large afferent terminal (A) surrounds the base and side of the cell. A complex of

two adjacent synaptic bodies is present at a junctional region along the apposition. These synaptic bodies are illustrated at higher magnification in Fig. 4 ($\times 4400$).

common in a distance of about 1–2 μm from the synaptic body (Fig. 3).

In freeze-fracture replicas the presynaptic membrane has a band of large intramembrane particles on the cytoplasmic leaflet, directly beneath the synaptic body (Fig. 6). The band measures 600–700 nm in length and 40 nm in width (Fig. 7) and consists of 2 to 4 more or less, distinct rows of particles. Small plasmalemma deformations, thought to be the site of synaptic vesicle exocytosis during neurotransmitter release (Pfeenunger et al. 1977; Heuser et al. 1974; Pfeenunger & Rovainen, 1974; Gulley 1978) are only found adjacent to the outer row of particles (Figs 6, 7). Large plasmalemmal deformations, probably sites of membrane endocytosis in coated vesicles (Heuser et al. 1974; Gulley et al. 1978) are frequently seen near the band of particles.

The postsynaptic membrane beneath the synaptic body is lined by a prominent postsynaptic density which extends the entire length of the dome-shaped dendritic evagination (Fig. 4D) and measures about 150 nm in width (Fig. 3). In freeze-fracture replicas the external leaflet of the postsynaptic membrane beneath the synaptic body has an oval aggregate of large intramembrane particles on the external membrane leaflet. While this aggregate has been identified in many fractures of evaginated afferent membrane apposed to the type II hair cell the critical fracture in which the presynaptic bar of particles or cross-fractured synaptic body is visible has not been seen. The interpretation of this aggregate as a specialization of the membrane beneath the presynaptic active zone must be tentative.

The non-junctional regions of the type II hair cells have a uniform distribution of small- and medium-sized particles on the cytoplasmic leaflet of the plasmalemma. On the external membrane leaflet only scattered intramembrane particles are present. In contrast to what is seen on the external leaflet of the type I hair cell (Gulley & Bagger-Sjöbläck 1979) no patches of large intramembrane particles are present on the external leaflet of the type II

hair cell. The plasmalemma of the type II hair cell has no gap junctions or other membrane specialization.

Efferent boutons also contact type II hair cells (Figs 1–8). These boutons are small and usually only one ending is found on a hair cell. The boutons have numerous round synaptic vesicles approximately 30 nm in diameter. These vesicles are tightly packed and clump around small tufts of dense material lining the presynaptic membrane (Fig. 10). The efferent bouton is separated from the hair cell by extracellular space about 25 to 30 nm in width. At many efferent to hair cell contacts cisternae of smooth endoplasmic reticulum lie beneath a portion of postsynaptic membrane separated from the membrane by 12 to 15 nm (Fig. 8). The lumen of this cisterna is always patent. Similar cisternae are present along regions of the hair cell apposed to afferent dendrites or supporting cells. In freeze fracture replicas the active zone of the efferent bouton has numerous large intramembrane particles distributed randomly (Fig. 17). Numerous small plasmalemmal deformations are confined to the active zone (Fig. 12). In freeze fracture replicas no specialization of the hair cell membrane is found opposite efferent terminals.

Below the hair cells interspersed among the supporting cells efferent boutons also synapse with the afferent dendrites (Fig. 9). These efferent boutons are similar to those on the hair cell (Figs 9–10). The postsynaptic membrane is lined by a thin postsynaptic density (Figs 9–10) however no cisterna of endoplasmic reticulum is present. In freeze fracture replicas a loose aggregate of medium-sized particles is present on the external leaflet of the afferent fiber beneath the active zone of the efferent bouton (Fig. 13).

DISCUSSION

This study emphasizes those differences between the type I and type II hair cell in addition to the number and size of afferent fibers

Fig. 5 A freeze fracture replica of a type II hair cell (II) and an afferent terminal (a). The fracture crosses the cytoplasm of the dendrite and exposes a small portion of its external leaflet before crossing to the cytoplasmic leaflet of the hair cell and passing across its cytoplasm. The fracture across the hair cytoplasm exposes a synaptic body (arrowhead) and associated synaptic vesicles adjacent to the fractured membrane leaflet. A thin band of large intramembrane particles (arrow) lies on the cytoplasmic membrane leaflet immediately beneath the cross-fractured synaptic body. Just outside the band of particles two small plasmalemmal deformations (small ar-

rows) are present. Large deformations (small arrowhead) are located away from the active zone. A cluster of smooth endoplasmic reticulum (asterisk) is apposed to the cytoplasmic leaflet of the hair cell membrane. No specific distribution of intramembrane particles is found on the region of the membrane apposed to this external leaflet. Freeze-fracture replica exposing the cytoplasmic leaflet of a type II hair cell. The fracture exposes a bar of large intramembrane particles (arrowhead) at the presynaptic active zone. Three small plasmalemmal deformations (arrows) are adjacent to the bar of particles. $\times 44,500$. Inset $\times 84,550$.

which innervate them. The type I hair cell is surrounded by a single afferent calyx. Despite the extensive area of this apposition, chemical synaptic junctions between the hair cell and calyx are exceedingly few (Spoendlin 1966; Møller, 1968; Wersäll & Bagger-Sjöbäck 1974; Gulley & Bagger-Sjöbäck 1979). In fact, this section profiles of 161 different type I hair cells with over 4700 μm of appositional

membrane, only six synaptic bodies were observed (Gulley & Bagger-Sjöbäck, 1979). It seems possible that only a single chemical synaptic junction might be present at this extensive apposition. The function of this chemical synaptic junction appears to be augmented or modified by numerous regions where the plasmalemma of the hair cell and calyx are closely apposed. These close appositions are not gap junctions (Hamilton 1968; Gulley & Bagger-Sjöbäck 1979); in fact the plasmalemmata within the close apposition are relatively unspecialized. However, on the external leaflet of the hair plasmalemma, large patches of intramembrane particles surround the regions of close membrane apposition giving the junction a polarity or a symmetry (Gulley & Bagger-Sjöbäck, 1979). In contrast, the type II hair cell has only chemical synaptic junctions with both small and large afferent terminals. At the apposition of 264 small afferent terminals with about 403 μm of appositional membrane, synaptic junctions consisting of single or multiple synaptic bodies were observed at 110 of the appositions. Of the 110 synaptic bodies, 22 were complexes of two or more synaptic bodies. Of the 26 large afferent terminals with over 88 μm of membrane apposed to the type II hair cell, 18 chemical synaptic junctions were seen. Four of these junctions were complexes of two parallel synaptic bodies. In as much as the large afferent terminals are probably collaterals of afferent fibers that give rise to the calyceal terminal surrounding the type I hair cell, the difference in the number of chemical synaptic junctions per μm of membrane apposed to the different terminals of the thick afferent fiber appears noteworthy. Gap junctions or regions of close membrane apposition are not present between the type II hair cell and its afferent innervation. The external membrane leaflet of the type II hair cell also lacks the patches of large particles present in the membrane of the type I hair cell. While both the type I and type II hair cell utilize chemical synaptic transmission, differences in the den-

Fig. 4. Thin section through an efferent bouton (E) and a II hair cell (H). A core of smooth endoplasmic reticulum is separated from the hair cell plasmalemma (H-L) by a thin space. The space between the outer cytoplasmic membrane and the plasmalemma does not contain dense material. The inner of the cytoplasm is patent. This apposition of efferent bouton and type II hair cell is seen at higher magnification in Fig. 1. 57 960.

Fig. 7. Thin section through a synapse of an efferent bouton (E) on a thin afferent fiber (A). The synapse is noted deep in the cytoplasm near the point where the fiber loses its myelin sheath. The postsynaptic density plasmalemma is lined by a thin, postsynaptic density. 32 380.

Fig. 8. Thin section through an apposition of an efferent bouton (E) and an afferent fiber (A). Small, round synaptic vesicles cluster around buds of dense material (arrow) which line the cytoplasmic aspect of the active zone plasmalemma. At the active zone, an oblique profile (small arrow) which is interpreted as a synaptic vesicle which has fused with the plasmalemma, is present. Outside the active zone, a coated plasmalemma invagination (arrow) is present. The postsynaptic membrane beneath the active zone is lined by the postsynaptic density. 77 280.

Fig. 9. Thin section through a thick afferent fiber (A) and an efferent bouton (E). One efferent bouton (E) is apposed to the branch-point of a small collateral off the thick fiber. The other efferent bouton (E₂) is located on the adjacent stem. 18 400.

Fig. 10. Freeze-fracture replica exposing the external membrane leaflet of an efferent bouton (E) at a synapse with an afferent dendrite (A). At the active zone, the external leaflet has numerous pits (small arrowheads) corresponding to the large intramembrane particles which presumably reacted with the cytoplasmic leaflet during freezing. Numerous small plasmalemmal deformations (small arrow) are confined to the active zone. 35 200.

Fig. 11. Freeze-fracture replica exposing the external membrane leaflet of an afferent dendrite (A) at a synapse with an efferent bouton (E). An aggregate of a densely-packed, small intramembrane particles (arrowheads) are found on the external leaflet of the postsynaptic plasmalemma. 41 400.



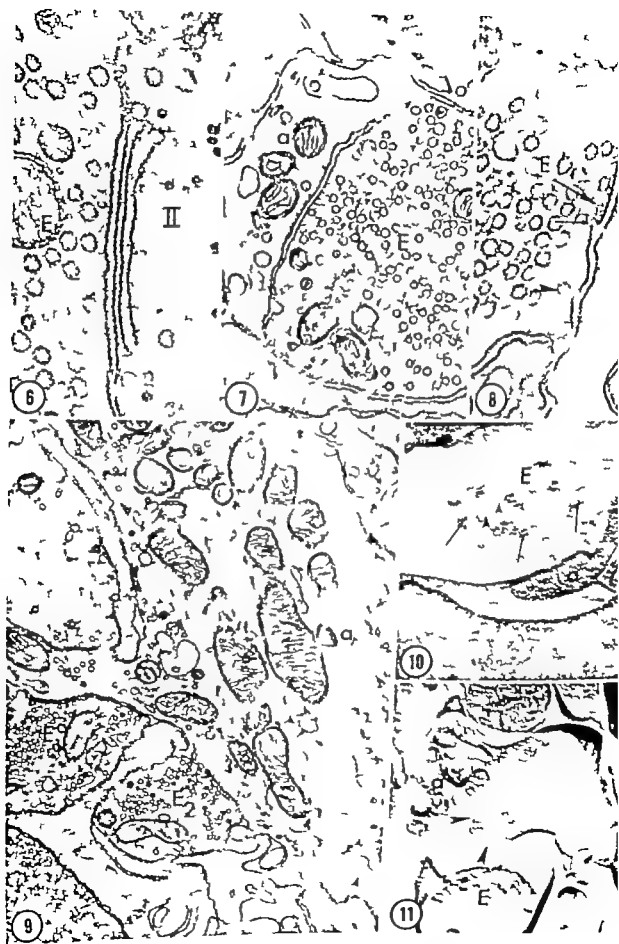

lisiert werden. Kleine Zellmembranproressionen weisen an Stelle der eingedruckten, exocytosen Zellmembranproressionen an. Sie kommen im Anschluß an das Partikelaggregat oder in der postsynaptischen Membran gibt es ein laterales Membranproression Partikelaggregat im Gebiet der Synapse. Kleine „gap junctions“ zwischen Haarzellen Type II und den afferenten Nerven beobachtet. Die afferenten Nervenschlüsse in der Verbindung mit den Haarzellen stehen, haben eine Sonderpartikel in der postsynaptischen Membran. Die afferenten Nervenschlüsse die die größeren oder kleineren Fasern verbinden, zeigen eine Anheftung von Partikeln auf der äußeren Membranteile in der postsynaptischen Membran. Entlang der aktiven Zone der postsynaptischen Membran.

REFERENCES

- Barnett, J. E. & Robertson, D. 1973. Ionic mechanism of the afferent olivocochlear inhibition studied by cochlear perfusion in the cat. *J. Physiol.* 247: 407-28.
- Fewster, C. Goldberg, J. H. & Aberd, W. K. 1972. Response to static tilt of peripheral neurons innervating otolith organs of the squirrel monkey. *J. Neurophysiol.* 35: 978-97.
- Gulley, J. M. & Fernández, C. 1971. Physiology of peripheral neurons innervating semicircular canals of the squirrel monkey. III. Variations among units their discharge properties. *J. Neurophysiol.* 34: 676-88.
- 1972. Vestibular mechanisms. *Ann. Rev. Physiol.* 37: 13-42.
- Gulley, R. L. & Reese, T. S. 1977. Freeze-fracture studies on the synapses in the organ of Corti. *J. Comp. Neurol.* 171: 517-44.
- Gulley, R. L. 1978. Changes in the presynaptic membrane of the synapses of the cochlear nucleus with different levels of acoustic stimulation. *Brain Res.* 146: 373-79.
- Gulley, R. L., Landis, D. M. D. & Reese, T. S. 1978. Internal organization of membranes at end bulbs of Held in the rostral anteroventral cochlear nucleus. *J. Comp. Neurol.* 180: 707-42.
- Gulley, R. & Bagger Sjöback, D. 1979. Freeze-fracture studies on the synapse of the type I hair cell and calyceal dendrites in the guinea pig vestibular system. *J. Neurocytol.* (in press).
- Hamilton, D. W. 1968. The calyceal synapse of type I vestibular hair cells. *J. Ultrastruct. Res.* 23: 96-114.
- Heuser, J. E., Reese, T. S. & Landis, D. M. D. 1974. Functional changes in frog neuromuscular junctions studied with freeze-fracture. *J. Neurocytol.* 3: 109-31.
- Pfenninger, K., Akert, K., Moor, H. & Sandri, C. 1972. The fine structure of freeze-fractured presynaptic membranes. *J. Neurocytol.* 1: 129-49.
- Pfeiffer, K. & Rovainen, C. M. 1974. Stimulation and calcium-dependence of vesicle attachment sites in the presynaptic membrane: a freeze-cleave study on the lamprey spinal cord. *Brain Res.* 77: 1-23.
- Spoendlin, H. 1966. Some morphofunctional and pathological aspects of the vestibular sensory epithelia. In *Second Symposium on the Role of Vestibular Organs in the Exploration of Space*. NASA SP 115 pp. 99-115.
- Walsh, B. T., Miller, J. B., Ousek, R. R. & Kling, N. Y. S. 1972. Spontaneous activity in the eighth cranial nerve of the cat. *Int. J. Neurosci.* 3: 221-36.
- Wersäll, J. 1956. Studies on the structure and innervation of the sensory epithelium of the cristae ampullares in the guinea pig. A light and electron microscopic investigation. *Acta Otolaryngol. (Stockh.) Suppl.* 126: 1-85.
- Wersäll, J. & Bagger Sjöback, D. 1974. Morphology of the vestibular sense organs. I. *Handbook of Sensory Physiology*, vol. VI/1 (ed. H. H. Kornhuber) pp. 123-71. Springer Verlag, New York.

Dr R. L. Gulley
Genetics Program/NIH
National Institutes of Health
Bethesda Md 20205
USA

sity and number of chemical junctions and the presence of close appositions between the type I hair cell and its afferent calyx may diversify the type of information conveyed by the two receptor cells. Data concerning activity at the afferent synapses of the two types of hair cells are lacking (see Goldberg & Fernández 1975). As this problem is approached the differences emphasized in the current study should be useful for interpreting the physiological data.

Differences are also present between the synapses of the efferent boutons in vestibular epithelium. The efferent boutons in the vestibular epithelium contact type II hair cells and afferent dendrites. In thin sections and freeze fracture replicas the presynaptic boutons of both axosomatic and axodendritic synapses are similar; however the postsynaptic membranes are different. Opposite the axosomatic bouton a cisterna of smooth endoplasmic reticulum does line a portion of the apposition. The postsynaptic membrane opposite axodendritic efferent boutons is not lined by smooth endoplasmic reticulum; instead a thin postsynaptic density lines the cytoplasmic aspect of the plasmalemma. In freeze fracture replicas an aggregate of particles is present on the external leaflet of the plasmalemma opposite the efferent axodendritic bouton. A similar specialization is present where the efferent bouton contacts thick afferent fibers or the calyx on type I hair cells (Gulley & Bagger Sjöback 1979). The efferent boutons thus appear to have two distinct arrangements of intramembrane particles at the postsynaptic active zone.

The postsynaptic membranes of axosomatic and axodendritic efferent boutons are also different in the organ of Corti (Gulley & Reese 1977). There the efferent to afferent dendritic contact has no specialization on the postsynaptic membrane, but the efferent to outer hair cell contact has an aggregate of particles on the cytoplasmic membrane leaflet opposite the efferent bouton. It has been suggested in the organ of Corti that the two arrangements of

intramembrane particles represent different types of ionic channels for mediating the inhibitory response of the olivocochlear bundle (Gulley & Reese 1977). And indeed following stimulation of the olivocochlear bundle two different physiological responses have been reported—each apparently mediated by a different ionic mechanism (Desmedt & Robertsson 1976).

It is also noteworthy that axodendritic contacts in the vestibular epithelium occur in two locations on afferent fibers. One occurs on the fiber at the level of the afferent-to-hair cell contact on both type I and type II hair cells. The other is found on the stem of both thick and thin afferent fibers central to the point of their branching in the epithelium. Thus efferent fibers influence activity in the vestibular epithelium at three levels: (1) on the type II hair cell body, (2) on afferent terminals near their synapse with the hair cells and (3) on the stem of the afferent fibers near the origin of their myelin sheath. Thus as with the case of the synaptic contacts of the type I and type II hair cells, the pattern of efferent synapses is complex. Underlying this complexity is a morphological diversity which may permit different types of functional interactions.

ACKNOWLEDGEMENTS

This work was supported by an NIH grant (NS18011) to R.L.G. We wish to acknowledge the valuable technical support of M. L. Kerner and S. Edmunds. We also wish to thank S. D. Collins for his assistance and criticism in the preparation of the manuscript.

ZUSAMMENFASSUNG

Die synaptischen Berührungen in den Haarzellen des Vestibulum der Meerschweinchen werden an Hand von dünn geschnittenen und gefriergetrockneten Präparaten beschrieben. Synaptische Körperchen gibt es bei den Synapsen bei den großen und kleinen afferenten Nervenzellenden. Fast 70% der synaptischen Körperchen bestehen aus Komplexen von zwei oder mehreren synaptischen Schichten. In den gefriergetrockneten Präparaten gibt es in der inneren Membranhälfte ein bandförmiges Aggregat im Anschluß an die synaptischen Körperchen, das aus großen Partikeln besteht. Das Format und die Größe des Aggregates kann sehr wohl mit der in den synaptischen Körperchen

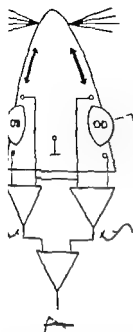

Diagram of the position of the electrodes and recording circuit. The double arrows on the snout indicate the respiratory movements giving rise to the electrical potentials at the first stage amplifier output. The potentials resulting from these movements are recorded as steady oscillations, while the potentials resulting from the snout (broken lines and arrows) are summed (Fig. 1, OS left eye).

a clamp in the neck. The body was immobilized by a curved perspex cover which was secured with a locking screw; the legs were freely movable through slots in the table. In this device the alert rat could be tested for several hours without any problem.

The electrode position and the preamplifier circuit are shown in diagrammatic form in Fig. 2. Electrodes (stainless steel hypodermic

needles) were situated near the outer and inner canthi of the eyes; the latter electrodes being isoelectrical with a ground electrode fixed on top of the head.

Spontaneous sometimes even nystagmus-like potentials were observed in the monocular leads originating from snout movements during respiration. By alternating the polarity in both first stage amplifiers and subsequently summing the signals by a third amplifier these respiration artifacts were compensated and the conjugate eye movements were selected. A Tönnies nystagmograph amplifier (AC-coupled with 7.5 sec time constant) was used with an Elema Mingograph 81 recorder. The respiration movements seen in the monocular leads were continuously monitored on a storage scope and used for controlling the condition of the animal. When excessive movements were noted the test was discontinued until the animal had calmed down.

As a validity check on the recording technique some experiments were performed on animals in which one or both labyrinths were partially or totally destroyed. For destruction of the horizontal canal the periotic capsule was partially exposed in the retro-auricular region and the horizontal canal was transected by drilling a hole in the middle of the inferior margin of the periotic capsule. For total labyrinthectomy the middle ear was reached by a retro-auricular approach. Thereafter the vestibulum was exposed and its content removed by suction.

Stimulation was performed in complete darkness. Between the experiments short pauses were inserted with the lights on in



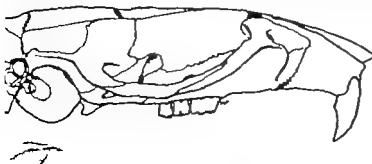

Fig. 3. Drawing of the rat skull showing the position of the semicircular canals and the cochlea.

ELECTRONYSTAGMOGRAPHY IN THE LABORATORY RAT

A J E M Fischer P L M Huygen and W Kuypers

From the E.N.T. Department St Radboud Hospital University of Nijmegen The Netherlands

(Received January 24 1979)

Abstract A method is described for obtaining electronystagmograms from the awake laboratory rat. Threshold values for rotation impulse and oscillatory acceleration were determined as well as the time constant for the horizontal semicircular canal. The time constant appeared to be small. This might be attributed to the rapid natural head movements in this species. No visual suppression of vestibular nystagmus was found in the rat.

The few studies made on the vestibular function of the rat have been performed by visual observation (Griffith 1920 Nylén 1934 T'Ang & Wu 1936 Linás & Walton 1977) or with neurophysiological methods (Kubo et al 1977 Curthoys 1978). In the present study a method has been developed by which to study vestibular function with electronystagmography in awake rats in order to obtain time constant and threshold stimulus values

by means of cupulometry and sinusoidal acceleration in the plane of the semicircular horizontal canal.

MATERIAL AND METHODS

Adult Wistar rats (180-200 grams bodyweight) were used for this study. The anatomical position of the horizontal semicircular canal in relation to external anatomical landmarks was established by means of dissection technique and by filling the canals with Indian ink and subsequently clearing the skull.

An adjustable frame was developed exerting a minimum of stress on the animal and suitable for rats of various sizes (Fig. 1). The animal was placed prone on the table; the head was fixed with an adjustable ring around the snout

Fig. 1. Frame with animal and electrodes in position.

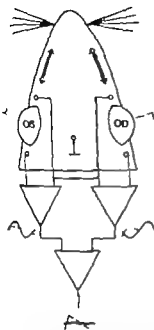

Fig. 2 Diagram of the position of the electrodes and the recording circuit. The double arrow on the snout indicate the respiration movements giving rise to the nystagmic potentials in the first stage amplifier outputs. By alternating polarity these potentials are made non-occasional like the potentials resulting from nystagmus (broken lines and arrow) are recorded (OD right eye OS left eye)

and a clamp in the neck. The body was immobilized by a curved perspex cover which was secured with a locking screw the legs being freely movable through slots in the table. With this device the alert rat could be tested for several hours without any problem.

The electrode position and the preamplifier circuit are shown in diagrammatic form in Fig. 2. Electrodes (stainless steel hypodermic

needles) were situated near the outer and inner canthi of the eyes the latter electrodes being isoelectrical with a ground electrode fixed on top of the head.

Sinusoidal sometimes even nystagmus-like potentials were observed in the monocular leads originating from snout movements during respiration. By alternating the polarity in both first stage amplifiers and subsequently summing the signals by a third amplifier these respiration artifacts were compensated and the conjugate eye movements were selected. A Tonnes nystagmograph amplifier (AC-coupled with 2.5 sec time constant) was used with an Elema Mingograph 81 recorder. The respiration movements seen in the monocular leads were continuously monitored on a storage scope and used for controlling the condition of the animal. When excessive movements were noted the test was discontinued until the animal had calmed down.

As a validity check on the recording technique some experiments were performed on animals in which one or both labyrinths were partially or totally destroyed. For destruction of the horizontal canal the periotic capsule was partially exposed in the retro-auricular region and the horizontal canal was transected by drilling a hole in the middle of the inferior margin of the periotic capsule. For total labyrinthectomy the middle ear was reached by retro-auricular approach. Thereafter the vestibulum was exposed and its content removed by suction.

Stimulation was performed in complete darkness. Between the experiments short pauses were inserted with the lights on.



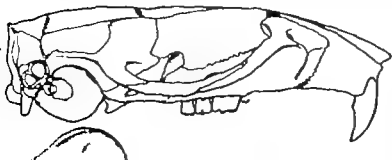

Fig. 3 Drawing of the skull showing the position of the semicircular canals and the cochlea.

ELECTRONYSTAGMOGRAPHY IN THE LABORATORY RAT

A J E M Fischer P L M Huygen and W Kuypers

From the ENT Department St Radboud Hospital University of Nijmegen The Netherlands

(Received January 24 1979)

Abstract A method is described for obtaining electronystagmograms from the awake laboratory rat. Threshold values for rotation impulse and oscillatory acceleration were determined as well as the time constant for the horizontal semicircular canal. The time constant appeared to be small. This might be attributed to the rapid natural head movements in this species. No visual suppression of vestibular nystagmus was found in the rat.

The few studies made on the vestibular function of the rat have been performed by visual observation (Griffith 1920 Nylén 1934 T'Ang & Wu 1936 Llinás & Walton 1977) or with neurophysiological methods (Kubo et al 1977 Curthoys 1978). In the present study a method has been developed by which to study vestibular function with electronystagmography in awake rats in order to obtain time constant and threshold stimulus values

by means of cupulometry and sinusoidal acceleration in the plane of the semicircular horizontal canal.

MATERIAL AND METHODS

Adult Wistar rats (180-200 grams bodyweight) were used for this study. The anatomical position of the horizontal semicircular canal in relation to external anatomical landmarks was established by means of dissection techniques and by filling the canals with Indian ink and subsequently clearing the skull.

An adjustable frame was developed exerting a minimum of stress on the animal and suitable for rats of various sizes (Fig. 1). The animal was placed prone on the table; the head was fixed with an adjustable ring around the snout

Fig. 1. Frame with animal and electrodes in position.

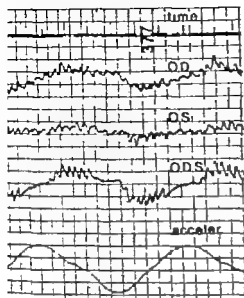

Fig. 6 Nystagmus provoked by oscillatory titulation. In part of the record, constant amplitude has been held and the maximal angular acceleration is approximately $100^\circ/\text{sec}^2$.

gms beats versus maximum acceleration per half-period. This method has been described by Montandon et al. (1971) who have found that the linear regression model is valid sums.

RESULTS

The anatomical position of the semicircular canals in the skull is shown in Fig. 3. The angle between the horizontal canal and the vertical canals appeared to be not significantly different from 90° . The mean angle between both vertical canals was 96° (S.E.M. 1.5° , $n=5$). The mean angle of inclination of the horizontal canal with a horizontal line supporting the tympanic bullae and the ocular teeth was 31° ($n=6$). The plane of the horizontal semicircular canal was not perpendicular to the midsagittal plane. A lateral (upward) tilt of the horizontal canal of approx. 10° ($n=6$) was observed.

Fig. 4 shows the nystagmoid respiration movements derived from the separate leads and after summation by the coincidence cir-

Fig. 7 Collage of postrotatory nystagmus after rotation to the left with various velocities (90° , 120° , 150° and $180^\circ/\text{sec}$ from top to bottom). Paper speed $1\text{ cm}/\text{sec}$. The duration of the reaction is measured from the starting point of exponential decay of deceleration (vertical line) to the start of the last measurable slow phase. For measuring nystagmus velocity slope tangents were used in order to calculate decremental time constants as an alternative for cupulometry.

cuit. These artifacts are almost entirely eliminated after summation enabling the evaluation of nystagmus elicited by vestibular stimulation. This is shown in Figs 5 and 6. An example of the stimulus-response relationship of the postrotatory nystagmus is shown in Fig. 7. A second postrotatory phase was never observed.

From the nystagmus records cupulograms were derived (Fig. 8). In Table 1 the mean threshold and time constant calculated from cupulograms in all 10 animals are presented. No significant correlation between threshold and time constant estimates was observed. The latter appeared to be in good agreement with the values obtained from the decay of slow phase velocity in individual postrotatory reactions, the velocity values being obtained from graphical estimates of slope (Fig. 7).

No difference in reaction was observed

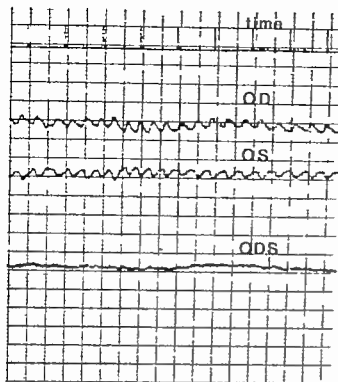

Fig 4 Nystagmus-like potentials caused by respiration movements as shown in the monocular leads (OD OS). These non-conjugate movements are eliminated from the coincidence trace (ODS). Top trace: time scale in seconds.

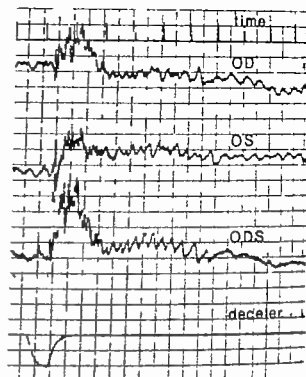

Fig 5 Postrotatory reaction after sudden arrest from 180 deg/sec constant angular rotation. Bottom trace: deceleration while braking the chair's rotation (200 deg/sec²). The first few seconds only an alarm response is seen, then followed by a nystagmus which is only clear from the coincidence trace (ODS). Rotation to the right, nystagmus to the left.

order to stabilize the corneoretinal potential. For vestibular stimulation a Tönnies apparatus was used. For cupulometry tests constant velocity rotation (40, 60, 90, 120, 150 or 180 deg/sec) was obtained by applying a subthreshold acceleration of 4 deg/sec². Sinusoidal oscillation with a fixed period of approximately 6.3 (2 π) seconds and growing amplitude was obtained by setting the rotation equipment in the constant velocity pendular mode with an acceleration of 1 deg/sec². Maximum accelerometer readings were recorded for each half period to enable the determination of the threshold acceleration. Two growing amplitude tests were performed to see whether response decline occurred. In another experiment some animals were submitted to 10 consecutive growing amplitude tests in each of which maximum acceleration was maintained for 1 minute. Between the tests pauses of 2 minutes were inserted with alerting conditions and the lights on. Oscillatory stimulation was

performed in total darkness and in full light alternately in order to see whether visual suppression of vestibular nystagmus occurred. This was also investigated by switching on and off an otoscope light mounted on the revolving chair in front of the animal. Moreover it was attempted to elicit optokinetic nystagmus by placing the animal in a revolving optokinetic drum (diameter 50 cm) or by moving a small otoscope light on a distance of 25 cm from the animal's head.

The threshold impulse and the long time-constant were obtained from the cupulograms (van Egmond et al 1948) by regression analysis. In some experiments the time constant was also measured from the exponential decay of the postrotatory slow phase velocity (Groen 1956-57). A least squares estimate of the sinusoidal acceleration threshold was obtained from a semilog plot of the number of

Table 1 Threshold intensity and decremental time constant for the horizontal semicircular canal

	Threshold (deg/sec)	Time constant (sec)
<i>Cupulometry (10 animals)</i>		
Mean	30.6	3.7
Standard deviation	12.0	1.6
<i>Oscillation (6 animals)</i>		
	Threshold (deg/sec ²)	
Mean	22.5	
Standard deviation	14.4	

the laboratory rat. No signs of distress were observed, even during prolonged sessions (more than 3 hours). Confirmation of the validity of the recording technique could be derived from the experiments on the animals with defective labyrinths. By applying controlled vestibular stimulation for which the usual clinical rotation equipment is suitable and using well-founded analytical methods such as cupulometry which has almost fallen into disuse for clinical purposes, biophysical characteristics of the semicircular canals can easily be obtained.

From the anatomical observations it appeared that the horizontal canal in the white rat inclines at a mean angle of 31° (range 26–37°) to the horizontal plane supporting the tympanic bullae and the molar teeth. This agrees with the observations made by Cummins (1924) who reported a mean angle of inclination of 28.4° (range 23–35° in 6 canals) with the plane of the basioccipital bone, the latter being approximately coplanar with the horizontal plane defined before. However in contrast to the observations made by Cummins (1924) in our study a lateral (upward) tilt of the horizontal canal of about 10° was observed. This inclination was of no consequence for the determination of the threshold because the effective stimulus for the pair of the horizontal canals is not less than 0.98 of the stimulus applied ($\cos 10^\circ$).

In the repeated oscillation experiment no response decline was observed. This agrees with the observations in humans made by Greiner et al (1970) that response decline never occurs in normal subjects when pendular stimulation is applied. In limited amplitude oscillation the absence of response decline has been reported for the cat (Cramer et al 1963). In the rabbit, similar findings have been reported with both prolonged low amplitude stimulation (Kleinschmidt & Collewijn 1975) and repeated high amplitude stimulation (Moser 1978).

A remarkable finding was the lack of any difference in reaction as regards the various illumination conditions. This agrees with the observations made by Eviatar & Goodhill (1968) in rabbits. Mowrer (1935) however observed a reduction of the duration of postrotatory head nystagmus in pigeons in full light in comparison with complete darkness. Fixation suppression as such has been studied in primates (Takemori 1975). The effectiveness of visual suppression might be questioned in afoveate animals which do not have a genuine optical fixation. In addition it must be mentioned that according to Griffith (1920) "the lack of distant vision and the probable absence of all clear-cut retinal images (in the white rat) seem to provide the optimal conditions of non-fixation". This might offer another explanation for the lack of consistent optokinetic nystagmus.

An old controversy exists with respect to the dimensions in which threshold values for the canal system should be expressed. Threshold acceleration values are often reported although it has been repeatedly emphasized that the latency period of reaction is pertinent. Reproducible threshold values can be obtained by applying the Mulder product being the product of latency period and acceleration, because of the integrating properties of the cupula-endolymph system. This system is believed to act as a velocity transducer in the frequency range of natural head movements (van Egmond et al. 1949; Groen, 1956).

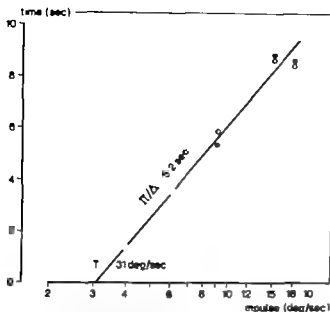

Fig 8 Example of a cupulogram partly obtained from the postrotatory reactions shown in Fig 7. The threshold impulse (T_r) is derived from the intercept on the logarithmic abscissa (zero duration of reaction). The time constant is presented as the ratio of the viscous drag coefficient of the cupula-endolymph system (Π) and (Δ) the torque coefficient on this system about the centre of the semicircular canal duct, both derived from Steinhausen's mechanical torsion pendulum model (O right, ● left beating nystagmus).

when the animal was stimulated in complete darkness in full light surrounded by an illuminated optokinetic drum or with an otoscope light in front of the head these devices being mounted on the revolving chair. It could be visually confirmed that the nystagmus was purely horizontal and that the reaction intensity declined very rapidly even after the strongest rotation impulse. With the techniques used no clear-cut optokinetic nystagmus could be evoked.

Growing amplitude oscillation was performed in 6 animals. An example of the stabilized response is shown in Fig 6. Ascending threshold estimates were obtained as shown in Fig 9. The mean threshold value is presented in Table I. In none of the (5) animals submitted to repeated oscillation was a response decline observed. Apart from the nystagmus beats compensatory eye movements occurred on oscillatory stimulation (Fig 6). The latter

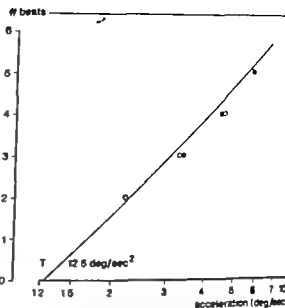

Fig 9 Example of a plot of the number of nystagmus beats per half-period against angular acceleration. T_r threshold (T_r) is derived from the intercept on the abscissa (O right, ● left beat).

type of eye movement was also observed well below the nystagmus threshold.

During the first week after unilateral destruction of the horizontal canal a spontaneous nystagmus towards the intact side was found in the prone position and a concordant direction-fixed positional nystagmus in the later positions. The nystagmus was not visually suppressed enabling the direct observation of a purely horizontal nystagmus conjugate in both eyes. Rotational stimulation revealed nearly complete absence of nystagmus towards the defective side while incidentally a strong suppression was found. Stimulation of the animals which underwent bilateral labyrinthectomy failed to evoke any nystagmus-like reaction. Only the usual nystagmoid respiration movements were derived from the separate leads.

DISCUSSION

The present experiments clearly demonstrate that with a suitable clamping device and a coincidence circuit reliable nystagmograms can be obtained from such a small animal as

- Cramer R L., Dowed P J & Helms, D B. 1963 Vestibular responses to oscillation about the yaw axis. *Aerospace Med* 34: 1031.
- Comuaux, H. 1924 The vestibular labyrinth of the albino rat. form and dimensions, and the orientation of the semicircular canals, cristae and maculae. *J Comp Anatol* 33, 399.
- Carbony, I. S. 1971. The development of function of horizontal semicircular primary afferents in the rat. In *Vestibular Mechanisms in Health and Disease VI Extramacular Meeting of the Bárány Society* (ed. J. B. Hood), p. 3. Academic Press, London.
- Egmond, A. A. J. van, Groen J J & Jongkees, L. H. W. 1948 The turning test with small regulable stimuli. I. Method of examination: cephalometry. *J Laryngol Otol* 6, 63.
- 1949 The mechanics of the semicircular canal. *J Physiol (Lond)* 110: 1.
- Ernst, E. & Goodhill, V. 1968 Comparative sequential studies of effects of drugs on the vestibular system of laboratory animals. *Acta Otolaryngol (Stockh)* Suppl. 217.
- Fernandez C. & Goldberg, J. M. 1971 Physiology of peripheral neurons innervating semicircular canals of the squirrel monkey. II. Response to sinusoidal stimulation and dynamics of peripheral vestibular system. *J Neurophysiol* 34: 661.
- Gieser O F., Coenraex C., Martre B., Collard M. & Tillet, M. S. 1970 Etude de l'habilitation vestibulaire par les stimulations pédonculaires répétées. *Arch Oto-Rhino-Laryngol* 17: 136.
- Griffith, C. R. 1920 The effect upon the white rat of continued bodily rotation. *Amer Naturalist* 54: 574.
- Gross, J. J. 1956-1957 The semicircular canal system of the organs of equilibrium. *Physics in Med & Biol* 1: p. 1 (part I), p. 225 (part II).
- 1965 Central regulation of the vestibular system. *Acta Otolaryngol (Stockh)* 59: 11.
- Horiuchi, Y., Katz, R. D., Stuebel, D. & Ward, P. H. 1971 Computer analysis of induced vestibular nystagmus. Rotatory stimulation of normal cats. *Ann Otol Rhinol Laryngol* 80: Suppl. 3: p. 7.
- Jones, G. M. & Speils, K. E. 1963 A theoretical and comparative study of the functional dependence of the semicircular canal upon its physical dimensions. *Proc roy Soc B* 157: 403.
- Kleinschmidt, H. J. & Collenijn H. 1975 A search for habituation of vestibulo-ocular reactions to rotatory and linear sinusoidal accelerations in the rabbit. *Exp Neurol* 47: 257.
- Kubo T., Matsunaga, T. & Matsuo S. 1977 Convergency of ampollar and macular inputs on vestibular nuclei unit of the rat. *Acta Otolaryngol (Stockh)* 84: 186.
- Llinás, R. & Walton K. 1977 Significance of the obivestibular system in compensation of ocular position following unilateral labyrinthectomy. In *Control of Gaze by Brain Stem Nerves* (ed. R. Baker & A. Berthoz), p. 399. Elsevier/North-Holland, Amsterdam, New York.
- Montandon, A., Huguenia, S., Lehmann, W. & Jobe, F. 1971 Comparative study of the rotatory vestibular nystagmus thresholds obtained by means of constant or sinusoidal angular acceleration. *Acta Otolaryngol (Stockh)* 71: 73.
- Moser M. 1978 Experimentelle Vestibulometrie. *Arch Oto-Rhino-Laryngol* 218: 253.
- Mowrer O. H. 1935 Some neglected factors which influence the duration of post-rotational nystagmus. *Acta Otolaryngol (Stockh)* 22: 1.
- Nylin, C. O. 1934 Zur Symptomatologie experimenteller Hiruntumoren. *Acta Otolaryngol (Stockh)* 20: 474.
- Takenori, S. 1975 Visual suppression of vestibular nystagmus after cerebellar lesions. *Ann Otol Rhinol Laryngol* 84: 318.
- T'Ang, Y. & W. C. F. 1936. The effects of unilateral labyrinthectomy in the albino rat. *Chinese J Physiol* 10: 571.
- Waldorf R. A., Polsonelli, H. J., Kaister J. R. & Kobay, R. I. 1977 Vestibular and optokinetic responses of the white rat. *Acta Otolaryngol (Stockh)* 84: 72.

P. L. M. Hargreaves, Ph.D.
ENT Department
St Radboud Hospital
University of Nijmegen
Philips van Leydenlaan 15
6500 HB Nijmegen, The Netherlands

57) From this theory it can be deduced that in the case of sinusoidal stimulation the threshold is equivalent to the threshold obtained by cupulometry and should be specified in velocity dimensions. In the present study (stimulus period 2π) the threshold velocity is obtained by the change of dimension deg/sec^2 into deg/sec in Table 1. The threshold of oscillation (22.5 ± 14.4 in 6 animals) did not differ significantly from the threshold obtained by cupulometry in the same animals (30.7 ± 15.6).

The observation of compensatory eye movements occurring even at stimulus intensities below nystagmus threshold has also been reported by Moser (1978). According to Baarsma & Collewyn (1974) using a very sensitive method with the Robinson scleral induction coil no genuine threshold appeared to exist for these compensatory eye movements. Therefore it must be kept in mind that vestibulo-ocular reflexes are apparently at work under the nystagmus threshold though this largely escapes our attention when using electronystagmography.

The short duration of postrotatory nystagmus in the present study (6.5 sec after 180 deg/sec rotation) is consistent with the observations reported by Griffith (1920) (5.6 sec after 240 deg/sec). The value of the long time constant obtained in the awake rat in the present study (3.7 ± 1.6) appeared to be not significantly different from the value found by Curthoys (1978) in adult anesthetized rats by single-cell recording from horizontal canal primary neurons. It is a rather low value in comparison with the time constants obtained in other species (van Egmond et al 1949; Fernandez & Goldberg 1971; Honrubia et al 1971; Baarsma & Collewyn 1974) but it fits in the assumption made by Jones & Spells (1963) regarding the matching of the semicircular canals to the dynamic requirements of various species. It may be inferred that small mammals with relatively quick natural head movements must have in their disposal a highly damped semicircular canal system. The

impulse threshold (30.6 ± 12.0); however seems fairly high compared with the values reported in other species where values between 2 and 11 deg/sec have been reported (van Egmond et al 1949; Groen 1965; Caston & Gribenski 1966).

One can only speculate about the reason for this apparently low sensitivity of the Wistar rat. A possible explanation might be the albinism which for example in the cat has been shown to be associated with vestibular malfunction (Waldorf et al 1977) but inconsistent reactions as reported by these authors were not observed in the present study.

To sum up it can be concluded that with this experimental set up reliable measurements of vestibular function can be performed in the rat. Because the rat is an outstanding standardized laboratory animal with many data available on its metabolism and physiology this animal may give the opportunity for testing the efficacy of anti-vertigo drugs and assessing toxic or teratogenic effects of drugs on labyrinthine function.

ACKNOWLEDGEMENTS

We are grateful to Mr F. C. Hendriks for the construction of the animal frame and to Mr M. G. M. Nicolissen for technical assistance.

ZUSAMMENFASSUNG

Eine Methodik wird beschrieben, woran (Elektron) nystagmus bei wachen Laboratoriumsratten dargestellt werden können. Die Reizschwelle des postrotatorischen Nystagmus, die Schwelle des perrotatorischen Nystagmus bei der Pendelprüfung ebenso wie die Zeitkonstante des horizontalen Bogenanges wurden berechnet. Die Zeitkonstante zeigte einen niedrigen Wert. Wahrscheinlich steht dies in Beziehung zu den raschen natürlichen Kopf-bewegungen dieses Tieres. Eine visuelle Hemmung des vestibulären Nystagmus konnte nicht nachgewiesen werden.

REFERENCES

- Baarsma E. A. & Collewyn H. 1974 Vestibulo-ocular and optokinetic reactions to rotation and their interaction in the rabbit. *J. Physiol. (Lond)* 238: 603.
- Caston J. & Gribenski A. 1966 Influence de la vision sur le seuil des réactions vestibulaires postrotatoires. *Act. Otolaryngol. (Stockh)* 62: 54.

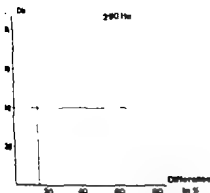

Fig 1 In Figs 1-5 the values of unilateral weakness (abacus) are plotted against the hearing loss in dB HL (ordinate). The vertical dotted line indicates the normal limit in caloric reaction (15%), the horizontal dotted line (at 40 dB) divides the hearing loss into lower and greater range. Ordinate: Hearing loss at 250 Hz.

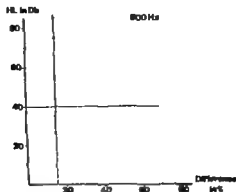

Fig 2 Hearing loss at 500 Hz (ordinate) against unilateral weakness (abacus).

8000 Hz. The respective hearing losses for the frequencies of 250, 500, 1000, 2000 and 4000 Hz (in dB HL) were then compared with the results of calorization. We did not average the hearing loss of several frequencies as the partial information gained by pure tone audiogram would then have been negated. If a contralateral narrow band masking was necessary then extra care was taken to use neither too little nor too much masking.

(b) The well known Fowler test (Fowler 1936) was used to determine loudness recruit ment. The following frequencies were tested: 250, 500, 1000, 2000 and 4000 Hz.

(c) The tone decay test (Carhart, 1957) was the third audiological test we performed using the same frequencies as in the Fowler test.

ENG-recorded bithermal caloric tests of both labyrinths

The patients were tested in a darkened room with eyes closed and with their heads fixed in a 60° retroflex attitude. Both labyrinths were then alternately stimulated thermally for a period of 10 sec with water at 30°C and 44°C. The sequence of the stimulations was so chosen that a reverse caloric nystagmus oc-

curred each time. The horizontal nystagmus was recorded with the usual ENG method. The registration of a unilateral weakness or a directional preponderance was obtained by quantitatively calculating the nystagmus as total amplitude in relation to the duration of the nystagmus. This parameter is generally used, and easily recordable and represents the clinical approximation of the physiological slow component speed parameter. According to many authors, the standard deviations of a unilateral weakness obtained with this method fall between 5.3% and 11.5% in the normal population (for the relevant literature see Coats 1975). The norm limit for unilateral weakness in our clinic is 15%. This means that a test difference of more than 15%

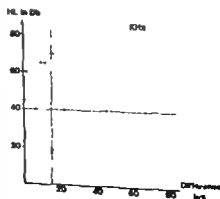

Fig 3 Hearing loss at 1 kHz (ordinate) against unilateral weakness (abacus).

COCHLEO VESTIBULAR CORRELATIONS IN MENIERE'S DISEASE

R Brix and K Ehrenberger

From the Second Department of Otolaryngology University of Vienna Vienna Austria

(Received February 5 1979)

Abstract The cochlear and vestibular functions were investigated in a sample of 36 patients with unilateral Meniere's disease. Caloric reactions and hearing thresholds were compared separately at several frequencies. A topodiagnostic relationship between the cochlear and vestibular function was discovered. Using four qualitative categories a significantly high correlation was obtained between the basal hearing loss (4000 Hz) and unilateral weakness whereas no correlation was obtained when evaluating the more apical hearing loss (lower frequencies 125-1000 Hz). A normal caloric reaction can be reasonably expected in cases of unilateral Meniere's disease if the hearing loss is less than approx. 40 dB HL at 4000 Hz.

Meniere's disease is characterized by a triad of symptoms namely unilateral sensorineural hearing loss tinnitus and paroxysmal vertigo. It can be defined as a combined disturbance of the cochlear and vestibular functional systems. Despite the common incidence of functional disturbances in both these systems a relationship between cochlear and vestibular function tests in Meniere's disease is scarcely known. Enander & Stahle (1969) correlated the results of hearing loss defined as an average loss in the frequencies 500 1000 and 2000 Hz with the results of caloric testing in patients with Meniere's disease. Their conclusion was that with increasing hearing loss a decreasing caloric reaction exists in the affected ear. A topical correlation however between the cochlear and vestibular functional loss cannot be investigated by this method. The purpose of the present study is to investigate the topodiagnostic relationship between the cochlear and vestibular function loss in Meniere's disease.

PATIENTS

A total of 36 patients 19 male and 17 female, suffering from Meniere's disease were examined. The patients were 48 years old, on average the youngest being 18 and the oldest 72 years. All patients had a unilateral sensorineural hearing loss and contralateral hearing thresholds corresponding to their ages. Patients with bilateral Meniere's symptoms were excluded from this study because it is quite impossible to evaluate unilateral weakness by means of caloric testing in these cases. Patients with supplementary noise induced hearing loss or a hearing loss on the other ear of more than 40 dB HL at 4000 Hz were also omitted from this study. Onset of the malady (patient's history) was on average 2 years previously in 4 cases it was less than 3 months and in 8 cases more than 5 years previously. The patients presented a homogeneous group on the basis of their histories and audiological testing. All the patients exhibited total or incomplete recruitment but no tone decay in respect to retrocochlear function. All the patients also had a greater frequency discrimination loss in the lower tones than in the higher tones (Brix 1977). This is characteristic of Meniere's disease.

METHODS

Hearing tests

(a) The thresholds for pure tones (pure tone audiogram) were determined on the right and the left ear for the following frequencies 125 250 500 1000 2000 3000 4000 6000 and

caloric response on the ipsilateral side is then probable when the hearing at 4 000 Hz extends over 40 dB.

DISCUSSION

The most reliable results in assessing cochlear and vestibular damage were obtained by using the pure tone thresholds at 4 000 Hz as our qualitative criteria. The evaluation at higher frequencies such as the more basally located 8 000 Hz is not applicable because of several negative factors such as presbycusis for example.

From the schematic drawing (Fig. 6) showing the anatomic relationship in the inner ear we can make the following topodiagnostic assumptions. If apical damage is combined with severe damage in the basal part of the cochlea (e.g. 4 000 Hz) then it is very likely that the apical part of the labyrinth will also be damaged. On the other hand if there is only apically located cochlear damage without extensive basal cochlear damage then the vestibular labyrinth will not necessarily be affected.

This topodiagnostic relationship corresponds to the results obtained in experimental hydrops (Kimura, 1976). Kimura showed that inducing hydrops in guinea pigs resulted in atrophy of sensorineural elements in the apical part of the cochlea, whereas the vestibular sensory cells were rarely affected. Enander & Stahle (1969) obtained a relatively low correlation ($r=0.31$, 5% sign) because hearing loss was determined by averaging only the lower and middle frequencies. In a later study Stahle (1976) added an additional frequency (3 000 Hz) to the averaging and thus obtained a higher correlation ($r=0.9$) between the degree of hearing loss and caloric impairment. The purpose of our study was not however to repeat and to verify what Enander & Stahle have already done, namely

to demonstrate that increasing hearing loss in Meniere's disease is combined with an increasingly reduced caloric response. We attempted rather to demonstrate a topodiagnostic relationship between cochlear and vestibular damage. Additionally we wanted to demonstrate that a normal or reduced caloric reaction could be predicted by means of a pure tone audiogram.

ZUSAMMENFASSUNG

An einer Stichprobe von 36 Patienten mit einseitigem Morbus Meniere ist die cochleäre und vestibuläre Funktionsfähigkeit untersucht worden. Die Kalorisationsantworten sind mit dem Hörschwellen der verschiedenen Frequenzen separat verglichen worden. Zwischen dem cochleären und dem vestibulären Funktionsystem ist ein topodiagnostischer Zusammenhang aufgefunden worden. Bei Verwendung von vier qualitativen Kategorien ergab sich zwischen dem basalen Hörverlust (4 000 Hz) und der einseitigen Untererregbarkeit eine hohe signifikante Korrelation, während die Auswertung der mehr apikalen Hörverlustschwellen (250–1 000 Hz) keine Zusammenhänge zeigte. In Fällen von einseitigem Morbus Meniere kann eine normale kalorische Erregbarkeit mit großer Wahrscheinlichkeit dann erwartet werden wenn der Hörverlust bei 4 000 Hz kleiner als 40 dB HL ist.

REFERENCES

- Brix R. 1977. Der "Objektive Frequenz Detecment Test" (OFDT). Klinische Resultate. Cochleasymposium in Halle/Saale, Juni 1977 (in press).
- Carlhart R. 1957. Clinical determination of abnormal auditory adaptation. *Arch Otolaryngol* (Chic) 65: 32.
- Coats A. C. 1975. Electromyography. In *Physiological measures of the audio-vestibular system* (ed. L. J. Bredford). Academic Press, New York.
- Enander A. & Stahle J. 1969. Hearing loss and caloric response in Meniere disease. *Acta Otolaryngol* (Stockh) 67: 57.
- Fowler E. P. 1936. A method for the early detection of otosclerosis. *Arch Otolaryngol* (Chic) 24: 731.
- Kimura R. S. 1976. Experimental pathogenesis of hydrops. *Arch Oto-Rhino-Laryngol* 21: 263.
- Stahle J. 1976. Advanced Meniere disease. *Acta Otolaryngol* (Stockh) 81: 113.

Doc. Dr. K. Ehrenberger
II. ENT-department (III. HNO-Klinik)
Allgemeines Krankenhaus
Alteisenstraße 4
A-1090 Wien
Austria

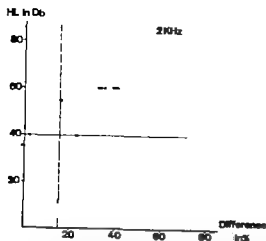

Fig 4 Hearing loss at 2 kHz (ordinate) against the lateral weakness (abscissa). A weak correlation between the hearing loss and the caloric reaction is obtained.

between the two labyrinths is defined as a pathological reaction.

RESULTS

Pure tone audiogram and caloric reaction

The individual results of hearing losses for the frequencies of 250, 500, 1000, 2000 and 4000 Hz were compared directly with the results of the caloric reaction (reduced response in %) and are tabulated in Figs 1–5. It is evident that no clear correlation exists between hearing loss and caloric reaction for the frequencies of 250, 500 and 1000 Hz. Since a differing contralateral caloric reaction of up to 15% is defined

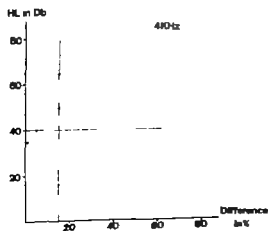

Fig 5 A high correlation is obtained between the hearing loss at 4 kHz (ordinate) and the caloric unilateral weakness (abscissa).

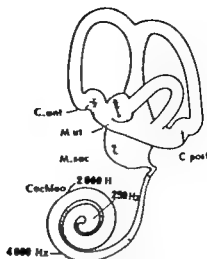

Fig 6 Schematic drawing of the inner ear showing the topographic relationship between the cochlear and the vestibular labyrinth.

as normal, the caloric reaction can thus be divided qualitatively into normal caloric reactions (15%) and reduced caloric responses (more than 15% difference). We therefore transformed all our data into qualitative criteria. First we divided the hearing losses into a lesser (<40 dB HL) and into a greater range (>40 dB HL) and then we tabulated the caloric response into a normal and a reduced response category. Thus it became possible to calculate correlations between the hearing loss and the caloric response for each frequency. No significant correlations were obtained for the frequencies of 250, 500 and 1000 Hz. This means that a reduced caloric response is sometimes obtained irrespective of the degree of hearing loss in the above frequencies. When a moderate or severe hearing loss exists in these frequencies, one cannot predict the results of caloric testing by means of pure tone thresholds. The first correlation was recognized at a frequency of 2000 Hz where $r=0.4$ (2% sign.). A substantial correlation, however, between the hearing loss and caloric reaction was obtained at 4000 Hz. Here the correlation was $r=0.85$ (1% sign.), an extraordinarily high correlation for biological data. This means that in cases of unilateral Meniere's disease one can expect a normal caloric reaction when the hearing loss is less than 40 dB at 4000 Hz. A

Table I

Patient no	Age	Sex	Endocrine inefficiencies	GH		Prolactin	
				Basal (pmol/l)	Peak after TRH (pmol/l)	Basal (µg/l)	Peak after TRH (µg/l)
1	32	♀		350	1 850	10	86
2	60	♂		2 900	4 200	6	30
3	36	♂	LH FSH	950	1 470	15	32
4	22	♀	LH FSH	4 200	6 800	22	42
5	34	♂	LH FSH	000	10 295	24	83
6	22	♂	LH FSH	1 725	004	52	77
7	34	♀	LH FSH	Normal	No increment	166	160
8	4	♀	LH FSH	Normal	No increment	260	282
9	73	♀	LH FSH	Normal	N increment	42	62
10	64	♂	ACTH TSH LH FSH ACTH TSH	Normal	N increment	11	30

Preoperative growth hormone (GH) and prolactin (PRL) levels in 10 patients with pituitary tumours later placed in organ culture. Basal levels are means of two morning samples within 10 min before intravenous injection of 200 µg TRH. Peak values after TRH were in all instances reached 30 min after the injection. Normal range for GH 12–433 pmol/L, for PRL <25 µg/L.

tion of Hanks BSS (Balanced Salt Solution) Under strict sterile conditions it was then divided into pieces not exceeding 1×1×1 mm. In tumours with necrotic parts only firm, solid areas were used for the culture. From each adenoma selected parts were immediately fixed in 3% glutaraldehyde in 0.133 M sodium phosphate buffer (pH 7.4) to preserve the original structures of the tumour. The number of pieces obtained from each adenoma exceeded 17 in all instances but frequently 20–40 separate pieces of the tumour could be kept in culture (Table II).

The culture medium varied slightly: most of the in vitro specimens were placed in a solution of Neuman & Tytell's serumless medium supplemented with 10% fetal calf serum (FCS) and 1% L-glutamine but other media were also used. Medium 199 (M 199) supplemented with 10% FCS and 1% L-glutamine. Trowell's T8 supplemented with 20% FCS and 1% L-glutamine and Neuman & Tytell's serumless medium supplemented with 10% horse serum. Antibiotics and antimycotics were not added even when the culture time was extended to one month.

Table II

Patient no	Endocrinologic type of tumour	No of specimens	Days in culture	Type of medium
1	GH	18	4–32	N & T
2	GH	48	9–14	T8 & M 199
3	GH	35	3–28	M 199
4	GH	26	7–32	N & T
5	GH	4	5–16	N & T
6	GH	4	3–31	M 199
7	PRL	30	3–16	T8
8	PRL	18	7–14	N & T
9	PRL	18	1–14	N & T
10	No secretion of GH or PRL			

Summarizing the material used for organ culture: GH = growth hormone producing adenoma. PRL = prolactin-producing adenoma. Organ culture media used: N & T: Neuman & Tytell's serumless medium; T8: Trowell's T8; M 199: Medium no. 199 (for details see Methods).

IN VITRO PRESERVATION OF HUMAN PITUITARY TUMOURS IN ORGANOTYPIC DIFFERENTIATION

Matti Anniko¹ Peter Eneroth² Sigbritt Werner³ and Jan Wersäll¹

From Department of Otolaryngology Karolinska sjukhuset and King G. Staff V. Research Institute Karolinska Institute the Hormone Research Laboratory Karolinska sjukhuset and the Department of Endocrinology and Metabolism Karolinska sjukhuset Stockholm, Sweden

(Received February 14 1979)

Abstract Three types of human pituitary adenomas—growth hormone producing prolactin producing as well as endocrinologically inactive (chromophobe) tumours—were explanted to an in vitro system for organ culture. After one month surviving hypophyseal cells demonstrated preserved hormone activity and no dedifferentiation of cell characteristics. During the first weeks in culture close similarity existed between in vivo and in vitro conditions with regard to cell survival/cell morphology and physiological function/hormone release.

Human pituitary tumours are frequently classified as such with hypersecretion of one or several of the pituitary hormones and others that are hormonally inactive. It is still unclear whether these tumours are autonomous adenomas originating from the pituitary or in certain instances the results of primary supra pituitary disorders.

To elucidate this an in vitro system for organ culture of the human pituitary gland offers the advantage of allowing studies of normal hypophyseal cells as well as of pituitary adenomas. The cells can be maintained in an organotypic differentiation and when tissue architecture is retained—cell and tissue relations are normal—the situation is comparable to conditions in vivo and allows experimental manipulations of these characteristics. In addition the effect of regulatory endogenous factors can be excluded.

The present paper evaluates an organ culture system in which growth hormone (GH) and prolactin (PRL) producing human adenomas have been studied with light and electron microscopy as well as with hormonal analyses.

MATERIAL AND METHODS

Patients

Pituitary tissue were obtained from 10 patients: 5 men and 5 women (22-75 years of age). Six of them had GH producing adenomas and had acromegaly (nos 1-6). 3 prolactinomas (nos 7-9) while one (no 6) demonstrated hypersecretion of both hormones. In one (no 10) the tumour was hormonally inactive. Table I lists endocrine insufficiencies found at the preoperative evaluation. Basal GH and PRL levels as well as the hormonal response to TRH were tested in all patients before surgery. 200 µg of thyrotropin-releasing hormone (TRH) was given intravenously and GH and PRL analysed at -10 0 20 and 60 minutes thereafter. The 6 patients with acromegaly showed a typical GH increment after TRH while in those with normal GH secretion there was no such response.

The 3 patients with prolactinomas demonstrated no or blunted PRL responses to TRH while those 7 with normal basal prolactin levels (nos 1-6 and no 10) showed a clear PRL responsiveness to TRH.

The transantro-(transmaxillary)-sphenoidal approach (Hamberger 1964) to the pituitary gland was used in 9 patients; the transfrontal approach in patient no 6.

Culture technique

Following surgical removal each pituitary adenoma was immediately placed in a solu-

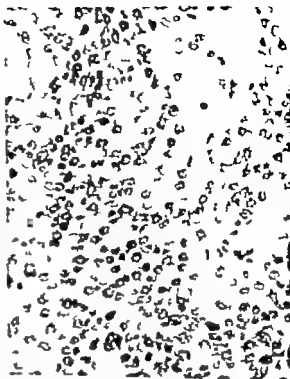

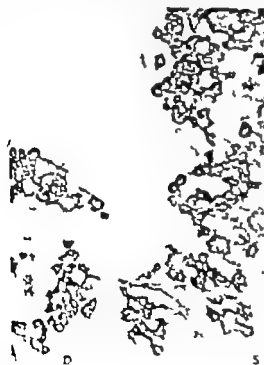

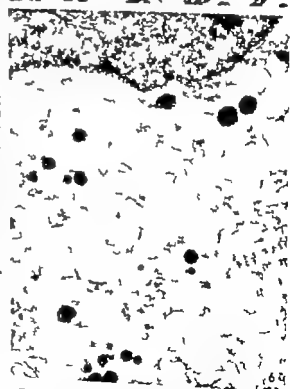

Fig 1 LM GH-producing adenoma cultured *in vitro* for 1 day (patient 1). Groups of cells are arranged around 'islets' giving glandular-like appearance of tissue morphology. 420.

Fig 2 LM The same adenoma tissue as in Fig. 3 but fixed immediately after surgical removal. Homogeneous arrangement of pituitary cells can be seen. 420.

Fig 3 LM GH-producing tumour cultured for 31 days *in vitro* (patient 6). Surviving cells in the periphery of the specimen. Central necrosis. 420.

Fig 4 EM Electron microscopy (EM). Detail from prolactin-producing cell cultured for 14 days *in vitro* showing preserved ultrastructure (patient 7). 16 800.

Fig 1 Light microscopy (LM). GH-producing adenoma (patient 5) cultured for 16 days in vitro. Central necrosis but cells adjacent to the periphery of the specimen are morphologically intact $\times 420$



Fig 2 LM GH-producing tumour cultured in vitro for 14 days. Small specimen without central necrosis (patient 7) $\times 180$

The pituitary specimens were cultured either in culture dishes containing maximal humidity the medium (0.2 ml) being renewed every 2–3 days or in culture flasks containing 5 ml of the medium which was renewed after 7 days. Hormone samples were obtained either by changing the culture medium as a whole (0.2 ml) or by drawing 0.2–0.5 ml from the culture flask. The oxygen supply of the specimens took place via diffusion into the medium. The organ cultures were kept at a

constant temperature of $+37 \pm 0.2^\circ\text{C}$ in air atmosphere.

Hormone analyses

GH was measured by a double antibody radioimmunoassay technique according to Cerasi et al (1966). PRL was determined using a radioimmunoassay kit (CEA IRE SORIN).

Morphologic documentation

Following varying periods in organ culture specimens were taken for morphological prep-

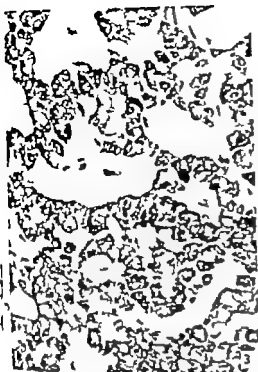

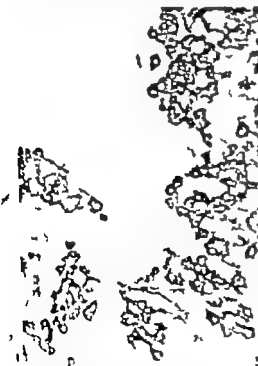

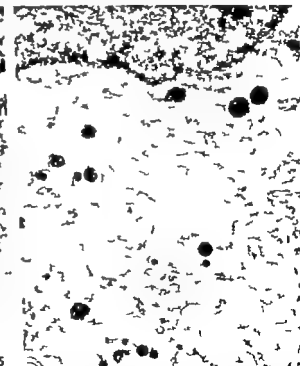

Fig 3 LM GH-producing adenoma cultured in vitro for 21 days (patient 1). Groups of cells are arranged around lumina giving glandular-like appearance of tissue morphology. $\times 420$.

Fig 4 LM The same adenoma tissue as in Fig 3 but with amacrotically altered arrangement of the tissue. Homogeneous appearance. $\times 420$.

Fig 5 LM GH-producing tumour cultured for 31 days in vitro (patient 6). Surviving cells in the periphery of the specimen. Central necrosis. $\times 420$.

Fig 6 Electron microscopy (EM). Detail from a GH-producing cell cultured for 11 days in vitro showing preserved ultrastructure (patient 7). $\times 16,800$.

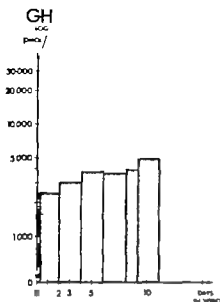

Diagram 1 GH production in vitro for 11 days (patient 1)

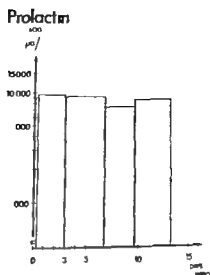

Diagram 3 PRL producing specimen cultured in vitro for 14 days (patient 8)

aration. They were immersed with 3% glutaraldehyde in 0.133 M sodium phosphate buffer (pH 7.4) at +4°C for at least 2 hours. Following rinsing in buffer for at least 2 hours, the specimens were post-fixed in 1% osmic tetroxide in Veronal acetate buffer (pH 7.4), dehydrated in increasing concentrations of alcohol and embedded in Epon mixture. The entire material—more than 300 specimens—was sectioned for light microscopy and stained with toluidine blue. Selected specimens were prepared for transmission electron microscopy (staining: uranyl acetate and lead citrate).

RESULTS

General considerations

Specimens in organ culture were followed daily and a large part of the material was regularly photographed. If cell degeneration had started, the whole specimen appeared more translucent and less compact than living pituitary explants, which have an opaque appearance. Although antibiotics-antimycotics were not added, bacterial contamination was very rare despite the medium in some specimens being changed 10–15 times during

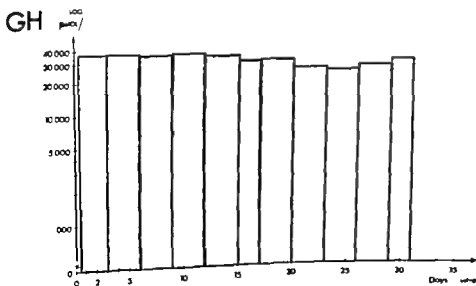

Diagram 2 High GH production in vitro for one month (patient 4)

culture period. Different organ culture media were used though, as indicated by cell survival and hormone production, they did not vary in their capacity to act as a nutrient.

Tissue pieces exceeding 2-1 mm in the three dimensions frequently showed central necrosis after approximately one day while the remaining parts appeared normal after 2-3 weeks (Fig. 1). Smaller specimens had intact structures throughout (Fig. 2). A dense cellular adenoma could be transformed into a trabecular-like structure through slight necrosis of a few cells in the centre of groups of cells, hereby giving the appearance of a more trabecular configuration (Fig. 3). The control material fixed immediately after surgical removal of the tumour was, in general, devoid of such structures (Fig. 4).

If cell degeneration started in small tissue fragments, this occurred in the outer (lateral) regions of the adenoma in organ culture, while the inner parts showed normal cells. The opposite form of cell degeneration was found in the large pieces of adenoma tissue. There was no difference in morphologic preservation of the organ cultures between culture dishes and culture flasks with increasing length of time in vitro. Adenomas were explanted from subjects with varying age and size of the tumour (adenoma/microadenoma) but no consistent difference occurred among the specimens concerning cell survival in the organ culture system.

GH-producing adenomas

For all tissue pieces cultured in vitro a number of controls were used for ultrastructural morphology at the time of explantation. Neither dedifferentiation of pituitary cells nor growth of the adenoma occurred with increasing times in vitro. The GH-producing cells were followed for one day - one month in vitro both concerning morphological preservation and GH activity. These were stable for at least 3 weeks and sections through such specimens showed well preserved cell morphology (Diagram 1). However, thereafter

cell degeneration started and, at one month, sometimes (but not always) only 1-4 of all cells in a section through the specimen appeared healthy (Fig. 5). There were exceptions where specimens demonstrated rather preserved morphology and an unchanged high hormone production (Diagram 2).

The hormone production into the medium was measured continuously and correlated well with the endocrinologic activity found in vivo (patient no. 1, Diagram 1; patient no. 4, Diagram 2).

GH-producing cells were sometimes observed secreting granules into the extracellular space of the organ cultures. In degenerating GH-cells granules became liberated and seemed morphologically preserved mutually while the remaining part of the cell showed severe degeneration. The mature secretory granules in vitro were electron dense and surrounded by a membrane. There was a good correlation between the distribution of granules in cells of organ culture and in specimens taken for fixation immediately after surgical removal. Microvilli did not develop on the surface of the cells even during long-term culture.

PRL-producing adenomas

The general principles for organ culture of these specimens were the same as for GH-producing adenomas. Tissue pieces were studied for 1-21 days in vitro and demonstrated cell survival and hormone release into the culture medium (Fig. 6, Diagram 3). Dedifferentiation did not occur. All specimens were photographed daily and in no case did growth of the adenoma occur.

Endocrinologically inactive tissue

Specimens were cultured in vitro for 2-11 days. Morphological analysis revealed that during this time the tumours followed the same general principles for cell survival as GH- and PRL-producing adenomas. The culture medium was analysed for GH and PRL contents. These were below measurable values with the present assay methods.

DISCUSSION

Tumours developing from pituitary parenchyma can be classified on morphological and endocrinological basis. Functional analysis correlating anatomical and physiological characteristics allow for cellular identification.

The present investigation revealed that human pituitary adenoma tissue can be kept in organ culture for at least one month. The cultured tissue maintained a structural state comparable to that found in fresh material. Both GH and PRL secreting adenomas reacted in a rather similar way to the *in vitro* conditions independent of the three types of culture media used.

Only a limited number of studies have been reported on the culturing of human pituitary adenomas *in vitro* during which morphology and hormonal secretory activity have been concomitantly followed. Thus Peillon et al (1975) were able to maintain high GH secretion *in vitro* from somatotrophic adenomas for 2 weeks with a certain degree of correlation remaining between morphological and biochemical results. In most of such studies however the pituitary tissue was either homogenized (Guyda, 1975; Matsukura et al 1977) or trypsinized (Batzdorf et al 1971) to achieve suspension cultures prior to experimental manipulation. Goodyer et al (1977) kept fetal human pituitary cells *in vitro* up to 6 weeks both in monolayer and organ cultures. Although the cells of adenomas in culture like those of normal pituitary and intact adenomas are not bound by junctional complexes the separation by mechanical or chemical/enzymatic methods may influence the characteristics of the plasma membrane and the extrusion of granules. In the present study the interrelationship between cell structure and hormone secretion could be upheld.

The pituitary tissue did not grow during the investigation period. This is in agreement with the biological behaviour of the tumour *in vivo* with slow growth during a period of several years.

During the beginning of the culture period a high degree of stability was maintained in the *in vitro* system. Extrusion of granules was observed by electron microscopy after 3 weeks in organ culture from GH and PRL producing cells with well preserved ultrastructure thereby documenting active hormone production and release from these cells.

In the present organ culture system, no differentiation occurred with regard to ultrastructural characteristics within the investigated period of one month. The outlines of cells examined in thin sections are affected by the way in which they were preserved *in vitro* and prepared for electron microscopy. Seeman & Dmochowski (1975) reported that the ultrastructure of human tumour cells *in vitro* scraped or trypsinized from monolayers, lose most of their intercellular connections with retraction of the cytoplasm. Therefore this may result in a redistribution of cytoplasmic organelles. In contrast the anatomy of cells in organ culture fixed in the same way as biopsy tissue in theory is satisfactorily preserved.

Hormone production into the medium occurred throughout the culture period. This indicates optimal conditions in the *in vitro* system and compares well with the *in vivo* milieu concerning the two investigated basic functions: cell survival/cell morphology and hormone synthesis and release (physiological function). Good agreement existed between the preoperative endocrine activity and hormone production *in vitro*.

Studies are now in progress to analyse how the release of GH and PRL can be regulated in this *in vitro* system and correlated with ultrastructural characteristics.

ACKNOWLEDGEMENT

Supported by grant from Karolinska Institutet, the Swedish Medical Research Council (no. L-X 720) and the Swedish Society of Medical Sciences.

ZUSAMMENFASSUNG

Drei Arten von menschlichen Hypophysenadenomen –
zuwachshormonproduzierende, prolactinproduzierende

wohl wie endokrinologisch inaktive („chromophobe“) Tumore – wurden in ein *in-vitro*-System für Experimente implantiert. Nach einem Monat wiesen die überlebenden Hypophysenzellen beibehaltene Hormonaktivitäten und keine Dedifferenzierung der Zellcharakteristik auf. Während der ersten Wochen in den Kulturen existierte ein guter Parallelismus zwischen *in-vitro* und *in-vivo*-Zuständen was das Überleben der Zellen/Zellmorphologie und die physiologische Funktion/Freisetzung der Hormone betrifft.

REFERENCES

- Isidor, U., Gold, V., Mathews, N. & Brown, J. 1971 Human growth hormones in cultures of human pituitary tumours. *J. Neurosurg.* **34**, 741–748.
- Joss, E., Della Cava, L., Luft, R. & Roovete, A. 1966 Determination of human growth hormone in plasma by double antibody radioimmunoassay. *Acta Endoc. (Kbh)* **53**, 101–120.
- Guyda, H. J. 1975 Heterogeneity of human growth hormone and prolactin secreted *in vitro*: immunoassay and radioreceptor assay correlations. *J. Clin. Endocrinol. Metab.* **41**, 955–967.
- Gooder, C. G., Hall, C. S. G., Guyda, H., Robert, F. & Orwood, C. J. P. 1977 Human fetal pituitary in culture: hormone secretion and response to somatostatin, luteinizing hormone releasing factor, thyrotrophic releasing factor and dibutyryl cyclic AMP. *J. Clin. Endocrinol. Metab.* **45**, 73–85.
- Hamberger, C.-A. 1964 Transsphenoidal hypophysectomy. *Int. Radiology* **1**, 1–4.
- Matsukura, S., Kakita, T., Hirata, Y., Yoshida, H., Furukawa, M., Iwasaki, Y., Kato, Y. & Imura, H. 1977 Adenylate cyclase of GH and ACTH producing tumours of human: activation by non-specific hormones and other bioactive substances. *J. Clin. Endocrinol. Metab.* **44**, 392–397.
- Peillon, F., Gournache, M., Donsadon, M., Briand, A., Sevaux, D. & Pham-Huu-Trung, H. T. 1975 Organ culture of human somatotrophic pituitary adenomas: ultrastructure and growth hormone production. *Acta Endoc. (Kbh)* **79**, 17–229.
- Serfling, G. & Dimochowski, L. 1975 *Human tumour cells in vitro* (ed. J. Faig), pp. 395–436. Plenum Press, New York/London.
- M. Anshu M.D.
ENT Department
Karolinska Sjukhuset
S-10401 Stockholm
S. den

ULTRASTRUCTURAL FINDINGS OF THE NASAL MUCOSA OF "OZAENA" IN ATROPHIC RHINITIS

S Katırlıoğlu S Karatay T Erben
E Gürsoy and T Sunay

*From the Department of Otolaryngology and the Department of Histology and Embryology
Istanbul Faculty of Medicine University of Istanbul
Istanbul Turkey*

(Received December 11 1978)

Abstract: Alterations in the nasal mucous layer of atrophic rhinitis "Ozaena" patients have been investigated. The vast majority (99%) of these patients were women. Morphological findings in healthy nasal mucosa demonstrated the different functional stages of the glandular tissue cells with the healthy epithelium. On the other hand nasal mucosal material taken from the patients displayed prominent epithelial deterioration, decrease in and loss of cilia, increase in goblet cells with squamous epithelial metaplasia. A decrease in secretory granules and membrane deterioration in the apical region of the secretory cells was also clearly visible. It is possible to postulate that the ultrastructural changes seen in the secretory and storage cycles of glandular tissue of the nasal mucosa from patients seem to arise as a reaction to the superficial epithelial deterioration of the nasal mucosa together with the resulting deterioration of physiological conditions.

Ozaena is a frightful disease which upsets the whole life of a patient without being lethal. Mucosal atrophy and decrease in secretion causes a crust formation which fills up the nasal cavity, obstructs the nasal canal and discharges an offensive odour which disturbs the patients.

The first information on Ozaena was published by Kahler in 1921 and Lautenschlager gave a detailed description of this disease in 1927.

Roy (1915) reported that he had not encountered any cases of Ozaena among negroes nor have any Ozaena cases been reported in Arabs. Ozaena mainly occurs in members of the white and the yellow race. The disease is encountered in Spain, Greece, Poland, Russia and mainly Turkey with an inci-

dence rate of 2-4%. Ozaena still constitutes one of the major problems of rhinology despite the fact that much has been said and written about its etiology and its management.

Several theories regarding the etiology of Ozaena have been advanced: (a) the constitutional heredity theory, (b) the infection theory, (c) the neurovegetative theory, (d) the endocrine theory. However, since none of these theories has been validated, medical and surgical treatment has up to now only been based on the symptoms.

In addition to the clinical observations, there are some scanning and transmission electron microscopic findings which are mentioned in two studies (Mygind et al 1974), but these observations have been limited to the epithelial metaplasia in patients.

In the present study we were especially interested in evaluating the ultrastructural findings concerning the glands of the nasal mucosa, as well as epithelial modifications.

MATERIAL AND METHOD

We have carried out various investigations on Ozaena patients over a period of 20 years and we have observed that the vast majority of these patients are women. For this reason the material utilized in this investigation was obtained from women patients.

Mucosal samples of the inferior part of the conchae were obtained from 10 women—

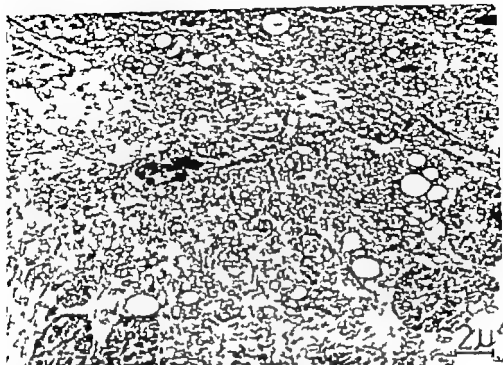

Fig. 1 (a) Electron micrograph of the nasal mucosa from the patient with atrophic rhinitis. Note the epithelial metaplasia of the columnar pseudostratified epithelium (a) into squamous stratified epithelium (b). Tonofilaments (T) and desmosome attachments (D) are seen in (b).

Fig. 2 Electron micrograph of the mucosa from patient with Ozena (c). Note the epithelial deterioration and loss of cellular membranes and microvilli in the apical region

of the epithelial cells. Also, the partially maintained cilia (cl) and haemorrhagic appearance are evident (b). Epithelial disturbance and groups of cilia (C) are demonstrable at higher magnification.

Fig. 3 Electron micrograph of the nasal mucosa of the ancha region taken from patient with Ozena. Note the increase in number of goblet cells arising in their secretory cycles.

ULTRASTRUCTURAL FINDINGS OF THE NASAL MUCOSA OF OZAENA IN ATROPHIC RHINITIS

S Katircioğlu S Karatay T Erbenli
E Gürsoy and T Sunay

*From the Department of Otolaryngology and the Department of Histology and Embryology
Istanbul Faculty of Medicine University of Istanbul
Istanbul Turkey*

(Received December 11 1978)

Abstract Alterations in the nasal mucous layer of atrophic rhinitis "Ozaena" patients have been investigated. The vast majority (99%) of these patients were women. Morphological findings in healthy nasal mucosa demonstrated the different functional stages of the glandular tissue cells with the healthy epithelium. On the other hand nasal mucosal material taken from the patients displayed prominent epithelial deterioration decrease in and loss of cilia, increase in goblet cells with squamous epithelial metaplasia. A decrease in secretory granules and membrane deterioration in the apical region of the secretory cells was also clearly visible. It is possible to postulate that the ultrastructural changes seen in the secretory and storage cycles of glandular tissue of the nasal mucosa from patients seem to arise as a reaction to the superficial epithelial deterioration of the nasal mucosa together with the resulting deterioration of physiological conditions.

Ozaena is a frightful disease which upsets the whole life of a patient without being lethal. Mucosal atrophy and decrease in secretion causes a crust formation which fills up the nasal cavity, obstructs the nasal canal and discharges an offensive odour which disturbs the patients.

The first information on Ozaena was published by Kahler in 1921 and Lautenschlager gave a detailed description of this disease in 1927.

Roy (1915) reported that he had not encountered any cases of Ozaena among negroes nor have any Ozaena cases been reported in Arabs. Ozaena mainly occurs in members of the white and the yellow race. The disease is encountered in Spain, Greece, Poland, Russia and mainly Turkey with an inci-

dence rate of 2-4%. Ozaena still constitutes one of the major problems of rhinology despite the fact that much has been said and written about its etiology and its management.

Several theories regarding the etiology of Ozaena have been advanced: (a) the constitutional heredity theory, (b) the infection theory, (c) the neurovegetative theory, (d) the endocrine theory. However, since none of these theories has been validated, medical and surgical treatment has up to now only been based on the symptoms.

In addition to the clinical observations, there are some scanning and transmission electron microscopic findings which are mentioned in two studies (Mygind et al 1974), but these observations have been limited to the epithelial metaplasia in patients.

In the present study we were especially interested in evaluating the ultrastructural findings concerning the glands of the nasal mucosa as well as epithelial modifications.

MATERIAL AND METHOD

We have carried out various investigations on Ozaena patients over a period of 20 years and we have observed that the vast majority of these patients are women. For this reason the material utilized in this investigation was obtained from women patients.

Mucosal samples of the inferior part of the conchae were obtained from 10 women.

normal and 8 suffering from Ozaena—under local anaesthesia, and were investigated electron microscopically with the aim of reaching a conclusion by comparing the normal and diseased mucous membranes.

Biopsy specimens of a size of 2 mm were fixed 1 hour at 4°C with buffered 1% osmium tetroxide (pH 7.3).

After dehydration in acetone the blocks were embedded in Vestopal W. Ultrathin sections were double stained with uranyl acetate and lead citrate and studied by JEOL 100 C electron microscope.

RESULTS

Our ultrastructural findings in healthy mucosa reflected different functional secretory phases with their granular endoplasmic reticulum (GER) and the Golgi complexes (Figs 4 and 6). Some of the glandular cells had an organelle poor lucid cytoplasm whereas some other cells were rich in secretory granules.

In material obtained from atrophic rhinitis patients, the concha mucosa showed epithelial destruction (Fig. 2a, b) decrease and loss of cilia, and increase in goblet cells (Fig. 3) as well as in squamous epithelial metaplasia (Fig. 1a, b). The glandular secretory cells are seen to have very active Golgi complexes but secretory granules were decreased at their apical region with varying number shape and density. In the apical parts of the cells facing the lumen destruction of the cytoplasmic membrane and depletion and even disappearance of microvilli have been observed (Figs 4 and 7).

DISCUSSION

As it is known from the literature knowledge various nasal mucosal changes of patients with Ozaena drew the attention. The most important of these changes were the transformation of the characteristic pseudostratified columnar epithelium into a squamous epithelium and the disturbance of the physiological medium. Moreover the deficiency of a protease inhib-

itor in the nasal secretion of atrophic rhinitis cases reported by Reichert & Hochstrasser (1971) might play an important role in the pathogenesis of the disease.

In addition to the epithelial metaplasia, our ultrastructural findings concerning the alterations of the glandular cells of the nasal mucosa material taken from the patients with Ozaena also showed some disturbance in the secretory stages in the glandular tissue.

In the light of these findings it is possible to suggest that the secretory and storage processes of the nasal glandular tissue taken from the patients with Ozaena are disturbed by alterations of physiological conditions caused by superficial epithelial transformations in these patients.

ZUSAMMENFASSUNG

Um in die Ätiologie der atrophischen Rhinitis ein Licht zu bringen, wurden elektronenmikroskopische Untersuchungen durchgeführt. Es wurde festgestellt, daß bei Patienten, die an atrophischer Rhinitis erkrankten unter entsprechenden physiologischen Bedingungen, an der Nasenschleimhaut Oberflächenveränderungen vorkamen. Besonders die Sekretfunktion der Nasendrüsen wurde auf ultrastruktureller Ebene verzeichnet.

REFERENCES

- Kabler O 1921 Zur operativen Behandlung der Ozaena. *Wien Med Woch* 71: 7055.
- Lausmann A 1977 Rhinitis atrophicans und Nasennebenhöhlen. *Z Hals-Nasen-Ohrenheilk* 19: 20.
- Mygind N, Thomsen J & Jorgensen M B 1974 Ultrastructure of the epithelium in atrophic rhinitis. Scanning electron microscopic studies. *Acta Otolaryngol (Stockh.)* 77: 439.
- Mygind N, Thomsen J & Jorgensen M B 1974 Ultrastructure of the epithelium in atrophic rhinitis. Transmission electron microscopic studies. *Acta Otolaryngol (Stockh.)* 78: 106.
- Reichert R & Hochstrasser H 1971 Proteasemilbi-terienmangel im Nasensekret des Ozaenakranken. *Arch Klin Exp Ohren Nasen Kehlkopfheilk* 70: 11.
- Roy J 1915 Die Ozaena bei den verschiedenen Rassen der Erde. *Ann Mal Ocul Larynx* 45: 733.

Prof Dr Safa Karatay
Department of Otolaryngology
Istanbul Faculty of Medicine
University of Istanbul
Caga-Topkapi
Istanbul
Turkey

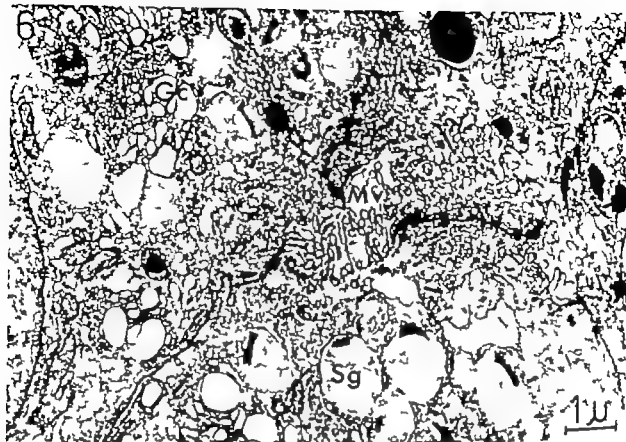

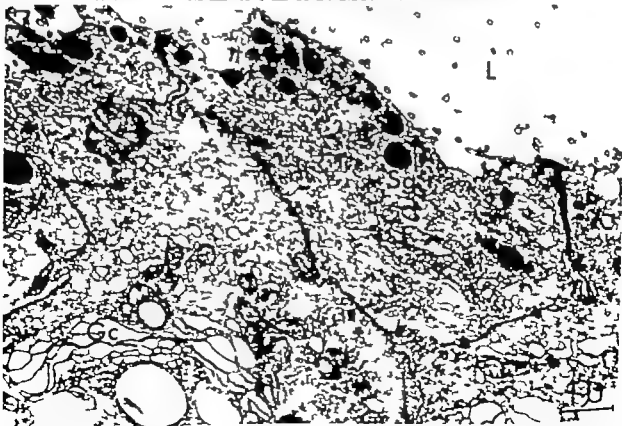

Fig 6 Electronmicrograph of the healthy mucosa of the cochlea. Note the secretory granules (Sg) and microvilli (Mv) in the apical region of the glandular cells. Also active Golgi complexes (Gc) are seen.

Fig 7 Electronmicrograph of the cochlea of atrophic

rhinitis patient. Note the decrease in secretory granules (Sg) and loss of microvilli with membrane deterioration of the apical cytoplasmic membrane. Also active Golgi complexes (Gc) are seen. L, lumen.

ing PBS by shaking. The material was fixed by adding Azur II nuclear stain in Grünwald/Giemsa, dissolved in PBS. After adding a coverglass the wet specimens were examined directly at 1250 \times magnification using oil immersion and differential interference contrast microscopy (DIC).

The discrimination of normal squamous epithelial cells from metaplastic or immature squamous cells took place according to routine histological criteria including the evaluation of relative sizes of nucleus and cytoplasm. (iii) the difficulty of distinguishing between metaplastic and immature cells in the individual cases all these cells were designated metaplastic for the purpose of this study. The amount of bacterial adherence to about squamous epithelial cells was registered: relative number of ciliated cells was also noted as well as the presence of any bacterial attachment.

The number of granulocytes in each field of vision was registered. In the brushings from adenoid surface we also noted the presence of keratin flakes.

Five of the adenoids were fixated in formaline (7%) embedded in paraffin wax and cut into thin sections. Staining for ultraviolet fluorescence microscopy was made with acryc orange at pH 7. The presence of bacteria on the adenoid surface and within the tissue was studied at 1250 \times magnification. Photomicrography confirmed the observations.

RESULTS

A great number of mature normal squamous epithelial cells were seen in the secretions obtained from the adenoid surface. Ciliated epithelial cells were present in 5 patients. In all cases large numbers of granulocytes were present. There was an average of 10-30 bacteria attached to each squamous epithelial cell. In the brushings from the soft palate large numbers of normal squamous epithelial cells were found. The average number of attached bacteria corresponded to the number of bac-

Table I Average number of bacteria attached to squamous epithelial cells in samples from three sites in the nasopharynx

Patient no.	Adenoid	Secretion	Soft palate
1	0	33	9
2	0	16	13
3	0.5	18	6
4	0	46	11
5	0	24	35
6	0.5	18	16
7	0	15	12
8	1.4	20	13
9	2	42	20
10	0	13	34

teria adhering to squamous epithelial cells in the secretions covering the adenoid surface (Table I). Ciliated cells were seen in all patients but one. Granulocytes were much less frequent than in the secretions covering the adenoid.

Ciliated epithelial cells were found in brushings from all adenoids. In 8 cases the yield also contained large amounts of metaplastic squamous epithelial cells. In 7 of these 8 cases keratinization was observed. Normal squamous epithelial cells on the other hand were found only very occasionally and then in samples from 4 patients. In these 4 cases bacteria were generally seen to attach to these cells. Attachment to metaplastic squamous epithelial cells from the adenoid surface was seen in 1 patient. Singular large coccoid bacteria were occasionally seen to adhere to keratin flakes. In only one case did a bacterium appear to be attached to a ciliated cylindrical cell. There were fewer granulocytes in the brushings from the adenoid surface than in the overlying layer of secretion.

The mature normal squamous epithelial cell had a microridge-covered surface whereas the cells, designated metaplastic cells in this study, showed a rough granular surface.

In the sections of adenoid tissue bacterial attachment to the adenoid surface was seen very infrequently. Thus in only one case were bacteria seen to adhere to the surface in cer-

BACTERIAL ADHERENCE TO EPITHELIAL CELLS IN THE NASOPHARYNX IN CHILDREN

C Lundberg and J Lönnroth

From the Department of Otolaryngology, Södersjukhuset, Stockholm, Sweden

(Received February 9 1979)

Abstract The presence of attached bacteria to epithelial cells from the nasopharyngeal surface of the soft palate from the adenoid surface and from the secretions covering the adenoid was studied in 10 children undergoing adenoidectomy. Large numbers of bacteria were seen to attach to mature normal squamous epithelial cells from the soft palate and in the secretions, whereas attachment to adenoid epithelial cells was rare. Using differential interference contrast microscopy, bacteria-carrying epithelial cells were seen to have their surface covered by microridges characteristic of normal mature squamous epithelial cells. Sections of adenoid tissue showed bacterial infiltration of adenoid tissue to be virtually non-existent in the patient group.

Bacterial adherence to epithelial cells as a possible pathogenic factor in infection is a rapidly growing field of study. In 1972 Gibbons & van Houte showed the cell and species specificity of various types of streptococci adhering to oral mucosal cells. Further studies have shown that bacterial adherence is a relevant factor in the pathogenesis of bacterial infections (Svanborg Edén et al. 1976). It has also been shown that cells from infection prone individuals may have a more pronounced tendency to attach to bacteria that *per se* are regarded as pathogenetic (Källénus & Winberg 1978).

An essential defence mechanism against the attachment of bacteria is IgA antibodies which are considered to aggregate bacteria and prevent their attachment to the mucosal cell surfaces (Williams & Gibbons 1972). The secretions themselves are also regarded as protective both because they constantly wash the mucosa and because of their molecular properties which may aid in preventing the penetra-

tion of antibody-coated bacteria to the mucosal surface (Magnusson 1978).

Numerous studies have shown the presence of stationary floras of pneumococci and *Haemophilus influenzae* in the nasopharynx, which makes the relevancy of bacterial attachment in this region an interesting study (Kamme et al. 1971). Our study concerned the distribution of bacteria on epithelial cells in the nasopharynx in children. The bacterial invasion of adenoid tissue was also examined. To facilitate this survey, new techniques were developed using nuclear stains and differential interference contrast microscopy on unfixed cell specimens.

MATERIAL AND METHODS

Ten children (age range 3-10 years) were examined in connection with adenoidectomy due to recurrent infections of the upper respiratory tract, otitis media and nasal obstruction.

After intubation the soft palate was retracted and the secretions covering the adenoid surface collected. Subsequently cells were brushed off the nasopharyngeal surface of the soft palate using a grooved metal hook.

After removal the adenoid was washed and rinsed thoroughly with phosphate-buffered saline solution (PBS). Cell brushings were taken from several sites of the adenoid surface under a preparation microscope.

All samples were suspended in PBS and washed three times by centrifugation at 1000 rpm for 8 minutes. After pouring off the supernatant the pellet was resuspended in the re-

Fig. 1

thelial cells was very contrasting and impressive. The implication of these observations is that bacterial attachment in the nasopharynx is cell-specific and almost invariably engages only normal squamous epithelial cells on the mucosa or in the nasopharyngeal secretions.

A conspicuous characteristic of normal mature squamous epithelial cells, in addition to well known cytological criteria, was the presence of microridges on the surface of these cells. The metaplastic epithelial cells on the other hand had a rough granular surface. This difference in surface structure between normal and metaplastic squamous epithelial cell has previously been reported only in studies on epithelial cells with scanning electron microscopy (Rubio & Kranz 1976). The present study shows that this difference between the two types of epithelial cell is not merely a difference in morphology. The surface structure of the epithelium is also related to the phenomena of bacterial attachment (Fig. 1).

The presence of normal mature squamous epithelial cells together with small epithelial cell on the soft palate lead to the conclusion that at least some of the small cells were immature normal cell. Brush specimens from the adenoid surface contained keratin flakes and small squamous epithelial cells but only very occasional mature normal squamous epi-

thelial cells with microridges. This indicates metaplasia of the columnar cells of the mucosal surface. However the small cells from both locations are indistinguishable and hence for the purpose of this study have been designated as metaplastic.

A large number of bacteria either attached to epithelial cells or free were present in the secretions covering the adenoid surface or filling the crypts and glandular ducts. Only in a very few instances were bacteria seen adjacent to the cell surfaces of the adenoid or in the epithelial cell layer itself. In no cases were bacteria observed in the lymph follicles. This implies that the contact between bacteria and the adenoid mucosal surface is often less intimate than could be expected.

In this context it is also essential to point out that large numbers of granulocytes were present in the secretions containing the great majority of bacteria. Granulocytes were less frequent in brushings from the adenoid surface and even fewer in the material from the soft palate. Further in sections of adenoid tissue granulocytes were very sparse in the epithelial layer except in occasional cases showing signs of inflammatory reaction within the mucosa. Taken together these observations imply that the inflammatory reaction as judged by the presence and location of bacteria and granulocytes generally takes place outside the adenoid i.e. in the secretions overlying the mucosal surface of the adenoid. However the reliability of this hypothesis must be weighed against the fact that none of the patients examined had a fulminant acute adenoiditis.

ZUSAMMENFASSUNG

Die Adhärenz von Bakterien an epitheliale Zellen der nasopharyngealen Oberfläche des weichen Gaumens und der Rachenmandel und an Zellen des Rachenmandel überziehenden Sekrets wurde bei 10 Kindern untersucht, die einer Adenoidektomie unterzogen. Eine grosse Bakterienmenge war an Plattenepithelzellen des weichen Gaumens und des Sekretionschleims gebettet. Eine Adhärenz an die Oberfläche der Rachenmandel gab es dagegen kaum. Mit der Normale-Optik konnten wir

tain areas. However, the surface structure of the cells in these areas could not be determined. In another case, small numbers of coccoid bacteria were seen within the epithelial layer which at these sites did not have an intact surface structure.

A large number of bacteria together with granulocytes were seen in some areas over the epithelial surface of one adenoid. At these sites the mucosa showed cellular detachment and granulocyte infiltration. Bacteria and granulocytes were also seen in the secretions of adenoid crypts and glandular ducts. In no case were bacteria seen within the lymph follicles.

DISCUSSION

The material of this study comprised 10 consecutive cases of adenoidectomy performed due to prolonged recurring infections of the upper respiratory tract complicated by otitis media and nasal obstruction. Therefore, when interpreting the results it must be taken into consideration that the material reflects pathological conditions in the nasopharynx and thus may differ from a healthy population.

Representative cell specimens are needed to determine the existence and amount of bacterial attachment to epithelial cells *in loco*. In this study ciliated epithelium, metaplastic squamous and only occasional isolated mature normal squamous epithelial cells were obtained from the surface of the adenoid. On the other hand, specimens taken from the nasopharyngeal surface of the soft palate consisted of large amounts of mature normal squamous epithelial cells with the addition of some ciliated epithelium and small squamous cells. The difference in cellular morphology depending upon where the specimens were taken shows that the technique used gives a selective and representative yield. This was also shown by comparing cells obtained from the surface of the adenoid with the cells observed in formalin fixated sections of the same adenoid. The impressions of the histology of the naso-

pharynx obtained in this study correspond well to the results of the en bloc sectioning technique used by Ali et al. in a study of nasopharyngeal histology in children and adults (Ali 1965, 1967; Friedmann et al. 1972).

When determining the extent of bacterial attachment *in vivo*, it is important that the cell yield obtained is affected as little as possible by the technique used. This demand was met by using DIC microscopy on unfixed cells suspended in buffered saline solution and staining with Azur II. By not fixing the cells, artefacts caused by shrinking and crystallization were avoided. This method facilitated the distinguishing of bacteria amongst epithelial cells and also permitted the discrimination of bacteria from granules and cellular inclusions similar to bacteria. Certain bacteria stained weakly or not at all with basic stains such as Azur II, possibly because they were in a stationary phase. Despite this, they were generally clearly visible with DIC microscopy.

It is often difficult to distinguish bacteria from cells in tissue sections when using ordinary histological staining techniques such as Gram stains. This difficulty can be overcome by staining with acridine orange and using ultraviolet fluorescence microscopy (Kronvall & Myhre 1977). A high degree of differentiation between bacteria and human cells is achieved when staining at an acid pH which causes the bacteria to fluoresce in orange while human cells and secretions stain in shades of green. By using this technique in the present study, bacteria could be identified in sections of adenoid tissue.

Only in very rare instances were bacteria seen to attach to metaplastic epithelial cells or to keratin flakes; the latter often with preserved cell configuration. Bacterial attachment to ciliated epithelial cells was seen only on one occasion which, however, consisted of one bacterium apparently adhering to one single cell out of many hundreds examined. Thus, the observation of large numbers of bacteria attached to normal squamous epi-



Fig. 2

bial cells was very contrasting and impressive. The implication of these observations is that bacterial attachment in the nasopharynx is cell-specific and almost invariably engages only normal squamous epithelial cells on the mucosa or in the nasopharyngeal secretions.

A conspicuous characteristic of normal mature squamous epithelial cells in addition to well known cytological criteria, was the presence of microridges on the surface of these cells. The metaplastic epithelial cells on the other hand had a rough granular surface. This difference in surface structure between a normal and metaplastic squamous epithelial cells has previously been reported only in studies on epithelial cells with sweep electron microscopy (Rubio & Krausz, 1976). The present study shows that this difference between the two types of epithelial cell is not merely a difference in morphology. The surface structure of the epithelium is also related to the phenomena of bacterial attachment (Fig. 1).

The presence of normal mature squamous epithelial cells together with small epithelial cells on the soft palate leads to the conclusion that at least some of the small cells were immature normal cells. Brush specimens from the adenoid surface contained keratin flakes and small squamous epithelial cells but only very occasional mature normal squamous epi-

thelial cells with microridges. This indicates metaplasia of the columnar cells of the mucosal surface. However the small cells from both locations are indistinguishable and hence for the purpose of this study have been designated as metaplastic.

A large number of bacteria, either attached to epithelial cells or free, were present in the secretions covering the adenoid surface or filling the crypts and glandular ducts. Only in a very few instances were bacteria seen adjacent to the cell surfaces of the adenoid or in the epithelial cell layer itself. In no cases were bacteria observed in the lymph follicles. This implies that the contact between bacteria and the adenoid mucosal surface is often less intimate than could be expected.

In this context, it is also essential to point out that large numbers of granulocytes were present in the secretions containing the great majority of bacteria. Granulocytes were less frequent in brushings from the adenoid surface and even fewer in the material from the soft palate. Further in sections of adenoid tissue granulocytes were very sparse in the epithelial layer except in occasional cases showing signs of inflammatory reaction within the mucosa. Taken together these observations imply that the inflammatory reaction as judged by the presence and location of bacteria and granulocytes generally takes place outside the adenoid, i.e. in the secretions overlying the mucosal surface of the adenoid. However the reliability of this hypothesis must be weighed against the fact that none of the patients examined had a fulminant acute adenoiditis.

ZUSAMMENFASSUNG

Die Adhärenz von Bakterien an epitheliale Zellen der nasopharyngealen Oberfläche des weichen Gaumens und der Rachenmandel und an Zellen der Rachenmandel überziehenden Sekrets wurde bei 10 Kindern untersucht, die einer Adenoidektomie unterzogen. Eine große Bakterennahme war an Plattenepithelzellen des weichen Gaumens und des Sekretionsrückflusses gefolgt. Exakte Adhärenz an die Oberfläche der Rachenmandel gab es dagegen kaum. Mit der Normarski-Optik konnten nur

tain areas. However, the surface structure of the cells in these areas could not be determined. In another case, small numbers of coccoid bacteria were seen within the epithelial layer which at these sites did not have an intact surface structure.

A large number of bacteria together with granulocytes were seen in some areas over the epithelial surface of one adenoid. At these sites the mucosa showed cellular detachment and granulocyte infiltration. Bacteria and granulocytes were also seen in the secretions of adenoid crypts and glandular ducts. In no case were bacteria seen within the lymph follicles.

DISCUSSION

The material of this study comprised 10 consecutive cases of adenoidectomy performed due to prolonged recurring infections of the upper respiratory tract complicated by otitis media and nasal obstruction. Therefore, when interpreting the results it must be taken into consideration that the material reflects pathological conditions in the nasopharynx and thus may differ from a healthy population.

Representative cell specimens are needed to determine the existence and amount of bacterial attachment to epithelial cells *in loco*. In this study ciliated epithelium, metaplastic squamous and only occasional isolated mature normal squamous epithelial cells were obtained from the surface of the adenoid. On the other hand, specimens taken from the nasopharyngeal surface of the soft palate consisted of large amounts of mature normal squamous epithelial cells with the addition of some ciliated epithelium and small squamous cells. The difference in cellular morphology depending upon where the specimens were taken shows that the technique used gives a selective and representative yield. This was also shown by comparing cells obtained from the surface of the adenoid with the cells observed in formalin fixated sections of the same adenoid. The impressions of the histology of the naso-

pharynx obtained in this study correspond well to the results of the en bloc sectioning technique used by Ali et al. in a study of nasopharyngeal histology in children and adults (Ali 1965, 1967; Friedmann et al. 1972).

When determining the extent of bacterial attachment *in vivo*, it is important that the cell yield obtained is affected as little as possible by the technique used. This demand was met by using DIC microscopy on unfixed cells suspended in buffered saline solution and staining with Azur II. By not fixing the cells, artefacts caused by shrinking and crystallization were avoided. This method facilitated the distinguishing of bacteria amongst epithelial cells and also permitted the discrimination of bacteria from granules and cellular inclusions similar to bacteria. Certain bacteria stained weakly or not at all with basic stains such as Azur II, possibly because they were in a stationary phase. Despite this, they were generally clearly visible with DIC microscopy.

It is often difficult to distinguish bacteria from cells in tissue sections when using ordinary histological staining techniques such as Gram stains. This difficulty can be overcome by staining with acridine orange and using ultraviolet fluorescence microscopy (Kronvall & Myhre 1977). A high degree of differentiation between bacteria and human cells is achieved when staining at an acid pH which causes the bacteria to fluoresce in orange while human cells and secretions stain in shades of green. By using this technique in the present study, bacteria could be identified in sections of adenoid tissue.

Only in very rare instances were bacteria seen to attach to metaplastic epithelial cells or to keratin flakes, the latter often with preserved cell configuration. Bacterial attachment to ciliated epithelial cells was seen only on one occasion which, however, consisted of one bacterium apparently adhering to one single cell out of many hundreds examined. Thus, the observation of large numbers of bacteria attached to normal squamous epi-



cells was very contrasting and intimate. The implication of these observations that bacterial attachment in the nasopharynx is cell-specific and almost invariably to only normal squamous epithelial cells in the mucosa or in the nasopharyngeal secretions.

A conspicuous characteristic of normal squamous epithelial cells in addition to all known cytological criteria, was the presence of microridges on the surface of the cells. The metaplastic epithelial cells on the other hand had a rough granular surface. This difference in surface structure between normal and metaplastic squamous epithelial cells has previously been reported only in studies on epithelial cells with scanning electron microscopy (Rubio & Kranz, 1976). The present study shows that this difference between the two types of epithelial cell is not only a difference in morphology. The surface structure of the epithelium is also related to the phenomena of bacterial attachment (Table 1).

The presence of normal mature squamous epithelial cells together with small epithelial cells on the soft palate leads to the conclusion that at least some of the small cells were immature normal cells. Brush specimens from the adenoid surface contained keratin flakes and small squamous epithelial cells but only very occasional mature normal squamous epi-

thelial cells with microridges. This indicates metaplasia of the columnar cells of the mucosal surface. However the small cells from both locations are indistinguishable and hence for the purpose of this study have been designated as metaplastic.

A large number of bacteria, either attached to epithelial cells or free, were present in the secretions covering the adenoid surface or filling the crypts and glandular ducts. Only in a very few instances were bacteria seen adjacent to the cell surfaces of the adenoid or in the epithelial cell layer itself. In no cases were bacteria observed in the lymph follicles. This implies that the contact between bacteria and the adenoid mucosal surface is often less intimate than could be expected.

In this context it is also essential to point out that large numbers of granulocytes were present in the secretions containing the great majority of bacteria. Granulocytes were less frequent in brushings from the adenoid surface and even fewer in the material from the soft palate. Further, in sections of adenoid tissue granulocytes were very sparse in the epithelial layer except in occasional cases showing signs of inflammatory reaction within the mucosa. Taken together these observations imply that the inflammatory reaction as judged by the presence and location of bacteria and granulocytes generally takes place outside the adenoid, i.e. in the secretions overlying the mucosal surface of the adenoid. However the reliability of this hypothesis must be weighed against the fact that none of the patients examined had a fulminant acute adenoiditis.

ZUSAMMENFASSUNG

Die Adhärenz von Bakterien an epitheliale Zellen der nasopharyngealen Oberfläche des weichen Gaumens und der Rachenmandel und an Zellen des die Rachenmandel überziehenden Sekrets wurde bei 10 Kindern untersucht, die einer Adenotomie unterzogen. Eine grosse Bakterienmenge war an Plattenepithelzellen des weichen Gaumens und des Sekretumschlammes gebettet. Eine Adhärenz an die Oberfläche der Rachenmandel gab es dagegen kaum. Mit der Nomarski-Optik konnten wir

tum areas. However, the surface structure of the cells in these areas could not be determined. In another case, small numbers of coccoid bacteria were seen within the epithelial layer which at these sites did not have an intact surface structure.

A large number of bacteria together with granulocytes were seen in some areas over the epithelial surface of one adenoid. At these sites the mucosa showed cellular detachment and granulocyte infiltration. Bacteria and granulocytes were also seen in the secretions of adenoid crypts and glandular ducts. In no case were bacteria seen within the lymph follicles.

DISCUSSION

The material of this study comprised 10 consecutive cases of adenoidectomy performed due to prolonged recurring infections of the upper respiratory tract complicated by otitis media and nasal obstruction. Therefore, when interpreting the results it must be taken into consideration that the material reflects pathological conditions in the nasopharynx and thus may differ from a healthy population.

Representative cell specimens are needed to determine the existence and amount of bacterial attachment to epithelial cells *in loco*. In this study, ciliated epithelium, metaplastic squamous and only occasional isolated mature normal squamous epithelial cells were obtained from the surface of the adenoid. On the other hand, specimens taken from the nasopharyngeal surface of the soft palate consisted of large amounts of mature normal squamous epithelial cells with the addition of some ciliated epithelium and small squamous cells. The difference in cellular morphology, depending upon where the specimens were taken, shows that the technique used gives a selective and representative yield. This was also shown by comparing cells obtained from the surface of the adenoid with the cells observed in formalin fixed sections of the same adenoid. The impressions of the histology of the naso-

pharynx obtained in this study correspond well to the results of the en bloc sectioning technique used by Ali et al. in a study of nasopharyngeal histology in children and adults (Ali 1965, 1967; Friedmann et al. 1972).

When determining the extent of bacterial attachment *in vivo*, it is important that the cell yield obtained is affected as little as possible by the technique used. This demand was met by using DIC microscopy on unfixed cells suspended in buffered saline solution and staining with Azur II. By not fixing the cells, artefacts caused by shrinking and crystallization were avoided. This method facilitated the distinguishing of bacteria amongst epithelial cells and also permitted the discrimination of bacteria from granules and cellular inclusions similar to bacteria. Certain bacteria stained weakly or not at all with basic stains such as Azur II, possibly because they were in a stationary phase. Despite this, they were generally clearly visible with DIC microscopy.

It is often difficult to distinguish bacteria from cells in tissue sections when using ordinary histological staining techniques such as Gram stains. This difficulty can be overcome by staining with acridine orange and using ultraviolet fluorescence microscopy (Kronvall & Myhre 1977). A high degree of differentiation between bacteria and human cells is achieved when staining at an acid pH which causes the bacteria to fluoresce in orange, while human cells and secretions stain in shades of green. By using this technique in the present study, bacteria could be identified in sections of adenoid tissue.

Only in very rare instances were bacteria seen to attach to metaplastic epithelial cells or to keratin flakes, the latter often with preserved cell configuration. Bacterial attachment to ciliated epithelial cells was seen only on one occasion which, however, consisted of one bacterium apparently adhering to one single cell out of many hundreds examined. Thus, the observation of large numbers of bacteria attached to normal squamous epi-



elial cells was very contrasting and impressive. The implication of these observations is that bacterial attachment in the nasopharynx is cell-specific and almost invariably engages only normal squamous epithelial cells in the mucosa or in the nasopharyngeal secretions.

A conspicuous characteristic of normal mature squamous epithelial cells in addition to well known cytological criteria, was the presence of microridges on the surface of these cells. The metaplastic epithelial cells on the other hand, had a rough granular surface. This difference in surface structure be-

tween normal and metaplastic squamous epithelial cells has previously been reported only in studies on epithelial cells with sweep electron microscopy (Rubio & Kranz 1976). The present study shows that this difference between the two types of epithelial cell is not merely a difference in morphology. The surface structure of the epithelium is also related to the phenomena of bacterial attachment (Fig. 1).

The presence of normal mature squamous epithelial cells together with small epithelial cells on the soft palate lends to the conclusion that at least some of the small cells were immature normal cells. Brush specimens from the adenoid surface contained keratin flakes and small squamous epithelial cells but only very occasional mature normal squamous epi-

thelial cells with microridges. This indicates metaplasia of the columnar cells of the mucosal surface. However the small cells from both locations are indistinguishable and hence for the purpose of this study have been designated as metaplastic.

A large number of bacteria either attached to epithelial cells or free were present in the secretions covering the adenoid surface or filling the crypts and glandular ducts. Only in a very few instances were bacteria seen adjacent to the cell surfaces of the adenoid or in the epithelial cell layer itself. In no cases were bacteria observed in the lymph follicles. This implies that the contact between bacteria and the adenoid mucosal surface is often less intimate than could be expected.

In this context it is also essential to point out that large numbers of granulocytes were present in the secretions containing the great majority of bacteria. Granulocytes were less frequent in brushings from the adenoid surface and even fewer in the material from the soft palate. Further in sections of adenoid tissue granulocytes were very sparse in the epithelial layer except in occasional cases showing signs of inflammatory reaction within the mucosa. Taken together these observations imply that the inflammatory reaction as judged by the presence and location of bacteria and granulocytes generally takes place outside the adenoid i.e. in the secretions overlying the mucosal surface of the adenoid. However the reliability of this hypothesis must be weighed against the fact that none of the patients examined had a fulminant acute adenoiditis.

ZUSAMMENFASSUNG

Die Adhärenz von Bakterien an epitheliale Zellen der nasopharyngealen Oberfläche des weichen Gaumens und der Rachenmandel und an Zellen des das Rachenmandel überziehenden Sekrets wurde bei 10 Kindern untersucht, die einer Adenoidektomie unterzogen. Eine grosse Bakterienmenge war an Plattenepithelzellen des weichen Gaumens und des Sekretumschleimes befestet. Etwas Adhärenz an die Oberfläche der Rachenmandel gab es dagegen kaum. Mit der Normanski-Optik konnten wir

feststellen, dass die Oberfläche der bakterientragenden Zellen mit Mikrofurchen versehen ist, was für normales reifes Plattenepithel charakteristisch ist. Untersuchungen von Schnittpräparaten der Rachenmandel zeigten, dass das Vorkommen von bakterieller Infiltration der Rachenmandelschleimhaut selten ist.

REFERENCES

- Alt, M. Y. 1965. Histology of the human nasopharyngeal mucosa. *J. Anat.* 99: 657.
- Alt, M. Y. 1967. Distribution and character of the squamous epithelium in the human nasopharynx. In *Cancer of the Nasopharynx*, pp. 138-146. Munksgaard, Copenhagen.
- Friedmann, I., Michaels, L., Gerwat, J. & Bird, E. S. 1972. The microscopic anatomy of the nasopharyngeal tonsil by light and electron microscopy. *J. Otorhinolaryngol.* 34: 195.
- Gibbons, R. J. & van Houte, J. 1971. Selective bacterial adherence to oral epithelial surfaces and its role as an ecological determinant. *Infect. Immun.* 3: 567.
- Karne, C., Lundgren, K. & Mårdh, P. A. 1971. The aetiology of otitis media in children. *Scand. J. Infect. Dis.* 3: 217.
- Kronvall, G. & Myhre, E. 1977. Differential staining bacteria in clinical specimens using acidine orange buffered at low pH. *Acta Pathol. Microbiol. Scand.* 85: 249.
- Källénius, G. & Winberg, J. 1978. Bacterial adherence: penurethral epithelial cells in girls prone to urinary tract infections. *Lancet* *ii*: 540.
- Magnusson, K. E. 1978. Personal communication.
- Rubio, C. A. & Kraus, I. 1976. The exfoliating cervical epithelial surface in dysplasia, carcinoma in situ and invasive squamous carcinoma. *Acta Cytol.* 2: 144.
- Svanborg-Edén, C., Jodal, U., Hanson, L. Å., Lindh, U. & Söhl, Åkerlund, A. 1976. Variable adherence: normal human urinary tract epithelial cells of *Escherichia coli* strains associated with various forms of urinary-tract infection. *Lancet* *ii*: 490.
- Williams, R. C. & Gibbons, J. 1972. Inhibition of bacterial adherence by secretory immunoglobulin A: mechanism of antigen disposal. *Science* 177: 697.

C. Lundberg, M.D.
Department of Otolaryngology
Södersjukhuset
S-100 64 Stockholm
Sweden

AMYLOIDOSIS OF THE LARYNX

Henrik Hellquist, Jan Olofsson Hannibal Sokjer and Lars M Ödkvist

*From the Departments of Pathology I Otolaryngology and Diagnostic Radiology
Lidingö University Hospital, S edra*

(Received November 13 1978)

AMYLOIDOSIS OF THE larynx is a rare disease occurring for less than 1% of all benign laryngeal cases. Three cases of this type of lesion are reported in the vocal cord, one of the false vocal cord and of the subglottis and trachea. In 2 of the patients amyloidosis was localized, while the third was later found also to have an epiglottic solitary plasmacytoma with amyloid deposits and in addition amyloidosis of the nasal cavity. However the amyloidosis in this case may still be regarded as being localized, as the histological examination and laboratory tests afforded no evidence of generalized disease. Amyloidosis of the larynx may be manifested as a localized tumour or as a diffuse infiltration. The symptoms and signs will of course depend on the site of the amyloid deposit. When the vocal cords are involved hoarseness may result, and this is the most prominent sign in the present cases. The treatment of laryngeal amyloidosis is primarily by endoscopic excision. Amyloid substance has specific staining properties. The Congo red reaction with green birefringence in polarized light and Fluorescein ABU using fluorescence microscopy are regarded as the most reliable staining reactions. Electron microscopy has revealed typical fibrillar structure of amyloid.

The pathogenesis of amyloidosis is unknown. This condition is characterized by extracellular deposits of a proteinaceous substance (Glenner & Page 1976). Amyloidosis was first described by Rokitsansky in 1842 and the term amyloidosis was coined by Virchow in 1851. The first report of a patient with laryngeal amyloidosis was published by Barrow & Neumann in 1875, since when several cases have been described. In a review article McAlpine & Fuller (1964) collected 177 cases. Another 17 have been reported from the Mayo Clinic (Ryan et al 1977). There are also many case reports (Stark & New 1949; Juselius & Nyberg, 1960; Vietz & Guralich 1964; Helmer

1968; Elischer & Lichtig 1970; Beasley 1971; Crifo 1973; Barnes & Zafar 1977).

To elucidate the pathogenesis and clinical behaviour of amyloidosis extensive studies have been carried out with the aid of for example electron microscopy and immunochemical techniques (Cohen 1967; Elischer & Lichtig 1970; Franklin & Zucker-Franklin 1972; Glenner et al 1972; Glenner & Terry 1974; Glenner & Page 1976; Karsner-Kupfer et al 1977). Amyloidosis can be either generalized—and then primary or secondary—or localized. The nature of amyloidosis is still an enigma, however.

Amyloidosis accounts for less than 1% of all benign laryngeal tumours. It occurs slightly more often in males and usually between the ages of 40 and 60 (Stark & New 1949; McAlpine & Fuller 1964). According to some reports the sites are in descending order of frequency the false vocal cords, aryepiglottic folds and the subglottic region (Leroux-Robert, 1962; D'Arcy 1972) but the report from the Mayo Clinic (Ryan et al 1977) gives the vocal cords as the most common location.

During the last 10 years 3 cases of laryngeal amyloidosis have been encountered in this hospital.

CASE REPORTS

Case 1 (Fig. 1 A, B)

History and clinical findings The patient, a woman now 77 years of age, sought medical attention in 1966 for hoarseness from which



Fig 1 (Case 1) (A) Conventional plain film lateral view. Subglottic swelling with extension down into the upper trachea (arrows) (B) Microlaryngoscopy. A diffuse subglottic swelling with intact overlying mucosa.



1A

tological examination of biopsy specimens yielded a diagnosis of amyloidosis. A blood-cell count, a bone marrow examination and liver and renal function tests disclosed no pathological features. ESR was 38 mm. Serum protein electrophoresis showed a slightly elevated gammaglobulin level. Chest radiographs and ECG registrations were unremarkable. Tongue and rectal biopsies disclosed no amyloid deposits.

The patient was readmitted in 1967 because of slowly increasing inspiratory difficulty and excisions were performed.

Ten years later there was again increasing inspiratory stridor. Radiological examination of the larynx and trachea showed marked soft tissue swelling of the subglottis and the upper 3 cm of the trachea (Fig 1A). The airway was restored by excisions through laryngo- and bronchoscopes (Fig 1B). New laboratory tests, including a fine needle biopsy of the abdominal fat, showed no evidence of generalized amyloidosis.

Pathological findings The histological examination of the excised tissue disclosed a loose connective tissue covered with ordinary

she had been suffering for the past year. Laryngoscopic examination revealed a subglottic swelling, especially posteriorly. His-

stratified columnar epithelium. Within connective tissue there were diffuse deposits of an amorphous substance staining evenly with Congo red. In polarized light a green birefringence was seen. In view of the fact that tongue and rectal biopsies, fine needle biopsy of the abdominal fat and other laboratory examinations disclosed no abnormality and no evidence of generalized disease, the amyloidosis was classified as localized.

2 (Fig 2A-B)

History and clinical findings. In 1973 the patient, a woman of 46, had paranasitis, and had been suffering from increasing hoarseness for about 2 months. Mirror laryngoscopy revealed swelling of the right false vocal cord. Radiological examination showed a smooth bulging of the cord and obliteration of the right ventricle (Fig. 2A). Histological examination of biopsy specimens yielded a diagnosis of amyloidosis, and further endoscopic excisions were performed using the operating microscope.

Micro-laryngoscopy (Fig. 2B) in 1974 and 1977 showed that the amyloid tumour extended down into the vocal cord muscle. The ESR, a blood-cell count, serum protein electrophoresis, liver and renal function tests and other laboratory examinations disclosed no abnormality. Rectal biopsy (1973) and a fine needle biopsy of the abdominal fat (1978) were both negative.

Pathological finding. Histological examination showed a stromal tissue fairly rich in mucinous glands and mononuclear leukocytes. Its surface was covered with a stratified squamous non-keratinized epithelium. Dispersed throughout the tissue was an amorphous substance staining with Congo red. The vessel walls and the basement membranes of the seromucous glands were partly involved.

Comment. As the laboratory examinations including the rectal and abdominal fat biopsies showed normal conditions with no signs

of generalized disease, the amyloidosis must be regarded as being localized.

Case 3 (Fig 3A-C)

History and clinical findings. The patient is a now 61-year-old man with a history of heavy cigarette smoking and abuse of alcohol. From 1966 to 1968 he noticed increasing hoarseness. Laryngoscopy (1968) showed a polypoid swelling of the right vocal cord. Histological examination of the excised tissue disclosed amyloidosis. The ESR, a blood-cell count and a bone marrow examination, serum protein electrophoresis, liver and renal function tests, urography, ECG, chest radiography and other laboratory tests revealed no evidence of pathological conditions. Cholecystography showed a solitary gall stone. Radiography visualized an opaque maxillary sinus. A Luc Caldwell operation disclosed a bilocular cyst. Skin, tongue and rectal biopsies were normal.

In 1969 a tumour of the upper surface of the soft palate was diagnosed. At histological examination a plasmacytoma with amyloid deposits was identified. Following radiotherapy (60 Gy) the tumour disappeared and there has been no sign of recurrence.

In 1969 and 1971 repeated radiological examinations of the skull, thorax, chest and pelvis showed no signs of myelomatosis.

In 1972 there were increasing laryngeal symptoms, and the radiological examination and the micro-laryngoscopy now showed a right glottic and subglottic tumour (Fig. 3A-B) and more of the amyloid tissue was excised.

In 1978 a polypoid, easily bleeding swelling of the right nasal cavity was noted and a histological diagnosis of amyloidosis was made. A fine needle biopsy of abdominal fat did not show any evidence of a generalized disease.

Pathological findings. The initial laryngeal polypoid lesion was covered with ordinary squamous epithelium. The submucous connective tissue was diffusely infiltrated with an amorphous substance surrounded by leukocytes. It stained with Congo red and showed



Fig 1 (Case 1) (A) Conventional plain film, lateral view. Subglottic swelling with extension down into the upper trachea (arrow). (B) Microlaryngoscopy. A diffuse subglottic swelling with intact overlying mucosa.



tological examination of biopsy specimens yielded a diagnosis of amyloidosis. A blood-cell count, a bone marrow examination and liver and renal function tests disclosed no pathological features. ESR was 38 mm. Serum protein electrophoresis showed a slightly elevated gammaglobulin level. Chest radiographs and ECG registrations were unremarkable. Tongue and rectal biopsies disclosed no amyloid deposits.

The patient was readmitted in 1967 because of slowly increasing inspiratory difficulty and excisions were performed.

Ten years later there was again increasing inspiratory stridor. Radiological examination of the larynx and trachea showed marked soft tissue swelling of the subglottis and the upper 3 cm of the trachea (Fig. 1A). The airway was restored by excisions through laryngoscopy and bronchoscopes (Fig. 1B). New laboratory tests, including a fine needle biopsy of the abdominal fat, showed no evidence of generalized amyloidosis.

Pathological findings. The histological examination of the excised tissue disclosed a loose connective tissue covered with ordinary

she had been suffering for the past year. Laryngoscopic examination revealed a subglottic swelling, especially posteriorly. His-

udo-stratified columnar epithelium. Within connective tissue there were diffuse deposits of an amorphous substance staining strongly with Congo red. In polarized light typical green birefringence was seen.

Comment In view of the fact that tongue and rectal biopsies, fine needle biopsy of the abdominal fat and other laboratory examinations disclosed no abnormality and no evidence of generalized disease, the amyloidosis is classed as localized.

Case 2 (Fig. 2A-B)

History and clinical findings In 1973 the patient, a woman of 46, had pansinusitis and had been suffering from increasing hoarseness for about 2 months. Mirror laryngoscopy revealed swelling of the right false vocal cord. Radiological examination showed a smooth bulging of this cord and obliteration of the right ventricle (Fig. 2A). Histological examination of biopsy specimens yielded a diagnosis of amyloidosis, and further endoscopic excisions were performed using the operating microscope.

Micro-laryngoscopy (Fig. 2B) in 1974 and 1977 showed that the 'amyloid tumour' extended down into the vocal cord muscle. The ESR, a blood-cell count, serum protein electrophoresis, liver and renal function tests and other laboratory examinations disclosed no abnormality. Rectal biopsy (1973) and a fine-needle biopsy of the abdominal fat (1978) were both negative.

Pathological findings Histological examination showed a stromal tissue fairly rich in seromucinous glands and mononuclear leukocytes. Its surface was covered with a stratified squamous non-keratinized epithelium. Dispersed throughout the tissue was an amorphous substance staining with Congo red. The vessel walls and the basement membranes of seromucinous glands were partly involved.

Comment As the laboratory examinations, including the rectal and abdominal fat biopsies, showed normal conditions with no sign

of generalized disease, the amyloidosis must be regarded as being localized.

Case 3 (Fig. 3A-C)

History and clinical findings The patient is a now 61 year-old man with a history of heavy cigarette smoking and abuse of alcohol. From 1966 to 1968 he noticed increasing hoarseness. Laryngoscopy (1968) showed a polypous swelling of the right vocal cord. Histological examination of the excised tissue disclosed amyloidosis. The ESR, a blood-cell count and a bone marrow examination, serum protein electrophoresis, liver and renal function tests, urography, ECG, chest radiography and other laboratory tests revealed no evidence of pathological conditions. Cholecystography showed a solitary gall stone. Radiography visualized an opaque maxillary sinus. A Luc Caldwell operation disclosed a bilocular cyst. Skin, tongue and rectal biopsies were normal.

In 1969 a tumour of the upper surface of the soft palate was diagnosed. At histological examination a plasmacytoma with amyloid deposits was identified. Following radiotherapy (60 Gy) the tumour disappeared and there has been no sign of recurrence.

In 1969 and 1971 repeated radiological examinations of the skull, thorax, chest and pelvis showed no signs of myelomatosis.

In 1972 there were increasing laryngeal symptoms and the radiological examination and the micro-laryngoscopy now showed a right glottic and subglottic tumour (Fig. 3A-B) and more of the amyloid tissue was excised.

In 1978 a polypous, easily bleeding swelling of the right nasal cavity was noted and a histological diagnosis of amyloidosis was made. A fine-needle biopsy of abdominal fat did not show any evidence of a generalized disease.

Pathological findings The initial laryngeal polypous lesion was covered with ordinary squamous epithelium. The submucous connective tissue was diffusely infiltrated with an amorphous substance surrounded by leukocytes. It stained with Congo red and showed

Fig 2 (Case 1) (A) Tomogram, a-p view. Bulging of the right false vocal cord and aryepiglottic fold with obliteration of the right ventricle (arrows) (B) Microscopy. Smooth swelling of the right false vocal cord with intact overlying mucosa.



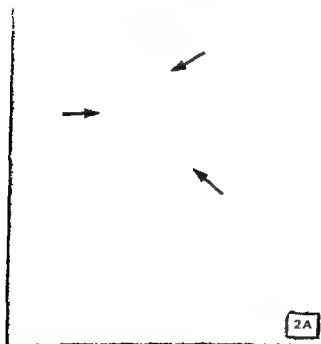

typical green birefringence when viewed in polarizing light but did not stain with PTAH. For the material examined later the histological findings were similar (Fig 3C).

The biopsy of the nasopharyngeal tumour was covered with columnar epithelium. The richly vascularized stroma was profusely in-

filtrated with atypical plasma cells. An amorphous substance staining positively with Congo red was also present.

The nasal polyp showed marked oedema with amyloid deposits.

Comment As the rectal tongue skin and abdominal fat biopsies were negative and the other laboratory tests disclosed no generalized disease, the amyloidosis was considered to be primary, being localized to the upper respiratory tract. It might be objected that there was also a solitary plasmacytoma, but there was no myelomatosis.

DISCUSSION

After more than a century's investigation the nature of the unique proteinaceous amyloid substance remains obscure. Electron micrographs show all amyloid to have the same basic fibrillar structure, with rigid and unbranched fibrils measuring 50–150 Å in diameter (Kyle & Bayrd 1975; Glenner & Page 1976). The length of the fibrils has been estimated at about 8000 Å (Kyle & Bayrd 1975). Chemical analysis has distinguished three chemical types of amyloid: one of immu-

Fig. 3 (Case 3). (A) Laryngogram, p-a view. Tumour of the right vocal cord with subglottic extension. (B) Macrolaryngoscopy. Swelling of the right vocal cord with tumour overlying mucosa. (C) Photomicrograph. Infiltration of an amorphous substance (amyloid), staining positively with Congo red, in the submucosa. It is intact overlying epithelium ($\times 370$). Inset: Brilliant green birefringence in polarized light ($\times 700$).

Fig 2 (Case 1) (A) Tomogram, a-p view. Bulging of the right false vocal cord and aryepiglottic fold with obliteration of the right cricoid (arrows). (B) Microtaryngoscopy. Smooth swelling of the right false vocal cord with intact overlying mucosa.



a typical green birefringence when viewed in polarizing light but did not stain with PTAH. For the material examined later the histological findings were similar (Fig 3C).

The biopsy of the nasopharyngeal tumour was covered with columnar epithelium. The richly vascularized stroma was profusely in-

filtrated with atypical plasma cells. An amorphous substance staining positively with Congo red was also present.

The nasal polyp showed marked oedema with amyloid deposits.

Comment. As the rectal tongue skin and abdominal fat biopsies were negative and the other laboratory tests disclosed no generalized disease, the amyloidosis was considered to be primary, being localized to the upper respiratory tract. It might be objected that there was also a solitary plasmacytoma, but there was no myelomatosis.

DISCUSSION

After more than a century's investigation the nature of the unique proteinaceous amyloid substance remains obscure. Electron micrographs show all amyloid to have the same basic fibrillar structure, with rigid and unbranched fibrils measuring 50–150 Å in diameter (Kyle & Bayrd 1975; Glenner & Page 1976). The length of the fibrils has been estimated at about 8000 Å (Kyle & Bayrd 1975). Chemical analysis has distinguished three chemical types of amyloid: one of immuno-

globulin origin one of unknown origin and the third apudamyloid (Pearse et al 1972 Glenner & Page 1976 Barnes & Zafar 1977). The amyloid fibrils associated with generalized primary amyloidosis and some forms of localized amyloidosis and those associated with plasma-cell dyscrasia are derived primarily from the aminoterminal (variable) region of a light chain of a homogeneous immunoglobulin (Glenner & Terry 1974 Glenner & Page 1976). The amyloid of unknown origin has fibrils not deriving from immunoglobulin; this type of amyloid is also found in secondary amyloidosis and the familial Mediterranean fever. The third type apudamyloid is associated with endocrine polypeptide tumours (Pearse et al 1972).

Congo red, the most commonly used staining reaction for amyloid, gives a bright red colour. In polarizing light an apple-green birefringence is obtained. These functional and polarization properties are due to the presence of β -pleated sheet fibrils (Glenner et al 1972). The presence of these fibrils is revealed by low angle X-ray diffraction, which is the third principal method (after light and electron microscopy) for identifying the amyloid substance (Kyle & Bayrd 1975). The Congo red reaction is sensitive and false positives and negatives are rare. Evidently still more sensitive, however, is Phorwhite BBU with even fewer false staining reactions (Waldrop et al 1973 Glenner & Page 1976). Crystal violet gives a positive metachromatic reaction. A new potassium permanganate technique for distinguishing between the chemical types of amyloid has been introduced by Wright et al (1977).

The majority of the numerous clinicopathological classifications of amyloidosis are modifications of that published by Symmers in 1956: (1) generalized secondary amyloidosis (amyloidosis associated with an identifiable predisposing disease), (2) generalized primary amyloidosis (no identifiable predisposing disease) and (3) localized amyloidosis. The larynx is rarely involved in generalized sec-

ondary amyloidosis and infrequently in generalized primary amyloidosis. The larynx is, however, the usual site for amyloidosis of the respiratory tract.

Amyloidosis within the larynx occurs in two forms: one of them tumour-like and the other displaying diffuse infiltration. The manifestations of the disease will, of course, depend on the site of the amyloid deposit; involvement of the vocal cords will result in hoarseness; subglottic involvement often leads to increasing inspiratory difficulty and in the case of supraglottic deposits the symptoms prompting the patient to seek medical attention may be more diffuse. The diagnosis is obtained on the basis of laryngoscopic and biopsy findings. Further information on the extent of the lesion may be provided by a radiological examination.

Four patterns of extracellular deposit of amyloid in the larynx may be distinguished: (1) amorphous random masses (?) in vessel walls, (2) in basement membranes of the seromucinous glands and (4) as hyaline rings in adipose tissue (Barnes & Zafar 1977). The amyloid tumour is, of course, not an actual neoplasm but rather a localized tumour-like swelling produced by the presence of the amyloid deposit in the submucosal tissue.

Two cases (cases 1 and 2) are both examples of localized amyloidosis. The third case (case 3) is questionable but is probably also to be regarded as localized amyloidosis of the respiratory tract since fairly exhaustive investigation established no evidence of generalized disease notwithstanding the presence of a solitary nasopharyngeal plasmacytoma.

In a patient with amyloidosis it is necessary to eliminate the possibility of a generalized disease. Among the laboratory tests and other methods that should be used to this end are the ESR, blood-cell count, bone marrow examination, serum protein electrophoresis, liver and renal function tests and chest radiography. The presence of ECG-anomalies may indicate cardiac amyloid deposits. Biopsy specimens should be taken from either the oral or preferably the rectal mucosa (Gafni &

CUFF PRESSURE AND MICROVASCULAR OCCLUSION IN THE TRACHEAL MUCOSA

An Intravital Microscopic Study in the Rabbit

O Stenqvist and U Bagge¹

*From the Laboratory of Experimental Biology, Department of Anatomy, University of Göteborg
and the Department of Anesthesiology Sahlgren Hospital Göteborg, Sweden*

(Received November 24 1978)

Abstract A method is described for the intravital microscopic observations of rabbit tracheal mucosa microcirculation during compression with thin transparent high-volume cuff. The cuff pressure (CP) required to cause complete ischemia in the mucosa over the cartilages was measured and correlation is found to the mean arterial blood pressure (MAP). Ischemia was not observed below CP-MAP ratios of 0.40 for untreated animals or below 0.44 for animals here the MAP had been elevated by adrenalin. However marked reduction of the microvascular blood flow was present at lower CP-MAP ratios 0-0.3 both at MAP of 75 mmHg corresponds to cuff pressures of 15-20 mmHg. It is therefore advocated that endotracheal cuff pressures are kept below these values to avoid ischemic tissue injury.

It is generally accepted that a major cause of tracheal mucosal damage after endotracheal intubation is the ischemia resulting from the pressure which the cuff exerts on the tracheal wall. To avoid or minimize such trauma the so-called low pressure-high volume cuff has been introduced. One of the advantages with this type of cuff is the possibility it affords to control the pressure applied on the tracheal wall. It is not known exactly however how such a cuff influences the tracheal mucosa microcirculation in different parts of the wall or at what cuff pressures ischemia occurs.

The aim of the present study was to make observations of the tracheal mucosa microcirculation when subjected to pressure from a very thin and pliable high volume cuff and also to find out whether there is any correlation between the cuff pressure level at which ischemia occurs and the arterial blood pressure.

This paper describes a method developed for direct microscopic observation of the tracheal mucosa microcirculation in rabbits using a transparent cuff. The cuff pressures required to cause ischemia have been measured and subjected to statistical analysis.

MATERIAL AND METHODS

Twelve domestic rabbits weighing 2.5-4 kg were used. Anesthesia was induced by intramuscular injection of Hypnorm[®] Vet (Leo Sweden) 0.7 ml/kg b wt and then maintained by repeated i.m. injections.

The trachea was exposed by careful dissection and two ventral holes were made one distal to ensure free airways and one (8×4 mm) just below the larynx for observations as described in detail in a previous report (Stenqvist et al 1978). The animals were breathing spontaneously and the body temperature was kept at 37°C by heating blanket. The mean arterial blood pressure (MAP) was monitored with a mercury manometer connected to a catheter in a mid-car artery.

During the experiments the animals were kept leaning slightly sideways so that the microcirculation on the lateral wall of the trachea could be observed. The tracheal wall was trans-illuminated with a 24 V 250 W halogen lamp the light being transmitted through a flexible fibre-optics bundle and a plexiglass rod with a 45° mirrored bevel at the end. Observations were made with a Leitz stereo

- Jones N F, Hilton P J, Tighe J R & Hobbs J R. 1972. Treatment of "primary" renal amyloidosis with melphalan. *Lancet* ii 616.
- Juselius H & Nyberg W. 1960. Primary amyloidosis of the larynx. *Acta Otolaryngol* (Stockh) 52: 79.
- Kaiser Kupfer M I, McAdam K P W J & Kuwabara, T. 1977. Localized amyloidosis of the orbit and upper respiratory tract. *Am J Ophthalmol* 84: 771.
- Kyle R. A & Bayrd E D. 1975. Amyloidosis. Review of 236 cases. *Medicine* 54: 271.
- Leroux Robert, J. 1962. Tumeurs amyloïdes du larynx. *Ann Otolaryngol* (Paris) 79: 249.
- McAlpine J C & Fuller A P. 1964. Localized laryngeal amyloidosis: a report of a case with a review of the literature. *J Laryngol* 78: 296.
- Pearse A G E, Ewen S W B & Polak J M. 1972. The genesis of apudamyloid in endocrine polypeptide tumours. Histochemical distinction from immunamyloid. *Virchows Arch (Zellpathol)* 10: 93.
- Rokitansky K F V. 1842. In *Handbuch der Pathologischen Anatomie*. Vol 3. Braumüller & Siedel Vienna (cited by Glenner & Page 1976).
- Ryan, R. E, Pearson B W & Welland L. H. 1977. Laryngeal amyloidosis. *Trans Am Acad Ophthalmol Otolaryngol* 84: 877.
- Stark D B & New G B. 1949. Amyloid tumors of the larynx, trachea or bronchi. A report of 15 cases. *Am Otol* 58: 117.
- Symmers W St. C. 1956. Primary amyloidosis. A review. *J Clin Pathol* 9: 187.
- Vieta, L. J & Guralich E R. 1964. Laryngeal involvement in amyloidosis. *Arch Otolaryngol* 79: 490.
- Virchow R. 1851. Bau und Zusammensetzung der Corpora amyacea des Menschen. *Verh Phys Med Ges Würzburg* 2: 51 (cited by Glenner & Page 1976).
- Waldrop F S, Puchtler H & Valentine L S. 1971. Fluorescence microscopy of amyloid. Using mixed illumination. *Arch Pathol* 95: 37.
- Westermarck, P & Stenkvist, B. 1973. A new method for the diagnosis of systemic amyloidosis. *Arch Intern Med* 133: 522.
- Wright, J R, Calkins E. & Humphrey R. L. 1977. Potassium permanganate reaction in amyloidosis. Histologic method to assist in differentiating forms of the disease. *Lab Invest* 36: 774.

Jan Olof son, M.D

Department of Otolaryngology
Linköping University Hospital
S-581 85 Linköping
Sweden

Table 1 Cuff pressure (CP) causing complete ischemia over cartilages related to mean arterial blood pressure (MAP)

Expt no.	CP mmHg		MAP mmHg	CP:MAP	
	Aver mmHg	Range		Aver mmHg	Range
1	33.3	30-35	75	0.44	0.40-0.47
	52.5	50-55	80	0.66	0.63-0.69
3	55.8	50-60	80	0.70	0.50-0.75
4	34	30-35	70	0.49	0.41-0.50
5	34	30-40	75	0.46	0.40-0.53
6	38.3	35-45	70	0.55	0.50-0.64
7	35.8	35-40	75	0.48	0.46-0.53
	54	45-60	100*	0.54	0.45-0.60
8	35.8	35-40	70	0.51	0.50-0.57
	40.0	40-45	90*	0.56	0.44-0.61
9	33.3	30-35	65	0.51	0.46-0.54
	65.0	60-70	110*	0.56	0.50-0.61
10	42.5	35-50	75	0.57	0.47-0.67
	67.5	60-75	100*	0.68	0.60-0.75
11	39.1	35-45	70	0.56	0.50-0.64
	45.0	40-50	90*	0.50	0.44-0.56
1	42.5	30-50	75	0.57	0.40-0.67
	78.3	75-85	135	0.6	0.60-0.68

* Blood pressure elevated by adrenalin

0.0221 $p < 0.001$ for the animals treated with adrenalin) as calculated with the Spearman rank correlation test. Complete ischemia over the cartilages was not seen below a CP-MAP ratio of 0.40 for untreated animals or below 0.4 for adrenalin treated animals.

While complete ischemia over the cartilages as obtained at fairly low cuff pressures, the microcirculation between the cartilages was usually little affected at these pressure levels. Thus a cuff pressure above the estimated systolic blood pressure often had to be applied to achieve complete circulatory standstill in these regions.

DISCUSSION

The study shows that for the microcirculation over the cartilages there is a correlation between the cuff pressure (CP) causing complete mucosal ischemia and the mean arterial blood pressure (MAP). This correlation was consistent also when the blood pressure was elevated by adrenalin.

To obtain circulatory standstill between the cartilages on the other hand usually very high cuff pressures which could not be related to the blood pressure had to be used. These different cuff effects over and between the cartilages agree with previous observations by Nordin et al (1977) and Galoob et al (1977) although it should be remarked that apparently other types and qualities of cuffs were used in those studies.

The explanation of the phenomenon ought to be found in the fact that even if a very thin and pliable cuff is used which closely drapes the entire mucosa instead of bridging the intercartilaginous spaces as a less pliable cuff would, the mucosa between the cartilages will not be compressed but merely pushed laterally as there is little counteracting force from the tissue around the trachea. Thus in respect to influences on the intercartilaginous microcirculation there will be little difference between a high volume-low pressure cuff and a low volume-high pressure cuff.

In this study we have established that total ischemia will occur in the tracheal mucosa over the cartilages at cuff pressures of about 40% of the MAP. Our observations indicate however that significant disturbances in the nutritional blood flow of the mucosa occur at CP-MAP ratios which are well below 0.40. Thus we observed that the blood flow over the cartilages was usually much reduced already at cuff pressures of 15-20 mmHg which in the typical case of an MAP of 75 mmHg corresponds to a CP-MAP ratio of 0.2-0.3. Against this background we strongly support the recommendation previously put forward by Nordin et al (1977) that the pressure in endotracheal cuffs should not be raised above about 70 mmHg, in order to minimize the risk of ischemic tissue injury. Furthermore since it is the tissue overlying the cartilages which is most compressed and also first damaged during cuffing (Cooper & Grillo 1969; Hilding 1971) it is important that the length of the high volume-low pressure cuffs should be kept as short as possible so as to

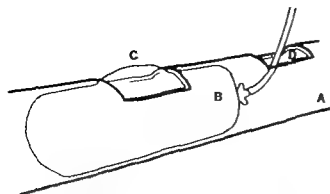

Fig. 1 Schematic drawing of trachea with inflated cuff. A: Tracheal wall B: cuff with tubing to pressure gauge C: observation hole D: respiratory opening.

microscope (Model RS) using magnifications $\times 12.5$, $\times 25$ and $\times 50$.

Cuffs were made from transparent very pliable polyethylene sheets 0.011 mm thick which were welded into cylinders about 3 cm long and with diameters varying between 5 and 10 mm to fit the various sizes of the tracheas. The cuff diameter was always selected to be slightly larger than the inner diameter of the trachea in order to simulate a low pressure-high volume cuff. Further no pressure would be required to stretch the cuff ascertaining that when the cuff was inflated the same pressure as in the cuff could be assumed to act on the tracheal wall.

The cuff was connected to a polyethylene tube (PK 240 Kifa) which was brought into the trachea through the observation hole and then out through the distal respiratory opening until the cuff was appropriately positioned in the observation area (Fig. 1). The cuff was inflated from a calibrated air-driven pressure gauge self-compensating for leakages in the system. To avoid fogging of the cuff a continuous air flow was allowed through the cuff by a small leak at the end.

Test procedure

Before the cuff was placed in the trachea the microcirculation was observed for about 30 minutes to check that there were no major disturbances of the microcirculation. After the cuff had been placed in the trachea a clearly

visible area over one cartilage and its adjacent intercartilaginous spaces was selected for observation. The cuff pressure was then increased stepwise by 5 mmHg at a time from 0–125 mmHg each pressure level being held for about 10 seconds. This procedure was repeated six times at about one minute intervals in each animal. The experiments were performed in such a way that the person making the microscopic observations could not know the actual cuff pressure. The point of ischemia was defined as the state when no circulation could be observed in any vessel over the cartilages.

In 6 animals the blood pressure was elevated by intravenous injection of adrenalin (0.3–0.7 ml) whereafter the same procedure as that described above was repeated.

RESULTS

The mean arterial blood pressures (MAP) and the cuff pressures (CP) which cause complete ischemia over the cartilages are presented in Table I and Fig. 2. The correlation between CP and MAP is highly significant ($r=0.4651$, $p<0.001$ for the untreated animals and $r=$

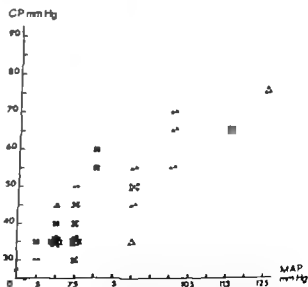

Fig. 2 Plots of the cuff pressures (CP) causing complete ischemia over the cartilages at different mean arterial pressures (MAP). ● = untreated animals, ▲ = blood pressure elevated by adrenalin.

STUDIES OF THE EFFECT OF PERORAL FENYLPROPANOLAMIN ON THE FUNCTIONAL SIZE OF THE HUMAN MAXILLARY OSTIUM

R. Aust B Drettner and H Falck

From the Department of Otolaryngology University Hospitals of Uppsala and Huddinge S edm

(Received January 8 1979)

Summary The effect of peroral fenylpropanolamin on the functional size of the human maxillary ostium was studied in 20 patients suffering from acute rhino-sinusitis. The size of the maxillary ostium as measured by manometric procedure over a 1-hour period. During the introduction of known airflow into the sinus for short time the pressure increase was compared with manograms obtained by model experiments. The introduction of the capsules into the maxillary sinus caused swelling of the mucosa in the ostium in the placebo group and usually also in the group receiving fenylpropanolamin. but, after 60 minutes, the latter group had a more functional ostial size greater than the initial one. These differences were not statistically significant. This seems to be the first objective study of the size of the ostium in the human paranasal sinuses during treatment with peroral decongestant.

The normal maxillary ostium in man is a tubular canal connecting the maxillary sinus to the middle meatus of the nasal cavity. The average diameter of this canal is 2.5 mm corresponding to a cross-section area of 5 mm² (Aust & Drettner 1974) and has an average length of 8 mm. In some humans however there are one or more accessory ostia present.

The ostial canal(s) is lined with respiratory ciliated epithelium. This mucosal membrane is well vasculated with a rich network of veins. The mucosa of the nose, the paranasal sinuses and the ostia have a pronounced tendency to become swollen when irritated by mechanical, chemical, infectious or allergenic agents, narrowing the passage through the nose and the ostia, thus hindering both the ventilation and drainage of the paranasal sinuses. Treatment with the purpose of reducing mucosal swelling in the upper respiratory tract, for example in the ostia, is consequently given in

various diseases such as acute rhino-sinusitis. Since nasal drops containing decongestants are not recommended for more than a period of 10 days and as they sometimes hardly penetrate to the ostia, perorally administered decongestants are widely used. The effect on the nasal patency of such peroral treatment alone (Roth et al., 1977) or in combination with antihistamine (Aschan 1974) has been objectively verified but so far there has been no objective assessment concerning the effect of peroral decongestants on the patency of the ostia in the paranasal sinuses in man. Fenylpropanolamin is one commonly used peroral sympathomimeticum either alone or in combination with antihistamine. It has the same decongestive effect as ephedrine but has less effect on the central nervous system. The aim of this work is to investigate experimentally the effect of fenylpropanolamin on the size of the maxillary ostium in living man with rhino-sinusitis.

MATERIAL

Twenty patients, 8 women and 12 men aged 16-56 years, all showing symptoms of acute rhino-sinusitis, were investigated concerning the size of the maxillary ostium before and after medication with either fenylpropanolamin or placebo. Only those persons where the maxillary ostium was patent during ordinary respiration were included. This evaluation was performed by simple manometric measurement of the maxillary sinus during nasal breathing (Drettner 1965).

interfere with as few cartilages as possible a large cuff volume should rather be obtained by a large diameter

ZUSAMMENFASSUNG

Es wurde eine Methode für vitalmikroskopische Studien von der terminalen Strombahn der Schleimhaut der Kaninchentrachea während Kompression mit einer großen und sehr dünnwandigen Schlauchmanschette beschrieben. Es liegt ein Zusammenhang zwischen dem Druck der Schlauchmanschette (cuff pressure CP) der totale Ischämie und Trachealknorpeln produziert und dem Blutdruck (mean arterial blood pressure MAP) vor Totale Ischämie wurde nie unter einer CP-MAP Quote von 0.40 beobachtet. Deutliche Störungen in der Zirkulation der terminalen Strombahn wurde jedoch an einer CP-MAP-Quote von 0.2—0.3 (entsprechend einer CP von 15–20 mmHg an einer MAP von 75 mmHg) beobachtet. Es wurde deshalb vorgeschlagen, daß der Druck einer Schlauchmanschette niemals dieses Niveau erreichen soll um ischämische Schleimhautschädigungen in der Trachea zu vermeiden.

ACKNOWLEDGEMENT

This study was supported by grants from the Faculty of Medicine University of Göteborg, the Medical Society

of Göteborg, Wilhelm och Martina Lundgrens Vetenskapsfond, the Swedish Society of Medical Science (Carrus Tryggers Minnesfond) and the Swedish Medical Research Council (project no. B77 L-X-00663-1°C).

REFERENCES

- Cooper J D & Grillo H C 1969 The evolution of tracheal injury due to ventilatory assistance through cuffed tubes. *Ann Surg* 169 934
- Galoob H D, Norris C W & Toledo P S 1977 In vivo observation of the tracheal microcirculation in dogs. *Ann Otol* 87 704
- Hilding A C 1971 Laryngotracheal damage during intratracheal anesthesia. *Ann Oto Rhinol Laryngol* 80 565
- Nordin U, Lindholm C E & Wolgast M 1977 Blood flow in the rabbit tracheal mucosa under normal conditions and under the influence of tracheal intubation. *Acta Anaesth Scand* 21 81
- Stenqvist O, Bagge U & Nilsson A 1978. The tracheal mucosa microvasculature and microcirculation. Intra-vital microscopic observations in rabbits and a histologic study in man. *Acta Otolaryngol* (Stockh). in press

O Stenqvist M.D.
Department of Anatomy
University of Göteborg
S-400 33 Göteborg 33
Sweden

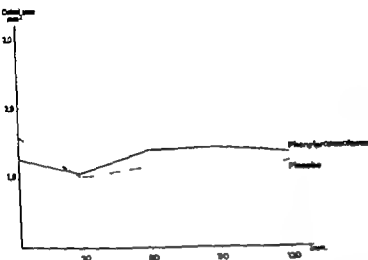

Fig. 2 The functional size of the maxillary ostium (expressed as cross-sectional area in mm²) in 50 patients with acute rhino-sinusitis. Double-blind test with administration of 100 mg fenylpropanolamin or placebo. The results are given as the mean values.

maxillary ostium was measured after 30, 60, 90 and 120 minutes. During these 2 hours the patient remained in the same position on the couch.

To get an idea of the long-term effect of the drug the patients were given 100 mg fenylpropanolamin twice daily or placebo twice daily for 7 days in a double-blind procedure. The patients were asked to complete a form each day in which they recorded their subjective experience of any effect on their symptoms from the administered medicine. Furthermore the patients were asked to describe side effects if any. Together with the drugs used in the experiments the patients were given antibiotics (V-penicillin 0.8 mg \times)

but already after 60 minutes the mean ostial size had exceeded the original value and remained at that level during the following hour. The dispersion was great and the differences between the two groups were not statistically significant at any of the time points during the observation period.

Long-term observation

None of the parameters recorded by the patients concerning symptoms from the nose and paranasal sinuses showed any difference between the two groups during the 7 days of treatment. Neither did side effects attributable to the treatment show any differences between the two groups.

RESULTS

Short-term observation

The mean value of the functional size of the ostium before the administration of the tablets was somewhat bigger in the placebo group than in that receiving fenylpropanolamin (Fig. 1).

The mean ostial size decreased initially in the placebo group and did not recover the original value during the 2-hour observation period. The group receiving fenylpropanolamin had a small initial decrease in ostial size

DISCUSSION

The maxillary ostium and other ostia of paranasal sinuses play an important role in the pathophysiology of sinusitis. The mucosal lining of the ostium which swells easily can rapidly alter the ventilation and the drainage of the paranasal sinuses and thus in a short time change the environment for microorganisms dwelling in these cavities. It has not earlier been possible in living man to measure changes in the functional size caused by irritation and/or medication.

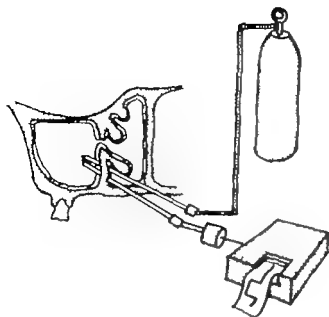

Fig 1 The method for measuring of the functional size of the human maxillary ostium. Two cannulas are introduced through the inferior meatus into the maxillary sinus after topical anaesthesia without any decongestive effect. By pressure recording from each cannula separately during respiration it can be checked that the ostium is patent and that the cannulas are not situated in the mucosa. One cannula is then used for introduction of an airstream of known airflow (1, 4 or 6 l/min) for a few seconds. The other cannula is used for pressure recordings from the sinus. The pressure increase is compared with the results of nomograms obtained by measurements in a model with different ostial size.

METHODS

The size of the maxillary ostium in living man was investigated according to a previously described method (Aust & Drettner 1974) whereby two cannulas are introduced into the maxillary sinus as shown in Fig 1. Xylocaine spray without any decongestant was used as anaesthesia. One of the cannulas was connected to a manometer (EMT 31) and a recorder (Mingograph no. 34) and the other was connected to a tube with compressed air and a flow meter. Model experiments in which the maxillary sinus was replaced by a syringe with a variable opening to simulate the ostium showed that a small airflow introduced into the sinus gave a measurable pressure rise in the investigated antrum related to the ostial size but independent of the antral volume.

From the model experiments a nomogram was constructed showing the relationship between airflow, antral pressure rise and ostial size. From this nomogram the size of the ostium in human experiments could be calculated from the flow of air introduced into the sinus and the resulting antral pressure rise recorded with the manometer and the Mingograph connected to the sinus via the cannula.

We could not judge whether the investigated sinus had only one ostium or if there were any accessory ostia present. Therefore we called the manometrically measured size of the ostium or ostia 'the functional size of the maxillary ostium'.

The effect of fenylpropanolamin on the functional size of the maxillary ostium in patients with acute rhino-sinusitis was studied in a double-blind test. The patients who were randomly given perorally either fenylpropanolamin or placebo were investigated both regarding short and long term effects.

Experimental procedure

After a clinical routine investigation and roentgenography of the maxillary sinuses the patient was placed on a couch in a semi-recumbent position.

The experiment started with the introduction of two cannulas through the lower middle nasal meatus into the maxillary sinus. The patency of the cannula and the ostium was tested when the patient breathed first quietly and then heavily through the nose. The respiratory pressure changes were recorded first from one cannula and then from the other demonstrating that the two cannulas as well as the ostium were patent and thus allowing the manometric method for measuring the ostial size to be used without any risk of air embolism.

The initial functional size of the maxillary ostium was measured according to the method described and immediately thereafter 100 mg fenylpropanolamin or placebo was administered perorally. The functional size of the

VASOPRESSIN FOR BLEEDING FROM THE HEAD AND NECK

M. Bende and K. Flisberg

From the Department of Ear, Nose and Throat, Central Hospital, Helsingborg, Sweden

(Received March 27, 1979)

Abstract Extensive bleeding from the head and neck sometimes presents a therapeutic problem. Ten patients with this type of haemorrhage have been treated with continuous vasopressin infusion for 1-3 days. Haemostasis was quickly established in eight cases. No serious side effects were noted. Infusion of vasopressin has a rapid beneficial effect on haemorrhage from branches of the external carotid artery.

For the control of serious epistaxis, various types of tamponade and antifibrinolytic agents have been recommended (Pettersson 1974). Nasal tamponade is accompanied by inconvenience and discomfort for the patient. It is painful to insert, prevents normal breathing and may cause local infection. If the tamponade fails, the supplying artery may have to be ligated, e.g. the external carotid artery or the internal maxillary artery (Chandler & Serrins 1965).

Because it can be hard to locate the exact point of bleeding and there are multiple anastomoses in the nose one sometimes has to ligate several different vessels (Shaheen 1970).

With bleeding from the tonsils or post-tonsillectomy one usually has to ligate vessels in the tonsillar bed. To achieve permanent haemostasis the external carotid artery may need to be ligated. These measures may lead to increased risk during intubation, especially of aspiration of blood into the lungs.

Other causes of serious bleeding from the external carotid include facial injuries, tumours, post-adenoidectomy and dental extraction. There is no single, simple method of controlling bleeding from the head and neck.

The aim of this investigation was to determine whether vasopressin would be useful in such situations.

Vasopressin causes vasoconstriction by acting directly on the smooth muscle of the vessels. There is a simultaneous decrease in the coronary blood flow. Vasopressin should therefore probably not be used on patients with serious angina pectoris and recent myocardial infarction.

Vasopressin has been used locally to reduce bleeding and to prolong the effect of local anaesthesia (Klingenstrom et al. 1967).

Angiographic and haemodynamic studies on dogs have shown that vasopressin shunts the bloodflow from the external to the internal carotid artery (Nylander 1967, Ericsson 1971). It has not been established whether the same shunt mechanism is present in man.

In patients with moderate and mild haemophilia and von Willebrand's disease vasopressin induces a marked rise in autologous Factor VIII which is haemostatically effective, providing that adequate plasma concentrations are attained (Mannucci et al. 1977).

Synthetic vasopressin has therefore several favourable properties for the treatment of bleeding from the head and neck.

MATERIAL AND METHOD

Ten patients with uncontrolled bleeding from branches of the external carotid artery have been treated with continuous infusion of vasopressin in physiological saline. Two patients were given 40 IU ornithine-8-vasopressin

In all experiments we found that the functional size of the maxillary ostium was reduced within the first half hour after the introduction of the cannulas into the maxillary sinus. This reduction in ostial size was probably a result of mechanical irritation on the nasal and antral mucosa caused by the two cannulas introduced through the lower nasal meatus. This reduction persisted in the placebo group during at least 2 hours while the group receiving active medication had a less pronounced and briefer reduction in size changing to a larger ostium than originally after one hour. However the differences were too small to be significant.

ACKNOWLEDGMENT

This work was supported by the Swedish Medical Research Council (Project 749).

ZUSAMMENFASSUNG

Der Effekt einer oralen Zuführung von Fenylpropanolamin an der funktionellen Größe des Kieferhöhlenostiums wurde an 70 Patienten mit akuter Rhinosinusitis studiert. Die Größe des Kieferhöhlenostiums wurde mit manometrischer Methode unter einer Zweistundenperiode gemessen. Unter Einführung eines Luftstromes in die Kieferhöhle während einer kurzen Zeit wurde die Druckerhöhung durch eine andere Kanüle in der Kiefer

höhle gemessen und das Resultat mit einem Nomogramm verglichen, welches man von einem Modellversuch erhielt. Das Einführen der Kanüle in die Kieferhöhle verursachte eine Schleimhautanschwellung im Ostium der Placebogruppe und namentlich auch in der Gruppe, die Fenylpropanolamin erhielt. Nach 60 Minuten hatte die spätere Gruppe einen Durchschnittswert für die funktionelle Ostiumgröße, die größer war als die ursprüngliche. Diese Unterschiede waren doch statistisch nicht signifikant. Dies scheint das erste objektive Studium der Ostiumgröße in der Kieferhöhle des Menschen während einer Behandlung mit peroralen abschwellenden Mitteln zu sein.

REFERENCES

- Aschan G 1974 Decongestion of nasal mucous membranes by oral medication in acute rhinitis. *Acta Otolaryngol* (Stockh) 77 433.
- Aust R & Drettner B 1974 The functional size of the human maxillary ostium in vivo. *Acta Otolaryngol* (Stockh) 78 432.
- Drettner B 1965 The permeability of the maxillary ostium. *Acta Otolaryngol* (Stockh) 60 304.
- Drettner B & Aust R 1974 Plethysmographic studies of the blood flow in the mucosa of the human maxillary sinus. *Acta Otolaryngol* (Stockh) 78 299.
- Roth R P, Cantekin E I, Bluestone C H, Welch R M & Cho Y W 1977 Nasal decongestant activity of pseudoephedrine. *Ann Otol Rhinol Laryngol* 76 235.
- M.D. Borge Drettner
ENT Department
Huddinge Hospital
S 141 86 Huddinge
Sweden

VASOPRESSIN FOR BLEEDING FROM THE HEAD AND NECK

M. Bende and K. Flinberg

From the Department of Ear, Nose and Throat, Central Hospital, Helsingborg, Sweden

(Received March 77 1979)

Abstract Excessive bleeding from the head and neck sometimes presents a therapeutic problem. Ten patients with this type of haemorrhage have been treated with continuous vasopressin infusion for 1-3 days. Haemostasis was quickly established in eight cases. No serious side effects were noted. Infusion of vasopressin has rapid, beneficial effect on haemorrhage from branches of the external carotid artery.

For the control of serious epistaxis various types of tamponade and antifibrinolytic agents have been recommended (Peterson 1974). Nasal tamponade is accompanied by inconvenience and discomfort for the patient. It is painful to insert, prevents normal breathing and may cause local infection. If the tamponade fails, the supplying artery may have to be ligated e.g. the external carotid artery or the internal maxillary artery (Chandler & Semms, 1965).

Because it can be hard to locate the exact point of bleeding and there are multiple anastomoses in the nose one sometimes has to ligate several different vessels (Shaheen 1970).

With bleeding from the tonsils or post-tonsillectomy one usually has to ligate vessels in the tonsillar bed. To achieve permanent haemostasis the external carotid artery may need to be ligated. These measures may lead to increased risk during intubation, especially of aspiration of blood into the lungs.

Other causes of serious bleeding from the external carotid include facial injuries, tumours, post-adenoectomy and dental extraction. There is no single, simple method of controlling bleeding from the head and neck.

The aim of this investigation was to determine whether vasopressin would be useful in such situations.

Vasopressin causes vasoconstriction by acting directly on the smooth muscle of the vessels. There is a simultaneous decrease in the coronary blood flow. Vasopressin should therefore probably not be used on patients with serious angina pectoris and recent myocardial infarction.

Vasopressin has been used locally to reduce bleeding and to prolong the effect of local anaesthesia (Klingenström et al. 1967).

Angiographic and haemodynamic studies on dogs have shown that vasopressin shunts the bloodflow from the external to the internal carotid artery (Nylander 1967, Ericsson 1971). It has not been established whether the same shunt mechanism is present in man.

In patients with moderate and mild haemophilia and von Willebrand's disease vasopressin induces a marked rise in autologous Factor VIII which is haemostatically effective, providing that adequate plasma concentrations are attained (Mannucci et al. 1977).

Synthetic vasopressin has therefore several favourable properties for the treatment of bleeding from the head and neck.

MATERIAL AND METHOD

Ten patients with uncontrolled bleeding from branches of the external carotid artery have been treated with continuous infusion of vasopressin in physiological saline. Two patients were given 40 IU ornithine-8-vasopressin

In all experiments we found that the functional size of the maxillary ostium was reduced within the first half hour after the introduction of the cannulas into the maxillary sinus. This reduction in ostial size was probably a result of mechanical irritation on the nasal and antral mucosa, caused by the two cannulas introduced through the lower nasal meatus. This reduction persisted in the placebo group during at least 2 hours while the group receiving active medication had a less pronounced and briefer reduction in size changing to a larger ostium than originally after one hour. However the differences were too small to be significant.

ACKNOWLEDGMENT

This work was supported by the Swedish Medical Research Council (Project 749).

ZUSAMMENFASSUNG

Der Effekt einer oralen Zuführung von Fenylpropantolan an der funktionellen Größe des Kieferhöhlenostiums wurde an 20 Patienten mit akuter Rhinosinusitis studiert. Die Größe des Kieferhöhlenostiums wurde mit manometrischer Methode unter einer Zweistundenperiode gemessen. Unter Einführung eines Luftstromes in die Kieferhöhle während einer kurzen Zeit wurde die Druckerhöhung durch eine andere Kanüle der Kiefer-

höhle gemessen und das Resultat mit einem Nociogram verglichen welches man von einem Modellversuch erhielt. Das Einführen der Kanüle in die Kieferhöhle verursachte eine Schleimhautanschwellung im Ostium der Placebogruppe und initial auch in der Gruppe die Fenylpropantolan erhielt. Nach 60 Minuten hatte die spätere Gruppe einen Durchschnittswert für die funktionelle Ostiumgröße die größer war als die ursprüngliche. Diese Unterschiede waren doch statistisch nicht signifikant. Dies scheint das erste objektive Studium der Ostiumgröße in der Kieferhöhle des Menschen während einer Behandlung mit peroralen abschwellenden Mitteln zu sein.

REFERENCES

- Aachan G 1974 Decongestion of nasal mucous membranes by oral medication in acute rhinitis. *Acta Otolaryngol* (Stockh) 77 433
- Aust R & Drettner B 1974 The functional size of the human maxillary ostium in vivo. *Acta Otolaryngol* (Stockh) 78 432
- Drettner B 1965 The permeability of the maxillary ostium. *Acta Otolaryngol* (Stockh) 60 304
- Drettner B & Aust R 1974 Plethysmographic studies of the blood flow in the mucosa of the human maxillary sinus. *Acta Otolaryngol* (Stockh) 78 59
- Roth R P, Cantekin E, I Bluestone C, H Welch H M & Cho Y W 1977 Nasal decongestion activity of pseudoephedrine. *Ann Otol Rhinol Laryngol* 76 235
- M D Borge Drettner
ENT Department
Hudding Ho ptal
S 14186 Hudd ge
Sw den

the head and neck (Klingenström et al 1976 Nylander 1967 Ericsson 1971 Mannucci et al 1977).

In the present series haemorrhage was controlled in 8 of 10 patients. The lack of effect in one patient (no 6) might have been because the bleeding originated from the ethmoidal vessels. Patient no 7 stopped bleeding relatively late. The patient suffered from arteriosclerosis which might have impaired the ability of the vessels to constrict. The investigation has shown that vasopressin infusion is a simple and effective method of achieving haemostasis. The treatment can be started promptly and can be given concurrently with other therapy.

ZUSAMMENFASSUNG

Blutungen im Hals-Nasen-Bereich sind zuweilen schwer zu kontrollieren. Gewöhnlicherweise ist der Blutungsherd am An der A. carotis externa. Wir haben versucht, solche Blutungen mit kontinuierlicher Infusion von "Vasopressin" zu behandeln, wobei gute Resultate in acht von zehn Fällen erreicht wurden. Die Infusion von

Vasopressin erwies sich also sowohl einfach als auch effektive Behandlungsmethode.

REFERENCES

- Chandler J R. & Serrins A. J 1965 Transarterial ligation of the internal maxillary artery for epistaxis. *Laryngoscope* 75 1151-1159.
- Ericsson H F 1971 Hemodynamic effects of vasopressin. *Acta Chir Scand Suppl.* 414.
- Klingenström, P., Nylen, H & Wessermarck, L. 1967 A clinical comparison between adrenalin and octapressin as vasoconstrictors in local anaesthesia. *Acta anaesthesiol Scand* 11 35-42.
- Mannucci, P M. et al 1977 1-deamino-8-D-arginine vasopressin. A new pharmacological approach to the management of haemophilia and von Willebrand disease. *Lancet* Vol 1 869-872.
- Nylander G 1967 Vascular response to vasopressin as reflected in angiography. *Acta Radiol Suppl.* 266.
- Peterson, B. 1974 A clinical study with special reference to fibrinolysis. *Acta Otolaryngol (Stockh), Suppl.* 317.
- Sheehan, O 1970 Studies of the nasal vasculature and the problems of arterial ligation for epistaxis. *Ann R Coll Surg Engl* 47 30-44.
- K. Flisberg M.D.
ENT Department
Central Hospital
S-25187 Helsingborg
Sweden

Table I Results of vasopressin infusion for control of haemorrhage

Patient no	Age/sex	Diagnosis	Time until bleeding stopped (min)	Duration of treatment (h)	Result
1	17/♂	Posterior epistaxis	5	48	Effective
2	26/♂	Post tonsillectomy bleeding	10	48	Effective
3	28/♀	Post-dental bleeding	5	4	Effective
4	52/♂	Posterior epistaxis	10	7	Effective but discontinued
5	34/♂	Posterior epistaxis	5	24	Effective
6	44/♂	Posterior epistaxis	45	64	Ineffective
7	80/♀	Posterior epistaxis	45	45	Effective
8	41/♂	Posterior epistaxis	5	37	Effective
9	10/♂	Post tonsillectomy bleeding	15	4	Effective
10	54/♀	Posterior epistaxis	10	30	Effective

(POR-8 Sandoz) on the first day and 20 IU on subsequent days. The remaining 8 patients received between 60 and 120 IU lysine-vasopressin (Postacton Ferring) daily. Initially the infusion rate was maximal until the patients became pale and complained of abdominal pain. The infusion rate was then slowed but kept as fast as the patient could tolerate.

Occasionally haemorrhages developed in association with coughing or exertion. The infusion rate was then increased. The treatment was started during active bleeding in every case, continued for a maximum of 3 days and terminated promptly.

Conventional therapeutic regimens had been used unsuccessfully in 7 of the patients for between one hour and 10 days prior to the administration of vasopressin. These regimens included compression, tamponade and anti-fibrinolytic drugs. In the 2 post tonsillectomy patients and one patient with posterior epistaxis, vasopressin was used as a first line of treatment.

Every patient was given antifibrinolytic agents. One patient also received vitamin K because alcoholic induced liver disease was suspected.

RESULTS

One of the 10 patients in the study (no. 6) had repeated epistaxis in spite of the infusion

(Table I). Another patient (no. 7) did not stop bleeding for 45 min. The same patient developed fresh bleeding 15 days after the treatment was completed. The remaining 8 patients had a good response but one patient (no. 4) subsequently had to cease the treatment because of delirium tremens. Two patients were chronic alcoholics (nos. 4 and 6).

Side effects noted which restricted the rate of infusion were colicky abdominal pain and diarrhoea. When the infusion was slowed these effects were no longer a problem. The antidiuretic effect of vasopressin usually resulted in a compensatory polyuria after the treatment. Two patients (nos. 8 and 7) developed pleural effusions which resorbed spontaneously and quickly.

DISCUSSION

Haemorrhage from the head and neck may be difficult to control. Usually the bleeding originates from branches of the external carotid artery; rarely is the bleeding from the ethmoidal arteries which arise from the internal carotid artery. It would be a significant advance if a simple method could achieve haemostasis without the need for tamponade or ligation. Previous investigations have suggested that vasopressin has several different effects that would be useful for haemostasis of



Fig. 1 Section from the removed parotid gland in case A, showing squamous cell carcinoma surrounded by con-

nective tissue with Thorotrast granules (H and E, 190).

operation was performed on December 19 1974. Biopsies now showed definite malignancy and total parotidectomy was done together with radical neck dissection on the right. Recurrence was diagnosed by exploratory biopsies in April 1975 and the patient died in May 1977. Autopsy was not performed.

Case B

A 49-year-old woman was admitted in February 1976 with a tumour in the left parotid gland. In 1931 at the age of 5 the patient had experienced relapsing swelling of the left parotid gland. A diagnosis of chronic parotitis was suggested and sialography was carried out using 1 ml Thorotrast®. In 1941 an operation of unknown nature had been performed on the gland. From 1966 she developed sensations in the left parotid region and a small tumour in the gland. However the tumour remained unchanged until 1975 when partial left-sided

facial nerve paralysis of peripheral type and further growth of tumour were noticed.

On admission a firm immobile indolent cystic tumour was found. It was ill-defined and about the size of a hazel nut. Clinically there was a strong suspicion of malignancy and a biopsy taken on February 77 showed squamous cell carcinoma. On March 15 1976 the patient underwent total parotidectomy which was not entirely radical however. In June 1978 after a period with pain surgical exploration revealed a large local recurrence and the patient was referred for radiation and cancer chemotherapy.

Pathology

Microscopic investigation of paraffin sections routinely stained with hematoxylin-eosin and by the method of van Gieson-Hansen showed squamous cell carcinomas, a type of tumour rarely found in the parotid gland. As no tu-

CARCINOMA OF THE PAROTID GLAND FOLLOWING SIALOGRAPHY WITH THOROTRAST®

Report of Two Cases

Maja Nielsen Reidar Albrechtsen Niels Jon Johnsen and Jakob Visfeldt

From the Departments of Pathology and ENT Rigshospitalet Copenhagen Denmark

(Received February 5 1979)

Abstract Two cases are presented of malignant tumour of the parotid gland following sialography with Thorotrast® 28 and 45 years previously Both cases were histologically established as squamous cell carcinoma and the presence of Thorotrast® in the tumours was confirmed by autoradiography It is suggested that the tumours may have developed from metaplastic ductal epithelium after many years of exposure to the alpha radiation from Thorotrast deposits in the gland

Colloidal thorium dioxide was introduced as a radiological contrast medium about 1928 (Mitchell 1973) The most important preparation Thorotrast® was widely used in Denmark during the years 1935 to 1947 (Faber 1973) It was used mainly for cerebral angiography but also (though rarely) for sialography It is well known that after intravascular injection Thorotrast® remains in the body as deposits in the liver spleen bone marrow and other organs of the reticuloendothelial system Serious late toxic effects ascribed to Thorotrast developing many years after its administration have been established by studies of comprehensive Thorotrast series (Faber 1973) It appeared that Thorotrast carriers had an increased incidence of liver tumours liver cirrhosis leukaemias and aplastic anaemias (e.g. Faber 1967 1973 Visfeldt & Poulsen 1972)

We present here 2 cases of carcinoma of the parotid gland which could be regarded as late effects of Thorotrast® used in sialography So far these cases both squamous cell carcinomas are the only ones published

CASE REPORTS

Case A

A 59-year-old woman was admitted in January 1974 with a tumour in the right parotid gland The tumour had been present for many years without significant growth During the month before admission she developed severe pain around the ear and slowly progressing facial paralysis Her past history included sialography of the right parotid gland performed in 1946

Examination revealed a firm indolent mass the size of a hazel nut in the right parotid region It was ill defined and appeared to be deeply fixed There was partial right facial nerve paralysis of the peripheral type Fine needle biopsy yielded only peripheral blood Malignant transformation of a pleomorphic adenoma in the parotid gland was suspected and the first operation was performed on January 10 1974 The gland was infiltrated by dense tumour like tissue so that the main trunk of the facial nerve could not be isolated. Two biopsies were sent for frozen section and the diagnosis was connective tissue with conspicuous pigment without evidence of malignancy The operation was therefore discontinued However the facial nerve paralysis progressed slowly and in 5 months had become total At clinical examination no tumour growth was demonstrable until 10 months after the first operation At that time a rapidly growing tumour developed in the region A new



Fig. 1 Section from the removed parotid gland in case A, showing squamous cell carcinoma surrounded by con-

nective tissue with Thorotrast granules (H and E, 150x).

operation was performed on December 19 1974. Biopsies now showed definite malignancy and total parotidectomy was done together with radical neck dissection on the right. Recurrence was diagnosed by exploratory biopsies in April 1975 and the patient died in May 1977. Autopsy was not performed.

Case B

A 49-year-old woman was admitted in February 1976 with a tumour in the left parotid gland. In 1931 in the age of 5 the patient had experienced relapsing swelling of the left parotid gland. A diagnosis of chronic parotitis was suggested and sialography was carried out using 1 ml Thorotrast®. In 1942 an operation of unknown nature had been performed on the gland. From 1966 she developed sensations in the left parotid region and a small tumour in the gland. However the tumour remained unchanged until 1975 when partial left-sided

facial nerve paralysis of peripheral type and further growth of tumour were noticed.

On admission a firm, immobile, indolent, cystic tumour was found. It was ill-defined and about the size of a hazel nut. Clinically there was a strong suspicion of malignancy and a biopsy taken on February 27 showed squamous cell carcinoma. On March 15 1976 the patient underwent total parotidectomy which was not entirely radical, however. In June 1978 after a period with pain surgical exploration revealed a large local recurrence and the patient was referred for radiation and cancer chemotherapy.

Pathology

Microscopic investigation of paraffin sections routinely stained with hematoxylin-eosin and by the method of van Gieson-Hansen showed squamous cell carcinomas—a type of tumour rarely found in the parotid gland. As no tu-

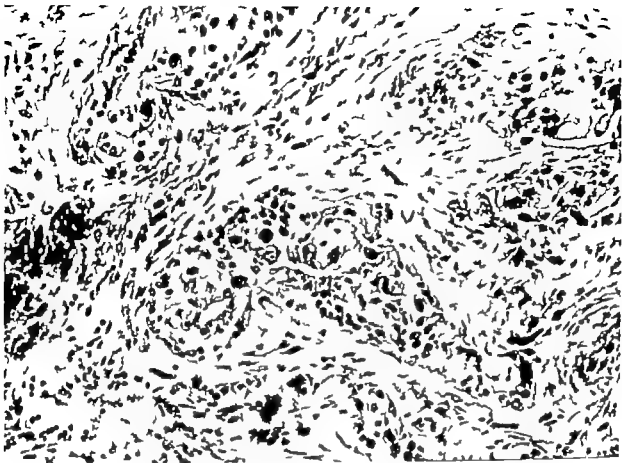

Fig 2 Section from the tumour in case B showing squamous cell carcinoma with Thorotrast® deposits in

the connective tissue surrounding nests of tumour cells (H and E $\times 250$)

mour was present in other sites the tumours are considered primary parotid neoplasms

Case A

Biopsies from the parotid region at the first exploration showed no remaining normal gland structures—only dense connective tissue with thick collagen bundles, which in many places showed hyaline transformation. Inconspicuous vessels were found without thrombosis or inflammation. The collagen bundles were interspersed with brown pigment both extracellularly and in the cytoplasm of macrophages. Stainings of the pigment for iron and melanin proved negative. There was no evidence of malignancy. The diagnosis was connective tissue with pigment presumably Thorotrast®, and this was confirmed by autohistoradiography.

Sections from the parotid gland removed

11 months later showed poorly differentiated squamous cell carcinoma with a low degree of keratinization. Thorotrast® deposits were localized in the dense connective tissue in the immediate vicinity of the tumour cell infiltrates (Fig 1). There was no tubule formation. Autohistoradiography was performed. EM-examination was not done.

Case B

Histological examination of the first biopsy material showed no preserved parotid gland structures—only connective tissue infiltrated by well differentiated squamous cell carcinoma. Abundant brown pigment compatible with Thorotrast® was found in the vicinity of the tumour tissue extracellularly as well as in the cytoplasm of the macrophages. Stainings of the pigment for iron and melanin were negative.

Fig. 3 Aggregates of electron-dense granular material of varying size representing Thorotrast deposits ($\times 1000$)

When removed the parotid gland appeared firm, sclerotic and pale. Histological sections showed that the whole gland had been replaced with hyalinized connective tissue infiltrated by a well differentiated squamous cell carcinoma showing varying degrees of keratinization. Areas of focal necrosis were present. There were no duct like structures. In this case too Thorotrast² deposits were observed in the collagen bundles surrounding the nests of tumour cells (Fig. 2). Some vessels showed arteries obliterans.

The tumour tissue was divided into $\times 3$ mm pieces fixed in 5% glutaraldehyde in isotonic cacodylate buffer (pH 7.5) post-fixed in osmium tetroxide dehydrated in alcohol and embedded in Vestopal W. Ultrathin sections were made from selected areas and stained with magnesium uranyl acetate lead

citrate and examined in a Zeiss 10A. Auto-historadiography was performed.

Electron microscopy revealed that most of the tissue was acellular and composed of a collagenous stroma in which aggregates of an electron-dense granular material of varying size could be seen representing characteristic Thorotrast deposits (Fig. 3). Intermingled between these deposits remaining cytoplasmic organelles were found. Thorotrast deposits were also observed in areas surrounding epithelial tumour like cells (Fig. 4).

Quantitative measurements of the content of thorium or the intensity of radiation were not attempted.

DISCUSSION

The two case reports indicate that Thorotrast² when retained in the parotid gland after



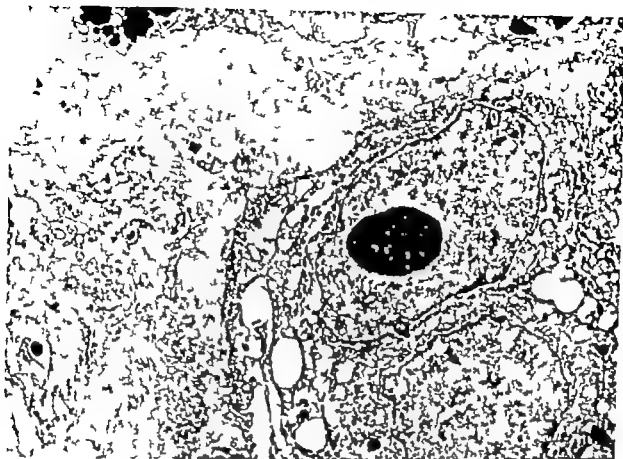

Fig 4 Thorotrast® deposits found in areas surrounding an epithelial tumour-like cell ($\times 15\,000$)

local administration by sialography is capable of inducing fibrosis and after years malignant transformation

The only earlier report of malignant tumour developing after sialography with Thorotrast® is case A from our hospital published by Johnsen et al in 1976. Verhaeghe et al published a case (1970) of thorotrastoma of the parotid gland with palsy of the facial nerve observed 34 years after parotid sialography. Total parotidectomy disclosed fibrosis but no evidence of malignancy.

To produce satisfactory evidence of a relationship between Thorotrast® and the malignant tumours as emphasized by Dahlgren (1967) the following criteria should be fulfilled:

1) Thorotrast deposits must be present in the immediate vicinity of the primary tumour

2) the latent period must be sufficiently long

3) the amount of Thorotrast and consequently the radiation dose must be sufficiently high

The first two criteria were fulfilled in the present cases. Thorotrast deposits were demonstrated in the immediate vicinity of the tumour tissue (Figs 1 and 2) and the latent period after exposure was long, viz. 28 and 45 years. The mean latent period for many solid tumours induced by radiation is about 25 years (United Nations 1977). The third criterion demanding a reasonable amount of contrast medium and thereby of radiation is more difficult to evaluate but was probably fulfilled when considering the modest amount of affected tissue. In sialography 1–1 ml of contrast medium is used.

Thorotrast was used and about the same volume was probably applied in case A. However only a small fraction of this amount can be assumed to have been retained within the parotid tissue.

The content of ^{232}Th in Thorotrast[®] is about 25 $\mu\text{Ci}/\text{ml}$. Thorium-232 has a half life of 1.4×10^{10} years and emits alpha particles with an energy of about 4 MeV (United Nations 1977). It might be of significance to the carcinogenic effect that alpha radiation can be absorbed in necrotic cells. It has also been discussed whether thorium dioxide besides its radioactivity might possess specific chemical properties contributing to its carcinogenic action (United Nations 1977).

The histological picture in both cases showed squamous cell carcinoma which is rare in the salivary glands. However the epithelium in the duct system of the parotid gland often shows squamous cell metaplasia, especially when stones and chronic inflammation are present. The development of squamous cell carcinoma induced by Thorotrast[®] radiation might well have taken place from metaplastic ductal epithelium.

ZUSAMMENFASSUNG

Zwei Fälle von bösartigen Geschwulsten in der glandulären Parotis nach Sialographie mit Thorotrast 28 und 45 Jahren früher ersten beschrieben. Die beiden Fällen waren histologisch carcinoma plasmocellulare und das Vorkom-

men von Thorotrast[®] in den Geschwulsten wurde von Autoradiodiagnostik bestätigt. Es ist vorgeschlagen, dass die Geschwülste sich möglicherweise von metaplastisch dukta-epithelium nach vielen Jahren von Exposition der alpha-Strahlen Thorotrast in der Drüse entwickelt haben.

REFERENCES

- Dahlgren, S. 1967. Late effects of thorium dioxide on the liver of patients in Sweden. *Ann NY Acad Sci* 145: 718.
- Faber M. 1967. Thorium dioxide patients in Denmark. *Ann NY Acad Sci* 145: 843.
- 1973. Follow-up of Danish Thorotrast cases. In *Proceedings of The Third International Meeting on The Toxicity of Thorotrast*. *Rosk Report N. 294* p. 137.
- Johnsen, N. J., Prytz, S. & Albrechtsen, R. 1976. Facial nerve paralysis caused by carcinoma developed in thorotrastosis in the parotid gland. *J Laryngol Otol* XC N. 6: 571.
- Mitchell, J. S. 1973. Introduction. In *Proceedings of The Third International Meeting on The Toxicity of Thorotrast*. *Rosk Report N. 294* p. 7.
- United Nations, 1977. Scientific Committee on the Effects of Atomic Radiation. *Sources and Effects of Ionizing Radiation*, pp. 363-410, 609.
- Verheughe M., Adenis L., Demaële, A. & Tousseau M. 1970. Thorotrastosis parotidite. A propos d'une observation anatomo-clinique. *J Clin (Paris)* 100: 271.
- Vistfelt, J. & Poulsen, H. 1972. On the histopathology of liver and liver tumours in thorium-dioxide patients. *Acta Path Microbiol Scand. Section A*, 80: 97.

M. Ja. Nielsen M.D.
Department of Pathology
Rigshospitalet
11 Frederik V. ej
DK-2100 Copenhagen
Denmark.

AUTHOR INDEX

- Aantaa, E See Puhakka, H Virolainen, E. Aantaa, E Tuohimaa, P Eskola, J and Ruuskanen O
- Afzelius L. E. and Aursnes, J.. Structural Changes in the Organ of Corti of the Guinea Pig after Obstruction of the Arterial Blood Flow to the Inner Ear 183
- Albrechtsen R.. See Nielsen M Albrechtsen, R. Johansen, N J and Vissfeldt.
- Anderson, H See Hirsch, A Noren G and Anderson H
- Anniko M Extracorporeal Preservation Organ Culture of the Post-Natal Mammalian Ear 211
- Anniko M Eneroth, P., Werner S and Wersäll J In Vitro Preservation of Human Primary Tumours in Organotypic Differentiation 4 4
- Aoyagi M See Kato I Sato Y Aoyagi M Mizukoshi K Kurota, Y Koike Y and Hayano N
- Atwell C W See Ortiz, E M Atwell, C W Walter D O Hartmann E. E. and Kaplan, A R.
- Aursnes J See Afzelius L. E. and Aursnes J
- Aust, R. Drettner B and Falck, B Studies of Effect of Peroral Fenylpropanolamine on the Functional Size of the Human Maxillary Ostium 455
- Axelsson, A See Vertes D and Axelsson A
- Axelsson A See Vertes D Axelsson, A. and Lipscomb D M
- Bagge U See Steoqvist, O and Bagge U
- Bagger Sjöbeck, D and Guley R. L. Synaptic Structures in the Type II Hair Cell of the Vestibular System of the Guinea Pig 401
- Barnes G R. and Forbet L. M Cervical and Vestibular Afferent Control of Oculomotor Response in Man 79
- Beil D G See Liberman M C and Beil D G
- Bende M and Flisberg, K Vasopression for Bleeding from the Head and Neck 459
- Blair S and Gavin M Modification of the Macaque's Vestibulo-Ocular Reflex after Ablation of the Cerebellar Verms 235
- Bock O See Zangemeister W H and Bock, O
- Boquist L See Östberg, Y Boquist L and Diamant H
- Borg, E Counter S A and Rydqvist H Contraction Properties and Functional Morphology of the Avian Stapedius Muscle 20
- Borg, E See Counter S A and Borg E.
- Br R. and Ehrenberger K Cochleo-Vestibular Correlations in Meniere's Disease 420
- Brismar J See Harris, S Brismar J and Cronqvist S
- Brummett, R. E See Russell N J Fox, K. E. and Brummett, R. E
- Chou, J T Y and Heßentbrecht D Further Studies of the Membrane Potential of the Stria Cell of the Guinea Pig in Vitro 187
- Cole P Nuonmaa, V Mintz, S and Sil erman, F Work of Nasal Breathing: Measurement of Each Nostril Independently Using Split Mask 148
- Clark G M See Nuenhus T G W and Clark G M
- Counter S A and Borg E Physiological Activation of the Stapedius Muscle in Gallus Gallus 13
- Counter S A See Borg E Counter S A and Rydqvist B
- Creter D See Hildesheimer M Muchnik Rubinstein C Creter D and Rubinstein M
- Cronqvist S See Harris, S Brismar J and Cronqvist S
- De P R Embryonal Rhabdomyosarcoma of the Middle Ear 133
- Diamant H See Östberg Y Boquist L. and Diamant H
- Drettner B See Aust R Drettner B and Falck B

AUTHOR INDEX

- Aantaa, E. See Puhakka, H., Vuolainen, E., Aantaa, E., Tuohimaa, P., Eskola, J. and Rouskainen, O.
- Alzefius, L. E. and Aursnes, J. Structural Changes in the Organ of Corti of the Guinea Pig after Obstruction of the Arterial Blood Flow to the Inner Ear 183
- Albrechtsen, R. See Nielsen, M., Albrechtsen, R., Johnsen, N. J. and Vistfeldt, H.
- Anderson, H. See Hirsch, A., Noren, O. and Anderson, H.
- Amiko, M. Extracorporeal Preservation Organ Culture of the Post Natal Mammalian Ear 11
- Amiko, M., Eneroth, P., Werner, S. and Wersäll, J. In Vitro Preservation of Human Pituitary Tumors in Organotypic Differentiation 474
- Aoyagi, M. See Kato, I., Sato, Y., Aoyagi, M., Mizukoshi, K., Kimura, Y., Koike, Y. and Hayano, N.
- Atwell, C. W. See Ornitz, E. M., Atwell, C. W., Walter, D. O., Hartmann, E. E. and Kaplan, A. R.
- Aursnes, J. See Alzefius, L. E. and Aursnes, J.
- Aust, R., Dretzner, B. and Falck, B. Studies of Effect of Peroral Fenylpropanolamine on the Functional Size of the Human Maxillary Ostium 455
- Axelsson, A. See Vertes, D. and Axelsson, A.
- Axelsson, A. See Vertes, D., Axelsson, A. and Lipscomb, D. M.
- Bagge, U. See Stenqvist, O. and Bagge, U.
- Bagge, Sjöbäck, D. and Guiley, R. L. Synaptic Structures in the Type II Hair Cell in Vestibular System of the Guinea Pig 401
- Barnes, G. R. and Forhat, L. N. Cervical and Vestibular Afferent Control of Oculomotor Response in Man 79
- Beil, D. G. See Liberman, M. C. and Beil, D. G.
- Bende, M. and Flisberg, K. Vasopression for Bleeding from the Head and Neck 459
- Blair, S. and Gavin, M. Modification of the Macaque's Vestibulo-Ocular Reflex after Ablation of the Cerebellar Verms 35
- Bock, O. See Zangemeister, W. H. and Bock, O.
- Boquist, L. See Ostberg, Y., Boquist, L. and Diamant, H.
- Borg, E., Counter, S. A. and Rydqvist, B. Contraction Properties and Functional Morphology of the Avian Stapedius Muscle 20
- Borg, E. See Counter, S. A. and Borg, E.
- Burr, R. and Eilenberger, K. Cochleo-Vestibular Correlations in Meniere's Disease 420
- usar, J. See Harris, S., Brismar, J. and Cronqvist, S.
- rummet, R. E. See Russell, N. J., Fox, K. E. and Brummert, R. E.
- ou, J. T. Y. and Hellenbrecht, D. Further Studies of the Membrane Potential of the Sensory Cells of the Guinea Pig in Vitro 187
- Ac, P., Naumova, V., Mintz, S. and Silverman, F. Work of Nasal Breathing: Measurement of Each Nostril Independently Using a Split Mask 148
- ark, G. M. See Nienhuys, T. G. W. and Clark, G. M.
- xander, S. A. and Borg, E. Physiological Activation of the Stapedius Muscle in Gallus Gallus 13
- ounter, S. A. See Borg, E., Counter, S. A. and Rydqvist, B.
- reter, D. See Hildesheimer, M., Muchnik, Rubinsztein, C., Creter, D. and Rubinstein, M.
- ronqvist, S. See Harris, S., Brismar, J. and Cronqvist, S.
- le, P. R. Embryonal Rhabdomyosarcoma of the Middle Ear 133
- Diamant, H. See Ostberg, Y., Boquist, L. and Diamant, H.
- and Falck, B.

- Duvall III A J See Santi P A and Duvall III A J
- Ehrenberger K See Brix R and Ehrenberger K
- Eneroth P See Anniko M Eneroth P Werner S and Wersäll J
- Englesson S See Lyttkens L Larsson H Göller H Englesson S and Stahle J
- Erbengi T See Katurcioglu S Karatay S Erbengi T Gürsoy E and Sunay T
- Eskola J See Puhakka H Virolainen E Aantaa E Tuohimaa P Eskola J and Ruuskanen O
- Falck B See Aust R Drettner B and Falck B
- Fex J Gulley R L Fex J and Wenthold R J
- Fischer A J E M Huygen P L M and Kuipers W Electronystagmography in the Laboratory Rat 417
- Flisberg K See Bende M and Flisberg K
- Forbat L N See Barnes G R and Forbat L M
- Fox K E See Russell N J Fox K E and Brummett R E
- Fujita T See Goto F Fujita T Kitani Y Kanno M Kamei T and Ishii H
- Gallais A *Comparative Study of the Influence of Aminoglycoside Antibiotics on the Activity of the Horizontal Semicircular Canal in the Frog* 88
- Gavin M See Blair S and Gavin M
- Ghosh P and Kacker S K Vestibular Recruitment and Decruitment 227
- Gniazdowski R Perennial Atopic Rhinitis as an Early Stage of Bronchial Asthma 257
- Goto F Fujita T Kitani Y Kanno M Kamei T and Ishii H Hyperbaric Oxygen and Stellate Ganglion Blocks for Idiopathic Sudden Hearing Loss 335
- Green T P See Rybak L P Green T P Juhn S K Monzono T and Mirkin B L
- Gulley R L Fex J and Wenthold R J Uptake of Putative Neurotransmitters in the Organ of Corti 177
- Gulley R L See Bagger Sjöbäck D and Gulley R L
- Gürsoy E See Katurcioglu S Karatay S Erbengi T Gürsoy E and Sunay T
- Göller H See Lyttkens L Larsson H Göller H Englesson S and Stahle J
- Hamrick P E See Konishi T and Hamrick P E
- Hancke A B See Tos M Poulsen G and Hancke A B
- Harris S Brismar J and Cronqvist S Pulsatile Tinnitus and Therapeutic Embolization 20
- Hartmann E E See Ornitz E M Atwell C W Walter D O Hartmann E E and Kaplan A R
- Hasegawa M and Salto Y Postural Variations in Nasal Resistance and Symptomatology in Allergic Rhinitis 268
- Hayano N See Kato I Sato Y Aoyagi M Mizukoshi K Kimura Y Koike Y and Hayano N
- Hellenbrecht D See Chou J T Y and Hellenbrecht D
- Hellquist H Olofsson J Sölger H and Ödkvist L M Amyloidosis of the Larynx 443
- Hildesheimer M Muchnik Rubinstein C Creter D and Rubinstein M Long Term Electrode Implantation for Recording Cochlear Electrical Activity in Guinea Pig 37
- Hirsch A Norén G and Anderson H Audiologic Findings after Stereotactic Radiosurgery in Nine Cases of Acoustic Neuromas 155
- Holm Jensen S and Petersen E The Significance of the Target Frequency and the Target Speed in Optokinetic Nystagmus (OKN) 110
- Holopainen E See Palva T Paavola M Holopainen E and Jauhainen T
- Honyo O Okazaki N and Nozoe T Role of the Tensor Veli Palatini Muscle in Movement of the Soft Palate 137

- Huygen, P. L. M. See Fischer, A. J. E. M. Huygen, P. L. M. and Kuijpers, W.
- Igarashi, M. See Kubo T. Matsumaga T. and Igarashi, M.
- Illum, P. Endoscopic Examination of the Nasopharynx 773
- Ishii, H. See Goto F., Fujita, T. Kitani Y. Kanno M. Kamei, T. and Ishii, H.
- Jauhainen, T. See Palva, T. Paalonen M. Holopainen E. and Jauhainen T.
- Johnsen, N. J. See Nielsen M. Albrechtsen R. Johnsen, N. J. and Vasekelt J.
- Johnsen, N. J. See Rasmussen, N. Johnsen, N. J. and Thomsen, J.
- Johnsson, L.-G. See Michigan I. Preston R. E. Johnsson L.-G. and Schacht, J.
- Juha, S. K. See Rybak, L. P. Green T. P. John S. K., Morizono T. and Mirkin B. L.
- Jorgensen, K. See Roed-Petersen K. Jorgensen, K. and Larsen, B. I.
- Kacker S. K. See Ghosh P. and Kacker S. K.
- Kamei T. See Goto F. Fujita T. Kitani Y. Kanno M. Kamei T. and Ishii H.
- Kaneko K. See Terayama, Y. Kaneko K. Tanaka K. and Kawamoto K.
- Kanno M. See Goto F. Fujita, T. Kitani Y. Kanno M. Kamei T. and Ishii H.
- Kaplan A. R. See Ortiz, E. M., Atwell C. W. Walter D. O. Hartmann, E. E. and Kaplan, A. R.
- Karatay II See Katsunobu S. Karatay S. Erbenoglu T. Gursay E. and Sunay T.
- Katsunobu S. Karatay B. Erbenoglu T. Gursay E. and Sunay T. Ultrastructural Findings of the Nasal Mucosa of "Ozaena" in Atrophic Rhinitis 43.
- Kato I. Sato Y. Aoyagi M. Mizukoshi K. Kimura, Y. Koike Y. and Hayano N. Caloric Pattern Test with Special Reference to Failure of Fixation-Suppression 97
- Kawamoto K. See Terayama, Y. Kaneko K. Tanaka, K. and Kawamoto K.
- Kimura, Y. See Kato I. Sato Y. Aoyagi M. Mizukoshi, K. Kimura, Y. Koike Y. and Hayano N.
- Kimura Y. See Goto F. Fujita, T. Kitani, Y. Kanno M. Kamei T. and Ishii H.
- Kobayashi, T. Congenital Unilateral Lower Lip Palsy 303
- Koike Y. See Kato I. Sato Y. Aoyagi M. Mizukoshi K. Kimura, Y. Koike Y. and Hayano N.
- Konishi, T. Effect of Local Application of Ototoxic Antibiotics on Cochlear Potentials in Guinea Pigs 41
- Konishi T. and Hamrick, P. E. The Uptake of Methyl in Guinea Pig Cochlea in Relation to its Ototoxic Effect 703
- Kropf, A. S. Carcinoma Occurring in Branchial Cleft Cysts 289
- Kubo T. Matsumaga, T. and Igarashi M. Vestibular Unitary Responses to Visual Stimulation in the Rabbit 117
- Kuipers, W. See Fischer, A. J. E. M. Huygen, P. L. M. and Kuipers, W.
- Larsen, B. I. See Roed-Petersen, K. Jorgensen, K. and Larsen, B. I.
- Larsson B. See Lyttkens L. Larsson, B. Goller H., Englesson, S. and Stahle J.
- Leincke Th. and Prinsg, W. Non-Traumatic Cerebrospinal Rhinorrhea and Chondrodystrophy 177
- Liberman, M. C. and Beil, D. D. Hair Cell Condition and Auditory Nerve Response in Normal and Noise Damaged Cochlea 161
- Lipscomb D. M. See Vertes, D. Axelsson, A. and Lipscomb D. M.
- Lundberg, C. and Lonnroth J. Bacterial Adherence to Epithelial Cell in the Nasopharynx in Children 438
- Lyttkens L. Larsson, B. Goller H. Englesson S. and Stahle J. Melanin Capacity of Accumulate Drugs in the Internal Ear 61
- Lonnroth, J. See Lundberg C. and Lonnroth J.
- Matsumaga, T. See Kubo T., Matsumaga, T. and Igarashi M.
- Matsuura, S. See Ozaki S. Tokomoto T. and Matsuura, S.

- Mechigan I Preston R E Johnsson L-G and Schacht J Incorporation of Radioactive Calcium into Otolithic Membranes of the Guinea Pig after Aminoglycoside Treatment 56
- Mintz S See Cole P Nunnmaa V Mintz S and Silverman F
- Mirkin B L See Rybak L P Green T P Juhn S K Morizono T and Mirkin B L
- Mizukoshi K See Kato I Sato Y Aoyagi M Mizukoshi K Kimura Y Koike Y and Hayano N
- Morizono T See Rybak L P Green T P Juhn S K Morizono T and Mirkin B L
- Muchnik Rubinstein C See Hildesheimer M Muchnik Rubinstein C Creter D and Rubinstein M
- Nielsen M Albrechtsen R Johnsen N J and Visfeldt J Carcinoma of the Parotid Gland Following Sialography with Thorotrast 462
- Nienhuys T G W and Clark G M Critical Bands Following the Selective Destruction of Cochlear Inner and Outer Cells 340
- Nunnmaa V See Cole P Nunnmaa V Mintz S and Silverman F
- Norén G See Hirsch A Norén G and Anderson H
- Nozoe T See Honjo I Okazaki N and Nozoe T
- Okazaki N See Honjo I Okazaki N and Nozoe T
- Olofsson J See Hellquist H Olofsson J Sölkjer H and Ödqvist L M
- Ornitz E M Atwell C W Walter D O Hartmann E E and Kaplan A R The Maturation of Vestibular Nystagmus in Infancy and Childhood 744
- Osako S Tokimoto T and Matsuura S Effects of Kanamycin on the Auditory Evoked Responses during Postnatal Development of the Hearing of the Rat 359
- Paavolainen M See Palva T Paavolainen M Holopainen E and Jauhainen T
- Palmgren O Long Term Results of Open Cavity and Tympanomastoid Surgery of the Chronic Ear 343
- Palva T Paavolainen M Holopainen E and Jauhainen T Vestibular Neurectomy and Saccus Decompression Surgery in Meniere's Disease 74
- Petersen E See Holm-Jensen S and Petersen E
- Pirsig W See Lemke Th and Pirsig W
- Poulsen G See Tos M Poulsen G and Hancke A B
- Preston R E See Michigan I Preston R E Johnsson L-G and Schacht J
- Puhakka H Virolainen E Aantaa E Tuochimaa P Eskola J and Ruuskanen O Myringotomy in the Treatment of Acute Otitis Media in Children 12
- Rask Andersen H The Vascular Supply of the Endolymphatic Sac 115
- Rasmussen N Johnsen N J and Thomsen J Inherited Congenital Bilateral Atresia of the External Auditory Canal Congenital Bilateral Vertical Talus and Increased Interocular Distance 796
- Røed Petersen K Jørgensen K and Larsen B I The Pharyngo-Oesophageal Sphincter after Laryngectomy 310
- Rubinstein M See Hildesheimer M Muchnik Rubinstein C Creter D and Rubinstein M
- Russell N J Fox K E and Brummett R E Ototoxic Effects of the Interaction between Kanamycin and Ethacrynic Acid 369
- Ruuskanen O See Puhakka H Virolainen E Aantaa E Tuochimaa P Eskola J and Ruuskanen O
- Rybak L P Green T P Juhn S K Morizono T and Mirkin B L Elimination Kinetics of Furosemide in Perilymph and Serum of the Chinchilla 38
- Rydqvist B See Borg E Counter S A and Rydqvist B

- Sato Y See Hasegawa M and Sato Y
- Salén, B See Stenfors L-E Salén B and Winblad B
- Salt, A. N and Stopp P E The Effect of Cerebrospinal Fluid Pressure on Perilymphatic Flow in the Opened Cochlea 198
- Santa, P. A. and Duvall III A. J Morphological Alteration of the Stria Vascularis after Administration of the Diuretic Bumetanide 1
- Sato Y See Kato I Sato Y Aoyagi M Mizukoshi, K. Nimura, Y Koike Y and Hayano N
- Schacht J See Mechigan I Preston R. E. Johnson L.-G and Schacht J
- Siherman F See Cole P Nilumaa, V Mintz S and Silverman, F
- Stable J See Lythkens, L. Larsson B Göbler H Englesson S and Stahle J
- Stenfors L.-E Salén B and Winblad B Role of the Pars Flaccida in the Mechanics of the Middle Ear 395
- Stenqvist, O and Bagge U Cuff Pressure and Microvascular Occlusion in the Tracheal Mucosa 451
- Stopp, P E See Salt A. N and Stopp P E
- Sunay T See Katsircioglu S., Karalay S Erbenli T Gönsoy E. and Sunay T
- Søkjær H See Hellquist H Olofsson J Solger H and Ödkvist L. M
- Tanaka, K. See Terayama, Y Kaneko K Tanaka K and Kawamoto K
- Terayama, Y Kaneko K Tanaka, K and Kawamoto K Ultrastructural Changes of the Nerve Element following Disruption of the Organ of Corti 77
- Thomsen, J See Rasmussen, N Johnsen, N J and Thomsen J
- Tuohimaa, P See Puhakka, H Virolainen, E. Aantaa, E. Tuohimaa, P Eskola, J
- Torgu sen W Rhinoscopic Findings in Nickel Workers with Special Emphasis on the Influence of Nickel Exposure and Smoking Habits 779
- Tos M Poolsen, G and Hancle A. B Screening Tympanometry during the First Year of Life 388
- Tuohimaa P See Puhakka H Virolainen E. Aantaa, E. Tuohimaa, P Eskola, J and Ruuskanen O
- Walter D O See Ormutz, E M Atwell, C W Walter D O Hartmann, E E. and Kaplan A R
- Wenstholt R J See Gufley R L. Fox J and Wenstholt R J
- Werner S See Aranko M Eneroth P Werner S and Wersäll J
- Wersäll J See Aranko M Eneroth P Werner S and Wersäll J
- Vertes, D and Axelsson, A Methodological Aspects of Some Inner Ear Vascular Techniques 328
- Vertes D A Tyson A and Lipscomb D M Some Vascular Effects of Noise Exposure in the Chinchilla Cochlea 47
- Winblad B See Stenfors, L. E. Salén, B and Winblad B
- Virolainen E See Puhakka, H Virolainen E. Aantaa, E. Tuohimaa, P Eskola, J and Ruuskanen O
- Visfeldt J See Nielsen, M Albrechtsen, R. Johnsen N J and Visfeldt, J
- Zangemeister W H and Bock, O The Influence of Pneumatization of Mastoid Bone on Caloric Nystagmus Response 105
- Ödkvist, L. M See Hellquist, H Olofsson, J., Søkjær H and Ödkvist, L. M
- Östberg, Y Boquist, L. and Damant, H Laryngeal Chondrosarcoma in Sweden 142

Robert S Pollack (San Francisco, California)

Tumor Surgery of the Head and Neck



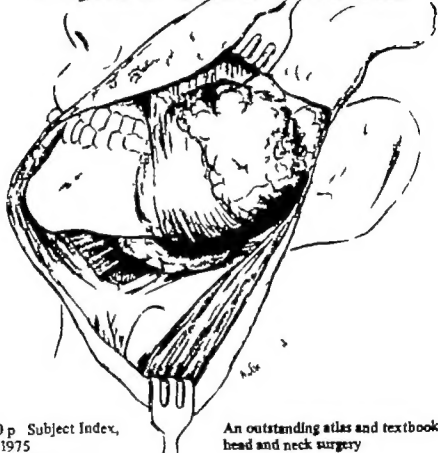

X + 200 p. Subject Index,
90 fig. 1975
SFr 73 - / DM 70 - /
approx US \$ 26 75
ISBN 3-8055-2092-1

An outstanding atlas and textbook of
head and neck surgery

Includes carefully prepared chapters on
radiation therapy versus surgery
diagnostic and therapeutic use of radio-
active isotopes, chemotherapy and care
of the advanced cancer patient

This book is a valuable addition to the
library of the trainee resident surgeon
and the practicing physician

The illustrative material is excellent.

S Karger
Basel München Paris London
New York Sydney

Acta
OTO-LARYNGOLOGICA

VOL. 88 NOVEMBER-DECEMBER 1979 No 5-6

EDITOR C.-A. HAMBERGEM STOCKHOLM

EDITORIAL BOARD.

DENMARK: O. EILERTSEN O. JENSEN

N. K. KRISTENSEN M. RISKER N. SØRENSEN P. STOKSTED

FINLAND: J. KÄRÄ O. H. MEURMAN A. PALVA T. PALVA

NORWAY: J. HALL E. STEEN F. WINTHER

SWEDEN: O. ASCHAN B. BARR H. DIAMANT B. DRITTNER C. M. ENEROTH

O. HALLÉN J. STÅHL J. WERSÄLL

DISTRIBUTED BY
THE ALMQVIST & WIKSELL PERIODICAL COMPANY
STOCKHOLM, SWEDEN

- Austria:* L. Hörbst, F. Krejci, E. H. Majer O. Novotny S. Unterberger
Canada: D. P. Bryce, J. Fredrickson, W. J. McNally J. A. Sullivan
Denmark: J. Falbe-Hansen, Th. Vilstrup
Finland: H. Björk, B. Grahne, U. Siirala, E. Vaheri
France: M. Aubry L. G. Chevance, G. Greber P. L. Mounier Kuhn, M. Portmann
Germany: A. Herrmann, H. G. Loebell, A. Mielke, R. Mittermaier H. H. Nannan,
 K. H. Vosteen, H. Wullstein, F. Zöllner
Great Britain: G. H. Bateman, I. S. Hall, D. F. N. Harrison, R. D. Owen
Greece: J. Chryssikos, L. Papangelou, G. E. Yannoulis
India: J. V. De Sa, A. B. N. Rao, C. Satyanarayana, P. N. Sinha
Israel: J. Sadeh
Italy: M. Aralan, E. Bocca, F. Brunetti
Japan: T. Daito, T. Fukuda, M. Goto, I. Kirikae, M. Morimoto, J. Ono, S. Sato
Netherlands: L. B. W. Jongkees, W. H. Struben
Norway: H. F. Fabritius, T. Leegaard, O. Opheim, S. Quist-Hansen, O. Strømme
Sweden: G. Dohlman, H. Engström, G. Herberts, L. Holmgren, H. Koch, G. Lööf,
 N. Lundgren, A. Sjöberg
Switzerland: F. Escher, E. Lüscher, A. Montandon, C. R. Pfaltz, L. Rüedi, J. P.
 Tallens, A. Weder
USA: L. F. Boies, J. E. Bordley T. Cody D. A. Hilding, H. P. House, G. Kelemen,
 J. R. Lindsay M. M. Paparella, H. F. Schuknecht, B. H. Senturia, G. E. Shamb-
 baugh, Jr., F. A. Sooy W. P. Work
USSR: M. Kchodjakov S. Khechinashvili, N. A. Prokhorashensky

Conferences and Meetings

1980 Jan. 14-18. XVth Annual Otolologic Surgery Course will be held at the Ear Research Institute in Los Angeles, USA. Further information: F. H. Linthicum, Jr. M.D., Ear Research Institute, 256 South Lake Street, Los Angeles, CA 90057 USA.

1980 Febr. 4-March 15 Otolaryngology Pediatric Course to be held in Barcelona, Spain. Further information: Catedra de O.R.L., Facultad de Medicina, Calle Casanova 143, Barcelona-36, Spain.

1980, March, April, June, October: Two-weeks Temporal Bone Surgical Dissection Courses will be held at the Ear Research Institute, Los Angeles, USA. Further information: Antonio De La Cruz, M.D., Director Temporal Bone Surgical Dissection Course, Ear Research Institute, 256 South Lake Street, Los Angeles, CA 90057 USA.

1980, March 2-8 Departments of Otolaryngology of University of Toronto and University of Pittsburgh announce Winter Meeting 1980—Mont Trembland Lodge. Addrs: Dr William Crysdale, Suite 6118, 555 University Avenue, Toronto, Canada M5G 1X8.

1980, March 3-7 Six Shambaugh International Workshop on Otomicrosurgery and Third Shea Fluctuant Hearing Loss Symposium. For further information Write Mr Herbert Carroll, National Hearing Association, 1010 Jorie Boulevard, Suite 308, Oak Brook, IL 60521 USA.

1980, April 8-12 First World Biomaterials Congress will be held in Baden near Vienna. Information: World Biomaterials Congress Secretariat, Mrs E. Maurer Medical Academy of Vienna, Alser Strasse 4 A 1090 Vienna, Austria.

1980, April 13-19 Post Graduate Course in Ear Surgery to be held in Nijmegen, the Netherlands. Further details: Professor Dr W. F. B. Brinkmann, Department of Otolaryngology Philips van Leydenlaas 15 6500 HB Nijmegen, the Netherlands.

1980 April 20-26. The celebrate the Centenary of the "Revue de Laryngologie, Otolgie, Rhinologie" and of the "Ecole d'Oto-Rhino-Laryngologie" scientific and social manifestations are planned in Bordeaux. I. International Postgraduate Course and II. International Symposium. Further information for Secrétariat du Centenaire, 114, avenue d'Arès, 33 000 Bordeaux, France.

